National Imaging Associates, Inc.*

2024 NIA Clinical Guidelines For Medical Necessity Review

ADVANCED IMAGING GUIDELINES

Effective January 1, 2024 – December 31, 2024

*National Imaging Associates, Inc. (NIA) is a subsidiary of Evolent Health, LLC.



Guidelines for Clinical Review Determination

Preamble

NIA is committed to the philosophy of supporting safe and effective treatment for patients. The medical necessity criteria that follow are guidelines for the provision of diagnostic imaging. These criteria are designed to guide both providers and reviewers to the most appropriate diagnostic tests based on a patient's unique circumstances. In all cases, clinical judgment consistent with the standards of good medical practice will be used when applying the guidelines. Determinations are made based on both the guideline and clinical information provided at the time of the request. It is expected that medical necessity decisions may change as new evidence-based information is provided or based on unique aspects of the patient's condition. The treating clinician has final authority and responsibility for treatment decisions regarding the care of the patient.

Guideline Development Process

These medical necessity criteria were developed by National Imaging Associates, Inc. (NIA) for the purpose of making clinical review determinations for requests for therapies and diagnostic procedures. The developers of the criteria sets included representatives from the disciplines of radiology, internal medicine, nursing, cardiology, and other specialty groups. NIA's guidelines are reviewed yearly and modified when necessary following a literature search of pertinent and established clinical guidelines and accepted diagnostic imaging practices.

> All inquiries should be directed to: Stacy Shupe, NIA Compliance Officer NIA/Evolent 800 N. Glebe Road, Suite 500 Arlington, VA 22203 Fax: 888-656-0398

TABLE OF CONTENTS

ADVANCED IMAGING GUIDELINES

70336 – MRI TEMPOROMANDIBULAR JOINT 70450 - CT HEAD/BRAIN 70480 – CT TEMPORAL, BONE, MASTOID, ORBIT 70486 - CT MAXILLOFACIAL/SINUS 70490 – CT SOFT TISSUE NECK 70496 – CT ANGIOGRAPHY, HEAD 70498 – CT ANGIOGRAPHY, NECK 70540 – MRI ORBIT, FACE, AND/OR NECK 70544 – MR ANGIOGRAPHY HEAD/BRAIN 70547 – MR ANGIOGRAPHY NECK 70551 – MRI BRAIN (INCLUDES INTERNAL AUDITORY CANAL) 70554 – FUNCTIONAL MRI BRAIN 71250 – CT CHEST (THORAX) 71271 – LOW DOSE CT FOR LUNG CANCER SCREENING 71275 – CT ANGIOGRAPHY, CHEST (NON CORONARY) 71550 – MRI CHEST (THORAX) 71555 – MR ANGIOGRAPHY CHEST 72125 – CT CERVICAL SPINE 72128 – CT THORACIC SPINE 72131 – CT LUMBAR SPINE 72141 – MRI CERVICAL SPINE 72146 – MRI THORACIC SPINE 72148 – MRI LUMBAR SPINE 72159 - MR ANGIOGRAPHY SPINAL CANAL 72191 – CT ANGIOGRAPHY, PELVIS 72192 – CT PELVIS 72196 – MRI PELVIS 72198 – MR ANGIOGRAPHY, PELVIS 73200 – CT UPPER EXTREMITY 73206 – CT ANGIOGRAPHY, UPPER EXTREMITY 73220 – MRI UPPER EXTREMITY 73225 – MR ANGIOGRAPHY UPPER EXTREMITY 73700 – CT LOWER EXTREMITY 73706 - CT ANGIOGRAPHY, LOWER EXTREMITY 73720 – MRI LOWER EXTREMITY 73725 – MR ANGIOGRAPHY, LOWER EXTREMITY 74150 – CT ABDOMEN 74174 - CT ANGIOGRAPHY, ABDOMEN AND PELVIS 74175 - CT ANGIOGRAPHY, ABDOMEN 74176 – CT ABDOMEN AND PELVIS COMBINATION

74181 – MRI MRCP ABDOMEN

- 74185 MR ANGIOGRAPHY, ABDOMEN
- 74261 CT COLONOSCOPY DIAGNOSTIC (VIRTUAL)
- 74263 CT COLONOSCOPY SCREENING (VIRTUAL)
- 74712 FETAL MRI
- 75557 MRI HEART
- 75571 ELECTRON BEAM TOMOGRAPHY (EBCT)
- 75572 CT HEART
- 75573 CT HEART CONGENITAL STUDIES
- 75574 CTA CORONARY ARTERIES (CCTA)
- 75635 CT ANGIOGRAPHY, ABDOMINAL ARTERIES
- 76376 3D RENDERING (CT MULTIPLANAR RECONSTRUCTION)
- 76380 FOLLOW-UP, LIMITED OR LOCALIZED (SEE CT MAXILLOFACIAL/SINUS)
- 76390 MR SPECTROSCOPY
- 76497 UNLISTED CT PROCEDURE (SEE UNLISTED STUDIES)
- 76498 UNLISTED MRI PROCEDURE (SEE UNLISTED STUDIES)
- 77012 CT NEEDLE GUIDANCE
- 77021 MRI NEEDLE GUIDANCE
- 77046 MRI BREAST
- 77078 CT BONE DENSITY STUDY
- 77084 MRI BONE MARROW
- 78429 HEART PET WITH CT FOR ATTENUATION
- 78451 MYOCARDIAL PERFUSION IMAGING
- 78459 PET SCAN, HEART (CARDIAC)
- 78472 MUGA SCAN
- 78608 PET SCAN, BRAIN
- 78803 RADIOPHARMACEUTICAL TUMOR LOCALIZATION (SPECT), SINGLE AREA
- 78813 PET SCANS
- 78816 PET SCANS WITH CT ATTENUATION
- **0042T CEREBRAL PREFUSION CT**
- G0219 PET IMAGING WHOLE BODY, MELANOMA NONCOVERED
- **G0235 PET IMAGING, ANY SITE, NOT OTHERWISE SPECIFIED**
- **G0252 PET IMAGING, INITIAL DIAGNOSIS OF BREAST CANCER**
- S8042 LOW FIELD MRI



*National Imaging Associates, Inc.	
Clinical guidelines	Original Date: May 2003
TEMPOROMANDIBULAR JOINT (TMJ) MRI	
CPT Code: 70336	Last Revised Date: April 2023
Guideline Number: NIA_CG_007	Implementation Date: January 2024

GENERAL INFORMATION

- It is an expectation that all patients receive care/services from a licensed clinician. All appropriate supporting documentation, including recent pertinent office visit notes, laboratory data, and results of any special testing must be provided. If applicable: All prior relevant imaging results and the reason that alternative imaging cannot be performed must be included in the documentation submitted.
- Where a specific clinical indication is not directly addressed in this guideline, medical necessity determination will be made based on widely accepted standard of care criteria. These criteria are supported by evidence-based or peer-reviewed sources such as medical literature, societal guidelines and state/national recommendations.

INDICATIONS FOR TEMPOROMANDIBULAR JOINT (TMJ) MRI

For evaluation of temporomandibular joint dysfunction (TMD) with suspected internal joint derangement with¹⁻³:

- Persistent symptoms of facial or jaw pain, restricted range of motion, pain and/or noise with TMJ function (i.e., chewing) **AND**
- Conservative therapy with a trial of anti-inflammatory AND behavioral modification* has been unsuccessful for at least four (4) weeks

* Behavioral modification includes patient education, self-care, cognitive behavior therapy, physical therapy, and occlusal devices. Muscle relaxants can be used for spasm.

Note: X-ray should be the initial study if there is recent trauma, dislocation, malocclusion, or dental infection

For evaluation of juvenile idiopathic arthritis (JIA)^{3, 4}

Abnormal initial x-ray or ultrasound needing additional imaging¹

Pre-operative evaluation in candidates for orthognathic surgery

Page **1** of **6** Temporomandibular Joint (TMJ) MRI

Post-operative evaluation⁵

• A follow-up study may be needed to help evaluate a patient's progress after treatment, procedure, intervention, or surgery. Documentation requires a medical reason that clearly indicates why additional imaging is needed for the type and area(s) requested.

Other Indications

Further evaluation of indeterminate findings on prior imaging (unless follow up is otherwise specified within the guideline):

- For initial evaluation of an inconclusive finding on a prior imaging report that requires further clarification
- One follow-up exam of a prior indeterminate MR/CT finding to ensure no suspicious interval change has occurred. (No further surveillance unless specified as highly suspicious or change was found on last follow-up exam.)

BACKGROUND

Temporomandibular joint (TMJ) dysfunction causes pain and dysfunction in the jaw joint and muscles controlling jaw movement. Symptoms may include jaw pain, masticator muscle stiffness, limited movement or locking of the jaw, clicking or popping in jaw joint when opening or closing the mouth, and a change in how the upper and lower teeth fit together. The cause of the condition is not always clear but may include acute or chronic trauma to the jaw or temporomandibular joint, e.g., grinding of teeth, clenching of jaw, or impact in an accident. Osteoarthritis or rheumatoid arthritis may also contribute to the condition.

<u>Etiologies</u> of TMJ dysfunction (TMD) include intra-articular (intracapsular) and extra-articular (extracapsular pathology). Intra-articular (intracapsular pathology), such as disc displacement and coexisting osteoarthritis or degenerative joint disease, is considered the most common cause of serious TMJ pain and dysfunction and the most likely to be treated surgically. Extra-articular (extracapsular pathology) includes musculoskeletal (bone, masticatory muscles and tendons) and central nervous system/peripheral nervous system.⁶

<u>Imaging</u> can assist in the diagnosis of TMD when history and physical examination findings are equivocal. The initial study should be plain radiography (transcranial and transmaxillary views) or panoramic radiography when there is recent trauma, dislocation, malocclusion, or dental infection.² Ultrasound is an inexpensive and easily performed imaging modality that can also be used to evaluate the TMJ.⁷ CT is useful to evaluate the bony structures of the TMJ when there is suspicion of bony involvement (i.e., fractures, erosions, infection, invasion by tumor, as well as congenital anomalies).¹ Magnetic resonance imaging (MRI) has the highest sensitivity, specificity, and accuracy in the evaluation of temporomandibular joint dysfunction and provides tissue contrast for visualizing the soft tissue and periarticular structures of the TMJ.



<u>Conservative care</u> for TMD includes patient education, self-care, behavioral modification, cognitive behavioral therapy/biofeedback, medication, physical therapy, and occlusive devices. Medications include NSAIDS and muscle relaxants and in chronic cases, benzodiazepines, or antidepressants. There is lack of high-quality evidence and uncertainty about the effectiveness of manual therapy and therapeutic physical therapy in treating TMJ dysfunction.⁸ The use of occlusive splints is thought to alleviate some of the degenerative forces on the TMJ which may be helpful in patients with bruxism or nocturnal teeth clenching. Preferred devices are unclear from the literature and dental consultation is required.² In systematic reviews, there has been short-term benefit observed from splinting but no clear role in the overall long-term treatment of TMD patients.^{9, 10}



REFERENCES

1. Bag AK, Gaddikeri S, Singhal A, et al. Imaging of the temporomandibular joint: An update. *World J Radiol*. Aug 28 2014;6(8):567-82. doi:10.4329/wjr.v6.i8.567

2. Gauer RL, Semidey MJ. Diagnosis and treatment of temporomandibular disorders. *Am Fam Physician*. Mar 15 2015;91(6):378-86.

3. Petscavage-Thomas JM, Walker EA. Unlocking the jaw: advanced imaging of the temporomandibular joint. *AJR Am J Roentgenol*. Nov 2014;203(5):1047-58. doi:10.2214/ajr.13.12177

4. Granquist EJ. Treatment of the Temporomandibular Joint in a Child with Juvenile Idiopathic Arthritis. *Oral Maxillofac Surg Clin North Am*. Feb 2018;30(1):97-107. doi:10.1016/j.coms.2017.08.002

5. Hoffman D, Puig L. Complications of TMJ surgery. *Oral Maxillofac Surg Clin North Am*. Feb 2015;27(1):109-24. doi:10.1016/j.coms.2014.09.008

6. American Society of Temporomandibular Joint Surgeons. Guidelines for diagnosis and management of disorders involving the temporomandibular joint and related musculoskeletal structures. *Cranio.* Jan 2003;21(1):68-76.

7. Tu KH, Chuang HJ, Lai LA, Hsiao MY. Ultrasound Imaging for Temporomandibular Joint Disc Anterior Displacement. *J Med Ultrasound*. Apr-Jun 2018;26(2):109-110. doi:10.4103/jmu.Jmu 18 18

8. Armijo-Olivo S, Pitance L, Singh V, Neto F, Thie N, Michelotti A. Effectiveness of Manual Therapy and Therapeutic Exercise for Temporomandibular Disorders: Systematic Review and Meta-Analysis. *Phys Ther*. Jan 2016;96(1):9-25. doi:10.2522/ptj.20140548

9. Ebrahim S, Montoya L, Busse JW, Carrasco-Labra A, Guyatt GH. The effectiveness of splint therapy in patients with temporomandibular disorders: a systematic review and meta-analysis. *J Am Dent Assoc*. Aug 2012;143(8):847-57. doi:10.14219/jada.archive.2012.0289

10. Kuzmanovic Pficer J, Dodic S, Lazic V, Trajkovic G, Milic N, Milicic B. Occlusal stabilization splint for patients with temporomandibular disorders: Meta-analysis of short and long term effects. *PLoS One*. 2017;12(2):e0171296. doi:10.1371/journal.pone.0171296



POLICY HISTORY

Date	Summary
April 2023	Updated references
	 General Information moved to beginning of guideline with added statement on clinical indications not addressed in this guideline Added statement regarding further evaluation of indeterminate findings on prior imaging
May 2022	Updated background and references



Reviewed / Approved by NIA Clinical Guideline Committee

Disclaimer: National Imaging Associates, Inc. (NIA) authorization policies do not constitute medical advice and are not intended to govern or otherwise influence the practice of medicine. These policies are not meant to supplant your normal procedures, evaluation, diagnosis, treatment and/or care plans for your patients. Your professional judgement must be exercised and followed in all respects with regard to the treatment and care of your patients. These policies apply to all Evolent Health LLC subsidiaries including, but not limited to, National Imaging Associates ("NIA"). The policies constitute only the reimbursement and coverage guidelines of NIA. Coverage for services varies for individual members in accordance with the terms and conditions of applicable Certificates of Coverage, Summary Plan Descriptions, or contracts with governing regulatory agencies. NIA reserves the right to review and update the guidelines at its sole discretion. Notice of such changes, if necessary, shall be provided in accordance with the terms and conditions of provider agreements and any applicable laws or regulations.





*National Imaging Associates, Inc.	
Clinical guidelines	Original Date: September 1997
BRAIN (HEAD) CT	
CPT Codes: 70450 70460 70470	Last Revised Date: May 2023
Guideline Number: NIA_CG_002	Implementation Date: January 2024

GENERAL INFORMATION

- It is an expectation that all patients receive care/services from a licensed clinician. All appropriate supporting documentation, including recent pertinent office visit notes, laboratory data, and results of any special testing must be provided. If applicable: All prior relevant imaging results and the reason that alternative imaging cannot be performed must be included in the documentation submitted.
- Where a specific clinical indication is not directly addressed in this guideline, medical necessity determination will be made based on widely accepted standard of care criteria. These criteria are supported by evidence-based or peer-reviewed sources such as medical literature, societal guidelines and state/national recommendations.

REDUCING RADIATION EXPOSURE

Brain CT/CTA are not approvable simultaneously unless they meet the criteria described below in the Indications for Brain CT/Brain CTA combination studies section. If there is a combination request* for an overlapping body part, either requested at the same time or sequentially (within the past 3 months) the results of the prior study should be:

- Inconclusive or show a need for additional or follow up imaging evaluation OR
- The office notes should clearly document an indication why overlapping imaging is needed and how it will change management for the patient.

(*Unless approvable in the combination section as noted in the guidelines)

Important Note: Brain MRI is preferred to Brain CT in most circumstances where the patient can tolerate MRI and sufficient time is available to schedule the MRI examination. Assessment of subarachnoid hemorrhage, acute trauma, or bone abnormalities of the calvarium (fracture, etc.) may be better imaged with CT. CT is also appropriate in an urgent situation where MRI is not readily available (stroke, increased ICP, CNS infection).

‡‡ — Designates CT is indicated only when MRI is contraindicated or cannot be performed

Page **1** of **27** Brain (Head) CT

INDICATIONS FOR BRAIN CT

For evaluation of headache¹⁻⁵

- Chronic headache with a change in character/pattern (e.g., more frequent, increased severity or duration) **‡‡**
- Cluster headaches or other trigeminal-autonomic cephalgias, i.e., paroxysmal hemicrania, hemicrania continua, short-lasting unilateral neuralgiform headache attacks (SUNCT/SUNA) imaging is indicated once to eliminate secondary causes⁶ ‡‡
- Acute headache, sudden onset:
 - With a personal or family history (brother, sister, parent, or child) of brain aneurysm or AVM (arteriovenous malformation)
 - o < 48 hours of "worst headache in my life" or "thunderclap" headache
 - Note: The duration of a thunderclap type headache lasts more than 5 minutes.
 Sudden onset new headache reaching maximum intensity within 2-3 minutes.
 - o Prior history of stroke or intracranial bleed
 - o Known coagulopathy or on anticoagulation
- New onset of headache with any of the following^{1, 7, 8}:
 - Acute, new, or fluctuating neurologic deficits, such as sensory deficits, limb weakness, abnormal reflexes (pathological, asymmetric, hyperreflexia), speech difficulties, visual loss, lack of coordination, or mental status changes or with signs of increased intracranial pressure (papilledema). See background **‡**
 - History of cancer or significantly immunocompromised **‡**
 - o Fever
 - Subacute head trauma
 - o Age ≥ 50 **‡‡**
 - New severe unilateral headache with radiation to or from the neck, associated with suspicion of carotid or vertebral artery dissection ‡‡
 - Related to activity or event (sexual activity, exertion, Valsalva, position) and (new or progressively worsening **‡**
 - Persistent or worsening during a course of physician-directed treatment^{1, 9, 10} **‡**

Note: Neuroimaging warranted for atypical/complex migraine aura, but not for a typical migraine aura (see <u>background</u>)

- Special considerations in the pediatric population with persistent headache¹¹
 - Occipital location **‡**
 - Age < 6 years **‡**
 - Symptoms indicative of increased intracranial pressure, such as recurring headaches after waking with or without associated nausea/vomiting **‡‡**
 - Documented absence of family history of headache **‡‡**

Page 2 of 27 Brain (Head) CT Severe headache in a child with an underlying disease that predisposes to intracranial pathology (e.g., immune deficiency, sickle cell disease, neurofibromatosis, history of neoplasm, coagulopathy, hypertension, congenital heart disease)

For evaluation of neurologic symptoms or deficits¹²

• Acute, new, or fluctuating neurologic symptoms or deficits, such as sensory deficits, limb weakness, abnormal reflexes (pathological, asymmetric, hyperreflexia), speech difficulties, visual loss, lack of coordination, or mental status changes (see <u>background</u>)

For evaluation of known or suspected stroke or vascular disease¹³⁻¹⁵

- Known or suspected stroke with any acute, new, or fluctuating symptoms or deficits such as sensory deficits, limb weakness, speech difficulties, visual loss, lack of coordination, or mental status changes (see <u>background</u>)
- Suspected stroke with first-degree family history of aneurysm (brother, sister, parent, or child) or known coagulopathy or on anticoagulation
- Symptoms of transient ischemic attack (TIA) (episodic neurologic symptoms such as sensory deficits, limb weakness, speech difficulties, visual loss, lack of coordination, or mental status changes) ‡‡
- Suspected acute subarachnoid hemorrhage (SAH)
- Follow-up for known hemorrhage, hematoma, or vascular abnormalities
- Suspected central venous thrombosis see <u>background</u>^{14, 16} ‡‡
- Evaluation of neurological signs or symptoms in sickle cell disease¹⁷⁻¹⁹ **‡**
- High stroke risk in sickle cell patients (2 16 years of age) with a transcranial doppler velocity
 >200 #‡¹⁹

For evaluation of known or suspected trauma²⁰⁻²⁴

- Known or suspected trauma or injury to the head with documentation of one or more of the following acute, new, or fluctuating:
 - Focal neurologic findings
 - o Motor changes
 - o Mental status changes
 - o Amnesia
 - o Vomiting
 - o Seizures
 - o Headache

Page **3** of **27** Brain (Head) CT

- Signs of increased intracranial pressure
- Known coagulopathy or on anticoagulation
- Known or suspected skull fracture by physical exam and/or prior imaging
- Repeat scan 24 hours post head trauma for anticoagulated patients with suspected diagnosis of delayed subdural hematoma



- Post concussive syndrome if persistent or disabling symptoms and imaging has not been performed
- Subacute or chronic traumatic brain injury with new cognitive and/or neurologic deficit **‡‡**

For evaluation of suspected brain tumor, mass, or metastasis²⁵⁻²⁷

- Suspected brain tumor with any acute, new, or fluctuating neurologic symptoms or deficits such as sensory deficits, abnormal reflexes (pathological, asymmetric, hyperreflexia), limb weakness, speech difficulties, visual loss, lack of coordination or mental status changes **‡‡** (see <u>background</u>)
- Suspected brain metastasis or intracranial involvement in patients with a history of cancer based on symptoms or examination findings (may include new or changing lymph nodes) **‡‡**
- Lesion with atypical features for further evaluation or follow up
- Suspected Pituitary Tumors (Brain MRI is the study of choice if indicated) or Sella CT if MRI is contraindicated or cannot be performed
- Histiocytic Neoplasms for screening and/or with neurological signs or symptoms^{28,29}
 - Erdheim-Chester Disease
 - Langerhans Cell Histiocytosis
 - o Rosai-Dorfman Disease
- Screening for known non-CNS Cancer and for screening of hereditary cancers syndromes (Brain MRI is the study of choice if indicated)

For evaluation of known brain tumor, mass, or metastasis

- Follow-up of known CNS cancer (either primary malignant brain tumor or secondary brain metastasis) undergoing active treatment within the past year or as per surveillance imaging guidance for that cancer²⁷ ‡‡
- Suspected recurrence with prior history of CNS cancer (either primary or secondary) based on neurological symptoms or examination findings **‡‡**
- Follow-up of known low grade tumor (WHO I-II) (i.e., meningioma, glioma, astrocytoma, oligodendroglioma) ‡‡
 - For surveillance as per as per professional society recommendations²⁷
 - o If symptomatic, new/changing signs or symptoms or complicating factors
- Known pituitary tumors (Brain MRI is the study of choice if indicated) or Sella CT if MRI is contraindicated or cannot be performed
- Tumor monitoring in neurocutaneous syndromes as per tumor type **‡‡**
- Bone tumor or abnormality of the skull²⁸
- Histiocytic Neoplasms to assess treatment response and surveillance of known brain/skull lesions^{29, 30}
 - o Erdheim-Chester Disease
 - Langerhans Cell Histiocytosis
 - Rosai-Dorfman Disease ³¹

Page **4** of **27** Brain (Head) CT

*National Imaging Associates, Inc. (NIA) is a subsidiary of Evolent Health LLC. © 1997-2024 National Imaging Associates, Inc., All Rights Reserved.



Indication for combination studies for the initial pre-therapy staging of cancer, OR active monitoring for recurrence as clinically indicated, OR evaluation of suspected metastases²⁷ ‡‡

<u><</u> 5 concurrent studies to include CT or MRI of any of the following areas as appropriate depending on the cancer: Neck, Abdomen, Pelvis, Chest, Brain, Cervical Spine, Thoracic Spine, or Lumbar Spine

For evaluation of known or suspected seizure disorder³²⁻³⁶

• New onset of seizures or newly identified change in seizure activity/pattern **‡‡** (Brain MRI is the study of choice if indicated)

For evaluation of known or suspected inflammatory disease or infection (e.g., meningitis or abscess)^{37, 38} **‡**

- Suspected intracranial abscess or brain infection with acute altered mental status OR positive lab findings (such as elevated WBCs) OR follow-up assessment during or after treatment completed **‡**
- Meningitis with positive signs and symptoms (such as fever, headache, mental status changes, stiff neck) OR positive lab findings (such as elevated white blood cells or abnormal lumbar puncture fluid exam) ‡‡
- Suspected encephalitis with headache and altered mental status OR follow-up as clinically warranted **‡**
- Endocarditis with suspected septic emboli **‡‡**
- Central Nervous System (CNS) involvement in patients with known or suspected vasculitis or autoimmune disease with abnormal inflammatory markers or autoimmune antibodies **‡‡**
- Suspected primary CNS vasculitis based on neurological signs and symptoms with completed infectious/inflammatory lab work-up **‡‡** ^{39, 40}
- Immunocompromised patient (e.g., transplant recipients, HIV with CD4 < 200, primary immunodeficiency syndromes, hematologic malignancies) with focal neurologic-symptoms, headaches, behavioral, cognitive, or personality changes ‡‡ ⁴¹

For evaluation of clinical assessment documenting cognitive impairment of unclear cause⁴²⁻⁴⁴

 Change in mental status with a mental status score of either MMSE or MoCA of less than 26 or other similar mental status instruments */formal neuropsychological testing showing at least mild cognitive impairment AND a completed basic metabolic workup (such as thyroid function testing, liver function testing, complete blood count, electrolytes, and B12) ‡‡

* Other examples include Mini-Cog, Memory Impairment Screen, Saint Louis University Mental Status Examination (SLUMS), Brief Alzheimer's Screen (BAS), Blessed Dementia Scale (BDS), Clinical Dementia Rating (CDR)^{45, 46}



For evaluation of movement disorders^{47, 48}

- Acute onset of a movement disorder with concern for stroke or hemorrhage **‡‡**
- For evaluation of Parkinson's disease with atypical feature or other movement disorder (i.e., suspected Huntington disease, chorea, parkinsonian syndromes, hemiballismus, atypical dystonia) to exclude an underlying structural lesion **‡**

Note: CT has limited utility in the chronic phases of disease. Brain MRI is the study of choice if indicated. Imaging is not indicated in essential tremor, Tourette' syndrome or isolated focal dystonia (e.g., blepharospasm, cervical dystonia, laryngeal dystonia, oromandibular dystonia, writer's dystonia).⁴⁹⁻⁵¹

For evaluation of cranial nerve and visual abnormalities (Brain MRI is the study of choice if indicated)

- Abnormal eye findings on physical or neurologic examination (papilledema, nystagmus, ocular nerve palsies, new onset anisocoria, visual field deficit, etc.)⁵² ‡‡
 Note: See <u>background</u>
- Binocular diplopia with concern for intracranial pathology⁵³ after comprehensive eye evaluation
 ‡‡
- Childhood strabismus with development delay or abnormal fundoscopic exam to rule out intracranial abnormalities^{54, 55} **‡‡**
- Horner's syndrome with symptoms localizing the lesion to the central nervous system⁵⁶ **‡‡**
- Evaluation of cranial nerve palsy/neuropathy/neuralgia when thought to be due to tumor, stroke, or bony abnormalities of the skull base or when MRI is contraindicated or cannot be performed⁵⁷
- Bulbar symptoms, i.e., difficulty in chewing, weakness of the facial muscles, dysarthria, palatal weakness, dysphagia, and dysphonia and/or signs, i.e., atrophy and fasciculations of the tongue and absent gag reflex⁵⁸‡‡
- Pseudobulbar symptoms, i.e., dysphagia, dysarthria, facial weakness, sudden, stereotyped emotional outbursts that are not reflective of mood and/or signs, i.e., spastic tongue and exaggerated gag/jaw jerk⁵⁹‡‡

For evaluation of known or suspected congenital abnormality (such as craniosynostosis, neural tube defects)⁶⁰⁻⁶²

- Known or suspected congenital abnormality with any acute, new, or fluctuating neurologic, motor, or mental status changes
- Evaluation of macrocephaly in an infant/child <18 with previously abnormal US, abnormal neurodevelopmental examination,⁶³ signs of increased ICP or closed anterior fontanelle **‡**
- Microcephaly in an infant/child < 18 **‡‡**
- Craniosynostosis and other head deformities
- Evaluation of the corticomedullary junction in Achondroplasia^{64, 65} **‡‡**

Page 6 of 27

- Cerebral palsy if etiology has not been established in the neonatal period, there is change in the expected clinical or developmental profile or concern for progressive neurological disorder^{66, 67}
- Prior treatment or planned treatment for congenital abnormality
 Note: For evaluation of known or suspected hydrocephalus please see section on CSF abnormalities.

Cerebral Spinal Fluid (CSF) Abnormalities

- Evaluation of suspected hydrocephalus with any acute, new, or fluctuating neurologic, motor, or mental status changes
- Known hydrocephalus†
- For initial evaluation of a suspected Arnold Chiari malformation **‡‡**
- Follow-up imaging of a known type II or type III Arnold Chiari malformation **‡‡**. For Arnold Chiari type I, follow-up imaging only if new or changing signs/symptoms^{68, 69}
- Initial evaluation for a known syrinx or syringomyelia **+**
- Known or suspected normal pressure hydrocephalus (NPH)⁷⁰
 - With symptoms of gait difficulty, cognitive disturbance, and urinary incontinence
- Follow-up shunt evaluation⁷¹⁻⁷³
 - Post operativity if indicated based on underlying disease and pre-operative radiographic findings and/or
 - o 6-12 months after placement and/or
 - With neurologic symptoms that suggest shunt malfunction
- Evaluation of known or suspected cerebrospinal fluid (CSF) leakage⁷⁴
- Cisternography for intermittent and complex CSF rhinorrhea/otorrhea. CSF fluid should always be confirmed with laboratory testing (Beta-2 transferrin assay)^{75, 76}
- Suspected spontaneous intra-cranial hypotension with distinct postural headache other symptoms include: nausea, vomiting, dizziness, tinnitus, diplopia neck pain or imbalance⁷⁷ ‡‡ †Often congenital, but can present later in life; or less commonly acquired secondary to tumor, stroke, trauma, infection, etc.⁷⁸

Further evaluation of indeterminate or questionable findings on prior imaging:

- For initial evaluation of an inconclusive finding on a prior imaging report that requires further clarification.
- One follow-up exam of a prior indeterminate MR/CT finding to ensure no suspicious interval change has occurred. (No further surveillance unless specified as highly suspicious or change was found on last follow-up exam)

Pre-operative/procedural evaluation for brain/skull surgery

• Pre-operative evaluation for a planned surgery or procedure

Post-operative/procedural evaluation

Page **7** of **27** Brain (Head) CT

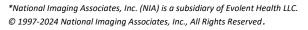



• A follow-up study may be needed to help evaluate a patient's progress after treatment, procedure, intervention, or surgery. Documentation requires a medical reason that clearly indicates why additional imaging is needed for the type and area(s) requested.

Other Indications^{19, 79-81}

- Vertigo associated with any of the following: **‡‡**
 - Signs or symptoms suggestive of a CNS lesion (ataxia, visual loss, double vision, weakness or a change in sensation)^{82, 83}
 - Progressive unilateral hearing loss
 - Risk factors for cerebrovascular disease with concern for stroke
 - After full neurologic examination and vestibular testing with concern for central vertigo (i.e., skew deviation, vertical nystagmus, head thrust test, videonystagmography (VNG)/ electronystagmography (ENG))
- Diagnosis of central sleep apnea on polysomnogram **‡‡**
 - Children > 1 year⁸⁴
 - Adults in the absence of heart failure, chronic opioid use, high altitude, or treatment emergent central sleep apnea AND concern for a central neurological cause (Chiari malformation, tumor, infectious/inflammatory disease) OR with an abnormal neurological exam⁸⁵
- Syncope with clinical concern for seizure or associated neurological signs or symptoms⁸⁶⁻⁸⁸ **‡**
- Cyclical vomiting syndrome or abdominal migraine with any localizing neurological symptoms⁸⁹⁻⁹¹
 ⁹¹ ‡‡
- Soft tissue mass of the head with nondiagnostic initial evaluation (ultrasound and/or radiograph)⁹²⁻⁹⁴‡‡
- Psychological changes with neurological deficits on exam or after completion of a full neurological assessment that suggests a possible neurologic cause⁹⁵ ‡‡
- Global developmental delay or developmental delay with abnormal neurological examination in a child < 18 years^{96, 97} ‡‡
- Unexplained event (BRUE) formerly apparent life-threatening event (ALTE) in infants < 1 year with concern for neurological cause based on history and exam⁹⁸ ‡‡
 Note: Imaging is not indicated in low-risk patients
- Prior to lumbar puncture in patients with suspected increased intracranial pressure or at risk for herniation

Indications for Combination Studies^{13, 14}

Note: These body regions might be evaluated separately or in combination as documented in the clinical notes by physical examination findings (e.g., localization to a particular segment of the neuroaxis), patient history, and other available information, including prior imaging.

Page 8 of 27 Brain (Head) CT Exception: Approved indications as noted above and being performed in a child under 8 years of age who will need anesthesia for the procedure and there is a suspicion of concurrent intracranial pathology⁹⁹

- Brain CT/Neck CTA
 - Recent ischemic stroke or transient ischemic attack
 - Suspected carotid or vertebral artery dissection with focal or lateralizing neurological deficits
- Brain CT/Brain CTA
 - o Recent ischemic stroke or transient ischemic attack
 - Acute, sudden onset of headache with personal history of a vascular abnormality or first-degree family history of aneurysm
 - Headache associated with exercise, exertion, Valsalva or sexual activity⁶ ‡‡
 - Suspected venous thrombosis (dural sinus thrombosis) Brain CTV (see <u>background</u>) **‡‡**
 - Neurological signs or symptoms in sickle cell patients **‡**[‡]
 - High stroke risk in sickle cell patients (2 16 years of age) with a transcranial doppler velocity > 200 ‡‡ ¹⁹
- Brain CT/Brain CTA/Neck CTA
 - Recent stroke or transient ischemic attack (TIA)
 - Suspected carotid or vertebral artery dissection with focal or lateralizing neurological deficits

*Note: MRA and CTA are generally comparable noninvasive imaging alternatives each with their own advantages and disadvantages. Brain MRI can alternatively be combined with Brain CTA/Neck CTA.

- Brain CT/Orbit CT
 - Optic neuropathy or unilateral optic disk swelling of unclear etiology to distinguish between a compressive lesion of the optic nerve, optic neuritis, ischemic optic neuropathy (arteritic or non-arteritic), central retinal vein occlusion, or optic nerve infiltrative disorders¹⁰⁰ ‡‡
 - Bilateral optic disk swelling (papilledema) with visual loss¹⁰¹ ‡‡
- Brain CT/Cervical CT/Thoracic CT/Lumbar CT (any combination) ‡‡
 - o For initial evaluation of a suspected Arnold Chiari malformation
 - Follow-up imaging of a known type II or type III Arnold Chiari malformation. For Arnold Chiari type I, follow-up imaging only if new or changing signs/symptoms^{68, 69}
 - o Oncological Applications (e.g., primary nervous system, metastatic)
 - Drop metastasis from brain or spine (CT spine imaging in this scenario is usually CT myelogram) see <u>background</u>
 - Suspected leptomeningeal carcinomatosis (see <u>background</u>)¹⁰²
 - Tumor evaluation and monitoring in neurocutaneous syndromes

Page **9** of **27** Brain (Head) CT CSF leak highly suspected and supported by patient history and/or physical exam findings (known or suspected spontaneous (idiopathic) intracranial hypotension (SIH), post lumbar puncture headache, post spinal surgery headache, orthostatic headache, rhinorrhea or otorrhea, or cerebrospinal-venous fistula - CT spine imaging in this scenario is usually CT myelogram)¹⁰³

BACKGROUND

Computed tomography (CT) is an imaging technique used to view the structures of the brain and is useful in evaluating pathologies in the brain. It provides more detailed information on head trauma, brain tumors, stroke, and other pathologies in the brain than regular radiographs.

CT scan for Headache – Generally, magnetic resonance imaging is the preferred imaging technique for evaluating the brain parenchyma, and CT is preferable for evaluating subarachnoid hemorrhage. CT is faster and more readily available than MRI and is often used in urgent clinical situations. Neurologic imaging is warranted in individuals with headache disorders along with abnormal neurologic examination results or predisposing factors for brain pathology.

Headache timeframes and other characteristics – Generally, acute headaches are present from hours to days, subacute from days to weeks, and chronic headaches for more than 3 months. Acute severe headaches are more likely to be pathological (e.g., SAH, cerebral venous thrombosis) than non-acute (e.g., migraine, tension-type). Headaches can also be categorized as new onset or chronic/recurrent. Non-acute, new onset headaches do not require imaging unless there is a red flag as delineated above. Incidental findings lead to additional medical procedures and expense that do not improve individual well-being. Primary headache syndromes, such as migraine and tension headaches, are often episodic with persistent or progressive headache not responding to treatment, requiring further investigation (e.g., new daily persistent headache). Imaging is indicated in chronic headaches if there is a change in the headache frequency (number of headaches episodes/month), duration of each episode, severity of the headaches or new characteristics, such as changing aura or associated symptoms.^{1, 6, 104-106}

Migraine with Aura^{6, 7, 107} – The headache phase of a migraine is preceded and/or accompanied by transient neurological symptoms, referred to as aura, in at least a third of migraine attacks. The most common aura consists of positive and/or negative visual phenomena, present in up to 99% of the individuals. Somatosensory is the secondary most common type of aura (mostly paresthesia in an upper limb and/or hemiface). Language/speech (mainly paraphasia and anomic aphasia) can also be affected. These neurological symptoms typically evolve over a period of minutes and may last up to 20 minutes or more. The gradual evolution of symptoms is thought to reflect spreading of a neurological event across the visual and somatosensory cortices. Characteristically, the aura usually precedes and terminates prior to headache, usually within 60 minutes. In others, it may persist or begin during the headache phase. ICHD-3 definition of the aura of migraine with typical aura consists of visual and/or sensory and/or speech/language symptoms, but no motor, brainstem, or retinal symptoms and is characterized by gradual development, duration of each symptom no longer than one hour, a mix of positive and negative features and complete reversibility. Atypical or complex aura includes motor,

Page **10** of **27** Brain (Head) CT



brainstem, monocular visual disturbances, or ocular cranial nerve involvement (hemiplegic migraine, basilar migraine/brainstem aura, retinal migraine, ophthalmoplegic migraine) and secondary causes need to be excluded. Additional features of an aura that raise concern for an underlying vascular etiology include late age of onset, short duration, evolution of the focal symptoms, negative rather than positive visual phenomenon, and history of vascular risk factors.

Neurological Deficits – Examples of abnormal reflexes related to upper motor neuron lesion/central pathology include hyperreflexia, clonus, Hoffman sign and Babinski, snout, palmar grasp, and rooting reflexes.

Visual loss has many possible etiologies, and MRI or CT is only indicated in suspected neurological causes of visual loss based on history and exam. Visual field defects, such as bitemporal hemianopsia, homonymous hemianopsia, or quadranopsia, require imaging as well as does suspected optic nerve pathology. Subjective symptoms such as blurred vision or double vision with no clear correlate on neurological examination requires a comprehensive eye evaluation to exclude more common causes, such as cataracts, refractive errors, retinopathy, glaucoma, or macular degeneration. Transient visual loss with history consistent with TIA but normal exam at time of examination also should be imaged. Positive visual phenomena, such as photopsias or scintillations that march across the visual field, suggest migraine whereas negative phenomenon, such as shaded or blurred, is more characteristic of ischemia.

Imaging for Stroke – Individuals presenting with symptoms of acute stroke should receive prompt imaging to determine whether they are candidates for treatment with tissue plasminogen activator. Non-contrast CT can evaluate for hemorrhage that would exclude the individual from reperfusion therapy. Functional imaging can be used to select individuals for thrombolytic therapy by measuring the mismatch between "infarct core" and "ischemic penumbra" and may define ischemic areas of the brain with the potential to respond positively to reperfusion therapy. Contrast-enhanced CT angiography (CTA) may follow the non-contrast CT imaging to identify areas of large vessel stenosis or occlusion which may be a target for therapy.

Recent stroke or transient ischemic attack – A stroke or central nervous system infarction is defined as "brain, spinal cord, or retinal cell death attributable to ischemia, based on neuropathological, neuroimaging, and/or clinical evidence of permanent injury. ... Ischemic stroke specifically refers to central nervous system infarction accompanied by overt symptoms, whereas silent infarction causes no known symptoms."¹⁰⁸ If imaging or pathology is not available, a clinical stroke is diagnosed by symptoms persisting for more than 24 hours. Ischemic stroke can be further classified by the type and location of ischemia and the presumed etiology of the brain injury. These include large-artery atherosclerotic occlusion (extracranial or intracranial), cardiac embolism, small-vessel disease and less commonly dissection, hypercoagulable states, sickle cell disease and undetermined causes.¹⁰⁹ TIAs in contrast, "are a brief episode of neurological dysfunction caused by focal brain or retinal ischemia, with clinical symptoms typically lasting less than one hour, and without evidence of acute infarction on imaging."¹¹⁰ On average, the annual risk of future ischemic stroke after a TIA or initial ischemic stroke is 3–4%, with an incidence as high as 11% over the next 7 days and 24–29% over the following 5 years. This has significantly decreased in the last half century due to advances in secondary prevention.¹¹¹



Therefore, when revascularization therapy is not indicated or available in individuals with an ischemic stroke or TIA, the focus of the work-up is on secondary prevention. This includes noninvasive vascular imaging to identify the underlying etiology and to assess immediate complications and risk of future stroke. The majority of stoke evaluations take place in the inpatient setting. Admitting TIA individuals is reasonable if they present within 72 hours and have an ABCD (2) score \geq 3, indicating high risk of early recurrence, or the evaluation cannot be rapidly completed on an outpatient basis.¹¹⁰ Minimally, both stroke and TIA should have an evaluation for high-risk modifiable factors, such as carotid stenosis atrial fibrillation, as the cause of ischemic symptoms.¹⁰⁹ Diagnostic recommendations include neuroimaging evaluation as soon as possible, preferably with MRI, including DWI; noninvasive imaging of the extracranial vessels should be performed; and noninvasive imaging of intracranial vessels is reasonable.¹¹²

Individuals with a history of stroke and recent workup with new signs or symptoms indicating progression or complications of the initial CVA should have repeat brain imaging as an initial study. Individuals with remote or silent strokes discovered on imaging should be evaluated for high-risk modifiable risk factors based on the location and type of the presumed etiology of the brain injury.

CT and Central Venous Thrombosis – A CTV or MRV is indicated for the definite evaluation of a central venous thrombosis/dural sinus thrombosis. The most frequent presentations are isolated headache, intracranial hypertension syndrome (headache, nausea/vomiting, transient visual obscurations, pulsatile tinnitus, CN VI palsy, papilledema),¹¹³ seizures, focal neurological deficits, and encephalopathy. Risk factors are hypercoagulable states inducing genetic prothrombotic conditions, antiphospholipid syndrome and other acquired prothrombotic diseases (such as cancer), oral contraceptives, pregnancy, puerperium (6 weeks postpartum), infections, and trauma. Since venous thrombosis can cause SAH, infarctions, and hemorrhage, parenchymal imaging with MRI/CT is also appropriate.^{16, 114, 115}

CT scan for Head Trauma – Most types of head injury are minor injuries; clinical signs and symptoms help predict the need for brain CT following injury. CT has advantages in evaluating head injury due to its sensitivity for demonstrating mass effect, ventricular size and configuration, bone injuries, and acute hemorrhage. An individual who presents with certain clinical risk factors may be more likely to benefit from CT imaging. Some of the clinical risk factors that may be used as a guide to predict the probability of abnormal CT following minor head injury are vomiting, skull fracture, and age greater than 60 years. Individuals with a Glasgow Coma Scale of 15 or less who also have been vomiting or have a suspected skull fracture are likely to show abnormal results on CT scan. CT is also useful in detecting delayed hematoma, hypoxic-ischemic lesions, or cerebral edema in the first 72 hours after head injury.

CT and tumors – MRI is the ideal modality to follow-up meningioma, pituitary tumors, low grade tumors, neurocutaneous syndromes, and staging/surveillance for non-CNS cancers. CT should only be used when MRI is contraindicated or is unable to be obtained. Surveillance timelines should follow NCCN guidelines. Imaging is also warranted if the individual is symptomatic or there are new/changing signs or symptoms or complicating factors.

Page **12** of **27** Brain (Head) CT **MMSE** – The Mini Mental State Examination (MMSE) is a tool that can systematically and thoroughly assess mental status. It is an 11-question measure that tests five areas of cognitive function: orientation, registration, attention and calculation, recall, and language. The MMSE has been the most commonly used measure of cognitive function in dementia research, but researchers have recognized that it is relatively insensitive and variable in mildly impaired individuals. The maximum score is 30. A score of 23 or lower is indicative of cognitive impairment. The MMSE takes only 5-10 minutes to administer and is, therefore, practical to use repeatedly and routinely.

MoCA – The Montreal Cognitive Assessment (MoCA) was designed as a rapid screening instrument for mild cognitive dysfunction. It assesses different cognitive domains: attention and concentration, executive functions, memory, language, visuoconstructional skills, conceptual thinking, calculations, and orientation. MoCA differs from the MMSE mainly by including tests of executive function and abstraction, and by putting less weight on orientation to time and place. Ten of the MMSE's 30 points are scored solely on the time-place orientation test, whereas the MoCA assigns it a maximum of six points. The MoCA also puts more weight on recall and attention-calculation performance, while deemphasizing language skill. Time to administer the MoCA is approximately 10 minutes. The total possible score is 30 points; a score of 26 or above is considered normal.

CT for evaluation of the cranial nerves – Magnetic resonance imaging (MRI) is considered the gold standard in the study and evaluation of the cranial nerves. Computed tomography (CT) allows, usually, an indirect view of the nerve and is useful to demonstrate the intraosseous segments of cranial nerves, the foramina through which they exit skull base, and their pathologic changes. In optic neuritis, CT has limited utility. Contrast-enhanced CT scanning of the orbits may help exclude other orbital pathology. CT scanning of the brain, regardless of whether intravenous contrast material is administered or not, does not yield prognostic and treatment-altering information. In Bell's Palsy temporal bone CT is useful in the evaluation of the caliber and the course of the IAC and bony facial nerve canal in the temporal bone. When using CT to evaluate the facial nerve, pathology often can only be inferred by visualization of erosion or destruction of the adjacent bony facial nerve canal. In contrast, MRI visualizes soft tissues well and so is better suited for evaluating soft tissue facial nerve abnormalities.

Anosmia – There is no relevant literature to support the use of CT head in the evaluation of the olfactory nerve.

CT scan for congenital abnormalities – While MRI is preferred to CT for evaluation of most congenital CNS abnormalities, in some clinical situations CT is preferred (craniosynostosis) or equivalent to MRI. CT is appropriate in the follow-up of hydrocephalus or VP shunt function where the etiology of hydrocephalus has been previously determined or in individuals for which MRI evaluation would require general anesthesia.

CT for Macrocephaly – Consider ultrasound in infants with macrocephaly and a normal neurological examination, no evidence of increased ICP, and an open anterior fontanelle. If head US is normal, the infant should be monitored closely.¹¹⁶ The anterior fontanelle generally closes between 10 and 24 months of age, with 3% closing between 5-9 months and 11% after 24 months.¹¹⁷

Page **13** of **27** Brain (Head) CT **CT and Normal Pressure Hydrocephalus (NPH)** – Although diagnosis can be made based on CT findings alone, MRI is more accurate for disclosing associated pathologies (such as cerebrovascular disease), excluding other potential etiologies, and for detecting NPH typical signs of prognostic value. A CT scan can exclude NPH and is appropriate for screening purposes and in individuals who cannot undergo MRI.

CT and Vertigo – The most common causes of vertigo seen are benign paroxysmal positional vertigo (BPPV), vestibular neuronitis (VN) and Ménière's disease. These peripheral causes of vertigo are benign, and treatment involves reassurance and management of symptoms. Central causes of vertigo, such as cerebrovascular accidents (CVAs), tumors and multiple sclerosis (MS), need to be considered if the individual presents with associated neurological symptoms, such as weakness, diplopia, sensory changes, ataxia or confusion. Magnetic resonance imaging is appropriate in the evaluation of individuals with vertigo who have neurologic signs and symptoms, progressive unilateral hearing loss or risk factors for cerebrovascular disease. MRI is more appropriate than CT for diagnosing vertigo due to its superiority in visualizing the posterior portion of the brain, where most central nervous system disease that causes vertigo is found. A full neurologic and otologic evaluation including provocative maneuvers, vestibular function testing and audiogram can help evaluate vertigo of unclear etiology and differentiate between central and peripheral vertigo.

CT and developmental delay – Significant developmental delay is defined as significant delay (more than two standard deviations below the mean) in one or more developmental domains: gross/fine motor, speech/language, cognition, social/personal, and activities of daily living. Isolated delay in social/language development is characteristic of autism spectrum disorders or hearing loss. Isolated delay in motor development is characteristic of cerebral palsy (a static encephalopathy) or myopathy. Global developmental delay (GDD) is a subset of developmental delay defined as significant delay (by at least 2 SD's) in two or more developmental categories. Note that the term "GDD" is usually reserved for children < 5 years old, whereas in older children > 5 years, disability is quantifiable with IQ testing.

CT scan and Meningitis – In suspected bacterial meningitis, CT with contrast may be performed before lumbar puncture (LP) to show preliminary meningeal enhancement. It is important to evaluate for a mass lesion or cause of elevated ICP that would contraindicate an LP. CT may be used to define the pathology of the base of the skull and that may require therapeutic intervention and surgical consultation. Some causes of an intracranial infection include fractures of the paranasal sinus and inner ear infection.

Leptomeningeal Carcinomatosis¹¹⁸⁻¹²¹ – Leptomeningeal metastasis is an uncommon and typically late complication of cancer with poor prognosis and limited treatment options. Diagnosis is often challenging with nonspecific presenting symptoms ranging from headache and confusion to focal neurologic deficits such as cranial nerve palsies. Standard diagnostic evaluation involves a neurologic examination, MRI of the brain and spine with gadolinium, and cytologic evaluation of the cerebral spinal fluid (CSF). Hematologic malignancies (leukemia and lymphoma), primary brain tumors as well as solid malignancies can spread to the leptomeninges. The most common solid tumors giving rise to LM are breast cancer (12 - 35 %), small and non-small cell lung cancer (10-26 %), melanoma (5 -25 %), gastrointestinal malignancies (4-14 %), and cancers of unknown primary (1-7 %).

Page **14** of **27** Brain (Head) CT



Drop Metastases – Drop metastases are intradural extramedullary spinal metastases that arise from intracranial lesions. Common examples of intracranial neoplasms that result in drop metastases include pineal tumors, ependymomas, medulloblastomas, germinomas, primitive neuroectodermal tumors (PNET), glioblastomas multiform, anaplastic astrocytomas, oligodendrogliomas and less commonly choroid plexus neoplasms and teratomas.¹²²

Page **15** of **27** Brain (Head) CT



REFERENCES

 American College of Radiology. ACR Appropriateness Criteria[®] Headache. American College of Radiology. Updated 2022. Accessed January 23, 2023. https://acsearch.acr.org/docs/69482/Narrative/
 Holle D, Obermann M. The role of neuroimaging in the diagnosis of headache disorders. *Ther Adv Neurol Disord*. Nov 2013;6(6):369-74. doi:10.1177/1756285613489765

3. Quinones-Hinojosa A, Gulati M, Singh V, Lawton MT. Spontaneous intracerebral hemorrhage due to coagulation disorders. *Neurosurg Focus*. Oct 15 2003;15(4):E3. doi:10.3171/foc.2003.15.4.3

4. Schaefer PW, Miller JC, Singhal AB, Thrall JH, Lee SI. Headache: when is neurologic imaging indicated? *J Am Coll Radiol*. Aug 2007;4(8):566-9. doi:10.1016/j.jacr.2006.10.001

5. Wilbrink LA, Ferrari MD, Kruit MC, Haan J. Neuroimaging in trigeminal autonomic cephalgias: when, how, and of what? *Curr Opin Neurol*. Jun 2009;22(3):247-53. doi:10.1097/wco.0b013e32832b4bb3

6. Headache Classification Committee of the International Headache Society (IHS) The International Classification of Headache Disorders, 3rd edition. *Cephalalgia*. Jan 2018;38(1):1-211.

doi:10.1177/0333102417738202

7. Micieli A, Kingston W. An Approach to Identifying Headache Patients That Require Neuroimaging. *Front Public Health*. 2019;7:52. doi:10.3389/fpubh.2019.00052

8. Mitsikostas DD, Ashina M, Craven A, et al. European Headache Federation consensus on technical investigation for primary headache disorders. *J Headache Pain*. 2015;17:5. doi:10.1186/s10194-016-0596-y

9. Kuruvilla DE, Lipton RB. Appropriate use of neuroimaging in headache. *Curr Pain Headache Rep*. Jun 2015;19(6):17. doi:10.1007/s11916-015-0490-3

10. Martin VT. The diagnostic evaluation of secondary headache disorders. *Headache*. Feb 2011;51(2):346-52. doi:10.1111/j.1526-4610.2010.01841.x

11. Trofimova A, Vey BL, Mullins ME, Wolf DS, Kadom N. Imaging of Children With Nontraumatic Headaches. *AJR Am J Roentgenol*. Jan 2018;210(1):8-17. doi:10.2214/ajr.17.18561

12. Wippold FJ, 2nd. Focal neurologic deficit. AJNR Am J Neuroradiol. Nov 2008;29(10):1998-2000.

13. American College of Radiology. ACR Appropriateness Criteria®Cerebrovascular Disease-Child.

American College of Radiology (ACR). Updated 2019. Accessed January 23, 2023.

https://acsearch.acr.org/docs/3102253/Narrative/

14. American College of Radiology. ACR Appropriateness Criteria[®]Cerebrovascular Disease. American College of Radiology (ACR). Updated 2016. Accessed January 22, 2023.

https://acsearch.acr.org/docs/69478/Narrative/

15. Jauch EC, Saver JL, Adams HP, Jr., et al. Guidelines for the early management of patients with acute ischemic stroke: a guideline for healthcare professionals from the American Heart

Association/American Stroke Association. *Stroke*. Mar 2013;44(3):870-947.

doi:10.1161/STR.0b013e318284056a

16. Bushnell C, Saposnik G. Evaluation and management of cerebral venous thrombosis. *Continuum (Minneap Minn)*. Apr 2014;20(2 Cerebrovascular Disease):335-51.

doi:10.1212/01.CON.0000446105.67173.a8

17. Arkuszewski M, Melhem ER, Krejza J. Neuroimaging in assessment of risk of stroke in children with sickle cell disease. *Adv Med Sci*. 2010;55(2):115-29. doi:10.2478/v10039-010-0045-0



18. Mackin RS, Insel P, Truran D, et al. Neuroimaging abnormalities in adults with sickle cell anemia: associations with cognition. *Neurology*. Mar 11 2014;82(10):835-41.

doi:10.1212/wnl.000000000000188

19. Thust SC, Burke C, Siddiqui A. Neuroimaging findings in sickle cell disease. *Br J Radiol*. Aug 2014;87(1040):20130699. doi:10.1259/bjr.20130699

20. American College of Radiology. ACR Appropriateness Criteria[®] Head Trauma. American College of Radiology (ACR). Updated 2020. Accessed January 23, 2023.

https://acsearch.acr.org/docs/69481/Narrative/

21. Alrajhi KN, Perry JJ, Forster AJ. Intracranial bleeds after minor and minimal head injury in patients on warfarin. *J Emerg Med*. Feb 2015;48(2):137-42. doi:10.1016/j.jemermed.2014.08.016

22. Jagoda AS, Bazarian JJ, Bruns JJ, Jr., et al. Clinical policy: neuroimaging and decisionmaking in adult mild traumatic brain injury in the acute setting. *Ann Emerg Med*. Dec 2008;52(6):714-48. doi:10.1016/j.annemergmed.2008.08.021

23. Menditto VG, Lucci M, Polonara S, Pomponio G, Gabrielli A. Management of minor head injury in patients receiving oral anticoagulant therapy: a prospective study of a 24-hour observation protocol. *Ann Emerg Med*. Jun 2012;59(6):451-5. doi:10.1016/j.annemergmed.2011.12.003

 Polinder S, Cnossen MC, Real RGL, et al. A Multidimensional Approach to Post-concussion Symptoms in Mild Traumatic Brain Injury. *Front Neurol*. 2018;9:1113. doi:10.3389/fneur.2018.01113
 American College of Radiology. ACR Appropriateness Criteria[®] Neuroendocrine Imaging. American College of Radiology. Updated 2018. Accessed January 23, 2023.

https://acsearch.acr.org/docs/69485/Narrative/

26. Kernick DP, Ahmed F, Bahra A, et al. Imaging patients with suspected brain tumour: guidance for primary care. *Br J Gen Pract*. Dec 2008;58(557):880-5. doi:10.3399/bjgp08X376203

 NCCN Clinical Practice Guidelines in Oncology (NCCN Guidelines): Central Nervous System Cancers Version 2.2022. National Comprehensive Cancer Network (NCCN). Updated September 29, 2022. Accessed January 23, 2023. https://www.nccn.org/professionals/physician_gls/pdf/cns.pdf
 Gomez CK, Schiffman SR, Bhatt AA. Radiological review of skull lesions. *Insights Imaging*. Oct 2018;9(5):857-882. doi:10.1007/s13244-018-0643-0

29. Go RS, Jacobsen E, Baiocchi R, et al. Histiocytic Neoplasms, Version 2.2021, NCCN Clinical Practice Guidelines in Oncology. *J Natl Compr Canc Netw*. Nov 2021;19(11):1277-1303. doi:10.6004/jnccn.2021.0053

30. Goyal G, Young JR, Koster MJ, et al. The Mayo Clinic Histiocytosis Working Group Consensus Statement for the Diagnosis and Evaluation of Adult Patients With Histiocytic Neoplasms: Erdheim-Chester Disease, Langerhans Cell Histiocytosis, and Rosai-Dorfman Disease. *Mayo Clin Proc*. Oct 2019;94(10):2054-2071. doi:10.1016/j.mayocp.2019.02.023

31. Haupt R, Minkov M, Astigarraga I, et al. Langerhans cell histiocytosis (LCH): guidelines for diagnosis, clinical work-up, and treatment for patients till the age of 18 years. *Pediatr Blood Cancer*. Feb 2013;60(2):175-84. doi:10.1002/pbc.24367

32. Cendes F, Theodore WH, Brinkmann BH, Sulc V, Cascino GD. Neuroimaging of epilepsy. *Handb Clin Neurol*. 2016;136:985-1014. doi:10.1016/b978-0-444-53486-6.00051-x

33. Gaillard WD, Chiron C, Cross JH, et al. Guidelines for imaging infants and children with recent-onset epilepsy. *Epilepsia*. Sep 2009;50(9):2147-53. doi:10.1111/j.1528-1167.2009.02075.x



34. Krumholz A, Wiebe S, Gronseth G, et al. Practice Parameter: evaluating an apparent unprovoked first seizure in adults (an evidence-based review): report of the Quality Standards Subcommittee of the American Academy of Neurology and the American Epilepsy Society. *Neurology*. Nov 20 2007;69(21):1996-2007. doi:10.1212/01.wnl.0000285084.93652.43

35. Ramli N, Rahmat K, Lim KS, Tan CT. Neuroimaging in refractory epilepsy. Current practice and evolving trends. *Eur J Radiol*. Sep 2015;84(9):1791-800. doi:10.1016/j.ejrad.2015.03.024

36. American College of Radiology. ACR Appropriateness Criteria®Seizures and Epilepsy. American College of Radiology. May 12, 2023. Updated 2019. Accessed April 27, 2023.

https://acsearch.acr.org/docs/69479/Narrative/

37. Lummel N, Koch M, Klein M, Pfister HW, Brückmann H, Linn J. Spectrum and Prevalence of Pathological Intracranial Magnetic Resonance Imaging Findings in Acute Bacterial Meningitis. *Clin Neuroradiol*. Jun 2016;26(2):159-67. doi:10.1007/s00062-014-0339-x

38. Tunkel AR, Glaser CA, Bloch KC, et al. The management of encephalitis: clinical practice guidelines by the Infectious Diseases Society of America. *Clin Infect Dis*. Aug 1 2008;47(3):303-27. doi:10.1086/589747

39. Godasi R, Pang G, Chauhan S, Bollu PC. Primary Central Nervous System Vasculitis. StatPearls Publishing. Updated October 12, 2022. Accessed January 23, 2023.

https://www.ncbi.nlm.nih.gov/books/NBK482476/

40. Zuccoli G, Pipitone N, Haldipur A, Brown RD, Jr., Hunder G, Salvarani C. Imaging findings in primary central nervous system vasculitis. *Clin Exp Rheumatol*. Jan-Feb 2011;29(1 Suppl 64):S104-9.

41. Graham CB, 3rd, Wippold FJ, 2nd, Pilgram TK, Fisher EJ, Smoker WR. Screening CT of the brain determined by CD4 count in HIV-positive patients presenting with headache. *AJNR Am J Neuroradiol*. Mar 2000;21(3):451-4.

42. Harvey PD. Clinical applications of neuropsychological assessment. *Dialogues Clin Neurosci*. Mar 2012;14(1):91-9. doi:10.31887/DCNS.2012.14.1/pharvey

43. Health Quality Ontario. The appropriate use of neuroimaging in the diagnostic work-up of dementia: an evidence-based analysis. *Ont Health Technol Assess Ser*. 2014;14(1):1-64.

44. Narayanan L, Murray AD. What can imaging tell us about cognitive impairment and dementia? *World J Radiol*. Mar 28 2016;8(3):240-54. doi:10.4329/wjr.v8.i3.240

45. Carpenter CR, Bassett ER, Fischer GM, Shirshekan J, Galvin JE, Morris JC. Four sensitive screening tools to detect cognitive dysfunction in geriatric emergency department patients: brief Alzheimer's Screen, Short Blessed Test, Ottawa 3DY, and the caregiver-completed AD8. *Acad Emerg Med*. Apr 2011;18(4):374-84. doi:10.1111/j.1553-2712.2011.01040.x

46. McDougall GJ. A review of screening instruments for assessing cognition and mental status in older adults. *Nurse Pract*. Nov 1990;15(11):18-28.

47. Mascalchi M, Vella A, Ceravolo R. Movement disorders: role of imaging in diagnosis. *J Magn Reson Imaging*. Feb 2012;35(2):239-56. doi:10.1002/jmri.22825

48. American College of Radiology. ACR Appropriateness Criteria[®] Movement Disorders and Neurodegenerative Diseases. American College of Radiology. May 12, 2023. Updated 2019. Accessed April 27, 2023. https://acsearch.acr.org/docs/3111293/Narrative/

49. Albanese A, Asmus F, Bhatia KP, et al. EFNS guidelines on diagnosis and treatment of primary dystonias. *Eur J Neurol*. Jan 2011;18(1):5-18. doi:10.1111/j.1468-1331.2010.03042.x



50. Comella CL, National Organization for Rare Disorders. Cervical Dystonia. National Organization for Rare Disorders (NORD). Updated 2019. Accessed January 23, 2023. https://rarediseases.org/rare-diseases/cervical-dystonia/

51. Sharifi S, Nederveen AJ, Booij J, van Rootselaar AF. Neuroimaging essentials in essential tremor: a systematic review. *Neuroimage Clin*. 2014;5:217-31. doi:10.1016/j.nicl.2014.05.003

52. Chang VA, Meyer DM, Meyer BC. Isolated Anisocoria as a Presenting Stroke Code Symptom is Unlikely to Result in Alteplase Administration. *J Stroke Cerebrovasc Dis*. Jan 2019;28(1):163-166. doi:10.1016/j.jstrokecerebrovasdis.2018.09.029

53. Iliescu DA, Timaru CM, Alexe N, et al. Management of diplopia. *Rom J Ophthalmol*. Jul-Sep 2017;61(3):166-170. doi:10.22336/rjo.2017.31

54. Kadom N. Pediatric strabismus imaging. *Curr Opin Ophthalmol*. Sep 2008;19(5):371-8. doi:10.1097/ICU.0b013e328309f165

55. Yoon L, Kim HY, Kwak MJ, et al. Utility of Magnetic Resonance Imaging (MRI) in Children With Strabismus. *J Child Neurol*. Sep 2019;34(10):574-581. doi:10.1177/0883073819846807

56. Lee JH, Lee HK, Lee DH, Choi CG, Kim SJ, Suh DC. Neuroimaging strategies for three types of Horner syndrome with emphasis on anatomic location. *AJR Am J Roentgenol*. Jan 2007;188(1):W74-81. doi:10.2214/ajr.05.1588

57. American College of Radiology. ACR Appropriateness Criteria[®] Cranial Neuropathy. American College of Radiology (ACR). Updated 2022. Accessed January 22, 2023.

https://acsearch.acr.org/docs/69509/Narrative/

58. Yedavalli VS, Patil A, Shah P. Amyotrophic Lateral Sclerosis and its Mimics/Variants: A Comprehensive Review. *J Clin Imaging Sci*. 2018;8:53. doi:10.4103/jcis.JCIS_40_18

59. King RR, Reiss JP. The epidemiology and pathophysiology of pseudobulbar affect and its association with neurodegeneration. *Degener Neurol Neuromuscul Dis*. 2013;3:23-31. doi:10.2147/dnnd.S34160 60. Ashwal S, Michelson D, Plawner L, Dobyns WB. Practice parameter: Evaluation of the child with microcephaly (an evidence-based review): report of the Quality Standards Subcommittee of the American Academy of Neurology and the Practice Committee of the Child Neurology Society. *Neurology*. Sep 15 2009;73(11):887-97. doi:10.1212/WNL.0b013e3181b783f7

61. Marchese RF, Schwartz ES, Heuer GG, et al. Reduced Radiation in Children Presenting to the ED With Suspected Ventricular Shunt Complication. *Pediatrics*. May 2017;139(5)doi:10.1542/peds.2016-2431

62. Vinocur DN, Medina LS. Imaging in the evaluation of children with suspected craniosynostosis. *Evidence-based imaging in pediatrics*. Springer; 2010:43-52.

63. Tan AP, Mankad K, Gonçalves FG, Talenti G, Alexia E. Macrocephaly: Solving the Diagnostic Dilemma. *Top Magn Reson Imaging*. Aug 2018;27(4):197-217. doi:10.1097/rmr.0000000000000170
64. Dougherty H, Shaunak M, Irving M, Thompson D, Cheung MS. Identification of Characteristic Neurological Complications in Infants with Achondroplasia by Routine MRI Screening. *ESPE Abstracts*. 2018;89

65. Kubota T, Adachi M, Kitaoka T, et al. Clinical Practice Guidelines for Achondroplasia. *Clin Pediatr Endocrinol*. 2020;29(1):25-42. doi:10.1297/cpe.29.25

66. Ashwal S, Russman BS, Blasco PA, et al. Practice parameter: diagnostic assessment of the child with cerebral palsy: report of the Quality Standards Subcommittee of the American Academy of Neurology



and the Practice Committee of the Child Neurology Society. *Neurology*. Mar 23 2004;62(6):851-63. doi:10.1212/01.wnl.0000117981.35364.1b

67. Cerebral palsy in under 25s: assessment and management National Institute for Health and Care Excellence (NICE). Updated January 25, 2017. Accessed January 23, 2023.

https://www.nice.org.uk/guidance/ng62/resources/cerebral-palsy-in-under-25s-assessment-and-management-1837570402501

68. Radic JAE, Cochrane DD. Choosing Wisely Canada: Pediatric Neurosurgery Recommendations. *Paediatr Child Health*. Sep 2018;23(6):383-387. doi:10.1093/pch/pxy012

69. Whitson WJ, Lane JR, Bauer DF, Durham SR. A prospective natural history study of nonoperatively managed Chiari I malformation: does follow-up MRI surveillance alter surgical decision making? *J Neurosurg Pediatr*. Aug 2015;16(2):159-66. doi:10.3171/2014.12.Peds14301

70. Damasceno BP. Neuroimaging in normal pressure hydrocephalus. *Dement Neuropsychol*. Oct-Dec 2015;9(4):350-355. doi:10.1590/1980-57642015dn94000350

71. Kamenova M, Rychen J, Guzman R, Mariani L, Soleman J. Yield of early postoperative computed tomography after frontal ventriculoperitoneal shunt placement. *PLoS One*. 2018;13(6):e0198752. doi:10.1371/journal.pone.0198752

72. Pople IK. Hydrocephalus and shunts: what the neurologist should know. *J Neurol Neurosurg Psychiatry*. Sep 2002;73 Suppl 1(Suppl 1):i17-22. doi:10.1136/jnnp.73.suppl_1.i17

73. Reddy GK, Bollam P, Caldito G. Long-term outcomes of ventriculoperitoneal shunt surgery in patients with hydrocephalus. *World Neurosurg*. Feb 2014;81(2):404-10.

doi:10.1016/j.wneu.2013.01.096

 Severson M, Strecker-McGraw MK. Cerebrospinal Fluid Leak. StatPearls Publishing. Updated August 8, 2022. Accessed January 23, 2023. https://www.ncbi.nlm.nih.gov/books/NBK538157/
 Mantur M, Łukaszewicz-Zając M, Mroczko B, et al. Cerebrospinal fluid leakage--reliable diagnostic methods. *Clin Chim Acta*. May 12 2011;412(11-12):837-40. doi:10.1016/j.cca.2011.02.017
 Selcuk H, Albayram S, Ozer H, et al. Intrathecal gadolinium-enhanced MR cisternography in the evaluation of CSF leakage. *AJNR Am J Neuroradiol*. Jan 2010;31(1):71-5. doi:10.3174/ajnr.A1788
 Gordon N. Spontaneous intracranial hypotension. *Dev Med Child Neurol*. Dec 2009;51(12):932-5. doi:10.1111/j.1469-8749.2009.03514.x

78. National Organization for Rare Disorders. Chiari Malformations. National Organization for Rare Disorders (NORD). Updated 2014. Accessed January 23, 2023. https://rarediseases.org/rare-diseases/chiari-malformations/

79. De Foer B, Vercruysse JP, Pilet B, et al. Single-shot, turbo spin-echo, diffusion-weighted imaging versus spin-echo-planar, diffusion-weighted imaging in the detection of acquired middle ear cholesteatoma. *AJNR Am J Neuroradiol*. Aug 2006;27(7):1480-2.

80. Kattah JC, Talkad AV, Wang DZ, Hsieh YH, Newman-Toker DE. HINTS to diagnose stroke in the acute vestibular syndrome: three-step bedside oculomotor examination more sensitive than early MRI diffusion-weighted imaging. *Stroke*. Nov 2009;40(11):3504-10. doi:10.1161/strokeaha.109.551234 81. Tarrant A, Garel C, Germanaud D, et al. Microcephaly: a radiological review. *Pediatr Radiol*. Aug 2009;39(8):772-80; quiz 888-9. doi:10.1007/s00247-009-1266-x

82. Welgampola MS, Young AS, Pogson JM, Bradshaw AP, Halmagyi GM. Dizziness demystified. *Pract Neurol*. Dec 2019;19(6):492-501. doi:10.1136/practneurol-2019-002199



83. Yamada S, Yasui K, Kawakami Y, Hasegawa Y, Katsuno M. DEFENSIVE Stroke Scale: Novel Diagnostic Tool for Predicting Posterior Circulation Infarction in the Emergency Department. *J Stroke Cerebrovasc Dis*. Jun 2019;28(6):1561-1570. doi:10.1016/j.jstrokecerebrovasdis.2019.03.005

84. Felix O, Amaddeo A, Olmo Arroyo J, et al. Central sleep apnea in children: experience at a single center. *Sleep Med*. Sep 2016;25:24-28. doi:10.1016/j.sleep.2016.07.016

85. Malhotra A, Owens RL. What is central sleep apnea? *Respir Care*. Sep 2010;55(9):1168-78.
86. Al-Nsoor NM, Mhearat AS. Brain computed tomography in patients with syncope. *Neurosciences (Riyadh)*. Apr 2010;15(2):105-9.

87. Strickberger SA, Benson DW, Biaggioni I, et al. AHA/ACCF Scientific Statement on the evaluation of syncope: from the American Heart Association Councils on Clinical Cardiology, Cardiovascular Nursing, Cardiovascular Disease in the Young, and Stroke, and the Quality of Care and Outcomes Research Interdisciplinary Working Group; and the American College of Cardiology Foundation: in collaboration with the Heart Rhythm Society: endorsed by the American Autonomic Society. *Circulation*. Jan 17 2006;113(2):316-27. doi:10.1161/circulationaha.105.170274

88. American College of Physicians. Five things physicians and patients should question: In the evaluation of simple syncope and a normal neurological examination, don't obtain brain imaging studies (CT or MRI). Choosing Wisely Initiative ABIM Foundation. Updated 2019. Accessed January 23, 2023. https://www.choosingwisely.org/clinician-lists/american-college-physicians-brain-imaging-to-evaluate-simple-syncope/

89. Angus-Leppan H, Saatci D, Sutcliffe A, Guiloff RJ. Abdominal migraine. *Bmj*. Feb 19 2018;360:k179. doi:10.1136/bmj.k179

90. Venkatesan T, Levinthal DJ, Tarbell SE, et al. Guidelines on management of cyclic vomiting syndrome in adults by the American Neurogastroenterology and Motility Society and the Cyclic Vomiting Syndrome Association. *Neurogastroenterol Motil*. Jun 2019;31 Suppl 2(Suppl 2):e13604. doi:10.1111/nmo.13604

91. Li BUK. Managing cyclic vomiting syndrome in children: beyond the guidelines. *Eur J Pediatr*. Oct 2018;177(10):1435-1442. doi:10.1007/s00431-018-3218-7

92. American College of Radiology. ACR Appropriateness Criteria[®] Soft-Tissue Masses. American College of Radiology. Updated 2022. Accessed January 23, 2023.

https://acsearch.acr.org/docs/69434/Narrative/

93. Kim HS, An JK, Woo JJ, Yoon RG. Superficially Palpable Masses of the Scalp and Face: A Pictorial Essay. *Journal of the Korean Society of Radiology*. 2019;80(2):283-293.

94. Zhang J, Li Y, Zhao Y, Qiao J. CT and MRI of superficial solid tumors. *Quant Imaging Med Surg*. Mar 2018;8(2):232-251. doi:10.21037/qims.2018.03.03

95. American College of Radiology. ACR Appropriateness Criteria® Acute Mental Status Change, Delirium, and New Onset Psychosis American College of Radiology. Updated 2018. Accessed January 23, 2023. https://acsearch.acr.org/docs/3102409/Narrative/

96. Ali AS, Syed NP, Murthy GS, et al. Magnetic resonance imaging (MRI) evaluation of developmental delay in pediatric patients. *J Clin Diagn Res.* Jan 2015;9(1):Tc21-4. doi:10.7860/jcdr/2015/11921.5478

97. Momen AA, Jelodar G, Dehdashti H. Brain magnetic resonance imaging findings in developmentally delayed children. *Int J Pediatr*. 2011;2011:386984. doi:10.1155/2011/386984



98. Tieder JS, Bonkowsky JL, Etzel RA, et al. Brief Resolved Unexplained Events (Formerly Apparent Life-Threatening Events) and Evaluation of Lower-Risk Infants: Executive Summary. *Pediatrics*. May 2016;137(5)doi:10.1542/peds.2016-0591

99. Lawson GR. Controversy: Sedation of children for magnetic resonance imaging. *Arch Dis Child*. Feb 2000;82(2):150-3. doi:10.1136/adc.82.2.150

100. Behbehani R. Clinical approach to optic neuropathies. *Clin Ophthalmol*. Sep 2007;1(3):233-46.
101. Margolin E. The swollen optic nerve: an approach to diagnosis and management. *Pract Neurol*. Aug 2019;19(4):302-309. doi:10.1136/practneurol-2018-002057

102. Shah LM, Salzman KL. Imaging of spinal metastatic disease. *Int J Surg Oncol*. 2011;2011:769753. doi:10.1155/2011/769753

103. Starling A, Hernandez F, Hoxworth JM, et al. Sensitivity of MRI of the spine compared with CT myelography in orthostatic headache with CSF leak. *Neurology*. Nov 12 2013;81(20):1789-92. doi:10.1212/01.wnl.0000435555.13695.22

104. Jang YE, Cho EY, Choi HY, Kim SM, Park HY. Diagnostic Neuroimaging in Headache Patients: A Systematic Review and Meta-Analysis. *Psychiatry Investig*. Jun 2019;16(6):407-417. doi:10.30773/pi.2019.04.11

105. Spierings EL. Acute, subacute, and chronic headache. *Otolaryngol Clin North Am*. Dec 2003;36(6):1095-107, vi. doi:10.1016/s0030-6665(03)00128-2

106. Tyagi A. New daily persistent headache. *Ann Indian Acad Neurol*. Aug 2012;15(Suppl 1):S62-5. doi:10.4103/0972-2327.100011

107. Hadjikhani N, Vincent M. Neuroimaging clues of migraine aura. *J Headache Pain*. Apr 3 2019;20(1):32. doi:10.1186/s10194-019-0983-2

108. Sacco RL, Kasner SE, Broderick JP, et al. An updated definition of stroke for the 21st century: a statement for healthcare professionals from the American Heart Association/American Stroke Association. *Stroke*. Jul 2013;44(7):2064-89. doi:10.1161/STR.0b013e318296aeca

109. Kernan WN, Ovbiagele B, Black HR, et al. Guidelines for the prevention of stroke in patients with stroke and transient ischemic attack: a guideline for healthcare professionals from the American Heart Association/American Stroke Association. *Stroke*. Jul 2014;45(7):2160-236. doi:10.1161/str.000000000000024

110. Easton JD, Saver JL, Albers GW, et al. Definition and evaluation of transient ischemic attack: a scientific statement for healthcare professionals from the American Heart Association/American Stroke Association Stroke Council; Council on Cardiovascular Surgery and Anesthesia; Council on Cardiovascular Radiology and Intervention; Council on Cardiovascular Nursing; and the Interdisciplinary Council on Peripheral Vascular Disease. The American Academy of Neurology affirms the value of this statement as an educational tool for neurologists. *Stroke*. Jun 2009;40(6):2276-93.

doi:10.1161/strokeaha.108.192218

111. Hong KS, Yegiaian S, Lee M, Lee J, Saver JL. Declining stroke and vascular event recurrence rates in secondary prevention trials over the past 50 years and consequences for current trial design. *Circulation*. May 17 2011;123(19):2111-9. doi:10.1161/circulationaha.109.934786

112. Wintermark M, Sanelli PC, Albers GW, et al. Imaging recommendations for acute stroke and transient ischemic attack patients: A joint statement by the American Society of Neuroradiology, the



American College of Radiology, and the Society of NeuroInterventional Surgery. *AJNR Am J Neuroradiol*. Nov-Dec 2013;34(11):E117-27. doi:10.3174/ajnr.A3690

113. Jensen RH, Radojicic A, Yri H. The diagnosis and management of idiopathic intracranial hypertension and the associated headache. *Ther Adv Neurol Disord*. Jul 2016;9(4):317-26. doi:10.1177/1756285616635987

114. Coutinho JM. Cerebral venous thrombosis. *J Thromb Haemost*. Jun 2015;13 Suppl 1:S238-44. doi:10.1111/jth.12945

115. Ferro JM, Canhão P, Aguiar de Sousa D. Cerebral venous thrombosis. *Presse Med*. Dec 2016;45(12 Pt 2):e429-e450. doi:10.1016/j.lpm.2016.10.007

116. Smith R, Leonidas JC, Maytal J. The value of head ultrasound in infants with macrocephaly. *Pediatr Radiol*. Mar 1998;28(3):143-6. doi:10.1007/s002470050315

117. Pindrik J, Ye X, Ji BG, Pendleton C, Ahn ES. Anterior fontanelle closure and size in full-term children based on head computed tomography. *Clin Pediatr (Phila)*. Oct 2014;53(12):1149-57. doi:10.1177/0009922814538492

118. Andersen BM, Miranda C, Hatzoglou V, DeAngelis LM, Miller AM. Leptomeningeal metastases in glioma: The Memorial Sloan Kettering Cancer Center experience. *Neurology*. May 21 2019;92(21):e2483-e2491. doi:10.1212/wnl.000000000007529

119. Clarke JL, Perez HR, Jacks LM, Panageas KS, Deangelis LM. Leptomeningeal metastases in the MRI era. *Neurology*. May 4 2010;74(18):1449-54. doi:10.1212/WNL.0b013e3181dc1a69

120. Maillie L, Salgado LR, Lazarev S. A systematic review of craniospinal irradiation for leptomeningeal disease: past, present, and future. *Clin Transl Oncol*. Oct 2021;23(10):2109-2119. doi:10.1007/s12094-021-02615-8

121. Wang N, Bertalan MS, Brastianos PK. Leptomeningeal metastasis from systemic cancer: Review and update on management. *Cancer*. Jan 1 2018;124(1):21-35. doi:10.1002/cncr.30911

122. Ahmed A. MRI features of disseminated 'drop metastases'. S Afr Med J. Jul 2008;98(7):522-3.



POLICY HISTORY

Date	Summary
May 2023	Updated and reformatted references
	Updated background section
	Reorganized indications
	General Information moved to beginning of guideline with added statement
	on clinical indications not addressed in this guideline
	Added:
	 Indeterminate imaging section
	 Lesion with atypical features for further evaluation or follow up
	 Initial evaluation for a known syrinx or syringomyelia
	 Bulbar and Pseudobulbar symptoms to match Brain MRI
	Clarified:
	 Abnormal reflexes (pathological, asymmetric, hyperreflexia)
	 New onset headache - Related to activity or event (sexual activity,
	exertion, Valsalva, position), new or progressively worsening
	 Tumor surveillance as per professional society recommendations
	 Brain CT/Brain CTA - Headache associated with exercise, exertion,
	Valsalva or sexual activity
	Deleted:
	 Anosmia (loss of smell) or dysosmia documented by objective testing
	that is persistent and of unknown origin
May 2022	Updated and reformatted references
	Updated background section
	Combo statement added
	Reorganized indications
	Changed visual deficits section added to background
	Clarified:
	 Acute headache, sudden onset
	 New onset headache related to activity or event (sexual activity,
	exertion, position), new or progressively worsening
	 Visual loss in background/removed note
	 Histiocytic Neoplasms (Erdheim-Chester Disease, Langerhans Cell
	Histiocytosis, and Rosai-Dorfman Disease) for screening and/or with
	neurological signs or symptoms
	 Follow-up of known CNS cancer (either primary malignant brain
	tumor or secondary brain metastasis) as per NCCN
	• Tumor monitoring in neurocutaneous syndromes as per tumor type
	Histiocytic Neoplasms (Erdheim-Chester Disease, Langerhans Cell
	Histiocytosis, and Rosai-Dorfman Disease) To assess treatment
	response and surveillance of known brain/skull lesions



Г	
•	Examples of mental status instruments to screen for cognitive impairment
•	Binocular diplopia with concern for intracranial pathology after comprehensive eye evaluation
•	Evaluation of cranial nerve palsy/neuropathy/neuralgia. Brain MRI is the study of choice if indicated
Added	•
, added	•
•	Abnormal reflexes to neurologic deficit sections
•	High stroke risk in sickle cell patients (2 - 16 years of age) with a transcranial doppler velocity > 200 when MRI is contraindicated or cannot be performed (Also in Combo Brain CT/CTA)
•	Suspected Pituitary Tumors Brain MRI is the study of choice if
	indicated or Sella CT if MRI is contraindicated or cannot be performed
•	For screening for known non-CNS Cancer and for screening of
	hereditary cancers syndromes Brain MRI is the study of choice if indicated
•	Follow-up of known low grade tumor (WHO I-II) (i.e., meningioma,
	glioma, astrocytoma, oligodendroglioma)
	 For surveillance as per NCCN
	 If symptomatic, new/changing signs or symptoms or complicating factors
•	Known pituitary tumors Brain MRI is the study of choice if indicated or Sella CT if MRI is contraindicated or cannot be performed
•	Seizure disorder, Movement disorders: Brain MRI is the study of choice if indicated
•	Tourette syndrome to list of movement disorders in which MRI is not indicated
•	Bulbar or pseudobulbar symptoms when MRI is contraindicated or cannot be performed
•	For initial evaluation of a suspected Arnold Chiari malformation
•	Follow-up imaging of a known type II or type III Arnold Chiari
	malformation. For Arnold Chiari type I, follow-up imaging only if new
	or changing signs/symptoms
	General Combo statement
	Note: These body regions might be evaluated separately or in
	combination as documented in the clinical notes by physical
	examination findings (e.g., localization to a particular segment of the
	neuroaxis), patient history, and other available information, including
	prior imaging.

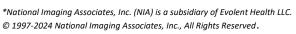



	Combo Brain CT/CTA: D Neurological signs or symptoms in sickle cell patients	
	 Note: MRA and CTA are generally comparable noninvasive imaging alternatives each with their own advantages and disadvantages. Brain MRI can alternatively be combined with Brain CTA/Neck CTA. 	
Combo Brain CT/ Cervical CT/Thoracic CT/Lumbar CT (mirrors MRI)		
	Arnold Chiari	
	Oncological Applications	
	o CSF leak	
Deleted	:	
• F	Patient with history of CNS cancer (either primary or secondary) and	
	a recent course of chemotherapy, radiation therapy (to the brain), or	
	surgical treatment within the last two (2) years	
• F	Follow-up of known meningioma section/background	



Reviewed / Approved by NIA Clinical Guideline Committee

Disclaimer: National Imaging Associates, Inc. (NIA) authorization policies do not constitute medical advice and are not intended to govern or otherwise influence the practice of medicine. These policies are not meant to supplant your normal procedures, evaluation, diagnosis, treatment and/or care plans for your patients. Your professional judgement must be exercised and followed in all respects with regard to the treatment and care of your patients. These policies apply to all Evolent Health LLC subsidiaries including, but not limited to, National Imaging Associates ("NIA"). The policies constitute only the reimbursement and coverage guidelines of NIA. Coverage for services varies for individual members in accordance with the terms and conditions of applicable Certificates of Coverage, Summary Plan Descriptions, or contracts with governing regulatory agencies. NIA reserves the right to review and update the guidelines at its sole discretion. Notice of such changes, if necessary, shall be provided in accordance with the terms and conditions of provider agreements and any applicable laws or regulations.





*National Imaging Associates, Inc.	
Clinical guidelines	Original Date: September 1997
TEMPORAL BONE, MASTOID, ORBITS, SELLA,	
INTERNAL AUDITORY CANAL CT	
CPT Codes: 70480, 70481, 70482	Last Revised Date: April 2023
Guideline Number: NIA_CG_006 - 1	Implementation Date: January 2024

GENERAL INFORMATION

- It is an expectation that all patients receive care/services from a licensed clinician. All appropriate supporting documentation, including recent pertinent office visit notes, laboratory data, and results of any special testing must be provided. If applicable: All prior relevant imaging results and the reason that alternative imaging cannot be performed must be included in the documentation submitted.
- Where a specific clinical indication is not directly addressed in this guideline, medical necessity determination will be made based on widely accepted standard of care criteria. These criteria are supported by evidence-based or peer-reviewed sources such as medical literature, societal guidelines and state/national recommendations.

INDICATIONS FOR ORBIT CT

Note: CT is preferred for visualizing bony detail and calcifications. MRI is superior for the evaluation of the visual pathways, globe, and soft tissues.^{1, 2}

- Abnormal external or direct eye exam¹:
 - Exophthalmos (proptosis) or enophthalmos
 - o Ophthalmoplegia with concern for orbital pathology³
 - Unilateral optic disk swelling if MRI is contraindicated or cannot be performed⁴⁻⁶
 - Documented visual defect if MRI is contraindicated or cannot be performed⁷⁻¹⁰
 - Unilateral or with abnormal optic disc(s) (i.e., optic disc blurring, edema, or pallor); AND
 - Not explained by an underlying diagnosis, glaucoma, or macular degeneration
- Optic Neuritis if MRI is contraindicated or cannot be performed
 - If atypical presentation (bilateral, absence of pain, optic nerve hemorrhages, severe visual impairment, lack of response to steroids, poor recovery or recurrence)¹¹⁻¹⁴

- o If needed to confirm optic neuritis and rule out compressive lesions
- Orbital trauma
 - Physical findings of direct eye injury
 - Suspected orbital trauma with indeterminate x-ray
 - For further evaluation of a fracture seen on x-ray for treatment or surgical planning
- Orbital or ocular mass/tumor, suspected, or known^{1,7}
- Clinical suspicion of orbital infection^{15, 16}
- Clinical suspicion of osteomyelitis^{17, 18}
 - Direct visualization of bony deformity **OR**
 - Abnormal x-rays
- Clinical suspicion of Orbital Inflammatory Disease (e.g., eye pain and restricted eye movement with suspected orbital pseudotumor) if MRI is contraindicated or cannot be performed¹⁹
- Congenital orbital anomalies²⁰
- Complex strabismus (with ophthalmoplegia or ophthalmoparesis) to aid in diagnosis, treatment and/or surgical planning²¹⁻²³

Combination Studies with Orbit CT

- Brain CT/Orbit CT if MRI is contraindicated or cannot be performed
 - Optic neuropathy or unilateral optic disk swelling of unclear etiology to distinguish between a compressive lesion of the optic nerve, optic neuritis, ischemic optic neuropathy (arteritic or non-arteritic), central retinal vein occlusion, or optic nerve infiltrative disorders²⁴
 - o Bilateral optic disk swelling (papilledema) with vision loss⁵
 - Approved indications as noted above and being performed in high-risk populations and will need anesthesia for the procedure and there is a suspicion of concurrent intracranial pathology²⁵

INDICATIONS FOR SELLA CT²⁶

When MRI is contraindicated or cannot be performed^{27, 28}

- For further evaluation of known sellar and parasellar masses
- Suspected pituitary gland disorder²⁹ based on any of the following:
 - o Documented visual field defect suggesting compression of the optic chiasm; OR
 - o Laboratory findings suggesting pituitary dysfunction³⁰; **OR**
 - Pituitary apoplexy with sudden onset of neurological and hormonal symptoms;
 OR
 - o Other imaging suggesting sella (pituitary) mass



INDICATIONS FOR TEMPORAL/MASTOID/INTERNAL AUDITORY CANAL CT

Hearing loss (documented on audiogram)^{31, 32}

- Asymmetric sensorineural when MRI is contraindicated^{33, 34}
- Conductive or mixed³⁵
- Congenital³⁵
- Cochlear implant evaluation³⁶⁻³⁹

Note: For congenital/childhood sensorineural hearing loss suspected to be due to a structural abnormality, CT is the preferred imaging modality for the osseous structures and malformations of the inner ear. MRI is used for evaluating CNVIII, the brain parenchyma, or the membranous labyrinth.

Tinnitus⁴⁰⁻⁴²

- Pulsatile tinnitus with concern for osseous pathology of the temporal bone
- Unilateral non-pulsatile tinnitus and MRI is contraindicated or cannot be performed

Ear Infection

- Clinical suspicion of acute mastoiditis as a complication of acute otitis media⁴³⁻⁴⁶
 - o Systemic illness or toxic appearance
 - Signs of extracranial complications (e.g., postauricular swelling/erythema, auricular protrusion, retro-orbital pain, hearing loss, tinnitus, vertigo, nystagmus)
 - Not responding to treatment

Note: MRI is also indicated if there are signs of intracranial complications (e.g., meningeal signs, cranial nerve deficits, focal neurological findings, altered mental status). This is most common in the pediatric population

- Chronic Otitis Media (with or without cholesteatoma on exam)^{45, 47}
 - Failed treatment for acute otitis media

Cholesteatoma^{48, 49}

CSF Otorrhea^{50, 51}

• When looking to characterize a bony defect (for intermittent leaks and complex cases consider CT/MR/Nuclear Cisternography). There should be a high suspicion or confirmatory CSF fluid laboratory testing (Beta-2 transferrin assay)

Temporal Bone Fracture⁵²⁻⁵⁴

- Suspected based on mechanism of injury OR
- Indeterminate findings on initial imaging OR
- For further evaluation of a known fracture for treatment or surgical planning



Vascular Indications^{55, 56}

- Suspected or known with need for further evaluation
 - Dehiscence of the jugular bulb or carotid canal **OR**
 - Other vascular anomalies of the temporal bone (i.e., aberrant internal carotid artery, high jugular bulb, persistent stapedial artery, aberrant petrosal sinus)

Peripheral vertigo^{32, 57, 58}

- Based on clinical exam (Head-Impulse with saccade, Spontaneous unidirectional horizontal nystagmus, Dix-Hallpike maneuver); **AND**
 - Persistent symptoms after a trial of medication and four weeks of vestibular therapy (e.g., Epley's maneuvers)

Bell's Palsy/hemifacial spasm if MRI is contraindicated or cannot be performed (for evaluation of the extracranial nerve course)

• If atypical signs, slow resolution beyond three weeks, no improvement at four months, or facial twitching/spasms prior to onset⁵⁹

OTHER INDICATIONS FOR TEMPORAL BONE, MASTOID, ORBIT, SELLA, INTERNAL AUDITORY CANAL CT

Pre-operative/procedural evaluation

• Pre-operative evaluation for a planned surgery or procedure

Post- operative/procedural evaluation

- When imaging, physical, or laboratory findings indicate surgical or procedural complications
- A follow-up study may be needed to help evaluate a patient's progress after treatment, procedure, intervention, or surgery. Documentation requires a medical reason that clearly indicates why additional imaging is needed for the type and area(s) requested.

Further evaluation of indeterminate findings on prior imaging (unless follow up is otherwise specified within the guideline):

- For initial evaluation of an inconclusive finding on a prior imaging report that requires further clarification.
- One follow-up exam of a prior indeterminate MR/CT finding to ensure no suspicious interval change has occurred. (No further surveillance unless specified as highly suspicious or change was found on last follow-up exam)



BACKGROUND

Computed tomography's use of thin sections with multi-planar reconstruction (e.g., axial, coronal, and sagittal planes), along with its three-dimensional rendering, permits thorough diagnosis and management of ocular and orbital disorders. Brain CT is often ordered along with CT of the orbit for head injury with orbital trauma. MRI Orbits is preferred over CT Orbits except in the case of orbital trauma, infection, or bone abnormalities

Temporal bone, mastoid, and internal auditory canal computed tomography (CT) is a unique study performed for problems, such as conductive hearing loss, chronic otitis media, mastoiditis, cholesteatoma, congenital hearing loss and cochlear implants. It is a modality of choice because it provides 3D positional information and offers a high degree of anatomic detail. It is rarely used for evaluation of VIIth or VIIIth nerve tumors.

REFERENCES

1. Hande PC, Talwar I. Multimodality imaging of the orbit. *Indian J Radiol Imaging*. Jul 2012;22(3):227-39. doi:10.4103/0971-3026.107184

 Kennedy TA, Corey AS, Policeni B, et al. ACR Appropriateness Criteria([®]) Orbits Vision and Visual Loss. *J Am Coll Radiol*. May 2018;15(5s):S116-s131. doi:10.1016/j.jacr.2018.03.023
 Stalcup ST, Tuan AS, Hesselink JR. Intracranial causes of ophthalmoplegia: the visual reflex pathways. *Radiographics*. Sep-Oct 2013;33(5):E153-69. doi:10.1148/rg.335125142

4. Hata M, Miyamoto K. Causes and Prognosis of Unilateral and Bilateral Optic Disc Swelling. *Neuroophthalmology*. Aug 2017;41(4):187-191. doi:10.1080/01658107.2017.1299766

5. Margolin E. The swollen optic nerve: an approach to diagnosis and management. *Pract Neurol*. Aug 2019;19(4):302-309. doi:10.1136/practneurol-2018-002057

6. Passi N, Degnan AJ, Levy LM. MR imaging of papilledema and visual pathways: effects of increased intracranial pressure and pathophysiologic mechanisms. *AJNR Am J Neuroradiol*. May 2013;34(5):919-24. doi:10.3174/ajnr.A3022

7. Kedar S, Ghate D, Corbett JJ. Visual fields in neuro-ophthalmology. *Indian J Ophthalmol*. Mar-Apr 2011;59(2):103-9. doi:10.4103/0301-4738.77013

8. Fadzli F, Ramli N, Ramli NM. MRI of optic tract lesions: review and correlation with visual field defects. *Clin Radiol*. Oct 2013;68(10):e538-51. doi:10.1016/j.crad.2013.05.104

9. Prasad S, Galetta SL. Approach to the patient with acute monocular visual loss. *Neurol Clin Pract*. Mar 2012;2(1):14-23. doi:10.1212/CPJ.0b013e31824cb084

10. Sadun AA, Wang MY. Abnormalities of the optic disc. *Handb Clin Neurol*. 2011;102:117-57. doi:10.1016/b978-0-444-52903-9.00011-x

11. Kaur K, Gurnani B, Devy N. Atypical optic neuritis - a case with a new surprise every visit. *GMS Ophthalmol Cases*. 2020;10:Doc11. doi:10.3205/oc000138

12. Phuljhele S, Kedar S, Saxena R. Approach to optic neuritis: An update. *Indian J Ophthalmol*. Sep 2021;69(9):2266-2276. doi:10.4103/ijo.IJO_3415_20

13. Consortium of Multiple Sclerosis Centers. 2018 MRI Protocol and Clinical Guidelines for MS. Consortium of Multiple Sclerosis Centers (CMSC). Updated May 22, 2018. Accessed January 23, 2023. https://www.mscare.org/page/MRI_protocol

Temporal Bone, Mastoid, Orbits, Sella, Internal Auditory Canal CT



14. Voss E, Raab P, Trebst C, Stangel M. Clinical approach to optic neuritis: pitfalls, red flags and differential diagnosis. *Ther Adv Neurol Disord*. Mar 2011;4(2):123-34. doi:10.1177/1756285611398702

15. Gavito-Higuera J, Mullins CB, Ramos-Duran L, Sandoval H, Akle N, Figueroa R. Sinonasal Fungal Infections and Complications: A Pictorial Review. *J Clin Imaging Sci*. 2016;6:23. doi:10.4103/2156-7514.184010

16. American College of Radiology. ACR Appropriateness Criteria[®] Sinonasal Disease. American College of Radiology (ACR). Updated 2021. Accessed December 30, 2022.

https://acsearch.acr.org/docs/69502/Narrative/

17. Arunkumar JS, Naik AS, Prasad KC, Santhosh SG. Role of nasal endoscopy in chronic osteomyelitis of maxilla and zygoma: a case report. *Case Rep Med*. 2011;2011:802964. doi:10.1155/2011/802964

18. Lee YJ, Sadigh S, Mankad K, Kapse N, Rajeswaran G. The imaging of osteomyelitis. *Quant Imaging Med Surg*. Apr 2016;6(2):184-98. doi:10.21037/qims.2016.04.01

19. Ferreira TA, Saraiva P, Genders SW, Buchem MV, Luyten GPM, Beenakker JW. CT and MR imaging of orbital inflammation. *Neuroradiology*. Dec 2018;60(12):1253-1266. doi:10.1007/s00234-018-2103-4

20. Tawfik HA, Abdelhalim A, Elkafrawy MH. Computed tomography of the orbit - A review and an update. *Saudi J Ophthalmol*. Oct 2012;26(4):409-18. doi:10.1016/j.sjopt.2012.07.004

21. Demer JL, Clark RA, Kono R, Wright W, Velez F, Rosenbaum AL. A 12-year, prospective study of extraocular muscle imaging in complex strabismus. *J aapos*. Dec 2002;6(6):337-47. doi:10.1067/mpa.2002.129040

22. Kadom N. Pediatric strabismus imaging. *Curr Opin Ophthalmol*. Sep 2008;19(5):371-8. doi:10.1097/ICU.0b013e328309f165

23. Engle EC. The genetic basis of complex strabismus. *Pediatr Res*. Mar 2006;59(3):343-8. doi:10.1203/01.pdr.0000200797.91630.08

24. Behbehani R. Clinical approach to optic neuropathies. *Clin Ophthalmol*. Sep 2007;1(3):233-46.

25. Lawson GR. Controversy: Sedation of children for magnetic resonance imaging. *Arch Dis Child*. Feb 2000;82(2):150-3. doi:10.1136/adc.82.2.150

26. Kirsch CFE. Imaging of Sella and Parasellar Region. *Neuroimaging Clin N Am*. Nov 2021;31(4):541-552. doi:10.1016/j.nic.2021.05.010

27. Chaudhary V, Bano S. Imaging of the pituitary: Recent advances. *Indian J Endocrinol Metab*. Sep 2011;15 Suppl 3(Suppl3):S216-23. doi:10.4103/2230-8210.84871

28. American College of Radiology. ACR Appropriateness Criteria[®] Neuroendocrine Imaging. American College of Radiology. Updated 2018. Accessed January 23, 2023.

https://acsearch.acr.org/docs/69485/Narrative/

29. Wu LM, Li YL, Yin YH, et al. Usefulness of dual-energy computed tomography imaging in the differential diagnosis of sellar meningiomas and pituitary adenomas: preliminary report. *PLoS One*. 2014;9(3):e90658. doi:10.1371/journal.pone.0090658



30. Freda PU, Beckers AM, Katznelson L, et al. Pituitary incidentaloma: an endocrine society clinical practice guideline. *J Clin Endocrinol Metab*. Apr 2011;96(4):894-904. doi:10.1210/jc.2010-1048

31. Cunnane MB. Imaging of Tinnitus. *Neuroimaging Clin N Am*. Feb 2019;29(1):49-56. doi:10.1016/j.nic.2018.09.006

32. American College of Radiology. ACR Appropriateness Criteria[®] Hearing Loss and/or Vertigo. American College of Radiology. Updated 2018. Accessed December 30, 2022. https://acsearch.acr.org/docs/69488/Narrative

33. Krause N, Fink KT, Fink JR. Asymmetric sensorineural hearing loss caused by vestibular schwannoma: Characteristic imaging features before and after treatment with stereotactic radiosurgery. *Radiol Case Rep.* 2010;5(2):437. doi:10.2484/rcr.v5i2.437

34. Verbist BM. Imaging of sensorineural hearing loss: a pattern-based approach to diseases of the inner ear and cerebellopontine angle. *Insights Imaging*. Apr 2012;3(2):139-53. doi:10.1007/s13244-011-0134-z

35. Trojanowska A, Drop A, Trojanowski P, Rosińska-Bogusiewicz K, Klatka J, Bobek-Billewicz B. External and middle ear diseases: radiological diagnosis based on clinical signs and symptoms. *Insights Imaging*. Feb 2012;3(1):33-48. doi:10.1007/s13244-011-0126-z

36. Juliano AF, Ginat DT, Moonis G. Imaging Review of the Temporal Bone: Part II. Traumatic, Postoperative, and Noninflammatory Nonneoplastic Conditions. *Radiology*. Sep 2015;276(3):655-72. doi:10.1148/radiol.2015140800

37. Joshi VM, Navlekar SK, Kishore GR, Reddy KJ, Kumar EC. CT and MR imaging of the inner ear and brain in children with congenital sensorineural hearing loss. *Radiographics*. May-Jun 2012;32(3):683-98. doi:10.1148/rg.323115073

38. Dewan K, Wippold FJ, 2nd, Lieu JE. Enlarged vestibular aqueduct in pediatric sensorineural hearing loss. *Otolaryngol Head Neck Surg*. Apr 2009;140(4):552-8.

doi:10.1016/j.otohns.2008.12.035

39. Ralli M, Rolesi R, Anzivino R, Turchetta R, Fetoni AR. Acquired sensorineural hearing loss in children: current research and therapeutic perspectives. *Acta Otorhinolaryngol Ital*. Dec 2017;37(6):500-508. Sordità infantile acquisita: stato dell'arte della ricerca e prospettive terapeutiche. doi:10.14639/0392-100x-1574

40. American College of Radiology. ACR Appropriateness Criteria® Tinnitus. American College of Radiology. Updated 2017. Accessed December 30, 2022.

https://acsearch.acr.org/docs/3094199/Narrative/

41. Pegge SAH, Steens SCA, Kunst HPM, Meijer FJA. Pulsatile Tinnitus: Differential Diagnosis and Radiological Work-Up. *Curr Radiol Rep.* 2017;5(1):5. doi:10.1007/s40134-017-0199-7
42. Yew KS. Diagnostic approach to patients with tinnitus. *Am Fam Physician*. Jan 15 2014;89(2):106-13.

43. Kann K. Acute Mastoiditis: Pearls and Pitfalls. emDOCs. Updated March 27, 2016. Accessed December 30, 2022. http://www.emdocs.net/acute-mastoiditis-pearls-and-pitfalls/
44. Luntz M, Bartal K, Brodsky A, Shihada R. Acute mastoiditis: the role of imaging for identifying intracranial complications. *Laryngoscope*. Dec 2012;122(12):2813-7. doi:10.1002/lary.22193



45. Patel KM, Almutairi A, Mafee MF. Acute otomastoiditis and its complications: Role of imaging. *Operative Techniques in Otolaryngology-Head and Neck Surgery*. 2014/03/01 2014;25(1):21-28. doi:https://doi.org/10.1016/j.otot.2013.11.004

46. Platzek I, Kitzler HH, Gudziol V, Laniado M, Hahn G. Magnetic resonance imaging in acute mastoiditis. *Acta Radiol Short Rep.* Feb 2014;3(2):2047981614523415. doi:10.1177/2047981614523415

47. Gomaa MA, Abdel Karim AR, Abdel Ghany HS, Elhiny AA, Sadek AA. Evaluation of temporal bone cholesteatoma and the correlation between high resolution computed tomography and surgical finding. *Clin Med Insights Ear Nose Throat*. 2013;6:21-8. doi:10.4137/cment.S10681 48. Baráth K, Huber AM, Stämpfli P, Varga Z, Kollias S. Neuroradiology of cholesteatomas. *AJNR Am J Neuroradiol*. Feb 2011;32(2):221-9. doi:10.3174/ajnr.A2052

49. Chen Y, Li P. Application of high resolution computer tomography in external ear canal cholesteatoma diagnosis. *J Otol*. Mar 2018;13(1):25-28. doi:10.1016/j.joto.2017.10.004 50. Hiremath SB, Gautam AA, Sasindran V, Therakathu J, Benjamin G. Cerebrospinal fluid rhinorrhea and otorrhea: A multimodality imaging approach. *Diagn Interv Imaging*. Jan 2019;100(1):3-15. doi:10.1016/j.diii.2018.05.003

51. Vemuri NV, Karanam LSP, Manchikanti V, Dandamudi S, Puvvada SK, Vemuri VK. Imaging review of cerebrospinal fluid leaks. *Indian J Radiol Imaging*. Oct-Dec 2017;27(4):441-446. doi:10.4103/ijri.IJRI_380_16

52. Collins JM, Krishnamoorthy AK, Kubal WS, Johnson MH, Poon CS. Multidetector CT of temporal bone fractures. *Semin Ultrasound CT MR*. Oct 2012;33(5):418-31. doi:10.1053/j.sult.2012.06.006

53. Kennedy TA, Avey GD, Gentry LR. Imaging of temporal bone trauma. *Neuroimaging Clin N Am*. Aug 2014;24(3):467-86, viii. doi:10.1016/j.nic.2014.03.003

54. Lantos JE, Leeman K, Weidman EK, Dean KE, Peng T, Pearlman AN. Imaging of Temporal Bone Trauma: A Clinicoradiologic Perspective. *Neuroimaging Clin N Am*. Feb 2019;29(1):129-143. doi:10.1016/j.nic.2018.08.005

55. Bożek P, Kluczewska E, Misiołek M, Ścierski W, Lisowska G. The Prevalence of Persistent Petrosquamosal Sinus and Other Temporal Bone Anatomical Variations on High-Resolution Temporal Bone Computed Tomography. *Med Sci Monit*. 2016;22:4177-4185. doi:10.12659/msm.898546

56. Muderris T, Bercin S, Sevil E, Cetin H, Kiris M. A potentially catastrophic anatomical variation: aberrant internal carotid artery in the middle ear cavity. *Case Rep Otolaryngol*. 2013;2013:743021. doi:10.1155/2013/743021

57. Muncie HL, Sirmans SM, James E. Dizziness: Approach to Evaluation and Management. *Am Fam Physician*. Feb 1 2017;95(3):154-162.

58. Strupp M, Dieterich M, Brandt T. The treatment and natural course of peripheral and central vertigo. *Dtsch Arztebl Int*. Jul 2013;110(29-30):505-15; quiz 515-6. doi:10.3238/arztebl.2013.0505

59. Quesnel AM, Lindsay RW, Hadlock TA. When the bell tolls on Bell's palsy: finding occult malignancy in acute-onset facial paralysis. *Am J Otolaryngol*. Sep-Oct 2010;31(5):339-42. doi:10.1016/j.amjoto.2009.04.003



ADDITIONAL RESOURCES

1. Beck RW, Cleary PA, Anderson MM, Jr., et al. A randomized, controlled trial of corticosteroids in the treatment of acute optic neuritis. The Optic Neuritis Study Group. *N Engl J Med*. Feb 27 1992;326(9):581-8. doi:10.1056/nejm199202273260901

Page **9** of **11** Temporal Bone, Mastoid, Orbits, Sella, Internal Auditory Canal CT



POLICY HISTORY

Date	Summary
April 2023	Updated references Added:
	Note on congenital hearing loss
	• Section on further evaluation of indeterminate or questionable findings on prior imaging
	 General Information moved to beginning of guideline with added statement on clinical indications not addressed in this guideline Clarified:
	• There should be a high suspicion of CSF leak or confirmatory CSF fluid laboratory testing (Beta-2 transferrin assay)
March 2022	Updated References
	Re-ordered indications
	Clarified:
	 Optic neuritis If atypical presentation (bilateral, absence of pain, optic nerve hemorrhages, severe visual impairment, lack of response to steroids, poor recovery or recurrence
	 Clinical suspicion of Orbital Inflammatory Disease if MRI is contraindicated or cannot be performed
	Pulsatile tinnitus with concern for osseous pathology of the temporal bone
	Complex strabismus syndromes (with ophthalmoplegia or ophthalmoparesis)



Reviewed / Approved by NIA Clinical Guideline Committee

Disclaimer: National Imaging Associates, Inc. (NIA) authorization policies do not constitute medical advice and are not intended to govern or otherwise influence the practice of medicine. These policies are not meant to supplant your normal procedures, evaluation, diagnosis, treatment and/or care plans for your patients. Your professional judgement must be exercised and followed in all respects with regard to the treatment and care of your patients. These policies apply to all Evolent Health LLC subsidiaries including, but not limited to, National Imaging Associates ("NIA"). The policies constitute only the reimbursement and coverage guidelines of NIA. Coverage for services varies for individual members in accordance with the terms and conditions of applicable Certificates of Coverage, Summary Plan Descriptions, or contracts with governing regulatory agencies. NIA reserves the right to review and update the guidelines at its sole discretion. Notice of such changes, if necessary, shall be provided in accordance with the terms and conditions of provider agreements and any applicable laws or regulations.





*National Imaging Associates, Inc.	
Clinical guidelines	Original Date: September 1997
SINUS & MAXILLOFACIAL CT	
LIMITED OR LOCALIZED FOLLOW UP SINUS CT	
CPT Codes: 70486, 70487, 70488, 76380	Last Revised Date: May 2023
Guideline Number: NIA_CG_009	Implementation Date: January 2024

GENERAL INFORMATION

- It is an expectation that all patients receive care/services from a licensed clinician. All appropriate supporting documentation, including recent pertinent office visit notes, laboratory data, and results of any special testing must be provided. If applicable: All prior relevant imaging results and the reason that alternative imaging cannot be performed must be included in the documentation submitted.
- Where a specific clinical indication is not directly addressed in this guideline, medical necessity determination will be made based on widely accepted standard of care criteria. These criteria are supported by evidence-based or peer-reviewed sources such as medical literature, societal guidelines and state/national recommendations.

A single authorization for CPT codes 70486, 70487, 70488, or 76380 includes imaging of the entire maxillofacial area, including face and sinuses. Multiple authorizations are not required.

INDICATIONS FOR SINUS & MAXILLOFACIAL CT

Rhinosinusitis¹⁻⁵

- Clinical suspicion of fungal infection^{6, 7}
- Clinical suspicion of complications,⁸ such as
 - Preseptal, orbital, or intracranial infection⁹
 - o Osteomyelitis
 - o Cavernous sinus thrombosis
- Acute (< 4 weeks) or subacute (4-12 weeks) sinusitis (presumed infectious)
 - Not responding to medical management including 2 or more courses of antibiotics in the past 3 months
- Recurrent acute rhinosinusitis with 4 or more annual episodes without persistent symptoms in-between
- Chronic recurrent sinusitis³ (> 12 weeks)
 - Not responding to medical management*, and with at least two of the following:
 - mucopurulent discharge

Page **1** of **12**

Sinus & Maxillofacial CT Limited or Localized Follow up Sinus CT

*National Imaging Associates, Inc. (NIA) is a subsidiary of Evolent Health LLC. © 1997-2024 National Imaging Associates, Inc., All Rights Reserved.

- nasal obstruction and congestion
- facial pain, pressure, and fullness
- decreased or absent sense of smell
- With nasal polyps especially unilateral polyps, concern for polyps extending outside of the nasal cavity, or other atypical presentations³

*Note: Medical management for chronic sinusitis includes nasal saline irrigation and/or topical intranasal steroids. In chronic sinusitis, repeat imaging is not necessary unless clinical signs or symptoms have changed. Biologics such as dupilumab can be used to treat chronic sinusitis with nasal polyposis

- Allergic Rhinitis sinus imaging usually not indicated unless there are signs of complicated infection, signs of neoplasm, or persistence of symptoms/chronic rhinosinusitis despite treatment (including antihistamines) and is a possible surgical candidate¹⁰
- If suspected as a cause of poorly controlled asthma (endoscopic sinus surgery improves outcomes)¹¹
- To evaluate in the setting of unilateral nasal polyps or obstruction³

Note: Imaging may be indicated in those predisposed to complications, including diabetes, immune-compromised state, immotile cilia disorders, or a history of facial trauma or surgery.

Pediatrics Rhinosinusitis^{12, 13}

- Persistent or recurrent sinusitis not responding to treatment (primarily antibiotics, treatment may require a change of antibiotics)
- Suspicion of orbital or central nervous system involvement (e.g., swollen eye, proptosis, altered consciousness, seizures, nerve deficit)
- Clinical suspicion of a fungal infection (more common in immunocompromised children)

Deviated nasal septum, polyp, or other structural abnormality seen on imaging or direct visualization

- Causing significant airway obstruction AND
- Imaging is needed to plan surgery or determine if surgery is appropriate^{14, 15}

Suspected sinonasal mass based on exam, nasal endoscopy, or prior imaging ^{3, 16}

Refractory Asthma - these patients benefit from medical treatment and surgery together^{11, 17, 18}

Anosmia or Dysosmia noted on objective testing, is persistent, of unknown origin for evaluation of peripheral sinonasal disease and/or bone-related pathology.^{16,19-21}

Suspected infection



- Osteomyelitis (after x-rays and MRI cannot be performed)²²
- Abscess based on clinical signs and symptoms of infection

Face mass^{16, 23}

- Present on physical exam and remains non-diagnostic after x-ray or ultrasound is completed; **OR**
- Known or highly suspected head and neck cancer on examination; OR
- Failed 2 weeks of treatment for suspected infectious adenopathy²⁴

Facial trauma²⁵⁻³³

- Serious facial injury with concern for fracture on exam (e.g., bony step off, ecchymosis, nasal deformity, depression, malocclusion)
 Note: x-rays should be performed for isolated dental/mandibular injury
- Suspected facial bone fracture with indeterminate x-ray
- For further evaluation of a known fracture for treatment or surgical planning

CSF (cerebrospinal fluid) rhinorrhea when looking to characterize a bony defect

Note: For intermittent leaks and complex cases, consider CT/MRI/Nuclear Cisternography. There should be a high suspicion or confirmatory CSF fluid laboratory testing (Beta-2 transferrin assay)

Salivary gland

- Sialadenitis (infection and inflammation of the salivary glands) with indeterminate ultrasound, bilateral symptoms or concern for abscess³⁴
- Suspected or known salivary gland stones ³⁵⁻³⁷

Granulomatosis with polyangiitis (Wegener's granulomatosis) disease³⁸

Suspected Osteonecrosis of the Jaw³⁹

• Possible etiologies: bisphosphonate treatment, dental procedures, Denosumab, radiation treatment

Trigeminal neuralgia/neuropathy if MRI is contraindicated or cannot be performed (for evaluation of the extracranial nerve course)

• If atypical features (i.e., bilateral, hearing loss, dizziness/vertigo, visual changes, sensory loss, numbness, pain > 2min, pain outside trigeminal nerve distribution, progression)^{6, 40}

Pre-operative/procedural evaluation

• Pre-operative evaluation for a planned surgery or procedure

Page **3** of **12** Sinus & Maxillofacial CT Limited or Localized Follow up Sinus CT



Post-operative/procedural evaluation

• When imaging, physical, or laboratory findings indicate surgical or procedural complications

Further evaluation of indeterminate findings on prior imaging (unless follow up is otherwise specified within the guideline):

- For initial evaluation of an inconclusive finding on a prior imaging report that requires further clarification.³⁷
- One follow-up exam of a prior indeterminate MR/CT finding to ensure no suspicious interval change has occurred. (No further surveillance unless specified as highly suspicious or change was found on last follow-up exam)

Cone Beam CT (CBCT)

• Can be used in the evaluation of rhinosinusitis for the above-mentioned indications and for surgical planning/pre-operative evaluation in non-neoplastic indications.

* Cone beam CT is not approvable in the evaluation of dentomaxillofacial imaging^{16, 41-44}

COMBINATION OF STUDIES WITH SINUS & MAXILLOFACIAL CT

Sinus CT/Chest CT

• Granulomatosis with polyangiitis (Wegener's granulomatosis) disease (GPA)⁴⁵

Sinus CT/Chest CT/Abdomen and Pelvis CT/Brain MRI^{46, 47}

• For initial workup prior to Bone Marrow Transplant (BMT)

BACKGROUND

Computed tomography (CT) primarily provides information about bony structures but may also be useful in evaluating soft tissue masses. It can help document the extent of facial bone fractures, facial infections, and abscesses, and can aid in diagnosing salivary stones. Additionally, CT may be useful in characterizing and identifying tumor extent in the face and may be used in the assessment of chronic osteomyelitis.

CT scans can provide more detailed information about the anatomy and abnormalities of the paranasal sinuses than plain films. A CT scan provides greater definition of the sinuses and is more sensitive than plain radiography for detecting sinus pathology, especially within the sphenoid and ethmoid sinuses. CT scan findings can be nonspecific, however, and should not be used routinely in the diagnosis of acute sinusitis. The primary role of CT scans is to aid in the



diagnosis and management of recurrent and chronic sinusitis, or to define the anatomy of the sinuses prior to surgery.

CT vs MRI - MRI allows better differentiation of soft tissue structures within the sinuses. It is used occasionally in cases of suspected tumors or fungal sinusitis. Otherwise, MRI has no advantages over CT scanning in the evaluation of sinusitis. Disadvantages of MRI include high false-positive findings, poor bony imaging, and higher cost. MRI scans take considerably longer to accomplish than CT scans and may be difficult to obtain in patients who are claustrophobic.

Rhinosinusitis - Society consensus recommendation is not to order sinus computed tomography (CT) or indiscriminately prescribe antibiotics for uncomplicated acute rhinosinusitis.⁴² Viral infections cause the majority of acute rhinosinusitis and only 0.5 percent to 2 percent progress to bacterial infections. Most acute rhinosinusitis resolves without treatment in two weeks. Uncomplicated acute rhinosinusitis is generally diagnosed clinically and does not require a sinus CT scan or other imaging. Antibiotics are not recommended for patients with uncomplicated acute rhinosinusitis who have mild illness and assurance of follow-up. If a decision is made to treat, amoxicillin with clavulanate should be first-line antibiotic treatment for most acute rhinosinusitis. If improvement is not demonstrated, it is recommended to change antibiotics to either high-dose amoxicillin plus clavulanate, doxycycline, a fluoroquinolone such as moxifloxacin or levofloxacin, or a dual treatment of clindamycin plus a third-generation oral cephalosporin.⁵

Anosmia - Nonstructural causes of anosmia include post viral symptoms, medications (Amitriptyline, Enalapril, Nifedipine, Propranolol, Penicillamine, Sumatriptan, Cisplatin, Trifluoperazine, Propylthiouracil). These should be considered prior to advanced imaging to look for a structural cause. Anosmia and dysgeusia have been reported as common early symptoms in patients with COVID-19, occurring in greater than 80 percent of patients. For isolated anosmia, imaging is typically not needed once the diagnosis of COVID has been made, given the high association. As such, COVID testing should be done prior to imaging.⁴⁸⁻⁵⁰ MRI Orbits, Face, and Neck MRI rather than MRI Brain is the mainstay for directly imaging the olfactory apparatus and sinonasal or anterior cranial fossa tumors that may impair or directly involve the olfactory apparatus.⁶

Suspected Osteonecrosis of the Jaw - CT scan characterize the extension of the lesions and in detecting cortical involvement. MRI should be reserved for those patients who have soft tissue extension of the disease.⁵¹

Trigeminal Neuralgia - According to the International Headache Society, TN is defined as "a disorder characterized by recurrent unilateral brief electric shock-like pain, abrupt in onset and termination, limited to the distribution of one or more divisions of the trigeminal nerve and triggered by innocuous stimuli."⁵²



REFERENCES

1. Chiarella SE, Grammer LC. Immune deficiency in chronic rhinosinusitis: screening and treatment. *Expert Rev Clin Immunol*. Feb 2017;13(2):117-123.

doi:10.1080/1744666x.2016.1216790

2. Kaplan A. Canadian guidelines for chronic rhinosinusitis: Clinical summary. *Can Fam Physician*. 2013;59(12):1275-e534.

3. Rosenfeld RM, Piccirillo JF, Chandrasekhar SS, et al. Clinical practice guideline (update): adult sinusitis. *Otolaryngol Head Neck Surg*. Apr 2015;152(2 Suppl):S1-s39.

doi:10.1177/0194599815572097

4. Brook I, Hinthorn DR. Chronic sinusitis questions & answers. WebMD, LLC. Updated July 1, 2019. Accessed December 30, 2022. https://emedicine.medscape.com/article/232791-questions-and-answers

5. Frerichs N, Brateanu A. Rhinosinusitis and the role of imaging. *Cleve Clin J Med*. Jul 31 2020;87(8):485-492. doi:10.3949/ccjm.87a.19092

6. American College of Radiology. ACR Appropriateness Criteria[®] Cranial Neuropathy. American College of Radiology (ACR). Updated 2022. Accessed January 22, 2023.

https://acsearch.acr.org/docs/69509/Narrative/

7. Silveira MLC, Anselmo-Lima WT, Faria FM, et al. Impact of early detection of acute invasive fungal rhinosinusitis in immunocompromised patients. *BMC Infect Dis*. Apr 5 2019;19(1):310. doi:10.1186/s12879-019-3938-y

8. Dankbaar JW, van Bemmel AJ, Pameijer FA. Imaging findings of the orbital and intracranial complications of acute bacterial rhinosinusitis. *Insights Imaging*. Oct 2015;6(5):509-18. doi:10.1007/s13244-015-0424-y

9. Kastner J, Simmen D, Netuka D, Kastner J, Gudziol V. Orbital and Intracranial Complications of Acute and Chronic Rhinosinusitis. In: Chang CC, Incaudo GA, Gershwin ME, eds. *Diseases of the Sinuses: A Comprehensive Textbook of Diagnosis and Treatment*. Springer New York; 2014:495-515.

10. Seidman MD, Gurgel RK, Lin SY, et al. Clinical Practice Guideline: Allergic Rhinitis. *Otolaryngol Head Neck Surg*. 2015/02/01 2015;152(1_suppl):S1-S43.

doi:10.1177/0194599814561600

11. Vashishta R, Soler ZM, Nguyen SA, Schlosser RJ. A systematic review and meta-analysis of asthma outcomes following endoscopic sinus surgery for chronic rhinosinusitis. *Int Forum Allergy Rhinol*. Oct 2013;3(10):788-94. doi:10.1002/alr.21182

12. American College of Radiology. ACR Appropriateness Criteria[®] Sinusitis--Child. American College of Radiology. Updated 2018. Accessed December 30, 2022.

https://acsearch.acr.org/docs/69442/Narrative/

13. Wald ER, Applegate KE, Bordley C, et al. Clinical practice guideline for the diagnosis and management of acute bacterial sinusitis in children aged 1 to 18 years. *Pediatrics*. Jul 2013;132(1):e262-80. doi:10.1542/peds.2013-1071



14. Poorey VK, Gupta N. Endoscopic and computed tomographic evaluation of influence of nasal septal deviation on lateral wall of nose and its relation to sinus diseases. *Indian J Otolaryngol Head Neck Surg*. Sep 2014;66(3):330-5. doi:10.1007/s12070-014-0726-2

15. Sedaghat AR, Kieff DA, Bergmark RW, Cunnane ME, Busaba NY. Radiographic evaluation of nasal septal deviation from computed tomography correlates poorly with physical exam findings. *Int Forum Allergy Rhinol*. Mar 2015;5(3):258-62. doi:10.1002/alr.21445

16. American College of Radiology. ACR Appropriateness Criteria[®] Sinonasal Disease. American College of Radiology (ACR). Updated 2021. Accessed December 30, 2022.

https://acsearch.acr.org/docs/69502/Narrative/

17. Sahay S, Gera K, Bhargava SK, Shah A. Occurrence and impact of sinusitis in patients with asthma and/or allergic rhinitis. *J Asthma*. Aug 2016;53(6):635-43. doi:10.3109/02770903.2015.1091005

18. Ragab S, Scadding GK, Lund VJ, Saleh H. Treatment of chronic rhinosinusitis and its effects on asthma. *Eur Respir J*. Jul 2006;28(1):68-74. doi:10.1183/09031936.06.00043305

19. Lie G, Wilson A, Campion T, Adams A. What's that smell? A pictorial review of the olfactory pathways and imaging assessment of the myriad pathologies that can affect them. *Insights Imaging*. Jan 7 2021;12(1):7. doi:10.1186/s13244-020-00951-x

20. Kandemirli SG, Altundag A, Yildirim D, Tekcan Sanli DE, Saatci O. Olfactory Bulb MRI and Paranasal Sinus CT Findings in Persistent COVID-19 Anosmia. *Acad Radiol*. Jan 2021;28(1):28-35. doi:10.1016/j.acra.2020.10.006

21. Li C, Yousem DM, Doty RL, Kennedy DW. Neuroimaging in patients with olfactory dysfunction. *AJR Am J Roentgenol*. Feb 1994;162(2):411-8. doi:10.2214/ajr.162.2.8310937

22. Pincus DJ, Armstrong MB, Thaller SR. Osteomyelitis of the craniofacial skeleton. *Semin Plast Surg*. 2009;23(2):73-79. doi:10.1055/s-0029-1214159

23. Koeller KK. Radiologic Features of Sinonasal Tumors. *Head Neck Pathol*. Mar 2016;10(1):1-12. doi:10.1007/s12105-016-0686-9

24. Haynes J, Arnold KR, Aguirre-Oskins C, Chandra S. Evaluation of neck masses in adults. *Am Fam Physician*. May 15 2015;91(10):698-706.

25. American Medical Society for Sports Medicine (AMSSM). Choosing Wisely: Avoid Performing Plain X-Rays in Instances of Facial Trauma. Accessed March 21, 2023.

https://www.sportsmedtoday.com/choosing-wisely:-avoid-performing-plain-xrays-in-instances-of-facial-trauma-va-129.htm

26. Sun JK, LeMay DR. Imaging of facial trauma. *Neuroimaging Clin N Am*. May 2002;12(2):295-309. doi:10.1016/s1052-5149(02)00002-3

27. American Academy of Family Physicians. Avoid performing plain x-rays in instances of facial trauma. Choosing Wisely Initiative ABIM Foundation. Accessed March 21, 2023.

https://www.aafp.org/pubs/afp/collections/choosing-wisely/205.html

28. Echo A, Troy JS, Hollier LH, Jr. Frontal sinus fractures. *Semin Plast Surg*. 2010;24(4):375-382. doi:10.1055/s-0030-1269766

29. American College of Radiology. ACR Appropriateness Criteria[®] Head Trauma. American College of Radiology (ACR). Updated 2020. Accessed January 29, 2023.

https://acsearch.acr.org/docs/69481/Narrative/

Sinus & Maxillofacial CT Limited or Localized Follow up Sinus CT



30. American College of Radiology. ACR Appropriateness Criteria[®] Major Blunt Trauma. American College of Radiology. Updated 2019. Accessed December 30, 2022. https://acsearch.acr.org/docs/3102405/Narrative/

31. Oh JW, Kim SH, Whang K. Traumatic Cerebrospinal Fluid Leak: Diagnosis and Management. *Korean J Neurotrauma*. Oct 2017;13(2):63-67. doi:10.13004/kjnt.2017.13.2.63

 Raju N, Ishwar P, Banerjee R. Role of multislice computed tomography and threedimensional rendering in the evaluation of maxillofacial injuries. Original Article. *Journal of Oral and Maxillofacial Radiology*. September 1, 2017 2017;5(3):67-73. doi:10.4103/jomr.jomr_25_17
 Vemuri NV, Karanam LSP, Manchikanti V, Dandamudi S, Puvvada SK, Vemuri VK. Imaging review of cerebrospinal fluid leaks. *Indian J Radiol Imaging*. Oct-Dec 2017;27(4):441-446. doi:10.4103/ijri.IJRI_380_16

34. Abdel Razek AAK, Mukherji S. Imaging of sialadenitis. *Neuroradiol J*. Jun 2017;30(3):205-215. doi:10.1177/1971400916682752

 Gadodia A, Bhalla AS, Sharma R, Thakar A, Parshad R. Bilateral parotid swelling: a radiological review. *Dentomaxillofac Radiol*. 2011;40(7):403-414. doi:10.1259/dmfr/17889378
 Kalia V, Kalra G, Kaur S, Kapoor R. CT Scan as an Essential Tool in Diagnosis of Nonradiopaque Sialoliths. *J Maxillofac Oral Surg*. Mar 2015;14(Suppl 1):240-4. doi:10.1007/s12663-012-0461-8

Terraz S, Poletti PA, Dulguerov P, et al. How reliable is sonography in the assessment of sialolithiasis? *AJR Am J Roentgenol*. Jul 2013;201(1):W104-9. doi:10.2214/ajr.12.9383
 Pakalniskis MG, Berg AD, Policeni BA, et al. The Many Faces of Granulomatosis With Polyangiitis: A Review of the Head and Neck Imaging Manifestations. *AJR Am J Roentgenol*. Dec 2015;205(6):W619-29. doi:10.2214/ajr.14.13864

39. Popovic KS, Kocar M. Imaging findings in bisphosphonate-induced osteonecrosis of the jaws. *Radiol Oncol*. Dec 2010;44(4):215-9. doi:10.2478/v10019-010-0032-x

40. Borges A, Casselman J. Imaging the trigeminal nerve. *Eur J Radiol*. May 2010;74(2):323-40. doi:10.1016/j.ejrad.2010.02.006

41. Han M, Kim HJ, Choi JW, Park DY, Han JG. Diagnostic usefulness of cone-beam computed tomography versus multi-detector computed tomography for sinonasal structure evaluation. *Laryngoscope Investig Otolaryngol*. Jun 2022;7(3):662-670. doi:10.1002/lio2.792

42. Bozdemir E, Gormez O, Yıldırım D, Aydogmus Erik A. Paranasal sinus pathoses on cone beam computed tomography. *J Istanb Univ Fac Dent*. 2016;50(1):27-34. doi:10.17096/jiufd.47796

43. American Academy of Otolaryngology - Head and Neck Surgery. Position Statement: Pointof-Care Imaging in Otolaryngology. Updated April 21, 2021. Accessed March 21, 2023.

https://www.entnet.org/resource/position-statement-point-of-care-imaging-in-otolaryngology/ 44. Al Abduwani J, ZilinSkiene L, Colley S, Ahmed S. Cone beam CT paranasal sinuses versus standard multidetector and low dose multidetector CT studies. *Am J Otolaryngol*. Jan-Feb 2016;37(1):59-64. doi:10.1016/j.amjoto.2015.08.002

45. Lohrmann C, Uhl M, Warnatz K, Kotter E, Ghanem N, Langer M. Sinonasal computed tomography in patients with Wegener's granulomatosis. *J Comput Assist Tomogr*. Jan-Feb 2006;30(1):122-5. doi:10.1097/01.rct.0000191134.67674.c6



46. Gerull S, Medinger M, Heim D, Passweg J, Stern M. Evaluation of the Pretransplantation Workup before Allogeneic Transplantation. *Biology of Blood and Marrow Transplantation*.
2014/11/01/2014;20(11):1852-1856. doi:https://doi.org/10.1016/j.bbmt.2014.06.029
47. Kaste SC, Kaufman RA, Sunkara A, et al. Routine pre- and post-hematopoietic stem cell transplant computed tomography of the abdomen for detecting invasive fungal infection has limited value. *Biol Blood Marrow Transplant*. Jun 2015;21(6):1132-5. doi:10.1016/j.bbmt.2015.02.023

48. Geyer M, Nilssen E. Evidence-based management of a patient with anosmia. *Clin Otolaryngol*. Oct 2008;33(5):466-9. doi:10.1111/j.1749-4486.2008.01819.x

49. Lechien JR, Chiesa-Estomba CM, De Siati DR, et al. Olfactory and gustatory dysfunctions as a clinical presentation of mild-to-moderate forms of the coronavirus disease (COVID-19): a multicenter European study. *Eur Arch Otorhinolaryngol*. Aug 2020;277(8):2251-2261. doi:10.1007/s00405-020-05965-1

50. Saniasiaya J, Islam MA, Abdullah B. Prevalence of Olfactory Dysfunction in Coronavirus Disease 2019 (COVID-19): A Meta-analysis of 27,492 Patients. *Laryngoscope*. Apr 2021;131(4):865-878. doi:10.1002/lary.29286

51. Phal PM, Myall RW, Assael LA, Weissman JL. Imaging findings of bisphosphonate-associated osteonecrosis of the jaws. *AJNR Am J Neuroradiol*. Jun-Jul 2007;28(6):1139-45. doi:10.3174/ajnr.A0518

52. Headache Classification Committee of the International Headache Society (IHS) The International Classification of Headache Disorders, 3rd edition. *Cephalalgia*. Jan 2018;38(1):1-211. doi:10.1177/0333102417738202

ADDITIONAL RESOURCES

1. Mantur M, Łukaszewicz-Zając M, Mroczko B, et al. Cerebrospinal fluid leakage--reliable diagnostic methods. *Clin Chim Acta*. May 12 2011;412(11-12):837-40. doi:10.1016/j.cca.2011.02.017

2. Moeller CW, Martin J, Welch KC. Sinonasal evaluation preceding hematopoietic transplantation. *Otolaryngol Head Neck Surg*. May 2011;144(5):796-801. doi:10.1177/0194599810395089



POLICY HISTORY

Date	Summary
May 2023	Updated references
	Updated background
	Added:
	 Nasal polyps as an indication for chronic recurrent sinusitis
	Cone Beam CT (CBCT)
	• Can be used in the evaluation of rhinosinusitis for the above-
	mentioned indications and for surgical planning/pre-operative
	evaluation in non-neoplastic indications. * Cone beam CT is not approvable in the evaluation of
	dentomaxillofacial imaging
	 Section on further evaluation of indeterminate or questionable
	findings on prior imaging
	General Information moved to beginning of guideline with added
	statement on clinical indications not addressed in this guideline
	Section on CSF rhinorrhea to characterize bony defect
	 Biologics such as dupilumab for chronic sinusitis with nasal
	polyposis
	Clarified:
	 Acute (<4weeks) or subacute (4-12 weeks) sinusitis (presumed
	infectious) - not responding to medical management including 2
	or more courses of antibiotics in the past 3 months
	When CT would be indicated for anosmia/dysosmia and removed
	when MRI is contraindicated
	• Serious facial injury with concern for fracture on exam (e.g. bony
	step off, ecchymosis, nasal deformity, depression, malocclusion)
	 Note: x-rays should be performed in isolated dental/mandibular injury
	 There should be a high suspicion of CSF leak or confirmatory CSF
	fluid laboratory testing (Beta-2 transferrin assay)
	Removed:
	When MRI is contraindicated or if bony involvement suspected
	from suspected sinonasal mass
	• Lesion seen on x-ray or other study – covered in new indication
March 2022	Reformatted and update references
	Reformatted and updated background
	Reformatted-structural abnormality, salivary gland, and trauma
	sections
	Clarified:



 Sialadenitis (infection and inflammation of the salivary glands) with indeterminate ultrasound, bilateral symptoms, or concern for abscess acute vs subacute sinusitis described medical management for acute (including 2 or more courses of antibiotics at least 5 days each course) and chronic sinusitis (includes nasal saline irrigation and/or topical intranasal steroids) Abscess
lded:
 Note: Imaging may be indicated in those predisposed to complications, including diabetes, immune-compromised state, or a history of facial trauma or surgery (Acute sinusitis) And is a surgical candidate- for chronic sinusitis and recurrent acute rhinosinusitis In chronic sinusitis, repeat imaging is not necessary unless clinical
 In chrome sindsitis, repeat imaging is not necessary diffess clinical signs or symptoms have changed. Indications for allergic rhinitis
-
emoved:
4 weeks of medical management for acute and chronic sinusitis



Reviewed / Approved by NIA Clinical Guideline Committee

Disclaimer: National Imaging Associates, Inc. (NIA) authorization policies do not constitute medical advice and are not intended to govern or otherwise influence the practice of medicine. These policies are not meant to supplant your normal procedures, evaluation, diagnosis, treatment and/or care plans for your patients. Your professional judgement must be exercised and followed in all respects with regard to the treatment and care of your patients. These policies apply to all Evolent Health LLC subsidiaries including, but not limited to, National Imaging Associates ("NIA"). The policies constitute only the reimbursement and coverage guidelines of NIA. Coverage for services varies for individual members in accordance with the terms and conditions of applicable Certificates of Coverage, Summary Plan Descriptions, or contracts with governing regulatory agencies. NIA reserves the right to review and update the guidelines at its sole discretion. Notice of such changes, if necessary, shall be provided in accordance with the terms and conditions of provider agreements and any applicable laws or regulations.





*National Imaging Associates, Inc.	
Clinical guidelines	Original Date: September 1997
NECK CT (Soft Tissue)	
CPT Codes: 70490, 70491, 70492	Last Revised Date: April 2023
Guideline Number: NIA_CG_008-1	Implementation Date: January 2024

GENERAL INFORMATION

- It is an expectation that all patients receive care/services from a licensed clinician. All appropriate supporting documentation, including recent pertinent office visit notes, laboratory data, and results of any special testing must be provided. If applicable: All prior relevant imaging results and the reason that alternative imaging cannot be performed must be included in the documentation submitted.
- Where a specific clinical indication is not directly addressed in this guideline, medical necessity
 determination will be made based on widely accepted standard of care criteria. These criteria
 are supported by evidence-based or peer-reviewed sources such as medical literature, societal
 guidelines and state/national recommendations.

INDICATIONS FOR NECK CT^{1, 2}

Suspected tumor or cancer

- Suspicious lesions in mouth or throat³
- Suspicious mass/tumor found on another imaging study and needing clarification¹
- Neck mass or lymphadenopathy (not parotid region and not thyroid region):
 - Present on physical exam and remains non-diagnostic after ultrasound is completed³
 - Mass or abnormality found on other imaging study and needing further evaluation
 - Increased risk for malignancy⁴ with one or more of the following findings⁵:
 - Fixation to adjacent tissues
 - Firm consistency
 - Size > 1.5 cm
 - Ulceration of overlying skin
 - Mass present ≥ two weeks (or uncertain duration) without significant fluctuation and not considered of infectious cause
 - History of cancer
 - Failed 2 weeks of treatment for suspected infectious adenopathy⁶

Page **1** of **9** Neck CT (Soft Tissue)

- Pediatric (\leq 18 years old) considerations⁷
 - Ultrasound should be inconclusive or suspicious unless there is a history of malignancy⁸

Note: For discrete cystic lesions of the neck, an ultrasound should be performed as initial imaging unless there is a high suspicion of malignancy

- Neck Mass (parotid region)¹
 - o Parotid mass found on other imaging study and needing further evaluation

Note: US is the initial imaging study of a parotid region mass to determine if the location is inside or outside the gland^{1, 9, 10}

- Neck Mass (thyroid region)²
 - Staging and monitoring for recurrence of known thyroid cancer²
 - To assess extent of thyroid tissue when other imaging suggests extension through the thoracic inlet into the mediastinum or concern for airway compression^{11, 12}

Note: US is the initial imaging study of a thyroid region mass. Biopsy is usually the next step. In the evaluation of known thyroid malignancy, CT is preferred over MRI since there is less respiratory motion artifact. Chest CT may be included for preoperative assessment in some cases.

Known or suspected deep space infections or abscesses of the pharynx or neck with signs or symptoms of infection¹³

Known tumor or cancer of skull base, tongue, larynx, nasopharynx, pharynx, or salivary glands¹⁴

- Initial staging³
- Restaging during treatment
- Areas difficult to visualize on follow-up examination
- Suspected recurrence or metastases based on symptoms or examination findings¹⁵
 - o New mass
 - Change in lymph nodes

Indication for combination studies for the initial pre-therapy staging of cancer, OR active monitoring for recurrence as clinically indicated OR evaluation of suspected metastases

• ≤ 5 concurrent studies to include CT or MRI of any of the following areas as appropriate depending on the cancer: Neck, Abdomen, Pelvis, Chest, Brain, Cervical Spine, Thoracic Spine or Lumbar Spine

Pre-operative/procedural evaluation

• Pre-operative evaluation for a planned surgery or procedure

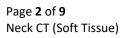



Post-operative/procedural evaluation (e.g., post neck dissection)

• A follow-up study may be needed to help evaluate a patient's progress after treatment, procedure, intervention, or surgery. Documentation requires a medical reason that clearly indicates why additional imaging is needed for the type and area(s) requested.

Further evaluation of indeterminate findings on prior imaging (unless follow up is otherwise specified within the guideline):

- For initial evaluation of an inconclusive finding on a prior imaging report that requires further clarification
- One follow-up exam of a prior indeterminate MR/CT finding to ensure no suspicious interval change has occurred. (No further surveillance unless specified as highly suspicious or change was found on last follow-up exam)

Other indications for a Neck CT

- Sialadenitis (infection and inflammation of the salivary glands) with indeterminate ultrasound, bilateral symptoms or concern for abscess¹⁶
- Suspected or known salivary gland stones ^{10, 16-19}
- To assess for foreign body when radiograph is inconclusive or negative²⁰
- Vocal cord lesions or vocal cord paralysis²¹
- For evaluation of tracheal stenosis^{22, 23}
- Dysphagia after appropriate work up including endoscopy and fluoroscopic studies (modified barium swallow, or biphasic Esophogram)^{24, 25}
- Unexplained throat pain for more than 2 weeks when ordered by a specialist with all of the following²⁶⁻²⁸
 - Complete otolaryngologic exam and laryngoscopy
 - No signs of infection
 - Evaluation for and failed treatment of laryngopharyngeal reflux
 - Risk factor for malignancy, i.e., tobacco use, alcohol use, dysphagia, weight loss
 OR age older than 50 years
- Unexplained ear pain when ordered by a specialist and MRI is contraindicated with all of the following²⁹
 - Otoscopic exam, nasolaryngoscopy, lab evaluation (ESR, CBC) AND
 - Risk factor for malignancy, i.e., tobacco use, alcohol use, dysphagia, weight loss
 OR age older than 50 years
- Diagnosed primary hyperparathyroidism when surgery is planned³⁰
 - Previous nondiagnostic ultrasound or nuclear medicine scan³¹
- Bell's palsy/hemifacial spasm, if MRI is contraindicated or cannot be performed (for evaluation of the extracranial nerve course)



- If atypical signs, slow resolution beyond three weeks, no improvement at four months, or facial twitching/spasms prior to onset³²
- Objective cranial nerve palsy (CN IX-XII) if MRI is contraindicated or cannot be performed (for evaluation of the extracranial nerve course)^{33, 34}

BACKGROUND

High resolution CT can visualize both normal and pathologic anatomy of the neck. It is used in the evaluation of neck soft tissue masses, abscesses, and lymphadenopathy. For neck tumors, it defines the extent of the primary tumor and identifies lymph node spread. CT provides details about the larynx and cervical trachea and its pathology. Additional information regarding airway pathology is provided by three-dimensional images created from the CT dataset. Neck CT can also accurately depict and characterize tracheal stenoses.

With the rise of human papillomavirus-related oral, pharyngeal, and laryngeal cancers in adults, contrast-enhanced neck CT has become more important for the evaluation of a neck mass, deemed at risk for malignancy, surpassing ultrasound for the initial evaluation in many cases. The American Academy of Otolaryngology-Head and Neck Surgery recently issued strong recommendations for neck CT or MRI, emphasizing the importance of a timely diagnosis.⁵

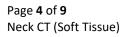



REFERENCES

1. American College of Radiology. ACR Appropriateness Criteria[®] Neck Mass/Adenopathy. American College of Radiology. Updated 2018. Accessed January 22, 2023.

https://acsearch.acr.org/docs/69504/Narrative/

2. American College of Radiology. ACR Appropriateness Criteria[®] Thyroid Disease. American College of Radiology. Updated 2018. Accessed January 22, 2023.

https://acsearch.acr.org/docs/3102386/Narrative/

3. Kuno H, Onaya H, Fujii S, Ojiri H, Otani K, Satake M. Primary staging of laryngeal and hypopharyngeal cancer: CT, MR imaging and dual-energy CT. *Eur J Radiol*. Jan 2014;83(1):e23-35. doi:10.1016/j.ejrad.2013.10.022

4. Aulino JM, Kirsch CFE, Burns J, et al. ACR Appropriateness Criteria([®]) Neck Mass-Adenopathy. J Am Coll Radiol. May 2019;16(5s):S150-s160. doi:10.1016/j.jacr.2019.02.025

5. Pynnonen MA, Gillespie MB, Roman B, et al. Clinical Practice Guideline: Evaluation of the Neck Mass in Adults. *Otolaryngol Head Neck Surg*. Sep 2017;157(2_suppl):S1-s30. doi:10.1177/0194599817722550

6. Haynes J, Arnold KR, Aguirre-Oskins C, Chandra S. Evaluation of neck masses in adults. *Am Fam Physician*. May 15 2015;91(10):698-706.

7. Wai KC, Wang TJ, Lee E, Rosbe KW. Management of Persistent Pediatric Cervical Lymphadenopathy. *Archives of Otorhinolaryngology-Head & Neck Surgery (AOHNS)*. 2020;4(1):1. doi:10.24983/scitemed.aohns.2020.00121

8. Brown RE, Harave S. Diagnostic imaging of benign and malignant neck masses in children-a pictorial review. *Quant Imaging Med Surg*. Oct 2016;6(5):591-604.

doi:10.21037/qims.2016.10.10

9. Burke CJ, Thomas RH, Howlett D. Imaging the major salivary glands. *Br J Oral Maxillofac Surg*. Jun 2011;49(4):261-9. doi:10.1016/j.bjoms.2010.03.002

10. Cicero G, D'Angelo T, Racchiusa S, et al. Cross-sectional Imaging of Parotid Gland Nodules: A Brief Practical Guide. *J Clin Imaging Sci.* 2018;8:14. doi:10.4103/jcis.JCIS_8_18

11. Gharib H, Papini E, Garber JR, et al. AMERICAN ASSOCIATION OF CLINICAL ENDOCRINOLOGISTS, AMERICAN COLLEGE OF ENDOCRINOLOGY, AND ASSOCIAZIONE MEDICI ENDOCRINOLOGI MEDICAL GUIDELINES FOR CLINICAL PRACTICE FOR THE DIAGNOSIS AND MANAGEMENT OF THYROID NODULES--2016 UPDATE. *Endocr Pract*. May 2016;22(5):622-39. doi:10.4158/ep161208.Gl

12. Lin YS, Wu HY, Lee CW, Hsu CC, Chao TC, Yu MC. Surgical management of substernal goitres at a tertiary referral centre: A retrospective cohort study of 2,104 patients. *Int J Surg*. Mar 2016;27:46-52. doi:10.1016/j.ijsu.2016.01.032

13. Kauffmann P, Cordesmeyer R, Tröltzsch M, Sömmer C, Laskawi R. Deep neck infections: A single-center analysis of 63 cases. *Med Oral Patol Oral Cir Bucal*. Sep 1 2017;22(5):e536-e541. doi:10.4317/medoral.21799

14. NCCN Clinical Practice Guidelines in Oncology (NCCN Guidelines): Head and Neck Cancers Version 1.2023. National Comprehensive Cancer Network (NCCN). Updated December 20,



2022. Accessed March 24, 2023. https://www.nccn.org/professionals/physician_gls/pdf/head-and-neck.pdf

15. Tshering Vogel DW, Thoeny HC. Cross-sectional imaging in cancers of the head and neck: how we review and report. *Cancer Imaging*. Aug 3 2016;16(1):20. doi:10.1186/s40644-016-0075-3

16. Abdel Razek AAK, Mukherji S. Imaging of sialadenitis. *Neuroradiol J*. Jun 2017;30(3):205-215. doi:10.1177/1971400916682752

 Gadodia A, Bhalla AS, Sharma R, Thakar A, Parshad R. Bilateral parotid swelling: a radiological review. *Dentomaxillofac Radiol*. 2011;40(7):403-414. doi:10.1259/dmfr/17889378
 Kalia V, Kalra G, Kaur S, Kapoor R. CT Scan as an Essential Tool in Diagnosis of Nonradiopaque Sialoliths. *J Maxillofac Oral Surg*. Mar 2015;14(Suppl 1):240-4. doi:10.1007/s12663-012-0461-8

19. Terraz S, Poletti PA, Dulguerov P, et al. How reliable is sonography in the assessment of sialolithiasis? *AJR Am J Roentgenol*. Jul 2013;201(1):W104-9. doi:10.2214/ajr.12.9383

20. Guelfguat M, Kaplinskiy V, Reddy SH, DiPoce J. Clinical guidelines for imaging and reporting ingested foreign bodies. *AJR Am J Roentgenol*. Jul 2014;203(1):37-53. doi:10.2214/ajr.13.12185 21. Dankbaar JW, Pameijer FA. Vocal cord paralysis: anatomy, imaging and pathology. *Insights Imaging*. Dec 2014;5(6):743-51. doi:10.1007/s13244-014-0364-y

22. Chung JH, Kanne JP, Gilman MD. CT of diffuse tracheal diseases. *AJR Am J Roentgenol*. Mar 2011;196(3):W240-6. doi:10.2214/ajr.09.4146

23. Heidinger BH, Occhipinti M, Eisenberg RL, Bankier AA. Imaging of Large Airways Disorders. *AJR Am J Roentgenol*. Jul 2015;205(1):41-56. doi:10.2214/ajr.14.13857

24. American College of Radiology. ACR Appropriateness Criteria[®] Dysphagia. American College of Radiology. Updated 2018. Accessed January 22, 2023.

https://acsearch.acr.org/docs/69471/Narrative/

25. Pasha SF, Acosta RD, Chandrasekhara V, et al. The role of endoscopy in the evaluation and management of dysphagia. *Gastrointest Endosc*. Feb 2014;79(2):191-201. doi:10.1016/j.gie.2013.07.042

26. Feierabend RH, Shahram MN. Hoarseness in adults. *Am Fam Physician*. Aug 15 2009;80(4):363-70.

27. Jones D, Prowse S. Globus pharyngeus: an update for general practice. *Br J Gen Pract*. Oct 2015;65(639):554-5. doi:10.3399/bjgp15X687193

28. Shephard EA, Parkinson MA, Hamilton WT. Recognising laryngeal cancer in primary care: a large case-control study using electronic records. *Br J Gen Pract*. Feb 2019;69(679):e127-e133. doi:10.3399/bjgp19X700997

29. Earwood JS, Rogers TS, Rathjen NA. Ear Pain: Diagnosing Common and Uncommon Causes. *Am Fam Physician*. Jan 1 2018;97(1):20-27.

30. Piciucchi S, Barone D, Gavelli G, Dubini A, Oboldi D, Matteuci F. Primary hyperparathyroidism: imaging to pathology. *J Clin Imaging Sci*. 2012;2:59. doi:10.4103/2156-7514.102053

31. Tian Y, Tanny ST, Einsiedel P, et al. Four-Dimensional Computed Tomography: Clinical Impact for Patients with Primary Hyperparathyroidism. *Ann Surg Oncol*. Jan 2018;25(1):117-121. doi:10.1245/s10434-017-6115-9

32. Quesnel AM, Lindsay RW, Hadlock TA. When the bell tolls on Bell's palsy: finding occult malignancy in acute-onset facial paralysis. *Am J Otolaryngol*. Sep-Oct 2010;31(5):339-42. doi:10.1016/j.amjoto.2009.04.003

33. Mumtaz S, Jensen MB. Facial neuropathy with imaging enhancement of the facial nerve: a case report. *Future Neurol*. Nov 1 2014;9(6):571-576. doi:10.2217/fnl.14.55

34. American College of Radiology. ACR Appropriateness Criteria[®] Cranial Neuropathy. American College of Radiology (ACR). Updated 2022. Accessed January 22, 2023. https://acsearch.acr.org/docs/69509/Narrative/

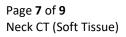

NA

POLICY HISTORY

Date	Summary
April 2023	Updated references
	Removed additional resources
	Added:
	Section on further evaluation of indeterminate or questionable
	findings on prior imaging
	General Information moved to beginning of guideline with added
	statement on clinical indications not addressed in this guideline
March 2022 Reformatted indications	
	Clarified:
	Thyroid imaging
	Abscess
	 Suspected or known salivary gland stones
	Added: Sialadenitis (infection and inflammation of the salivary glands)
	with indeterminate ultrasound, bilateral symptoms, or concern for
	abscess



Reviewed / Approved by NIA Clinical Guideline Committee

Disclaimer: National Imaging Associates, Inc. (NIA) authorization policies do not constitute medical advice and are not intended to govern or otherwise influence the practice of medicine. These policies are not meant to supplant your normal procedures, evaluation, diagnosis, treatment and/or care plans for your patients. Your professional judgement must be exercised and followed in all respects with regard to the treatment and care of your patients. These policies apply to all Evolent Health LLC subsidiaries including, but not limited to, National Imaging Associates ("NIA"). The policies constitute only the reimbursement and coverage guidelines of NIA. Coverage for services varies for individual members in accordance with the terms and conditions of applicable Certificates of Coverage, Summary Plan Descriptions, or contracts with governing regulatory agencies. NIA reserves the right to review and update the guidelines at its sole discretion. Notice of such changes, if necessary, shall be provided in accordance with the terms and conditions of provider agreements and any applicable laws or regulations.





*National Imaging Associates, Inc.	
Clinical guidelines	Original Date: September 1997
BRAIN (HEAD) CTA	
CPT Codes: 70496	Last Revised Date: May 2023
Guideline Number: NIA_CG_004-1	Implementation Date: January 2024

GENERAL INFORMATION

- It is an expectation that all patients receive care/services from a licensed clinician. All appropriate supporting documentation, including recent pertinent office visit notes, laboratory data, and results of any special testing must be provided. If applicable: All prior relevant imaging results and the reason that alternative imaging cannot be performed must be included in the documentation submitted.
- Where a specific clinical indication is not directly addressed in this guideline, medical necessity
 determination will be made based on widely accepted standard of care criteria. These criteria
 are supported by evidence-based or peer-reviewed sources such as medical literature, societal
 guidelines and state/national recommendations.

INDICATIONS FOR BRAIN CTA

Brain CT/CTA are not approvable simultaneously unless they meet the criteria described below in the Indications for Brain CT/Brain CTA combination studies section. If there is a combination request* for an overlapping body part, either requested at the same time or sequentially (within the past 3 months) the results of the prior study should be:

- Inconclusive or show a need for additional or follow up imaging evaluation OR
- The office notes should clearly document an indication why overlapping imaging is needed and how it will change management for the patient.

(*Unless approvable in the combination section as noted in the guidelines)

Patients with claustrophobia, limited ability to cooperate, an implanted device or in an urgent scenario may be better suited for CTA; whereas those with renal disease or iodine contrast allergy should have MRA.¹

For evaluation of suspected intracranial vascular disease^{2, 3}

Aneurysm screening

Page **1** of **16** Brain (Head) CTA • Screening for intracranial aneurysm if two or more first-degree family members (parent, brother, sister, or child) of intracranial aneurysm

Note: Repeat study is recommended every 5 years⁴

- For one first degree relative with aneurysm, asymptomatic screening is not indicated - would require a neurological sign or symptom supporting clinical concern for aneurysm⁵⁻⁷
- Screening for aneurysm in polycystic kidney disease (in adults), Loeys-Dietz syndrome[‡], fibromuscular dysplasia, spontaneous coronary arteries dissection (SCAD), or known aortic coarctation (after age 10)⁸⁻¹⁴

[‡]For Loeys-Dietz, imaging should be repeated at least every two years

Vascular abnormalities

- Suspected vascular malformation (arteriovenous malformation (AVM) or dural arteriovenous fistula) in patient with previous or indeterminate imaging study
- Thunderclap headache with continued concern for underlying vascular abnormality (i.e., aneurysm or reversible cerebral vasoconstriction syndrome) after initial negative brain imaging.¹⁵⁻¹⁸

Note: Negative brain CT < 6 hours after headache onset excludes subarachnoid hemorrhage in neurologically intact patients¹⁵ MRI lacks sensitivity in excluding subarachnoid hemorrhage less than 24 hours after headache onset.^{16, 19}

- Headache associated with exercise, exertion, Valsalva or sexual activity¹⁶
- Isolated third nerve palsy (oculomotor) with pupil involvement to evaluate for aneurysm¹⁷
- Pulsatile tinnitus to identify a suspected arterial vascular etiology^{18, 20}

Note: MRI is the study of choice for detecting low flow malformations (see background)²¹⁻²³

Cerebrovascular Disease

Ischemic

- Recent ischemic stroke or transient ischemic attack (See <u>background section</u>)^{24, 25}
 Note: For remote strokes with no prior vascular imaging, imaging can be considered based on location/type of stroke and documented potential to change management
- Known or suspected vertebrobasilar insufficiency (VBI) in patients with symptoms such as dizziness, vertigo, headaches, diplopia, blindness, vomiting, ataxia, weakness in both sides of the body, or abnormal speech^{4, 26, 27}

Hemorrhagic

• Known subarachnoid hemorrhage (SAH)²⁸

Page **2** of **16** Brain (Head) CTA

*National Imaging Associates, Inc. (NIA) is a subsidiary of Evolent Health LLC. © 1997-2024 National Imaging Associates, Inc., All Rights Reserved.



• Known cerebral intraparenchymal hemorrhage with concern for underlying vascular abnormality

Venous and MRV is contraindicated or cannot be performed²⁹- <u>CTV**</u>

- Suspected venous thrombosis (dural sinus thrombosis)^{30, 31}
- Distinguishing benign intracranial hypertension (pseudotumor cerebri) from dural sinus thrombosis^{32, 33}

Sickle cells disease (ischemic and/or hemorrhagic) and MRA is contraindicated or cannot be performed³⁴

- Neurological signs or symptoms in sickle cell disease
- Stroke risk in sickle cell patients (2 16 years of age) with a transcranial doppler velocity > 200

Vasculitis with initial laboratory workup (such as ESR, CRP, serology)³⁵

- Suspected secondary CNS vasculitis based on neurological signs or symptoms in the setting of an underlying systemic disease with abnormal inflammatory markers or autoimmune antibodies
- Suspected primary CNS vasculitis based on neurological signs and symptoms with completed infectious/inflammatory lab work-up^{36, 37}

Other intracranial vascular disease

- Suspected Moyamoya disease^{38, 39}
- Suspected reversible cerebral vasoconstriction syndrome⁴⁰
- Giant cell arteritis with suspected intracranial involvement⁴¹

For evaluation of known intracranial vascular disease^{2, 3}

- Known intracranial aneurysm, treated aneurysm, or known vascular malformation (i.e., AVM or dural arteriovenous fistula)
- Known vertebrobasilar insufficiency with new or worsening signs or symptoms (VBI)^{26, 27}
- Known vasculitis, reversible cerebral vasoconstriction syndrome or Moyamoya disease^{36, 38-40}

Pre-operative/procedural evaluation for brain/skull surgery

• Pre-operative evaluation for a planned surgery or procedure

Post-operative/procedural evaluation^{42, 43}



• A follow-up study may be needed to help evaluate a patient's progress after treatment, procedure, intervention, or surgery. Documentation requires a medical reason that clearly indicates why additional imaging is needed for the type and area(s) requested.

Other Indications

Further evaluation of indeterminate findings on prior imaging (unless follow up is otherwise specified within the guideline):

- For initial evaluation of an inconclusive finding on a prior imaging report that requires further clarification
- One follow-up exam of a prior indeterminate MR/CT finding to ensure no suspicious interval change has occurred. (No further surveillance unless specified as highly suspicious or change was found on last follow-up exam.)

Indications for Brain CTA/Neck CTA combination studies

Recent ischemic stroke or transient ischemic attack²⁴ (see <u>background</u>)

Note: For remote strokes with no prior vascular imaging, imaging can be considered based on location/type of stroke and documented potential to change management

- Known or suspected vertebrobasilar insufficiency (VBI) in patients with symptoms such as dizziness, vertigo, headaches, diplopia, blindness, vomiting, ataxia, weakness in both sides of the body, or abnormal speech^{26, 27}
- Suspected carotid or vertebral artery dissection; secondary to trauma or spontaneous due to weakness of vessel wall^{44, 45}
- Follow-up of known carotid or vertebral artery dissection within 3-6 months for evaluation of recanalization and/or to guide anticoagulation treatment⁴⁶⁻⁴⁸
- Asymptomatic patients with an abnormal ultrasound of the neck or carotid duplex imaging (e.g., carotid stenosis ≥ 70%, technically limited study, aberrant direction of flow in the carotid or vertebral arteries) and patient is surgery or angioplasty candidate⁴⁹⁻⁵¹
- Symptomatic patients with an abnormal ultrasound of the neck or carotid duplex imaging (e.g., carotid stenosis ≥ 50%, technically limited study, aberrant direction of flow in the carotid or vertebral arteries) and patient is surgery or angioplasty candidate^{49, 52}
- Pulsatile tinnitus to identify a suspected arterial vascular etiology^{18, 20}

Indications for Brain CT/Brain CTA combination studies^{2, 3}

- Recent ischemic stroke or transient ischemic attack (TIA) when MRI is contraindicated or cannot be performed
- Acute, sudden onset of headache with personal history of a vascular abnormality or first-degree family history of aneurysm

Page **4** of **16** Brain (Head) CTA

- Headache associated with exercise, exertion, Valsalva or sexual activity when MRI is contraindicated or cannot be performed¹⁶
- Suspected venous thrombosis (dural sinus thrombosis) and MRI is contraindicated or cannot be performed – <u>CT/CTV</u>**
- Neurological signs or symptoms in sickle cell patients when MRI is contraindicated or cannot be performed
- High stroke risk in sickle cell patients (2 16 years of age) with a transcranial doppler velocity > 200 when MRI is contraindicated or cannot be performed

Indications for Brain CT/Brain CTA/Neck CTA combination studies

- Recent ischemic stroke or transient ischemic attack (TIA)^{2, 3} when MRI is contraindicated or cannot be performed
- Approved indications as noted above and being performed in high-risk populations (in whom MRI is contraindicated or cannot be performed) and will need anesthesia for the procedure and there is a suspicion of concurrent intracranial pathology

***Note**: CTA and MRA are generally comparable noninvasive imaging alternatives each with their own advantages and disadvantages. Brain MRI can be combined with Brain CTA/Neck CTA.

BACKGROUND

Computed tomography angiography (CTA) is recognized as a valuable diagnostic tool for the management of patients with cerebrovascular disease. With its three-dimensional reconstructions, CTA can simultaneously demonstrate the bony skull base and its related vasculature. CTA use of ionizing radiation and an iodine-based intravascular contrast medium is a disadvantage when compared to magnetic resonance angiography (MRA), but it is quicker and requires less patient cooperation than MRA. CTA is much less invasive than catheter angiography which involves injecting contrast material into an artery.

CTA for Evaluation of Aneurysm – CTA is useful in the detection of cerebral aneurysms. The sensitivity of CTA to detect cerebral aneurysms ≤ 5 mm is higher than that with digital subtraction angiography (DSA). Most aneurysms missed with CTA are ≤ 3 mm. Aneurysms in the region of the anterior clinoid process may extend into the subarachnoid space where they carry the threat of hemorrhage. CTA can help delineate the borders of the aneurysm in relation to the subarachnoid space and may help detect acute ruptured aneurysms. It may be used in the selection of patients for surgical or endovascular treatment of ruptured intracranial aneurysms.

CTA for Screening of Patients with first-degree relative (parent, brother, sister or child) who have a history of aneurysm – Data has suggested that individuals with a parent, brother, sister, or child harboring an intracranial aneurysm are at increased risk of aneurysms. It is likely that multiple genetic and environmental risk factors contribute to the increased risk.

Page **5** of **16** Brain (Head) CTA



CTA and PCKD

Screening imaging every 5 years, and annual follow-up imaging in patients in with a known intracranial aneurysm is recommended. The current literature recommends initial screening by the age of 30 years and earlier if there is a strong family history of intracranial aneurysm. Screening is generally not recommended is the pediatric population (less than 18 years). No upper age limit for screening patients with ADPKD has been recommended.

CTA for evaluation of Arteriovenous Malformation (AVM) – A good correlation has been found between catheter angiography and CTA in the detection of arteriovenous malformations. CTA allows calculation of the volume of an AVM nidus and identifies and quantifies embolic material within it. CTA may be used for characterization and stereotactic localization before surgical resection or radiosurgical treatment of arteriovenous malformations.

CTA and non-aneurysmal vascular malformations – Non-aneurysmal vascular malformations can be divided in low flow vascular malformations and high flow vascular malformations. Low flow vascular malformations include dural venous anomalies (DVA), cavernomas, and capillary telangiectasias. High flow vascular malformations include AVM and dural arteriovenous fistulas (dAVF). For low flow malformations, MRI is the study of choice. There is limited medical literature to support vascular imagining (CTA or MRA). CTA plays a limited role in the assessment of cavernoma but may be used to demonstrate a DVA. MRA is not usually helpful in the assessment of cavernoma, capillary telangiectasia, and DVA. Vascular imaging is indicated in high flow vascular malformations.^{2, 3, 23}

MRA vs CTA for CVA – Preferred vascular imaging of the head and neck includes non-contrast head MRA and contrast-enhanced neck MRA. MRA may not be able to be performed in patients with claustrophobia, morbid obesity, or implanted device, but it can be useful in patients with renal failure or contrast allergies. In patients with high radiation exposure, MRA as an alternative should be considered. For acute stroke, CTA is preferred after CT (to rule of hemorrhage) and to look for thrombus/possible intervention that is time-sensitive.⁵³

CTA and recent stroke or transient ischemic attack – A stroke or central nervous system infarction is defined as "brain, spinal cord, or retinal cell death attributable to ischemia, based on neuropathological, neuroimaging, and/or clinical evidence of permanent injury. ... Ischemic stroke specifically refers to central nervous system infarction accompanied by overt symptoms, whereas silent infarction causes no known symptoms".⁵⁴ If imaging or pathology is not available, a clinical stroke is diagnosed by symptoms persisting for more than 24 hours. Ischemic stroke can be further classified by the type and location of ischemia and the presumed etiology of the brain injury. These include large-artery atherosclerotic occlusion (extracranial or intracranial), cardiac embolism, small-vessel disease and less commonly dissection, hypercoagulable states, sickle cell disease and undetermined causes.⁵⁵ TIAs in contrast, "are a brief episode of neurological dysfunction caused by focal brain or retinal ischemia, with clinical symptoms typically lasting less than one hour, and without evidence of acute infarction

Page **6** of **16** Brain (Head) CTA



imaging".⁵⁶ On average, the annual risk of future ischemic stroke after a TIA or initial ischemic stroke is 3–4%, with an incidence as high as 11% over the next 7 days and 24–29% over the following 5 years. This has significantly decreased in the last half century due to advances in secondary prevention.⁵⁷

When revascularization therapy is not indicated or available in patients with an ischemic stroke or TIA, the focus of the work-up is on secondary prevention. This includes noninvasive vascular imaging to identify the underlying etiology, assess immediate complications and risk of future stroke. The majority of stroke evaluations take place in the inpatient setting. Admitting TIA patients is reasonable if they present within 72 hours and have an ABCD (2) score \geq 3, indicating high risk of early recurrence, or the evaluation cannot be rapidly completed on an outpatient basis.⁵⁶ Minimally, both stroke and TIA should have an evaluation for high-risk modifiable factors such as carotid stenosis atrial fibrillation as the cause of ischemic symptoms.⁵⁵ Diagnostic recommendations include neuroimaging evaluation as soon as possible, preferably with magnetic resonance imaging, including DWI; noninvasive imaging of the extracranial vessels should be performed, and noninvasive imaging of intracranial vessels is reasonable.²⁵

Patients with a history of stroke and recent work-up with new signs or symptoms indicating progression or complications of the initial CVA should have repeat brain imaging as an initial study. Patients with remote or silent strokes discovered on imaging should be evaluated for high-risk modifiable risk factors based on the location and type of the presumed etiology of the brain injury.

CTA for Evaluation of Vertebrobasilar Insufficiency (VBI) – Multidetector CT angiography (MDCTA) may be used in the evaluation of vertebral artery pathologies. The correlation between MDCTA and color Doppler sonography is moderate. CTA is used for minimally invasive follow-up after intracranial stenting for VBI. It enables visualization of the patency of the stent lumen and provides additional information about all brain arteries and the brain parenchyma.

CTA and Intracerebral Hemorrhage – CTA is useful as a screening tool for an underlying vascular abnormality in the evaluation of spontaneous intracerebral hemorrhage (ICH). Etiologies of spontaneous ICH include tumor, vascular malformation, aneurysm, hypertensive arteriopathy, cerebral amyloid angiopathy, venous thrombosis, vasculitis, RCVS, drug-induced vasospasm, venous sinus thrombosis, Moyamoya disease, anticoagulant use and hemorrhagic transformation of an ischemic infarct. History can help point to a specific etiology. Possible risk factors for the presence of underlying vascular abnormalities include age younger than 65, female, lobar or intraventricular location, and the absence of hypertension or impaired coagulation.⁵⁸

CTV and Central Venous Thrombosis** – a CT Venogram is indicated for the evaluation of a central venous thrombosis/dural sinus thrombosis. The most frequent presentations are isolated headache, intracranial hypertension syndrome, seizures, focal neurological deficits, and



*National Imaging Associates, Inc. (NIA) is a subsidiary of Evolent Health LLC. © 1997-2024 National Imaging Associates, Inc., All Rights Reserved. encephalopathy. Risk factors are hypercoagulable states inducing genetic prothrombotic conditions, antiphospholipid syndrome and other acquired prothrombotic diseases, such as cancer, oral contraceptives, pregnancy, puerperium (6 weeks postpartum), infections, and trauma. Since venous thrombosis can cause SAH, infarctions, and hemorrhage, parenchymal imaging with MRI/CT is also appropriate.^{29, 59-61}

CTA and dissection- Craniocervical dissections can be spontaneous or traumatic. Patients with blunt head or neck trauma who meet Denver Screening criteria should be assessed for cerebrovascular injury (although about 20% will not meet criteria). The criteria include: focal or lateralizing neurological deficits (not explained by head CT), infarct on head CT, face, basilar skull, or cervical spine fractures, cervical hematomas that are not expanding, Glasgow coma score less than 8 without CT findings, massive epistaxis, cervical bruit or thrill.^{44, 62-64} Spontaneous dissection presents with headache, neck pain with neurological signs or symptoms. There is often minor trauma or precipitating factor (i.e., exercise, neck manipulation). Dissection is thought to occur due to weakness of the vessel wall, and there may be an underlying connective tissue disorder. Dissection of the extracranial vessels can extend intracranially and/or lead to thrombus which can migrate into the intracranial circulation causing ischemia. Therefore, vascular imaging of the head and neck is warranted.^{45, 65}



REFERENCES

1. Chen X, Liu Y, Tong H, et al. Meta-analysis of computed tomography angiography versus magnetic resonance angiography for intracranial aneurysm. *Medicine (Baltimore)*. May 2018;97(20):e10771. doi:10.1097/md.000000000010771

 Robertson RL, Palasis S, Rivkin MJ, et al. ACR Appropriateness Criteria[®] Cerebrovascular Disease-Child. *J Am Coll Radiol*. May 2020;17(5s):S36-s54. doi:10.1016/j.jacr.2020.01.036
 Salmela MB, Mortazavi S, Jagadeesan BD, et al. ACR Appropriateness Criteria([®])

Cerebrovascular Disease. *J Am Coll Radiol*. May 2017;14(5s):S34-s61. doi:10.1016/j.jacr.2017.01.051

4. Chalouhi N, Chitale R, Jabbour P, et al. The case for family screening for intracranial aneurysms. *Neurosurg Focus*. Dec 2011;31(6):E8. doi:10.3171/2011.9.Focus11210

5. Rinkel GJ, Ruigrok YM. Preventive screening for intracranial aneurysms. *Int J Stroke*. Jan 2022;17(1):30-36. doi:10.1177/17474930211024584

6. Risks and benefits of screening for intracranial aneurysms in first-degree relatives of patients with sporadic subarachnoid hemorrhage. *N Engl J Med*. Oct 28 1999;341(18):1344-50. doi:10.1056/nejm199910283411803

7. Brown RD, Jr., Huston J, Hornung R, et al. Screening for brain aneurysm in the Familial Intracranial Aneurysm study: frequency and predictors of lesion detection. *J Neurosurg*. Jun 2008;108(6):1132-8. doi:10.3171/jns/2008/108/6/1132

8. Hayes SN, Kim ESH, Saw J, et al. Spontaneous Coronary Artery Dissection: Current State of the Science: A Scientific Statement From the American Heart Association. *Circulation*. May 8 2018;137(19):e523-e557. doi:10.1161/cir.0000000000000564

9. Hitchcock E, Gibson WT. A Review of the Genetics of Intracranial Berry Aneurysms and Implications for Genetic Counseling. *J Genet Couns*. Feb 2017;26(1):21-31. doi:10.1007/s10897-016-0029-8

Jung WS, Kim JH, Ahn SJ, et al. Prevalence of Intracranial Aneurysms in Patients with Aortic Dissection. *AJNR Am J Neuroradiol*. Nov 2017;38(11):2089-2093. doi:10.3174/ajnr.A5359
 Egbe AC, Padang R, Brown RD, et al. Prevalence and predictors of intracranial aneurysms in

patients with bicuspid aortic valve. *Heart*. Oct 2017;103(19):1508-1514. doi:10.1136/heartjnl-2016-311076

12. Rouchaud A, Brandt MD, Rydberg AM, et al. Prevalence of Intracranial Aneurysms in Patients with Aortic Aneurysms. *AJNR Am J Neuroradiol*. Sep 2016;37(9):1664-8. doi:10.3174/ajnr.A4827

13. Malhotra A, Wu X, Matouk CC, Forman HP, Gandhi D, Sanelli P. MR Angiography Screening and Surveillance for Intracranial Aneurysms in Autosomal Dominant Polycystic Kidney Disease: A Cost-effectiveness Analysis. *Radiology*. May 2019;291(2):400-408. doi:10.1148/radiol.2019181399

14. Flahault A, Joly D. Screening for Intracranial Aneurysms in Patients with Autosomal Dominant Polycystic Kidney Disease. *Clin J Am Soc Nephrol*. Aug 7 2019;14(8):1242-1244. doi:10.2215/cjn.02100219



15. Chen CY, Fuh JL. Evaluating thunderclap headache. *Curr Opin Neurol*. Jun 1 2021;34(3):356-362. doi:10.1097/wco.000000000000917

16. Headache Classification Committee of the International Headache Society (IHS) The International Classification of Headache Disorders, 3rd edition. *Cephalalgia*. Jan 2018;38(1):1-211. doi:10.1177/0333102417738202

17. Pula JH, Kwan K, Yuen CA, Kattah JC. Update on the evaluation of transient vision loss. *Clin Ophthalmol*. 2016;10:297-303. doi:10.2147/opth.S94971

 Hofmann E, Behr R, Neumann-Haefelin T, Schwager K. Pulsatile tinnitus: imaging and differential diagnosis. *Dtsch Arztebl Int*. Jun 2013;110(26):451-8. doi:10.3238/arztebl.2013.0451
 Marcolini E, Hine J. Approach to the Diagnosis and Management of Subarachnoid Hemorrhage. *West J Emerg Med*. Mar 2019;20(2):203-211. doi:10.5811/westjem.2019.1.37352
 Pegge SAH, Steens SCA, Kunst HPM, Meijer FJA. Pulsatile Tinnitus: Differential Diagnosis and Radiological Work-Up. *Curr Radiol Rep*. 2017;5(1):5. doi:10.1007/s40134-017-0199-7

21. Morrison L, Akers A. Cerebral Cavernous Malformation, Familial. University of Washington, . Updated August 4, 2016. Accessed January 29, 2023.

https://www.ncbi.nlm.nih.gov/books/NBK1293/

22. Zyck S, Gould GC. Cavernous Venous Malformation. StatPearls Publishing. Updated May 9, 2022. Accessed January 23, 2023. https://www.ncbi.nlm.nih.gov/books/NBK526009/

23. Lee M, Kim MS. Image findings in brain developmental venous anomalies. *J Cerebrovasc Endovasc Neurosurg*. Mar 2012;14(1):37-43. doi:10.7461/jcen.2012.14.1.37

24. Sanelli PC, Sykes JB, Ford AL, Lee JM, Vo KD, Hallam DK. Imaging and treatment of patients with acute stroke: an evidence-based review. *AJNR Am J Neuroradiol*. Jun 2014;35(6):1045-51. doi:10.3174/ajnr.A3518

25. Wintermark M, Sanelli PC, Albers GW, et al. Imaging recommendations for acute stroke and transient ischemic attack patients: A joint statement by the American Society of Neuroradiology, the American College of Radiology, and the Society of NeuroInterventional Surgery. *AJNR Am J Neuroradiol*. Nov-Dec 2013;34(11):E117-27. doi:10.3174/ajnr.A3690
26. Lima Neto AC, Bittar R, Gattas GS, et al. Pathophysiology and Diagnosis of Vertebrobasilar Insufficiency: A Review of the Literature. *Int Arch Otorhinolaryngol*. Jul 2017;21(3):302-307. doi:10.1055/s-0036-1593448

27. Searls DE, Pazdera L, Korbel E, Vysata O, Caplan LR. Symptoms and signs of posterior circulation ischemia in the new England medical center posterior circulation registry. *Arch Neurol.* Mar 2012;69(3):346-51. doi:10.1001/archneurol.2011.2083

28. Colen TW, Wang LC, Ghodke BV, Cohen WA, Hollingworth W, Anzai Y. Effectiveness of MDCT angiography for the detection of intracranial aneurysms in patients with nontraumatic subarachnoid hemorrhage. *AJR Am J Roentgenol.* 2007;189(4):898-903.

29. Walecki J, Mruk B, Nawrocka-Laskus E, Piliszek A, Przelaskowski A, Sklinda K. Neuroimaging of Cerebral Venous Thrombosis (CVT) - Old Dilemma and the New Diagnostic Methods. *Pol J Radiol*. 2015;80:368-73. doi:10.12659/pjr.894386

30. Ferro JM, Bousser MG, Canhão P, et al. European Stroke Organization guideline for the diagnosis and treatment of cerebral venous thrombosis - Endorsed by the European Academy of Neurology. *Eur Stroke J*. Sep 2017;2(3):195-221. doi:10.1177/2396987317719364



31. Saposnik G, Barinagarrementeria F, Brown RD, Jr., et al. Diagnosis and management of cerebral venous thrombosis: a statement for healthcare professionals from the American Heart Association/American Stroke Association. *Stroke*. Apr 2011;42(4):1158-92.

doi:10.1161/STR.0b013e31820a8364

32. Agarwal P, Kumar M, Arora V. Clinical profile of cerebral venous sinus thrombosis and the role of imaging in its diagnosis in patients with presumed idiopathic intracranial hypertension. *Indian J Ophthalmol*. Mar-Apr 2010;58(2):153-5. doi:10.4103/0301-4738.60092

33. Higgins JN, Tipper G, Varley M, Pickard JD. Transverse sinus stenoses in benign intracranial hypertension demonstrated on CT venography. *Br J Neurosurg*. Apr 2005;19(2):137-40. doi:10.1080/02688690500145563

34. Thust SC, Burke C, Siddiqui A. Neuroimaging findings in sickle cell disease. *Br J Radiol*. Aug 2014;87(1040):20130699. doi:10.1259/bjr.20130699

35. Berlit P, Kraemer M. Cerebral vasculitis in adults: what are the steps in order to establish the diagnosis? Red flags and pitfalls. *Clin Exp Immunol*. Mar 2014;175(3):419-24. doi:10.1111/cei.12221

36. Godasi R, Pang G, Chauhan S, Bollu PC. Primary Central Nervous System Vasculitis. StatPearls Publishing. Updated October 12, 2022. Accessed January 23, 2023.

https://www.ncbi.nlm.nih.gov/books/NBK482476/

37. Zuccoli G, Pipitone N, Haldipur A, Brown RD, Jr., Hunder G, Salvarani C. Imaging findings in primary central nervous system vasculitis. *Clin Exp Rheumatol*. Jan-Feb 2011;29(1 Suppl 64):S104-9.

 Ancelet C, Boulouis G, Blauwblomme T, et al. [Imaging Moya-Moya disease]. *Rev Neurol* (*Paris*). Jan 2015;171(1):45-57. Imagerie du Moya-Moya. doi:10.1016/j.neurol.2014.11.004
 Tarasów E, Kułakowska A, Lukasiewicz A, et al. Moyamoya disease: Diagnostic imaging. *Pol J Radiol*. Jan 2011;76(1):73-9.

40. Singhal AB, Topcuoglu MA, Fok JW, et al. Reversible cerebral vasoconstriction syndromes and primary angiitis of the central nervous system: clinical, imaging, and angiographic comparison. *Ann Neurol*. Jun 2016;79(6):882-94. doi:10.1002/ana.24652

41. Conway R, Smyth AE, Kavanagh RG, et al. Diagnostic Utility of Computed Tomographic Angiography in Giant-Cell Arteritis. *Stroke*. Sep 2018;49(9):2233-2236.

doi:10.1161/strokeaha.118.021995

42. Wallace RC, Karis JP, Partovi S, Fiorella D. Noninvasive imaging of treated cerebral aneurysms, Part II: CT angiographic follow-up of surgically clipped aneurysms. *AJNR Am J Neuroradiol*. Aug 2007;28(7):1207-12. doi:10.3174/ajnr.A0664

43. Sanelli PC, Mifsud MJ, Stieg PE. Role of CT angiography in guiding management decisions of newly diagnosed and residual arteriovenous malformations. *AJR Am J Roentgenol*. Oct 2004;183(4):1123-6. doi:10.2214/ajr.183.4.1831123

44. Franz RW, Willette PA, Wood MJ, Wright ML, Hartman JF. A systematic review and metaanalysis of diagnostic screening criteria for blunt cerebrovascular injuries. *J Am Coll Surg*. Mar 2012;214(3):313-27. doi:10.1016/j.jamcollsurg.2011.11.012

45. Shakir HJ, Davies JM, Shallwani H, Siddiqui AH, Levy EI. Carotid and Vertebral Dissection Imaging. *Curr Pain Headache Rep*. Dec 2016;20(12):68. doi:10.1007/s11916-016-0593-5



46. Larsson SC, King A, Madigan J, Levi C, Norris JW, Markus HS. Prognosis of carotid dissecting aneurysms: Results from CADISS and a systematic review. *Neurology*. Feb 14 2017;88(7):646-652. doi:10.1212/wnl.000000000003617

47. Patel SD, Haynes R, Staff I, Tunguturi A, Elmoursi S, Nouh A. Recanalization of cervicocephalic artery dissection. *Brain Circ*. Jul-Sep 2020;6(3):175-180. doi:10.4103/bc.bc 19 20

48. Saposnik G, Barinagarrementeria F, Brown RD, et al. Diagnosis and Management of Cerebral Venous Thrombosis. *Stroke*. 2011;42(4):1158-1192.

doi:doi:10.1161/STR.0b013e31820a8364

49. Brott TG, Halperin JL, Abbara S, et al. 2011

ASA/ACCF/AHA/AANN/AANS/ACR/ASNR/CNS/SAIP/SCAI/SIR/SNIS/SVM/SVS guideline on the management of patients with extracranial carotid and vertebral artery disease: executive summary. A report of the American College of Cardiology Foundation/American Heart Association Task Force on Practice Guidelines, and the American Stroke Association, American Association of Neuroscience Nurses, American Association of Neurological Surgeons, American College of Radiology, American Society of Neuroradiology, Congress of Neurological Surgeons, Society of Atherosclerosis Imaging and Prevention, Society for Cardiovascular Angiography and Interventions, Society of Interventional Radiology, Society of NeuroInterventional Surgery, Society for Vascular Medicine, and Society for Vascular Surgery. *Circulation*. Jul 26 2011;124(4):489-532. doi:10.1161/CIR.0b013e31820d8d78

50. DaCosta M, Tadi P, Surowiec SM. Carotid Endarterectomy. StatPearls Publishing Updated July 25, 2022. Accessed January 29, 2023.

https://www.ncbi.nlm.nih.gov/books/NBK470582/

51. Marquardt L, Geraghty OC, Mehta Z, Rothwell PM. Low risk of ipsilateral stroke in patients with asymptomatic carotid stenosis on best medical treatment: a prospective, population-based study. *Stroke*. Jan 2010;41(1):e11-7. doi:10.1161/strokeaha.109.561837

52. Rerkasem K, Rothwell PM. Carotid endarterectomy for symptomatic carotid stenosis. *Cochrane Database Syst Rev.* Apr 13 2011;(4):Cd001081.

doi:10.1002/14651858.CD001081.pub2

53. American College of Radiology. ACR Appropriateness Criteria®Cerebrovascular Disease. American College of Radiology (ACR). Updated 2016. Accessed January 29, 2023. https://acsearch.acr.org/docs/69478/Narrative/

54. Sacco RL, Kasner SE, Broderick JP, et al. An updated definition of stroke for the 21st century: a statement for healthcare professionals from the American Heart Association/American Stroke Association. *Stroke*. Jul 2013;44(7):2064-89. doi:10.1161/STR.0b013e318296aeca

55. Kernan WN, Ovbiagele B, Black HR, et al. Guidelines for the prevention of stroke in patients with stroke and transient ischemic attack: a guideline for healthcare professionals from the American Heart Association/American Stroke Association. *Stroke*. Jul 2014;45(7):2160-236. doi:10.1161/str.00000000000024

56. Easton JD, Saver JL, Albers GW, et al. Definition and evaluation of transient ischemic attack: a scientific statement for healthcare professionals from the American Heart



Association/American Stroke Association Stroke Council; Council on Cardiovascular Surgery and Anesthesia; Council on Cardiovascular Radiology and Intervention; Council on Cardiovascular Nursing; and the Interdisciplinary Council on Peripheral Vascular Disease. The American Academy of Neurology affirms the value of this statement as an educational tool for neurologists. *Stroke*. Jun 2009;40(6):2276-93. doi:10.1161/strokeaha.108.192218 57. Hong KS, Yegiaian S, Lee M, Lee J, Saver JL. Declining stroke and vascular event recurrence rates in secondary prevention trials over the past 50 years and consequences for current trial design. *Circulation*. May 17 2011;123(19):2111-9. doi:10.1161/circulationaha.109.934786 58. Delgado Almandoz JE, Schaefer PW, Forero NP, Falla JR, Gonzalez RG, Romero JM. Diagnostic accuracy and yield of multidetector CT angiography in the evaluation of spontaneous intraparenchymal cerebral hemorrhage. *AJNR Am J Neuroradiol*. Jun 2009;30(6):1213-21. doi:10.3174/ajnr.A1546

59. Ferro JM, Canhão P, Aguiar de Sousa D. Cerebral venous thrombosis. *Presse Med*. Dec 2016;45(12 Pt 2):e429-e450. doi:10.1016/j.lpm.2016.10.007

60. Bushnell C, Saposnik G. Evaluation and management of cerebral venous thrombosis. *Continuum (Minneap Minn)*. Apr 2014;20(2 Cerebrovascular Disease):335-51. doi:10.1212/01.CON.0000446105.67173.a8

61. Coutinho JM. Cerebral venous thrombosis. *J Thromb Haemost*. Jun 2015;13 Suppl 1:S238-44. doi:10.1111/jth.12945

62. Liang T, Tso DK, Chiu RY, Nicolaou S. Imaging of blunt vascular neck injuries: a review of screening and imaging modalities. *AJR Am J Roentgenol*. Oct 2013;201(4):884-92. doi:10.2214/ajr.12.9664

63. Mundinger GS, Dorafshar AH, Gilson MM, Mithani SK, Manson PN, Rodriguez ED. Bluntmechanism facial fracture patterns associated with internal carotid artery injuries: recommendations for additional screening criteria based on analysis of 4,398 patients. *J Oral Maxillofac Surg*. Dec 2013;71(12):2092-100. doi:10.1016/j.joms.2013.07.005

64. Simon LV, Nassar AK, Mohseni M. Vertebral Artery Injury. StatPearls Publishing Updated July 18, 2022. Accessed January 29, 2023.

https://www.ncbi.nlm.nih.gov/books/NBK470363/

65. Nash M, Rafay MF. Craniocervical Arterial Dissection in Children: Pathophysiology and Management. *Pediatr Neurol*. Jun 2019;95:9-18. doi:10.1016/j.pediatrneurol.2019.01.020

POLICY HISTORY

Date	Summary
Date May 2023	 Updated and reformatted references Updated background section General Information moved to beginning of guideline with added statement on clinical indications not addressed in this guideline Added statement regarding further evaluation of indeterminate findings on prior imaging Added: Section on further evaluation of indeterminate or questionable findings on prior imaging Follow-up of known carotid or vertebral artery dissection within 3-6 months for evaluation of recanalization and/or to guide anticoagulation treatment Note: For remote strokes with no prior vascular imaging, imaging can be considered based on location/type of stroke and documented potential to change management (also in combo section) Note on CTA VS MRA Clarified: Screening for aneurysm in polycystic kidney disease (in <i>adults</i>) Screening for intracranial aneurysm if <i>two or more</i> first-degree family members (parent brother, sister, or child) with history of intracranial aneurysm For one first degree relative with aneurysm, asymptomatic screening is not indicated - would require a neurological sign or symptom supporting clinical concern for aneurysm.
	 family members (parent brother, sister, or child) with history of intracranial aneurysm For one first degree relative with aneurysm, asymptomatic screening is not indicated - would require a neurological sign or
	Deleted: Vascular abnormality visualized on previous brain imaging that is equivocal or needs further evaluation
March 2022	Updated and reformatted references Added New combo statement Updated background Clarified:



 Aneurysm screening in aortic coarctation after age 10 MRI is the study of choice for detecting low flow vascular malformations (see background) 		
 Follow-up of known intracranial aneurysm, treated aneurysm, or known vascular malformation 		
 Pulsatile tinnitus to identify a suspected arterial vascular etiology 		
 Combo studies- CVA/TIA when MRI is contraindicated or cannot be performed 		
Changed:		
 Thunderclap headache with continued concern for underlying vascular abnormality after initial negative brain imaging > 6 hours after onset 		
Added:		
 Brain MRI/Brain MRA combination (when MRI contraindicated) Neurological signs or symptoms in sickle cell patients High stroke risk in sickle cell patients (2 - 16 years of age) with a transcranial doppler velocity > 200 		



Reviewed / Approved by NIA Clinical Guideline Committee

Disclaimer: National Imaging Associates, Inc. (NIA) authorization policies do not constitute medical advice and are not intended to govern or otherwise influence the practice of medicine. These policies are not meant to supplant your normal procedures, evaluation, diagnosis, treatment and/or care plans for your patients. Your professional judgement must be exercised and followed in all respects with regard to the treatment and care of your patients. These policies apply to all Evolent Health LLC subsidiaries including, but not limited to, National Imaging Associates ("NIA"). The policies constitute only the reimbursement and coverage guidelines of NIA. Coverage for services varies for individual members in accordance with the terms and conditions of applicable Certificates of Coverage, Summary Plan Descriptions, or contracts with governing regulatory agencies. NIA reserves the right to review and update the guidelines at its sole discretion. Notice of such changes, if necessary, shall be provided in accordance with the terms and conditions of provider agreements and any applicable laws or regulations.





*National Imaging Associates, Inc.		
Clinical guidelines	Original Date: September 1997	
NECK CTA		
CPT Codes: 70498	Last Revised Date: May 2023	
Guideline Number: NIA_CG_012-1	Implementation Date: January 2024	

GENERAL INFORMATION

- It is an expectation that all patients receive care/services from a licensed clinician. All appropriate supporting documentation, including recent pertinent office visit notes, laboratory data, and results of any special testing must be provided. If applicable: All prior relevant imaging results and the reason that alternative imaging cannot be performed must be included in the documentation submitted.
- Where a specific clinical indication is not directly addressed in this guideline, medical necessity
 determination will be made based on widely accepted standard of care criteria. These criteria
 are supported by evidence-based or peer-reviewed sources such as medical literature, societal
 guidelines and state/national recommendations.

INDICATIONS FOR NECK CTA

If there is a combination request* for an overlapping body part, either requested at the same time or sequentially (within the past 3 months) the results of the prior study should be:

- Inconclusive or show a need for additional or follow up imaging evaluation **OR**
- The office notes should clearly document an indication why overlapping imaging is needed and how it will change management for the patient.

(*Unless approvable in the <u>combination section</u> as noted in the guidelines)

Patients with claustrophobia, limited ability to cooperate, an implanted device or in an urgent situation may be better suited for CTA, whereas those with extensive calcification, renal disease iodine contrast allergy should have MRA.¹

For evaluation of known or suspected extracranial vascular disease

Cerebrovascular Disease

• Recent ischemic stroke or transient ischemic attack (see <u>Background</u>)²⁻⁴

Note: For remote strokes with no prior vascular imaging, imaging can be considered based on location/type of stroke and documented potential to change management

Page **1** of **11** Neck CTA

- Known or suspected vertebrobasilar insufficiency (VBI) in patients with symptoms such as dizziness, vertigo, headaches, diplopia, blindness, vomiting, ataxia, weakness in both sides of the body, or abnormal speech⁵⁻⁷
- Asymptomatic patients with an abnormal ultrasound of the neck or carotid duplex imaging (e.g., carotid stenosis ≥ 70%, technically limited study, aberrant direction of flow in the carotid or vertebral arteries)⁸⁻¹⁰
- Symptomatic patients with an abnormal ultrasound of the neck or carotid duplex imaging (e.g., carotid stenosis ≥ 50%, technically limited study, aberrant direction of flow in the carotid or vertebral arteries)^{8, 11, 12}

Aneurysm screening

- Screening for aneurysm in Loeys-Dietz syndrome**, fibromuscular dysplasia or spontaneous coronary arteries dissection (SCAD)¹³⁻¹⁶
- **For Loeys-Dietz imaging should be repeated at least every two years

Tumor/pulsatile mass

- Pulsatile mass on exam¹⁷
- Known or suspected carotid body tumors, or other masses such as a paraganglioma, arteriovenous fistula pseudoaneurysm, atypical lymphovascular malformation¹⁸

Note: Ultrasound (US) may be used to identify a mass overlying or next to an artery in initial work up of a pulsatile mass.

Other extracranial vascular disease¹⁹

- Large vessel vasculitis (Giant cell or Takayasu arteritis) with suspected extracranial involvement²⁰⁻²³
- Subclavian steal syndrome when ultrasound is positive or indeterminate OR for planning interventions²⁴
- Suspected carotid or vertebral artery dissection; secondary to trauma or spontaneous due to weakness of vessel wall^{25, 26}
- To identity an arterial source of bleeding in patients with hemorrhage of the head and neck²⁷
- Horner's syndrome (miosis, ptosis, and anhidrosis)²⁸
- For evaluation of pulsatile tinnitus (subjective or objective) for suspected arterial vascular etiology²⁹
- For further evaluation of a congenital vascular malformation of the head and neck
- Known extracranial vascular disease that needs follow-up or further evaluation

Pre-operative/procedural evaluation

Page 2 of 11 Neck CTA

• Pre-operative evaluation for a planned surgery or procedure



Post-operative/procedural evaluation (e.g., carotid endarterectomy)

• A follow-up study may be needed to help evaluate a patient's progress after treatment, procedure, intervention, or surgery. Documentation requires a medical reason that clearly indicates why additional imaging is needed for the type and area(s) requested.

Further evaluation of indeterminate findings on prior imaging (unless follow up is otherwise specified within the guideline):

- For initial evaluation of an inconclusive finding on a prior imaging report that requires further clarification.
- One follow-up exam of a prior indeterminate MR/CT finding to ensure no suspicious interval change has occurred. (No further surveillance unless specified as highly suspicious or change was found on last follow-up exam)

INDICATIONS FOR COMBINATION STUDIES

Neck CTA/Brain CTA

• Recent ischemic stroke or transient ischemic attack (TIA)(see <u>Background</u>) ^{2, 3, 30}

Note: For remote strokes with no prior vascular imaging, imaging can be considered based on location/type of stroke and documented potential to change management

- Known or suspected vertebrobasilar insufficiency (VBI) in patients with symptoms such as dizziness, vertigo, headaches, diplopia, blindness, vomiting, ataxia, weakness in both sides of the body, or abnormal speech^{5, 7}
- Suspected carotid or vertebral artery dissection; due to trauma or spontaneous due to weakness of vessel wall^{25, 26}
- Follow-up of known carotid or vertebral artery dissection within 3-6 months for evaluation of recanalization and/or to guide anticoagulation treatment^{31, 32}
- Asymptomatic patients with an abnormal ultrasound of the neck or carotid duplex imaging (e.g., carotid stenosis ≥ 70%, technically limited study, aberrant direction of flow in the carotid or vertebral arteries) and patient is surgery or angioplasty candidate⁸⁻ ¹⁰
- Symptomatic patients with an abnormal ultrasound of the neck or carotid duplex imaging (e.g., carotid stenosis ≥ 50%, technically limited study, aberrant direction of flow in the carotid or vertebral arteries) and patient is surgery or angioplasty candidate^{8,} ^{11, 12}
- Pulsatile tinnitus (subjective or objective) for suspected arterial vascular etiology²⁹

BACKGROUND

Page **3** of **11** Neck CTA



For vascular disease, MRA and CTA are generally comparable. No current literature compares the efficacy of contrast enhanced CT to CTA or MRI and MRA for evaluation of pulsatile neck mass, so any are approvable.³³ CTA may be complementary to CT in the following settings: evaluation of a pulsatile neck mass to assess vascular detail when needed; assessment of relevant vascular anatomy for pre-procedural evaluation; vascular supply to tumors and vessel encasement and narrowing by tumors; extent of disease in vasculitis; and to help determine the nature and extent of congenital or acquired vascular anomalies.

MRA vs CTA for Carotid Artery Evaluation^{34, 35} - MRA and CTA are generally comparable noninvasive imaging alternatives, each with their own advantages and disadvantages. Advantages of CTA over MRA include superior spatial resolution, rapid image acquisition, decreased susceptibility to motion artifacts and artifacts from calcification as well as being better able to evaluate slow flow and tandem lesions. However, CTA can also overestimate high-grade stenosis. Limitations of CTA include radiation exposure to the patient, necessity of IV contrast, and risk of contrast allergy and contrast nephropathy. MRA is an excellent screening test since it does not utilize ionizing radiation. Duplex US and contrast-MRA is a common choice for carotid artery evaluation. Limitations of MRA include difficulty in patients with claustrophobia and the risk of nephrogenic systemic sclerosis with gadolinium contrast agents in specific patients. In patients with high radiation exposure, MRA as an alternative imaging modality should be considered.

CTA and dissection - Craniocervical dissections can be spontaneous or traumatic. Patients with blunt head or neck trauma who meet Denver Screening criteria should be assessed for cerebrovascular injury (although about 20% will not meet criteria). The criteria include: focal or lateralizing neurological deficits (not explained by head CT), infarct on head CT, face, basilar skull, or cervical spine fractures, cervical hematomas that are not expanding, Glasgow coma score less than 8 without CT findings, massive epistaxis, cervical bruit or thrill.^{25, 36-38} Spontaneous dissection presents with headache, neck pain with neurological signs or symptoms. There is often minor trauma or precipitating factor (e.g., exercise, neck manipulation). Dissection is thought to occur due to weakness of the vessel wall, and there may be an underlying connective tissue disorder. Dissection of the extracranial vessels can extend intracranially and/or lead to thrombus, which can migrate into the intracranial circulation causing ischemia. Therefore, MRA of the head and neck is warranted.^{26, 39}

CTA and recent stroke or transient ischemic attack (TIA) - A stroke or central nervous system infarction is defined as "brain, spinal cord, or retinal cell death attributable to ischemia, based on neuropathological, neuroimaging, and/or clinical evidence of permanent injury. ... Ischemic stroke specifically refers to central nervous system infarction accompanied by overt symptoms, whereas silent infarction causes no known symptoms."⁴⁰ If imaging or pathology is not available, a clinical stroke is diagnosed by symptoms persisting for more than 24 hours. Ischemic stroke can be further classified by the type and location of ischemia and the presumed etiology of the brain injury. These include large-artery atherosclerotic occlusion (extracranial or

Page **4** of **11** Neck CTA



intracranial), cardiac embolism, small-vessel disease and less commonly dissection, hypercoagulable states, sickle cell disease and undetermined causes.⁴¹ TIAs in contrast, "are a brief episode of neurological dysfunction caused by focal brain or retinal ischemia, with clinical symptoms typically lasting less than one hour, and without evidence of acute infarction on imaging."⁴² On average, the annual risk of future ischemic stroke after a TIA or initial ischemic stroke is 3–4%, with an incidence as high as 11% over the next 7 days and 24–29% over the following 5 years. This has significantly decreased in the last half century due to advances in secondary prevention.⁴³

When revascularization therapy is not indicated or available in patients with an ischemic stroke or TIA, the focus of the work-up is on secondary prevention. This includes noninvasive vascular imaging to identify the underlying etiology, assess immediate complications and risk of future stroke. The majority of stroke evaluations take place in the inpatient setting. Admitting TIA patients is reasonable if they present within 72 hours and have an ABCD(2) score \geq 3, indicating high risk of early recurrence, or the evaluation cannot be rapidly completed on an outpatient basis.⁴² Minimally, both stroke and TIA should have an evaluation for high-risk modifiable factors, such as carotid stenosis atrial fibrillation, as the cause of ischemic symptoms.⁴¹ Diagnostic recommendations include neuroimaging evaluation as soon as possible, preferably with magnetic resonance imaging, including DWI; noninvasive imaging of the extracranial vessels should be performed, and noninvasive imaging of intracranial vessels is reasonable.³⁰

Patients with a history of stroke and recent work up with new signs or symptoms indicating progression or complications of the initial CVA should have repeat brain imaging as an initial study. Patients with remote or silent strokes discovered on imaging should be evaluated for high-risk modifiable risk factors based on the location and type of the presumed etiology of the brain injury.^{30, 40-43}



Page 5 of 11

REFERENCES

1. Adla T, Adlova R. Multimodality Imaging of Carotid Stenosis. *Int J Angiol*. Sep 2015;24(3):179-84. doi:10.1055/s-0035-1556056

2. Robertson RL, Palasis S, Rivkin MJ, et al. ACR Appropriateness Criteria[®] Cerebrovascular Disease-Child. *J Am Coll Radiol*. May 2020;17(5s):S36-s54. doi:10.1016/j.jacr.2020.01.036

3. Salmela MB, Mortazavi S, Jagadeesan BD, et al. ACR Appropriateness Criteria([®]) Cerebrovascular Disease. *J Am Coll Radiol*. May 2017;14(5s):S34-s61. doi:10.1016/j.jacr.2017.01.051

4. Sanelli PC, Sykes JB, Ford AL, Lee JM, Vo KD, Hallam DK. Imaging and treatment of patients with acute stroke: an evidence-based review. *AJNR Am J Neuroradiol*. Jun 2014;35(6):1045-51. doi:10.3174/ajnr.A3518

5. Searls DE, Pazdera L, Korbel E, Vysata O, Caplan LR. Symptoms and signs of posterior circulation ischemia in the new England medical center posterior circulation registry. *Arch Neurol.* Mar 2012;69(3):346-51. doi:10.1001/archneurol.2011.2083

6. Yang CW, Carr JC, Futterer SF, et al. Contrast-enhanced MR angiography of the carotid and vertebrobasilar circulations. *AJNR Am J Neuroradiol*. Sep 2005;26(8):2095-101.

7. Lima Neto AC, Bittar R, Gattas GS, et al. Pathophysiology and Diagnosis of Vertebrobasilar Insufficiency: A Review of the Literature. *Int Arch Otorhinolaryngol*. Jul 2017;21(3):302-307. doi:10.1055/s-0036-1593448

8. Brott TG, Halperin JL, Abbara S, et al. 2011

ASA/ACCF/AHA/AANN/AANS/ACR/ASNR/CNS/SAIP/SCAI/SIR/SNIS/SVM/SVS guideline on the management of patients with extracranial carotid and vertebral artery disease: executive summary. A report of the American College of Cardiology Foundation/American Heart Association Task Force on Practice Guidelines, and the American Stroke Association, American Association of Neuroscience Nurses, American Association of Neurological Surgeons, American College of Radiology, American Society of Neuroradiology, Congress of Neurological Surgeons, Society of Atherosclerosis Imaging and Prevention, Society for Cardiovascular Angiography and Interventions, Society of Interventional Radiology, Society of NeuroInterventional Surgery, Society for Vascular Medicine, and Society for Vascular Surgery. *Circulation*. Jul 26 2011;124(4):489-532. doi:10.1161/CIR.0b013e31820d8d78

9. DaCosta M, Tadi P, Surowiec SM. Carotid Endarterectomy. StatPearls Publishing Updated July 25, 2022. Accessed January 29, 2023.

https://www.ncbi.nlm.nih.gov/books/NBK470582/

10. Marquardt L, Geraghty OC, Mehta Z, Rothwell PM. Low risk of ipsilateral stroke in patients with asymptomatic carotid stenosis on best medical treatment: a prospective, population-based study. *Stroke*. Jan 2010;41(1):e11-7. doi:10.1161/strokeaha.109.561837

11. Chaturvedi S, Bruno A, Feasby T, et al. Carotid endarterectomy--an evidence-based review: report of the Therapeutics and Technology Assessment Subcommittee of the American Academy of Neurology. *Neurology*. Sep 27 2005;65(6):794-801.

doi:10.1212/01.wnl.0000176036.07558.82



12. Rerkasem K, Rothwell PM. Carotid endarterectomy for symptomatic carotid stenosis. *Cochrane Database Syst Rev*. Apr 13 2011;(4):Cd001081.

doi:10.1002/14651858.CD001081.pub2

13. Hayes SN, Kim ESH, Saw J, et al. Spontaneous Coronary Artery Dissection: Current State of the Science: A Scientific Statement From the American Heart Association. *Circulation*. May 8 2018;137(19):e523-e557. doi:10.1161/cir.000000000000564

14. Hitchcock E, Gibson WT. A Review of the Genetics of Intracranial Berry Aneurysms and Implications for Genetic Counseling. *J Genet Couns*. Feb 2017;26(1):21-31. doi:10.1007/s10897-016-0029-8

15. Macaya F, Moreu M, Ruiz-Pizarro V, et al. Screening of extra-coronary arteriopathy with magnetic resonance angiography in patients with spontaneous coronary artery dissection: a single-centre experience. *Cardiovasc Diagn Ther*. Jun 2019;9(3):229-238. doi:10.21037/cdt.2019.04.09

16. MacCarrick G, Black JH, 3rd, Bowdin S, et al. Loeys-Dietz syndrome: a primer for diagnosis and management. *Genet Med*. Aug 2014;16(8):576-87. doi:10.1038/gim.2014.11

17. Aulino JM, Kirsch CFE, Burns J, et al. ACR Appropriateness Criteria(®) Neck Mass-

Adenopathy. *J Am Coll Radiol*. May 2019;16(5s):S150-s160. doi:10.1016/j.jacr.2019.02.025 18. Nguyen RP, Shah LM, Quigley EP, Harnsberger HR, Wiggins RH. Carotid body detection on CT angiography. *AJNR Am J Neuroradiol*. Jun-Jul 2011;32(6):1096-9. doi:10.3174/ajnr.A2429 19. Aghayev A, Steigner ML, Azene EM, et al. ACR Appropriateness Criteria[®] Noncerebral Vasculitis. *J Am Coll Radiol*. Nov 2021;18(11s):S380-s393. doi:10.1016/j.jacr.2021.08.005

20. Abdel Razek AA, Alvarez H, Bagg S, Refaat S, Castillo M. Imaging spectrum of CNS vasculitis. *Radiographics*. Jul-Aug 2014;34(4):873-94. doi:10.1148/rg.344135028

 Halbach C, McClelland CM, Chen J, Li S, Lee MS. Use of Noninvasive Imaging in Giant Cell Arteritis. *Asia Pac J Ophthalmol (Phila)*. Jul-Aug 2018;7(4):260-264. doi:10.22608/apo.2018133
 Khan A, Dasgupta B. Imaging in Giant Cell Arteritis. *Curr Rheumatol Rep*. Aug 2015;17(8):52. doi:10.1007/s11926-015-0527-y

23. Koster MJ, Matteson EL, Warrington KJ. Large-vessel giant cell arteritis: diagnosis, monitoring and management. *Rheumatology (Oxford)*. Feb 1 2018;57(suppl_2):ii32-ii42. doi:10.1093/rheumatology/kex424

24. Potter BJ, Pinto DS. Subclavian steal syndrome. *Circulation*. Jun 3 2014;129(22):2320-3. doi:10.1161/circulationaha.113.006653

25. Franz RW, Willette PA, Wood MJ, Wright ML, Hartman JF. A systematic review and metaanalysis of diagnostic screening criteria for blunt cerebrovascular injuries. *J Am Coll Surg*. Mar 2012;214(3):313-27. doi:10.1016/j.jamcollsurg.2011.11.012

26. Shakir HJ, Davies JM, Shallwani H, Siddiqui AH, Levy El. Carotid and Vertebral Dissection Imaging. *Curr Pain Headache Rep*. Dec 2016;20(12):68. doi:10.1007/s11916-016-0593-5

27. Travis Caton M, Jr., Miskin N, Guenette JP. The role of computed tomography angiography as initial imaging tool for acute hemorrhage in the head and neck. *Emerg Radiol*. Apr 2021;28(2):215-221. doi:10.1007/s10140-020-01835-9

28. Kim JD, Hashemi N, Gelman R, Lee AG. Neuroimaging in ophthalmology. *Saudi J Ophthalmol*. Oct 2012;26(4):401-7. doi:10.1016/j.sjopt.2012.07.001

 Pegge SAH, Steens SCA, Kunst HPM, Meijer FJA. Pulsatile Tinnitus: Differential Diagnosis and Radiological Work-Up. *Curr Radiol Rep*. 2017;5(1):5. doi:10.1007/s40134-017-0199-7
 Wintermark M, Sanelli PC, Albers GW, et al. Imaging recommendations for acute stroke and transient ischemic attack patients: A joint statement by the American Society of Neuroradiology, the American College of Radiology, and the Society of NeuroInterventional Surgery. *AJNR Am J Neuroradiol*. Nov-Dec 2013;34(11):E117-27. doi:10.3174/ajnr.A3690
 Larsson SC, King A, Madigan J, Levi C, Norris JW, Markus HS. Prognosis of carotid dissecting aneurysms: Results from CADISS and a systematic review. *Neurology*. Feb 14 2017;88(7):646-652. doi:10.1212/wnl.00000000003617

32. Patel SD, Haynes R, Staff I, Tunguturi A, Elmoursi S, Nouh A. Recanalization of cervicocephalic artery dissection. *Brain Circ*. Jul-Sep 2020;6(3):175-180. doi:10.4103/bc.bc_19_20

33. Güneyli S, Ceylan N, Bayraktaroğlu S, Acar T, Savaş R. Imaging findings of vascular lesions in the head and neck. *Diagn Interv Radiol*. Sep-Oct 2014;20(5):432-7. doi:10.5152/dir.2014.14004 34. American College of Radiology. ACR Appropriateness Criteria®Cerebrovascular Disease. American College of Radiology (ACR). Updated 2016. Accessed February 8, 2023. https://acsearch.acr.org/docs/69478/Narrative/

35. American College of Radiology. ACR Appropriateness Criteria[®] Cerebrovascular Diseases-Aneurysm, Vascular Malformation, and Subarachnoid Hemorrhage. American College of Radiology (ACR). Updated 2021. Accessed February 8, 2023.

https://acsearch.acr.org/docs/3149013/Narrative/

36. Liang T, Tso DK, Chiu RY, Nicolaou S. Imaging of blunt vascular neck injuries: a review of screening and imaging modalities. *AJR Am J Roentgenol*. Oct 2013;201(4):884-92. doi:10.2214/ajr.12.9664

37. Mundinger GS, Dorafshar AH, Gilson MM, Mithani SK, Manson PN, Rodriguez ED. Bluntmechanism facial fracture patterns associated with internal carotid artery injuries:

recommendations for additional screening criteria based on analysis of 4,398 patients. *J Oral Maxillofac Surg*. Dec 2013;71(12):2092-100. doi:10.1016/j.joms.2013.07.005

38. Simon LV, Nassar AK, Mohseni M. Vertebral Artery Injury. StatPearls Publishing Updated July 18, 2022. Accessed January 29, 2023.

https://www.ncbi.nlm.nih.gov/books/NBK470363/

39. Nash M, Rafay MF. Craniocervical Arterial Dissection in Children: Pathophysiology and Management. *Pediatr Neurol*. Jun 2019;95:9-18. doi:10.1016/j.pediatrneurol.2019.01.020 40. Sacco RL, Kasner SE, Broderick JP, et al. An updated definition of stroke for the 21st century: a statement for healthcare professionals from the American Heart Association/American Stroke Association. *Stroke*. Jul 2013;44(7):2064-89. doi:10.1161/STR.0b013e318296aeca

41. Kernan WN, Ovbiagele B, Black HR, et al. Guidelines for the prevention of stroke in patients with stroke and transient ischemic attack: a guideline for healthcare professionals from the American Heart Association/American Stroke Association. *Stroke*. Jul 2014;45(7):2160-236. doi:10.1161/str.00000000000024

42. Easton JD, Saver JL, Albers GW, et al. Definition and evaluation of transient ischemic attack: a scientific statement for healthcare professionals from the American Heart
Association/American Stroke Association Stroke Council; Council on Cardiovascular Surgery and
Anesthesia; Council on Cardiovascular Radiology and Intervention; Council on Cardiovascular
Nursing; and the Interdisciplinary Council on Peripheral Vascular Disease. The American
Academy of Neurology affirms the value of this statement as an educational tool for
neurologists. *Stroke*. Jun 2009;40(6):2276-93. doi:10.1161/strokeaha.108.192218
43. Hong KS, Yegiaian S, Lee M, Lee J, Saver JL. Declining stroke and vascular event recurrence
rates in secondary prevention trials over the past 50 years and consequences for current trial
design. *Circulation*. May 17 2011;123(19):2111-9. doi:10.1161/circulationaha.109.934786

Page **9** of **11** Neck CTA

POLICY HISTORY

Date	Summary
May 2023	Updated References
	Added
	 For further evaluation of a congenital vascular malformation of the head and neck
	 Follow-up of known carotid or vertebral artery dissection within
	3-6 months for evaluation of recanalization and/or to guide
	anticoagulation treatment (Combo Neck/Brain CTA)
	 Section on further evaluation of indeterminate or questionable
	findings on prior imaging
	 General Information moved to beginning of guideline with added
	statement on clinical indications not addressed in this guideline
March 2022	Updated and reformatted references
	Expanded background on CTA vs MRA
	Clarified
	 Pulsatile tinnitus to identify a suspected arterial vascular etiology
	 Large vessel vasculitis with suspected extracranial involvement
	Added:
	 To identity an arterial source of bleeding in patients with
	hemorrhage of the head and neck
	New Combo statement



Reviewed / Approved by NIA Clinical Guideline Committee

Disclaimer: National Imaging Associates, Inc. (NIA) authorization policies do not constitute medical advice and are not intended to govern or otherwise influence the practice of medicine. These policies are not meant to supplant your normal procedures, evaluation, diagnosis, treatment and/or care plans for your patients. Your professional judgement must be exercised and followed in all respects with regard to the treatment and care of your patients. These policies apply to all Evolent Health LLC subsidiaries including, but not limited to, National Imaging Associates ("NIA"). The policies constitute only the reimbursement and coverage guidelines of NIA. Coverage for services varies for individual members in accordance with the terms and conditions of applicable Certificates of Coverage, Summary Plan Descriptions, or contracts with governing regulatory agencies. NIA reserves the right to review and update the guidelines at its sole discretion. Notice of such changes, if necessary, shall be provided in accordance with the terms and conditions of provider agreements and any applicable laws or regulations.



*National Imaging Associates, Inc.			
Clinical guidelines	Original Date: November 2007		
SINUS, FACE, ORBIT, NECK, and INTERNAL			
AUDITORY CANAL MRI			
CPT Codes: 70540, 70542, 70543	Last Revised Date: May 2023		
Guideline Number: NIA_CG_014	Implementation Date: January 2024		

GENERAL INFORMATION

- It is an expectation that all patients receive care/services from a licensed clinician. All appropriate supporting documentation, including recent pertinent office visit notes, laboratory data, and results of any special testing must be provided. If applicable: All prior relevant imaging results and the reason that alternative imaging cannot be performed must be included in the documentation submitted.
- Where a specific clinical indication is not directly addressed in this guideline, medical necessity determination will be made based on widely accepted standard of care criteria. These criteria are supported by evidence-based or peer-reviewed sources such as medical literature, societal guidelines and state/national recommendations.

INDICATIONS FOR ORBIT MRI

If there is a combination request* for an overlapping body part, either requested at the same time or sequentially (within the past 3 months) the results of the prior study should be:

- Inconclusive or show a need for additional or follow up imaging evaluation OR
- The office notes should clearly document an indication why overlapping imaging is needed and how it will change management for the patient.

(*Unless approvable in the combination section as noted in the guidelines)

MRI is superior for the evaluation of the visual pathways, globe and soft tissues; CT is preferred for visualizing bony detail and calcifications^{1, 2}

- Abnormal external or direct eye exam
 - Exophthalmos (proptosis) or enophthalmos
 - Ophthalmoplegia with concern for orbital pathology
 - Unilateral optic disk swelling³⁻⁵
 - Documented visual field defect⁶⁻⁹

Page **1** of **16** Sinus, Face, Orbit, Neck and IAC MRI

*National Imaging Associates, Inc. (NIA) is a subsidiary of Evolent Health LLC. © 2007-2024 National Imaging Associates, Inc., All Rights Reserved.

- Unilateral or with abnormal optic disc(s) (e.g., optic disc blurring, edema, or pallor); AND
- Not explained by underlying diagnosis, glaucoma, or macular degeneration
- Optic neuritis¹⁰⁻¹⁴
 - If atypical presentation (bilateral, absence of pain, optic nerve hemorrhages, severe visual impairment, lack of response to steroids, poor recovery or recurrence)^{15, 16}
 - o If needed to confirm optic neuritis and rule out compressive lesions
- Orbital trauma^{17, 18}
 - Physical findings of direct eye injury
 - Suspected orbital trauma with indeterminate x-ray or ultrasound
- Orbital or ocular mass/tumor, suspected or known^{1, 7}
- Clinical suspicion of orbital infection^{1, 2}
- Clinical suspicion of osteomyelitis^{19, 20}
 - Direct visualization of bony deformity **OR**
 - Abnormal x-rays
- **Clinical suspicion of Orbital Inflammatory Disease** (e.g., eye pain and restricted eye movement with suspected orbital pseudotumor)²¹
- Congenital orbital anomalies
- **Complex strabismus syndromes** (with ophthalmoplegia or ophthalmoparesis) to aid in diagnosis, treatment and/or surgical planning²²⁻²⁴

NOTE: FOR ADDITIONAL ONCOLOGIC ORBIT MRI INDICATIONS, CLICK <u>HERE</u>

INDICATIONS FOR ORBIT AND BRAIN MRI COMBINATION STUDIES:

- Optic neuropathy or unilateral optic disk swelling of unclear etiology to distinguish between a compressive lesion of the optic nerve, optic neuritis, ischemic optic neuropathy (arteritic or non-arteritic), central retinal vein occlusion or optic nerve infiltrative disorders²⁵
- Bilateral optic disk swelling (papilledema) with vision loss³
- Optic neuritis

Page **2** of **16** Sinus, Face, Orbit, Neck and IAC MRI



- If atypical presentation (bilateral, absence of pain, optic nerve hemorrhages, severe visual impairment, lack of response to steroids, poor recovery or recurrence)¹¹⁻¹⁶
- o If needed to confirm optic neuritis and rule out compressive lesions
- Known or suspected neuromyelitis optica spectrum disorder with severe, recurrent, or bilateral optic neuritis²⁶
- Suspected retinoblastoma^{27, 28}
- For approved indications as noted above and being performed in a child under 8 years of age who will need anesthesia for the procedure and there is a suspicion of concurrent intracranial pathology²⁹

INDICATIONS FOR FACE/SINUS MRI:

- Rhinosinusitis³⁰
 - Clinical suspicion of fungal infection³¹
 - Clinical suspicion of orbital or intracranial complications,^{19, 20} such as
 - Preseptal, orbital, or central nervous system infection
 - Osteomyelitis
 - Cavernous sinus thrombosis
- Sinonasal obstruction, suspected-mass, based on exam, nasal endoscopy, or prior imaging^{30, 32}
- Anosmia or Dysosmia based on objective testing that is persistent and of unknown origin³³⁻³⁵
- Suspected infection
 - Osteomyelitis (after x-rays)³⁶
 - Abscess based on clinical signs and symptoms of infection
- Face mass^{30, 37, 38}
 - Present on physical exam and remains non-diagnostic after x-ray or ultrasound is completed
 - Known or highly suspected head and neck cancer on examination³⁰
 - o Failed 2 weeks of treatment for suspected infectious adenopathy³⁹
- Facial trauma^{17, 18, 40, 41}
 - Concern for soft tissue injury to further evaluate for treatment or surgical planning⁴²
- Granulomatosis with polyangiitis (Wegener's granulomatosis) disease³¹
- Trigeminal neuralgia/neuropathy (for evaluation of the extracranial nerve course)
 - If atypical features (e.g., bilateral, hearing loss, dizziness/vertigo, visual changes, sensory loss, numbness, pain > 2min, pain outside trigeminal nerve distribution, progression)^{33, 43}

NOTE: FOR ADDITIONAL ONCOLOGIC FACE/SINUS MRI INDICATIONS, CLICK HERE

Sinus, Face, Orbit, Neck and IAC MRI

Page **3** of **16**

INDICATIONS FOR FACE/SINUS AND BRAIN MRI COMBINATION STUDIES:

- Granulomatosis with polyangiitis (Wegener's granulomatosis) disease⁴⁴
- Trigeminal neuralgia that meets the above criteria^{33, 43}
- For approved indications as noted above and being performed in a child under 8 years of age who will need anesthesia for the procedure and there is a suspicion of concurrent intracranial pathology²⁹

INDICATIONS FOR NECK MRI:

Suspected tumor or cancer⁴⁵:

- Suspicious lesions in mouth or throat³⁸
- Suspicious mass/tumor found on another imaging study and needing clarification
- Neck mass or lymphadenopathy (non-parotid or non-thyroid)
 - Present on physical exam and remains non-diagnostic after ultrasound is completed³⁸
 - Mass or abnormality found on other imaging study and needing further evaluation
 - Increased risk for malignancy with one or more of the following findings⁴⁶:
 - Fixation to adjacent tissues
 - Firm consistency
 - Size >1.5 cm
 - Ulceration of overlying skin
 - Mass present ≥ two weeks (or uncertain duration) without significant fluctuation and not considered of infectious cause
 - History of cancer
 - Failed 2 weeks of treatment for suspected infectious adenopathy³⁹
 - Pediatric (≤18 years old) considerations¹⁰
 - Ultrasound should be inconclusive or suspicious unless there is a history of malignancy¹¹

Note: For discrete cystic lesions of the neck, an ultrasound should be performed as initial imaging unless there is a high suspicion of malignancy

- Neck Mass (parotid)⁴⁵
 - Parotid mass found on other imaging study and needing further evaluation (US is the initial imaging study of a parotid region mass)
- Neck Mass (thyroid)⁴⁷
 - Staging and monitoring for recurrence of known thyroid cancer⁴⁷
 - To assess extent of thyroid tissue when other imaging suggests extension through the thoracic inlet into the mediastinum or concern for airway compression^{48, 49}

Note: US is the initial imaging study of a thyroid region mass. Biopsy is usually the next step. In the evaluation of known thyroid malignancy, CT is preferred over MRI since there is less



respiratory motion artifact. Chest CT may be included for preoperative assessment in some cases

Known or suspected deep space infections or abscesses of the pharynx or neck with signs or symptoms of infection⁵⁰

Other indications for a Neck MRI:

- MR Sialography to evaluate salivary ducts^{51, 52}
- Vocal cord lesions or vocal cord paralysis⁵³
- Unexplained ear pain when ordered by a specialist with all of the following⁵⁴
 - Otoscopic exam, nasolaryngoscopy, lab evaluation (ESR, CBC) AND
 - Risk factor for malignancy i.e., tobacco use, alcohol use, dysphagia, weight loss
 OR age older than 50 years
- Diagnosed primary hyperparathyroidism when surgery is planned
 - Previous nondiagnostic ultrasound or nuclear medicine scan^{55, 56}
- Bell's palsy/hemifacial spasm (for evaluation of the extracranial nerve course)
 - If atypical signs, slow resolution beyond three weeks, no improvement at four months, or facial twitching/spasms prior to onset⁵⁷
- Objective cranial nerve palsy (CN IX-XII) (for evaluation of the extracranial nerve course)^{33, 58}
- Brachial plexopathy if mechanism of injury or EMG/NCV studies are suggestive^{59, 60}

Note: Chest MRI is preferred study, but neck and/or shoulder (upper extremity) MRI can be approved depending on the suspected location of injury

NOTE: FOR ADDITIONAL ONCOLOGIC NECK MRI INDICATIONS, CLICK HERE

INDICATIONS FOR NECK AND BRAIN MRI COMBINATION STUDIES:

- Objective cranial nerve palsy (CN IX-XII) (for evaluation of the extracranial nerve course)^{33, 58}
- Bell's Palsy/hemifacial spasm that meets the above criteria⁵⁷
- For approved indications as noted above and being performed in a child under 8 years of age who will need anesthesia for the procedure and there is a suspicion of concurrent intracranial pathology²⁹

Indications for Internal Auditory Canal (IAC) MRI (Not including Brain)

- Unilateral non-pulsatile tinnitus
- Pulsatile tinnitus
- Suspected acoustic neuroma (Schwannoma) or cerebellar pontine angle tumor with any of the following signs and symptoms: unilateral hearing loss by audiometry, headache, disturbed balance or gait, unilateral tinnitus, facial weakness, or altered sense of taste



- Suspected cholesteatoma
- Suspected glomus tumor
- Asymmetric sensorineural hearing loss on audiogram
- Congenital/childhood sensorineural hearing loss suspected to be due to a structural abnormality⁶¹⁻⁶³ (CNVIII, the brain parenchyma, or the membranous labyrinth). CT is the preferred imaging modality for the osseous anatomy and malformations of the inner ear.
- CSF otorrhea (MRI/Nuclear Cisternography for intermittent leaks, CT for active leaks); there should be a high suspicion or confirmatory CSF fluid laboratory testing (Beta-2 transferrin assay)
- Bell's Palsy for evaluation of the extracranial nerve course -if atypical signs, slow resolution beyond three weeks, no improvement at four months, or facial twitching/spasms prior to onset⁵⁷

ADDITIONAL ONCOLOGIC INDICATIONS FOR ORBIT/FACE/SINUS/NECK MRI

Known tumor or cancer of skull base, orbits, sinuses, face, tongue, larynx, nasopharynx, pharynx, or salivary glands⁶⁴

- Initial staging³⁸
- Restaging during treatment
- Suspected recurrence or new metastases based on symptoms or examination findings
 - o New mass
 - Change in lymph nodes⁶⁵
- Surveillance appropriate for tumor type and stage

Indication for combination studies for the initial pre-therapy staging of cancer, OR active monitoring for recurrence as clinically indicated OR evaluation of suspected metastases

 < 5 concurrent studies to include CT or MRI of any of the following areas as appropriate depending on the cancer: Neck, Abdomen, Pelvis, Chest, Brain, Cervical Spine, Thoracic Spine or Lumbar Spine

Pre-operative/procedural evaluation

• Pre-operative evaluation for a planned surgery or procedure

Post- operative/procedural evaluation

• When imaging, physical, or laboratory findings indicate surgical or procedural complications

Further evaluation of indeterminate findings on prior imaging (unless follow up is otherwise specified within the guideline):



- For initial evaluation of an inconclusive finding on a prior imaging report that requires further clarification.³⁷
- One follow-up exam of a prior indeterminate MR/CT finding to ensure no suspicious interval change has occurred. (No further surveillance unless specified as highly suspicious or change was found on last follow-up exam)

BACKGROUND:

Magnetic resonance imaging (MRI) is used in the evaluation of face and neck region masses, trauma, and infection. The soft tissue contrast between normal and abnormal tissues provided by MRI is sensitive for differentiating between inflammatory disease and malignant tumors and permits the precise delineation of tumor margins. MRI is used for therapy planning and follow-up of face and neck neoplasms. It is also used for the evaluation of neck lymphadenopathy and vocal cord lesions.

CT scanning remains the study of choice for the imaging evaluation of acute and chronic inflammatory diseases of the sinonasal cavities. MRI is not considered the first-line study for routine sinus imaging because of limitations in the definition of the bony anatomy and length of imaging time. MRI for confirmation of diagnosis of sinusitis is discouraged because of hypersensitivity (overdiagnosis) in comparison to CT without contrast. MRI, however, is superior to CT in differentiating inflammatory conditions from neoplastic processes. MRI may better depict intraorbital and intracranial complications in cases of aggressive sinus infection, as well as differentiating soft-tissue masses from inflammatory mucosal disease. MRI may also identify fungal invasive sinusitis or encephaloceles.

Anosmia – Nonstructural causes of anosmia include post viral symptoms, medications (Amitriptyline, Enalapril, Nifedipine, Propranolol, Penicillamine, Sumatriptan, Cisplatin, Trifluoperazine, Propylthiouracil). These should be considered prior to advanced imaging to look for a structural cause. Anosmia and dysgeusia have been reported as common early symptoms in patients with COVID-19, occurring in greater than 80 percent of patients. For isolated anosmia, imaging is typically not needed once the diagnosis of COVID has been made given the high association. As such, COVID testing should be done prior to imaging.⁶⁶⁻⁶⁸ MRI Orbits, Face, and Neck MRI rather than MRI Brain is the mainstay for directly imaging the olfactory apparatus and sinonasal or anterior cranial fossa tumors that may impair or directly involve the olfactory apparatus.³³

CSF (cerebrospinal fluid) leaks – For CSF rhinorrhea, Sinus CT is indicated when looking to characterize a bony defect. For CSF otorrhea, Temporal Bone CT is indicated. For intermittent leaks and complex cases, consider CT/MRI/Nuclear Cisternography. There should be a high suspicion or confirmatory CSF fluid laboratory testing (Beta-2 transferrin assay).^{69, 70}



Trigeminal Neuralgia – According to the International Headache Society, TN is defined as "a disorder characterized by recurrent unilateral brief electric shock-like pain, abrupt in onset and termination, limited to the distribution of one or more divisions of the trigeminal nerve and triggered by innocuous stimuli."⁷¹



REFERENCES

1. Hande PC, Talwar I. Multimodality imaging of the orbit. *Indian J Radiol Imaging*. Jul 2012;22(3):227-39. doi:10.4103/0971-3026.107184

 Kennedy TA, Corey AS, Policeni B, et al. ACR Appropriateness Criteria([®]) Orbits Vision and Visual Loss. *J Am Coll Radiol*. May 2018;15(5s):S116-s131. doi:10.1016/j.jacr.2018.03.023
 Margolin E. The swollen optic nerve: an approach to diagnosis and management. *Pract*

Neurol. Aug 2019;19(4):302-309. doi:10.1136/practneurol-2018-002057

4. Passi N, Degnan AJ, Levy LM. MR imaging of papilledema and visual pathways: effects of increased intracranial pressure and pathophysiologic mechanisms. *AJNR Am J Neuroradiol*. May 2013;34(5):919-24. doi:10.3174/ajnr.A3022

5. Hata M, Miyamoto K. Causes and Prognosis of Unilateral and Bilateral Optic Disc Swelling. *Neuroophthalmology*. Aug 2017;41(4):187-191. doi:10.1080/01658107.2017.1299766

6. Fadzli F, Ramli N, Ramli NM. MRI of optic tract lesions: review and correlation with visual field defects. *Clin Radiol*. Oct 2013;68(10):e538-51. doi:10.1016/j.crad.2013.05.104

7. Kedar S, Ghate D, Corbett JJ. Visual fields in neuro-ophthalmology. *Indian J Ophthalmol*. Mar-Apr 2011;59(2):103-9. doi:10.4103/0301-4738.77013

8. Prasad S, Galetta SL. Approach to the patient with acute monocular visual loss. *Neurol Clin Pract*. Mar 2012;2(1):14-23. doi:10.1212/CPJ.0b013e31824cb084

9. Sadun AA, Wang MY. Abnormalities of the optic disc. *Handb Clin Neurol*. 2011;102:117-57. doi:10.1016/b978-0-444-52903-9.00011-x

10. Beck RW, Cleary PA, Anderson MM, Jr., et al. A randomized, controlled trial of corticosteroids in the treatment of acute optic neuritis. The Optic Neuritis Study Group. *N Engl J Med*. Feb 27 1992;326(9):581-8. doi:10.1056/nejm199202273260901

11. Consortium of Multiple Sclerosis Centers. 2018 MRI Protocol and Clinical Guidelines for MS. Consortium of Multiple Sclerosis Centers (CMSC). Updated May 22, 2018. Accessed January 23, 2023. https://www.mscare.org/page/MRI_protocol

12. Gala F. Magnetic resonance imaging of optic nerve. *Indian J Radiol Imaging*. Oct-Dec 2015;25(4):421-38. doi:10.4103/0971-3026.169462

13. Srikajon J, Siritho S, Ngamsombat C, Prayoonwiwat N, Chirapapaisan N. Differences in clinical features between optic neuritis in neuromyelitis optica spectrum disorders and in multiple sclerosis. *Mult Scler J Exp Transl Clin*. Jul-Sep 2018;4(3):2055217318791196. doi:10.1177/2055217318791196

14. Voss E, Raab P, Trebst C, Stangel M. Clinical approach to optic neuritis: pitfalls, red flags and differential diagnosis. *Ther Adv Neurol Disord*. Mar 2011;4(2):123-34. doi:10.1177/1756285611398702

15. Kaur K, Gurnani B, Devy N. Atypical optic neuritis - a case with a new surprise every visit. *GMS Ophthalmol Cases*. 2020;10:Doc11. doi:10.3205/oc000138

16. Phuljhele S, Kedar S, Saxena R. Approach to optic neuritis: An update. *Indian J Ophthalmol*. Sep 2021;69(9):2266-2276. doi:10.4103/ijo.IJO_3415_20

17. Lin KY, Ngai P, Echegoyen JC, Tao JP. Imaging in orbital trauma. *Saudi J Ophthalmol*. Oct 2012;26(4):427-32. doi:10.1016/j.sjopt.2012.08.002



18. Sung EK, Nadgir RN, Fujita A, et al. Injuries of the globe: what can the radiologist offer? *Radiographics*. May-Jun 2014;34(3):764-76. doi:10.1148/rg.343135120

19. Lee YJ, Sadigh S, Mankad K, Kapse N, Rajeswaran G. The imaging of osteomyelitis. *Quantitative imaging in medicine and surgery*. 2016;6(2):184-198.

doi:10.21037/qims.2016.04.01

20. Arunkumar JS, Naik AS, Prasad KC, Santhosh SG. Role of nasal endoscopy in chronic osteomyelitis of maxilla and zygoma: a case report. *Case Rep Med*. 2011;2011:802964. doi:10.1155/2011/802964

 Pakdaman MN, Sepahdari AR, Elkhamary SM. Orbital inflammatory disease: Pictorial review and differential diagnosis. *World J Radiol*. Apr 28 2014;6(4):106-15. doi:10.4329/wjr.v6.i4.106
 Kadom N. Pediatric strabismus imaging. *Curr Opin Ophthalmol*. Sep 2008;19(5):371-8. doi:10.1097/ICU.0b013e328309f165

23. Demer JL, Clark RA, Kono R, Wright W, Velez F, Rosenbaum AL. A 12-year, prospective study of extraocular muscle imaging in complex strabismus. *J aapos*. Dec 2002;6(6):337-47. doi:10.1067/mpa.2002.129040

24. Engle EC. The genetic basis of complex strabismus. *Pediatr Res*. Mar 2006;59(3):343-8. doi:10.1203/01.pdr.0000200797.91630.08

25. Behbehani R. Clinical approach to optic neuropathies. *Clin Ophthalmol*. Sep 2007;1(3):233-46.

26. Wingerchuk DM, Banwell B, Bennett JL, et al. International consensus diagnostic criteria for neuromyelitis optica spectrum disorders. *Neurology*. Jul 14 2015;85(2):177-89. doi:10.1212/wnl.000000000001729

27. de Graaf P, Göricke S, Rodjan F, et al. Guidelines for imaging retinoblastoma: imaging principles and MRI standardization. *Pediatr Radiol*. Jan 2012;42(1):2-14. doi:10.1007/s00247-011-2201-5

28. Razek AA, Elkhamary S. MRI of retinoblastoma. *Br J Radiol*. Sep 2011;84(1005):775-84. doi:10.1259/bjr/32022497

29. Lawson GR. Controversy: Sedation of children for magnetic resonance imaging. *Arch Dis Child*. Feb 2000;82(2):150-3. doi:10.1136/adc.82.2.150

30. Kirsch CFE, Bykowski J, Aulino JM, et al. ACR Appropriateness Criteria([®]) Sinonasal Disease. *J Am Coll Radiol*. Nov 2017;14(11s):S550-s559. doi:10.1016/j.jacr.2017.08.041

31. Gavito-Higuera J, Mullins CB, Ramos-Duran L, Sandoval H, Akle N, Figueroa R. Sinonasal Fungal Infections and Complications: A Pictorial Review. *J Clin Imaging Sci*. 2016;6:23. doi:10.4103/2156-7514.184010

32. Rosenfeld RM, Piccirillo JF, Chandrasekhar SS, et al. Clinical practice guideline (update): adult sinusitis. *Otolaryngol Head Neck Surg*. Apr 2015;152(2 Suppl):S1-s39. doi:10.1177/0194599815572097

33. American College of Radiology. ACR Appropriateness Criteria[®] Cranial Neuropathy. American College of Radiology (ACR). Updated 2022. Accessed January 22, 2023. https://acsearch.acr.org/docs/69509/Narrative/



34. Rouby C, Thomas-Danguin T, Vigouroux M, et al. The lyon clinical olfactory test: validation and measurement of hyposmia and anosmia in healthy and diseased populations. *Int J Otolaryngol*. 2011;2011:203805. doi:10.1155/2011/203805

35. Zaghouani H, Slim I, Zina NB, Mallat N, Tajouri H, Kraiem C. Kallmann syndrome: MRI findings. *Indian J Endocrinol Metab*. Oct 2013;17(Suppl 1):S142-5. doi:10.4103/2230-8210.119536

36. Pincus DJ, Armstrong MB, Thaller SR. Osteomyelitis of the craniofacial skeleton. *Semin Plast Surg*. 2009;23(2):73-79. doi:10.1055/s-0029-1214159

37. Koeller KK. Radiologic Features of Sinonasal Tumors. *Head Neck Pathol*. Mar 2016;10(1):1-12. doi:10.1007/s12105-016-0686-9

38. Kuno H, Onaya H, Fujii S, Ojiri H, Otani K, Satake M. Primary staging of laryngeal and hypopharyngeal cancer: CT, MR imaging and dual-energy CT. *Eur J Radiol*. Jan 2014;83(1):e23-35. doi:10.1016/j.ejrad.2013.10.022

39. Haynes J, Arnold KR, Aguirre-Oskins C, Chandra S. Evaluation of neck masses in adults. *Am Fam Physician*. May 15 2015;91(10):698-706.

40. Raju N, Ishwar P, Banerjee R. Role of multislice computed tomography and threedimensional rendering in the evaluation of maxillofacial injuries. Original Article. *Journal of Oral and Maxillofacial Radiology*. September 1, 2017 2017;5(3):67-73. doi:10.4103/jomr.jomr_25_17
41. Echo A, Troy JS, Hollier LH, Jr. Frontal sinus fractures. *Semin Plast Surg*. 2010;24(4):375-382. doi:10.1055/s-0030-1269766

42. Kozakiewicz M, Olszycki M, Arkuszewski P, Stefańczyk L. [Magnetic resonance imaging in facial injuries and digital fusion CT/MRI]. *Otolaryngol Pol*. 2006;60(6):911-6. Zmiany pourazowe twarzy w obrazach MR oraz obrazach cyfrowej fuzji TK/MR.

43. Hughes MA, Frederickson AM, Branstetter BF, Zhu X, Sekula RF, Jr. MRI of the Trigeminal Nerve in Patients With Trigeminal Neuralgia Secondary to Vascular Compression. *AJR Am J Roentgenol*. Mar 2016;206(3):595-600. doi:10.2214/ajr.14.14156

44. Pakalniskis MG, Berg AD, Policeni BA, et al. The Many Faces of Granulomatosis With Polyangiitis: A Review of the Head and Neck Imaging Manifestations. *AJR Am J Roentgenol*. Dec 2015;205(6):W619-29. doi:10.2214/ajr.14.13864

45. American College of Radiology. ACR Appropriateness Criteria[®] Neck Mass/Adenopathy. American College of Radiology. Updated 2018. Accessed January 23, 2023.

https://acsearch.acr.org/docs/69504/Narrative/

46. Pynnonen MA, Gillespie MB, Roman B, et al. Clinical Practice Guideline: Evaluation of the Neck Mass in Adults. *Otolaryngol Head Neck Surg*. Sep 2017;157(2_suppl):S1-s30. doi:10.1177/0194599817722550

47. American College of Radiology. ACR Appropriateness Criteria® Thyroid Disease. American College of Radiology. Updated 2018. Accessed January 22, 2023.

https://acsearch.acr.org/docs/3102386/Narrative/

48. Gharib H, Papini E, Garber JR, et al. AMERICAN ASSOCIATION OF CLINICAL

ENDOCRINOLOGISTS, AMERICAN COLLEGE OF ENDOCRINOLOGY, AND ASSOCIAZIONE MEDICI ENDOCRINOLOGI MEDICAL GUIDELINES FOR CLINICAL PRACTICE FOR THE DIAGNOSIS AND



MANAGEMENT OF THYROID NODULES--2016 UPDATE. *Endocr Pract*. May 2016;22(5):622-39. doi:10.4158/ep161208.Gl

49. Lin YS, Wu HY, Lee CW, Hsu CC, Chao TC, Yu MC. Surgical management of substernal goitres at a tertiary referral centre: A retrospective cohort study of 2,104 patients. *Int J Surg*. Mar 2016;27:46-52. doi:10.1016/j.ijsu.2016.01.032

50. Meyer AC, Kimbrough TG, Finkelstein M, Sidman JD. Symptom duration and CT findings in pediatric deep neck infection. *Otolaryngol Head Neck Surg*. Feb 2009;140(2):183-6. doi:10.1016/j.otohns.2008.11.005

51. Burke CJ, Thomas RH, Howlett D. Imaging the major salivary glands. *Br J Oral Maxillofac Surg*. Jun 2011;49(4):261-9. doi:10.1016/j.bjoms.2010.03.002

52. Ren YD, Li XR, Zhang J, Long LL, Li WX, Han YQ. Conventional MRI techniques combined with MR sialography on T2-3D-DRIVE in Sjögren syndrome. *Int J Clin Exp Med*. 2015;8(3):3974-82.

53. Dankbaar JW, Pameijer FA. Vocal cord paralysis: anatomy, imaging and pathology. *Insights Imaging*. Dec 2014;5(6):743-51. doi:10.1007/s13244-014-0364-y

54. Earwood JS, Rogers TS, Rathjen NA. Ear Pain: Diagnosing Common and Uncommon Causes. *Am Fam Physician*. Jan 1 2018;97(1):20-27.

55. Khan MA, Rafiq S, Lanitis S, et al. Surgical treatment of primary hyperparathyroidism: description of techniques and advances in the field. *Indian J Surg*. Aug 2014;76(4):308-15. doi:10.1007/s12262-013-0898-0

56. Piciucchi S, Barone D, Gavelli G, Dubini A, Oboldi D, Matteuci F. Primary hyperparathyroidism: imaging to pathology. *J Clin Imaging Sci*. 2012;2:59. doi:10.4103/2156-7514.102053

57. Quesnel AM, Lindsay RW, Hadlock TA. When the bell tolls on Bell's palsy: finding occult malignancy in acute-onset facial paralysis. *Am J Otolaryngol*. Sep-Oct 2010;31(5):339-42. doi:10.1016/j.amjoto.2009.04.003

58. Mumtaz S, Jensen MB. Facial neuropathy with imaging enhancement of the facial nerve: a case report. *Future Neurol*. Nov 1 2014;9(6):571-576. doi:10.2217/fnl.14.55

59. Vijayasarathi A, Chokshi FH. MRI of the brachial plexus: A practical review. *Appl Radiol*. 2016;45(4):9-18.

60. American College of Radiology. ACR Appropriateness Criteria[®] Plexopathy. American College of Radiology (ACR). Updated 2021. Accessed January 23, 2023.

https://acsearch.acr.org/docs/69487/Narrative/

61. Joshi VM, Navlekar SK, Kishore GR, Reddy KJ, Kumar EC. CT and MR imaging of the inner ear and brain in children with congenital sensorineural hearing loss. *Radiographics*. May-Jun 2012;32(3):683-98. doi:10.1148/rg.323115073

62. Dewan K, Wippold FJ, 2nd, Lieu JE. Enlarged vestibular aqueduct in pediatric sensorineural hearing loss. *Otolaryngol Head Neck Surg*. Apr 2009;140(4):552-8. doi:10.1016/j.otohns.2008.12.035

63. Ralli M, Rolesi R, Anzivino R, Turchetta R, Fetoni AR. Acquired sensorineural hearing loss in children: current research and therapeutic perspectives. *Acta Otorhinolaryngol Ital*. Dec



2017;37(6):500-508. Sordità infantile acquisita: stato dell'arte della ricerca e prospettive terapeutiche. doi:10.14639/0392-100x-1574

64. Razek AA, Huang BY. Soft tissue tumors of the head and neck: imaging-based review of the WHO classification. *Radiographics*. Nov-Dec 2011;31(7):1923-54. doi:10.1148/rg.317115095

65. Hoang JK, Vanka J, Ludwig BJ, Glastonbury CM. Evaluation of cervical lymph nodes in head and neck cancer with CT and MRI: tips, traps, and a systematic approach. *AJR Am J Roentgenol*. Jan 2013;200(1):W17-25. doi:10.2214/ajr.12.8960

66. Geyer M, Nilssen E. Evidence-based management of a patient with anosmia. *Clin Otolaryngol*. Oct 2008;33(5):466-9. doi:10.1111/j.1749-4486.2008.01819.x

67. Lechien JR, Chiesa-Estomba CM, De Siati DR, et al. Olfactory and gustatory dysfunctions as a clinical presentation of mild-to-moderate forms of the coronavirus disease (COVID-19): a multicenter European study. *Eur Arch Otorhinolaryngol*. Aug 2020;277(8):2251-2261. doi:10.1007/s00405-020-05965-1

68. Saniasiaya J, Islam MA, Abdullah B. Prevalence of Olfactory Dysfunction in Coronavirus Disease 2019 (COVID-19): A Meta-analysis of 27,492 Patients. *Laryngoscope*. Apr 2021;131(4):865-878. doi:10.1002/lary.29286

69. Mantur M, Łukaszewicz-Zając M, Mroczko B, et al. Cerebrospinal fluid leakage--reliable diagnostic methods. *Clin Chim Acta*. May 12 2011;412(11-12):837-40. doi:10.1016/j.cca.2011.02.017

70. Selcuk H, Albayram S, Ozer H, et al. Intrathecal gadolinium-enhanced MR cisternography in the evaluation of CSF leakage. *AJNR Am J Neuroradiol*. Jan 2010;31(1):71-5. doi:10.3174/ajnr.A1788

71. Headache Classification Committee of the International Headache Society (IHS) The International Classification of Headache Disorders, 3rd edition. *Cephalalgia*. Jan 2018;38(1):1-211. doi:10.1177/0333102417738202



POLICY HISTORY

Date	Summary
May 2023	Updated references Updated background Added: • Combo Orbit/Brain MRI -Suspected retinoblastoma
	 Combo Neck/Brain MRI -Bell's Palsy/hemifacial spasm that meets the above criteria Section on further evaluation of indeterminate or questionable findings on prior imaging
	 General Information moved to beginning of guideline with added statement on clinical indications not addressed in this guideline Removed additional resources
March 2022	Updated references Added New Combo statement Orbit • Clarified: • Optic neuritis • If atypical presentation (bilateral, absence of pain, optic nerve hemorrhages, severe visual impairment, lack of response to steroids, poor recovery or recurrence) • If needed to confirm optic neuritis and rule out compressive lesions (combo section) • Complex strabismus syndromes (with ophthalmoplegia or ophthalmoparesis) Sinus • Re-ordered indications • Reformatted and updated backgrounds • Clarified: • Abscess • Facial trauma - Concern for soft tissue injury to further evaluate for treatment or surgical planning • Deleted: • Physical findings of direct facial bone injury Neck • Reformatted indications • Added:
	 Mass or abnormality found on other imaging study and needing further evaluation Clarified



 Non thyroid masses 	
 Thyroid imaging 	
 Abscess 	



Reviewed / Approved by NIA Clinical Guideline Committee

Disclaimer: National Imaging Associates, Inc. (NIA) authorization policies do not constitute medical advice and are not intended to govern or otherwise influence the practice of medicine. These policies are not meant to supplant your normal procedures, evaluation, diagnosis, treatment and/or care plans for your patients. Your professional judgement must be exercised and followed in all respects with regard to the treatment and care of your patients. These policies apply to all Evolent Health LLC subsidiaries including, but not limited to, National Imaging Associates ("NIA"). The policies constitute only the reimbursement and coverage guidelines of NIA. Coverage for services varies for individual members in accordance with the terms and conditions of applicable Certificates of Coverage, Summary Plan Descriptions, or contracts with governing regulatory agencies. NIA reserves the right to review and update the guidelines at its sole discretion. Notice of such changes, if necessary, shall be provided in accordance with the terms and conditions of provider agreements and any applicable laws or regulations.





*National Imaging Associates, Inc.		
Clinical guidelines	Original Date: September 1997	
BRAIN (HEAD) MRA/MRV		
CPT Codes: 70544, 70545, 70546	Last Revised Date: May 2023	
Guideline Number: NIA_CG_004-2	Implementation Date: January 2024	

GENERAL INFORMATION

- It is an expectation that all patients receive care/services from a licensed clinician. All appropriate supporting documentation, including recent pertinent office visit notes, laboratory data, and results of any special testing must be provided. If applicable: All prior relevant imaging results and the reason that alternative imaging cannot be performed must be included in the documentation submitted.
- Where a specific clinical indication is not directly addressed in this guideline, medical necessity determination will be made based on widely accepted standard of care criteria. These criteria are supported by evidence-based or peer-reviewed sources such as medical literature, societal guidelines and state/national recommendations.

INDICATIONS FOR BRAIN (HEAD) MR Angiography/MR Venography

Brain MRI/MRA are not approvable simultaneously unless they meet the criteria described below in the Indications for <u>Brain MRI/Brain MRA combination studies</u> section. If there is a combination request* for an overlapping body part, either requested at the same time or sequentially (within the past 3 months) the results of the prior study should be:

- Inconclusive or show a need for additional or follow up imaging evaluation OR
- The office notes should clearly document an indication why overlapping imaging is needed and how it will change management for the patient.

(*Unless approvable in the <u>combination section</u> as noted in the guidelines)

For evaluation of suspected intracranial vascular disease^{1, 2}

- Aneurysm screening
 - Screening for intracranial aneurysm if two or more first-degree family members (parent brother, sister, or child) with history of intracranial aneurysm
 - Repeat study is recommended every 5 years³

Page **1** of **17** Brain (Head) MRA_MRV

*National Imaging Associates, Inc. (NIA) is a subsidiary of Evolent Health LLC. © 1997-2024 National Imaging Associates, Inc., All Rights Reserved.

- For one first degree relative with aneurysm, asymptomatic screening is not indicated would require a neurological sign or symptom supporting clinical concern for aneurysm.⁴⁻⁶
- Screening for aneurysm in polycystic kidney disease (in adults), Loeys-Dietz syndrome*, fibromuscular dysplasia, spontaneous coronary arteries dissection (SCAD), or known aortic coarctation (after age 10)⁷⁻¹⁵

*For Loeys-Dietz imaging should be repeated at least every two years

• Vascular abnormalities

- Suspected vascular malformation (arteriovenous malformation (AVM) or dural arteriovenous fistula) in patient with previous or indeterminate imaging study
- Thunderclap headache with continued concern for underlying vascular abnormality (i.e. aneurysm or reversible cerebral vasoconstriction syndrome) after initial negative brain imaging ¹⁶

Note: Negative brain CT < 6 hours after headache onset excludes subarachnoid hemorrhage in neurologically intact patients. MRI lacks sensitivity in excluding subarachnoid hemorrhage less than 24 hours after headache onset.^{17, 18}

- Headache associated with exercise, exertion, Valsalva, or sexual activity¹⁸
- Isolated third nerve palsy (oculomotor) with pupil involvement to evaluate for aneurysm¹⁹
- Pulsatile tinnitus to identify a suspected arterial vascular etiology^{20, 21}

Note: MRI is the study of choice for detecting cavernomas, developmental venous anomalies and capillary telangiectasia (see <u>background</u>)²²

• Cerebrovascular Disease

- o Ischemic
 - Recent ischemic stroke or transient ischemic attack (See <u>background</u>)^{23, 24}

Note: For remote strokes with no prior vascular imaging, imaging can be considered based on location/type of stroke and documented potential to change management

- Known or suspected vertebrobasilar insufficiency (VBI) in patients with symptoms such as dizziness, vertigo, headaches, diplopia, blindness, vomiting, ataxia, weakness in both sides of the body, or abnormal speech^{19, 25-27}
- o Hemorrhagic
 - Known subarachnoid hemorrhage (SAH) CTA is favored over MRA
 - Known cerebral intraparenchymal hemorrhage with concern for underlying vascular abnormality
- o Venous-<u>MRV</u>†
 - Suspected central venous thrombosis (dural sinus thrombosis)^{28, 29}
 - Distinguishing benign intracranial hypertension (pseudotumor cerebri) from dural sinus thrombosis^{30, 31}

- Sickle cells disease (ischemic and/or hemorrhagic)^{32, 33}
 - Neurological signs or symptoms in sickle cell patients
 - High stroke risk in sickle cell patients (2 16 years of age) with a transcranial doppler velocity > 200
- Vasculitis with initial laboratory workup (such as ESR, CRP, serology)³⁴
 - Suspected secondary CNS vasculitis based on neurological sign or symptoms in the setting of an underlying systemic disease with abnormal inflammatory markers or autoimmune antibodies
 - Suspected primary CNS vasculitis based on neurological signs and symptoms with completed infectious/inflammatory lab work-up^{35, 36}
 - o Giant cell arteritis with suspected intracranial involvement³⁷⁻⁴⁰
- Other intracranial vascular disease
 - Suspected Moyomoya disease^{41, 42}
 - Suspected reversible cerebral vasoconstriction syndrome⁴³

For evaluation of known intracranial vascular disease^{1, 2}

- Known intracranial aneurysm, treated aneurysm, or known vascular malformation (i.e., AVM or dural arteriovenous fistula)
- Known vertebrobasilar insufficiency with new or worsening signs or symptoms^{25, 27}
- Known vasculitis, reversible cerebral vasoconstriction syndrome or Moyomoya disease^{35, 41-44}

Pre-operative/procedural evaluation for brain/skull surgery

- Pre-operative evaluation for a planned surgery or procedure
- Refractory trigeminal neuralgia when done for surgical planning⁴⁵

Post-operative/procedural evaluation^{46, 47}

• A follow-up study may be needed to help evaluate a patient's progress after treatment, procedure, intervention, or surgery. Documentation requires a medical reason that clearly indicates why additional imaging is needed for the type and area(s) requested

Further evaluation of indeterminate or questionable findings on prior imaging:

- For initial evaluation of an inconclusive finding on a prior imaging report that requires further clarification.
- One follow-up exam of a prior indeterminate MR/CT finding to ensure no suspicious interval change has occurred. (No further surveillance unless specified as highly suspicious or change was found on last follow-up exam)

Indications for Brain MRA/Neck MRA combination studies^{1, 2}



- Recent ischemic stroke or transient ischemic attack (TIA)²⁴ (also in combo section)
- Note: For remote strokes with no prior vascular imaging, imaging can be considered based on location/type of stroke and documented potential to change management
- Known or suspected vertebrobasilar insufficiency (VBI) in patients with symptoms such as dizziness, vertigo, headaches, diplopia, blindness, vomiting, ataxia, weakness in both sides of the body, or abnormal speech²⁵⁻²⁷
- Suspected carotid or vertebral artery dissection; secondary to trauma or spontaneous due to weakness of vessel wall^{48, 49}
- Follow-up of known carotid or vertebral artery dissection within 3-6 months for evaluation of recanalization and/or to guide anticoagulation treatment⁵⁰⁻⁵²
- Asymptomatic patients with an abnormal ultrasound of the neck or carotid duplex imaging (e.g., carotid stenosis ≥ 70%, technically limited study, aberrant direction of flow in the carotid or vertebral arteries) and patient is surgery or angioplasty candidate⁵³⁻⁵⁵
- Symptomatic patients with an abnormal ultrasound of the neck or carotid duplex imaging (e.g., carotid stenosis ≥ 50%, technically limited study, aberrant direction of flow in the carotid or vertebral arteries) and patient is surgery or angioplasty candidate^{53, 56}
- Pulsatile tinnitus to identify a suspected arterial vascular etiology^{20, 21}

Indications for Brain MRI/Brain MRA combination studies^{1, 2}

- Recent ischemic stroke or transient ischemic attack (TIA)
- Thunderclap headache with continued concern for underlying vascular abnormality (i.e., aneurysm or reversible cerebral vasoconstriction syndrome) after initial negative brain imaging¹⁶

Note: Negative brain CT < 6 hours after headache onset excludes subarachnoid hemorrhage in neurologically intact patients. MRI lacks sensitivity in excluding subarachnoid hemorrhage less than 24 hours after headache onset.^{17, 18}

- Acute, sudden onset of headache with personal history of a vascular abnormality or first-degree family history of aneurysm
- Headache associated with exercise, exertion, Valsalva or sexual activity¹⁸
- Suspected venous thrombosis (dural sinus thrombosis) MRI/<u>MRV</u>+
- Neurological signs or symptoms in sickle cell patients
- High stroke risk in sickle cell patients (2 16 years of age) with a transcranial doppler velocity > 200

Indications for Brain MRI/Brain MRA/Neck MRA combination studies

- Recent ischemic stroke or transient ischemic attack (TIA)^{1, 2, 57}
- Approved indications as noted above and being performed in a child under 8 years of age who will need anesthesia for the procedure and there is a suspicion of concurrent intracranial pathology⁵⁸



Any Combination of Brain MRA/Neck MRA/Brain MRI with IAC

• Pulsatile tinnitus with concern for a suspected arterial vascular and/or intracranial etiology^{20, 57}

*Note: CTA and MRA are generally comparable noninvasive imaging alternatives each with their own advantages and disadvantages. Brain MRI can be combined with Brain CTA/Neck CTA.

BACKGROUND

Magnetic resonance angiography (MRA) or magnetic resonance venography (MRV) can be used as a first-line investigation of intracranial vascular disease. It is an alternative to invasive intra-catheter angiography that was once the mainstay for the investigation of intracranial vascular disease. MRA/MRV may use a contrast agent, gadolinium, which is non-iodine-based, for better visualization. It can be used in patients who have history of contrast allergy and who are at high risk of kidney failure. A single authorization covers both MRA and MRV.

The three different techniques of MRA/MRV include time of flight (both 2D and 3D TOF), phase contrast (PC), and contrast-enhanced angiography. Time of flight MRA takes advantage of the phenomena of flow-related enhancement and is the preferred MRA technique due to the speed at which the exam can be acquired.

MRA and Cerebral Aneurysms – Studies that compared MRA with catheter angiography in detecting aneurysms found that MRA could find 77% - 94% of the aneurysms previously diagnosed by catheter angiography that were larger than 5 mm. For aneurysms smaller than 5 mm, MRI detected only 10% - 60% of those detected with catheter angiography. On the other hand, aneurysms that were missed by catheter angiography in patients with acute subarachnoid hemorrhage were detected with MRA due to the much larger number of projections available with MRA.⁵⁹ The decrease in specificity, when compared with CTA, is reported to have false-positive cases related to normal vascular variants of infundibular origin of vessels and vessel loops. Limitations of MRA head include required safety screening and relatively long acquisition time in urgent clinical scenario.

MRA and PCKD^{13-15, 60}

Screening imaging every 5 years, and annual follow-up imaging in patients in with a known intracranial aneurysm is recommended. The current literature recommends initial screening by the age of 30 years and earlier if there is a strong family history of intracranial aneurysm. Screening is generally not recommended is the pediatric population (less than 18 years). No upper age limit for screening patients with ADPKD has been recommended.

MRA and Cerebral Arteriovenous Malformations (AVM) – Brain arteriovenous malformation (AVM) may cause intracranial hemorrhage and is usually treated by surgery. 3D TOF-MRA is commonly used during the planning of radiosurgery to delineate the AVM nidus, but it is not highly specific for the



detection of a small residual AVM aft er radiosurgery. There is no evidence to support screening of first-degree relatives for AVMs⁶¹. The risk of having an AVM may be higher than in the general population, but absolute risk is low.

MRA and non-aneurysmal vascular malformations – Non-aneurysmal vascular malformations can be divided in low flow vascular malformations and high flow vascular malformations. Low flow vascular malformations include dural venous anomalies (DVA), cavernomas, and capillary telangiectasias. High flow vascular malformations include AVM and dural arteriovenous fistulas (dAVF). For low flow malformations, MRI is the study of choice. There is limited medical literature to support vascular imagining (CTA or MRA). CTA plays a limited role in the assessment of cavernoma but may be used to demonstrate a DVA. MRA is not usually helpful in the assessment of cavernoma, capillary telangiectasia, and DVA. Vascular imaging is indicated in high flow vascular malformations.^{1, 2, 22}

MRA vs CTA for CVA – Preferred vascular imaging of the head and neck includes non-contrast head MRA and contrast-enhanced neck MRA. MRA may not be able to be performed in patients with claustrophobia, morbid obesity, or implanted device, but it can be useful in patients with renal failure or contrast allergies. For acute stroke, CTA is preferred after CT (to rule out hemorrhage) and to look for thrombus/possible intervention that is time sensitive.⁶²

MRA and recent stroke or transient ischemic attack – A stroke or central nervous system infarction is defined as "brain, spinal cord, or retinal cell death attributable to ischemia, based on neuropathological, neuroimaging, and/or clinical evidence of permanent injury. ... Ischemic stroke specifically refers to central nervous system infarction accompanied by overt symptoms, whereas silent infarction causes no known symptoms."⁶³ If imaging or pathology is not available, a clinical stroke is diagnosed by symptoms persisting for more than 24 hours. Ischemic stroke can be further classified by the type and location of ischemia and the presumed etiology of the brain injury. These include large-artery atherosclerotic occlusion (extracranial or intracranial), cardiac embolism, small-vessel disease and less commonly dissection, hypercoagulable states, sickle cell disease and undetermined causes.⁶⁴ TIAs in contrast, "are a brief episode of neurological dysfunction caused by focal brain or retinal ischemia, with clinical symptoms typically lasting less than one hour, and without evidence of acute infarction on imaging."⁶⁵ On average, the annual risk of future ischemic stroke after a TIA or initial ischemic stroke is 3–4%, with an incidence as high as 11% over the next 7 days and 24–29% over the following 5 years. This has significantly decreased in the last half century due to advances in secondary prevention.⁶⁶

Therefore, when revascularization therapy is not indicated or available in patients with an ischemic stroke or TIA, the focus of the work-up is on secondary prevention. This includes noninvasive vascular imaging to identify the underlying etiology, assess immediate complications and risk of future stroke. The majority of stroke evaluations take place in the inpatient setting. Admitting TIA patients is reasonable if they present within 72 hours and have an ABCD(2) score \geq 3, indicating high risk of early recurrence, or the evaluation cannot be rapidly completed on an outpatient basis (Easton, 2009). Minimally, both stroke and TIA should have an evaluation for high-risk modifiable factors, such as

Page **6** of **17** Brain (Head) MRA_MRV



*National Imaging Associates, Inc. (NIA) is a subsidiary of Evolent Health LLC. © 1997-2024 National Imaging Associates, Inc., All Rights Reserved. carotid stenosis atrial fibrillation, as the cause of ischemic symptoms.⁶⁴ Diagnostic recommendations include neuroimaging evaluation as soon as possible, preferably with magnetic resonance imaging, including DWI; noninvasive imaging of the extracranial vessels should be performed, and noninvasive imaging of intracranial vessels is reasonable.²³

Patients with a history of stroke and recent workup with new signs or symptoms indicating progression or complications of the initial CVA should have repeat brain imaging as an initial study. Patients with remote or silent strokes discovered on imaging should be evaluated for high-risk modifiable risk factors based on the location and type of the presumed etiology of the brain injury.

MRA and Intracerebral Hemorrhage – MRA is useful as a screening tool for an underlying vascular abnormality⁶⁷ in the evaluation of spontaneous intracerebral hemorrhage (ICH). Etiologies of spontaneous ICH include tumor, vascular malformation, aneurysm, hypertensive arteriopathy, cerebral amyloid angiopathy, venous thrombosis, vasculitis, RCVS, drug-induced vasospasm, venous sinus thrombosis, Moyomoya disease, anticoagulant use and hemorrhagic transformation of an ischemic infarct. History can help point to a specific etiology. Possible risk factors for the presence of underlying vascular abnormalities include age younger than 65, female, lobar or intraventricular location, and the absence of hypertension or impaired coagulation.

MRV – A pitfall of the TOF technique, particularly 3D TOF, is that in areas of slowly flowing blood, turbulence, or blood which flows in the imaging plane there can be regions of absent or diminished signal. The signal loss can be confused with vascular occlusion or thrombi. To avoid this pitfall, MRA performed after the intravenous administration of gadolinium-based contrast agents is utilized at many facilities.

Intracranial magnetic resonance venography (MRV) is used primarily to evaluate the patency of the venous sinuses. The study can be performed with TOF, Phase contrast and IV contrast-enhanced techniques. Delayed images to allow for enhancement of the venous system are required to obtain images when intravenous gadolinium-enhanced studies are undertaken.

Saturation pulses are utilized in studies not undertaken with intravenous contrast to help eliminate flow-related signal in a specified direction and thus display the desired arterial or venous structures on their own. In cranial applications, saturation pulses applied at the inferior margin of the imaging field eliminate signal from arterial flow in order to visualize the veins. Conversely, superior saturation pulses are used to eliminate venous flow-related enhancement when evaluation of the arterial structures is desired.⁶⁸

†MRV and Central Venous Thrombosis – a MR Venogram is indicated for the evaluation of a central venous thrombosis/dural sinus thrombosis. The most frequent presentations are isolated headache, intracranial hypertension syndrome (headache, nausea/vomiting, transient visual obscurations, pulsatile tinnitus, CN VI palsy, papilledema),⁶⁹ seizures, focal neurological deficits, and encephalopathy. Risk factors are hypercoagulable states inducing genetic prothrombotic conditions, antiphospholipid

Page **7** of **17** Brain (Head) MRA_MRV



syndrome and other acquired prothrombotic diseases (such as cancer), oral contraceptives, pregnancy, puerperium (6 weeks postpartum), infections, and trauma. COVID-19 infection is associated with hypercoagulability, a thromboinflammatory response, and an increased incidence of venous thromboembolic events (VTE).^{70, 71} Since venous thrombosis can cause SAH, infarctions, and hemorrhage, parenchymal imaging with MRI/CT is also appropriate.⁷²⁻⁷⁴

Combination MRI/MRA of the Brain – This is one of the most misused combination studies and other than what is indicated above these examinations should be ordered in sequence, not together. Vascular abnormalities can be visualized on the brain MRI.

Patients presenting with a new migraine with aura (especially an atypical or complex aura) can mimic a transient ischemic attack or an acute stroke. If there is a new neurologic deficit, imaging should be guided by concern for cerebrovascular disease, not that the patient has a headache.¹⁶

MRA and dissection- Craniocervical dissections can be spontaneous or traumatic. Patients with blunt head or neck trauma who meet Denver Screening criteria should be assessed for cerebrovascular injury (although about 20% will not meet criteria). The criteria include focal or lateralizing neurological deficits (not explained by head CT); infarct on head CT; face, basilar skull, or cervical spine fractures; cervical hematomas that are not expanding; Glasgow coma score less than 8 without CT findings; massive epistaxis; cervical bruit or thrill.^{48, 75-77} Spontaneous dissection presents with headache, neck pain with neurological signs or symptoms. There is often minor trauma or precipitating factor (i.e., exercise, neck manipulation). Dissection is thought to occur due to weakness of the vessel wall, and there may be an underlying connective tissue disorder. Dissection of the extracranial vessels can extend intracranially and/or lead to thrombus which can migrate into the intracranial circulation, causing ischemia. Therefore, MRA of the head and neck is warranted.^{49, 78}



REFERENCES

1. Robertson RL, Palasis S, Rivkin MJ, et al. ACR Appropriateness Criteria[®] Cerebrovascular Disease-Child. *J Am Coll Radiol*. May 2020;17(5s):S36-s54. doi:10.1016/j.jacr.2020.01.036

2. Salmela MB, Mortazavi S, Jagadeesan BD, et al. ACR Appropriateness Criteria(®)

Cerebrovascular Disease. *J Am Coll Radiol*. May 2017;14(5s):S34-s61. doi:10.1016/j.jacr.2017.01.051 3. Chalouhi N, Chitale R, Jabbour P, et al. The case for family screening for intracranial aneurysms.

Neurosurg Focus. Dec 2011;31(6):E8. doi:10.3171/2011.9.Focus11210

4. Rinkel GJ, Ruigrok YM. Preventive screening for intracranial aneurysms. *Int J Stroke*. Jan 2022;17(1):30-36. doi:10.1177/17474930211024584

5. Risks and benefits of screening for intracranial aneurysms in first-degree relatives of patients with sporadic subarachnoid hemorrhage. *N Engl J Med*. Oct 28 1999;341(18):1344-50. doi:10.1056/nejm199910283411803

6. Brown RD, Jr., Huston J, Hornung R, et al. Screening for brain aneurysm in the Familial Intracranial Aneurysm study: frequency and predictors of lesion detection. *J Neurosurg*. Jun 2008;108(6):1132-8. doi:10.3171/jns/2008/108/6/1132

7. Hayes SN, Kim ESH, Saw J, et al. Spontaneous Coronary Artery Dissection: Current State of the Science: A Scientific Statement From the American Heart Association. *Circulation*. May 8 2018;137(19):e523-e557. doi:10.1161/cir.000000000000564

8. Hitchcock E, Gibson WT. A Review of the Genetics of Intracranial Berry Aneurysms and Implications for Genetic Counseling. *J Genet Couns*. Feb 2017;26(1):21-31. doi:10.1007/s10897-016-0029-8

9. Jung WS, Kim JH, Ahn SJ, et al. Prevalence of Intracranial Aneurysms in Patients with Aortic Dissection. *AJNR Am J Neuroradiol*. Nov 2017;38(11):2089-2093. doi:10.3174/ajnr.A5359

10. Egbe AC, Padang R, Brown RD, et al. Prevalence and predictors of intracranial aneurysms in patients with bicuspid aortic valve. *Heart*. Oct 2017;103(19):1508-1514. doi:10.1136/heartjnl-2016-311076

11. Rouchaud A, Brandt MD, Rydberg AM, et al. Prevalence of Intracranial Aneurysms in Patients with Aortic Aneurysms. *AJNR Am J Neuroradiol*. Sep 2016;37(9):1664-8. doi:10.3174/ajnr.A4827

12. Pickard SS, Prakash A, Newburger JW, Malek AM, Wong JB. Screening for Intracranial Aneurysms in Coarctation of the Aorta: A Decision and Cost-Effectiveness Analysis. *Circ Cardiovasc Qual Outcomes*. Aug 2020;13(8):e006406. doi:10.1161/circoutcomes.119.006406

 Xu HW, Yu SQ, Mei CL, Li MH. Screening for intracranial aneurysm in 355 patients with autosomaldominant polycystic kidney disease. *Stroke*. Jan 2011;42(1):204-6. doi:10.1161/strokeaha.110.578740
 Malhotra A, Wu X, Matouk CC, Forman HP, Gandhi D, Sanelli P. MR Angiography Screening and Surveillance for Intracranial Aneurysms in Autosomal Dominant Polycystic Kidney Disease: A Costeffectiveness Analysis. *Radiology*. May 2019;291(2):400-408. doi:10.1148/radiol.2019181399
 Flahault A, Joly D. Screening for Intracranial Aneurysms in Patients with Autosomal Dominant Polycystic Kidney Disease. *Clin J Am Soc Nephrol*. Aug 7 2019;14(8):1242-1244. doi:10.2215/cjn.02100219

16. Whitehead MT, Cardenas AM, Corey AS, et al. ACR Appropriateness Criteria[®] Headache. *J Am Coll Radiol*. Nov 2019;16(11s):S364-s377. doi:10.1016/j.jacr.2019.05.030



17. Marcolini E, Hine J. Approach to the Diagnosis and Management of Subarachnoid Hemorrhage. *West J Emerg Med*. Mar 2019;20(2):203-211. doi:10.5811/westjem.2019.1.37352

18. Headache Classification Committee of the International Headache Society (IHS) The International Classification of Headache Disorders, 3rd edition. *Cephalalgia*. Jan 2018;38(1):1-211. doi:10.1177/0333102417738202

19. Pula JH, Kwan K, Yuen CA, Kattah JC. Update on the evaluation of transient vision loss. *Clin Ophthalmol*. 2016;10:297-303. doi:10.2147/opth.S94971

20. Pegge SAH, Steens SCA, Kunst HPM, Meijer FJA. Pulsatile Tinnitus: Differential Diagnosis and Radiological Work-Up. *Curr Radiol Rep*. 2017;5(1):5. doi:10.1007/s40134-017-0199-7

21. Hofmann E, Behr R, Neumann-Haefelin T, Schwager K. Pulsatile tinnitus: imaging and differential diagnosis. *Dtsch Arztebl Int*. Jun 2013;110(26):451-8. doi:10.3238/arztebl.2013.0451

22. Lee M, Kim MS. Image findings in brain developmental venous anomalies. *J Cerebrovasc Endovasc Neurosurg*. Mar 2012;14(1):37-43. doi:10.7461/jcen.2012.14.1.37

23. Wintermark M, Sanelli PC, Albers GW, et al. Imaging recommendations for acute stroke and transient ischemic attack patients: A joint statement by the American Society of Neuroradiology, the American College of Radiology, and the Society of NeuroInterventional Surgery. *AJNR Am J Neuroradiol.* Nov-Dec 2013;34(11):E117-27. doi:10.3174/ajnr.A3690

24. Sanelli PC, Sykes JB, Ford AL, Lee JM, Vo KD, Hallam DK. Imaging and treatment of patients with acute stroke: an evidence-based review. *AJNR Am J Neuroradiol*. Jun 2014;35(6):1045-51. doi:10.3174/ajnr.A3518

25. Lima Neto AC, Bittar R, Gattas GS, et al. Pathophysiology and Diagnosis of Vertebrobasilar Insufficiency: A Review of the Literature. *Int Arch Otorhinolaryngol*. Jul 2017;21(3):302-307. doi:10.1055/s-0036-1593448

26. Pirau L, Lui F. Vertebrobasilar Insufficiency. StatPearls Publishing

Updated July 18, 2022. Accessed January 29, 2023. https://www.ncbi.nlm.nih.gov/books/NBK482259/ 27. Searls DE, Pazdera L, Korbel E, Vysata O, Caplan LR. Symptoms and signs of posterior circulation ischemia in the new England medical center posterior circulation registry. *Arch Neurol*. Mar 2012;69(3):346-51. doi:10.1001/archneurol.2011.2083

28. Ferro JM, Bousser MG, Canhão P, et al. European Stroke Organization guideline for the diagnosis and treatment of cerebral venous thrombosis - Endorsed by the European Academy of Neurology. *Eur Stroke J*. Sep 2017;2(3):195-221. doi:10.1177/2396987317719364

29. Saposnik G, Barinagarrementeria F, Brown RD, Jr., et al. Diagnosis and management of cerebral venous thrombosis: a statement for healthcare professionals from the American Heart Association/American Stroke Association. *Stroke*. Apr 2011;42(4):1158-92.

doi:10.1161/STR.0b013e31820a8364

30. Agarwal P, Kumar M, Arora V. Clinical profile of cerebral venous sinus thrombosis and the role of imaging in its diagnosis in patients with presumed idiopathic intracranial hypertension. *Indian J Ophthalmol*. Mar-Apr 2010;58(2):153-5. doi:10.4103/0301-4738.60092

31. Aldossary NM. Value of double - track sign in differentiating primary from thrombosed transverse sinus stenosis in patients presumed to have idiopathic intracranial hypertension. *eNeurologicalSci*. Mar 2018;10:22-25. doi:10.1016/j.ensci.2018.01.006



32. Thust SC, Burke C, Siddiqui A. Neuroimaging findings in sickle cell disease. *Br J Radiol*. Aug 2014;87(1040):20130699. doi:10.1259/bjr.20130699

33. Abboud MR, Cure J, Granger S, et al. Magnetic resonance angiography in children with sickle cell disease and abnormal transcranial Doppler ultrasonography findings enrolled in the STOP study. *Blood*. Apr 1 2004;103(7):2822-6. doi:10.1182/blood-2003-06-1972

34. Berlit P, Kraemer M. Cerebral vasculitis in adults: what are the steps in order to establish the diagnosis? Red flags and pitfalls. *Clin Exp Immunol*. Mar 2014;175(3):419-24. doi:10.1111/cei.12221
35. Godasi R, Pang G, Chauhan S, Bollu PC. Primary Central Nervous System Vasculitis. StatPearls Publishing. Updated October 12, 2022. Accessed January 23, 2023.

https://www.ncbi.nlm.nih.gov/books/NBK482476/

36. Zuccoli G, Pipitone N, Haldipur A, Brown RD, Jr., Hunder G, Salvarani C. Imaging findings in primary central nervous system vasculitis. *Clin Exp Rheumatol*. Jan-Feb 2011;29(1 Suppl 64):S104-9.

37. Abdel Razek AA, Alvarez H, Bagg S, Refaat S, Castillo M. Imaging spectrum of CNS vasculitis. *Radiographics*. Jul-Aug 2014;34(4):873-94. doi:10.1148/rg.344135028

38. Halbach C, McClelland CM, Chen J, Li S, Lee MS. Use of Noninvasive Imaging in Giant Cell Arteritis. *Asia Pac J Ophthalmol (Phila)*. Jul-Aug 2018;7(4):260-264. doi:10.22608/apo.2018133

39. Khan A, Dasgupta B. Imaging in Giant Cell Arteritis. *Curr Rheumatol Rep*. Aug 2015;17(8):52. doi:10.1007/s11926-015-0527-y

40. Koster MJ, Matteson EL, Warrington KJ. Large-vessel giant cell arteritis: diagnosis, monitoring and management. *Rheumatology (Oxford)*. Feb 1 2018;57(suppl_2):ii32-ii42. doi:10.1093/rheumatology/kex424

41. Ancelet C, Boulouis G, Blauwblomme T, et al. [Imaging Moya-Moya disease]. *Rev Neurol (Paris)*. Jan 2015;171(1):45-57. Imagerie du Moya-Moya. doi:10.1016/j.neurol.2014.11.004

42. Tarasów E, Kułakowska A, Lukasiewicz A, et al. Moyamoya disease: Diagnostic imaging. *Pol J Radiol*. Jan 2011;76(1):73-9.

43. Singhal AB, Topcuoglu MA, Fok JW, et al. Reversible cerebral vasoconstriction syndromes and primary angiitis of the central nervous system: clinical, imaging, and angiographic comparison. *Ann Neurol.* Jun 2016;79(6):882-94. doi:10.1002/ana.24652

44. Obusez EC, Hui F, Hajj-Ali RA, et al. High-resolution MRI vessel wall imaging: spatial and temporal patterns of reversible cerebral vasoconstriction syndrome and central nervous system vasculitis. *AJNR Am J Neuroradiol*. Aug 2014;35(8):1527-32. doi:10.3174/ajnr.A3909

45. Leal PR, Hermier M, Froment JC, Souza MA, Cristino-Filho G, Sindou M. Preoperative demonstration of the neurovascular compression characteristics with special emphasis on the degree of compression, using high-resolution magnetic resonance imaging: a prospective study, with comparison to surgical findings, in 100 consecutive patients who underwent microvascular decompression for trigeminal neuralgia. *Acta Neurochir (Wien)*. May 2010;152(5):817-25. doi:10.1007/s00701-009-0588-7

46. Lee CC, Reardon MA, Ball BZ, et al. The predictive value of magnetic resonance imaging in evaluating intracranial arteriovenous malformation obliteration after stereotactic radiosurgery. *J Neurosurg*. Jul 2015;123(1):136-44. doi:10.3171/2014.10.Jns141565

47. Serafin Z, Strześniewski P, Lasek W, Beuth W. Follow-up after embolization of ruptured intracranial aneurysms: a prospective comparison of two-dimensional digital subtraction angiography, three-



dimensional digital subtraction angiography, and time-of-flight magnetic resonance angiography. *Neuroradiology*. Nov 2012;54(11):1253-60. doi:10.1007/s00234-012-1030-z

48. Franz RW, Willette PA, Wood MJ, Wright ML, Hartman JF. A systematic review and meta-analysis of diagnostic screening criteria for blunt cerebrovascular injuries. *J Am Coll Surg*. Mar 2012;214(3):313-27. doi:10.1016/j.jamcollsurg.2011.11.012

49. Shakir HJ, Davies JM, Shallwani H, Siddiqui AH, Levy EI. Carotid and Vertebral Dissection Imaging. *Curr Pain Headache Rep*. Dec 2016;20(12):68. doi:10.1007/s11916-016-0593-5

50. Larsson SC, King A, Madigan J, Levi C, Norris JW, Markus HS. Prognosis of carotid dissecting aneurysms: Results from CADISS and a systematic review. *Neurology*. Feb 14 2017;88(7):646-652. doi:10.1212/wnl.000000000003617

51. Patel SD, Haynes R, Staff I, Tunguturi A, Elmoursi S, Nouh A. Recanalization of cervicocephalic artery dissection. *Brain Circ*. Jul-Sep 2020;6(3):175-180. doi:10.4103/bc.bc_19_20

52. Saposnik G, Barinagarrementeria F, Brown RD, et al. Diagnosis and Management of Cerebral Venous Thrombosis. *Stroke*. 2011;42(4):1158-1192. doi:doi:10.1161/STR.0b013e31820a8364 53. Brott TG, Halperin JL, Abbara S, et al. 2011

ASA/ACCF/AHA/AANN/AANS/ACR/ASNR/CNS/SAIP/SCAI/SIR/SNIS/SVM/SVS guideline on the management of patients with extracranial carotid and vertebral artery disease: executive summary. A report of the American College of Cardiology Foundation/American Heart Association Task Force on Practice Guidelines, and the American Stroke Association, American Association of Neuroscience Nurses, American Association of Neurological Surgeons, American College of Radiology, American Society of Neuroradiology, Congress of Neurological Surgeons, Society of Atherosclerosis Imaging and Prevention, Society for Cardiovascular Angiography and Interventions, Society of Interventional Radiology, Society of NeuroInterventional Surgery, Society for Vascular Medicine, and Society for Vascular Surgery. *Circulation*. Jul 26 2011;124(4):489-532. doi:10.1161/CIR.0b013e31820d8d78 54. DaCosta M, Tadi P, Surowiec SM. Carotid Endarterectomy. StatPearls Publishing Updated July 25, 2022. Accessed January 29, 2023. https://www.ncbi.nlm.nih.gov/books/NBK470582/ 55. Marquardt L, Geraghty OC, Mehta Z, Rothwell PM. Low risk of ipsilateral stroke in patients with asymptomatic carotid stenosis on best medical treatment: a prospective, population-based study. *Stroke*. Jan 2010;41(1):e11-7. doi:10.1161/strokeaha.109.561837

56. Rerkasem K, Rothwell PM. Carotid endarterectomy for symptomatic carotid stenosis. *Cochrane Database Syst Rev.* Apr 13 2011;(4):Cd001081. doi:10.1002/14651858.CD001081.pub2

57. Yew KS. Diagnostic approach to patients with tinnitus. *Am Fam Physician*. Jan 15 2014;89(2):106-13.

58. Lawson GR. Controversy: Sedation of children for magnetic resonance imaging. *Arch Dis Child*. Feb 2000;82(2):150-3. doi:10.1136/adc.82.2.150

59. Chen X, Liu Y, Tong H, et al. Meta-analysis of computed tomography angiography versus magnetic resonance angiography for intracranial aneurysm. *Medicine (Baltimore)*. May 2018;97(20):e10771. doi:10.1097/md.000000000010771

60. Walker EYX, Marlais M. Should we screen for intracranial aneurysms in children with autosomal dominant polycystic kidney disease? *Pediatr Nephrol*. Jan 2023;38(1):77-85. doi:10.1007/s00467-022-05432-5



61. van Beijnum J, van der Worp HB, Algra A, et al. Prevalence of brain arteriovenous malformations in first-degree relatives of patients with a brain arteriovenous malformation. *Stroke*. Nov 2014;45(11):3231-5. doi:10.1161/strokeaha.114.005442

62. American College of Radiology. ACR Appropriateness Criteria®Cerebrovascular Disease. American College of Radiology (ACR). Updated 2016. Accessed January 29, 2023.

https://acsearch.acr.org/docs/69478/Narrative/

63. Sacco RL, Kasner SE, Broderick JP, et al. An updated definition of stroke for the 21st century: a statement for healthcare professionals from the American Heart Association/American Stroke Association. *Stroke*. Jul 2013;44(7):2064-89. doi:10.1161/STR.0b013e318296aeca

64. Kernan WN, Ovbiagele B, Black HR, et al. Guidelines for the prevention of stroke in patients with stroke and transient ischemic attack: a guideline for healthcare professionals from the American Heart Association/American Stroke Association. *Stroke*. Jul 2014;45(7):2160-236.

doi:10.1161/str.00000000000024

65. Easton JD, Saver JL, Albers GW, et al. Definition and evaluation of transient ischemic attack: a scientific statement for healthcare professionals from the American Heart Association/American Stroke Association Stroke Council; Council on Cardiovascular Surgery and Anesthesia; Council on Cardiovascular Radiology and Intervention; Council on Cardiovascular Nursing; and the Interdisciplinary Council on Peripheral Vascular Disease. The American Academy of Neurology affirms the value of this statement as an educational tool for neurologists. *Stroke*. Jun 2009;40(6):2276-93. doi:10.1161/strokeaha.108.192218

66. Hong KS, Yegiaian S, Lee M, Lee J, Saver JL. Declining stroke and vascular event recurrence rates in secondary prevention trials over the past 50 years and consequences for current trial design.

Circulation. May 17 2011;123(19):2111-9. doi:10.1161/circulationaha.109.934786

67. Bekelis K, Desai A, Zhao W, et al. Computed tomography angiography: improving diagnostic yield and cost effectiveness in the initial evaluation of spontaneous nonsubarachnoid intracerebral hemorrhage. *J Neurosurg*. Oct 2012;117(4):761-6. doi:10.3171/2012.7.Jns12281

68. Ayanzen RH, Bird CR, Keller PJ, McCully FJ, Theobald MR, Heiserman JE. Cerebral MR venography: normal anatomy and potential diagnostic pitfalls. *AJNR Am J Neuroradiol*. Jan 2000;21(1):74-8.

69. Jensen RH, Radojicic A, Yri H. The diagnosis and management of idiopathic intracranial hypertension and the associated headache. *Ther Adv Neurol Disord*. Jul 2016;9(4):317-26. doi:10.1177/1756285616635987

70. Connors JM, Levy JH. Thromboinflammation and the hypercoagulability of COVID-19. *J Thromb Haemost*. Jul 2020;18(7):1559-1561. doi:10.1111/jth.14849

71. Tu TM, Goh C, Tan YK, et al. Cerebral Venous Thrombosis in Patients with COVID-19 Infection: a Case Series and Systematic Review. *J Stroke Cerebrovasc Dis*. Dec 2020;29(12):105379. doi:10.1016/j.jstrokecerebrovasdis.2020.105379

72. Bushnell C, Saposnik G. Evaluation and management of cerebral venous thrombosis. *Continuum (Minneap Minn)*. Apr 2014;20(2 Cerebrovascular Disease):335-51.

doi:10.1212/01.CON.0000446105.67173.a8

73. Coutinho JM. Cerebral venous thrombosis. *J Thromb Haemost*. Jun 2015;13 Suppl 1:S238-44. doi:10.1111/jth.12945

74. Ferro JM, Canhão P, Aguiar de Sousa D. Cerebral venous thrombosis. *Presse Med*. Dec 2016;45(12 Pt 2):e429-e450. doi:10.1016/j.lpm.2016.10.007

75. Liang T, Tso DK, Chiu RY, Nicolaou S. Imaging of blunt vascular neck injuries: a review of screening and imaging modalities. *AJR Am J Roentgenol*. Oct 2013;201(4):884-92. doi:10.2214/ajr.12.9664 76. Simon LV, Nassar AK, Mohseni M. Vertebral Artery Injury. StatPearls Publishing

Updated July 18, 2022. Accessed January 29, 2023. https://www.ncbi.nlm.nih.gov/books/NBK470363/ 77. Mundinger GS, Dorafshar AH, Gilson MM, Mithani SK, Manson PN, Rodriguez ED. Blunt-mechanism facial fracture patterns associated with internal carotid artery injuries: recommendations for additional screening criteria based on analysis of 4,398 patients. *J Oral Maxillofac Surg*. Dec 2013;71(12):2092-100. doi:10.1016/j.joms.2013.07.005

78. Nash M, Rafay MF. Craniocervical Arterial Dissection in Children: Pathophysiology and Management. *Pediatr Neurol*. Jun 2019;95:9-18. doi:10.1016/j.pediatrneurol.2019.01.020

Page **14** of **17** Brain (Head) MRA_MRV

*National Imaging Associates, Inc. (NIA) is a subsidiary of Evolent Health LLC. © 1997-2024 National Imaging Associates, Inc., All Rights Reserved.



POLICY HISTORY

Date	Summary
May 2023	Updated and reformatted references
	Updated background section
	Added:
	 Section on further evaluation of indeterminate or questionable findings on prior imaging
	 Follow-up of known carotid or vertebral artery dissection within 3-6 months for evaluation of recanalization and/or to guide anticoagulation treatment (Combo Brain/Neck MRA) Note: For remote strokes with no prior vascular imaging, imaging can be considered based on location/type of stroke and documented potential to change management (also in combo section)
	- Note on CTA VS MRA
	 Clarified: Screening for aneurysm in polycystic kidney disease (in <i>adults</i>) Screening for intracranial aneurysm if <i>two or more</i> first-degree family members (parent brother, sister, or child) with history of intracranial aneurysm
	 For one first degree relative with aneurysm, asymptomatic screening is not indicated - would require a neurological sign or symptom supporting clinical concern for aneurysm. Thunderclap headache with continued concern for underlying
	 vascular abnormality (i.e. aneurysm or reversible cerebral vasoconstriction syndrome) after initial negative brain imaging Note: MRI lacks sensitivity in excluding subarachnoid hemorrhage less than 24 hours after headache onset (also in Combo Brain MRI/MRA section)
	 Headache associated with exercise, exertion, Valsalva or sexual activity (Also in Combo Brain MRI/MRA)
	- Known subarachnoid hemorrhage (SAH) – CTA is favored over MRA
	Deleted:
	 Vascular abnormality visualized on previous brain imaging that is equivocal or needs further evaluation
March 2022	Updated and reformatted references
	Updated background section
	Added New Combo statement
	Clarified:
	 Aneurysm screening in aortic coarctation after age 10

•	MRI is the study of choice for detecting cavernomas, developmental venous anomalies and capillary telangiectasia (see background)
•	Follow up of known intracranial aneurysm, <i>treated aneurysm</i> , or known vascular malformation
•	Pulsatile tinnitus to identify <i>a suspected arterial</i> vascular etiology MRI/MRA combo - Thunderclap headache with continued
	concern for underlying vascular abnormality after initial negative work-up *Unless there is clear documentation of a
	contraindication to LP or that LP is unable to be performed due to extenuating circumstances
Added:	Pulsatile tinnitus in now combo soction (MPL Prain with IAC/MPA
• • • • • • • • • • • • • • • • • • •	Pulsatile tinnitus in new combo section (MRI Brain with IAC/MRA Head/MRA Neck)
•	Brain MRI/Brain MRA combination:
	 Neurological signs or symptoms in sickle cell patients High stroke risk in sickle cell patients (2 - 16 years of age) with a transcranial doppler velocity > 200
Changed	:
•	Thunderclap headache with continued concern for underlying vascular abnormality after initial negative brain imaging > 6 hours after onset as well as in combo section



Reviewed / Approved by NIA Clinical Guideline Committee

Disclaimer: National Imaging Associates, Inc. (NIA) authorization policies do not constitute medical advice and are not intended to govern or otherwise influence the practice of medicine. These policies are not meant to supplant your normal procedures, evaluation, diagnosis, treatment and/or care plans for your patients. Your professional judgement must be exercised and followed in all respects with regard to the treatment and care of your patients. These policies apply to all Evolent Health LLC subsidiaries including, but not limited to, National Imaging Associates ("NIA"). The policies constitute only the reimbursement and coverage guidelines of NIA. Coverage for services varies for individual members in accordance with the terms and conditions of applicable Certificates of Coverage, Summary Plan Descriptions, or contracts with governing regulatory agencies. NIA reserves the right to review and update the guidelines at its sole discretion. Notice of such changes, if necessary, shall be provided in accordance with the terms and conditions of provider agreements and any applicable laws or regulations.





*National Imaging Associates, Inc.		
Clinical guidelines	Original Date: September 1997	
NECK MRA/MRV		
CPT Codes: 70547, 70548, 70549	Last Revised Date: May 2023	
Guideline Number: NIA_CG_012-2	Implementation Date: January 2024	

GENERAL INFORMATION

- It is an expectation that all patients receive care/services from a licensed clinician. All appropriate supporting documentation, including recent pertinent office visit notes, laboratory data, and results of any special testing must be provided. If applicable: All prior relevant imaging results and the reason that alternative imaging cannot be performed must be included in the documentation submitted.
- Where a specific clinical indication is not directly addressed in this guideline, medical necessity determination will be made based on widely accepted standard of care criteria. These criteria are supported by evidence-based or peer-reviewed sources such as medical literature, societal guidelines and state/national recommendations.

INDICATIONS FOR NECK MRA

If there is a combination request* for an overlapping body part, either requested at the same time or sequentially (within the past 3 months) the results of the prior study should be:

- Inconclusive or show a need for additional or follow up imaging evaluation OR
- The office notes should clearly document an indication why overlapping imaging is needed and how it will change management for the patient.

(*Unless approvable in the <u>combination section</u> as noted in the guidelines)

For evaluation of known or suspected extracranial vascular disease

Cerebrovascular Disease

• Recent ischemic stroke or transient ischemic attack (see <u>Background</u>)¹⁻³

Note: For remote strokes with no prior vascular imaging, imaging can be considered based on location/type of stroke and documented potential to change management

- Known or suspected vertebrobasilar insufficiency (VBI) in patients with symptoms such as dizziness, vertigo, headaches, diplopia, blindness, vomiting, ataxia, weakness in both sides of the body, or abnormal speech⁴⁻⁶
- Asymptomatic patients with an abnormal ultrasound of the neck or carotid duplex imaging (e.g., carotid stenosis ≥ 70%, technically limited study, aberrant direction of flow in the carotid or vertebral arteries)⁷⁻⁹
- Symptomatic patients with an abnormal ultrasound of the neck or carotid duplex imaging (e.g., carotid stenosis ≥ 50%, technically limited study, aberrant direction of flow in the carotid or vertebral arteries)^{7, 10, 11}

Aneurysm screening

- Screening for aneurysm in Loeys-Dietz syndrome**, fibromuscular dysplasia or spontaneous coronary arteries dissection (SCAD)¹²⁻¹⁵
 - ** For Loeys-Dietz imaging should be repeated at least every two years

Tumor/pulsatile mass

- Pulsatile mass on exam¹⁶
- Known carotid body tumors, or other masses such as a paraganglioma, arteriovenous fistula, pseudoaneurysm, atypical lymphovascular malformation^{17, 18}

Note: Ultrasound (US) may be used to identify a mass overlying or next to an artery in initial work up of a pulsatile mass.

Other extracranial vascular disease

- Large vessel vasculitis (Giant cell or Takayasu arteritis) with suspected extracranial involvement¹⁹⁻²³
- Subclavian steal syndrome when ultrasound is positive or indeterminate OR for planning an intervention²⁴
- Suspected carotid or vertebral artery dissection; secondary to trauma or spontaneous due to weakness of vessel wall^{25, 26}
- Horner's syndrome (miosis, ptosis, and anhidrosis)²⁷
- For evaluation of pulsatile tinnitus (subjective or objective) for suspected arterial vascular etiology²⁸
- For further evaluation of a congenital vascular malformation of the head and neck
- Known extracranial vascular disease that needs follow-up or further evaluation²⁹⁻³¹

Pre-operative/procedural evaluation

• Pre-operative evaluation for a planned surgery or procedure

Post-operative/procedural evaluation (e.g., carotid endarterectomy)

Page **2** of **12** Neck MRA_MRV



• A follow-up study may be needed to help evaluate a patient's progress after treatment, procedure, intervention, or surgery. Documentation requires a medical reason that clearly indicates why additional imaging is needed for the type and area(s) requested.

Further evaluation of indeterminate findings on prior imaging (unless follow up is otherwise specified within the guideline):

- For initial evaluation of an inconclusive finding on a prior imaging report that requires further clarification
- One follow-up exam of a prior indeterminate MR/CT finding to ensure no suspicious interval change has occurred. (No further surveillance unless specified as highly suspicious or change was found on last follow-up exam)

INDICATIONS FOR COMBINATION STUDIES

Neck MRA/Brain MRA

• Recent ischemic stroke or transient ischemic attack (TIA) (see <u>Background</u>)^{1, 2, 32}

Note: For remote strokes with no prior vascular imaging, imaging can be considered based on location/type of stroke and documented potential to change management

- Known or suspected vertebrobasilar insufficiency (VBI) in patients with symptoms such as dizziness, vertigo, headaches, diplopia, blindness, vomiting, ataxia, weakness in both sides of the body, or abnormal speech^{4, 5}
- Suspected carotid or vertebral artery dissection secondary to trauma or spontaneous due to weakness of vessel wall^{25, 26}
- Follow-up of known carotid or vertebral artery dissection within 3-6 months for evaluation of recanalization and/or to guide anticoagulation treatment^{33, 34}
- Asymptomatic patients with an abnormal ultrasound of the neck or carotid duplex imaging (e.g., internal carotid stenosis > 70%, technically limited study, aberrant direction of flow in the carotid or vertebral arteries) and patient is surgery or angioplasty candidate⁷⁻⁹
- Symptomatic patients with an abnormal ultrasound of the neck or carotid duplex imaging (e.g., carotid stenosis ≥ 50%, technically limited study, aberrant direction of flow in the carotid or vertebral arteries) and patient is surgery or angioplasty candidate^{7,} 8, 10
- For evaluation of pulsatile tinnitus (subjective or objective) for suspected arterial vascular etiology²⁸

Neck MRA/Brain MRA/Brain MRI

- Recent ischemic stroke or transient ischemic attack (See <u>Background</u>)
- Suspected carotid or vertebral artery dissection with focal or lateralizing neurological deficits



 Approved indications as noted above and being performed in a child under 8 years of age who will need anesthesia for the procedure and there is a suspicion of concurrent vascular and intracranial pathology³⁵

Any Combination of Neck MRA/Brain MRA/Brain MRI with IAC

 Pulsatile tinnitus with concern for a suspected arterial vascular and/or intracranial etiology^{28, 36}

BACKGROUND

For vascular disease, in general, MRA and CTA are comparable. No current literature compares the efficacy of contrast enhanced CT to CTA or MRI and MRA for evaluation of pulsatile neck mass, so any are approvable. MRA may be complementary to MRI in the following settings: evaluation of a pulsatile neck mass to assess vascular detail when needed; assessment of relevant vascular anatomy for pre-procedural evaluation; vascular supply to tumors and vessel encasement and narrowing by tumors; extent of disease in vasculitis; and to help determine the nature and extent of congenital or acquired vascular anomalies.³⁷

MRA vs CTA for Carotid Artery Evaluation^{38, 39} – MRA and CTA are generally comparable noninvasive imaging alternatives, each with their own advantages and disadvantages. MRA is an excellent screening test since it does not utilize ionizing radiation. Duplex US and contrast-MRA is a common choice for carotid artery evaluation. Limitations of MRA include difficulty in patients with claustrophobia and the risk of nephrogenic systemic sclerosis with gadolinium contrast agents in specific patients. Advantages of CTA over MRA include superior spatial resolution, rapid image acquisition, decreased susceptibility to motion artifacts and artifacts from calcification as well as being better able to evaluate slow flow and tandem lesions. However, it can also overestimate high-grade stenosis. Limitations of CTA include radiation exposure to the patient, necessity of IV contrast, and risk of contrast allergy and contrast nephropathy.

MRA and Carotid Body Tumor – Carotid body tumors are found in the upper neck at the branching of the carotid artery. Although most of them are benign, they may be locally aggressive with a small malignant potential. MRA may be used to identify a carotid body tumor due to its ability to define the extension of the tumor in relation to the carotid arteries, involvement of the base of the skull and bilateral tumors.

MRA and dissection – Craniocervical dissections can be spontaneous or traumatic. Patients with blunt head or neck trauma who meet Denver Screening criteria should be assessed for cerebrovascular injury (although about 20% will not meet criteria). The criteria include: focal or lateralizing neurological deficits (not explained by head CT), infarct on head CT, face, basilar skull, or cervical spine fractures, cervical hematomas that are not expanding, glasgow coma

Page **4** of **12** Neck MRA_MRV



score less than 8 without CT findings, massive epistaxis, cervical bruit or thrill.^{25, 40-42} Spontaneous dissection presents with headache, neck pain with neurological signs or symptoms.

There is often minor trauma or precipitating factor (e.g., exercise, neck manipulation). Dissection is thought to occur due to weakness of the vessel wall, and there may be an underlying connective tissue disorder. Dissection of the extracranial vessels can extend intracranially and/or lead to thrombus, which can migrate into the intracranial circulation causing ischemia. Therefore, MRA of the head and neck is warranted.^{26, 43}

Post-operative evaluation of carotid endarterectomy – Carotid endarterectomy is a vascular surgical procedure that removes plaque from the carotid artery. MRA with multiprojection volume reconstruction is a non-invasive imaging modality that is an alternative to postoperative angiography following carotid endarterectomy. It allows the surgeon to get informative and comparative data.

MRA and recent stroke or transient ischemic attack (TIA) – A stroke or central nervous system infarction is defined as "brain, spinal cord, or retinal cell death attributable to ischemia, based on neuropathological, neuroimaging, and/or clinical evidence of permanent injury. ... Ischemic stroke specifically refers to central nervous system infarction accompanied by overt symptoms, whereas silent infarction causes no known symptoms."44 If imaging or pathology is not available, a clinical stroke is diagnosed by symptoms persisting for more than 24 hours. Ischemic stroke can be further classified by the type and location of ischemia and the presumed etiology of the brain injury. These include large-artery atherosclerotic occlusion (extracranial or intracranial), cardiac embolism, small-vessel disease and less commonly dissection, hypercoagulable states, sickle cell disease and undetermined causes.⁴⁵ TIAs in contrast, "are a brief episode of neurological dysfunction caused by focal brain or retinal ischemia, with clinical symptoms typically lasting less than one hour, and without evidence of acute infarction on imaging."⁴⁶ On average, the annual risk of future ischemic stroke after a TIA or initial ischemic stroke is 3–4%, with an incidence as high as 11% over the next 7 days and 24–29% over the following 5 years. This has significantly decreased in the last half century due to advances in secondary prevention.47

When revascularization therapy is not indicated or available in patients with an ischemic stroke or TIA, the focus of the work-up is on secondary prevention. This includes noninvasive vascular imaging to identify the underlying etiology, assess immediate complications and risk of future stroke. The majority of stroke evaluations take place in the inpatient setting. Admitting TIA patients is reasonable if they present within 72 hours and have an ABCD(2) score >or=3, indicating high risk of early recurrence, or the evaluation cannot be rapidly completed on an outpatient basis.⁴⁶ Minimally, both stroke and TIA should have an evaluation for high-risk modifiable factors, such as carotid stenosis atrial fibrillation, as the cause of ischemic symptoms.⁴⁵ Diagnostic recommendations include neuroimaging evaluation as soon as possible, preferably with magnetic resonance imaging, including DWI; noninvasive imaging of the

Page **5** of **12** Neck MRA_MRV



extracranial vessels should be performed, and noninvasive imaging of intracranial vessels is reasonable.³²

Patients with a history of stroke and recent work-up with new signs or symptoms indicating progression or complications of the initial CVA should have repeat brain imaging as an initial study. Patients with remote or silent strokes discovered on imaging should be evaluated for high-risk modifiable risk factors based on the location and type of the presumed etiology of the brain injury.

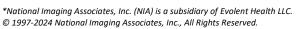



REFERENCES

1. Robertson RL, Palasis S, Rivkin MJ, et al. ACR Appropriateness Criteria[®] Cerebrovascular Disease-Child. *J Am Coll Radiol*. May 2020;17(5s):S36-s54. doi:10.1016/j.jacr.2020.01.036

2. Salmela MB, Mortazavi S, Jagadeesan BD, et al. ACR Appropriateness Criteria([®]) Cerebrovascular Disease. *J Am Coll Radiol*. May 2017;14(5s):S34-s61. doi:10.1016/j.jacr.2017.01.051

3. Sanelli PC, Sykes JB, Ford AL, Lee JM, Vo KD, Hallam DK. Imaging and treatment of patients with acute stroke: an evidence-based review. *AJNR Am J Neuroradiol*. Jun 2014;35(6):1045-51. doi:10.3174/ajnr.A3518

4. Lima Neto AC, Bittar R, Gattas GS, et al. Pathophysiology and Diagnosis of Vertebrobasilar Insufficiency: A Review of the Literature. *Int Arch Otorhinolaryngol*. Jul 2017;21(3):302-307. doi:10.1055/s-0036-1593448

5. Searls DE, Pazdera L, Korbel E, Vysata O, Caplan LR. Symptoms and signs of posterior circulation ischemia in the new England medical center posterior circulation registry. *Arch Neurol.* Mar 2012;69(3):346-51. doi:10.1001/archneurol.2011.2083

6. Yang CW, Carr JC, Futterer SF, et al. Contrast-enhanced MR angiography of the carotid and vertebrobasilar circulations. *AJNR Am J Neuroradiol*. Sep 2005;26(8):2095-101.

7. Brott TG, Halperin JL, Abbara S, et al. 2011

ASA/ACCF/AHA/AANN/AANS/ACR/ASNR/CNS/SAIP/SCAI/SIR/SNIS/SVM/SVS guideline on the management of patients with extracranial carotid and vertebral artery disease: executive summary. A report of the American College of Cardiology Foundation/American Heart Association Task Force on Practice Guidelines, and the American Stroke Association, American Association of Neuroscience Nurses, American Association of Neurological Surgeons, American College of Radiology, American Society of Neuroradiology, Congress of Neurological Surgeons, Society of Atherosclerosis Imaging and Prevention, Society for Cardiovascular Angiography and Interventions, Society of Interventional Radiology, Society of NeuroInterventional Surgery, Society for Vascular Medicine, and Society for Vascular Surgery. *Circulation*. Jul 26 2011;124(4):489-532. doi:10.1161/CIR.0b013e31820d8d78

8. DaCosta M, Tadi P, Surowiec SM. Carotid Endarterectomy. StatPearls Publishing Updated July 25, 2022. Accessed January 29, 2023.

https://www.ncbi.nlm.nih.gov/books/NBK470582/

9. Marquardt L, Geraghty OC, Mehta Z, Rothwell PM. Low risk of ipsilateral stroke in patients with asymptomatic carotid stenosis on best medical treatment: a prospective, population-based study. *Stroke*. Jan 2010;41(1):e11-7. doi:10.1161/strokeaha.109.561837

10. Rerkasem K, Rothwell PM. Carotid endarterectomy for symptomatic carotid stenosis. *Cochrane Database Syst Rev*. Apr 13 2011;(4):Cd001081.

doi:10.1002/14651858.CD001081.pub2

11. Chaturvedi S, Bruno A, Feasby T, et al. Carotid endarterectomy--an evidence-based review: report of the Therapeutics and Technology Assessment Subcommittee of the American Academy of Neurology. *Neurology*. Sep 27 2005;65(6):794-801. doi:10.1212/01.wnl.0000176036.07558.82

Page **7** of **12** Neck MRA_MRV



12. Hayes SN, Kim ESH, Saw J, et al. Spontaneous Coronary Artery Dissection: Current State of the Science: A Scientific Statement From the American Heart Association. *Circulation*. May 8 2018;137(19):e523-e557. doi:10.1161/cir.000000000000564

13. Hitchcock E, Gibson WT. A Review of the Genetics of Intracranial Berry Aneurysms and Implications for Genetic Counseling. *J Genet Couns*. Feb 2017;26(1):21-31. doi:10.1007/s10897-016-0029-8

14. Macaya F, Moreu M, Ruiz-Pizarro V, et al. Screening of extra-coronary arteriopathy with magnetic resonance angiography in patients with spontaneous coronary artery dissection: a single-centre experience. *Cardiovasc Diagn Ther*. Jun 2019;9(3):229-238. doi:10.21037/cdt.2019.04.09

15. MacCarrick G, Black JH, 3rd, Bowdin S, et al. Loeys-Dietz syndrome: a primer for diagnosis and management. *Genet Med*. Aug 2014;16(8):576-87. doi:10.1038/gim.2014.11

16. Aulino JM, Kirsch CFE, Burns J, et al. ACR Appropriateness Criteria(®) Neck Mass-

Adenopathy. *J Am Coll Radiol*. May 2019;16(5s):S150-s160. doi:10.1016/j.jacr.2019.02.025 17. Al-Rawaq KJ, Al-Naqqash MA, Al-Shewered AS, Al-Awadi AF. Carotid Body Tumour a Challenging Management: Rare Case Report in Baghdad Radiation Oncology Center, Medical City, Baghdad, Iraq. *JCTI*. 2018;7(3):1-6.

 Nguyen RP, Shah LM, Quigley EP, Harnsberger HR, Wiggins RH. Carotid body detection on CT angiography. *AJNR Am J Neuroradiol*. Jun-Jul 2011;32(6):1096-9. doi:10.3174/ajnr.A2429
 Abdel Razek AA, Alvarez H, Bagg S, Refaat S, Castillo M. Imaging spectrum of CNS vasculitis. *Radiographics*. Jul-Aug 2014;34(4):873-94. doi:10.1148/rg.344135028

20. Halbach C, McClelland CM, Chen J, Li S, Lee MS. Use of Noninvasive Imaging in Giant Cell Arteritis. *Asia Pac J Ophthalmol (Phila)*. Jul-Aug 2018;7(4):260-264. doi:10.22608/apo.2018133
21. Khan A, Dasgupta B. Imaging in Giant Cell Arteritis. *Curr Rheumatol Rep*. Aug 2015;17(8):52. doi:10.1007/s11926-015-0527-y

22. Koster MJ, Matteson EL, Warrington KJ. Large-vessel giant cell arteritis: diagnosis, monitoring and management. *Rheumatology (Oxford)*. Feb 1 2018;57(suppl_2):ii32-ii42. doi:10.1093/rheumatology/kex424

Aghayev A, Steigner ML, Azene EM, et al. ACR Appropriateness Criteria[®] Noncerebral Vasculitis. *J Am Coll Radiol*. Nov 2021;18(11s):S380-s393. doi:10.1016/j.jacr.2021.08.005
 Potter BJ, Pinto DS. Subclavian steal syndrome. *Circulation*. Jun 3 2014;129(22):2320-3. doi:10.1161/circulationaha.113.006653

25. Franz RW, Willette PA, Wood MJ, Wright ML, Hartman JF. A systematic review and metaanalysis of diagnostic screening criteria for blunt cerebrovascular injuries. *J Am Coll Surg*. Mar 2012;214(3):313-27. doi:10.1016/j.jamcollsurg.2011.11.012

26. Shakir HJ, Davies JM, Shallwani H, Siddiqui AH, Levy EI. Carotid and Vertebral Dissection Imaging. *Curr Pain Headache Rep.* Dec 2016;20(12):68. doi:10.1007/s11916-016-0593-5
27. Kim JD, Hashemi N, Gelman R, Lee AG. Neuroimaging in ophthalmology. *Saudi J Ophthalmol.* Oct 2012;26(4):401-7. doi:10.1016/j.sjopt.2012.07.001

28. Pegge SAH, Steens SCA, Kunst HPM, Meijer FJA. Pulsatile Tinnitus: Differential Diagnosis and Radiological Work-Up. *Curr Radiol Rep*. 2017;5(1):5. doi:10.1007/s40134-017-0199-7



29. Brahmbhatt AN, Skalski KA, Bhatt AA. Vascular lesions of the head and neck: an update on classification and imaging review. *Insights Imaging*. Feb 7 2020;11(1):19. doi:10.1186/s13244-019-0818-3

30. Nair SC. Vascular Anomalies of the Head and Neck Region. *J Maxillofac Oral Surg*. Mar 2018;17(1):1-12. doi:10.1007/s12663-017-1063-2

31. Flors L, Leiva-Salinas C, Maged IM, et al. MR imaging of soft-tissue vascular malformations: diagnosis, classification, and therapy follow-up. *Radiographics*. Sep-Oct 2011;31(5):1321-40; discussion 1340-1. doi:10.1148/rg.315105213

32. Wintermark M, Sanelli PC, Albers GW, et al. Imaging recommendations for acute stroke and transient ischemic attack patients: A joint statement by the American Society of Neuroradiology, the American College of Radiology, and the Society of NeuroInterventional

Surgery. *AJNR Am J Neuroradiol*. Nov-Dec 2013;34(11):E117-27. doi:10.3174/ajnr.A3690 33. Patel SD, Haynes R, Staff I, Tunguturi A, Elmoursi S, Nouh A. Recanalization of

cervicocephalic artery dissection. *Brain Circ*. Jul-Sep 2020;6(3):175-180. doi:10.4103/bc.bc 19 20

34. Larsson SC, King A, Madigan J, Levi C, Norris JW, Markus HS. Prognosis of carotid dissecting aneurysms: Results from CADISS and a systematic review. *Neurology*. Feb 14 2017;88(7):646-652. doi:10.1212/wnl.000000000003617

35. Lawson GR. Controversy: Sedation of children for magnetic resonance imaging. *Arch Dis Child*. Feb 2000;82(2):150-3. doi:10.1136/adc.82.2.150

36. Yew KS. Diagnostic approach to patients with tinnitus. *Am Fam Physician*. Jan 15 2014;89(2):106-13.

American College of Radiology (ACR), American Society of Neuroradiology (ASNR), Society of NeuroInterventional Surgery (SNIS), Society for Pediatric Radiology (SPR). ACR-ASNR-SNIS-SPR practice parameter for the performance of cervicocerebral magnetic resonance angiography (MRA). American College of Radiology. Updated 2020. Accessed December 12, 2022. https://www.acr.org/-/media/ACR/Files/Practice-Parameters/CervicoCerebralMRA.pdf
 American College of Radiology. ACR Appropriateness Criteria[®] Cerebrovascular Diseases-Aneurysm, Vascular Malformation, and Subarachnoid Hemorrhage. American College of Radiology (ACR). Updated 2021. Accessed February 8, 2023.

https://acsearch.acr.org/docs/3149013/Narrative/

39. American College of Radiology. ACR Appropriateness Criteria®Cerebrovascular Disease. American College of Radiology (ACR). Updated 2016. Accessed February 8, 2023. https://acsearch.acr.org/docs/69478/Narrative/

40. Liang T, Tso DK, Chiu RY, Nicolaou S. Imaging of blunt vascular neck injuries: a review of screening and imaging modalities. *AJR Am J Roentgenol*. Oct 2013;201(4):884-92. doi:10.2214/ajr.12.9664

41. Mundinger GS, Dorafshar AH, Gilson MM, Mithani SK, Manson PN, Rodriguez ED. Bluntmechanism facial fracture patterns associated with internal carotid artery injuries:

recommendations for additional screening criteria based on analysis of 4,398 patients. *J Oral Maxillofac Surg*. Dec 2013;71(12):2092-100. doi:10.1016/j.joms.2013.07.005

42. Simon LV, Nassar AK, Mohseni M. Vertebral Artery Injury. StatPearls Publishing



Updated July 18, 2022. Accessed January 29, 2023.

https://www.ncbi.nlm.nih.gov/books/NBK470363/

43. Nash M, Rafay MF. Craniocervical Arterial Dissection in Children: Pathophysiology and Management. *Pediatr Neurol*. Jun 2019;95:9-18. doi:10.1016/j.pediatrneurol.2019.01.020
44. Sacco RL, Kasner SE, Broderick JP, et al. An updated definition of stroke for the 21st century: a statement for healthcare professionals from the American Heart Association/American Stroke Association. *Stroke*. Jul 2013;44(7):2064-89. doi:10.1161/STR.0b013e318296aeca

45. Kernan WN, Ovbiagele B, Black HR, et al. Guidelines for the prevention of stroke in patients with stroke and transient ischemic attack: a guideline for healthcare professionals from the American Heart Association/American Stroke Association. *Stroke*. Jul 2014;45(7):2160-236. doi:10.1161/str.00000000000024

46. Easton JD, Saver JL, Albers GW, et al. Definition and evaluation of transient ischemic attack: a scientific statement for healthcare professionals from the American Heart
Association/American Stroke Association Stroke Council; Council on Cardiovascular Surgery and
Anesthesia; Council on Cardiovascular Radiology and Intervention; Council on Cardiovascular
Nursing; and the Interdisciplinary Council on Peripheral Vascular Disease. The American
Academy of Neurology affirms the value of this statement as an educational tool for
neurologists. *Stroke*. Jun 2009;40(6):2276-93. doi:10.1161/strokeaha.108.192218
47. Hong KS, Yegiaian S, Lee M, Lee J, Saver JL. Declining stroke and vascular event recurrence
rates in secondary prevention trials over the past 50 years and consequences for current trial
design. *Circulation*. May 17 2011;123(19):2111-9. doi:10.1161/circulationaha.109.934786



POLICY HISTORY

Date	Summary
May 2023	 Updated references Follow-up of known carotid or vertebral artery dissection within 3- 6 months for evaluation of recanalization and/or to guide anticoagulation treatment (Combo Neck/Brain MRA) Section on further evaluation of indeterminate or questionable findings on prior imaging General Information moved to beginning of guideline with added statement on clinical indications not addressed in this guideline
March 2022	 Updated background on MRA Vs CTA Clarified Pulsatile tinnitus to identify <i>a suspected arterial</i> vascular etiology Large vessel vasculitis with suspected extracranial involvement Added: For further evaluation of a congenital vascular malformation of the head and neck Pulsatile tinnitus in new combo section (MRI Brain with IAC/MRA Head/MRA Neck) New Combo statement



Reviewed / Approved by NIA Clinical Guideline Committee

Disclaimer: National Imaging Associates, Inc. (NIA) authorization policies do not constitute medical advice and are not intended to govern or otherwise influence the practice of medicine. These policies are not meant to supplant your normal procedures, evaluation, diagnosis, treatment and/or care plans for your patients. Your professional judgement must be exercised and followed in all respects with regard to the treatment and care of your patients. These policies apply to all Evolent Health LLC subsidiaries including, but not limited to, National Imaging Associates ("NIA"). The policies constitute only the reimbursement and coverage guidelines of NIA. Coverage for services varies for individual members in accordance with the terms and conditions of applicable Certificates of Coverage, Summary Plan Descriptions, or contracts with governing regulatory agencies. NIA reserves the right to review and update the guidelines at its sole discretion. Notice of such changes, if necessary, shall be provided in accordance with the terms and conditions of provider agreements and any applicable laws or regulations.

*National Imaging Associates, Inc. (NIA) is a subsidiary of Evolent Health LLC. © 1997-2024 National Imaging Associates, Inc., All Rights Reserved.



*National Imaging Associates, Inc.		
Clinical guidelines	Original Date: September 1997	
BRAIN (HEAD) MRI		
BRAIN (HEAD) MRI with IAC (Internal Auditory Canal)		
CPT Codes:	Last Revised Date: May 2023	
70551, 70552, 70553, +0698T – Brain MRI		
Guideline Number: NIA_CG_001	Implementation Date: January 2024	

GENERAL INFORMATION

- It is an expectation that all patients receive care/services from a licensed clinician. All appropriate supporting documentation, including recent pertinent office visit notes, laboratory data, and results of any special testing must be provided. If applicable: All prior relevant imaging results and the reason that alternative imaging cannot be performed must be included in the documentation submitted.
- Where a specific clinical indication is not directly addressed in this guideline, medical necessity determination will be made based on widely accepted standard of care criteria. These criteria are supported by evidence-based or peer-reviewed sources such as medical literature, societal guidelines and state/national recommendations

INDICATIONS FOR BRAIN MRI

Brain MR/MRA are not approvable simultaneously unless they meet the criteria described below in the Indications for <u>Brain MR/Brain MRA</u> combination studies section. If there is a combination request* for an overlapping body part, either requested at the same time or sequentially (within the past 3 months) the results of the prior study should be:

- Inconclusive or show a need for additional or follow up imaging evaluation **OR**
- The office notes should clearly document an indication why overlapping imaging is needed and how it will change management for the patient.

(*Unless approvable in the combination section as noted in the guidelines)

For evaluation of headache¹⁻⁵

- Chronic headache with a change in character/pattern (e.g., more frequent, increased severity, or duration)
- Cluster headaches or other trigeminal-autonomic cephalgias, i.e., paroxysmal hemicrania, hemicrania continua, short-lasting unilateral neuralgiform headache attacks (SUNCT/SUNA) imaging is indicated once to eliminate secondary causes⁶
- Acute headache, sudden onset:

Page **1** of **48** Brain (Head) MRI with IAC (Internal Auditory Canal)

*National Imaging Associates, Inc. (NIA) is a subsidiary of Evolent Health LLC. © 1997-2024 National Imaging Associates, Inc., All Rights Reserved.

- With a personal or family history (brother, sister, parent, or child) of brain aneurysm or AVM (arteriovenous malformation) **OR**
- < 48 hours of "worst headache in my life" or "thunderclap" headache.
 - Note: The duration of a thunderclap type headache lasts more than 5 minutes.
 Sudden onset new headache reaching maximum intensity within 2-3 minutes.
- Prior history of stroke or intracranial bleed
- Known coagulopathy or on anticoagulation
- New onset of headache with any of the following^{1, 7, 8}:
 - Acute, new, or fluctuating neurologic deficits, such as sensory deficits, limb weakness, abnormal reflexes (pathological, asymmetric, hyperreflexia), speech difficulties, visual loss, lack of coordination, or mental status changes or with signs of increased intracranial pressure (papilledema). (See <u>background</u>)
 - o History of cancer or significantly immunocompromised
 - o Fever
 - o Subacute head trauma
 - Pregnancy or puerperium^{9, 10}
 - Age $\geq 50^{1, 7, 11-13}$
 - Severe unilateral headache with radiation to or from the neck, associated with suspicion of carotid or vertebral artery dissection
 - Related to activity or event (sexual activity, exertion, Valsalva, position), new or progressively worsening¹⁴
 - Persistent or progressively worsening during a course of physician-directed treatment^{1,} 15, 16

Note: Neuroimaging warranted for atypical/complex migraine aura, but not for a typical migraine aura (see <u>background</u>)

- Special considerations in the pediatric population with persistent headache¹⁷⁻¹⁹:
 - o Occipital location
 - Age < 6 years
 - Symptoms indicative of increased intracranial pressure, such as recurring headaches after waking with or without associated nausea/vomiting
 - o Documented absence of family history of headache
 - Severe headache in a child with an underlying disease that predisposes to intracranial pathology (e.g., immune deficiency, sickle cell disease, neurofibromatosis, history of neoplasm, coagulopathy, hypertension, congenital heart disease)

For evaluation of neurologic symptoms or deficits²⁰

• Acute, new, or fluctuating neurologic symptoms or deficits such as, sensory deficits, limb weakness, abnormal reflexes (pathological, asymmetric, hyperreflexia), speech difficulties, visual loss, lack of coordination, or mental status changes (see <u>background</u>)



For evaluation of known or suspected stroke or vascular disease²¹⁻²³

- Known or suspected stroke with any acute, new, or fluctuating symptoms or deficits such as sensory deficits, limb weakness, speech difficulties, visual loss, lack of coordination, or mental status changes (see <u>background</u>)
- Suspected stroke with a personal or first-degree family history (brother, sister, parent, or child) of aneurysm or known coagulopathy or on anticoagulation
- Symptoms of transient ischemic attack (TIA) (episodic neurologic symptoms such as sensory deficits, limb weakness, speech difficulties, visual loss, lack of coordination, or mental status changes)
- Evaluation of suspected acute subarachnoid hemorrhage (SAH)
- Follow-up for known hemorrhage, hematoma, or vascular abnormalities

Note: MRI is the study of choice for detecting cavernous malformations (CCM) and other low flow vascular malformations (see <u>background</u>). Follow-up imaging of known CCM should be done only to guide treatment decisions or to investigate new symptoms. First-degree relatives of patients with more than one family member with a CCM should have a screening MRI as well as genetic counseling²⁴⁻²⁶

- Suspected central venous thrombosis see <u>background</u>^{21, 27}
- Screening for silent cerebral infarcts in early school age children and adults with HbSS sickle cell disease or HbSβ0 thalassemia²⁸
- Evaluation of neurological signs or symptoms in sickle cell disease^{29, 30}
- High stroke risk in sickle cell patients (2 16 years of age) with a transcranial doppler velocity >200^{31, 32}

For evaluation of known or suspected trauma³³⁻³⁵

- Known or suspected trauma or injury to the head with documentation of one or more of the following acute, new, or fluctuating:
 - Focal neurologic findings
 - Motor changes
 - o Mental status changes
 - o Amnesia
 - o Vomiting
 - o Seizures
 - o Headache
 - Signs of increased intracranial pressure
- Known coagulopathy or on anticoagulation
- Known or suspected skull fracture by physical exam and/or prior imaging
- Post concussive syndrome if persistent or disabling symptoms and MRI has not been performed³⁶
- Subacute or chronic traumatic brain injury with new cognitive and/or neurologic deficit



For evaluation of suspected brain tumor, mass, or metastasis^{37, 38}

- Suspected brain tumor with any acute, new, or fluctuating neurologic symptoms or deficits such as sensory deficits, limb weakness, abnormal reflexes (pathological, asymmetric, hyperreflexia), speech difficulties, visual loss, lack of coordination, or mental status changes (see <u>background</u>)
- Suspected brain metastasis or intracranial involvement in patients with a history of cancer based on neurological symptoms or examination findings (may include new or changing lymph nodes)
- Lesion with atypical features for further evaluation or follow up
- Suspected Pituitary Tumors³⁹⁻⁴²
 - Neurologic findings (e.g., visual field deficit suggesting compression of the optic chiasm, diplopia, gaze palsy)
 - o Suspected hypofunctioning pituitary gland based on hormonal testing
 - Hypopituitarism
 - Growth hormone deficiency
 - Hypogonadotropic hypogonadism [low sex hormones and gonadotropins (FSH/LH)]⁴³
 - Total testosterone persistently < 150 with low or normal LH/FSH i.e., severe secondary hypogonadism **OR**
 - Total testosterone levels persistently borderline around the lower limits of normal range (200-400 ng/dL) with low or normal LH/FSH; **AND**
 - Neurological signs or symptoms; OR
 - Other pituitary hormonal abnormalities; **OR**
 - Low free testosterone and consideration and addressment of reversible functional causes of gonadotropin suppression (e.g., obesity, opioid use, diabetes, steroid use, or comorbid illness)
 - o Suspected hyperfunctioning pituitary gland based on hormonal testing
 - Central hyperthyroidism (high TSH)
 - Cushing syndrome suspected (high ACTH (>5) with cortisol suppression on low or high dose dexamethasone suppression test)⁴⁴⁻⁴⁷
 - Acromegaly/gigantism (high GH/IGF-1)
 - Elevated prolactin⁴⁸⁻⁵⁰
 - ≥ 250 ng/mL **OR**
 - After evaluation for another cause (e.g., pregnancy, hypothyroidism, renal insufficiency, medication- see <u>background</u>)
 - <u>></u> 100 ng/mL **OR**
 - o Persistently elevated OR
 - Neuroendocrine signs or symptoms (i.e., headache, galactorrhea, abnormal menses, infertility, or bitemporal hemianopsia) **OR**
 - Abnormal pituitary hormones (low testosterone/estrogen/ progesterone AND low or normal LH/FSH)
 - o Central Diabetes Insipidus (low ADH)



- Precocious puberty in a child (male < 9; female < 8), with hormonal studies suggesting a central cause ⁵¹
- o Pituitary apoplexy with sudden onset of neurological and hormonal symptoms
- For screening for known non-CNS Cancer⁵²⁻⁶¹ see <u>background</u>
 - Default screening for
 - Kidney cancer
 - Lung cancer
 - Merkel cell carcinoma
 - Mucosal melanoma of the head and neck, especially of the oral cavity
 - Poorly differential neuroendocrine cancer (Large or Small cell/Unknown primary of neuroendocrine origin)
 - Screening with preconditions
 - AML..... Suspicion of leukemic meningitis
 - Cutaneous melanoma..... Stage IIIC or higher
 - Testicular cancer-Seminoma...... High risk
 - Gestational Trophoblastic Neoplasia..... Pulmonary metastasis
 - Bladder cancer..... High risk, i.e., small cell
 - All other cancer if CNS symptoms present
- Histiocytic Neoplasms for screening and/or with neurological signs or symptoms^{62, 63}
 - Erdheim-Chester Disease
 - Langerhans Cell Histiocytosis
 - o Rosai-Dorfman Disease
- For screening of Hereditary Cancer Syndromes see <u>background</u>
 - o Li Fraumeni syndrome- Annually⁶⁴
 - Von Hippel Lindau Every 2 years, starting at age of 8 years⁶⁵
 - Tuberous Sclerosis Every 1-3 years, until the age of 25 years⁶⁶
 - MEN1 Every 3-5 years, starting at the age of 5 years⁶⁷
 - NF-2- Brain IAC: Annually starting at the age of 10 years⁶⁸
 - Sturge Weber Syndrome: Once, after age 1 to rule out intracranial involvement; in patients <1 year, only if symptomatic⁶⁹

For evaluation of known brain tumor, mass, or metastasis

- Follow-up of known CNS cancer (either primary malignant brain tumor or secondary brain metastasis) undergoing active treatment within the past year or as per surveillance imaging guidance for that cancer³⁸
- Suspected recurrence with prior history of CNS cancer based on neurological symptoms or examination findings
- Follow-up of known low grade tumor (WHO I-II) (i.e., meningioma, glioma, astrocytoma, oligodendroglioma)
 - For surveillance as per professional society recommendations³⁸
 - o If symptomatic, new/changing signs or symptoms or complicating factors
- Follow-up of known pituitary adenoma

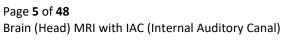



- New neuroendocrine signs or symptoms
- Functioning adenoma to assess response to treatment and 1-year follow-up after drug holiday⁷⁰⁻⁷³
- Asymptomatic Macroadenoma (≥ 10mm) follow-up every 6-18 months, post-surgical follow-up every 1-2 years after surgery⁷⁴
- Asymptomatic, non-functioning Microadenoma < 10mm repeat in one year; if stable, repeat every 2-3 years⁷⁵
- Follow-up of known pineal cyst (> 5mm) if there are atypical features or symptoms (e.g., headaches, gaze paresis, ataxia, papilledema, nausea/vomiting)^{76, 77}
- Follow up of known Rathke cleft cyst^{78, 79}
 - o If no symptoms, MRI at 1/3/5 years to stability
 - With new neurological symptoms or atypical imaging features
 - o Post treatment, yearly for 5 years
- Follow-up of known arachnoid cyst⁸⁰⁻⁸³
 - In patients < 4 years old, serial imaging is warranted
 - In patients > 4 years old, repeat imaging only if newly symptomatic, i.e., headaches, increased intracranial pressure, hydrocephalus, local mass effect, seizures, visual/endocrine dysfunction
- Midline dermoid cysts/sinuses with concern for intracranial extension^{41-43, 48}
- Tumor monitoring in neurocutaneous syndromes as per tumor type
- Histiocytic Neoplasms to assess treatment response and surveillance of known brain lesions^{62, 63, 84}
 - o Erdheim-Chester Disease
 - o Langerhans Cell Histiocytosis
 - o Rosai-Dorfman Disease

Indications for combination studies for the initial pre-therapy staging of cancer, OR active monitoring for recurrence as clinically indicated, OR evaluation of suspected metastases³⁸

<u><</u> 5 concurrent studies to include CT or MRI of any of the following areas as appropriate depending on the cancer: Neck, Abdomen, Pelvis, Chest, Brain, Cervical Spine, Thoracic Spine or Lumbar Spine

For evaluation of known or suspected seizure disorder⁸⁵⁻⁹⁰

- New onset of an unprovoked seizure
- Newly identified change in seizure activity/pattern
- Known seizure disorder without previous imaging
- Medically refractory epilepsy

Note: In the pediatric population, **imaging is not indicated in simple febrile seizures** or in idiopathic focal or generalized epilepsy with typical features [BECTS, childhood absence epilepsy (CAE), juvenile absence epilepsy (JAE), and juvenile myoclonic epilepsy (JME)]^{87, 91-93}



For evaluation of suspected multiple sclerosis (MS)⁹⁴⁻⁹⁷

- For evaluation of patient with neurologic symptoms or deficits suspicious for MS with
 - A clinically isolated syndrome (optic neuritis, transverse myelitis, or brain stem syndrome); **OR**
 - Recurrent episodes of variable neurological signs or symptoms not attributable to another cause
- To demonstrate dissemination in time for diagnosis (every 6-12 months)

For evaluation of known multiple sclerosis (MS)^{94, 97, 98}

- To establish a new baseline (no recent imaging, postpartum, or 3-6 months after switching disease modifying therapy)
- Prior to starting or switching disease-modifying therapy
- 6-month repeat scan in patients with MRI disease activity that is not associated with new clinical symptoms on a routine follow-up scan (i.e., Radiographically isolated syndrome)⁹⁹
- Every 1-2 years while on disease-modifying therapy to assess for subclinical disease activity, less frequently when stable for 2-3 years
- New signs or symptoms suggested of an exacerbation or unexpected clinical worsening
- Progressive Multifocal Leukoencephalopathy (PML) surveillance for patients on natalizumab (Tysabri)¹⁰⁰
 - o 12 months after the start of treatment in all patients
 - Further surveillance MRI scanning timing is based on risk
 - Annually, if anti-JCV antibody negative,
 - Every 3-4 months, if high risk of PML occurrence:
 - seropositive for JC virus and have been treated with natalizumab for ≥18 months **OR**
 - high anti-JC virus antibody index values (>0.9) **OR**
 - previously treated with immunosuppressive therapies
 - Brain MRI every 3–4 months for up to 12 months, in high-risk patients who switch from natalizumab to other therapeutics

Note: In the pediatric population, use a similar scan frequency for disease and therapeutic monitoring. Increase frequency of imaging (e.g., every 6 months) in children with highly active disease or in situations where imaging will change management.

For evaluation of known or suspected infectious or inflammatory disease (e.g., meningitis or abscess)^{101, 102}

• Suspected intracranial abscess or brain infection with acute altered mental status or with positive lab findings (such as elevated WBCs) OR follow-up assessment during or after treatment completed



- Meningitis with positive signs and symptoms (such as fever, headache, mental status changes, stiff neck) **OR** with positive lab findings (such as elevated white blood cells or abnormal lumbar puncture fluid exam)
- Suspected encephalitis with headache and altered mental status or follow-up as clinically warranted
- Endocarditis with suspected septic emboli
- Suspected temporal arteritis in a patient > 50 with temporal headache, abrupt visual changes, jaw claudication, temporal artery tenderness, constitutional symptoms or elevated ESR;¹⁰³⁻¹⁰⁷
 AND
 - Negative initial work-up (color Doppler ultrasonography or biopsy); **OR**
 - Atypical features, failure to response to treatment or concern for intracranial involvement

Note: Protocol should include high-resolution contrast-enhanced imaging the temporal artery

- Central Nervous System (CNS) involvement in patients with known or suspected vasculitis or autoimmune disease with abnormal inflammatory markers or autoimmune antibodies
- Suspected primary CNS vasculitis based on neurological signs and symptoms with completed infectious/inflammatory lab work-up^{108, 109}
- Immunocompromised patient (e.g., transplant recipients, HIV with CD4<200, primary immunodeficiency syndromes, hematologic malignancies) with focal neurologic symptoms, headaches, behavioral, cognitive or personality changes
- Neurosarcoidosis¹¹⁰⁻¹¹²

0

- o Initial Evaluation:
 - Suspected based on neurological sign/symptoms and lab work (ACE, CSF analysis) OR
 - Known history of sarcoidosis with neurological signs or symptoms
 - Follow-up of known neurosarcoidosis:
 - To assess treatment response
 - Worsening signs or symptoms

For evaluation of clinical assessment documenting cognitive impairment of unclear cause¹¹³⁻¹¹⁵

 Mental status score of either MMSE or MoCA of less than 26 or other similar mental status instruments*/formal neuropsychological testing showing at least mild cognitive impairment AND a completed basic metabolic workup (such as thyroid function testing, liver function testing, complete blood count, electrolytes, and B12)

*Other examples include Mini-Cog, Memory Impairment Screen, Saint Louis University Mental Status Examination (SLUMS), Brief Alzheimer's Screen (BAS), Blessed Dementia Scale (BDS), Clinical Dementia Rating (CDR)^{116, 117}

FDA labeling for the drug Aduhelm (for Alzheimer's disease) requires baseline imaging and monitoring with Brain MRI.^{118, 119} Criteria for coverage includes the following:



- Baseline study within 1 year of initiating treatment unless the patient has a more recent exacerbation, traumatic event [e.g., falls, etc.], or co-morbidity necessitating an evaluation within one-month preceding initiation
- Prior to the 7th and 12th infusions
- Monitoring if radiographic severe Amyloid Related Imaging Abnormalities (ARIA) is suspected or observed

NOTE: Enhanced clinical vigilance for ARIA is recommended during the first 8 doses of treatment with Aduhelm, particularly during titration. If a patient experiences symptoms which could be suggestive of ARIA, clinical evaluation should be performed, including MRI testing if indicated.

For evaluation of movement disorders¹²⁰⁻¹²⁵

- For evaluation of suspected Parkinson's with atypical feature or unresponsive to levodopa
- For evaluation of new non-Parkinson neurological symptoms in known Parkinson's disease complicating the evaluation of the current condition
- For the evaluation of other movement disorder to exclude a structural lesion (i.e., suspected Huntington disease, chorea, atypical parkinsonian syndromes, hemiballismus, atypical dystonia)
 Note: MRI not indicated in essential tremor, Tourette' syndrome, or isolated focal dystonia (e.g., blepharospasm, cervical dystonia, laryngeal dystonia, oromandibular dystonia, writer's dystonia)^{121, 125, 126}

For evaluation of cranial nerve and visual abnormalities

- Optic neuritis
- Abnormal eye findings on physical or neurologic examination (papilledema, pathologic nystagmus, optic atrophy, ocular nerve palsies, new onset anisocoria, visual field deficit, etc.)¹²⁷

Note: See background

- Binocular diplopia with concern for intracranial pathology¹²⁸ after comprehensive eye evaluation¹²⁹
- Childhood strabismus with development delay or abnormal fundoscopic exam to rule out intracranial abnormalities^{130, 131}
- Horner's syndrome with symptoms localizing the lesion to the central nervous system¹³²
- Trigeminal neuralgia or neuropathy^{5, 133, 134}
- Occipital Neuralgia to exclude a structural lesion, notably in atypical cases¹³⁵⁻¹³⁷
- Bell's Palsy- if atypical signs, slow resolution beyond three weeks, no improvement at four months, or facial twitching/spasms prior to onset¹³⁸
- Hemifacial spasm¹³⁹
- Other objective cranial nerve palsy (CN IX-XII)^{140, 141}
- Bulbar symptoms, i.e., difficulty in chewing, weakness of the facial muscles, dysarthria, palatal weakness, dysphagia, and dysphonia and/or signs, i.e., atrophy and fasciculations of the tongue and absent gag reflex¹⁴²



• Pseudobulbar symptoms, i.e., dysphagia, dysarthria, facial weakness, sudden, stereotyped emotional outbursts that are not reflective of mood and/or signs, i.e., spastic tongue and exaggerated gag/jaw jerk¹⁴³

For evaluation of known or suspected congenital abnormality (such as craniosynostosis, neural tube defects)^{144, 145}

- Known or suspected congenital abnormality with any acute, new, or fluctuating neurologic, motor, or mental status changes
- Evaluation of macrocephaly in an infant/child <18 with previously abnormal US, abnormal neurodevelopmental examination, signs of increased ICP or closed anterior fontanelle¹⁴⁶
- Evaluation of microcephaly in an infant/child < 18
- Evaluation of craniosynostosis and other skull deformities. CT is preferred imaging to assess bony structures; MRI imaging is preferred to assess intracranial soft tissue
- Evaluation of the corticomedullary junction in Achondroplasia^{147, 148}
- Cerebral palsy if etiology has not been established in the neonatal period, there is change in the expected clinical or developmental profile or concern for progressive neurological disorder^{149,} ¹⁵⁰
- X-linked Adrenoleukodystrophy¹⁵¹
 - Baseline MRI between 12 and 18 months old
 - Second MRI 1 year after baseline
 - MRI every 6 months between 3 and 12 years old
 - Annual MRI after 12 years old
- Prior treatment **OR** treatment planned for congenital abnormality

Note: For evaluation of known or suspected hydrocephalus please see section on CSF abnormalities.

Cerebral Spinal Fluid (CSF) Abnormalities

- Evaluation of suspected hydrocephalus with any acute, new, or fluctuating neurologic, motor, or mental status changes
- Known hydrocephalus†
- For initial evaluation of a suspected Arnold Chiari malformation **†**
- Follow-up imaging of a known type II or type III Arnold Chiari malformation. For Arnold Chiari type I, follow-up imaging only if new or changing signs/symptoms¹⁵²
- Initial evaluation for a known syrinx or syringomyeliat
- Known or suspected normal pressure hydrocephalus (NPH)¹⁵³
 - With symptoms of gait difficulty, cognitive disturbance, and urinary incontinence
- Follow-up shunt evaluation¹⁵⁴⁻¹⁵⁷
 - Post operativity if indicated based on underlying disease or pre-operative radiographic findings and/or
 - o 6-12 months after placement and/or
 - With neurologic symptoms that suggest shunt malfunction

Page **10** of **48** Brain (Head) MRI with IAC (Internal Auditory Canal)



- Evaluation of known or suspected cerebrospinal fluid (CSF) leakage¹⁵⁸
- Cisternography for intermittent and complex CSF rhinorrhea/otorrhea. CSF fluid should always be confirmed with laboratory testing (Beta-2 transferrin assay)^{159, 160}
- Suspected spontaneous intra-cranial hypotension with distinct postural headache (other symptoms include nausea, vomiting, dizziness, tinnitus, diplopia neck pain or imbalance)^{161, 162}
- CSF flow study for evaluation and management of CSF flow disorders^{163, 164}
 *Often congenital, but can present later in life; or less commonly acquired secondary to tumor, stroke, trauma, infection, etc.¹⁶⁵

Pre-operative/procedural evaluation for brain/skull surgery

• Pre-operative evaluation for a planned surgery or procedure

Post-operative/procedural evaluation

• A follow-up study may be needed to help evaluate a patient's progress after treatment, procedure, intervention, or surgery. Documentation requires a medical reason that clearly indicates why additional imaging is needed for the type and area(s) requested.

Further evaluation of indeterminate findings on prior imaging (unless follow up is otherwise specified within the guideline):

- For initial evaluation of an inconclusive finding on a prior imaging report that requires further clarification.
- One follow-up exam of a prior indeterminate MR/CT finding to ensure no suspicious interval change has occurred. (No further surveillance unless specified as highly suspicious or change was found on last follow-up exam)

Other Indications for a Brain MRI

- Vertigo associated with any of the following¹⁶⁶⁻¹⁶⁸
 - Signs or symptoms suggestive of a CNS lesion (ataxia, visual loss, double vision, weakness, or a change in sensation)
 - Progressive unilateral hearing loss
 - o Risk factors for cerebrovascular disease with concern for stroke
 - After full neurologic examination and vestibular testing with concern for central vertigo (i.e., skew deviation, vertical nystagmus, head thrust test, videonystagmography (VNG)/ electronystagmography (ENG))
- Diagnosis of central sleep apnea on polysomnogram
 - Children > 1 year¹⁶⁹
 - Adults in the absence of heart failure, chronic opioid use, high altitude, or treatment emergent central sleep apnea AND concern for a central neurological cause (Chiari malformation, tumor, infectious/inflammatory disease) OR with an abnormal neurological exam¹⁷⁰



- Syncope with clinical concern for seizure or associated neurological signs or symptoms^{171, 172}
- Cyclical vomiting syndrome or abdominal migraine with any localizing neurological symptoms¹⁷³⁻¹⁷⁵
- Soft tissue mass of the head with nondiagnostic initial evaluation (ultrasound and/or radiograph)¹⁷⁶⁻¹⁷⁸
- Psychological changes with neurological deficits on exam or after completion of a full neurological assessment that suggests a possible neurologic cause¹⁷⁹
- Global developmental delay or developmental delay with abnormal neurological examination in a child < 18 years^{180, 181}
- Unexplained event (BRUE) formerly apparent life-threatening event (ALTE) in infants < 1 year with concern for neurological cause based on history and exam¹⁸²

Note: Imaging is not indicated in low-risk patients

- Bone Marrow Transplant (BMT)
 - For initial workup of BMT (along with CT Chest¹⁸³, CT Sinus and CT Abdomen and Pelvis)¹⁸⁴).

Indications for a Brain MRI with Internal Auditory Canal (IAC) (If only images of the IACs is needed w/o Brain imaging see Guideline Number: NIA_CG_014)

- Unilateral non-pulsatile tinnitus
- Pulsatile tinnitus
- Suspected acoustic neuroma (Schwannoma) or cerebellar pontine angle tumor with any of the following signs and symptoms: unilateral hearing loss by audiometry, headache, disturbed balance or gait, unilateral tinnitus, facial weakness, or altered sense of taste
- Suspected cholesteatoma
- Suspected glomus tumor
- Asymmetric sensorineural hearing loss on audiogram
- Congenital/childhood sensorineural hearing loss suspected to be due to a structural abnormality¹⁸⁵⁻¹⁸⁷ (CNVIII, the brain parenchyma, or the membranous labyrinth). CT is the preferred imaging modality for the osseous anatomy and malformations of the inner ear.
- CSF otorrhea (MRI/Nuclear Cisternography for intermittent leaks, CT for active leaks)¹⁸⁸; there should be a high suspicion or confirmatory CSF fluid laboratory testing (Beta-2 transferrin assay)
- Clinical suspicion of acute mastoiditis as a complication of acute otitis media with intracranial complications (i.e., meningeal signs, cranial nerve deficits, focal neurological findings, altered mental status)^{189, 190}
- Bell's Palsy for evaluation of the extracranial nerve course -if atypical signs, slow resolution beyond three weeks, no improvement at four months, or facial twitching/spasms prior to onset¹³⁸

Indications for MR Perfusion Imaging¹⁹¹

• Neurovascular disease

Page 12 of 48

o Assessment of ischemic penumbra in acute stroke



- o Assessment of cerebrovascular reserve
- Further evaluation of known vascular abnormality (stenosis, malformation, vasospasm, vasculitis, Moya-Moya)
- Mass lesions
 - Differentiating tumor from tumor mimic
 - Differentiating glioblastoma from brain metastasis¹⁹²
 - Discriminating low- from high-grade gliomas¹⁹³
 - o Differentiating recurrent brain tumors from radiation/chemo necrosis^{194, 195}
 - o Surgical planning

Indications for Combination Studies^{21, 22}

Note: These body regions might be evaluated separately or in combination as documented in the clinical notes by physical examination findings (e.g., localization to a particular segment of the neuroaxis), patient history, and other available information, including prior imaging.

Exception: For approved indications as noted above and being performed in a child under 8 years of age who will need anesthesia for the procedure and there is a suspicion of concurrent intracranial pathology¹⁹⁶

• Brain MRI/Neck MRA*

- o Recent ischemic stroke or transient ischemic attack
- Suspected carotid or vertebral artery dissection with focal or lateralizing neurological deficits

• Brain MRI/Brain MRA*

- o Recent ischemic stroke or transient ischemic attack
- Thunderclap headache with continued concern for underlying vascular abnormality after initial negative brain imaging > 6 hours after onset¹⁹⁷⁻¹⁹⁹

Note: Negative brain CT < 6 hours after headache onset excludes subarachnoid hemorrhage in neurologically intact patients²⁰⁰

- Acute, sudden onset of headache with personal history of a vascular abnormality or first-degree family history of aneurysm
- o Headache associated with exercise, exertion, Valsalva or sexual activity^{6, 14}
- Suspected venous thrombosis (dural sinus thrombosis) Brain MRV see <u>background</u>
- o Neurological signs or symptoms in sickle cell patients
- High stroke risk in sickle cell patients (2 16 years of age) with a transcranial doppler velocity > 200³⁰
- Brain MRI/Brain MRA/Neck MRA*
 - o Recent stroke or transient ischemic attack (TIA)
 - Suspected carotid or vertebral artery dissection with focal or lateralizing neurological deficits
- Brain MRI with IAC/ Brain MRA/Neck MRA (any combination)*



 Pulsatile tinnitus with concern for a suspected arterial vascular and/or intracranial etiology^{201, 202}

***Note:** MRA and CTA are generally comparable noninvasive imaging alternatives each with their own advantages and disadvantages. Brain MRI can alternatively be combined with Brain CTA/Neck CTA.

- Brain MRI/Cervical MRI/Thoracic MRI (any combination)
 - Combination studies for MS: These body regions might be evaluated separately or in combination as guided by physical examination findings (e.g., localization to a particular segment of the spinal cord), patient history (e.g., symptom(s), time course, and where in the CNS the likely localization(s) is/are), and other available information, including prior imaging.
 - For evaluation of neuromyelitis optica spectrum disorders (recurrent or bilateral optic neuritis; recurrent transverse myelitis)²⁰³
 - For known MS, prior to the initiation or change of disease modification treatments and assess disease burden (to establish a new baseline)²⁰⁴
 - Follow-up scans, including brain and spine imaging, if patients have known spine disease:
 - 6-12 months after starting/changing treatment
 - Every 1-2 years while on disease-modifying therapy to assess for subclinical disease activity, less frequently when stable for 2-3 years
- Brain MRI/Cervical MRI/Thoracic MRI/Lumbar MRI (any combination)
 - o For initial evaluation of a suspected Arnold Chiari malformation
 - Follow-up imaging of a known type II or type III Arnold Chiari malformation. For Arnold Chiari type I, follow-up imaging only if new or changing signs/symptoms^{152, 205}
 - o Oncological Applications (e.g., primary nervous system, metastatic)
 - Drop metastasis from brain or spine (see <u>background</u>)
 - Suspected leptomeningeal carcinomatosis (see <u>background</u>)²⁰⁶
 - Tumor evaluation and monitoring in neurocutaneous syndromes See <u>background</u>
 - CSF leak highly suspected and supported by patient history and/or physical exam findings (known or suspected spontaneous (idiopathic) intracranial hypotension (SIH), post lumbar puncture headache, post spinal surgery headache, orthostatic headache, rhinorrhea or otorrhea, or cerebrospinal-venous fistula)
- Brain MRI/Orbit MRI
 - Optic neuropathy or unilateral optic disk swelling of unclear etiology to distinguish between a compressive lesion of the optic nerve, optic neuritis, ischemic optic neuropathy (arteritic or non-arteritic), central retinal vein occlusion or optic nerve infiltrative disorders²⁰⁷
 - o Bilateral optic disk swelling (papilledema) with visual loss²⁰⁸
 - o Optic Neuritis



- If atypical presentation (bilateral, absence of pain, optic nerve hemorrhages, severe visual impairment, lack of response to steroids, poor recovery or recurrence)^{209, 210}
- If needed to confirm optic neuritis and rule out compressive lesions
- Known or suspected neuromyelitis optica spectrum disorder with severe, recurrent, or bilateral optic neuritis²⁰³
- Suspected retinoblastoma^{211, 212}

Brain MRI/FACE/SINUS/NECK MRI

- o Granulomatosis with polyangiitis (Wegener's granulomatosis) disease²¹³
- Trigeminal neuralgia or neuropathy with an atypical presentation (for evaluation of the extracranial nerve course) ^{140, 214} See <u>background</u>
- Bell's Palsy/hemifacial spasm for evaluation of the extracranial nerve course -if atypical signs, slow resolution beyond three weeks, no improvement at four months, or facial twitching/spasms prior to onset¹³⁸
- Objective cranial nerve palsy (CN IX-XII) (for evaluation of the extracranial nerve course)^{140, 141}

BACKGROUND

Brain (head) MRI is the procedure of choice for most brain disorders. It provides clear images of the brainstem and posterior brain, which are difficult to view on a CT scan. It is also useful for the diagnosis of demyelinating disorders (such as multiple sclerosis (MS) that cause destruction of the myelin sheath of the nerve). The evaluation of blood flow and the flow of cerebrospinal fluid (CSF) is possible with this non-invasive procedure.

MRI for Headache – Generally, magnetic resonance imaging is the preferred imaging technique for evaluating the brain parenchyma, and CT is preferable for evaluating subarachnoid hemorrhage. CT is faster and more readily available than MRI and is often used in urgent clinical situations. Neurologic imaging is warranted in patients with headache disorders along with abnormal neurologic examination results or predisposing factors for brain pathology. Contrast-enhanced MRI is performed for evaluation of inflammatory, infectious, neoplastic, and demyelinating conditions.

Headache timeframes and other characteristics – Generally, acute headaches are present from hours to days, subacute from days to weeks and chronic headaches for more than 3 months. Acute severe headaches are more likely to be pathological (e.g., SAH, cerebral venous thrombosis) than non-acute (e.g., migraine, tension-type). Headaches can also be categorized as new onset or chronic/recurrent. Non-acute new onset headaches do not require imaging unless there is a red flag as delineated above. Incidental findings lead to additional medical procedures and expense that do not improve patient well-being. Primary headache syndromes, such as migraine and tension headaches, are often episodic with persistent or progressive headache not responding to treatment requiring further investigation (e.g., new daily persistent headache). Imaging is indicated in chronic headaches if there is a change in



the headache frequency (number of headaches episodes/month), duration of each episode, severity of the headaches or new characteristics, such as changing aura or associated symptoms.^{1, 6, 215-217}

Migraine with aura^{6, 7, 218} – The headache phase of a migraine is preceded and/or accompanied by transient neurological symptoms referred to as aura in at least a third of migraine attacks. The most common aura consists of positive and/or negative visual phenomena, present in up to 99% of the individuals. Somatosensory is the secondary most common type of aura (mostly paresthesia's in an upper limb and/or hemiface). Language/speech (mainly paraphasia and anomic aphasia) can also be affected. These neurological symptoms typically evolve over a period of minutes and may last up to 20 minutes or more. The gradual evolution of symptoms is thought to reflect spreading of a neurological event across the visual and somatosensory cortices. Characteristically, the aura usually precedes and terminates prior to headache, usually within 60 minutes. In others, it may persist or begin during the headache phase. ICHD-3 definition of the aura of migraine with typical aura consists of visual and/or sensory and/or speech/language symptoms, but no motor, brainstem or retinal symptoms and is characterized by gradual development, duration of each symptom no longer than one hour, a mix of positive and negative features and complete reversibility. Atypical or complex aura includes motor, brainstem, monocular visual disturbances, or ocular cranial nerve involvement (hemiplegic migraine, basilar migraine/brainstem aura, retinal migraine, ophthalmoplegic migraine) and secondary causes need to be excluded. Additional features of an aura that raise concern for an underlying vascular etiology include late age of onset, short duration, evolution of the focal symptoms, negative rather than positive visual phenomenon, and history of vascular risk factors.

Neurological Deficits – Examples of abnormal reflexes related to upper motor neuron lesion/central pathology include hyperreflexia, clonus, Hoffman sign and Babinski, snout, palmar grasp, and rooting reflexes.

Visual loss has many possible etiologies, and MRI is only indicated in suspected neurological causes of visual loss based on history and exam. Visual field defects, such as bitemporal hemianopsia, homonymous hemianopsia, or quadranopsia, require imaging as well as does suspected optic nerve pathology. Subjective symptoms such as blurred vision or double vision with no clear correlate on neurological examination requires a comprehensive eye evaluation to exclude more common causes, such as cataracts, refractive errors, retinopathy, glaucoma, or macular degeneration. Transient visual loss with history consistent with TIA but normal exam at time of examination also should be imaged. Positive visual phenomena, such as photopsias or scintillations that march across the visual field, suggest migraine whereas negative phenomenon, such as shaded or blurred, is more characteristic of ischemia.



Table 1: Gait and brain imaging²¹⁹⁻²²⁴

Gait	Characteristic	Work up/Imaging
Hemiparetic	Spastic unilateral, circumduction	Brain and/or, Cervical spine imaging
		based on associated symptoms
Diplegic	Spastic bilateral, circumduction	Brain, Cervical and Thoracic Spine
		imaging
Myelopathic	Wide based, stiff, unsteady	Cervical and/or Thoracic spine MRI
		based on associated symptoms
Ataxic	Broad based, clumsy, staggering,	Brain imaging
	lack of coordination, usually also	
	with limb ataxia	
Apraxic	Magnetic, shuffling, difficulty	Brain imaging
•	initiating	
Parkinsonian	Stooped, small steps, rigid,	Brain Imaging
	turning en bloc, decreased arm	
	swing	
Choreiform	Irregular, jerky, involuntary	Medication review, consider brain
	movements	imaging as per movement disorder
		Brain MR guidelines
Sensory ataxic	Cautious, stomping, worsening	EMG, blood work, consider spinal
	without visual input (ie +	(cervical or thoracic cord imaging)
	Romberg)	imaging based on EMG
Neurogenic	Steppage, dragging of toes	EMG, if there is foot drop, Lumbar
		spine MRI
		Pelvis MR appropriate evidence of
		plexopathy
Vestibular	Insecure, veer to one side, worse	Consider Brain/IAC MRI as per GL
- 3000000	when eyes closed, vertigo	

Non-neurological causes of gait dysfunction include pain (antalgic), side effects of drugs (analgesic, antihistamines, benzos, psych meds, antihypertensives), visual loss, hearing impairment, orthopedic disorders, rheumatologic disorders, psychogenic, and cardiorespiratory problems (orthostasis).^{220, 222-224}

MRI and recent stroke or transient ischemic attack – A stroke or central nervous system infarction is defined as "brain, spinal cord, or retinal cell death attributable to ischemia, based on neuropathological, neuroimaging, and/or clinical evidence of permanent injury. ... Ischemic stroke specifically refers to central nervous system infarction accompanied by overt symptoms, whereas silent infarction causes no known symptoms."²²⁵ If imaging or pathology is not available, a clinical stroke is diagnosed by symptoms persisting for more than 24 hours. Ischemic stroke can be further classified by the type and location of ischemia and the presumed etiology of the brain injury. These include large-artery atherosclerotic occlusion (extracranial or intracranial), cardiac embolism, small-vessel disease



and less commonly dissection, hypercoagulable states, sickle cell disease and undetermined causes.²²⁶ TIAs in contrast, "are a brief episode of neurological dysfunction caused by focal brain or retinal ischemia, with clinical symptoms typically lasting less than one hour, and without evidence of acute infarction on imaging."²²⁷ On average, the annual risk of future ischemic stroke after a TIA or initial ischemic stroke is 3–4%, with an incidence as high as 11% over the next 7 days and 24–29% over the following 5 years. This has significantly decreased in the last half century due to advances in secondary prevention.²²⁸

Therefore, when revascularization therapy is not indicated or available in individuals with an ischemic stroke or TIA, the focus of the work-up is on secondary prevention. This includes noninvasive vascular imaging to identify the underlying etiology, assess immediate complications and risk of future stroke. The majority of stroke evaluations take place in the inpatient setting. Admitting TIA patients is reasonable if they present within 72 hours and have an ABCD(2) score ≥3, indicating high risk of early recurrence, or the evaluation cannot be rapidly completed on an outpatient basis.²²⁷ Minimally, both stroke and TIA should have an evaluation for high-risk modifiable factors, such as carotid stenosis atrial fibrillation as the cause of ischemic symptoms.²²⁶ Diagnostic recommendations include neuroimaging evaluation as soon as possible, preferably with magnetic resonance imaging, including DWI; noninvasive imaging of the extracranial vessels should be performed, and noninvasive imaging of intracranial vessels is reasonable.²²⁹

Individuals with a history of stroke and recent work-up with new signs or symptoms indicating progression or complications of the initial CVA should have repeat brain imaging as an initial study. Individuals with remote or silent strokes discovered on imaging should be evaluated for high-risk modifiable risk factors based on the location and type of the presumed etiology of the brain injury.

Non-aneurysmal vascular malformations – Non-aneurysmal vascular malformations can be divided in low flow vascular malformations and high flow vascular malformations. Low flow vascular malformations include dural venous anomalies (DVA), cavernomas, and capillary telangiectasias. High flow vascular malformations include AVM and dural arteriovenous fistulas (dAVF). For low flow malformations, MRI is the study of choice. Limited medical literature is available to support vascular imagining (CTA or MRA). CTA plays a limited role in the assessment of cavernoma but may be used to demonstrate a DVA. MRA is not usually helpful in the assessment of cavernoma, capillary telangiectasia, and DVA. Vascular imaging is indicated in high flow vascular malformations.²³⁰⁻²³²

MRI and Central Venous Thrombosis – a MR Venogram is indicated for the definite evaluation of a central venous thrombosis/dural sinus thrombosis. The most frequent presentations are isolated headache, intracranial hypertension syndrome (headache, nausea/vomiting, transient visual obscurations, pulsatile tinnitus, CN VI palsy, papilledema),²³³ seizures, focal neurological deficits, and encephalopathy. Risk factors are hypercoagulable states inducing genetic prothrombotic conditions, antiphospholipid syndrome and other acquired prothrombotic diseases (such as cancer), oral contraceptives, pregnancy, puerperium (6-weeks postpartum), infections, and trauma. COVID-19 infection is associated with hypercoagulability, a thromboinflammatory response, and an increased incidence of venous thromboembolic events (VTE).^{234, 235} Since venous thrombosis can cause SAH, infarctions, and hemorrhage, parenchymal imaging with MRI/CT is also appropriate.^{27, 236, 237}



Galactorrhea and MRI – Isolated galactorrhea without elevated prolactin (normoprolactinemic) is usually due to breast pathology, i.e., breast feeding, trauma, ill-fitting undergarments. Consider mammogram, breast ultrasound, and serial dilution of the individual's prolactin sample to correct for possible hook effect.^{238, 239}

-		
	1) Coitus	
	2) Exercise	
Physiological	3) Lactation	
Thysiological	4) Pregnancy	
	5) Sleep	
	6) Stress	
	1) Hypothalamic-pituitary stalk damage	
	a) Granulomas	
	b) Infiltrations	
	c) Irradiation	
	d) Rathke's cyst	
	e) Trauma: pituitary stalk section, suprasellar surgery	
	f) Tumors: craniopharyngioma, germinoma, hypothalamic	
	metastases, meningioma, suprasellar pituitary mass extension	
	2) Pituitary	
	a) Acromegaly	
	b) Idiopathic	
	c) Lymphocytic hypophysitis or parasellar mass	
Dethological	d) Macroadenoma (compressive)	
Pathological	e) Macroprolactinemia	
	f) Plurihormonal adenoma	
	g) Prolactinoma	
	h) Surgery	
	i) Trauma	
	3) Systematic Disorders	
	a) Chest – neurogenic chest wall trauma, surgery, herpes zoster	
	b) Chronic renal failure	
	c) Cirrhosis	
	d) Cranial radiation	
	e) Epileptic seizures	
	f) Polycystic ovarian disease	
	g) Pseudocyesis	
	1) Anesthetics	
	2) Anticonvulsant	
	3) Antihistamines (H ₂)	
Pharmacological	4) Antihypertensives	
	5) Cholinergic agonist	
	6) Drug-induced hypersecretion	
	7) Catecholamine depletory	
	8) Dopamine receptor blockers	

Chart 1: Causes of Hyperprolactinemia²⁴⁰

Page **19** of **48** Brain (Head) MRI with IAC (Internal Auditory Canal)



9) Dopamine synthesis inhibitor
10) Estrogens: oral contraceptives, oral contraceptive withdrawal
11) Neuroleptics/antipsychotics

Table 2: MRI and staging screening in Non-CNS Cancers^{53, 54, 56, 58}

(NON-BRAIN/CNS) CANCER	PRECONDITION
Cutaneous melanoma	Stage IIIC or higher, default staging screening
	≥ stage IIIC, surveillance with periodic brain MRI up to 3 years
	even if asymptomatic without prior brain mets; and if prior
	brain mets, surveillance every 3-6 months up to 3 years
Testicular cancer-Seminoma	If high risk, such as beta HCG >5000IU/L, or multiple lung or
	visceral mets, choriocarcinoma, neurological symptoms, or
	AFP>10,000ng/ml
Merkel cell carcinoma	Default staging screening, but especially for high risk (≥stage
	IIIb, immunosuppression)
Lung cancer	Default staging screening
	brain MRI also for surveillance in small cell every 3 months for
	2 years if they have had no prophylactic cranial radiation

Surveillance for trilateral heritable retinoblastoma (Pineoblastoma surveillance)

Brain MRI at the time of retinoblastoma diagnosis; some centers recommend a brain MRI every 6 months until 5 years old^{241, 242}

MRI and Neurocutaneous Syndromes

- In NF-1, clinical evaluation appears to be more useful to detect complications than is screening imaging in asymptomatic individuals. Imaging is indicated in evaluation of suspected tumors based on clinical evaluation and for follow-up of known intracranial tumors.²⁴³
- Conversely in NF-2, routine MR imaging screening is always indicated, given the high prevalence
 of CNS tumors, especially vestibular schwannomas. In individuals with NF-2, routine screening
 brain/IAC imaging is indicated annually starting from age 10 if asymptomatic or earlier with
 clinical signs/symptoms. Most individuals with NF2 eventually develop a spinal tumor, most
 commonly schwannomas, but meningioma and ependymomas are also seen. Spinal imaging at
 baseline and every 2 to 3 years is also advised with more frequent imaging, if warranted, based
 on sites of tumor involvement.⁶⁸
- In individuals with Tuberous Sclerosis, Brain MRI should be obtained every 1-3 years up until age 25 for surveillance for CNS abnormalities.⁶⁶
- In Von Hippel Lindau Syndrome, imaging of the brain and spinal cord for hemangioblastomas is recommended every 2 years.⁶⁵
- In Sturge Weber Syndrome, Brain MRI can rule out intracranial involvement only after age 1 and is recommended in individuals <1 year only if symptomatic.⁶⁹



Multiple Sclerosis^{95, 244, 245} – The diagnosis of MS requires demonstration of lesions in the CNS disseminated in time and space and the absence of fever, infection, or other more likely etiologies. An expanding amount of available disease-modifying treatments are effective in slowing down disease progression, especially in the early stages. These treatments can have serious side effects and can be costly; therefore, the accurate and expeditious diagnosis of MS is critical.

The diagnosis of MS can be made on clinical presentation alone with 2 clinical attacks and objective clinical evidence of more than 2 lesions. Attacks may be individual-reported or objectively observed and must last for a minimum of 24 hours and be 30 days apart. However, corroborating magnetic resonance imaging (MRI) is the diagnostic standard and is used, as well, to rule out other disorders. Additionally, MRI findings can replace certain clinical criteria in a substantial number of individuals. In the revised McDonald Criteria, MRI findings can be used to establish dissemination in both time and space.

Symptoms	Signs	
Depressed mood	Ataxia	
Memory loss/cognitive changes	Dysmetria	
Dizziness or vertigo	Decreased sensation (pain, vibration, position)	
Fatigue	Decreased strength	
Hearing loss and tinnitus	Hyperreflexia, spasticity	
Heat sensitivity (Uhthoff Phenomenon)	Nystagmus	
Incoordination and gait disturbances	Lhermitte's sign	
Sensory disturbances (dysesthesias, numbness, paresthesia's)	Visual defects (internuclear ophthalmoplegia, optic disc pallor, red color desaturation, reduced visual acuity)	
Pain		
Urinary symptoms		
Visual disturbances (diplopia,		

Table 3: Variable Symptoms and Signs of MS

Visual disturbances (diplopia, oscillopsia)

Weakness

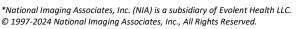



In the presence of a clear, clinically isolated syndrome such as optic neuritis, transverse myelitis, or brain stem syndrome, brain MRI is the next diagnostic step. MS can also have variable and often subjective symptoms that come and go (see <u>Table 3</u>). If there are recurrent episodes of variable neurological signs or symptoms not attributable to another cause with clinical concern for MS, imaging is warranted as well.

MRI and Neuromyelitis optica spectrum disorders (NMOSD)²⁰³ – NMOSD are inflammatory disorders of the central nervous system characterized by severe, immune-mediated demyelination and axonal damage predominantly affecting the optic nerves and spinal cord, but also the brain and brainstem. NMOSD can be distinguished from multiple sclerosis and other inflammatory disorders by the presence of the aquaporin-4 (AQP4) antibody. Features of NMOSD include attacks of bilateral or sequential optic neuritis acute transverse myelitis and the area postrema syndrome (with intractable hiccups or nausea and vomiting). The evaluation of suspected NMOSD entails brain and spinal cord neuroimaging. In contrast to MS (in which spinal cord involvement tends to be incomplete and asymmetric), NMOSD have a longer extent of spinal cord demyelination generally involving three or more vertebral segments.

Temporal Arteritis – Giant cell arteritis (GCA) is an inflammatory disorder that should be considered in individuals over the age of 50 with the following signs or symptoms: new headaches, acute onset of visual disturbances (especially transient monocular visual loss), jaw claudication, constitutional symptoms, tenderness over the temporal artery, and elevated ESR and/or CRP. A diagnosis of polymyalgia rheumatica (PMR) is highly associated. Large vessel GCA denotes involvement of the aorta and its first-order branches, especially the subclavian arteries, and is common. Extra- and intracranial cerebral vasculitis can also be seen but is rarer, and strokes are related to vasculitis of extracranial cerebral arteries causing vertebral or internal carotid arteries stenosis. Gold standard for diagnosis of GCA is temporal artery biopsy. Color Doppler ultrasound (CDUS) can be used as a surrogate for temporal artery biopsy in some cases. High-resolution magnetic resonance imaging (MRI) can visualize the temporal arteries when used with contrast. The presence of clinical manifestations unusual in GCA should prompt consideration of alternative diagnoses. Examples of such include adenopathy, pulmonary infiltrates, digital cyanosis, ulceration or gangrene, mononeuritis multiplex, stroke in the distribution of the middle cerebral artery, glomerulitis, and/or rapidly rising creatinine.^{103-107, 246}

MMSE – The Mini Mental State Examination (MMSE) is a tool that can be used to assess mental status systematically and thoroughly. It is an 11-question measure that tests five areas of cognitive function: orientation, registration, attention and calculation, recall, and language. The MMSE has been the most commonly used measure of cognitive function in dementia research, but researchers have recognized that it is relatively insensitive and variable in mildly impaired individuals. The maximum score is 30. A score of 23 or lower is indicative of cognitive impairment. The MMSE takes only 5-10 minutes to administer and is, therefore, practical to use repeatedly and routinely.

MoCA – The Montreal Cognitive Assessment (MoCA) was designed as a rapid screening instrument for mild cognitive dysfunction. It assesses different cognitive domains: attention and concentration, executive functions, memory, language, visuoconstructional skills, conceptual thinking, calculations, and orientation. MoCA differs from the MMSE mainly by including tests of executive function and



abstraction, and by putting less weight on orientation to time and place. Ten of the MMSE's 30 points are scored solely on the time-place orientation test, whereas the MoCA assigns it a maximum of six points. The MoCA also puts more weight on recall and attention-calculation performance, while deemphasizing language skill. Time to administer the MoCA is approximately 10 minutes. The total possible score is 30 points; a score of 26 or above is considered normal.

MRI and Movement disorders – Atypical parkinsonian syndromes include progressive supranuclear palsy (PSP), multiple system atrophy (MSA), corticobasal degeneration (CBD), and dementia with Lewy bodies.

Anosmia – Nonstructural causes of anosmia include post-viral symptoms, medications (Amitriptyline, Enalapril, Nifedipine, Propranolol, Penicillamine, Sumatriptan, Cisplatin, Trifluoperazine, Propylthiouracil). These should be considered prior to advanced imaging to look for a structural cause.

Anosmia and dysgeusia have been reported as common early symptoms in individuals with COVID-19, occurring in greater than 80 percent of individuals. For isolated anosmia, imaging is typically not needed once the diagnosis of COVID has been made given the high association. As such, COVID testing should be done prior to imaging.²⁴⁷⁻²⁴⁹

MRI Orbits, Face, and Neck MRI rather than MRI Brain is the mainstay for directly imaging the olfactory apparatus and sinonasal or anterior cranial fossa tumors that may impair or directly involve the olfactory apparatus.

Trigeminal Neuralgia (TN) – According to the International Headache Society, TN is defined as "a disorder characterized by recurrent unilateral brief electric shock-like pain, abrupt in onset and termination, limited to the distribution of one or more divisions of the trigeminal nerve and triggered by innocuous stimuli."⁶ Atypical features include bilateral, hearing loss, dizziness/vertigo, visual changes, sensory loss, numbness, pain > 2min, pain outside trigeminal nerve distribution and progression.^{140, 214}

Occipital Neuralgia – According to the International Headache Society, occipital neuralgia is defined "Unilateral or bilateral paroxysmal, shooting or stabbing pain in the posterior part of the scalp, in the distribution(s) of the greater, lesser and/or third occipital nerves, sometimes accompanied by diminished sensation or dysesthesia in the affected area and commonly associated with tenderness over the involved nerve(s). Pain is eased temporarily by local anesthetic block of the affected nerve(s). Occipital neuralgia must be distinguished from occipital referral of pain arising from the atlantoaxial or upper zygapophyseal joints or from tender trigger points in neck muscles or their insertions."⁶

MRI for Macrocephaly – Consider ultrasound in infants with macrocephaly and a normal neurological examination, no evidence of increased ICP and an open anterior fontanelle. If head US is normal, the infant should be monitored closely.²⁵⁰ The anterior fontanelle generally closes between 10 and 24 months of age, with 3% closing between 5-9 months and 11% after 24 months.²⁵¹

MRI and Normal Pressure Hydrocephalus (NPH) – Although diagnosis can be made based on CT findings alone, MRI is more accurate for disclosing associated pathologies (such as cerebrovascular disease), excluding other potential etiologies and for detecting NPH typical signs of prognostic value. A



CT scan can exclude NPH and is appropriate for screening purposes and in individuals who cannot undergo MRI.¹⁵³

MRI and Vertigo – The most common causes of vertigo seen are benign paroxysmal positional vertigo (BPPV), vestibular neuronitis (VN) and Ménière's disease. These peripheral causes of vertigo are benign, and treatment involves reassurance and management of symptoms. Central causes of vertigo, such as cerebrovascular accidents (CVAs), tumors and multiple sclerosis (MS), need to be considered if the individual presents with associated neurological symptoms, such as weakness, diplopia, sensory changes, ataxia, or confusion. Magnetic resonance imaging is appropriate in the evaluation of individuals with vertigo who have neurologic signs and symptoms, progressive unilateral hearing loss or risk factors for cerebrovascular disease. MRI is more appropriate than CT for diagnosing vertigo due to its superiority in visualizing the posterior portion of the brain, where most central nervous system disease that causes vertigo is found. A full neurologic and otologic evaluation including provocative maneuvers, vestibular function testing and audiogram can help evaluate vertigo of unclear etiology and differentiate between central and peripheral vertigo.

MRI and developmental delay – Significant developmental delay is defined as significant delay (more than two standard deviations below the mean) in one or more developmental domains: gross/fine motor, speech/language, cognition, social/personal, and activities of daily living. Isolated delay in social/language development is characteristic of autism spectrum disorders or hearing loss. Isolated delay in motor development is characteristic of cerebral palsy (a static encephalopathy) or myopathy. Global developmental delay (GDD) is a subset of developmental delay defined as significant delay (by at least 2 SD's) in two or more developmental categories. Note that the term "GDD" is usually reserved for children <5 years old, whereas in older children >5 years, disability is quantifiable with IQ testing. The yield of magnetic resonance imaging is low in children with autism spectrum disorder and no other neurologic findings; therefore, MRI is not recommended as a part of routine evaluation.²⁵²

Low risk brief resolved unexplained event (BRUE) formerly apparent life-threatening event (ALTE) requires all the following:

- Age > 60 days
- Gestational age \geq 32 weeks or older and corrected gestational age \geq 45 weeks
- First brief event
- Event lasting < 1 minute
- No CPR required by the trained medical provider
- No concerning historical features or physical examination findings.

Combination MRI/MRA of the Brain – This is one of the most misused combination studies and other than what is indicated above these examinations should be ordered in sequence, not together. Vascular abnormalities can be visualized on the brain MRI.

Individuals presenting with a new migraine with aura (especially an atypical or complex aura) can mimic a transient ischemic attack or an acute stroke. If there is a new neurologic deficit, imaging should be guided by concern for cerebrovascular disease, not that the individual has a headache.^{11, 197}



Leptomeningeal Carcinomatosis²⁵³⁻²⁵⁶ – Leptomeningeal metastasis is an uncommon and typically late complication of cancer with poor prognosis and limited treatment options. Diagnosis is often challenging with nonspecific presenting symptoms ranging from headache and confusion to focal neurologic deficits such as cranial nerve palsies. Standard diagnostic evaluation involves a neurologic examination, MRI of the brain and spine with gadolinium, and cytologic evaluation of the cerebral spinal fluid (CSF). Hematologic malignancies (leukemia and lymphoma), primary brain tumors as well as solid malignancies can spread to the leptomeninges. The most common solid tumors giving rise to LM are breast cancer (12 - 35 %), small and non-small cell lung cancer (10-26 %), melanoma (5 -25 %), gastrointestinal malignancies (4-14 %), and cancers of unknown primary (1-7 %).

Drop Metastases – Drop metastases are intradural extramedullary spinal metastases that arise from intracranial lesions. Common examples of intracranial neoplasms that result in drop metastases include pineal tumors, ependymomas, medulloblastomas, germinomas, primitive neuroectodermal tumors (PNET), glioblastomas multiform, anaplastic astrocytomas, oligodendrogliomas and less commonly choroid plexus neoplasms and teratomas.²⁵⁷



REFERENCES

 American College of Radiology. ACR Appropriateness Criteria[®] Headache. American College of Radiology. Updated 2022. Accessed January 23, 2023. https://acsearch.acr.org/docs/69482/Narrative/
 Holle D, Obermann M. The role of neuroimaging in the diagnosis of headache disorders. *Ther Adv Neurol Disord*. Nov 2013;6(6):369-74. doi:10.1177/1756285613489765

3. Quinones-Hinojosa A, Gulati M, Singh V, Lawton MT. Spontaneous intracerebral hemorrhage due to coagulation disorders. *Neurosurg Focus*. Oct 15 2003;15(4):E3. doi:10.3171/foc.2003.15.4.3

4. Schaefer PW, Miller JC, Singhal AB, Thrall JH, Lee SI. Headache: when is neurologic imaging indicated? *J Am Coll Radiol*. Aug 2007;4(8):566-9. doi:10.1016/j.jacr.2006.10.001

5. Wilbrink LA, Ferrari MD, Kruit MC, Haan J. Neuroimaging in trigeminal autonomic cephalgias: when, how, and of what? *Curr Opin Neurol*. Jun 2009;22(3):247-53. doi:10.1097/wco.0b013e32832b4bb3

6. Headache Classification Committee of the International Headache Society (IHS) The International Classification of Headache Disorders, 3rd edition. *Cephalalgia*. Jan 2018;38(1):1-211.

doi:10.1177/0333102417738202

7. Micieli A, Kingston W. An Approach to Identifying Headache Patients That Require Neuroimaging. *Front Public Health*. 2019;7:52. doi:10.3389/fpubh.2019.00052

8. Mitsikostas DD, Ashina M, Craven A, et al. European Headache Federation consensus on technical investigation for primary headache disorders. *J Headache Pain*. 2015;17:5. doi:10.1186/s10194-016-0596-y

9. Hamilton K. Secondary Headaches During Pregnancy and the Postpartum Period. BMC. Updated May 2020. Accessed January 23, 2023. https://practicalneurology.com/articles/2020-may/secondary-headaches-during-pregnancy-and-the-postpartum-period

10. Shobeiri E, Torabinejad B. Brain magnetic resonance imaging findings in postpartum headache. *Neuroradiol J.* Feb 2019;32(1):4-9. doi:10.1177/1971400918804193

11. Nahas SJ. New Guidelines on Headache Imaging. NEJM Journal Watch. Updated January 8, 2020. Accessed January 23, 2023. https://www.jwatch.org/na50541/2020/01/08/new-guidelines-headache-imaging

12. D.W. D. Clinical clues and clinical rules: Primary vs secondary headache. *Advanced Studies in Medicine*. 2003;3(6C):S550-S555.

13. Togha M, Karimitafti MJ, Ghorbani Z, et al. Characteristics and comorbidities of headache in patients over 50 years of age: a cross-sectional study. *BMC Geriatrics*. 2022/04/10 2022;22(1):313. doi:10.1186/s12877-022-03027-1

14. Cordenier A, De Hertogh W, De Keyser J, Versijpt J. Headache associated with cough: a review. *J Headache Pain*. May 20 2013;14(1):42. doi:10.1186/1129-2377-14-42

15. Kuruvilla DE, Lipton RB. Appropriate use of neuroimaging in headache. *Curr Pain Headache Rep*. Jun 2015;19(6):17. doi:10.1007/s11916-015-0490-3

16. Martin VT. The diagnostic evaluation of secondary headache disorders. *Headache*. Feb 2011;51(2):346-52. doi:10.1111/j.1526-4610.2010.01841.x

17. Gofshteyn JS, Stephenson DJ. Diagnosis and Management of Childhood Headache. *Curr Probl Pediatr Adolesc Health Care*. Feb 2016;46(2):36-51. doi:10.1016/j.cppeds.2015.11.003



18. Dao JM, Qubty W. Headache Diagnosis in Children and Adolescents. *Curr Pain Headache Rep*. Feb 23 2018;22(3):17. doi:10.1007/s11916-018-0675-7

19. Trofimova A, Vey BL, Mullins ME, Wolf DS, Kadom N. Imaging of Children With Nontraumatic Headaches. *AJR Am J Roentgenol*. Jan 2018;210(1):8-17. doi:10.2214/ajr.17.18561

20. Wippold FJ, 2nd. Focal neurologic deficit. *AJNR Am J Neuroradiol*. Nov 2008;29(10):1998-2000.

21. American College of Radiology. ACR Appropriateness Criteria®Cerebrovascular Disease. American College of Radiology (ACR). Updated 2016. Accessed January 22, 2023.

https://acsearch.acr.org/docs/69478/Narrative/

22. American College of Radiology. ACR Appropriateness Criteria®Cerebrovascular Disease-Child. American College of Radiology (ACR). Updated 2019. Accessed January 23, 2023. https://acsearch.acr.org/docs/3102253/Narrative/

23. Jauch EC, Saver JL, Adams HP, Jr., et al. Guidelines for the early management of patients with acute ischemic stroke: a guideline for healthcare professionals from the American Heart

Association/American Stroke Association. *Stroke*. Mar 2013;44(3):870-947.

doi:10.1161/STR.0b013e318284056a

24. Akers A, Al-Shahi Salman R, I AA, et al. Synopsis of Guidelines for the Clinical Management of Cerebral Cavernous Malformations: Consensus Recommendations Based on Systematic Literature Review by the Angioma Alliance Scientific Advisory Board Clinical Experts Panel. *Neurosurgery*. May 1 2017;80(5):665-680. doi:10.1093/neuros/nyx091

25. Velz J, Stienen MN, Neidert MC, Yang Y, Regli L, Bozinov O. Routinely Performed Serial Follow-Up Imaging in Asymptomatic Patients With Multiple Cerebral Cavernous Malformations Has No Influence on Surgical Decision Making. *Front Neurol*. 2018;9:848. doi:10.3389/fneur.2018.00848

26. Zyck S, Gould GC. Cavernous Venous Malformation. StatPearls Publishing. Updated May 9, 2022. Accessed January 23, 2023. https://www.ncbi.nlm.nih.gov/books/NBK526009/

27. Bushnell C, Saposnik G. Evaluation and management of cerebral venous thrombosis. *Continuum (Minneap Minn)*. Apr 2014;20(2 Cerebrovascular Disease):335-51.

doi:10.1212/01.CON.0000446105.67173.a8

28. DeBaun MR, Jordan LC, King AA, et al. American Society of Hematology 2020 guidelines for sickle cell disease: prevention, diagnosis, and treatment of cerebrovascular disease in children and adults. *Blood Adv*. Apr 28 2020;4(8):1554-1588. doi:10.1182/bloodadvances.2019001142

29. Mackin RS, Insel P, Truran D, et al. Neuroimaging abnormalities in adults with sickle cell anemia: associations with cognition. *Neurology*. Mar 11 2014;82(10):835-41.

doi:10.1212/wnl.000000000000188

30. Thust SC, Burke C, Siddiqui A. Neuroimaging findings in sickle cell disease. *Br J Radiol*. Aug 2014;87(1040):20130699. doi:10.1259/bjr.20130699

31. Abboud MR, Cure J, Granger S, et al. Magnetic resonance angiography in children with sickle cell disease and abnormal transcranial Doppler ultrasonography findings enrolled in the STOP study. *Blood*. Apr 1 2004;103(7):2822-6. doi:10.1182/blood-2003-06-1972

32. Sheehan VA, Hansbury EN, Smeltzer MP, Fortner G, McCarville MB, Aygun B. Transcranial Doppler velocity and brain MRI/MRA changes in children with sickle cell anemia on chronic transfusions to prevent primary stroke. *Pediatr Blood Cancer*. Sep 2013;60(9):1499-502. doi:10.1002/pbc.24569



33. American College of Radiology. ACR Appropriateness Criteria[®] Head Trauma. American College of Radiology (ACR). Updated 2020. Accessed January 23, 2023.

https://acsearch.acr.org/docs/69481/Narrative/

34. Jagoda AS, Bazarian JJ, Bruns JJ, Jr., et al. Clinical policy: neuroimaging and decisionmaking in adult mild traumatic brain injury in the acute setting. *Ann Emerg Med*. Dec 2008;52(6):714-48. doi:10.1016/j.annemergmed.2008.08.021

 Polinder S, Cnossen MC, Real RGL, et al. A Multidimensional Approach to Post-concussion Symptoms in Mild Traumatic Brain Injury. *Front Neurol*. 2018;9:1113. doi:10.3389/fneur.2018.01113
 Panwar J, Hsu CC, Tator CH, Mikulis D. Magnetic Resonance Imaging Criteria for Post-Concussion Syndrome: A Study of 127 Post-Concussion Syndrome Patients. *J Neurotrauma*. May 15 2020;37(10):1190-1196. doi:10.1089/neu.2019.6809

37. Kernick DP, Ahmed F, Bahra A, et al. Imaging patients with suspected brain tumour: guidance for primary care. *Br J Gen Pract*. Dec 2008;58(557):880-5. doi:10.3399/bjgp08X376203

 NCCN Clinical Practice Guidelines in Oncology (NCCN Guidelines): Central Nervous System Cancers Version 2.2022. National Comprehensive Cancer Network (NCCN). Updated September 29, 2022. Accessed January 23, 2023. https://www.nccn.org/professionals/physician_gls/pdf/cns.pdf
 American College of Radiology. ACR Appropriateness Criteria[®] Neuroendocrine Imaging. American College of Radiology. Updated 2018. Accessed January 23, 2023.

https://acsearch.acr.org/docs/69485/Narrative/

40. Consensus guidelines for the diagnosis and treatment of growth hormone (GH) deficiency in childhood and adolescence: summary statement of the GH Research Society. GH Research Society. *J Clin Endocrinol Metab*. Nov 2000;85(11):3990-3. doi:10.1210/jcem.85.11.6984

41. Kannan S, Kennedy L. Diagnosis of acromegaly: state of the art. *Expert Opin Med Diagn*. Sep 2013;7(5):443-53. doi:10.1517/17530059.2013.820181

42. Majumdar A, Mangal NS. Hyperprolactinemia. *J Hum Reprod Sci*. Jul 2013;6(3):168-75. doi:10.4103/0974-1208.121400

43. Bhasin S, Brito JP, Cunningham GR, et al. Testosterone Therapy in Men With Hypogonadism: An Endocrine Society Clinical Practice Guideline. *J Clin Endocrinol Metab*. May 1 2018;103(5):1715-1744. doi:10.1210/jc.2018-00229

44. Bonneville J-F, Potorac I, Petrossians P, Tshibanda L, Beckers A. Pituitary MRI in Cushing's disease - an update. *Journal of Neuroendocrinology*. 2022;34(8):e13123. doi:https://doi.org/10.1111/jne.13123

45. P. D, N.P. V. Dexamethasone Suppression Test. StatPearls Publishing Updated Aug 8 2022.
Accessed April 7, 2023. https://www.ncbi.nlm.nih.gov/books/NBK542317/#_NBK542317_pubdet_
46. L.K. N. Recent Updates on the Diagnosis and Management of Cushing's Syndrome. *Endocrinol Metab*. 2018;33(2):139-146.

47. ARUP Consult aALtstfhp. Adrenal Hyperfunction (Cushing Syndrome) Testing Algorithm. ARUP Consult (https://arupconsult.com). Updated May 2021. Accessed April 7, 2023.

https://arupconsult.com/algorithm/adrenal-hyperfunction-cushing-syndrome-testing-algorithm 48. Melmed S, Casanueva FF, Hoffman AR, et al. Diagnosis and treatment of hyperprolactinemia: an Endocrine Society clinical practice guideline. *J Clin Endocrinol Metab*. Feb 2011;96(2):273-88. doi:10.1210/jc.2010-1692



49. Casanueva FF, Molitch ME, Schlechte JA, et al. Guidelines of the Pituitary Society for the diagnosis and management of prolactinomas. *Clin Endocrinol (Oxf)*. Aug 2006;65(2):265-73. doi:10.1111/j.1365-2265.2006.02562.x

50. Vilar L, Vilar CF, Lyra R, Freitas MDC. Pitfalls in the Diagnostic Evaluation of Hyperprolactinemia. *Neuroendocrinology*. 2019;109(1):7-19. doi:10.1159/000499694

51. Faizah M, Zuhanis A, Rahmah R, et al. Precocious puberty in children: A review of imaging findings. *Biomed Imaging Interv J*. Jan 2012;8(1):e6. doi:10.2349/biij.8.1.e6

52. NCCN Clinical Practice Guidelines in Oncology (NCCN Guidelines): Kidney Cancer Version 4.2023. National Comprehensive Cancer Network (NCCN). Updated January 18, 2023. Accessed January 23, 2023. https://www.nccn.org/professionals/physician_gls/pdf/kidney.pdf

53. NCCN Clinical Practice Guidelines in Oncology (NCCN Guidelines): Merkel Cell Carcinoma Version 2.2022. National Comprehensive Cancer Network (NCCN). Updated March 24, 2022. Accessed January 23, 2023. https://www.nccn.org/professionals/physician_gls/pdf/mcc.pdf

 NCCN Clinical Practice Guidelines in Oncology (NCCN Guidelines): Melanoma: Cutaneous Version 1.2023. National Comprehensive Cancer Network (NCCN). Updated December 22, 2022. Accessed January 23, 2023. https://www.nccn.org/professionals/physician_gls/pdf/cutaneous_melanoma.pdf
 NCCN Clinical Practice Guidelines in Oncology (NCCN Guidelines): Melanoma: Uveal Version
 2.2022. National Comprehensive Cancer Network (NCCN). Updated April 5, 2022. Accessed January 23, 2023. https://www.nccn.org/professionals/physician_gls/pdf/uveal.pdf

56. NCCN Clinical Practice Guidelines in Oncology (NCCN Guidelines): Non-Small Cell Lung Cancer Version 1.2023. National Comprehensive Cancer Network (NCCN). Updated December 22, 2022. Accessed January 23, 2023. https://www.nccn.org/professionals/physician_gls/pdf/nscl.pdf

57. NCCN Clinical Practice Guidelines in Oncology (NCCN Guidelines): Neuroendocrine and Adrenal Tumors Version 2.2022. National Comprehensive Cancer Network (NCCN). Updated December 21, 2022. Accessed January 23, 2023.

https://www.nccn.org/professionals/physician_gls/pdf/neuroendocrine.pdf

58. NCCN Clinical Practice Guidelines in Oncology (NCCN Guidelines): Testicular Cancer Version 2.2022. National Comprehensive Cancer Network (NCCN). Updated January 4, 2022. Accessed January 23, 2023. https://www.nccn.org/professionals/physician_gls/pdf/testicular.pdf

59. NCCN Clinical Practice Guidelines in Oncology (NCCN Guidelines): Bladder Cancer Version 3.2022. National Comprehensive Cancer Network (NCCN). Updated December 21, 2022. Accessed January 23, 2023. https://www.nccn.org/professionals/physician_gls/pdf/bladder.pdf

60. NCCN Clinical Practice Guidelines in Oncology (NCCN Guidelines): Acute Myeloid Leukemia Version 3.2022. National Comprehensive Cancer Network (NCCN). Updated January 13, 2023. Accessed January 23, 2023. https://www.nccn.org/professionals/physician_gls/pdf/aml.pdf

 NCCN Clinical Practice Guidelines in Oncology (NCCN Guidelines): Gestational Trophoblastic Neoplasia Version 1.2023. National Comprehensive Cancer Network (NCCN). Updated December 20, 2022. Accessed January 23, 2023. https://www.nccn.org/professionals/physician_gls/pdf/gtn.pdf
 Go RS, Jacobsen E, Baiocchi R, et al. Histiocytic Neoplasms, Version 2.2021, NCCN Clinical Practice Guidelines in Oncology. *J Natl Compr Canc Netw*. Nov 2021;19(11):1277-1303. doi:10.6004/jnccn.2021.0053



63. Goyal G, Young JR, Koster MJ, et al. The Mayo Clinic Histiocytosis Working Group Consensus Statement for the Diagnosis and Evaluation of Adult Patients With Histiocytic Neoplasms: Erdheim-Chester Disease, Langerhans Cell Histiocytosis, and Rosai-Dorfman Disease. *Mayo Clin Proc*. Oct 2019;94(10):2054-2071. doi:10.1016/j.mayocp.2019.02.023

64. Kumar P, Gill RM, Phelps A, Tulpule A, Matthay K, Nicolaides T. Surveillance Screening in Li-Fraumeni Syndrome: Raising Awareness of False Positives. *Cureus*. Apr 24 2018;10(4):e2527. doi:10.7759/cureus.2527

65. Rednam SP, Erez A, Druker H, et al. Von Hippel-Lindau and Hereditary

Pheochromocytoma/Paraganglioma Syndromes: Clinical Features, Genetics, and Surveillance Recommendations in Childhood. *Clin Cancer Res.* Jun 15 2017;23(12):e68-e75. doi:10.1158/1078-0432.Ccr-17-0547

66. Krueger DA, Northrup H. Tuberous sclerosis complex surveillance and management: recommendations of the 2012 International Tuberous Sclerosis Complex Consensus Conference. *Pediatr Neurol*. Oct 2013;49(4):255-65. doi:10.1016/j.pediatrneurol.2013.08.002

67. Brandi ML, Gagel RF, Angeli A, et al. Guidelines for diagnosis and therapy of MEN type 1 and type 2. *J Clin Endocrinol Metab*. Dec 2001;86(12):5658-71. doi:10.1210/jcem.86.12.8070

68. Evans DGR, Salvador H, Chang VY, et al. Cancer and Central Nervous System Tumor Surveillance in Pediatric Neurofibromatosis 2 and Related Disorders. *Clin Cancer Res*. Jun 15 2017;23(12):e54-e61. doi:10.1158/1078-0432.Ccr-17-0590

69. Comi AM. Presentation, diagnosis, pathophysiology, and treatment of the neurological features of Sturge-Weber syndrome. *Neurologist*. Jul 2011;17(4):179-84. doi:10.1097/NRL.0b013e318220c5b6
70. Stoller JK, Nielsen C, Buccola J. Pituitary Tumor. *Cleveland Clinic Intensive Review of Internal*

Medicine. 6th ed. Wolters Kluwer; 2015.

71. Eroukhmanoff J, Tejedor I, Potorac I, et al. MRI follow-up is unnecessary in patients with macroprolactinomas and long-term normal prolactin levels on dopamine agonist treatment. *Eur J Endocrinol*. Mar 2017;176(3):323-328. doi:10.1530/eje-16-0897

72. Kurosaki M, Kambe A, Watanabe T, Fujii S, Ogawa T. Serial 3 T magnetic resonance imaging during cabergoline treatment of macroprolactinomas. *Neurol Res.* Apr 2015;37(4):341-6. doi:10.1179/1743132814y.0000000457

73. Varlamov EV, Hinojosa-Amaya JM, Fleseriu M. Magnetic resonance imaging in the management of prolactinomas; a review of the evidence. *Pituitary*. Feb 2020;23(1):16-26. doi:10.1007/s11102-019-01001-6

74. Dekkers OM, Pereira AM, Romijn JA. Treatment and follow-up of clinically nonfunctioning pituitary macroadenomas. *J Clin Endocrinol Metab*. Oct 2008;93(10):3717-26. doi:10.1210/jc.2008-0643
75. Lake MG, Krook LS, Cruz SV. Pituitary adenomas: an overview. *Am Fam Physician*. Sep 1 2013;88(5):319-27.

76. Cauley KA, Linnell GJ, Braff SP, Filippi CG. Serial follow-up MRI of indeterminate cystic lesions of the pineal region: experience at a rural tertiary care referral center. *AJR Am J Roentgenol*. Aug 2009;193(2):533-7. doi:10.2214/ajr.08.1906

77. Jussila MP, Olsén P, Salokorpi N, Suo-Palosaari M. Follow-up of pineal cysts in children: is it necessary? *Neuroradiology*. Dec 2017;59(12):1265-1273. doi:10.1007/s00234-017-1926-8



78. Trifanescu R, Ansorge O, Wass JAH, Grossman AB, Karavitaki N. Rathke's cleft cysts. *Clinical Endocrinology*. 2012;76(2):151-160. doi:https://doi.org/10.1111/j.1365-2265.2011.04235.x

79. Petersson M, Berinder K, Eden Engström B, et al. Natural history and surgical outcome of Rathke's cleft cysts—A study from the Swedish Pituitary Registry. *Clinical Endocrinology*. 2022;96(1):54-61. doi:https://doi.org/10.1111/cen.14622

80. Al-Holou WN, Yew AY, Boomsaad ZE, Garton HJ, Muraszko KM, Maher CO. Prevalence and natural history of arachnoid cysts in children. *J Neurosurg Pediatr*. Jun 2010;5(6):578-85. doi:10.3171/2010.2.Peds09464

81. Al-Holou WN, Terman S, Kilburg C, Garton HJ, Muraszko KM, Maher CO. Prevalence and natural history of arachnoid cysts in adults. *J Neurosurg*. Feb 2013;118(2):222-31.

doi:10.3171/2012.10.Jns12548

82. Jafrani R, Raskin JS, Kaufman A, Lam S. Intracranial arachnoid cysts: Pediatric neurosurgery update. *Surg Neurol Int*. 2019;10:15. doi:10.4103/sni.sni_320_18

83. Mustansir F, Bashir S, Darbar A. Management of Arachnoid Cysts: A Comprehensive Review. *Cureus*. Apr 10 2018;10(4):e2458. doi:10.7759/cureus.2458

84. Haupt R, Minkov M, Astigarraga I, et al. Langerhans cell histiocytosis (LCH): guidelines for diagnosis, clinical work-up, and treatment for patients till the age of 18 years. *Pediatr Blood Cancer*. Feb 2013;60(2):175-84. doi:10.1002/pbc.24367

85. American College of Radiology. ACR Appropriateness Criteria® Seizures and Epilepsy. American College of Radiology. Updated 2019. Accessed January 23, 2023.

https://acsearch.acr.org/docs/69479/Narrative/

86. Cendes F, Theodore WH, Brinkmann BH, Sulc V, Cascino GD. Neuroimaging of epilepsy. *Handb Clin Neurol*. 2016;136:985-1014. doi:10.1016/b978-0-444-53486-6.00051-x

87. Gaillard WD, Chiron C, Cross JH, et al. Guidelines for imaging infants and children with recent-onset epilepsy. *Epilepsia*. Sep 2009;50(9):2147-53. doi:10.1111/j.1528-1167.2009.02075.x

88. Ho K, Lawn N, Bynevelt M, Lee J, Dunne J. Neuroimaging of first-ever seizure: Contribution of MRI if CT is normal. *Neurol Clin Pract*. Oct 2013;3(5):398-403. doi:10.1212/CPJ.0b013e3182a78f25

89. Krumholz A, Wiebe S, Gronseth G, et al. Practice Parameter: evaluating an apparent unprovoked first seizure in adults (an evidence-based review): report of the Quality Standards Subcommittee of the American Academy of Neurology and the American Epilepsy Society. *Neurology*. Nov 20 2007;69(21):1996-2007. doi:10.1212/01.wnl.0000285084.93652.43

90. Ramli N, Rahmat K, Lim KS, Tan CT. Neuroimaging in refractory epilepsy. Current practice and evolving trends. *Eur J Radiol*. Sep 2015;84(9):1791-800. doi:10.1016/j.ejrad.2015.03.024

91. Hourani R, Nasreddine W, Dirani M, et al. When Should a Brain MRI Be Performed in Children with New-Onset Seizures? Results of a Large Prospective Trial. *American Journal of Neuroradiology*. 2021;42(9):1695-1701. doi:10.3174/ajnr.A7193

92. Hirtz D, Ashwal S, Berg A, et al. Practice parameter: evaluating a first nonfebrile seizure in children: report of the quality standards subcommittee of the American Academy of Neurology, The Child Neurology Society, and The American Epilepsy Society. *Neurology*. Sep 12 2000;55(5):616-23. doi:10.1212/wnl.55.5.616

93. Bernasconi A, Cendes F, Theodore WH, et al. Recommendations for the use of structural magnetic resonance imaging in the care of patients with epilepsy: A consensus report from the International



League Against Epilepsy Neuroimaging Task Force. *Epilepsia*. Jun 2019;60(6):1054-1068. doi:10.1111/epi.15612

94. Consortium of Multiple Sclerosis Centers. 2018 MRI Protocol and Clinical Guidelines for MS. Consortium of Multiple Sclerosis Centers (CMSC). Updated May 22, 2018. Accessed January 23, 2023. https://www.mscare.org/page/MRI_protocol

95. Thompson AJ, Banwell BL, Barkhof F, et al. Diagnosis of multiple sclerosis: 2017 revisions of the McDonald criteria. *Lancet Neurol*. Feb 2018;17(2):162-173. doi:10.1016/s1474-4422(17)30470-2
96. Traboulsee A, Simon JH, Stone L, et al. Revised Recommendations of the Consortium of MS Centers Task Force for a Standardized MRI Protocol and Clinical Guidelines for the Diagnosis and Follow-Up of Multiple Sclerosis. *AJNR Am J Neuroradiol*. Mar 2016;37(3):394-401. doi:10.3174/ajnr.A4539
97. Wattjes MP, Ciccarelli O, Reich DS, et al. 2021 MAGNIMS-CMSC-NAIMS consensus recommendations on the use of MRI in patients with multiple sclerosis. *Lancet Neurol*. Aug

2021;20(8):653-670. doi:10.1016/s1474-4422(21)00095-8

98. Rae-Grant A, Day GS, Marrie RA, et al. Practice guideline recommendations summary: Diseasemodifying therapies for adults with multiple sclerosis: Report of the Guideline Development, Dissemination, and Implementation Subcommittee of the American Academy of Neurology. *Neurology*. Apr 24 2018;90(17):777-788. doi:10.1212/wnl.000000000005347

99. Amato MP, De Stefano N, Inglese M, et al. Secondary Prevention in Radiologically Isolated Syndromes and Prodromal Stages of Multiple Sclerosis. Review. *Frontiers in Neurology*. 2022-March-14 2022;13doi:10.3389/fneur.2022.787160

100. McGuigan C, Craner M, Guadagno J, et al. Stratification and monitoring of natalizumab-associated progressive multifocal leukoencephalopathy risk: recommendations from an expert group. *J Neurol Neurosurg Psychiatry*. Feb 2016;87(2):117-25. doi:10.1136/jnnp-2015-311100

101. Lummel N, Koch M, Klein M, Pfister HW, Brückmann H, Linn J. Spectrum and Prevalence of Pathological Intracranial Magnetic Resonance Imaging Findings in Acute Bacterial Meningitis. *Clin Neuroradiol*. Jun 2016;26(2):159-67. doi:10.1007/s00062-014-0339-x

102. Oliveira CR, Morriss MC, Mistrot JG, Cantey JB, Doern CD, Sánchez PJ. Brain magnetic resonance imaging of infants with bacterial meningitis. *J Pediatr*. Jul 2014;165(1):134-9. doi:10.1016/j.jpeds.2014.02.061

103. Diamantopoulos AP, Haugeberg G, Hetland H, Soldal DM, Bie R, Myklebust G. Diagnostic value of color Doppler ultrasonography of temporal arteries and large vessels in giant cell arteritis: a consecutive case series. *Arthritis Care Res (Hoboken)*. Jan 2014;66(1):113-9. doi:10.1002/acr.22178 104. D'Souza NM, Morgan ML, Almarzouqi SJ, Lee AG. Magnetic resonance imaging findings in giant cell arteritis. *Eye (Lond)*. May 2016;30(5):758-62. doi:10.1038/eye.2016.19

105. Klink T, Geiger J, Both M, et al. Giant cell arteritis: diagnostic accuracy of MR imaging of superficial cranial arteries in initial diagnosis-results from a multicenter trial. *Radiology*. Dec 2014;273(3):844-52. doi:10.1148/radiol.14140056

106. Salehi-Abari I. 2016 ACR revised criteria for early diagnosis of giant cell (temporal) arteritis. *Autoimmune Dis Ther Approaches Open Access*. 2016;3:1-4.

107. Yip A, Jernberg ET, Bardi M, et al. Magnetic resonance imaging compared to ultrasonography in giant cell arteritis: a cross-sectional study. *Arthritis Res Ther*. Oct 19 2020;22(1):247. doi:10.1186/s13075-020-02335-4



 Zuccoli G, Pipitone N, Haldipur A, Brown RD, Jr., Hunder G, Salvarani C. Imaging findings in primary central nervous system vasculitis. *Clin Exp Rheumatol*. Jan-Feb 2011;29(1 Suppl 64):S104-9.
 Godasi R, Pang G, Chauhan S, Bollu PC. Primary Central Nervous System Vasculitis. StatPearls Publishing. Updated October 12, 2022. Accessed January 23, 2023.

https://www.ncbi.nlm.nih.gov/books/NBK482476/

110. Voortman M, Drent M, Baughman RP. Management of neurosarcoidosis: a clinical challenge. *Curr Opin Neurol*. Jun 2019;32(3):475-483. doi:10.1097/wco.000000000000684

111. Fritz D, van de Beek D, Brouwer MC. Clinical features, treatment and outcome in neurosarcoidosis: systematic review and meta-analysis. *BMC Neurol*. Nov 15 2016;16(1):220. doi:10.1186/s12883-016-0741-x

112. Shah R, Roberson GH, Curé JK. Correlation of MR imaging findings and clinical manifestations in neurosarcoidosis. *AJNR Am J Neuroradiol*. May 2009;30(5):953-61. doi:10.3174/ajnr.A1470

113. Harvey PD. Clinical applications of neuropsychological assessment. *Dialogues Clin Neurosci*. Mar 2012;14(1):91-9. doi:10.31887/DCNS.2012.14.1/pharvey

114. Health Quality Ontario. The appropriate use of neuroimaging in the diagnostic work-up of dementia: an evidence-based analysis. *Ont Health Technol Assess Ser*. 2014;14(1):1-64.

115. Narayanan L, Murray AD. What can imaging tell us about cognitive impairment and dementia? *World J Radiol*. Mar 28 2016;8(3):240-54. doi:10.4329/wjr.v8.i3.240

116. Carpenter CR, Bassett ER, Fischer GM, Shirshekan J, Galvin JE, Morris JC. Four sensitive screening tools to detect cognitive dysfunction in geriatric emergency department patients: brief Alzheimer's Screen, Short Blessed Test, Ottawa 3DY, and the caregiver-completed AD8. *Acad Emerg Med*. Apr 2011;18(4):374-84. doi:10.1111/j.1553-2712.2011.01040.x

117. McDougall GJ. A review of screening instruments for assessing cognition and mental status in older adults. *Nurse Pract*. Nov 1990;15(11):18-28.

118. U.S. Food & Drug Administration. Reference ID: 4807032 Full Prescribing Information ADUHELM(tm). U.S. Food & Drug Administration. Updated June 2021. Accessed January 23, 2023. https://www.accessdata.fda.gov/drugsatfda_docs/label/2021/761178s000lbl.pdf

119. Inc. B. Aduhelm[™] [prescribing information] Biogen Inc. 2023. Updated February 2023. 2023. https://www.biogencdn.com/us/aduhelm-pi.pdf

120. American College of Radiology. ACR Appropriateness Criteria[®] Movement Disorders and Neurodegenerative Diseases. American College of Radiology. Updated 2019. Accessed January 23, 2023. https://acsearch.acr.org/docs/3111293/Narrative/

121. Albanese A, Asmus F, Bhatia KP, et al. EFNS guidelines on diagnosis and treatment of primary dystonias. *Eur J Neurol*. Jan 2011;18(1):5-18. doi:10.1111/j.1468-1331.2010.03042.x

122. Mascalchi M, Vella A, Ceravolo R. Movement disorders: role of imaging in diagnosis. *J Magn Reson Imaging*. Feb 2012;35(2):239-56. doi:10.1002/jmri.22825

123. McFarland NR. Diagnostic Approach to Atypical Parkinsonian Syndromes. *Continuum (Minneap Minn)*. Aug 2016;22(4 Movement Disorders):1117-42. doi:10.1212/con.0000000000000348 124. Pyatigorskaya N, Gallea C, Garcia-Lorenzo D, Vidailhet M, Lehericy S. A review of the use of magnetic resonance imaging in Parkinson's disease. *Ther Adv Neurol Disord*. Jul 2014;7(4):206-20. doi:10.1177/1756285613511507



125. Sharifi S, Nederveen AJ, Booij J, van Rootselaar AF. Neuroimaging essentials in essential tremor: a systematic review. *Neuroimage Clin*. 2014;5:217-31. doi:10.1016/j.nicl.2014.05.003

126. Comella CL, National Organization for Rare Disorders. Cervical Dystonia. National Organization for Rare Disorders (NORD). Updated 2019. Accessed January 23, 2023. https://rarediseases.org/rare-diseases/cervical-dystonia/

127. Chang VA, Meyer DM, Meyer BC. Isolated Anisocoria as a Presenting Stroke Code Symptom is Unlikely to Result in Alteplase Administration. *J Stroke Cerebrovasc Dis*. Jan 2019;28(1):163-166. doi:10.1016/j.jstrokecerebrovasdis.2018.09.029

128. Iliescu DA, Timaru CM, Alexe N, et al. Management of diplopia. *Rom J Ophthalmol*. Jul-Sep 2017;61(3):166-170. doi:10.22336/rjo.2017.31

129. American Association for Pediatric Ophthalmology and Strabismus. Five things physicians and patients should question: Don't routinely order neuro-imaging for all patients with double vision. Choosing Wisely Initiative ABIM Foundation. Updated May 29, 2019. Accessed January 23, 2023. https://www.choosingwisely.org/clinician-lists/american-association-pediatric-ophthalmology-strabismus-imaging-for-double-vision/

130. Kadom N. Pediatric strabismus imaging. *Curr Opin Ophthalmol*. Sep 2008;19(5):371-8. doi:10.1097/ICU.0b013e328309f165

131. Yoon L, Kim HY, Kwak MJ, et al. Utility of Magnetic Resonance Imaging (MRI) in Children With Strabismus. *J Child Neurol*. Sep 2019;34(10):574-581. doi:10.1177/0883073819846807

132. Lee JH, Lee HK, Lee DH, Choi CG, Kim SJ, Suh DC. Neuroimaging strategies for three types of Horner syndrome with emphasis on anatomic location. *AJR Am J Roentgenol*. Jan 2007;188(1):W74-81. doi:10.2214/ajr.05.1588

133. Bendtsen L, Zakrzewska JM, Abbott J, et al. European Academy of Neurology guideline on trigeminal neuralgia. *Eur J Neurol*. Jun 2019;26(6):831-849. doi:10.1111/ene.13950

134. Cruccu G, Finnerup NB, Jensen TS, et al. Trigeminal neuralgia: New classification and diagnostic grading for practice and research. *Neurology*. Jul 12 2016;87(2):220-8.

doi:10.1212/wnl.000000000002840

135. Garza I. Craniocervical junction schwannoma mimicking occipital neuralgia. *Headache*. Sep 2007;47(8):1204-5. doi:10.1111/j.1526-4610.2007.00887.x

136. Choi I, Jeon SR. Neuralgias of the Head: Occipital Neuralgia. *J Korean Med Sci*. Apr 2016;31(4):479-88. doi:10.3346/jkms.2016.31.4.479

137. Vanelderen P, Lataster A, Levy R, Mekhail N, Van Kleef M, Van Zundert J. 8. Occipital Neuralgia. *Pain Practice*. 2010;10(2):137-144. doi:https://doi.org/10.1111/j.1533-2500.2009.00355.x

138. Quesnel AM, Lindsay RW, Hadlock TA. When the bell tolls on Bell's palsy: finding occult malignancy in acute-onset facial paralysis. *Am J Otolaryngol*. Sep-Oct 2010;31(5):339-42. doi:10.1016/j.amjoto.2009.04.003

139. Hermier M. Imaging of hemifacial spasm. *Neurochirurgie*. May 2018;64(2):117-123. doi:10.1016/j.neuchi.2018.01.005

140. American College of Radiology. ACR Appropriateness Criteria[®] Cranial Neuropathy. American College of Radiology (ACR). Updated 2022. Accessed January 22, 2023.

https://acsearch.acr.org/docs/69509/Narrative/



141. Mumtaz S, Jensen MB. Facial neuropathy with imaging enhancement of the facial nerve: a case report. *Future Neurol*. Nov 1 2014;9(6):571-576. doi:10.2217/fnl.14.55

142. Yedavalli VS, Patil A, Shah P. Amyotrophic Lateral Sclerosis and its Mimics/Variants: A Comprehensive Review. *J Clin Imaging Sci*. 2018;8:53. doi:10.4103/jcis.JCIS_40_18

143. King RR, Reiss JP. The epidemiology and pathophysiology of pseudobulbar affect and its association with neurodegeneration. *Degener Neurol Neuromuscul Dis*. 2013;3:23-31. doi:10.2147/dnnd.S34160

144. Ashwal S, Michelson D, Plawner L, Dobyns WB. Practice parameter: Evaluation of the child with microcephaly (an evidence-based review): report of the Quality Standards Subcommittee of the American Academy of Neurology and the Practice Committee of the Child Neurology Society. *Neurology*. Sep 15 2009;73(11):887-97. doi:10.1212/WNL.0b013e3181b783f7

145. Vinocur DN, Medina LS. Imaging in the evaluation of children with suspected craniosynostosis. *Evidence-based imaging in pediatrics*. Springer; 2010:43-52.

146. Tan AP, Mankad K, Gonçalves FG, Talenti G, Alexia E. Macrocephaly: Solving the Diagnostic Dilemma. *Top Magn Reson Imaging*. Aug 2018;27(4):197-217. doi:10.1097/rmr.0000000000000170
147. Dougherty H, Shaunak M, Irving M, Thompson D, Cheung MS. Identification of Characteristic Neurological Complications in Infants with Achondroplasia by Routine MRI Screening. *ESPE Abstracts*. 2018;89

148. Kubota T, Adachi M, Kitaoka T, et al. Clinical Practice Guidelines for Achondroplasia. *Clin Pediatr Endocrinol*. 2020;29(1):25-42. doi:10.1297/cpe.29.25

149. Ashwal S, Russman BS, Blasco PA, et al. Practice parameter: diagnostic assessment of the child with cerebral palsy: report of the Quality Standards Subcommittee of the American Academy of Neurology and the Practice Committee of the Child Neurology Society. *Neurology*. Mar 23 2004;62(6):851-63. doi:10.1212/01.wnl.0000117981.35364.1b

150. Cerebral palsy in under 25s: assessment and management National Institute for Health and Care Excellence (NICE). Updated January 25, 2017. Accessed January 23, 2023.

https://www.nice.org.uk/guidance/ng62/resources/cerebral-palsy-in-under-25s-assessment-and-management-1837570402501

151. Mallack EJ, Turk BR, Yan H, et al. MRI surveillance of boys with X-linked adrenoleukodystrophy identified by newborn screening: Meta-analysis and consensus guidelines. *J Inherit Metab Dis*. May 2021;44(3):728-739. doi:10.1002/jimd.12356

152. Whitson WJ, Lane JR, Bauer DF, Durham SR. A prospective natural history study of nonoperatively managed Chiari I malformation: does follow-up MRI surveillance alter surgical decision making? *J Neurosurg Pediatr*. Aug 2015;16(2):159-66. doi:10.3171/2014.12.Peds14301

153. Damasceno BP. Neuroimaging in normal pressure hydrocephalus. *Dement Neuropsychol*. Oct-Dec 2015;9(4):350-355. doi:10.1590/1980-57642015dn94000350

154. Kamenova M, Rychen J, Guzman R, Mariani L, Soleman J. Yield of early postoperative computed tomography after frontal ventriculoperitoneal shunt placement. *PLoS One*. 2018;13(6):e0198752. doi:10.1371/journal.pone.0198752

155. Pople IK. Hydrocephalus and shunts: what the neurologist should know. *J Neurol Neurosurg Psychiatry*. Sep 2002;73 Suppl 1(Suppl 1):i17-22. doi:10.1136/jnnp.73.suppl_1.i17



156. Reddy GK, Bollam P, Caldito G. Long-term outcomes of ventriculoperitoneal shunt surgery in patients with hydrocephalus. *World Neurosurg*. Feb 2014;81(2):404-10. doi:10.1016/j.wneu.2013.01.096

157. Wetzel JS, Heaner DP, Gabel BC, Tubbs RS, Chern JJ. Clinical evaluation and surveillance imaging of children with myelomeningocele and shunted hydrocephalus: a follow-up study. *J Neurosurg Pediatr*. Oct 19 2018;23(2):153-158. doi:10.3171/2018.7.Peds1826

 Severson M, Strecker-McGraw MK. Cerebrospinal Fluid Leak. StatPearls Publishing. Updated August 8, 2022. Accessed January 23, 2023. https://www.ncbi.nlm.nih.gov/books/NBK538157/
 Mantur M, Łukaszewicz-Zając M, Mroczko B, et al. Cerebrospinal fluid leakage--reliable diagnostic methods. *Clin Chim Acta*. May 12 2011;412(11-12):837-40. doi:10.1016/j.cca.2011.02.017
 Selcuk H, Albayram S, Ozer H, et al. Intrathecal gadolinium-enhanced MR cisternography in the evaluation of CSF leakage. *AJNR Am J Neuroradiol*. Jan 2010;31(1):71-5. doi:10.3174/ajnr.A1788
 Gordon N. Spontaneous intracranial hypotension. *Dev Med Child Neurol*. Dec 2009;51(12):932-5. doi:10.1111/j.1469-8749.2009.03514.x

162. Deline C, Schievink WI, National Organization for Rare Disorders. Spontaneous Intracranial Hypotension. National Organization for Rare Disorders (NORD). Updated September 1, 2020. Accessed January 23, 2023. https://rarediseases.org/rare-diseases/spontaneous-intracranial-hypotension/
163. Bradley WG, Jr. Magnetic Resonance Imaging of Normal Pressure Hydrocephalus. *Semin Ultrasound CT MR*. Apr 2016;37(2):120-8. doi:10.1053/j.sult.2016.01.005

164. Mohammad SA, Osman NM, Ahmed KA. The value of CSF flow studies in the management of CSF disorders in children: a pictorial review. *Insights Imaging*. Jan 28 2019;10(1):3. doi:10.1186/s13244-019-0686-x

165. National Organization for Rare Disorders. Chiari Malformations. National Organization for Rare Disorders (NORD). Updated 2014. Accessed January 23, 2023. https://rarediseases.org/rare-diseases/chiari-malformations/

166. Kattah JC, Talkad AV, Wang DZ, Hsieh YH, Newman-Toker DE. HINTS to diagnose stroke in the acute vestibular syndrome: three-step bedside oculomotor examination more sensitive than early MRI diffusion-weighted imaging. *Stroke*. Nov 2009;40(11):3504-10. doi:10.1161/strokeaha.109.551234 167. Welgampola MS, Young AS, Pogson JM, Bradshaw AP, Halmagyi GM. Dizziness demystified. *Pract Neurol.* Dec 2019;19(6):492-501. doi:10.1136/practneurol-2019-002199

168. Yamada S, Yasui K, Kawakami Y, Hasegawa Y, Katsuno M. DEFENSIVE Stroke Scale: Novel Diagnostic Tool for Predicting Posterior Circulation Infarction in the Emergency Department. *J Stroke Cerebrovasc Dis*. Jun 2019;28(6):1561-1570. doi:10.1016/j.jstrokecerebrovasdis.2019.03.005 169. Felix O, Amaddeo A, Olmo Arroyo J, et al. Central sleep apnea in children: experience at a single center. *Sleep Med*. Sep 2016;25:24-28. doi:10.1016/j.sleep.2016.07.016

170. Malhotra A, Owens RL. What is central sleep apnea? *Respir Care*. Sep 2010;55(9):1168-78.
171. Al-Nsoor NM, Mhearat AS. Brain computed tomography in patients with syncope. *Neurosciences* (*Riyadh*). Apr 2010;15(2):105-9.

172. Strickberger SA, Benson DW, Biaggioni I, et al. AHA/ACCF Scientific Statement on the evaluation of syncope: from the American Heart Association Councils on Clinical Cardiology, Cardiovascular Nursing, Cardiovascular Disease in the Young, and Stroke, and the Quality of Care and Outcomes Research Interdisciplinary Working Group; and the American College of Cardiology Foundation: in



collaboration with the Heart Rhythm Society: endorsed by the American Autonomic Society. *Circulation*. Jan 17 2006;113(2):316-27. doi:10.1161/circulationaha.105.170274

173. Venkatesan T, Levinthal DJ, Tarbell SE, et al. Guidelines on management of cyclic vomiting syndrome in adults by the American Neurogastroenterology and Motility Society and the Cyclic Vomiting Syndrome Association. *Neurogastroenterol Motil*. Jun 2019;31 Suppl 2(Suppl 2):e13604. doi:10.1111/nmo.13604

174. Li BUK. Managing cyclic vomiting syndrome in children: beyond the guidelines. *Eur J Pediatr*. Oct 2018;177(10):1435-1442. doi:10.1007/s00431-018-3218-7

175. Angus-Leppan H, Saatci D, Sutcliffe A, Guiloff RJ. Abdominal migraine. *Bmj*. Feb 19 2018;360:k179. doi:10.1136/bmj.k179

176. American College of Radiology. ACR Appropriateness Criteria[®] Soft-Tissue Masses. American College of Radiology. Updated 2022. Accessed January 23, 2023.

https://acsearch.acr.org/docs/69434/Narrative/

177. Kim HS, An JK, Woo JJ, Yoon RG. Superficially Palpable Masses of the Scalp and Face: A Pictorial Essay. *Journal of the Korean Society of Radiology*. 2019;80(2):283-293.

178. Zhang J, Li Y, Zhao Y, Qiao J. CT and MRI of superficial solid tumors. *Quant Imaging Med Surg*. Mar 2018;8(2):232-251. doi:10.21037/qims.2018.03.03

179. American College of Radiology. ACR Appropriateness Criteria[®] Acute Mental Status Change, Delirium, and New Onset Psychosis American College of Radiology. Updated 2018. Accessed January 23, 2023. https://acsearch.acr.org/docs/3102409/Narrative/

180. Ali AS, Syed NP, Murthy GS, et al. Magnetic resonance imaging (MRI) evaluation of developmental delay in pediatric patients. *J Clin Diagn Res*. Jan 2015;9(1):Tc21-4. doi:10.7860/jcdr/2015/11921.5478

181. Momen AA, Jelodar G, Dehdashti H. Brain magnetic resonance imaging findings in developmentally delayed children. *Int J Pediatr*. 2011;2011:386984. doi:10.1155/2011/386984
182. Tieder JS, Bonkowsky JL, Etzel RA, et al. Brief Resolved Unexplained Events (Formerly Apparent Life-Threatening Events) and Evaluation of Lower-Risk Infants: Executive Summary. *Pediatrics*. May 2016;137(5)doi:10.1542/peds.2016-0591

183. Gerull S, Medinger M, Heim D, Passweg J, Stern M. Evaluation of the Pretransplantation Workup before Allogeneic Transplantation. *Biology of Blood and Marrow Transplantation*. 2014/11/01/2014;20(11):1852-1856. doi:https://doi.org/10.1016/j.bbmt.2014.06.029

184. Kaste SC, Kaufman RA, Sunkara A, et al. Routine pre- and post-hematopoietic stem cell transplant computed tomography of the abdomen for detecting invasive fungal infection has limited value. *Biol Blood Marrow Transplant*. Jun 2015;21(6):1132-5. doi:10.1016/j.bbmt.2015.02.023

185. Joshi VM, Navlekar SK, Kishore GR, Reddy KJ, Kumar EC. CT and MR imaging of the inner ear and brain in children with congenital sensorineural hearing loss. *Radiographics*. May-Jun 2012;32(3):683-98. doi:10.1148/rg.323115073

186. Dewan K, Wippold FJ, 2nd, Lieu JE. Enlarged vestibular aqueduct in pediatric sensorineural hearing loss. *Otolaryngol Head Neck Surg*. Apr 2009;140(4):552-8. doi:10.1016/j.otohns.2008.12.035 187. Ralli M, Rolesi R, Anzivino R, Turchetta R, Fetoni AR. Acquired sensorineural hearing loss in children: current research and therapeutic perspectives. *Acta Otorhinolaryngol Ital*. Dec 2017;37(6):500-508. Sordità infantile acquisita: stato dell'arte della ricerca e prospettive terapeutiche. doi:10.14639/0392-100x-1574



188. Hiremath SB, Gautam AA, Sasindran V, Therakathu J, Benjamin G. Cerebrospinal fluid rhinorrhea and otorrhea: A multimodality imaging approach. *Diagn Interv Imaging*. Jan 2019;100(1):3-15. doi:10.1016/j.diii.2018.05.003

189. Patel KM, Almutairi A, Mafee MF. Acute otomastoiditis and its complications: Role of imaging. *Operative Techniques in Otolaryngology-Head and Neck Surgery*. 2014/03/01 2014;25(1):21-28. doi:https://doi.org/10.1016/j.otot.2013.11.004

190. Platzek I, Kitzler HH, Gudziol V, Laniado M, Hahn G. Magnetic resonance imaging in acute mastoiditis. *Acta Radiol Short Rep*. Feb 2014;3(2):2047981614523415. doi:10.1177/2047981614523415

191. Radiology ACo. ACR Appropriateness Criteria[®] ACR-ASNR-SPR Practice Parameter for the Performance of Intracranial Magnetic Resonance Perfusion Imaging. 2022. Updated 2022. Accessed April 26, 2023. https://www.acr.org/-/media/ACR/Files/Practice-Parameters/MR-Perfusion.pdf 192. Suh CH, Kim HS, Jung SC, Choi CG, Kim SJ. Perfusion MRI as a diagnostic biomarker for differentiating glioma from brain metastasis: a systematic review and meta-analysis. *Eur Radiol*. Sep 2018;28(9):3819-3831. doi:10.1007/s00330-018-5335-0

193. Arevalo-Perez J, Peck KK, Young RJ, Holodny AI, Karimi S, Lyo JK. Dynamic Contrast-Enhanced Perfusion MRI and Diffusion-Weighted Imaging in Grading of Gliomas. *J Neuroimaging*. Sep-Oct 2015;25(5):792-8. doi:10.1111/jon.12239

194. Metaweh NAK, Azab AO, El Basmy AAH, Mashhour KN, El Mahdy WM. Contrast-Enhanced Perfusion MR Imaging to Differentiate Between Recurrent/Residual Brain Neoplasms and Radiation Necrosis. *Asian Pac J Cancer Prev*. Apr 25 2018;19(4):941-948. doi:10.22034/apjcp.2018.19.4.941

195. Wang L, Wei L, Wang J, et al. Evaluation of perfusion MRI value for tumor progression assessment after glioma radiotherapy: A systematic review and meta-analysis. *Medicine (Baltimore)*. Dec 24 2020;99(52):e23766. doi:10.1097/md.00000000023766

196. Lawson GR. Controversy: Sedation of children for magnetic resonance imaging. *Arch Dis Child*. Feb 2000;82(2):150-3. doi:10.1136/adc.82.2.150

197. Whitehead MT, Cardenas AM, Corey AS, et al. ACR Appropriateness Criteria[®] Headache. *J Am Coll Radiol*. Nov 2019;16(11s):S364-s377. doi:10.1016/j.jacr.2019.05.030

198. Yeh YC, Fuh JL, Chen SP, Wang SJ. Clinical features, imaging findings and outcomes of headache associated with sexual activity. *Cephalalgia*. Nov 2010;30(11):1329-35.

doi:10.1177/0333102410364675

199. Yuan MK, Lai PH, Chen JY, et al. Detection of subarachnoid hemorrhage at acute and subacute/chronic stages: comparison of four magnetic resonance imaging pulse sequences and computed tomography. *J Chin Med Assoc*. Mar 2005;68(3):131-7. doi:10.1016/s1726-4901(09)70234-5 200. Chen CY, Fuh JL. Evaluating thunderclap headache. *Curr Opin Neurol*. Jun 1 2021;34(3):356-362. doi:10.1097/wco.00000000000917

201. Pegge SAH, Steens SCA, Kunst HPM, Meijer FJA. Pulsatile Tinnitus: Differential Diagnosis and Radiological Work-Up. *Curr Radiol Rep*. 2017;5(1):5. doi:10.1007/s40134-017-0199-7

202. Yew KS. Diagnostic approach to patients with tinnitus. *Am Fam Physician*. Jan 15 2014;89(2):106-13.



203. Wingerchuk DM, Banwell B, Bennett JL, et al. International consensus diagnostic criteria for neuromyelitis optica spectrum disorders. *Neurology*. Jul 14 2015;85(2):177-89.

doi:10.1212/wnl.0000000000001729

204. Kaunzner UW, Gauthier SA. MRI in the assessment and monitoring of multiple sclerosis: an update on best practice. *Ther Adv Neurol Disord*. Jun 2017;10(6):247-261.

doi:10.1177/1756285617708911

205. Radic JAE, Cochrane DD. Choosing Wisely Canada: Pediatric Neurosurgery Recommendations. *Paediatr Child Health*. Sep 2018;23(6):383-387. doi:10.1093/pch/pxy012

206. Shah LM, Salzman KL. Imaging of spinal metastatic disease. *Int J Surg Oncol*. 2011;2011:769753. doi:10.1155/2011/769753

207. Behbehani R. Clinical approach to optic neuropathies. *Clin Ophthalmol*. Sep 2007;1(3):233-46.
208. Margolin E. The swollen optic nerve: an approach to diagnosis and management. *Pract Neurol*. Aug 2019;19(4):302-309. doi:10.1136/practneurol-2018-002057

209. Kaur K, Gurnani B, Devy N. Atypical optic neuritis - a case with a new surprise every visit. *GMS Ophthalmol Cases*. 2020;10:Doc11. doi:10.3205/oc000138

210. Phuljhele S, Kedar S, Saxena R. Approach to optic neuritis: An update. *Indian J Ophthalmol*. Sep 2021;69(9):2266-2276. doi:10.4103/ijo.IJO_3415_20

211. de Graaf P, Göricke S, Rodjan F, et al. Guidelines for imaging retinoblastoma: imaging principles and MRI standardization. *Pediatr Radiol*. Jan 2012;42(1):2-14. doi:10.1007/s00247-011-2201-5 212. Razek AA, Elkhamary S. MRI of retinoblastoma. *Br J Radiol*. Sep 2011;84(1005):775-84. doi:10.1259/bjr/32022497

213. Pakalniskis MG, Berg AD, Policeni BA, et al. The Many Faces of Granulomatosis With Polyangiitis: A Review of the Head and Neck Imaging Manifestations. *AJR Am J Roentgenol*. Dec 2015;205(6):W619-29. doi:10.2214/ajr.14.13864

214. Hughes MA, Frederickson AM, Branstetter BF, Zhu X, Sekula RF, Jr. MRI of the Trigeminal Nerve in Patients With Trigeminal Neuralgia Secondary to Vascular Compression. *AJR Am J Roentgenol*. Mar 2016;206(3):595-600. doi:10.2214/ajr.14.14156

215. Jang YE, Cho EY, Choi HY, Kim SM, Park HY. Diagnostic Neuroimaging in Headache Patients: A Systematic Review and Meta-Analysis. *Psychiatry Investig*. Jun 2019;16(6):407-417. doi:10.30773/pi.2019.04.11

216. Spierings EL. Acute, subacute, and chronic headache. *Otolaryngol Clin North Am*. Dec 2003;36(6):1095-107, vi. doi:10.1016/s0030-6665(03)00128-2

217. Tyagi A. New daily persistent headache. *Ann Indian Acad Neurol*. Aug 2012;15(Suppl 1):S62-5. doi:10.4103/0972-2327.100011

218. Hadjikhani N, Vincent M. Neuroimaging clues of migraine aura. *J Headache Pain*. Apr 3 2019;20(1):32. doi:10.1186/s10194-019-0983-2

219. Chhetri SK, Gow D, Shaunak S, Varma A. Clinical assessment of the sensory ataxias; diagnostic algorithm with illustrative cases. *Pract Neurol*. Aug 2014;14(4):242-51. doi:10.1136/practneurol-2013-000764

220. Foster H, Drummond P, Jandial S, Clinch J, Wood M, Driscoll S. Evaluation of gait disorders in children. BMJ Best Practice. Updated February 23, 2021. Accessed January 23, 2023. https://bestpractice.bmj.com/topics/en-us/709



221. Standford Medicine. Gait Abnormalities. Stanford University. Accessed January 23, 2023. https://stanfordmedicine25.stanford.edu/the25/gait.html

222. Haynes KB, Wimberly RL, VanPelt JM, Jo CH, Riccio AI, Delgado MR. Toe Walking: A Neurological Perspective After Referral From Pediatric Orthopaedic Surgeons. *J Pediatr Orthop*. Mar 2018;38(3):152-156. doi:10.1097/bp0.00000000001115

223. Marshall FJ. Approach to the elderly patient with gait disturbance. *Neurol Clin Pract*. Jun 2012;2(2):103-111. doi:10.1212/CPJ.0b013e31825a7823

224. Pirker W, Katzenschlager R. Gait disorders in adults and the elderly : A clinical guide. *Wien Klin Wochenschr*. Feb 2017;129(3-4):81-95. doi:10.1007/s00508-016-1096-4

225. Sacco RL, Kasner SE, Broderick JP, et al. An updated definition of stroke for the 21st century: a statement for healthcare professionals from the American Heart Association/American Stroke Association. *Stroke*. Jul 2013;44(7):2064-89. doi:10.1161/STR.0b013e318296aeca

226. Kernan WN, Ovbiagele B, Black HR, et al. Guidelines for the prevention of stroke in patients with stroke and transient ischemic attack: a guideline for healthcare professionals from the American Heart Association/American Stroke Association. *Stroke*. Jul 2014;45(7):2160-236.

doi:10.1161/str.00000000000024

227. Easton JD, Saver JL, Albers GW, et al. Definition and evaluation of transient ischemic attack: a scientific statement for healthcare professionals from the American Heart Association/American Stroke Association Stroke Council; Council on Cardiovascular Surgery and Anesthesia; Council on Cardiovascular Radiology and Intervention; Council on Cardiovascular Nursing; and the Interdisciplinary Council on Peripheral Vascular Disease. The American Academy of Neurology affirms the value of this statement as an educational tool for neurologists. *Stroke*. Jun 2009;40(6):2276-93. doi:10.1161/strokeaha.108.192218

228. Hong KS, Yegiaian S, Lee M, Lee J, Saver JL. Declining stroke and vascular event recurrence rates in secondary prevention trials over the past 50 years and consequences for current trial design.

Circulation. May 17 2011;123(19):2111-9. doi:10.1161/circulationaha.109.934786

229. Wintermark M, Sanelli PC, Albers GW, et al. Imaging recommendations for acute stroke and transient ischemic attack patients: A joint statement by the American Society of Neuroradiology, the American College of Radiology, and the Society of NeuroInterventional Surgery. *AJNR Am J Neuroradiol*. Nov-Dec 2013;34(11):E117-27. doi:10.3174/ajnr.A3690

230. Robertson RL, Palasis S, Rivkin MJ, et al. ACR Appropriateness Criteria[®] Cerebrovascular Disease-Child. *J Am Coll Radiol*. May 2020;17(5s):S36-s54. doi:10.1016/j.jacr.2020.01.036

231. Salmela MB, Mortazavi S, Jagadeesan BD, et al. ACR Appropriateness Criteria(®)

Cerebrovascular Disease. *J Am Coll Radiol*. May 2017;14(5s):S34-s61. doi:10.1016/j.jacr.2017.01.051 232. Lee M, Kim MS. Image findings in brain developmental venous anomalies. *J Cerebrovasc Endovasc Neurosurg*. Mar 2012;14(1):37-43. doi:10.7461/jcen.2012.14.1.37

233. Jensen RH, Radojicic A, Yri H. The diagnosis and management of idiopathic intracranial hypertension and the associated headache. *Ther Adv Neurol Disord*. Jul 2016;9(4):317-26. doi:10.1177/1756285616635987

234. Connors JM, Levy JH. Thromboinflammation and the hypercoagulability of COVID-19. *J Thromb Haemost*. Jul 2020;18(7):1559-1561. doi:10.1111/jth.14849



235. Tu TM, Goh C, Tan YK, et al. Cerebral Venous Thrombosis in Patients with COVID-19 Infection: a Case Series and Systematic Review. *J Stroke Cerebrovasc Dis*. Dec 2020;29(12):105379. doi:10.1016/j.jstrokecerebrovasdis.2020.105379

236. Coutinho JM. Cerebral venous thrombosis. *J Thromb Haemost*. Jun 2015;13 Suppl 1:S238-44. doi:10.1111/jth.12945

237. Ferro JM, Canhão P, Aguiar de Sousa D. Cerebral venous thrombosis. *Presse Med*. Dec 2016;45(12 Pt 2):e429-e450. doi:10.1016/j.lpm.2016.10.007

238. Atluri S, Sarathi V, Goel A, Boppana R, Shivaprasad C. Etiological Profile of Galactorrhoea. *Indian J Endocrinol Metab*. Jul-Aug 2018;22(4):489-493. doi:10.4103/ijem.IJEM_89_18

239. Huang W, Molitch ME. Evaluation and management of galactorrhea. *Am Fam Physician*. Jun 1 2012;85(11):1073-80.

240. Melmed S, Casanueva FF, Hoffman AR, et al. Diagnosis and Treatment of Hyperprolactinemia: An Endocrine Society Clinical Practice Guideline. *The Journal of Clinical Endocrinology & Metabolism*. 2011;96(2):273-288. doi:10.1210/jc.2010-1692

241. Kamihara J, Bourdeaut F, Foulkes WD, et al. Retinoblastoma and Neuroblastoma Predisposition and Surveillance. *Clin Cancer Res.* Jul 1 2017;23(13):e98-e106. doi:10.1158/1078-0432.Ccr-17-0652 242. Grasparil AD, Gottumukkala RV, Greer M-LC, Gee MS. Whole-Body MRI Surveillance of Cancer Predisposition Syndromes: Current Best Practice Guidelines for Use, Performance, and Interpretation. *American Journal of Roentgenology*. 2020/10/01 2020;215(4):1002-1011. doi:10.2214/AJR.19.22399 243. Borofsky S, Levy LM. Neurofibromatosis: types 1 and 2. *AJNR Am J Neuroradiol*. Dec 2013;34(12):2250-1. doi:10.3174/ajnr.A3534

244. Rovira À, Wattjes MP, Tintoré M, et al. Evidence-based guidelines: MAGNIMS consensus guidelines on the use of MRI in multiple sclerosis-clinical implementation in the diagnostic process. *Nat Rev Neurol*. Aug 2015;11(8):471-82. doi:10.1038/nrneurol.2015.106

245. Saguil A, Kane S, Farnell E. Multiple sclerosis: a primary care perspective. *Am Fam Physician*. Nov 1 2014;90(9):644-52.

246. Larivière D, Sacre K, Klein I, et al. Extra- and intracranial cerebral vasculitis in giant cell arteritis: an observational study. *Medicine (Baltimore)*. Dec 2014;93(28):e265. doi:10.1097/md.00000000000000265 247. Geyer M, Nilssen E. Evidence-based management of a patient with anosmia. *Clin Otolaryngol*. Oct 2008;33(5):466-9. doi:10.1111/j.1749-4486.2008.01819.x

248. Lechien JR, Chiesa-Estomba CM, De Siati DR, et al. Olfactory and gustatory dysfunctions as a clinical presentation of mild-to-moderate forms of the coronavirus disease (COVID-19): a multicenter European study. *Eur Arch Otorhinolaryngol*. Aug 2020;277(8):2251-2261. doi:10.1007/s00405-020-05965-1

249. Saniasiaya J, Islam MA, Abdullah B. Prevalence of Olfactory Dysfunction in Coronavirus Disease 2019 (COVID-19): A Meta-analysis of 27,492 Patients. *Laryngoscope*. Apr 2021;131(4):865-878. doi:10.1002/lary.29286

250. Smith R, Leonidas JC, Maytal J. The value of head ultrasound in infants with macrocephaly. *Pediatr Radiol*. Mar 1998;28(3):143-6. doi:10.1007/s002470050315

251. Pindrik J, Ye X, Ji BG, Pendleton C, Ahn ES. Anterior fontanelle closure and size in full-term children based on head computed tomography. *Clin Pediatr (Phila)*. Oct 2014;53(12):1149-57. doi:10.1177/0009922814538492



252. Cooper AS, Friedlaender E, Levy SE, et al. The Implications of Brain MRI in Autism Spectrum Disorder. *J Child Neurol*. Dec 2016;31(14):1611-1616. doi:10.1177/0883073816665548

253. Andersen BM, Miranda C, Hatzoglou V, DeAngelis LM, Miller AM. Leptomeningeal metastases in glioma: The Memorial Sloan Kettering Cancer Center experience. *Neurology*. May 21 2019;92(21):e2483-e2491. doi:10.1212/wnl.000000000007529

254. Clarke JL, Perez HR, Jacks LM, Panageas KS, Deangelis LM. Leptomeningeal metastases in the MRI era. *Neurology*. May 4 2010;74(18):1449-54. doi:10.1212/WNL.0b013e3181dc1a69

255. Maillie L, Salgado LR, Lazarev S. A systematic review of craniospinal irradiation for leptomeningeal disease: past, present, and future. *Clin Transl Oncol*. Oct 2021;23(10):2109-2119. doi:10.1007/s12094-021-02615-8

256. Wang N, Bertalan MS, Brastianos PK. Leptomeningeal metastasis from systemic cancer: Review and update on management. *Cancer*. Jan 1 2018;124(1):21-35. doi:10.1002/cncr.30911 257. Ahmed A. MRI features of disseminated 'drop metastases'. *S Afr Med J*. Jul 2008;98(7):522-3.

ADDITIONAL RESOURCES

1. Radmanesh A, Raz E, Zan E, Derman A, Kaminetzky M. Brain Imaging Use and Findings in COVID-19: A Single Academic Center Experience in the Epicenter of Disease in the United States. *AJNR Am J Neuroradiol*. Jul 2020;41(7):1179-1183. doi:10.3174/ajnr.A6610

2. Naelitz B, Shah A, Nowacki AS, et al. Prolactin-to-Testosterone Ratio Predicts Pituitary Abnormalities in Mildly Hyperprolactinemic Men with Symptoms of Hypogonadism. *J Urol*. 2021;205(3):871-878. doi:10.1097/JU.000000000001431



POLICY HISTORY

Date	Summary		
Date May 2023	Summary Updated and reformatted references Updated background section Added: Indeterminate imaging section Follow up of known Rathke cleft cyst If no symptoms, MRI at 1/3/5 years to stability With new neurological symptoms or atypical imaging features Post treatment, yearly for 5 years General Information moved to beginning of guideline with added		
	 statement on clinical indications not addressed in this guideline Added statement regarding further evaluation of indeterminate findings on prior imaging Clarified: 		
	 Abnormal reflexes (<i>pathological, asymmetric, hyperreflexia</i>) New onset headache - Related to activity or event (sexual activity, <i>exertion, Valsalva</i>, position), new or progressively worsening Post concussive syndrome if persistent or disabling symptoms and <i>MBL</i> has not been performed. 		
	 MRI has not been performed Screening for silent cerebral infarcts in early school age children and adults with HbSS sickle cell disease or HbS80 thalassemia Cushing syndrome suspected (high ACTH (>5) with cortisol suppression on low or high dose dexamethasone suppression test) Elevated prolactin after evaluation for another cause - 		
	neuroendocrine signs or symptoms (i.e., headache, galactorrhea, abnormal menses, infertility, or bitemporal hemianopsia) and/or abnormal pituitary hormones (low testosterone /estrogen/ progesterone AND low or normal LH/FSH)		
	 Total testosterone levels persistently borderline around the lower limits of normal range (200-400 ng/dL) with low or normal LH/FSH; AND Low free testosterone and <i>consideration and addressment</i> of reversible functional causes of gonadotropin suppression (e.g., obesity, opioid use, diabetes, steroid use, or comorbid illness) 		
	 Tumor surveillance as per professional society recommendations Note: In the pediatric population, imaging is not indicated in simple febrile seizures or in idiopathic focal or generalized epilepsy with typical features [BECTS, childhood absence epilepsy (CAE), juvenile absence epilepsy (JAE), and juvenile myoclonic epilepsy (JME)] 		



	 6-month repeat scan in patients with MRI disease activity that is not associated with <i>new clinical symptoms on a routine follow-up scan (i.e., Radiographically isolated syndrome)</i> Indications for MR Perfusion Imaging section Brain MRI/Brain MRA - Headache associated with exercise, <i>exertion</i>, <i>Valsalva</i> or sexual activity Deleted: Pediatric seizure indications and combined with adult Anosmia (loss of smell) or dysosmia documented by objective testing that is persistent and of unknown origin (also in combo section)
Мау 2022	Updated and reformatted references Updated background section Combo statements added Reorganized indications Changed visual deficits section added to background Reorganized suspected tumor section Clarified: • Acute headache, sudden onset
	 New onset headache related to activity or event (sexual activity, exertion, position), new or progressively worsening Visual loss in background/removed note Low flow vascular malformations Histiocytic Neoplasms (Erdheim-Chester Disease, Langerhans Cell Histiocytosis, and Rosai-Dorfman Disease) for screening and/or with neurological signs or symptoms Total testosterone levels persistently borderline around the lower limits of normal range (200-400 ng/dL) with low or normal LH/FSH; Low free testosterone and consideration of reversible functional causes of gonadotropin suppression (e.g., obesity, opioid use,
	 diabetes, steroid use or comorbid illness) Follow-up of known CNS cancer (either primary malignant brain tumor or secondary brain metastasis) as per NCCN Tumor monitoring in neurocutaneous syndromes as per tumor type Histiocytic Neoplasms (Erdheim-Chester Disease, Langerhans Cell Histiocytosis, and Rosai-Dorfman Disease) To assess treatment response and surveillance of known brain lesions To demonstrate dissemination in time for diagnosis (every 6-12 months) To establish a new baseline (3-6 months after switching disease



	 PML surveillance - Every 3-4 months, if high risk of PML occurrence; Brain MRI every 3–4 months for up to 12 months, in high-risk patients who switch from natalizumab to other therapeutics Examples of mental status instruments to screen for cognitive impairment For evaluation of new non-Parkinson neurological symptoms Binocular diplopia with concern for intracranial pathology after comprehensive eye evaluation Trigeminal neuralgia or <i>neuropathy</i>, notably with an atypical presentation MRI Brain/MRI Orbit Combo – Optic Neuritis if atypical presentation (bilateral, absence of pain, optic nerve hemorrhages, severe visual impairment, lack of response to steroids, poor recovery, or recurrence MRI Brain/MRI Face/Sinus/Neck Combo- Trigeminal neuralgia or neuropathy with an atypical presentation (for evaluation of the
	extracranial nerve course)
Ad	ded:
	 Abnormal reflexes to neurologic deficit sections
	• 1-time screening for silent cerebral infarcts in school age children and adults with sickle cell disease
	 High stroke risk in sickle cell patients (2 - 16 years of age) with a transcranial doppler velocity > 200
	 Midline dermoid cysts/sinuses with concern for intracranial extension Elevated prolactin in the absence of other cause: ≥ 100, persistently elevated or neuroendocrine signs or symptoms Follow-up of known low grade tumor (WHO I-II) (i.e., meningioma, glioma, astrocytoma, oligodendroglioma)
	 For surveillance as per NCCN If symptomatic, new/changing signs or symptoms or complicating factors
	 6-month repeat scan in patients with MRI disease activity that is not associated with clinical activity on a follow-up scan (MS)
	 Note about pediatric MS imaging – same as adults except Increase frequency of imaging (e.g., every 6 months) in children with highly active disease or in situations where imaging will change management
	Neurosarcoidosis
	 Initial Evaluation:
	 Suspected based on neurological sign/symptoms and lab work (ACE, CSF analysis) OR



	 Known history of sarcoidosis with neurological signs or symptoms
	Follow up of known neurosarcoidosis:
	To assess treatment response
	 Worsening signs or symptoms
•	Tourette syndrome to list of movement disorders in which MRI is not
	indicated
•	Occipital Neuralgia
•	X-linked Adrenoleukodystrophy
	Baseline MRI between 12 and 18 months old
	Second MRI 1 year after baseline
	 MRI every 6 months between 3 and 12 years old
	 Annual MRI after 12 years old
	Congenital/childhood sensorineural hearing loss suspected to be due
	to a structural abnormality (CNVIII, the brain parenchyma, or the
	membranous labyrinth). CT is the preferred imaging modality for the
	osseous anatomy and malformations of the inner.
	Pulsatile tinnitus to combo section (MRI Brain with IAC/MRA
	Head/MRA Neck)
	General Combo statement
	Note: These body regions might be evaluated separately or in
	combination as documented in the clinical notes by physical
	examination findings (e.g., localization to a particular segment of the
	neuroaxis), patient history, and other available information, including
	prior imaging.
•	Combo Brain MRI/MRA:
	 Neurological signs or symptoms in sickle cell patients
	• High stroke risk in sickle cell patients (2 - 16 years of age) with a
	transcranial doppler velocity > 200
•	Brain MRI with IAC/ Brain MRA/Neck MRA (any combination)
	• Pulsatile tinnitus with concern for a suspected arterial vascular
	and/or intracranial etiology
	 Note: MRA and CTA are generally comparable noninvasive
	imaging alternatives each with their own advantages and
	disadvantages. Brain MRI can alternatively be combined with
	Brain CTA/Neck CTA.
•	MRI Brain/MRI Face/Sinus/Neck Combo-
	• Bell's Palsy/hemifacial spams for evaluation of the extracranial
	nerve course -if atypical signs, slow resolution beyond three



	weeks, no improvement at four months, or facial
	twitching/spasms prior to onset
•	MRI Brain/Spine Combo section
	 Drop metastasis from brain or spine
	 Combination studies for MS: These body regions might be
	evaluated separately or in combination as guided by physical
	examination findings (e.g., localization to a particular segment of
	the spinal cord), patient history (e.g., symptom(s), time course,
	and where in the CNS the likely localization(s) is/are), and other
	available information, including prior imaging
Chang	ed:
•	Thunderclap headache with continued concern for underlying
	vascular abnormality after initial negative brain imaging > 6 hours
	after onset (as well as in combo Brain MRI/MRA)
Delete	d:
•	Precocious puberty: and evidence of an accelerated bone age on x-y
•	Patient with history of CNS cancer (either primary or secondary) and a
	recent course of chemotherapy, radiation therapy (to the brain), or
	surgical treatment within the last two (2) years
•	Follow-up of known meningioma section/background



Reviewed / Approved by NIA Clinical Guideline Committee

Disclaimer: National Imaging Associates, Inc. (NIA) authorization policies do not constitute medical advice and are not intended to govern or otherwise influence the practice of medicine. These policies are not meant to supplant your normal procedures, evaluation, diagnosis, treatment and/or care plans for your patients. Your professional judgement must be exercised and followed in all respects with regard to the treatment and care of your patients. These policies apply to all Evolent Health LLC subsidiaries including, but not limited to, National Imaging Associates ("NIA"). The policies constitute only the reimbursement and coverage guidelines of NIA. Coverage for services varies for individual members in accordance with the terms and conditions of applicable Certificates of Coverage, Summary Plan Descriptions, or contracts with governing regulatory agencies. NIA reserves the right to review and update the guidelines at its sole discretion. Notice of such changes, if necessary, shall be provided in accordance with the terms and conditions of provider agreements and any applicable laws or regulations.



*National Imaging Associates, Inc. (NIA) is a subsidiary of Evolent Health LLC. © 1997-2024 National Imaging Associates, Inc., All Rights Reserved.



*National Imaging Associates, Inc.		
Clinical guidelines	Original Date: June 2007	
FUNCTIONAL BRAIN MRI		
CPT Codes: 70554, 70555	Last Revised Date: May 2023	
Guideline Number: NIA_CG_013	Implementation Date: January 2024	

GENERAL INFORMATION

- It is an expectation that all patients receive care/services from a licensed clinician. All appropriate supporting documentation, including recent pertinent office visit notes, laboratory data, and results of any special testing must be provided. If applicable: All prior relevant imaging results and the reason that alternative imaging cannot be performed must be included in the documentation submitted.
- Where a specific clinical indication is not directly addressed in this guideline, medical necessity determination will be made based on widely accepted standard of care criteria. These criteria are supported by evidence-based or peer-reviewed sources such as medical literature, societal guidelines and state/national recommendations.

INDICATIONS FOR FUNCTIONAL BRAIN MRI^{1, 2}

Pre-operative/procedural Evaluation¹

In the following where fMRI may have a significant role in the mapping of a lesion in relation to eloquent cortex (i.e., language, motor, sensory and visual centers) to determine the appropriateness of surgical intervention

- Focal brain lesion (i.e., tumor or vascular malformation) for presurgical planning³⁻⁶
- Pre-operative evaluation for epilepsy surgery^{7, 8}
- Brain tumor for radiation treatment planning^{9, 10}

Post-operative/procedural Evaluation

• Therapeutic follow-up. A documented medical reason must clearly explain the medical necessity for follow up (i.e., evaluation of post-treatment eloquent cortex).

BACKGROUND

Functional MRI (fMRI) of the brain is a non-invasive imaging technique, using radio waves and a strong magnetic field, to image the brain activity of a patient prior to undergoing brain surgery

Page **1** of **7** Functional Brain MRI

*National Imaging Associates, Inc. (NIA) is a subsidiary of Evolent Health LLC. © 2007-2024 National Imaging Associates, Inc., All Rights Reserved. for tumors or epilepsy. It is based on the increase in blood flow to the local vasculature when parts of the brain are activated and helps to determine the location of vital areas of brain function. fMRI images capture blood oxygen levels in parts of the brain that are responsible for perception, cognition, and movement allowing neurosurgeons to operate with less possibility of harming areas that are critical to the patient's quality of life. fMRI is primarily used for presurgical planning, operative risk assessment and therapeutic follow-up.

Task vs Resting-state fMRI

During resting-state fMRI (rs-fMRI), unlike task-based functional MRI, the individual is not required¹¹⁻¹³ to perform any specific task. This is beneficial for patients who have difficulty performing tasks, such as pediatric and certain neurologic or psychiatric patients. This technique has been well-utilized in research, and its clinical use is increasing considerably, especially in presurgical planning (e.g., mapping epileptic foci) and neuropsychiatric diseases. For the above indications, non-tasked based fMRI such as resting state fMRI can also be performed.

fMRI as an Alternative to the Invasive Wada test and Direct Electrical Stimulation – fMRI is considered an alternative to the Wada test and direct electrical stimulation as it is a non-invasive method for location of vital brain areas. The Wada test is used for the pre-operative evaluations of patients with brain tumors and seizures to determine which side of the brain is responsible for vital cognitive functions, e.g., speech and memory. It can assess the surgical risk of damaging the vital areas of the brain. The Wada test is invasive, involving an angiography procedure to guide a catheter to the internal carotid where a barbiturate is injected, putting one hemisphere of the brain to sleep. Direct electrical stimulation mapping is invasive requiring the placement of electrodes in the brain. The electrodes are used to stimulate multiple cortical sites in the planned area of resection to allow the surgeons to identify and mark which areas can be safely resected.^{14, 15}

fMRI and Brain Tumors – fMRI may significantly affect therapeutic planning in patients who have potentially resectable brain tumors. Due to its non-invasiveness, its relatively high spatial resolution, and its pre-operative results, fMRI is used before surgery in the evaluation of patients with brain tumors. fMRI may have a significant role in mapping lesions that are located in close proximity to vital areas of brain function (language, sensory motor, and visual). It can determine the precise spatial relationship between the lesion and adjacent functionally essential parenchyma, allowing removal of as much pathological tissue as possible during resection of brain tumors without compromising essential brain functions. fMRI provides an alternative to other invasive tests, such as the Wada test and direct electrical stimulation.¹⁶

fMRI and Seizures – Brain fMRI can influence the diagnostic and therapeutic decisions of the seizure team, thereby affecting the surgical approach and outcomes. Brain surgery is often the treatment for patients with refractory epilepsy, especially patients with a single seizure focus. fMRI can be used to image and localize abnormal brain function in patients with seizures. fMRI

Page **2** of **7** Functional Brain MRI



can help determine brain functions (language, sensory motor, and visual) of areas bordering the lesion, resulting in better outcomes with less neurologic deficit.⁸

fMRI is increasingly being used to evaluate candidates for surgical treatment of intractable epilepsy (Phase 1 evaluation) and can aid in surgical decision-making. It can 1) help to improve functional outcome by enabling surgery that spares functional cortex, 2) guide surgical intervention by revealing when reorganization of function has occurred, and 3) show when abnormal cortex is also functionally active, and hence that surgery may not be the best option^{17, 18}.



REFERENCES

1. American College of Radiology, American Society of Neuroradiology, Society for Pediatric Radiology. ACR–ASNR–SPR practice parameter for the performance of functional magnetic resonance imaging (fMRI) of the brain. American College of Radiology. Updated 2022. Accessed January 29, 2023. https://www.acr.org/-/media/ACR/Files/Practice-Parameters/fmr-brain.pdf

2. Kumar VA, Heiba IM, Prabhu SS, et al. The role of resting-state functional MRI for clinical preoperative language mapping. *Cancer Imaging*. Jul 11 2020;20(1):47. doi:10.1186/s40644-020-00327-w

3. Jiao Y, Lin F, Wu J, et al. Brain Arteriovenous Malformations Located in Language Area: Surgical Outcomes and Risk Factors for Postoperative Language Deficits. *World Neurosurg*. Sep 2017;105:478-491. doi:10.1016/j.wneu.2017.05.159

4. Silva MA, See AP, Essayed WI, Golby AJ, Tie Y. Challenges and techniques for presurgical brain mapping with functional MRI. *Neuroimage Clin.* 2018;17:794-803. doi:10.1016/j.nicl.2017.12.008

5. Stancanello J, Cavedon C, Francescon P, et al. BOLD fMRI integration into radiosurgery treatment planning of cerebral vascular malformations. *Med Phys*. Apr 2007;34(4):1176-84. doi:10.1118/1.2710326

6. Vysotski S, Madura C, Swan B, et al. Preoperative FMRI Associated with Decreased Mortality and Morbidity in Brain Tumor Patients. *Interdiscip Neurosurg*. Sep 2018;13:40-45. doi:10.1016/j.inat.2018.02.001

7. Benjamin CFA, Dhingra I, Li AX, et al. Presurgical language fMRI: Technical practices in epilepsy surgical planning. *Hum Brain Mapp*. Oct 2018;39(10):4032-4042. doi:10.1002/hbm.24229

8. Janecek JK, Swanson SJ, Sabsevitz DS, et al. Language lateralization by fMRI and Wada testing in 229 patients with epilepsy: rates and predictors of discordance. *Epilepsia*. Feb 2013;54(2):314-22. doi:10.1111/epi.12068

9. Kovács A, Tóth L, Glavák C, et al. Integrating functional MRI information into conventional 3D radiotherapy planning of CNS tumors. Is it worth it? *J Neurooncol*. Dec 2011;105(3):629-37. doi:10.1007/s11060-011-0633-2

10. Wang M, Ma H, Wang X, et al. Integration of BOLD-fMRI and DTI into radiation treatment planning for high-grade gliomas located near the primary motor cortexes and corticospinal tracts. *Radiat Oncol*. Mar 8 2015;10:64. doi:10.1186/s13014-015-0364-1

11. Lv H, Wang Z, Tong E, et al. Resting-State Functional MRI: Everything That Nonexperts Have Always Wanted to Know. *AJNR Am J Neuroradiol*. Aug 2018;39(8):1390-1399. doi:10.3174/ajnr.A5527

12. J. K, A. G, L. T, K. T, S. F, R. G. National medicare trends in the utilization of fMRI. *Neuroscience Informatics*. March 2022 2022;2(1):100031.

13. Lee MH, Smyser CD, Shimony JS. Resting-state fMRI: a review of methods and clinical applications. *AJNR Am J Neuroradiol*. Oct 2013;34(10):1866-72. doi:10.3174/ajnr.A3263

14. Binder JR. Functional MRI is a valid noninvasive alternative to Wada testing. *Epilepsy Behav*. Feb 2011;20(2):214-22. doi:10.1016/j.yebeh.2010.08.004



15. Bizzi A, Blasi V, Falini A, et al. Presurgical functional MR imaging of language and motor functions: validation with intraoperative electrocortical mapping. *Radiology*. Aug 2008;248(2):579-89. doi:10.1148/radiol.2482071214

16. Petrella JR, Shah LM, Harris KM, et al. Preoperative functional MR imaging localization of language and motor areas: effect on therapeutic decision making in patients with potentially resectable brain tumors. *Radiology*. Sep 2006;240(3):793-802. doi:10.1148/radiol.2403051153 17. Liégeois F, Cross JH, Gadian DG, Connelly A. Role of fMRI in the decision-making process: epilepsy surgery for children. *J Magn Reson Imaging*. Jun 2006;23(6):933-40. doi:10.1002/jmri.20586

18. Vakharia VN, Duncan JS, Witt J-A, Elger CE, Staba R, Engel Jr J. Getting the best outcomes from epilepsy surgery. *Annals of Neurology*. 2018;83(4):676-690. doi:https://doi.org/10.1002/ana.25205



POLICY HISTORY

Date	Summary
May 2023	Updated background and references
	Added - to determine the appropriateness of surgical intervention
	 Background section regarding non-task-based fMRI
	General Information moved to beginning of guideline with added
	statement on clinical indications not addressed in this guideline
May 2022	Updated background and references

Page **6** of **7** Functional Brain MRI



Reviewed / Approved by NIA Clinical Guideline Committee

Disclaimer: National Imaging Associates, Inc. (NIA) authorization policies do not constitute medical advice and are not intended to govern or otherwise influence the practice of medicine. These policies are not meant to supplant your normal procedures, evaluation, diagnosis, treatment and/or care plans for your patients. Your professional judgement must be exercised and followed in all respects with regard to the treatment and care of your patients. These policies apply to all Evolent Health LLC subsidiaries including, but not limited to, National Imaging Associates ("NIA"). The policies constitute only the reimbursement and coverage guidelines of NIA. Coverage for services varies for individual members in accordance with the terms and conditions of applicable Certificates of Coverage, Summary Plan Descriptions, or contracts with governing regulatory agencies. NIA reserves the right to review and update the guidelines at its sole discretion. Notice of such changes, if necessary, shall be provided in accordance with the terms and conditions of provider agreements and any applicable laws or regulations.



*National Imaging Associates, Inc.		
Clinical guidelines Original Date: September 1997		
CHEST (Thorax) CT		
CPT Codes: 71250, 71260, 71270, 71271	Last Revised Date: May 2023	
Guideline Number: NIA_CG_020	Implementation Date: January 2024	

GENERAL INFORMATION

- It is an expectation that all patients receive care/services from a licensed clinician. All appropriate supporting documentation, including recent pertinent office visit notes, laboratory data, and results of any special testing must be provided. If applicable: All prior relevant imaging results and the reason that alternative imaging cannot be performed must be included in the documentation submitted.
- Where a specific clinical indication is not directly addressed in this guideline, medical necessity determination will be made based on widely accepted standard of care criteria. These criteria are supported by evidence-based or peer-reviewed sources such as medical literature, societal guidelines and state/national recommendations.

This Chest CT Guideline covers CPT codes 71250 (CT chest without contrast), CT chest with contrast (71260), CT chest without and with contrast (71270) and Low dose CT scan (LDCT) for lung cancer screening (71271). When the case is listed as CT chest in BBI and the clinical scenario or request for LDCT in the office notes meets appropriate use criteria for a LDCT, the LDCT is approvable due to these overlapping CPT codes. Reprocessing of the case to a separate LDCT request is not required.

INDICATIONS FOR CHEST CT

For Annual Lung Cancer Screening

The use of low-dose, non-contrast spiral (helical) multi-detector CT imaging as an annual screening technique for lung cancer is considered **medically necessary ONLY** when used to screen for lung cancer for certain high-risk **asymptomatic** individuals when **ALL** of the following criteria are met¹:

Group 1:

- Individual is between 50-80 years of age*; AND
- There is at least a 20 pack-year history of cigarette** smoking; AND
- If the individual is a former smoker, that individual had quit smoking within the previous 15 years.

Page **1** of **19** Chest (Thorax) CT *May approve for individuals over the age limit if the individual is a candidate for and willing to undergo curative treatment

** Annual screening refers to the use of <u>cigarettes</u> only; does not take other forms of smoking into the calculation (i.e., vaping, pipe, cigar, marijuana)

Group 2:

Yearly Low-Dose CT surveillance after completion of definitive treatment of non-small cell lung cancer as per these parameters:

- Stage I-II (treated with surgery +/- chemotherapy) starts at year 2-3 of surveillance
- Stage I-II (treated primarily with radiation) or stage III-IV with all sites treated with definitive intent starts at year 5 of surveillance

Nodule on Initial LDCT²

- If multiple nodules, the largest and type is used for decision
- Follow-up with LDCT as per Lung-Rads criteria^{3, 4} (<u>Table 1</u>)



Table 1: Lung-RADS[®] Assessment Categories⁵

Category Descriptor	Lung- RADS Score	Findings	Management
Incomplete	Incomplete O Prior chest CT examination(s) being located for comparison Part or all of lungs cannot be evaluated		Additional lung cancer screening CT images and/or comparison to prior chest CT examinations is needed
Negative No nodules and definitely benign nodules	1	No lung nodules Nodule(s) with specific calcifications: complete, central, popcorn, concentric rings and fat containing nodules	
Benign Appearance or Behavior Nodules with a very low likelihood of becoming a clinically active cancer due to size or lack of growth	ancer ck of 2 2 1 2 2 2 3 1 2 2 3 1 2 2 3 1 2 2 3 1 2 2 3 1 2 2 3 2 2 2 2 2 2 2 2 2 2 2 2 2		Continue annual screening with LDCT in 12 months
Probably Benign Probably benign finding(s) - short term follow up suggested; includes nodules with a low likelihood of becoming a clinically active cancer	3	months Solid nodule(s): ≥ 6 to < 8 mm (≥ 113 to < 268 mm³) at baseline OR	6 month LDCT
Suspicious Findings for which additional diagnostic testing is recommended	Solid nodule(s): ≥ 8 to < 15 mm (≥ 268 to < 1767 mm ³) at baseline OR growing < 8 mm (< 268 mm ³) OR new 6 to < 8 mm (113 to < 268 mm ³) Part solid nodule(s):		3 month LDCT; PET/CT may be used when there is a ≥ 8 mm (≥ 268 mm ³) solid component
Very Suspicious Findings for which edditional diagnostic testing and/or tissue	48	Endobronchial nodule Solid nodule(s) ≥ 15 mm (≥ 1767 mm ³) OR new or growing, and ≥ 8 mm (≥ 268 mm ³) Part solid nodule(s) with: a solid component ≥ 8 mm (≥ 268 mm ³) OR a new or growing ≥ 4 mm (≥ 34 mm ³) solid component	Chest CT with or without contrast, PET/CT and/or tissue sampling depending on the *probability of malignancy and comorbidities. PET/CT may be used when there is a ≥ 8 mm (≥ 268 mm ³) solid component. For new large nodules that
sampling is recommended	48	Category 3 or 4 nodules with additional features or imaging findings that increases the suspicion of malignancy	develop on an annual repeat screening CT, a 1 month LDC1 may be recommended to address potentially infectious or inflammatory conditions
Other Clinically Significant or Potentially Clinically Significant Findings (non lung cancer)	S	Modifier - may add on to category 0-4 coding	As appropriate to the specific finding



*National Imaging Associates, Inc. (NIA) is a subsidiary of Evolent Health LLC. © 1997-2024 National Imaging Associates, Inc., All Rights Reserved.

Incidental Lung Nodules⁶

- Incidental pulmonary nodules detected on a non-screening (regular) Chest CT Age ≥ 35 years old – use Table 2: <u>Fleischner</u> table
 - Excludes
 - Lung cancer screening (see <u>lung cancer screening/LDCT</u> guidelines)
 - History of cancer (imaging follow-up for surveillance is 3 months to detect interval nodule growth)
 - Immunosuppression (may require a shorter follow-up, such as 1 month, if suspicion of fulminant infection)

Note: These should not be ordered as Low Dose CT

- Incidental pulmonary nodules on non-chest CT (such as a shoulder CT or abdomen CT)
 - Nodules > 8mm or those with very suspicious features need further Chest CT as early as possible
 - Nodules ≤ 8mm should follow the Fleischner table

Incidental pulmonary nodules on X-rays including portions of the chest (i.e., chest, ribs, shoulder, abdomen) that are indeterminate (not typical of granulomatous disease) as noted by the radiologist. No time delay between the x-ray and the subsequent Chest CT needed.



Table 2: 2017 Fleischner Society Guidelines for Management of Incidentally Detected Pulmonary Nodules⁷

		Size		
Nodule Type	<6 mm (<100 mm ³)	6–8 mm (100–250 mm ³)	>8 mm (>250 mm³)	Comments
Single				
Low risk [†]	No routine follow-up	CT at 6–12 months, then consider CT at 18–24 months	Consider CT at 3 months, PET/CT, or tissue sampling	Nodules <6 mm do not require routine follow-up ir low-risk patients (recommendation 1A).
High risk†	Optional CT at 12 months	CT at 6–12 months, then CT at 18–24 months	Consider CT at 3 months, PET/CT, or tissue sampling	Certain patients at high risk with suspicious nodule morphology, upper lobe location, or both may warrant 12-month follow-up (recommendation 1A).
Multiple				
Low risk [†]	No routine follow-up	CT at 3–6 months, then consider CT at 18–24 months	CT at 3–6 months, then consider CT at 18–24 months	Use most suspicious nodule as guide to management. Follow-up intervals may vary according to size and risk (recommendation 2A)
High risk⁺	Optional CT at 12 months	CT at 3–6 months, then at 18–24 months	CT at 3–6 months, then at 18–24 months	Use most suspicious nodule as guide to management. Follow-up intervals may vary according to size and risk (recommendation 2A)
B: Subsolid Nod	ules*			
		Size		
Nodule Type	<6 mm (<100 mm ³)	≥6 mm (>100 mm ³)		Comments
Single Ground glass	No routine follow-up	CT at 6–12 months to confirm persistence, then CT every 2 years until 5 years		In certain suspicious nodules < 6 mm, consider follow-up at 2 and 4 years. If solid component(s) or growth develops, consider resection. (Recommendations 3A and 4A).
Part solid	No routine follow-up	CT at 3–6 months to confirm persistence. If unchanged and solid component remains <6 mm, annual CT should be performed for 5 years.		In practice, part-solid nodules cannot be defined as such until ≥6 mm, and nodules <6 mm do not usually require follow-up. Persistent part-solid nodules with solid components ≥6 mm should be considered highly suspicious (recommendations 4A-4C)
Multiple	CT at 3–6 months. If stable, consider CT at 2 and 4 years.	CT at 3–6 months. Subsequent management based on the most suspicious nodule(s).		Multiple <6 mm pure ground-glass nodules are usually benign, but consider follow-up in selected patients at high risk at 2 and 4 years (recommendation 5A).

Known Cancer⁸⁻¹⁰

- Cancer staging (includes unknown primary)
- Cancer restaging
- Suspicious signs or symptoms of recurrence
- Suspected cancer based on prior imaging¹¹
- In a patient undergoing active treatment within the past year or as per surveillance imaging guidance for that cancer

Chest Mass (non-lung parenchymal)¹²

Page **5** of **19** Chest (Thorax) CT



- Mass or lesion, including lymphadenopathy, after inconclusive initial imaging; can allow one follow-up to ensure stability/benignity (additional follow up may be approved as needed if a bothersome change in the findings or symptoms persist post treatment)
- Thymoma screening in Myasthenia Gravis patients¹³

Known or Suspected Interstitial Lung Disease (often requested as high resolution CT) after initial chest x-ray excludes a more acute disease as the etiology for the concern, if clinically appropriate (if no concern for acute process recent CXR is not an absolute requirement)

- Based on restrictive pattern pulmonary function test
- In patients with known collagen vascular disease in whom ILD is suspected
- With signs or symptoms unresponsive to treatment such as:
 - o Shortness of breath
 - o Persistent dyspnea
 - o Persistent cough
- Monitoring treatment response of known interstitial lung disease
- Guidance in selection of the most appropriate site for biopsy of diffuse lung disease¹⁴

Chronic Cough (> 8 weeks) and chest x-ray completed¹⁵

- After evaluation for other causes and failed treatment for those diagnosed with:
 - o Asthma
 - Gastroesophageal Reflux Disease
 - o Discontinuation of ACE inhibitors
 - o Postnasal drip
- Clinical concern for bronchiectasis

Tuberculosis (TB)¹⁶

• Known or suspected tuberculosis and initial chest x-ray done

Infection Follow-up Imaging

- Abscess, empyema, or pleural effusions on chest x-ray¹⁷
- For evaluation of non-resolving pneumonia or inflammatory disease documented by **at least two** imaging studies:
 - Unimproved with 4 weeks of antibiotic treatment; OR
 - Unresolved at 8 weeks^{18, 19}

Pneumothorax on Chest X-ray²⁰

Vocal Cord Paralysis on Endoscopic Exam²¹

• Neck and Chest CT is an approvable combo



Page **6** of **19** Chest (Thorax) CT

Granulomatosis with Polyangiitis (Wegener's Granulomatosis)²²

Vascular Disease

- CT chest is NOT the preferred study for vascular disease, CTA should be considered. See Chest CTA guideline.
- Chest CT can be used to detect and follow-up thoracic aortic aneurysms. See Background section.

Suspected Pulmonary Embolism (PE)²³

• Chest CT NOT approvable for PE; should be CTA

Congenital Malformations

- Thoracic malformation on chest x-ray²⁴
- Congenital Heart Disease with pulmonary hypertension²⁵

Hemoptysis after x-ray completed^{26, 27}

Pre-operative/procedural evaluation

- Pre-operative evaluation for a planned surgery or procedure
- Pre-operative evaluation for Electromagnetic Navigation Bronchoscopy²⁸ (this is a nondiagnostic CT)

Post-operative/procedural evaluation

• Post-surgical follow-up when records document medical reason requiring additional imaging

Lung Transplant imaging²⁹

- All potential lung transplant recipients undergo pretransplant chest CT to delineate the extent of disease, assist in surgical planning, and possible contraindications
- CT is not routinely performed for donor evaluation
- Surveillance imaging varies in frequency and modality among various transplant centers, as there is no universal protocol. (A typical protocol may include surveillance CXR in the first year, spaced out monthly and then to every 3 months until 1 year after transplant. Surveillance Chest CT is then done annually.)
- Clinical concerns for complication at any time after transplant (while initial imaging typically begins with CXR, because many of the complications following transplant do not have classic XR findings, imaging can begin with CT)

Transplants

Page **7** of **19** Chest (Thorax) CT



- Prior to solid organ transplantation
- For initial workup prior to Bone Marrow Transplant (BMT) (along with CT Abdomen and Pelvis³⁰, CT Sinus and Brain MRI)³¹).

Chest Wall

- Pain (after initial evaluation with chest x-ray and/or rib films)³²
- History of known or suspected cancer
- Signs and symptoms of infection, such as: fever, elevated inflammatory markers, known infection at other sites
- Suspected chest wall injuries (including musculotendinous, costochondral cartilage, sternoclavicular joint, and manubriosternal joint injuries), when imaging will potentially alter management
- Malformations (such as pectus excavatum, pectus carinatum, scoliosis) in patients with cardiorespiratory symptoms for whom treatment is being considered
- Mass or lesion after inconclusive initial imaging ((MRI preferred over chest CT for chest wall mass)

Chest CT and COVID-19 (Coronavirus)

- Acute COVID
 - Imaging is indicated in a patient with COVID-19 and worsening respiratory status after chest X ray is shown to be insufficient for management or has indeterminant findings. (Imaging is NOT indicated in patients with Covid who have mild clinical features unless they are at risk for disease progression)
- Long (Chronic) COVID
 - Prior history of Covid with hypoxia or impaired lung function of follow-up³³
 - Restricted diffusion on Pulmonary Function Test (would need a HRCT High Resolution CT)
 - Low oxygen saturation and a Chest x-ray was done
 - Known fibrosis with continued symptoms

Pulmonary Hypertension³⁴

Pulmonary artery diameter/ascending aortic diameter \geq 1 measured on Chest CT can be used as a reliable method for early diagnosis of PH

Miscellaneous

- When clinical or laboratory findings remain unexplained after negative CXR and initial work up appropriate to the findings fail to determine their etiology, yet chest pathology remains as possible cause such as
 - Weight loss when initial workup and abdomen/pelvis CT/MR fail to identify the cause for weight loss can Chest CT be approved. If CXR suggests a malignancy



and/or source of weight loss, then Chest CT would be approvable on the basis of abnormal CXR

- For confirmed gestational trophoblastic disease when HCG fails to decline appropriately following surgery³⁵
- Multiple Endocrine Neoplasia type 1 (MEN1) every 1-3 years (chest CT or MRI also approvable for this syndrome at same interval)³⁶

Other Indications

Further evaluation of indeterminate findings on prior imaging (unless follow up is otherwise specified within the guideline):

- For initial evaluation of an inconclusive finding on a prior imaging report that requires further clarification
- One follow-up exam of a prior indeterminate MR/CT finding to ensure no suspicious interval change has occurred. (No further surveillance unless specified as highly suspicious or change was found on last follow-up exam.)

Combination of studies with Chest CT

- Abdomen CT/Pelvis CT/Chest CT/Neck MRI/Neck CT with MUGA known tumor/cancer for initial staging or evaluation before starting chemotherapy or radiation treatment
- Neck and Chest CT Neck and Chest CT is an approvable combo with vocal cord paralysis and concern for recurrent laryngeal nerve lesion

BACKGROUND

Computed tomography (CT) scans provide greater clarity than regular x-rays and are used to further examine abnormalities found on chest x-rays. They may be used for detection and evaluation of various disease and conditions in the chest, e.g., tumor, inflammatory disease, vascular disease, congenital abnormalities, trauma, and symptoms such as hemoptysis.

OVERVIEW

LDCT for Lung Cancer Screening - Screening should be discontinued once a person has not smoked for 15 years or develops a health problem that substantially limits life expectancy or the ability or willingness to have curative lung surgery.

CT and Aneurysm

- Initial evaluation of aneurysm³⁷⁻³⁹
 - o Echocardiogram shows aneurysm
 - Echocardiogram inconclusive of proximal aorta and first-degree relative with thoracic aneurysm

Page **9** of **19** Chest (Thorax) CT



- o Chest x-ray shows possible aneurysm
- Follow-up after established Thoracic Aneurysm (above these sizes surgery is usually recommended)³⁷⁻³⁹
 - o Aortic Root or Ascending Aorta
 - 3.5 to 4.5 Annual
 - 4.5 to 5.4 Every 6 months
 - o Genetically mediated (Marfan syndrome, Aortic Root or Ascending Aorta)
 - 3.5 to 4.0 Annual
 - 4.0 to 5.0 Every 6 months
 - o Descending Aorta
 - 4.0 to 5.0 Annual
 - 5.0 to 6.0 Every 6 months

CT and Interstitial Lung Disease⁴⁰ – Radiography of the chest is usually appropriate for the initial imaging of patients who undergo screening and surveillance for lung disease when occupational exposure is present.

Costochondritis⁴¹ – If physical exam findings are suggestive of costochondritis but the pain is persistent despite conservative care, it should be kept in mind that costochondritis can be recurrent and persistent. It is associated with fibromyalgia. Chest CT should be considered if the findings are not consistent with typical costochondritis, such as fever or elevated inflammatory markers, suggestive of infection or a suspicion of cancer based on history or current findings.

CT for Management of Hemoptysis^{26, 27} – High-resolution CT (HRCT) is useful for estimating the severity of hemoptysis, localizing the bleeding site and determining the cause of the bleeding. Its results can be related to the severity of bleeding. The volume of expectorated blood and the amount of blood that may be retained within the lungs without being coughed up are important. HRCT is a way to evaluate the amount of bleeding and its severity. It may also help in the localization of bleeding sites and help in detecting the cause of bleeding.

CT and Solitary Pulmonary Nodules – Solitary Pulmonary nodules are abnormalities that are solid, semisolid and non-solid; another term to describe a nodule is focal opacity. CT makes it possible to find smaller nodules and contrast-enhanced CT is used to differentiate benign from malignant pulmonary modules. When a nodule is increasing in size or has spiculated margins or mixed solid and ground-glass attenuation, malignancy should be expected. Patients who have pulmonary nodules and who are immunocompromised may be subject to inflammatory processes.

CT and Empyema – Contrast-enhanced CT used in the evaluation of the chest wall may detect pleural effusion and differentiate a peripheral pulmonary abscess from a thoracic empyema. CT may also detect pleural space infections and help in the diagnosis and staging of thoracic empyema.

Page **10** of **19** Chest (Thorax) CT



CT and Rib fractures⁴² – Chest CT may be useful for characterizing a pathologic fracture, and some features may be helpful in differentiating a primary malignant tumor of bone from metastasis. CT may also be helpful to search for a primary malignancy in patients with a suspected pathologic fracture; however, there is no strong indication that CT serves a significant use as the initial imaging modality to detect pathologic rib fractures.

CT and Occupational Lung Disease⁴⁰ – The chest radiograph and CT are complementary in the initial workup of suspected occupational lung disease. When patients with occupational exposures present with respiratory symptoms, chest radiography serves as the primary function of excluding alternative diagnoses, such as infectious pneumonia or pulmonary edema, with HRCT findings offering the best characterization of lung disease.

CT and Tuberculosis – "The chest radiograph is usually the first study performed in patients suspected of having TB. Although frontal and lateral radiographs are often performed in this setting, it has been shown that the lateral radiograph does not improve the detection of findings related to TB. In those with signs or symptoms of disease, the radiographic pattern of upper-lobe or superior-segment lower-lobe fibrocavitary disease in the appropriate clinical setting is sufficient to warrant respiratory isolation and sputum culture for definitive diagnosis. Using radiographs in combination with clinical evaluation results in a high sensitivity for the diagnosis but a relatively low specificity for both latent and active TB. In addition, radiographs may reveal ancillary findings of TB such as pleural effusion or spondylitis. For immunocompromised hosts, particularly those with a low CD4 count, computed tomography (CT) should be considered."⁴³ CT may be of value in the severely immunocompromised patient with a normal or near-normal radiograph by revealing abnormal lymph nodes or subtle parenchymal disease. Finally, CT may also have a role in identifying patients with latent TB who will be at risk for reactivation disease.

CT and Superior Vena Cava (SVC) Syndrome – SVC is associated with cancer, e.g., lung, breast and mediastinal neoplasms. These malignant diseases cause invasion of the venous intima or an extrinsic mass effect. Adenocarcinoma of the lung is the most common cause of SVC. SVC is a clinical diagnosis with typical symptoms of shortness of breath along with facial and upper extremity edema. Computed tomography (CT), often the most readily available technology, may be used as confirmation and may provide information including possible causes.

CT and Family History of Lung Cancer⁴⁴ – Family history is equally important. Individuals with a family history of lung cancer among first-degree relatives have been consistently shown to have a two-fold higher risk of developing lung cancer themselves. Those with multiple affected family members diagnosed at younger age appear to be at greater risk.

CT and COVID-19 – Chest CT is **not** recommended as a screening test for COVID-19 or as a firstline test to diagnose COVID-19 due to its poor sensitivity and specificity.^{45, 46} It is only needed when expected to guide clinical management, such as for patients with moderate to severe disease who show lack of respiratory improvement, unexplained deterioration, or worsening

Page **11** of **19** Chest (Thorax) CT



gas exchange. In patients with associated co-morbidities (age >65 yr., diabetes, hypertension, obesity, cardiovascular disease, chronic respiratory disease, immune compromise, etc.), CT may be useful in these patients when they have mild symptoms and a normal or indeterminant CXR but have an oxygen saturation <93% at rest on room air or who de-saturate on a 6-minute walk test. In an acute setting, CT can assist in the determining the need for hospitalization. In subacute and chronic settings, it can help predict which patients are likely to have residual pulmonary involvement. CT can also help rule out lung fibrosis in patients recovered from COVID-19 infection that present with hypoxia/impaired lung function on follow up.^{47, 48}

Fever of Unknown Origin

Initial work up prior to CT would include a comprehensive history, repeated physical exam, complete blood count with differential, three sets of blood cultures, chest x-ray, complete metabolic panel, urinalysis, ESR, ANA, RA, CMV IgM antibodies, virus detection in blood, heterophile antibody test, tuberculin test, and HIV antibody test.61 Lastly, with a negative CXR, only when initial workup and abdomen/pelvis CT/MR fail to identify the cause for fever can Chest CT be approved. If CXR suggests a malignancy and/or source of fever, then Chest CT would be approved.

Suspected paraneoplastic syndromes with no established cancer diagnosis: laboratory evaluation and imaging

The laboratory evaluation for paraneoplastic syndrome is complex. If the appropriate lab test results are suspicious for malignancy, imaging is indicated. For SIADH (hyponatremia + increased urine osmolality), there is a high association with small cell lung cancer, therefore imaging typically starts with chest CT. If other symptoms suggest a different diagnosis other than small cell lung cancer, different imaging studies may be reasonable.

For hypercalcemia (high serum calcium, low-normal PTH, high PTHrP) it is reasonable to start with bone imaging followed by a more directed evaluation such as mammogram, chest, abdomen and pelvis imaging as appropriate.

For Cushing syndrome (hypokalemia, normal-high midnight serum ACTH NOT suppressed with dexamethasone) abdominal and chest imaging is reasonable. If dexamethasone suppression test DOES suppress ACTH, pituitary MRI is reasonable.

For hypoglycemia, labs drawn during a period of hypoglycemia (glucose < 55, typically a 72 hour fast) (insulin level, C-peptide and IGF-2:IGF-1 ratio) should be done to evaluate for an insulinoma. An elevated insulin level, elevated C-peptide and/or normal IGF-2:IGF-1 ratio warrant CT or MRI abdomen to look for insulinoma. A low insulin, low C-peptide and/or elevated IGF-2:IGF-1 ratio warrant chest and abdominal imaging.

Page **12** of **19** Chest (Thorax) CT When a paraneoplastic neurologic syndrome is suspected, nuclear and cytoplasmic antibody panels are often ordered to further identify specific tumor types. Results are needed prior to imaging. Because these tests are highly specific, if an antibody highly associated with a specific cancer is positive, then further imaging for that cancer is reasonable. For example, anti-Hu has a high association with SCLC and chest CT would be reasonable. Anti-MA2 has a high association with testicular cancer and testicular ultrasound would be a reasonable next step.

Weight loss definitions and initial evaluation – Unintentional weight loss is considered clinically significant if the amount of weight lost over 12 months is \geq 5%. Older age and higher percentage of weight loss correlate with higher likelihood of malignancy. A targeted evaluation is recommended when there are signs or symptoms suggestive of a specific source. For example, when there is clinically significant weight loss with abdominal pain that prompts an evaluation for an abdominal source of the weight loss; CXR and labs such as TSH would not be needed prior to abdominal imaging. Conversely a smoker with a cough and weight loss would not start with abdominal imaging, a chest x-ray (CXR) would be the first test to start with. When there is no suspected diagnosis, initial evaluation includes CXR, age-appropriate cancer screening (such as colonoscopy and mammography) and labs (including CBC, CMP, HbA1C, TSH, stool hemoccult, ESR/CRP, HIV, Hepatitis C). If this initial evaluation fails to identify a cause of weight loss, then the patient is monitored and if progressive weight loss is seen on subsequent visits/weights, then CT Abdomen/Pelvis is reasonable (MRI if there is a contraindication to CT such as contrast allergy or impaired renal function). Lastly, with a negative CXR, only when initial workup and abdomen/pelvis CT/MR fail to identify the cause for weight loss can Chest CT be approved. If CXR suggests a malignancy and/or source of weight loss, then Chest CT would be approved.

REFERENCES

1. Final Recommendation Statement Lung Cancer: Screening U.S. Preventive Services Task Force (USPSTF). Updated March 9, 2021. Accessed November 20, 2022.

https://uspreventiveservicestaskforce.org/uspstf/recommendation/lung-cancer-screening 2. Wood DE, Eapen GA, Ettinger DS, et al. Lung cancer screening. *J Natl Compr Canc Netw*. Feb 2012;10(2):240-65. doi:10.6004/jnccn.2012.0022

3. McKee BJ, Regis SM, McKee AB, Flacke S, Wald C. Performance of ACR Lung-RADS in a clinical CT lung screening program. *J Am Coll Radiol*. Mar 2015;12(3):273-6.

doi:10.1016/j.jacr.2014.08.004

4. Pinsky PF, Gierada DS, Black W, et al. Performance of Lung-RADS in the National Lung Screening Trial: a retrospective assessment. *Ann Intern Med*. Apr 7 2015;162(7):485-91. doi:10.7326/m14-2086

5. Lung-RADS[®] Version 1.1. American College of Radiology (ACR). Updated 2019. Accessed November 20, 2022. https://www.acr.org/-/media/ACR/Files/RADS/Lung-RADS/LungRADSAssessmentCategoriesv1-1.pdf

6. Bueno J, Landeras L, Chung JH. Updated Fleischner Society Guidelines for Managing Incidental Pulmonary Nodules: Common Questions and Challenging Scenarios. *Radiographics*. Sep-Oct 2018;38(5):1337-1350. doi:10.1148/rg.2018180017

7. MacMahon H, Naidich DP, Goo JM, et al. Guidelines for Management of Incidental Pulmonary Nodules Detected on CT Images: From the Fleischner Society 2017. *Radiology*. 2017;284(1):228-243. doi:10.1148/radiol.2017161659

8. Carter BW, Lichtenberger JP, 3rd, Benveniste MK, et al. Revisions to the TNM Staging of Lung Cancer: Rationale, Significance, and Clinical Application. *Radiographics*. Mar-Apr 2018;38(2):374-391. doi:10.1148/rg.2018170081

9. Hong SJ, Kim TJ, Nam KB, et al. New TNM staging system for esophageal cancer: what chest radiologists need to know. *Radiographics*. Oct 2014;34(6):1722-40. doi:10.1148/rg.346130079 10. Lee SC, Jain PA, Jethwa SC, Tripathy D, Yamashita MW. Radiologist's role in breast cancer staging: providing key information for clinicians. *Radiographics*. Mar-Apr 2014;34(2):330-42. doi:10.1148/rg.342135071

11. Greco FA, Oien K, Erlander M, et al. Cancer of unknown primary: progress in the search for improved and rapid diagnosis leading toward superior patient outcomes. *Ann Oncol*. Feb 2012;23(2):298-304. doi:10.1093/annonc/mdr306

12. Mullan CP, Madan R, Trotman-Dickenson B, Qian X, Jacobson FL, Hunsaker A. Radiology of chest wall masses. *AJR Am J Roentgenol*. Sep 2011;197(3):W460-70. doi:10.2214/ajr.10.7259 13. Kumar R. Myasthenia gravis and thymic neoplasms: A brief review. *World J Clin Cases*. Dec 16 2015;3(12):980-3. doi:10.12998/wjcc.v3.i12.980

14. ACR-STR Practice Parameter for the Performance of High-Resolution Computed Tomography (HRCT) of the Lungs in Adults. American College of Radiology (ACR). Updated 2020. Accessed November 20, 2022. https://www.acr.org/-/media/ACR/Files/Practice-Parameters/HRCT-Lungs.pdf



15. Turner RD, Bothamley GH. Chronic cough and a normal chest X-ray - a simple systematic approach to exclude common causes before referral to secondary care: a retrospective cohort study. *NPJ Prim Care Respir Med*. Mar 3 2016;26:15081. doi:10.1038/npjpcrm.2015.81

16. Ko Y, Lee HY, Park YB, et al. Correlation of microbiological yield with radiographic activity on chest computed tomography in cases of suspected pulmonary tuberculosis. *PLoS One*. 2018;13(8):e0201748. doi:10.1371/journal.pone.0201748

17. Dean NC, Griffith PP, Sorensen JS, McCauley L, Jones BE, Lee YC. Pleural Effusions at First ED Encounter Predict Worse Clinical Outcomes in Patients With Pneumonia. *Chest*. Jun 2016;149(6):1509-15. doi:10.1016/j.chest.2015.12.027

18. Bryl B, Barlow E, Davies H. P182 Follow up chest X-rays (CXR) after community acquired pneumonia (CAP): are they done and are they useful? *Thorax*. 2018;73(Suppl 4):A199-A200. doi:10.1136/thorax-2018-212555.339

19. Little BP, Gilman MD, Humphrey KL, et al. Outcome of recommendations for radiographic follow-up of pneumonia on outpatient chest radiography. *AJR Am J Roentgenol*. Jan 2014;202(1):54-9. doi:10.2214/ajr.13.10888

20. Melamed KH, Abtin F, Barjaktarevic I, Cooper CB. Diagnostic Value of Quantitative Chest CT Scan in a Case of Spontaneous Pneumothorax. *Chest*. Nov 2017;152(5):e109-e114. doi:10.1016/j.chest.2017.07.013

21. Paquette CM, Manos DC, Psooy BJ. Unilateral vocal cord paralysis: a review of CT findings, mediastinal causes, and the course of the recurrent laryngeal nerves. *Radiographics*. May-Jun 2012;32(3):721-40. doi:10.1148/rg.323115129

22. Li J, Li C, Li J. Thoracic manifestation of Wegener's granulomatosis: Computed tomography findings and analysis of misdiagnosis. *Exp Ther Med*. Jul 2018;16(1):413-419. doi:10.3892/etm.2018.6154

23. Kirsch J, Brown RKJ, Henry TS, et al. ACR Appropriateness Criteria([®]) Acute Chest Pain-Suspected Pulmonary Embolism. *J Am Coll Radiol*. May 2017;14(5s):S2-s12. doi:10.1016/j.jacr.2017.02.027

24. Ferreira Tda A, Chagas IS, Ramos RT, Souza EL. Congenital thoracic malformations in pediatric patients: two decades of experience. *J Bras Pneumol*. Mar-Apr 2015;41(2):196-9. doi:10.1590/s1806-37132015000004374

25. Pascall E, Tulloh RM. Pulmonary hypertension in congenital heart disease. *Future Cardiol*. Jul 2018;14(4):343-353. doi:10.2217/fca-2017-0065

26. American College of Radiology. ACR Appropriateness Criteria[®] Hemoptysis. American College of Radiology (ACR). Updated 2019. Accessed November 20, 2022.

https://acsearch.acr.org/docs/69449/Narrative/

27. Ketai LH, Mohammed TL, Kirsch J, et al. ACR appropriateness criteria[®] hemoptysis. *J Thorac Imaging*. May 2014;29(3):W19-22. doi:10.1097/rti.000000000000084

28. Khan KA, Nardelli P, Jaeger A, O'Shea C, Cantillon-Murphy P, Kennedy MP. Navigational Bronchoscopy for Early Lung Cancer: A Road to Therapy. *Adv Ther*. Apr 2016;33(4):580-96. doi:10.1007/s12325-016-0319-4

29. Kim SJ, Azour L, Hutchinson BD, et al. Imaging Course of Lung Transplantation: From Patient Selection to Postoperative Complications. *RadioGraphics*. 2021;41(4):1043-1063. doi:10.1148/rg.2021200173

30. Gerull S, Medinger M, Heim D, Passweg J, Stern M. Evaluation of the Pretransplantation Workup before Allogeneic Transplantation. *Biology of Blood and Marrow Transplantation*. 2014/11/01/ 2014;20(11):1852-1856. doi:https://doi.org/10.1016/j.bbmt.2014.06.029

31. Kaste SC, Kaufman RA, Sunkara A, et al. Routine pre- and post-hematopoietic stem cell transplant computed tomography of the abdomen for detecting invasive fungal infection has limited value. *Biol Blood Marrow Transplant*. Jun 2015;21(6):1132-5.

doi:10.1016/j.bbmt.2015.02.023

32. Winzenberg T, Jones G, Callisaya M. Musculoskeletal chest wall pain. *Aust Fam Physician*. Aug 2015;44(8):540-4.

33. Rubin GD, Ryerson CJ, Haramati LB, et al. The Role of Chest Imaging in Patient Management during the COVID-19 Pandemic: A Multinational Consensus Statement from the Fleischner Society. *Radiology*. Jul 2020;296(1):172-180. doi:10.1148/radiol.2020201365

34. Chen R, Liao H, Deng Z, et al. Efficacy of computed tomography in diagnosing pulmonary hypertension: A systematic review and meta-analysis. *Front Cardiovasc Med*. 2022;9:966257. doi:10.3389/fcvm.2022.966257

35. Network[®] NCC. NCCN Clinical Practice Guidelines in Oncology (NCCN Guidelines[®]) Gestational Trophoblastic Neoplasia. National Comprehensive Cancer Network[®]. Updated December 20, 2022. Accessed March 13, 2023.

https://www.nccn.org/professionals/physician_gls/pdf/gtn.pdf

36. Network[®] NCC. NCCN Clinical Practice Guidelines in Oncology (NCCN Guidelines[®]) Genetic/Familial High-Risk Assessment: Breast, Ovarian, and Pancreatic. National Comprehensive Cancer Network[®]. Updated February 13, 2023. Accessed March 13, 2023. https://www.nccn.org/professionals/physician_gls/pdf/genetics_bop.pdf

37. Erbel R, Aboyans V, Boileau C, et al. 2014 ESC Guidelines on the diagnosis and treatment of aortic diseases: Document covering acute and chronic aortic diseases of the thoracic and abdominal aorta of the adult. The Task Force for the Diagnosis and Treatment of Aortic Diseases of the European Society of Cardiology (ESC). *Eur Heart J*. Nov 1 2014;35(41):2873-926. doi:10.1093/eurheartj/ehu281

38. Hannuksela M, Stattin EL, Johansson B, Carlberg B. Screening for Familial Thoracic Aortic Aneurysms with Aortic Imaging Does Not Detect All Potential Carriers of the Disease. *Aorta (Stamford)*. Feb 2015;3(1):1-8. doi:10.12945/j.aorta.2015.14-052

39. Hiratzka LF, Bakris GL, Beckman JA, et al. 2010

ACCF/AHA/AATS/ACR/ASA/SCA/SCAI/SIR/STS/SVM guidelines for the diagnosis and management of patients with Thoracic Aortic Disease: a report of the American College of Cardiology Foundation/American Heart Association Task Force on Practice Guidelines, American Association for Thoracic Surgery, American College of Radiology, American Stroke Association, Society of Cardiovascular Anesthesiologists, Society for Cardiovascular Angiography and Interventions, Society of Interventional Radiology, Society of Thoracic Surgeons, and Society for Vascular Medicine. *Circulation*. Apr 6 2010;121(13):e266-369.

doi:10.1161/CIR.0b013e3181d4739e

40. American College of Radiology. ACR Appropriateness Criteria®Occupational Lung Diseases. American College of Radiology. Updated 2019. Accessed November 20, 2022. https://acsearch.acr.org/docs/3091680/Narrative/



41. Proulx AM, Zryd TW. Costochondritis: diagnosis and treatment. *Am Fam Physician*. Sep 15 2009;80(6):617-20.

42. American College of Radiology. ACR Appropriateness Criteria[®] Rib Fractures. American College of Radiology. Updated 2018. Accessed November 20, 2022.

https://acsearch.acr.org/docs/69450/Narrative/

43. American College of Radiology. ACR Appropriateness Criteria[®] Imaging of Possible Tuberculosis. American College of Radiology (ACR). Updated 2016. Accessed November 20, 2022. https://acsearch.acr.org/docs/3099187/Narrative/

44. Loverdos K, Fotiadis A, Kontogianni C, Iliopoulou M, Gaga M. Lung nodules: A comprehensive review on current approach and management. *Ann Thorac Med*. Oct-Dec 2019;14(4):226-238. doi:10.4103/atm.ATM_110_19

45. Prevention CfDCa. Clinical Care Considerations: Clinical considerations for care of children and adults with confirmed COVID-19. Centers for Diseae Control and Prevention. Updated January 27, 2023. Accessed February 22, 2023. https://www.cdc.gov/coronavirus/2019-ncov/hcp/clinical-care/clinical-considerations-

index.html?CDC_AA_refVal=https%3A%2F%2Fwww.cdc.gov%2Fcoronavirus%2F2019-ncov%2Fhcp%2Fclinical-guidance-management-patients.html

46. Long COVID or Post-COVID Conditions. Centers for Disease Control & Prevention (CDC). Updated December 16, 2022. Accessed January 19, 2023.

https://www.cdc.gov/coronavirus/2019-ncov/long-term-effects/index.html

47. Garg M, Prabhakar N, Bhalla AS, et al. Computed tomography chest in COVID-19: When & why? *Indian J Med Res.* Jan & Feb 2021;153(1 & 2):86-92. doi:10.4103/ijmr.IJMR_3669_20 48. Machnicki S, Patel D, Singh A, et al. The Usefulness of Chest CT Imaging in Patients With Suspected or Diagnosed COVID-19: A Review of Literature. *Chest.* Aug 2021;160(2):652-670. doi:10.1016/j.chest.2021.04.004



POLICY HISTORY

Date	Summary
May 2023	 Added FUO, weight loss and paraneoplastic information to background Updated Covid information in the background Clarified details on nodules seen on other imaging such as non- chest CT or non CXR Added transplant imaging Clarified non cigarette smoking for LDCT General Information moved to beginning of guideline with added statement on clinical indications not addressed in this guideline Added statement regarding further evaluation of indeterminate findings on prior imaging
March 2022	 Clarified that no time delay required between chest x-ray and subsequent Chest CT for indeterminate incidental pulmonary nodules on chest x-ray (not typical of granulomatous disease) Moved "Pre-operative evaluation for Electromagnetic Navigation Bronchoscopy" from Post-operative/procedural evaluation to Pre-operative/procedural evaluation Added known fibrosis with continued symptoms to Long (Chronic) COVID

Reviewed / Approved by NIA Clinical Guideline Committee

Disclaimer: National Imaging Associates, Inc. (NIA) authorization policies do not constitute medical advice and are not intended to govern or otherwise influence the practice of medicine. These policies are not meant to supplant your normal procedures, evaluation, diagnosis, treatment and/or care plans for your patients. Your professional judgement must be exercised and followed in all respects with regard to the treatment and care of your patients. These policies apply to all Evolent Health LLC subsidiaries including, but not limited to, National Imaging Associates ("NIA"). The policies constitute only the reimbursement and coverage guidelines of NIA. Coverage for services varies for individual members in accordance with the terms and conditions of applicable Certificates of Coverage, Summary Plan Descriptions, or contracts with governing regulatory agencies. NIA reserves the right to review and update the guidelines at its sole discretion. Notice of such changes, if necessary, shall be provided in accordance with the terms and conditions of provider agreements and any applicable laws or regulations.





*National Imaging Associates, Inc.		
Clinical guidelines	Original Date: January 2015	
LOW-DOSE CT FOR LUNG CANCER SCREENING		
CPT Codes: 71271	Last Revised Date: April 2023	
Guideline Number: NIA_CG_020-1	Implementation Date: January 2024	

GENERAL INFORMATION

- It is an expectation that all patients receive care/services from a licensed clinician. All appropriate supporting documentation, including recent pertinent office visit notes, laboratory data, and results of any special testing must be provided. If applicable: All prior relevant imaging results and the reason that alternative imaging cannot be performed must be included in the documentation submitted.
- Where a specific clinical indication is not directly addressed in this guideline, medical necessity determination will be made based on widely accepted standard of care criteria. These criteria are supported by evidence-based or peer-reviewed sources such as medical literature, societal guidelines and state/national recommendations.

INDICATIONS FOR LOW-DOSE CT (LDCT) FOR LUNG CANCER SCREENING

For Annual Lung Cancer Screening:

The use of low-dose, non-contrast spiral (helical) multi-detector CT imaging as a screening technique for lung cancer is considered **medically necessary ONLY** when used to screen for lung cancer for certain high-risk, **asymptomatic** individuals, i.e., no acute lung-related symptoms, when **ALL** of the following criteria are met¹:

Group 1:

- Individual is between 50-80 years of age*; AND
- There is at least a 20 pack-year history of cigarette** smoking; AND
- If the individual is a former smoker, that individual had quit smoking within the previous 15 years.

*May approve for individuals over the age limit if the individual is a candidate for and willing to undergo curative treatment

** Annual screening refers to the use of cigarettes only; does not take other forms of smoking into the calculation (i.e., vaping, pipe, cigar, marijuana; see <u>Background</u>)

Group 2:

Yearly Low-Dose CT surveillance after completion of definitive treatment of non-small cell lung cancer as per these parameters²:

- Stage I-II (treated with surgery +/- chemotherapy)
 Starts at year 2-3 of surveillance
- Stage I-II (treated primarily with radiation) or stage III-IV with all sites treated with definitive intent
 - o Starts at year 5 of surveillance

Nodule on initial LDCT (Follow-up low dose CT is approvable)³:

- <u>Table 1</u> shows the follow-up interval at which LDCT can be approved to reduce radiation dose²
- If multiple nodules, the largest and type is used for decision

Other Indications

Further evaluation of indeterminate findings on prior imaging (unless follow up is otherwise specified within the guideline):

- For initial evaluation of an inconclusive finding on a prior imaging report that requires further clarification
- One follow-up exam of a prior indeterminate MR/CT finding to ensure no suspicious interval change has occurred. (No further surveillance unless specified as highly suspicious or change was found on last follow-up exam.)



Table 1: Lung-RADS[®] Assessment Categories²

Category Descriptor	Lung- RADS Score	Findings	Management
Incomplete	0	Prior chest CT examination(s) being located for comparison Part or all of lungs cannot be evaluated	Additional lung cancer screening CT images and/or comparison to prior chest CT examinations is needed
Negative No nodules and definitely benign nodules	1	No lung nodules Nodule(s) with specific calcifications: complete, central, popcorn, concentric rings and fat containing nodules	
Benign Appearance or Behavior Nodules with a very low likelihood of becoming a clinically active cancer due to size or lack of growth	2	Perifissural nodule(s) (See Footnote 11) < 10 mm (524 mm³)	Continue annual screening with LDCT in 12 months
Probably Benign Probably benign finding(s) - short term follow up suggested; includes nodules with a low likelihood of becoming a clinically active cancer	3	Solid nodule(s): ≥ 6 to < 8 mm (≥ 113 to < 268 mm ³) at baseline OR new 4 mm to < 6 mm (34 to < 113 mm ³) Part solid nodule(s) ≥ 6 mm total diameter (≥ 113 mm ³) with solid component < 6 mm (< 113 mm ³) OR new < 6 mm total diameter (< 113 mm ³) Non solid nodule(s) (GGN) ≥ 30 mm (≥ 14137 mm ³) on baseline CT or new	6 month LDCT
Suspicious Findings for which additional diagnostic sting is recommended 4A 4A 4A 4A 4A 4A <td< td=""><td>3 month LDCT; PET/CT may be used when there is a ≥ 8 mm (≥ 268 mm³) solid component</td></td<>		3 month LDCT; PET/CT may be used when there is a ≥ 8 mm (≥ 268 mm ³) solid component	
Very Suspicious Findings for which additional diagnostic testing and/or tissue	48	Endobronchial nodule Solid nodule(s) ≥ 15 mm (≥ 1767 mm ³) OR new or growing, and ≥ 8 mm (≥ 268 mm ³) Part solid nodule(s) with: a solid component ≥ 8 mm (≥ 268 mm ³) OR a new or growing ≥ 4 mm (≥ 34 mm ³) solid component	Chest CT with or without contrast, PET/CT and/or tissue sampling depending on the *probability of malignancy and comorbidities. PET/CT may be used when there is a ≥ 8 mm (≥ 268 mm ³) solid component. For new large nodules that
sampling is recommended	48	Category 3 or 4 nodules with additional features or imaging findings that increases the suspicion of malignancy	develop on an annual repeat screening CT, a 1 month LDC1 may be recommended to address potentially infectious or inflammatory conditions
Other Clinically Significant or Potentially Clinically Significant Findings (non lung cancer)	S	Modifier - may add on to category 0-4 coding	As appropriate to the specific finding



*National Imaging Associates, Inc. (NIA) is a subsidiary of Evolent Health LLC. © 2015-2024 National Imaging Associates, Inc., All Rights Reserved.

BACKGROUND

Smoking-related lung cancer is the leading cause of cancer deaths in both men and women in the United States. Treatment for most lung cancer is focused on surgery which is usually curative only when the tumors are very small. Screening for early lung cancer with sputum cytology and chest x-rays has not been successful in reducing deaths from lung cancer. However, in 2011, a large, prospective, multicenter trial was published that showed CT Chest screening identified early cancers better than other approaches and reduced the death rate from lung cancer. In 2014, the United States Preventive Service Task Force (USPSTF) recommended annual low-dose CT Chest screening (CPT[®] code 71271) for people with current or recent past smoking histories.

The health effects of smoking (tobacco) products other than cigarettes is limited. More research is needed to explore the cancer risk from these products to guide cancer prevention efforts; therefore, cancer screening guidelines have not been developed for them. Currently, the screening guidelines apply only to cigarettes smoking.

All screening and follow-up chest CT scans to be performed at low dose (100-120 kVp and 40-60 mAs), unless evaluating mediastinal findings or lymph nodes, where standard dose CT with IV contrast may be more appropriate.⁴

OVERVIEW

Screening should be discontinued once a person has not smoked for 15 years or develops a health problem that substantially limits life expectancy or the ability or willingness to have curative lung surgery.

REFERENCES

1. Final Recommendation Statement Lung Cancer: Screening U.S. Preventive Services Task Force (USPSTF). Updated March 9, 2021. Accessed November 20, 2022.

https://uspreventiveservicestaskforce.org/uspstf/recommendation/lung-cancer-screening 2. Lung-RADS® Version 1.1. American College of Radiology (ACR). Updated 2019. Accessed November 20, 2022. https://www.acr.org/-/media/ACR/Files/RADS/Lung-RADS/LungRADSAssessmentCategoriesv1-1.pdf

3. Wood DE, Kazerooni EA, Baum SL, et al. Lung Cancer Screening, Version 3.2018, NCCN Clinical Practice Guidelines in Oncology. *J Natl Compr Canc Netw*. Apr 2018;16(4):412-441. doi:10.6004/jnccn.2018.0020

4. NCCN Clinical Practice Guidelines in Oncology (NCCN Guidelines): Non-Small Cell Lung Cancer Version 1.2023. National Comprehensive Cancer Network (NCCN). Updated December 22, 2022. Accessed January 23, 2023.

https://www.nccn.org/professionals/physician_gls/pdf/nscl.pdf



POLICY HISTORY

Date	Summary	
April 2023	 Added that applies only to cigarette smoking General Information moved to beginning of guideline with added statement on clinical indications not addressed in this guideline Added statement regarding further evaluation of indeterminate findings on prior imaging 	
March 2022	Reviewed data. No significant updates since prior revision.	



Reviewed / Approved by NIA Clinical Guideline Committee

Disclaimer: National Imaging Associates, Inc. (NIA) authorization policies do not constitute medical advice and are not intended to govern or otherwise influence the practice of medicine. These policies are not meant to supplant your normal procedures, evaluation, diagnosis, treatment and/or care plans for your patients. Your professional judgement must be exercised and followed in all respects with regard to the treatment and care of your patients. These policies apply to all Evolent Health LLC subsidiaries including, but not limited to, National Imaging Associates ("NIA"). The policies constitute only the reimbursement and coverage guidelines of NIA. Coverage for services varies for individual members in accordance with the terms and conditions of applicable Certificates of Coverage, Summary Plan Descriptions, or contracts with governing regulatory agencies. NIA reserves the right to review and update the guidelines at its sole discretion. Notice of such changes, if necessary, shall be provided in accordance with the terms and conditions of provider agreements and any applicable laws or regulations.





*National Imaging Associates, Inc.	
Clinical guidelines	Original Date: September 1997
CHEST CTA	
CPT Codes: 71275	Last Revised Date: April 2023
Guideline Number: NIA_CG_022-1	Implementation Date: January 2024

GENERAL INFORMATION

- It is an expectation that all patients receive care/services from a licensed clinician. All appropriate supporting documentation, including recent pertinent office visit notes, laboratory data, and results of any special testing must be provided. If applicable: All prior relevant imaging results and the reason that alternative imaging cannot be performed must be included in the documentation submitted.
- Where a specific clinical indication is not directly addressed in this guideline, medical necessity determination will be made based on widely accepted standard of care criteria. These criteria are supported by evidence-based or peer-reviewed sources such as medical literature, societal guidelines and state/national recommendations.

INDICATIONS FOR CHEST CTA

Chest Computed Tomography Angiography (CTA) is ordered for evaluation of the intrathoracic blood vessels. Chest CT and Chest CTA should not be approved at the same time.

Suspected Pulmonary Embolism (PE)¹⁻⁵

- High risk for PE based on shock or hypotension, OR a validated pre-test high probability score (such as Well's >6, Modified Geneva score >11 -see <u>Background</u>), (D dimer is NOT needed for hi risk; can approve hi risk even with normal D dimer)
- Intermediate and Low risk require elevated D dimer(see <u>Background</u>)⁶ (NOTE: A normal D-dimer obviates the need for PE imaging in hemodynamically stable patients with a low or intermediate clinical likelihood of PE.)

Vascular Disease

- Superior vena cava (SVC) syndrome⁷
- Subclavian Steal Syndrome after positive or inconclusive ultrasound^{8,9}
- Thoracic Outlet Syndrome^{10, 11}
- Takayasu's arteritis¹²
- Clinical concern for Acute Aortic dissection^{13, 14}

Page **1** of **10** Chest CTA

- o Sudden painful ripping sensation in the chest or back and may include
 - New diastolic murmur
 - Cardiac tamponade
 - Distant heart sounds
 - Hypotension or shock

Initial/Screening for Thoracic Aortic Disease¹⁵⁻¹⁷

- Echocardiogram or chest x-ray show aneurysm
- Initial study for a suspected aneurysm
- Screening of first-degree relatives of individuals with a known thoracic aortic aneurysm (defined as > 50% above normal) or known dissection
- Evaluation in patients with known or suspected connective tissue disease or genetic condition that predisposes to aortic aneurysm or dissection, such as Marfan's, Ehlers Danlos, get a one-time study or for Loeys-Dietz syndrome- allow imaging at diagnosis and then every two years, or more frequently if abnormalities are found (Imaging may include head, neck, chest, abdomen and pelvis)14, 20 (MRA preferred due to cumulative radiation risk)
- Screening of the thoracic aorta after a diagnosis of a bicuspid aortic valve (dilation of the ascending aorta may not be seen on echocardiogram)¹⁸
 - o If normal, re-image every three to five years
- Screening of first-degree relatives of patients with a bicuspid aortic valve
- Turner's syndrome Screen for coarctation or aneurysm of the thoracic aorta
 - o If normal results, screen every 5-10 years
 - If abnormal, screen annually
- Suspected vascular cause of dysphagia or expiratory wheezing with other imaging is suggestive or inconclusive

Follow-up after established Thoracic Aortic Aneurysm (TAA)¹⁵⁻¹⁷

- Six months follow-up after initial finding of a dilated thoracic aorta, for assessment of rate of change
 - Aortic Root or Ascending Aorta (in cm)
 - 3.5 to 4.4 Annual
 - 4.5 to 5.5 or growth rate ≥ 0.5 cm/year Every 6 months
 - o Genetically mediated (Marfan syndrome, Aortic Root or Ascending Aorta) (in cm)
 - 3.5 to 4.4 Annual
 - 4.5 to 5.0 or growth rate ≥ 0.5 cm/year Every 6 months
 - Surgery generally recommended over 5.0 cm
 - Descending Aorta (in cm)¹⁹
 - 4.0 to 5.0 Annual
 - 5.0 to 6.0 Every 6 months
- Follow-up post medical treatment of aortic dissection:
 - Acute dissection: 1 month, 6 months, then annually



Page **2** of **10** Chest CTA

- Chronic dissection: annually
- Follow-up TEVAR surveillance at 1 month, then I year post op and if stable, then annually
- Follow up open repair if no residual aortopathy within first post op year, then every 5 years (if have residual aortopathy or abnormal findings on surveillance, annual follow up in then needed)
- Re-evaluation of known ascending aortic dilation or history of aortic dissection with a change in clinical status or cardiac exam or when findings may alter management.

Congenital Malformations (Chest Magnetic Resonance Angiography preferred if pediatrics or repeat imaging)

- Thoracic malformation on other imaging (chest x-ray, echocardiogram, gastrointestinal study, or inconclusive CT)²⁰⁻²³
- Congenital heart disease with pulmonary hypertension²⁴ or vascular anomalies
- Pulmonary sequestration²⁵

Pulmonary Hypertension based on other testing^{26, 27}

- Echocardiogram
- Right heart catheterization

Atrial fibrillation with ablation planned²⁸

Preoperative/procedural evaluation

- Pre-operative evaluation for a planned surgery or procedure
- Pre-transplant CT or CTA/MRA chest approvable for surgical planning (to evaluate for vascular anatomy, mediastinal pathology, malignancy screening etc.)

Post-operative/procedural evaluation

- Post-operative complications^{29, 30}
- See above indications for TAA follow up

Chest CTA and Abdomen CTA, Abdomen/Pelvis CTA or Abdominal Arteries CTA

- Transcatheter Aortic Valve Replacement (TAVR)^{14, 31}
- Acute aortic dissection
- Takayasu's arteritis¹²

Page **3** of **10** Chest CTA

- Post-operative complications^{29, 30}
- To evaluate for an embolic source of lower extremity vascular disease (may also approved as a combination chest CTA and Abdominal Arteries CTA when LE runoff disease needs to be evaluated as well). Echocardiography is also often needed, since the

heart is the most commonly reported source of lower extremity emboli, accounting for 55 to 87 percent of events.³²

Other Indications

Further evaluation of indeterminate findings on prior imaging (unless follow up is otherwise specified within the guideline):

- For initial evaluation of an inconclusive finding on a prior imaging report that requires further clarification
- One follow-up exam of a prior indeterminate MR/CT finding to ensure no suspicious interval change has occurred. (No further surveillance unless specified as highly suspicious or change was found on last follow-up exam.)

BACKGROUND

Computed tomography angiography is a non-invasive imaging modality that may be used in the evaluation of thoracic vascular problems. Chest CTA (non-coronary) may be used to evaluate vascular conditions, e.g., pulmonary embolism, thoracic aneurysm, thoracic aortic dissection, aortic coarctation, or pulmonary vascular stenosis. The vascular structures as well as the surrounding anatomical structures are depicted by CTA.

Pulmonary embolism (PE) Methods utilizing clinical assessment to determine probability for PE include:

 Clinical symptoms of DVT (leg swelling, pain with palpation) 	3.0	
Other diagnosis less likely than pulmonary embolism	3.0	
 Heart rate >100 	1.5	
■ Immobilization (≥3 days) or surgery in the previous four weeks	1.5	
Previous DVT/PE	1.5	
Hemoptysis	1.0	
Malignancy	1.0	
Probability	Score	
Traditional clinical probability assessment (Wells criteria)		
High	>6.0	
Moderate	2.0 to 6.0	
Low	<2.0	

Wells Score³³



Modified Geneva Score³⁴

Modified Geneva score		
	Variables	Points
Risk factors	Age >65 years	1
	Previous deep venous thrombosis or pulmonary embolism	3
	Surgery under general anesthesia or fracture of the lower limbs within one month	2
	Active malignancy (solid or hematologic; currently active or cured within the last year)	2
Symptoms	Unilateral lower-limb pain	3
	Hemoptysis	2
Signs	Heart rate 75 to 94 beats per minute	3
	≥95 beats per minute	5
	Pain on lower limb deep venous palpation and unilateral edema	4
		Total points
Pre-test probability	Low	0 to 3
assessment	Intermediate	4 to 10
	High	≥11

OVERVIEW

Page **5** of **10** Chest CTA

Coarctation of the Aorta – Coarctation of the aorta is a common vascular anomaly characterized by a constriction of the lumen of the aorta distal to the origin of the left subclavian artery near the insertion of the ligamentum arteriosum. The clinical sign of coarctation of the aorta is a disparity in the pulsations and blood pressures in the legs and arms. Chest CTA/MRA may be used to evaluate either suspected or known aortic coarctation and patients with significant coarctation should be treated surgically or interventionally. It may also assist in the identification of postoperative complications.

Central Venous Thrombosis – CTA/MRA is useful in the identification of venous thrombi. Venous thrombosis can be evaluated by gadolinium-enhanced 3D MRA as an alternative to CTA, which may not be clinically feasible due to allergy to iodine contrast media or renal insufficiency.



REFERENCES

1. American College of Radiology. ACR Appropriateness Criteria[®] Suspected Pulmonary Embolism American College of Radiology (ACR). Updated 2022. Accessed November 20, 2022. https://acsearch.acr.org/docs/69404/Narrative/

2. Corrigan D, Prucnal C, Kabrhel C. Pulmonary embolism: the diagnosis, risk-stratification, treatment and disposition of emergency department patients. *Clin Exp Emerg Med*. Sep 2016;3(3):117-125. doi:10.15441/ceem.16.146

3. American College of Chest Physicians, American Thoracic Society. Five things physicians and patients should question. Choosing Wisely Initiative ABIM Foundation. Updated October 27, 2013. Accessed November 20, 2022. https://www.choosingwisely.org/wp-content/uploads/2015/02/ACCP-ATS-Choosing-Wisely-List.pdf

4. Konstantinides SV, Torbicki A, Agnelli G, et al. 2014 ESC guidelines on the diagnosis and management of acute pulmonary embolism. *Eur Heart J*. Nov 14 2014;35(43):3033-69, 3069a-3069k. doi:10.1093/eurheartj/ehu283

5. Kirsch J, Brown RKJ, Henry TS, et al. ACR Appropriateness Criteria([®]) Acute Chest Pain-Suspected Pulmonary Embolism. *J Am Coll Radiol*. May 2017;14(5s):S2-s12. doi:10.1016/j.jacr.2017.02.027

6. Moore AJE, Wachsmann J, Chamarthy MR, Panjikaran L, Tanabe Y, Rajiah P. Imaging of acute pulmonary embolism: an update. *Cardiovasc Diagn Ther*. Jun 2018;8(3):225-243. doi:10.21037/cdt.2017.12.01

7. Friedman T, Quencer KB, Kishore SA, Winokur RS, Madoff DC. Malignant Venous Obstruction: Superior Vena Cava Syndrome and Beyond. *Semin Intervent Radiol*. Dec 2017;34(4):398-408. doi:10.1055/s-0037-1608863

8. Osiro S, Zurada A, Gielecki J, Shoja MM, Tubbs RS, Loukas M. A review of subclavian steal syndrome with clinical correlation. *Med Sci Monit*. May 2012;18(5):Ra57-63. doi:10.12659/msm.882721

9. Potter BJ, Pinto DS. Subclavian steal syndrome. *Circulation*. Jun 3 2014;129(22):2320-3. doi:10.1161/circulationaha.113.006653

10. Povlsen S, Povlsen B. Diagnosing Thoracic Outlet Syndrome: Current Approaches and Future Directions. *Diagnostics (Basel)*. Mar 20 2018;8(1)doi:10.3390/diagnostics8010021

11. American College of Radiology. ACR Appropriateness Criteria[®] Thoracic Outlet Syndrome. American College of Radiology. Updated 2019. Accessed November 20, 2022. https://acsearch.acr.org/docs/3083061/Narrative/

12. Keser G, Direskeneli H, Aksu K. Management of Takayasu arteritis: a systematic review. *Rheumatology (Oxford)*. May 2014;53(5):793-801. doi:10.1093/rheumatology/ket320

13. Barman M. Acute aortic dissection. *ESC e-J Cardio Pract*. 2014;12(25):02Jul2014. doi:https://www.escardio.org/Journals/E-Journal-of-Cardiology-Practice/Volume-12/Acute-aortic-dissection

14. American College of Radiology. ACR Appropriateness Criteria[®] Imaging for Transcatheter Aortic Valve Replacement. American College of Radiology. Updated 2017. Accessed November 20, 2022. https://acsearch.acr.org/docs/3082594/Narrative/

15. Erbel R, Aboyans V, Boileau C, et al. 2014 ESC Guidelines on the diagnosis and treatment of aortic diseases: Document covering acute and chronic aortic diseases of the thoracic and abdominal aorta of the adult. The Task Force for the Diagnosis and Treatment of Aortic Diseases of the European Society of Cardiology (ESC). *Eur Heart J*. Nov 1 2014;35(41):2873-926. doi:10.1093/eurheartj/ehu281

16. Hannuksela M, Stattin EL, Johansson B, Carlberg B. Screening for Familial Thoracic Aortic Aneurysms with Aortic Imaging Does Not Detect All Potential Carriers of the Disease. *Aorta (Stamford)*. Feb 2015;3(1):1-8. doi:10.12945/j.aorta.2015.14-052

17. Hiratzka LF, Bakris GL, Beckman JA, et al. 2010

ACCF/AHA/AATS/ACR/ASA/SCA/SCAI/SIR/STS/SVM guidelines for the diagnosis and management of patients with Thoracic Aortic Disease: a report of the American College of Cardiology Foundation/American Heart Association Task Force on Practice Guidelines, American Association for Thoracic Surgery, American College of Radiology, American Stroke Association, Society of Cardiovascular Anesthesiologists, Society for Cardiovascular Angiography and Interventions, Society of Interventional Radiology, Society of Thoracic Surgeons, and Society for Vascular Medicine. *Circulation*. Apr 6 2010;121(13):e266-369.

doi:10.1161/CIR.0b013e3181d4739e

18. Borger MA, Fedak PWM, Stephens EH, et al. The American Association for Thoracic Surgery consensus guidelines on bicuspid aortic valve-related aortopathy: Full online-only version. *J Thorac Cardiovasc Surg*. Aug 2018;156(2):e41-e74. doi:10.1016/j.jtcvs.2018.02.115

19. Braverman A, Thompson R, Sanchez L. Diseases of the aorta. In: Bonow R, Mann D, Zipes D, Libby P, eds. *Braunwald's heart disease*. 9th ed. Elsevier; 2011:1309.

20. Ferreira Tda A, Chagas IS, Ramos RT, Souza EL. Congenital thoracic malformations in pediatric patients: two decades of experience. *J Bras Pneumol*. Mar-Apr 2015;41(2):196-9. doi:10.1590/s1806-37132015000004374

21. Hellinger JC, Daubert M, Lee EY, Epelman M. Congenital thoracic vascular anomalies: evaluation with state-of-the-art MR imaging and MDCT. *Radiol Clin North Am*. Sep 2011;49(5):969-96. doi:10.1016/j.rcl.2011.06.013

22. Karaosmanoglu AD, Khawaja RD, Onur MR, Kalra MK. CT and MRI of aortic coarctation: preand postsurgical findings. *AJR Am J Roentgenol*. Mar 2015;204(3):W224-33. doi:10.2214/ajr.14.12529

23. Poletto E, Mallon MG, Stevens RM, CM A. Imaging Review of Aortic Vascular Rings and Pulmonary Sling. *J Am Osteopath Coll Radiol*. 2017;6(2):5-14.

24. Pascall E, Tulloh RM. Pulmonary hypertension in congenital heart disease. *Future Cardiol*. Jul 2018;14(4):343-353. doi:10.2217/fca-2017-0065

25. Sancak T, Cangir AK, Atasoy C, Ozdemir N. The role of contrast enhanced three-dimensional MR angiography in pulmonary sequestration. *Interact Cardiovasc Thorac Surg*. Dec 2003;2(4):480-2. doi:10.1016/s1569-9293(03)00118-x

26. Ascha M, Renapurkar RD, Tonelli AR. A review of imaging modalities in pulmonary hypertension. *Ann Thorac Med*. Apr-Jun 2017;12(2):61-73. doi:10.4103/1817-1737.203742

27. Rose-Jones LJ, McLaughlin VV. Pulmonary hypertension: types and treatments. *Curr Cardiol Rev.* 2015;11(1):73-9. doi:10.2174/1573403x09666131117164122

 Kolandaivelu A. Role of Cardiac Imaging (CT/MR) Before and After RF Catheter Ablation in Patients with Atrial Fibrillation. *J Atr Fibrillation*. Aug-Sep 2012;5(2):523. doi:10.4022/jafib.523
 Bennett KM, Kent KC, Schumacher J, Greenberg CC, Scarborough JE. Targeting the most important complications in vascular surgery. *J Vasc Surg*. Mar 2017;65(3):793-803. doi:10.1016/j.jvs.2016.08.107

30. Choudhury M. Postoperative management of vascular surgery patients: a brief review. *Clin Surg*. 2017;2:1584.

31. Achenbach S, Delgado V, Hausleiter J, Schoenhagen P, Min JK, Leipsic JA. SCCT expert consensus document on computed tomography imaging before transcatheter aortic valve implantation (TAVI)/transcatheter aortic valve replacement (TAVR). *J Cardiovasc Comput Tomogr*. Nov-Dec 2012;6(6):366-80. doi:10.1016/j.jcct.2012.11.002

32. Braun JD. Embolism to the lower extremities. *UpToDate*. UpToDate; 2023.

33. van Belle A, Büller HR, Huisman MV, et al. Effectiveness of managing suspected pulmonary embolism using an algorithm combining clinical probability, D-dimer testing, and computed tomography. *Jama*. Jan 11 2006;295(2):172-9. doi:10.1001/jama.295.2.172

34. Le Gal G, Righini M, Roy PM, et al. Prediction of pulmonary embolism in the emergency department: the revised Geneva score. *Ann Intern Med*. Feb 7 2006;144(3):165-71. doi:10.7326/0003-4819-144-3-200602070-00004

POLICY HISTORY

Date	Summary
April 2023	 Simplified PE indications to high risk, no need for d dimer, all else requires d dimer (added Pretest probability tables and removed other details from background) Clarified and updated follow up after repair of TAA General Information moved to beginning of guideline with added statement on clinical indications not addressed in this guideline Added statement regarding further evaluation of indeterminate findings on prior imaging
March 2022	• For Suspected Pulmonary Embolism, clarified 'intermediate or high risk' as determined by parameters detailed in Overview section and included hyperlink to Overview section



Reviewed / Approved by NIA Clinical Guideline Committee

Disclaimer: National Imaging Associates, Inc. (NIA) authorization policies do not constitute medical advice and are not intended to govern or otherwise influence the practice of medicine. These policies are not meant to supplant your normal procedures, evaluation, diagnosis, treatment and/or care plans for your patients. Your professional judgement must be exercised and followed in all respects with regard to the treatment and care of your patients. These policies apply to all Evolent Health LLC subsidiaries including, but not limited to, National Imaging Associates ("NIA"). The policies constitute only the reimbursement and coverage guidelines of NIA. Coverage for services varies for individual members in accordance with the terms and conditions of applicable Certificates of Coverage, Summary Plan Descriptions, or contracts with governing regulatory agencies. NIA reserves the right to review and update the guidelines at its sole discretion. Notice of such changes, if necessary, shall be provided in accordance with the terms and conditions of provider agreements and any applicable laws or regulations.



*National Imaging Associates, Inc.	
Clinical guidelines	Original Date: September 1997
CHEST (THORAX) MRI	
CPT Codes: 71550, 71551, 71552	Last Revised Date: April 2023
Guideline Number: NIA_CG_021	Implementation Date: January 2024

GENERAL INFORMATION

- It is an expectation that all patients receive care/services from a licensed clinician. All
 appropriate supporting documentation, including recent pertinent office visit notes, laboratory
 data, and results of any special testing must be provided. If applicable: All prior relevant imaging
 results and the reason that alternative imaging cannot be performed must be included in the
 documentation submitted.
- Where a specific clinical indication is not directly addressed in this guideline, medical necessity determination will be made based on widely accepted standard of care criteria. These criteria are supported by evidence-based or peer-reviewed sources such as medical literature, societal guidelines and state/national recommendations.

INDICATIONS FOR CHEST MRI

The combination of superior soft tissue contrast and lack of ionizing radiation may make Chest Magnetic Resonance Imaging (MRI) preferable for the pediatric population, during pregnancy and also when frequent serial imaging is needed. This must be weighed against a longer acquisition time, greater likelihood of patient motion artifact as well as the lack of experience in obtaining and interpreting non-vascular chest MR. Recent technological advancements have made non-vascular thoracic MRI increasingly utilized, however **Chest Computed Tomography (CT) is generally better for lung parenchymal evaluation at this time**. Chest Magnetic Resonance Angiography (MRA) is ordered for evaluation of the intrathoracic blood vessels. Chest MRI and Chest MRA should not be approved at the same time.

Chest Mass (non-lung parenchymal)¹⁻⁷

- Mass or lesion, including lymphadenopathy, after non-diagnostic x-ray or ultrasound (Chest CT indicated for pulmonary nodule)
- Thymoma screening in Myasthenia Gravis patients⁸
- Congenital thoracic malformation on other imaging (chest x-ray, echocardiogram, gastrointestinal study, or inconclusive CT)⁹⁻¹²

Page **1** of **8** Chest (Thorax) MRI

Chest Wall (MRI preferred over CT):

- Pain (after initial evaluation with chest x-ray and/or rib films)
- History of known or suspected cancer involving the chest wall
- Signs and symptoms of infection with concern for chest wall involvement, such as: fever, elevated inflammatory markers, known infection at other sites
- Suspected chest wall injuries (including musculotendinous, costochondral cartilage, sternoclavicular joint, and manubriosternal joint injuries) when imaging will potentially alter management
- Malformations (such as pectus excavatum, pectus carinatum, scoliosis) in patients with cardiorespiratory symptoms for whom treatment is being considered
- Mass or lesion after inconclusive initial imaging (MRI preferred over chest CT for chest wall mass)

Brachial Plexopathy^{13, 14}

- If mechanism of injury or Electromyography/Nerve Conduction Velocity (EMG/NCV) studies are suggestive
- Chest MRI is preferred study, but neck and/or shoulder (upper extremity) MRI can be ordered depending on the suspected location of injury

Cystic Fibrosis¹⁵

• Can be an alternative to Chest CT to evaluate perfusion abnormalities, bronchiectasis, and mucus plugging if needed for treatment planning

Vascular Diseases are better evaluated with Chest CTA or MRA¹⁶

- Superior vena cava (SVC) syndrome¹⁷
- Subclavian Steal Syndrome after positive or inconclusive ultrasound^{18, 19}
- Thoracic Outlet Syndrome^{16, 20, 21}
- Takayasu's arteritis²²
- Acute or chronic aortic dissection^{23, 24}
- Pulmonary hypertension To evaluate for cause after echocardiogram or right heart catheterization^{25, 26}

Congenital Malformations

- Congenital heart disease with pulmonary hypertension²⁷
- Pulmonary sequestration²⁸

Atrial fibrillation with ablation planned²⁹

Preoperative/procedural evaluation

Page **2** of **8** Chest (Thorax) MRI



• Pre-operative evaluation for a planned surgery or procedure

Post-operative/procedural evaluation

• Post-surgical follow-up when records document medical reason requiring additional imaging

Other Indications

Further evaluation of indeterminate findings on prior imaging (unless follow up is otherwise specified within the guideline):

- For initial evaluation of an inconclusive finding on a prior imaging report that requires further clarification
- One follow-up exam of a prior indeterminate MR/CT finding to ensure no suspicious interval change has occurred. (No further surveillance unless specified as highly suspicious or change was found on last follow-up exam.)

BACKGROUND

Magnetic Resonance Imaging (MRI) is a noninvasive imaging technique for detection and evaluation of various disease and conditions in the chest, e.g., congenital anomalies and aneurysms. MRI may be used instead of computed tomography (CT) in patients with allergies to radiographic contrast or with impaired renal function. Also, to decrease radiation exposure, Chest MRI may be used rather than CT when repeated imaging is expected (i.e., surveillance).

OVERVIEW

MRI for Non-Parenchymal Masses³⁰

CT and MRI are similar in usefulness when imaging the chest wall and pleura. The main advantages of MRI are lack or radiation, superior contrast resolution for delineation of anatomy, evaluation of local invasion, greater ability to image in "unconventional planes" and real time imaging capabilities. CT is still the gold standard for evaluation parenchymal disease; however, MR is also now being considered in the assessment of endometriosis, lung nodules and lung cancer staging. The lack of standardized protocols and experience in interpretation still limits the usefulness of non-vascular chest MRI.

Due to the capability of MR to distinguish certain fat and fluid characteristics, MR can be superior to CT for evaluating mediastinal masses. The presence of microscopic fat allows MR to distinguish thymic hyperplasia from mass. Similarly, because of macroscopic fat, MR is useful in evaluating dermoid cysts teratomas, thymolipomas, lipomas and liposarcomas. MRI can also differentiate simple from complex cystic lesions better than CT, and is thus useful for evaluating cystic mediastinal masses, such as thymic, foregut duplication or pericardial cysts and lymphatic malformations.

Page **3** of **8** Chest (Thorax) MRI



Finally, MRI can help differentiate types of neurogenic tumors (schwannomas, neurofibromas and ganglioneuromas) that may have similar CT features, to evaluate of intraspinal and neural extension of the tumor, as well as to assess adherence or invasion of a mediastinal mass to adjacent structures.

MRI and Myasthenia Gravis – Myasthenia Gravis is a chronic autoimmune disease characterized by weakness of the skeletal muscles causing fatigue and exhaustion that is aggravated by activity and relieved by rest. It most often affects the ocular and other cranial muscles and is thought to be caused by the presence of circulating antibodies. Symptoms include ptosis, diplopia, chewing difficulties, and dysphagia. Thymoma has a known association with myasthenia. Contrast-enhanced MRI may be used to identify the presence of a mediastinal mass suggestive of myasthenia gravis in patients with renal failure or allergy to contrast material.

MRI and Thoracic Outlet Syndrome – Thoracic outlet syndrome is a group of disorders involving compression at the superior thoracic outlet that affects the brachial plexus, the subclavian artery, and veins. It refers to neurovascular complaints due to compression of the brachial plexus or the subclavian vessels. Magnetic resonance multi-plane imaging shows bilateral images of the thorax and brachial plexus and can demonstrate the compression of the brachial plexus and venous obstruction.

MRI and Brachial Plexus - MRI is the only diagnostic tool that accurately provides high resolution imaging of the brachial plexus. The brachial plexus is formed by the cervical ventral rami of the lower cervical and upper thoracic nerves which arise from the cervical spinal cord, exit the bony confines of the cervical spine, and traverse along the soft tissues of the neck, upper chest, and course into the arms.



REFERENCES

1. Azizad S, Sannananja B, Restrepo CS. Solid Tumors of the Mediastinum in Adults. *Semin Ultrasound CT MR*. Jun 2016;37(3):196-211. doi:10.1053/j.sult.2016.03.002

2. Carter BW, Benveniste MF, Betancourt SL, et al. Imaging Evaluation of Malignant Chest Wall Neoplasms. *Radiographics*. Sep-Oct 2016;36(5):1285-306. doi:10.1148/rg.2016150208

3. Carter BW, Benveniste MF, Truong MT, Marom EM. State of the Art: MR Imaging of Thymoma. *Magn Reson Imaging Clin N Am*. May 2015;23(2):165-77.

doi:10.1016/j.mric.2015.01.005

4. Carter BW, Gladish GW. MR Imaging of Chest Wall Tumors. *Magn Reson Imaging Clin N Am*. May 2015;23(2):197-215. doi:10.1016/j.mric.2015.01.007

5. Carter BW, Betancourt SL, Benveniste MF. MR Imaging of Mediastinal Masses. *Top Magn Reson Imaging*. Aug 2017;26(4):153-165. doi:10.1097/rmr.00000000000134

6. Hochhegger B, Marchiori E, Sedlaczek O, et al. MRI in lung cancer: a pictorial essay. *Br J Radiol*. Jul 2011;84(1003):661-8. doi:10.1259/bjr/24661484

7. Mullan CP, Madan R, Trotman-Dickenson B, Qian X, Jacobson FL, Hunsaker A. Radiology of chest wall masses. *AJR Am J Roentgenol*. Sep 2011;197(3):W460-70. doi:10.2214/ajr.10.7259 8. Kumar R. Myasthenia gravis and thymic neoplasms: A brief review. *World J Clin Cases*. Dec 16 2015;3(12):980-3. doi:10.12998/wjcc.v3.i12.980

9. Ferreira Tda A, Chagas IS, Ramos RT, Souza EL. Congenital thoracic malformations in pediatric patients: two decades of experience. *J Bras Pneumol*. Mar-Apr 2015;41(2):196-9. doi:10.1590/s1806-37132015000004374

10. Hellinger JC, Daubert M, Lee EY, Epelman M. Congenital thoracic vascular anomalies: evaluation with state-of-the-art MR imaging and MDCT. *Radiol Clin North Am*. Sep 2011;49(5):969-96. doi:10.1016/j.rcl.2011.06.013

11. Karaosmanoglu AD, Khawaja RD, Onur MR, Kalra MK. CT and MRI of aortic coarctation: preand postsurgical findings. *AJR Am J Roentgenol*. Mar 2015;204(3):W224-33. doi:10.2214/ajr.14.12529

12. Poletto E, Mallon MG, Stevens RM, CM A. Imaging Review of Aortic Vascular Rings and Pulmonary Sling. *J Am Osteopath Coll Radiol*. 2017;6(2):5-14.

13. Mansukhani KA. Electrodiagnosis in traumatic brachial plexus injury. *Ann Indian Acad Neurol*. Jan 2013;16(1):19-25. doi:10.4103/0972-2327.107682

14. Vijayasarathi A, Chokshi FH. MRI of the brachial plexus: A practical review. *Appl Radiol*. 2016;45(4):9-18.

15. Woods JC, Wild JM, Wielpütz MO, et al. Current state of the art MRI for the longitudinal assessment of cystic fibrosis. *J Magn Reson Imaging*. Nov 2020;52(5):1306-1320. doi:10.1002/jmri.27030

16. Zurkiya O, Ganguli S, Kalva SP, et al. ACR Appropriateness Criteria[®] Thoracic Outlet Syndrome. *J Am Coll Radiol*. May 2020;17(5s):S323-s334. doi:10.1016/j.jacr.2020.01.029

17. Friedman T, Quencer KB, Kishore SA, Winokur RS, Madoff DC. Malignant Venous Obstruction: Superior Vena Cava Syndrome and Beyond. *Semin Intervent Radiol*. Dec 2017;34(4):398-408. doi:10.1055/s-0037-1608863



18. Osiro S, Zurada A, Gielecki J, Shoja MM, Tubbs RS, Loukas M. A review of subclavian steal syndrome with clinical correlation. *Med Sci Monit*. May 2012;18(5):Ra57-63. doi:10.12659/msm.882721

19. Potter BJ, Pinto DS. Subclavian steal syndrome. *Circulation*. Jun 3 2014;129(22):2320-3. doi:10.1161/circulationaha.113.006653

20. Chavhan GB, Batmanabane V, Muthusami P, Towbin AJ, Borschel GH. MRI of thoracic outlet syndrome in children. *Pediatr Radiol*. Sep 2017;47(10):1222-1234. doi:10.1007/s00247-017-3854-5

 Povlsen S, Povlsen B. Diagnosing Thoracic Outlet Syndrome: Current Approaches and Future Directions. *Diagnostics (Basel)*. Mar 20 2018;8(1)doi:10.3390/diagnostics8010021
 Keser G, Direskeneli H, Aksu K. Management of Takayasu arteritis: a systematic review. *Rheumatology (Oxford)*. May 2014;53(5):793-801. doi:10.1093/rheumatology/ket320

23. Barman M. Acute aortic dissection. *ESC e-J Cardio Pract*. 2014;12(25):02Jul2014. doi:https://www.escardio.org/Journals/E-Journal-of-Cardiology-Practice/Volume-12/Acute-aortic-dissection

24. American College of Radiology. ACR Appropriateness Criteria[®] Thoracic Aorta Interventional Planning and Follow-up. American College of Radiology. Updated 2017. Accessed November 20, 2022. https://acsearch.acr.org/docs/3099659/Narrative/

25. Ascha M, Renapurkar RD, Tonelli AR. A review of imaging modalities in pulmonary hypertension. *Ann Thorac Med*. Apr-Jun 2017;12(2):61-73. doi:10.4103/1817-1737.203742

26. Rose-Jones LJ, McLaughlin VV. Pulmonary hypertension: types and treatments. *Curr Cardiol Rev*. 2015;11(1):73-9. doi:10.2174/1573403x09666131117164122

27. Pascall E, Tulloh RM. Pulmonary hypertension in congenital heart disease. *Future Cardiol*. Jul 2018;14(4):343-353. doi:10.2217/fca-2017-0065

28. Sancak T, Cangir AK, Atasoy C, Ozdemir N. The role of contrast enhanced three-dimensional MR angiography in pulmonary sequestration. *Interact Cardiovasc Thorac Surg*. Dec 2003;2(4):480-2. doi:10.1016/s1569-9293(03)00118-x

 Kolandaivelu A. Role of Cardiac Imaging (CT/MR) Before and After RF Catheter Ablation in Patients with Atrial Fibrillation. *J Atr Fibrillation*. Aug-Sep 2012;5(2):523. doi:10.4022/jafib.523
 Nguyen ET, Bayanati H, Bilawich AM, et al. Canadian Society of Thoracic

Radiology/Canadian Association of Radiologists Clinical Practice Guidance for Non-Vascular Thoracic MRI. *Can Assoc Radiol J.* Nov 2021;72(4):831-845. doi:10.1177/0846537121998961



POLICY HISTORY

Date	Summary
April 2023	 Updates on mass imaging and chest wall imaging General Information moved to beginning of guideline with added statement on clinical indications not addressed in this guideline Added statement regarding further evaluation of indeterminate findings on prior imaging
March 2022	Updated references



Reviewed / Approved by NIA Clinical Guideline Committee

Disclaimer: National Imaging Associates, Inc. (NIA) authorization policies do not constitute medical advice and are not intended to govern or otherwise influence the practice of medicine. These policies are not meant to supplant your normal procedures, evaluation, diagnosis, treatment and/or care plans for your patients. Your professional judgement must be exercised and followed in all respects with regard to the treatment and care of your patients. These policies apply to all Evolent Health LLC subsidiaries including, but not limited to, National Imaging Associates ("NIA"). The policies constitute only the reimbursement and coverage guidelines of NIA. Coverage for services varies for individual members in accordance with the terms and conditions of applicable Certificates of Coverage, Summary Plan Descriptions, or contracts with governing regulatory agencies. NIA reserves the right to review and update the guidelines at its sole discretion. Notice of such changes, if necessary, shall be provided in accordance with the terms and conditions of provider agreements and any applicable laws or regulations.





*National Imaging Associates, Inc.		
Clinical guidelines	Original Date: September 1997	
CHEST MRA/MRV		
CPT Codes: 71555	Last Revised Date: April 2023	
Guideline Number: NIA_CG_022-2	Implementation Date: January 2024	

GENERAL INFORMATION

- It is an expectation that all patients receive care/services from a licensed clinician. All appropriate supporting documentation, including recent pertinent office visit notes, laboratory data, and results of any special testing must be provided. If applicable: All prior relevant imaging results and the reason that alternative imaging cannot be performed must be included in the documentation submitted.
- Where a specific clinical indication is not directly addressed in this guideline, medical necessity determination will be made based on widely accepted standard of care criteria. These criteria are supported by evidence-based or peer-reviewed sources such as medical literature, societal guidelines and state/national recommendations.

INDICATIONS FOR CHEST MRA

Chest Magnetic Resonance Angiography (MRA) is ordered for evaluation of the intrathoracic blood vessels. Chest MRI and Chest MRA should not be approved at the same time.

Vascular Disease

- Superior vena cava (SVC) syndrome¹
- Subclavian Steal Syndrome after positive or inconclusive ultrasound^{2, 3}
- Thoracic Outlet Syndrome⁴⁻⁶
- Takayasu's arteritis⁷
- Clinical concern for acute aortic dissection^{8,9}
 - o Sudden painful ripping sensation in the chest or back and may include
 - New diastolic murmur
 - Cardiac tamponade
 - Distant heart sounds
 - Hypotension or shock
- For MRPA (MR Pulmonary Angiography) in patients with intermediate pretest probability with a positive D-dimer or high pretest probability (but only at centers that

Page **1** of **9** Chest MRA_MRV routinely perform it well and only for patients for whom standard tests are contraindicated)

• Risk can be determined by the parameters detailed in Background section

Initial/Screening for Thoracic Aortic Disease¹⁰⁻¹²

- Echocardiogram or chest x-ray show aneurysm
- Screening of first-degree relatives of individuals with a thoracic aortic aneurysm (defined as <u>></u> 50% above normal) or dissection
- Evaluation in patients with known or suspected connective tissue disease or genetic condition that predisposes to aortic aneurysm or dissection, such as Marfan's, Ehlers-Danlos, get a one-time study or for Loeys-Dietz syndrome- allow imaging at diagnosis and then every two years, or more frequently if abnormalities are found (Imaging may include head, neck, chest, abdomen and pelvis)(MRA preferred due to cumulative radiation risk)
- Screening of the thoracic aorta after a diagnosis of a bicuspid aortic valve (dilation of the ascending aorta may not be seen on echocardiogram)^{13, 14}
 - o If normal, reimage every three to five years
- Screening of first-degree relatives of patients with a bicuspid aortic valve
- Turner's syndrome Screen for coarctation or aneurysm of the thoracic aorta
 - o If normal results, screen every 5-10 years
 - o If abnormal, screen annually
- Suspected vascular cause of dysphagia or expiratory wheezing with other imaging is suggestive or inconclusive

Follow-up after established Thoracic Aneurysm¹⁴⁻¹⁶

- Six months follow-up after initial finding of a dilated thoracic aorta, for assessment of rate of change
 - Aortic Root or Ascending Aorta (in cm)
 - 3.5 to 4.4 annual
 - 4.5 to 5.5 or growth rate ≥ 0.5cm/year every 6 months
 - o Genetically mediated (Marfan syndrome, Aortic Root or Ascending Aorta) (in cm)
 - 3.5 to 4.4 annual
 - 4.5 to 5.5 or growth rate ≥ 0.5cm/year every 6 months
 - Surgery generally recommended over 5.0cm
 - Descending Aorta (in cm)¹⁷
 - 4.0 to 5.0 annual
 - 5.0 to 6.0 every 6 months
- Follow-up post medical treatment of aortic dissection:
 - Acute dissection: 1 month, 6 months, then annually
 - Chronic dissection: annually
- Follow-up TEVAR surveillance at 1 month, then 1 year post op if stable, then annually

Page **2** of **9** Chest MRA_MRV

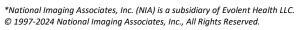



- Follow-up open repair if no residual aortopathy within first post op year, then every 5 years (if have residual aortopathy or abnormal findings on surveillance, annual follow-up if needed)
- Re-evaluation of known ascending aortic dilation or history of aortic dissection with a change in clinical status or cardiac exam or when findings may alter management

Congenital Malformations

- Thoracic malformation on other imaging (chest x-ray, echocardiogram, gastrointestinal study, or inconclusive CT)¹⁵⁻¹⁸
- Congenital heart disease with pulmonary hypertension¹⁹ or vascular anomalies
- Pulmonary Sequestration²⁰

Pulmonary Hypertension based on other testing^{21, 22}

- Echocardiogram
- Right heart catheterization

Atrial fibrillation with ablation planned²³

Pre-operative/procedural evaluation

- Pre-operative evaluation for a planned surgery or procedure
- Pre-transplant CT or CTA/MRA chest approvable for surgical planning (to evaluate for vascular anatomy, mediastinal pathology, malignancy screening etc.)

Post-operative/procedural evaluation

- Post-operative complications^{24, 25}
- See above indications for TAA follow up

Chest MRA and Abdomen MRA or Abdomen/Pelvis MRA

- Transcatheter Aortic Valve Replacement (TAVR)
- Acute aortic dissection
- Takayasu's arteritis
- Post-operative complications
- To evaluate for an embolic source of lower extremity vascular disease (may also approved as a combination chest MRA, Abdominal MRA and a single LE MRA when LE runoff disease needs to be evaluated as well). Echocardiography is also needed, since the heart is the most commonly reported source of lower extremity emboli i, accounting for 55 to 87 percent of events.

Other Indications

Page **3** of **9** Chest MRA_MRV



Further evaluation of indeterminate findings on prior imaging (unless follow up is otherwise specified within the guideline):

- For initial evaluation of an inconclusive finding on a prior imaging report that requires further clarification
- One follow-up exam of a prior indeterminate MR/CT finding to ensure no suspicious interval change has occurred. (No further surveillance unless specified as highly suspicious or change was found on last follow-up exam.)

BACKGROUND

Magnetic resonance angiography (MRA) is a noninvasive technique used to provide crosssectional and projection images of the thoracic vasculature, including large- and medium-sized vessels, e.g., the thoracic aorta. MRA provides images of both normal and diseased blood vessels, and it quantifies blood flow through these vessels. Successful vascular depiction relies on the proper imaging pulse sequences. MRA may use a contrast agent, gadolinium, which is non-iodine-based, for better visualization. It can be used in patients who have history of contrast allergy and who are at high risk of kidney failure.

OVERVIEW

Coarctation of the Aorta – One of the most common congenital vascular anomalies is coarctation of the aorta, characterized by obstruction of the juxtaductal aorta. Clinical symptoms, e.g., murmur, systemic hypertension, difference in blood pressure in upper and lower extremities, absent femoral or pedal pulses, may be present. Gadolinium-enhanced 3D MRA may assist in preoperative planning as it provides angiographic viewing of the aorta, the arch vessels, and collateral vessels. It may also assist in the identification of postoperative complications.

Pulmonary Embolism (PE) –Studies show mixed results regarding the value of MRA versus CTA in detecting pulmonary embolism. A systematic review and meta-analysis found MRA to be inferior to CTA in detecting PE. Therefore, MRA should be used only if CTA is not available or contraindicated in a specific patient.²⁶

Central Venous Thrombosis – CTA/MRA is useful in the identification of venous thrombi. Venous thrombosis can be evaluated by gadolinium-enhanced 3D MRA as an alternative to CTA, which may not be clinically feasible due to allergy to iodine contrast media or renal insufficiency.

MRI and Patent Ductus Arteriosus – Patent ductus arteriosus (PDA) is a congenital heart problem in which the ductus arteriosus does not close after birth. It remains patent allowing oxygen-rich blood from the aorta to mix with oxygen-poor blood from the pulmonary artery. MRI can depict the precise anatomy of a PDA to aid in clinical decisions. It allows imaging in



multiple planes without a need for contrast administration. Patients are not exposed to ionizing radiation.

Other MRA Indications – MRA is useful in the assessment for postoperative complications of pulmonary venous stenosis.

Page **5** of **9** Chest MRA_MRV

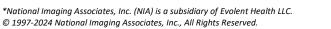



REFERENCES

1. Friedman T, Quencer KB, Kishore SA, Winokur RS, Madoff DC. Malignant Venous Obstruction: Superior Vena Cava Syndrome and Beyond. *Semin Intervent Radiol*. Dec 2017;34(4):398-408. doi:10.1055/s-0037-1608863

2. Osiro S, Zurada A, Gielecki J, Shoja MM, Tubbs RS, Loukas M. A review of subclavian steal syndrome with clinical correlation. *Med Sci Monit*. May 2012;18(5):Ra57-63. doi:10.12659/msm.882721

3. Potter BJ, Pinto DS. Subclavian steal syndrome. *Circulation*. Jun 3 2014;129(22):2320-3. doi:10.1161/circulationaha.113.006653

4. American College of Radiology. ACR Appropriateness Criteria[®] Thoracic Outlet Syndrome. American College of Radiology. Updated 2019. Accessed November 20, 2022. https://acsearch.acr.org/docs/3083061/Narrative/

5. Chavhan GB, Batmanabane V, Muthusami P, Towbin AJ, Borschel GH. MRI of thoracic outlet syndrome in children. *Pediatr Radiol*. Sep 2017;47(10):1222-1234. doi:10.1007/s00247-017-3854-5

6. Povlsen S, Povlsen B. Diagnosing Thoracic Outlet Syndrome: Current Approaches and Future Directions. *Diagnostics (Basel)*. Mar 20 2018;8(1)doi:10.3390/diagnostics8010021

7. Keser G, Direskeneli H, Aksu K. Management of Takayasu arteritis: a systematic review. *Rheumatology (Oxford)*. May 2014;53(5):793-801. doi:10.1093/rheumatology/ket320

8. Barman M. Acute aortic dissection. *ESC e-J Cardio Pract*. 2014;12(25):02Jul2014. doi:https://www.escardio.org/Journals/E-Journal-of-Cardiology-Practice/Volume-12/Acuteaortic-dissection

9. American College of Radiology. ACR Appropriateness Criteria[®] Thoracic Aorta Interventional Planning and Follow-up. American College of Radiology. Updated 2017. Accessed November 20, 2022. https://acsearch.acr.org/docs/3099659/Narrative/

10. Erbel R, Aboyans V, Boileau C, et al. 2014 ESC Guidelines on the diagnosis and treatment of aortic diseases: Document covering acute and chronic aortic diseases of the thoracic and abdominal aorta of the adult. The Task Force for the Diagnosis and Treatment of Aortic Diseases of the European Society of Cardiology (ESC). *Eur Heart J*. Nov 1 2014;35(41):2873-926. doi:10.1093/eurheartj/ehu281

11. Hannuksela M, Stattin EL, Johansson B, Carlberg B. Screening for Familial Thoracic Aortic Aneurysms with Aortic Imaging Does Not Detect All Potential Carriers of the Disease. *Aorta (Stamford)*. Feb 2015;3(1):1-8. doi:10.12945/j.aorta.2015.14-052

12. Hiratzka LF, Bakris GL, Beckman JA, et al. 2010

ACCF/AHA/AATS/ACR/ASA/SCA/SCAI/SIR/STS/SVM guidelines for the diagnosis and management of patients with Thoracic Aortic Disease: a report of the American College of Cardiology Foundation/American Heart Association Task Force on Practice Guidelines, American Association for Thoracic Surgery, American College of Radiology, American Stroke Association, Society of Cardiovascular Anesthesiologists, Society for Cardiovascular Angiography and Interventions, Society of Interventional Radiology, Society of Thoracic Surgeons, and Society for



Vascular Medicine. *Circulation*. Apr 6 2010;121(13):e266-369.

doi:10.1161/CIR.0b013e3181d4739e

13. Borger MA, Fedak PWM, Stephens EH, et al. The American Association for Thoracic Surgery consensus guidelines on bicuspid aortic valve-related aortopathy: Full online-only version. *J Thorac Cardiovasc Surg*. Aug 2018;156(2):e41-e74. doi:10.1016/j.jtcvs.2018.02.115

14. Verma S, Siu SC. Aortic dilatation in patients with bicuspid aortic valve. *N Engl J Med*. May 15 2014;370(20):1920-9. doi:10.1056/NEJMra1207059

15. Ferreira Tda A, Chagas IS, Ramos RT, Souza EL. Congenital thoracic malformations in pediatric patients: two decades of experience. *J Bras Pneumol*. Mar-Apr 2015;41(2):196-9. doi:10.1590/s1806-37132015000004374

16. Hellinger JC, Daubert M, Lee EY, Epelman M. Congenital thoracic vascular anomalies: evaluation with state-of-the-art MR imaging and MDCT. *Radiol Clin North Am*. Sep 2011;49(5):969-96. doi:10.1016/j.rcl.2011.06.013

17. Poletto E, Mallon MG, Stevens RM, CM A. Imaging Review of Aortic Vascular Rings and Pulmonary Sling. *J Am Osteopath Coll Radiol*. 2017;6(2):5-14.

18. Karaosmanoglu AD, Khawaja RD, Onur MR, Kalra MK. CT and MRI of aortic coarctation: preand postsurgical findings. *AJR Am J Roentgenol*. Mar 2015;204(3):W224-33. doi:10.2214/ajr.14.12529

19. Pascall E, Tulloh RM. Pulmonary hypertension in congenital heart disease. *Future Cardiol*. Jul 2018;14(4):343-353. doi:10.2217/fca-2017-0065

20. Sancak T, Cangir AK, Atasoy C, Ozdemir N. The role of contrast enhanced three-dimensional MR angiography in pulmonary sequestration. *Interact Cardiovasc Thorac Surg*. Dec 2003;2(4):480-2. doi:10.1016/s1569-9293(03)00118-x

 Ascha M, Renapurkar RD, Tonelli AR. A review of imaging modalities in pulmonary hypertension. *Ann Thorac Med*. Apr-Jun 2017;12(2):61-73. doi:10.4103/1817-1737.203742
 Rose-Jones LJ, McLaughlin VV. Pulmonary hypertension: types and treatments. *Curr Cardiol Rev*. 2015;11(1):73-9. doi:10.2174/1573403x09666131117164122

23. Kolandaivelu A. Role of Cardiac Imaging (CT/MR) Before and After RF Catheter Ablation in Patients with Atrial Fibrillation. *J Atr Fibrillation*. Aug-Sep 2012;5(2):523. doi:10.4022/jafib.523
24. Bennett KM, Kent KC, Schumacher J, Greenberg CC, Scarborough JE. Targeting the most important complications in vascular surgery. *J Vasc Surg*. Mar 2017;65(3):793-803. doi:10.1016/j.jvs.2016.08.107

25. Choudhury M. Postoperative management of vascular surgery patients: a brief review. *Clin Surg*. 2017;2:1584.

26. Li J, Feng L, Li J, Tang J. Diagnostic accuracy of magnetic resonance angiography for acute pulmonary embolism - a systematic review and meta-analysis. *Vasa*. 2016;45(2):149-54. doi:10.1024/0301-1526/a000509

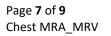



POLICY HISTORY

Date	Summary
April 2023	 Simplified PE indications and removed other details from background) Clarified and updated follow up after repair of TAA General Information moved to beginning of guideline with added statement on clinical indications not addressed in this guideline Added statement regarding further evaluation of indeterminate findings on prior imaging
March 2022	No significant changes

Page **8** of **9** Chest MRA_MRV



Reviewed / Approved by NIA Clinical Guideline Committee

Disclaimer: National Imaging Associates, Inc. (NIA) authorization policies do not constitute medical advice and are not intended to govern or otherwise influence the practice of medicine. These policies are not meant to supplant your normal procedures, evaluation, diagnosis, treatment and/or care plans for your patients. Your professional judgement must be exercised and followed in all respects with regard to the treatment and care of your patients. These policies apply to all Evolent Health LLC subsidiaries including, but not limited to, National Imaging Associates ("NIA"). The policies constitute only the reimbursement and coverage guidelines of NIA. Coverage for services varies for individual members in accordance with the terms and conditions of applicable Certificates of Coverage, Summary Plan Descriptions, or contracts with governing regulatory agencies. NIA reserves the right to review and update the guidelines at its sole discretion. Notice of such changes, if necessary, shall be provided in accordance with the terms and conditions of provider agreements and any applicable laws or regulations.





*National Imaging Associates, Inc.	
Clinical guideline CERVICAL SPINE CT	Original Date: September 1997
CPT Codes: 72125, 72126, 72127	Last Revised Date: May 2023
Guideline Number: NIA_CG_041	Implementation Date: January 2024

GENERAL INFORMATION

- It is an expectation that all patients receive care/services from a licensed clinician. All appropriate supporting documentation, including recent pertinent office visit notes, laboratory data, and results of any special testing must be provided. If applicable: All prior relevant imaging results and the reason that alternative imaging cannot be performed must be included in the documentation submitted.
- Where a specific clinical indication is not directly addressed in this guideline, medical necessity determination will be made based on widely accepted standard of care criteria. These criteria are supported by evidence-based or peer-reviewed sources such as medical literature, societal guidelines and state/national recommendations.

INDICATIONS FOR CERVICAL SPINE CT

⁺If there is a combination request* for an overlapping body part, either requested at the same time or sequentially (within the past 3 months), the results of the prior study should be:

- Inconclusive or show a need for additional or follow-up imaging evaluation OR
- The office notes should clearly document an indication why overlapping imaging is needed and how it will change management for the patient.

(*Unless approvable in the <u>combination section</u> as noted in the guidelines)

For evaluation of neurologic deficits when Cervical Spine MRI is contraindicated or inappropriate¹⁻⁴

- With any of the following new neurological deficits documented on physical exam
 - Extremity muscular weakness (and not likely caused by plexopathy or peripheral neuropathy)
 - Pathologic (e.g., Babinski, Lhermitte's sign, Chaddock Sign, Hoffman's and other upper motor neuron signs); OR abnormal deep tendon reflexes (and not likely caused by plexopathy, or peripheral neuropathy)

Page **1** of **18** Cervical Spine CT

- Absent/decreased sensory changes along a particular cervical dermatome (nerve distribution): pin prick, touch, vibration, proprioception, or temperature (and not likely caused by plexopathy or peripheral neuropathy)
- o Upper or lower extremity increase muscle tone/spasticity
- New onset bowel or bladder dysfunction (e.g., retention or incontinence)—not related to an inherent bowel or bladder process
- o Gait abnormalities (see <u>Table 1</u> below for more details)
- Suspected cord compression with any neurological deficits as listed above

For evaluation of neck pain with any of the following when Cervical Spine MRI is contraindicated⁵

- With new or worsening objective <u>neurologic deficits</u> on exam, as above
- Failure of <u>conservative treatment</u>* for at least six (6) weeks within the last six (6) months⁶
- With progression or worsening of symptoms during the course of <u>conservative</u> <u>treatment</u>*
- With an abnormal electromyography (EMG) or nerve conduction study (if performed) indicating a cervical radiculopathy. (EMG is not recommended to determine the cause of axial lumbar, thoracic, or cervical spine pain)⁷
- Isolated back pain in pediatric population^{8, 9} conservative care not required if red flags present. Red flags that prompt imaging include any of the following:
 - Age 5 or younger, OR
 - Constant pain, OR
 - Pain lasting > 4 weeks, **OR**
 - Abnormal neurologic examination, OR
 - Early morning stiffness and/or gelling, **OR**
 - Night pain that prevents or disrupts sleep, OR
 - Radicular pain, **OR**
 - Fever or weight loss or malaise, **OR**^{10, 11}
 - o Postural changes (e.g., kyphosis or scoliosis), OR
 - Limp (or refusal to walk in a younger child)

As part of initial pre-operative/post-operative/procedural evaluation ("CT best examination to assess for hardware complication, extent of fusion and pseudarthrosis"^{12, 13} and MRI for cord, nerve root compression, disc pathology, or post-op infection)

Note: If ordered by Neurosurgeon or orthopedic surgeon for purposes of surgical planning, a contraindication to MRI is not required.

- For preoperative evaluation/planning
- CT discogram

Page 2 of 18 Cervical Spine CT

• Evaluation of post operative pseudoarthrosis after initial x-rays (CT should not be done before 6 months after surgery)



- CSF leak highly suspected and supported by patient history and/or physical exam findings (leak (known or suspected spontaneous (idiopathic) intracranial hypotension (SIH), post lumbar puncture headache, post spinal surgery headache, orthostatic headache, rhinorrhea or otorrhea, or cerebrospinal-venous fistula -preferred exam CT myelogram))¹⁴
- A follow-up study may be needed to help evaluate a patient's progress after treatment, procedure, intervention, or surgery in the last 6 months. Documentation requires a medical reason that clearly indicates why additional imaging is needed for the type and area(s) requested (routine surveillance post-op not indicated without symptoms)
- Surgical infection as evidenced by signs/symptoms, laboratory, or prior imaging findings
- New or changing neurological deficits or symptoms post-operatively^{12, 15} see <u>neurological deficit</u> section above.
- When combo requests (see <u>above statement</u>⁺) are submitted (i.e., MRI and CT of the spine), the office notes should clearly document the need for both studies to be done simultaneously (e.g., the need for both soft tissue and bony anatomy is required)¹⁶
 - Combination requests where both cervical spine CT and MRI cervical spine are both approvable (not an all-inclusive list):
 - OPLL (Ossification of posterior longitudinal ligament)¹⁷
 - Pathologic or complex fractures
 - Malignant process of spine with both bony and soft tissue involvement
 - Unstable craniocervical junction
 - Clearly documented indication for bony and soft tissue abnormality where assessment will change management for the patient

For evaluation of suspected myelopathy when Cervical Spine MRI is contraindicated¹⁸⁻²²

- Does **NOT** require conservative care
- Progressive symptoms including hand clumsiness, worsening handwriting, difficulty with grasping and holding objects, diffuse numbness in the hands, pins and needles sensation, increasing difficulty with balance and ambulation
- Any of the <u>neurological deficits</u> as noted above

For evaluation of trauma or acute injury²³

- Presents with any of the following <u>neurological deficits</u> as above
- With progression or worsening of symptoms during the course of <u>conservative</u> <u>treatment</u>*
- History of underlying spinal abnormalities (i.e., ankylosing spondylitis) (Both MRI and CT are approvable)^{24, 25}
- When the patient is clinically unevaluable or there are preliminary imaging findings (x-ray or CT) needing further evaluation
- When office notes specify the patient meets NEXUS (National Emergency X-Radiography Utilization Study) or CCR (Canadian Cervical Rules) criteria for imaging²³:
 - CT for initial imaging



- MRI when suspect spinal cord or nerve root injury or when patient is obtunded, and CT is negative
- CT or MRI for treatment planning of unstable spine

("MRI and CT provide complementary information. When indicated it is appropriate to perform both examinations"²³)

For evaluation of known fracture or new compression fractures with worsening neck pain^{23, 26}

- To assess union of a fracture when physical examination, plain radiographs, or prior imaging suggest delayed or non-healing
- To determine the position of fracture fragments
- With history of malignancy (if MRI is contraindicated or cannot be performed)
- With an associated new focal <u>neurologic deficit</u> as above²⁷
- Prior to a planned surgery/intervention or if the results of the CT will change management

CT myelogram: When MRI cannot be performed/contraindicated/surgeon preference^{14, 28-32}

- When signs and symptoms inconsistent or not explained by the MRI findings
- Demonstration of the site of a CSF leak (known or suspected spontaneous (idiopathic) intracranial hypotension (SIH), post lumbar puncture headache, post spinal surgery headache, orthostatic headache, rhinorrhea or otorrhea, or cerebrospinal-venous fistula)
- Surgical planning, especially regarding to the nerve roots or evaluation of dural sac
- Evaluation of suspected brachial plexus or nerve root injury in the neonate

For evaluation of tumor, cancer, or metastasis with any of the following:

(MRI is usually the preferred study- CT may be needed to further characterize solitary indeterminate lesions seen on MRI)^{9, 33, 34}

- Primary tumor
 - o Initial staging primary spinal tumor³⁵
 - Follow-up of known primary cancer of patient undergoing active treatment within the past year or as per surveillance imaging guidance for that cancer
 - Known spinal tumor with new signs or symptoms (e.g., new or increasing nontraumatic pain, physical, laboratory, and/or imaging findings)
 - With an associated new focal <u>neurologic deficit</u> as above²⁷
- Metastatic tumor
 - With evidence of metastasis on bone scan needing further clarification OR inconclusive findings on a prior imaging exam
 - O With an associated new focal neurologic deficit²⁷
 - Known malignancy with new signs or symptoms (e.g., new or increasing nontraumatic pain, radiculopathy or neck pain that occurs at night and wakes the patient from sleep with known active cancer, physical, laboratory, and/or imaging findings) in a tumor that tends to metastasize to the spine^{9, 36}



Other Indications

Further evaluation of indeterminate findings on prior imaging (unless follow up is otherwise specified within the guideline):

- For initial evaluation of an inconclusive finding on a prior imaging report that requires further clarification. When MRI cannot be performed, is contraindicated, or CT is preferred to characterize the finding⁹
- One follow-up exam of a prior indeterminate MR/CT finding to ensure no suspicious interval change has occurred. (No further surveillance unless specified as highly suspicious or change was found on last follow-up exam). When MRI cannot be performed, is contraindicated, or CT is preferred to characterize the finding.⁹ When MRI cannot be performed, is contraindicated, or CT is preferred to characterize the finding⁹

Indication for combination studies for the initial pre-therapy staging of cancer, OR active monitoring for recurrence as clinically indicated OR evaluation of suspected metastases

<u><</u> 5 concurrent studies to include CT or MRI of any of the following areas as appropriate depending on the cancer: Neck, Abdomen, Pelvis, Chest, Brain, Cervical Spine, Thoracic Spine, or Lumbar Spine

For evaluation of known or suspected infection (osteomyelitis)/abscess when Cervical Spine MRI is contraindicated³⁷

- As evidenced by signs and/or symptoms, laboratory (i.e., abnormal white blood cell count, ESR and/or CRP) or prior imaging findings³⁸
- Follow-up imaging of infection
 - With worsening symptoms/laboratory values (i.e., white blood cell count, ESR/CRP) or radiographic findings³⁹

For evaluation of known or suspected inflammatory disease or atlantoaxial instability when MRI is contraindicated or for surgical treatment planning:

- In rheumatoid arthritis with neurologic signs/symptoms, or evidence of subluxation on radiographs (lateral radiograph in flexion and neutral should be the initial study)^{40, 41}
 - Patients with negative radiographs but symptoms suggestive of cervical instability or in patients with neurologic deficits
- High-risk disorders affecting the atlantoaxial articulation, such as Down syndrome, Marfan syndrome with neurological signs/symptoms, abnormal neurological exam, or evidence of abnormal or inconclusive radiographs of the cervical spine⁴²
- Spondyloarthropathies, known or suspected
 - Ankylosing Spondylitis/Spondyloarthropathies with non-diagnostic or indeterminate x-ray and appropriate rheumatology workup

For evaluation of spine abnormalities related to immune system suppression, e.g., HIV, chemotherapy, leukemia, or lymphoma when Cervical Spine MRI is contraindicated^{37, 43}

Page **5** of **18** Cervical Spine CT • As evidenced by signs/symptoms, laboratory, or prior imaging findings

Other Indications for a Cervical Spine CT when MRI is contraindicated or cannot be performed

(Note- See <u>combination requests</u>, below, for initial advanced imaging assessment and preoperatively)

- Tethered cord or spinal dysraphism (known or suspected), based on preliminary imaging, neurological exam, and/or high-risk cutaneous stigmata⁴⁴⁻⁴⁶
 - Known Arnold-Chiari syndrome (For <u>initial imaging</u> (one-time initial modality assessment) see combination below)
 - Known Chiari I malformation without syrinx or hydrocephalus, follow-up imaging after initial diagnosis with new or changing signs/symptoms or exam findings consistent with spinal cord pathology⁴⁷
 - o Known Chiari II (Arnold-Chiari syndrome), III, or IV malformation
 - Achondroplasia (one Cervical Spine MRI to assess the craniocervical junction, as early as possible (even in asymptomatic cases)^{48, 49}
- Syrinx or syringomyelia (known or suspected)
 - With neurologic findings and/or predisposing conditions (e.g., Chiari malformation, prior trauma, neoplasm, arachnoiditis, severe spondylosis)⁵⁰
 - \circ $\;$ To further characterize a suspicious abnormality seen on prior imaging
 - Known syrinx with new/worsening symptoms
- Toe walking in a child with signs/symptoms of myelopathy localized to the Cervical Spine
- Suspected neuroinflammatory Conditions/Diseases (e.g., sarcoidosis, Behcet's)
 After detailed neurological exam and appropriate initial work up

Initial evaluation of trigeminal neuralgia not explained on recent Brain imaging

COMBINATION STUDIES WITH CERVICAL SPINE CT WHEN MRI IS CONTRAINDICATED OR CANNOT BE PERFORMED OR SURGEON PREFERENCE

Brain CT/Cervical CT

• For evaluation of known Arnold-Chiari Malformation

Cervical and Thoracic CT

- Initial evaluation of known or suspected syrinx or syringomyelia
 - With neurologic findings and/or predisposing conditions (e.g., Chiari malformation, prior trauma, neoplasm, arachnoiditis, severe spondylosis⁵⁰)
 - To further characterize a suspicious abnormality seen on prior imaging
 - Known syrinx with new/worsening symptom

Any combination of Cervical and/or Thoracic and/or Lumbar CTs:

Note: These body regions might be evaluated separately or in combination as documented in the clinical notes by physical examination findings (e.g., localization to a particular segment of the spinal cord), patient history, and other available information, including prior imaging.



Exception- Indications for combination studies^{51, 52}: Are approved indications as noted below and being performed in children who will need anesthesia for the procedure

- Any combination of these studies for:
 - Survey/complete initial assessment of infant/child with congenital scoliosis or juvenile idiopathic scoliosis under the age of 10⁵³⁻⁵⁵ (e.g., congenital scoliosis, idiopathic scoliosis, scoliosis with vertebral anomalies)
 - In the presence of neurological deficit, progressive spinal deformity, or for preoperative planning⁵⁶
 - Back pain with known vertebral anomalies (hemivertebrae, hypoplasia, agenesis, butterfly, segmentation defect, bars, or congenital wedging) in a child on preliminary imaging
 - Scoliosis with any of the following⁵⁷:
 - Progressive spinal deformity;
 - Neurologic deficit (new or unexplained);
 - Early onset;
 - Atypical curve (e.g., short segment, >30' kyphosis, left thoracic curve, associated organ anomalies);
 - Pre-operative planning; OR
 - When office notes clearly document how imaging will change management
- Arnold-Chiari malformations^{58, 59}
 - o Arnold-Chiari I
 - For evaluation of spinal abnormalities associated with initial diagnosis of Arnold-Chiari Malformation. (C/T/L spine due to association with tethered cord and syringomyelia), and initial imaging has not been completed^{44, 53}
 - Arnold-Chiari II-IV For initial evaluation and follow-up as appropriate
 - Usually associated with open and closed spinal dysraphism, particularly meningomyelocele)
- Tethered cord, or spinal dysraphism (known or suspected) based on preliminary imaging, neurological exam, and/or high-risk cutaneous stigmata,⁴⁴⁻⁴⁶ when anesthesia required for imaging⁶⁰ (e.g., meningomyelocele, lipomeningomyelocele, diastematomyelia, fatty/thickened filum terminale, and other spinal cord malformations)
- Oncological Applications (e.g., primary nervous system, metastatic)
 - Drop metastasis from brain or spine (imaging also includes brain; CT spine imaging in this scenario is usually CT myelogram)- See <u>Overview</u>
 - Suspected leptomeningeal carcinomatosis (LC)⁶¹- See Overview
 - Any combination of these for spinal survey in patient with metastases
 - o Tumor evaluation and monitoring in neurocutaneous syndromes
- CSF leak highly suspected and supported by patient history and/or physical exam findings (leak (known or suspected spontaneous (idiopathic) intracranial hypotension (SIH), post lumbar puncture headache, post spinal surgery headache, orthostatic



headache, rhinorrhea or otorrhea, or cerebrospinal-venous fistula -preferred exam CT myelogram))¹⁴

- CT myelogram when meets above guidelines and MRI is contraindicated or for surgical planning
- Post-procedure (discogram) CT

BACKGROUND

Computed tomography (CT) is performed for the evaluation of the cervical spine. CT may be used as the primary imaging modality, or it may complement other modalities. Primary indications for CT include conditions, e.g., traumatic, neoplastic, and infectious. CT is often used to study the cervical spine for conditions such as degenerative disc disease when MRI is contraindicated. CT provides excellent depiction of bone detail and is used in the evaluation of known fractures of the cervical spine and for evaluation of postoperative patients.

OVERVIEW

*Conservative Therapy – (Spine) should include a multimodality approach consisting of a combination of active and inactive components. Inactive components such as rest, ice, heat, modified activities, medical devices, acupuncture and/or stimulators, medications, injections (epidural, facet, bursal, and/or joint, not including trigger point), and diathermy can be utilized. Active modalities may consist of physical therapy, a physician-supervised home exercise program**, and/or osteopathic manipulative medicine (OMT) or chiropractic care when considered safe and appropriate.

****Home Exercise Program - (HEP)/ Therapy** – the following elements are required to meet guidelines for completion of conservative therapy^{13, 62}:

- Information provided on exercise prescription/plan AND
- Follow-up with member with documentation provided regarding lack of improvement (failed) after completion of HEP (after suitable 6-week period), or inability to complete HEP due to physical reason- i.e., increased pain, inability to physically perform exercises. (Patient inconvenience or noncompliance without explanation does not constitute "inability to complete" HEP).
- Dates and duration of failed PT, physician-supervised HEP, or chiropractic treatment should be documented in the original office notes or an addendum to the notes.

Cervical myelopathy – Symptom severity varies, and a high index of suspicion is essential for making the proper diagnosis in early cases. Symptoms of pain and radiculopathy may not be present. The natural history of myelopathy is characterized by neurological deterioration. The most frequently encountered symptom is gait abnormality (86%) followed by increased muscular reflexes (79.1%), pathological reflexes (65.1%), paresthesia of upper limb (69.8%) and pain (67.4%).¹⁹



Table 1: Gait and spine imaging⁶³⁻⁶⁸

Gait	Characteristic	Work up/Imaging
Hemiparetic	Spastic unilateral, circumduction	Brain and/or, Cervical spine imaging based on associated symptoms
Diplegic	Spastic bilateral, circumduction	Brain, Cervical and Thoracic Spine imaging
Myelopathic	Wide based, stiff, unsteady	Cervical and/or Thoracic spine MRI based on associated symptoms
Cerebellar Ataxic	Broad based, clumsy, staggering, lack of coordination, usually also with limb ataxia	Brain imaging see Brain MRI Guideline
Apraxic	Magnetic, shuffling, difficulty initiating	Brain imaging see Brain MRI Guideline
Parkinsonian	Stooped, small steps, rigid, turning en bloc, decreased arm swing	Brain Imaging see Brain MRI Guideline
Choreiform	Irregular, jerky, involuntary movements	Medication review, consider brain imaging as per movement disorder Brain MR guidelines
Sensory ataxic	Cautious, stomping, worsening without visual input (ie + Romberg)	EMG, blood work, consider spinal (cervical or thoracic cord imaging) imaging based on EMG
Neurogenic	Steppage, dragging of toes	 EMG initial testing; BUT if there is a foot drop, lumbar spine MRI is appropriate without EMG Pelvis MR if there is evidence of plexopathy
Vestibular	Insecure, veer to one side, worse when eyes closed, vertigo	Consider Brain/IAC MRI see Brain MRI Guideline

Ossification Posterior Longitudinal Ligament (OPLL)¹⁷ – Most common in cervical spine (rare but more severe in thoracic spine).



Risk Stratification for Various Cutaneous Markers		
<u>High Risk</u>	Intermediate Risk	Low Risk
 Hypertrichosis Infantile hemangioma Atretic meningocele DST Subcutaneous lipoma Caudal appendage Segmental hemangiomas in association with LUMBAR[‡] syndrome 	 Capillary malformations (also referred to as NFS or salmon patch when pink and poorly defined or PWS when darker red and well-defined) 	 Coccygeal dimple Light hair Isolated café au lait spots Mongolian spots Hypo- and hypermelanotic macules or papules Deviated or forked gluteal cleft Nonmidline lesions
[‡] LUMBAR, lower body hemangi	oma and other cutaneous defects, ur ectal malformations, arterial anomali	

Neck and Back Pain with Cancer History – Bone is the third most common site of metastases after the liver and the lungs, and approximately two-thirds of all osseous metastases occur in the spine. Approximately 60–70% of patients with systemic cancer will have spinal metastasis. Radiographic (x-ray) examination should be performed in cases of back pain when a patient has a cancer history, but without known active cancer or a tumor that tends to metastasize to the spine. This can make a diagnosis in many cases. This may occasionally allow for selection of bone scan in lieu of MRI in some cases. When radiographs do not answer the clinical question, then MRI may be appropriate after a consideration of conservative care.

"Neoplasms causing VCF (vertebral compression fractures) include 1) primary bone neoplasms, such as hemangioma (aggressive type) or giant cell tumors, and tumor-like conditions causing bony and cellular remodeling, such as aneurysmal bone cysts, or Paget's disease (osteitis deformans); 2) primary malignant neoplasms including but not limited to multiple myeloma and lymphoma; and 3) metastatic neoplasms."²⁶

Most common spine metastasis involving primary metastasis originate from the following tumors in descending order: breast (21%), lung (19%), prostate (7.5%), renal (5%), gastrointestinal (4.5%), and thyroid (2.5%). While all tumors can seed to the spine, the cancers mentioned above metastasize to the spinal column early in the disease process.³⁶

CT Myelogram – Myelography is the instillation of intrathecal contrast media under fluoroscopy. Patients are then imaged with CT to evaluate for spinal canal pathology. Although this technique has diminished greatly due to the advent of MRI due to its non-invasiveness and



superior soft-tissue contrast, myelography is still a useful technique for conventional indications, such as spinal stenosis, when MRI is contraindicated or nondiagnostic or surgeon preference (see guidelines above), brachial plexus injury in neonates, radiation therapy treatment planning, and cerebrospinal fluid (CSF) leak.^{70, 71}

Drop Metastases⁷² – Drop metastases are intradural extramedullary spinal metastases that arise from intracranial lesions. Common examples of intracranial neoplasms that result in drop metastases include pineal tumors, ependymomas, medulloblastomas, germinomas, primitive neuroectodermal tumors (PNET), glioblastomas multiform, anaplastic astrocytomas, oligodendrogliomas and less commonly choroid plexus neoplasms and teratomas.

Leptomeningeal Carcinomatosis⁷³ – Leptomeningeal carcinomatosis is a complication of cancer in which cancerous cells spread to the membranes (meninges) that covers the brain and spinal cord. The most common solid tumors that involve the leptomeninges are breast, lung, melanoma, gastrointestinal, and primary central nervous system tumors.

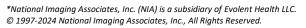



REFERENCES

1. Acharya AB, Fowler JB. Chaddock Reflex. StatPearls Publishing. Updated June 27, 2022. Accessed December 1, 2022. https://www.ncbi.nlm.nih.gov/books/NBK519555/

2. Teoli D, Rocha Cabrero F, Ghassemzadeh S. Lhermitte Sign. StatPearls Publishing. Updated September 21, 2022. Accessed Decmber 1, 2022.

https://www.ncbi.nlm.nih.gov/books/NBK493237/

3. Evidence-Based Clinical Guidelines for Multidisciplinary Spine Care: Diagnosis and Treatment of Cervical Radiculopathy from Degenerative Disorders. North American Spine Society (NASS). Updated 2010. Accessed December 1, 2022.

https://www.spine.org/Portals/0/Assets/Downloads/ResearchClinicalCare/Guidelines/CervicalR adiculopathy.pdf

4. Albert TJ, Murrell SE. Surgical management of cervical radiculopathy. *J Am Acad Orthop Surg*. Nov-Dec 1999;7(6):368-76. doi:10.5435/00124635-199911000-00003

5. Allegri M, Montella S, Salici F, et al. Mechanisms of low back pain: a guide for diagnosis and therapy. *F1000Res*. 2016;5doi:10.12688/f1000research.8105.2

6. Eubanks JD. Cervical radiculopathy: nonoperative management of neck pain and radicular symptoms. *Am Fam Physician*. Jan 1 2010;81(1):33-40.

7. North American Spine Society. Five things physicians and patients should question: Don't use electromyography (EMG) and nerve conduction studies (NCS) to determine the cause of axial lumbar, thoracic or cervical spine pain. Choosing Wisely Initiative ABIM Foundation. Updated 2019. Accessed December 1, 2022. https://www.choosingwisely.org/clinician-lists/nass-emg-nerve-conduction-studies-to-determine-cause-of-spine-pain/

8. American College of Radiology. ACR Appropriateness Criteria[®]Back Pain–Child. American College of Radiology (ACR). Updated 2016. Accessed December 1, 2022. https://acsearch.acr.org/docs/3099011/Narrative/

9. American College of Radiology. ACR Appropriateness Criteria[®] Cervical Neck Pain or Cervical Radiculopathy. American College of Radiology. Updated 2018. Accessed December 1, 2022. https://acsearch.acr.org/docs/69426/Narrative/

10. Bernstein RM, Cozen H. Evaluation of back pain in children and adolescents. *Am Fam Physician*. Dec 1 2007;76(11):1669-76.

11. Feldman DS, Straight JJ, Badra MI, Mohaideen A, Madan SS. Evaluation of an algorithmic approach to pediatric back pain. *J Pediatr Orthop*. May-Jun 2006;26(3):353-7. doi:10.1097/01.bpo.0000214928.25809.f9

12. Rao D, Scuderi G, Scuderi C, Grewal R, Sandhu SJ. The Use of Imaging in Management of Patients with Low Back Pain. *J Clin Imaging Sci*. 2018;8:30. doi:10.4103/jcis.JCIS_16_18

13. American College of Radiology. ACR Appropriateness Criteria[®] Low Back Pain. American College of Radiology (ACR). Updated 2021. Accessed January 29, 2023.

https://acsearch.acr.org/docs/69483/Narrative/

14. Starling A, Hernandez F, Hoxworth JM, et al. Sensitivity of MRI of the spine compared with CT myelography in orthostatic headache with CSF leak. *Neurology*. Nov 12 2013;81(20):1789-92. doi:10.1212/01.wnl.0000435555.13695.22

15. Corona-Cedillo R, Saavedra-Navarrete MT, Espinoza-Garcia JJ, Mendoza-Aguilar AN, Ternovoy SK, Roldan-Valadez E. Imaging Assessment of the Postoperative Spine: An Updated



Pictorial Review of Selected Complications. *Biomed Res Int*. 2021;2021:9940001. doi:10.1155/2021/9940001

16. Fisher BM, Cowles S, Matulich JR, Evanson BG, Vega D, Dissanaike S. Is magnetic resonance imaging in addition to a computed tomographic scan necessary to identify clinically significant cervical spine injuries in obtunded blunt trauma patients? *Am J Surg*. Dec 2013;206(6):987-93; discussion 993-4. doi:10.1016/j.amjsurg.2013.08.021

17. Choi BW, Song KJ, Chang H. Ossification of the posterior longitudinal ligament: a review of literature. *Asian Spine J*. Dec 2011;5(4):267-76. doi:10.4184/asj.2011.5.4.267

18. Waly FJ, Abduljabbar FH, Fortin M, Nooh A, Weber M. Preoperative Computed Tomography Myelography Parameters as Predictors of Outcome in Patients With Degenerative Cervical Myelopathy: Results of a Systematic Review. *Global Spine J.* Sep 2017;7(6):521-528. doi:10.1177/2192568217701101

 de Oliveira Vilaça C, Orsini M, Leite MA, et al. Cervical Spondylotic Myelopathy: What the Neurologist Should Know. *Neurol Int*. Nov 2 2016;8(4):6330. doi:10.4081/ni.2016.6330
 Davies BM, Mowforth OD, Smith EK, Kotter MR. Degenerative cervical myelopathy. *Bmj*. Feb 22 2018;360:k186. doi:10.1136/bmj.k186

21. Behrbalk E, Salame K, Regev GJ, Keynan O, Boszczyk B, Lidar Z. Delayed diagnosis of cervical spondylotic myelopathy by primary care physicians. *Neurosurg Focus*. Jul 2013;35(1):E1. doi:10.3171/2013.3.Focus1374

22. American College of Radiology. ACR Appropriateness Criteria[®] Myelopathy. American College of Radiology (ACR). Updated 2020. Accessed January 29, 2023.

https://acsearch.acr.org/docs/69484/Narrative/

23. American College of Radiology. ACR Appropriateness Criteria[®] Suspected Spine Trauma American College of Radiology. Updated 2018. Accessed December 1, 2022.

https://acsearch.acr.org/docs/69359/Narrative/

24. American College of Radiology. ACR Appropriateness Criteria[®] Inflammatory Back Pain: Known or Suspected Axial Spondyloarthritis. American College of Radiology (ACR). Updated 2021. Accessed December 1, 2022. https://acsearch.acr.org/docs/3094107/Narrative/

25. Koivikko MP, Koskinen SK. MRI of cervical spine injuries complicating ankylosing spondylitis. *Skeletal Radiol*. Sep 2008;37(9):813-9. doi:10.1007/s00256-008-0484-x

26. American College of Radiology. ACR Appropriateness Criteria[®] Management of Vertebral Compression Fractures. American College of Radiology. Updated 2022. Accessed December 1, 2022. https://acsearch.acr.org/docs/70545/Narrative/

27. Alexandru D, So W. Evaluation and management of vertebral compression fractures. *Perm J*. Fall 2012;16(4):46-51. doi:10.7812/tpp/12-037

28. Grams AE, Gempt J, Förschler A. Comparison of spinal anatomy between 3-Tesla MRI and CT-myelography under healthy and pathological conditions. *Surg Radiol Anat*. Jul 2010;32(6):581-5. doi:10.1007/s00276-009-0601-0

 Morita M, Miyauchi A, Okuda S, Oda T, Iwasaki M. Comparison between MRI and myelography in lumbar spinal canal stenosis for the decision of levels of decompression surgery. *J Spinal Disord Tech*. Feb 2011;24(1):31-6. doi:10.1097/BSD.0b013e3181d4c993
 Naganawa T, Miyamoto K, Ogura H, Suzuki N, Shimizu K. Comparison of magnetic resonance imaging and computed tomogram-myelography for evaluation of cross sections of cervical spinal morphology. *Spine (Phila Pa 1976)*. Jan 1 2011;36(1):50-6. doi:10.1097/BRS.0b013e3181cb469c



31. Evidence-Based Clinical Guidelines for Multidisciplinary Spine Care: Diagnosis and Treatment of Lumbar Disc Herniation with Radiculopathy. North American Spine Society (NASS). Updated 2012. Accessed December 1, 2022.

https://www.spine.org/Portals/0/Assets/Downloads/ResearchClinicalCare/Guidelines/LumbarD iscHerniation.pdf

Ozdoba C, Gralla J, Rieke A, Binggeli R, Schroth G. Myelography in the Age of MRI: Why We Do It, and How We Do It. *Radiol Res Pract*. 2011;2011:329017. doi:10.1155/2011/329017
 Kim YS, Han IH, Lee IS, Lee JS, Choi BK. Imaging findings of solitary spinal bony lesions and the differential diagnosis of benign and malignant lesions. *J Korean Neurosurg Soc*. 2012;52(2):126-132. doi:10.3340/jkns.2012.52.2.126

34. Roberts CC, Daffner RH, Weissman BN, et al. ACR appropriateness criteria on metastatic bone disease. *J Am Coll Radiol*. Jun 2010;7(6):400-9. doi:10.1016/j.jacr.2010.02.015

35. NCCN Clinical Practice Guidelines in Oncology (NCCN Guidelines): Central Nervous System Cancers Version 2.2022. National Comprehensive Cancer Network (NCCN). Updated September 29, 2022. Accessed January 23, 2023.

https://www.nccn.org/professionals/physician_gls/pdf/cns.pdf

36. Ziu E, Viswanathan VK, Mesfin FB. Spinal Metastasis. StatPearls Publishing. Updated August

22, 2022. Accessed December 1, 2022. https://www.ncbi.nlm.nih.gov/books/NBK441950/

37. American College of Radiology. ACR Appropriateness Criteria[®] Suspected Spine Infection. American College of Radiology (ACR). Updated 2021. Accessed December 1, 2022. https://acsearch.acr.org/docs/3148734/Narrative/

38. Bond A, Manian FA. Spinal Epidural Abscess: A Review with Special Emphasis on Earlier Diagnosis. *Biomed Res Int*. 2016;2016:1614328. doi:10.1155/2016/1614328

39. Berbari EF, Kanj SS, Kowalski TJ, et al. 2015 Infectious Diseases Society of America (IDSA) Clinical Practice Guidelines for the Diagnosis and Treatment of Native Vertebral Osteomyelitis in Adults. *Clin Infect Dis*. Sep 15 2015;61(6):e26-46. doi:10.1093/cid/civ482

40. Colebatch AN, Edwards CJ, Østergaard M, et al. EULAR recommendations for the use of imaging of the joints in the clinical management of rheumatoid arthritis. *Ann Rheum Dis*. Jun 2013;72(6):804-14. doi:10.1136/annrheumdis-2012-203158

41. Mańczak M, Gasik R. Cervical spine instability in the course of rheumatoid arthritis - imaging methods. *Reumatologia*. 2017;55(4):201-207. doi:10.5114/reum.2017.69782

42. Henderson FC, Sr., Austin C, Benzel E, et al. Neurological and spinal manifestations of the Ehlers-Danlos syndromes. *Am J Med Genet C Semin Med Genet*. Mar 2017;175(1):195-211. doi:10.1002/ajmg.c.31549

43. Nagashima H, Yamane K, Nishi T, Nanjo Y, Teshima R. Recent trends in spinal infections: retrospective analysis of patients treated during the past 50 years. *Int Orthop*. Mar 2010;34(3):395-9. doi:10.1007/s00264-009-0741-1

44. Milhorat TH, Bolognese PA, Nishikawa M, et al. Association of Chiari malformation type I and tethered cord syndrome: preliminary results of sectioning filum terminale. *Surg Neurol*. Jul 2009;72(1):20-35. doi:10.1016/j.surneu.2009.03.008

45. Düz B, Gocmen S, Secer HI, Basal S, Gönül E. Tethered cord syndrome in adulthood. *J Spinal Cord Med*. 2008;31(3):272-8. doi:10.1080/10790268.2008.11760722

46. Zalatimo O. Tethered Spinal Cord Syndrome. American Association of Neurological Surgeons (AANS). Accessed December 1, 2022. https://www.aans.org/Patients/Neurosurgical-Conditions-and-Treatments/Tethered-Spinal-Cord-Syndrome

47. Whitson WJ, Lane JR, Bauer DF, Durham SR. A prospective natural history study of nonoperatively managed Chiari I malformation: does follow-up MRI surveillance alter surgical decision making? *J Neurosurg Pediatr*. Aug 2015;16(2):159-66. doi:10.3171/2014.12.Peds14301
48. Legare JM. Achondroplasia. University of Washington, Seattle. Updated January 6, 2022.

Accessed December 1, 2022. https://www.ncbi.nlm.nih.gov/books/NBK1152/

49. White KK, Bompadre V, Goldberg MJ, et al. Best practices in the evaluation and treatment of foramen magnum stenosis in achondroplasia during infancy. *Am J Med Genet A*. Jan 2016;170a(1):42-51. doi:10.1002/ajmg.a.37394

50. Timpone VM, Patel SH. MRI of a syrinx: is contrast material always necessary? AJR Am J Roentgenol. May 2015;204(5):1082-5. doi:10.2214/ajr.14.13310

51. American College of Radiology. ACR Appropriateness Criteria[®] Headache. American College of Radiology. Updated 2022. Accessed January 23, 2023.

https://acsearch.acr.org/docs/69482/Narrative/

52. American College of Radiology. ACR Appropriateness Criteria[®] Headache-Child. American College of Radiology. Updated 2017. Accessed December 1, 2022.

https://acsearch.acr.org/docs/69439/Narrative/

53. Strahle J, Smith BW, Martinez M, et al. The association between Chiari malformation Type I, spinal syrinx, and scoliosis. *J Neurosurg Pediatr*. Jun 2015;15(6):607-11.

doi:10.3171/2014.11.Peds14135

54. Juvenile Scoliosis. Scoliosis Research Society (SRS). Accessed December 1, 2022. https://www.srs.org/professionals/online-education-and-resources/conditions-and-treatments/juvenile-scoliosis

55. American College of Radiology. ACR Appropriateness Criteria[®] Scoliosis-Child. American College of Radiology. Updated 2018. Accessed December 1, 2022.

https://acsearch.acr.org/docs/3101564/Narrative/

56. Trenga AP, Singla A, Feger MA, Abel MF. Patterns of congenital bony spinal deformity and associated neural anomalies on X-ray and magnetic resonance imaging. *J Child Orthop*. Aug 2016;10(4):343-52. doi:10.1007/s11832-016-0752-6

57. Ozturk C, Karadereler S, Ornek I, Enercan M, Ganiyusufoglu K, Hamzaoglu A. The role of routine magnetic resonance imaging in the preoperative evaluation of adolescent idiopathic scoliosis. *Int Orthop*. Apr 2010;34(4):543-6. doi:10.1007/s00264-009-0817-y

58. Strahle J, Muraszko KM, Kapurch J, Bapuraj JR, Garton HJ, Maher CO. Chiari malformation Type I and syrinx in children undergoing magnetic resonance imaging. *J Neurosurg Pediatr*. Aug 2011;8(2):205-13. doi:10.3171/2011.5.Peds1121

59. Radic JAE, Cochrane DD. Choosing Wisely Canada: Pediatric Neurosurgery
Recommendations. *Paediatr Child Health*. Sep 2018;23(6):383-387. doi:10.1093/pch/pxy012
60. Hertzler DA, 2nd, DePowell JJ, Stevenson CB, Mangano FT. Tethered cord syndrome: a
review of the literature from embryology to adult presentation. *Neurosurg Focus*. Jul
2010;29(1):E1. doi:10.3171/2010.3.Focus1079

61. Shah LM, Salzman KL. Imaging of spinal metastatic disease. *Int J Surg Oncol*. 2011;2011:769753. doi:10.1155/2011/769753

62. Last AR, Hulbert K. Chronic low back pain: evaluation and management. *Am Fam Physician*. Jun 15 2009;79(12):1067-74.

63. Standford Medicine. Gait Abnormalities. Stanford University. Accessed January 23, 2023. https://stanfordmedicine25.stanford.edu/the25/gait.html 64. Haynes KB, Wimberly RL, VanPelt JM, Jo CH, Riccio AI, Delgado MR. Toe Walking: A Neurological Perspective After Referral From Pediatric Orthopaedic Surgeons. *J Pediatr Orthop*. Mar 2018;38(3):152-156. doi:10.1097/bpo.00000000001115

65. Chhetri SK, Gow D, Shaunak S, Varma A. Clinical assessment of the sensory ataxias; diagnostic algorithm with illustrative cases. *Pract Neurol*. Aug 2014;14(4):242-51. doi:10.1136/practneurol-2013-000764

66. Foster H, Drummond P, Jandial S, Clinch J, Wood M, Driscoll S. Evaluation of gait disorders in children. BMJ Best Practice. Updated February 23, 2021. Accessed January 23, 2023. https://bestpractice.bmj.com/topics/en-us/709

67. Marshall FJ. Approach to the elderly patient with gait disturbance. *Neurol Clin Pract*. Jun 2012;2(2):103-111. doi:10.1212/CPJ.0b013e31825a7823

68. Pirker W, Katzenschlager R. Gait disorders in adults and the elderly : A clinical guide. *Wien Klin Wochenschr*. Feb 2017;129(3-4):81-95. doi:10.1007/s00508-016-1096-4

69. Dias M, Partington M. Congenital Brain and Spinal Cord Malformations and Their Associated Cutaneous Markers. *Pediatrics*. Oct 2015;136(4):e1105-19. doi:10.1542/peds.2015-2854

70. Pomerantz SR. Myelography: modern technique and indications. *Handb Clin Neurol*. 2016;135:193-208. doi:10.1016/b978-0-444-53485-9.00010-6

71. American College of Radiology (ACR), American Society of Neuroradiology (ASNR), Society for Pediatric Radiology (SPR). ACR-ASNR-SPR Practice Parameter for the Performance of Myelography and Cisternography. American College of Radiology. Updated 2019. Accessed December 1, 2022. https://www.acr.org/-/media/ACR/Files/Practice-Parameters/myelog-cisternog.pdf

72. Ahmed A. MRI features of disseminated 'drop metastases'. *S Afr Med J*. Jul 2008;98(7):522-3.

73. Batool A, Kasi A. Leptomeningeal Carcinomatosis. StatPearls Publishing Copyright © 2022, StatPearls Publishing LLC. Updated April 5, 2022. Accessed December 1,

2022. https://www.ncbi.nlm.nih.gov/books/NBK499862/

POLICY HISTORY

Date	Summary	
May 2023	Updated references	
	Updated background section	
	Clarified pathological reflexes	
	Added pseudoarthrosis to surgery section	
	Added "Further evaluation of indeterminate or questionable	
	findings on prior imaging":	
	Clarified cerebellar ataxia in gait table	
	• Added: "Initial evaluation of trigeminal neuralgia not explained on	
	recent Brain imaging"	
	• General Information moved to beginning of guideline with added	
	statement on clinical indications not addressed in this guideline	
	Added statement regarding further evaluation of indeterminate	
	findings on prior imaging	
	Removed Additional Resources	
March 2022	Added	
	 Combination request for overlapping body part statement 	
	 Clarified muscle weakness no related to plexopathy or 	
	peripheral neuropathy	
	 Clarified bowel and bladder dysfunction – not related to an 	
	inherent bowel or bladder problem	
	 Clarified isolated neck pain in pediatric patient 	
	 Clarified CT myelogram section 	
	 Added subsection for cervical and thoracic spine section for 	
	syrinx and syringomyelia	
	 Descriptions for tethered cord Deskare und eastion of Drep Meterteese 	
	 Background section of Drop Metastases Background section of Lontomoningsed Careinometasis 	
	 Background section of Leptomeningeal Carcinomatosis Clarified toe walking in pediatric patient with myelopathy 	
	 Clarified toe walking in pediatric patient with myelopathy for cervical spine 	
	Removed	
	 Removed from combination section syrinx and 	
	syringomyelia and added subsection for cervical and	
	thoracic spine section	
	 Removed pediatric back pain from the total spine 	
	combination section	

Reviewed / Approved by NIA Clinical Guideline Committee

Disclaimer: National Imaging Associates, Inc. (NIA) authorization policies do not constitute medical advice and are not intended to govern or otherwise influence the practice of medicine. These policies are not meant to supplant your normal procedures, evaluation, diagnosis, treatment and/or care plans for your patients. Your professional judgement must be exercised and followed in all respects with regard to the treatment and care of your patients. These policies apply to all Evolent Health LLC subsidiaries including, but not limited to, National Imaging Associates ("NIA"). The policies constitute only the reimbursement and coverage guidelines of NIA. Coverage for services varies for individual members in accordance with the terms and conditions of applicable Certificates of Coverage, Summary Plan Descriptions, or contracts with governing regulatory agencies. NIA reserves the right to review and update the guidelines at its sole discretion. Notice of such changes, if necessary, shall be provided in accordance with the terms and conditions of provider agreements and any applicable laws or regulations.





*National Imaging Associates, Inc.	
Clinical guidelines	Original Date: September 1997
THORACIC SPINE CT	
CPT Codes: 72128, 72129, 72130	Last Revised Date: May 2023
Guideline Number: NIA_CG_043	Implementation Date: January 2024

GENERAL INFORMATION

- It is an expectation that all patients receive care/services from a licensed clinician. All appropriate supporting documentation, including recent pertinent office visit notes, laboratory data, and results of any special testing must be provided. If applicable: All prior relevant imaging results and the reason that alternative imaging cannot be performed must be included in the documentation submitted.
- Where a specific clinical indication is not directly addressed in this guideline, medical necessity determination will be made based on widely accepted standard of care criteria. These criteria are supported by evidence-based or peer-reviewed sources such as medical literature, societal guidelines and state/national recommendations.

INDICATIONS FOR THORACIC SPINE CT

⁺If there is a combination request* for an overlapping body part, either requested at the same time or sequentially (within the past 3 months) the results of the prior study should be:

- Inconclusive or show a need for additional or follow up imaging evaluation OR
- The office notes should clearly document an indication why overlapping imaging is needed and how it will change management for the patient (the entire spinal cord and/or autonomic postganglionic chain must be assessed)

(*Unless approvable in the combination section as noted in the guidelines)

For evaluation of neurologic deficits when Thoracic Spine MRI is contraindicated or inappropriate¹⁻³

- With any of the following new neurological deficits documented on physical exam
 - Extremity muscular weakness (and not likely caused by plexopathy, or peripheral neuropathy)^{4, 5}
 - Pathologic (e.g., Babinski, Chaddock Sign) reflexes

Page **1** of **18** Thoracic Spine CT

- Pathologic (e.g., Babinski, Lhermitte's sign, Chaddock Sign, Hoffman's and other upper motor neuron signs); OR abnormal deep tendon reflexes (and not likely caused by plexopathy, or peripheral neuropathy)
- Absent/decreased sensory changes along a particular thoracic dermatome (nerve distribution): pin prick, touch, vibration, proprioception, or temperature weakness (and not likely caused by plexopathy, or peripheral neuropathy)
- Upper or lower extremity increase muscle tone/spasticity and likely localized to the thoracic spinal cord
- New onset bowel or bladder dysfunction (e.g., retention or incontinence) not related to an inherent bowel or bladder process
- Gait abnormalities (see <u>Table 1</u> for more details)
- Suspected cord compression with any neurological deficits as listed above

For evaluation of back pain with any of the following when Thoracic Spine MRI is contraindicated⁶⁻⁹

- With new or worsening objective <u>neurologic deficits</u> on exam, as above
- Failure of conservative treatment* for at least six (6) weeks within the last six (6) months¹⁰
- With progression or worsening of symptoms during the course of conservative treatment*
- With an abnormal electromyography (EMG) or nerve conduction study (if performed) indicating a thoracic radiculopathy. (EMG is not recommended to determine the cause of axial lumbar, thoracic, or cervical spine pain)¹¹
- Isolated back pain in pediatric population¹² conservative care not required if red flags present. Red flags that prompt imaging include any of the following:
 - Age 5 or younger, OR
 - o Constant pain, OR
 - Pain lasting > 4 weeks, **OR**
 - Abnormal neurologic examination, **OR**
 - Early morning stiffness and/or gelling, OR
 - Night pain that prevents or disrupts sleep, **OR**
 - o Radicular pain, OR
 - Fever or weight loss or malaise, **OR**
 - Postural changes (e.g., kyphosis or scoliosis), OR
 - Limp (or refusal to walk in a younger child < 5yo)

As part of initial pre-operative/post-operative/procedural evaluation ("CT best examination to assess for hardware complication, extent of fusion and pseudoarthrosis"^{13, 14} and MRI for cord, nerve root compression, disc pathology, or post-op infection)

If ordered by Neurosurgeon or orthopedic surgeon for purposes of surgical planning. A contraindication to MRI is not required

- For preoperative evaluation/planning
- CT discogram
- Evaluation of post operative pseudoarthrosis after initial x-rays (CT should not be done before 6 months after surgery)
- CSF leak highly suspected and supported by patient history and/or physical exam findings (leak (known or suspected spontaneous (idiopathic) intracranial hypotension (SIH), post lumbar puncture headache, post spinal surgery headache, orthostatic headache, rhinorrhea or otorrhea, or cerebrospinal-venous fistula -preferred exam CT myelogram)¹⁵
- Prior to spinal cord stimulator to exclude canal stenosis if no prior imaging of the thoracic spine has been done recently and MRI is contraindicated
- A follow-up study may be needed to help evaluate a patient's progress after treatment, procedure, intervention, or surgery in the last 6 months. Documentation requires a medical reason that clearly indicates why additional imaging is needed for the type and area(s) requested (routine surveillance post-op not indicated without symptoms)
- Surgical infection as evidenced by signs/symptoms, laboratory, or prior imaging findings
- New or changing neurological deficits or symptoms post-operatively ^{13, 16} see <u>neurological deficit</u> section above
- When combo requests are submitted (i.e., MRI and CT of the spine), the office notes should clearly document the need for both studies to be done simultaneously, i.e., the need for both soft tissue and bony anatomy is required¹⁷
 - Combination requests where both thoracic spine CT and MRI thoracic spine are both approvable (not an all-inclusive list):
 - OPLL (Ossification of posterior longitudinal ligament)
 - Most common in cervical spine (rare but more severe in thoracic spine)¹⁸
 - Pathologic or complex fractures
 - Malignant process of spine with both bony and soft tissue involvement
 - Clearly documented indication for bony and soft tissue abnormality where assessment will change management for the patient

For evaluation of suspected myelopathy when Thoracic Spine MRI is contraindicated¹⁹⁻²³

- Does NOT require conservative care
- Progressive symptoms including unsteadiness; broad-based gait; increased muscle tone; pins and needles sensation; weakness and wasting of the lower limbs; diminished sensation to light touch, temperature, proprioception, and vibration; limb hyperreflexia and pathologic reflexes; bowel and bladder dysfunction in more severe cases
- Any of the <u>neurological deficits</u> as noted above



For evaluation of trauma or acute injury²⁴

- Presents with any of the following <u>neurological deficits</u> as above
- With progression or worsening of symptoms during the course of a trial of conservative treatment*
- History of underlying spinal abnormalities (i.e., ankylosing spondylitis, diffuse idiopathic skeletal hyperostosis) (Both MRI and CT would be approvable)²⁵⁻²⁷
- When the patient is clinically unevaluable or there are preliminary imaging findings (x-ray or CT) needing further evaluation

("MRI and CT provide complementary information. When indicated It is appropriate to perform both examinations")²⁴

For evaluation of known fracture or known/new compression fractures with worsening back pain^{24, 28}

- To assess union of a fracture when physical examination, plain radiographs, or prior imaging suggest delayed or non-healing
- To determine the position of fracture fragments
- With history of malignancy (if MRI is contraindicated or cannot be performed)
- With an associated new focal <u>neurologic deficit</u> as above²⁹
- Prior to a planned surgery/intervention or if the results of the CT will change management

CT myelogram: When MRI cannot be performed/contraindicated/surgeon preference³⁰⁻³⁴

- When signs and symptoms are inconsistent or not explained by the MRI findings
- Demonstration of the site of a CSF leak (known or suspected spontaneous (idiopathic) intracranial hypotension (SIH), post lumbar puncture headache, post spinal surgery headache, orthostatic headache, rhinorrhea or otorrhea, or cerebrospinal-venous fistula)
- Surgical planning, especially regarding to the nerve roots or evaluation of dural sac

For evaluation of tumor, cancer, or metastasis with any of the following:

(MRI is usually the preferred study- CT may be needed to further characterize solitary indeterminate lesions seen on MRI)³⁵

- Primary tumor
 - o Initial staging primary spinal tumor³⁶
 - Follow-up of known primary cancer of patient undergoing active treatment within the past year or as per surveillance imaging guidance for that cancer
 - Known spinal tumor with new signs or symptoms (e.g., new or increasing nontraumatic pain, physical, laboratory, and/or imaging findings)
 - With an associated new focal <u>neurologic deficit</u> as above²⁹

Page **4** of **18** Thoracic Spine CT



- Metastatic tumor
 - With evidence of metastasis on bone scan needing further clarification OR inconclusive findings on a prior imaging exam
 - With an associated new focal neurologic deficit²⁹
 - Known malignancy with new signs or symptoms (e.g., new or increasing nontraumatic pain, radiculopathy or neck pain that occurs at night and wakes the patient from sleep with known active cancer, physical, laboratory, and/or imaging findings) in a tumor that tends to metastasize to the spine^{37, 38}

Further evaluation of indeterminate findings on prior imaging (unless follow up is otherwise specified within the guideline):

- For initial evaluation of an inconclusive finding on a prior imaging report that requires further clarification. When MRI cannot be performed, is contraindicated, or CT is preferred to characterize the finding.
- One follow-up exam of a prior indeterminate MR/CT finding to ensure no suspicious interval change has occurred. (No further surveillance unless specified as highly suspicious or change was found on last follow-up exam.) (When MRI cannot be performed, is contraindicated, or CT is preferred to characterize the finding.)

Indication for combination studies for the initial pre-therapy staging of cancer, OR active monitoring for recurrence as clinically indicated, OR evaluation of suspected metastases

• ≤ 5 concurrent studies to include CT or MRI of any of the following areas as appropriate depending on the cancer: Neck, Abdomen, Pelvis, Chest, Brain, Cervical Spine, Thoracic Spine, or Lumbar Spine

For evaluation of known or suspected infection (osteomyelitis), abscess or inflammatory disease when Thoracic MRI is contraindicated or cannot be performed^{39, 40}

- As evidenced by signs and/or symptoms, laboratory (i.e., abnormal white blood cell count, ESR and/or CRP) or prior imaging findings⁴¹
- Follow-up imaging of infection
 - With worsening symptoms/laboratory values (i.e., white blood cell count, ESR/CRP) or radiographic findings⁴²

Spondyloarthropathies

Page **5** of **18** Thoracic Spine CT

• Ankylosing Spondylitis/Spondyloarthropathies with non-diagnostic or indeterminate xray and appropriate rheumatology workup

For evaluation of spine abnormalities related to immune system suppression, e.g., HIV, chemotherapy, leukemia, or lymphoma when Thoracic MRI is contraindicated³⁹

• As evidenced by signs/symptoms, laboratory, or prior imaging findings



Other Indications for a Thoracic Spine CT when MRI is contraindicated or cannot be performed

(Note- See <u>combination requests</u>, below, for initial advanced imaging assessment and preoperatively)

- Tethered cord, or spinal dysraphism (known or suspected) based on preliminary imaging, neurological exam, and/or high-risk cutaneous stigmata⁴³⁻⁴⁵
- Known Arnold-Chiari syndrome (For <u>initial imaging</u> (one-time initial modality assessment) see combination below)
 - Known Chiari I malformation without syrinx or hydrocephalus, follow-up imaging after initial diagnosis with new or changing signs/symptoms or exam findings consistent with spinal cord pathology⁴⁶
 - Known Chiari II (Arnold-Chiari syndrome), III, or IV malformation
- Syrinx or syringomyelia (known or suspected)
 - With neurologic findings and/or predisposing conditions (e.g., Chiari malformation, prior trauma, neoplasm, arachnoiditis, severe spondylosis)⁴⁷
 - To further characterize a suspicious abnormality seen on prior imaging
 - Known syrinx with new/worsening symptoms
- Toe walking in a child with signs/symptoms of myelopathy localized to the Thoracic Spine
- Suspected neuroinflammatory Conditions/Diseases (e.g., sarcoidosis, Behcet's)
 - After detailed neurological exam and appropriate initial work up

COMBINATION STUDIES WITH THORACIC SPINE CT WHEN MRI IS CONTRAINDICATED OR CANNOT BE PERFORMED OR SURGEON PREFERENCE

Cervical and Thoracic CT

- Initial evaluation of known or suspected syrinx or syringomyelia
 - With neurologic findings and/or predisposing conditions (e.g., Chiari malformation, prior trauma, neoplasm, arachnoiditis, severe spondylosis⁴⁷)
 - o To further characterize a suspicious abnormality seen on prior imaging
 - Known syrinx with new/worsening symptom

Any combination of Cervical and/or Thoracic and/or Lumbar CTs

Note: These body regions might be evaluated separately or in combination as documented in the clinical notes by physical examination findings (e.g., localization to a particular segment of the spinal cord), patient history, and other available information, including prior imaging.

Exception- Indications for combination studies^{48, 49}: Are approved indications as noted below and being performed in children who will need anesthesia for the procedure

• Any combination of these studies for:

Page **6** of **18** Thoracic Spine CT



- Survey/complete initial assessment of infant/child with congenital scoliosis or juvenile idiopathic scoliosis under the age of 10⁵⁰⁻⁵² (e.g., congenital scoliosis, idiopathic scoliosis, scoliosis with vertebral anomalies)
- In the presence of neurological deficit, progressive spinal deformity, or for preoperative planning⁵³
- Back pain with known vertebral anomalies (hemivertebrae, hypoplasia, agenesis, butterfly, segmentation defect, bars, or congenital wedging) in a child on preliminary imaging
- Scoliosis with any of the following⁵⁴:
 - Progressive spinal deformity;
 - Neurologic deficit (new or unexplained);
 - Early onset;
 - Atypical curve (e.g., short segment, >30' kyphosis, left thoracic curve, associated organ anomalies);
 - Pre-operative planning; OR
 - When office notes clearly document how imaging will change management
- Arnold-Chiari malformations^{55, 56}
 - o Arnold-Chiari I
 - For evaluation of spinal abnormalities associated with initial diagnosis of Arnold-Chiari Malformation. (C/T/L spine due to association with tethered cord and syringomyelia), and initial imaging has not been completed^{44, 50}
 - Arnold-Chiari II-IV For initial evaluation and follow-up as appropriate
 - Usually associated with open and closed spinal dysraphism, particularly meningomyelocele)
- Tethered cord, or spinal dysraphism (known or suspected) based on preliminary imaging, neurological exam, and/or high-risk cutaneous stigmata,⁴³⁻⁴⁵ when anesthesia required for imaging⁵⁷ (e.g., meningomyelocele, lipomeningomyelocele, diastematomyelia, fatty/thickened filum terminale, and other spinal cord malformations)
- Oncological Applications (e.g., primary nervous system, metastatic)
 - Drop metastasis from brain or spine (imaging also includes brain; CT spine imaging in this scenario is usually CT myelogram)- See <u>Overview</u>
 - o Suspected leptomeningeal carcinomatosis (LC)⁵⁸- See Overview
 - Any combination of these for spinal survey in patient with metastases
 - o Tumor evaluation and monitoring in neurocutaneous syndromes
- CSF leak highly suspected and supported by patient history and/or physical exam findings (leak (known or suspected spontaneous (idiopathic) intracranial hypotension (SIH), post lumbar puncture headache, post spinal surgery headache, orthostatic headache, rhinorrhea or otorrhea, or cerebrospinal-venous fistula -preferred exam CT myelogram))¹⁵



- CT myelogram when meets above guidelines and MRI is contraindicated or for surgical planning
- Post-procedure (discogram) CT

BACKGROUND

Computed tomography is used for the evaluation, assessment of severity, and follow-up of diseases of the spine. Its use in the thoracic spine is limited, however, due to the lack of epidural fat in this part of the body. CT myelography improves the contrast severity of CT, but it is also invasive. CT may be used for conditions, e.g., degenerative changes, infection, and immune suppression, when magnetic resonance imaging (MRI) is contraindicated. It may also be used in the evaluation of tumors, cancer, or metastasis in the thoracic spine, and it may be used for preoperative and post-surgical evaluations. CT obtains images from different angles and uses computer processing to show a cross-section of body tissues and organs. CT is fast and is often performed in acute settings. It provides good visualization of cortical bone.

OVERVIEW

*Conservative Therapy – (Spine) should include a multimodality approach consisting of a combination of active and inactive components. Inactive components, such as rest, ice, heat, modified activities, medical devices, acupuncture and/or stimulators, medications, injections (epidural, facet, bursal, and/or joint, not including trigger point), and diathermy can be utilized. Active modalities may consist of physical therapy, a physician-supervised home exercise program**, regular osteopathic manipulative medicine treatments (OMT), and/or chiropractic care when considered safe and appropriate.

****Home Exercise Program - (HEP)/Therapy** – the following elements are required to meet guidelines for completion of conservative therapy^{9, 14}:

- Information provided on exercise prescription/plan AND
- Follow-up with member with documentation provided regarding lack of improvement (failed) after completion of HEP (after suitable 6-week period), or inability to complete HEP due to physical reason- i.e., increased pain, inability to physically perform exercises. (Patient inconvenience or noncompliance without explanation does not constitute "inability to complete" HEP).
- Dates and duration of failed PT, physician-supervised HEP, or chiropractic treatment should be documented in the original office notes or an addendum to the notes.



Page **8** of **18** Thoracic Spine CT

Table 1: Gait and spine imaging⁵⁹⁻⁶⁴

Gait	Characteristic	Work up/Imaging
Hemiparetic	Spastic unilateral, circumduction	Brain and/or, Cervical spine imaging
		based on associated symptoms
Diplegic	Spastic bilateral, circumduction	Brain, Cervical and Thoracic Spine
		imaging
Myelopathic	Wide based, stiff, unsteady	Cervical and/or Thoracic spine MRI
		based on associated symptoms
Cerebellar ataxic	Broad based, clumsy, staggering, lack of coordination, usually also with limb ataxia	Brain imaging see Brain MRI Guideline
Apraxic	Magnetic, shuffling, difficulty initiating	Brain imaging see Brain MRI Guideline
Parkinsonian	Stooped, small steps, rigid, turning en bloc, decreased arm swing	Brain Imaging see Brain MRI Guideline
Choreiform	Irregular, jerky, involuntary	Medication review, consider brain
	movements	imaging as per movement disorder
		Brain MR guidelines
Sensory ataxic	Cautious, stomping, worsening	EMG, blood work, consider spinal
	without visual input (ie +	(cervical or thoracic cord imaging)
	Romberg)	imaging based on EMG
Neurogenic	Steppage, dragging of toes	 EMG initial testing;
		• BUT if there is a foot drop, lumbar spine MRI is appropriate without EMG
		 Pelvis MR if there is evidence of plexopathy
Vestibular	Insecure, veer to one side, worse when eyes closed, vertigo	Consider Brain/IAC MRI see Brain MRI Guideline

Myelopathy – Symptom severity varies, and a high index of suspicion is essential for making the proper diagnosis in early cases. Symptoms of pain and radiculopathy may not be present. The natural history of myelopathy is characterized by neurological deterioration. The most frequently encountered symptom is gait abnormality (86%), followed by increased muscular reflexes (79.1%), pathological reflexes (65.1%), paresthesia of upper limb (69.8%), and pain (67.4%).⁶⁵

CT Myelogram – Myelography is the instillation of intrathecal contrast media under fluoroscopy. Patients are then imaged with CT to evaluate for spinal canal pathology. Although this technique has diminished greatly due to the advent of MRI and its non-invasiveness and

Page **9** of **18** Thoracic Spine CT superior soft-tissue contrast, myelography is still a useful technique for conventional indications, such as spinal stenosis, when MRI is contraindicated, nondiagnostic or surgeon preference (see guidelines above), brachial plexus injury in neonates, radiation therapy treatment planning, and cerebrospinal fluid (CSF) leak.⁶⁶

Back Pain with Cancer History – Bone is the third most common site of metastases after the liver and the lungs, and approximately two-thirds of all osseous metastases occur in the spine. Approximately 60–70% of patients with systemic cancer will have spinal metastasis. Radiographic (x-ray) examination should be performed in cases of back pain when a patient has a cancer history, but without known active cancer or a tumor that tends to metastasize to the spine. This can make a diagnosis in many cases. This may occasionally allow for selection of bone scan in lieu of MRI in some cases. When radiographs do not answer the clinical question, then MRI may be appropriate after a consideration of conservative care.

"Neoplasms causing VCF (vertebral compression fractures) include1) primary bone neoplasms, such as hemangioma (aggressive type) or giant cell tumors, and tumor-like conditions causing bony and cellular remodeling, such as aneurysmal bone cysts, or Paget's disease (osteitis deformans); ; 2) primary malignant neoplasms including but not limited to multiple myeloma and lymphoma; and 3) metastatic neoplasms, including and not limited to, multiple myeloma and lymphoma, and metastatic neoplasms."²⁸

Most common spine metastasis involving primary metastasis originate from the following tumors in descending order: breast (21%), lung (19%), prostate (7.5%), renal (5%), gastrointestinal (4.5%), and thyroid (2.5%). While all tumors can seed to the spine, the cancers mentioned above metastasize to the spinal column early in the disease process.³⁷ **Drop Metastases**⁶⁷ – Drop metastases are intradural extramedullary spinal metastases that arise from intracranial lesions. Common examples of intracranial neoplasms that result in drop metastases include pineal tumors, ependymomas, medulloblastomas, germinomas, primitive neuroectodermal tumors (PNET), glioblastomas multiform, anaplastic astrocytomas, oligodendrogliomas and less commonly choroid plexus neoplasms and teratomas.

Leptomeningeal Carcinomatosis⁶⁸ – Leptomeningeal carcinomatosis is a complication of cancer in which cancerous cells spread to the membranes (meninges) that covers the brain and spinal cord. The most common solid tumors that involve the leptomeninges are breast, lung, melanoma, gastrointestinal, and primary central nervous system tumors.

Page **10** of **18** Thoracic Spine CT



Table 2: CT and Cutaneous Stigmata⁶⁹

<u>High Risk</u>	<u>Intermediate Risk</u>	<u>Low Risk</u>
 Hypertrichosis Infantile hemangioma Atretic meningocele DST Subcutaneous lipoma Caudal appendage Segmental hemangiomas in association with LUMBAR[‡] syndrome 	 Capillary malformations (also referred to as NFS or salmon patch when pink and poorly defined or PWS when darker red and well-defined) 	 Coccygeal dimple Light hair Isolated café au lait spots Mongolian spots Hypo- and hypermelanotic macules or papules Deviated or forked gluteal cleft Nonmidline lesions



REFERENCES

1. Evidence-Based Clinical Guidelines for Multidisciplinary Spine Care: Diagnosis and Treatment of Cervical Radiculopathy from Degenerative Disorders. North American Spine Society (NASS). Updated 2010. Accessed December 1, 2022.

https://www.spine.org/Portals/0/Assets/Downloads/ResearchClinicalCare/Guidelines/CervicalR adiculopathy.pdf

2. Acharya AB, Fowler JB. Chaddock Reflex. StatPearls Publishing. Updated June 27, 2022. Accessed December 1, 2022. https://www.ncbi.nlm.nih.gov/books/NBK519555/

3. Albert TJ, Murrell SE. Surgical management of cervical radiculopathy. *J Am Acad Orthop Surg*. Nov-Dec 1999;7(6):368-76. doi:10.5435/00124635-199911000-00003

4. Moore KR, Tsuruda JS, Dailey AT. The value of MR neurography for evaluating extraspinal neuropathic leg pain: a pictorial essay. *AJNR Am J Neuroradiol*. Apr 2001;22(4):786-94.

5. Dydyk AM, Hameed S. Lumbosacral Plexopathy. StatPearls Publishing

Copyright © 2022, StatPearls Publishing LLC. Updated March 26, 2022. Accessed November 16, 2022. https://www.ncbi.nlm.nih.gov/books/NBK556030/

6. Allegri M, Montella S, Salici F, et al. Mechanisms of low back pain: a guide for diagnosis and therapy. *F1000Res*. 2016;5doi:10.12688/f1000research.8105.2

7. American Association of Neurological Surgeons, Congress of Neurological Surgeons. Five things physicians and patients should question: Don't obtain imaging (plain radiographs, magnetic resonance imaging, computed tomography [CT], or other advanced imaging) of the spine in patients with non-specific acute low back pain and without red flags. Choosing Wisely Initiative ABIM Foundation. Updated 2014. Accessed November 19, 2022.

https://www.choosingwisely.org/clinician-lists/american-association-neurological-surgeons-imaging-for-nonspecific-acute-low-back-pain/

Jarvik JG, Gold LS, Comstock BA, et al. Association of early imaging for back pain with clinical outcomes in older adults. *Jama*. Mar 17 2015;313(11):1143-53. doi:10.1001/jama.2015.1871
 Last AR, Hulbert K. Chronic low back pain: evaluation and management. *Am Fam Physician*. Jun 15 2009;79(12):1067-74.

10. Eubanks JD. Cervical radiculopathy: nonoperative management of neck pain and radicular symptoms. *Am Fam Physician*. Jan 1 2010;81(1):33-40.

11. North American Spine Society. Five things physicians and patients should question: Don't use electromyography (EMG) and nerve conduction studies (NCS) to determine the cause of axial lumbar, thoracic or cervical spine pain. Choosing Wisely Initiative ABIM Foundation. Updated 2019. Accessed December 1, 2022. https://www.choosingwisely.org/clinician-lists/nass-emg-nerve-conduction-studies-to-determine-cause-of-spine-pain/

12. American College of Radiology. ACR Appropriateness Criteria[®]Back Pain–Child. American College of Radiology (ACR). Updated 2016. Accessed December 1, 2022.

https://acsearch.acr.org/docs/3099011/Narrative/

13. Rao D, Scuderi G, Scuderi C, Grewal R, Sandhu SJ. The Use of Imaging in Management of Patients with Low Back Pain. *J Clin Imaging Sci*. 2018;8:30. doi:10.4103/jcis.JCIS_16_18



14. American College of Radiology. ACR Appropriateness Criteria[®] Low Back Pain. American College of Radiology (ACR). Updated 2021. Accessed January 29, 2023.

https://acsearch.acr.org/docs/69483/Narrative/

15. Starling A, Hernandez F, Hoxworth JM, et al. Sensitivity of MRI of the spine compared with CT myelography in orthostatic headache with CSF leak. *Neurology*. Nov 12 2013;81(20):1789-92. doi:10.1212/01.wnl.0000435555.13695.22

16. Corona-Cedillo R, Saavedra-Navarrete MT, Espinoza-Garcia JJ, Mendoza-Aguilar AN, Ternovoy SK, Roldan-Valadez E. Imaging Assessment of the Postoperative Spine: An Updated Pictorial Review of Selected Complications. *Biomed Res Int*. 2021;2021:9940001. doi:10.1155/2021/9940001

17. Fisher BM, Cowles S, Matulich JR, Evanson BG, Vega D, Dissanaike S. Is magnetic resonance imaging in addition to a computed tomographic scan necessary to identify clinically significant cervical spine injuries in obtunded blunt trauma patients? *Am J Surg*. Dec 2013;206(6):987-93; discussion 993-4. doi:10.1016/j.amjsurg.2013.08.021

18. Choi BW, Song KJ, Chang H. Ossification of the posterior longitudinal ligament: a review of literature. *Asian Spine J*. Dec 2011;5(4):267-76. doi:10.4184/asj.2011.5.4.267

19. American College of Radiology. ACR Appropriateness Criteria[®] Myelopathy. American College of Radiology (ACR). Updated 2020. Accessed January 29, 2023.

https://acsearch.acr.org/docs/69484/Narrative/

20. Behrbalk E, Salame K, Regev GJ, Keynan O, Boszczyk B, Lidar Z. Delayed diagnosis of cervical spondylotic myelopathy by primary care physicians. *Neurosurg Focus*. Jul 2013;35(1):E1. doi:10.3171/2013.3.Focus1374

21. Davies BM, Mowforth OD, Smith EK, Kotter MR. Degenerative cervical myelopathy. *Bmj*. Feb 22 2018;360:k186. doi:10.1136/bmj.k186

 de Oliveira Vilaça C, Orsini M, Leite MA, et al. Cervical Spondylotic Myelopathy: What the Neurologist Should Know. *Neurol Int*. Nov 2 2016;8(4):6330. doi:10.4081/ni.2016.6330
 Waly FJ, Abduljabbar FH, Fortin M, Nooh A, Weber M. Preoperative Computed Tomography Myelography Parameters as Predictors of Outcome in Patients With Degenerative Cervical Myelopathy: Results of a Systematic Review. *Global Spine J*. Sep 2017;7(6):521-528. doi:10.1177/2192568217701101

24. American College of Radiology. ACR Appropriateness Criteria[®] Suspected Spine Trauma American College of Radiology. Updated 2018. Accessed December 1, 2022.

https://acsearch.acr.org/docs/69359/Narrative/

25. American College of Radiology. ACR Appropriateness Criteria[®] Inflammatory Back Pain: Known or Suspected Axial Spondyloarthritis. American College of Radiology (ACR). Updated 2021. Accessed December 1, 2022. https://acsearch.acr.org/docs/3094107/Narrative/

26. Koivikko MP, Koskinen SK. MRI of cervical spine injuries complicating ankylosing spondylitis. *Skeletal Radiol*. Sep 2008;37(9):813-9. doi:10.1007/s00256-008-0484-x

27. Taljanovic MS, Hunter TB, Wisneski RJ, et al. Imaging characteristics of diffuse idiopathic skeletal hyperostosis with an emphasis on acute spinal fractures: review. *AJR Am J Roentgenol*. Sep 2009;193(3 Suppl):S10-9, Quiz S20-4. doi:10.2214/ajr.07.7102

28. American College of Radiology. ACR Appropriateness Criteria[®] Management of Vertebral Compression Fractures. American College of Radiology. Updated 2022. Accessed December 1, 2022. https://acsearch.acr.org/docs/70545/Narrative/

29. Alexandru D, So W. Evaluation and management of vertebral compression fractures. *Perm J*. Fall 2012;16(4):46-51. doi:10.7812/tpp/12-037

30. Grams AE, Gempt J, Förschler A. Comparison of spinal anatomy between 3-Tesla MRI and CT-myelography under healthy and pathological conditions. *Surg Radiol Anat*. Jul 2010;32(6):581-5. doi:10.1007/s00276-009-0601-0

31. Morita M, Miyauchi A, Okuda S, Oda T, Iwasaki M. Comparison between MRI and myelography in lumbar spinal canal stenosis for the decision of levels of decompression surgery. *J Spinal Disord Tech*. Feb 2011;24(1):31-6. doi:10.1097/BSD.0b013e3181d4c993

32. Naganawa T, Miyamoto K, Ogura H, Suzuki N, Shimizu K. Comparison of magnetic resonance imaging and computed tomogram-myelography for evaluation of cross sections of cervical spinal morphology. *Spine (Phila Pa 1976)*. Jan 1 2011;36(1):50-6.

doi:10.1097/BRS.0b013e3181cb469c

33. Evidence-Based Clinical Guidelines for Multidisciplinary Spine Care: Diagnosis and Treatment of Lumbar Disc Herniation with Radiculopathy. North American Spine Society (NASS). Updated 2012. Accessed December 1, 2022.

https://www.spine.org/Portals/0/Assets/Downloads/ResearchClinicalCare/Guidelines/LumbarD iscHerniation.pdf

34. Ozdoba C, Gralla J, Rieke A, Binggeli R, Schroth G. Myelography in the Age of MRI: Why We Do It, and How We Do It. *Radiol Res Pract*. 2011;2011:329017. doi:10.1155/2011/329017

35. Kim YS, Han IH, Lee IS, Lee JS, Choi BK. Imaging findings of solitary spinal bony lesions and the differential diagnosis of benign and malignant lesions. *J Korean Neurosurg Soc*. 2012;52(2):126-132. doi:10.3340/jkns.2012.52.2.126

36. NCCN Clinical Practice Guidelines in Oncology (NCCN Guidelines): Central Nervous System Cancers Version 2.2022. National Comprehensive Cancer Network (NCCN). Updated September 29, 2022. Accessed January 23, 2023.

https://www.nccn.org/professionals/physician_gls/pdf/cns.pdf

37. Ziu E, Viswanathan VK, Mesfin FB. Spinal Metastasis. StatPearls Publishing. Updated August

22, 2022. Accessed December 1, 2022. https://www.ncbi.nlm.nih.gov/books/NBK441950/

38. McDonald MA, Kirsch CFE, Amin BY, et al. ACR Appropriateness Criteria([®]) Cervical Neck Pain or Cervical Radiculopathy. *J Am Coll Radiol*. May 2019;16(5s):S57-s76. doi:10.1016/j.jacr.2019.02.023

39. American College of Radiology. ACR Appropriateness Criteria[®] Suspected Spine Infection. American College of Radiology (ACR). Updated 2021. Accessed December 1, 2022. https://acsearch.acr.org/docs/3148734/Narrative/

40. Lener S, Hartmann S, Barbagallo GMV, Certo F, Thomé C, Tschugg A. Management of spinal infection: a review of the literature. *Acta Neurochir (Wien)*. Mar 2018;160(3):487-496. doi:10.1007/s00701-018-3467-2

41. Bond A, Manian FA. Spinal Epidural Abscess: A Review with Special Emphasis on Earlier Diagnosis. *Biomed Res Int*. 2016;2016:1614328. doi:10.1155/2016/1614328



42. Berbari EF, Kanj SS, Kowalski TJ, et al. 2015 Infectious Diseases Society of America (IDSA) Clinical Practice Guidelines for the Diagnosis and Treatment of Native Vertebral Osteomyelitis in Adults. *Clin Infect Dis*. Sep 15 2015;61(6):e26-46. doi:10.1093/cid/civ482

43. Düz B, Gocmen S, Secer HI, Basal S, Gönül E. Tethered cord syndrome in adulthood. *J Spinal Cord Med*. 2008;31(3):272-8. doi:10.1080/10790268.2008.11760722

44. Milhorat TH, Bolognese PA, Nishikawa M, et al. Association of Chiari malformation type I and tethered cord syndrome: preliminary results of sectioning filum terminale. *Surg Neurol*. Jul 2009;72(1):20-35. doi:10.1016/j.surneu.2009.03.008

45. Zalatimo O. Tethered Spinal Cord Syndrome. American Association of Neurological Surgeons (AANS). Accessed December 1, 2022. https://www.aans.org/Patients/Neurosurgical-Conditions-and-Treatments/Tethered-Spinal-Cord-Syndrome

46. Whitson WJ, Lane JR, Bauer DF, Durham SR. A prospective natural history study of nonoperatively managed Chiari I malformation: does follow-up MRI surveillance alter surgical decision making? *J Neurosurg Pediatr*. Aug 2015;16(2):159-66. doi:10.3171/2014.12.Peds14301
47. Timpone VM, Patel SH. MRI of a syrinx: is contrast material always necessary? *AJR Am J Roentgenol*. May 2015;204(5):1082-5. doi:10.2214/ajr.14.13310

48. American College of Radiology. ACR Appropriateness Criteria[®] Headache. American College of Radiology. Updated 2022. Accessed January 23, 2023.

https://acsearch.acr.org/docs/69482/Narrative/

49. American College of Radiology. ACR Appropriateness Criteria[®] Headache-Child. American College of Radiology. Updated 2017. Accessed December 1, 2022.

https://acsearch.acr.org/docs/69439/Narrative/

50. Strahle J, Smith BW, Martinez M, et al. The association between Chiari malformation Type I, spinal syrinx, and scoliosis. *J Neurosurg Pediatr*. Jun 2015;15(6):607-11.

doi:10.3171/2014.11.Peds14135

51. Juvenile Scoliosis. Scoliosis Research Society (SRS). Accessed December 1, 2022. https://www.srs.org/professionals/online-education-and-resources/conditions-and-treatments/juvenile-scoliosis

52. American College of Radiology. ACR Appropriateness Criteria[®] Scoliosis-Child. American College of Radiology. Updated 2018. Accessed December 1, 2022.

https://acsearch.acr.org/docs/3101564/Narrative/

53. Trenga AP, Singla A, Feger MA, Abel MF. Patterns of congenital bony spinal deformity and associated neural anomalies on X-ray and magnetic resonance imaging. *J Child Orthop*. Aug 2016;10(4):343-52. doi:10.1007/s11832-016-0752-6

54. Ozturk C, Karadereler S, Ornek I, Enercan M, Ganiyusufoglu K, Hamzaoglu A. The role of routine magnetic resonance imaging in the preoperative evaluation of adolescent idiopathic scoliosis. *Int Orthop*. Apr 2010;34(4):543-6. doi:10.1007/s00264-009-0817-y

55. Strahle J, Muraszko KM, Kapurch J, Bapuraj JR, Garton HJ, Maher CO. Chiari malformation Type I and syrinx in children undergoing magnetic resonance imaging. *J Neurosurg Pediatr*. Aug 2011;8(2):205-13. doi:10.3171/2011.5.Peds1121

56. Radic JAE, Cochrane DD. Choosing Wisely Canada: Pediatric Neurosurgery Recommendations. *Paediatr Child Health*. Sep 2018;23(6):383-387. doi:10.1093/pch/pxy012

57. Hertzler DA, 2nd, DePowell JJ, Stevenson CB, Mangano FT. Tethered cord syndrome: a review of the literature from embryology to adult presentation. *Neurosurg Focus*. Jul 2010;29(1):E1. doi:10.3171/2010.3.Focus1079

58. Shah LM, Salzman KL. Imaging of spinal metastatic disease. *Int J Surg Oncol*. 2011;2011:769753. doi:10.1155/2011/769753

59. Chhetri SK, Gow D, Shaunak S, Varma A. Clinical assessment of the sensory ataxias; diagnostic algorithm with illustrative cases. *Pract Neurol*. Aug 2014;14(4):242-51. doi:10.1136/practneurol-2013-000764

60. Foster H, Drummond P, Jandial S, Clinch J, Wood M, Driscoll S. Evaluation of gait disorders in children. BMJ Best Practice. Updated February 23, 2021. Accessed January 23, 2023. https://bestpractice.bmj.com/topics/en-us/709

61. Standford Medicine. Gait Abnormalities. Stanford University. Accessed January 23, 2023. https://stanfordmedicine25.stanford.edu/the25/gait.html

62. Haynes KB, Wimberly RL, VanPelt JM, Jo CH, Riccio AI, Delgado MR. Toe Walking: A Neurological Perspective After Referral From Pediatric Orthopaedic Surgeons. *J Pediatr Orthop*. Mar 2018;38(3):152-156. doi:10.1097/bpo.00000000001115

63. Marshall FJ. Approach to the elderly patient with gait disturbance. *Neurol Clin Pract*. Jun 2012;2(2):103-111. doi:10.1212/CPJ.0b013e31825a7823

64. Pirker W, Katzenschlager R. Gait disorders in adults and the elderly : A clinical guide. *Wien Klin Wochenschr*. Feb 2017;129(3-4):81-95. doi:10.1007/s00508-016-1096-4

65. Vitzthum HE, Dalitz K. Analysis of five specific scores for cervical spondylogenic myelopathy. *Eur Spine J*. Dec 2007;16(12):2096-103. doi:10.1007/s00586-007-0512-x

66. Pomerantz SR. Myelography: modern technique and indications. *Handb Clin Neurol*. 2016;135:193-208. doi:10.1016/b978-0-444-53485-9.00010-6

67. Ahmed A. MRI features of disseminated 'drop metastases'. *S Afr Med J*. Jul 2008;98(7):522-3.

68. Batool A, Kasi A. Leptomeningeal Carcinomatosis. StatPearls Publishing

Copyright © 2022, StatPearls Publishing LLC. Updated April 5, 2022. Accessed December 1, 2022. https://www.ncbi.nlm.nih.gov/books/NBK499862/

69. Dias M, Partington M. Congenital Brain and Spinal Cord Malformations and Their Associated Cutaneous Markers. *Pediatrics*. Oct 2015;136(4):e1105-19. doi:10.1542/peds.2015-2854



POLICY HISTORY

Date	Summary
May 2023	Updated references
	Updated background section
	Clarified pathological reflexes
	 Added pseudoarthrosis to surgery section
	 Added "Further evaluation of indeterminate or questionable findings on prior imaging":
	Clarified cerebellar ataxia in gait table
	 Removed radicular pain and malaise from Isolated Back Pain in the Pediatric population: Red flags.
	Removed Additional Resources
	 General Information moved to beginning of guideline with added statement on clinical indications not addressed in this guideline Added statement regarding further evaluation of indeterminate findings on prior imaging
March 2022	Added
	 Combination request for overlapping body part statement Clarified muscle weakness not related to plexopathy or peripheral neuropathy Clarified bowel and bladder dysfunction – not related to an inherent bowel or bladder problem Descriptions for tethered cord Clarified CT myelogram section Background section of Drop Metastases Background section of Leptomeningeal Carcinomatosis Clarified toe walking in pediatric patient with myelopathy for thoracic spine Removed Removed from combination section syrinx and syringomyelia and
	 added subsection for cervical and thoracic spine section Removed pediatric back pain from the total spine combination section

Reviewed / Approved by NIA Clinical Guideline Committee

Disclaimer: National Imaging Associates, Inc. (NIA) authorization policies do not constitute medical advice and are not intended to govern or otherwise influence the practice of medicine. These policies are not meant to supplant your normal procedures, evaluation, diagnosis, treatment and/or care plans for your patients. Your professional judgement must be exercised and followed in all respects with regard to the treatment and care of your patients. These policies apply to all Evolent Health LLC subsidiaries including, but not limited to, National Imaging Associates ("NIA"). The policies constitute only the reimbursement and coverage guidelines of NIA. Coverage for services varies for individual members in accordance with the terms and conditions of applicable Certificates of Coverage, Summary Plan Descriptions, or contracts with governing regulatory agencies. NIA reserves the right to review and update the guidelines at its sole discretion. Notice of such changes, if necessary, shall be provided in accordance with the terms and conditions of provider agreements and any applicable laws or regulations.





*National Imaging Associates, Inc.	
Clinical guidelines: LUMBAR SPINE CT	Original Date: September 1997
CPT Codes: 72131, 72132, 72133	Last Revised Date: May 2023
Guideline Number: NIA_CG_045	Implementation Date: January 2024

GENERAL INFORMATION

- It is an expectation that all patients receive care/services from a licensed clinician. All appropriate supporting documentation, including recent pertinent office visit notes, laboratory data, and results of any special testing must be provided. If applicable: All prior relevant imaging results and the reason that alternative imaging cannot be performed must be included in the documentation submitted.
- Where a specific clinical indication is not directly addressed in this guideline, medical necessity determination will be made based on widely accepted standard of care criteria. These criteria are supported by evidence-based or peer-reviewed sources such as medical literature, societal guidelines and state/national recommendations.

INDICATIONS FOR LUMBAR SPINE CT

⁺If there is a combination request* for an overlapping body part, either requested at the same time or sequentially (within the past 3 months) the results of the prior study should be:

- Inconclusive or show a need for additional or follow up imaging evaluation OR
- The office notes should clearly document an indication why overlapping imaging is needed and how it will change management for the patient.

(*Unless approvable in the combination section as noted in the guidelines)

For evaluation of neurologic deficits when Lumbar Spine MRI is contraindicated or inappropriate

- With any of the following new neurological deficits documented on physical exam
 - Extremity muscular weakness (and not likely caused by plexopathy, or peripheral neuropathy)^{1, 2}
 - Pathologic or abnormal reflexes (and not likely caused by plexopathy, or peripheral neuropathy)

Page **1** of **19** Lumbar Spine CT

- Absent/decreased sensory changes along a particular lumbar dermatome (nerve distribution): pin prick, touch, vibration, proprioception or temperature (and not likely caused by plexopathy, or peripheral neuropathy)
- Lower extremity increased muscle tone
- New onset bowel or bladder dysfunction (e.g., retention or incontinence)- not related to an inherent bowel or bladder process
- Gait abnormalities (see <u>Table 1</u> for more details)
- New onset foot drop (Not related to a peripheral nerve injury, e.g., peroneal nerve)
- Cauda Equina Syndrome as evidence by severe back pain/sciatica along with one of the defined symptoms (see <u>Overview</u> section)

For evaluation of back pain with any of the following when Lumbar Spine MRI is contraindicated³⁻¹¹

- With new or worsening objective neurologic deficits* on exam, as above
- Failure of conservative treatment* for at least six (6) weeks within the last six (6) months
- With progression or worsening of symptoms during the course of conservative treatment*
- With an abnormal electromyography (EMG) or nerve conduction study (if performed) indicating a lumbar radiculopathy. (EMG is not recommended to determine the cause of axial lumbar, thoracic, or cervical spine pain¹²)
- Isolated back pain in pediatric population¹³ conservative care not required if red flags present. Red flags that prompt imaging include any of the following:
 - Age 5 or younger, OR
 - o Constant pain, OR
 - Pain lasting > 4 weeks, OR
 - Abnormal neurologic examination, **OR**
 - Early morning stiffness and/or gelling, OR
 - Night pain that prevents or disrupts sleep, OR
 - o Radicular pain, OR
 - Fever or weight loss or malaise, **OR**
 - o Postural changes (e.g., kyphosis or scoliosis), OR
 - Limp (or refusal to walk in a younger child)^{14, 15}

As part of initial pre-operative/post-operative/procedural evaluation ("CT best examination to assess for hardware complication, extent of fusion and pseudoarthrosis"^{11, 16} and MRI for cord, nerve root compression, disc pathology, or post-op infection)

[Note: If ordered by Neurosurgeon or orthopedic surgeon for purposes of surgical planning, a contraindication to MRI is not required.]

• For preoperative evaluation/planning

Page **2** of **19** Lumbar Spine CT



- CT discogram
- Evaluation of post operative pseudoarthrosis after initial x-rays (CT should not be done before 6 months after surgery)
- CSF leak highly suspected and supported by patient history and/or physical exam findings (leak (known or suspected spontaneous (idiopathic) intracranial hypotension (SIH), post lumbar puncture headache, post spinal surgery headache, orthostatic headache, rhinorrhea or otorrhea, or cerebrospinal-venous fistula -preferred exam CT myelogram))¹⁷
- A follow-up study may be needed to help evaluate a patient's progress after treatment, procedure, intervention, or surgery in the last 6 months. Documentation requires a medical reason that clearly indicates why additional imaging is needed for the type and area(s) requested (routine surveillance post-op not indicated without symptoms)
- Surgical infection as evidenced by signs/symptoms, laboratory, or prior imaging findings
- New or changing neurological deficits or symptoms post-operatively^{16, 18} see <u>neurological deficit</u> section above
- When combo requests are submitted (see <u>above statement</u>⁺) (i.e., MRI and CT of the spine), the office notes should clearly document the need for both studies to be done simultaneously, i.e., the need for both soft tissue and bony anatomy is required¹⁹
 - Combination requests where both lumbar spine CT and MRI lumbar spine are both approvable (not an all-inclusive list):
 - Pathologic or complex fractures
 - Malignant process of spine with both bony and soft tissue involvement
 - Clearly documented indication for bony and soft tissue abnormality where assessment will change management for the patient

For evaluation of trauma or acute injury²⁰

- Presents with any of the following <u>neurological deficits</u> as above
- With progression or worsening of symptoms during the course of conservative treatment*
- History of underlying spinal abnormalities (i.e., ankylosing spondylitis or diffuse idiopathic skeletal hyperostosis) (Both MRI and CT would be approvable)²¹
- When the patient is clinically unevaluable or there are preliminary imaging findings (xray or CT) needing further evaluation

("MRI and CT provide complementary information. When indicated it is appropriate to perform both examinations") 20

For evaluation of known fracture or new compression fractures with worsening back pain^{20, 22}

- To assess union of a fracture when physical examination, plain radiographs, or prior imaging suggest delayed or non-healing
- To determine the position of fracture fragments



Page **3** of **19** Lumbar Spine CT

- With history of malignancy (if MRI is contraindicated or cannot be performed)
- With an associated new focal <u>neurologic deficit</u> as above²³
- Prior to a planned surgery/intervention or if the results of the CT will change management

CT myelogram: When MRI cannot be performed/contraindicated/surgeon preference

- When signs and symptoms are inconsistent or not explained by the MRI findings²⁴⁻²⁸
- Demonstration of the site of a CSF leak (known or suspected spontaneous (idiopathic) intracranial hypotension (SIH), post lumbar puncture headache, post spinal surgery headache, orthostatic headache, rhinorrhea or otorrhea, or cerebrospinal-venous fistula)
- Surgical planning, especially regarding to the nerve roots or evaluation of dural sac

Pars defect (spondylolysis) or spondylolisthesis

- Pars defect (spondylolysis) or spondylolisthesis in adults when Flexion/Extension x-rays show instability
- Clinically suspected Pars defect (spondylolysis) which is not seen on plain films in pediatric population (<18 yr) (flexion extension instability not required) and imaging would change treatment²⁹⁻³¹ when MRI is contraindicated/cannot be performed or surgeon preference

NOTE: Initial imaging (x-ray, or planar bone scan <u>without SPECT</u>; Bone scan with SPECT is superior to MRI and CT in the detection of pars interarticularis pathology including spondylolysis)³²

For evaluation of tumor, cancer, or metastasis with any of the following:

(MRI is usually the preferred study- CT may be needed to further characterize solitary indeterminate lesions seen on MRI)^{33, 34}

- Primary tumor
 - o Initial staging primary spinal tumor³⁵
 - Follow-up of known primary cancer of patient undergoing active treatment within the past year or as per surveillance imaging guidance for that cancer
 - Known spinal tumor with new signs or symptoms (e.g., new or increasing nontraumatic pain, physical, laboratory, and/or imaging findings)
 - With an associated new focal <u>neurologic deficit</u> as above²³
- Metastatic tumor
 - With evidence of metastasis on bone scan needing further clarification OR inconclusive findings on a prior imaging exam
 - o With an associated new focal neurologic deficit²³
 - Known malignancy with new signs or symptoms (e.g., new or increasing nontraumatic pain, radiculopathy or back pain that occurs at night and wakes



the patient from sleep with known active cancer, physical, laboratory, and/or imaging findings) in a tumor that tends to metastasize to the spine^{36, 37}

Further evaluation of indeterminate or questionable findings on prior imaging.

- For initial evaluation of an inconclusive finding on a prior imaging report that requires further clarification. When MRI cannot be performed, is contraindicated, or CT is preferred to characterize the finding ³⁶
- One follow-up exam of a prior indeterminate MR/CT finding to ensure no suspicious interval change has occurred. (No further surveillance unless specified as highly suspicious or change was found on last follow-up exam (When MRI cannot be performed, is contraindicated, or CT is preferred to characterize the finding ³⁶

Indication for combination studies for the initial pre-therapy staging of cancer, OR active monitoring for recurrence as clinically indicated OR evaluation of suspected metastases

• ≤ 5 concurrent studies to include CT or MRI of any of the following areas as appropriate depending on the cancer: Neck, Abdomen, Pelvis, Chest, Brain, Cervical Spine, Thoracic Spine or Lumbar Spine

For evaluation of known or suspected infection (osteomyelitis), abscess or inflammatory disease when Lumbar Spine MRI is contraindicated^{4, 38, 39,42}

- Infection:
 - As evidenced by signs and/or symptoms, laboratory (i.e., abnormal white blood cell count, ESR and/or CRP) or prior imaging findings⁴⁰
 - Follow-up imaging of infection
 - With worsening symptoms/laboratory values (i.e., white blood cell count, ESR/CRP) or radiographic findings⁴¹
- Spondyloarthropathies
 - Ankylosing Spondylitis/Spondyloarthropathies with non-diagnostic or indeterminate x-ray and rheumatology workup

For evaluation of spine abnormalities related to immune system suppression, e.g., HIV, chemotherapy, leukemia, or lymphoma, and Lumbar Spine MRI is contraindicated³⁸

• As evidenced by signs/symptoms, laboratory, or prior imaging findings

Other Indications for a Lumbar Spine CT when MRI is contraindicated or cannot be performed

(Note- See combination requests, below, for initial advanced imaging assessment and preoperatively)

- Tethered cord, or spinal dysraphism (known or suspected) based on preliminary imaging, neurological exam, and/or high-risk cutaneous stigmata⁴²⁻⁴⁴
- Known anorectal malformations^{45, 46}



Page **5** of **19** Lumbar Spine CT

- Suspicious sacral dimple (those that are deep, larger than 0.5 cm, located within the superior portion of the gluteal crease or above the gluteal crease, multiple dimples, or associated with other cutaneous markers) (D'Alessandro, 2009) or duplicated or deviated gluteal cleft⁴⁷
 - o in patients ≤ 3 months should have ultrasound
- Toe walking in a child when associated with upper motor neuron signs, including hyperreflexia, spasticity; or orthopedic deformity with concern for spinal cord pathology/tethered cord (e.g., pes cavus, clawed toes, leg, or foot length deformity (excluding tight heel cords))
- Known Chiari II (Arnold-Chiari syndrome), III, or IV malformation
- For follow-up/repeat evaluation of Arnold-Chiari I with new signs or symptoms suggesting recurrent spinal cord tethering (For initial diagnosis see below)
- Suspected neuroinflammatory Conditions/Diseases (e.g., sarcoidosis, Behcet's)
 After detailed neurological exam and appropriate initial work up completed

COMBINATION STUDIES WITH LUMBAR SPINE CT WHEN MRI IS CONTRAINDICATED OR CANNOT BE PERFORMED OR SURGEON PREFERENCE

Any combination of Cervical and/or Thoracic and/or Lumbar CTs

Note: These body regions might be evaluated separately or in combination as documented in the clinical notes by physical examination findings (e.g., localization to a particular segment of the spinal cord), patient history, and other available information, including prior imaging.

Exception- Indications for combination studies^{48, 49}: Are approved indications as noted below and being performed in children who will need anesthesia for the procedure

- Any combination of these studies for:
 - Survey/complete initial assessment of infant/child with congenital scoliosis or juvenile idiopathic scoliosis under the age of 10⁵⁰⁻⁵² (e.g., congenital scoliosis, idiopathic scoliosis, scoliosis with vertebral anomalies)
 - In the presence of neurological deficit, progressive spinal deformity, or for preoperative planning⁵³
 - Back pain with known vertebral anomalies (hemivertebrae, hypoplasia, agenesis, butterfly, segmentation defect, bars, or congenital wedging) in a child on preliminary imaging
 - Scoliosis with any of the following⁵⁴:
 - Progressive spinal deformity;
 - Neurologic deficit (new or unexplained);
 - Early onset;
 - Atypical curve (e.g., short segment, >30' kyphosis, left thoracic curve, associated organ anomalies);
 - Pre-operative planning; OR

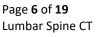

- When office notes clearly document how imaging will change management
- Arnold-Chiari malformations^{55, 56}
 - o Arnold-Chiari I
 - For evaluation of spinal abnormalities associated with initial diagnosis of Arnold-Chiari Malformation. (C/T/L spine due to association with tethered cord and syringomyelia), and initial imaging has not been completed^{44, 50}
 - Arnold-Chiari II-IV For initial evaluation and follow-up as appropriate
 - Usually associated with open and closed spinal dysraphism, particularly meningomyelocele)
- Tethered cord, or spinal dysraphism (known or suspected) based on preliminary imaging, neurological exam, and/or high-risk cutaneous stigmata,⁴²⁻⁴⁴ when anesthesia required for imaging⁵⁷ (e.g., meningomyelocele, lipomeningomyelocele, diastematomyelia, fatty/thickened filum terminale, and other spinal cord malformations)
- Oncological Applications (e.g., primary nervous system, metastatic)
 - Drop metastasis from brain or spine (imaging also includes brain; CT spine imaging in this scenario is usually CT myelogram)- See <u>Overview</u>
 - Suspected leptomeningeal carcinomatosis (LC)⁵⁸- See Overview
 - Any combination of these for spinal survey in patient with metastases
 - o Tumor evaluation and monitoring in neurocutaneous syndromes
- CSF leak highly suspected and supported by patient history and/or physical exam findings (leak (known or suspected spontaneous (idiopathic) intracranial hypotension (SIH), post lumbar puncture headache, post spinal surgery headache, orthostatic headache, rhinorrhea or otorrhea, or cerebrospinal-venous fistula -preferred exam CT myelogram))¹⁷
- CT myelogram when meets above guidelines and MRI is contraindicated or for surgical planning
- Post-procedure (discogram) CT

BACKGROUND

Computed tomography is used for the evaluation, assessment of severity, and follow-up of diseases of the spine. Its use in the thoracic spine is limited, however, due to the lack of epidural fat in this part of the body. CT myelography improves the contrast severity of CT, but it is also invasive. CT may be used for conditions, e.g., degenerative changes, infection, and immune suppression, when magnetic resonance imaging (MRI) is contraindicated. It may also be used in the evaluation of tumors, cancer, or metastasis in the thoracic spine, and it may be used for preoperative and post-surgical evaluations. CT obtains images from different angles

and uses computer processing to show a cross-section of body tissues and organs. CT is fast and is often performed in acute settings. It provides good visualization of cortical bone.

OVERVIEW

*Conservative Therapy – This should include a multimodality approach consisting of a combination of active and inactive components. Inactive components, such as rest, ice, heat, modified activities, medical devices, acupuncture and/or stimulators, medications, injections (epidural, facet, bursal, and/or joint, not including trigger point), and diathermy can be utilized. Active modalities may consist of physical therapy, a physician-supervised home exercise program**, regular Osteopathic Manipulative medicine treatments or chiropractic care when considered safe and appropriate.

****Home Exercise Program - (HEP)/Therapy** – the following elements are required to meet guidelines for completion of conservative therapy^{4, 11}:

- Information provided on exercise prescription/plan; AND
- Follow-up with member with documentation provided regarding lack of improvement (failed) after completion of HEP (after suitable 6-week period), or inability to complete HEP due to physical reason- i.e., increased pain, inability to physically perform exercises. (Patient inconvenience or noncompliance without explanation does not constitute "inability to complete" HEP).
- Dates and duration of failed PT, physician-supervised HEP, or chiropractic treatment should be documented in the original office notes or an addendum to the notes.

Table 1: Gait and spine imaging⁵⁹⁻⁶⁴

Gait	Characteristic	Work up/Imaging
Hemiparetic	Spastic unilateral, circumduction	Brain and/or, Cervical spine imaging
		based on associated symptoms
Diplegic	Spastic bilateral, circumduction	Brain, Cervical and Thoracic Spine
		imaging
Myelopathic	Wide based, stiff, unsteady	Cervical and/or Thoracic spine MRI
		based on associated symptoms
Cerebellar ataxic	Broad based, clumsy, staggering, lack of coordination, usually also	Brain imaging see Brain MRI Guideline
	with limb ataxia	
Apraxic	Magnetic, shuffling, difficulty initiating	Brain imaging see Brain MRI Guideline
Parkinsonian	Stooped, small steps, rigid, turning en bloc, decreased arm swing	Brain Imaging see Brain MRI Guideline
Choreiform	Irregular, jerky, involuntary	Medication review, consider brain
	movements	imaging as per movement disorder
		Brain MR guidelines
Sensory ataxic	Cautious, stomping, worsening	EMG, blood work, consider spinal
	without visual input (ie +	(cervical or thoracic cord imaging)
	Romberg)	imaging based on EMG
Neurogenic	Steppage, dragging of toes	 EMG initial testing;
		• BUT if there is a foot drop,
		lumbar spine MRI is
		appropriate without EMG
		Pelvis MR if there is
		evidence of plexopathy
Vestibular	Insecure, veer to one side, worse	Consider Brain/IAC MRI see Brain MRI
	when eyes closed, vertigo	Guideline

Table 2: CT and Cutaneous Stigmata⁶⁵

High RiskIntermediate RiskLow Risk•Hypertrichosis•Capillary•Coccygeal dimple•Infantilemalformations (also•Light hair•hemangiomareferred to as NFS or•Isolated café au lait•Atretic meningocelesalmon patch whenspots•DSTpink and poorly•Mongolian spots•Subcutaneousdefined or PWS•Hypo- andipomawhen darker red andhypermelanoticmacules or papules•SegmentalDeviated or forkedhemangiomas inDeviated or forked	Risk Stratification for Various Cutaneous Markers		
 Infantile malformations (also hemangioma Atretic meningocele DST Subcutaneous lipoma Caudal appendage Segmental hemangiomas in 	<u>High Risk</u>	Intermediate Risk	Low Risk
LUMBAR [‡] syndrome	 Infantile hemangioma Atretic meningocele DST Subcutaneous lipoma Caudal appendage Segmental hemangiomas in association with 	malformations (also referred to as NFS or salmon patch when pink and poorly defined or PWS when darker red and	 Light hair Isolated café au lait spots Mongolian spots Hypo- and hypermelanotic macules or papules Deviated or forked

Tethered spinal cord syndrome – a neurological disorder caused by tissue attachments that limit the movement of the spinal cord within the spinal column. Although this condition is rare, it can continue undiagnosed into adulthood. The primary cause is myelomeningocele and lipomyelomeningocele; the following are other causes that vary in severity of symptoms and treatment.

- Dermal sinus tract (a rare congenital deformity)
- Diastematomyelia (split spinal cord)
- Lipoma
- Tumor

Page **10** of **19** Lumbar Spine CT

- Thickened/tight filum terminale
- History of spine trauma/surgery
- Arnold-Chiari Malformation

Sacral Dimples – Simple midline dimples are the most commonly encountered dorsal cutaneous stigmata in neonates and indicate low risk for spinal dysraphism. Only atypical dimples are associated with a high risk for spinal dysraphism, particularly those that are large (>5 mm), high on the back (>2.5 cm from the anus), or appear in combination with other lesions.⁶⁶ High-risk cutaneous stigmata in neonates include hemangiomas, upraised lesions (i.e., masses, tails, and hairy patches), and multiple cutaneous stigmata (**Table 2**).

Back Pain with Cancer History – Bone is the third most common site of metastases after the liver and the lungs, and approximately two-thirds of all osseous metastases occur in the spine.

Approximately 60–70% of patients with systemic cancer will have spinal metastasis. Radiographic (x-ray) examination should be performed in cases of back pain when a patient has a cancer history, but without known active cancer or a tumor that tends to metastasize to the spine. This can make a diagnosis in many cases. This may occasionally allow for selection of bone scan in lieu of MRI in some cases. When radiographs do not answer the clinical question, then MRI may be appropriate after a consideration of conservative care.

"Neoplasms causing VCF (vertebral compression fractures) include: 1) primary bone neoplasms, such as hemangioma (aggressive type) or giant cell tumors, and tumor-like conditions causing bony and cellular remodeling, such as aneurysmal bone cysts, or Paget's disease (osteitis deformans), 2) primary malignant neoplasms including but not limited to multiple myeloma and lymphoma and 3) metastatic neoplasms."²²

Most common spine metastasis involving primary metastasis originate from the following tumors in descending order: breast (21%), lung (19%), prostate (7.5%), renal (5%), gastrointestinal (4.5%), and thyroid (2.5%). While all tumor can seed to the spine, the cancers mentioned above metastasize to the spinal column early in the disease process.³⁷

CT Myelogram – Myelography is the instillation of intrathecal contrast media under fluoroscopy. Patients are then imaged with CT to evaluate for spinal canal pathology. Although this technique has diminished greatly due to the advent of MRI due to its non-invasiveness and superior soft-tissue contrast, myelography is still a useful technique for conventional indications, such as spinal stenosis, when MRI is contraindicated, nondiagnostic, or surgeon preference (see guidelines above) brachial plexus injury in neonates, radiation therapy treatment planning, and cerebrospinal fluid (CSF) leak.

Cauda Equina Syndrome

- Symptoms include severe back pain or sciatica along with one or more of the following:
 - Saddle anesthesia loss of sensation restricted to the area of the buttocks, perineum and inner surfaces of the thighs (areas that would sit on a saddle).
 - o Recent bladder/bowel dysfunction
 - o Achilles reflex absent on both sides
 - o Sexual dysfunction that can come on suddenly
 - o Absent anal reflex and bulbocavernosus reflex
- This is a "Red Flag" situation and Lumbar Spine MRI is approvable.

Drop Metastases⁶⁷ – Drop metastases are intradural extramedullary spinal metastases that arise from intracranial lesions. Common examples of intracranial neoplasms that result in drop metastases include pineal tumors, ependymomas, medulloblastomas, germinomas, primitive neuroectodermal tumors (PNET), glioblastomas multiform, anaplastic astrocytomas, oligodendrogliomas and less commonly choroid plexus neoplasms and teratomas.



Leptomeningeal Carcinomatosis⁶⁸ – Leptomeningeal carcinomatosis is a complication of cancer in which cancerous cells spread to the membranes (meninges) that covers the brain and spinal cord. The most common solid tumors that involve the leptomeninges are breast, lung, melanoma, gastrointestinal, and primary central nervous system tumors.



REFERENCES

1. Moore KR, Tsuruda JS, Dailey AT. The value of MR neurography for evaluating extraspinal neuropathic leg pain: a pictorial essay. *AJNR Am J Neuroradiol*. Apr 2001;22(4):786-94.

2. Dydyk AM, Hameed S. Lumbosacral Plexopathy. StatPearls Publishing

Copyright © 2022, StatPearls Publishing LLC. Updated March 26, 2022. Accessed November 16, 2022. https://www.ncbi.nlm.nih.gov/books/NBK556030/

Jarvik JG, Gold LS, Comstock BA, et al. Association of early imaging for back pain with clinical outcomes in older adults. *Jama*. Mar 17 2015;313(11):1143-53. doi:10.1001/jama.2015.1871
 Last AR, Hulbert K. Chronic low back pain: evaluation and management. *Am Fam Physician*. Jun 15 2009;79(12):1067-74.

5. North American Spine Society. Five things physicians and patients should question. Choosing Wisely Initiative ABIM Foundation. Updated 2019. Accessed November 19, 2022.

https://www.choosingwisely.org/societies/north-american-spine-society/

6. American Association of Neurological Surgeons, Congress of Neurological Surgeons. Five things physicians and patients should question: Don't obtain imaging (plain radiographs, magnetic resonance imaging, computed tomography [CT], or other advanced imaging) of the spine in patients with non-specific acute low back pain and without red flags. Choosing Wisely Initiative ABIM Foundation. Updated 2014. Accessed November 19, 2022.

https://www.choosingwisely.org/clinician-lists/american-association-neurological-surgeonsimaging-for-nonspecific-acute-low-back-pain/

7. American Chiropractic Association. Five things physicians and patients should question. Choosing Wisely Initiative ABIM Foundation. Updated July 12, 2021. Accessed December 1 2022. https://www.choosingwisely.org/societies/american-chiropractic-association/

8. American College of Emergency Physicians. Five Things Physicians and Patients Should Question. Five More Things Physicians and Patients Should Question. Choosing Wisely Initiative ABIM Foundation. Updated June 18, 2018. Accessed December 1, 2022.

https://www.choosingwisely.org/wp-content/uploads/2015/02/ACEP-Choosing-Wisely-List.pdf 9. American Academy of Family Physicians. Twenty things physicians and patients should question. Choosing Wisely Initiative ABIM Foundation. Updated 2021. Accessed November 19, 2022. https://www.choosingwisely.org/societies/american-academy-of-family-physicians/ 10. Chou R, Qaseem A, Snow V, et al. Diagnosis and treatment of low back pain: a joint clinical practice guideline from the American College of Physicians and the American Pain Society. *Ann Intern Med*. Oct 2 2007;147(7):478-91. doi:10.7326/0003-4819-147-7-200710020-00006 11. American College of Radiology. ACR Appropriateness Criteria[®] Low Back Pain. American College of Radiology (ACR). Updated 2021. Accessed January 29, 2023. https://acsearch.acr.org/docs/69483/Narrative/

12. North American Spine Society. Five things physicians and patients should question: Don't use electromyography (EMG) and nerve conduction studies (NCS) to determine the cause of axial lumbar, thoracic or cervical spine pain. Choosing Wisely Initiative ABIM Foundation. Updated 2019. Accessed December 1, 2022. https://www.choosingwisely.org/clinician-lists/nass-emg-nerve-conduction-studies-to-determine-cause-of-spine-pain/



13. American College of Radiology. ACR Appropriateness Criteria[®]Back Pain–Child. American College of Radiology (ACR). Updated 2016. Accessed December 1, 2022.

https://acsearch.acr.org/docs/3099011/Narrative/

14. Bernstein RM, Cozen H. Evaluation of back pain in children and adolescents. *Am Fam Physician*. Dec 1 2007;76(11):1669-76.

15. Feldman DS, Straight JJ, Badra MI, Mohaideen A, Madan SS. Evaluation of an algorithmic approach to pediatric back pain. *J Pediatr Orthop*. May-Jun 2006;26(3):353-7. doi:10.1097/01.bpo.0000214928.25809.f9

16. Rao D, Scuderi G, Scuderi C, Grewal R, Sandhu SJ. The Use of Imaging in Management of Patients with Low Back Pain. *J Clin Imaging Sci*. 2018;8:30. doi:10.4103/jcis.JCIS_16_18

17. Starling A, Hernandez F, Hoxworth JM, et al. Sensitivity of MRI of the spine compared with CT myelography in orthostatic headache with CSF leak. *Neurology*. Nov 12 2013;81(20):1789-92. doi:10.1212/01.wnl.0000435555.13695.22

18. Corona-Cedillo R, Saavedra-Navarrete MT, Espinoza-Garcia JJ, Mendoza-Aguilar AN, Ternovoy SK, Roldan-Valadez E. Imaging Assessment of the Postoperative Spine: An Updated Pictorial Review of Selected Complications. *Biomed Res Int*. 2021;2021:9940001. doi:10.1155/2021/9940001

19. Fisher BM, Cowles S, Matulich JR, Evanson BG, Vega D, Dissanaike S. Is magnetic resonance imaging in addition to a computed tomographic scan necessary to identify clinically significant cervical spine injuries in obtunded blunt trauma patients? *Am J Surg*. Dec 2013;206(6):987-93; discussion 993-4. doi:10.1016/j.amjsurg.2013.08.021

20. American College of Radiology. ACR Appropriateness Criteria[®] Suspected Spine Trauma American College of Radiology. Updated 2018. Accessed December 1, 2022.

https://acsearch.acr.org/docs/69359/Narrative/

21. Koivikko MP, Koskinen SK. MRI of cervical spine injuries complicating ankylosing spondylitis. *Skeletal Radiol*. Sep 2008;37(9):813-9. doi:10.1007/s00256-008-0484-x

22. American College of Radiology. ACR Appropriateness Criteria[®] Management of Vertebral Compression Fractures. American College of Radiology. Updated 2022. Accessed December 1, 2022. https://acsearch.acr.org/docs/70545/Narrative/

23. Alexandru D, So W. Evaluation and management of vertebral compression fractures. *Perm J*. Fall 2012;16(4):46-51. doi:10.7812/tpp/12-037

 Morita M, Miyauchi A, Okuda S, Oda T, Iwasaki M. Comparison between MRI and myelography in lumbar spinal canal stenosis for the decision of levels of decompression surgery. *J Spinal Disord Tech*. Feb 2011;24(1):31-6. doi:10.1097/BSD.0b013e3181d4c993
 Naganawa T, Miyamoto K, Ogura H, Suzuki N, Shimizu K. Comparison of magnetic resonance imaging and computed tomogram-myelography for evaluation of cross sections of cervical spinal morphology. *Spine (Phila Pa 1976)*. Jan 1 2011;36(1):50-6. doi:10.1097/BRS.0b013e3181cb469c

26. Evidence-Based Clinical Guidelines for Multidisciplinary Spine Care: Diagnosis and Treatment of Lumbar Disc Herniation with Radiculopathy. North American Spine Society (NASS). Updated 2012. Accessed December 1, 2022.



https://www.spine.org/Portals/0/Assets/Downloads/ResearchClinicalCare/Guidelines/LumbarD iscHerniation.pdf

Ozdoba C, Gralla J, Rieke A, Binggeli R, Schroth G. Myelography in the Age of MRI: Why We Do It, and How We Do It. *Radiol Res Pract*. 2011;2011:329017. doi:10.1155/2011/329017
 Grams AE, Gempt J, Förschler A. Comparison of spinal anatomy between 3-Tesla MRI and CT-myelography under healthy and pathological conditions. *Surg Radiol Anat*. Jul

2010;32(6):581-5. doi:10.1007/s00276-009-0601-0

29. Cohen E, Stuecker RD. Magnetic resonance imaging in diagnosis and follow-up of impending spondylolysis in children and adolescents: early treatment may prevent pars defects. *J Pediatr Orthop B*. Mar 2005;14(2):63-7. doi:10.1097/01202412-200503000-00001

30. Kobayashi A, Kobayashi T, Kato K, Higuchi H, Takagishi K. Diagnosis of radiographically occult lumbar spondylolysis in young athletes by magnetic resonance imaging. *Am J Sports Med*. Jan 2013;41(1):169-76. doi:10.1177/0363546512464946

31. Rush JK, Astur N, Scott S, Kelly DM, Sawyer JR, Warner WC, Jr. Use of magnetic resonance imaging in the evaluation of spondylolysis. *J Pediatr Orthop*. Apr-May 2015;35(3):271-5. doi:10.1097/bpo.00000000000244

32. Matesan M, Behnia F, Bermo M, Vesselle H. SPECT/CT bone scintigraphy to evaluate low back pain in young athletes: common and uncommon etiologies. *J Orthop Surg Res*. Jul 7 2016;11(1):76. doi:10.1186/s13018-016-0402-1

33. Kim YS, Han IH, Lee IS, Lee JS, Choi BK. Imaging findings of solitary spinal bony lesions and the differential diagnosis of benign and malignant lesions. *J Korean Neurosurg Soc.* 2012;52(2):126-132. doi:10.3340/jkns.2012.52.2.126

34. McDonald MA, Kirsch CFE, Amin BY, et al. ACR Appropriateness Criteria([®]) Cervical Neck Pain or Cervical Radiculopathy. *J Am Coll Radiol*. May 2019;16(5s):S57-s76. doi:10.1016/j.jacr.2019.02.023

35. NCCN Clinical Practice Guidelines in Oncology (NCCN Guidelines): Central Nervous System Cancers Version 2.2022. National Comprehensive Cancer Network (NCCN). Updated September 29, 2022. Accessed January 23, 2023.

https://www.nccn.org/professionals/physician_gls/pdf/cns.pdf

36. American College of Radiology. ACR Appropriateness Criteria[®] Cervical Neck Pain or Cervical Radiculopathy. American College of Radiology. Updated 2018. Accessed December 1, 2022. https://acsearch.acr.org/docs/69426/Narrative/

37. Ziu E, Viswanathan VK, Mesfin FB. Spinal Metastasis. StatPearls Publishing. Updated August 22, 2022. Accessed December 1, 2022. https://www.ncbi.nlm.nih.gov/books/NBK441950/

38. American College of Radiology. ACR Appropriateness Criteria[®] Suspected Spine Infection. American College of Radiology (ACR). Updated 2021. Accessed December 1, 2022. https://acsearch.acr.org/docs/3148734/Narrative/

39. Lener S, Hartmann S, Barbagallo GMV, Certo F, Thomé C, Tschugg A. Management of spinal infection: a review of the literature. *Acta Neurochir (Wien)*. Mar 2018;160(3):487-496. doi:10.1007/s00701-018-3467-2

40. Bond A, Manian FA. Spinal Epidural Abscess: A Review with Special Emphasis on Earlier Diagnosis. *Biomed Res Int*. 2016;2016:1614328. doi:10.1155/2016/1614328



41. Berbari EF, Kanj SS, Kowalski TJ, et al. 2015 Infectious Diseases Society of America (IDSA) Clinical Practice Guidelines for the Diagnosis and Treatment of Native Vertebral Osteomyelitis in Adults. *Clin Infect Dis*. Sep 15 2015;61(6):e26-46. doi:10.1093/cid/civ482

42. Zalatimo O. Tethered Spinal Cord Syndrome. American Association of Neurological Surgeons (AANS). Accessed December 1, 2022. https://www.aans.org/Patients/Neurosurgical-Conditions-and-Treatments/Tethered-Spinal-Cord-Syndrome

43. Düz B, Gocmen S, Secer HI, Basal S, Gönül E. Tethered cord syndrome in adulthood. *J Spinal Cord Med*. 2008;31(3):272-8. doi:10.1080/10790268.2008.11760722

44. Milhorat TH, Bolognese PA, Nishikawa M, et al. Association of Chiari malformation type I and tethered cord syndrome: preliminary results of sectioning filum terminale. *Surg Neurol*. Jul 2009;72(1):20-35. doi:10.1016/j.surneu.2009.03.008

45. Morimoto K, Takemoto O, Wakayama A. Tethered cord associated with anorectal malformation. *Pediatr Neurosurg*. Feb 2003;38(2):79-82. doi:10.1159/000068048

46. Kim SM, Chang HK, Lee MJ, et al. Spinal dysraphism with anorectal malformation: lumbosacral magnetic resonance imaging evaluation of 120 patients. *J Pediatr Surg*. Apr 2010;45(4):769-76. doi:10.1016/j.jpedsurg.2009.10.094

47. Zywicke HA, Rozzelle CJ. Sacral dimples. *Pediatr Rev*. Mar 2011;32(3):109-13; quiz 114, 151. doi:10.1542/pir.32-3-109

48. American College of Radiology. ACR Appropriateness Criteria[®] Headache. American College of Radiology. Updated 2022. Accessed January 23, 2023.

https://acsearch.acr.org/docs/69482/Narrative/

49. American College of Radiology. ACR Appropriateness Criteria[®] Headache-Child. American College of Radiology. Updated 2017. Accessed December 1, 2022.

https://acsearch.acr.org/docs/69439/Narrative/

50. Strahle J, Smith BW, Martinez M, et al. The association between Chiari malformation Type I, spinal syrinx, and scoliosis. *J Neurosurg Pediatr*. Jun 2015;15(6):607-11.

doi:10.3171/2014.11.Peds14135

51. Juvenile Scoliosis. Scoliosis Research Society (SRS). Accessed December 1, 2022. https://www.srs.org/professionals/online-education-and-resources/conditions-and-treatments/juvenile-scoliosis

52. American College of Radiology. ACR Appropriateness Criteria[®] Scoliosis-Child. American College of Radiology. Updated 2018. Accessed December 1, 2022.

https://acsearch.acr.org/docs/3101564/Narrative/

53. Trenga AP, Singla A, Feger MA, Abel MF. Patterns of congenital bony spinal deformity and associated neural anomalies on X-ray and magnetic resonance imaging. *J Child Orthop*. Aug 2016;10(4):343-52. doi:10.1007/s11832-016-0752-6

54. Ozturk C, Karadereler S, Ornek I, Enercan M, Ganiyusufoglu K, Hamzaoglu A. The role of routine magnetic resonance imaging in the preoperative evaluation of adolescent idiopathic scoliosis. *Int Orthop*. Apr 2010;34(4):543-6. doi:10.1007/s00264-009-0817-y

55. Strahle J, Muraszko KM, Kapurch J, Bapuraj JR, Garton HJ, Maher CO. Chiari malformation Type I and syrinx in children undergoing magnetic resonance imaging. *J Neurosurg Pediatr*. Aug 2011;8(2):205-13. doi:10.3171/2011.5.Peds1121

56. Radic JAE, Cochrane DD. Choosing Wisely Canada: Pediatric Neurosurgery
Recommendations. *Paediatr Child Health*. Sep 2018;23(6):383-387. doi:10.1093/pch/pxy012
57. Hertzler DA, 2nd, DePowell JJ, Stevenson CB, Mangano FT. Tethered cord syndrome: a
review of the literature from embryology to adult presentation. *Neurosurg Focus*. Jul
2010;29(1):E1. doi:10.3171/2010.3.Focus1079

58. Shah LM, Salzman KL. Imaging of spinal metastatic disease. *Int J Surg Oncol*. 2011;2011:769753. doi:10.1155/2011/769753

59. Chhetri SK, Gow D, Shaunak S, Varma A. Clinical assessment of the sensory ataxias; diagnostic algorithm with illustrative cases. *Pract Neurol*. Aug 2014;14(4):242-51. doi:10.1136/practneurol-2013-000764

60. Foster H, Drummond P, Jandial S, Clinch J, Wood M, Driscoll S. Evaluation of gait disorders in children. BMJ Best Practice. Updated February 23, 2021. Accessed January 23, 2023. https://bestpractice.bmj.com/topics/en-us/709

61. Standford Medicine. Gait Abnormalities. Stanford University. Accessed January 23, 2023. https://stanfordmedicine25.stanford.edu/the25/gait.html

62. Haynes KB, Wimberly RL, VanPelt JM, Jo CH, Riccio AI, Delgado MR. Toe Walking: A Neurological Perspective After Referral From Pediatric Orthopaedic Surgeons. *J Pediatr Orthop*. Mar 2018;38(3):152-156. doi:10.1097/bpo.00000000001115

63. Marshall FJ. Approach to the elderly patient with gait disturbance. *Neurol Clin Pract*. Jun 2012;2(2):103-111. doi:10.1212/CPJ.0b013e31825a7823

64. Pirker W, Katzenschlager R. Gait disorders in adults and the elderly : A clinical guide. *Wien Klin Wochenschr*. Feb 2017;129(3-4):81-95. doi:10.1007/s00508-016-1096-4

65. Dias M, Partington M. Congenital Brain and Spinal Cord Malformations and Their Associated Cutaneous Markers. *Pediatrics*. Oct 2015;136(4):e1105-19. doi:10.1542/peds.2015-2854

66. D'Alessandro DM. Does This Sacral Dimple Need to be Evaluated? PediatricEducation.org™. Updated July 20, 2009. Accessed November 19, 2022.

https://pediatriceducation.org/2009/07/20/does-this-sacral-dimple-need-to-be-evaluated/ 67. Ahmed A. MRI features of disseminated 'drop metastases'. *S Afr Med J*. Jul 2008;98(7):522-3.

68. Batool A, Kasi A. Leptomeningeal Carcinomatosis. StatPearls Publishing

Copyright © 2022, StatPearls Publishing LLC. Updated April 5, 2022. Accessed December 1, 2022. https://www.ncbi.nlm.nih.gov/books/NBK499862/



POLICY HISTORY

Date	Summary
May 2023	Updated references
	 Updated background section
	Clarified pathological reflexes
	 Added pseudoarthrosis to surgery section
	 Added "Further evaluation of indeterminate or questionable findings on prior imaging":
	Clarified cerebellar ataxia in gait table
	General Information moved to beginning of guideline with added
	statement on clinical indications not addressed in this guideline
	 Added statement regarding further evaluation of indeterminate
	findings on prior imaging
	Removed Additional Resources
March 2022	Added
	 Combination request for overlapping body part statement
	 Clarified muscle weakness no related to plexopathy or peripheral neuropathy
	 Clarified bowel and bladder dysfunction – not related to an inherent bowel or bladder problem
	Descriptions for tethered cord
	Clarified CT myelogram section
	Background section of Drop Metastases
	Background section of Leptomeningeal Carcinomatosis
	Clarified toe walking in pediatric patient
	Added section on neuroinflammatory conditions
	Removed
	 Removed from combination section syrinx and syringomyelia and
	added subsection for cervical and thoracic spine section
	Removed pediatric back pain from the total spine combination section



Reviewed / Approved by NIA Clinical Guideline Committee

Disclaimer: National Imaging Associates, Inc. (NIA) authorization policies do not constitute medical advice and are not intended to govern or otherwise influence the practice of medicine. These policies are not meant to supplant your normal procedures, evaluation, diagnosis, treatment and/or care plans for your patients. Your professional judgement must be exercised and followed in all respects with regard to the treatment and care of your patients. These policies apply to all Evolent Health LLC subsidiaries including, but not limited to, National Imaging Associates ("NIA"). The policies constitute only the reimbursement and coverage guidelines of NIA. Coverage for services varies for individual members in accordance with the terms and conditions of applicable Certificates of Coverage, Summary Plan Descriptions, or contracts with governing regulatory agencies. NIA reserves the right to review and update the guidelines at its sole discretion. Notice of such changes, if necessary, shall be provided in accordance with the terms and conditions of provider agreements and any applicable laws or regulations.





*National Imaging Associates, Inc.	
Clinical guideline	Original Date: September 1997
CERVICAL SPINE MRI	
CPT Codes: 72141, 72142, 72156, +0698T	Last Revised Date: May 2023
Guideline Number: NIA_CG_040	Implementation Date: January 2024

GENERAL INFORMATION

- It is an expectation that all patients receive care/services from a licensed clinician. All appropriate supporting documentation, including recent pertinent office visit notes, laboratory data, and results of any special testing must be provided. If applicable: All prior relevant imaging results and the reason that alternative imaging cannot be performed must be included in the documentation submitted.
- Where a specific clinical indication is not directly addressed in this guideline, medical necessity determination will be made based on widely accepted standard of care criteria. These criteria are supported by evidence-based or peer-reviewed sources such as medical literature, societal guidelines and state/national recommendations.

INDICATIONS FOR CERVICAL SPINE MRI

⁺ If there is a combination request* for an overlapping body part, either requested at the same time or sequentially (within the past 3 months) the results of the prior study should be:

- Inconclusive or show a need for additional or follow up imaging evaluation OR
- The office notes should clearly document an indication why overlapping imaging is needed and how it will change management for the patient.

(*Unless approvable in the <u>combination section</u> as noted in the guidelines)

For evaluation of neurologic deficits¹⁻⁶

- With any of the following new neurological deficits documented on physical exam
 - Extremity muscular weakness (and not likely caused by plexopathy, or peripheral neuropathy)
 - Pathologic (e.g., Babinski, Lhermitte's sign, Chaddock Sign, Hoffman's and other upper motor neuron signs); OR abnormal deep tendon reflexes (and not likely caused by plexopathy, or peripheral neuropathy)
 - Absent/decreased sensory changes along a particular cervical dermatome (nerve distribution): pin prick, touch, vibration, proprioception, or temperature (and not likely caused by plexopathy, or peripheral neuropathy)

- Upper or lower extremity increase muscle tone/spasticity
- New onset bowel or bladder dysfunction (e.g., retention or incontinence)- not related to an inherent bowel or bladder process
- o Gait abnormalities (see <u>Table 1</u> for more details)
- Suspected cervical cord compression with any neurological deficits as listed above

For evaluation of neck pain with any of the following⁷⁻⁹

- With new or worsening objective <u>neurologic deficits</u> (as listed above) on exam
- Failure of <u>conservative treatment</u>* for at least six (6) weeks within the last six (6) months¹⁰
- With progression or worsening of symptoms during the course of conservative treatment*
- With an abnormal electromyography (EMG) or nerve conduction study (if performed) indicating a cervical radiculopathy. (EMG is not recommended to determine the cause of axial lumbar, thoracic, or cervical spine pain.)¹¹
- Isolated back pain in pediatric population^{12, 13} conservative care not required if red flags present.

Red flags that prompt imaging include any of the following:

- Age 5 or younger **OR**
- o Constant pain, OR
- Pain lasting > 4 weeks, **OR**
- Abnormal neurologic examination, **OR**
- Early morning stiffness and/or gelling; OR
- Night pain that prevents or disrupts sleep; **OR**
- o Radicular pain; OR
- Fever or weight loss or malaise **OR**^{14, 15}
- Postural changes (e.g., kyphosis or scoliosis) **OR**
- Limp (or refusal to walk in a younger child)

As part of initial pre-operative / post-operative / procedural evaluation ("CT best examination to assess for hardware complication, extent of fusion and pseudoarthrosis"^{12, 16} and MRI for cord, nerve root compression, disc pathology or post-op infection)

- For preoperative evaluation/planning
- CSF leak highly suspected and supported by patient history and/or physical exam findings (leak (known or suspected spontaneous (idiopathic) intracranial hypotension (SIH), post lumbar puncture headache, post spinal surgery headache, orthostatic headache, rhinorrhea or otorrhea, or cerebrospinal-venous fistula))
- A follow-up study may be needed to help evaluate a patient's progress after treatment, procedure, intervention, or surgery in the last 6 months. Documentation requires a medical reason that clearly indicates why additional imaging is needed for the type and area(s) requested (routine surveillance post-op not indicated without symptoms)
- Surgical infection as evidenced by signs/symptoms, laboratory, or prior imaging findings

Page 2 of 19 Cervical Spine MRI

- New or changing neurological deficits or symptoms post-operatively^{16, 17} see <u>neurological</u> <u>deficit</u> section above
- When combo requests (see <u>above statement</u>⁺) are submitted (e.g., MRI and CT of the spine), the office notes should clearly document the need for both studies to be done simultaneously (e.g., the need for both soft tissue and bony anatomy is required)¹⁸
 - Combination requests where both cervical spine CT and MRI cervical spine are both approvable (not an all-inclusive list):
 - OPLL (Ossification of posterior longitudinal ligament)¹⁹
 - Pathologic or complex fractures
 - Malignant process of spine with both bony and soft tissue involvement
 - Unstable craniocervical junction
 - Clearly documented indication for bony and soft tissue abnormality where assessment will change management (i.e., surgical approach) for the patient

For evaluation of suspected myelopathy²⁰⁻²⁴

- Does **NOT** require conservative care
- Progressive symptoms including hand clumsiness, worsening handwriting, difficulty with grasping and holding objects, diffuse numbness in the hands, pins and needles sensation, increasing difficulty with balance and ambulation
- Any of the <u>neurological deficits</u> as noted above

For evaluation of known or suspected multiple sclerosis (MS)^{20, 25-27}

- Evidence of MS on recent baseline Brain MRI
- Suspected or known MS with new or changing symptoms consistent with cervical spinal cord disease (focal <u>neurologic deficit</u> or clinical sign, e.g., Lhermitte sign)
- Suspected or known pediatric demyelinating diseases (MS/ADEM)

Combination studies MS²⁸

- These body regions might be evaluated separately or in combination as guided by physical examination findings (e.g., localization to a particular segment of the spinal cord), patient history (e.g., symptom(s), time course, and where in the CNS the likely localization(s) is/are), and other available information, including prior imaging.
 - Cervical and/or Thoracic MRI for evaluation of highly suspected multiple sclerosis (MS) when Brain MRI has indeterminate findings and/or does not fulfill the McDonald criteria for the diagnosis of MS²⁶
 - Cervical **and/or** Thoracic MRI with suspected transverse myelitis with appropriate clinical symptoms (e.g., bilateral weakness, sensory disturbance, and autonomic dysfunction which typically evolve over hours or days)
 - Brain MRI with Cervical and/or Thoracic MRI for evaluation of neuromyelitis optica spectrum disorders (recurrent or bilateral optic neuritis; recurrent transverse myelitis)²⁹



- Known MS, entire CNS axis (Brain, and/or Cervical and/or Thoracic spine) is approvable prior to the initiation or change of disease modification treatments and assess disease burden (to establish a new baseline)
- Known MS- Follow-up scans, including brain and spine imaging, if patients have known spine disease:
 - 6-12 months after starting/changing treatment
 - Every 1-2 years while on disease-modifying therapy to assess for subclinical disease activity, less frequently when stable for 2-3 years

For evaluation of trauma or acute injury^{12, 30}

- Presents with any of the following <u>neurological deficits</u> noted above
- With progression or worsening of symptoms during the course of <u>conservative treatment</u>*
- History of underlying spinal abnormalities (i.e., ankylosing spondylitis, diffuse idiopathic skeletal hyperostosis) (Both MRI and CT would be approvable)³¹⁻³³
- When the patient is clinically unevaluable or there are preliminary imaging findings (x-ray or CT) needing further evaluation
- When office notes specify the patient meets NEXUS (National Emergency X-Radiography Utilization Study) or CCR (Canadian Cervical Rules) criteria for imaging:
 - CT for initial imaging
 - MRI when suspect spinal cord or nerve root injury or when patient is obtunded, and CT is negative
 - CT or MRI for treatment planning of unstable spine

("MRI and CT provide complementary information. When indicated it is appropriate to perform both examinations")³¹

For evaluation of known or new compression fractures with worsening neck pain¹²

- With history of malignancy
 - To aid in differentiation of benign osteoporotic fractures from metastatic disease
 - A follow-up MRI in 6-8 weeks after initial MRI when initial imaging cannot decipher (indeterminate) benign osteoporotic fracture from metastatic disease (Kumar, 2016)
- With an associated new focal <u>neurologic deficit</u> as above³⁴
- Prior to a planned surgery/intervention or if the results of the MRI will change management

For evaluation of tumor, cancer, or metastasis with any of the following:

(MRI is usually the preferred study, but CT may be needed to further characterize solitary indeterminate lesions seen on MRI)^{12, 35-37}

- Primary tumor
 - o Initial staging primary spinal tumor³⁸



- Follow-up of known primary cancer of patient undergoing active treatment within the past year or as per surveillance imaging guidance for that cancer
- Known spinal tumor with new signs or symptoms (e.g., new or increasing nontraumatic pain, physical, laboratory, and/or imaging findings)
- With an associated new focal <u>neurologic deficit</u> as above³⁴

Metastatic tumor

- With evidence of metastasis on bone scan needing further clarification OR inconclusive findings on a prior imaging exam
- With an associated new focal neurologic deficit³⁴
- Known malignancy with new signs or symptoms (e.g., new or increasing nontraumatic pain, radiculopathy or neck pain that occurs at night and wakes the patient from sleep with known active cancer, physical, laboratory, and/or imaging findings) in a tumor that tends to metastasize to the spine^{12, 39}

Further evaluation of indeterminate findings on prior imaging (unless follow up is otherwise specified within the guideline):

- For initial evaluation of an inconclusive finding on a prior imaging report that requires further clarification
- One follow-up exam of a prior indeterminate MR/CT finding to ensure no suspicious interval change has occurred. (No further surveillance unless specified as highly suspicious or change was found on last follow-up exam.)

Indication for combination studies for the initial pre-therapy staging of cancer, OR active monitoring for recurrence as clinically indicated, OR evaluation of suspected metastases

 ≤ 5 concurrent studies to include CT or MRI of any of the following areas as appropriate depending on the cancer: Neck, Abdomen, Pelvis, Chest, Brain, Cervical Spine, Thoracic Spine or Lumbar Spine

For evaluation of known or suspected infection (osteomyelitis)/abscess^{12,40}

Infection

Page **5** of **19** Cervical Spine MRI

- As evidenced by signs and/or symptoms, laboratory (i.e., abnormal white blood cell count, ESR and/or CRP) or prior imaging findings⁴¹
- Follow-up imaging of infection
 - With worsening symptoms/laboratory values (i.e., white blood cell count, ESR/CRP) or radiographic findings⁴²

For evaluation of known or suspected inflammatory disease or atlantoaxial instability

• In rheumatoid arthritis with neurologic signs/symptoms, or evidence of subluxation on radiographs (lateral radiograph in flexion and neutral should be the initial study)^{43, 44}

- Patients with negative radiographs but symptoms suggestive of cervical instability or in patients with neurologic deficits MRI is indicated⁴⁵
- High-risk disorders affecting the atlantoaxial articulation, such as Down syndrome, Marfan syndrome with neurological signs/symptoms, abnormal neurological exam, or evidence of abnormal or inconclusive radiographs of the cervical spine⁴⁶
- Spondyloarthropathies, known or suspected
 - Ankylosing Spondylitis/Spondyloarthropathies with non-diagnostic or indeterminate xray and appropriate rheumatology workup

For evaluation of spine abnormalities related to immune system suppression, e.g., HIV, chemotherapy, leukemia, or lymphoma^{47, 48}

• As evidenced by signs/symptoms, laboratory, or prior imaging findings

Other Indications for a Cervical Spine MRI

(Note- See <u>combination requests</u>, below, for initial advanced imaging assessment and pre-operatively)

- Tethered cord or spinal dysraphism (known or suspected), based on preliminary imaging, neurological exam, and/or high-risk cutaneous stigmata⁴⁹⁻⁵¹
 - Known Arnold-Chiari syndrome (For <u>initial imaging</u> (one-time initial MRI-modality assessment) see combination below)
 - Known Chiari I malformation without syrinx or hydrocephalus, follow-up imaging after initial diagnosis with new or changing signs/symptoms or exam findings consistent with spinal cord pathology⁵²
 - o Known Chiari II (Arnold-Chiari syndrome), III, or IV malformation
- Achondroplasia (one Cervical Spine MRI to assess the craniocervical junction, as early as possible, even in asymptomatic cases)^{53, 54}
- Syrinx or syringomyelia (known or suspected)
 - With neurologic findings and/or predisposing conditions (e.g., Chiari malformation, prior trauma, neoplasm, arachnoiditis, severe spondylosis⁵⁵)
 - o To further characterize a suspicious abnormality seen on prior imaging
 - Known syrinx with new/worsening symptoms
- Toe walking in a child with signs/symptoms of myelopathy localized to the Cervical Spine
- Suspected neuroinflammatory Conditions/Diseases (e.g., sarcoidosis, Behcet's)
 - After detailed neurological exam and appropriate initial work up
- Initial evaluation of trigeminal neuralgia⁵⁶ not explained on recent Brain imaging

COMBINATION OF STUDIES WITH CERVICAL SPINE MR

Brain MRI/Cervical MRI

Page 6 of 19 Cervical Spine MRI

• For evaluation of known Arnold-Chiari Malformation



Cervical and Thoracic MRI

- Initial evaluation of known or suspected syrinx or syringomyelia
 - With neurologic findings and/or predisposing conditions (e.g., Chiari malformation, prior trauma, neoplasm, arachnoiditis, severe spondylosis⁵⁵)
 - o To further characterize a suspicious abnormality seen on prior imaging
 - Known syrinx with new/worsening symptom

Any combination of Cervical and/or Thoracic and/or Lumbar MRIs

Note: These body regions might be evaluated separately or in combination as documented in the clinical notes by physical examination findings (e.g., localization to a particular segment of the spinal cord), patient history, and other available information, including prior imaging.

Exception- Indications for combination studies^{57, 58}: Are approved indications as noted below and being performed in children who will need anesthesia for the procedure

- Any combination of these studies for:
 - Survey/complete initial assessment of infant/child with congenital scoliosis or juvenile idiopathic scoliosis under the age of 10⁵⁹⁻⁶¹ (e.g., congenital scoliosis, idiopathic scoliosis, scoliosis with vertebral anomalies)
 - In the presence of neurological deficit, progressive spinal deformity, or for preoperative planning⁶²
 - Back pain with known vertebral anomalies (hemivertebrae, hypoplasia, agenesis, butterfly, segmentation defect, bars, or congenital wedging) in a child on preliminary imaging
 - Scoliosis with any of the following⁶³:
 - Progressive spinal deformity
 - Neurologic deficit (new or unexplained)
 - Early onset
 - Atypical curve (e.g., short segment, > 30' kyphosis, left thoracic curve, associated organ anomalies)
 - Pre-operative planning; OR
 - When office notes clearly document how imaging will change management
- Arnold-Chiari malformations^{64, 65}
 - o Arnold-Chiari I
 - For evaluation of spinal abnormalities associated with initial diagnosis of Arnold-Chiari Malformation. (C/T/L spine due to association with tethered cord and syringomyelia), and initial imaging has not been completed^{51, 59}
 - o Arnold-Chiari II-IV For initial evaluation and follow-up as appropriate
 - Usually associated with open and closed spinal dysraphism, particularly meningomyelocele
- Tethered cord, or spinal dysraphism (known or suspected) based on preliminary imaging, neurological exam, and/or high-risk cutaneous stigmata,⁴⁹⁻⁵¹ when anesthesia required for

Page **7** of **19** Cervical Spine MRI imaging⁶⁶ (e.g., meningomyelocele, lipomeningomyelocele, diastematomyelia, fatty/thickened filum terminale, and other spinal cord malformations)

- Oncological applications (e.g., primary nervous system, metastatic)
 - o Drop metastasis from brain or spine (imaging also includes brain)- see Overview section
 - Suspected leptomeningeal carcinomatosis (LC)⁶⁷ -see <u>Overview section</u>
 - Any combination of these for spinal survey in patient with metastases
 - o Tumor evaluation and monitoring in neurocutaneous syndromes See Overview section
- CSF leak highly suspected and supported by patient history and/or physical exam findings (leak (known or suspected spontaneous (idiopathic) intracranial hypotension (SIH), post lumbar puncture headache, post spinal surgery headache, orthostatic headache, rhinorrhea or otorrhea, or cerebrospinal-venous fistula))

BACKGROUND

Magnetic resonance imaging (MRI) produces high quality multiplanar images of organs and structures within the body without radiation. It is the preferred modality for evaluating the internal structure of the spinal cord, providing assessment of conditions such as degenerative disc pathology, osteomyelitis, and discitis.

OVERVIEW

*Conservative Therapy – (Spine) should include a multimodality approach consisting of a combination of active and inactive components. Inactive components, such as rest, ice, heat, modified activities, medical devices, acupuncture and/or stimulators, medications, injections (epidural, facet, bursal, and/or joint, not including trigger point), and diathermy can be utilized. Active modalities may consist of physical therapy, a physician-supervised home exercise program**, and/or osteopathic manipulative medicine (OMT) or chiropractic care when considered safe and appropriate.

****Home Exercise Program – (HEP)/ Therapy:** The following elements are required to meet guidelines for completion of conservative therapy^{68, 69}:

- Information provided on exercise prescription/plan AND
- Follow-up with member with documentation provided regarding lack of improvement (failed) after completion of HEP (after suitable 6-week period), or inability to complete HEP due to physical reason- i.e., increased pain, inability to physically perform exercises. (Patient inconvenience or noncompliance without explanation does not constitute "inability to complete" HEP).
- Dates and duration of failed PT, physician-supervised HEP, or chiropractic treatment should be documented in the original office notes or an addendum to the notes.

Cervical myelopathy – Symptom severity varies, and a high index of suspicion is essential for making the proper diagnosis in early cases. Symptoms of pain and radiculopathy may not be present. The natural history of myelopathy is characterized by neurological deterioration. The most frequently



encountered symptom is gait abnormality (86%) followed by increased muscular reflexes (79.1%), pathological reflexes (65.1%), paresthesia of upper limb (69.8%), and pain (67.4%).²⁴

Gait	Characteristic	Work up/Imaging
Hemiparetic	Spastic unilateral, circumduction	Brain and/or, Cervical spine imaging based on associated symptoms
Diplegic	Spastic bilateral, circumduction	Brain, Cervical and Thoracic Spine imaging
Myelopathic	Wide based, stiff, unsteady	Cervical and/or Thoracic spine MRI based on associated symptoms
Cerebellar Ataxic	Broad based, clumsy, staggering, lack of coordination, usually also with limb ataxia	Brain imaging - see Brain MRI Guideline
Apraxic	Magnetic, shuffling, difficulty initiating	Brain imaging - see Brain MRI Guideline
Parkinsonian	Stooped, small steps, rigid, turning en bloc, decreased arm swing	Brain Imaging - see Brain MRI Guideline
Choreiform	Irregular, jerky, involuntary movements	Medication review, consider brain imaging as per movement disorder Brain MR guidelines
Sensory ataxic	Cautious, stomping, worsening without visual input (ie + Romberg)	EMG, blood work, consider spinal (cervical or thoracic cord imaging) imaging based on EMG
Neurogenic	Steppage, dragging of toes	 EMG initial testing; BUT if there is a foot drop, lumbar spine MRI is appropriate without EMG Pelvis MR if there is evidence of plexopathy
Vestibular	Insecure, veer to one side, worse when eyes closed, vertigo	Consider Brain/IAC MR- see Brain MRI Guideline

Table 1: Gait and spine imaging⁷⁰⁻⁷⁵



Risk Stratification for Various Cutaneous Markers		
High Risk	Intermediate Risk	Low Risk
 Hypertrichosis Infantile hemangioma Atretic meningocele DST Subcutaneous lipoma Caudal appendage Segmental hemangiomas in association with LUMBAR[‡] syndrome 	 Capillary malformations (also referred to as NFS or salmon patch when pink and poorly defined or PWS when darker red and well-defined) 	 Coccygeal dimple Light hair Isolated café au lait spots Mongolian spots Hypo- and hypermelanotic macules or papules Deviated or forked gluteal cleft Nonmidline lesions
	oma and other cutaneous defects, ur rectal malformations, arterial anomali	

Ossification Posterior Longitudinal Ligament (OPLL)¹⁹ – Most common in cervical spine (rare but more severe in thoracic spine)

Neck and Back Pain with Cancer History – Bone is the third most common site of metastases after the liver and the lungs, and approximately two-thirds of all osseous metastases occur in the spine. Approximately 60–70% of patients with systemic cancer will have spinal metastasis. Radiographic (x-ray) examination should be performed in cases of back pain when a patient has a cancer history, but without known active cancer or a tumor that tends to metastasize to the spine. This can make a diagnosis in many cases. This may occasionally allow for selection of bone scan in lieu of MRI in some cases. When radiographs do not answer the clinical question, then MRI may be appropriate after a consideration of conservative care.

Most common spine metastasis involving primary metastasis originate from the following tumors in descending order: breast (21%), lung (19%), prostate (7.5%), renal (5%), gastrointestinal (4.5%), and thyroid (2.5%). While all tumors can seed to the spine, the cancers mentioned above metastasize to the spinal column early in the disease process. Spinal metastasis is more commonly found in the thoracic region, followed by the lumbar region, while the cervical region is the least likely site of metastasis.³⁹

MRI and Neurocutaneous Syndromes

• In NF-1, clinical evaluation appears to be more useful to detect complications than is screening imaging in asymptomatic patients. Imaging is indicated in evaluation of suspected tumors based on clinical evaluation and for follow-up of known intracranial and intraspinal tumors.⁷⁶



- Conversely in NF-2, routine MR imaging screening is always indicated, given the high prevalence
 of CNS tumors, especially vestibular schwannomas. In patients with NF-2, routine screening
 brain/IAC imaging is indicated annually starting from age 10, if asymptomatic, or earlier with
 clinical signs/symptoms. Most individuals with NF2 eventually develop a spinal tumor, mostly
 commonly schwannomas, but meningioma and ependymomas are also seen. Spinal imaging at
 baseline and every 2 to 3 years is also advised with more frequent imaging, if warranted, based
 on sites of tumor involvement.⁷⁷
- In patients with Tuberous Sclerosis, Brain MRI should be obtained every 1-3 years up until age 25 for surveillance for CNS abnormalities.⁷⁸
- In Von Hippel Lindau Syndrome, imaging of the brain and spinal cord for hemangioblastomas is recommended every 2 years.⁷⁹
- In Sturge Weber Syndrome, Brain MRI can rule out intracranial involvement after only age 1 and is recommended in patients <1 year old only if symptomatic.⁸⁰

Drop Metastases⁸¹ – Drop metastases are intradural extramedullary spinal metastases that arise from intracranial lesions. Common examples of intracranial neoplasms that result in drop metastases include pineal tumors, ependymomas, medulloblastomas, germinomas, primitive neuroectodermal tumors (PNET), glioblastomas multiform, anaplastic astrocytomas, oligodendrogliomas, and less commonly choroid plexus neoplasms and teratomas.

Leptomeningeal Carcinomatosis⁸² – Leptomeningeal carcinomatosis is complication of cancer in which cancerous cells spread to the membranes (meninges) that covers the brain and spinal cord. The most common solid tumors that involve the leptomeninges are breast, lung, melanoma, gastrointestinal, and primary central nervous system tumors.



REFERENCES

1. Acharya AB, Fowler JB. Chaddock Reflex. StatPearls Publishing. Updated June 27, 2022. Accessed December 1, 2022. https://www.ncbi.nlm.nih.gov/books/NBK519555/

2. Evidence-Based Clinical Guidelines for Multidisciplinary Spine Care: Diagnosis and Treatment of Cervical Radiculopathy from Degenerative Disorders. North American Spine Society (NASS). Updated 2010. Accessed December 1, 2022.

https://www.spine.org/Portals/0/Assets/Downloads/ResearchClinicalCare/Guidelines/CervicalRadiculo pathy.pdf

3. Bono CM, Ghiselli G, Gilbert TJ, et al. An evidence-based clinical guideline for the diagnosis and treatment of cervical radiculopathy from degenerative disorders. *Spine J*. Jan 2011;11(1):64-72. doi:10.1016/j.spinee.2010.10.023

4. Stolper K, Haug JC, Christensen CT, Samsey KM, April MD. Prevalence of thoracic spine lesions masquerading as cauda equina syndrome: yield of a novel magnetic resonance imaging protocol. *Intern Emerg Med*. Dec 2017;12(8):1259-1264. doi:10.1007/s11739-016-1565-9

 Teoli D, Rocha Cabrero F, Ghassemzadeh S. Lhermitte Sign. StatPearls Publishing. Updated September 21, 2022. Accessed Decmber 1, 2022. https://www.ncbi.nlm.nih.gov/books/NBK493237/
 Albert TJ, Murrell SE. Surgical management of cervical radiculopathy. *J Am Acad Orthop Surg*. Nov-Dec 1999;7(6):368-76. doi:10.5435/00124635-199911000-00003

7. Allegri M, Montella S, Salici F, et al. Mechanisms of low back pain: a guide for diagnosis and therapy. *F1000Res*. 2016;5doi:10.12688/f1000research.8105.2

8. American Association of Neurological Surgeons, Congress of Neurological Surgeons. Five things physicians and patients should question: Don't obtain imaging (plain radiographs, magnetic resonance imaging, computed tomography [CT], or other advanced imaging) of the spine in patients with non-specific acute low back pain and without red flags. Choosing Wisely Initiative ABIM Foundation. Updated 2014. Accessed November 19, 2022. https://www.choosingwisely.org/clinician-

lists/american-association-neurological-surgeons-imaging-for-nonspecific-acute-low-back-pain/
9. Jarvik JG, Gold LS, Comstock BA, et al. Association of early imaging for back pain with clinical outcomes in older adults. *Jama*. Mar 17 2015;313(11):1143-53. doi:10.1001/jama.2015.1871
10. Eubanks JD. Cervical radiculopathy: nonoperative management of neck pain and radicular symptoms. *Am Fam Physician*. Jan 1 2010;81(1):33-40.

11. North American Spine Society. Five things physicians and patients should question: Don't use electromyography (EMG) and nerve conduction studies (NCS) to determine the cause of axial lumbar, thoracic or cervical spine pain. Choosing Wisely Initiative ABIM Foundation. Updated 2019. Accessed December 1, 2022. https://www.choosingwisely.org/clinician-lists/nass-emg-nerve-conduction-studies-to-determine-cause-of-spine-pain/

12. American College of Radiology. ACR Appropriateness Criteria[®] Cervical Neck Pain or Cervical Radiculopathy. American College of Radiology. Updated 2018. Accessed December 1, 2022. https://acsearch.acr.org/docs/69426/Narrative/

13. American College of Radiology. ACR Appropriateness Criteria[®]Back Pain–Child. American College of Radiology (ACR). Updated 2016. Accessed December 1, 2022. https://acsearch.acr.org/docs/3099011/Narrative/

Page **12** of **19** Cervical Spine MRI



14. Bernstein RM, Cozen H. Evaluation of back pain in children and adolescents. *Am Fam Physician*. Dec 1 2007;76(11):1669-76.

15. Feldman DS, Straight JJ, Badra MI, Mohaideen A, Madan SS. Evaluation of an algorithmic approach to pediatric back pain. *J Pediatr Orthop*. May-Jun 2006;26(3):353-7.

doi:10.1097/01.bpo.0000214928.25809.f9

16. Rao D, Scuderi G, Scuderi C, Grewal R, Sandhu SJ. The Use of Imaging in Management of Patients with Low Back Pain. *J Clin Imaging Sci.* 2018;8:30. doi:10.4103/jcis.JCIS_16_18

17. Corona-Cedillo R, Saavedra-Navarrete MT, Espinoza-Garcia JJ, Mendoza-Aguilar AN, Ternovoy SK, Roldan-Valadez E. Imaging Assessment of the Postoperative Spine: An Updated Pictorial Review of Selected Complications. *Biomed Res Int*. 2021;2021:9940001. doi:10.1155/2021/9940001

18. Fisher BM, Cowles S, Matulich JR, Evanson BG, Vega D, Dissanaike S. Is magnetic resonance imaging in addition to a computed tomographic scan necessary to identify clinically significant cervical spine injuries in obtunded blunt trauma patients? *Am J Surg*. Dec 2013;206(6):987-93; discussion 993-4. doi:10.1016/j.amjsurg.2013.08.021

19. Choi BW, Song KJ, Chang H. Ossification of the posterior longitudinal ligament: a review of literature. *Asian Spine J*. Dec 2011;5(4):267-76. doi:10.4184/asj.2011.5.4.267

20. American College of Radiology. ACR Appropriateness Criteria® Myelopathy. American College of Radiology (ACR). Updated 2020. Accessed January 29, 2023.

https://acsearch.acr.org/docs/69484/Narrative/

21. Behrbalk E, Salame K, Regev GJ, Keynan O, Boszczyk B, Lidar Z. Delayed diagnosis of cervical spondylotic myelopathy by primary care physicians. *Neurosurg Focus*. Jul 2013;35(1):E1. doi:10.3171/2013.3.Focus1374

22. Davies BM, Mowforth OD, Smith EK, Kotter MR. Degenerative cervical myelopathy. *Bmj*. Feb 22 2018;360:k186. doi:10.1136/bmj.k186

23. Sarbu N, Lolli V, Smirniotopoulos JG. Magnetic resonance imaging in myelopathy: a pictorial review. *Clin Imaging*. Sep-Oct 2019;57:56-68. doi:10.1016/j.clinimag.2019.05.002

24. de Oliveira Vilaça C, Orsini M, Leite MA, et al. Cervical Spondylotic Myelopathy: What the Neurologist Should Know. *Neurol Int*. Nov 2 2016;8(4):6330. doi:10.4081/ni.2016.6330

25. Consortium of Multiple Sclerosis Centers. 2018 MRI Protocol and Clinical Guidelines for MS. Consortium of Multiple Sclerosis Centers (CMSC). Updated May 22, 2018. Accessed January 23, 2023. https://www.mscare.org/page/MRI_protocol

26. Filippi M, Rocca MA, Ciccarelli O, et al. MRI criteria for the diagnosis of multiple sclerosis: MAGNIMS consensus guidelines. *Lancet Neurol*. Mar 2016;15(3):292-303. doi:10.1016/s1474-4422(15)00393-2

 Kaunzner UW, Gauthier SA. MRI in the assessment and monitoring of multiple sclerosis: an update on best practice. *Ther Adv Neurol Disord*. Jun 2017;10(6):247-261. doi:10.1177/1756285617708911
 Barakat N, Gorman MP, Benson L, Becerra L, Borsook D. Pain and spinal cord imaging measures in children with demyelinating disease. *Neuroimage Clin*. 2015;9:338-47. doi:10.1016/j.nicl.2015.08.019
 Wingerchuk DM, Banwell B, Bennett JL, et al. International consensus diagnostic criteria for neuromyelitis optica spectrum disorders. *Neurology*. Jul 14 2015;85(2):177-89. doi:10.1212/wnl.00000000001729



30. American College of Radiology. ACR Appropriateness Criteria[®] Suspected Spine Trauma American College of Radiology. Updated 2018. Accessed December 1, 2022.

https://acsearch.acr.org/docs/69359/Narrative/

31. American College of Radiology. ACR Appropriateness Criteria[®] Inflammatory Back Pain: Known or Suspected Axial Spondyloarthritis. American College of Radiology (ACR). Updated 2021. Accessed December 1, 2022. https://acsearch.acr.org/docs/3094107/Narrative/

32. Koivikko MP, Koskinen SK. MRI of cervical spine injuries complicating ankylosing spondylitis. *Skeletal Radiol*. Sep 2008;37(9):813-9. doi:10.1007/s00256-008-0484-x

33. Taljanovic MS, Hunter TB, Wisneski RJ, et al. Imaging characteristics of diffuse idiopathic skeletal hyperostosis with an emphasis on acute spinal fractures: review. *AJR Am J Roentgenol*. Sep 2009;193(3 Suppl):S10-9, Quiz S20-4. doi:10.2214/ajr.07.7102

34. Alexandru D, So W. Evaluation and management of vertebral compression fractures. *Perm J*. Fall 2012;16(4):46-51. doi:10.7812/tpp/12-037

35. Kim YS, Han IH, Lee IS, Lee JS, Choi BK. Imaging findings of solitary spinal bony lesions and the differential diagnosis of benign and malignant lesions. *J Korean Neurosurg Soc*. 2012;52(2):126-132. doi:10.3340/jkns.2012.52.2.126

36. Roberts CC, Daffner RH, Weissman BN, et al. ACR appropriateness criteria on metastatic bone disease. *J Am Coll Radiol*. Jun 2010;7(6):400-9. doi:10.1016/j.jacr.2010.02.015

37. American College of Radiology. ACR Appropriateness Criteria[®] Neck Mass/Adenopathy. American College of Radiology. Updated 2018. Accessed January 23, 2023.

https://acsearch.acr.org/docs/69504/Narrative/

38. NCCN Clinical Practice Guidelines in Oncology (NCCN Guidelines): Central Nervous System Cancers Version 2.2022. National Comprehensive Cancer Network (NCCN). Updated September 29, 2022. Accessed January 23, 2023. https://www.nccn.org/professionals/physician_gls/pdf/cns.pdf

39. Ziu E, Viswanathan VK, Mesfin FB. Spinal Metastasis. StatPearls Publishing. Updated August 22, 2022. Accessed December 1, 2022. https://www.ncbi.nlm.nih.gov/books/NBK441950/

40. Kowalski TJ, Berbari EF, Huddleston PM, Steckelberg JM, Osmon DR. Do follow-up imaging examinations provide useful prognostic information in patients with spine infection? *Clin Infect Dis*. Jul 15 2006;43(2):172-9. doi:10.1086/505118

41. Bond A, Manian FA. Spinal Epidural Abscess: A Review with Special Emphasis on Earlier Diagnosis. *Biomed Res Int*. 2016;2016:1614328. doi:10.1155/2016/1614328

42. Berbari EF, Kanj SS, Kowalski TJ, et al. 2015 Infectious Diseases Society of America (IDSA) Clinical Practice Guidelines for the Diagnosis and Treatment of Native Vertebral Osteomyelitis in Adults. *Clin Infect Dis*. Sep 15 2015;61(6):e26-46. doi:10.1093/cid/civ482

43. Colebatch AN, Edwards CJ, Østergaard M, et al. EULAR recommendations for the use of imaging of the joints in the clinical management of rheumatoid arthritis. *Ann Rheum Dis*. Jun 2013;72(6):804-14. doi:10.1136/annrheumdis-2012-203158

44. Mańczak M, Gasik R. Cervical spine instability in the course of rheumatoid arthritis - imaging methods. *Reumatologia*. 2017;55(4):201-207. doi:10.5114/reum.2017.69782

45. Gillick JL, Wainwright J, Das K. Rheumatoid Arthritis and the Cervical Spine: A Review on the Role of Surgery. *Int J Rheumatol*. 2015;2015:252456. doi:10.1155/2015/252456



46. Henderson FC, Sr., Austin C, Benzel E, et al. Neurological and spinal manifestations of the Ehlers-Danlos syndromes. *Am J Med Genet C Semin Med Genet*. Mar 2017;175(1):195-211. doi:10.1002/ajmg.c.31549

47. Nagashima H, Yamane K, Nishi T, Nanjo Y, Teshima R. Recent trends in spinal infections: retrospective analysis of patients treated during the past 50 years. *Int Orthop*. Mar 2010;34(3):395-9. doi:10.1007/s00264-009-0741-1

48. American College of Radiology. ACR Appropriateness Criteria[®] Suspected Spine Infection. American College of Radiology (ACR). Updated 2021. Accessed December 1, 2022.

https://acsearch.acr.org/docs/3148734/Narrative/

49. Zalatimo O. Tethered Spinal Cord Syndrome. American Association of Neurological Surgeons (AANS). Accessed December 1, 2022. https://www.aans.org/Patients/Neurosurgical-Conditions-and-Treatments/Tethered-Spinal-Cord-Syndrome

50. Düz B, Gocmen S, Secer HI, Basal S, Gönül E. Tethered cord syndrome in adulthood. *J Spinal Cord Med*. 2008;31(3):272-8. doi:10.1080/10790268.2008.11760722

51. Milhorat TH, Bolognese PA, Nishikawa M, et al. Association of Chiari malformation type I and tethered cord syndrome: preliminary results of sectioning filum terminale. *Surg Neurol*. Jul 2009;72(1):20-35. doi:10.1016/j.surneu.2009.03.008

52. Whitson WJ, Lane JR, Bauer DF, Durham SR. A prospective natural history study of nonoperatively managed Chiari I malformation: does follow-up MRI surveillance alter surgical decision making? *J Neurosurg Pediatr*. Aug 2015;16(2):159-66. doi:10.3171/2014.12.Peds14301

53. Legare JM. Achondroplasia. University of Washington, Seattle. Updated January 6, 2022. Accessed December 1, 2022. https://www.ncbi.nlm.nih.gov/books/NBK1152/

54. White KK, Bompadre V, Goldberg MJ, et al. Best practices in the evaluation and treatment of foramen magnum stenosis in achondroplasia during infancy. *Am J Med Genet A*. Jan 2016;170a(1):42-51. doi:10.1002/ajmg.a.37394

55. Timpone VM, Patel SH. MRI of a syrinx: is contrast material always necessary? *AJR Am J Roentgenol*. May 2015;204(5):1082-5. doi:10.2214/ajr.14.13310

56. Shim YW, Paeng SH, Lee KS, Kim ST, Lee WH. Trigeminal Neuralgia Resulting from Delayed Cervical Cord Compression after Acute Traumatic Fracture of Odontoid Process. *Korean J Neurotrauma*. Apr 2019;15(1):38-42. doi:10.13004/kjnt.2019.15.e10

57. American College of Radiology. ACR Appropriateness Criteria[®] Headache. American College of Radiology. Updated 2022. Accessed January 23, 2023. https://acsearch.acr.org/docs/69482/Narrative/ 58. American College of Radiology. ACR Appropriateness Criteria[®] Headache-Child. American College of Radiology. Updated 2017. Accessed December 1, 2022.

https://acsearch.acr.org/docs/69439/Narrative/

59. Strahle J, Smith BW, Martinez M, et al. The association between Chiari malformation Type I, spinal syrinx, and scoliosis. *J Neurosurg Pediatr*. Jun 2015;15(6):607-11. doi:10.3171/2014.11.Peds14135
60. Juvenile Scoliosis. Scoliosis Research Society (SRS). Accessed December 1, 2022.

https://www.srs.org/professionals/online-education-and-resources/conditions-and-treatments/juvenile-scoliosis

61. American College of Radiology. ACR Appropriateness Criteria[®] Scoliosis-Child. American College of Radiology. Updated 2018. Accessed December 1, 2022.

https://acsearch.acr.org/docs/3101564/Narrative/

62. Trenga AP, Singla A, Feger MA, Abel MF. Patterns of congenital bony spinal deformity and associated neural anomalies on X-ray and magnetic resonance imaging. *J Child Orthop*. Aug 2016;10(4):343-52. doi:10.1007/s11832-016-0752-6

63. Ozturk C, Karadereler S, Ornek I, Enercan M, Ganiyusufoglu K, Hamzaoglu A. The role of routine magnetic resonance imaging in the preoperative evaluation of adolescent idiopathic scoliosis. *Int Orthop*. Apr 2010;34(4):543-6. doi:10.1007/s00264-009-0817-y

64. Strahle J, Muraszko KM, Kapurch J, Bapuraj JR, Garton HJ, Maher CO. Chiari malformation Type I and syrinx in children undergoing magnetic resonance imaging. *J Neurosurg Pediatr*. Aug 2011;8(2):205-13. doi:10.3171/2011.5.Peds1121

65. Radic JAE, Cochrane DD. Choosing Wisely Canada: Pediatric Neurosurgery Recommendations. *Paediatr Child Health*. Sep 2018;23(6):383-387. doi:10.1093/pch/pxy012

66. Hertzler DA, 2nd, DePowell JJ, Stevenson CB, Mangano FT. Tethered cord syndrome: a review of the literature from embryology to adult presentation. *Neurosurg Focus*. Jul 2010;29(1):E1. doi:10.3171/2010.3.Focus1079

67. Shah LM, Salzman KL. Imaging of spinal metastatic disease. *Int J Surg Oncol*. 2011;2011:769753. doi:10.1155/2011/769753

68. Last AR, Hulbert K. Chronic low back pain: evaluation and management. *Am Fam Physician*. Jun 15 2009;79(12):1067-74.

69. American College of Radiology. ACR Appropriateness Criteria® Low Back Pain. American College of Radiology (ACR). Updated 2021. Accessed January 29, 2023.

https://acsearch.acr.org/docs/69483/Narrative/

70. Chhetri SK, Gow D, Shaunak S, Varma A. Clinical assessment of the sensory ataxias; diagnostic algorithm with illustrative cases. *Pract Neurol*. Aug 2014;14(4):242-51. doi:10.1136/practneurol-2013-000764

71. Foster H, Drummond P, Jandial S, Clinch J, Wood M, Driscoll S. Evaluation of gait disorders in children. BMJ Best Practice. Updated February 23, 2021. Accessed January 23, 2023. https://bestpractice.bmj.com/topics/en-us/709

72. Standford Medicine. Gait Abnormalities. Stanford University. Accessed January 23, 2023. https://stanfordmedicine25.stanford.edu/the25/gait.html

73. Haynes KB, Wimberly RL, VanPelt JM, Jo CH, Riccio AI, Delgado MR. Toe Walking: A Neurological Perspective After Referral From Pediatric Orthopaedic Surgeons. *J Pediatr Orthop*. Mar 2018;38(3):152-156. doi:10.1097/bpo.00000000001115

74. Marshall FJ. Approach to the elderly patient with gait disturbance. *Neurol Clin Pract*. Jun 2012;2(2):103-111. doi:10.1212/CPJ.0b013e31825a7823

75. Pirker W, Katzenschlager R. Gait disorders in adults and the elderly : A clinical guide. *Wien Klin Wochenschr*. Feb 2017;129(3-4):81-95. doi:10.1007/s00508-016-1096-4

76. Borofsky S, Levy LM. Neurofibromatosis: types 1 and 2. *AJNR Am J Neuroradiol*. Dec 2013;34(12):2250-1. doi:10.3174/ajnr.A3534

77. Evans DGR, Salvador H, Chang VY, et al. Cancer and Central Nervous System Tumor Surveillance in Pediatric Neurofibromatosis 2 and Related Disorders. *Clin Cancer Res*. Jun 15 2017;23(12):e54-e61. doi:10.1158/1078-0432.Ccr-17-0590

78. Krueger DA, Northrup H. Tuberous sclerosis complex surveillance and management:

recommendations of the 2012 International Tuberous Sclerosis Complex Consensus Conference. *Pediatr Neurol*. Oct 2013;49(4):255-65. doi:10.1016/j.pediatrneurol.2013.08.002

79. Varshney N, Kebede AA, Owusu-Dapaah H, Lather J, Kaushik M, Bhullar JS. A Review of Von Hippel-Lindau Syndrome. *J Kidney Cancer VHL*. 2017;4(3):20-29. doi:10.15586/jkcvhl.2017.88

80. Comi AM. Presentation, diagnosis, pathophysiology, and treatment of the neurological features of Sturge-Weber syndrome. *Neurologist*. Jul 2011;17(4):179-84. doi:10.1097/NRL0b013e318220c5b6

81. Ahmed A. MRI features of disseminated 'drop metastases'. *S Afr Med J*. Jul 2008;98(7):522-3.

82. Batool A, Kasi A. Leptomeningeal Carcinomatosis. StatPearls Publishing

Copyright © 2022, StatPearls Publishing LLC. Updated April 5, 2022. Accessed December 1, 2022. https://www.ncbi.nlm.nih.gov/books/NBK499862/

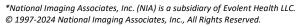



POLICY HISTORY

Date	Summary	
May 2023	Updated references	
	Updated background section	
	Clarified pathological reflexes	
	Added trigeminal neuralgia	
	 Added "Further evaluation of indeterminate or questionable findings on prior imaging": 	
	Clarified cerebellar ataxia in gait table	
	Removed Additional Resources	
	General Information moved to beginning of guideline with added	
	statement on clinical indications not addressed in this guideline	
	Added statement regarding clinical indications not addressed in the	
	guideline.	
March 2022	Added	
	Combination request for overlapping body part statement	
	 Clarified muscle weakness no related to plexopathy or peripheral neuropathy 	
	 Clarified bowel and bladder dysfunction – not related to an inherent bowel or bladder problem 	
	Clarified isolated neck pain in pediatric patient	
	 Clarified combination MS for cervical and/or thoracic spine combination requests 	
	 Added subsection for cervical and thoracic spine section for syrinx and syringomyelia 	
	Descriptions for tethered cord	
	Background section of Drop Metastases	
	Background section of Leptomeningeal Carcinomatosis	
	 Clarified toe walking in pediatric patient with myelopathy for cervical 	
	spine	
	Removed	
	 Removed from combination section syrinx and syringomyelia and added subsection for cervical and thoracic spine section 	
	 Removed pediatric back pain from the total spine combination section 	
	- Removed pediatric back pair from the total spine combination section	

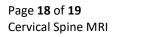



Reviewed / Approved by NIA Clinical Guideline Committee

Disclaimer: National Imaging Associates, Inc. (NIA) authorization policies do not constitute medical advice and are not intended to govern or otherwise influence the practice of medicine. These policies are not meant to supplant your normal procedures, evaluation, diagnosis, treatment and/or care plans for your patients. Your professional judgement must be exercised and followed in all respects with regard to the treatment and care of your patients. These policies apply to all Evolent Health LLC subsidiaries including, but not limited to, National Imaging Associates ("NIA"). The policies constitute only the reimbursement and coverage guidelines of NIA. Coverage for services varies for individual members in accordance with the terms and conditions of applicable Certificates of Coverage, Summary Plan Descriptions, or contracts with governing regulatory agencies. NIA reserves the right to review and update the guidelines at its sole discretion. Notice of such changes, if necessary, shall be provided in accordance with the terms and conditions of provider agreements and any applicable laws or regulations.

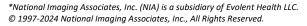





*National Imaging Associates, Inc.	
Clinical guidelines	Original Date: September 1997
THORACIC SPINE MRI	
CPT Codes: 72146, 72147, 72157, +0698T	Last Revised Date: May 2023
Guideline Number: NIA_CG_042	Implementation Date: January 2024

GENERAL INFORMATION

- It is an expectation that all patients receive care/services from a licensed clinician. All appropriate supporting documentation, including recent pertinent office visit notes, laboratory data, and results of any special testing must be provided. If applicable: All prior relevant imaging results and the reason that alternative imaging cannot be performed must be included in the documentation submitted.
- Where a specific clinical indication is not directly addressed in this guideline, medical necessity determination will be made based on widely accepted standard of care criteria. These criteria are supported by evidence-based or peer-reviewed sources such as medical literature, societal guidelines and state/national recommendations.

INDICATIONS FOR THORACIC SPINE MRI

⁺If there is a combination request* for an overlapping body part, either requested at the same time or sequentially (within the past 3 months) the results of the prior study should be:

- Inconclusive or show a need for additional or follow-up imaging evaluation OR
- The office notes should clearly document an indication why overlapping imaging is needed and how it will change management for the patient (the entire spinal cord and/or autonomic postganglionic chain must be assessed)

(*Unless approvable in the combination section as noted in the guidelines)

For evaluation of neurologic deficits¹⁻⁴

- With any of the following new neurological deficits documented on physical exam
 - Extremity muscular weakness (and not likely caused by plexopathy or peripheral neuropathy)^{5, 6}
 - Pathologic (e.g., Babinski, Lhermitte's sign, Chaddock Sign, Hoffman's and other upper motor neuron signs); OR abnormal deep tendon reflexes (and not likely caused by plexopathy, or peripheral neuropathy)

- Absent/decreased sensory changes along a particular thoracic dermatome (nerve distribution): pin prick, touch, vibration, proprioception, or temperature (and not likely caused by plexopathy, or peripheral neuropathy)
- Upper or lower extremity increase muscle tone/spasticity, and likely localized to the thoracic spinal cord
- New onset bowel or bladder dysfunction (e.g., retention or incontinence)- not related to an inherent bowel or bladder process
- Gait abnormalities, most likely cause by a suspected or known myelopathy (see <u>Table 1</u> for more details)
- Suspected thoracic cord compression with any neurological deficits as listed above

For evaluation of back pain with any of the following⁷⁻⁹

- With new or worsening objective <u>neurologic deficits</u> (as listed above) on exam
- Failure of conservative treatment* for at least six (6) weeks within the last six (6) months
- With progression or worsening of symptoms during the course of conservative treatment*
- With an abnormal electromyography (EMG) or nerve conduction study (if performed) indicating a thoracic radiculopathy. (EMG is not recommended to determine the cause of axial lumbar, thoracic, or cervical spine pain)¹⁰
- Isolated back pain in pediatric population¹¹ conservative care not required if red flags present. Red flags that prompt imaging include any of the following:
 - o Age 5 or younger, OR
 - o Constant pain, OR
 - Pain lasting > 4 weeks, **OR**
 - Abnormal neurologic examination, OR
 - Early morning stiffness and/or gelling, OR
 - Night pain that prevents or disrupts sleep, OR
 - o Radicular pain, OR
 - Fever or weight loss or malaise, **OR**
 - Postural changes (e.g., kyphosis or scoliosis), OR
 - Limp (or refusal to walk in a younger child)^{12, 13}

As part of initial pre-operative / post-operative / procedural evaluation ("CT best examination to assess for hardware complication, extent of fusion and pseudoarthrosis"^{14, 15} and MRI for cord, nerve root compression, disc pathology or post-op infection)

- For preoperative evaluation/planning
- Prior to spinal cord stimulator to exclude canal stenosis if no prior MRI imaging of the thoracic spine has been done recently^{16, 17}
- CSF leak highly suspected and supported by patient history and/or physical exam findings (leak (known or suspected spontaneous (idiopathic) intracranial hypotension

Page **2** of **19** Thoracic Spine MRI



(SIH), post lumbar puncture headache, post spinal surgery headache, orthostatic headache, rhinorrhea or otorrhea, or cerebrospinal-venous fistula or dural fistula))

- A follow-up study may be needed to help evaluate a patient's progress after treatment, procedure, intervention, or surgery in the last 6 months. Documentation requires a medical reason that clearly indicates why additional imaging is needed for the type and area(s) requested (routine surveillance post-op not indicated without symptoms)
- Surgical infection as evidenced by signs/symptoms, laboratory, or prior imaging findings
- New or changing neurological deficits or symptoms post-operatively^{14, 18}- see <u>neurological deficit</u> section above
- When combo requests (see <u>above statement</u>⁺) are submitted (i.e., MRI and CT of the spine), the office notes should clearly document the need for both studies to be done simultaneously, i.e., the need for both soft tissue and bony anatomy is required¹⁹
 - Combination requests where both thoracic spine CT and MRI thoracic spine are both approvable (not an all-inclusive list):
 - OPLL (Ossification of posterior longitudinal ligament)-
 - Most common in cervical spine (rare but more severe in thoracic spine)²⁰
 - Pathologic or complex fractures
 - Malignant process of spine with both bony and soft tissue involvement
 - Clearly documented indication for bony and soft tissue abnormality where assessment will change management for the patient

For evaluation of suspected myelopathy²¹⁻²⁵

- Does **NOT** require conservative care
- Progressive symptoms including unsteadiness, broad-based gait, increased muscle tone, pins and needles sensation, weakness and wasting of the lower limbs, and diminished sensation to light touch, temperature, proprioception, and vibration; limb hyperreflexia and pathologic reflexes; bowel and bladder dysfunction in more severe cases
- Any of the <u>neurological deficits</u> as noted above

For evaluation of known or suspected multiple sclerosis (MS)²⁵⁻²⁸

- Suspected or known MS with new or changing symptoms suggesting underlying thoracic spinal cord disease (i.e., transverse myelitis, progressive myelopathy)
- Suspected or known pediatric demyelinating diseases (MS/ADEM)

Combination studies for MS

• These body regions might be evaluated separately or in combination as guided by physical examination findings (e.g., localization to a particular segment of the spinal cord), patient history (e.g., symptom(s), time course, and where in the CNS the likely localization(s) is/are), and other available information, including prior imaging.



- Cervical and/or Thoracic MRI for evaluation of highly suspected multiple sclerosis (MS) when Brain MRI has indeterminate findings and/or does not fulfill the McDonald criteria for the diagnosis of MS²⁷
- Cervical and/or Thoracic MRI with suspected transverse myelitis-with appropriate clinical symptoms (e.g., bilateral weakness, sensory disturbance, and autonomic dysfunction which typically evolve over hours or days)
- Brain MRI with Cervical and/or Thoracic MRI for evaluation of neuromyelitis optica spectrum disorders (recurrent or bilateral optic neuritis; recurrent transverse myelitis)²⁹
- Known MS- entire CNS axis (Brain, **and/or** Cervical **and/or** Thoracic spine) is approvable prior to the initiation or change of disease modification treatments and assess disease burden (to establish a new baseline)
- Known MS- Follow-up scans, including brain and spine imaging, if patients have known spine disease:
 - 6-12 months after starting/changing treatment
 - Every 1-2 years while on disease-modifying therapy to assess for subclinical disease activity, less frequently when stable for 2-3 years

For evaluation of trauma or acute injury³⁰

- Presents with any of the following <u>neurological deficits</u> as above
- With progression or worsening of symptoms during the course of a trial of conservative treatment*
- History of underlying spinal abnormalities (i.e., ankylosing spondylitis, diffuse idiopathic skeletal hyperostosis) (Both MRI and CT would be approvable)³¹⁻³³
- When the patient is clinically unevaluable or there are preliminary imaging findings (x-ray or CT) needing further evaluation

("MRI and CT provide complementary information. When indicated it is appropriate to perform both examinations").³⁰

For evaluation of known or new compression fractures with worsening back pain^{30, 34}

- With history of malignancy
 - \circ $\;$ To aid in differentiation of benign osteoporotic fractures from metastatic disease
 - A follow-up MRI in 6-8 weeks after initial MRI when initial imaging cannot decipher (indeterminate) benign osteoporotic fracture from metastatic disease³⁵
- With an associated new focal <u>neurologic deficit</u> as above
- Prior to a planned surgery/intervention or if the results of the MRI will change management

For evaluation of tumor, cancer, or metastasis with any of the following:

Page **4** of **19** Thoracic Spine MRI



*National Imaging Associates, Inc. (NIA) is a subsidiary of Evolent Health LLC. © 1997-2024 National Imaging Associates, Inc., All Rights Reserved. (MRI is usually the preferred study, but CT may be needed to further characterize solitary indeterminate lesions seen on MRI)³⁶⁻³⁸

- Primary tumor
 - o Initial staging primary spinal tumor³⁹
 - Follow-up of known primary cancer of patient undergoing active treatment within the past year or as per surveillance imaging guidance for that cancer
 - Known primary tumor with new signs or symptoms (e.g., new or increasing nontraumatic pain, physical, laboratory, and/or imaging findings)
 - With an associated new focal <u>neurologic deficit</u> as above⁴⁰
- Metastatic tumor
 - With evidence of metastasis on bone scan needing further clarification OR inconclusive findings on a prior imaging exam
 - O With an associated new focal neurologic deficit⁴⁰
 - Known malignancy with new signs or symptoms (e.g., new or increasing nontraumatic pain, radiculopathy or back pain that occurs at night and wakes the patient from sleep with known active cancer, physical, laboratory, and/or imaging findings) in a tumor that tends to metastasize to the spine ³³⁻³⁵

Further evaluation of indeterminate findings on prior imaging (unless follow up is otherwise specified within the guideline):

- For initial evaluation of an inconclusive finding on a prior imaging report that requires further clarification
- One follow-up exam of a prior indeterminate MR/CT finding to ensure no suspicious interval change has occurred. (No further surveillance unless specified as highly suspicious or change was found on last follow-up exam.)

Indication for combination studies for the initial pre-therapy staging of cancer, OR active monitoring for recurrence as clinically indicated, OR evaluation of suspected metastases

 ≤ 5 concurrent studies to include CT or MRI of any of the following areas as appropriate depending on the cancer: Neck, Abdomen, Pelvis, Chest, Brain, Cervical Spine, Thoracic Spine or Lumbar Spine

For evaluation of known or suspected infection (osteomyelitis), abscess, or inflammatory disease^{41, 42}

- Infection
 - As evidenced by signs and/or symptoms, laboratory (i.e., abnormal white blood cell count, ESR and/or CRP) or prior imaging findings⁴³
 - Follow-up imaging of infection
 - With worsening symptoms/laboratory values (i.e., white blood cell count, ESR/CRP) or radiographic findings⁴⁴



• Spondyloarthropathies

 Ankylosing Spondylitis/Spondyloarthropathies with non-diagnostic or indeterminate x-ray and appropriate rheumatology workup

For evaluation of spine abnormalities related to immune system suppression, e.g., HIV, chemotherapy, leukemia, or lymphoma⁴²

• As evidenced by signs/symptoms, laboratory, or prior imaging findings

Other Indications for a Thoracic Spine MRI

(Note- See <u>combination requests</u>, below, for initial advanced imaging assessment and preoperatively)

- Tethered cord, or spinal dysraphism (known or suspected) based on preliminary imaging, neurological exam, and/or high-risk cutaneous stigmata⁴⁵⁻⁴⁷
- Known Arnold-Chiari syndrome (For <u>initial imaging</u> (one-time initial MRI-modality assessment) see combination below)
 - Known Chiari I malformation without syrinx or hydrocephalus, follow-up imaging after initial diagnosis with new or changing signs/symptoms or exam findings consistent with spinal cord pathology⁴⁸
 - Known Chiari II (Arnold-Chiari syndrome), III, or IV malformation
- Syrinx or syringomyelia (known or suspected)
 - With neurologic findings and/or predisposing conditions (e.g., Chiari malformation, prior trauma, neoplasm, arachnoiditis, severe spondylosis⁴⁹)
 - o To further characterize a suspicious abnormality seen on prior imaging
 - Known syrinx with new/worsening symptoms
- Toe walking in a child with signs/symptoms of myelopathy localized to the Thoracic Spine
- Suspected neuroinflammatory Conditions/Diseases (e.g., sarcoidosis, Behcet's)
 - After detailed neurological exam and appropriate initial work up

COMBINATION STUDIES WITH THORACIC SPINE MRI

Cervical and Thoracic MRI

- Initial evaluation of known or suspected syrinx or syringomyelia
 - With neurologic findings and/or predisposing conditions (e.g., Chiari malformation, prior trauma, neoplasm, arachnoiditis, severe spondylosis⁴⁹)
 - o To further characterize a suspicious abnormality seen on prior imaging
 - o Known syrinx with new/worsening symptom

Any combination of Cervical and/or Thoracic and/or Lumbar MRIs

© 1997-2024 National Imaging Associates, Inc., All Rights Reserved.

Page 6 of 19

Note: These body regions might be evaluated separately or in combination as documented in the clinical notes by physical examination findings (e.g., localization to a particular segment of the spinal cord), patient history, and other available information, including prior imaging.

Exception- Indications for combination studies^{50, 51}: Are approved indications as noted below and being performed in children who will need anesthesia for the procedure

- Any combination of these studies for:
 - Survey/complete initial assessment of infant/child with congenital scoliosis or juvenile idiopathic scoliosis under the age of 10⁵²⁻⁵⁴ (e.g., congenital scoliosis, idiopathic scoliosis, scoliosis with vertebral anomalies)
 - In the presence of neurological deficit, progressive spinal deformity, or for preoperative planning⁵⁵
 - Back pain with known vertebral anomalies (hemivertebrae, hypoplasia, agenesis, butterfly, segmentation defect, bars, or congenital wedging) in a child on preliminary imaging
 - Scoliosis with any of the following⁵⁶
 - Progressive spinal deformity
 - Neurologic deficit (new or unexplained)
 - Early onset
 - Atypical curve (e.g., short segment, > 30' kyphosis, left thoracic curve, associated organ anomalies)
 - Pre-operative planning; OR
 - When office notes clearly document how imaging will change management
- Arnold-Chiari malformations^{57, 58}
 - o Arnold-Chiari I
 - For evaluation of spinal abnormalities associated with initial diagnosis of Arnold-Chiari Malformation. (C/T/L spine due to association with tethered cord and syringomyelia), and initial imaging has not been completed^{46, 52}
 - Arnold-Chiari II-IV For initial evaluation and follow-up as appropriate
 - Usually associated with open and closed spinal dysraphism, particularly meningomyelocele
- Tethered cord, or spinal dysraphism (known or suspected) based on preliminary imaging, neurological exam, and/or high-risk cutaneous stigmata,⁴⁵⁻⁴⁷ when anesthesia required for imaging⁵⁹ (e.g., meningomyelocele, lipomeningomyelocele, diastematomyelia, fatty/thickened filum terminale, and other spinal cord malformations)
- Oncological Applications (e.g., primary nervous system, metastatic)
 - o Drop metastasis from brain or spine (imaging also includes brain)- see Overview
 - Suspected leptomeningeal carcinomatosis (LC)⁶⁰ -see Overview

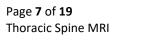

- Any combination of these for spinal survey in patient with metastases
- o Tumor evaluation and monitoring in neurocutaneous syndromes
- CSF leak highly suspected and supported by patient history and/or physical exam findings (leak (known or suspected spontaneous (idiopathic) intracranial hypotension (SIH), post lumbar puncture headache, post spinal surgery headache, orthostatic headache, rhinorrhea or otorrhea, or cerebrospinal-venous fistula))

BACKGROUND

Magnetic resonance imaging (MRI) produces high quality multiplanar images of organs and structures within the body without using ionizing radiation. It is used for evaluation, assessment of severity, and follow-up of diseases of the spine and is the preferred modality for imaging intervertebral disc degeneration. High contrast resolution (soft tissue contrast) and multiplanar imaging (sagittal as well as axial planes) are helpful in the evaluation of possible disc herniation and detecting nerve root compression. MRI is one of the most useful techniques to evaluate spine infection and is also used to evaluate tumors, cancer, and immune system suppression.

OVERVIEW

*Conservative Therapy – (Spine) should include a multimodality approach consisting of a combination of active and inactive components. Inactive components, such as rest, ice, heat, modified activities, medical devices, acupuncture and/or stimulators, medications, injections (epidural, facet, bursal, and/or joint, not including trigger point), and diathermy can be utilized. Active modalities may consist of physical therapy, a physician-supervised home exercise program**, and/or osteopathic manipulative medicine (OMT) or chiropractic care when considered safe and appropriate.

****Home Exercise Program - (HEP)/Therapy** – the following elements are required to meet guidelines for completion of conservative therapy^{15, 61}:

- Information provided on exercise prescription/plan AND
- Follow-up with member with documentation provided regarding lack of improvement (failed) after completion of HEP (after suitable 6-week period), or inability to complete HEP due to physical reason- i.e., increased pain, inability to physically perform exercises. (Patient inconvenience or noncompliance without explanation does not constitute "inability to complete" HEP).
- Dates and duration of failed PT, physician-supervised HEP, or chiropractic treatment should be documented in the original office notes or an addendum to the notes.



Table 1: Gait and spine imaging⁶²⁻⁶⁷

		Mad durates
Gait	Characteristic	Work up/Imaging
Hemiparetic	Spastic unilateral, circumduction	Brain and/or, Cervical spine imaging
		based on associated symptoms
Diplegic	Spastic bilateral, circumduction	Brain, Cervical and Thoracic Spine
		imaging
Myelopathic	Wide based, stiff, unsteady	Cervical and/or Thoracic spine MRI
		based on associated symptoms
Cerebellar Ataxic	Broad based, clumsy, staggering, lack of coordination, usually also with limb ataxia	Brain imaging see Brain MRI Guideline
Apraxic	Magnetic, shuffling, difficulty initiating	Brain imaging see Brain MRI Guideline
Parkinsonian	Stooped, small steps, rigid, turning en bloc, decreased arm swing	Brain Imaging see Brain MRI Guideline
Choreiform	Irregular, jerky, involuntary	Medication review, consider brain
	movements	imaging as per movement disorder
		Brain MR guidelines
Sensory ataxic	Cautious, stomping, worsening	EMG, blood work, consider spinal
	without visual input (ie +	(cervical or thoracic cord imaging)
	Romberg)	imaging based on EMG
Neurogenic	Steppage, dragging of toes	 EMG initial testing;
		 BUT if there is a foot drop, lumbar spine MRI is appropriate without EMG Pelvis MR if there is evidence of plexopathy
Vestibular	Insecure, veer to one side, worse	Consider Brain/IAC MRI see Brain MRI
	when eyes closed, vertigo	Guideline



Table 2: MRI and Cutaneous StigmataRisk Stratification for Various Cutaneous Markers		
High Risk	Intermediate Risk	Low Risk
 Hypertrichosis Infantile hemangioma Atretic meningocele DST Subcutaneous lipoma Caudal appendage Segmental hemangiomas in association with LUMBAR[‡] syndrome 	 Capillary malformations (also referred to as NFS or salmon patch when pink and poorly defined or PWS when darker red and well-defined) 	 Coccygeal dimple Light hair Isolated café au lait spots Mongolian spots Hypo- and hypermelanotic macules or papules Deviated or forked gluteal cleft Nonmidline lesions
	oma and other cutaneous defects, ur rectal malformations, arterial anomali	

Myelopathy – Symptom severity varies, and a high index of suspicion is essential for making the proper diagnosis in early cases. Symptoms of pain and radiculopathy may not be present. The natural history of myelopathy is characterized by neurological deterioration. The most frequently encountered symptom is gait abnormality (86%) followed by increased muscular reflexes (79.1%), pathological reflexes (65.1%), paresthesia of upper limb (69.8%), and pain (67.4%).⁶⁸

Ossification Posterior Longitudinal Ligament (OPLL)²⁰ – Most common in cervical spine (rare but more severe in thoracic spine)

Neck and Back Pain with Cancer History – Bone is the third most common site of metastases after the liver and the lungs, and approximately two-thirds of all osseous metastases occur in the spine. Approximately 60–70% of patients with systemic cancer will have spinal metastasis. Radiographic (x-ray) examination should be performed in cases of back pain when a patient has a cancer history, but without known active cancer or a tumor that tends to metastasize to the spine. This can make a diagnosis in many cases. This may occasionally allow for selection of bone scan in lieu of MRI in some cases. When radiographs do not answer the clinical question, then MRI may be appropriate after a consideration of conservative care.

Most common spine metastasis involving primary metastasis originate from the following tumors in descending order: breast (21%), lung (19%), prostate (7.5%), renal (5%), gastrointestinal (4.5%), and thyroid (2.5%). While all tumors can seed to the spine, the cancers mentioned above metastasize to the spinal column early in the disease process. Spinal



metastasis is more commonly found in the thoracic region, followed by the lumbar region, while the cervical region is the least likely site of metastasis.⁶⁹

MRI and Neurocutaneous Syndromes

- In NF-1, clinical evaluation appears to be more useful to detect complications than is screening imaging in asymptomatic patients. Imaging is indicated in evaluation of suspected tumors based on clinical evaluation and for follow-up of known intracranial and intraspinal tumors.⁷⁰
- Conversely in NF-2, routine MR imaging screening is always indicated, given the high prevalence of CNS tumors, especially vestibular schwannomas. In patients with NF-2, routine screening brain/IAC imaging is indicated annually starting from age 10, if asymptomatic, or earlier with clinical signs/symptoms. Most individuals with NF2 eventually develop a spinal tumor, mostly commonly schwannomas, but meningioma and ependymomas are also seen. Spinal imaging at baseline and every 2 to 3 years is also advised with more frequent imaging, if warranted, based on sites of tumor involvement.⁷¹
- In patients with Tuberous Sclerosis, Brain MRI should be obtained every 1-3 years up until age 25 for surveillance for CNS abnormalities.⁷²
- In Von Hippel Lindau Syndrome, imaging of the brain and spinal cord for hemangioblastomas is recommended every 2 years.⁷³
- In Sturge Weber Syndrome, Brain MRI can rule out intracranial involvement after only age 1 and is recommended in patients < 1 year old only if symptomatic.⁷⁴

Drop Metastases⁷⁵ – Drop metastases are intradural extramedullary spinal metastases that arise from intracranial lesions. Common examples of intracranial neoplasms that result in drop metastases include pineal tumors, ependymomas, medulloblastomas, germinomas, primitive neuroectodermal tumors (PNET), glioblastomas multiform, anaplastic astrocytomas, oligodendrogliomas and less commonly choroid plexus neoplasms and teratomas.

Leptomeningeal Carcinomatosis⁷⁶ – Leptomeningeal carcinomatosis is complication of cancer in which cancerous cells spread to the membranes (meninges) that covers the brain and spinal cord. The most common solid tumors that involve the leptomeninges are breast, lung, and melanoma, gastrointestinal, and primary central nervous system tumors.



REFERENCES

1. Acharya AB, Fowler JB. Chaddock Reflex. StatPearls Publishing. Updated June 27, 2022. Accessed December 1, 2022. https://www.ncbi.nlm.nih.gov/books/NBK519555/

2. Evidence-Based Clinical Guidelines for Multidisciplinary Spine Care: Diagnosis and Treatment of Cervical Radiculopathy from Degenerative Disorders. North American Spine Society (NASS). Updated 2010. Accessed December 1, 2022.

https://www.spine.org/Portals/0/Assets/Downloads/ResearchClinicalCare/Guidelines/CervicalR adiculopathy.pdf

3. Stolper K, Haug JC, Christensen CT, Samsey KM, April MD. Prevalence of thoracic spine lesions masquerading as cauda equina syndrome: yield of a novel magnetic resonance imaging protocol. *Intern Emerg Med*. Dec 2017;12(8):1259-1264. doi:10.1007/s11739-016-1565-9

4. Albert TJ, Murrell SE. Surgical management of cervical radiculopathy. *J Am Acad Orthop Surg*. Nov-Dec 1999;7(6):368-76. doi:10.5435/00124635-199911000-00003

5. Moore KR, Tsuruda JS, Dailey AT. The value of MR neurography for evaluating extraspinal neuropathic leg pain: a pictorial essay. *AJNR Am J Neuroradiol*. Apr 2001;22(4):786-94.

6. Dydyk AM, Hameed S. Lumbosacral Plexopathy. StatPearls Publishing

Copyright © 2022, StatPearls Publishing LLC. Updated March 26, 2022. Accessed November 16, 2022. https://www.ncbi.nlm.nih.gov/books/NBK556030/

7. Jarvik JG, Gold LS, Comstock BA, et al. Association of early imaging for back pain with clinical outcomes in older adults. *Jama*. Mar 17 2015;313(11):1143-53. doi:10.1001/jama.2015.1871

8. American Association of Neurological Surgeons, Congress of Neurological Surgeons. Five things physicians and patients should question: Don't obtain imaging (plain radiographs, magnetic resonance imaging, computed tomography [CT], or other advanced imaging) of the spine in patients with non-specific acute low back pain and without red flags. Choosing Wisely Initiative ABIM Foundation. Updated 2014. Accessed November 19, 2022.

https://www.choosingwisely.org/clinician-lists/american-association-neurological-surgeons-imaging-for-nonspecific-acute-low-back-pain/

9. Allegri M, Montella S, Salici F, et al. Mechanisms of low back pain: a guide for diagnosis and therapy. *F1000Res*. 2016;5doi:10.12688/f1000research.8105.2

10. North American Spine Society. Five things physicians and patients should question: Don't use electromyography (EMG) and nerve conduction studies (NCS) to determine the cause of axial lumbar, thoracic or cervical spine pain. Choosing Wisely Initiative ABIM Foundation. Updated 2019. Accessed December 1, 2022. https://www.choosingwisely.org/clinician-lists/nass-emg-nerve-conduction-studies-to-determine-cause-of-spine-pain/

11. American College of Radiology. ACR Appropriateness Criteria[®]Back Pain–Child. American College of Radiology (ACR). Updated 2016. Accessed December 1, 2022.

https://acsearch.acr.org/docs/3099011/Narrative/

12. Bernstein RM, Cozen H. Evaluation of back pain in children and adolescents. *Am Fam Physician*. Dec 1 2007;76(11):1669-76.

13. Feldman DS, Straight JJ, Badra MI, Mohaideen A, Madan SS. Evaluation of an algorithmic approach to pediatric back pain. *J Pediatr Orthop*. May-Jun 2006;26(3):353-7. doi:10.1097/01.bpo.0000214928.25809.f9

 Rao D, Scuderi G, Scuderi C, Grewal R, Sandhu SJ. The Use of Imaging in Management of Patients with Low Back Pain. *J Clin Imaging Sci*. 2018;8:30. doi:10.4103/jcis.JCIS_16_18
 American College of Radiology. ACR Appropriateness Criteria[®] Low Back Pain. American College of Radiology (ACR). Updated 2021. Accessed January 29, 2023.

https://acsearch.acr.org/docs/69483/Narrative/

16. Villavicencio AT, Burneikiene S. Elements of the Pre-Operative Workup, Case Examples. *Pain Medicine*. 2006;7(suppl_1):S35-S46. doi:10.1111/j.1526-4637.2006.00121.x

17. Carayannopoulos A, Han A, Telfeian AE, Scarfo K. Preoperative surveillance thoracic MRI for thoracic dorsal column stimulation: case series. *IPM Reports*. 2019;3(1):1-7. doi:10.36076/pmcr.2019/3/1

18. Corona-Cedillo R, Saavedra-Navarrete MT, Espinoza-Garcia JJ, Mendoza-Aguilar AN, Ternovoy SK, Roldan-Valadez E. Imaging Assessment of the Postoperative Spine: An Updated Pictorial Review of Selected Complications. *Biomed Res Int*. 2021;2021:9940001. doi:10.1155/2021/9940001

19. Fisher BM, Cowles S, Matulich JR, Evanson BG, Vega D, Dissanaike S. Is magnetic resonance imaging in addition to a computed tomographic scan necessary to identify clinically significant cervical spine injuries in obtunded blunt trauma patients? *Am J Surg*. Dec 2013;206(6):987-93; discussion 993-4. doi:10.1016/j.amjsurg.2013.08.021

20. Choi BW, Song KJ, Chang H. Ossification of the posterior longitudinal ligament: a review of literature. *Asian Spine J*. Dec 2011;5(4):267-76. doi:10.4184/asj.2011.5.4.267

21. Behrbalk E, Salame K, Regev GJ, Keynan O, Boszczyk B, Lidar Z. Delayed diagnosis of cervical spondylotic myelopathy by primary care physicians. *Neurosurg Focus*. Jul 2013;35(1):E1. doi:10.3171/2013.3.Focus1374

22. Davies BM, Mowforth OD, Smith EK, Kotter MR. Degenerative cervical myelopathy. *Bmj*. Feb 22 2018;360:k186. doi:10.1136/bmj.k186

23. Sarbu N, Lolli V, Smirniotopoulos JG. Magnetic resonance imaging in myelopathy: a pictorial review. *Clin Imaging*. Sep-Oct 2019;57:56-68. doi:10.1016/j.clinimag.2019.05.002

24. de Oliveira Vilaça C, Orsini M, Leite MA, et al. Cervical Spondylotic Myelopathy: What the Neurologist Should Know. *Neurol Int*. Nov 2 2016;8(4):6330. doi:10.4081/ni.2016.6330

25. American College of Radiology. ACR Appropriateness Criteria[®] Myelopathy. American College of Radiology (ACR). Updated 2020. Accessed January 29, 2023.

https://acsearch.acr.org/docs/69484/Narrative/

26. Consortium of Multiple Sclerosis Centers. 2018 MRI Protocol and Clinical Guidelines for MS. Consortium of Multiple Sclerosis Centers (CMSC). Updated May 22, 2018. Accessed January 23, 2023. https://www.mscare.org/page/MRI_protocol

27. Filippi M, Rocca MA, Ciccarelli O, et al. MRI criteria for the diagnosis of multiple sclerosis: MAGNIMS consensus guidelines. *Lancet Neurol*. Mar 2016;15(3):292-303. doi:10.1016/s1474-4422(15)00393-2



28. Kaunzner UW, Gauthier SA. MRI in the assessment and monitoring of multiple sclerosis: an update on best practice. *Ther Adv Neurol Disord*. Jun 2017;10(6):247-261. doi:10.1177/1756285617708911

29. Wingerchuk DM, Banwell B, Bennett JL, et al. International consensus diagnostic criteria for neuromyelitis optica spectrum disorders. *Neurology*. Jul 14 2015;85(2):177-89. doi:10.1212/wnl.000000000001729

30. American College of Radiology. ACR Appropriateness Criteria[®] Suspected Spine Trauma American College of Radiology. Updated 2018. Accessed December 1, 2022. https://acsearch.acr.org/docs/69359/Narrative/

31. American College of Radiology. ACR Appropriateness Criteria[®] Inflammatory Back Pain: Known or Suspected Axial Spondyloarthritis. American College of Radiology (ACR). Updated 2021. Accessed December 1, 2022. https://acsearch.acr.org/docs/3094107/Narrative/

32. Koivikko MP, Koskinen SK. MRI of cervical spine injuries complicating ankylosing spondylitis. *Skeletal Radiol*. Sep 2008;37(9):813-9. doi:10.1007/s00256-008-0484-x

33. Taljanovic MS, Hunter TB, Wisneski RJ, et al. Imaging characteristics of diffuse idiopathic skeletal hyperostosis with an emphasis on acute spinal fractures: review. *AJR Am J Roentgenol*. Sep 2009;193(3 Suppl):S10-9, Quiz S20-4. doi:10.2214/ajr.07.7102

34. American College of Radiology. ACR Appropriateness Criteria[®] Management of Vertebral Compression Fractures. American College of Radiology. Updated 2022. Accessed December 1, 2022. https://acsearch.acr.org/docs/70545/Narrative/

35. Kumar Y, Hayashi D. Role of magnetic resonance imaging in acute spinal trauma: a pictorial review. *BMC Musculoskelet Disord*. Jul 22 2016;17:310. doi:10.1186/s12891-016-1169-6 36. Kim YS, Han IH, Lee IS, Lee JS, Choi BK. Imaging findings of solitary spinal bony lesions and the differential diagnosis of benign and malignant lesions. *J Korean Neurosurg Soc*. 2012;52(2):126-132. doi:10.3340/jkns.2012.52.2.126

37. Roberts CC, Daffner RH, Weissman BN, et al. ACR appropriateness criteria on metastatic bone disease. *J Am Coll Radiol*. Jun 2010;7(6):400-9. doi:10.1016/j.jacr.2010.02.015

38. McDonald MA, Kirsch CFE, Amin BY, et al. ACR Appropriateness Criteria([®]) Cervical Neck Pain or Cervical Radiculopathy. *J Am Coll Radiol*. May 2019;16(5s):S57-s76. doi:10.1016/j.jacr.2019.02.023

39. NCCN Clinical Practice Guidelines in Oncology (NCCN Guidelines): Central Nervous System Cancers Version 2.2022. National Comprehensive Cancer Network (NCCN). Updated September 29, 2022. Accessed January 23, 2023.

https://www.nccn.org/professionals/physician_gls/pdf/cns.pdf

40. Alexandru D, So W. Evaluation and management of vertebral compression fractures. *Perm J*. Fall 2012;16(4):46-51. doi:10.7812/tpp/12-037

41. Lener S, Hartmann S, Barbagallo GMV, Certo F, Thomé C, Tschugg A. Management of spinal infection: a review of the literature. *Acta Neurochir (Wien)*. Mar 2018;160(3):487-496. doi:10.1007/s00701-018-3467-2

42. American College of Radiology. ACR Appropriateness Criteria[®] Suspected Spine Infection. American College of Radiology (ACR). Updated 2021. Accessed December 1, 2022. https://acsearch.acr.org/docs/3148734/Narrative/



43. Bond A, Manian FA. Spinal Epidural Abscess: A Review with Special Emphasis on Earlier Diagnosis. *Biomed Res Int*. 2016;2016:1614328. doi:10.1155/2016/1614328

44. Berbari EF, Kanj SS, Kowalski TJ, et al. 2015 Infectious Diseases Society of America (IDSA) Clinical Practice Guidelines for the Diagnosis and Treatment of Native Vertebral Osteomyelitis in Adults. *Clin Infect Dis*. Sep 15 2015;61(6):e26-46. doi:10.1093/cid/civ482

45. Düz B, Gocmen S, Secer HI, Basal S, Gönül E. Tethered cord syndrome in adulthood. *J Spinal Cord Med*. 2008;31(3):272-8. doi:10.1080/10790268.2008.11760722

46. Milhorat TH, Bolognese PA, Nishikawa M, et al. Association of Chiari malformation type I and tethered cord syndrome: preliminary results of sectioning filum terminale. *Surg Neurol*. Jul 2009;72(1):20-35. doi:10.1016/j.surneu.2009.03.008

47. Zalatimo O. Tethered Spinal Cord Syndrome. American Association of Neurological Surgeons (AANS). Accessed December 1, 2022. https://www.aans.org/Patients/Neurosurgical-Conditions-and-Treatments/Tethered-Spinal-Cord-Syndrome

48. Whitson WJ, Lane JR, Bauer DF, Durham SR. A prospective natural history study of nonoperatively managed Chiari I malformation: does follow-up MRI surveillance alter surgical decision making? *J Neurosurg Pediatr*. Aug 2015;16(2):159-66. doi:10.3171/2014.12.Peds14301
49. Timpone VM, Patel SH. MRI of a syrinx: is contrast material always necessary? *AJR Am J Roentgenol*. May 2015;204(5):1082-5. doi:10.2214/ajr.14.13310

50. American College of Radiology. ACR Appropriateness Criteria[®] Headache. American College of Radiology. Updated 2022. Accessed January 23, 2023.

https://acsearch.acr.org/docs/69482/Narrative/

51. American College of Radiology. ACR Appropriateness Criteria[®] Headache-Child. American College of Radiology. Updated 2017. Accessed December 1, 2022.

https://acsearch.acr.org/docs/69439/Narrative/

52. Strahle J, Smith BW, Martinez M, et al. The association between Chiari malformation Type I, spinal syrinx, and scoliosis. *J Neurosurg Pediatr*. Jun 2015;15(6):607-11.

doi:10.3171/2014.11.Peds14135

53. Juvenile Scoliosis. Scoliosis Research Society (SRS). Accessed December 1, 2022. https://www.srs.org/professionals/online-education-and-resources/conditions-and-treatments/juvenile-scoliosis

54. American College of Radiology. ACR Appropriateness Criteria[®] Scoliosis-Child. American College of Radiology. Updated 2018. Accessed December 1, 2022.

https://acsearch.acr.org/docs/3101564/Narrative/

55. Trenga AP, Singla A, Feger MA, Abel MF. Patterns of congenital bony spinal deformity and associated neural anomalies on X-ray and magnetic resonance imaging. *J Child Orthop*. Aug 2016;10(4):343-52. doi:10.1007/s11832-016-0752-6

56. Ozturk C, Karadereler S, Ornek I, Enercan M, Ganiyusufoglu K, Hamzaoglu A. The role of routine magnetic resonance imaging in the preoperative evaluation of adolescent idiopathic scoliosis. *Int Orthop*. Apr 2010;34(4):543-6. doi:10.1007/s00264-009-0817-y

57. Strahle J, Muraszko KM, Kapurch J, Bapuraj JR, Garton HJ, Maher CO. Chiari malformation Type I and syrinx in children undergoing magnetic resonance imaging. *J Neurosurg Pediatr*. Aug 2011;8(2):205-13. doi:10.3171/2011.5.Peds1121



 Radic JAE, Cochrane DD. Choosing Wisely Canada: Pediatric Neurosurgery Recommendations. *Paediatr Child Health*. Sep 2018;23(6):383-387. doi:10.1093/pch/pxy012
 Hertzler DA, 2nd, DePowell JJ, Stevenson CB, Mangano FT. Tethered cord syndrome: a review of the literature from embryology to adult presentation. *Neurosurg Focus*. Jul 2010;29(1):E1. doi:10.3171/2010.3.Focus1079

60. Shah LM, Salzman KL. Imaging of spinal metastatic disease. *Int J Surg Oncol*. 2011;2011:769753. doi:10.1155/2011/769753

61. Last AR, Hulbert K. Chronic low back pain: evaluation and management. *Am Fam Physician*. Jun 15 2009;79(12):1067-74.

62. Standford Medicine. Gait Abnormalities. Stanford University. Accessed January 23, 2023. https://stanfordmedicine25.stanford.edu/the25/gait.html

63. Haynes KB, Wimberly RL, VanPelt JM, Jo CH, Riccio AI, Delgado MR. Toe Walking: A Neurological Perspective After Referral From Pediatric Orthopaedic Surgeons. *J Pediatr Orthop*. Mar 2018;38(3):152-156. doi:10.1097/bpo.00000000001115

64. Chhetri SK, Gow D, Shaunak S, Varma A. Clinical assessment of the sensory ataxias; diagnostic algorithm with illustrative cases. *Pract Neurol*. Aug 2014;14(4):242-51. doi:10.1136/practneurol-2013-000764

65. Foster H, Drummond P, Jandial S, Clinch J, Wood M, Driscoll S. Evaluation of gait disorders in children. BMJ Best Practice. Updated February 23, 2021. Accessed January 23, 2023. https://bestpractice.bmj.com/topics/en-us/709

66. Marshall FJ. Approach to the elderly patient with gait disturbance. *Neurol Clin Pract*. Jun 2012;2(2):103-111. doi:10.1212/CPJ.0b013e31825a7823

67. Pirker W, Katzenschlager R. Gait disorders in adults and the elderly : A clinical guide. *Wien Klin Wochenschr*. Feb 2017;129(3-4):81-95. doi:10.1007/s00508-016-1096-4

68. Vitzthum HE, Dalitz K. Analysis of five specific scores for cervical spondylogenic myelopathy. *Eur Spine J*. Dec 2007;16(12):2096-103. doi:10.1007/s00586-007-0512-x

69. Ziu E, Viswanathan VK, Mesfin FB. Spinal Metastasis. StatPearls Publishing. Updated August

22, 2022. Accessed December 1, 2022. https://www.ncbi.nlm.nih.gov/books/NBK441950/ 70. Borofsky S, Levy LM. Neurofibromatosis: types 1 and 2. *AJNR Am J Neuroradiol*. Dec

2013;34(12):2250-1. doi:10.3174/ajnr.A3534

71. Evans DGR, Salvador H, Chang VY, et al. Cancer and Central Nervous System Tumor Surveillance in Pediatric Neurofibromatosis 2 and Related Disorders. *Clin Cancer Res*. Jun 15 2017;23(12):e54-e61. doi:10.1158/1078-0432.Ccr-17-0590

72. Krueger DA, Northrup H. Tuberous sclerosis complex surveillance and management: recommendations of the 2012 International Tuberous Sclerosis Complex Consensus

Conference. *Pediatr Neurol*. Oct 2013;49(4):255-65. doi:10.1016/j.pediatrneurol.2013.08.002 73. Varshney N, Kebede AA, Owusu-Dapaah H, Lather J, Kaushik M, Bhullar JS. A Review of Von Hippel-Lindau Syndrome. *J Kidney Cancer VHL*. 2017;4(3):20-29. doi:10.15586/jkcvhl.2017.88 74. Comi AM. Presentation, diagnosis, pathophysiology, and treatment of the neurological features of Sturge-Weber syndrome. *Neurologist*. Jul 2011;17(4):179-84.

doi:10.1097/NRL.0b013e318220c5b6



75. Ahmed A. MRI features of disseminated 'drop metastases'. *S Afr Med J*. Jul 2008;98(7):522-3.

76. Batool A, Kasi A. Leptomeningeal Carcinomatosis. StatPearls Publishing

Copyright © 2022, StatPearls Publishing LLC. Updated April 5, 2022. Accessed December 1, 2022. https://www.ncbi.nlm.nih.gov/books/NBK499862/

Page **17** of **19** Thoracic Spine MRI



POLICY HISTORY

Date	Summary
May 2023	 Updated references Updated background section Clarified pathological reflexes General Information moved to beginning of guideline with added statement on clinical indications not addressed in this guideline Added statement regarding further evaluation of indeterminate findings on prior imaging Clarified cerebellar ataxia in gait table Removed radicular pain and malaise from Isolated Back Pain in the Pediatric population: Red flags
March 2022	 Removed Additional Resources Added Combination request for overlapping body part statement Clarified muscle weakness not related to plexopathy or peripheral neuropathy Clarified bowel and bladder dysfunction – not related to an inherent bowel or bladder problem Clarified combination MS for cervical and/or thoracic spine combination requests Descriptions for tethered cord Background section of Drop Metastases Background section of Leptomeningeal Carcinomatosis Clarified toe walking in pediatric patient with myelopathy for thoracic spine Removed Removed from combination section syrinx and syringomyelia and added subsection for cervical and thoracic spine section Removed pediatric back pain from the total spine combination section

Reviewed / Approved by NIA Clinical Guideline Committee

Disclaimer: National Imaging Associates, Inc. (NIA) authorization policies do not constitute medical advice and are not intended to govern or otherwise influence the practice of medicine. These policies are not meant to supplant your normal procedures, evaluation, diagnosis, treatment and/or care plans for your patients. Your professional judgement must be exercised and followed in all respects with regard to the treatment and care of your patients. These policies apply to all Evolent Health LLC subsidiaries including, but not limited to, National Imaging Associates ("NIA"). The policies constitute only the reimbursement and coverage guidelines of NIA. Coverage for services varies for individual members in accordance with the terms and conditions of applicable Certificates of Coverage, Summary Plan Descriptions, or contracts with governing regulatory agencies. NIA reserves the right to review and update the guidelines at its sole discretion. Notice of such changes, if necessary, shall be provided in accordance with the terms and conditions of provider agreements and any applicable laws or regulations.

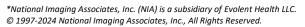





*National Imaging Associates, Inc.	
Clinical guidelines Original Date: September 1997	
LUMBAR SPINE MRI	
CPT Codes: 72148, 72149, 72158, +0698T	Last Revised Date: May 2023
Guideline Number: NIA_CG_044	Implementation Date: January 2024

GENERAL INFORMATION

- It is an expectation that all patients receive care/services from a licensed clinician. All appropriate supporting documentation, including recent pertinent office visit notes, laboratory data, and results of any special testing must be provided. If applicable: All prior relevant imaging results and the reason that alternative imaging cannot be performed must be included in the documentation submitted.
- Where a specific clinical indication is not directly addressed in this guideline, medical necessity determination will be made based on widely accepted standard of care criteria. These criteria are supported by evidence-based or peer-reviewed sources such as medical literature, societal guidelines and state/national recommendations.

INDICATIONS FOR LUMBAR SPINE MRI

⁺If there is a combination request* for an overlapping body part, either requested at the same time or sequentially (within the past 3 months) the results of the prior study should be:

- Inconclusive or show a need for additional or follow up imaging evaluation OR
- The office notes should clearly document an indication why overlapping imaging is needed and how it will change management for the patient.

(*Unless approvable in the <u>combination section</u> as noted in the guidelines)

For evaluation of neurologic deficits¹⁻⁴

- With any of the following new neurological deficits documented on physical exam
 - Extremity muscular weakness (and not likely caused by plexopathy, or peripheral neuropathy)^{5, 6}
 - Pathologic or abnormal reflexes (and not likely caused by plexopathy, or peripheral neuropathy)
 - Absent/decreased sensory changes along a particular lumbar dermatome (nerve distribution): pin prick, touch, vibration, proprioception or temperature (and not likely caused by plexopathy, or peripheral neuropathy)

- o Lower extremity increased muscle tone
- New onset bowel or bladder dysfunction (e.g., retention or incontinence)- not related to an inherent bowel or bladder process
- o Gait abnormalities (see <u>Table 1</u> for more details)
- New onset foot drop (Not related to a peripheral nerve injury, e.g., peroneal nerve)
- Cauda Equina Syndrome as evidence by severe back pain/sciatica along with one of the defined symptoms (see <u>Overview</u> section)

For evaluation of back pain with any of the following⁷⁻¹⁶

- With new or worsening objective neurologic deficits on exam, as above
- Failure of conservative treatment* for at least six (6) weeks within the last six (6) months¹⁶
- With progression or worsening of symptoms during the course of <u>conservative</u> <u>treatment</u>
- With an abnormal electromyography (EMG) or nerve conduction study (if performed) indicating a lumbar radiculopathy. (EMG is not recommended to determine the cause of axial lumbar, thoracic, or cervical spine pain.)¹⁵
- Isolated back pain in pediatric population¹⁷ conservative care not required if red flags present. Red flags that prompt imaging should include the presence of:
 - Age 5 or younger, OR
 - o Constant pain, OR
 - Pain lasting > 4 weeks, OR
 - Abnormal neurologic examination, OR
 - Early morning stiffness and/or gelling, OR
 - Night pain that prevents or disrupts sleep, OR
 - o Radicular pain, OR
 - Fever or weight loss or malaise, **OR**
 - Postural changes (e.g., kyphosis or scoliosis), **OR**
 - Limp (or refusal to walk in a younger child < 5yo)^{18, 19}

As part of initial pre-operative / post-operative / procedural evaluation ("CT best examination to assess for hardware complication, extent of fusion and pseudoarthrosis"^{16, 20} and MRI for cord, nerve root compression, disc pathology or post-op infection)

- For preoperative evaluation/planning
- CSF leak highly suspected and supported by patient history and/or physical exam findings (leak (known or suspected spontaneous (idiopathic) intracranial hypotension (SIH), post lumbar puncture headache, post spinal surgery headache, orthostatic headache, rhinorrhea or otorrhea, or cerebrospinal-venous fistula))
- A follow-up study may be needed to help evaluate a patient's progress after treatment, procedure, intervention, or surgery in the last 6 months. Documentation requires a



medical reason that clearly indicates why additional imaging is needed for the type and area(s) requested (routine surveillance post-op not indicated without symptoms)

- Surgical infection as evidenced by signs/symptoms, laboratory, or prior imaging findings
- New or changing neurological deficits or symptoms post-operatively ^{20, 21} see <u>neurological deficit</u> section above
- When combo requests (see <u>above statement</u>⁺) are submitted (i.e., MRI and CT of the spine), the office notes should clearly document the need for both studies to be done simultaneously, i.e., the need for both soft tissue and bony anatomy is required²²
 - Combination requests where both lumbar spine CT and MRI lumbar spine are both approvable (not an all-inclusive list)
 - Pathologic or complex fractures
 - Malignant process of spine with both bony and soft tissue involvement
 - Clearly documented indication for bony and soft tissue abnormality where assessment will change management for the patient

For evaluation of trauma or acute injury²³

- Presents with any of the <u>neurological deficits</u> as above
- With progression or worsening of symptoms during the course of conservative treatment*
- History of underlying spinal abnormalities (i.e., ankylosing spondylitis or diffuse idiopathic skeletal hyperostosis) (Both MRI and CT would be approvable) ²⁴
- When the patient is clinically unevaluable or there are preliminary imaging findings (x-ray or CT) needing further evaluation

("MRI and CT provide complementary information. When indicated it is appropriate to perform both examinations").²³

Pars defect (spondylolysis) or spondylolisthesis

- Pars defect (spondylolysis) or spondylolisthesis in adults when Flexion/Extension x-rays show instability
- Clinically suspected Pars defect (spondylolysis) which is not seen on plain films in pediatric population (< 18 yr) (flexion extension instability not required) and imaging would change treatment²⁵⁻²⁷

NOTE: Initial imaging (x-ray, or planar bone scan <u>without SPECT</u>; Bone scan with SPECT is superior to MRI and CT in the detection of pars interarticularis pathology including spondylolysis).²⁸

For evaluation of known or new compression fractures with worsening back pain²⁹

- With history of malignancy
 - To aid in differentiation of benign osteoporotic fractures from metastatic disease



- A follow up MRI in 6-8 weeks after initial MRI when initial imaging cannot decipher benign osteoporotic fracture from metastatic disease
- With an associated new focal neurologic deficit as above
- Prior to a planned surgery/intervention or if the results of the MRI will change management.

For evaluation of tumor, cancer, or metastasis with any of the following:

(MRI is usually the preferred study, but CT may be needed to further characterize solitary indeterminate lesions seen on MRI)³⁰⁻³²

- Primary tumor
 - Initial staging primary spinal tumor³³
 - Follow-up of known primary cancer of patient undergoing active treatment within the past year or as per surveillance imaging guidance for that cancer
 - Known primary tumor with new signs or symptoms (e.g., new or increasing nontraumatic pain, physical, laboratory, and/or imaging findings)
 - With an associated new focal <u>neurologic deficit</u> as above³⁴
- Metastatic tumor
 - With evidence of metastasis on bone scan needing further clarification OR inconclusive findings on a prior imaging exam
 - o With an associated new focal neurologic deficit³⁴
 - Known malignancy with new signs or symptoms (e.g., new or increasing nontraumatic pain, radiculopathy or back pain that occurs at night and wakes the patient from sleep with known active cancer, physical, laboratory, and/or imaging findings) in a tumor that tends to metastasize to the spine^{35, 36}

Further evaluation of indeterminate findings on prior imaging (unless follow up is otherwise specified within the guideline):

- For initial evaluation of an inconclusive finding on a prior imaging report that requires further clarification.
- One follow-up exam of a prior indeterminate MR/CT finding to ensure no suspicious interval change has occurred. (No further surveillance unless specified as highly suspicious or change was found on last follow-up exam.)

Indication for combination studies for the initial pre-therapy staging of cancer, OR active monitoring for recurrence as clinically indicated OR evaluation of suspected metastases

• ≤ 5 concurrent studies to include CT or MRI of any of the following areas as appropriate depending on the cancer: Neck, Abdomen, Pelvis, Chest, Brain, Cervical Spine, Thoracic Spine or Lumbar Spine

For evaluation of known or suspected infection (osteomyelitis), abscess, or inflammatory disease^{37, 38}



Page **4** of **18** Lumbar Spine MRI

- Infection
 - As evidenced by signs and/or symptoms, laboratory (i.e., abnormal white blood cell count, ESR and/or CRP) or prior imaging findings³⁹
 - Follow-up imaging of infection
 - With worsening symptoms/laboratory values (i.e., white blood cell count, ESR/CRP) or radiographic findings⁴⁰

• Spondyloarthropathies

 Ankylosing Spondylitis/Spondyloarthropathies with non-diagnostic or indeterminate x-ray and rheumatology workup

For evaluation of spine abnormalities related to immune system suppression, e.g., HIV, chemotherapy, leukemia, or lymphoma³⁸

• As evidenced by signs/symptoms, laboratory, or prior imaging findings

Other Indications for a Lumbar Spine MRI

(Note: See <u>combination request</u>, below, for initial advanced imaging assessment and preoperatively)

- Tethered cord, or spinal dysraphism (known or suspected) based on preliminary imaging, neurological exam, and/or high-risk cutaneous stigmata⁴¹⁻⁴³
- Known anorectal malformations^{44, 45}
- Suspicious sacral dimple (those that are deep, larger than 0.5 cm, located within the superior portion of the gluteal crease or above the gluteal crease, multiple dimples, or associated with other cutaneous markers)⁴⁶ or duplicated or deviated gluteal cleft⁴⁷
 - in patients <3 months should have ultrasound
- Toe walking in a child when associated with upper motor neuron signs, including hyperreflexia, spasticity; or orthopedic deformity with concern for spinal cord pathology and/or tethered cord (e.g., pes cavus, clawed toes, leg or foot length deformity (excluding tight heel cords))
- Known Chiari II (Arnold-Chiari syndrome), III, or IV malformation.
- For follow-up/repeat evaluation of Arnold-Chiari I with new signs or symptoms suggesting recurrent spinal cord tethering (For initial diagnosis see below)
- Suspected neuroinflammatory Conditions/Diseases (e.g., sarcoidosis, Behcet's)
 - After detailed neurological exam and appropriate initial work up completed

COMBINATION OF STUDIES WITH LUMBAR SPINE MRI

Any combination of Cervical and/or Thoracic and/or Lumbar MRIs

Note: These body regions might be evaluated separately or in combination as documented in the clinical notes by physical examination findings (e.g., localization to a particular segment of the spinal cord), patient history, and other available information, including prior imaging.



Exception- Indications for combination studies^{48, 49}: Are approved indications as noted below and being performed in children who will need anesthesia for the procedure

- Any combination of these studies for:
 - Survey/complete initial assessment of infant/child with congenital scoliosis or juvenile idiopathic scoliosis under the age of 10⁵⁰⁻⁵² (e.g., congenital scoliosis, idiopathic scoliosis, scoliosis with vertebral anomalies)
 - In the presence of neurological deficit, progressive spinal deformity, or for preoperative planning⁵³
 - Back pain with known vertebral anomalies (hemivertebrae, hypoplasia, agenesis, butterfly, segmentation defect, bars, or congenital wedging) in a child on preliminary imaging
 - Scoliosis with any of the following⁵⁴:
 - Progressive spinal deformity
 - Neurologic deficit (new or unexplained)
 - Early onset
 - Atypical curve (e.g., short segment, > 30' kyphosis, left thoracic curve, associated organ anomalies)
 - Pre-operative planning; OR
 - When office notes clearly document how imaging will change management
- Arnold-Chiari malformations^{55, 56}
 - o Arnold-Chiari I
 - For evaluation of spinal abnormalities associated with initial diagnosis of Arnold-Chiari Malformation. (C/T/L spine due to association with tethered cord and syringomyelia), and initial imaging has not been completed^{42, 50}
 - o Arnold-Chiari II-IV For initial evaluation and follow-up as appropriate
 - Usually associated with open and closed spinal dysraphism, particularly meningomyelocele)
- Tethered cord, or spinal dysraphism (known or suspected) based on preliminary imaging, neurological exam, and/or high-risk cutaneous stigmata,⁴¹⁻⁴³ when anesthesia required for imaging⁵⁷ (e.g., meningomyelocele, lipomeningomyelocele, diastematomyelia, fatty/thickened filum terminale, and other spinal cord malformations)
- Oncological Applications (e.g., primary nervous system, metastatic)
 - o Drop metastasis from brain or spine (imaging also includes brain)- see Overview
 - Suspected leptomeningeal carcinomatosis (LC)⁵⁸ -see Overview
 - Any combination of these for spinal survey in patient with metastases
 - o Tumor evaluation and monitoring in neurocutaneous syndromes See Overview
- CSF leak highly suspected and supported by patient history and/or physical exam findings (leak (known or suspected spontaneous (idiopathic) intracranial hypotension



(SIH), post lumbar puncture headache, post spinal surgery headache, orthostatic headache, rhinorrhea or otorrhea, or cerebrospinal-venous fistula))

BACKGROUND

Magnetic resonance imaging (MRI) is used in the evaluation, diagnosis, and management of spine-related conditions, e.g., degenerative disc disease, cauda equine compression, radiculopathy, infections, or cancer in the lumbar spine. MRI provides high quality multiplanar images of organs and structures within the body without the use of x-rays or radiation. In the lumbar area where gonadal exposure may occur, MRI's lack of radiation is an advantage.

OVERVIEW

*Conservative Therapy – (Spine) should include a multimodality approach consisting of a combination of active and inactive components. Inactive components, such as rest, ice, heat, modified activities, medical devices, acupuncture and/or stimulators, medications, injections (epidural, facet, bursal, and/or joint, not including trigger point), and diathermy can be utilized. Active modalities may consist of physical therapy, a physician-supervised home exercise program**, and/or osteopathic manipulative medicine (OMT) or chiropractic care.

****Home Exercise Program - (HEP)/Therapy** – the following elements are required to meet guidelines for completion of conservative therapy^{10, 59}:

- Information provided on exercise prescription/plan; AND
- Follow-up with member with documentation provided regarding lack of improvement (failed) after completion of HEP (after suitable 6-week period), or inability to complete HEP due to physical reason- i.e., increased pain, inability to physically perform exercises. (Patient inconvenience or noncompliance without explanation does not constitute "inability to complete" HEP).
- Dates and duration of failed PT, physician-supervised HEP, or chiropractic treatment should be documented in the original office notes or an addendum to the notes.



Table 1: Gait and spine imaging⁶⁰⁻⁶⁵

Gait	Characteristic	Work up/Imaging
Hemiparetic	Spastic unilateral, circumduction	Brain and/or, Cervical spine imaging
		based on associated symptoms
Diplegic	Spastic bilateral, circumduction	Brain, Cervical and Thoracic Spine
		imaging
Myelopathic	Wide based, stiff, unsteady	Cervical and/or Thoracic spine MRI
		based on associated symptoms
Cerebellar taxic	Broad based, clumsy, staggering, lack of coordination, usually also with limb ataxia	Brain imaging see Brain MRI Guideline
Apraxic	Magnetic, shuffling, difficulty initiating	Brain imaging see Brain MRI Guideline
Parkinsonian	Stooped, small steps, rigid, turning en bloc, decreased arm swing	Brain Imaging see Brain MRI Guideline
Choreiform	Irregular, jerky, involuntary	Medication review, consider brain
	movements	imaging as per movement disorder
		Brain MR guidelines
Sensory ataxic	Cautious, stomping, worsening	EMG, blood work, consider spinal
_	without visual input (ie +	(cervical or thoracic cord imaging)
	Romberg)	imaging based on EMG
Neurogenic	Steppage, dragging of toes	EMG initial testing;
U		• BUT if there is a foot drop, lumbar
		spine MRI is appropriate without
		EMG
		 Pelvis MR if there is evidence of
		plexopathy
Vestibular	Insecure, veer to one side, worse	Consider Brain/IAC MRI see Brain MRI
	when eyes closed, vertigo	Guideline
		Sumenie



Table 2: MRI and Cutaneous Stigmata⁶⁶

Risk Stratification for Various Cutaneous Markers		
<u>High Risk</u>	Intermediate Risk	Low Risk
 Hypertrichosis Infantile hemangioma Atretic meningocele DST Subcutaneous lipoma Caudal appendage Segmental hemangiomas in association with LUMBAR[‡] syndrome 	 Capillary malformations (also referred to as NFS or salmon patch when pink and poorly defined or PWS when darker red and well-defined) 	 Coccygeal dimple Light hair Isolated café au lait spots Mongolian spots Hypo- and hypermelanotic macules or papules Deviated or forked gluteal cleft Nonmidline lesions

Sacral Dimples – Simple midline dimples are the most commonly encountered dorsal cutaneous stigmata in neonates and indicate low risk for spinal dysraphism. Only atypical dimples are associated with a high risk for spinal dysraphism, particularly those that are large (>5 mm), high on the back (>2.5 cm from the anus) or appear in combination with other lesions.⁴⁶ High-risk cutaneous stigmata in neonates include hemangiomas, upraised lesions (i.e., masses, tails, and hairy patches), and multiple cutaneous stigmata (<u>Table 2</u>).

Tethered spinal cord syndrome – This is a neurological disorder caused by tissue attachments that limit the movement of the spinal cord within the spinal column. Although this condition is rare, it can continue undiagnosed into adulthood. The primary cause is myelomeningocele and lipomyelomeningocele; the following are other associations that vary in severity of symptoms and treatment.

- Dermal sinus tract (a rare congenital deformity)
- Diastematomyelia (split spinal cord)
- Lipoma
- Tumor
- Thickened/tight filum terminale
- History of spine trauma/surgery
- Arnold-Chiari malformation

Magnetic resonance imaging (MRI) can display the low level of the spinal cord and a thickened filum terminale, the thread-like extension of the spinal cord in the lower back. Treatment



depends upon the underlying cause of the tethering. If the only abnormality is a thickened, shortened filum, then limited surgical treatment may suffice.

Back Pain with Cancer History – Bone is the third most common site of metastases after the liver and the lungs, and approximately two-thirds of all osseous metastases occur in the spine. Approximately 60–70% of patients with systemic cancer will have spinal metastasis. Radiographic (x-ray) examination should be performed in cases of back pain when a patient has a cancer history, but without known active cancer or a tumor that tends to metastasize to the spine. This can make a diagnosis in many cases. This may occasionally allow for selection of bone scan in lieu of MRI in some cases. When radiographs do not answer the clinical question, then MRI may be appropriate after a consideration of conservative care.

"Neoplasms causing VCF (vertebral compression fractures) include 1) primary bone neoplasms, such as hemangioma or giant cell tumors, and tumor-like conditions causing bony and cellular remodeling, such as aneurysmal bone cysts, or Paget's disease (osteitis deformans); 2) primary malignant neoplasms including but not limited to multiple myeloma and lymphoma; and 3) metastatic neoplasms."²⁹

Most common spine metastasis involving primary metastasis originate from the following tumors in descending order: breast (21%), lung (19%), prostate (7.5%), renal (5%), gastrointestinal (4.5%), and thyroid (2.5%). While all tumors can seed to the spine, the cancers mentioned above metastasize to the spinal column early in the disease process.³⁵

Cauda Equina Syndrome

- Symptoms include severe back pain or sciatica along with one or more of the following:
 - Saddle anesthesia loss of sensation restricted to the area of the buttocks, perineum, and inner surfaces of the thighs (areas that would sit on a saddle)
 - Recent bladder/bowel dysfunction
 - o Achilles reflex absent on both sides
 - o Sexual dysfunction that can come on suddenly
 - o Absent anal reflex and bulbocavernosus reflex

MRI and Neurocutaneous Syndromes

- In NF-1, clinical evaluation appears to be more useful to detect complications than is screening imaging in asymptomatic patients. Imaging is indicated in evaluation of suspected tumors based on clinical evaluation and for follow-up of known intracranial and intraspinal I tumors.⁶⁷
- Conversely in NF-2, routine MR imaging screening is always indicated, given the high prevalence of CNS tumors, especially vestibular schwannomas. In patients with NF-2, routine screening brain/IAC imaging is indicated annually starting from age 10, if asymptomatic, or earlier with clinical signs/symptoms. Most individuals with NF2



eventually develop a spinal tumor, mostly commonly schwannomas, but meningioma and ependymomas are also seen. Spinal imaging at baseline and every 2 to 3 years is also advised with more frequent imaging, if warranted, based on sites of tumor involvement.⁶⁸

- In patients with tuberous sclerosis, brain MRI should be obtained every 1-3 years up until age 25 for surveillance for CNS abnormalities.⁶⁹
- In Von Hippel Lindau syndrome, imaging of the brain and spinal cord for hemangioblastomas is recommended every 2 years.⁷⁰
- In Sturge Weber Syndrome, brain MRI can rule out intracranial involvement only after age 1 and is recommended in patients < 1 year only if symptomatic.⁷¹

Drop Metastases⁷² – Drop metastases are intradural extramedullary spinal metastases that arise from intracranial lesions. Common examples of intracranial neoplasms that result in drop metastases include pineal tumors, ependymomas, medulloblastomas, germinomas, primitive neuroectodermal tumors (PNET), glioblastomas multiform, anaplastic astrocytomas, oligodendrogliomas and less commonly choroid plexus neoplasms and teratomas.

Leptomeningeal Carcinomatosis⁷³ – Leptomeningeal carcinomatosis is a complication of cancer in which cancerous cells spread to the membranes (meninges) that covers the brain and spinal cord. The most common solid tumors that involve the leptomeninges are breast, lung, melanoma, gastrointestinal, and primary central nervous system tumors.



REFERENCES:

1. Stolper K, Haug JC, Christensen CT, Samsey KM, April MD. Prevalence of thoracic spine lesions masquerading as cauda equina syndrome: yield of a novel magnetic resonance imaging protocol. *Intern Emerg Med*. Dec 2017;12(8):1259-1264. doi:10.1007/s11739-016-1565-9

2. Acharya AB, Fowler JB. Chaddock Reflex. StatPearls Publishing. Updated June 27, 2022. Accessed December 1, 2022. https://www.ncbi.nlm.nih.gov/books/NBK519555/

3. Evidence-Based Clinical Guidelines for Multidisciplinary Spine Care: Diagnosis and Treatment of Cervical Radiculopathy from Degenerative Disorders. North American Spine Society (NASS). Updated 2010. Accessed December 1, 2022.

https://www.spine.org/Portals/0/Assets/Downloads/ResearchClinicalCare/Guidelines/CervicalR adiculopathy.pdf

4. Albert TJ, Murrell SE. Surgical management of cervical radiculopathy. *J Am Acad Orthop Surg*. Nov-Dec 1999;7(6):368-76. doi:10.5435/00124635-199911000-00003

5. Moore KR, Tsuruda JS, Dailey AT. The value of MR neurography for evaluating extraspinal neuropathic leg pain: a pictorial essay. *AJNR Am J Neuroradiol*. Apr 2001;22(4):786-94.

6. Dydyk AM, Hameed S. Lumbosacral Plexopathy. StatPearls Publishing

Copyright © 2022, StatPearls Publishing LLC. Updated March 26, 2022. Accessed November 16, 2022. https://www.ncbi.nlm.nih.gov/books/NBK556030/

7. Allegri M, Montella S, Salici F, et al. Mechanisms of low back pain: a guide for diagnosis and therapy. *F1000Res*. 2016;5doi:10.12688/f1000research.8105.2

8. Ammendolia C, Chow N. Clinical outcomes for neurogenic claudication using a multimodal program for lumbar spinal stenosis: a retrospective study. *J Manipulative Physiol Ther*. Mar-Apr 2015;38(3):188-94. doi:10.1016/j.jmpt.2014.12.006

Jarvik JG, Gold LS, Comstock BA, et al. Association of early imaging for back pain with clinical outcomes in older adults. *Jama*. Mar 17 2015;313(11):1143-53. doi:10.1001/jama.2015.1871
 Last AR, Hulbert K. Chronic low back pain: evaluation and management. *Am Fam Physician*. Jun 15 2009;79(12):1067-74.

11. Qaseem A, Wilt TJ, McLean RM, et al. Noninvasive Treatments for Acute, Subacute, and Chronic Low Back Pain: A Clinical Practice Guideline From the American College of Physicians. *Ann Intern Med*. Apr 4 2017;166(7):514-530. doi:10.7326/m16-2367

12. Schneider MJ, Ammendolia C, Murphy DR, et al. Comparative Clinical Effectiveness of Nonsurgical Treatment Methods in Patients With Lumbar Spinal Stenosis: A Randomized Clinical Trial. *JAMA Netw Open*. Jan 4 2019;2(1):e186828. doi:10.1001/jamanetworkopen.2018.6828 13. American Academy of Family Physicians. Twenty things physicians and patients should question: Don't do imaging for low back pain within the first six weeks, unless red flags are present. Choosing Wisely Initiative ABIM Foundation. Updated 2021. Accessed December 1, 2022. https://www.choosingwisely.org/clinician-lists/american-academy-family-physicians-imaging-low-back-pain/

14. American College of Emergency Physicians. Five Things Physicians and Patients Should Question. Five More Things Physicians and Patients Should Question. Choosing Wisely Initiative



ABIM Foundation. Updated June 18, 2018. Accessed December 1, 2022.

https://www.choosingwisely.org/wp-content/uploads/2015/02/ACEP-Choosing-Wisely-List.pdf 15. North American Spine Society. Five things physicians and patients should question: Don't use electromyography (EMG) and nerve conduction studies (NCS) to determine the cause of axial lumbar, thoracic or cervical spine pain. Choosing Wisely Initiative ABIM Foundation. Updated 2019. Accessed December 1, 2022. https://www.choosingwisely.org/clinicianlists/nass-emg-nerve-conduction-studies-to-determine-cause-of-spine-pain/

16. American College of Radiology. ACR Appropriateness Criteria[®] Low Back Pain. American College of Radiology (ACR). Updated 2021. Accessed March 8, 2023.

https://acsearch.acr.org/docs/69483/Narrative/

17. American College of Radiology. ACR Appropriateness Criteria[®]Back Pain–Child. American College of Radiology (ACR). Updated 2016. Accessed December 1, 2022.

https://acsearch.acr.org/docs/3099011/Narrative/

18. Bernstein RM, Cozen H. Evaluation of back pain in children and adolescents. *Am Fam Physician*. Dec 1 2007;76(11):1669-76.

19. Feldman DS, Straight JJ, Badra MI, Mohaideen A, Madan SS. Evaluation of an algorithmic approach to pediatric back pain. *J Pediatr Orthop*. May-Jun 2006;26(3):353-7. doi:10.1097/01.bpo.0000214928.25809.f9

20. Rao D, Scuderi G, Scuderi C, Grewal R, Sandhu SJ. The Use of Imaging in Management of Patients with Low Back Pain. *J Clin Imaging Sci*. 2018;8:30. doi:10.4103/jcis.JCIS_16_18

21. Corona-Cedillo R, Saavedra-Navarrete MT, Espinoza-Garcia JJ, Mendoza-Aguilar AN, Ternovoy SK, Roldan-Valadez E. Imaging Assessment of the Postoperative Spine: An Updated Pictorial Review of Selected Complications. *Biomed Res Int*. 2021;2021:9940001. doi:10.1155/2021/9940001

22. Fisher BM, Cowles S, Matulich JR, Evanson BG, Vega D, Dissanaike S. Is magnetic resonance imaging in addition to a computed tomographic scan necessary to identify clinically significant cervical spine injuries in obtunded blunt trauma patients? *Am J Surg*. Dec 2013;206(6):987-93; discussion 993-4. doi:10.1016/j.amjsurg.2013.08.021

23. American College of Radiology. ACR Appropriateness Criteria[®] Suspected Spine Trauma American College of Radiology. Updated 2018. Accessed December 1, 2022.

https://acsearch.acr.org/docs/69359/Narrative/

24. Koivikko MP, Koskinen SK. MRI of cervical spine injuries complicating ankylosing spondylitis. *Skeletal Radiol*. Sep 2008;37(9):813-9. doi:10.1007/s00256-008-0484-x

25. Kobayashi A, Kobayashi T, Kato K, Higuchi H, Takagishi K. Diagnosis of radiographically occult lumbar spondylolysis in young athletes by magnetic resonance imaging. *Am J Sports Med*. Jan 2013;41(1):169-76. doi:10.1177/0363546512464946

26. Cohen E, Stuecker RD. Magnetic resonance imaging in diagnosis and follow-up of impending spondylolysis in children and adolescents: early treatment may prevent pars defects. *J Pediatr Orthop B*. Mar 2005;14(2):63-7. doi:10.1097/01202412-200503000-00001

27. Rush JK, Astur N, Scott S, Kelly DM, Sawyer JR, Warner WC, Jr. Use of magnetic resonance imaging in the evaluation of spondylolysis. *J Pediatr Orthop*. Apr-May 2015;35(3):271-5. doi:10.1097/bpo.00000000000244

28. Matesan M, Behnia F, Bermo M, Vesselle H. SPECT/CT bone scintigraphy to evaluate low back pain in young athletes: common and uncommon etiologies. *J Orthop Surg Res*. Jul 7 2016;11(1):76. doi:10.1186/s13018-016-0402-1

29. American College of Radiology. ACR Appropriateness Criteria[®] Management of Vertebral Compression Fractures. American College of Radiology. Updated 2022. Accessed December 1, 2022. https://acsearch.acr.org/docs/70545/Narrative/

30. McDonald MA, Kirsch CFE, Amin BY, et al. ACR Appropriateness Criteria([®]) Cervical Neck Pain or Cervical Radiculopathy. *J Am Coll Radiol*. May 2019;16(5s):S57-s76. doi:10.1016/j.jacr.2019.02.023

31. Roberts CC, Daffner RH, Weissman BN, et al. ACR appropriateness criteria on metastatic bone disease. *J Am Coll Radiol*. Jun 2010;7(6):400-9. doi:10.1016/j.jacr.2010.02.015

32. Kim YS, Han IH, Lee IS, Lee JS, Choi BK. Imaging findings of solitary spinal bony lesions and the differential diagnosis of benign and malignant lesions. *J Korean Neurosurg Soc*. 2012;52(2):126-132. doi:10.3340/jkns.2012.52.2.126

33. NCCN Clinical Practice Guidelines in Oncology (NCCN Guidelines): Central Nervous System Cancers Version 2.2022. National Comprehensive Cancer Network (NCCN). Updated September 29, 2022. Accessed January 23, 2023.

https://www.nccn.org/professionals/physician_gls/pdf/cns.pdf

34. Alexandru D, So W. Evaluation and management of vertebral compression fractures. *Perm J*. Fall 2012;16(4):46-51. doi:10.7812/tpp/12-037

35. Ziu E, Viswanathan VK, Mesfin FB. Spinal Metastasis. StatPearls Publishing. Updated August

22, 2022. Accessed December 1, 2022. https://www.ncbi.nlm.nih.gov/books/NBK441950/

36. American College of Radiology. ACR Appropriateness Criteria[®] Cervical Neck Pain or Cervical Radiculopathy. American College of Radiology. Updated 2018. Accessed December 1, 2022. https://acsearch.acr.org/docs/69426/Narrative/

37. Lener S, Hartmann S, Barbagallo GMV, Certo F, Thomé C, Tschugg A. Management of spinal infection: a review of the literature. *Acta Neurochir (Wien)*. Mar 2018;160(3):487-496. doi:10.1007/s00701-018-3467-2

38. American College of Radiology. ACR Appropriateness Criteria[®] Suspected Spine Infection. American College of Radiology (ACR). Updated 2021. Accessed December 1, 2022. https://acsearch.acr.org/docs/3148734/Narrative/

39. Bond A, Manian FA. Spinal Epidural Abscess: A Review with Special Emphasis on Earlier Diagnosis. *Biomed Res Int*. 2016;2016:1614328. doi:10.1155/2016/1614328

40. Berbari EF, Kanj SS, Kowalski TJ, et al. 2015 Infectious Diseases Society of America (IDSA) Clinical Practice Guidelines for the Diagnosis and Treatment of Native Vertebral Osteomyelitis in Adults. *Clin Infect Dis*. Sep 15 2015;61(6):e26-46. doi:10.1093/cid/civ482

41. Düz B, Gocmen S, Secer HI, Basal S, Gönül E. Tethered cord syndrome in adulthood. *J Spinal Cord Med*. 2008;31(3):272-8. doi:10.1080/10790268.2008.11760722

42. Milhorat TH, Bolognese PA, Nishikawa M, et al. Association of Chiari malformation type I and tethered cord syndrome: preliminary results of sectioning filum terminale. *Surg Neurol*. Jul 2009;72(1):20-35. doi:10.1016/j.surneu.2009.03.008



43. Zalatimo O. Tethered Spinal Cord Syndrome. American Association of Neurological Surgeons (AANS). Accessed December 1, 2022. https://www.aans.org/Patients/Neurosurgical-Conditions-and-Treatments/Tethered-Spinal-Cord-Syndrome

44. Kim SM, Chang HK, Lee MJ, et al. Spinal dysraphism with anorectal malformation: lumbosacral magnetic resonance imaging evaluation of 120 patients. *J Pediatr Surg*. Apr 2010;45(4):769-76. doi:10.1016/j.jpedsurg.2009.10.094

45. Morimoto K, Takemoto O, Wakayama A. Tethered cord associated with anorectal malformation. *Pediatr Neurosurg*. Feb 2003;38(2):79-82. doi:10.1159/000068048

46. D'Alessandro DM. Does This Sacral Dimple Need to be Evaluated? PediatricEducation.org[™]. Updated July 20, 2009. Accessed November 19, 2022.

https://pediatriceducation.org/2009/07/20/does-this-sacral-dimple-need-to-be-evaluated/ 47. Zywicke HA, Rozzelle CJ. Sacral dimples. *Pediatr Rev*. Mar 2011;32(3):109-13; quiz 114, 151. doi:10.1542/pir.32-3-109

48. American College of Radiology. ACR Appropriateness Criteria[®] Headache. American College of Radiology. Updated 2022. Accessed January 23, 2023.

https://acsearch.acr.org/docs/69482/Narrative/

49. American College of Radiology. ACR Appropriateness Criteria[®] Headache-Child. American College of Radiology. Updated 2017. Accessed December 1, 2022.

https://acsearch.acr.org/docs/69439/Narrative/

50. Strahle J, Smith BW, Martinez M, et al. The association between Chiari malformation Type I, spinal syrinx, and scoliosis. *J Neurosurg Pediatr*. Jun 2015;15(6):607-11.

doi:10.3171/2014.11.Peds14135

51. Juvenile Scoliosis. Scoliosis Research Society (SRS). Accessed December 1, 2022. https://www.srs.org/professionals/online-education-and-resources/conditions-and-treatments/juvenile-scoliosis

52. American College of Radiology. ACR Appropriateness Criteria[®] Scoliosis-Child. American College of Radiology. Updated 2018. Accessed December 1, 2022.

https://acsearch.acr.org/docs/3101564/Narrative/

53. Trenga AP, Singla A, Feger MA, Abel MF. Patterns of congenital bony spinal deformity and associated neural anomalies on X-ray and magnetic resonance imaging. *J Child Orthop*. Aug 2016;10(4):343-52. doi:10.1007/s11832-016-0752-6

54. Ozturk C, Karadereler S, Ornek I, Enercan M, Ganiyusufoglu K, Hamzaoglu A. The role of routine magnetic resonance imaging in the preoperative evaluation of adolescent idiopathic scoliosis. *Int Orthop*. Apr 2010;34(4):543-6. doi:10.1007/s00264-009-0817-y

55. Strahle J, Muraszko KM, Kapurch J, Bapuraj JR, Garton HJ, Maher CO. Chiari malformation Type I and syrinx in children undergoing magnetic resonance imaging. *J Neurosurg Pediatr*. Aug 2011;8(2):205-13. doi:10.3171/2011.5.Peds1121

56. Radic JAE, Cochrane DD. Choosing Wisely Canada: Pediatric Neurosurgery
Recommendations. *Paediatr Child Health*. Sep 2018;23(6):383-387. doi:10.1093/pch/pxy012
57. Hertzler DA, 2nd, DePowell JJ, Stevenson CB, Mangano FT. Tethered cord syndrome: a
review of the literature from embryology to adult presentation. *Neurosurg Focus*. Jul
2010;29(1):E1. doi:10.3171/2010.3.Focus1079



58. Shah LM, Salzman KL. Imaging of spinal metastatic disease. Int J Surg Oncol.

2011;2011:769753. doi:10.1155/2011/769753

59. American College of Radiology. ACR Appropriateness Criteria[®] Low Back Pain. American College of Radiology (ACR). Updated 2021. Accessed January 29, 2023.

https://acsearch.acr.org/docs/69483/Narrative/

60. Pirker W, Katzenschlager R. Gait disorders in adults and the elderly : A clinical guide. *Wien Klin Wochenschr*. Feb 2017;129(3-4):81-95. doi:10.1007/s00508-016-1096-4

61. Chhetri SK, Gow D, Shaunak S, Varma A. Clinical assessment of the sensory ataxias; diagnostic algorithm with illustrative cases. *Pract Neurol*. Aug 2014;14(4):242-51. doi:10.1136/practneurol-2013-000764

62. Foster H, Drummond P, Jandial S, Clinch J, Wood M, Driscoll S. Evaluation of gait disorders in children. BMJ Best Practice. Updated February 23, 2021. Accessed January 23, 2023. https://bestpractice.bmj.com/topics/en-us/709

63. Marshall FJ. Approach to the elderly patient with gait disturbance. *Neurol Clin Pract*. Jun 2012;2(2):103-111. doi:10.1212/CPJ.0b013e31825a7823

64. Standford Medicine. Gait Abnormalities. Stanford University. Accessed January 23, 2023. https://stanfordmedicine25.stanford.edu/the25/gait.html

65. Haynes KB, Wimberly RL, VanPelt JM, Jo CH, Riccio AI, Delgado MR. Toe Walking: A Neurological Perspective After Referral From Pediatric Orthopaedic Surgeons. *J Pediatr Orthop*. Mar 2018;38(3):152-156. doi:10.1097/bpo.00000000001115

66. Dias M, Partington M. Congenital Brain and Spinal Cord Malformations and Their Associated Cutaneous Markers. *Pediatrics*. Oct 2015;136(4):e1105-19. doi:10.1542/peds.2015-2854

67. Borofsky S, Levy LM. Neurofibromatosis: types 1 and 2. *AJNR Am J Neuroradiol*. Dec 2013;34(12):2250-1. doi:10.3174/ajnr.A3534

68. Evans DGR, Salvador H, Chang VY, et al. Cancer and Central Nervous System Tumor Surveillance in Pediatric Neurofibromatosis 2 and Related Disorders. *Clin Cancer Res.* Jun 15 2017;23(12):e54-e61. doi:10.1158/1078-0432.Ccr-17-0590

69. Krueger DA, Northrup H. Tuberous sclerosis complex surveillance and management: recommendations of the 2012 International Tuberous Sclerosis Complex Consensus Conference. *Pediatr Neurol*. Oct 2013;49(4):255-65. doi:10.1016/j.pediatrneurol.2013.08.002

70. Varshney N, Kebede AA, Owusu-Dapaah H, Lather J, Kaushik M, Bhullar JS. A Review of Von Hippel-Lindau Syndrome. *J Kidney Cancer VHL*. 2017;4(3):20-29. doi:10.15586/jkcvhl.2017.88 71. Comi AM. Presentation, diagnosis, pathophysiology, and treatment of the neurological features of Sturge-Weber syndrome. *Neurologist*. Jul 2011;17(4):179-84.

doi:10.1097/NRL.0b013e318220c5b6

72. Ahmed A. MRI features of disseminated 'drop metastases'. *S Afr Med J*. Jul 2008;98(7):522-3.

73. Batool A, Kasi A. Leptomeningeal Carcinomatosis. StatPearls Publishing

Copyright © 2022, StatPearls Publishing LLC. Updated April 5, 2022. Accessed December 1, 2022. https://www.ncbi.nlm.nih.gov/books/NBK499862/



POLICY HISTORY

Date	Summary
May 2023	Updated references
	 Updated background section
	Clarified pathological reflexes
	 Added "Further evaluation of indeterminate or questionable
	findings on prior imaging":
	Clarified cerebellar ataxia in gait table
	 Removed "radicular pain" and "malaise" from Isolated Back Pain in the Pediatric population: Red flags
	 General Information moved to beginning of guideline with added statement on clinical indications not addressed in this guideline
	 Added statement regarding further evaluation of indeterminate
	findings on prior imaging
	Removed Additional Resources
March 2022	Added
	 Combination request for overlapping body part statement
	 Clarified muscle weakness not related to plexopathy or peripheral neuropathy
	 Clarified bowel and bladder dysfunction – not related to an
	inherent bowel or bladder problem
	Descriptions for tethered cord
	Background section of Drop Metastases
	Background section of Leptomeningeal Carcinomatosis
	Clarified toe walking in pediatric patient
	Added section on neuroinflammatory conditions
	Removed
	 Removed from combination section syrinx and syringomyelia and added subsection for cervical and thoracic spine section
	 Removed pediatric back pain from the total spine combination section



Reviewed / Approved by NIA Clinical Guideline Committee

Disclaimer: National Imaging Associates, Inc. (NIA) authorization policies do not constitute medical advice and are not intended to govern or otherwise influence the practice of medicine. These policies are not meant to supplant your normal procedures, evaluation, diagnosis, treatment and/or care plans for your patients. Your professional judgement must be exercised and followed in all respects with regard to the treatment and care of your patients. These policies apply to all Evolent Health LLC subsidiaries including, but not limited to, National Imaging Associates ("NIA"). The policies constitute only the reimbursement and coverage guidelines of NIA. Coverage for services varies for individual members in accordance with the terms and conditions of applicable Certificates of Coverage, Summary Plan Descriptions, or contracts with governing regulatory agencies. NIA reserves the right to review and update the guidelines at its sole discretion. Notice of such changes, if necessary, shall be provided in accordance with the terms and conditions of provider agreements and any applicable laws or regulations.





*National Imaging Associates, Inc.	
Clinical guidelines	Original Date: May 2008
SPINAL CANAL MRA/MRV	
CPT Codes: 72159	Last Revised Date: May 2023
Guideline Number: NIA_CG_046	Implementation Date: January 2024

GENERAL INFORMATION

- It is an expectation that all patients receive care/services from a licensed clinician. All appropriate supporting documentation, including recent pertinent office visit notes, laboratory data, and results of any special testing must be provided. If applicable: All prior relevant imaging results and the reason that alternative imaging cannot be performed must be included in the documentation submitted.
- Where a specific clinical indication is not directly addressed in this guideline, medical necessity determination will be made based on widely accepted standard of care criteria. These criteria are supported by evidence-based or peer-reviewed sources such as medical literature, societal guidelines and state/national recommendations.

INDICATIONS FOR SPINAL CANAL MAGNETIC RESONANCE ANGIOGRAPHY (MRA)

- For the evaluation of spinal arteriovenous malformation (AVM)¹⁻⁵
- Myelopathy when the suspected etiology is a compromise of blood flow or drainage to the spinal cord^{6, 7}
- For the evaluation of a known cervical spine fracture, disc herniation, infection, or venous thrombosis where there is concern for vascular pathology (compression or thrombosis) compromising spinal cord blood flow or venous drainage^{6, 7}
- For the evaluation of known or suspected vertebral artery injury when there is also concern for vascular compromise to the spinal canal and its contents (otherwise neck MRA or CTA is sufficient to evaluate vertebral artery injury)^{8,9}
- Preoperative evaluation (e.g., localization of the spinal arteries prior to complex spinal surgery, aortic aneurysm repair, or characterization of suspected vascular lesion of the spinal canal and its contents)¹⁰⁻¹²
- A follow-up study may be needed to help evaluate a patient's progress after treatment, procedure, intervention, or surgery. Documentation requires a medical reason that clearly indicates why additional imaging is needed for the type and area(s) requested.²

Other Indications

Page **1** of **7** Spinal Canal MRA_MRV Further evaluation of indeterminate findings on prior imaging (unless follow up is otherwise specified within the guideline):

- For initial evaluation of an inconclusive finding on a prior imaging report that requires further clarification
- One follow-up exam of a prior indeterminate MR/CT finding to ensure no suspicious interval change has occurred. (No further surveillance unless specified as highly suspicious or change was found on last follow-up exam.)

BACKGROUND

Application of spinal magnetic resonance angiography (MRA) allows for more effective and noninvasive screening for vascular lesions than magnetic resonance imaging (MRI) alone. It may improve characterization of normal and abnormal intradural vessels while maintaining good spatial resolution. Spinal MRA may be used for the evaluation of spinal arteriovenous malformations, as well as injuries to blood vessels supplying the spine and cord.

OVERVIEW

Spinal MR Angiography/MR Venography¹³ - Typically, contrast-enhanced 3D time of flight techniques and contrast-enhanced CT angiography (CTA) are used for evaluation of the spinal arteries, veins, and related pathology as a non-invasive alternative to the gold standard catheter angiography. The detection rate of the Adamkiewicz artery (AKA) by MRA is in the range of 69-100%, but with modern equipment both MRA and CTA detection rates should approach 100%.¹¹ Magnetic resonance angiography is well suited to patients who cannot receive iodinated contrast and undergo CTA. CTA has the advantage over MRA of providing greater spatial resolution, can image the entire spine during one contrast bolus, and provides for a faster exam time that is less prone to motion artifact. MRA is limited by a finite field of view, typically ≤ 50 cm.¹¹ MRI has the advantage over CT of detecting areas of ischemia via diffusion weighted imaging. Mathur et al showed a 100% sensitivity in detecting recurrent spinal arteriovenous fistulas post-treatment.²

Spinal Arteriovenous Malformations (AVMs) – Spinal cord arteriovenous malformations are comprised of snarled tangles of arteries and veins that affect the spinal cord. They are fed by spinal cord arteries and drained by spinal cord veins. Spinal dural arteriovenous (AV) fistulas are the most encountered vascular malformation of the spinal cord and are a treatable cause of progressive paraparesis. Magnetic resonance angiography (MRA) can record the pattern and velocity of blood flow through vascular lesions as well as the flow of cerebrospinal fluid throughout the spinal cord. MRA can define the vascular malformation and may assist in determining treatment.⁵

Spinal Arteries/Veins - Vascular malformations, trauma, disc herniations, neoplasms, and coagulopathies or infection causing thrombosis can compromise the spinal cord blood supply



and drainage. The spinal cord arterial supply is derived from the anterior spinal artery, posterolateral spinal artery, and the arteria radicularis magna or artery of Adamkiewicz (AKA). The anterior spinal artery supplies the anterior two-thirds of the cord and arises from the vertebral arteries. It receives contributions from the ascending cervical artery, the inferior thyroid artery, the intercostal arteries, the lumbar artery, the iliolumbar artery, lateral sacral arteries, and the AKA. The AKA arises on the left side of the aorta between the T8 and L1 segments, to anastomose with the anterior spinal artery and supply the lower two-thirds of the spinal cord. Two posterolateral spinal arteries arise from the posteroinferior cerebellar arteries and supply the posterior third (posterior columns, posterior roots, and dorsal horns) of the spinal cord. The spinal venous system is divided into intrinsic and extrinsic veins differentiated by their location within the spinal canal or extrinsic to the canal, respectively. They drain into the radiculomedullary veins, subsequently to paravertebral and intervertebral plexuses, then to the segmental veins that eventually drain into the ascending lumbar veins, azygos system, and pelvic venous plexuses.⁶



REFERENCES

1. Amarouche M, Hart JL, Siddiqui A, Hampton T, Walsh DC. Time-resolved contrast-enhanced MR angiography of spinal vascular malformations. *AJNR Am J Neuroradiol*. Feb 2015;36(2):417-22. doi:10.3174/ajnr.A4164

2. Mathur S, Symons SP, Huynh TJ, Marotta TR, Aviv RI, Bharatha A. First-Pass Contrast-Enhanced MR Angiography in Evaluation of Treated Spinal Arteriovenous Fistulas: Is Catheter Angiography Necessary? *AJNR Am J Neuroradiol*. Jan 2017;38(1):200-205. doi:10.3174/ajnr.A4971

3. Saindane AM, Boddu SR, Tong FC, Dehkharghani S, Dion JE. Contrast-enhanced timeresolved MRA for pre-angiographic evaluation of suspected spinal dural arterial venous fistulas. *J Neurointerv Surg*. Feb 2015;7(2):135-40. doi:10.1136/neurintsurg-2013-010981

4. Shin JH, Choi Y, Park B, et al. Diagnostic accuracy and efficiency of combined acquisition of low-dose time-resolved and single-phase high-resolution contrast-enhanced magnetic resonance angiography in a single session for pre-angiographic evaluation of spinal vascular disease. *PLoS One*. 2019;14(3):e0214289. doi:10.1371/journal.pone.0214289

5. National Institute of Neurological Disorders and Stroke. Arteriovenous Malformations and Other Vascular Lesions of the Central Nervous System Fact Sheet. National Institutes of Health (NIH). Updated July 25, 2022. Accessed January 29, 2023.

https://www.ninds.nih.gov/Disorders/Patient-Caregiver-Education/Fact-Sheets/Arteriovenous-Malformation-Fact-Sheet

6. Vargas MI, Gariani J, Sztajzel R, et al. Spinal cord ischemia: practical imaging tips, pearls, and pitfalls. *AJNR Am J Neuroradiol*. May 2015;36(5):825-30. doi:10.3174/ajnr.A4118

7. American College of Radiology. ACR Appropriateness Criteria[®] Myelopathy. American College of Radiology (ACR). Updated 2020. Accessed January 29, 2023.

https://acsearch.acr.org/docs/69484/Narrative/

8. Goldberg AL, Kershah SM. Advances in imaging of vertebral and spinal cord injury. *J Spinal Cord Med*. 2010;33(2):105-16. doi:10.1080/10790268.2010.11689685

9. Montalvo M, Bayer A, Azher I, Knopf L, Yaghi S. Spinal Cord Infarction Because of Spontaneous Vertebral Artery Dissection. *Stroke*. Nov 2018;49(11):e314-e317. doi:10.1161/strokeaha.118.022333

Vargas MI, Nguyen D, Viallon M, et al. Dynamic MR angiography (MRA) of spinal vascular diseases at 3T. *Eur Radiol*. Oct 2010;20(10):2491-5. doi:10.1007/s00330-010-1815-6
 Backes WH, Nijenhuis RJ. Advances in spinal cord MR angiography. *AJNR Am J Neuroradiol*. Apr 2008;29(4):619-31. doi:10.3174/ajnr.A0910

12. Mordasini P, El-Koussy M, Schmidli J, et al. Preoperative mapping of arterial spinal supply using 3.0-T MR angiography with an intravasal contrast medium and high-spatial-resolution steady-state. *Eur J Radiol.* May 2012;81(5):979-84. doi:10.1016/j.ejrad.2011.02.025

13. American College of Radiology (ACR), American Society of Neuroradiology (ASNR), Society of Computed Body Tomography and Magnetic Resonance (SCBT-MR), Society for Skeletal Radiology (SSR). ACR–ASNR–SCBT-MR–SSR Practice Parameter for the Performance of Magnetic Resonance Imaging (MRI) of the Adult Spine. American College of Radiology. Updated 2018.



Accessed January 29, 2023. https://www.acr.org/-/media/ACR/Files/Practice-Parameters/mr-adult-spine.pdf



POLICY HISTORY

Date	Summary
May 2023	Updated references
	 General Information moved to beginning of guideline with added statement on clinical indications not addressed in this guideline Added statement regarding further evaluation of indeterminate findings on prior imaging
May 2022	Updated references

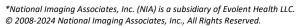



Reviewed / Approved by NIA Clinical Guideline Committee

Disclaimer: National Imaging Associates, Inc. (NIA) authorization policies do not constitute medical advice and are not intended to govern or otherwise influence the practice of medicine. These policies are not meant to supplant your normal procedures, evaluation, diagnosis, treatment and/or care plans for your patients. Your professional judgement must be exercised and followed in all respects with regard to the treatment and care of your patients. These policies apply to all Evolent Health LLC subsidiaries including, but not limited to, National Imaging Associates ("NIA"). The policies constitute only the reimbursement and coverage guidelines of NIA. Coverage for services varies for individual members in accordance with the terms and conditions of applicable Certificates of Coverage, Summary Plan Descriptions, or contracts with governing regulatory agencies. NIA reserves the right to review and update the guidelines at its sole discretion. Notice of such changes, if necessary, shall be provided in accordance with the terms and conditions of provider agreements and any applicable laws or regulations.





*National Imaging Associates, Inc.	
Clinical guidelines	Original Date: July 2008
PELVIS CTA (Angiography)	
CPT Codes: 72191	Last Revised Date: March 2023
Guideline Number: NIA_CG_038	Implementation Date: January 2024

GENERAL INFORMATION

- It is an expectation that all patients receive care/services from a licensed clinician. All
 appropriate supporting documentation, including recent pertinent office visit notes, laboratory
 data, and results of any special testing must be provided. If applicable: All prior relevant imaging
 results and the reason that alternative imaging cannot be performed must be included in the
 documentation submitted.
- Where a specific clinical indication is not directly addressed in this guideline, medical necessity
 determination will be made based on widely accepted standard of care criteria. These criteria
 are supported by evidence-based or peer-reviewed sources such as medical literature, societal
 guidelines and state/national recommendations.

INDICATIONS FOR PELVIS CT Angiography / CT Venography (CTA/CTV)

IMPORTANT NOTE

When vascular imaging of the aorta and both legs, i.e., CTA aortogram and runoff is desired (sometimes incorrectly requested as Abd/Pelvis CTA & Lower Extremity CTA Runoff), only one authorization request is required, using CPT Code 75635 Abdominal Arteries CTA. This study provides for imaging of the abdomen, pelvis, and both legs. The CPT code description is CTA aorto-iliofemoral runoff; abdominal aorta and bilateral ilio-femoral lower extremity runoff.

When separate requests for CTA abdomen and CTA Pelvis are encountered for processes involving both the abdomen and pelvis (but do NOT need to include legs/runoff), they need to be resubmitted as a single Abdomen/Pelvis CTA, using CPT Code 74174 (to avoid unbundling). Otherwise, the exam should be limited to the appropriate area (i.e., Abdomen OR Pelvis) that includes the area of concern.

Evaluation of known or suspected pelvic vascular disease

Abdominal Aortic Aneurysm (AAA) (needs to be resubmitted as CTA Abdomen and Pelvis unless there is a specific finding limited to the pelvis)

Page **1** of **8** Pelvis CTA (Angiography)

Other vascular abnormalities seen on prior imaging studies limited to the pelvis:

- Initial evaluation of inconclusive vascular findings on prior imaging
- Follow-up of known visceral vascular conditions in the pelvis (such as aneurysm, dissection, compression syndromes, arteriovenous malformations (AVMs), fistulas, intramural hematoma, and vasculitis)
- Vascular invasion or displacement by tumor (conventional CT or MRI also appropriate)¹
- For known iliac vascular disease, e.g., aneurysm, dissection, arteriovenous malformations (AVMs), and fistulas, intramural hematoma, and vasculitis²⁻⁴ when ultrasound is inconclusive (See background for ultrasound screening intervals). CTA/MRA rather than CT/MRI is needed for non-aortic disease when ultrasound is inconclusive.⁵
- Suspected complications of known aneurysm as evidenced by clinical findings such as new onset of pelvic pain

Vascular ischemia or hemorrhage needs to be resubmitted as CTA Abdomen and Pelvis unless there is a specific finding limited to the pelvis)

For patients at increased risk for vascular abnormalities (CTA or MRA): (needs to be resubmitted as CTA Abdomen and Pelvis unless there is a specific finding limited to the pelvis)

Venous

- For evaluation of suspected pelvic vascular disease or pelvic congestive syndrome when findings on ultrasound are indeterminate (MR or CT venography (CTV) may be used as the initial study for pelvic thrombosis or thrombophlebitis)^{6, 7}
- For unexplained lower extremity edema (typically unilateral or asymmetric) with negative or inconclusive ultrasound⁸
- For evaluation of venous thrombosis in the inferior vena cava⁹
- Venous thrombosis if previous studies have not resulted in a clear diagnosis¹⁰
- Vascular invasion or displacement by tumor (Conventional CT or MRI also appropriate)^{1,}
- For suspected May-Thurner Syndrome (iliac vein compression syndrome) (can include abdomen CTA)^{12, 13}

Other vascular indications

• For evaluation of erectile dysfunction when a vascular cause is suspected and Doppler ultrasound is inconclusive¹⁴

Other Indications

Further evaluation of indeterminate findings on prior imaging (unless follow up is otherwise specified within the guideline):



- For initial evaluation of an inconclusive finding on a prior imaging report that requires further clarification
- One follow-up exam of a prior indeterminate MR/CT finding to ensure no suspicious interval change has occurred. (No further surveillance unless specified as highly suspicious or change was found on last follow-up exam)

Pre-operative evaluation^{15, 16}

- Evaluation of interventional vascular procedures prior to endovascular aneurysm repair (EVAR), or for luminal patency versus restenosis due to conditions such as atherosclerosis, thromboembolism, and intimal hyperplasia
- Imaging of the deep inferior epigastric arteries for surgical planning (breast reconstruction surgery), if abdomen CTA is also needed, resubmit as abdomen and pelvis CTA¹⁶
- Prior to uterine artery embolization for fibroids (MRA preferred)¹⁷
- Prior to solid organ transplantation when vascular anatomy is needed

Post-operative or post-procedural evaluation

- Evaluation of post-operative complications of renal transplant allograft¹⁸
- Evaluation of endovascular/interventional vascular procedures for luminal patency versus restenosis due to conditions such as atherosclerosis, thromboembolism, and intimal hyperplasia
- Evaluation of post-operative complications, e.g., pseudoaneurysms related to surgical bypass grafts, vascular stents, and stent-grafts in the pelvis
- Follow-up for post-endovascular repair (EVAR) or open repair of abdominal aortic aneurysm (AAA)⁵ or abdominal extent of iliac artery aneurysms. CT preferred unless MRA/CTA is needed for procedural planning or to evaluate complex anatomy.(Needs to be resubmitted as CTA Abdomen and Pelvis unless there is a specific finding limited to the pelvis)

When Pelvis CTA is requested in combination with Chest CTA, the Pelvis CTA needs to be resubmitted as an Abdomen/Pelvis CTA (see Abdomen/Pelvis CTA Guidelines for approvable combo indications)

BACKGROUND

Computed tomographic angiography (CTA) is used in the evaluation of many conditions affecting the veins and arteries of the pelvis or lower extremities. It is not appropriate as a screening tool for asymptomatic patients without a previous diagnosis.

OVERVIEW

Page **3** of **8** Pelvis CTA (Angiography)



CT/MRI and acute hemorrhage: MRI is not indicated. MRA/MRV is rarely indicated for evaluation of intraperitoneal or retroperitoneal hemorrhage, particularly in the acute setting.

CT is the study of choice due to its availability, speed of the study and less susceptibility to artifact from patient motion. Advances in technology have allowed conventional CT to not just detect hematomas but to also identify the source of acute vascular extravasation. In special cases, finer vascular detail to assess the specific vessel responsible for hemorrhage may require the use of CTA. CTA in diagnosis of lower gastrointestinal bleeding is such an example.¹⁹ MRA/MRV can be utilized in non-acute situations to assess vascular structure involved in atherosclerotic disease and its complications, such as vasculitis, venous thrombosis, vascular congestion, or tumor invasion. Although some of these conditions may be associated with hemorrhage, bleeding is usually not the primary reason why MRI/MRA/MRV is selected for the evaluation. A special condition where MRI may be superior to CT for evaluating hemorrhage is to detect an underlying neoplasm as the cause of bleeding.²⁰

Follow-up of asymptomatic, incidentally detected iliac artery aneurysms: The definition of an iliac artery aneurysm (IAA) is dilatation to more than 1.5 times its normal diameter; in general, a common iliac artery \geq 18 mm in men and \geq 15 mm in women; an internal iliac artery (IIA) > 8 mm is considered aneurysmal.

Iliac aneurysm ultrasound screening intervals:

- Aneurysm size 2.0 2.9 cm, every 3 years
- Aneurysm size 3.0-3.4 cm, annually
- Aneurysm size > 3.5 cm, every 6 months⁵

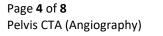

REFERENCES

1. Čertík B, Třeška V, Moláček J, Šulc R. How to proceed in the case of a tumour thrombus in the inferior vena cava with renal cell carcinoma. *Cor et Vasa*. 2015/04/01/ 2015;57(2):e95-e100. doi:https://doi.org/10.1016/j.crvasa.2015.02.015

2. Thakur V, Inampudi P, Pena CS. Imaging of mesenteric ischemia. *Applied Radiol* 2018;47(2):13-18.

3. Harvin HJ, Verma N, Nikolaidis P, et al. ACR Appropriateness Criteria([®]) Renovascular Hypertension. *J Am Coll Radiol*. Nov 2017;14(11s):S540-s549. doi:10.1016/j.jacr.2017.08.040

4. American College of Radiology. ACR Appropriateness Criteria[®] Noncerebral Vasculitis. American College of Radiology (ACR). Updated 2021. Accessed November 20, 2022. https://acsearch.acr.org/docs/3158180/Narrative/

5. Wanhainen A, Verzini F, Van Herzeele I, et al. Editor's Choice - European Society for Vascular Surgery (ESVS) 2019 Clinical Practice Guidelines on the Management of Abdominal Aorto-iliac Artery Aneurysms. *Eur J Vasc Endovasc Surg*. Jan 2019;57(1):8-93. doi:10.1016/j.ejvs.2018.09.020

6. Bookwalter CA, VanBuren WM, Neisen MJ, Bjarnason H. Imaging Appearance and Nonsurgical Management of Pelvic Venous Congestion Syndrome. *Radiographics*. Mar-Apr 2019;39(2):596-608. doi:10.1148/rg.2019180159

7. Knuttinen MG, Xie K, Jani A, Palumbo A, Carrillo T, Mar W. Pelvic venous insufficiency: imaging diagnosis, treatment approaches, and therapeutic issues. *AJR Am J Roentgenol*. Feb 2015;204(2):448-58. doi:10.2214/ajr.14.12709

8. Hoshino Y, Machida M, Shimano Si, et al. Unilateral Leg Swelling: Differential Diagnostic Issue Other than Deep Vein Thrombosis. *Journal of General and Family Medicine*. 2016;17(4):311-314.

 Aw-Zoretic J, Collins JD. Considerations for Imaging the Inferior Vena Cava (IVC) with/without IVC Filters. *Semin Intervent Radiol*. Jun 2016;33(2):109-21. doi:10.1055/s-0036-1583207
 Hanley M, Steigner ML, Ahmed O, et al. ACR Appropriateness Criteria([®]) Suspected Lower Extremity Deep Vein Thrombosis. *J Am Coll Radiol*. Nov 2018;15(11s):S413-s417. doi:10.1016/j.jacr.2018.09.028

11. Smillie RP, Shetty M, Boyer AC, Madrazo B, Jafri SZ. Imaging Evaluation of the Inferior Vena Cava. *RadioGraphics*. 2015/03/01 2015;35(2):578-592. doi:10.1148/rg.352140136

12. Shammas NW, Jones-Miller S, Kovach T, et al. Predicting Significant Iliac Vein Compression Using a Probability Scoring System Derived From Minimal Luminal Area on Computed Tomography Angiography in Patients 65 Years of Age or Younger. *J Invasive Cardiol*. Jan 2021;33(1):E16-e18.

13. Kalu S, Shah P, Natarajan A, Nwankwo N, Mustafa U, Hussain N. May-thurner syndrome: a case report and review of the literature. *Case Rep Vasc Med*. 2013;2013:740182. doi:10.1155/2013/740182

14. Shindel AW, Brandt WO, Bochinski D, Bella AJ, Leu TF. Medical and Surgical Therapy of Erectile Dysfunction. In: Feingold KR, Anawalt B, Boyce A, et al, eds. *Endotext*. MDText.com, Inc. Copyright © 2000-2021, MDText.com, Inc.; 2000.



15. American College of Radiology. ACR Appropriateness Criteria[®] Abdominal Aortic Aneurysm: Interventional Planning and Follow-up. American College of Radiology. Updated 2017. Accessed November 16, 2022. https://acsearch.acr.org/docs/70548/Narrative/

16. American College of Radiology. ACR Appropriateness Criteria[®] Imaging of Deep Inferior Epigastric Arteries for Surgical Planning (Breast Reconstruction Surgery). American College of Radiology. Updated 2022. Accessed November 16, 2022.

https://acsearch.acr.org/docs/3101591/Narrative/

17. Maciel C, Tang YZ, Sahdev A, Madureira AM, Vilares Morgado P. Preprocedural MRI and MRA in planning fibroid embolization. *Diagn Interv Radiol*. Mar-Apr 2017;23(2):163-171. doi:10.5152/dir.2016.16623

18. Bultman EM, Klaers J, Johnson KM, et al. Non-contrast enhanced 3D SSFP MRA of the renal allograft vasculature: a comparison between radial linear combination and Cartesian inflow-weighted acquisitions. *Magn Reson Imaging*. Feb 2014;32(2):190-5.

doi:10.1016/j.mri.2013.10.004

19. Clerc D, Grass F, Schäfer M, Denys A, Demartines N, Hübner M. Lower gastrointestinal bleeding-Computed Tomographic Angiography, Colonoscopy or both? *World J Emerg Surg*. 2017;12:1. doi:10.1186/s13017-016-0112-3

20. Abe T, Kai M, Miyoshi O, Nagaie T. Idiopathic Retroperitoneal Hematoma. *Case Rep Gastroenterol*. Sep 11 2010;4(3):318-322. doi:10.1159/000320590

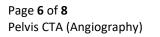



POLICY HISTORY

Date	Summary
March 2023	 Redirected vascular requests for abdomen alone or pelvis imaging alone to resubmit as abdomen and pelvis CTA required unless condition limited to pelvis Other vascular abnormalities: clarified indication for non-aortic vascular conditions Transplant: added section General Information moved to beginning of guideline with added statement on clinical indications not addressed in this guideline Added statement regarding further evaluation of indeterminate findings on prior imaging Aligned sections across body imaging guidelines
April 2022	Removed follow-up intervals for EVAR and AAA since Abdomen
	Pelvis CTA is usually appropriate study



Reviewed / Approved by NIA Clinical Guideline Committee

Disclaimer: National Imaging Associates, Inc. (NIA) authorization policies do not constitute medical advice and are not intended to govern or otherwise influence the practice of medicine. These policies are not meant to supplant your normal procedures, evaluation, diagnosis, treatment and/or care plans for your patients. Your professional judgement must be exercised and followed in all respects with regard to the treatment and care of your patients. These policies apply to all Evolent Health LLC subsidiaries including, but not limited to, National Imaging Associates ("NIA"). The policies constitute only the reimbursement and coverage guidelines of NIA. Coverage for services varies for individual members in accordance with the terms and conditions of applicable Certificates of Coverage, Summary Plan Descriptions, or contracts with governing regulatory agencies. NIA reserves the right to review and update the guidelines at its sole discretion. Notice of such changes, if necessary, shall be provided in accordance with the terms and conditions of provider agreements and any applicable laws or regulations.





*National Imaging Associates, Inc.	
Clinical guideline	Original Date: September 1997
PELVIS CT	
CPT Codes: 72192, 72193, 72194	Last Revised Date: March 2023
Guideline Number: NIA_CG_036	Implementation Date: January 2024

GENERAL INFORMATION

- It is an expectation that all patients receive care/services from a licensed clinician. All
 appropriate supporting documentation, including recent pertinent office visit notes, laboratory
 data, and results of any special testing must be provided. If applicable: All prior relevant imaging
 results and the reason that alternative imaging cannot be performed must be included in the
 documentation submitted.
- Where a specific clinical indication is not directly addressed in this guideline, medical necessity
 determination will be made based on widely accepted standard of care criteria. These criteria
 are supported by evidence-based or peer-reviewed sources such as medical literature, societal
 guidelines and state/national recommendations.

Note: For syndromes for which imaging starts in the pediatric age group, MRI preferred

Note: PELVIS CT **ALONE** SHOULD ONLY BE APPROVED WHEN DISEASE PROCESS IS SUSPECTED TO BE LIMITED TO THE PELVIS. CT Abdomen/Pelvis Combo (CPT Codes: 74176, 74177, 74178) is the correct study when the indication(s) include both the abdomen AND pelvis, such as CTU (CT Urography), CTE (CT Enterography), acute abdominal pain, widespread inflammatory disease or neoplasm.

When separate requests for CT abdomen and CT Pelvis are encountered for processes involving both the abdomen and pelvis, they need to be resubmitted as a single Abdomen/Pelvis CT (to avoid unbundling). Otherwise, the exam should be limited to the appropriate area (i.e., Abdomen OR Pelvis) which includes the specific organ, area of known disease/abnormality, or the area of concern.

INDICATIONS FOR PELVIS CT

Pelvic Pain for Unknown Etiology

- CT allowed after initial workup is inconclusive and must include results of the following:
 - Initial imaging, such as ultrasound (although ultrasound does have limitations, it is a common misconception that ultrasound is not a good tool in ALL obese patients, such that it is often useful even in obese patients and quite reasonable

Page **1** of **15** Pelvis CT to attempt as a first-line imaging modality particularly given the benefit of no radiation), scope study, or x-ray AND

- Appropriate laboratory testing (chemistry profile, complete blood count, and urinalysis)
- For acute pelvic pain in a patient over the age of 65^{1, 2}

Initial staging of prostate cancer (MRI Pelvis preferred)

(Abdomen CT can also be approved for staging if PSMA PET not requested)

- Unfavorable intermediate risk, high risk and very high-risk disease
 - Gleason 8, 9, 10 disease
 - Gleason 4+3=7 disease (primary pattern 4)
 - \circ Gleason 3+4=7 disease AND PSA > 10 or clinical stage ≥ T2b
 - Gleason 3+3=6 disease AND PSA > 20 or clinical stage ≥ T3
 - >50% cores positive for cancer in a random (non-targeted) biopsy⁴

*Note: In patients who have been on a 5-alpha reductase inhibitor (such as Proscar) in the past 12 months, an "adjusted PSA" should be used. To adjust, multiply PSA by a factor of 2 (e.g., PSA 6 on finasteride adjusts to a PSA of 12)

Known prostate cancer for workup of recurrence and response to treatment when there is a contraindication for MRI and PSMA PET is not requested⁵

- Initial treatment by radical prostatectomy
 - Failure of PSA to fall to undetectable levels or PSA detectable and rising on at least 2 subsequent determinations
- Initial treatment radiation therapy
 - Post-radiation therapy (Post-RT) rising PSA on at least 2 subsequent determinations or positive digital exam and is candidate for local therapy
- Known metastatic disease with progression on therapy does not require CI to MRI if CT is requested

Evaluation of suspicious or known mass/tumors

- Initial evaluation of suspicious pelvic masses/tumors found only in the pelvis by physical exam and ultrasound has been performed
- Surveillance: One follow-up exam to ensure no suspicious change has occurred in a tumor in the pelvis. No further surveillance CT unless tumor(s) are specified as highly suspicious, or change was found on exam or last follow-up imaging
- Initial staging of known cancer
- Follow-up of known cancer^{4, 5}
 - In a patient undergoing active treatment within the past year or as per surveillance imaging guidance for that cancer.
 - Known cancer with suspected pelvis metastasis based on a sign, symptom (e.g., anorexia, early satiety, intestinal obstruction, night sweats, pelvic



pain, weight loss, vaginal bleeding), or an abnormal lab value (alpha-fetoprotein, CEA, CA 19-9, p53 mutation)

• For abnormal incidental pelvic lymph nodes when follow-up is recommended based on prior imaging (initial 3-month follow-up)⁶

Indication for combination studies for the initial pre-therapy staging of cancer, OR active monitoring for recurrence as clinically indicated, OR evaluation of suspected metastases

 < 5 concurrent studies to include CT or MRI of any of the following areas as appropriate depending on the cancer: Neck, Abdomen, Pelvis, Chest, Brain, Cervical Spine, Thoracic Spine or Lumbar Spine

For evaluation of suspected infection or inflammatory disease^{7, 8}

- Suspected perianal fistula or occult anorectal abscess (MRI preferred)⁹⁻¹¹
- Suspected infection in the pelvis (based on elevated WBC, fever, anorexia, or nausea and vomiting)
- CT cystourethrography (CTCUG) in the preoperative setting¹²
- For suspected urethral stricture or periurethral pathology only if MRI cannot be done^{13,}
 ¹⁴
- Complications of diverticulitis limited to the pelvis (prior imaging study is not required for diverticulitis diagnosis) with severe abdominal pain or severe tenderness or mass, not responding to antibiotic treatment

For evaluation of known infection or inflammatory disease follow-up¹⁵

- Any known infection to have created an abscess in the pelvis that requires re-evaluation
- Any history of fistula limited to the pelvis that requires re-evaluation or is suspected to have recurred
- For patients with recurrent fistula in anal or perianal Crohn's disease (MRI preferred)¹¹
- Abnormal fluid collection seen on prior imaging that needs follow-up evaluation and limited to the pelvis

For evaluation of Inflammatory Bowel Disease (IBD) such as Crohn's or Ulcerative Colitis (MRE should be considered for age < 35 to reduce radiation exposure). If only Pelvis CT is requested for IBD, requests should be resubmitted as CT Abdomen and Pelvis (see Guideline for criteria) unless it is known that the disease is limited to the pelvis.

For suspected or known hernia

- For pelvic pain due to a suspected occult, spigelian, or incisional hernia when physical exam and prior imaging are non-diagnostic or equivocal or if requested as a preoperative study
- For confirming the diagnosis of a recurrent hernia when ultrasound is negative or nondiagnostic



Page **3** of **15** Pelvis CT

- Hernia with suspected complications (e.g., bowel obstruction or strangulation, or nonreducible) based on symptoms (e.g., diarrhea, hematochezia, vomiting, severe pain), physical exam (guarding, rebound) or prior imaging¹⁶
- Deep pelvic hernia is suspected (obturator, sciatic or perineal); does not require US first but this type of hernia needs to be specified in notes¹⁷ (if CT Abdomen is also needed, resubmit as CT Abdomen and Pelvis)

For evaluation of known or suspected non-aortic vascular disease (e.g., aneurysms, hematomas)^{18, 19}, CTA/MRA is the preferred study when ultrasound is inconclusive

- If a contraindication to CTA/MRA has been provided, CT can be approved
- Follow-up for post-endovascular repair (EVAR) or open repair of iliac artery aneurysms (CT preferred unless MRA/CTA is needed for procedural planning or to evaluate complex anatomy)
 - Routine, baseline study (post-op/intervention) is warranted within the first month after EVAR:
 - Repeat in 6 months if type II endoleak is seen (continue every 6 months x 24 months, then annually)
 - Repeat in 12 months if no endoleak or sac enlargement is seen
 - If neither endoleak nor AAA enlargement is seen on imaging one year after EVAR, CT is needed only if US is not feasible for annual surveillance (until year 5 as below)
 - If symptomatic or imaging shows increasing, or new findings related to stent graft more frequent imaging may be needed

Musculoskeletal Indications (all of the following require contraindication to MRI)

- Known or suspected aseptic/avascular necrosis of hip(s) after completion of initial xray²⁰ (CT or MRI can be approved for surgical planning)
- Sacroiliitis (infectious or inflammatory, such as Ankylosing Spondylitis/ Spondyloarthropathies) after completion of x-ray and rheumatology workup²¹⁻²³
- Sacroiliac joint dysfunction (after initial x-ray) when there is:
 - Persistent back and/or sacral pain unresponsive to four (4) weeks of conservative treatment, received within the past six (6) months, including physical therapy or physician-supervised home exercise plan (HEP)
- Persistent Pain:
 - For evaluation of persistent pain unresponsive to four (4) weeks of conservative treatment received within the past six (6) months
 - For suspected piriformis syndrome after failure of 4 weeks conservative treatment²⁴
- For evaluation of both hips when the patient meets hip CT guidelines (x-ray + persistent pain unresponsive to conservative treatment) for both the right and left hip, Pelvis CT is the preferred study.



- If labral tear is suspected due to a positive anterior impingement sign or posterior impingement sign, then bilateral hip CTs are the preferred studies (not Pelvis CT)
- If bilateral hip arthrograms are requested and otherwise meet guidelines, bilateral hip MRIs are the preferred studies (not Pelvis CT)
- When non-diagnostic imaging is requested for anatomic guidance for hip surgery, a CT Pelvis is approvable since measurements of both hips may be needed (only one non-diagnostic request can be approved and should include the surgical site)
- For further evaluation of congenital anomalies of the sacrum and pelvis and initial imaging has been performed

Transplants

- Prior to solid organ transplantation
- For initial workup prior to Bone Marrow Transplantation (BMT) (along with CT Chest²⁵, CT Abdomen, CT Sinus and Brain MRI)²⁶). Alternatively, PET might be sufficient to evaluate the abdomen and pelvis if indicated based on that malignancy (see PET Guideline)

For evaluation of trauma²⁷

- For evaluation of trauma with lab or physical findings of pelvic bleeding
- For evaluation of physical or radiological evidence of complex or occult pelvic fracture or for pre-operative planning of complex pelvic fractures

Other Indications for Pelvic CT:

- Persistent pelvic pain not explained by previous imaging
- For diffuse, unexplained lower extremity edema with negative or inconclusive ultrasound²⁸
- For suspected May-Thurner syndrome (CTV/MRV preferred)^{29, 30}
- For further evaluation of a new onset or non-reducible varicocele³¹
- For assessment of pelvic congestion syndrome when findings on ultrasound are indeterminate (CTA/MRA preferred)³²
- To locate an intrauterine device after ultrasound and plain x-ray are equivocal or nondiagnostic (imaging of the abdomen may also be indicated)^{33, 34}
- For diagnosis or to guide treatment of urachal anomalies when ultrasound is nondiagnostic^{35, 36}

Other Indications for Pelvis CT when CI to MRI is provided:

- For follow-up of an indeterminate or inconclusive finding on ultrasound limited to the pelvis
- For location or evaluation of undescended testes in adults and in children, including determination of location of testes, if ordered by a specialist³⁷



Page **5** of **15** Pelvis CT

- For evaluation and characterization of uterine and adnexal masses, (e.g., fibroids, ovaries, tubes, and uterine ligaments) or congenital uterine or renal abnormality where ultrasound has been done previously³⁸
- For evaluation of abnormal uterine bleeding when ultrasound findings are indeterminate³⁹
 - Age \leq 50 Vascular stalk or focal doppler signal on US
 - Age > 50 Thickened endometrium, vascular stalk or focal doppler signal on US
- For evaluation of uterus prior to and after embolization (CTA may be approved in addition to CT for preprocedural planning)⁴⁰
- For evaluation of endometriosis when preliminary imaging has been completed or to follow up known endometriosis^{41, 42}
- For further evaluation of suspected adenomyosis when ultrasound is inconclusive,⁴³ such as the following:
 - o Uterine abnormality on US
 - Anechoic spaces/cysts in myometrium
 - Heterogeneous echotexture
 - Obscured endometrial/myometrial border
 - Sub-endometrial echogenic linear striations
 - Thickening of the transition zone
 - Uterine enlargement
 - Uterine wall thickening
- Prior to uterine surgery if there is abnormality suspected on prior ultrasound
- For suspected placenta accreta or percreta when ultrasound is indeterminate⁴⁴
- For further assessment of a scrotal or penile mass when ultrasound is inconclusive^{45, 46}
- For investigation of a malfunctioning penile prosthesis
- Suspected urethral diverticula and other imaging is inconclusive⁴⁷
- For suspected patent urachus or other urachal abnormalities when ultrasound is nondiagnostic^{35, 36}
- For transient or episodic hematospermia and age ≥ 40 with negative or inconclusive ultrasound
- For persistent hematospermia (duration > 1 month, any age) with negative or inconclusive ultrasound ⁴⁸

Other Indications

Further evaluation of indeterminate findings on prior imaging (unless follow up is otherwise specified within the guideline):

- For initial evaluation of an inconclusive finding on a prior imaging report that requires further clarification
- One follow-up exam of a prior indeterminate MR/CT finding to ensure no suspicious interval change has occurred. (No further surveillance unless specified as highly suspicious or change was found on last follow-up exam)

Pre-operative evaluation

Page **6** of **15** Pelvis CT • For diagnostic purposes prior to pelvic surgery or procedure

For post-operative/procedural evaluation

- Follow-up of known or suspected post-operative complication involving the hips or the pelvis^{49, 50} within six months
- A follow-up study to help evaluate a patient's progress after treatment, procedure, intervention, or surgery. Documentation requires a medical reason that clearly indicates why additional imaging is needed

BACKGROUND

CT provides direct visualization of anatomic structures in the abdomen and pelvis and is a fastimaging tool used to detect and characterize disease involving the abdomen and pelvis. Pelvic imaging begins at the iliac crests through pubic symphysis. It has an ability to demonstrate abnormal calcifications or fluid/gas patterns in the viscera or peritoneal space.

In general, ionizing radiation from CT should be avoided during pregnancy. Ultrasound is clearly a safer imaging option and is the first imaging test of choice; although, CT after equivocal ultrasound has been validated for diagnosis. Clinicians should exercise increased caution with CT imaging in children, pregnant women, and young adults due to the risks of exposure to ionizing radiation. Screening for pregnancy as part of a work-up is suggested to minimize the number of unexpected radiation exposures for women of childbearing age.

OVERVIEW

Page 7 of 15 Pelvis CT

*Conservative Therapy: This should include a multimodality approach consisting of a combination of active and inactive components. Inactive components, such as rest, ice, heat, modified activities, medical devices, acupuncture and/or stimulators, medications, injections (epidural, facet, bursal, and/or joint, not including trigger point), and diathermy can be utilized. Active modalities may consist of physical therapy, a physician-supervised home exercise program**, and/or chiropractic care.

****Home Exercise Program** - **(HEP)/Therapy:** the following elements are required to meet guidelines for completion of conservative therapy⁵¹:

- Information provided on exercise prescription/plan AND
- Follow-up with member with documentation provided regarding lack of improvement (failed) after completion of HEP (after suitable 4-week period), or inability to complete HEP due to physical reason- i.e., increased pain, inability to physically perform exercises. (Patient inconvenience or noncompliance without explanation does not constitute "inability to complete" HEP).
- Dates and duration of failed PT, physician-supervised HEP, or chiropractic treatment should be documented in the original office notes or an addendum to the notes.



Ultrasound should be considered prior to a request for Pelvis CT for the following:

• Initial evaluation or follow-up of ovarian mass or abnormal physical finding

Combination request of Abdomen CT/Chest CT - A Chest CT will produce images to the level of L3. Documentation for combo is required.

Helical CT of Prostate Cancer – Conventional CT is not useful in detecting prostate cancer as it does not allow direct visualization. Contrast-enhanced MRI is more useful in detecting prostate cancer. MRI is recommended in patients with suspected cancer but prior negative biopsy because MRI alone can miss up to 26% of clinically significant cancers that would be detected on systemic biopsy.⁵² Helical CT of the prostate may be a useful alternative to MRI in patients with an increasing PSA level and negative findings on biopsy but is not the imaging study of choice.

Pelvic Trauma and CT Imaging – Helical CT is useful in the evaluation of low- or high-flow vascular injuries in patient with blunt or penetrating pelvic trauma. It provides detailing of fractures and position of fracture fragments along with the extent of diastasis of the sacroiliac joints and pubic symphysis. CT helps determine whether pelvic bleeding is present and can identify the source of bleeding. With CT, high flow hemorrhage can be distinguished from low flow hemorrhage aiding the proper treatment.

Imaging of hernias – Most hernias are diagnosed clinically with imaging recommended for the diagnosis of occult hernias or in the evaluation of hernia complications, such as bowel obstruction or strangulation. Groin hernias are at increased risk for incarceration/strangulation in women, right femoral hernias, and when there is a hernia-related hospitalization in the year preceding hernia repair. Morbidity and mortality are increased for strangulated hernias in patients over 65, prolonged symptoms, incarceration of over 24 hours, symptoms of > 3 days, bowel obstruction, anticoagulant use.⁵³ To detect occult hernias, ultrasound is a first-line study with a sensitivity of 86% and specificity of 77% compared to 80% sensitivity and 65% specificity for CT.⁵⁴ According to Miller et al, "Magnetic resonance imaging is generally not considered a first- or even second-line evaluation modality for hernias...".⁵⁵ Based on this analysis MRI is recommended only when ultrasound and CT have been performed and fail to make a diagnosis.

Weight loss definitions and initial evaluation^{56, 57} – Unintentional weight loss is considered clinically significant if the amount of weight lost over 12 months is \geq 5%. Older age and higher percentage of weight loss correlates with higher likelihood of malignancy. A targeted evaluation is recommended when there are signs or symptoms suggestive of a specific source. For example, when there is clinically significant weight loss; CXR and labs such as TSH would not be needed prior to abdominal imaging. Conversely a smoker with a cough and weight loss would not start with abdominal imaging, a chest x-ray would be the first test to start with. When there is no suspected diagnosis, initial evaluation includes CXR, age-appropriate cancer screening (such as colonoscopy and mammography) and labs (including CBC, CMP, HbA1C, TSH, stool

Page **8** of **15** Pelvis CT



hemoccult, ESR/CRP, HIV, Hepatitis C). If this initial evaluation fails to identify a cause of weight loss, then the patient is monitored and if progressive weight loss is seen on subsequent visits/weights, then CT Chest/Abdomen/Pelvis is reasonable; MRI if there is a contraindication to CT such as contrast allergy or impaired renal function.⁵⁸



REFERENCES

1. Lehtimäki TT, Valtonen H, Miettinen P, Juvonen P, Paajanen H, Vanninen R. A randomised clinical trial of routine versus selective CT imaging in acute abdomen: Impact of patient age on treatment costs and hospital resource use. *Eur J Radiol*. Feb 2017;87:1-7. doi:10.1016/j.ejrad.2016.11.031

2. American College of Radiology. ACR Appropriateness Criteria[®] Postmenopausal Acute Pelvic Pain. American College of Radiology (ACR). Updated 2020. Accessed November 15, 2022. https://acsearch.acr.org/docs/3102398/Narrative/

3. NCCN Clinical Practice Guidelines in Oncology (NCCN Guidelines): Prostate Cancer Version 1.2023. National Comprehensive Cancer Network (NCCN). Updated September 16, 2022. Accessed November 15, 2022.

https://www.nccn.org/professionals/physician_gls/pdf/prostate.pdf

4. NCCN Imaging Appropriate Use Criteria[™]. National Comprehensive Cancer Network (NCCN). Accessed January 31, 2023. https://www.nccn.org/professionals/imaging/default.aspx

 Bourgioti C, Chatoupis K, Moulopoulos LA. Current imaging strategies for the evaluation of uterine cervical cancer. *World J Radiol*. Apr 28 2016;8(4):342-54. doi:10.4329/wjr.v8.i4.342
 Bjurlin MA, Carroll PR, Eggener S, et al. Update of the Standard Operating Procedure on the

Use of Multiparametric Magnetic Resonance Imaging for the Diagnosis, Staging and Management of Prostate Cancer. *J Urol*. Apr 2020;203(4):706-712.

doi:10.1097/ju.0000000000000617

7. Cartwright SL, Knudson MP. Diagnostic imaging of acute abdominal pain in adults. *Am Fam Physician*. Apr 1 2015;91(7):452-9.

8. American College of Radiology. ACR Appropriateness Criteria[®] Anorectal Disease. American College of Radiology (ACR). Updated 2021. Accessed November 15, 2022.

https://acsearch.acr.org/docs/3102384/Narrative/

9. Liang C, Lu Y, Zhao B, Du Y, Wang C, Jiang W. Imaging of anal fistulas: comparison of computed tomographic fistulography and magnetic resonance imaging. *Korean J Radiol*. Nov-Dec 2014;15(6):712-23. doi:10.3348/kjr.2014.15.6.712

10. O'Malley RB, Al-Hawary MM, Kaza RK, Wasnik AP, Liu PS, Hussain HK. Rectal imaging: part 2, Perianal fistula evaluation on pelvic MRI--what the radiologist needs to know. *AJR Am J Roentgenol*. Jul 2012;199(1):W43-53. doi:10.2214/ajr.11.8361

11. Vogel JD, Johnson EK, Morris AM, et al. Clinical Practice Guideline for the Management of Anorectal Abscess, Fistula-in-Ano, and Rectovaginal Fistula. *Dis Colon Rectum*. Dec 2016;59(12):1117-1133. doi:10.1097/dcr.0000000000000733

12. Maciejewski C, Rourke K. Imaging of urethral stricture disease. *Transl Androl Urol*. Feb 2015;4(1):2-9. doi:10.3978/j.issn.2223-4683.2015.02.03

13. Lv XG, Peng XF, Feng C, Xu YM, Shen YL. The application of CT voiding urethrography in the evaluation of urethral stricture associated with fistula: a preliminary report. *Int Urol Nephrol*. Aug 2016;48(8):1267-1273. doi:10.1007/s11255-016-1286-z

14. Aldamanhori R, Inman R. The treatment of complex female urethral pathology. *Asian J Urol*. Jul 2018;5(3):160-163. doi:10.1016/j.ajur.2018.03.003

15. American College of Radiology. ACR Appropriateness Criteria[®] Crohn Disease. American College of Radiology. Updated 2019. Accessed November 15, 2022. https://acsearch.acr.org/docs/69470/Narrative/

16. Halligan S, Parker SG, Plumb AAO, et al. Use of imaging for pre- and post-operative characterisation of ventral hernia: systematic review. *Br J Radiol*. Sep 2018;91(1089):20170954. doi:10.1259/bjr.20170954

17. American College of Radiology. ACR Appropriateness Criteria[®] Hernia. American College of Radiology. Updated 2022. Accessed March 2, 2023.

https://acsearch.acr.org/docs/3158169/Narrative/

18. Khosa F, Krinsky G, Macari M, Yucel EK, Berland LL. Managing incidental findings on abdominal and pelvic CT and MRI, Part 2: white paper of the ACR Incidental Findings Committee II on vascular findings. *J Am Coll Radiol*. Oct 2013;10(10):789-94. doi:10.1016/j.jacr.2013.05.021

19. Uberoi R, Tsetis D, Shrivastava V, Morgan R, Belli AM. Standard of practice for the interventional management of isolated iliac artery aneurysms. *Cardiovasc Intervent Radiol*. Feb 2011;34(1):3-13. doi:10.1007/s00270-010-0055-0

20. American College of Radiology. ACR Appropriateness Criteria[®] Osteonecrosis of the Hip. American College of Radiology. Updated 2022. Accessed December 28, 2022. https://acsearch.acr.org/docs/69420/Narrative/

https://acsearch.acr.org/docs/69420/Narrative/

21. American College of Radiology. ACR Appropriateness Criteria[®] Inflammatory Back Pain: Known or Suspected Axial Spondyloarthritis. American College of Radiology (ACR). Updated 2021. Accessed November 15, 2022. https://acsearch.acr.org/docs/3094107/Narrative/

22. Jans L, Van Praet L, Elewaut D, et al. MRI of the SI joints commonly shows noninflammatory disease in patients clinically suspected of sacroiliitis. *Eur J Radiol*. Jan 2014;83(1):179-84. doi:10.1016/j.ejrad.2013.10.001

23. Kang Y, Hong SH, Kim JY, et al. Unilateral Sacroiliitis: Differential Diagnosis Between Infectious Sacroiliitis and Spondyloarthritis Based on MRI Findings. *AJR Am J Roentgenol*. Nov 2015;205(5):1048-55. doi:10.2214/ajr.14.14217

24. Ro TH, Edmonds L. Diagnosis and Management of Piriformis Syndrome: A Rare Anatomic Variant Analyzed by Magnetic Resonance Imaging. *J Clin Imaging Sci.* 2018;8:6. doi:10.4103/jcis.JCIS_58_17

25. Gerull S, Medinger M, Heim D, Passweg J, Stern M. Evaluation of the Pretransplantation Workup before Allogeneic Transplantation. *Biology of Blood and Marrow Transplantation*. 2014/11/01/ 2014;20(11):1852-1856. doi:https://doi.org/10.1016/j.bbmt.2014.06.029

26. Kaste SC, Kaufman RA, Sunkara A, et al. Routine pre- and post-hematopoietic stem cell transplant computed tomography of the abdomen for detecting invasive fungal infection has limited value. *Biol Blood Marrow Transplant*. Jun 2015;21(6):1132-5.

doi:10.1016/j.bbmt.2015.02.023

27. American College of Radiology. ACR Appropriateness Criteria[®] Major Blunt Trauma. American College of Radiology. Updated 2019. Accessed November 15, 2022. https://acsearch.acr.org/docs/3102405/Narrative/

28. Hoshino Y, Machida M, Shimano Si, et al. Unilateral Leg Swelling: Differential Diagnostic Issue Other than Deep Vein Thrombosis. *Journal of General and Family Medicine*. 2016;17(4):311-314.

Page **11** of **15** Pelvis CT 29. Ibrahim W, Al Safran Z, Hasan H, Zeid WA. Endovascular management of may-thurner syndrome. *Ann Vasc Dis*. 2012;5(2):217-21. doi:10.3400/avd.cr.12.00007

30. Wu WL, Tzeng WS, Wu RH, et al. Comprehensive MDCT evaluation of patients with suspected May-Thurner syndrome. *AJR Am J Roentgenol*. Nov 2012;199(5):W638-45. doi:10.2214/ajr.11.8040

 Schlegel PN, Sigman M, Collura B, et al. Diagnosis and Treatment of Infertility in Men: AUA/ASRM Guideline Part I. *J Urol*. Jan 2021;205(1):36-43. doi:10.1097/ju.000000000001521
 Bookwalter CA, VanBuren WM, Neisen MJ, Bjarnason H. Imaging Appearance and Nonsurgical Management of Pelvic Venous Congestion Syndrome. *Radiographics*. Mar-Apr 2019;39(2):596-608. doi:10.1148/rg.2019180159

33. Boortz HE, Margolis DJ, Ragavendra N, Patel MK, Kadell BM. Migration of intrauterine devices: radiologic findings and implications for patient care. *Radiographics*. Mar-Apr 2012;32(2):335-52. doi:10.1148/rg.322115068

34. Nowitzki KM, Hoimes ML, Chen B, Zheng LZ, Kim YH. Ultrasonography of intrauterine devices. *Ultrasonography*. Jul 2015;34(3):183-94. doi:10.14366/usg.15010

35. Buddha S, Menias CO, Katabathina VS. Imaging of urachal anomalies. *Abdom Radiol (NY)*. Dec 2019;44(12):3978-3989. doi:10.1007/s00261-019-02205-x

36. Parada Villavicencio C, Adam SZ, Nikolaidis P, Yaghmai V, Miller FH. Imaging of the Urachus: Anomalies, Complications, and Mimics. *Radiographics*. Nov-Dec 2016;36(7):2049-2063. doi:10.1148/rg.2016160062

37. Kolon TF, Herndon CD, Baker LA, et al. Evaluation and treatment of cryptorchidism: AUA guideline. *J Urol*. Aug 2014;192(2):337-45. doi:10.1016/j.juro.2014.05.005

38. American College of Radiology. ACR Appropriateness Criteria[®] Acute Pelvic Pain in the Reproductive Age Group. American College of Radiology. Updated 2015. Accessed December 28, 2022. https://acsearch.acr.org/docs/69503/narrative/

39. American College of Radiology. ACR Appropriateness Criteria[®] Abnormal Uterine Bleeding. American College of Radiology (ACR). Updated 2020. Accessed December 28, 2022. https://acsearch.acr.org/docs/69458/Narrative/

40. Deshmukh SP, Gonsalves CF, Guglielmo FF, Mitchell DG. Role of MR imaging of uterine leiomyomas before and after embolization. *Radiographics*. Oct 2012;32(6):E251-81. doi:10.1148/rg.326125517

41. Siegelman ES, Oliver ER. MR imaging of endometriosis: ten imaging pearls. *Radiographics*. Oct 2012;32(6):1675-91. doi:10.1148/rg.326125518

42. American College of Radiology. ACR Appropriateness Criteria® Female Infertility. American College of Radiology. Updated 2019. Accessed December 28, 2022.

https://acsearch.acr.org/docs/3093336/Narrative/

43. Cunningham RK, Horrow MM, Smith RJ, Springer J. Adenomyosis: A Sonographic Diagnosis. *Radiographics*. Sep-Oct 2018;38(5):1576-1589. doi:10.1148/rg.2018180080

44. Kilcoyne A, Shenoy-Bhangle AS, Roberts DJ, Sisodia RC, Gervais DA, Lee SI. MRI of Placenta Accreta, Placenta Increta, and Placenta Percreta: Pearls and Pitfalls. *AJR Am J Roentgenol*. Jan 2017;208(1):214-221. doi:10.2214/ajr.16.16281

45. Kirkham A. MRI of the penis. *Br J Radiol*. Nov 2012;85 Spec No 1(Spec Iss 1):S86-93. doi:10.1259/bjr/63301362

46. Parker RA, 3rd, Menias CO, Quazi R, et al. MR Imaging of the Penis and Scrotum. *Radiographics*. Jul-Aug 2015;35(4):1033-50. doi:10.1148/rg.2015140161

47. Dwarkasing RS, Dinkelaar W, Hop WC, Steensma AB, Dohle GR, Krestin GP. MRI evaluation of urethral diverticula and differential diagnosis in symptomatic women. *AJR Am J Roentgenol*. Sep 2011;197(3):676-82. doi:10.2214/ajr.10.6144

48. Hosseinzadeh K, Oto A, Allen BC, et al. ACR Appropriateness Criteria([®]) Hematospermia. *J Am Coll Radiol*. May 2017;14(5s):S154-s159. doi:10.1016/j.jacr.2017.02.023

49. Yanny S, Cahir JG, Barker T, et al. MRI of aseptic lymphocytic vasculitis-associated lesions in metal-on-metal hip replacements. *AJR Am J Roentgenol*. Jun 2012;198(6):1394-402. doi:10.2214/ajr.11.7504

50. Davis DL, Morrison JJ. Hip Arthroplasty Pseudotumors: Pathogenesis, Imaging, and Clinical Decision Making. *J Clin Imaging Sci*. 2016;6:17. doi:10.4103/2156-7514.181493

51. Hutchins TA, Peckham M, Shah LM, et al. ACR Appropriateness Criteria[®]Low Back Pain. American College of Radiology. Updated 2021. Accessed December 28, 2022. https://acsearch.acr.org/docs/69483/Narrative/

52. Borofsky S, George AK, Gaur S, et al. What Are We Missing? False-Negative Cancers at Multiparametric MR Imaging of the Prostate. *Radiology*. Jan 2018;286(1):186-195. doi:10.1148/radiol.2017152877

53. Simons MP, Smietanski M, Bonjer HJ, et al. International guidelines for groin hernia management. *Hernia*. Feb 2018;22(1):1-165. doi:10.1007/s10029-017-1668-x

54. Robinson A, Light D, Kasim A, Nice C. A systematic review and meta-analysis of the role of radiology in the diagnosis of occult inguinal hernia. *Surg Endosc*. Jan 2013;27(1):11-8. doi:10.1007/s00464-012-2412-3

55. Miller J, Cho J, Michael MJ, Saouaf R, Towfigh S. Role of imaging in the diagnosis of occult hernias. *JAMA Surg*. Oct 2014;149(10):1077-80. doi:10.1001/jamasurg.2014.484
56. Zawada ET, Jr. Malnutrition in the elderly. Is it simply a matter of not eating enough? *Postgrad Med*. Jul 1996;100(1):207-8, 211-4, 220-2 passim. doi:10.3810/pgm.1996.07.17

57. Nicholson BD, Thompson MJ, Hobbs FDR, et al. Measured weight loss as a precursor to cancer diagnosis: retrospective cohort analysis of 43 302 primary care patients. *J Cachexia Sarcopenia Muscle*. Oct 2022;13(5):2492-2503. doi:10.1002/jcsm.13051

58. Christine Ritchie M, MSPH., Michi Yukawa M, MPH. Geriatric nutrition: Nutritional issues in older adults. Wolters Kluwer. Updated August 9, 2021. Accessed March 2, 2023,



POLICY HISTORY

Date	Summary
March 2023	 Prostate cancer: updated guidance based on new NCCN criteria IBD: eliminated indications for abdomen alone or pelvis imaging alone, resubmission as abdomen and pelvis CT required unless limited indication Hernia: added indication for deep pelvic hernia Aneurysm: eliminated indications for abdomen alone or pelvis imaging alone, resubmission as abdomen and pelvis CT required unless limited indication, updated guidance for imaging intervals post-repair Musculoskeletal: additional guidance provided for hip imaging, non-diagnostic requests added, corrected statement requiring abnormal x-ray to requiring prior x-ray Transplant: added section (added section from MRI if CI to MRI provided) General Information moved to beginning of guideline with added statement on clinical indications not addressed in this guideline Added statement regarding further evaluation of indeterminate findings on prior imaging Aligned sections across body imaging guidelines
April 2022	 Added abnormal incidental pelvic lymph nodes when follow-up is recommended based on prior imaging (initial 3-month follow-up) to "Evaluation of suspicious or known mass/tumors" Within sacroiliitis, clarification of non-diagnostic or indeterminate findings

Reviewed / Approved by NIA Clinical Guideline Committee

Disclaimer: National Imaging Associates, Inc. (NIA) authorization policies do not constitute medical advice and are not intended to govern or otherwise influence the practice of medicine. These policies are not meant to supplant your normal procedures, evaluation, diagnosis, treatment and/or care plans for your patients. Your professional judgement must be exercised and followed in all respects with regard to the treatment and care of your patients. These policies apply to all Evolent Health LLC subsidiaries including, but not limited to, National Imaging Associates ("NIA"). The policies constitute only the reimbursement and coverage guidelines of NIA. Coverage for services varies for individual members in accordance with the terms and conditions of applicable Certificates of Coverage, Summary Plan Descriptions, or contracts with governing regulatory agencies. NIA reserves the right to review and update the guidelines at its sole discretion. Notice of such changes, if necessary, shall be provided in accordance with the terms and conditions of provider agreements and any applicable laws or regulations.

© 1997-2024 National Imaging Associates, Inc., All Rights Reserved.



*National Imaging Associates, Inc.	
Clinical guidelines	Original Date: September 1997
PELVIS MRI	
CPT Codes: 72195, 72196, 72197, +0698T	Last Revised Date: March 2023
Guideline Number: NIA_CG_037	Implementation Date: January 2024

GENERAL INFORMATION

- It is an expectation that all patients receive care/services from a licensed clinician. All appropriate supporting documentation, including recent pertinent office visit notes, laboratory data, and results of any special testing must be provided. If applicable: All prior relevant imaging results and the reason that alternative imaging cannot be performed must be included in the documentation submitted.
- Where a specific clinical indication is not directly addressed in this guideline, medical necessity determination will be made based on widely accepted standard of care criteria. These criteria are supported by evidence-based or peer-reviewed sources such as medical literature, societal guidelines and state/national recommendations.

Note: There is no MRI Abdomen/Pelvis combo (comparable to a CT Abdomen/Pelvis) such that if imaging of both the abdomen and pelvis are indicated, two separate exams (and authorization) are required (i.e., MRI Abdomen and MRI Pelvis)

INDICATIONS FOR PELVIC MRI (Click here for Fetal MRI indications)

Initial pelvic imaging for staging of prostate cancer (if not recently performed for biopsy planning; Abdomen MRI can also be approved for staging if PSMA PET not requested)

- Unfavorable intermediate risk, high risk and very high-risk disease*
 - o Gleason 8, 9 or 10 disease
 - Gleason 4+3=7 disease (primary pattern 4)
 - Gleason 3+4=7 disease AND PSA > 10 or clinical stage ≥ T2b
 - Gleason 3+3=6 disease AND PSA > 20 or clinical stage \ge T3
 - \circ > 50% cores positive for cancer in a random (non-targeted) biopsy^{1,2}

Pelvis MRI can be approved in combination with PSMA PET (see PET GL) for initial staging if meets above criteria

Page **1** of **21** Pelvis MRI * In patients who have been on a 5-alpha reductase inhibitor (such as Proscar) in the past 12 months, an "adjusted PSA" should be used. To adjust, multiply PSA by a factor of 2 (i.e., PSA 6 on finasteride adjusts to a PSA of 12)

Known prostate cancer for workup of recurrence and response to treatment³

- Initial treatment by active surveillance (asymptomatic very low, low, or intermediate risk with expected patient survival ≥ 10 years):
 - Initial multiparametric MRI (mpMRI) for patients who chose active surveillance
 - o mpMRI to be repeated no more than every 12 months unless clinically indicated
- Initial treatment by radical prostatectomy:
 - Failure of PSA to fall to undetectable level or PSA detectable and rising on at least 2 subsequent determinations
- Initial treatment radiation therapy:
 - Post-radiation therapy (Post-RT) rising PSA on at least 2 subsequent determinations or positive digital exam and is candidate for local therapy

Indication for prostate MRI (suspected prostate cancer)⁴⁻⁹

- Prior to prostate biopsy when notes indicate that biopsy is planned¹⁰
- In individuals with previous negative biopsy and ongoing concerns of increased risk of prostate cancer (i.e., rising or persistently elevated PSA OR suspicious digital rectal exam (DRE))
- For evaluation of elevated PSA (on two separate levels) when PI-RADS classification needed to make decision on whether or not to perform a biopsy when ALL of the following has been provided¹¹:
 - Digital rectal examination (DRE) findings
 - o PSA elevation not attributed to benign disease
 - Biopsy has been discussed with the patient (Typically, this request would be from the person performing the biopsy (i.e., urologist) and imaging done at the facility where the fusion biopsy would be performed should a higher risk lesion be identified.)
- For evaluation of a very suspicious prostate nodule on exam when biopsy is under consideration¹¹
- Follow up MRI can be approved at the following intervals^{12, 13}:
 - o PI-RADS 3-5 lesions: 12-month interval
 - o PI-RADS 1-2 lesions: 24-month interval
 - Earlier for PI-RADS 1-2 if biopsy is clearly planned, progressive rise in PSA or other risk factors exist



Evaluation of masses seen on ultrasound or CT for further evaluation of indeterminate or questionable findings:

- Initial imaging (see organ specific guidance below)
- One follow-up exam to ensure no suspicious change has occurred in a tumor in the pelvis. No further surveillance MR unless tumor(s) is/are specified as highly suspicious, or change was found on exam or last follow-up imaging.
- For abnormal incidental pelvic lymph nodes when follow-up is recommended based on prior imaging (initial 3-month follow-up)⁴

Initial staging of known cancer

Follow-up of known cancer^{3, 14}:

- In a patient undergoing active treatment within the past year or as per surveillance imaging guidance for that cancer
- With suspected pelvic metastasis based on a sign, symptom, (e.g., anorexia, early satiety, intestinal obstruction, night sweats, pelvic pain, weight loss, vaginal bleeding) or an abnormal lab value (alpha-fetoprotein, CEA, CA 19-9, p53 mutation)

Indication for combination studies for the initial pre-therapy staging of cancer, OR active monitoring for recurrence as clinically indicated OR evaluation of suspected metastases

 ≤ 5 concurrent studies to include CT or MRI of any of the following areas as appropriate depending on the cancer: Neck, Abdomen, Pelvis, Chest, Brain, Cervical Spine, Thoracic Spine or Lumbar Spine

For evaluation of suspected infection or inflammatory disease after preliminary imaging (such as CT, US, or nuclear medicine) has been performed or is contraindicated (includes MR urography (MRU) which includes abdomen MRI when indicated)¹⁵⁻¹⁸

- Suspected perianal fistula
- Suspected infection (based on elevated WBC, fever, anorexia, or nausea and vomiting) in the pelvis
- For suspected urethral stricture or periurethral pathology¹⁹
- Suspected peritonitis (would typically need to include MRI Abdomen), abdominal pain and tenderness to palpation is present, and at LEAST one of the following:
 - Rebound, guarding or rigid abdomen, OR
 - o Severe tenderness to palpation over the entire abdomen
- Complications of diverticulitis with severe abdominal pain or severe tenderness or mass, not responding to antibiotic treatment (prior imaging study is not required for diverticulitis diagnosis)

For evaluation of known infection or inflammatory disease follow-up^{16, 20, 21}

Page **3** of **21** Pelvis MRI



- Any known infection that is clinically suspected to have created an abscess in the pelvis and preliminary imaging has been performed or is contraindicated
- Any history of fistula limited to the pelvis that requires re-evaluation or is suspected to have recurred
- For patients with recurrent fistula or perianal Crohn's disease
- Abnormal fluid collection seen on prior imaging that needs follow-up evaluation and is limited to the pelvis

For evaluation of Inflammatory Bowel Disease (IBD) such as Crohn's or Ulcerative Colitis (includes MR enterography and can also approve Abdomen MRI/MRE)

- For suspected inflammatory bowel disease after complete work up including physical exam, labs, and recent colonoscopy²²⁻²⁴
- Known inflammatory bowel disease with recurrence or worsening signs/symptoms requiring re-evaluation or for monitoring therapy²⁵

For suspected or known hernia

- For pelvic pain due to a suspected occult, spigelian, or incisional hernia when physical exam and prior imaging (ultrasound AND CT) are non-diagnostic or equivocal²⁶⁻²⁹ and limited to the pelvis
- Hernia with suspected complications, such as strangulation or incarceration, based on physical exam (guarding, rebound) or prior imaging³⁰ (CT preferred)
- Suspected athletic pubalgia (sports hernia) in a patient with persistent groin pain that occurs with exertion, who has not responded to conservative treatment for four weeks, when other imaging is inconclusive^{31, 32}
- Deep pelvic hernia is suspected (obturator, sciatic or perineal) (does not require US first but this type of hernia needs to be specified in notes)³³

Indications for Musculoskeletal Pelvic MRI

- Initial evaluation of suspicious mass/tumor of the bones, muscles or soft tissues of the pelvis found on an imaging study, and needing clarification, or found by physical exam and after x-ray or ultrasound is completed
- Evaluation of suspected fracture and/or injury when initial imaging is completed or for confirmed stress (fatigue) fracture for "return to play" evaluation³⁴
- For evaluation of known or suspected aseptic/avascular necrosis of hip(s) after completion of initial x-ray³⁵
- Known or suspected sacroiliitis (infectious or inflammatory) after completion of x-ray³⁶ and rheumatologic workup
- Sacroiliac Joint Dysfunction (after initial X-ray) when there is³⁶:



Page 4 of 21

- Persistent back and/or sacral pain unresponsive to four (4) weeks of conservative treatment, received within the past six (6) months, including physical therapy or physician supervised home exercise plan (HEP)
- For evaluating the lumbosacral plexus^{37, 38}:
 - o To confirm involvement in symptomatic patients with known tumor
 - To assess extent of injuries in the setting of pelvic trauma
 - To exclude the presence of masses in patients with unilateral changes, or inconclusive or abnormal findings on EMG when there are persistent symptoms
 - For evaluation when lumbar spine MRI is suspicious or indeterminate
- For suspicion of pudendal neuralgia in the setting of chronic pelvic pain with genital numbness and erectile dysfunction when other causes have been ruled out (see <u>Background</u> regarding diagnosis)³⁹
- For suspicion of meralgia paresthetica when prior testing is inconclusive (diagnostic nerve block; electrodiagnostic testing; AND somatosensory evoked potentials)^{40, 41}
- Persistent Pain:
 - For evaluation of persistent pain unresponsive to four (4) weeks of conservative treatment received within the past six (6) months
 - For suspected piriformis syndrome after failure of 4 weeks conservative treatment⁴²
- For evaluation of both hips when the patient meets hip MRI guidelines (x-ray + persistent pain unresponsive to conservative treatment) for both the right and left hip, Pelvis MRI is the preferred study.
 - If labral tear is suspected due to a positive anterior impingement sign or posterior impingement sign, then bilateral hip MRIs are the preferred studies (not Pelvis MRI)
 - If bilateral hip arthrograms are requested and otherwise meet guidelines, bilateral hip MRIs are the preferred studies (not Pelvis MRI)
- For further evaluation of congenital anomalies of the sacrum and pelvis and initial imaging has been performed

For evaluation of known or suspected non-aortic vascular disease (e.g., aneurysms, hematomas)^{43, 44}, CTA/MRA is the preferred study when ultrasound is inconclusive

• If a contraindication to CTA/MRA has been provided, MRI can be approved

Other Indications for a Pelvic MRI when CT is inconclusive or cannot be completed

- Persistent abdominal/pelvic pain not explained by previous imaging
- For any of the following B symptoms: fevers more than 101° F, drenching night sweats, or unexplained weight loss of more than 10% of body weight over 6 months with documented concern for lymphoma/malignancy when CT is inconclusive or cannot be completed (can approve abdomen MRI, too, when appropriate)

- Clinically significant unintentional weight loss i.e., ≥ 5% of body weight in less than 12 months (or ≥ 2% in one month), with signs or symptoms suggestive of an abdominal cause (see <u>Background</u> for <u>weight loss definitions and initial evaluation</u>), Abdomen MRI should also be approved)
- Ongoing unexplained clinically significant weight loss i.e., ≥ 5% of body weight in less than 12 months (or ≥ 2% in one month)⁴⁵⁻⁴⁷, after initial workup (see Background) has been completed, no cause identified, and second visit documenting further decline in weight
- For fever of unknown origin (temperature of ≥ 101° degrees for a minimum of 3 weeks) after standard diagnostic tests are negative⁴⁸
- For suspected or known retroperitoneal fibrosis after complete workup and ultrasound to determine extent of disease⁴⁹
- For suspected paraneoplastic syndrome (including dermatomyositis) with high suspicion of abdominal malignancy and appropriate workup has been done (see Background for details)
- For diffuse, unexplained lower extremity edema with negative or inconclusive ultrasound⁵⁰
- For suspected May-Thurner syndrome (CTV/MRV preferred)^{51, 52}
- For further evaluation of a new onset or non-reducible varicocele⁵³
- Prior to liver transplantation (Abdomen CT preferred, MRCP also approvable), may repeat studies immediately prior to transplantation with known HCC, PSC or cholangiocarcinoma
- Prior to Bone Marrow Transplant (BMT) (along with CT Chest⁵⁴, CT (or MR) Abdomen, CT Sinus and Brain MRI)⁵⁵). Alternatively, PET might be sufficient to evaluate the abdomen and pelvis if indicated based on that malignancy (see PET Guideline)
- Prior to solid organ transplantation
- Von Hippel Lindau (VHL) at least every other year starting at age 16; can also approve abdomen MRI (abdomen and pelvis ultrasound starting at age 8)⁵⁶
- Hereditary Paraganglioma syndromes every 2-3 years IF whole body MRI (unlisted MRI CPT 76498) not available. (WB MRI is the preferred study; if unable to do whole body MRI may approve abdomen MRI, pelvis MRI, skull base and neck MRI and chest CT. SDHB mutation may start at age 6, all other SDHx start at age 10).
- Multiple Endocrine Neoplasia type 1 (MEN1) every 1-3 years (chest CT or MRI also approvable for this syndrome at same interval) ⁵⁷

Other indications for a Pelvic MRI (MRI preferred over CT)

- Pelvic pain not explained by previous imaging/pre-procedure⁵⁸
 - Appropriate laboratory testing (chemistry profile, complete blood count, and urinalysis) and initial imaging, such as ultrasound
- For location or evaluation of undescended testes in adults and in children, including determination of location of testes, if ordered by a specialist⁵⁹



- For evaluation and characterization of uterine and adnexal masses, (e.g., fibroids, ovaries, tubes, and uterine ligaments) or congenital uterine or renal abnormality where ultrasound has been done previously⁵⁸
- For evaluation of abnormal uterine bleeding when ultrasound findings are indeterminate⁶⁰
 - Age \leq 50 Vascular stalk or focal doppler signal on US
 - Age > 50 Thickened endometrium, vascular stalk or focal doppler signal on US
- For evaluation of uterus prior to and after embolization (MRA may be approved in addition to MRI for preprocedural planning)⁶¹
- For evaluation of endometriosis when preliminary imaging has been completed or to follow up known endometriosis^{62, 63}
- For further evaluation of suspected adenomyosis when ultrasound is inconclusive,⁶⁴ such as the following:
 - o Uterine abnormality on US
 - Anechoic spaces/cysts in myometrium
 - Heterogeneous echotexture
 - Obscured endometrial/myometrial border
 - Sub-endometrial echogenic linear striations
 - Thickening of the transition zone
 - Uterine enlargement
 - Uterine wall thickening
- Prior to uterine surgery if there is abnormality suspected on prior ultrasound
- For suspected placenta accreta or percreta when ultrasound is indeterminate⁶⁵
- For further assessment of a scrotal or penile mass when ultrasound is inconclusive^{66, 67}
- For investigation of a malfunctioning penile prosthesis
- Suspected urethral diverticula and other imaging is inconclusive⁶⁸ (MRI may be indicated without prior ultrasound in limited situations as suggested, such as when there is compelling evidence suggestive of urethral diverticulum (i.e., ostia on cystoscopy or tender cystic lesion on anterior vaginal wall overlying the urethra) or for surgical planning.)
- For suspected pelvic congestion syndrome in women with chronic pelvic pain when other imaging is non-diagnostic⁶⁹
- For suspected patent urachus or other urachal abnormalities when ultrasound is nondiagnostic^{70, 71}
- MR defecography for suspected structural cause of defecatory outlet obstruction to confirm diagnosis if other testing is equivocal (anorectal manometry and balloon expulsion testing)⁷²
- For evaluation of enlargement of organ abnormality seen on previous imaging to provide an alternative to an indeterminate or inconclusive ultrasound
- For diffuse, unexplained lower extremity edema with negative or inconclusive ultrasound



- Surveillance MRI (include abdomen) every 2-3 years for patients with Hereditary Paraganglioma syndromes Type 1-5⁷³
- For transient or episodic hematospermia and age ≥ 40 with negative or inconclusive ultrasound
- For persistent hematospermia (duration > 1 month, any age) with negative or inconclusive ultrasound ⁷⁴

Other Indications

Further evaluation of indeterminate findings on prior imaging (unless follow up is otherwise specified within the guideline):

- For initial evaluation of an inconclusive finding on a prior imaging report that requires further clarification
- One follow-up exam of a prior indeterminate MR/CT finding to ensure no suspicious interval change has occurred. (No further surveillance unless specified as highly suspicious or change was found on last follow-up exam)

Pre-operative evaluation

• For diagnostic purposes prior to pelvic surgery or procedure

Post-operative/procedural evaluation

- Follow-up of known or suspected post-operative complication involving the hips or the pelvis^{75, 76} within six months
- A follow-up study to help evaluate a patient's progress after treatment, procedure, intervention, or surgery. Documentation requires a medical reason that clearly indicates why additional imaging is needed.

Note: If an Abdomen/Pelvis MRI is indicated and the Abdomen MRI has already been approved, then the Pelvis MRI may be approved.

Fetal MRI (CPT codes 74712-74713) - To better define or confirm a known for suspected abnormality of the fetus after ultrasound has been performed during the second trimester⁷⁷ or when fetal surgery is planned and/or to make a decision about therapy, delivery or to advise the family about prognosis.⁷⁸ Also includes evaluation of the maternal pelvis and placenta.

BACKGROUND

Magnetic resonance imaging of the pelvis is a noninvasive technique for the evaluation, assessment of severity, and follow-up of diseases of the male and female pelvic organs. MRI

Page **8** of **21** Pelvis MRI



provides excellent contrast of soft tissues and provides multiplanar and 3D depiction of pathology and anatomy. Patients undergoing MRI do not have exposure to ionizing radiation or iodinated contrast materials. MRI techniques utilize body coils to image the entire pelvis or endoluminal coils for evaluation of the rectum, prostate, and genitourinary system.

OVERVIEW

PI-RADS Assessment Categories for Prostate Cancer⁷⁹:

The assignment of a PI-RADS category is based on mpMRI findings only and does not incorporate other factors, including PSA testing, DRE (digital rectal exam), or clinical history.

PI-RADS 1 – Very low (clinically significant cancer is highly unlikely to be present)
PI-RADS 2 – Low (clinically significant cancer is unlikely to be present)
PI-RADS 3 – Intermediate (the presence of clinically significant cancer is equivocal)
PI-RADS 4 – High (clinically significant cancer is likely to be present)
PI-RADS 5 – Very high (clinically significant cancer is highly likely to be present)

*Conservative Therapy – Conservative therapy should include a multimodality approach consisting of a combination of active and inactive components. Inactive components, such as rest, ice, heat, modified activities, medical devices, acupuncture and/or stimulators, medications, injections (epidural, facet, bursal, and/or joint, not including trigger point), and diathermy can be utilized. Active modalities may consist of physical therapy, a physician-supervised home exercise program**, and/or chiropractic care.

****Home Exercise Program - (HEP)/Therapy** – the following elements are required to meet guidelines for completion of conservative therapy^{80, 81}:

- Information provided on exercise prescription/plan AND
- Follow up with member with documentation provided regarding lack of improvement (failed) after completion of HEP (after suitable 4-week period), or inability to complete HEP due to physical reason- i.e., increased pain, inability to physically perform exercises. (Patient inconvenience or noncompliance without explanation does not constitute "inability to complete" HEP).
- Dates and duration of failed PT, physician-supervised HEP, or chiropractic treatment should be documented in the original office notes or an addendum to the notes.

MRI and Undescended Testes – The most common genital malformation in boys is undescended testis. In one series, 70% of undescended testes are palpable. Despite the advances in ultrasound technology, ultrasound cannot reliably identify intra-abdominal testes, which comprise 20% of all undescended testes.⁸² The timely management of undescended testis is important to potentially minimize the risk of infertility and lessen the risk of malignancy. MRI is used as a diagnostic tool in the detection of undescended testes and can



reveal information for both anatomic and tissue characterization. It is noninvasive, nonionizing, and can obtain multiplanar images.

MRI and Adnexal Masses – MRI is used in the evaluation of adnexal masses. It can identify and characterize different neoplastic and nonneoplastic abnormalities, e.g., exophytic leiomyoma, endometrioma, dermoid cyst, and ovarian edema. It is a useful adjunct when sonography is inconclusive in the evaluation of adnexal masses.

MRI and Endometriosis – MRI manifestations of endometriosis vary including endometrioma, peritoneal endometrial implant, adhesion, and other rare features. The data obtained from imaging must be combined with clinical data to perform preoperative assessment of endometriosis.

MRI and Lumbosacral Plexopathy – Complete lumbar (L1-L4) or sacral plexopathy (L5-S3) may present with weakness, sensory loss, and flaccid loss of tendon reflexes. Clinical diagnosis is confirmed by EMG. Acute and chronic plexopathies may be caused by nerve sheath tumors; infectious, autoimmune, hereditary, or idiopathic neuropathies; extrinsic compression; or trauma.³⁸ There is no CPT[®] code specifically for imaging of the LS plexus. Pudendal neuralgia may be considered in chronic pain patients who meet the Nantes criteria: pain in the area innervated by the pudendal nerve, pain more severe with sitting, pain that does not awaken the patient from sleep, pain with no objective sensory impairment, and pain relieved by pudendal block. All five criteria must be met for diagnosis.³⁹

MRI and Prostate Cancer – Although prostate cancer is the second leading cause of cancer in men, most cases do not lead to a prostate cancer-related death. Aggressive treatment of prostate cancer can have side effects, such as incontinence, rectal injury, and impotence. It is very important to do an evaluation that will assist in making decisions about therapy or treatment. MRI can non-invasively assess prostate tissue, functionally and morphologically. MRI evaluation may use a large array of techniques, e.g., T1-weighted images, T2-weighted images, and dynamic contrast enhanced T1-weighted images.

MRI and Rectal Cancer – MRI is used in the evaluation of rectal cancer to visualize not only the intestinal wall but also the surrounding pelvic anatomy. MRI is an excellent imaging technique due to its high soft-tissue contrast, powerful gradient system, and high resolution. It provides accurate evaluation of the topographic relationship between lateral tumor extent and the mesorectal fascia.

Imaging of hernias – Most hernias are diagnosed clinically with imaging recommended for the diagnosis of occult hernias or in the evaluation of hernia complications, such as bowel obstruction or strangulation. To detect occult hernias, ultrasound is a first-line study with a sensitivity of 86% and specificity of 77%, compared to 80% sensitivity and 65% specificity for CT.²⁹ According to Miller et al, "Magnetic resonance imaging is generally not considered a first-

Page **10** of **21** Pelvis MRI



or even second-line evaluation modality for hernias...."²⁸ Both MRI and US can be valuable for diagnosing pathology in athletes with groin pain when a sports hernia is suspected. Pain usually occurs with exertion with tenderness over the pubic symphysis or tubercle and exquisite tenderness on direct palpation of the superficial inguinal ring (positive direct stress test). This term initially denoted a posterior inguinal wall deficiency due to disruption of fascia and/or muscle but more recently given the label "core injury" to also include adductor tendon tears, injury to the aponeurosis of the rectus abdominus and adductor longus tendons, and osteitis pubis.³¹

Elevated CA-125 and pelvic imaging – There is no evidence that isolated levels of CA-125 with no other clinical or radiologic evidence of pathology is sensitive or specific and should not be performed as an isolated test as it can lead to unnecessary studies and anxiety. It is elevated in most cases of epithelial ovarian cancer and is used in monitoring response to treatment as an adjunct to pelvic US. CA-125 has been shown to be increased in many conditions such as fibroids, adenomyosis, pancreatic cancer, endometriosis, tuberculosis, and interstitial lung disease. MRI is not indicated as a first-line test.⁸³

Fever of Unknown Origin

Initial work up prior to CT would include a comprehensive history, repeated physical exam, complete blood count with differential, three sets of blood cultures, chest x-ray, complete metabolic panel, urinalysis, ESR, ANA, RA, CMV IgM antibodies, virus detection in blood, heterophile antibody test, tuberculin test, and HIV antibody test.⁴⁸ Lastly, with a negative CXR, only when initial workup and abdomen/pelvis CT/MR fail to identify the cause for fever can Chest CT be approved. If CXR suggests a malignancy and/or source of fever, then Chest CT would be approved.

Suspected paraneoplastic syndromes with no established cancer diagnosis: laboratory evaluation and imaging

The laboratory evaluation for paraneoplastic syndrome is complex. If the appropriate lab test results are suspicious for malignancy, imaging is indicated.

For **SIADH** (hyponatremia + increased urine osmolality), there is a high association with small cell lung cancer, therefore imaging typically starts with chest CT. If other symptoms suggest a different diagnosis other than small cell lung cancer, different imaging studies may be reasonable.

For **hypercalcemia** (high serum calcium, low-normal PTH, high PTHrP) it is reasonable to start with bone imaging followed by a more directed evaluation such as mammogram, chest, abdomen and pelvis imaging as appropriate.

For **Cushing syndrome** (hypokalemia, normal-high midnight serum ACTH NOT suppressed with dexamethasone) abdominal and chest imaging is reasonable. If dexamethasone suppression test DOES suppress ACTH, pituitary MRI is reasonable.

Page **11** of **21** Pelvis MRI



For **hypoglycemia**, labs drawn during a period of hypoglycemia (glucose < 55, typically a 72 hour fast) (insulin level, C-peptide and IGF-2:IGF-1 ratio) should be done to evaluate for an insulinoma. An elevated insulin level, elevated C-peptide and/or normal IGF-2:IGF-1 ratio warrant CT or MRI abdomen to look for insulinoma. A low insulin, low C-peptide and/or elevated IGF-2:IGF-1 ratio warrant chest and abdominal imaging.

When a **paraneoplastic neurologic syndrome** is suspected, nuclear and cytoplasmic antibody panels are often ordered to further identify specific tumor types. Results are needed prior to imaging. Because these tests are highly specific, if an antibody highly associated with a specific cancer is positive, then further imaging for that cancer is reasonable. For example, anti-Hu has a high association with SCLC and chest CT would be reasonable. Anti-MA2 has a high association with testicular cancer and testicular ultrasound would be a reasonable next step.

Weight loss definitions and initial evaluation

Unintentional weight loss is considered clinically significant if the amount of weight lost over 12 months is \geq 5%. Older age and higher percentage of weight loss correlates with higher likelihood of malignancy. A targeted evaluation is recommended when there are signs or symptoms suggestive of a specific source. For example, when there is clinically significant weight loss with abdominal pain that prompts an evaluation for an abdominal source of the weight loss; CXR and labs such as TSH would not be needed prior to abdominal imaging. Conversely a smoker with a cough and weight loss would not start with abdominal imaging, a chest x-ray (CXR) would be the first test to start with. When there is no suspected diagnosis, initial evaluation includes CXR, age-appropriate cancer screening (such as colonoscopy and mammography) and labs (including CBC, CMP, HbA1C, TSH, stool hemoccult, ESR/CRP, HIV, Hepatitis C). If this initial evaluation fails to identify a cause of weight loss, then the patient is monitored and if progressive weight loss is seen on subsequent visits/weights, then CT Abdomen/Pelvis is reasonable (MRI if there is a contraindication to CT such as contrast allergy or impaired renal function). Lastly, with a negative CXR, only when initial workup and abdomen/pelvis CT/MR fail to identify the cause for weight loss can Chest CT be approved. If CXR suggests a malignancy and/or source of weight loss, then Chest CT would be approved.

REFERENCES

1. NCCN Clinical Practice Guidelines in Oncology (NCCN Guidelines(r)) Prostate Cancer NCCN Evidence Blocks (tm) Version 1.2023. National Comprehensive Cancer Network. Updated November 4, 2022. Accessed December 17, 2022.

https://www.nccn.org/professionals/physician_gls/pdf/prostate_blocks.pdf

 NCCN Clinical Practice Guidelines in Oncology (NCCN Guidelines): Prostate Cancer Version 1.2023. National Comprehensive Cancer Network (NCCN). Updated September 16, 2022. Accessed March 2, 2023. https://www.nccn.org/professionals/physician_gls/pdf/prostate.pdf
 NCCN Imaging Appropriate Use Criteria[™]. National Comprehensive Cancer Network (NCCN). Accessed January 31, 2023. https://www.nccn.org/professionals/imaging/default.aspx
 Bjurlin MA, Carroll PR, Eggener S, et al. Update of the Standard Operating Procedure on the Use of Multiparametric Magnetic Resonance Imaging for the Diagnosis, Staging and Management of Prostate Cancer. *J Urol*. Apr 2020;203(4):706-712. doi:10.1097/ju.00000000000617

5. Fulgham PF, Rukstalis DB, Rubenstein JN, et al. Standard Operating Procedure for Multiparametric Magnetic Resonance Imaging in the Diagnosis, Staging and Management of Prostate Cancer: A Collaborative Initiative by the American Urological Association and the Society of Abdominal Radiology Prostate Disease Focus Panel. American Urological Association. Updated May 2019. Accessed December 28, 2022. https://www.auanet.org/guidelines-andquality/guidelines/other-clinical-guidance/mri-of-the-prostate-sop

6. Borofsky S, George AK, Gaur S, et al. What Are We Missing? False-Negative Cancers at Multiparametric MR Imaging of the Prostate. *Radiology*. Jan 2018;286(1):186-195. doi:10.1148/radiol.2017152877

7. Cornford P, van den Bergh RCN, Briers E, et al. EAU-EANM-ESTRO-ESUR-SIOG Guidelines on Prostate Cancer. Part II-2020 Update: Treatment of Relapsing and Metastatic Prostate Cancer. *Eur Urol*. Feb 2021;79(2):263-282. doi:10.1016/j.eururo.2020.09.046

8. Mottet N, Bellmunt J, Briers E, et al. EAU–ESTRO–ESUR–SIOG guidelines on prostate cancer. European Association of Urology. Updated 2022. Accessed December 15, 2022. https://uroweb.org/guidelines/prostate-cancer

9. Elkhoury FF, Felker ER, Kwan L, et al. Comparison of Targeted vs Systematic Prostate Biopsy in Men Who Are Biopsy Naive: The Prospective Assessment of Image Registration in the Diagnosis of Prostate Cancer (PAIREDCAP) Study. *JAMA Surg*. Sep 1 2019;154(9):811-818. doi:10.1001/jamasurg.2019.1734

10. Alexander LF, Oto A, Allen BC, et al. ACR Appropriateness Criteria[®] Lower Urinary Tract Symptoms-Suspicion of Benign Prostatic Hyperplasia. *J Am Coll Radiol*. Nov 2019;16(11s):S378-s383. doi:10.1016/j.jacr.2019.05.031

11. NCCN Clinical Practice Guidelines in Oncology (NCCN Guidelines): Prostate Cancer Early Detection Version 1.2023. National Comprehensive Cancer Network (NCCN). Updated January 9, 2023. Accessed March 2, 2023.

https://www.nccn.org/professionals/physician_gls/pdf/prostate_detection.pdf



12. Boschheidgen M, Schimmöller L, Doerfler S, et al. Single center analysis of an advisable control interval for follow-up of patients with PI-RADS category 3 in multiparametric MRI of the prostate. *Sci Rep.* Apr 25 2022;12(1):6746. doi:10.1038/s41598-022-10859-9

13. Schoots IG. MRI in early prostate cancer detection: how to manage indeterminate or equivocal PI-RADS 3 lesions? *Transl Androl Urol*. Feb 2018;7(1):70-82.

doi:10.21037/tau.2017.12.31

 Bourgioti C, Chatoupis K, Moulopoulos LA. Current imaging strategies for the evaluation of uterine cervical cancer. *World J Radiol*. Apr 28 2016;8(4):342-54. doi:10.4329/wjr.v8.i4.342
 Cartwright SL, Knudson MP. Diagnostic imaging of acute abdominal pain in adults. *Am Fam Physician*. Apr 1 2015;91(7):452-9.

16. American College of Radiology. ACR Appropriateness Criteria[®] Anorectal Disease. American College of Radiology (ACR). Updated 2021. Accessed December 17, 2022.

https://acsearch.acr.org/docs/3102384/Narrative/

17. American College of Radiology. ACR Appropriateness Criteria[®] Left Lower Quadrant Pain-Suspected Diverticulitis. American College of Radiology. Updated 2018. Accessed December 17, 2022. https://acsearch.acr.org/docs/69356/Narrative/

18. American College of Radiology. ACR Appropriateness Criteria® Soft-Tissue Masses.

American College of Radiology. Updated 2022. Accessed January 23, 2023.

https://acsearch.acr.org/docs/69434/Narrative/

19. Aldamanhori R, Inman R. The treatment of complex female urethral pathology. *Asian J Urol*. Jul 2018;5(3):160-163. doi:10.1016/j.ajur.2018.03.003

20. Vogel JD, Johnson EK, Morris AM, et al. Clinical Practice Guideline for the Management of Anorectal Abscess, Fistula-in-Ano, and Rectovaginal Fistula. *Dis Colon Rectum*. Dec 2016;59(12):1117-1133. doi:10.1097/dcr.0000000000000733

21. American College of Radiology. ACR Appropriateness Criteria[®] Crohn Disease. American College of Radiology. Updated 2019. Accessed November 20, 2022.

https://acsearch.acr.org/docs/69470/Narrative/

22. Rubin DT, Ananthakrishnan AN, Siegel CA, Sauer BG, Long MD. ACG Clinical Guideline: Ulcerative Colitis in Adults. *Am J Gastroenterol*. Mar 2019;114(3):384-413. doi:10.14309/ajg.00000000000152

23. Lichtenstein GR, Loftus EV, Isaacs KL, Regueiro MD, Gerson LB, Sands BE. ACG Clinical Guideline: Management of Crohn's Disease in Adults. *Am J Gastroenterol*. Apr 2018;113(4):481-517. doi:10.1038/ajg.2018.27

24. Arif-Tiwari H, Taylor P, Kalb BT, Martin DR. Magnetic resonance enterography in inflammatory bowel disease. *Applied Radiology*. 2019;48(1):9-16.

25. American College of Radiology. ACR Appropriateness Criteria[®] Crohn Disease. American College of Radiology. Updated 2019. Accessed November 15, 2022.

https://acsearch.acr.org/docs/69470/Narrative/

26. Bedewi MA, El-sharkawy M. Imaging of Hernias. Hernia. 2017;30:31.

27. Lassandro F, Iasiello F, Pizza NL, et al. Abdominal hernias: Radiological features. *World J Gastrointest Endosc*. Jun 16 2011;3(6):110-7. doi:10.4253/wjge.v3.i6.110



28. Miller J, Cho J, Michael MJ, Saouaf R, Towfigh S. Role of imaging in the diagnosis of occult hernias. *JAMA Surg*. Oct 2014;149(10):1077-80. doi:10.1001/jamasurg.2014.484

29. Robinson A, Light D, Kasim A, Nice C. A systematic review and meta-analysis of the role of radiology in the diagnosis of occult inguinal hernia. *Surg Endosc*. Jan 2013;27(1):11-8. doi:10.1007/s00464-012-2412-3

30. Halligan S, Parker SG, Plumb AAO, et al. Use of imaging for pre- and post-operative characterisation of ventral hernia: systematic review. *Br J Radiol*. Sep 2018;91(1089):20170954. doi:10.1259/bjr.20170954

 Lee SC, Endo Y, Potter HG. Imaging of Groin Pain: Magnetic Resonance and Ultrasound Imaging Features. *Sports Health*. Sep/Oct 2017;9(5):428-435. doi:10.1177/1941738117694841
 Paksoy M, Sekmen Ü. Sportsman hernia; the review of current diagnosis and treatment modalities. *Ulus Cerrahi Derg*. 2016;32(2):122-9. doi:10.5152/ucd.2015.3132

33. American College of Radiology. ACR Appropriateness Criteria[®] Hernia. American College of Radiology. Updated 2022. Accessed March 2, 2023.

https://acsearch.acr.org/docs/3158169/Narrative/

34. American College of Radiology. ACR Appropriateness Criteria® Stress (Fatigue/Insufficiency) Fracture, Including Sacrum, Excluding Other Vertebrae. American College of Radiology (ACR). Updated 2016. Accessed December 28, 2022. https://acsearch.acr.org/docs/69435/Narrative/

35. American College of Radiology. ACR Appropriateness Criteria[®] Osteonecrosis of the Hip. American College of Radiology. Updated 2022. Accessed December 28, 2022.

https://acsearch.acr.org/docs/69420/Narrative/

36. Jans L, Van Praet L, Elewaut D, et al. MRI of the SI joints commonly shows noninflammatory disease in patients clinically suspected of sacroiliitis. *Eur J Radiol*. Jan 2014;83(1):179-84. doi:10.1016/j.ejrad.2013.10.001

37. Muniz Neto FJ, Kihara Filho EN, Miranda FC, Rosemberg LA, Santos DCB, Taneja AK. Demystifying MR Neurography of the Lumbosacral Plexus: From Protocols to Pathologies. *Biomed Res Int*. 2018;2018:9608947. doi:10.1155/2018/9608947

38. American College of Radiology. ACR Appropriateness Criteria[®] Plexopathy. American College of Radiology (ACR). Updated 2021. Accessed December 28, 2022. https://acsearch.acr.org/docs/69487/Narrative/

39. Wadhwa V, Hamid AS, Kumar Y, Scott KM, Chhabra A. Pudendal nerve and branch neuropathy: magnetic resonance neurography evaluation. *Acta Radiol*. Jun 2017;58(6):726-733. doi:10.1177/0284185116668213

40. Ally RM, Velleman MD, Suleman FE. Meralgia paresthetica: Now showing on 3T magnetic resonance neurography. *SA J Radiol*. 2019;23(1):1745. doi:10.4102/sajr.v23i1.1745

41. Cheatham SW, Kolber MJ, Salamh PA. Meralgia paresthetica: a review of the literature. *Int J Sports Phys Ther*. Dec 2013;8(6):883-93.

42. Ro TH, Edmonds L. Diagnosis and Management of Piriformis Syndrome: A Rare Anatomic Variant Analyzed by Magnetic Resonance Imaging. *J Clin Imaging Sci*. 2018;8:6. doi:10.4103/jcis.JCIS_58_17

43. Khosa F, Krinsky G, Macari M, Yucel EK, Berland LL. Managing incidental findings on abdominal and pelvic CT and MRI, Part 2: white paper of the ACR Incidental Findings Committee II on vascular findings. *J Am Coll Radiol*. Oct 2013;10(10):789-94. doi:10.1016/j.jacr.2013.05.021
44. Uberoi R, Tsetis D, Shrivastava V, Morgan R, Belli AM. Standard of practice for the interventional management of isolated iliac artery aneurysms. *Cardiovasc Intervent Radiol*. Feb

2011;34(1):3-13. doi:10.1007/s00270-010-0055-0

45. Nicholson BD, Thompson MJ, Hobbs FDR, et al. Measured weight loss as a precursor to cancer diagnosis: retrospective cohort analysis of 43 302 primary care patients. *J Cachexia Sarcopenia Muscle*. Oct 2022;13(5):2492-2503. doi:10.1002/jcsm.13051

46. Wong CJ. Involuntary weight loss. *Med Clin North Am*. May 2014;98(3):625-43. doi:10.1016/j.mcna.2014.01.012

47. Gaddey HL, Holder K. Unintentional weight loss in older adults. *Am Fam Physician*. May 1 2014;89(9):718-22.

48. Brown I, Finnigan NA. Fever of Unknown Origin. StatPearls Publishing. Updated August 22, 2022. Accessed November 19, 2022. https://www.ncbi.nlm.nih.gov/books/NBK532265/
49. Runowska M, Majewski D, Puszczewicz M. Retroperitoneal fibrosis - the state-of-the-art. *Reumatologia*. 2016;54(5):256-263. doi:10.5114/reum.2016.63667

50. Hoshino Y, Machida M, Shimano Si, et al. Unilateral Leg Swelling: Differential Diagnostic Issue Other than Deep Vein Thrombosis. *Journal of General and Family Medicine*. 2016;17(4):311-314.

51. Ibrahim W, Al Safran Z, Hasan H, Zeid WA. Endovascular management of may-thurner syndrome. *Ann Vasc Dis*. 2012;5(2):217-21. doi:10.3400/avd.cr.12.00007

52. Wu WL, Tzeng WS, Wu RH, et al. Comprehensive MDCT evaluation of patients with suspected May-Thurner syndrome. *AJR Am J Roentgenol*. Nov 2012;199(5):W638-45. doi:10.2214/ajr.11.8040

 Schlegel PN, Sigman M, Collura B, et al. Diagnosis and Treatment of Infertility in Men: AUA/ASRM Guideline Part I. *J Urol*. Jan 2021;205(1):36-43. doi:10.1097/ju.000000000001521
 Gerull S, Medinger M, Heim D, Passweg J, Stern M. Evaluation of the Pretransplantation Workup before Allogeneic Transplantation. *Biology of Blood and Marrow Transplantation*. 2014/11/01/ 2014;20(11):1852-1856. doi:https://doi.org/10.1016/j.bbmt.2014.06.029

55. Kaste SC, Kaufman RA, Sunkara A, et al. Routine pre- and post-hematopoietic stem cell transplant computed tomography of the abdomen for detecting invasive fungal infection has limited value. *Biol Blood Marrow Transplant*. Jun 2015;21(6):1132-5.

doi:10.1016/j.bbmt.2015.02.023

56. Varshney N, Kebede AA, Owusu-Dapaah H, Lather J, Kaushik M, Bhullar JS. A Review of Von Hippel-Lindau Syndrome. *J Kidney Cancer VHL*. 2017;4(3):20-29. doi:10.15586/jkcvhl.2017.88
57. Kamilaris CDC, Stratakis CA. Multiple Endocrine Neoplasia Type 1 (MEN1): An Update and the Significance of Early Genetic and Clinical Diagnosis. *Front Endocrinol (Lausanne)*. 2019;10:339. doi:10.3389/fendo.2019.00339

58. American College of Radiology. ACR Appropriateness Criteria[®] Acute Pelvic Pain in the Reproductive Age Group. American College of Radiology. Updated 2015. Accessed December 28, 2022. https://acsearch.acr.org/docs/69503/narrative/

59. Kolon TF, Herndon CD, Baker LA, et al. Evaluation and treatment of cryptorchidism: AUA guideline. *J Urol*. Aug 2014;192(2):337-45. doi:10.1016/j.juro.2014.05.005

60. American College of Radiology. ACR Appropriateness Criteria® Abnormal Uterine Bleeding. American College of Radiology (ACR). Updated 2020. Accessed December 28, 2022. https://acsearch.acr.org/docs/69458/Narrative/

61. Deshmukh SP, Gonsalves CF, Guglielmo FF, Mitchell DG. Role of MR imaging of uterine leiomyomas before and after embolization. *Radiographics*. Oct 2012;32(6):E251-81. doi:10.1148/rg.326125517

62. Siegelman ES, Oliver ER. MR imaging of endometriosis: ten imaging pearls. *Radiographics*. Oct 2012;32(6):1675-91. doi:10.1148/rg.326125518

63. American College of Radiology. ACR Appropriateness Criteria® Female Infertility. American College of Radiology. Updated 2019. Accessed December 28, 2022.

https://acsearch.acr.org/docs/3093336/Narrative/

64. Cunningham RK, Horrow MM, Smith RJ, Springer J. Adenomyosis: A Sonographic Diagnosis. *Radiographics*. Sep-Oct 2018;38(5):1576-1589. doi:10.1148/rg.2018180080

65. Kilcoyne A, Shenoy-Bhangle AS, Roberts DJ, Sisodia RC, Gervais DA, Lee SI. MRI of Placenta Accreta, Placenta Increta, and Placenta Percreta: Pearls and Pitfalls. *AJR Am J Roentgenol*. Jan 2017;208(1):214-221. doi:10.2214/ajr.16.16281

66. Kirkham A. MRI of the penis. *Br J Radiol*. Nov 2012;85 Spec No 1(Spec Iss 1):S86-93. doi:10.1259/bjr/63301362

67. Parker RA, 3rd, Menias CO, Quazi R, et al. MR Imaging of the Penis and Scrotum. *Radiographics*. Jul-Aug 2015;35(4):1033-50. doi:10.1148/rg.2015140161

68. Dwarkasing RS, Dinkelaar W, Hop WC, Steensma AB, Dohle GR, Krestin GP. MRI evaluation of urethral diverticula and differential diagnosis in symptomatic women. *AJR Am J Roentgenol*. Sep 2011;197(3):676-82. doi:10.2214/ajr.10.6144

69. Knuttinen MG, Xie K, Jani A, Palumbo A, Carrillo T, Mar W. Pelvic venous insufficiency: imaging diagnosis, treatment approaches, and therapeutic issues. *AJR Am J Roentgenol*. Feb 2015;204(2):448-58. doi:10.2214/ajr.14.12709

70. Buddha S, Menias CO, Katabathina VS. Imaging of urachal anomalies. *Abdom Radiol (NY)*. Dec 2019;44(12):3978-3989. doi:10.1007/s00261-019-02205-x

71. Parada Villavicencio C, Adam SZ, Nikolaidis P, Yaghmai V, Miller FH. Imaging of the Urachus: Anomalies, Complications, and Mimics. *Radiographics*. Nov-Dec 2016;36(7):2049-2063. doi:10.1148/rg.2016160062

72. Wald A, Bharucha AE, Cosman BC, Whitehead WE. ACG clinical guideline: management of benign anorectal disorders. *Am J Gastroenterol*. Aug 2014;109(8):1141-57; (Quiz) 1058. doi:10.1038/ajg.2014.190

73. Benn DE, Robinson BG, Clifton-Bligh RJ. 15 YEARS OF PARAGANGLIOMA: Clinical manifestations of paraganglioma syndromes types 1-5. *Endocr Relat Cancer*. Aug 2015;22(4):T91-103. doi:10.1530/erc-15-0268

74. Hosseinzadeh K, Oto A, Allen BC, et al. ACR Appropriateness Criteria(®) Hematospermia. *J Am Coll Radiol*. May 2017;14(5s):S154-s159. doi:10.1016/j.jacr.2017.02.023



75. Davis DL, Morrison JJ. Hip Arthroplasty Pseudotumors: Pathogenesis, Imaging, and Clinical Decision Making. *J Clin Imaging Sci*. 2016;6:17. doi:10.4103/2156-7514.181493

76. Yanny S, Cahir JG, Barker T, et al. MRI of aseptic lymphocytic vasculitis-associated lesions in metal-on-metal hip replacements. *AJR Am J Roentgenol*. Jun 2012;198(6):1394-402. doi:10.2214/ajr.11.7504

77. Prayer D, Malinger G, Brugger PC, et al. ISUOG Practice Guidelines: performance of fetal magnetic resonance imaging. *Ultrasound Obstet Gynecol*. May 2017;49(5):671-680. doi:10.1002/uog.17412

78. ACR-SPR Practice Parameter for the Safe and Optimal Performance of Fetal Magnetic Resonance Imaging (MRI). American College of Radiology (ACR), Society for Pediatric Radiology (SPR). Updated 2020. Accessed December 28, 2022. https://www.acr.org/-/media/ACR/Files/Practice-Parameters/MR-Fetal.pdf

79. Weinreb JC, Barentsz JO, Choyke PL, et al. PI-RADS[®] Prostate Imaging – Reporting and Data System Version 2.1. American College of Radiology (ACR). Updated 2019. Accessed December 28, 2022. https://www.acr.org/-/media/ACR/Files/RADS/PI-RADS/PIRADS-V2-1.pdf

80. Last AR, Hulbert K. Chronic low back pain: evaluation and management. *Am Fam Physician*. Jun 15 2009;79(12):1067-74.

81. American College of Radiology. ACR Appropriateness Criteria[®] Low Back Pain. American College of Radiology (ACR). Updated 2021. Accessed January 29, 2023. https://acsearch.acr.org/docs/69483/Narrative/

82. Tasian GE, Copp HL, Baskin LS. Diagnostic imaging in cryptorchidism: utility, indications, and effectiveness. *J Pediatr Surg*. Dec 2011;46(12):2406-13. doi:10.1016/j.jpedsurg.2011.08.008
83. Tahmasebi F, Nath R, Sokolovsky N, Scaoli J, Boley J, Mehra G. Incidental finding of raised CA125: a cause for concern. *Crit Care Obst Gyne*. 2018;5(01):1-5.

POLICY HISTORY

 Prostate cancer: updated guidance based on new NCCN criteria IBD: clarified indications Hernia: added indication for deep pelvic hernia Musculoskeletal: additional guidance provided for hip imaging, non-diagnostic requests added, corrected statement requiring
Musculoskeletal: additional guidance provided for hip imaging,
abnormal x-ray to requiring prior x-ray
• Other: specified guidance for weight loss, paraneoplastic syndrome, edema; added indications for thrombocytopenia, gestational trophoblastic disease, cancer predisposition syndromes
 Aneurysm: added section about non-aortic vascular disease Transplant: added section
 General Information moved to beginning of guideline with added statement on clinical indications not addressed in this guideline Added statement regarding further evaluation of indeterminate findings on prior imaging
Aligned sections across body imaging guidelines
 Added when MRI is requested to potentially avoid a prostate biopsy Added abnormal incidental pelvic lymph nodes when follow-up is recommended based on prior imaging (initial 3-month follow-up) Within section concerning evaluation of suspected infection or inflammatory disease, added: Suspected peritonitis (typically needing to include MRI Abd) with abd pain, tenderness to palpation, and at least one of the following: Rebound, guarding or rigid abdomen, OR Severe tenderness to palpation over entire abdomen Complications of diverticulitis with severe abdominal pain or severe tenderness or mass, not responding to antibiotic treatment (prior imaging study is not required for diverticulitis diagnosis)

 Removed "For evaluation of suspected pelvic floor weakness in women with functional disorders, such as urinary or fecal incontinence, obstructed defecation, and pelvic organ prolapse" from "Other Indications for a Pelvic MRI"
 Added B symptoms to "Other Indications for a Pelvic MRI"

Page **20** of **21** Pelvis MRI



Reviewed / Approved by NIA Clinical Guideline Committee

Disclaimer: National Imaging Associates, Inc. (NIA) authorization policies do not constitute medical advice and are not intended to govern or otherwise influence the practice of medicine. These policies are not meant to supplant your normal procedures, evaluation, diagnosis, treatment and/or care plans for your patients. Your professional judgement must be exercised and followed in all respects with regard to the treatment and care of your patients. These policies apply to all Evolent Health LLC subsidiaries including, but not limited to, National Imaging Associates ("NIA"). The policies constitute only the reimbursement and coverage guidelines of NIA. Coverage for services varies for individual members in accordance with the terms and conditions of applicable Certificates of Coverage, Summary Plan Descriptions, or contracts with governing regulatory agencies. NIA reserves the right to review and update the guidelines at its sole discretion. Notice of such changes, if necessary, shall be provided in accordance with the terms and conditions of provider agreements and any applicable laws or regulations.





*National Imaging Associates, Inc.		
Clinical guidelines	Original Date: May 2008	
PELVIS MRA/MRV (Angiography/Venography)		
CPT Codes: 72198	Last Revised Date: March 2023	
Guideline Number: NIA_CG_039	Implementation Date: January 2024	

GENERAL INFORMATION

- It is an expectation that all patients receive care/services from a licensed clinician. All
 appropriate supporting documentation, including recent pertinent office visit notes, laboratory
 data, and results of any special testing must be provided. If applicable: All prior relevant imaging
 results and the reason that alternative imaging cannot be performed must be included in the
 documentation submitted.
- Where a specific clinical indication is not directly addressed in this guideline, medical necessity
 determination will be made based on widely accepted standard of care criteria. These criteria
 are supported by evidence-based or peer-reviewed sources such as medical literature, societal
 guidelines and state/national recommendations.

IMPORTANT NOTE: Abdomen/Pelvis Magnetic Resonance Angiography (MRA) with Lower Extremity MRA Runoff Requests: Two authorization requests are required, one Abdomen MRA, CPT code 74185 and one for Lower Extremity MRA, CPT code 73725 (a separate Pelvic MRA request is not required). This will provide imaging of the abdomen, pelvis, and both legs.

INDICATIONS FOR PELVIS MR ANGIOGRAPHY / MR VENOGRAPHY (MRA/MRV)

Arterial

Evaluation of known or suspected pelvic vascular disease

Abdominal Aortic Aneurysm (AAA) (also approve Abdomen MRA):

- For **asymptomatic** known or suspected abdominal aortic aneurysms, **ultrasound** should be done prior to advanced imaging. Only when the ultrasound is inconclusive, is advanced imaging with CT or MRI needed
- For **symptomatic** known or suspected AAA (such as recent-onset abdominal pain or back pain, particularly in the presence of a pulsatile or epigastric mass, suspected dissection, or significant risk factors for AAA) CTA/MRA is appropriate and generally preferred over CT/MRI. (If contrast is contraindicated or other clinical indications for

abdomen and/or pelvic imaging are present, then CT/MR may be approved rather than CTA/MRA)

• If there is known complex vascular anatomy, CTA/MRA may be needed.

Other vascular abnormalities seen on prior imaging studies:

- Initial evaluation of inconclusive vascular findings on prior imaging
- Follow-up of known visceral vascular conditions in the pelvis (such as aneurysm, dissection, compression syndromes, arteriovenous malformations (AVMs), fistulas, intramural hematoma, and vasculitis)
- For assessment in patients with spontaneous coronary artery dissection (SCAD), can be done at time of coronary angiography (also approve MRA abdomen)¹
- Vascular invasion or displacement by tumor (conventional CT or MRI also appropriate)²
- For known large vessel diseases (inferior vena cava or iliac arteries/veins), e.g., aneurysm/dissection (non-aortic disease), arteriovenous malformations (AVMs), and fistulas, intramural hematoma, and vasculitis³⁻⁵
 - Surveillance is done with ultrasound at intervals similar to AAA, however, CTA/MRA rather than CT/MRI is needed for non-aortic disease when ultrasound is inconclusive⁶
- Follow-up of iliac artery aneurysm when ultrasound is inconclusive and CI to CTA is provided (see <u>Background</u>)
- Suspected complications of known aneurysm as evidenced by clinical findings such as new onset of pelvic pain

Vascular ischemia or hemorrhage:

- To determine the vascular source of retroperitoneal hematoma or hemorrhage when CT is insufficient to determine the source and CTA is contraindicated (may also approve Abdomen MRA; CT rather than MRA/CTA is the modality of choice for diagnosing hemorrhage)⁷
- For evaluation of known or suspected mesenteric ischemia/ischemic colitis when CTA is contraindicated (can approve MRA abdomen and pelvis)⁸

For patients at increased risk for vascular abnormalities (CTA or MRA):

- For patients with fibromuscular dysplasia (FMD), a one-time vascular study of the abdomen and pelvis⁹
- For patients with vascular Ehlers-Danlos syndrome or Marfan syndrome, a one-time vascular study of the abdomen and pelvis
- For Loeys-Dietz, imaging at diagnosis and then every two years, more frequently if abnormalities are found (Imaging may include head, neck, chest, abdomen and pelvis)^{10,}
 ¹¹

Venous



- For evaluation of suspected pelvic vascular disease or pelvic congestive syndrome when findings on ultrasound are indeterminate (MR or CT venography (CTV) may be used as the initial study for evaluating pelvic thrombosis or thrombophlebitis)^{12, 13}
- For unexplained lower extremity edema (typically unilateral or asymmetric) with negative or inconclusive ultrasound¹⁴
- For evaluation of venous thrombus in the inferior vena cava¹⁵
- Venous thrombosis if previous studies have not resulted in a clear diagnosis¹⁶
- Vascular invasion or displacement by tumor (Conventional CT or MRI also appropriate)²
- For known/suspected May-Thurner Syndrome (iliac vein compression syndrome)^{17, 18}

Pre-operative evaluation¹⁹⁻²¹

- Evaluation prior to interventional vascular for luminal patency versus restenosis due to conditions such as atherosclerosis, thromboembolism, and intimal hyperplasia
- Evaluation prior to endovascular aneurysm repair (EVAR)
- Imaging of the deep inferior epigastric arteries for surgical planning (breast reconstruction surgery) include CTA/MRA abdomen
- Prior to uterine artery embolization for fibroids²²
- Prior to solid organ transplantation when vascular anatomy is needed

Post-operative or post-procedural evaluation

- Post-operative complications of renal transplant allograft²³
- Endovascular/interventional vascular procedures for luminal patency versus restenosis due to conditions such as atherosclerosis, thromboembolism, and intimal hyperplasia
- Post-operative complications, e.g., pseudoaneurysms related to surgical bypass grafts, vascular stents, and stent-grafts in the pelvis
- Follow-up for post-endovascular repair (EVAR) or open repair of abdominal aortic aneurysm (AAA)²⁴ or abdominal extent of iliac artery aneurysms (**CT preferred** unless MRA/CTA is needed for procedural planning or to evaluate complex anatomy)
 - Routine, baseline study (post-op/intervention) is warranted within the first month after EVAR:
 - Repeat in 6 months if type II endoleak is seen (continue every 6 months x 24 months, then annually)
 - Repeat in 12 months if no endoleak or sac enlargement is seen
 - If neither endoleak nor AAA enlargement is seen on imaging one year after EVAR, CT is needed only if US is inconclusive for annual surveillance (until year 5 as below)
 - Non-contrast CT of entire aorta (abdomen and pelvis) is needed every 5 years after open repair of AAA or EVAR
 - If symptomatic or imaging shows increasing, or new findings related to stent graft – more frequent imaging may be needed

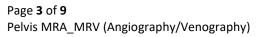



- For suspected complication such as: new-onset lower extremity claudication, ischemia, or reduction in ABI after aneurysm repair
- Follow-up study may be needed to help evaluate a patient's progress after treatment, procedure, intervention, or surgery. Documentation requires a medical reason that clearly indicates why additional imaging is needed for the type and area(s) requested.

Other Indications

Further evaluation of indeterminate findings on prior imaging (unless follow up is otherwise specified within the guideline):

- For initial evaluation of an inconclusive finding on a prior imaging report that requires further clarification
- One follow-up exam of a prior indeterminate MR/CT finding to ensure no suspicious interval change has occurred. (No further surveillance unless specified as highly suspicious or change was found on last follow-up exam)

Chest MRA, Abdomen MRA, or Abdomen/Pelvis MRA combo

- Acute aortic dissection (CTA or CT preferred)
- Takayasu's arteritis
- Marfan syndrome
- Loeys-Dietz syndrome
- Spontaneous coronary artery dissection (SCAD)
- Vascular Ehlers-Danlos syndrome
- Post-operative complications
- Significant post-traumatic or post-procedural vascular complications reasonably expected to involve the chest and/or abdomen and/or pelvis

BACKGROUND

Magnetic resonance angiography (MRA) generates images of the arteries that can be evaluated for evidence of stenosis, occlusion, or aneurysms. It is used to evaluate the arteries of the abdominal aorta and the renal arteries. Contrast-enhanced MRA requires the injection of a contrast agent which results in very high-quality images. It does not use ionizing radiation, allowing MRA to be used for follow-up evaluations.

OVERVIEW

Bruits: Blowing vascular sounds heard over partially occluded blood vessels. Abdominal bruits may indicate partial obstruction of the aorta or other major arteries such as the renal, iliac, or femoral arteries. Associated risks include but are not limited to; renal artery stenosis, aortic aneurysm, atherosclerosis, AVM, or coarctation of aorta.



MRA and Chronic Mesenteric Ischemia – Contrast-enhanced MRA is used for the evaluation of chronic mesenteric ischemia, including treatment follow-up. Chronic mesenteric ischemia is usually caused by severe atherosclerotic disease of the mesenteric arteries, e.g., celiac axis, superior mesenteric artery, inferior mesenteric artery. At least two of the arteries are usually affected before the occurrence of symptoms such as abdominal pain after meals and weight loss. MRA is the technique of choice for the evaluation of chronic mesenteric ischemia in patients with impaired renal function.

MRA and Abdominal Aortic Aneurysm Repair – MRA may be performed before endovascular repair of an abdominal aortic aneurysm. Endovascular repair of abdominal aortic aneurysm is a minimally invasive alternative to open surgical repair, and its success depends on precise measurement of the dimensions of the aneurysm and vessels. This helps to determine selection of an appropriate stent-graft diameter and length to minimize complications, such as endoleakage. MRA provides images of the aorta and branches in multiple 3D projections and may help to determine the dimensions needed for placement of an endovascular aortic stent graft. MRA is noninvasive and rapid and may be used in patients with renal impairment.

Iliac aneurysm ultrasound screening intervals:

- Aneurysm size 2.0-2.9 cm, every 3 years
- Aneurysm size 3.0-3.4 cm, annually
- Aneurysm size > 3.5 cm, every 6 months⁶

MRI/CT and acute hemorrhage: MRI is not indicated and MRA/MRV (MR Angiography/ Venography) is rarely indicated for evaluation of intraperitoneal or retroperitoneal hemorrhage, particularly in the acute setting. CT is the study of choice due to its availability, speed of the study, and less susceptibility to artifact from patient motion. Advances in technology have allowed conventional CT to not just detect hematomas but also the source of acute vascular extravasation. In special cases, finer vascular detail to assess the specific source vessel responsible for hemorrhage may require the use of CTA. CTA in the diagnosis of lower gastrointestinal bleeding is such an example.²⁵

MRA/MRV is often utilized in non-acute situations to assess vascular structure involved in atherosclerotic disease and its complications, vasculitis, venous thrombosis, vascular congestion, or tumor invasion. Although some of these conditions may be associated with hemorrhage, it is usually not the primary reason why MRI/MRA/MRV is selected for the evaluation. A special condition where MRI may be superior to CT for evaluating hemorrhage is to detect an underlying neoplasm as the cause of bleeding.⁷



REFERENCES

1. Crousillat DR, Wood MJ. Spontaneous Coronary Artery Dissection: An Update for the Interventionalist. HMP Global Learning Network. Updated March 2020. Accessed December 28, 2022, 2022. https://www.hmpgloballearningnetwork.com/site/cathlab/content/spontaneous-coronary-artery-dissection-update-interventionalist

2. Čertík B, Třeška V, Moláček J, Šulc R. How to proceed in the case of a tumour thrombus in the inferior vena cava with renal cell carcinoma. *Cor et Vasa*. 2015/04/01/ 2015;57(2):e95-e100. doi:https://doi.org/10.1016/j.crvasa.2015.02.015

3. Thakur V, Inampudi P, Pena CS. Imaging of mesenteric ischemia. *Applied Radiol* 2018;47(2):13-18.

4. Harvin HJ, Verma N, Nikolaidis P, et al. ACR Appropriateness Criteria([®]) Renovascular Hypertension. *J Am Coll Radiol*. Nov 2017;14(11s):S540-s549. doi:10.1016/j.jacr.2017.08.040

5. American College of Radiology. ACR Appropriateness Criteria[®] Noncerebral Vasculitis. American College of Radiology (ACR). Updated 2021. Accessed November 20, 2022. https://acsearch.acr.org/docs/3158180/Narrative/

6. Wanhainen A, Verzini F, Van Herzeele I, et al. Editor's Choice - European Society for Vascular Surgery (ESVS) 2019 Clinical Practice Guidelines on the Management of Abdominal Aorto-iliac Artery Aneurysms. *Eur J Vasc Endovasc Surg*. Jan 2019;57(1):8-93. doi:10.1016/j.ejvs.2018.09.020

7. Abe T, Kai M, Miyoshi O, Nagaie T. Idiopathic Retroperitoneal Hematoma. *Case Rep Gastroenterol*. Sep 11 2010;4(3):318-322. doi:10.1159/000320590

8. American College of Radiology. ACR Appropriateness Criteria[®] Imaging of Mesenteric Ischemia. American College of Radiology. Updated 2018. Accessed November 19, 2022. https://acsearch.acr.org/docs/70909/Narrative/

9. Kadian-Dodov D, Gornik HL, Gu X, et al. Dissection and Aneurysm in Patients With Fibromuscular Dysplasia: Findings From the U.S. Registry for FMD. *J Am Coll Cardiol*. Jul 12 2016;68(2):176-85. doi:10.1016/j.jacc.2016.04.044

10. Chu LC, Johnson PT, Dietz HC, Fishman EK. CT angiographic evaluation of genetic vascular disease: role in detection, staging, and management of complex vascular pathologic conditions. *AJR Am J Roentgenol*. May 2014;202(5):1120-9. doi:10.2214/ajr.13.11485

11. MacCarrick G, Black JH, 3rd, Bowdin S, et al. Loeys-Dietz syndrome: a primer for diagnosis and management. *Genet Med*. Aug 2014;16(8):576-87. doi:10.1038/gim.2014.11

12. Bookwalter CA, VanBuren WM, Neisen MJ, Bjarnason H. Imaging Appearance and Nonsurgical Management of Pelvic Venous Congestion Syndrome. *Radiographics*. Mar-Apr 2019;39(2):596-608. doi:10.1148/rg.2019180159

13. Knuttinen MG, Xie K, Jani A, Palumbo A, Carrillo T, Mar W. Pelvic venous insufficiency: imaging diagnosis, treatment approaches, and therapeutic issues. *AJR Am J Roentgenol*. Feb 2015;204(2):448-58. doi:10.2214/ajr.14.12709

14. Hoshino Y, Machida M, Shimano Si, et al. Unilateral Leg Swelling: Differential Diagnostic Issue Other than Deep Vein Thrombosis. *Journal of General and Family Medicine*. 2016;17(4):311-314.



15. Aw-Zoretic J, Collins JD. Considerations for Imaging the Inferior Vena Cava (IVC) with/without IVC Filters. *Semin Intervent Radiol*. Jun 2016;33(2):109-21. doi:10.1055/s-0036-1583207

16. American College of Radiology. ACR Appropriateness Criteria[®] Suspected Lower Extremity Deep Vein Thrombosis. American College of Radiology. Updated 2018. Accessed January 23, 2023. https://acsearch.acr.org/docs/69416/Narrative/

17. Kalu S, Shah P, Natarajan A, Nwankwo N, Mustafa U, Hussain N. May-thurner syndrome: a case report and review of the literature. *Case Rep Vasc Med*. 2013;2013:740182. doi:10.1155/2013/740182

18. Shammas NW, Jones-Miller S, Kovach T, et al. Predicting Significant Iliac Vein Compression Using a Probability Scoring System Derived From Minimal Luminal Area on Computed Tomography Angiography in Patients 65 Years of Age or Younger. *J Invasive Cardiol*. Jan 2021;33(1):E16-e18.

19. American College of Radiology. ACR Appropriateness Criteria[®] Imaging for Transcatheter Aortic Valve Replacement. American College of Radiology. Updated 2017. Accessed November 16, 2022. https://acsearch.acr.org/docs/3082594/Narrative/

20. American College of Radiology. ACR Appropriateness Criteria[®] Imaging of Deep Inferior Epigastric Arteries for Surgical Planning (Breast Reconstruction Surgery). American College of Radiology. Updated 2022. Accessed November 16, 2022.

https://acsearch.acr.org/docs/3101591/Narrative/

21. American College of Radiology. ACR Appropriateness Criteria[®] Abdominal Aortic Aneurysm: Interventional Planning and Follow-up. American College of Radiology. Updated 2017. Accessed December 28, 2022. https://acsearch.acr.org/docs/70548/Narrative/

22. Maciel C, Tang YZ, Sahdev A, Madureira AM, Vilares Morgado P. Preprocedural MRI and MRA in planning fibroid embolization. *Diagn Interv Radiol*. Mar-Apr 2017;23(2):163-171. doi:10.5152/dir.2016.16623

23. Bultman EM, Klaers J, Johnson KM, et al. Non-contrast enhanced 3D SSFP MRA of the renal allograft vasculature: a comparison between radial linear combination and Cartesian inflow-weighted acquisitions. *Magn Reson Imaging*. Feb 2014;32(2):190-5. doi:10.1016/j.mri.2013.10.004

24. Chaikof EL, Dalman RL, Eskandari MK, et al. The Society for Vascular Surgery practice guidelines on the care of patients with an abdominal aortic aneurysm. *J Vasc Surg*. Jan 2018;67(1):2-77.e2. doi:10.1016/j.jvs.2017.10.044

25. Clerc D, Grass F, Schäfer M, Denys A, Demartines N, Hübner M. Lower gastrointestinal bleeding-Computed Tomographic Angiography, Colonoscopy or both? *World J Emerg Surg*. 2017;12:1. doi:10.1186/s13017-016-0112-3



POLICY HISTORY

Date	Summary
March 2023	 Aneurysm: specified guidance on initial imaging and screening intervals with emphasis on requiring ultrasound on initial imaging and indications for advanced imaging, specified guidance on post- repair imaging Other vascular abnormalities: clarified indication for non-aortic vascular conditions
	 Transplant: added section General Information moved to beginning of guideline with added statement on clinical indications not addressed in this guideline Added statement regarding further evaluation of indeterminate findings on prior imaging
April 2022	 Added "(abdomen and pelvis MRA when CTA is inconclusive or cannot be performed)



Reviewed / Approved by NIA Clinical Guideline Committee

Disclaimer: National Imaging Associates, Inc. (NIA) authorization policies do not constitute medical advice and are not intended to govern or otherwise influence the practice of medicine. These policies are not meant to supplant your normal procedures, evaluation, diagnosis, treatment and/or care plans for your patients. Your professional judgement must be exercised and followed in all respects with regard to the treatment and care of your patients. These policies apply to all Evolent Health LLC subsidiaries including, but not limited to, National Imaging Associates ("NIA"). The policies constitute only the reimbursement and coverage guidelines of NIA. Coverage for services varies for individual members in accordance with the terms and conditions of applicable Certificates of Coverage, Summary Plan Descriptions, or contracts with governing regulatory agencies. NIA reserves the right to review and update the guidelines at its sole discretion. Notice of such changes, if necessary, shall be provided in accordance with the terms and conditions of provider agreements and any applicable laws or regulations.

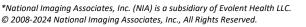





*National Imaging Associates, Inc.		
Clinical guidelines	Original Date: September 1997	
UPPER EXTREMITY CT		
(Hand, Wrist, Elbow, Long bone, or Shoulder		
CT)		
CPT Codes: 73200, 73201, 73202	Last Revised Date: May 2023	
Guideline Number: NIA_CG_057-1	Implementation Date: January 2024	

GENERAL INFORMATION

- It is an expectation that all patients receive care/services from a licensed clinician. All appropriate supporting documentation, including recent pertinent office visit notes, laboratory data, and results of any special testing must be provided. If applicable: All prior relevant imaging results and the reason that alternative imaging cannot be performed must be included in the documentation submitted.
- Where a specific clinical indication is not directly addressed in this guideline, medical necessity determination will be made based on widely accepted standard of care criteria. These criteria are supported by evidence-based or peer-reviewed sources such as medical literature, societal guidelines and state/national recommendations.

INDICATIONS FOR UPPER EXTREMITY CT (HAND, WRIST, ARM, ELBOW, OR SHOULDER) (Plain radiographs must precede CT evaluation)

Some indications are for <u>MRI, CT, or MR or CT Arthrogram</u>. More than one should not be approved at the same time.

If a CT Arthrogram fits approvable criteria below, approve as CT.

Joint or muscle pain without positive findings on an orthopedic exam as listed above, after x-ray completed^{1,2} (does not apply to young children). If MRI contraindicated or cannot be performed or requested as a CT arthrogram.

- Persistent joint or musculotendinous pain unresponsive to conservative treatment*, within the last 6 months which includes active medical therapy (physical therapy, chiropractic treatments, and/or physician-supervised exercise**), of at least four (4) weeks, OR
- With progression or worsening of symptoms during the course of conservative treatment

Page **1** of **15** Upper Extremity CT **Joint specific provocative orthopedic examination** and MRI is contraindicated or cannot be performed or requested as a CT arthrogram

Note: With a positive orthopedic sign, an initial x-ray is always preferred. However, it is not required to approve advanced imaging. Any test that suggests joint instability requires further imaging (list is not all inconclusive)

Shoulder³⁻⁶

- Rotator cuff weakness on exam
- Subscapularis tendon tear
 - Belly press off test
 - o Napoleon test
 - o Bear Hug test
 - o Internal rotation lag
 - o Lift-off test
- Supraspinatus tendon tear
 - o Drop Arm
 - o Full Can test
 - Empty Can (aka Jobe or Supraspinatus test)
 - Hawkins or Neer test⁷ (only when ordered by an orthopedic surgeon if there is clear documentation in the records that an actual rotator cuff tear is suspected, and NOT just for the evaluation of impingement)
- Infraspinatus / Teres Minor / Biceps tendon tear
 - External rotation lag sign at 0 and 90 degrees
 - o Pain or weakness with resisted external rotation testing
 - o Hornblower test
 - Popeye sign (if acute finding or for evaluation of surgical correction)
 - Labral tear/ Instability
 - o Grind test
 - o Clunk test
 - Crank test, Compression-rotation test
 - o O'Brien's test
 - Anterior load and shift
 - o Apprehension test
 - Posterior load and shift test
 - o Jerk Test
 - o Sulcus sign

Elbow^{8, 9}

- Biceps tendon
 - Bicipital aponeurosis (BA) flex test
 - o Biceps squeeze test

Page **2** of **15** Upper Extremity CT

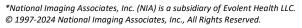



- o Hook test
- Passive forearm pronation test
- Reverse Popeye sign (if acute finding or for evaluation of surgical correction)
- Instability
 - Posterolateral rotatory drawer test
 - Tabletop relocation test
 - Valgus stress
 - Varus stress
 - Milking maneuver
 - Push-up test

Wrist^{10, 11}

- Lunotriquetral ligament
 - Derby Relocation test
 - o Reagan test (lunotriquetral ballottement test)
- TFCC tear
 - o Press test
 - o Ulnar foveal sign/test
 - o Ulnocarpal stress test
- Scaphoid ligament
 - Watson test (scaphoid shift test)
 - Scapholunate ballottement test

Tendon or Muscle Rupture after x-ray¹²⁻¹⁴ (not listed above) If MRI contraindicated or cannot be performed.

• High clinical suspicion of a specific tendon rupture based on mechanism of injury and physical findings (i.e., triceps or pectorals tendon rupture)

Shoulder Dislocations^{15, 16} If MRI contraindicated or cannot be performed <u>unless</u> requested as CT arthrogram or to evaluate glenoid bone stock or size of Hill- Sachs lesion.

Recurrent

Page **3** of **15** Upper Extremity CT

- First time in any of the situations below that increase the risk or repeated dislocation
 - o Glenoid or humeral bone loss on x-ray
 - o Bankart lesion on radiographs
 - 14 40-year-old
 - > 40 with exam findings concerning for rotator cuff tear (i.e., weakness on exam)

Bone Fracture (If MRI contraindicated or cannot be performed)

• Suspected occult scaphoid fracture with snuffbox pain after initial x-ray



- Non scaphoid suspected occult, stress or insufficiency fracture with a negative initial xray¹⁷⁻¹⁹
 - Repeat x-rays in 10-14 days if negative or non-diagnostic
- Pathologic fracture on x-ray or CT²⁰
- Suspected ligamentous/tendon injury with known fractures on x-ray/CT that may require surgery

Fracture Nonunion

Nonunion or delayed union as demonstrated by no healing between two sets of x-rays.
 If a fracture has not healed by 4-6 months, there is delayed union. Incomplete healing by 6-8 months is nonunion.²¹

Osteochondral Lesions (defects, fractures, osteochondritis dissecans) and x-ray completed²²⁻²⁵

• Clinical suspicion based on mechanism of injury and physical findings

Loose bodies or synovial chondromatosis and after x-ray or ultrasound completed

• In the setting of joint pain or mechanical symptoms ²⁶

Osteonecrosis (e.g., Avascular necrosis (AVN)²⁷⁻²⁹ when MRI is contraindicated or cannot be preformed

- To further characterize a prior abnormal x-ray
- Normal x-rays but symptomatic and high-risk (e.g., glucocorticosteroid use, renal transplant recipient, glycogen storage disease, alcohol abuse, 27 sickle cell anemia28)
- Known osteonecrosis to evaluate a contralateral joint after initial x-rays

Joint prosthesis/replacement

 Suspected joint prosthesis loosening or dysfunction, (i.e. pseudotumor formation) after initial x-rays ^{30, 31}

Extremity Mass³²

- Mass or lesion after non-diagnostic x-ray or ultrasound³³ MRI preferred. CT is better than MRI to evaluate mass calcification or bone involvement and may complement or replace MRI³⁴
 - If superficial mass, then ultrasound is the initial study
 - If deep mass, then x-ray is the initial study
- Vascular malformations
 - After initial evaluation with ultrasound and results will change management or for preoperative planning³⁵
 - CTA is also approvable for initial evaluation



Follow up after treatment/embolization

Known Primary Cancer of the Extremity³⁶⁻⁴⁰

- Initial staging primary extremity tumor
- Follow-up of known primary cancer of patient undergoing active treatment within the past year or as per surveillance imaging guidance for that cancer
- Signs or symptoms or imaging findings suspicious for recurrence
- Suspected metastatic disease with signs/symptoms and after initial imaging with radiographs

Further evaluation of indeterminate or questionable findings on prior imaging_and MRI cannot be performed or CT is preferred (i.e., tumor matrix)

- For initial evaluation of an inconclusive finding on a prior imaging report (i.e., x-ray, ultrasound or MRI) that requires further clarification.
- One follow-up exam of a prior indeterminate MR/CT finding to ensure no suspicious interval change has occurred. (No further surveillance unless specified as highly suspicious or change was found on last follow-up exam).

Infection of Bone, Joint or Soft tissue abscess^{41, 42}

MRI and nuclear medicine studies are recommended for acute infection as they are more sensitive in detecting early changes of osteomyelitis.⁴³ CT is better at demonstrating findings of chronic osteomyelitis (sequestra, involucrum, cloaca, sinus tracts) as well as detecting soft tissue gas and foreign bodies.⁴⁴

- Abnormal x-ray or ultrasound
- Negative x-ray but with a clinical suspicion of infection
 - Signs and symptoms of joint or bone infection include:
 - Pain and swelling
 - Decrease range of motion
 - Fever
 - Laboratory findings of infection include any of the following:
 - Elevated ESR or CRP
 - Elevated white blood cell count
 - Positive joint aspiration
- Ulcer (diabetic, pressure, ischemic, traumatic) with signs of infection (redness, warm, swelling, pain, discharge which may range from white to serosanguineous) that is not improving despite treatment and bone, or deep infection is suspected
 - Increased suspicion if size or temperature increases, bone is exposed/positive probe-to-bone test, new areas of breakdown, new smell⁴⁵

Pre-operative/procedural evaluation:

Page **5** of **15** Upper Extremity CT



• Pre-operative evaluation for a planned surgery or procedure

Post-operative/procedural evaluation:

• When imaging, physical, or laboratory findings indicate joint infection, delayed or nonhealing, or other surgical/procedural complications

Inflammatory Arthropathy (e.g., rheumatoid arthritis) and MRI is contraindicated or cannot be performed^{46, 47}

- Further evaluation of an abnormality or non-diagnostic findings on prior imaging
- Initial imaging of a single joint for diagnosis or response to therapy after plain films and appropriate lab tests (e.g., RF, ANA, CRP, ESR)
- To determine change in treatment or when diagnosis is uncertain prior to start of treatment
- Follow-up to determine treatment efficacy in the following:
 - o Early rheumatoid arthritis
 - Advanced rheumatoid arthritis if x-ray and ultrasound are equivocal or noncontributory

Known or suspected inflammatory myopathies (If MRI contraindicated or cannot be performed): (Includes polymyositis, dermatomyositis, immune-mediated necrotizing myopathy, inclusion body myositis)^{48, 49}

- For diagnosis
- For biopsy planning

Crystalline Arthropathy

- Dual-energy CT can be used to characterize crystal deposition disease (i.e. gout) after
 - o Appropriate rheumatological work up and initial x-rays AND
 - After inconclusive joint aspiration or when joint aspiration cannot be performed OR⁵⁰
 - In the setting of extra-articular crystal deposits (i.e., tendons or bursa)

Foreign Body⁵¹

Page **6** of **15** Upper Extremity CT

• Indeterminate x-ray and ultrasound

Peripheral Nerve Entrapment (e.g., carpal tunnel) and MRI is contraindicated or cannot be performed, including any of the following⁵²⁻⁵⁶:

- Abnormal electromyogram or nerve conduction study
- Abnormal x-ray or ultrasound



- Clinical suspicion and failed 4 weeks conservative treatment including at least two of the following (active treatment with physical therapy is not required):
 - Activity modification
 - o Rest, ice, or heat
 - Splinting or orthotics
 - o Medication

Brachial Plexopathy and MRI is contraindicated or cannot be performed^{57, 58}

- If mechanism of injury or EMG/NCV studies are suggestive
- Chest CT is preferred study, but neck and/or shoulder (upper extremity) CT can be approved depending on the suspected location of injury

Pediatrics

• Osteoid Osteoma after an x-ray is done⁵⁹

BACKGROUND

Computed tomography (CT) may be used for the diagnosis, evaluation, and management of conditions of the hand, wrist, elbow, and shoulder. CT is not usually the initial imaging test, but it is performed after standard radiographs. CT is used for preoperative evaluation or to evaluate specific abnormalities of the bones, joints, and soft tissues of the upper extremities.

OVERVIEW

*Conservative Therapy – (Musculoskeletal) should include a multimodality approach consisting of a combination of active and inactive components. Inactive components, such as rest, ice, heat, modified activities, medical devices, (including crutches, immobilizer, metal braces, orthotics, rigid stabilizer, or splints, etc. and not to include neoprene sleeves), medications, injections (bursal, and/or joint, not including trigger point), and diathermy, can be utilized. Active modalities may consist of physical therapy, a physician-supervised home exercise program**, and/or chiropractic care.

****Home Exercise Program - (HEP)** – The following two elements are required to meet guidelines for completion of conservative therapy:

- Information provided on exercise prescription/plan AND
- Follow-up with member with information provided regarding completion of HEP (after suitable 4-week period), or inability to complete HEP due to physical reason- i.e., increased pain, inability to physically perform exercises. (Patient inconvenience or noncompliance without explanation does not constitute "inability to complete" HEP).



Shoulder Dislocation – Glenoid bone loss occurs in anterior shoulder dislocation. Severe degrees of glenoid bone loss are shown on axial radiography, but it can be quantified more definitively using CT. This information is important as it helps to predict the likelihood of further dislocation and the need for bone augmentation surgery. The number of dislocations cannot reliably predict the degree of glenoid bone loss; it is important to quantify glenoid bone loss, initially by arthroscopy and later by CT.

American Academy of Pediatrics "Choosing Wisely" Guidelines advise against ordering advanced imaging studies (MRI or CT) for most musculoskeletal conditions in a child until all appropriate clinical, laboratory and plain radiographic examinations have been completed. "History, physical examination, and appropriate radiographs remain the primary diagnostic modalities in pediatric orthopedics, as they are both diagnostic and prognostic for the great majority of pediatric musculoskeletal conditions. Examples of such conditions would include, but not be limited to, the work up of injury or pain (spine, knees, and ankles), possible infection, and deformity. MRI examinations and other advanced imaging studies frequently require sedation in the young child (5 years old or less) and may not result in appropriate interpretation if clinical correlations cannot be made. Many conditions require specific MRI sequences or protocols best ordered by the specialist who will be treating the patient... if you believe findings warrant additional advanced imaging, discuss with the consulting orthopedic surgeon to make sure the optimal studies are ordered."⁶⁰



REFERENCES

1. Katz JN, Brophy RH, Chaisson CE, et al. Surgery versus physical therapy for a meniscal tear and osteoarthritis. *N Engl J Med*. May 2 2013;368(18):1675-84. doi:10.1056/NEJMoa1301408

2. Mordecai SC, Al-Hadithy N, Ware HE, Gupte CM. Treatment of meniscal tears: An evidence based approach. *World J Orthop*. Jul 18 2014;5(3):233-41. doi:10.5312/wjo.v5.i3.233

3. Bencardino JT, Gyftopoulos S, Palmer WE. Imaging in anterior glenohumeral instability. *Radiology*. Nov 2013;269(2):323-37. doi:10.1148/radiology.13121926

4. Jain NB, Luz J, Higgins LD, et al. The Diagnostic Accuracy of Special Tests for Rotator Cuff Tear: The ROW Cohort Study. *Am J Phys Med Rehabil*. Mar 2017;96(3):176-183. doi:10.1097/phm.000000000000566

5. Loh B, Lim JB, Tan AH. Is clinical evaluation alone sufficient for the diagnosis of a Bankart lesion without the use of magnetic resonance imaging? *Ann Transl Med*. Nov 2016;4(21):419. doi:10.21037/atm.2016.11.22

6. Somerville LE, Willits K, Johnson AM, et al. Clinical Assessment of Physical Examination Maneuvers for Superior Labral Anterior to Posterior Lesions. *Surg J (N Y)*. Oct 2017;3(4):e154-e162. doi:10.1055/s-0037-1606829

7. Balevi Batur E, Bekin Sarıkaya PZ, Kaygısız ME, Albayrak Gezer I, Levendoglu F. Diagnostic Dilemma: Which Clinical Tests Are Most Accurate for Diagnosing Supraspinatus Muscle Tears and Tendinosis When Compared to Magnetic Resonance Imaging? *Cureus*. Jun 2022;14(6):e25903. doi:10.7759/cureus.25903

8. Kane SF, Lynch JH, Taylor JC. Evaluation of elbow pain in adults. *Am Fam Physician*. Apr 15 2014;89(8):649-57.

9. Karbach LE, Elfar J. Elbow Instability: Anatomy, Biomechanics, Diagnostic Maneuvers, and Testing. *J Hand Surg Am*. Feb 2017;42(2):118-126. doi:10.1016/j.jhsa.2016.11.025

10. Pandey T, Slaughter AJ, Reynolds KA, Jambhekar K, David RM, Hasan SA. Clinical orthopedic examination findings in the upper extremity: correlation with imaging studies and diagnostic efficacy. *Radiographics*. Mar-Apr 2014;34(2):e24-40. doi:10.1148/rg.342125061

11. Ruston J, Konan S, Rubinraut E, Sorene E. Diagnostic accuracy of clinical examination and magnetic resonance imaging for common articular wrist pathology. *Acta Orthop Belg*. Aug 2013;79(4):375-80.

12. Garras DN, Raikin SM, Bhat SB, Taweel N, Karanjia H. MRI is unnecessary for diagnosing acute Achilles tendon ruptures: clinical diagnostic criteria. *Clin Orthop Relat Res*. Aug 2012;470(8):2268-73. doi:10.1007/s11999-012-2355-y

Peck J, Gustafson K, Bahner D. Diagnosis of Achilles tendon rupture with ultrasound in the emergency department setting. Images in Academic Medicine: Republication. *International Journal of Academic Medicine*. May 1, 2017 2017;3(3):205-207. doi:10.4103/ijam.Ijam_16_17
 Wilkins R, Bisson LJ. Operative versus nonoperative management of acute Achilles tendon ruptures: a quantitative systematic review of randomized controlled trials. *Am J Sports Med.* Sep 2012;40(9):2154-60. doi:10.1177/0363546512453293



15. Galvin JW, Ernat JJ, Waterman BR, Stadecker MJ, Parada SA. The Epidemiology and Natural History of Anterior Shoulder Instability. *Curr Rev Musculoskelet Med*. Dec 2017;10(4):411-424. doi:10.1007/s12178-017-9432-5

16. Waterman BR, Kilcoyne KG, Parada SA, Eichinger JK. Prevention and management of postinstability glenohumeral arthropathy. *World J Orthop*. Mar 18 2017;8(3):229-241. doi:10.5312/wjo.v8.i3.229

17. Bencardino JT, Stone TJ, Roberts CC, et al. ACR Appropriateness Criteria([®]) Stress (Fatigue/Insufficiency) Fracture, Including Sacrum, Excluding Other Vertebrae. *J Am Coll Radiol*. May 2017;14(5s):S293-s306. doi:10.1016/j.jacr.2017.02.035

18. Sadineni RT, Pasumarthy A, Bellapa NC, Velicheti S. Imaging Patterns in MRI in Recent Bone Injuries Following Negative or Inconclusive Plain Radiographs. *J Clin Diagn Res*. Oct 2015;9(10):Tc10-3. doi:10.7860/jcdr/2015/15451.6685

19. Yin ZG, Zhang JB, Kan SL, Wang XG. Diagnosing suspected scaphoid fractures: a systematic review and meta-analysis. *Clin Orthop Relat Res*. Mar 2010;468(3):723-34. doi:10.1007/s11999-009-1081-6

20. Fayad LM, Kawamoto S, Kamel IR, et al. Distinction of long bone stress fractures from pathologic fractures on cross-sectional imaging: how successful are we? *AJR Am J Roentgenol*. Oct 2005;185(4):915-24. doi:10.2214/ajr.04.0950

21. Morshed S. Current Options for Determining Fracture Union. *Adv Med*. 2014;2014:708574. doi:10.1155/2014/708574

22. Smith TO, Drew BT, Toms AP, Donell ST, Hing CB. Accuracy of magnetic resonance imaging, magnetic resonance arthrography and computed tomography for the detection of chondral lesions of the knee. *Knee Surg Sports Traumatol Arthrosc*. Dec 2012;20(12):2367-79. doi:10.1007/s00167-012-1905-x

23. American College of Radiology. ACR Appropriateness Criteria[®] Acute Trauma to the Knee. American College of Radiology (ACR). Updated 2019. Accessed November 20, 2022. https://acsearch.acr.org/docs/69419/Narrative/

24. van Dijk CN, Reilingh ML, Zengerink M, van Bergen CJ. Osteochondral defects in the ankle: why painful? *Knee Surg Sports Traumatol Arthrosc*. May 2010;18(5):570-80. doi:10.1007/s00167-010-1064-x

25. van Bergen CJ, van den Ende KI, Ten Brinke B, Eygendaal D. Osteochondritis dissecans of the capitellum in adolescents. *World J Orthop*. Feb 18 2016;7(2):102-8.

doi:10.5312/wjo.v7.i2.102

26. Rajani R, Quinn RH, Fischer SJ. Synovial Chondromatosis. American Academy of Orthopaedic Surgeons (AAOS). Updated January 2022. Accessed November 20, 2022. https://orthoinfo.aaos.org/en/diseases--conditions/synovial-chondromatosis

27. Felten R, Perrin P, Caillard S, Moulin B, Javier RM. Avascular osteonecrosis in kidney transplant recipients: Risk factors in a recent cohort study and evaluation of the role of secondary hyperparathyroidism. *PLoS One*. 2019;14(2):e0212931.

doi:10.1371/journal.pone.0212931

Page **10** of **15** Upper Extremity CT 28. Murphey MD, Foreman KL, Klassen-Fischer MK, Fox MG, Chung EM, Kransdorf MJ. From the radiologic pathology archives imaging of osteonecrosis: radiologic-pathologic correlation. *Radiographics*. Jul-Aug 2014;34(4):1003-28. doi:10.1148/rg.344140019

29. American College of Radiology. ACR Appropriateness Criteria[®] Osteonecrosis. American College of Radiology. Updated 2022. Accessed November 15, 2022.

https://acsearch.acr.org/docs/69420/Narrative/

30. Fritz J, Lurie B, Potter HG. MR Imaging of Knee Arthroplasty Implants. *Radiographics*. Sep-Oct 2015;35(5):1483-501. doi:10.1148/rg.2015140216

31. Fritz J, Lurie B, Miller TT, Potter HG. MR imaging of hip arthroplasty implants.

Radiographics. Jul-Aug 2014;34(4):E106-32. doi:10.1148/rg.344140010

32. Church DJ, Krumme J, Kotwal S. Evaluating Soft-Tissue Lumps and Bumps. *Mo Med*. Jul-Aug 2017;114(4):289-294.

33. Kransdorf MJ, Murphey MD, Wessell DE, et al. ACR Appropriateness Criteria([®]) Soft-Tissue Masses. *J Am Coll Radiol*. May 2018;15(5s):S189-s197. doi:10.1016/j.jacr.2018.03.012

34. Subhawong TK, Fishman EK, Swart JE, Carrino JA, Attar S, Fayad LM. Soft-tissue masses and masslike conditions: what does CT add to diagnosis and management? *AJR Am J Roentgenol*. Jun 2010;194(6):1559-67. doi:10.2214/ajr.09.3736

35. American College of Radiology. ACR Appropriateness Criteria[®] Clinically Suspected Vascular Malformation of the Extremities. American College of Radiology. Updated 2019. Accessed March 30, 2023. https://acsearch.acr.org/docs/3102393/Narrative/

36. American College of Radiology. ACR Appropriateness Criteria[®] Primary Bone Tumors. American College of Radiology. Updated 2019. Accessed November 20, 2022.

https://acsearch.acr.org/docs/69421/Narrative/

37. American College of Radiology. ACR Appropriateness Criteria® Malignant or Aggressive Primary Musculoskeletal Tumor-Staging And Surveillance. American College of Radiology. Updated 2022. Accessed November 20, 2022. https://acsearch.acr.org/docs/69428/Narrative/
38. Holzapfel K, Regler J, Baum T, et al. Local Staging of Soft-Tissue Sarcoma: Emphasis on Assessment of Neurovascular Encasement-Value of MR Imaging in 174 Confirmed Cases. *Radiology*. May 2015;275(2):501-9. doi:10.1148/radiol.14140510

39. Kircher MF, Willmann JK. Molecular body imaging: MR imaging, CT, and US. Part II. Applications. *Radiology*. Aug 2012;264(2):349-68. doi:10.1148/radiol.12111703

40. NCCN Imaging Appropriate Use Criteria[™]. National Comprehensive Cancer Network (NCCN). Updated 2022. Accessed November 15, 2022.

https://www.nccn.org/professionals/imaging/default.aspx

41. Dodwell ER. Osteomyelitis and septic arthritis in children: current concepts. *Curr Opin Pediatr*. Feb 2013;25(1):58-63. doi:10.1097/MOP.0b013e32835c2b42

42. Glaudemans A, Jutte PC, Cataldo MA, et al. Consensus document for the diagnosis of peripheral bone infection in adults: a joint paper by the EANM, EBJIS, and ESR (with ESCMID endorsement). *Eur J Nucl Med Mol Imaging*. Apr 2019;46(4):957-970. doi:10.1007/s00259-019-4262-x

43. Mandell JC, Khurana B, Smith JT, Czuczman GJ, Ghazikhanian V, Smith SE. Osteomyelitis of the lower extremity: pathophysiology, imaging, and classification, with an emphasis on diabetic foot infection. *Emerg Radiol*. Apr 2018;25(2):175-188. doi:10.1007/s10140-017-1564-9
44. Fayad LM, Carrino JA, Fishman EK. Musculoskeletal infection: role of CT in the emergency department. *Radiographics*. Nov-Dec 2007;27(6):1723-36. doi:10.1148/rg.276075033
45. Bowers S, Franco E. Chronic Wounds: Evaluation and Management. *Am Fam Physician*. Feb 1 2020;101(3):159-166.

46. Colebatch AN, Edwards CJ, Østergaard M, et al. EULAR recommendations for the use of imaging of the joints in the clinical management of rheumatoid arthritis. *Ann Rheum Dis*. Jun 2013;72(6):804-14. doi:10.1136/annrheumdis-2012-203158

47. Sudoł-Szopińska I, Cwikła JB. Current imaging techniques in rheumatology: MRI, scintigraphy and PET. Pol J Radiol. Jul 2013;78(3):48-56. doi:10.12659/pjr.889138 48. Jia Y, Tian H, Deng J, Yu K. Multimodal imaging for the clinical assessment of dermatomyositis and polymyositis: A systematic review. Radiology of Infectious Diseases. 2017/06/01/ 2017;4(2):81-87. doi:https://doi.org/10.1016/j.jrid.2017.01.003 49. Joyce NC, Oskarsson B, Jin LW. Muscle biopsy evaluation in neuromuscular disorders. Phys Med Rehabil Clin N Am. Aug 2012;23(3):609-31. doi:10.1016/j.pmr.2012.06.006 50. Chou H, Chin TY, Peh WC. Dual-energy CT in gout - A review of current concepts and applications. J Med Radiat Sci. Mar 2017;64(1):41-51. doi:10.1002/jmrs.223 51. Laya BF, Restrepo R, Lee EY. Practical Imaging Evaluation of Foreign Bodies in Children: An Update. Radiol Clin North Am. Jul 2017;55(4):845-867. doi:10.1016/j.rcl.2017.02.012 52. Domkundwar S, Autkar G, Khadilkar SV, Virarkar M. Ultrasound and EMG-NCV study (electromyography and nerve conduction velocity) correlation in diagnosis of nerve pathologies. J Ultrasound. Jun 2017;20(2):111-122. doi:10.1007/s40477-016-0232-3 53. Dong Q, Jacobson JA, Jamadar DA, et al. Entrapment neuropathies in the upper and lower limbs: anatomy and MRI features. Radiol Res Pract. 2012;2012:230679. doi:10.1155/2012/230679

54. Donovan A, Rosenberg ZS, Cavalcanti CF. MR imaging of entrapment neuropathies of the lower extremity. Part 2. The knee, leg, ankle, and foot. *Radiographics*. Jul-Aug 2010;30(4):1001-19. doi:10.1148/rg.304095188

55. Meyer P, Lintingre PF, Pesquer L, Poussange N, Silvestre A, Dallaudière B. The Median Nerve at the Carpal Tunnel ... and Elsewhere. *J Belg Soc Radiol*. Jan 31 2018;102(1):17. doi:10.5334/jbsr.1354

56. Tos P, Crosio A, Pugliese P, Adani R, Toia F, Artiaco S. Painful scar neuropathy: principles of diagnosis and treatment. *Plastic and Aesthetic Research*. 2015;2:156-164. doi:10.4103/2347-9264.160878

57. Mansukhani KA. Electrodiagnosis in traumatic brachial plexus injury. *Ann Indian Acad Neurol.* Jan 2013;16(1):19-25. doi:10.4103/0972-2327.107682

58. Vijayasarathi A, Chokshi FH. MRI of the brachial plexus: A practical review. *Appl Radiol*. 2016;45(4):9-18.

59. Iyer RS, Chapman T, Chew FS. Pediatric bone imaging: diagnostic imaging of osteoid osteoma. *AJR Am J Roentgenol*. May 2012;198(5):1039-52. doi:10.2214/ajr.10.7313



60. American Academy of Pediatrics. Five things physicians and patients should question: Do not order advanced imaging studies (MRI or CT) for most musculoskeletal conditions in a child until all appropriate clinical, laboratory and plain radiographic examinations have been completed. Choosing Wisely Initiative ABIM Foundation. Updated February 12, 2018. Accessed November 20, 2022. https://www.choosingwisely.org/clinician-lists/aap-posna-mri-or-ct-for-musculoskeletal-conditions-in-children/

Page **13** of **15** Upper Extremity CT



POLICY HISTORY

Date	Summary
May 2023	Updated orthopedic signs
	 Modified background sections
	Modified dual energy CT
	 Added known AVN to evaluate contralateral side
	Added vascular malformations
	 Added indeterminate findings on prior imaging and follow up surveillance
	Added Popeye sign and Reverse Popeye sign
	Updated References
	Removed Additional Resources
	 Added statement regarding clinical indications not addressed in the guideline.
	• General Information moved to beginning of guideline with added statement on clinical indications not addressed in this guideline
March 2022	• Simplified orthopedic sign section to include only the most robust signs and removed Table 1
	Clarified the Supraspinatus Test
	 Moved the section on shoulder impingement, non-traumatic shoulder instability and glenoid labral tears to the background information section
	 Expanded Bone or Ligament Injury section to include triangular fibrocartilage injury and superior labral anterior to posterior complex lesions when MRI cannot be done
	Removed occult wrist ganglion section
	• Added Snuff box pain after initial x-ray to wrist section and Popeye sign to elbow section



Reviewed / Approved by NIA Clinical Guideline Committee

Disclaimer: National Imaging Associates, Inc. (NIA) authorization policies do not constitute medical advice and are not intended to govern or otherwise influence the practice of medicine. These policies are not meant to supplant your normal procedures, evaluation, diagnosis, treatment and/or care plans for your patients. Your professional judgement must be exercised and followed in all respects with regard to the treatment and care of your patients. These policies apply to all Evolent Health LLC subsidiaries including, but not limited to, National Imaging Associates ("NIA"). The policies constitute only the reimbursement and coverage guidelines of NIA. Coverage for services varies for individual members in accordance with the terms and conditions of applicable Certificates of Coverage, Summary Plan Descriptions, or contracts with governing regulatory agencies. NIA reserves the right to review and update the guidelines at its sole discretion. Notice of such changes, if necessary, shall be provided in accordance with the terms and conditions of provider agreements and any applicable laws or regulations.





*National Imaging Associates, Inc.		
Clinical guidelines	Original Date: July 2008	
UPPER EXTREMITY CTA/CTV		
CPT Codes: 73206	Last Revised Date: April 2023	
Guideline Number: NIA_CG_061-2	Implementation Date: January 2024	

GENERAL INFORMATION

- It is an expectation that all patients receive care/services from a licensed clinician. All appropriate supporting documentation, including recent pertinent office visit notes, laboratory data, and results of any special testing must be provided. If applicable: All prior relevant imaging results and the reason that alternative imaging cannot be performed must be included in the documentation submitted.
- Where a specific clinical indication is not directly addressed in this guideline, medical necessity determination will be made based on widely accepted standard of care criteria. These criteria are supported by evidence-based or peer-reviewed sources such as medical literature, societal guidelines and state/national recommendations.

When a separate CTA and CT exam is requested, documentation requires a medical reason that clearly indicates why additional CT imaging of the upper extremity is needed.

INDICATIONS FOR UPPER EXTREMITY CTA/CTV (Computed Tomography Angiogram/Computed Tomography Venogram)

Hand Ischemia^{1, 2}

- Arterial Doppler not needed with any of these acute symptoms:
 - o Ischemic ulceration without segmental temperature change
 - o Ischemic ulceration with painful ischemia
 - Acute sustained loss of perfusion with or without acral ulceration
 - Imminent loss of digit
- Clinical symptoms without the above features; with abnormal arterial Doppler and will change management
 - Includes Raynaud's (can be associated with scleroderma), Buerger disease, and other vasculopathies³
- Clinical concern for vascular cause of ulcers with abnormal or indeterminate ultrasound⁴
- After stenting or surgery with signs of recurrence or indeterminate ultrasound⁵

Deep Venous Thrombosis or Embolism

Page **1** of **7** Upper Extremity CTA_CTV

- After abnormal ultrasound of arm veins if it will change management, or with negative or indeterminate ultrasound to rule out other causes
- For evaluation of central veins
- Clinical suspicion of upper arterial emboli^{8, 9}

Clinical suspicion of vascular disease with abnormal or indeterminate ultrasound^{8,9}

- Tumor invasion^{10, 11}
- Trauma¹²
- Vasculitis^{1, 13}
- Aneurysm¹⁴
- Stenosis/occlusions^{15, 16}

Hemodialysis Graft Dysfunction, after Doppler ultrasound not adequate for treatment decisions¹⁷

Vascular Malformation

- After initial evaluation with ultrasound and results will change management OR
- Inconclusive ultrasound OR
- If a known or suspected high flow lesion
- For preoperative planning (CT is also approvable for initial evaluation if MRI contraindicated)

(MRA preferred however CTA useful in delineating some high flow lesions such as an arteriovenous malformation)

Traumatic injuries with clinical findings suggestive of arterial injury¹²

Assessment/evaluation of known vascular disease/condition

Further evaluation of indeterminate findings on prior imaging (unless follow up is otherwise specified within the guideline):

- For initial evaluation of an inconclusive finding on a prior imaging report (i.e., x-ray, ultrasound or CT) that requires further clarification.
- One follow-up exam of a prior indeterminate MR/CT finding to ensure no suspicious interval change has occurred. (No further surveillance unless specified as highly suspicious or change was found on last follow-up exam.)

Pre-operative/procedural evaluation

Page 2 of 7

Upper Extremity CTA CTV

• Pre-operative evaluation for a planned surgery or procedure²⁰

Post-operative/procedural evaluation

• A follow-up study may be needed to help evaluate a patient's progress after treatment, procedure, intervention, or surgery. Documentation requires a medical reason that clearly indicates why additional imaging is needed for the type and area(s) requested.^{21, 22}

Special Circumstances²³

- High suspicion of an acute arterial obstruction Arteriography preferred (the gold standard)
- Renal impairment
 - o Not on dialysis
 - Mild to moderate, GFR 30-45 ml/min MRA with contrast can be performed
 - Severe, GFR < 30 ml/min MRA without contrast
 - o On dialysis
 - CTA with contrast can be performed
- Doppler ultrasound can be useful in evaluating bypass grafts

BACKGROUND

Computed tomography angiography (CTA) can visualize blood flow in arterial and venous structures throughout the upper extremity using a computerized analysis of x-ray images. It is enhanced by contrast material that is injected into a peripheral vein to promote visualization. CTA is much less invasive than catheter angiography which involves injecting contrast material into an artery. CTA is less expensive and carries lower risks than catheter angiography.

OVERVIEW

UPPER EXTREMITY DVT – "Secondary UEDVT is far more common. Indwelling venous devices, such as catheters, pacemakers, and defibrillators, put patients at the highest risk of thrombus. Other risk factors include advanced age, previous thrombophlebitis, postoperative state, hypercoagulability, heart failure, cancer, right-heart procedures, intensive care unit admissions, trauma, and extrinsic compression."⁶

CTA and Dialysis Graft – The management of the hemodialysis access is important for patients undergoing dialysis. With evaluation and interventions, the patency of hemodialysis fistulas may be prolonged. In selected cases, CTA is useful in the evaluation of hemodialysis graft dysfunction due to its speed and high resolution. Rapid data acquisition during the arterial phase, improved visualization of small vessels and lengthened anatomic coverage increase the usefulness of CTA.



REFERENCES

1. Hotchkiss R, Marks T. Management of acute and chronic vascular conditions of the hand. *Curr Rev Musculoskelet Med*. Mar 2014;7(1):47-52. doi:10.1007/s12178-014-9202-6

2. Wong VW, Major MR, Higgins JP. Nonoperative Management of Acute Upper Limb Ischemia. *Hand (N Y)*. Jun 2016;11(2):131-43. doi:10.1177/1558944716628499

3. McMahan ZH, Wigley FM. Raynaud's phenomenon and digital ischemia: a practical approach to risk stratification, diagnosis and management. *Int J Clin Rheumtol*. 2010;5(3):355-370. doi:10.2217/ijr.10.17

4. Rosyid FN. Etiology, pathophysiology, diagnosis and management of diabetics' foot ulcer. *Int J Res Med Sci*. 2017;5(10):4206-13. doi:http://dx.doi.org/10.18203/2320-6012.ijrms20174548

5. Pollak AW, Norton PT, Kramer CM. Multimodality imaging of lower extremity peripheral arterial disease: current role and future directions. *Circ Cardiovasc Imaging*. Nov 2012;5(6):797-807. doi:10.1161/circimaging.111.970814

6. American College of Radiology. ACR Appropriateness Criteria[®] Suspected Upper-Extremity Deep Vein Thrombosis. American College of Radiology. Updated 2019. Accessed January 25, 2023. https://acsearch.acr.org/docs/69417/Narrative/

 Heil J, Miesbach W, Vogl T, Bechstein WO, Reinisch A. Deep Vein Thrombosis of the Upper Extremity. *Dtsch Arztebl Int*. Apr 7 2017;114(14):244-249. doi:10.3238/arztebl.2017.0244
 Bozlar U, Ogur T, Khaja MS, All J, Norton PT, Hagspiel KD. CT angiography of the upper extremity arterial system: Part 2- Clinical applications beyond trauma patients. *AJR Am J Roentgenol*. Oct 2013;201(4):753-63. doi:10.2214/ajr.13.11208

9. Bozlar U, Ogur T, Norton PT, Khaja MS, All J, Hagspiel KD. CT angiography of the upper extremity arterial system: Part 1-Anatomy, technique, and use in trauma patients. *AJR Am J Roentgenol*. Oct 2013;201(4):745-52. doi:10.2214/ajr.13.11207

10. Jin T, Wu G, Li X, Feng X. Evaluation of vascular invasion in patients with musculoskeletal tumors of lower extremities: use of time-resolved 3D MR angiography at 3-T. *Acta Radiol*. May 2018;59(5):586-592. doi:10.1177/0284185117729185

11. Kransdorf MJ, Murphey MD, Wessell DE, et al. ACR Appropriateness Criteria([®]) Soft-Tissue Masses. *J Am Coll Radiol*. May 2018;15(5s):S189-s197. doi:10.1016/j.jacr.2018.03.012

 Wani ML, Ahangar AG, Ganie FA, Wani SN, Wani NU. Vascular injuries: trends in management. *Trauma Mon*. Summer 2012;17(2):266-9. doi:10.5812/traumamon.6238
 Fonseka CL, Galappaththi SR, Abeyaratne D, Tissera N, Wijayaratne L. A Case of Polyarteritis Nodosa Presenting as Rapidly Progressing Intermittent Claudication of Right Leg. *Case Rep Med*. 2017;2017:4219718. doi:10.1155/2017/4219718

 Verikokos C, Karaolanis G, Doulaptsis M, et al. Giant popliteal artery aneurysm: case report and review of the literature. *Case Rep Vasc Med*. 2014;2014:780561. doi:10.1155/2014/780561
 Menke J, Larsen J. Meta-analysis: Accuracy of contrast-enhanced magnetic resonance angiography for assessing steno-occlusions in peripheral arterial disease. *Ann Intern Med*. Sep 7 2010;153(5):325-34. doi:10.7326/0003-4819-153-5-201009070-00007



16. Rafailidis V, Li X, Chryssogonidis I, et al. Multimodality Imaging and Endovascular Treatment Options of Subclavian Steal Syndrome. *Can Assoc Radiol J*. Nov 2018;69(4):493-507. doi:10.1016/j.carj.2018.08.003

17. Murphy EA, Ross RA, Jones RG, et al. Imaging in Vascular Access. *Cardiovasc Eng Technol*. Sep 2017;8(3):255-272. doi:10.1007/s13239-017-0317-y

18. Madani H, Farrant J, Chhaya N, et al. Peripheral limb vascular malformations: an update of appropriate imaging and treatment options of a challenging condition. *Br J Radiol*. Mar 2015;88(1047):20140406. doi:10.1259/bjr.20140406

19. Obara P, McCool J, Kalva SP, et al. ACR Appropriateness Criteria[®] Clinically Suspected Vascular Malformation of the Extremities. *J Am Coll Radiol*. Nov 2019;16(11s):S340-s347. doi:10.1016/j.jacr.2019.05.013

20. Ahmed O, Hanley M, Bennett SJ, et al. ACR Appropriateness Criteria([®]) Vascular Claudication-Assessment for Revascularization. *J Am Coll Radiol*. May 2017;14(5s):S372-s379. doi:10.1016/j.jacr.2017.02.037

21. Conte MS, Bradbury AW, Kolh P, et al. Global vascular guidelines on the management of chronic limb-threatening ischemia. *J Vasc Surg*. Jun 2019;69(6s):3S-125S.e40. doi:10.1016/j.jvs.2019.02.016

22. Cooper K, Majdalany BS, Kalva SP, et al. ACR Appropriateness Criteria([®]) Lower Extremity Arterial Revascularization-Post-Therapy Imaging. *J Am Coll Radiol*. May 2018;15(5s):S104-s115. doi:10.1016/j.jacr.2018.03.011

23. Weiss CR, Azene EM, Majdalany BS, et al. ACR Appropriateness Criteria([®]) Sudden Onset of Cold, Painful Leg. *J Am Coll Radiol*. May 2017;14(5s):S307-s313. doi:10.1016/j.jacr.2017.02.015



POLICY HISTORY

Date	Summary
April 2023	Updated references
	Modified background section
	Added vascular malformations
	Added indeterminate prior imaging findings
	General Information moved to beginning of guideline with added
	statement on clinical indications not addressed in this guideline
March 2022	Added a background section for upper extremity DVT.
	• Clarified renal impairment, not on dialysis, mild to moderate, GFR
	30-45 ml/min MRA with contrast can be performed



Reviewed / Approved by NIA Clinical Guideline Committee

Disclaimer: National Imaging Associates, Inc. (NIA) authorization policies do not constitute medical advice and are not intended to govern or otherwise influence the practice of medicine. These policies are not meant to supplant your normal procedures, evaluation, diagnosis, treatment and/or care plans for your patients. Your professional judgement must be exercised and followed in all respects with regard to the treatment and care of your patients. These policies apply to all Evolent Health LLC subsidiaries including, but not limited to, National Imaging Associates ("NIA"). The policies constitute only the reimbursement and coverage guidelines of NIA. Coverage for services varies for individual members in accordance with the terms and conditions of applicable Certificates of Coverage, Summary Plan Descriptions, or contracts with governing regulatory agencies. NIA reserves the right to review and update the guidelines at its sole discretion. Notice of such changes, if necessary, shall be provided in accordance with the terms and conditions of provider agreements and any applicable laws or regulations.





*National Imaging Associates, Inc.		
Clinical guidelines	Original Date: September 1997	
UPPER EXTREMITY MRI		
(Hand, Wrist, Arm, Elbow, Long bone, or Shoulder MRI)		
CPT Codes: 73218, 73219, 73220, 73221, 73222, 73223,	Last Revised Date: May 2023	
+0698T		
Guideline Number: NIA_CG_057-3	Implementation Date: January	
	2024	

GENERAL INFORMATION

- It is an expectation that all patients receive care/services from a licensed clinician. All appropriate supporting documentation, including recent pertinent office visit notes, laboratory data, and results of any special testing must be provided. If applicable: All prior relevant imaging results and the reason that alternative imaging cannot be performed must be included in the documentation submitted.
- Where a specific clinical indication is not directly addressed in this guideline, medical necessity determination will be made based on widely accepted standard of care criteria. These criteria are supported by evidence-based or peer-reviewed sources such as medical literature, societal guidelines and state/national recommendations.

INDICATIONS FOR UPPER EXTREMITY MRI (HAND, WRIST, ARM, ELBOW or SHOULDER) (Plain radiographs must precede MRI evaluation)

Some indications are for <u>MRI, CT, or MR or CT Arthrogram</u>. More than one should not be approved at the same time.

If an MR Arthrogram fits approvable criteria below, approve as MRI.

Joint or muscle pain without positive findings on an orthopedic exam as listed above, after x-ray completed^{1, 2} (does not apply to young children).

- Persistent joint or musculotendinous pain unresponsive to conservative treatment*, within the last 6 months which includes active medical therapy (physical therapy, chiropractic treatments, and/or physician-supervised exercise**), of at least four (4) weeks, OR
- With progression or worsening of symptoms during the course of conservative treatment

Page **1** of **13** Upper Extremity MRI

Joint specific approvable provocative orthopedic examination tests and suspected injuries

Note: With a positive orthopedic sign, an initial x-ray is always preferred. However, it is not required to approve advanced imaging. A positive sign is weakness or pain. Any test that suggests joint instability requires further imaging (list is not all inconclusive)

Shoulder³⁻⁶

- Rotator cuff weakness on exam
- Subscapularis tendon tear
 - Belly press off test
 - o Napoleon test
 - o Bear Hug test
 - o Internal rotation lag
 - o Lift-off test
- Supraspinatus tendon tear
 - o Drop Arm
 - o Full Can test
 - o Empty Can (aka Jobe or Supraspinatus test)
 - Hawkins or Neer test⁷ (only when ordered by an orthopedic surgeon if there is clear documentation in the records that an actual rotator cuff tear is suspected, and NOT just for the evaluation of impingement)
- Infraspinatus / Teres Minor / Biceps tendon tear
 - External rotation lag sign at 0 and 90 degrees
 - o Pain or weakness with resisted external rotation testing
 - o Hornblower test
 - Popeye sign (if acute finding or for evaluation of surgical correction)
- Labral tear/ Instability
 - o Grind test
 - o Clunk test
 - o Crank test, Compression-rotation test
 - o O'Brien's test
 - o Anterior load and shift
 - o Apprehension test
 - Posterior load and shift test
 - o Jerk Test
 - o Sulcus sign

Elbow^{8, 9}

- Biceps tendon
 - Bicipital aponeurosis (BA) flex test
 - o Biceps squeeze test
 - o Hook test

Page **2** of **13** Upper Extremity MRI



- Passive forearm pronation test
- Reverse Popeye sign (if acute finding or for evaluation of surgical correction)
- Instability
 - Posterolateral rotatory drawer test
 - Tabletop relocation test
 - o Valgus stress
 - o Varus stress
 - o Milking maneuver
 - o Push-up test

Wrist^{10, 11}

- Lunotriquetral ligament
 - Derby relocation test
 - Reagan test (lunotriquetral ballottement test)
- TFCC tear
 - o Press test
 - o Ulnar foveal sign/test
 - o Ulnocarpal stress test
- Scaphoid ligament
 - Watson test (scaphoid shift test)
 - Scapholunate ballottement test

Tendon or Muscle Rupture after x-ray (not listed above)

• High clinical suspicion of a specific tendon rupture based on mechanism of injury and physical findings (i.e., triceps or pectorals tendon rupture)

Shoulder Dislocations^{12, 13}

- Recurrent
- First time in any of the situations below that increase the risk or repeated dislocation
 - o Glenoid or humeral bone loss on x-ray
 - Bankart lesion on radiographs¹⁴
 - o 14-40 year-old¹⁵
 - > 40 with exam findings concerning for rotator cuff tear (i.e., weakness on exam)

Bone Fracture or Ligament Injury

- Suspected occult scaphoid fracture with snuffbox pain after initial x-ray
- Non scaphoid suspected occult, stress or insufficiency fracture with a negative initial x-ray¹⁶⁻¹⁸
 - o Repeat x-rays in 10-14 days if negative or non-diagnostic
- Pathologic fracture on x-ray or CT¹⁹

Page **3** of **13** Upper Extremity MRI



• Suspected ligamentous/tendon injury with known fractures on x-ray/CT that may require surgery

Fracture Nonunion

• Nonunion or delayed union as demonstrated by no healing between two sets of x-rays. If a fracture has not healed by 4-6 months, there is delayed union. Incomplete healing by 6-8 months is nonunion. CT is the preferred study ²⁰

Osteochondral Lesions (defects, fractures, osteochondritis dissecans) and x-ray completed²¹⁻²⁴

• Clinical suspicion based on mechanism of injury and physical findings

Loose bodies or synovial chondromatosis and after x-ray or ultrasound completed

• In the setting of joint pain or mechanical symptoms ²⁵

Osteonecrosis (e.g., Avascular necrosis (AVN))²⁶⁻²⁸

- To further characterize a prior abnormal x-ray or CT suggesting osteonecrosis
- Normal x-rays but symptomatic and high-risk (e.g., glucocorticosteroid use, renal transplant recipient, glycogen storage disease, alcohol abuse,²⁹ sickle cell anemia³⁰)
- Known osteonecrosis to evaluate a contralateral joint after initial x-rays

Joint prosthesis/replacement

 Suspected joint prosthesis loosening or dysfunction, (i.e., pseudotumor formation) after initial x-rays ^{31, 32}

Extremity Mass³³

- Mass or lesion after non-diagnostic x-ray or ultrasound¹⁴ CT is better than MRI to evaluate mass calcification or bone involvement and may complement or replace MRI³⁴
 - o If superficial mass, then ultrasound is the initial study
 - o If deep mass, then x-ray is the initial study
- Vascular malformations
 - o After initial evaluation with ultrasound and results will change management³⁵
 - o Inconclusive ultrasound
 - o For preoperative planning
 - MRA is also approvable
 - Follow up after treatment/embolization

Known Primary Cancer of the Extremity³⁶⁻⁴⁰

• Initial staging primary extremity tumor

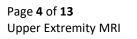



- Follow-up of known primary cancer of patient undergoing active treatment within the past year or as per surveillance imaging guidance for that cancer
- Signs or symptoms or imaging findings suspicious for recurrence
- Suspected metastatic disease with signs/symptoms and after initial imaging with radiographs

Further evaluation of indeterminate or questionable findings on prior imaging (unless follow up is otherwise specified within the guideline):

- For initial evaluation of an inconclusive finding on a prior imaging report (i.e., x-ray, ultrasound or MRI) that requires further clarification
- One follow-up exam of a prior indeterminate MR/CT finding to ensure no suspicious interval change has occurred. (No further surveillance unless specified as highly suspicious or change was found on last follow-up exam.)

Infection of Bone, Joint or Soft tissue abscess⁴¹⁻⁴³

- Abnormal x-ray or ultrasound
- Negative x-ray or ultrasound but with a clinical suspicion of infection based on either of the following:
 - Signs and symptoms of joint or bone infection include:
 - Pain and swelling
 - Decrease range of motion
 - Fever
 - Laboratory findings of infection include any of the following:
 - Elevated ESR or CRP
 - Elevated white blood cell count
 - Positive joint aspiration
- Ulcer (diabetic, pressure, ischemic, traumatic) with signs of infection (redness, warm, swelling, pain, discharge which may range from white to serosanguineous) that is not improving despite treatment and bone, or deep infection is suspected
 - Increased suspicion if size or temperature increases, bone is exposed/positive probe-to-bone test, new areas of breakdown, new smell⁴⁴

Pre-operative/procedural evaluation

• Pre-operative evaluation for a planned surgery or procedure

Post-operative/procedural evaluation

• When imaging, physical or laboratory findings indicate joint infection, delayed or nonhealing or other surgical/procedural complications.

For evaluation of known or suspected autoimmune disease (e.g., rheumatoid arthritis)^{45, 46}

Page **5** of **13** Upper Extremity MRI



- Further evaluation of an abnormality or non-diagnostic findings on prior imaging
- Initial imaging of a single joint for diagnosis or response to therapy after plain films and appropriate lab tests (e.g., RF, ANA, CRP, ESR)
- To determine change in treatment or when diagnosis is uncertain prior to start of treatment
- Follow-up to determine treatment efficacy in the following:
 - Early rheumatoid arthritis
 - Advanced rheumatoid arthritis if x-ray and ultrasound are equivocal or noncontributory

Foreign Body⁴⁷

• Indeterminate x-ray and ultrasound

Peripheral Nerve Entrapment (e.g., carpal tunnel)⁴⁸⁻⁵²

- Abnormal electromyogram or nerve conduction study
- Abnormal x-ray or ultrasound
- Clinical suspicion and failed 4 weeks conservative treatment including at least two of the following (active treatment with physical therapy is not required):
 - o Activity modification
 - o Rest, ice, or heat
 - Splinting or orthotics
 - o Medication

Brachial Plexopathy^{53, 54}

- If mechanism of injury or EMG/NCV studies are suggestive
- Chest MRI is preferred study, but neck and/or shoulder (upper extremity) MRI may be approved depending on the suspected location of injury

Pediatrics

 Chronic Recurrent Multifocal Osteomyelitis after initial work-up (labs (i.e. CRP/ESR and x-ray).⁵⁵ (Whole body Bone Marrow MRI is more appropriate when multiple joints requested see NIA_CG_059)

BACKGROUND

Magnetic resonance imaging shows the soft tissues and bones. With its multiplanar capabilities, high contrast, and high spatial resolution, it is an accurate diagnostic tool for conditions affecting the joint and adjacent structures. MRI can positively influence clinicians' diagnoses



and management plans for patients with conditions such as primary bone cancer, fractures, abnormalities in ligaments/tendons/cartilage, septic arthritis, and infection/inflammation.

OVERVIEW

*Conservative Therapy – (musculoskeletal) should include a multimodality approach consisting of a combination of active and inactive components. Inactive components such as rest, ice, heat, modified activities, medical devices, (including crutches, immobilizer, metal braces, orthotics, rigid stabilizer, or splints, etc. and not to include neoprene sleeves), medications, injections (bursal, and/or joint, not including trigger point), and diathermy, can be utilized. Active modalities may consist of physical therapy, a physician-supervised home exercise program**, and/or chiropractic care.

****Home Exercise Program - (HEP)** – the following two elements are required to meet guidelines for completion of conservative therapy:

- Information provided on exercise prescription/plan AND
- Follow up with member with information provided regarding completion of HEP (after suitable 4-week period), or inability to complete HEP due to physical reason- i.e., increased pain, inability to physically perform exercises. (Patient inconvenience or noncompliance without explanation does not constitute "inability to complete" HEP).

MRI and Brachial Plexus – MRI is the only diagnostic tool that accurately provides high resolution imaging of the brachial plexus. The brachial plexus is formed by the cervical ventral rami of the lower cervical and upper thoracic nerves which arise from the cervical spinal cord, exit the bony confines of the cervical spine, and traverse along the soft tissues of the neck, upper chest, and course into the arms.

The American Academy of Pediatrics "Choosing Wisely" Guidelines advise against ordering advanced imaging studies (MRI or CT) for most musculoskeletal conditions in a child until all appropriate clinical, laboratory and plain radiographic examinations have been completed. "History, physical examination, and appropriate radiographs remain the primary diagnostic modalities in pediatric orthopedics, as they are both diagnostic and prognostic for the great majority of pediatric musculoskeletal conditions. Examples of such conditions would include, but not be limited to, the work up of injury or pain (spine, knees, and ankles), possible infection, and deformity. MRI examinations and other advanced imaging studies frequently require sedation in the young child (5 years old or less) and may not result in appropriate interpretation if clinical correlations cannot be made. Many conditions require specific MRI sequences or protocols best ordered by the specialist who will be treating the patient. If you believe findings warrant additional advanced imaging, discuss with the consulting orthopedic surgeon to make sure the optimal studies are ordered."⁵⁶



REFERENCES

1. Park JY, Park HK, Choi JH, et al. Prospective evaluation of the effectiveness of a home-based program of isometric strengthening exercises: 12-month follow-up. *Clin Orthop Surg*. Sep 2010;2(3):173-8. doi:10.4055/cios.2010.2.3.173

2. Pieters L, Lewis J, Kuppens K, et al. An Update of Systematic Reviews Examining the Effectiveness of Conservative Physical Therapy Interventions for Subacromial Shoulder Pain. *J Orthop Sports Phys Ther*. Mar 2020;50(3):131-141. doi:10.2519/jospt.2020.8498

3. Bencardino JT, Gyftopoulos S, Palmer WE. Imaging in anterior glenohumeral instability. *Radiology*. Nov 2013;269(2):323-37. doi:10.1148/radiology.13121926

4. Jain NB, Luz J, Higgins LD, et al. The Diagnostic Accuracy of Special Tests for Rotator Cuff Tear: The ROW Cohort Study. *Am J Phys Med Rehabil*. Mar 2017;96(3):176-183. doi:10.1097/phm.000000000000566

5. Loh B, Lim JB, Tan AH. Is clinical evaluation alone sufficient for the diagnosis of a Bankart lesion without the use of magnetic resonance imaging? *Ann Transl Med*. Nov 2016;4(21):419. doi:10.21037/atm.2016.11.22

6. Somerville LE, Willits K, Johnson AM, et al. Clinical Assessment of Physical Examination Maneuvers for Superior Labral Anterior to Posterior Lesions. *Surg J (N Y)*. Oct 2017;3(4):e154-e162. doi:10.1055/s-0037-1606829

7. Balevi Batur E, Bekin Sarıkaya PZ, Kaygısız ME, Albayrak Gezer I, Levendoglu F. Diagnostic Dilemma: Which Clinical Tests Are Most Accurate for Diagnosing Supraspinatus Muscle Tears and Tendinosis When Compared to Magnetic Resonance Imaging? *Cureus*. Jun 2022;14(6):e25903. doi:10.7759/cureus.25903

8. Kane SF, Lynch JH, Taylor JC. Evaluation of elbow pain in adults. *Am Fam Physician*. Apr 15 2014;89(8):649-57.

9. Karbach LE, Elfar J. Elbow Instability: Anatomy, Biomechanics, Diagnostic Maneuvers, and Testing. *J Hand Surg Am*. Feb 2017;42(2):118-126. doi:10.1016/j.jhsa.2016.11.025

10. Pandey T, Slaughter AJ, Reynolds KA, Jambhekar K, David RM, Hasan SA. Clinical orthopedic examination findings in the upper extremity: correlation with imaging studies and diagnostic efficacy. *Radiographics*. Mar-Apr 2014;34(2):e24-40. doi:10.1148/rg.342125061

11. Ruston J, Konan S, Rubinraut E, Sorene E. Diagnostic accuracy of clinical examination and magnetic resonance imaging for common articular wrist pathology. *Acta Orthop Belg*. Aug 2013;79(4):375-80.

12. Galvin JW, Ernat JJ, Waterman BR, Stadecker MJ, Parada SA. The Epidemiology and Natural History of Anterior Shoulder Instability. *Curr Rev Musculoskelet Med*. Dec 2017;10(4):411-424. doi:10.1007/s12178-017-9432-5

13. Waterman BR, Kilcoyne KG, Parada SA, Eichinger JK. Prevention and management of postinstability glenohumeral arthropathy. *World J Orthop*. Mar 18 2017;8(3):229-241. doi:10.5312/wjo.v8.i3.229

14. Antonio GE, Griffith JF, Yu AB, Yung PS, Chan KM, Ahuja AT. First-time shoulder dislocation: High prevalence of labral injury and age-related differences revealed by MR arthrography.



Journal of Magnetic Resonance Imaging: An Official Journal of the International Society for Magnetic Resonance in Medicine. 2007;26(4):983-991.

15. Li X, Ma R, Nielsen NM, Gulotta LV, Dines JS, Owens BD. Management of shoulder instability in the skeletally immature patient. *JAAOS-Journal of the American Academy of Orthopaedic Surgeons*. 2013;21(9):529-537.

16. Bencardino JT, Stone TJ, Roberts CC, et al. ACR Appropriateness Criteria([®]) Stress (Fatigue/Insufficiency) Fracture, Including Sacrum, Excluding Other Vertebrae. *J Am Coll Radiol*. May 2017;14(5s):S293-s306. doi:10.1016/j.jacr.2017.02.035

17. Sadineni RT, Pasumarthy A, Bellapa NC, Velicheti S. Imaging Patterns in MRI in Recent Bone Injuries Following Negative or Inconclusive Plain Radiographs. *J Clin Diagn Res*. Oct 2015;9(10):Tc10-3. doi:10.7860/jcdr/2015/15451.6685

18. Yin ZG, Zhang JB, Kan SL, Wang XG. Diagnosing suspected scaphoid fractures: a systematic review and meta-analysis. *Clin Orthop Relat Res*. Mar 2010;468(3):723-34. doi:10.1007/s11999-009-1081-6

19. Fayad LM, Kawamoto S, Kamel IR, et al. Distinction of long bone stress fractures from pathologic fractures on cross-sectional imaging: how successful are we? *AJR Am J Roentgenol*. Oct 2005;185(4):915-24. doi:10.2214/ajr.04.0950

20. Morshed S. Current Options for Determining Fracture Union. *Adv Med*. 2014;2014:708574. doi:10.1155/2014/708574

21. Smith TO, Drew BT, Toms AP, Donell ST, Hing CB. Accuracy of magnetic resonance imaging, magnetic resonance arthrography and computed tomography for the detection of chondral lesions of the knee. *Knee Surg Sports Traumatol Arthrosc*. Dec 2012;20(12):2367-79. doi:10.1007/s00167-012-1905-x

22. American College of Radiology. ACR Appropriateness Criteria[®] Acute Trauma to the Knee. American College of Radiology (ACR). Updated 2019. Accessed November 20, 2022. https://acsearch.acr.org/docs/69419/Narrative/

23. van Dijk CN, Reilingh ML, Zengerink M, van Bergen CJ. Osteochondral defects in the ankle: why painful? *Knee Surg Sports Traumatol Arthrosc*. May 2010;18(5):570-80. doi:10.1007/s00167-010-1064-x

24. van Bergen CJ, van den Ende KI, Ten Brinke B, Eygendaal D. Osteochondritis dissecans of the capitellum in adolescents. *World J Orthop*. Feb 18 2016;7(2):102-8. doi:10.5312/wjo.v7.i2.102

25. Rajani R, Quinn RH, Fischer SJ. Synovial Chondromatosis. American Academy of Orthopaedic Surgeons (AAOS). Updated January 2022. Accessed November 20, 2022. https://orthoinfo.aaos.org/en/diseases--conditions/synovial-chondromatosis

26. Felten R, Perrin P, Caillard S, Moulin B, Javier RM. Avascular osteonecrosis in kidney transplant recipients: Risk factors in a recent cohort study and evaluation of the role of secondary hyperparathyroidism. *PLoS One*. 2019;14(2):e0212931. doi:10.1371/journal.pone.0212931

27. Murphey MD, Foreman KL, Klassen-Fischer MK, Fox MG, Chung EM, Kransdorf MJ. From the radiologic pathology archives imaging of osteonecrosis: radiologic-pathologic correlation. *Radiographics*. Jul-Aug 2014;34(4):1003-28. doi:10.1148/rg.344140019



28. American College of Radiology. ACR Appropriateness Criteria[®] Osteonecrosis. American College of Radiology. Updated 2022. Accessed November 15, 2022.

https://acsearch.acr.org/docs/69420/Narrative/

29. Fukushima W, Fujioka M, Kubo T, Tamakoshi A, Nagai M, Hirota Y. Nationwide epidemiologic survey of idiopathic osteonecrosis of the femoral head. *Clin Orthop Relat Res*. Oct 2010;468(10):2715-24. doi:10.1007/s11999-010-1292-x

30. Wali Y, Almaskari S. Avascular Necrosis of the Hip in Sickle Cell Disease in Oman: Is it serious enough to warrant bone marrow transplantation? *Sultan Qaboos Univ Med J*. Feb 2011;11(1):127-8.

31. Fritz J, Lurie B, Potter HG. MR Imaging of Knee Arthroplasty Implants. *Radiographics*. Sep-Oct 2015;35(5):1483-501. doi:10.1148/rg.2015140216

32. Fritz J, Lurie B, Miller TT, Potter HG. MR imaging of hip arthroplasty implants.

Radiographics. Jul-Aug 2014;34(4):E106-32. doi:10.1148/rg.344140010

33. Church DJ, Krumme J, Kotwal S. Evaluating Soft-Tissue Lumps and Bumps. *Mo Med*. Jul-Aug 2017;114(4):289-294.

34. Subhawong TK, Fishman EK, Swart JE, Carrino JA, Attar S, Fayad LM. Soft-tissue masses and masslike conditions: what does CT add to diagnosis and management? *AJR Am J Roentgenol*. Jun 2010;194(6):1559-67. doi:10.2214/ajr.09.3736

35. Expert Panel on Vascular I, Obara P, McCool J, et al. ACR Appropriateness Criteria(R) Clinically Suspected Vascular Malformation of the Extremities. *J Am Coll Radiol*. Nov 2019;16(11S):S340-S347. doi:10.1016/j.jacr.2019.05.013

36. American College of Radiology. ACR Appropriateness Criteria[®] Primary Bone Tumors. American College of Radiology. Updated 2019. Accessed November 20, 2022.

https://acsearch.acr.org/docs/69421/Narrative/

37. American College of Radiology. ACR Appropriateness Criteria[®] Malignant or Aggressive Primary Musculoskeletal Tumor-Staging And Surveillance. American College of Radiology. Updated 2022. Accessed November 20, 2022. https://acsearch.acr.org/docs/69428/Narrative/ 38. Holzapfel K, Regler J, Baum T, et al. Local Staging of Soft-Tissue Sarcoma: Emphasis on Assessment of Neurovascular Encasement-Value of MR Imaging in 174 Confirmed Cases.

Radiology. May 2015;275(2):501-9. doi:10.1148/radiol.14140510

39. Kircher MF, Willmann JK. Molecular body imaging: MR imaging, CT, and US. Part II. Applications. *Radiology*. Aug 2012;264(2):349-68. doi:10.1148/radiol.12111703

40. NCCN Imaging Appropriate Use Criteria[™]. National Comprehensive Cancer Network (NCCN). Updated 2022. Accessed November 15, 2022.

https://www.nccn.org/professionals/imaging/default.aspx

41. American College of Radiology. ACR Appropriateness Criteria[®] Suspected Osteomyelitis, Septic Arthritis, or Soft Tissue Infection (Excluding Spine and Diabetic Foot). American College of Radiology (ACR). Updated 2022. Accessed November 21, 2022.

https://acsearch.acr.org/docs/3094201/Narrative/

42. Dodwell ER. Osteomyelitis and septic arthritis in children: current concepts. *Curr Opin Pediatr*. Feb 2013;25(1):58-63. doi:10.1097/MOP.0b013e32835c2b42



43. Glaudemans A, Jutte PC, Cataldo MA, et al. Consensus document for the diagnosis of peripheral bone infection in adults: a joint paper by the EANM, EBJIS, and ESR (with ESCMID endorsement). *Eur J Nucl Med Mol Imaging*. Apr 2019;46(4):957-970. doi:10.1007/s00259-019-4262-x

44. Bowers S, Franco E. Chronic Wounds: Evaluation and Management. *Am Fam Physician*. Feb 1 2020;101(3):159-166.

45. Colebatch AN, Edwards CJ, Østergaard M, et al. EULAR recommendations for the use of imaging of the joints in the clinical management of rheumatoid arthritis. *Ann Rheum Dis*. Jun 2013;72(6):804-14. doi:10.1136/annrheumdis-2012-203158

46. Narváez JA, Narváez J, De Lama E, De Albert M. MR imaging of early rheumatoid arthritis. *Radiographics*. Jan 2010;30(1):143-63; discussion 163-5. doi:10.1148/rg.301095089

47. Laya BF, Restrepo R, Lee EY. Practical Imaging Evaluation of Foreign Bodies in Children: An Update. *Radiol Clin North Am*. Jul 2017;55(4):845-867. doi:10.1016/j.rcl.2017.02.012

48. Domkundwar S, Autkar G, Khadilkar SV, Virarkar M. Ultrasound and EMG-NCV study (electromyography and nerve conduction velocity) correlation in diagnosis of nerve pathologies. *J Ultrasound*. Jun 2017;20(2):111-122. doi:10.1007/s40477-016-0232-3

49. Dong Q, Jacobson JA, Jamadar DA, et al. Entrapment neuropathies in the upper and lower limbs: anatomy and MRI features. *Radiol Res Pract*. 2012;2012:230679. doi:10.1155/2012/230679

50. Donovan A, Rosenberg ZS, Cavalcanti CF. MR imaging of entrapment neuropathies of the lower extremity. Part 2. The knee, leg, ankle, and foot. *Radiographics*. Jul-Aug 2010;30(4):1001-19. doi:10.1148/rg.304095188

51. Meyer P, Lintingre PF, Pesquer L, Poussange N, Silvestre A, Dallaudière B. The Median Nerve at the Carpal Tunnel ... and Elsewhere. *J Belg Soc Radiol*. Jan 31 2018;102(1):17. doi:10.5334/jbsr.1354

52. Tos P, Crosio A, Pugliese P, Adani R, Toia F, Artiaco S. Painful scar neuropathy: principles of diagnosis and treatment. *Plastic and Aesthetic Research*. 2015;2:156-164. doi:10.4103/2347-9264.160878

53. Mansukhani KA. Electrodiagnosis in traumatic brachial plexus injury. *Ann Indian Acad Neurol.* Jan 2013;16(1):19-25. doi:10.4103/0972-2327.107682

54. Vijayasarathi A, Chokshi FH. MRI of the brachial plexus: A practical review. *Appl Radiol*. 2016;45(4):9-18.

55. Zhao DY, McCann L, Hahn G, Hedrich CM. Chronic nonbacterial osteomyelitis (CNO) and chronic recurrent multifocal osteomyelitis (CRMO). *J Transl Autoimmun*. 2021;4:100095. doi:10.1016/j.jtauto.2021.100095

56. American Academy of Pediatrics. Five things physicians and patients should question: Do not order advanced imaging studies (MRI or CT) for most musculoskeletal conditions in a child until all appropriate clinical, laboratory and plain radiographic examinations have been completed. Choosing Wisely Initiative ABIM Foundation. Updated February 12, 2018. Accessed November 20, 2022. https://www.choosingwisely.org/clinician-lists/aap-posna-mri-or-ct-for-musculoskeletal-conditions-in-children/

POLICY HISTORY

Date	Summary
May 2023	 Updated: Orthopedic signs References Added: Indeterminate findings on prior imaging and follow up surveillance Vascular malformations Known AVN to evaluate contralateral side Statement regarding clinical indications not addressed in the guideline Popeye sign, reverse Popeye sign Modified: Background sections CRMO
	Removed: O Additional Resources
March 2022	 Simplified orthopedic sign section to include only the most robust signs and removed Table 1 Clarified the Supraspinatus Test Moved the section recommending active conservative care for shoulder impingement, non-traumatic shoulder instability and glenoid labral tears to the background information section Removed occult wrist ganglion section Added Snuff box pain after initial x-ray to wrist section and Popeye sign to Elbow section



Reviewed / Approved by NIA Clinical Guideline Committee

Disclaimer: National Imaging Associates, Inc. (NIA) authorization policies do not constitute medical advice and are not intended to govern or otherwise influence the practice of medicine. These policies are not meant to supplant your normal procedures, evaluation, diagnosis, treatment and/or care plans for your patients. Your professional judgement must be exercised and followed in all respects with regard to the treatment and care of your patients. These policies apply to all Evolent Health LLC subsidiaries including, but not limited to, National Imaging Associates ("NIA"). The policies constitute only the reimbursement and coverage guidelines of NIA. Coverage for services varies for individual members in accordance with the terms and conditions of applicable Certificates of Coverage, Summary Plan Descriptions, or contracts with governing regulatory agencies. NIA reserves the right to review and update the guidelines at its sole discretion. Notice of such changes, if necessary, shall be provided in accordance with the terms and conditions of provider agreements and any applicable laws or regulations.





*National Imaging Associates, Inc.		
Clinical guidelines	Original Date: July 2008	
UPPER EXTREMITY MRA/MRV		
CPT Codes: 73225	Last Revised Date: April 2023	
Guideline Number: NIA_CG_058-2	Implementation Date: January 2024	

GENERAL INFORMATION

- It is an expectation that all patients receive care/services from a licensed clinician. All appropriate supporting documentation, including recent pertinent office visit notes, laboratory data, and results of any special testing must be provided. If applicable: All prior relevant imaging results and the reason that alternative imaging cannot be performed must be included in the documentation submitted.
- Where a specific clinical indication is not directly addressed in this guideline, medical necessity determination will be made based on widely accepted standard of care criteria. These criteria are supported by evidence-based or peer-reviewed sources such as medical literature, societal guidelines and state/national recommendations.

When a separate MRA and MRI exam is requested, documentation requires a medical reason that clearly indicates why additional MRI imaging of the upper extremity is needed.

INDICATIONS FOR UPPER EXTREMITY MRA/MRV

Hand Ischemia¹⁻³

- Arterial Doppler not needed with any of these acute symptoms:
 - o Ischemic ulceration without segmental temperature change
 - Ischemic ulceration with painful ischemia
 - Acute sustained loss of perfusion with or without acral ulceration
 - Imminent loss of digit
- Clinical symptoms without the above features with abnormal arterial Doppler and will change management
 - Includes Raynaud's (can be associated with scleroderma), Buerger disease, and other vasculopathies⁴
- Clinical concern for vascular cause of ulcers with abnormal or indeterminate ultrasound⁵
- After stenting or surgery with signs of recurrence or indeterminate ultrasound⁶

Deep Venous Thrombosis or Embolism^{7, 8}

Page **1** of **7** Upper Extremity MRA_MRV

- After abnormal ultrasound of arm veins if it will change management, or with negative or indeterminate ultrasound to rule out other causes
- For evaluation of central veins
- Clinical suspicion of upper arterial emboli^{9, 10}

Clinical suspicion of vascular disease with abnormal or indeterminate ultrasound or other imaging^{9, 10}

- Tumor invasion^{11, 12}
- Trauma¹³
- Vasculitis^{2, 14}
- Aneurysm¹⁵
- Stenosis/occlusions¹⁶

Hemodialysis Graft Dysfunction, after Doppler ultrasound not adequate¹⁷ for treatment decisions¹⁸

Vascular Malformation^{19, 20}

- <u>After initial evaluation with ultrasound and results will change management **OR**</u>
- Inconclusive ultrasound OR
- For preoperative planning
 - MRI is also approvable for initial evaluation

Traumatic injuries with clinical findings suggestive of arterial injury – CTA preferred emergently¹³

Assessment/evaluation of known vascular disease/condition

Further evaluation of indeterminate findings on prior imaging (unless follow up is otherwise specified within the guideline):

- For initial evaluation of an inconclusive finding on a prior imaging report (i.e., x-ray, ultrasound or CT) that requires further clarification.
- One follow-up exam of a prior indeterminate MR/CT finding to ensure no suspicious interval change has occurred. (No further surveillance unless specified as highly suspicious or change was found on last follow-up exam.)

Pre-operative/procedural evaluation

• Pre-operative evaluation for a planned surgery or procedure²¹

Post-operative/procedural evaluations

Page **2** of **7** Upper Extremity MRA_MRV



• A follow-up study may be needed to help evaluate a patient's progress after treatment, procedure, intervention, or surgery. Documentation requires a medical reason that clearly indicates why additional imaging is needed for the type and area(s) requested.

Special Circumstances²²

- High suspicion of an acute arterial obstruction Arteriography preferred (the gold standard)
- Renal impairment
 - o Not on dialysis
 - Mild to moderate, GFR 30-45 ml/min MRA with contrast can be performed
 - Severe, GFR < 30 ml/min MRA without contrast
 - o On dialysis
 - CTA with contrast can be performed
- Doppler ultrasound can be useful in evaluating bypass grafts

BACKGROUND

Magnetic resonance angiography (MRA) is a noninvasive alternative to catheter angiography for evaluation of vascular structures in the upper extremity. Magnetic resonance venography (MRV) is used to image veins instead of arteries. MRA and MRV are less invasive than conventional x-ray digital subtraction angiography.

OVERVIEW

UPPER EXTREMITY DVT – "Secondary UEDVT is far more common. Indwelling venous devices, such as catheters, pacemakers, and defibrillators, put patients at the highest risk of thrombus. Other risk factors include advanced age, previous thrombophlebitis, postoperative state, hypercoagulability, heart failure, cancer, right-heart procedures, intensive care unit admissions, trauma, and extrinsic compression."⁷

MRA and Dialysis Graft – The management of the hemodialysis access is important for patients undergoing dialysis. With evaluation and interventions, the patency of hemodialysis fistulas may be prolonged. In selected cases, MRA is useful in the evaluation of hemodialysis graft dysfunction. MRA provides excellent image quality and accurately demonstrating significant stenosis with high sensitivity and specificity in the evaluation of hemodialysis graft²³ dysfunctions.



REFERENCES

1. Bae M, Chung SW, Lee CW, Choi J, Song S, Kim SP. Upper Limb Ischemia: Clinical Experiences of Acute and Chronic Upper Limb Ischemia in a Single Center. *Korean J Thorac Cardiovasc Surg*. Aug 2015;48(4):246-51. doi:10.5090/kjtcs.2015.48.4.246

2. Hotchkiss R, Marks T. Management of acute and chronic vascular conditions of the hand. *Curr Rev Musculoskelet Med*. Mar 2014;7(1):47-52. doi:10.1007/s12178-014-9202-6

3. Wong VW, Major MR, Higgins JP. Nonoperative Management of Acute Upper Limb Ischemia. *Hand (N Y)*. Jun 2016;11(2):131-43. doi:10.1177/1558944716628499

4. McMahan ZH, Wigley FM. Raynaud's phenomenon and digital ischemia: a practical approach to risk stratification, diagnosis and management. *Int J Clin Rheumtol*. 2010;5(3):355-370. doi:10.2217/ijr.10.17

Rosyid FN. Etiology, pathophysiology, diagnosis and management of diabetics' foot ulcer. *Int J Res Med Sci.* 2017;5(10):4206-13. doi:http://dx.doi.org/10.18203/2320-6012.ijrms20174548
 Pollak AW, Norton PT, Kramer CM. Multimodality imaging of lower extremity peripheral arterial disease: current role and future directions. *Circ Cardiovasc Imaging*. Nov 2012;5(6):797-807. doi:10.1161/circimaging.111.970814

7. American College of Radiology. ACR Appropriateness Criteria[®] Suspected Upper-Extremity Deep Vein Thrombosis. American College of Radiology. Updated 2019. Accessed January 5, 2022. https://acsearch.acr.org/docs/69417/Narrative/

 Heil J, Miesbach W, Vogl T, Bechstein WO, Reinisch A. Deep Vein Thrombosis of the Upper Extremity. *Dtsch Arztebl Int*. Apr 7 2017;114(14):244-249. doi:10.3238/arztebl.2017.0244
 Bozlar U, Ogur T, Khaja MS, All J, Norton PT, Hagspiel KD. CT angiography of the upper extremity arterial system: Part 2- Clinical applications beyond trauma patients. *AJR Am J Roentgenol*. Oct 2013;201(4):753-63. doi:10.2214/ajr.13.11208

10. Bozlar U, Ogur T, Norton PT, Khaja MS, All J, Hagspiel KD. CT angiography of the upper extremity arterial system: Part 1-Anatomy, technique, and use in trauma patients. *AJR Am J Roentgenol*. Oct 2013;201(4):745-52. doi:10.2214/ajr.13.11207

11. Jin T, Wu G, Li X, Feng X. Evaluation of vascular invasion in patients with musculoskeletal tumors of lower extremities: use of time-resolved 3D MR angiography at 3-T. *Acta Radiol*. May 2018;59(5):586-592. doi:10.1177/0284185117729185

 Kransdorf MJ, Murphey MD, Wessell DE, et al. ACR Appropriateness Criteria(*) Soft-Tissue Masses. J Am Coll Radiol. May 2018;15(5s):S189-s197. doi:10.1016/j.jacr.2018.03.012
 Wani ML, Ahangar AG, Ganie FA, Wani SN, Wani NU. Vascular injuries: trends in management. Trauma Man. Summer 2012;17(2):266. 0. doi:10.5812/traumamon.6228

management. *Trauma Mon*. Summer 2012;17(2):266-9. doi:10.5812/traumamon.6238 14. Fonseka CL, Galappaththi SR, Abeyaratne D, Tissera N, Wijayaratne L. A Case of Polyarteritis Nodosa Presenting as Rapidly Progressing Intermittent Claudication of Right Leg. *Case Rep Med*. 2017;2017:4219718. doi:10.1155/2017/4219718

15. Verikokos C, Karaolanis G, Doulaptsis M, et al. Giant popliteal artery aneurysm: case report and review of the literature. *Case Rep Vasc Med*. 2014;2014:780561. doi:10.1155/2014/780561



16. Menke J, Larsen J. Meta-analysis: Accuracy of contrast-enhanced magnetic resonance angiography for assessing steno-occlusions in peripheral arterial disease. *Ann Intern Med*. Sep 7 2010;153(5):325-34. doi:10.7326/0003-4819-153-5-201009070-00007

17. Richarz S, Isaak A, Aschwanden M, Partovi S, Staub D. Pre-procedure imaging planning for dialysis access in patients with end-stage renal disease using ultrasound and upper extremity computed tomography angiography: a narrative review. *Cardiovascular Diagnosis and Therapy*. 2022;13(1):122-132.

18. Murphy EA, Ross RA, Jones RG, et al. Imaging in Vascular Access. *Cardiovasc Eng Technol*. Sep 2017;8(3):255-272. doi:10.1007/s13239-017-0317-y

19. Madani H, Farrant J, Chhaya N, et al. Peripheral limb vascular malformations: an update of appropriate imaging and treatment options of a challenging condition. *Br J Radiol*. Mar 2015;88(1047):20140406. doi:10.1259/bjr.20140406

20. Obara P, McCool J, Kalva SP, et al. ACR Appropriateness Criteria[®] Clinically Suspected Vascular Malformation of the Extremities. *J Am Coll Radiol*. Nov 2019;16(11s):S340-s347. doi:10.1016/j.jacr.2019.05.013

21. Ahmed O, Hanley M, Bennett SJ, et al. ACR Appropriateness Criteria([®]) Vascular Claudication-Assessment for Revascularization. *J Am Coll Radiol*. May 2017;14(5s):S372-s379. doi:10.1016/j.jacr.2017.02.037

22. Weiss CR, Azene EM, Majdalany BS, et al. ACR Appropriateness Criteria([®]) Sudden Onset of Cold, Painful Leg. *J Am Coll Radiol*. May 2017;14(5s):S307-s313. doi:10.1016/j.jacr.2017.02.015

23. Jin WT, Zhang GF, Liu HC, Zhang H, Li B, Zhu XQ. Non-contrast-enhanced MR angiography for detecting arteriovenous fistula dysfunction in haemodialysis patients. *Clin Radiol*. Aug 2015;70(8):852-7. doi:10.1016/j.crad.2015.04.005

24. Conte MS, Bradbury AW, Kolh P, et al. Global vascular guidelines on the management of chronic limb-threatening ischemia. *J Vasc Surg*. Jun 2019;69(6s):3S-125S.e40. doi:10.1016/j.jvs.2019.02.016

25. Kim CY, Merkle EM. Time-resolved MR angiography of the central veins of the chest. *AJR Am J Roentgenol*. Nov 2008;191(5):1581-8. doi:10.2214/ajr.08.1027

© 2008-2024 National Imaging Associates, Inc., All Rights Reserved.

POLICY HISTORY

Date	Summary	
April 2023	Updated references	
	Modified background section	
	Added vascular malformations	
	Added indeterminate prior imaging findings	
March 2022	 Clarified renal impairment, not on dialysis, mild to moderate, GFR 30-45 ml/min MRA with contrast can be performed Updated background section for upper extremity DVT 	

Page 6 of 7 Upper Extremity MRA_MRV



Reviewed / Approved by NIA Clinical Guideline Committee

Disclaimer: National Imaging Associates, Inc. (NIA) authorization policies do not constitute medical advice and are not intended to govern or otherwise influence the practice of medicine. These policies are not meant to supplant your normal procedures, evaluation, diagnosis, treatment and/or care plans for your patients. Your professional judgement must be exercised and followed in all respects with regard to the treatment and care of your patients. These policies apply to all Evolent Health LLC subsidiaries including, but not limited to, National Imaging Associates ("NIA"). The policies constitute only the reimbursement and coverage guidelines of NIA. Coverage for services varies for individual members in accordance with the terms and conditions of applicable Certificates of Coverage, Summary Plan Descriptions, or contracts with governing regulatory agencies. NIA reserves the right to review and update the guidelines at its sole discretion. Notice of such changes, if necessary, shall be provided in accordance with the terms and conditions of provider agreements and any applicable laws or regulations.



*National Imaging Associates, Inc.		
Clinical guidelines	Original Date: September 1997	
LOWER EXTREMITY CT		
(Foot, Ankle, Knee, Leg or Hip CT)		
CPT Codes: 73700, 73701, 73702	Last Revised Date: May 2023	
Guideline Number: NIA_CG_057-2	Implementation Date: January 2024	

GENERAL INFORMATION

- It is an expectation that all patients receive care/services from a licensed clinician. All appropriate supporting documentation, including recent pertinent office visit notes, laboratory data, and results of any special testing must be provided. If applicable: All prior relevant imaging results and the reason that alternative imaging cannot be performed must be included in the documentation submitted.
- Where a specific clinical indication is not directly addressed in this guideline, medical necessity determination will be made based on widely accepted standard of care criteria. These criteria are supported by evidence-based or peer-reviewed sources such as medical literature, societal guidelines and state/national recommendations.

INDICATIONS FOR LOWER EXTREMITY CT (FOOT, ANKLE, KNEE, LEG or HIP)

(Plain radiographs must precede CT evaluation)

Some indications are for <u>MRI, CT, or MR or CT Arthrogram</u>. More than one should not be approved at the same time.

If a CT Arthrogram fits approvable criteria below, approve as CT.

Joint or muscle pain without positive findings on an orthopedic exam as listed below and, after x-ray completed¹⁻³ (does not apply to young children). If MRI contraindicated or cannot be performed or requested as a CT arthrogram

- Persistent joint or musculotendinous pain unresponsive to conservative treatment*, within the last 6 months which includes active medical therapy (physical therapy, chiropractic treatments, and/or physician supervised exercise**) of at least four (4) weeks, OR
- With progression or worsening of symptoms during the course of conservative treatment

Page **1** of **16** Lower Extremity CT Joint specific approvable provocative orthopedic examination tests and suspected injuries⁴ (If MRI contraindicated or cannot be performed or requested as a CT arthrogram).

Note: With a positive orthopedic sign, an initial x-ray is always preferred, however, it is not required to approve advanced imaging **UNLESS** otherwise specified in **bold** below. Any test that suggests joint instability requires further imaging (list is not all inconclusive)

ANKLE⁵⁻⁷

- Syndesmotic injury (high ankle injury) with tenderness to palpation over the syndesmosis (AITFL anterior inferior tibiofibular ligament) and any of the following:
 - Positive stress x-rays
 - o Squeeze test
 - o Cotton test
 - Dorsiflexion external rotation test.
- Unstable lateral injury to ATFL (anterior talofibular ligament) with suspicion of a possible associated fracture around the ankle or a possible osteochondral injury of the talus **AFTER non-diagnostic or inconclusive x-rays** and any ONE of the following:
 - Positive stress x-rays
 - Positive anterior drawer test
 - Positive posterior drawer test
- Achilles tendon tear
 - o Thompson test

KNEE^{1, 8-12}

- Anterior cruciate ligament (ACL) Injury
 - Positive testing:
 - Anterior drawer
 - Lachman's
 - Pivot shift test

OR

- Suspected ACL Rupture Acute knee injury with physical exam limited by pain and swelling AFTER initial x-ray completed^{13, 14}
 - Based on mechanism of injury, i.e., twisting, blunt force
 - Normal x-ray:
 - o Extreme pain, inability to stand, audible pop at time of injury, very swollen joint
 - Abnormal x-ray:
 - Large joint effusion on x-ray knee effusion
- Acute mechanical locking of the knee not due to guarding¹⁵
- Meniscal injury/tear (A positive test is denoted by pain or audible/palpable clunk)
 - McMurray's Compression
 - o Apley's

Page **2** of **16** Lower Extremity CT



- o Thessaly test
- Patellar dislocation (acute or recurrent)
 - Positive patellofemoral apprehension test
 - Radiographic findings compatible with a history of patellar dislocation (i.e., lipohemarthrosis or osteochondral fracture)
- Posterior cruciate ligament (PCL) injury
 - o Posterior drawer
 - Posterior tibial sag (Godfrey or step-off test)
- Medial collateral ligament tear
 - Positive valgus stress testing/laxity
- Lateral Collateral ligament tear
 - Positive Varus stress testing/laxity

HIP

- Femoroacetabular impingement (FAI)/ Labral tear
 - Anterior Impingement sign (aka FADIR test)¹⁶⁻¹⁸
 - Posterior Impingement sign (Pain with hip extension and external rotation on exam)¹⁹
 - Persistent hip mechanical symptoms (after initial radiographs completed) including clicking, locking, catching, giving way or hip instability with a clinical suspicion of labral tear and/or radiographic findings suggestive of FAI (i.e cross over sign/pistol grip deformity) and suspected labral tear
 - o To determine candidacy for hip preservation surgery for known FAI²⁰

NOTE: For evaluation of both hips when the patient meets hip MRI guidelines (x-ray + persistent pain unresponsive to conservative treatment) for both the right and left hip, Pelvis MRI (**NIA_CG_037**) is the preferred study

- If labral tear is suspected and fulfills above criteria, then bilateral hip MRIs are the preferred studies (not Pelvis MRI)
- If bilateral hip arthrograms are requested and otherwise meet guidelines, bilateral hip MRIs are the preferred studies (not Pelvis MRI)

Tendon Rupture after x-ray²¹⁻²⁴ (not listed in above) - If MRI contraindicated or cannot be performed.

• High clinical suspicion of specific tendon rupture based on mechanism of injury and physical findings (i.e., palpable defect in quadriceps or patellar tendon rupture)

Trauma

Bone Fracture (If MRI contraindicated or cannot be performed)

• Hip and femur

Page **3** of **16** Lower Extremity CT



- Suspected occult, stress or insufficiency fracture with a negative or nondiagnostic initial x-ray²⁵:
 - Approve an immediate CT if contraindication to MRI or MRI cannot be performed (no follow up radiographs required)
- Non-hip extremities: suspected occult, stress, or insufficiency fracture
 - If x-rays, taken 10-14 days after the injury or clinical assessment, are negative or nondiagnostic²⁶
 - If at high risk for a complete fracture with conservative therapy (e.g., navicular bone), then immediate CT is warranted²⁷
- Pathologic or concern for impending fracture on x-ray²⁸ approve immediate CT
- Suspected ligamentous/tendon injury with known fractures on x-ray that may require surgery

Fracture Nonunion

• Nonunion or delayed union as demonstrated by no healing between two sets of x-rays. If a fracture has not healed by 4-6 months, there is delayed union. Incomplete healing by 6-8 months is nonunion

Osteochondral Lesions (defects, fractures, osteochondritis dissecans) and x-ray done ^{8, 29-32}

• Clinical suspicion based on mechanism of injury and physical findings

Joint prosthesis/replacement

- Suspected joint prosthesis loosening or dysfunction, (i.e. pseudotumor formation) after initial x-rays ^{33, 34}
- Suspected metallosis with painful metal on metal hip replacement after initial x-rays
 - After initial x-rays and Cobalt chromium levels > 7ppb³⁵
 - Abnormal joint aspiration

Extremity Mass

- Mass or lesion after non-diagnostic x-ray or ultrasound³⁶. MRI preferred. CT is better than MRI to evaluate mass calcification or bone involvement and may complement or replace MRI³⁷
 - o Baker's cyst should be initially evaluated with ultrasound
 - o If superficial, then ultrasound is the initial study
 - If deep, then x-ray is the initial study
- Vascular malformations
 - After initial evaluation with ultrasound and results will change management or for preoperative planning³⁸
 - CTA is also approvable for initial evaluation
 - Follow up after treatment/embolization

Page **4** of **16** Lower Extremity CT



Known Primary Cancer of the Extremity³⁹⁻⁴³

- Initial staging primary extremity tumor
- Follow-up of known primary cancer of patient undergoing active treatment within the past year or as per surveillance imaging guidance for that cancer
- Signs or symptoms or imaging findings suspicious for recurrence
- Suspected metastatic disease with signs/symptoms and after initial imaging with radiographs

Further evaluation of indeterminate or questionable findings on prior imaging and MRI cannot be performed or CT is preferred (i.e., tumor matrix):

- For <u>initial</u> evaluation of an <u>inconclusive finding on a prior imaging report</u> (i.e., x-ray, ultrasound, MRI) that requires further clarification.
- <u>One</u> follow-up exam of a prior indeterminate MR/CT finding to ensure no suspicious interval change has occurred. (No further surveillance unless specified as highly suspicious or change was found on last follow-up exam

Osteonecrosis (Avascular necrosis (AVN), Legg-Calve-Perthes Disease) when MRI is contraindicated or cannot be performed⁴⁴⁻⁴⁶

- To further characterize a prior abnormal x-ray
- Normal or indeterminate x-rays but symptomatic and high risk (e.g., glucocorticosteroid use, renal transplant recipient, glycogen storage disease, alcohol abuse,⁴⁷ sickle cell anemia⁴⁸)
- Known osteonecrosis to evaluate a contralateral joint after initial x-rays

Loose bodies or synovial chondromatosis and after x-ray or ultrasound completed (If MRI contraindicated or cannot be completed)

• In the setting of joint pain or mechanical symptoms⁴⁹

Infection of Bone, Joint, or Soft tissue abscess^{50, 51}

Note: MRI and nuclear medicine studies are recommended for acute infection as they are more sensitive in detecting early changes of osteomyelitis.^{52, 53} CT is better at demonstrating findings of chronic osteomyelitis (sequestra, involucrum, cloaca, sinus tracts) as well as detecting soft tissue gas and foreign bodies.⁵⁴

- Abnormal x-ray or ultrasound
- Negative x-ray but with a clinical suspicion of infection
 - Signs and symptoms of joint or bone infection include:
 - Pain and swelling
 - Decrease range of motion
 - Fevers

Page **5** of **16** Lower Extremity CT



- Laboratory findings of infection include any of the following:
 - Elevated ESR or CRP
 - Elevated white blood cell count
 - Positive joint aspiration
- Ulcer (diabetic, pressure, ischemic, traumatic) with signs of infection (redness, warm, swelling, pain, discharge which may range from white to serosanguineous) that is not improving despite treatment and bone or deep infection is suspected⁵⁵
 - Increased suspicion if size or temperature increases, bone is exposed/positive probe-to-bone test, new areas of breakdown, new smell⁵⁶
- Neuropathic foot with friable or discolored granulation tissue, foul odor, non-purulent discharge, and delayed wound healing⁵⁷

Pre-operative/procedural evaluation

• Pre-operative evaluation for a planned surgery or procedure

Post-operative/procedural evaluation

- When imaging, physical, or laboratory findings indicate joint infection, delayed or nonhealing, or other surgical/procedural complications
- Trendelenburg sign or other indication of muscle or nerve damage after recent hip surgery

For evaluation of known or suspected autoimmune disease (e.g., rheumatoid arthritis) and MRI is contraindicated or cannot be performed⁵⁸

- Further evaluation of an abnormality or non-diagnostic findings on prior imaging
- Initial imaging of a single joint for diagnosis or response to therapy after plain films and appropriate lab tests (e.g., RF, ANA, CRP, ESR)
- To determine change in treatment or when diagnosis is uncertain prior to start of treatment
- Follow-up to determine treatment efficacy of the following:
 - o Early rheumatoid arthritis
 - Advanced rheumatoid arthritis if x-ray and ultrasound are equivocal or non-contributory

Known or suspected inflammatory myopathies (If MRI contraindicated or cannot be performed): (Includes polymyositis, dermatomyositis, immune-mediated necrotizing myopathy, inclusion body myositis)^{59, 60}

- For diagnosis
- For biopsy planning

Crystalline Arthropathy

Page **6** of **16** Lower Extremity CT



- Dual-energy CT can be used to characterize crystal deposition disease (i.e., gout) after
 - o Appropriate rheumatological work up and initial x-rays AND
 - After inconclusive joint aspiration or when joint aspiration cannot be performed OR⁶¹
 - o In the setting of extra-articular crystal deposits (i.e., tendons or bursa)

Peripheral Nerve Entrapment (e.g., tarsal tunnel, Morton's neuroma) and MRI is contraindicated or cannot be performed, including any of the following⁶²⁻⁶⁵

- Abnormal Electromyogram or Nerve conduction study
- Abnormal x-ray or ultrasound
- Clinical suspicion and failed 4 weeks conservative treatment including at least 2 of the following (active treatment with physical therapy is not required):
 - Activity modification
 - o Rest, ice, or heat
 - o Splinting or orthotics
 - o Medication

Leg length discrepancy

• CT scanogram ^{66, 67}

Foreign Body⁶⁸

• Indeterminate x-ray and ultrasound

Painful acquired or congenital flatfoot deformity in an adult, after x-ray completed and MRI is contraindicated or cannot be performed.

• After failure of active conservative therapy listed above^{69, 70}

Pediatrics

- Osteoid Osteoma after an x-ray is done⁷¹
- Painful flatfoot (pes planus) deformity with suspected tarsal coalition, not responsive to active conservative care⁷²
 - When MRI cannot be performed
 - Extra-articular coalition is suspected (bony bridges around the joints)
 - When needed for surgical planning⁷³

BACKGROUND



Plain radiographs are typically used as the first-line modality for assessment of lower extremity conditions. Computed tomography (CT) is used for evaluation of tumors, metastatic lesions, infection, fractures, and other problems. Magnetic resonance imaging (MRI) is the first-line choice for imaging of many conditions, but CT may be used in these cases if MRI is contraindicated or unable to be performed.

OVERVIEW

*Conservative Therapy – (musculoskeletal) should include a multimodality approach consisting of a combination of active and inactive components. Inactive components such as rest, ice, heat, modified activities, medical devices (such as crutches, immobilizer, metal braces, orthotics, rigid stabilizer, or splints, etc. and not to include neoprene sleeves), medications, injections (bursal, and/or joint, not including trigger point), and diathermy, can be utilized. Active modalities may consist of physical therapy, a physician-supervised home exercise program**, and/or chiropractic care.

****Home Exercise Program (HEP)** – the following two elements are required to meet guidelines for completion of conservative therapy:

- Information provided on exercise prescription/plan AND
- Follow up with member with information provided regarding completion of HEP (after suitable 4-week period), or inability to complete HEP due to physical reason- i.e., increased pain, inability to physically perform exercises. (Patient inconvenience or noncompliance without explanation does not constitute "inability to complete" HEP).

Joint Implants and Hardware – Dual-energy CT may be useful for metal artifact reduction if available but is also imperfect as the correction is based on a projected approximation of x-ray absorption, and it does not correct for scatter.⁷⁴ Dual-energy CT can be used to characterize crystal deposition disease, such as gout versus CPPD (calcium pyrophosphate deposition).⁶¹

CT and Osteolysis – Since computed tomography scans show both the extent and the location of lytic lesions, they are useful to guide treatment decisions, as well as to assist in planning for surgical intervention when needed, in patients with suspected osteolysis after Total Hip Arthroplasty (THA).

American Academy of Pediatrics "Choosing Wisely" Guidelines advise against ordering advanced imaging studies (MRI or CT) for most musculoskeletal conditions in a child until all appropriate clinical, laboratory and plain radiographic examinations have been completed. "History, physical examination, and appropriate radiographs remain the primary diagnostic modalities in pediatric orthopedics, as they are both diagnostic and prognostic for the great majority of pediatric musculoskeletal conditions. Examples of such conditions would include, but not be limited to, the work up of injury or pain (spine, knees and ankles), possible infection, and deformity. MRI examinations and other advanced imaging studies frequently require

Page **8** of **16** Lower Extremity CT



*National Imaging Associates, Inc. (NIA) is a subsidiary of Evolent Health LLC. © 1997-2024 National Imaging Associates, Inc., All Rights Reserved. sedation in the young child (5 years old or less) and may not result in appropriate interpretation if clinical correlations cannot be made. Many conditions require specific MRI sequences or protocols best ordered by the specialist who will be treating the patient...if you believe findings warrant additional advanced imaging, discuss with the consulting orthopedic surgeon to make sure the optimal studies are ordered."⁷⁵

Page **9** of **16** Lower Extremity CT



REFERENCES

1. Katz JN, Brophy RH, Chaisson CE, et al. Surgery versus physical therapy for a meniscal tear and osteoarthritis. *N Engl J Med*. May 2 2013;368(18):1675-84. doi:10.1056/NEJMoa1301408

2. Mordecai SC, Al-Hadithy N, Ware HE, Gupte CM. Treatment of meniscal tears: An evidence based approach. *World J Orthop*. Jul 18 2014;5(3):233-41. doi:10.5312/wjo.v5.i3.233

3. American College of Radiology. ACR Appropriateness Criteria[®] Chronic Foot Pain. American College of Radiology (ACR). Updated 2020. Accessed Janaury 23, 2023.

https://acsearch.acr.org/docs/69424/Narrative/

4. Fox MG, Chang EY, Amini B, et al. ACR Appropriateness Criteria([®]) Chronic Knee Pain. *J Am Coll Radiol*. Nov 2018;15(11s):S302-s312. doi:10.1016/j.jacr.2018.09.016

5. Chen ET, Borg-Stein J, McInnis KC. Ankle Sprains: Evaluation, Rehabilitation, and Prevention. *Curr Sports Med Rep.* Jun 2019;18(6):217-223. doi:10.1249/jsr.00000000000000603

6. Scillia AJ, Pierce TP, Issa K, et al. Low Ankle Sprains: A Current Review of Diagnosis and Treatment. *Surg Technol Int*. Jul 25 2017;30:411-414.

7. Petersen W, Rembitzki IV, Koppenburg AG, et al. Treatment of acute ankle ligament injuries: a systematic review. *Arch Orthop Trauma Surg*. Aug 2013;133(8):1129-41. doi:10.1007/s00402-013-1742-5

8. American College of Radiology. ACR Appropriateness Criteria[®] Acute Trauma to the Knee. American College of Radiology (ACR). Updated 2019. Accessed January 23, 2023. https://acsearch.acr.org/docs/69419/Narrative/

9. Doral MN, Bilge O, Huri G, Turhan E, Verdonk R. Modern treatment of meniscal tears. *EFORT Open Rev.* May 2018;3(5):260-268. doi:10.1302/2058-5241.3.170067

10. Mohankumar R, White LM, Naraghi A. Pitfalls and pearls in MRI of the knee. *AJR Am J Roentgenol*. Sep 2014;203(3):516-30. doi:10.2214/ajr.14.12969

11. Smith BE, Thacker D, Crewesmith A, Hall M. Special tests for assessing meniscal tears within the knee: a systematic review and meta-analysis. *Evid Based Med*. Jun 2015;20(3):88-97. doi:10.1136/ebmed-2014-110160

12. Smoak JB, Matthews JR, Vinod AV, Kluczynski MA, Bisson LJ. An Up-to-Date Review of the Meniscus Literature: A Systematic Summary of Systematic Reviews and Meta-analyses. *Orthop J Sports Med*. Sep 2020;8(9):2325967120950306. doi:10.1177/2325967120950306

13. Cecava ND, Dieckman S, Banks KP, Mansfield LT. Traumatic knee injury: correlation of radiographic effusion size with the presence of internal derangement on magnetic resonance imaging. *Emerg Radiol*. Oct 2018;25(5):479-487. doi:10.1007/s10140-018-1605-z

14. Wheeless CR, Nunley JA, Urbaniak JR, Duke University Medical Center's Division of Orthopedic Surgery, . Wheeless' textbook of orthopaedics. Data Trace Internet Publishing, LLC;
2016. Updated 2018. http://www.wheelessonline.com/

15. Hussin P, Mawardi M, Nizlan NM. The 'Chalky Culprit' of acute locked knee. *G Chir*. Sep-Oct 2014;35(9-10):239-40.

16. Hananouchi T, Yasui Y, Yamamoto K, Toritsuka Y, Ohzono K. Anterior impingement test for labral lesions has high positive predictive value. *Clin Orthop Relat Res*. Dec 2012;470(12):3524-9. doi:10.1007/s11999-012-2450-0

17. Naraghi A, White LM. MRI of Labral and Chondral Lesions of the Hip. *AJR Am J Roentgenol*. Sep 2015;205(3):479-90. doi:10.2214/ajr.14.12581

18. American College of Radiology. ACR Appropriateness Criteria[®] Acute Hip Pain-Suspected Fracture. American College of Radiology. Updated 2018. Accessed Janaury 23, 2023. https://acsearch.acr.org/docs/3082587/Narrative/

19. Groh MM, Herrera J. A comprehensive review of hip labral tears. *Curr Rev Musculoskelet Med*. Jun 2009;2(2):105-17. doi:10.1007/s12178-009-9052-9

20. Li AE, Jawetz ST, Greditzer HGt, Burge AJ, Nawabi DH, Potter HG. MRI for the preoperative evaluation of femoroacetabular impingement. *Insights Imaging*. Apr 2016;7(2):187-98. doi:10.1007/s13244-015-0459-0

21. Wilkins R, Bisson LJ. Operative versus nonoperative management of acute Achilles tendon ruptures: a quantitative systematic review of randomized controlled trials. *Am J Sports Med*. Sep 2012;40(9):2154-60. doi:10.1177/0363546512453293

22. Rubin DA. Imaging diagnosis and prognostication of hamstring injuries. *AJR Am J Roentgenol*. Sep 2012;199(3):525-33. doi:10.2214/ajr.12.8784

Peck J, Gustafson K, Bahner D. Diagnosis of Achilles tendon rupture with ultrasound in the emergency department setting. Images in Academic Medicine: Republication. *International Journal of Academic Medicine*. May 1, 2017 2017;3(3):205-207. doi:10.4103/ijam.ljam_16_17
 Garras DN, Raikin SM, Bhat SB, Taweel N, Karanjia H. MRI is unnecessary for diagnosing acute Achilles tendon ruptures: clinical diagnostic criteria. *Clin Orthop Relat Res*. Aug 2012;470(8):2268-73. doi:10.1007/s11999-012-2355-y

25. Bencardino JT, Stone TJ, Roberts CC, et al. ACR Appropriateness Criteria([®]) Stress (Fatigue/Insufficiency) Fracture, Including Sacrum, Excluding Other Vertebrae. *J Am Coll Radiol*. May 2017;14(5s):S293-s306. doi:10.1016/j.jacr.2017.02.035

26. Uthgenannt BA, Kramer MH, Hwu JA, Wopenka B, Silva MJ. Skeletal self-repair: stress fracture healing by rapid formation and densification of woven bone. *J Bone Miner Res*. Oct 2007;22(10):1548-56. doi:10.1359/jbmr.0070614

27. Kellar J, Givertz A, Mathias J, Cohen J. Bisphosphonate-related Femoral Shaft Fracture. *Clin Pract Cases Emerg Med*. Feb 2020;4(1):62-64. doi:10.5811/cpcem.2019.10.45007

28. Fayad LM, Kawamoto S, Kamel IR, et al. Distinction of long bone stress fractures from pathologic fractures on cross-sectional imaging: how successful are we? *AJR Am J Roentgenol*. Oct 2005;185(4):915-24. doi:10.2214/ajr.04.0950

29. Mintz DN, Roberts CC, Bencardino JT, et al. ACR Appropriateness Criteria([®]) Chronic Hip Pain. *J Am Coll Radiol*. May 2017;14(5s):S90-s102. doi:10.1016/j.jacr.2017.01.035
30. Smith TO, Drew BT, Toms AP, Donell ST, Hing CB. Accuracy of magnetic resonance imaging, magnetic resonance arthrography and computed tomography for the detection of chondral lesions of the knee. *Knee Surg Sports Traumatol Arthrosc*. Dec 2012;20(12):2367-79. doi:10.1007/s00167-012-1905-x

31. van Bergen CJ, van den Ende KI, Ten Brinke B, Eygendaal D. Osteochondritis dissecans of the capitellum in adolescents. *World J Orthop*. Feb 18 2016;7(2):102-8. doi:10.5312/wjo.v7.i2.102



32. van Dijk CN, Reilingh ML, Zengerink M, van Bergen CJ. Osteochondral defects in the ankle: why painful? *Knee Surg Sports Traumatol Arthrosc*. May 2010;18(5):570-80. doi:10.1007/s00167-010-1064-x

33. Fritz J, Lurie B, Potter HG. MR Imaging of Knee Arthroplasty Implants. *Radiographics*. Sep-Oct 2015;35(5):1483-501. doi:10.1148/rg.2015140216

34. Fritz J, Lurie B, Miller TT, Potter HG. MR imaging of hip arthroplasty implants. *Radiographics*. Jul-Aug 2014;34(4):E106-32. doi:10.1148/rg.344140010

35. Hart AJ, Sabah SA, Bandi AS, et al. Sensitivity and specificity of blood cobalt and chromium metal ions for predicting failure of metal-on-metal hip replacement. *The Journal of Bone & Joint Surgery British Volume*. 2011;93-B(10):1308-1313. doi:10.1302/0301-620x.93b10.26249
36. Kransdorf MJ, Murphey MD, Wessell DE, et al. ACR Appropriateness Criteria([®]) Soft-Tissue Masses. *J Am Coll Radiol*. May 2018;15(5s):S189-s197. doi:10.1016/j.jacr.2018.03.012
37. Subhawong TK, Fishman EK, Swart JE, Carrino JA, Attar S, Fayad LM. Soft-tissue masses and masslike conditions: what does CT add to diagnosis and management? *AJR Am J Roentgenol*.

Jun 2010;194(6):1559-67. doi:10.2214/ajr.09.3736

38. American College of Radiology. ACR Appropriateness Criteria[®] Clinically Suspected Vascular Malformation of the Extremities. American College of Radiology. Updated 2019. Accessed March 30, 2023. https://acsearch.acr.org/docs/3102393/Narrative/

39. American College of Radiology. ACR Appropriateness Criteria[®] Primary Bone Tumors. American College of Radiology. Updated 2019. Accessed January 23, 2023. https://acsearch.acr.org/docs/69421/Narrative/

40. American College of Radiology. ACR Appropriateness Criteria[®] Malignant or Aggressive Primary Musculoskeletal Tumor-Staging And Surveillance. American College of Radiology. Updated 2022. Accessed January 23, 2023. https://acsearch.acr.org/docs/69428/Narrative/ 41. Holzapfel K, Regler J, Baum T, et al. Local Staging of Soft-Tissue Sarcoma: Emphasis on Assessment of Neurovascular Encasement-Value of MR Imaging in 174 Confirmed Cases. *Radiology*. May 2015;275(2):501-9. doi:10.1148/radiol.14140510

42. Kircher MF, Willmann JK. Molecular body imaging: MR imaging, CT, and US. Part II. Applications. *Radiology*. Aug 2012;264(2):349-68. doi:10.1148/radiol.12111703

43. NCCN Imaging Appropriate Use Criteria[™]. National Comprehensive Cancer Network (NCCN). Accessed January 23, 2023. https://www.nccn.org/professionals/imaging/default.aspx
44. Felten R, Perrin P, Caillard S, Moulin B, Javier RM. Avascular osteonecrosis in kidney transplant recipients: Risk factors in a recent cohort study and evaluation of the role of secondary hyperparathyroidism. *PLoS One*. 2019;14(2):e0212931. doi:10.1371/journal.pone.0212931

45. Murphey MD, Foreman KL, Klassen-Fischer MK, Fox MG, Chung EM, Kransdorf MJ. From the radiologic pathology archives imaging of osteonecrosis: radiologic-pathologic correlation. *Radiographics*. Jul-Aug 2014;34(4):1003-28. doi:10.1148/rg.344140019

46. American College of Radiology. ACR Appropriateness Criteria[®] Osteonecrosis. American College of Radiology. Updated 2022. Accessed January 23, 2023.

https://acsearch.acr.org/docs/69420/Narrative/



47. Fukushima W, Fujioka M, Kubo T, Tamakoshi A, Nagai M, Hirota Y. Nationwide epidemiologic survey of idiopathic osteonecrosis of the femoral head. *Clin Orthop Relat Res*. Oct 2010;468(10):2715-24. doi:10.1007/s11999-010-1292-x

48. Wali Y, Almaskari S. Avascular Necrosis of the Hip in Sickle Cell Disease in Oman: Is it serious enough to warrant bone marrow transplantation? *Sultan Qaboos Univ Med J*. Feb 2011;11(1):127-8.

49. Rajani R, Quinn RH, Fischer SJ. Synovial Chondromatosis. American Academy of Orthopaedic Surgeons (AAOS). Updated January 2022. Accessed January 23, 2023. https://orthoinfo.aaos.org/en/diseases--conditions/synovial-chondromatosis

50. Dodwell ER. Osteomyelitis and septic arthritis in children: current concepts. *Curr Opin Pediatr*. Feb 2013;25(1):58-63. doi:10.1097/MOP.0b013e32835c2b42

51. Glaudemans A, Jutte PC, Cataldo MA, et al. Consensus document for the diagnosis of peripheral bone infection in adults: a joint paper by the EANM, EBJIS, and ESR (with ESCMID endorsement). *Eur J Nucl Med Mol Imaging*. Apr 2019;46(4):957-970. doi:10.1007/s00259-019-4262-x

52. Mandell JC, Khurana B, Smith JT, Czuczman GJ, Ghazikhanian V, Smith SE. Osteomyelitis of the lower extremity: pathophysiology, imaging, and classification, with an emphasis on diabetic foot infection. *Emerg Radiol*. Apr 2018;25(2):175-188. doi:10.1007/s10140-017-1564-9

53. American College of Radiology. ACR Appropriateness Criteria[®] Suspected Osteomyelitis, Septic Arthritis, or Soft Tissue Infection (Excluding Spine and Diabetic Foot). American College of Radiology (ACR). Updated 2022. Accessed January 23, 2023.

https://acsearch.acr.org/docs/3094201/Narrative/

54. Fayad LM, Carrino JA, Fishman EK. Musculoskeletal infection: role of CT in the emergency department. *Radiographics*. Nov-Dec 2007;27(6):1723-36. doi:10.1148/rg.276075033 55. Walker EA, Beaman FD, Wessell DE, et al. ACR Appropriateness Criteria[®] Suspected

Osteomyelitis of the Foot in Patients With Diabetes Mellitus. *J Am Coll Radiol*. Nov 2019;16(11s):S440-s450. doi:10.1016/j.jacr.2019.05.027

56. Bowers S, Franco E. Chronic Wounds: Evaluation and Management. *Am Fam Physician*. Feb 1 2020;101(3):159-166.

57. Pitocco D, Spanu T, Di Leo M, et al. Diabetic foot infections: a comprehensive overview. *Eur Rev Med Pharmacol Sci*. Apr 2019;23(2 Suppl):26-37. doi:10.26355/eurrev_201904_17471 58. Colebatch AN, Edwards CJ, Østergaard M, et al. EULAR recommendations for the use of

imaging of the joints in the clinical management of rheumatoid arthritis. *Ann Rheum Dis*. Jun 2013;72(6):804-14. doi:10.1136/annrheumdis-2012-203158

59. Jia Y, Tian H, Deng J, Yu K. Multimodal imaging for the clinical assessment of dermatomyositis and polymyositis: A systematic review. *Radiology of Infectious Diseases*. 2017/06/01/ 2017;4(2):81-87. doi:https://doi.org/10.1016/j.jrid.2017.01.003

60. Joyce NC, Oskarsson B, Jin LW. Muscle biopsy evaluation in neuromuscular disorders. *Phys Med Rehabil Clin N Am*. Aug 2012;23(3):609-31. doi:10.1016/j.pmr.2012.06.006

61. Chou H, Chin TY, Peh WC. Dual-energy CT in gout - A review of current concepts and applications. *J Med Radiat Sci*. Mar 2017;64(1):41-51. doi:10.1002/jmrs.223

62. Domkundwar S, Autkar G, Khadilkar SV, Virarkar M. Ultrasound and EMG-NCV study (electromyography and nerve conduction velocity) correlation in diagnosis of nerve pathologies. *J Ultrasound*. Jun 2017;20(2):111-122. doi:10.1007/s40477-016-0232-3
63. Dong Q, Jacobson JA, Jamadar DA, et al. Entrapment neuropathies in the upper and lower limbs: anatomy and MRI features. *Radiol Res Pract*. 2012;2012:230679. doi:10.1155/2012/230679

64. Donovan A, Rosenberg ZS, Cavalcanti CF. MR imaging of entrapment neuropathies of the lower extremity. Part 2. The knee, leg, ankle, and foot. *Radiographics*. Jul-Aug 2010;30(4):1001-19. doi:10.1148/rg.304095188

65. Tos P, Crosio A, Pugliese P, Adani R, Toia F, Artiaco S. Painful scar neuropathy: principles of diagnosis and treatment. *Plastic and Aesthetic Research*. 2015;2:156-164. doi:10.4103/2347-9264.160878

66. Guggenberger R, Pfirrmann CW, Koch PP, Buck FM. Assessment of lower limb length and alignment by biplanar linear radiography: comparison with supine CT and upright full-length radiography. *AJR Am J Roentgenol*. Feb 2014;202(2):W161-7. doi:10.2214/ajr.13.10782
67. Sabharwal S, Kumar A. Methods for assessing leg length discrepancy. *Clin Orthop Relat Res*.

Dec 2008;466(12):2910-22. doi:10.1007/s11999-008-0524-9

68. Laya BF, Restrepo R, Lee EY. Practical Imaging Evaluation of Foreign Bodies in Children: An Update. *Radiol Clin North Am*. Jul 2017;55(4):845-867. doi:10.1016/j.rcl.2017.02.012
69. Abousayed MM, Alley MC, Shakked R, Rosenbaum AJ. Adult-Acquired Flatfoot Deformity: Etiology, Diagnosis, and Management. *JBJS Rev*. Aug 2017;5(8):e7.

doi:10.2106/jbjs.Rvw.16.00116

70. Thorpe SW, Wukich DK. Tarsal coalitions in the adult population: does treatment differ from the adolescent? *Foot Ankle Clin*. Jun 2012;17(2):195-204. doi:10.1016/j.fcl.2012.03.004
71. Iyer RS, Chapman T, Chew FS. Pediatric bone imaging: diagnostic imaging of osteoid osteoma. *AJR Am J Roentgenol*. May 2012;198(5):1039-52. doi:10.2214/ajr.10.7313

72. Bouchard M, Mosca VS. Flatfoot deformity in children and adolescents: surgical indications and management. *J Am Acad Orthop Surg*. Oct 2014;22(10):623-32. doi:10.5435/jaaos-22-10-623

73. Glaser C. Tarsal Coalitions: A Practical Approach to a Not-So-Rare Entity. *J Belg Soc Radiol*. 2016;100(1):104. doi:10.5334/jbr-btr.1224

74. Boas FE, Fleischmann D. CT artifacts: Causes and reduction techniques. *Imaging Med*. 2012;4(2):229-40.

75. American Academy of Pediatrics. Five things physicians and patients should question: Do not order advanced imaging studies (MRI or CT) for most musculoskeletal conditions in a child until all appropriate clinical, laboratory and plain radiographic examinations have been completed. Choosing Wisely Initiative ABIM Foundation. Updated February 12, 2018. Accessed January 23, 2023. https://www.choosingwisely.org/clinician-lists/aap-posna-mri-or-ct-for-musculoskeletal-conditions-in-children/



POLICY HISTORY

Date	Summary
May 2023	 Updated orthopedic signs Added When contraindicated to MRI where appropriate Metallosis Evaluation of indeterminate findings on imaging reports Non-diagnostic imaging CPT code for leg length Statement regarding clinical indications not addressed in the guideline Clarified hip versus pelvis imaging Updated DECT Modified References. Background section Cancer of the extremity section
March 2022	 Clarification of language for non-hip stress fractures Deleted Thessaly sign based on updated literature



Reviewed / Approved by NIA Clinical Guideline Committee

Disclaimer: National Imaging Associates, Inc. (NIA) authorization policies do not constitute medical advice and are not intended to govern or otherwise influence the practice of medicine. These policies are not meant to supplant your normal procedures, evaluation, diagnosis, treatment and/or care plans for your patients. Your professional judgement must be exercised and followed in all respects with regard to the treatment and care of your patients. These policies apply to all Evolent Health LLC subsidiaries including, but not limited to, National Imaging Associates ("NIA"). The policies constitute only the reimbursement and coverage guidelines of NIA. Coverage for services varies for individual members in accordance with the terms and conditions of applicable Certificates of Coverage, Summary Plan Descriptions, or contracts with governing regulatory agencies. NIA reserves the right to review and update the guidelines at its sole discretion. Notice of such changes, if necessary, shall be provided in accordance with the terms and conditions of provider agreements and any applicable laws or regulations.





*National Imaging Associates, Inc.		
Clinical guidelines	Original Date: July 2008	
LOWER EXTREMITY CTA/CTV		
CPT Codes: 73706	Last Revised Date: April 2023	
Guideline Number: NIA_CG_061-1	Implementation Date: January 2024	

GENERAL INFORMATION

- It is an expectation that all patients receive care/services from a licensed clinician. All
 appropriate supporting documentation, including recent pertinent office visit notes, laboratory
 data, and results of any special testing must be provided. If applicable: All prior relevant imaging
 results and the reason that alternative imaging cannot be performed must be included in the
 documentation submitted.
- Where a specific clinical indication is not directly addressed in this guideline, medical necessity
 determination will be made based on widely accepted standard of care criteria. These criteria
 are supported by evidence-based or peer-reviewed sources such as medical literature, societal
 guidelines and state/national recommendations.

INDICATIONS FOR LOWER EXTREMITY CTA/CTV (COMPUTED TOMOGRAPHY ANGIOGRAM / COMPUTED TOMOGRAPHY VENOGRAM)

Abdominal Arteries CTA (CT Angiography) (CPT Code 75635) includes run-off, so this is not approvable when done in conjunction with that exam.

When a separate CTA and CT exam is requested, documentation requires a medical reason that clearly indicates why additional CT imaging of the upper extremity is needed.

Peripheral Vascular Disease when Abdominal Arteries CTA (CT Angiography) (CPT Code 75635) has not been recently approved or when aortoiliac disease is not a concern or the state of the aorta and iliac arteries is already known.

- Critical Limb ischemia **ANY** of the below with clinical signs of peripheral artery disease. Ultrasound imaging is not needed. If done and negative, it should still be approved due to high false negative rate^{1, 2}
 - o Ischemic rest pain
 - o Tissue loss
 - o Gangrene
- Claudication with abnormal or indeterminate ankle/brachial index, pulse volume recording or arterial Doppler³⁻⁵

Page **1** of **8** Lower Extremity CTA_CTV

- Clinical concern for vascular cause of ulcers with abnormal or indeterminate ultrasound (ankle/brachial index, arterial Doppler)⁶
- After stenting or surgery with signs of recurrent symptoms OR abnormal ankle/brachial index; abnormal or indeterminate arterial Doppler, OR pulse volume recording)⁵

Popliteal Artery Entrapment Syndrome with abnormal arterial ultrasound⁷

Deep Venous Thrombosis with clinical suspicion of lower extremity DVT after abnormal or nondiagnostic ultrasound where a positive study would change management⁸⁻¹⁰

Clinical suspicion of vascular disease with abnormal or indeterminate ultrasound or other imaging

- Tumor invasion¹¹
- Trauma¹²
- Vasculitis¹³
- Aneurysm¹⁴
- Stenosis/occlusions¹⁵

Hemodialysis Graft Dysfunction after Doppler ultrasound not adequate for treatment decisions¹⁶

Vascular Malformation^{17, 18}

- After initial evaluation with ultrasound and results will change management **OR**
- Inconclusive ultrasound **OR**
- If a known or suspected high flow lesion
- For preoperative planning (CT is also approvable for initial evaluation if MRI contraindicated)

(MRA preferred however CTA useful in delineating some high flow lesions such as an arteriovenous malformation.)

Traumatic injuries with clinical findings suggestive of arterial injury¹²

Assessment/evaluation of known vascular disease/condition

Further evaluation of indeterminate findings on prior imaging (unless follow up is otherwise specified within the guideline):

• For initial evaluation of an inconclusive finding on a prior imaging report (i.e., x-ray, ultrasound or CT) that requires further clarification.



• One follow-up exam of a prior indeterminate MR/CT finding to ensure no suspicious interval change has occurred. (No further surveillance unless specified as highly suspicious or change was found on last follow-up exam.)

Pre-operative/procedural evaluation

• Pre-operative evaluation for a planned surgery or procedure³

Post- operative/procedural evaluation

A follow-up study may be needed to help evaluate a patient's progress after treatment, procedure, intervention, or surgery. Documentation requires a medical reason that clearly indicates why additional imaging is needed for the type and area(s) requested^{19, 20}

Special Circumstances²

- High suspicion of an acute arterial obstruction Arteriography preferred (the gold standard).
- Renal impairment
 - Not on dialysis
 - Mild to moderate, GFR 30-89 ml/min MRA can be done
 - Severe, GFR < 30 ml/min MRA without contrast
 - o On dialysis
 - CTA with contrast can be done
- Doppler ultrasound can be useful in evaluating bypass grafts

BACKGROUND

Lower extremity computed tomography angiography (CTA) is an effective, noninvasive and robust imaging modality that is used in the assessment of symptomatic lower extremity vascular disease. It has excellent spatial resolution and shows accurate details of peripheral vasculature. CTA is an effective alternative to catheter-based angiography and allows accurate planning of open surgical and endovascular interventions.

OVERVIEW

The ankle- brachial index (ABI) is the ratio of systolic blood pressure at the ankle divided by the systolic pressure of the upper arm. The normal range lies between 0.9-1.4. An ABI^{21, 22} of less than 0.9 is a reliable indicator of the presence of lower extremity PAD, indicating athero-occlusive arterial disease. The upper limit of normal ABI should not exceed 1.40. An ABI >1.40 is suggestive of arterial stiffening (i.e., medial arterial calcification) and is also associated with a higher risk of cardiovascular events and is seen in elderly patients, typically in those with diabetes or chronic kidney disease (CKD).

Page **3** of **8** Lower Extremity CTA_CTV



CTA and screening for peripheral vascular disease: The USPSTF (U.S. Preventive Services Task Force) does not recommend routine screening for peripheral vascular disease in asymptomatic patients.²³ High risk patients (e.g., diabetics) may be screened with ABI (ankle brachial index) and duplex ultrasound.



REFERENCES

1. Shishehbor MH, White CJ, Gray BH, et al. Critical Limb Ischemia: An Expert Statement. *J Am Coll Cardiol*. Nov 1 2016;68(18):2002-2015. doi:10.1016/j.jacc.2016.04.071

2. Weiss CR, Azene EM, Majdalany BS, et al. ACR Appropriateness Criteria([®]) Sudden Onset of Cold, Painful Leg. *J Am Coll Radiol*. May 2017;14(5s):S307-s313. doi:10.1016/j.jacr.2017.02.015

3. Ahmed O, Hanley M, Bennett SJ, et al. ACR Appropriateness Criteria([®]) Vascular Claudication-Assessment for Revascularization. *J Am Coll Radiol*. May 2017;14(5s):S372-s379. doi:10.1016/j.jacr.2017.02.037

4. Pollak AW, Kramer CM. MRI in Lower Extremity Peripheral Arterial Disease: Recent Advancements. *Curr Cardiovasc Imaging Rep*. Feb 1 2013;6(1):55-60. doi:10.1007/s12410-012-9175-z

5. Pollak AW, Norton PT, Kramer CM. Multimodality imaging of lower extremity peripheral arterial disease: current role and future directions. *Circ Cardiovasc Imaging*. Nov 2012;5(6):797-807. doi:10.1161/circimaging.111.970814

Rosyid FN. Etiology, pathophysiology, diagnosis and management of diabetics' foot ulcer. *Int J Res Med Sci.* 2017;5(10):4206-13. doi:http://dx.doi.org/10.18203/2320-6012.ijrms20174548
 Williams C, Kennedy D, Bastian-Jordan M, Hislop M, Cramp B, Dhupelia S. A new diagnostic approach to popliteal artery entrapment syndrome. *J Med Radiat Sci.* Sep 2015;62(3):226-9. doi:10.1002/jmrs.121

8. American College of Radiology. ACR Appropriateness Criteria[®] Suspected Lower Extremity Deep Vein Thrombosis. American College of Radiology. Updated 2018. Accessed January 23, 2023. https://acsearch.acr.org/docs/69416/Narrative/

9. Karande GY, Hedgire SS, Sanchez Y, et al. Advanced imaging in acute and chronic deep vein thrombosis. *Cardiovasc Diagn Ther*. Dec 2016;6(6):493-507. doi:10.21037/cdt.2016.12.06 10. Katz DS, Fruauff K, Kranz A-O, Hon M. Imaging of deep venous thrombosis: A multimodality overview. Applied Radiology, Anderson Publishing. Updated March 5, 2014. Accessed January 23, 2023. https://www.appliedradiology.com/articles/imaging-of-deep-venous-thrombosis-a-multimodality-overview

11. American College of Radiology. ACR Appropriateness Criteria® Soft Tissue Masses. American College of Radiology. Updated 2022. Accessed January 23, 2023.

https://acsearch.acr.org/docs/69434/Narrative/

 Wani ML, Ahangar AG, Ganie FA, Wani SN, Wani NU. Vascular injuries: trends in management. *Trauma Mon*. Summer 2012;17(2):266-9. doi:10.5812/traumamon.6238
 Fonseka CL, Galappaththi SR, Abeyaratne D, Tissera N, Wijayaratne L. A Case of Polyarteritis Nodosa Presenting as Rapidly Progressing Intermittent Claudication of Right Leg. *Case Rep Med*. 2017;2017:4219718. doi:10.1155/2017/4219718

14. Verikokos C, Karaolanis G, Doulaptsis M, et al. Giant popliteal artery aneurysm: case report and review of the literature. *Case Rep Vasc Med*. 2014;2014:780561. doi:10.1155/2014/780561



15. Menke J, Larsen J. Meta-analysis: Accuracy of contrast-enhanced magnetic resonance angiography for assessing steno-occlusions in peripheral arterial disease. *Ann Intern Med*. Sep 7 2010;153(5):325-34. doi:10.7326/0003-4819-153-5-201009070-00007

16. Murphy EA, Ross RA, Jones RG, et al. Imaging in Vascular Access. *Cardiovasc Eng Technol*. Sep 2017;8(3):255-272. doi:10.1007/s13239-017-0317-y

17. Madani H, Farrant J, Chhaya N, et al. Peripheral limb vascular malformations: an update of appropriate imaging and treatment options of a challenging condition. *Br J Radiol*. Mar 2015;88(1047):20140406. doi:10.1259/bjr.20140406

18. Obara P, McCool J, Kalva SP, et al. ACR Appropriateness Criteria[®] Clinically Suspected Vascular Malformation of the Extremities. *J Am Coll Radiol*. Nov 2019;16(11s):S340-s347. doi:10.1016/j.jacr.2019.05.013

19. Conte MS, Bradbury AW, Kolh P, et al. Global vascular guidelines on the management of chronic limb-threatening ischemia. *J Vasc Surg*. Jun 2019;69(6s):3S-125S.e40. doi:10.1016/j.jvs.2019.02.016

20. Cooper K, Majdalany BS, Kalva SP, et al. ACR Appropriateness Criteria([®]) Lower Extremity Arterial Revascularization-Post-Therapy Imaging. *J Am Coll Radiol*. May 2018;15(5s):S104-s115. doi:10.1016/j.jacr.2018.03.011

21. Resnick HE, Lindsay RS, McDermott MM, et al. Relationship of High and Low Ankle Brachial Index to All-Cause and Cardiovascular Disease Mortality. *Circulation*. 2004;109(6):733-739. doi:doi:10.1161/01.CIR.0000112642.63927.54

22. Dasgupta A, Mazumdar A. Peripheral artery disease in the lower extremities - prevalence and epidemiology. online e-Journal *European Society of Cardiology*. March 14, 2018 2018;16(4)

23. US Preventive Services Task Force. Screening for Peripheral Artery Disease and Cardiovascular Disease Risk Assessment With the Ankle-Brachial Index: US Preventive Services Task Force Recommendation Statement. *JAMA*. 2018;320(2):177-183.

doi:10.1001/jama.2018.8357



Page 6 of 8

POLICY HISTORY

Date	Summary
April 2023	Updated references
	Modified background section
	Added vascular malformations
	Added indeterminate prior imaging findings
	General Information moved to beginning of guideline
	with added statement on clinical indications not
	addressed in this guideline
March 2022	No changes

Page **7** of **8** Lower Extremity CTA_CTV

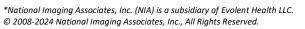



Reviewed / Approved by NIA Clinical Guideline Committee

Disclaimer: National Imaging Associates, Inc. (NIA) authorization policies do not constitute medical advice and are not intended to govern or otherwise influence the practice of medicine. These policies are not meant to supplant your normal procedures, evaluation, diagnosis, treatment and/or care plans for your patients. Your professional judgement must be exercised and followed in all respects with regard to the treatment and care of your patients. These policies apply to all Evolent Health LLC subsidiaries including, but not limited to, National Imaging Associates ("NIA"). The policies constitute only the reimbursement and coverage guidelines of NIA. Coverage for services varies for individual members in accordance with the terms and conditions of applicable Certificates of Coverage, Summary Plan Descriptions, or contracts with governing regulatory agencies. NIA reserves the right to review and update the guidelines at its sole discretion. Notice of such changes, if necessary, shall be provided in accordance with the terms and conditions of provider agreements and any applicable laws or regulations.





*National Imaging Associates, Inc.		
Clinical guidelines	Original Date: September 1997	
LOWER EXTREMITY MRI		
(Foot, Ankle, Knee, Leg or Hip MRI)		
CPT Codes: 73718, 73719, 73720, 73721, 73722,	Last Revised Date: April 2023	
73723, +0698T		
Guideline Number: NIA_CG_057-4	Implementation Date: January 2024	

GENERAL INFORMATION

- It is an expectation that all patients receive care/services from a licensed clinician. All appropriate supporting documentation, including recent pertinent office visit notes, laboratory data, and results of any special testing must be provided. If applicable: All prior relevant imaging results and the reason that alternative imaging cannot be performed must be included in the documentation submitted.
- Where a specific clinical indication is not directly addressed in this guideline, medical necessity determination will be made based on widely accepted standard of care criteria. These criteria are supported by evidence-based or peer-reviewed sources such as medical literature, societal guidelines and state/national recommendations.

INDICATIONS FOR LOWER EXTREMITY MRI (FOOT, ANKLE, KNEE, LEG or HIP) (Plain radiographs must precede MRI evaluation)

Some indications are for <u>MRI, CT, or MR or CT Arthrogram</u>. More than one should not be approved at the same time.

If an MR Arthrogram fits approvable criteria below, approve as MRI

Joint or muscle pain without positive findings on an orthopedic exam as listed below and , after x-ray completed¹⁻³ (does not apply to young children).

- Persistent joint or musculotendinous pain unresponsive to conservative treatment*, within the last 6 months which includes active medical therapy (physical therapy, chiropractic treatments, and/or physician supervised exercise**) of at least four (4) weeks
- With progression or worsening of symptoms during the course of conservative treatment

Joint specific approvable provocative orthopedic examination tests and suspected injuries⁴

Page **1** of **15** Lower Extremity MRI **Note**: With a positive orthopedic sign, an initial x-ray is always preferred, however, it is not required to approve advanced imaging **UNLESS** otherwise specified in **bold** below. Any test that suggests joint instability requires further imaging (list is not all inconclusive)

ANKLE⁵⁻⁷

- Syndesmotic injury (high ankle injury) with tenderness to palpation over the syndesmosis (AITFL – anterior inferior tibiofibular ligament) and any of the following:
 - Positive stress X-rays
 - o Squeeze test
 - o Cotton test
 - Dorsiflexion external rotation test.
- Unstable lateral injury to ATFL (anterior talofibular ligament) with suspicion of a possible associated fracture around the ankle or a possible osteochondral injury of the talus **AFTER non-diagnostic or inconclusive X-rays** and any **ONE** of the following:
 - Positive stress x-rays
 - Positive anterior drawer test
 - Positive posterior drawer test
- Achilles tendon tear
 - o Thompson test

KNEE^{1, 8-12}

- Anterior cruciate ligament (ACL) Injury
 - Positive testing:
 - Anterior drawer
 - Lachman's
 - Pivot shift test
- Suspected ACL Rupture acute knee injury with physical exam limited by pain and swelling AFTER initial x-ray completed^{13, 14}
 - o Based on mechanism of injury, i.e., twisting, blunt force
 - Normal x-ray:
 - o Extreme pain, inability to stand, audible pop at time of injury, very swollen joint
 - Abnormal x-ray:
 - Large joint effusion on x-ray knee effusion
- Acute mechanical locking of the knee not due to guarding¹⁵
- Meniscal injury/tear (A positive test is denoted by pain or audible/palpable clunk)
 - McMurray's Compression
 - o Apley's
 - o Thessaly test
- Patellar dislocation (acute or recurrent)
 - o Positive patellofemoral apprehension test
 - o Radiographic findings compatible with a history of patellar dislocation

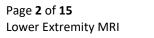

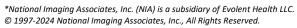



- (i.e., lipohemarthrosis or osteochondral fracture)
- Posterior cruciate ligament (PCL) injury
 - o Posterior drawer
 - o Posterior tibial sag (Godfrey or step-off test)
- Medial collateral ligament tear
 - Positive valgus stress testing/laxity
- Lateral Collateral ligament tear
 - Positive Varus stress testing/laxity

HIP

- Femoroacetabular impingement (FAI) / Labral tear
 - Anterior Impingement sign (aka FADIR test)¹⁶⁻¹⁸
 - Posterior Impingement sign (Pain with hip extension and external rotation on exam)¹⁹
 - Persistent hip mechanical symptoms (after initial radiographs completed) including clicking, locking, catching, giving way or hip instability with a clinical suspicion of labral tear and/or radiographic findings suggestive of FAI (i.e., cross over sign/pistol grip deformity) and suspected labral tear
 - To determine candidacy for hip preservation surgery for known FAI²⁰

NOTE: For evaluation of both hips when the patient meets hip MRI guidelines (x-ray + persistent pain unresponsive to conservative treatment) for both the right and left hip, Pelvis MRI (**NIA_CG_037**) is the preferred study.

- If labral tear is suspected and fulfills above criteria, then bilateral hip MRIs are the preferred studies (not Pelvis MRI)
- If bilateral hip arthrograms are requested and otherwise meet guidelines, bilateral hip MRIs are the preferred studies (not Pelvis MRI)

Tendon Rupture after X-Ray²¹⁻²⁴ (not listed in above)

• High clinical suspicion of specific tendon rupture based on mechanism of injury and physical findings (i.e., palpable defect in quadriceps or patellar tendon rupture)

Trauma

Bone Fracture

- Hip and Femur
 - Suspected occult, stress or insufficiency fracture with a negative or nondiagnostic initial x-ray²⁵:
 - Approve an immediate MRI (no follow up radiographs required)- MRI preferred test
 - Suspicion of a hip fracture in a pregnant patient does not require an initial x-ray

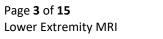



- Non-hip extremities: Suspected occult, stress, or insufficiency fracture
 - If x-rays, taken 10-14 days after the injury or clinical assessment, are negative or non-diagnostic²⁶
 - If at high risk for a complete fracture with conservative therapy (e.g., navicular bone), then immediate MRI is warranted²⁷
- Pathologic or concern for impending fracture on x-ray or CT²⁸ approve immediate MRI
- Suspected ligamentous/tendon injury with known fractures on x-ray/CT that may require surgery
- Nonunion or delayed union as demonstrated by no healing between two sets of x-rays.
 If a fracture has not healed by 4-6 months, there is delayed union. Incomplete healing by 6-8 months is nonunion, CT is the preferred study²⁹

Osteochondral lesions (defects, fractures, osteochondritis dissecans) and x-ray completed^{8, 30-32}

• Clinical suspicion based on mechanism of injury and physical findings

Joint prosthesis/replacement

- Suspected joint prosthesis loosening or dysfunction, (i.e., pseudotumor formation) after initial x-rays ^{33, 34}
- Suspected Metallosis with painful metal on metal hip replacement after initial x-rays

Extremity Mass³⁵

Page 4 of 15

Lower Extremity MRI

- Mass or lesion after non-diagnostic x-ray or ultrasound.³⁶ CT is better than MRI to evaluate mass calcification or bone involvement and may complement or replace MRI³⁷
 - o Baker's cyst should be initially evaluated with ultrasound
 - o If superficial mass, then ultrasound is the initial study
 - o If deep mass, then x-ray is the initial study
- Vascular malformations
 - o After initial evaluation with ultrasound and results will change management
 - o Inconclusive ultrasound
 - For preoperative planning
 - MRA is also approvable
 - Follow up after treatment/embolization

Known Primary Cancer of the Extremity³⁸⁻⁴²

- Initial staging primary extremity tumor
- Follow-up of known primary cancer of patient undergoing active treatment within the past year or as per surveillance imaging guidance for that cancer
- Signs or symptoms or imaging findings suspicious for recurrence

• Suspected metastatic disease with signs/symptoms and after initial imaging with radiographs

Further evaluation of indeterminate findings on prior imaging (unless follow up is otherwise specified within the guideline):

- For initial evaluation of an inconclusive finding on a prior imaging report (i.e., x-ray, ultrasound or CT) that requires further clarification
- One follow-up exam of a prior indeterminate MR/CT finding to ensure no suspicious interval change has occurred. (No further surveillance unless specified as highly suspicious or change was found on last follow-up exam)

Osteonecrosis (e.g., Avascular Necrosis (AVN), Legg-Calve-Perthes Disease)⁴³⁻⁴⁵

- To further characterize a prior abnormal x-ray or CT suggesting osteonecrosis
- Normal or Indeterminate X-rays, but symptomatic and high risk (such as glucocorticosteroid use, renal transplant, glycogen storage disease, alcohol abuse, sickle cell anemia)⁴⁶
- Known osteonecrosis to evaluate a contralateral joint after initial x-rays

Loose bodies or synovial chondromatosis and after x-ray or ultrasound completed

• In the setting of joint pain or mechanical symptoms^{47, 48}

Infection of Bone, Joint, or Soft tissue abscess⁴⁹⁻⁵¹

- Abnormal x-ray or ultrasound
- Negative x-ray or ultrasound but with a clinical suspicion of infection based on either of the following:
 - o Signs and symptoms of joint or bone infection include:
 - Pain and swelling
 - Decreased range of motion
 - Fevers
 - Laboratory findings of infection include any of the following:
 - Elevated ESR or CRP
 - Elevated white blood cell count
 - Positive joint aspiration
- Ulcer (diabetic, pressure, ischemic, traumatic) with signs of infection (redness, warm, swelling, pain, discharge which may range from white to serosanguineous) that is not improving despite treatment and bone, or deep infection is suspected
 - Increased suspicion if size or temperature increases, bone is exposed/positive probe-to-bone test, new areas of breakdown, new smell⁵²
- Neuropathic foot with friable or discolored granulation tissue, foul odor, non-purulent discharge, and delayed wound healing⁵³



Pre-operative/procedural evaluation

• Pre-operative evaluation for a planned surgery or procedure

Post-operative/procedural evaluation

- When imaging, physical or laboratory findings indicate joint infection, delayed or nonhealing or other surgical/procedural complications.
- Trendelenburg sign⁵⁴ or other indication of muscle or nerve damage after recent hip surgery

For evaluation of known or suspected autoimmune disease (e.g., rheumatoid arthritis)⁵⁵

- Further evaluation of an abnormality or non-diagnostic findings on prior imaging
- Initial imaging of a single joint for diagnosis or response to therapy after plain films and appropriate lab tests (e.g., RF, ANA, CRP, ESR)
- To determine change in treatment or when diagnosis is uncertain prior to start of treatment
- Follow-up to determine treatment efficacy of the following:
 - Early rheumatoid arthritis
 - Advanced rheumatoid arthritis if x-ray and ultrasound are equivocal or noncontributory

Known or suspected inflammatory myopathies: (Includes polymyositis, dermatomyositis, immune-mediated necrotizing myopathy, inclusion body myositis)^{56, 57}

- For diagnosis
- For biopsy planning

Peripheral Nerve Entrapment (e.g., tarsal tunnel, Morton's neuroma)⁵⁸⁻⁶¹

- Abnormal electromyogram or nerve conduction study
- Abnormal x-ray or ultrasound
- Clinical suspicion and failed 4 weeks conservative treatment including at least two of the following (active treatment with physical therapy is not required):
 - Activity modification
 - o Rest, ice, or heat
 - Splinting or orthotics
 - o Medication

Foreign Body⁶²

• Indeterminate x-ray and ultrasound

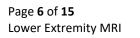



Painful acquired or congenital flatfoot deformity in an adult, after x-ray completed

• After failure of active conservative therapy listed above^{63, 64}

Special pediatric considerations

- Painful flatfoot deformity with suspected tarsal coalition, not responsive to active conservative care⁶⁵
- Slipped Capital Femoral Epiphysis with negative frog leg and AP x-rays of the hips but clinically suspected⁶⁶⁻⁶⁸
 - o Drehmann sign
 - o Limited internal rotation of the hip
 - Consider imaging the asymptomatic contralateral hip with a normal x-ray to detect early SCFE if prophylactic surgery is planned⁶⁹
- Chronic Recurrent Multifocal Osteomyelitis after initial work-up (labs (i.e. CRP/ESR and x-ray)^{70, 71} (Whole body bone marrow MRI is more appropriate when multiple joints requested see NIA_CG_059)
- Acute limp in a child 5 or less years old
 - Concern for infection not localized to the hip (initial imaging not required)⁷²
 - Concern for infection localized to the hip after initial evaluation with ultrasound⁷²
- Osteoid Osteoma MRI not usually done because x-ray and CT more accurate for diagnosis⁷³

BACKGROUND

Magnetic resonance imaging shows the soft tissues and bones. With its multiplanar capabilities, high contrast, and high spatial resolution, it is an accurate diagnostic tool for conditions affecting the joint and adjacent structures. MRI can positively influence clinicians' diagnoses and management plans for patients with conditions such as primary bone cancer, fractures, abnormalities in ligaments/tendons/cartilage, septic arthritis, and infection/inflammation.

OVERVIEW

*Conservative Therapy – (Musculoskeletal) should include a multimodality approach consisting of a combination of active and inactive components. Inactive components such as rest, ice, heat, modified activities, medical devices, (including crutches, immobilizer, metal braces, orthotics, rigid stabilizer, or splints, etc. and not to include neoprene sleeves), medications, injections (bursal, and/or joint, not including trigger point), and diathermy, can be utilized. Active modalities may consist of physical therapy, a physician supervised home exercise program**, and/or chiropractic care.



**Home Exercise Program (HEP) – the following two elements are required to meet guidelines for completion of conservative therapy:

- Information provided on exercise prescription/plan AND
- Follow-up with member with information provided regarding completion of HEP (after suitable 4-week period), or inability to complete HEP due to physical reason- i.e., increased pain, inability to physically perform exercises. (Patient inconvenience or noncompliance without explanation does not constitute "inability to complete" HEP).

American Academy of Pediatrics "Choosing Wisely" Guidelines advise against ordering advanced imaging studies (MRI or CT) for most musculoskeletal conditions in a child until all appropriate clinical, laboratory and plain radiographic examinations have been completed. "History, physical examination, and appropriate radiographs remain the primary diagnostic modalities in pediatric orthopedics, as they are both diagnostic and prognostic for the great majority of pediatric musculoskeletal conditions. Examples of such conditions would include, but not be limited to, the work up of injury or pain (spine, knees and ankles), possible infection, and deformity. MRI examinations and other advanced imaging studies frequently require sedation in the young child (5 years old or less) and may not result in appropriate interpretation if clinical correlations cannot be made. Many conditions require specific MRI sequences or protocols best ordered by the specialist who will be treating the patient...if you believe findings warrant additional advanced imaging, discuss with the consulting orthopedic surgeon to make sure the optimal studies are ordered."74

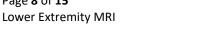



Page 8 of 15

REFERENCES

 Katz JN, Brophy RH, Chaisson CE, et al. Surgery versus physical therapy for a meniscal tear and osteoarthritis. *N Engl J Med*. May 2 2013;368(18):1675-84. doi:10.1056/NEJMoa1301408
 Mordecai SC, Al-Hadithy N, Ware HE, Gupte CM. Treatment of meniscal tears: An evidence based approach. *World J Orthop*. Jul 18 2014;5(3):233-41. doi:10.5312/wjo.v5.i3.233

3. American College of Radiology. ACR Appropriateness Criteria[®] Chronic Foot Pain. American College of Radiology (ACR). Updated 2020. Accessed January 23, 2023.

https://acsearch.acr.org/docs/69424/Narrative/

4. Fox MG, Chang EY, Amini B, et al. ACR Appropriateness Criteria([®]) Chronic Knee Pain. *J Am Coll Radiol*. Nov 2018;15(11s):S302-s312. doi:10.1016/j.jacr.2018.09.016

5. Chen ET, Borg-Stein J, McInnis KC. Ankle Sprains: Evaluation, Rehabilitation, and Prevention. *Curr Sports Med Rep.* Jun 2019;18(6):217-223. doi:10.1249/jsr.0000000000000603

6. Petersen W, Rembitzki IV, Koppenburg AG, et al. Treatment of acute ankle ligament injuries: a systematic review. *Arch Orthop Trauma Surg*. Aug 2013;133(8):1129-41. doi:10.1007/s00402-013-1742-5

7. Scillia AJ, Pierce TP, Issa K, et al. Low Ankle Sprains: A Current Review of Diagnosis and Treatment. *Surg Technol Int*. Jul 25 2017;30:411-414.

8. American College of Radiology. ACR Appropriateness Criteria[®] Acute Trauma to the Knee. American College of Radiology (ACR). Updated 2019. Accessed January 23, 2023. https://acsearch.acr.org/docs/69419/Narrative/

9. Doral MN, Bilge O, Huri G, Turhan E, Verdonk R. Modern treatment of meniscal tears. *EFORT Open Rev.* May 2018;3(5):260-268. doi:10.1302/2058-5241.3.170067

10. Mohankumar R, White LM, Naraghi A. Pitfalls and pearls in MRI of the knee. *AJR Am J Roentgenol*. Sep 2014;203(3):516-30. doi:10.2214/ajr.14.12969

11. Smith BE, Thacker D, Crewesmith A, Hall M. Special tests for assessing meniscal tears within the knee: a systematic review and meta-analysis. *Evid Based Med*. Jun 2015;20(3):88-97. doi:10.1136/ebmed-2014-110160

12. Smoak JB, Matthews JR, Vinod AV, Kluczynski MA, Bisson LJ. An Up-to-Date Review of the Meniscus Literature: A Systematic Summary of Systematic Reviews and Meta-analyses. *Orthop J Sports Med*. Sep 2020;8(9):2325967120950306. doi:10.1177/2325967120950306

13. Cecava ND, Dieckman S, Banks KP, Mansfield LT. Traumatic knee injury: correlation of radiographic effusion size with the presence of internal derangement on magnetic resonance imaging. *Emerg Radiol*. Oct 2018;25(5):479-487. doi:10.1007/s10140-018-1605-z

14. Wheeless CR, Nunley JA, Urbaniak JR, Duke University Medical Center's Division of Orthopedic Surgery, . *Wheeless' textbook of orthopaedics*. Data Trace Internet Publishing, LLC; 2016. Updated 2018. http://www.wheelessonline.com/

15. Hussin P, Mawardi M, Nizlan NM. The 'Chalky Culprit' of acute locked knee. *G Chir*. Sep-Oct 2014;35(9-10):239-40.

16. Hananouchi T, Yasui Y, Yamamoto K, Toritsuka Y, Ohzono K. Anterior impingement test for labral lesions has high positive predictive value. *Clin Orthop Relat Res*. Dec 2012;470(12):3524-9. doi:10.1007/s11999-012-2450-0



17. Naraghi A, White LM. MRI of Labral and Chondral Lesions of the Hip. *AJR Am J Roentgenol*. Sep 2015;205(3):479-90. doi:10.2214/ajr.14.12581

18. American College of Radiology. ACR Appropriateness Criteria® Acute Hip Pain-Suspected Fracture. American College of Radiology. Updated 2018. Accessed Janaury 23, 2023. https://acsearch.acr.org/docs/3082587/Narrative/

19. Groh MM, Herrera J. A comprehensive review of hip labral tears. *Curr Rev Musculoskelet Med*. Jun 2009;2(2):105-17. doi:10.1007/s12178-009-9052-9

20. Li AE, Jawetz ST, Greditzer HGt, Burge AJ, Nawabi DH, Potter HG. MRI for the preoperative evaluation of femoroacetabular impingement. *Insights Imaging*. Apr 2016;7(2):187-98. doi:10.1007/s13244-015-0459-0

21. Wilkins R, Bisson LJ. Operative versus nonoperative management of acute Achilles tendon ruptures: a quantitative systematic review of randomized controlled trials. *Am J Sports Med*. Sep 2012;40(9):2154-60. doi:10.1177/0363546512453293

22. Rubin DA. Imaging diagnosis and prognostication of hamstring injuries. *AJR Am J Roentgenol*. Sep 2012;199(3):525-33. doi:10.2214/ajr.12.8784

Peck J, Gustafson K, Bahner D. Diagnosis of Achilles tendon rupture with ultrasound in the emergency department setting. Images in Academic Medicine: Republication. *International Journal of Academic Medicine*. May 1, 2017 2017;3(3):205-207. doi:10.4103/ijam.ljam_16_17
 Garras DN, Raikin SM, Bhat SB, Taweel N, Karanjia H. MRI is unnecessary for diagnosing acute Achilles tendon ruptures: clinical diagnostic criteria. *Clin Orthop Relat Res*. Aug 2012;470(8):2268-73. doi:10.1007/s11999-012-2355-y

25. Bencardino JT, Stone TJ, Roberts CC, et al. ACR Appropriateness Criteria([®]) Stress (Fatigue/Insufficiency) Fracture, Including Sacrum, Excluding Other Vertebrae. *J Am Coll Radiol*. May 2017;14(5s):S293-s306. doi:10.1016/j.jacr.2017.02.035

26. Uthgenannt BA, Kramer MH, Hwu JA, Wopenka B, Silva MJ. Skeletal self-repair: stress fracture healing by rapid formation and densification of woven bone. *J Bone Miner Res*. Oct 2007;22(10):1548-56. doi:10.1359/jbmr.0070614

27. Kellar J, Givertz A, Mathias J, Cohen J. Bisphosphonate-related Femoral Shaft Fracture. *Clin Pract Cases Emerg Med*. Feb 2020;4(1):62-64. doi:10.5811/cpcem.2019.10.45007

28. Fayad LM, Kawamoto S, Kamel IR, et al. Distinction of long bone stress fractures from pathologic fractures on cross-sectional imaging: how successful are we? *AJR Am J Roentgenol*. Oct 2005;185(4):915-24. doi:10.2214/ajr.04.0950

29. Morshed S. Current Options for Determining Fracture Union. *Adv Med*. 2014;2014:708574. doi:10.1155/2014/708574

30. van Dijk CN, Reilingh ML, Zengerink M, van Bergen CJ. Osteochondral defects in the ankle: why painful? *Knee Surg Sports Traumatol Arthrosc*. May 2010;18(5):570-80. doi:10.1007/s00167-010-1064-x

31. Smith TO, Drew BT, Toms AP, Donell ST, Hing CB. Accuracy of magnetic resonance imaging, magnetic resonance arthrography and computed tomography for the detection of chondral lesions of the knee. *Knee Surg Sports Traumatol Arthrosc*. Dec 2012;20(12):2367-79. doi:10.1007/s00167-012-1905-x



32. Mintz DN, Roberts CC, Bencardino JT, et al. ACR Appropriateness Criteria([®]) Chronic Hip Pain. *J Am Coll Radiol*. May 2017;14(5s):S90-s102. doi:10.1016/j.jacr.2017.01.035

33. Fritz J, Lurie B, Potter HG. MR Imaging of Knee Arthroplasty Implants. *Radiographics*. Sep-Oct 2015;35(5):1483-501. doi:10.1148/rg.2015140216

34. Fritz J, Lurie B, Miller TT, Potter HG. MR imaging of hip arthroplasty implants.

Radiographics. Jul-Aug 2014;34(4):E106-32. doi:10.1148/rg.344140010

35. Church DJ, Krumme J, Kotwal S. Evaluating Soft-Tissue Lumps and Bumps. *Mo Med*. Jul-Aug 2017;114(4):289-294.

36. Kransdorf MJ, Murphey MD, Wessell DE, et al. ACR Appropriateness Criteria([®]) Soft-Tissue Masses. *J Am Coll Radiol*. May 2018;15(5s):S189-s197. doi:10.1016/j.jacr.2018.03.012
37. Subhawong TK, Fishman EK, Swart JE, Carrino JA, Attar S, Fayad LM. Soft-tissue masses and masslike conditions: what does CT add to diagnosis and management? *AJR Am J Roentgenol*. Jun 2010;194(6):1559-67. doi:10.2214/ajr.09.3736

38. American College of Radiology. ACR Appropriateness Criteria[®] Primary Bone Tumors. American College of Radiology. Updated 2019. Accessed January 23, 2023.

https://acsearch.acr.org/docs/69421/Narrative/

39. NCCN Imaging Appropriate Use Criteria[™]. National Comprehensive Cancer Network (NCCN). Accessed Janaury 23, 2023. https://www.nccn.org/professionals/imaging/default.aspx
40. Kircher MF, Willmann JK. Molecular body imaging: MR imaging, CT, and US. Part II. Applications. *Radiology*. Aug 2012;264(2):349-68. doi:10.1148/radiol.12111703

41. Holzapfel K, Regler J, Baum T, et al. Local Staging of Soft-Tissue Sarcoma: Emphasis on Assessment of Neurovascular Encasement-Value of MR Imaging in 174 Confirmed Cases. *Radiology*. May 2015;275(2):501-9. doi:10.1148/radiol.14140510

42. American College of Radiology. ACR Appropriateness Criteria[®] Malignant or Aggressive Primary Musculoskeletal Tumor-Staging And Surveillance. American College of Radiology. Updated 2022. Accessed January 23, 2023. https://acsearch.acr.org/docs/69428/Narrative/ 43. Felten R, Perrin P, Caillard S, Moulin B, Javier RM. Avascular osteonecrosis in kidney transplant recipients: Risk factors in a recent cohort study and evaluation of the role of secondary hyperparathyroidism. *PLoS One*. 2019;14(2):e0212931. doi:10.1371/journal.pone.0212931

44. Murphey MD, Foreman KL, Klassen-Fischer MK, Fox MG, Chung EM, Kransdorf MJ. From the radiologic pathology archives imaging of osteonecrosis: radiologic-pathologic correlation. *Radiographics*. Jul-Aug 2014;34(4):1003-28. doi:10.1148/rg.344140019

45. Murphey MD, Roberts CC, Bencardino JT, et al. ACR Appropriateness Criteria Osteonecrosis of the Hip. *J Am Coll Radiol*. Feb 2016;13(2):147-55. doi:10.1016/j.jacr.2015.10.033

46. Wali Y, Almaskari S. Avascular Necrosis of the Hip in Sickle Cell Disease in Oman: Is it serious enough to warrant bone marrow transplantation? *Sultan Qaboos Univ Med J*. Feb 2011;11(1):127-8.

47. Bargiela A. [The usefulness of ultrasonography in synovial disease]. *Radiologia*. Jul-Aug 2010;52(4):301-10; quiz 377-8. Utilidad de la ecografía en el estudio de la enfermedad sinovial. doi:10.1016/j.rx.2010.02.001

48. Habusta SF, Mabrouk A, Tuck JA. Synovial Chondromatosis. *StatPearls*. StatPearls Publishing



Copyright © 2023, StatPearls Publishing LLC.; 2023.

49. American College of Radiology. ACR Appropriateness Criteria[®] Suspected Osteomyelitis, Septic Arthritis, or Soft Tissue Infection (Excluding Spine and Diabetic Foot). American College of Radiology (ACR). Updated 2022. Accessed January 23, 2023.

https://acsearch.acr.org/docs/3094201/Narrative/

50. Dodwell ER. Osteomyelitis and septic arthritis in children: current concepts. *Curr Opin Pediatr*. Feb 2013;25(1):58-63. doi:10.1097/MOP.0b013e32835c2b42

51. Glaudemans A, Jutte PC, Cataldo MA, et al. Consensus document for the diagnosis of peripheral bone infection in adults: a joint paper by the EANM, EBJIS, and ESR (with ESCMID endorsement). *Eur J Nucl Med Mol Imaging*. Apr 2019;46(4):957-970. doi:10.1007/s00259-019-4262-x

52. Bowers S, Franco E. Chronic Wounds: Evaluation and Management. *Am Fam Physician*. Feb 1 2020;101(3):159-166.

53. Pitocco D, Spanu T, Di Leo M, et al. Diabetic foot infections: a comprehensive overview. *Eur Rev Med Pharmacol Sci*. Apr 2019;23(2 Suppl):26-37. doi:10.26355/eurrev_201904_17471
54. Gogu S, Gandbhir VN. Trendelenburg Sign. StatPearls Publishing. Updated November 14, 2022. Accessed January 23, 2023. https://www.ncbi.nlm.nih.gov/books/NBK555987/

55. Colebatch AN, Edwards CJ, Østergaard M, et al. EULAR recommendations for the use of imaging of the joints in the clinical management of rheumatoid arthritis. *Ann Rheum Dis*. Jun 2013;72(6):804-14. doi:10.1136/annrheumdis-2012-203158

56. Jia Y, Tian H, Deng J, Yu K. Multimodal imaging for the clinical assessment of dermatomyositis and polymyositis: A systematic review. *Radiology of Infectious Diseases*. 2017/06/01/ 2017;4(2):81-87. doi:https://doi.org/10.1016/j.jrid.2017.01.003

57. Joyce NC, Oskarsson B, Jin LW. Muscle biopsy evaluation in neuromuscular disorders. *Phys Med Rehabil Clin N Am*. Aug 2012;23(3):609-31. doi:10.1016/j.pmr.2012.06.006 58. Domkundwar S, Autkar G, Khadilkar SV, Virarkar M. Ultrasound and EMG-NCV study (electromyography and nerve conduction velocity) correlation in diagnosis of nerve pathologies. *J Ultrasound*. Jun 2017;20(2):111-122. doi:10.1007/s40477-016-0232-3

59. Dong Q, Jacobson JA, Jamadar DA, et al. Entrapment neuropathies in the upper and lower limbs: anatomy and MRI features. *Radiol Res Pract*. 2012;2012:230679. doi:10.1155/2012/230679

60. Donovan A, Rosenberg ZS, Cavalcanti CF. MR imaging of entrapment neuropathies of the lower extremity. Part 2. The knee, leg, ankle, and foot. *Radiographics*. Jul-Aug 2010;30(4):1001-19. doi:10.1148/rg.304095188

61. Tos P, Crosio A, Pugliese P, Adani R, Toia F, Artiaco S. Painful scar neuropathy: principles of diagnosis and treatment. *Plastic and Aesthetic Research*. 2015;2:156-164. doi:10.4103/2347-9264.160878

62. Laya BF, Restrepo R, Lee EY. Practical Imaging Evaluation of Foreign Bodies in Children: An Update. *Radiol Clin North Am*. Jul 2017;55(4):845-867. doi:10.1016/j.rcl.2017.02.012

63. Abousayed MM, Alley MC, Shakked R, Rosenbaum AJ. Adult-Acquired Flatfoot Deformity: Etiology, Diagnosis, and Management. *JBJS Rev.* Aug 2017;5(8):e7. doi:10.2106/jbjs.Rvw.16.00116



64. Thorpe SW, Wukich DK. Tarsal coalitions in the adult population: does treatment differ from the adolescent? *Foot Ankle Clin*. Jun 2012;17(2):195-204. doi:10.1016/j.fcl.2012.03.004 65. Bouchard M, Mosca VS. Flatfoot deformity in children and adolescents: surgical indications and management. *J Am Acad Orthop Surg*. Oct 2014;22(10):623-32. doi:10.5435/jaaos-22-10-623

66. Hesper T, Zilkens C, Bittersohl B, Krauspe R. Imaging modalities in patients with slipped capital femoral epiphysis. *J Child Orthop*. Apr 2017;11(2):99-106. doi:10.1302/1863-2548-11-160276

67. Kamegaya M, Saisu T, Nakamura J, Murakami R, Segawa Y, Wakou M. Drehmann sign and femoro-acetabular impingement in SCFE. *J Pediatr Orthop*. Dec 2011;31(8):853-7. doi:10.1097/BPO.0b013e31822ed320

68. Peck DM, Voss LM, Voss TT. Slipped Capital Femoral Epiphysis: Diagnosis and Management. *Am Fam Physician*. Jun 15 2017;95(12):779-784.

69. Balch Samora J, Adler B, Druhan S, et al. MRI in idiopathic, stable, slipped capital femoral epiphysis: evaluation of contralateral pre-slip. *J Child Orthop*. Oct 1 2018;12(5):454-460. doi:10.1302/1863-2548.12.170204

70. Roderick MR, Shah R, Rogers V, Finn A, Ramanan AV. Chronic recurrent multifocal osteomyelitis (CRMO) - advancing the diagnosis. *Pediatr Rheumatol Online J*. Aug 30 2016;14(1):47. doi:10.1186/s12969-016-0109-1

71. Zhao DY, McCann L, Hahn G, Hedrich CM. Chronic nonbacterial osteomyelitis (CNO) and chronic recurrent multifocal osteomyelitis (CRMO). *J Transl Autoimmun*. 2021;4:100095. doi:10.1016/j.jtauto.2021.100095

72. Safdar NM, Rigsby CK, Iyer RS, et al. ACR Appropriateness Criteria([®]) Acutely Limping Child Up To Age 5. *J Am Coll Radiol*. Nov 2018;15(11s):S252-s262. doi:10.1016/j.jacr.2018.09.030
73. Iyer RS, Chapman T, Chew FS. Pediatric bone imaging: diagnostic imaging of osteoid

osteoma. *AJR Am J Roentgenol*. May 2012;198(5):1039-52. doi:10.2214/ajr.10.7313 74. American Academy of Pediatrics. Five things physicians and patients should question: Do not order advanced imaging studies (MRI or CT) for most musculoskeletal conditions in a child until all appropriate clinical, laboratory and plain radiographic examinations have been completed. Choosing Wisely Initiative ABIM Foundation. Updated February 12, 2018. Accessed January 23, 2023. https://www.choosingwisely.org/clinician-lists/aap-posna-mri-or-ct-formusculoskeletal-conditions-in-children/



POLICY HISTORY

Date	Summary	
April 2023	Updated orthopedic signs	
	Clarified hip versus pelvis imaging	
	Added:	
	 Evaluation of indeterminate findings on imaging reports Metallosis 	
	 Statement regarding clinical indications not addressed in the guideline 	
	Modified:	
	o References	
	 Background section 	
	o CRMO	
	Removed Additional Resources	
March 2022	Clarification of language for non-hip stress fractures	
	Deleted Thessaly sign based on updated literature	

Reviewed / Approved by NIA Clinical Guideline Committee

Disclaimer: National Imaging Associates, Inc. (NIA) authorization policies do not constitute medical advice and are not intended to govern or otherwise influence the practice of medicine. These policies are not meant to supplant your normal procedures, evaluation, diagnosis, treatment and/or care plans for your patients. Your professional judgement must be exercised and followed in all respects with regard to the treatment and care of your patients. These policies apply to all Evolent Health LLC subsidiaries including, but not limited to, National Imaging Associates ("NIA"). The policies constitute only the reimbursement and coverage guidelines of NIA. Coverage for services varies for individual members in accordance with the terms and conditions of applicable Certificates of Coverage, Summary Plan Descriptions, or contracts with governing regulatory agencies. NIA reserves the right to review and update the guidelines at its sole discretion. Notice of such changes, if necessary, shall be provided in accordance with the terms and conditions of provider agreements and any applicable laws or regulations.





*National Imaging Associates, Inc.		
Clinical guidelines	Original Date: September 1997	
LOWER EXTREMITY MRA/MRV		
CPT Code: 73725	Last Revised Date: April 2023	
Guideline Number: NIA_CG_058-1	Implementation Date: January 2024	

GENERAL INFORMATION

- It is an expectation that all patients receive care/services from a licensed clinician. All
 appropriate supporting documentation, including recent pertinent office visit notes, laboratory
 data, and results of any special testing must be provided. If applicable: All prior relevant imaging
 results and the reason that alternative imaging cannot be performed must be included in the
 documentation submitted.
- Where a specific clinical indication is not directly addressed in this guideline, medical necessity determination will be made based on widely accepted standard of care criteria. These criteria are supported by evidence-based or peer-reviewed sources such as medical literature, societal guidelines and state/national recommendations.

When a separate MRA and MRI exam is requested, documentation requires a medical reason that clearly indicates why additional MRI imaging of the lower extremity is needed.

Lower Extremity MRA & Abdomen/Pelvis Magnetic Resonance Angiography (MRA) Runoff Requests: Two authorization requests are required, one Abdomen MRA, CPT code 74185 and one for Lower Extremity MRA, CPT code 73725. This will provide imaging of the abdomen, pelvis, and both legs.

INDICATIONS FOR LOWER EXTREMITY MRA/MRV

Peripheral Vascular Disease

- Critical Limb ischemia **ANY** of the below with clinical signs of peripheral artery disease. Ultrasound imaging is not needed. If done and negative, it should still be approved due to high false negative rate^{1, 2}
 - o Ischemic rest pain
 - o Tissue loss
 - o Gangrene
- Claudication with abnormal or indeterminate ankle/brachial index, pulse volume recording or arterial Doppler³⁻⁵

- Clinical concern for vascular cause of ulcers with abnormal or indeterminate ultrasound (ankle/brachial index, arterial Doppler)⁶
- After stenting or surgery with signs of recurrent symptoms OR abnormal ankle/brachial index; abnormal or indeterminate arterial Doppler, OR pulse volume recording)⁴

Popliteal Artery Entrapment Syndrome with abnormal arterial ultrasound⁷

Deep Venous Thrombosis with clinical suspicion of lower extremity DVT after abnormal or nondiagnostic ultrasound where a positive study would change management⁸⁻¹⁰

Clinical suspicion of vascular disease with abnormal or indeterminate ultrasound or other imaging

- Tumor invasion^{11, 12}
- Trauma¹³
- Vasculitis¹⁴
- Aneurysm¹⁵
- Stenosis/occlusions¹⁶

Hemodialysis Graft Dysfunction, after Doppler ultrasound not adequate¹⁷ for treatment decisions¹⁸

Vascular Malformation^{18, 19}

- After initial evaluation with ultrasound and results will change management **OR**
- Inconclusive ultrasound **OR**
- For preoperative planning
 - MRI is also approvable for initial evaluation

Traumatic injuries with clinical findings suggestive of arterial injury – CTA preferred emergently¹³

Assessment/evaluation of suspected or known vascular disease/condition

Pre-operative/procedural evaluation

• Pre-operative evaluation for a planned surgery or procedure³

Post-operative/procedural evaluation

• A follow-up study may be needed to help evaluate a patient's progress after treatment, procedure, intervention, or surgery. Documentation requires a medical reason that clearly indicates why additional imaging is needed for the type and area(s) requested.^{20, 21}



Special Circumstances²

- High suspicion of an acute arterial obstruction Arteriography preferred (the gold standard).
- Renal impairment
 - o Not on dialysis
 - Mild to moderate, GFR 30-45 ml/min MRA with contrast can be performed
 - Severe, GFR < 30 ml/min MRA without contrast
 - o On dialysis
 - CTA with contrast can be done
- Doppler ultrasound can be useful in evaluating bypass grafts

BACKGROUND

Magnetic resonance angiography (MRA) is a noninvasive alternative to catheter angiography for evaluation of vascular structures in the lower extremity. Magnetic resonance venography (MRV) is used to image veins instead of arteries. MRA and MRV are less invasive than conventional x-ray digital subtraction angiography.

OVERVIEW

Noninvasive testing - **Noninvasive hemodynamic testing** – "Noninvasive testing (NIVT), both before and after intervention, has been used for decades as a first-line investigatory tool in the diagnosis and categorization of PAD. It is widely available and provides a large amount of information at low cost without the use of ionizing radiation. NIVT can consist of one or more of the following components: the ABI, segmental pressure measurements (SPMs), pulse-volume recordings (PVRs), photoplethysmography (PPG), and transcutaneous oxygen pressure measurement (TcPO2)."²¹ The ankle- brachial index (ABI) is the ratio of systolic blood pressure at the ankle divided by the systolic pressure of the upper arm. The normal range lies between 0.9-1.4. An ABI of less than 0.9 is a reliable indicator of the presence of lower extremity PAD, indicating athero-occlusive arterial disease. The upper limit of normal ABI should not exceed 1.40. An ABI >1.40 is suggestive of arterial stiffening (i.e., medial arterial calcification) and is also associated with a higher risk of cardiovascular events and is seen in elderly patients, typically in those with diabetes or chronic kidney disease (CKD).

Page **3** of **7** Lower Extremity MRA_MRV



REFERENCES

1. Shishehbor MH, White CJ, Gray BH, et al. Critical Limb Ischemia: An Expert Statement. *J Am Coll Cardiol*. Nov 1 2016;68(18):2002-2015. doi:10.1016/j.jacc.2016.04.071

2. Weiss CR, Azene EM, Majdalany BS, et al. ACR Appropriateness Criteria([®]) Sudden Onset of Cold, Painful Leg. *J Am Coll Radiol*. May 2017;14(5s):S307-s313. doi:10.1016/j.jacr.2017.02.015

3. Ahmed O, Hanley M, Bennett SJ, et al. ACR Appropriateness Criteria([®]) Vascular Claudication-Assessment for Revascularization. *J Am Coll Radiol*. May 2017;14(5s):S372-s379. doi:10.1016/j.jacr.2017.02.037

4. Pollak AW, Norton PT, Kramer CM. Multimodality imaging of lower extremity peripheral arterial disease: current role and future directions. *Circ Cardiovasc Imaging*. Nov 2012;5(6):797-807. doi:10.1161/circimaging.111.970814

5. Pollak AW, Kramer CM. MRI in Lower Extremity Peripheral Arterial Disease: Recent Advancements. *Curr Cardiovasc Imaging Rep*. Feb 1 2013;6(1):55-60. doi:10.1007/s12410-012-9175-z

Rosyid FN. Etiology, pathophysiology, diagnosis and management of diabetics' foot ulcer. *Int J Res Med Sci.* 2017;5(10):4206-13. doi:http://dx.doi.org/10.18203/2320-6012.ijrms20174548
 Williams C, Kennedy D, Bastian-Jordan M, Hislop M, Cramp B, Dhupelia S. A new diagnostic approach to popliteal artery entrapment syndrome. *J Med Radiat Sci.* Sep 2015;62(3):226-9. doi:10.1002/jmrs.121

8. American College of Radiology. ACR Appropriateness Criteria[®] Suspected Lower Extremity Deep Vein Thrombosis. American College of Radiology. Updated 2018. Accessed January 23, 2023. https://acsearch.acr.org/docs/69416/Narrative/

 Karande GY, Hedgire SS, Sanchez Y, et al. Advanced imaging in acute and chronic deep vein thrombosis. *Cardiovasc Diagn Ther*. Dec 2016;6(6):493-507. doi:10.21037/cdt.2016.12.06
 Katz DS, Fruauff K, Kranz A-O, Hon M. Imaging of deep venous thrombosis: A multimodality overview. Applied Radiology, Anderson Publishing. Updated March 5, 2014. Accessed January 23, 2023. https://www.appliedradiology.com/articles/imaging-of-deep-venous-thrombosis-amultimodality-overview

11. Jin T, Wu G, Li X, Feng X. Evaluation of vascular invasion in patients with musculoskeletal tumors of lower extremities: use of time-resolved 3D MR angiography at 3-T. *Acta Radiol*. May 2018;59(5):586-592. doi:10.1177/0284185117729185

 Kransdorf MJ, Murphey MD, Wessell DE, et al. ACR Appropriateness Criteria([®]) Soft-Tissue Masses. *J Am Coll Radiol*. May 2018;15(5s):S189-s197. doi:10.1016/j.jacr.2018.03.012
 Wani ML, Ahangar AG, Ganie FA, Wani SN, Wani NU. Vascular injuries: trends in

management. *Trauma Mon*. Summer 2012;17(2):266-9. doi:10.5812/traumamon.6238 14. Fonseka CL, Galappaththi SR, Abeyaratne D, Tissera N, Wijayaratne L. A Case of Polyarteritis Nodosa Presenting as Rapidly Progressing Intermittent Claudication of Right Leg. *Case Rep Med*. 2017;2017:4219718. doi:10.1155/2017/4219718

15. Verikokos C, Karaolanis G, Doulaptsis M, et al. Giant popliteal artery aneurysm: case report and review of the literature. *Case Rep Vasc Med*. 2014;2014:780561. doi:10.1155/2014/780561



16. Menke J, Larsen J. Meta-analysis: Accuracy of contrast-enhanced magnetic resonance angiography for assessing steno-occlusions in peripheral arterial disease. *Ann Intern Med*. Sep 7 2010;153(5):325-34. doi:10.7326/0003-4819-153-5-201009070-00007

17. Richarz S, Isaak A, Aschwanden M, Partovi S, Staub D. Pre-procedure imaging planning for dialysis access in patients with end-stage renal disease using ultrasound and upper extremity computed tomography angiography: a narrative review. *Cardiovascular Diagnosis and Therapy*. 2022;13(1):122-132.

18. Madani H, Farrant J, Chhaya N, et al. Peripheral limb vascular malformations: an update of appropriate imaging and treatment options of a challenging condition. *Br J Radiol*. Mar 2015;88(1047):20140406. doi:10.1259/bjr.20140406

19. Obara P, McCool J, Kalva SP, et al. ACR Appropriateness Criteria[®] Clinically Suspected Vascular Malformation of the Extremities. *J Am Coll Radiol*. Nov 2019;16(11s):S340-s347. doi:10.1016/j.jacr.2019.05.013

20. Conte MS, Bradbury AW, Kolh P, et al. Global vascular guidelines on the management of chronic limb-threatening ischemia. *J Vasc Surg*. Jun 2019;69(6s):3S-125S.e40. doi:10.1016/j.jvs.2019.02.016

21. Cooper K, Majdalany BS, Kalva SP, et al. ACR Appropriateness Criteria([®]) Lower Extremity Arterial Revascularization-Post-Therapy Imaging. *J Am Coll Radiol*. May 2018;15(5s):S104-s115. doi:10.1016/j.jacr.2018.03.011

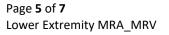



POLICY HISTORY

Date	Summary	
April 2023	Updated references	
	Modified background section	
	Added vascular malformations	
	Added graft evaluation	
	 General Information moved to beginning of guideline with added statement on clinical indications not addressed in this guideline Added indeterminate prior imaging findings 	
March 2022	Clarified renal impairment, not on dialysis, mild to moderate, GFR 30-	
	45 ml/min MRA with contrast can be performed	



Reviewed / Approved by NIA Clinical Guideline Committee

Disclaimer: National Imaging Associates, Inc. (NIA) authorization policies do not constitute medical advice and are not intended to govern or otherwise influence the practice of medicine. These policies are not meant to supplant your normal procedures, evaluation, diagnosis, treatment and/or care plans for your patients. Your professional judgement must be exercised and followed in all respects with regard to the treatment and care of your patients. These policies apply to all Evolent Health LLC subsidiaries including, but not limited to, National Imaging Associates ("NIA"). The policies constitute only the reimbursement and coverage guidelines of NIA. Coverage for services varies for individual members in accordance with the terms and conditions of applicable Certificates of Coverage, Summary Plan Descriptions, or contracts with governing regulatory agencies. NIA reserves the right to review and update the guidelines at its sole discretion. Notice of such changes, if necessary, shall be provided in accordance with the terms and conditions of provider agreements and any applicable laws or regulations.



*National Imaging Associates, Inc.		
Clinical guidelines	Original Date: September 1997	
ABDOMEN CT		
CPT Codes: 74150, 74160, 74170	Last Revised Date: May 2023	
Guideline Number: NIA_CG_030	Implementation Date: January 2024	

GENERAL INFORMATION

- It is an expectation that all patients receive care/services from a licensed clinician. All appropriate supporting documentation, including recent pertinent office visit notes, laboratory data, and results of any special testing must be provided. If applicable: All prior relevant imaging results and the reason that alternative imaging cannot be performed must be included in the documentation submitted.
- Where a specific clinical indication is not directly addressed in this guideline, medical necessity determination will be made based on widely accepted standard of care criteria. These criteria are supported by evidence-based or peer-reviewed sources such as medical literature, societal guidelines and state/national recommendations.

Note: For syndromes for which imaging starts in the pediatric age group, MRI preferred

NOTE: ABDOMEN CT **ALONE** SHOULD ONLY BE APPROVED WHEN DISEASE PROCESS IS SUSPECTED TO BE LIMITED TO THE ABDOMEN. Abdomen/Pelvis CT (CPT Codes: 74176, 74177, 74178) is the correct study when the indication(s) include both the abdomen AND pelvis, such as CTU (CT Urography), CTE (CT Enterography), acute abdominal pain, widespread inflammatory disease, or neoplasm. When separate requests for CT abdomen and CT Pelvis are encountered for processes involving both the abdomen and pelvis, they need to be resubmitted as a single Abdomen/Pelvis CT (to avoid unbundling; CPT codes 74176, 74177, 74178). Otherwise, the exam should be limited to the appropriate area (i.e., Abdomen **OR** Pelvis) which includes the specific organ, area of known disease/abnormality, or the area of concern.

INDICATIONS FOR ABDOMEN CT

Abdominal Pain for Unknown Etiology

- CT allowed after initial workup is inconclusive and must include results of the following:
 - Appropriate laboratory testing (chemistry profile, complete blood count, and/or urinalysis) for the patient's presentation (e.g., suspected pancreatitis amylase/lipase etc.) **AND**

Page **1** of **17** Abdomen CT

- Initial imaging (such as ultrasound, barium study, nuclear medicine, or scope study) appropriate to the symptoms
- Not all of the above tests need to be performed, but both labs and initial imaging need to be performed
 - E.g., for GI bleeding, CBC and a scope study would be appropriate initial testing (however, a UA and ultrasound would not be)
- For acute abdominal pain in a patient over the age of 65^{1, 2}
- Initial evaluation of abnormal findings seen on other imaging, such as ultrasound (US) or x-ray and limited to the abdomen, and CT is the most reasonable next step for that diagnosis

Evaluation of suspicious known mass/tumors (unconfirmed diagnosis of cancer) for further evaluation of indeterminate or questionable findings

- Initial evaluation of suspicious masses/tumors found by physical exam or imaging study, such as ultrasound (US), and only the abdomen is affected^{3, 4}
- One follow-up exam to ensure no suspicious change has occurred in a tumor. No further surveillance imaging unless tumor(s) is/are specified as highly suspicious, or change was found on exam or last follow-up imaging.
- For abnormal incidental abdominal lymph nodes when follow-up is recommended based on prior imaging (initial 3-month follow-up)⁵

Follow-up of known cancer^{6, 7}

- In a patient undergoing active treatment within the past year or as per surveillance imaging guidance for that cancer
- Known cancer with suspected abdominal metastasis based on a sign, symptom (e.g., anorexia, early satiety, intestinal obstruction, night sweats, pelvic pain, weight loss, vaginal bleeding) or an abnormal lab value (alpha-fetoprotein, CEA, CA 19-9, p53 mutation)

For evaluation of suspected infection or inflammatory disease based on exam or discovered on previous imaging⁸⁻¹⁰

- Right upper quadrant pain for suspected biliary disease with negative or equivocal ultrasound
- For epigastric or left upper quadrant pain if labs or other imaging are inconclusive¹¹

For evaluation of suspected infection or for follow-up known infection limited to the abdomen

- Any known infection that is clinically suspected to have created an abscess limited to the abdomen. (If location unclear or unknown, CT Abdomen/Pelvis)
- Any history of fistula limited to the abdomen that requires re-evaluation or is suspected to have recurred
- Abnormal fluid collection limited to the abdomen seen on prior imaging that needs follow-up evaluation



For evaluation of Inflammatory Bowel Disease (IBD) such as Crohn's or Ulcerative Colitis (MRE should be considered for age < 35 to reduce radiation exposure). If only Abdomen CT is requested for IBD, the request should be resubmitted as CT Abdomen and Pelvis (see Guideline for criteria) unless it is known that the disease is limited to the abdomen.

For evaluation of an organ or abnormality seen on previous imaging

ADRENAL

- Indeterminate adrenal lesion seen on prior imaging
- For further evaluation of suspected adrenal tumors and/or endocrine disorders when there is clinical and laboratory evidence to suggest an adrenal source; see <u>Background</u> for specific laboratory testing that is needed based on suspected diagnosis¹²
- Adrenal mass < 4 cm incidentally discovered with benign characteristics, one follow-up at 6 months then annually x 2 years (no further imaging if stable, see Background for details)
- If adrenal mass ≥ 4 cm and no diagnosis of cancer, can approve for either pre-operative planning **OR** if surgery is not done, can repeat imaging in 6-12 months

LIVER

- Indeterminate liver lesion seen on prior imaging ¹¹
- For evaluation of rising AFP (requires a ≥7 ng/mL increased in AFP per month) in patients at high risk for HCC (known cirrhosis and/or chronic hepatitis B, see <u>Background</u> for additional risk categories)¹³
- For screening in patients at high risk for HCC (see above) every 6 months when prior ultrasound is insufficient to evaluate the liver due to steatosis/fatty liver or nodular liver
 - The finding of steatosis/fatty liver and/or nodular liver alone on an ultrasound report is insufficient for approval; the report must specify that those findings prevent adequate visualization of the liver by ultrasound
- For jaundice or abnormal liver function tests after equivocal or abnormal ultrasound¹⁴
- For surveillance of HCC (MRI or CT) in patients who have received liver-directed therapy, surgical resection, medical treatment, or transplant at one-month post treatment and then every 3 months for up to two years, then every 6 months^{14, 15}
- For follow-up of suspected adenoma every 6-12 months
- For surveillance of patients with primary sclerosing cholangitis (also CA 19-9), every 6-12 months after the age of 20 (MRI and MRCP preferred over CT) ¹⁶
- For follow-up of focal nodular hyperplasia (FNH), repeat imaging in 6-12 months to ensure stability. Additional imaging beyond that is needed only if atypical features or diagnosis is still in question. ¹⁷
- For annual elastography¹⁸ in chronic liver disease to stage hepatic fibrosis when MRI is contraindicated and transient elastography with ultrasound is insufficient

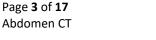



- In patients with Beckwith-Wiedemann syndrome and abnormal ultrasound or rising AFP and MRI is contraindicated ¹⁹
- Pre-procedure for transjugular intrahepatic portosystemic shunt (TIPS)^{20, 21}
- For evaluation and monitoring of Gaucher Disease at initial diagnosis and every 12 to 24 months when MRI is contraindicated ²²

Evaluation of iron overload in the following settings when MRI is contraindicated

- Initial evaluation of liver iron in Hemochromatosis diagnosed in lieu of liver biopsy ²³
- Annual evaluation for high-risk patients: transfusion-dependent thalassemia major, sickle cell disease, and other congenital anemias ²⁴when ultrasound is insufficient

PANCREAS

- Pancreatic cystic lesion found on initial imaging, approve for initial characterization of lesion
- For follow-up for pancreatic cyst as below AND MRI is contraindicated ²⁵:
 - For incidental and asymptomatic cysts <1.5 mm, **AND**:
 - Age < 65, image annually x 5 years, then every 2 years if stable
 - Age 65-79, imaging every 2 years x 5, then stop if stable
 - For cysts 1.5-1.9 cm with main pancreatic duct communication (MPD), image annually x
 5 years, then every 2 years x 2, stop if stable at year 9.
 - For cysts 2.0-2.5 cm with MPD communication, image every 6 months x 4, then annually x 2, then every 2 years x 3, stop if stable at year 10.
 - For cysts 1.5-2.5 cm with NO MPD communication (or cannot be determined), image every 6 mos. x 4, then annually x 2 then every 2 years x 3, stop if stable at year 10.
 - For cyst > 2.5 cm on surveillance (i.e., intervention has not been chosen), image every 6 mos. x 4, then annually x 2 years, then every 2 years x 3. Stop if stable at year 10.
 - Patients > 80 years of age at presentation are imaged less frequently: image every 2 years x 2, stop if stable at year 4 (intervals are the same regardless of size if surveillance chosen)
 - GROWTH or suspicious change on a surveillance imaging scan may warrant more frequent surveillance
- For localization of a functional pancreatic tumor, see <u>Background</u> (endocrine) once diagnosis is confirmed (or highly suspected)
- Annual surveillance for individuals determined to have an increased lifetime risk of developing pancreatic cancer (if MRI/MRCP and EUS contraindicated), based on genetic predisposition or family history as below:
 - SKT11 variant (including Peutz-Jeghers): starting at age 30 (or 10 years younger than the earliest pancreatic cancer diagnosis in the family, whichever is earlier)
 - CDKN2A variant: starting at age 40 (or 10 years younger than the earliest pancreatic cancer diagnosis in the family, whichever is earlier)



- Other variants and based on family history as detailed below: Starting at age 50 (or 10 years younger than the earliest pancreatic cancer diagnosis in the family, whichever is earlier) for the following:
 - ≥ 1 first- or second-degree relative with history of pancreatic cancer from the same side of the family as the identified variant AND known mutation in other pancreatic susceptibility genes (ATM, BRCA1, BRCA2, MLH1 (Lynch), MSH2, MSH6, EPCAM, PALB2, TP53)
 - ≥ 2 first-degree relatives with a history of pancreatic cancer from the same side of the family
 - ≥ 3 first- and/or second-degree relatives with a history of pancreatic cancer from the same side of the family
- Hereditary Pancreatitis (such as PRSS1 variant) starting 20 years after onset of pancreatitis, or at age 40 years, whichever is earlier^{1, 26-28}
- Multiple Endocrine Neoplasia type 1 (MEN1) (to screen for PanNET (neuroendocrine tumor) every 1-3 years (chest CT or MRI also approvable for this syndrome at same interval)
- Initial imaging for suspected acute pancreatitis due to epigastric pain with elevated amylase and/or lipase:
 - For mild presentation when symptom improvement is not seen after 72 hours of treatment and either:
 - ultrasound has been performed and did not show an abnormality such as gallstones, dilated bile duct
 - ultrasound suggests complications (such as fluid collection)
 - For severe presentation (such as fever, elevated WBC)
 - For a decline in clinical status and/or suspected complication
- Pancreatitis by history, (including pancreatic pseudocyst) with abdominal pain suspicious for worsening, or re-exacerbation
- Known necrotizing pancreatitis requiring follow-up
- In patients > 40 years of age who have pancreatitis with no identifiable cause (see Background), CT is indicated to exclude neoplasm ²⁹

RENAL

• For an indeterminate renal mass on other imaging ³⁰

Active surveillance for indeterminate cystic renal mass, not a simple renal cyst (Bosniak IIF (6 mos., 12 mos. then annually), III and IV lesions - see <u>Background</u>)³¹

- Follow-up for solid renal masses under 3 cm at 6 and 12 months, then annually ^{32,33}
- Surveillance for known angiomyolipoma (AML): annually if known tuberous sclerosis (TSC) or AML size is > 4 cm; every 2 years if AML size is 3-4 cm³⁴⁻³⁶ (if AML < 3 cm, CT or MRI not needed unless pt has TSC)



- For surveillance of patients with the following known genetic mutations at the following intervals (MRI preferred due to lifetime radiation risk, CT can be approved if needed for surgical planning or CI to MRI):
 - BAP1-TPDS (BAP-1 tumor predisposition syndrome) every 2 years starting at age 30
 - BHDS (Birt-Hogg-Dube) every 3 years starting at age 20
 - o HLRCC (hereditary leiomyomatosis and renal cell cancer) annually starting at age 8
 - HPRC (hereditary papillary renal carcinoma) every 1-2 years starting at age 30
 - PGL/PCC (hereditary paraganglioma/pheochromocytoma) every 4-6 years starting at age 12
 - TSC (tuberous sclerosis complex) without known AML every 3-5 years starting at age 12
 TSC + known AML annually
 - VHL (Von Hippel Lindau) every 2 years starting at age 15³⁷
- For evaluation of total kidney volume in polycystic kidney disease when MRI is contraindicated³⁸

SPLEEN

- Incidental findings of the spleen that are indeterminate on other imaging
- For evaluation and monitoring of Gaucher Disease at initial diagnosis and every 12 to 24 months when MRI is contraindicated ²²

For evaluation of a suspected or known hernia ³⁹

- Abdominal/pelvic pain suspected to be due to an occult, umbilical, Spigelian, or incisional hernia (including recurrent hernias) when physical exam and prior imaging (such as ultrasound) is non-diagnostic or equivocal or if requested as a preoperative study and limited to the abdomen
- Hernia with suspected complications (e.g., bowel obstruction or strangulation, or nonreducible) based on symptoms (e.g., diarrhea, hematochezia, vomiting, severe pain, or guarding), physical exam (guarding, rebound) or prior imaging⁴⁰
- Lower esophageal hernias (such as hiatal, paraesophageal) for pre-operative planning (Abdomen CT preferred, only approve one study, chest CT can be approved instead of abdomen if specific reason given); CT is not a part of the typical workup for diagnosis ⁴¹
- Deep intraabdominal hernia is suspected (post-Roux-en-Y, does not require US first; hernia type needs to be specified)

For evaluation of known or suspected non-aortic vascular disease (e.g., aneurysms, hematomas)^{42, 43}, CTA/MRA is the preferred study when ultrasound is inconclusive

• If a contraindication to CTA/MRA has been provided, CT can be approved

Transplants

Page 6 of 17 Abdomen CT



- Prior to solid organ transplantation
- For initial workup prior to Bone Marrow Transplantation (BMT) (along with CT Chest⁴⁴, CT Pelvis, CT Sinus and Brain MRI)⁴⁵). Alternatively, PET might be sufficient to evaluate the abdomen and pelvis if indicated based on that malignancy (see PET Guideline)

Pre-operative planning

• For abdominal surgery or procedure

Post-operative/procedural evaluation

- Follow-up of known or suspected post-operative complication involving only the abdomen
- A follow-up study to help evaluate a patient's progress after treatment, procedure, intervention, or surgery. Documentation requires a medical reason that clearly indicates why additional imaging is needed

Other Indications

Further evaluation of indeterminate findings on prior imaging (unless follow up is otherwise specified within the guideline):

- For initial evaluation of an inconclusive finding on a prior imaging report that requires further clarification
- One follow-up exam of a prior indeterminate MR/CT finding to ensure no suspicious interval change has occurred. (No further surveillance unless specified as highly suspicious or change was found on last follow-up exam)

Indication for combination studies for the initial pre-therapy staging of cancer, evaluation before starting treatment OR active monitoring for recurrence as clinically indicated OR evaluation of suspected metastases

• ≤ 5 concurrent studies to include CT or MRI of any of the following areas as appropriate depending on the cancer: Neck, Abdomen, Pelvis, Chest, Brain, Cervical Spine, Thoracic Spine or Lumbar Spine, and MUGA

BACKGROUND

Abdominal imaging begins at the diaphragm and extends to the umbilicus or iliac crests. CT uses x-rays and multiple detectors to create cross-sectional images of the normal anatomy, as well as demonstrate abnormal soft tissue densities, calcifications or fluid/gas patterns in the viscera or peritoneal space.

Ultrasound is clearly a safe imaging option and is the first imaging test of choice. CT or MRI can then be done as needed after equivocal ultrasound. Clinicians should exercise increased caution with CT

Page **7** of **17** Abdomen CT



imaging in children, pregnant women, and young adults due to the risks of exposure to ionizing radiation. Screening for pregnancy as part of a work-up is suggested to minimize the number of unexpected radiation exposures for women of childbearing age.

OVERVIEW

Ultrasound should be considered prior to a request for Abdomen CT for the following evaluations:

- Possible gallstones or abnormal liver function tests
- Evaluation of cholecystitis
- Follow up for aortic aneurysm

Liver

Hepatocellular carcinoma (HCC) Screening for Hepatocellular carcinoma (HCC) – AASLD (American Association for the Study of Liver Diseases) recommends screening for HCC with ultrasound every 6 months for patients with hepatitis C and B.⁴⁶ Advanced imaging is recommended when the AFP is rising, regardless of ultrasound results. The main risk factors for HCC are cirrhosis and Hepatitis B. Additional populations for which there is a benefit to surveillance for HCC include: Asian males Hepatitis B carriers \geq 40 y, Asian female Hepatitis B carriers \geq 50 y, Hepatitis B carriers with + family history of HCC and African and/or North American blacks with hepatitis B ^{13, 47}.

Surveillance for HCC is required for patients who have received liver-directed therapy, surgical resection, medical treatment, or a transplant for HCC. However, because of the higher risk of tumor recurrence, US is not typically used for surveillance for HCC in the first 2 years after treatment. The European Association for the Study of the Liver recommends multiphase CT or MRI to assess response 1 month after resection or locoregional or systemic therapies, followed by one imaging technique every 3 months to complete at least 2 years, and then regular US every 6 months. This schedule is more frequent than some of the other society recommendations and the most common practice among interventional radiologists (every 3 months).

Imaging for pancreatitis – When acute pancreatitis is suspected, ultrasound is typically the first line imaging modality. The purpose of US is to identify other causes such as gallstones and/or biliary dilatation as well as help identify potential complications such as fluid collections. MRCP is preferred over CT for further evaluation of bile duct dilation. When a diagnosis other than pancreatitis is likely (such as when amylase and lipase are equivocal), CT or MRI may be indicated but would generally fall under indications for acute abdominal pain. In general, CT is not indicated in patients with mild pancreatitis who show rapid improvement with appropriate medical management. When a patient has or is at risk for severe pancreatitis, CT may be used after 72 hours to best assess the full extent of disease. CT should be repeated when the clinical picture drastically changes, such as with sudden onset of fever, decrease in hematocrit or sepsis. For prolonged symptoms (>4 weeks) with known fluid collection, CT or MRI is indicated. Common causes for pancreatitis include gallstones, alcohol,

Page 8 of 17 Abdomen CT



hypertriglyceridemia, post-ERCP, trauma. In patients over 40 years old, when no cause for pancreatitis can be identified, advanced imaging is indicated to exclude neoplasm.

Adrenal incidentaloma – Adrenal masses detected on imaging for another reason (i.e., incidental finding) are becoming increasingly common. If there is no prior personal history of malignancy and no features concerning for malignancy on imaging, these patients should undergo hormonal (functional) evaluation and periodic imaging. If the mass is < 4 cm on imaging and has benign characteristic (homogenous, regular borders, HU < 10) a hormonal evaluation should be done. If that evaluation is negative, adrenal protocol/follow-up imaging can be performed at 6 months then annually for 1-2 years¹². Repeat functional studies are recommended annually (or sooner if symptoms) for 5 years. If the mass exhibits growth or becomes hormonally active, then surgery is recommended ¹². Additional imaging beyond 2 years is reasonable if there has been growth and the mass is not resected; if stable, no further imaging is warranted unless the annual hormonal evaluation is positive. Masses \geq 4cm generally are resected after hormonal evaluation is completed, additional imaging can be approved when needed for further characterization for surgical planning. If the decision is made not to resect the mass, then FU imaging in 6-12 months is reasonable.

Biochemically active tumors (adrenal and neuroendocrine): Laboratory evaluation prior to imaging -When neuroendocrine and hormonally active tumors are suspected, the required laboratory evaluation prior to advanced imaging is dependent on the tumor type that is suspected. The following list describes suspected syndrome/tumor and typical laboratory evaluation in parenthesis:

GI Carcinoid (24-hour urine or plasma 5-HIAA), Lung/Thymus Carcinoid (24-hour urine or plasma 5-HIAA AND one of the following: overnight dexamethasone suppression test, 2-3 midnight salivary cortisols, 24-hour urinary free cortisol), PPoma (serum pancreatic polypeptide), Insulinoma (serum insulin, pro-insulin and C-peptide all drawn during a period of hypoglycemia (i.e. 72 hour fast)), VIPoma (serum VIP), glucagonoma (serum glucagon), gastrinoma (serum gastrin), somatostatinoma (serum somatostatin), pheochromocytoma/paraganglioma (plasma free or 24-hour urine fractionated metanephrines and normetanephrines +/- serum or urine catecholamines), pituitary tumor (serum IGF-1, prolactin, LH/FSH, alpha subunits, TSH and ONE of the following: overnight dexamethasone suppression test, 2-3 midnight salivary cortisols, 24-hour urinary free cortisol), primary hyperaldosteronism (suppressed renin/renin activity in association with elevated plasma aldosterone (>10 ng/dL) and confirmatory testing if positive), adrenocortical carcinoma (testosterone, DHEA-S AND complete evaluation for hypercortisolemia or primary aldosteronism)⁴⁸.

If Cushing's (hypercortisolemia) is suspected, typical labs include a plasma ACTH AND one or more of the following: overnight dexamethasone suppression test, 2-3 midnight salivary cortisols, OR 24-hour urinary free cortisol. The results of the suppression test then indicate whether brain imaging is needed (pituitary source) OR chest and abdominal imaging is needed (CXR + Adrenal CT/MRI). ACTH > 20 after suppression > 20 is suggestive of Cushing's Disease and Pituitary MRI is indicated. ACTH after suppression < 5 is suggestive of Cushing's Syndrome and CXR + Adrenal CT/MRI is indicated ⁴⁹. If

Page **9** of **17** Abdomen CT



indeterminate, a CRH or desmopressin test is then done. If there is no ACTH suppression with CRH/desmopressin, then adrenal imaging is indicated.

Genetic syndromes and adrenal tumors – Adrenal cortical carcinoma (ACC) diagnosed during childhood is known to be commonly associated with hereditary syndromes, including Beckwith-Wiedemann (BWS) and Li-Fraumeni syndrome (LFS). In adults, ACC may be associated with Multiple Endocrine Neoplasia 1 (MEN1), familial adenomatous polyposis coli and neurofibromatosis type 1 (NF1); however, there are currently no surveillance imaging recommendations.⁵⁰

High risk characteristics for mucinous pancreatic cysts include all of the following: Symptoms, Jaundice secondary to the cyst, acute pancreatitis secondary to the cyst, elevated serum CA 19-9 and no benign cause present, an enhancing mural nodule or solid component within the cyst or pancreas, main pancreatic duct of > 5mm, change in duct caliber with upstream atrophy, size over 3 cm, high grade dysplasia or cancer on cytology. These patients should undergo EUS + -FNA or be referred to a multidisciplinary group for further recommendations.⁵¹

Genetic syndromes and adrenal tumors - Adrenal cortical carcinoma (ACC) diagnosed during childhood is known to be commonly associated with hereditary syndromes including Beckwith-Wiedemann (BWS) and Li-Fraumeni syndrome (LFS). In adults, ACC may be associated with Multiple Endocrine Neoplasia 1 (MEN1), familial adenomatous polyposis coli and neurofibromatosis type 1 (NF1); however, there are currently no surveillance imaging recommendations.⁵⁰

CT of the kidney - Recommendations for follow up of a complex cystic renal mass are made using Bosniak criteria⁵²:

- Bosniak I (water density 0-20 HU); no further follow-up
- Bosniak II (one or a few thin septations, small or fine calcifications, hyperdense cysts up to 3 cm); no further follow-up
- Bosniak IIF felt to be benign but too complex to be diagnosed with certainty; image at 6 and 12 months, then annually for 5 years if no progression
- Bosniak III thick-walled cystic lesions with wall or septal enhancement; resection favored vs conservative management and RFA in select cases³¹
- Bosniak IV malignant cystic renal mass with enhancing soft tissue components; resection favored, malignant until proven otherwise

Insulinomas are rare pancreatic tumors. Localization of the tumor by ultrasound and CT are the preferred initial options once a diagnosis has been made, followed by endoscopic ultrasound or arterial stimulation with hepatic venous sampling. Whipple's triad includes symptoms of hypoglycemia, low blood glucose relieved by ingestion of glucose, and benign 90%. Work-up prior to imaging should include: a 72-hour fast with serial glucose and insulin levels over this period until the patient becomes symptomatic. An insulin/glucose ration of greater than 0.3 has been found in virtually all patients with insulinoma or other islet cell disease.⁵³

High risk characteristics for mucinous pancreatic cysts include all of the following: Symptoms, Jaundice secondary to the cyst, acute pancreatitis secondary to the cyst, elevated serum CA 19-9 and no benign cause present, an enhancing mural nodule or solid component within the cyst or pancreas, main pancreatic duct of > 5mm, change in duct caliber with upstream atrophy, size over 3 cm, high grade dysplasia or cancer on cytology. These patients should undergo EUS + -FNA or be referred to a multidisciplinary group for further recommendations.⁵⁴

CT and elevated Liver Function Tests - For elevated bilirubin, or serum transaminases with or without bilirubin elevation, US is the initial recommended test to assess for duct dilatation which might lead to ERCP or MRCP, vs other causes which might necessitate further lab testing or liver biopsy.⁵⁵

Combination request of Abdomen CT/Chest CT - A chest CT will produce images to the level of L3. Documentation for combo is required.

Imaging of hernias - Most hernias are diagnosed clinically with imaging recommended for the diagnosis of occult hernias or in the evaluation of hernia complications, such as bowel obstruction or strangulation. To detect occult hernias, ultrasound is a first-line study with a sensitivity of 86% and specificity of 77%, compared to 80% sensitivity and 65% specificity for CT.⁵⁶ According to Miller, et al "Magnetic resonance imaging is generally not considered a first- or even second-line evaluation modality for hernias..."⁵⁷ Based on this analysis, MRI is recommended only when ultrasound and CT have been performed and fail to make a diagnosis.

Page **11** of **17** Abdomen CT



REFERENCES

1. Lehtimäki TT, Valtonen H, Miettinen P, Juvonen P, Paajanen H, Vanninen R. A randomised clinical trial of routine versus selective CT imaging in acute abdomen: Impact of patient age on treatment costs and hospital resource use. *Eur J Radiol*. Feb 2017;87:1-7. doi:10.1016/j.ejrad.2016.11.031

2. American College of Radiology. ACR Appropriateness Criteria[®] Acute Nonlocalized Abdominal Pain. American College of Radiology (ACR). Updated 2018. Accessed November 16, 2022.

https://acsearch.acr.org/docs/69467/Narrative/

3. American College of Radiology. ACR Appropriateness Criteria[®] Soft-Tissue Masses. American College of Radiology. Updated 2022. Accessed December 15, 2022.

https://acsearch.acr.org/docs/69434/Narrative/

4. American College of Radiology. ACR Appropriateness Criteria[®] Palpable Abdominal Mass-Suspected Neoplasm. American College of Radiology. Updated 2019. Accessed November 16, 2022. https://acsearch.acr.org/docs/69473/Narrative/

5. Smereka P, Doshi AM, Ream JM, Rosenkrantz AB. The American College of Radiology Incidental Findings Committee Recommendations for Management of Incidental Lymph Nodes: A Single-Center Evaluation. *Acad Radiol*. May 2017;24(5):603-608. doi:10.1016/j.acra.2016.12.009

6. Bourgioti C, Chatoupis K, Moulopoulos LA. Current imaging strategies for the evaluation of uterine cervical cancer. *World J Radiol*. Apr 28 2016;8(4):342-54. doi:10.4329/wjr.v8.i4.342

7. NCCN Imaging Appropriate Use Criteria[™]. National Comprehensive Cancer Network (NCCN). Updated 2022. Accessed November 15, 2022.

https://www.nccn.org/professionals/imaging/default.aspx

8. Cartwright SL, Knudson MP. Diagnostic imaging of acute abdominal pain in adults. *Am Fam Physician*. Apr 1 2015;91(7):452-9.

9. Sartelli M, Moore FA, Ansaloni L, et al. A proposal for a CT driven classification of left colon acute diverticulitis. *World J Emerg Surg*. 2015;10:3. doi:10.1186/1749-7922-10-3

10. American College of Radiology. ACR Appropriateness Criteria® Right Upper Quadrant Pain.

American College of Radiology. Updated 2022. Accessed November 15, 2022.

https://acsearch.acr.org/docs/69474/Narrative/

11. Ecanow JS, Gore RM. Evaluating Patients with Left Upper Quadrant Pain. *Radiol Clin North Am*. Nov 2015;53(6):1131-57. doi:10.1016/j.rcl.2015.06.003

12. Zeiger MA, Thompson GB, Duh Q-Y, et al. American Association Of Clinical Endocrinologists And American Association Of Endocrine Surgeons Medical Guidelines For The Management Of Adrenal Incidentalomas. *Endocrine Practice*. 2009;15:1-20. doi:10.4158/EP.15.S1.1

13. NCCN. NCCN Clinical Practice Guidelines in Oncology (NCCN Guidelines[®])

Hepatobiliary Cancers. NCCN; 2022(Version 5.2022). Accessed February 2, 2023.

https://www.nccn.org/professionals/physician gls/pdf/hepatobiliary.pdf

14. Fassnacht M DO, Else T, Baudin E, Berrti A, Krijger R, Haak H, Mihai R, Assie G, Terzolo M. European Society of Endocrinology Clinical Practice Guidelines on the management of adrenocortical carcinoma in adults, in collaboration with the European Network for the Study of Adrenal Tumors. *Eur J Endocrinol*. 2018;179(4):G1-G46. doi:10.1530/EJE-18-0608

 Meek CL BV, Don A, Kaplan F. Polycystic ovary syndrome and the differential diagnosis of hyperandrogenism. *The Obstetrician & Gynaecologist*. 2013;15(3):171-176. doi:10.1111/tog.12030
 Kamilaris CDC, Stratakis CA. Multiple Endocrine Neoplasia Type 1 (MEN1): An Update and the Significance of Early Genetic and Clinical Diagnosis. *Front Endocrinol (Lausanne)*. 2019;10:339. doi:10.3389/fendo.2019.00339

17. Varshney N, Kebede AA, Owusu-Dapaah H, Lather J, Kaushik M, Bhullar JS. A Review of Von Hippel-Lindau Syndrome. *J Kidney Cancer VHL*. 2017;4(3):20-29. doi:10.15586/jkcvhl.2017.88

18. Huber A, Ebner L, Heverhagen JT, Christe A. State-of-the-art imaging of liver fibrosis and cirrhosis: A comprehensive review of current applications and future perspectives. *Eur J Radiol Open*. 2015;2:90-100. doi:10.1016/j.ejro.2015.05.002

19. Kalish JM DL, Helman LJ, et al. Surveillance Recommendations for Children with Overgrowth Syndromes and Predisposition to Wilms Tumors and Hepatoblastoma. *Clin Cancer Res*.

2017;23(13):e115-e122. doi:10.1158/1078-0432.Ccr-17-0710

20. Farsad K, Kolbeck KJ. Clinical and radiologic evaluation of patients before TIPS creation. *AJR Am J Roentgenol*. Oct 2014;203(4):739-45. doi:10.2214/ajr.14.12999

21. Gaba RC, Khiatani VL, Knuttinen MG, et al. Comprehensive review of TIPS technical complications and how to avoid them. *AJR Am J Roentgenol*. Mar 2011;196(3):675-85. doi:10.2214/ajr.10.4819

22. Simpson WL, Hermann G, Balwani M. Imaging of Gaucher disease. *World J Radiol*. Sep 28 2014;6(9):657-68. doi:10.4329/wjr.v6.i9.657

23. Lee SS PS. Radiologic evaluation of nonalcoholic fatty liver disease. *World J Gastroenterol*. 2014;20(23):7392-7402. doi:doi:10.3748/wjg.v20.i23.7392

24. Marquardt JU, Nguyen-Tat M, Galle PR, Wörns MA. Surveillance of Hepatocellular Carcinoma and Diagnostic Algorithms in Patients with Liver Cirrhosis. *Visc Med*. Apr 2016;32(2):110-5. doi:10.1159/000445407

25. Alec J. Megibow M, MPHa, MEB, MDb, DEM, MDc, et al. Management of Incidental Pancreatic Cysts: A White Paper of the ACR Incidental Findings Committee. *Journal of the American College of Radiology*. 2017;14(7):911-923. doi:https://doi.org/10.1016/j.jacr.2017.03.010

26. Horowitz JM KI, Arif-Tiwari H, Asrani SK, Hindman NM, Kaur H, McNamara MM, Noto RB, Qayyum A, Lalani T. ACR Appropriateness Criteria[®] Chronic Liver Disease. *J Am Coll Radiol*. 2017;14(11S):S391-S405. doi:10.1016/j.jacr.2017.08.045

 Marrero JA, Ahn J, Rajender Reddy K. ACG clinical guideline: the diagnosis and management of focal liver lesions. *Am J Gastroenterol*. Sep 2014;109(9):1328-47; quiz 1348. doi:10.1038/ajg.2014.213
 NCCN. NCCN Clinical Practice Guidelines in Oncology (NCCN Guidelines[®]) Genetic/Familial High-Risk Assessment: Breast, Ovarian, and Pancreatic. NCCN; 2023(Version 3.2023):50. Accessed February

13, 2023. https://www.nccn.org/professionals/physician_gls/pdf/genetics_bop.pdf

29. Busireddy KK, AlObaidy M, Ramalho M, et al. Pancreatitis-imaging approach. *World J Gastrointest Pathophysiol*. Aug 15 2014;5(3):252-70. doi:10.4291/wjgp.v5.i3.252

30. American College of Radiology. ACR Appropriateness Criteria[®] Indeterminate Renal Mass.

American College of Radiology (ACR). Updated 2020. Accessed November 16, 2022.

https://acsearch.acr.org/docs/69367/Narrative/

31. Richard PO, Violette PD, Jewett MA, et al. CUA guideline on the management of cystic renal lesions. *Can Urol Assoc J*. Mar-Apr 2017;11(3-4):E66-e73. doi:10.5489/cuaj.4484

32. Herts BR, Silverman SG, Hindman NM, et al. Management of the Incidental Renal Mass on CT: A White Paper of the ACR Incidental Findings Committee. *J Am Coll Radiol*. Feb 2018;15(2):264-273. doi:10.1016/j.jacr.2017.04.028

33. Campbell SC, Clark PE, Chang SS, Karam JA, Souter L, Uzzo RG. Renal Mass and Localized Renal Cancer: Evaluation, Management, and Follow-Up: AUA Guideline: Part I. *J Urol*. Aug 2021;206(2):199-208. doi:10.1097/ju.000000000001911

34. Pandey P, Pandey A, Luo Y, et al. Follow-up of Incidentally Detected Pancreatic Cystic Neoplasms: Do Baseline MRI and CT Features Predict Cyst Growth? *Radiology*. Sep 2019;292(3):647-654. doi:10.1148/radiol.2019181686

35. Chan KE, Chedgy E, Bent CL, Turner KJ. Surveillance imaging for sporadic renal angiomyolipoma less than 40 mm: lessons learnt and recommendations from the experience of a large district general hospital. *Ann R Coll Surg Engl.* Jul 2018;100(6):480-484. doi:10.1308/rcsann.2018.0040

36. Ryan JW, Farrelly C, Geoghegan T. What Are the Indications for Prophylactic Embolization of Renal Angiomyolipomas? A Review of the Current Evidence in the Literature. *Canadian Association of Radiologists Journal*. 2018/08/01/ 2018;69(3):236-239. doi:https://doi.org/10.1016/j.carj.2018.01.002

37. NCCN. NCCN Clinical Practice Guidelines in Oncology (NCCN Guidelines[®]) Kidney Cancer. NCCN; 2023(Version 4.2023):23. Accessed February 1, 2023.

https://www.nccn.org/professionals/physician_gls/pdf/kidney.pdf

38. Magistroni R, Corsi C, Martí T, Torra R. A Review of the Imaging Techniques for Measuring Kidney and Cyst Volume in Establishing Autosomal Dominant Polycystic Kidney Disease Progression. *Am J Nephrol*. 2018;48(1):67-78. doi:10.1159/000491022

39. Radiology ACo. ACR Appropriateness Criteria®

Hernia. American College of Radiology. Updated 2022. Accessed January 26, 2023.

https://acsearch.acr.org/docs/3158169/Narrative/

40. Halligan S, Parker SG, Plumb AA, Windsor ACJ. Imaging complex ventral hernias, their surgical repair, and their complications. *Eur Radiol*. Aug 2018;28(8):3560-3569. doi:10.1007/s00330-018-5328-z
41. Laracca GG, Spota A, Perretta S. Optimal workup for a hiatal hernia. *Annals of Laparoscopic and Endoscopic Surgery*. 2020;6

42. Khosa F, Krinsky G, Macari M, Yucel EK, Berland LL. Managing incidental findings on abdominal and pelvic CT and MRI, Part 2: white paper of the ACR Incidental Findings Committee II on vascular findings. *J Am Coll Radiol*. Oct 2013;10(10):789-94. doi:10.1016/j.jacr.2013.05.021

43. Uberoi R, Tsetis D, Shrivastava V, Morgan R, Belli AM. Standard of practice for the interventional management of isolated iliac artery aneurysms. *Cardiovasc Intervent Radiol*. Feb 2011;34(1):3-13. doi:10.1007/s00270-010-0055-0

44. Gerull S, Medinger M, Heim D, Passweg J, Stern M. Evaluation of the Pretransplantation Workup before Allogeneic Transplantation. *Biology of Blood and Marrow Transplantation*. 2014/11/01/2014;20(11):1852-1856. doi:https://doi.org/10.1016/j.bbmt.2014.06.029



45. Kaste SC, Kaufman RA, Sunkara A, et al. Routine pre- and post-hematopoietic stem cell transplant computed tomography of the abdomen for detecting invasive fungal infection has limited value. *Biol Blood Marrow Transplant*. Jun 2015;21(6):1132-5. doi:10.1016/j.bbmt.2015.02.023

46. Lichtenstein GR, Loftus EV, Isaacs KL, Regueiro MD, Gerson LB, Sands BE. ACG Clinical Guideline: Management of Crohn's Disease in Adults. *Am J Gastroenterol*. Apr 2018;113(4):481-517. doi:10.1038/ajg.2018.27

47. Marrero JA, Kulik LM, Sirlin CB, et al. Diagnosis, Staging, and Management of Hepatocellular Carcinoma: 2018 Practice Guidance by the American Association for the Study of Liver Diseases. *Hepatology*. Aug 2018;68(2):723-750. doi:10.1002/hep.29913

48. NCCN. NCCN Clinical Practice Guidelines in Oncology (NCCN Guidelines[®]) Neuroendocrine and

Adrenal Tumors. December 21, 2022. Accessed February 8, 2033.

https://www.nccn.org/professionals/physician_gls/pdf/neuroendocrine.pdf

49. Consult A. Adrenal Hyperfunction (Cushing Syndrome) Testing Algorithm. ARUP Labroatories. Accessed February 9, 2023. https://arupconsult.com/algorithm/adrenal-hyperfunction-cushing-syndrome-testing-algorithm

50. Else T. Association of adrenocortical carcinoma with familial cancer susceptibility syndromes. *Mol Cell Endocrinol*. Mar 31 2012;351(1):66-70. doi:10.1016/j.mce.2011.12.008

51. Mayo-Smith WW SJ, Boland GL, Francis IR, Israel G, Mazzaglia PJ, Berland LL, Pandharipande PV. Management of Incidental Adrenal Masses: A White Paper of the ACR Incidental Findings Committee. *J Am Coll Radiol*. 2017;14(8):1038-1044. doi:10.1016/j.jacr.2017.05.001

52. Muglia VF, Westphalen AC. Bosniak classification for complex renal cysts: history and critical analysis. *Radiol Bras*. Nov-Dec 2014;47(6):368-73. doi:10.1590/0100-3984.2013.1797

53. Vinik A, Perry RR, Casellini C, Hughes MS, Feliberti E. Pathophysiology and Treatment of Pancreatic Neuroendocrine Tumors (PNETs): New Developments. MDText.com, Inc. Updated April 8, 2022. Accessed November 16, 2022. https://www.ncbi.nlm.nih.gov/books/NBK279074/

54. Elta GH, Enestvedt BK, Sauer BG, Lennon AM. ACG Clinical Guideline: Diagnosis and Management of Pancreatic Cysts. *Am J Gastroenterol*. Apr 2018;113(4):464-479. doi:10.1038/ajg.2018.14

55. Kwo PY, Cohen SM, Lim JK. ACG Clinical Guideline: Evaluation of Abnormal Liver Chemistries. *Am J Gastroenterol*. Jan 2017;112(1):18-35. doi:10.1038/ajg.2016.517

56. Robinson A, Light D, Kasim A, Nice C. A systematic review and meta-analysis of the role of radiology in the diagnosis of occult inguinal hernia. *Surg Endosc*. Jan 2013;27(1):11-8. doi:10.1007/s00464-012-2412-3

57. Miller J, Cho J, Michael MJ, Saouaf R, Towfigh S. Role of imaging in the diagnosis of occult hernias. *JAMA Surg*. Oct 2014;149(10):1077-80. doi:10.1001/jamasurg.2014.484



POLICY HISTORY

Date	Summary
May 2023	 IBD: eliminated indications for abdomen alone or pelvis imaging alone, resubmission as abdomen and pelvis CT required unless limited indication Adrenal: additional guidance provided for imaging intervals and background given for functional tumors Liver: clarified guidance for HCC surveillance imaging, follow up of specific conditions such as hepatic steatosis and focal nodular hyperplasia Pancreas: updated pancreatic cystic lesion guidance, specified guidance for increased lifetime risk for pancreatic cancer and pancreatitis Renal: specified guidance for lower esophageal and deep intraabdominal hernias Aneurysm: eliminated indications for abdomen alone or pelvis imaging alone, resubmission as abdomen and pelvis CT required unless limited indication Transplant: added section Background: deleted some sections, added information to assist with adjudication/application of guideline statement Aligned sections across body imaging guidelines General Information moved to beginning of guideline with added statement regarding further evaluation of indeterminate findings on prior imaging
March 2022	 In Follow-up of known cancer, added per surveillance imaging of NCCN recommendations Clarified IPMN and MCN surveillance imaging Added total kidney volume in polycystic kidney disease when MRI is contraindicated to Renal section Clarified "and/or" prior imaging (such as US) in abdominal/pelvic pain due to suspected hernia

Reviewed / Approved by NIA Clinical Guideline Committee

Disclaimer: National Imaging Associates, Inc. (NIA) authorization policies do not constitute medical advice and are not intended to govern or otherwise influence the practice of medicine. These policies are not meant to supplant your normal procedures, evaluation, diagnosis, treatment and/or care plans for your patients. Your professional judgement must be exercised and followed in all respects with regard to the treatment and care of your patients. These policies apply to all Evolent Health LLC subsidiaries including, but not limited to, National Imaging Associates ("NIA"). The policies constitute only the reimbursement and coverage guidelines of NIA. Coverage for services varies for individual members in accordance with the terms and conditions of applicable Certificates of Coverage, Summary Plan Descriptions, or contracts with governing regulatory agencies. NIA reserves the right to review and update the guidelines at its sole discretion. Notice of such changes, if necessary, shall be provided in accordance with the terms and conditions of provider agreements and any applicable laws or regulations.

Page **17** of **17** Abdomen CT





*National Imaging Associates, Inc.		
Clinical guideline	Original Date: September 1997	
ABDOMEN/PELVIS CTA (Angiography)		
CPT Codes: 74174	Last Revised Date: March 2023	
Guideline Number: NIA_CG_069	Implementation Date: January 2024	

GENERAL INFORMATION

- It is an expectation that all patients receive care/services from a licensed clinician. All appropriate supporting documentation, including recent pertinent office visit notes, laboratory data, and results of any special testing must be provided. If applicable: All prior relevant imaging results and the reason that alternative imaging cannot be performed must be included in the documentation submitted.
- Where a specific clinical indication is not directly addressed in this guideline, medical necessity determination will be made based on widely accepted standard of care criteria. These criteria are supported by evidence-based or peer-reviewed sources such as medical literature, societal guidelines and state/national recommendations.

IMPORTANT NOTE

When vascular imaging of the aorta and both legs, i.e., CTA aortogram and runoff is desired (sometimes incorrectly requested as Abd/Pelvis CTA & Lower Extremity CTA Runoff), only one authorization request is required, using CPT Code 75635 Abdominal Arteries CTA. This study provides for imaging of the abdomen, pelvis, and both legs. The CPT code description is CTA aorto-iliofemoral runoff; abdominal aorta and bilateral ilio-femoral lower extremity runoff.

When separate requests for CTA abdomen and CTA Pelvis are encountered for processes involving both the abdomen and pelvis (but do NOT need to include legs/runoff), they need to be resubmitted as a single Abdomen/Pelvis CTA (to avoid unbundling). Otherwise, the exam should be limited to the appropriate area (i.e., Abdomen OR Pelvis) that includes the area of concern. INDICATIONS FOR ABDOMEN/PELVIS CT ANGIOGRAPHY/CT VENOGRAPHY (CTA/CTV)

For evaluation of known or suspected abdominal/pelvis vascular disease

Arterial Disease

Abdominal Aortic Aneurysm (AAA):

Page **1** of **11** Abdomen Pelvis CTA (Angiography)

- For **asymptomatic** known or suspected abdominal aortic aneurysms, ultrasound should be done prior to advanced imaging. Only when the ultrasound is inconclusive, is advanced imaging needed (see <u>Background</u> for ultrasound screening intervals)
- For **symptomatic** known or suspected AAA (such as recent-onset abdominal pain or back pain, particularly in the presence of a pulsatile or epigastric mass, suspected dissection or significant risk factors for AAA) CTA/MRA is appropriate and generally preferred over CT/MRI. (If contrast is contraindicated or other clinical indications for abdomen and/or pelvic imaging are present, then CT/MR may be approved rather than CTA/MRA)
- If there is known complex vascular anatomy, CTA/MRA may be needed.

Other vascular abnormalities seen on prior imaging studies:

- Initial evaluation of inconclusive vascular findings on prior imaging
- Follow-up of known visceral vascular conditions (such as aneurysm, dissection, compression syndromes, arteriovenous malformations (AVMs), fistulas, intramural hematoma, and vasculitis) (pelvis may also be approved if needed based on location of abnormality)
 - Hepatic vascular abnormalities after ultrasound has been performed to clarify or further evaluate findings
- For assessment in patients with spontaneous coronary artery dissection (SCAD), can be done at time of coronary angiography ⁵
- Vascular invasion or displacement by tumor (conventional CT or MRI also appropriate)⁶
- For known large vessel diseases (inferior vena cava, superior/inferior mesenteric, celiac, splenic, renal or iliac arteries/veins), e.g., aneurysm/dissection (non-aortic disease), arteriovenous malformations (AVMs), and fistulas, intramural hematoma, and vasculitis⁷⁻⁹
 - Surveillance may be done with ultrasound at intervals similar to AAA, however, CTA/MRA rather than CT/MRI may be needed for non-aortic disease when ultrasound is inconclusive¹⁰

Vascular ischemia or hemorrhage:

- To determine the vascular source of retroperitoneal hematoma or hemorrhage when CT is insufficient to determine the source of hemorrhage ^{9, 12}
- For evaluation of suspected mesenteric ischemia/ischemic colitis¹¹
- Lower gastrointestinal hemorrhage: Active bleeding in a hemodynamically stable patient or non-localized intermittent bleeding as an alternative to Tc-99m RBC scan when colonoscopy did not localize the bleeding, or is contraindicated or unavailable^{5, 6, 14}
- For hemodynamically unstable patients^{15, 16}

For patients at increased risk for vascular abnormalities (CTA or MRA):

• For patients with fibromuscular dysplasia (FMD), a one-time vascular study of the abdomen and pelvis ¹³



- For patients with vascular Ehlers-Danlos syndrome or Marfan syndrome, a one-time study of the abdomen and pelvis
- For Loeys-Dietz, imaging at diagnosis and then every two years, more frequently if abnormalities are found (Imaging may include head, neck, chest, abdomen and pelvis)^{14, 20} (MRA preferred due to cumulative radiation risk)

Venous disease

- Venous thrombosis if previous studies have not resulted in a clear diagnosis
- For suspected/known May-Thurner syndrome^{24, 25}
- For evaluation of venous thrombosis in the inferior vena cava (IVC)¹⁷
- Vascular invasion or displacement by tumor (if involves both the abdomen and pelvis (otherwise limit to either abdomen or pelvis as appropriate)
- For evaluation of suspected pelvic vascular disease or pelvic congestive syndrome when findings on ultrasound are indeterminate (MR or CT venography may be used as the initial study for evaluating pelvic thrombosis or thrombophlebitis)
- For unexplained lower extremity edema (typically unilateral or asymmetric) with negative or inconclusive ultrasound²⁶

Pre-operative evaluation

- Evaluation of interventional vascular procedures for luminal patency versus restenosis due to conditions such as atherosclerosis, thromboembolism, and intimal hyperplasia
- Prior to repair of abdominal aortic aneurysm (AAA)
- For imaging of the deep inferior epigastric arteries for surgical planning (breast reconstructive surgery)²⁷
- Prior to solid organ transplantation when vascular anatomy is needed

Post-operative or post-procedural evaluation

- Evaluation of endovascular/interventional abdominal vascular procedures for luminal patency versus restenosis due to conditions such as atherosclerosis, thromboembolism, and intimal hyperplasia
- Evaluation of post-operative complications, e.g., pseudoaneurysms, related to surgical bypass grafts, vascular stents, and stent-grafts in the peritoneal cavity
- Suspected complications of inferior vena cava (IVC) filters
- Follow-up for post-endovascular repair (EVAR) or open repair of abdominal aortic aneurysm (AAA)¹ or abdominal extent of iliac artery aneurysms (**CT preferred** unless MRA/CTA is needed for procedural planning or to evaluate complex anatomy)
 - Routine, baseline study (post-op/intervention) is warranted within the first month after EVAR:
 - Repeat in 6 months if type II endoleak is seen (continue every 6 months x 24 months, then annually)



- Repeat in 12 months if no endoleak or sac enlargement is seen
- If neither endoleak nor AAA enlargement is seen on imaging one year after EVAR, CT is needed only if US is not feasible for annual surveillance (until year 5 as below)
- Non-contrast CT of entire aorta (Abdomen and Pelvis) is needed every 5 years after open repair of AAA or EVAR
- If symptomatic or imaging shows increasing or new findings related to stent graft more frequent imaging may be needed
- For suspected complication such as: new-onset lower extremity claudication, ischemia, or reduction in ABI after aneurysm repair,

Other Indications

Further evaluation of indeterminate findings on prior imaging (unless follow up is otherwise specified within the guideline):

- For initial evaluation of an inconclusive finding on a prior imaging report that requires further clarification
- One follow-up exam of a prior indeterminate MR/CT finding to ensure no suspicious interval change has occurred. (No further surveillance unless specified as highly suspicious or change was found on last follow-up exam)

Chest CTA/Abdomen/Pelvis CTA combo

- For evaluation of extensive vascular disease involving the chest and abdominal cavities
- For pre-op or preprocedural evaluation for Transcatheter Aortic Valve Replacement (TAVR)^{29, 31}
- Acute aortic dissection³²
- Takayasu's arteritis³³
- Marfan syndrome
- Loeys-Dietz syndrome
- Spontaneous coronary artery dissection (SCAD)
- Vascular Ehlers-Danlos syndrome
- Post-operative complications^{34, 35}
- Significant post-traumatic or post-procedural vascular complications

BACKGROUND

Body CTA is a method used to characterize vascular anatomy, diagnose vascular diseases, and plan treatment. Following contrast thin section CT acquisition is utilized and timed to coincide with peak arterial and venous enhancement. Both multiplanar and 3D reconstructions can be reformatted.

Bruits - blowing vascular sounds heard over partially occluded blood vessels. Abdominal bruits may indicate partial obstruction of the aorta or other major arteries such as the renal, iliac, or femoral



arteries. Associated risks include but are not limited to; renal artery stenosis, aortic aneurysm, atherosclerosis, AVM, or coarctation of aorta.

Peripheral Artery Disease (PAD) – Before the availability of computed tomography angiography (CTA), peripheral arterial disease was evaluated using CT and only a portion of the peripheral arterial tree could be imaged. Multi-detector row CT (MDCT) overcomes this limitation and provides an accurate alternative to CT and is a cost-effective diagnostic strategy in evaluating PAD. Abdominal Arteries CTA (including runoff to the lower extremities) is the preferred study when evaluation of arterial sufficiency to the legs is part of the evaluation.

Lower GI bleeding- Colonoscopy should be the initial diagnostic procedure for nearly all patients presenting with acute LGIB (strong recommendation, low-quality evidence). Hematochezia associated with hemodynamic instability should lead to consideration of a brisk UGIB source, especially in at-risk patients, such as those with a history of peptic ulcer disease or liver disease with portal hypertension and those using antiplatelet or anticoagulant medications, and an upper endoscopy should be performed. CTA is a reasonable first-line screening test if needed before angiography or emergent surgery.⁵

CTA and Abdominal Aortic Aneurysm – Endovascular repair is an alternative to open surgical repair of an abdominal aortic aneurysm. It has lower morbidity and mortality rates and is minimally invasive. In order to be successful, it depends on precise measurement of the aneurysm and involved vessels. CTA with 3D reconstruction is useful in obtaining exact morphologic information on abdominal aortic aneurysms. CTA is also used for the detection of postoperative complications of endovascular repair.

CTA and Abdominal Aortic Aneurysm – The normal diameter of the suprarenal abdominal aorta is 3.0 cm and that of the infrarenal is 2.0 cm. Aneurysmal dilatation of the infrarenal aorta is defined as diameter \ge 3.0 cm or dilatation of the aorta \ge 1.5x the normal diameter.² Evaluation of AAA can be accurately made by ultrasound. Ultrasound can detect and size AAA, with the advantage of being relatively inexpensive, noninvasive, and not requiring iodinated contrast. The limitations are that overlying bowel gas can obscure findings and the technique is operator dependent. Ultrasound is used to screen for and to monitor aneurysms*. CT is used when US is inconclusive or insufficient. When there are suspected complications, complex anatomy and/or surgery is planned, CTA/MRA is preferred. Risk factors for AAA include smoking history, age, male gender, family history of AAA (first degree relative) and personal history of vascular disease. Risk factors for rupture include female gender, large initial aneurysm diameter, low FEV, current smoking history, elevated mean blood pressure and patients on immunosuppression after major organ transplantation. The Society of Vascular Surgery recommends elective repair of AAA \ge 5.5 cm in patients at low or acceptable surgical risk.¹

Ultrasound screening intervals*:

- Aneurysm size 2.5–3 cm, every 10 years
- Aneurysm size 3.0–3.9 cm, every 3 years

Page **5** of **11** Abdomen Pelvis CTA (Angiography)



- Aneurysm size 4.0-4.9 cm, annually³⁶
- Aneurysm size 5.0-5.4 cm, every 6 months

Iliac Artery Aneurysms – Follow-up asymptomatic incidentally detected iliac artery aneurysms: The definition of an iliac artery aneurysm is dilatation to more than 1.5 times its normal diameter, in general \geq 18 mm in men and \geq 15 mm in women, an internal iliac artery > 8mm. Surveillance is extrapolated from AAA surveillance and can be done by Doppler ultrasound or CTA if hard to visualize by ultrasound.⁴

CTA and Thoracic Aorta Endovascular Stent-Grafts – CTA is an effective alternative to conventional angiography for postoperative follow-up of aortic stent grafts. It is used to review complications after thoracic endovascular aortic repair. CTA can detect luminal and extraluminal changes to the thoracic aortic after stent-grafting and can be performed efficiently with fast scanning speed and high spatial and temporal resolution.

MRI/CT and acute hemorrhage – MRI is not indicated and MRA/MRV (MR Angiography/Venography) is rarely indicated for evaluation of intraperitoneal or retroperitoneal hemorrhage, particularly in the acute setting. **CT is the study of choice** due to its availability, speed of the study and less susceptibility to artifact from patient motion. Advances in technology have allowed conventional CT to not just detect hematomas but also the source of acute vascular extravasation. In special cases finer vascular detail to assess the specific source vessel responsible for hemorrhage may require the use of CTA. CTA in diagnosis of lower gastrointestinal bleeding is such an example.¹⁴ In this case, colonoscopy should be the initial diagnostic procedure.

MRA/MRV is often utilized in non-acute situations to assess vascular structure involved in atherosclerotic disease and its complications, such as vasculitis, venous thrombosis, vascular congestion or tumor invasion. Although some of these conditions may be associated with hemorrhage, it is usually not the primary reason why MRI/MRA/MRV is selected for the evaluation. A special condition where MRI may be superior to CT for evaluating hemorrhage is to detect an underlying neoplasm as the cause of bleeding.³⁷



REFERENCES

1. Chaikof EL, Dalman RL, Eskandari MK, et al. The Society for Vascular Surgery practice guidelines on the care of patients with an abdominal aortic aneurysm. *J Vasc Surg*. Jan 2018;67(1):2-77.e2. doi:10.1016/j.jvs.2017.10.044

2. Khosa F, Krinsky G, Macari M, Yucel EK, Berland LL. Managing incidental findings on abdominal and pelvic CT and MRI, Part 2: white paper of the ACR Incidental Findings Committee II on vascular findings. *J Am Coll Radiol*. Oct 2013;10(10):789-94. doi:10.1016/j.jacr.2013.05.021

3. Kumar Y, Hooda K, Li S, Goyal P, Gupta N, Adeb M. Abdominal aortic aneurysm: pictorial review of common appearances and complications. *Ann Transl Med*. Jun 2017;5(12):256. doi:10.21037/atm.2017.04.32

4. Wanhainen A, Verzini F, Van Herzeele I, et al. Editor's Choice - European Society for Vascular Surgery (ESVS) 2019 Clinical Practice Guidelines on the Management of Abdominal Aorto-iliac Artery Aneurysms. *Eur J Vasc Endovasc Surg*. Jan 2019;57(1):8-93. doi:10.1016/j.ejvs.2018.09.020

5. Strate LL, Gralnek IM. ACG Clinical Guideline: Management of Patients With Acute Lower Gastrointestinal Bleeding. *Am J Gastroenterol*. Apr 2016;111(4):459-74. doi:10.1038/ajg.2016.41

6. American College of Radiology. ACR Appropriateness Criteria[®] Radiologic Management of Lower Gastrointestinal Tract Bleeding. American College of Radiology (ACR). Updated 2020. Accessed November 19, 2022. https://acsearch.acr.org/docs/69457/Narrative/

7. Thakur V, Inampudi P, Pena CS. Imaging of mesenteric ischemia. *Applied Radiol* 2018;47(2):13-18.

8. Harvin HJ, Verma N, Nikolaidis P, et al. ACR Appropriateness Criteria([®]) Renovascular Hypertension. *J Am Coll Radiol*. Nov 2017;14(11s):S540-s549. doi:10.1016/j.jacr.2017.08.040

9. American College of Radiology. ACR Appropriateness Criteria[®] Noncerebral Vasculitis. American College of Radiology (ACR). Updated 2021. Accessed November 20, 2022.

https://acsearch.acr.org/docs/3158180/Narrative/

10. Wanhainen A, Verzini F, Van Herzeele I, et al. Editor's Choice - European Society for Vascular Surgery (ESVS) 2019 Clinical Practice Guidelines on the Management of Abdominal Aorto-iliac Artery Aneurysms. *European Journal of Vascular and Endovascular Surgery*. 2019;57(1):8-93. doi:10.1016/j.ejvs.2018.09.020

11. Baliga RR, Nienaber CA, Bossone E, et al. The role of imaging in aortic dissection and related syndromes. *JACC Cardiovasc Imaging*. Apr 2014;7(4):406-24. doi:10.1016/j.jcmg.2013.10.015

12. Pode D, Caine M. Spontaneous Retroperitoneal Hemorrhage. *Journal of Urology*. 1992;147(2):311-318. doi:doi:10.1016/S0022-5347(17)37224-5

13. Ioannou P, Alexakis G. Spontaneous Retroperitoneal Bleeding in a Patient with Primary Antiphospholipid Syndrome on Aspirin. *Case Rep Emerg Med*. 2018;2018:4397893. doi:10.1155/2018/4397893

14. Clerc D, Grass F, Schäfer M, Denys A, Demartines N, Hübner M. Lower gastrointestinal bleeding-Computed Tomographic Angiography, Colonoscopy or both? *World J Emerg Surg*. 2017;12:1. doi:10.1186/s13017-016-0112-3

15. Oakland K, Chadwick G, East JE, et al. Diagnosis and management of acute lower gastrointestinal bleeding: guidelines from the British Society of Gastroenterology. *Gut*. May 2019;68(5):776-789. doi:10.1136/gutjnl-2018-317807



16. Saltzman JR. New British Guideline on Lower Gastrointestinal Bleeding. Massachusetts Medical Society. Updated March 4, 2019. Accessed November 19, 2022.

https://www.jwatch.org/na48586/2019/03/04/new-british-guideline-lower-gastrointestinal-bleeding 17. Aw-Zoretic J, Collins JD. Considerations for Imaging the Inferior Vena Cava (IVC) with/without IVC Filters. *Semin Intervent Radiol*. Jun 2016;33(2):109-21. doi:10.1055/s-0036-1583207

18. Bala M, Kashuk J, Moore EE, et al. Acute mesenteric ischemia: guidelines of the World Society of Emergency Surgery. *World J Emerg Surg*. 2017;12:38. doi:10.1186/s13017-017-0150-5

19. American College of Radiology. ACR Appropriateness Criteria[®] Imaging of Mesenteric Ischemia. American College of Radiology. Updated 2018. Accessed November 19, 2022.

https://acsearch.acr.org/docs/70909/Narrative/

20. MacCarrick G, Black JH, 3rd, Bowdin S, et al. Loeys-Dietz syndrome: a primer for diagnosis and management. *Genet Med*. Aug 2014;16(8):576-87. doi:10.1038/gim.2014.11

21. Kadian-Dodov D, Gornik HL, Gu X, et al. Dissection and Aneurysm in Patients With Fibromuscular Dysplasia: Findings From the U.S. Registry for FMD. *J Am Coll Cardiol*. Jul 12 2016;68(2):176-85. doi:10.1016/j.jacc.2016.04.044

22. Chu LC, Johnson PT, Dietz HC, Fishman EK. CT angiographic evaluation of genetic vascular disease: role in detection, staging, and management of complex vascular pathologic conditions. *AJR Am J Roentgenol*. May 2014;202(5):1120-9. doi:10.2214/ajr.13.11485

23. Crousillat DR, Wood MJ. Spontaneous Coronary Artery Dissection: An Update for the Interventionalist. HMP Global Learning Network. Updated March 2020. Accessed November 19, 2022. https://www.hmpgloballearningnetwork.com/site/cathlab/content/spontaneous-coronary-artery-dissection-update-interventionalist

24. Ibrahim W, Al Safran Z, Hasan H, Zeid WA. Endovascular management of may-thurner syndrome. *Ann Vasc Dis*. 2012;5(2):217-21. doi:10.3400/avd.cr.12.00007

25. Wu WL, Tzeng WS, Wu RH, et al. Comprehensive MDCT evaluation of patients with suspected May-Thurner syndrome. *AJR Am J Roentgenol*. Nov 2012;199(5):W638-45. doi:10.2214/ajr.11.8040

26. Hoshino Y, Machida M, Shimano Si, et al. Unilateral Leg Swelling: Differential Diagnostic Issue Other than Deep Vein Thrombosis. *Journal of General and Family Medicine*. 2016;17(4):311-314.

27. American College of Radiology. ACR Appropriateness Criteria[®] Imaging of Deep Inferior Epigastric Arteries for Surgical Planning (Breast Reconstruction Surgery). American College of Radiology. Updated 2022. Accessed November 19, 2022. https://acsearch.acr.org/docs/3101591/Narrative/

28. Uberoi R, Tsetis D, Shrivastava V, Morgan R, Belli AM. Standard of practice for the interventional management of isolated iliac artery aneurysms. *Cardiovasc Intervent Radiol*. Feb 2011;34(1):3-13. doi:10.1007/s00270-010-0055-0

29. American College of Radiology. ACR Appropriateness Criteria® Abdominal Aortic Aneurysm: Interventional Planning and Follow-up. American College of Radiology. Updated 2017. Accessed November 19, 2022. https://acsearch.acr.org/docs/70548/Narrative/

30. Čertík B, Třeška V, Moláček J, Šulc R. How to proceed in the case of a tumour thrombus in the inferior vena cava with renal cell carcinoma. *Cor et Vasa*. 2015/04/01/ 2015;57(2):e95-e100. doi:https://doi.org/10.1016/j.crvasa.2015.02.015

31. Achenbach S, Delgado V, Hausleiter J, Schoenhagen P, Min JK, Leipsic JA. SCCT expert consensus document on computed tomography imaging before transcatheter aortic valve implantation



(TAVI)/transcatheter aortic valve replacement (TAVR). *J Cardiovasc Comput Tomogr*. Nov-Dec 2012;6(6):366-80. doi:10.1016/j.jcct.2012.11.002

32. Barman M. Acute aortic dissection. *ESC e-J Cardio Pract*. 2014;12(25):02Jul2014. doi:https://www.escardio.org/Journals/E-Journal-of-Cardiology-Practice/Volume-12/Acute-aortic-dissection

33. Keser G, Direskeneli H, Aksu K. Management of Takayasu arteritis: a systematic review. *Rheumatology (Oxford)*. May 2014;53(5):793-801. doi:10.1093/rheumatology/ket320

Bennett KM, Kent KC, Schumacher J, Greenberg CC, Scarborough JE. Targeting the most important complications in vascular surgery. *J Vasc Surg*. Mar 2017;65(3):793-803. doi:10.1016/j.jvs.2016.08.107
 Choudhury M. Postoperative management of vascular surgery patients: a brief review. *Clin Surg*. 2017;2:1584.

36. Isselbacher EM, Preventza O, III JHB, et al. 2022 ACC/AHA Guideline for the Diagnosis and Management of Aortic Disease. *Journal of the American College of Cardiology*. 2022;80(24):e223-e393. doi:doi:10.1016/j.jacc.2022.08.004

37. Abe T, Kai M, Miyoshi O, Nagaie T. Idiopathic Retroperitoneal Hematoma. *Case Rep Gastroenterol*. Sep 11 2010;4(3):318-322. doi:10.1159/000320590

Page **9** of **11** Abdomen Pelvis CTA (Angiography)



POLICY HISTORY

Date	Summary
March 2023	 Aneurysm: specified guidance on initial imaging and screening intervals with emphasis on requiring ultrasound on initial imaging and indications for advanced imaging, specified guidance on post-repair imaging Other vascular abnormalities: clarified indication for non-aortic vascular conditions Transplant: added section General Information moved to beginning of guideline with added statement on clinical indications not addressed in this guideline Added statement regarding further evaluation of indeterminate findings on prior imaging Aligned sections across body imaging guidelines
April 2022	 Added "(abdomen and pelvis MRA when CTA is inconclusive or cannot be performed)" to follow-up for EVAR and AAA



Reviewed / Approved by NIA Clinical Guideline Committee

Disclaimer: National Imaging Associates, Inc. (NIA) authorization policies do not constitute medical advice and are not intended to govern or otherwise influence the practice of medicine. These policies are not meant to supplant your normal procedures, evaluation, diagnosis, treatment and/or care plans for your patients. Your professional judgement must be exercised and followed in all respects with regard to the treatment and care of your patients. These policies apply to all Evolent Health LLC subsidiaries including, but not limited to, National Imaging Associates ("NIA"). The policies constitute only the reimbursement and coverage guidelines of NIA. Coverage for services varies for individual members in accordance with the terms and conditions of applicable Certificates of Coverage, Summary Plan Descriptions, or contracts with governing regulatory agencies. NIA reserves the right to review and update the guidelines at its sole discretion. Notice of such changes, if necessary, shall be provided in accordance

Page **11** of **11** Abdomen Pelvis CTA (Angiography)





*National Imaging Associates, Inc.		
Clinical guidelines	Original Date: September 1997	
ABDOMEN CTA (Angiography)		
CPT Codes: 74175	Last Revised Date: March 2023	
Guideline Number: NIA_CG_034-1	Implementation Date: January 2024	

GENERAL INFORMATION

- It is an expectation that all patients receive care/services from a licensed clinician. All appropriate supporting documentation, including recent pertinent office visit notes, laboratory data, and results of any special testing must be provided. If applicable: All prior relevant imaging results and the reason that alternative imaging cannot be performed must be included in the documentation submitted.
- Where a specific clinical indication is not directly addressed in this guideline, medical necessity
 determination will be made based on widely accepted standard of care criteria. These criteria are
 supported by evidence-based or peer-reviewed sources such as medical literature, societal guidelines and
 state/national recommendations.

IMPORTANT NOTE

When vascular imaging of the aorta and both legs, i.e., CTA aortogram and runoff is desired (sometimes incorrectly requested as Abd/Pelvis CTA & Lower Extremity CTA Runoff), only one authorization request is required, using CPT Code 75635 Abdominal Arteries CTA. This study provides for imaging of the abdomen, pelvis, and both legs. The CPT code description is CTA aorto-iliofemoral runoff; abdominal aorta and bilateral ilio-femoral lower extremity runoff.

When separate requests for CTA abdomen and CTA Pelvis are encountered for processes involving both the abdomen and pelvis (but do NOT need to include legs/runoff), they need to be resubmitted as a single Abdomen/Pelvis CTA, using CPT 74174 (to avoid unbundling). Otherwise, the exam should be limited to the appropriate area (i.e., Abdomen OR Pelvis) that includes the area of concern.

INDICATIONS FOR ABDOMEN CT ANGIOGRAPHY/CT VENOGRAPHY (CTA/CTV)

For evaluation of known or suspected abdominal vascular disease

Arterial Disease

Abdominal Aortic Aneurysm (AAA) (should be CTA Abdomen and Pelvis if known or suspected aneurysm extends to the pelvis):

Page **1** of **10** Abdomen CTA (Angiography)

- For **asymptomatic** known or suspected abdominal aortic aneurysms, ultrasound should be done prior to advanced imaging. Only when the ultrasound is inconclusive, is advanced imaging with CT or MRI needed
- For **symptomatic** known or suspected AAA (such as recent-onset abdominal pain or back pain, particularly in the presence of a pulsatile or epigastric mass, suspected dissection, or significant risk factors for AAA) CTA/MRA is appropriate and generally preferred over CT/MRI. (If contrast is contraindicated or other clinical indications for abdomen and/or pelvic imaging are present, then CT/MR may be approved rather than CTA/MRA)
- If there is known complex anatomy, CTA/MRA may be needed.

Other vascular abnormalities seen on prior imaging studies:

- Initial evaluation of inconclusive vascular findings on prior imaging
- Follow-up of known visceral vascular conditions (such as aneurysm, dissection, compression syndromes, arteriovenous malformations (AVMs), fistulas, intramural hematoma, and vasculitis) (if pelvis is also needed, resubmit as CTA Abdomen and Pelvis)
 - Hepatic vascular abnormalities after ultrasound has been performed to clarify or further evaluate findings
- For assessment in patients with spontaneous coronary artery dissection (SCAD), can be done at time of coronary angiography (resubmit as CTA Abdomen and Pelvis if pelvis is needed)¹
- Vascular invasion or displacement by tumor (conventional CT or MRI also appropriate)²
- For known large vessel diseases (inferior vena cava, superior/inferior mesenteric, celiac, splenic or renal arteries/veins), e.g., aneurysm/dissection (non-aortic disease), arteriovenous malformations (AVMs), and fistulas, intramural hematoma, and vasculitis³⁻⁵
- Surveillance may be done with ultrasound at intervals similar to AAA, however, CTA/MRA rather than CT/MRI may be needed for non-aortic disease when ultrasound is inconclusive⁶

Vascular ischemia or hemorrhage (needs to be resubmitted as CTA Abdomen and Pelvis unless there is a specific finding limited to the abdomen)

For patients at increased risk for vascular abnormalities (CTA or MRA): (needs to be resubmitted as CTA Abdomen and Pelvis unless there is a specific finding limited to the abdomen)

For evaluation of known or suspected renal artery stenosis or resistant hypertension in the setting of normal renal function (with impaired renal function, eGFR <30, use US with Doppler) unrelated to recent medication demonstrated by any of the following^{2, 7-13}:

- Unsuccessful control after treatment with 3 or more (>2) anti-hypertensive medication at optimal dosing and one should be a diuretic
- Acute elevation of creatinine after initiation of an angiotensin converting enzyme inhibitor (ACE inhibitor) or angiotensin receptor blocker (ARB)
- Asymmetric kidney size noted on ultrasound



- Onset of hypertension in a person younger than age 30 without any other risk factors or family history of <u>hypertension</u>
- Significant hypertension (diastolic blood pressure > 110 mm Hg) in a young adult (i.e., younger than 35 years) suggestive of fibromuscular dysplasia¹⁴
- Diagnosis of a syndrome with a higher risk of vascular disease, such as neurofibromatosis, tuberous sclerosis, and Williams' syndrome
- New onset of hypertension after age 50
- Acute rise in blood pressure in a person with previously stable blood pressures
- Flash pulmonary edema without identifiable causes
- Malignant or accelerated hypertension
- Bruit heard over renal artery and hypertension
- Abnormal/inconclusive renal doppler ultrasound

Venous Disease

- Suspected renal vein thrombosis in patient with known renal mass or from other causes¹⁵
- Venous thrombosis if previous studies have not resulted in a clear diagnosis and limited to the abdomen
- Vascular invasion or displacement by tumor in the abdomen
- For evaluation of portal venous system (hepatic portal system) after doppler ultrasound has been performed
- For unexplained lower extremity edema (typically unilateral or asymmetric) with negative or inconclusive ultrasound¹⁶

Pre-operative evaluation

- For evaluation of transjugular intrahepatic portosystemic shunt (TIPS) when Doppler ultrasound indicates suspected complications¹⁷⁻²⁰
- Evaluation prior to interventional vascular procedures for luminal patency versus restenosis due to conditions such as atherosclerosis, thromboembolism, and intimal hyperplasia
- Prior to solid organ transplantation when vascular anatomy is needed
- For surgical planning for UPJ (ureteropelvic junction) obstruction to look for a lower pole crossing vessel
- Planning prior Y90 radiation treatment for liver cancer in order to evaluate anatomic variation/shunts/determine best catheter placement/see if coil(s) needed²¹

Post-operative or post-procedural evaluation

- Evaluation of endovascular/interventional abdominal vascular procedures for luminal patency versus restenosis due to conditions such as atherosclerosis, thromboembolism, and intimal hyperplasia
- Evaluation of post-operative complications, e.g., pseudoaneurysms related to surgical bypass grafts, vascular stents, and stent-grafts in the peritoneal cavity



• Follow-up for post-endovascular repair (EVAR) or open repair of abdominal aortic aneurysm (AAA) or abdominal extent of iliac artery aneurysms typically needs to include pelvic imaging, therefore Abdomen Pelvis CT/CTA/MRA would usually be the appropriate study.

Other Vascular indications

• For evaluation of hepatic blood vessel abnormalities (aneurysm, hepatic vein thrombosis, stenosis post-transplant) after doppler ultrasound has been performed; to clarify or further evaluate ultrasound findings

Other Indications

Further evaluation of indeterminate findings on prior imaging (unless follow up is otherwise specified within the guideline):

- For initial evaluation of an inconclusive finding on a prior imaging report that requires further clarification
- One follow-up exam of a prior indeterminate MR/CT finding to ensure no suspicious interval change has occurred. (No further surveillance unless specified as highly suspicious or change was found on last follow-up exam)

Chest CTA/Abdomen CTA combo

- For evaluation of extensive vascular disease involving the chest and abdominal cavities and pelvic imaging is not needed
- For pre-op or preprocedural evaluation for Transcatheter Aortic Valve Replacement (TAVR)^{22, 23}
- Post-op complications^{24, 25} and pelvic imaging is not needed
- Significant post-traumatic or post-procedural vascular complications and pelvic imaging is not needed

BACKGROUND

Computed tomography angiography (CTA) generates images of the arteries that can be evaluated for evidence of stenosis, occlusion, or aneurysms. It is used to evaluate the arteries of the abdominal aorta and the renal arteries. CTA uses ionizing radiation and requires the administration of iodinated contrast agent, which is a potential hazard in patients with impaired renal function. Abdominal CTA is not used as a screening tool, e.g., evaluation of asymptomatic patients without a previous diagnosis.

Cross-sectional imaging (liver ultrasound with Doppler, CT or MRI) should be completed no more than a month prior to the transjugular intrahepatic portosystemic shunt (TIPS) to assess for vascular patency and look for hepatic masses or other problems that could complicate the procedure.

Post-procedure, an ultrasound of the liver is conducted a day after to assess shunt patency. Hepatic encephalopathy (HE) is the most common complication and usually occurs 2-3 weeks after insertion of



TIPS. Unique complications may include intravascular hemolysis and infection of the shunt. Other complications can include capsule puncture, intraperitoneal bleed, hepatic infarction, fistula, hematobilia, thrombosis of stent, occlusion, or stent migration and may require cross-sectional imaging.

Follow-up and maintenance imaging if complications suspected include Doppler ultrasound to assess shunt velocity. If asymptomatic sonogram performed at 4 weeks post placement, then every 6 months to a year. The gold standard for shunt patency is portal venography, usually reserved if concern for shunt occlusion.

OVERVIEW

CTA and Renal Artery Stenosis: Renal artery stenosis is the major cause of secondary hypertension. It may also cause renal insufficiency and end-stage renal disease. Atherosclerosis is one of the common causes of this condition, especially in older patients with multiple cardiovascular risk factors and worsening hypertension or deterioration of renal function. CTA is used to evaluate the renal arteries and detect renal artery stenosis.

NF1 may present with hypertension due to renal artery stenosis in children. All young patients (<30 year) with hypertension should be clinically screened for secondary causes of hypertension, including NF1, so that renal revascularization can be offered before permanent end organ damage has occurred.²⁶

Abdominal Aneurysms and general guidelines for follow-up: The normal diameter of the suprarenal abdominal aorta is 3.0 cm and that of the infrarenal is 2.0 cm. Aneurysmal dilatation of the infrarenal aorta is defined as diameter \geq 3.0 cm or dilatation of the aorta \geq 1.5x the normal diameter.²⁷ Evaluation of AAA can be accurately made by **ultrasound.** Ultrasound can detect and size AAA, with the advantage of being relatively inexpensive, noninvasive, and not requiring iodinate contrast. The limitations are that overlying bowel gas can obscure findings and the technique is operator dependent. CT is used when US is inconclusive or insufficient. When there are suspected complications, complex anatomy and/or surgery is planned, CTA/MRA is preferred.

MRI/CT and acute hemorrhage: MRI is not indicated and MRA/MRV (MR Angiography/Venography) is rarely indicated for evaluation of intraperitoneal or retroperitoneal hemorrhage, particularly in the acute setting. **CT is usually the study of choice** due to its availability, speed of the study, and less susceptibility to artifact from patient motion. Advances in technology have allowed conventional CT to not just detect hematomas but also the source of acute vascular extravasation. In special cases finer vascular detail to assess the specific source vessel responsible for hemorrhage may require the use of CTA. CTA in diagnosis of lower gastrointestinal bleeding is such an example.²⁸

MRA/MRV is often utilized in non-acute situations to assess vascular structure involved in atherosclerotic disease and its complications, vasculitis, venous thrombosis, vascular congestion, or tumor invasion. Although some of these conditions may be associated with hemorrhage, it is usually



not the primary reason why MRI/MRA/MRV is selected for the evaluation. A special condition where MRI may be superior to CT for evaluating hemorrhage is to detect an underlying neoplasm as the cause of bleeding.²⁹



REFERENCES

1. Crousillat DR, Wood MJ. Spontaneous Coronary Artery Dissection: An Update for the Interventionalist. HMP Global Learning Network. Updated March 2020. Accessed November 19, 2022. https://www.hmpgloballearningnetwork.com/site/cathlab/content/spontaneous-coronary-artery-dissection-update-interventionalist

2. Akbeyaz IH, Tirosh A, Robinson C, et al. Spontaneously Resolving Hyperreninemic Hypertension Caused by Accessory Renal Artery Stenosis in a 13-Year-Old Girl: A Case Report. *J Clin Hypertens (Greenwich)*. Jan 2017;19(1):100-102. doi:10.1111/jch.12893

3. Ibrahim F, Dunn J, Rundback J, Pellerito J, Galmer A. Visceral Artery Aneurysms: Diagnosis, Surveillance, and Treatment. *Curr Treat Options Cardiovasc Med*. Oct 26 2018;20(12):97. doi:10.1007/s11936-018-0696-x

4. Juntermanns B, Bernheim J, Karaindros K, Walensi M, Hoffmann JN. Visceral artery aneurysms. *Gefasschirurgie*. 2018;23(Suppl 1):19-22. doi:10.1007/s00772-018-0384-x

5. Ioannou P, Alexakis G. Spontaneous Retroperitoneal Bleeding in a Patient with Primary Antiphospholipid Syndrome on Aspirin. *Case Rep Emerg Med*. 2018;2018:4397893. doi:10.1155/2018/4397893

6. Wanhainen A, Verzini F, Van Herzeele I, et al. Editor's Choice - European Society for Vascular Surgery (ESVS) 2019 Clinical Practice Guidelines on the Management of Abdominal Aorto-iliac Artery Aneurysms. *Eur J Vasc Endovasc Surg*. Jan 2019;57(1):8-93. doi:10.1016/j.ejvs.2018.09.020

7. Bailey SR, Beckman JA, Dao TD, et al. ACC/AHA/SCAI/SIR/SVM 2018 Appropriate Use Criteria for Peripheral Artery Intervention: A Report of the American College of Cardiology Appropriate Use Criteria Task Force, American Heart Association, Society for Cardiovascular Angiography and Interventions, Society of Interventional Radiology, and Society for Vascular Medicine. *J Am Coll Cardiol*. Jan 22 2019;73(2):214-237. doi:10.1016/j.jacc.2018.10.002

8. Gulas E, Wysiadecki G, Szymański J, et al. Morphological and clinical aspects of the occurrence of accessory (multiple) renal arteries. *Arch Med Sci*. Mar 2018;14(2):442-453. doi:10.5114/aoms.2015.55203

9. Hartman RP, Kawashima A. Radiologic evaluation of suspected renovascular hypertension. *Am Fam Physician*. Aug 1 2009;80(3):273-9.

10. Harvin HJ, Verma N, Nikolaidis P, et al. ACR Appropriateness Criteria([®]) Renovascular Hypertension. *J Am Coll Radiol*. Nov 2017;14(11s):S540-s549. doi:10.1016/j.jacr.2017.08.040

11. Ali Mohammed AM, Elseed Abdalrasol RG, Alamin Abdalhai K, Gommaa Hamad M. Accessory renal vessels. *Acta Inform Med*. Sep 2012;20(3):196-7. doi:10.5455/aim.2012.20.196-197

12. Tullus K, Roebuck DJ, McLaren CA, Marks SD. Imaging in the evaluation of renovascular disease. *Pediatr Nephrol*. Jun 2010;25(6):1049-56. doi:10.1007/s00467-009-1320-9

13. Whelton PK, Carey RM, Aronow WS, et al. 2017

ACC/AHA/AAPA/ABC/ACPM/AGS/APhA/ASH/ASPC/NMA/PCNA Guideline for the Prevention, Detection, Evaluation, and Management of High Blood Pressure in Adults: A Report of the American College of Cardiology/American Heart Association Task Force on Clinical Practice Guidelines. *Hypertension*. Jun 2018;71(6):e13-e115. doi:10.1161/hyp.0000000000000065



14. Kong W, Hu Z. Unique imaging findings in fibromuscular dysplasia of renal arteries: A case report. *Medicine (Baltimore)*. Nov 2018;97(46):e12815. doi:10.1097/md.000000000012815

15. Mazhar HR, Aeddula NR. Renal Vein Thrombosis. *StatPearls*. StatPearls Publishing Copyright © 2021, StatPearls Publishing LLC.; 2021.

16. Hoshino Y, Machida M, Shimano Si, et al. Unilateral Leg Swelling: Differential Diagnostic Issue Other than Deep Vein Thrombosis. *Journal of General and Family Medicine*. 2016;17(4):311-314.

17. Darcy M. Evaluation and management of transjugular intrahepatic portosystemic shunts. *AJR Am J Roentgenol*. Oct 2012;199(4):730-6. doi:10.2214/ajr.12.9060

18. Dariushnia SR, Haskal ZJ, Midia M, et al. Quality Improvement Guidelines for Transjugular Intrahepatic Portosystemic Shunts. *J Vasc Interv Radiol*. Jan 2016;27(1):1-7.

doi:10.1016/j.jvir.2015.09.018

19. Farsad K, Kolbeck KJ. Clinical and radiologic evaluation of patients before TIPS creation. *AJR Am J Roentgenol*. Oct 2014;203(4):739-45. doi:10.2214/ajr.14.12999

20. Raissi D, Roney EA, Issa MM, Sanampudi S, Winkler MA. Early TIPS failure in association with left mesenterico-gonadal spontaneous portosystemic venous shunt; a case report. *Clin Imaging*. Jan-Feb 2019;53:200-203. doi:10.1016/j.clinimag.2018.10.023

21. Kim SP, Cohalan C, Kopek N, Enger SA. A guide to (90)Y radioembolization and its dosimetry. *Phys Med*. Dec 2019;68:132-145. doi:10.1016/j.ejmp.2019.09.236

22. American College of Radiology. ACR Appropriateness Criteria[®] Imaging for Transcatheter Aortic Valve Replacement. American College of Radiology. Updated 2017. Accessed November 20, 2022. https://acsearch.acr.org/docs/3082594/Narrative/

23. Achenbach S, Delgado V, Hausleiter J, Schoenhagen P, Min JK, Leipsic JA. SCCT expert consensus document on computed tomography imaging before transcatheter aortic valve implantation (TAVI)/transcatheter aortic valve replacement (TAVR). *J Cardiovasc Comput Tomogr*. Nov-Dec 2012;6(6):366-80. doi:10.1016/j.jcct.2012.11.002

Bennett KM, Kent KC, Schumacher J, Greenberg CC, Scarborough JE. Targeting the most important complications in vascular surgery. *J Vasc Surg*. Mar 2017;65(3):793-803. doi:10.1016/j.jvs.2016.08.107
 Choudhury M. Postoperative management of vascular surgery patients: a brief review. *Clin Surg*. 2017;2:1584.

26. Duan L, Feng K, Tong A, Liang Z. Renal artery stenosis due to neurofibromatosis type 1: case report and literature review. *Eur J Med Res*. Mar 28 2014;19(1):17. doi:10.1186/2047-783x-19-17

27. Khosa F, Krinsky G, Macari M, Yucel EK, Berland LL. Managing incidental findings on abdominal and pelvic CT and MRI, Part 2: white paper of the ACR Incidental Findings Committee II on vascular findings. *J Am Coll Radiol*. Oct 2013;10(10):789-94. doi:10.1016/j.jacr.2013.05.021

28. Clerc D, Grass F, Schäfer M, Denys A, Demartines N, Hübner M. Lower gastrointestinal bleeding-Computed Tomographic Angiography, Colonoscopy or both? *World J Emerg Surg*. 2017;12:1. doi:10.1186/s13017-016-0112-3

29. Abe T, Kai M, Miyoshi O, Nagaie T. Idiopathic Retroperitoneal Hematoma. *Case Rep Gastroenterol*. Sep 11 2010;4(3):318-322. doi:10.1159/000320590



POLICY HISTORY

Date	Summary
March 2023	 Redirected vascular requests for abdomen alone or pelvis imaging alone to resubmit as abdomen and pelvis CTA required unless condition limited to abdomen Other vascular abnormalities: clarified indication for non-aortic vascular conditions Transplant: added section General Information moved to beginning of guideline with added statement on clinical indications not addressed in this guideline Added statement regarding further evaluation of indeterminate findings on prior imaging
April 2022	 Aligned sections across body imaging guidelines Added indication for UPJ surgery
Αριτι 2022	 Added indication for OPJ surgery Clarified note regarding vascular imaging of the aorta and both legs (i.e., CTA aortogram and runoff) Clarified evaluation of known or suspected aortic aneurysm Removed follow-up intervals for EVAR and AAA since Abdomen Pelvis CTA is usually appropriate study Added Y90 indication



Reviewed / Approved by NIA Clinical Guideline Committee

Disclaimer: National Imaging Associates, Inc. (NIA) authorization policies do not constitute medical advice and are not intended to govern or otherwise influence the practice of medicine. These policies are not meant to supplant your normal procedures, evaluation, diagnosis, treatment and/or care plans for your patients. Your professional judgement must be exercised and followed in all respects with regard to the treatment and care of your patients. These policies apply to all Evolent Health LLC subsidiaries including, but not limited to, National Imaging Associates ("NIA"). The policies constitute only the reimbursement and coverage guidelines of NIA. Coverage for services varies for individual members in accordance with the terms and conditions of applicable Certificates of Coverage, Summary Plan Descriptions, or contracts with governing regulatory agencies. NIA reserves the right to review and update the guidelines at its sole discretion. Notice of such changes, if necessary, shall be provided in accordance with the terms and conditions of regulations.





*National Imaging Associates, Inc.			
Clinical guideline	Original Date: September 1997		
ABDOMEN/PELVIS CT COMBO			
CPT Codes: 74176, 74177, 74178	Last Revised Date: March 2023		
Guideline Number: NIA_CG_068	Implementation Date: January 2024		

GENERAL INFORMATION

- It is an expectation that all patients receive care/services from a licensed clinician. All appropriate supporting documentation, including recent pertinent office visit notes, laboratory data, and results of any special testing must be provided. If applicable: All prior relevant imaging results and the reason that alternative imaging cannot be performed must be included in the documentation submitted.
- Where a specific clinical indication is not directly addressed in this guideline, medical necessity determination will be made based on widely accepted standard of care criteria. These criteria are supported by evidence-based or peer-reviewed sources such as medical literature, societal guidelines and state/national recommendations.

Note: For syndromes for which imaging starts in the pediatric age group, MRI preferred

Note: CT Abdomen/Pelvis Combo (CPT Codes: 74176, 74177, 74178) is the better study when the indication(s) include both the abdomen AND pelvis, such as CTU (CT Urography), CTE (CT Enterography), acute abdominal pain, widespread inflammatory disease, or neoplasm. When separate requests for CT Abdomen and CT Pelvis are encountered for processes involving both the abdomen and pelvis, they need to be resubmitted as a single Abdomen/Pelvis CT (to avoid unbundling). Otherwise, the exam should be limited to the appropriate area (i.e., Abdomen OR Pelvis) which includes the specific organ, area of known disease/abnormality, or the area of concern.

INDICATIONS FOR ABDOMEN/PELVIS COMPUTED TOMOGRAPHY (CT)

Evaluation of Abdominal and Pelvis Pain for Unknown Etiology

- CT allowed after initial workup is inconclusive and must include results of the following:
 - Appropriate laboratory testing (chemistry profile, complete blood count, and/or urinalysis) for the patient's presentation (e.g., suprapubic pain – UA, suspected pancreatitis – amylase/lipase etc.) AND
 - Initial imaging (such as ultrasound, barium study, nuclear medicine, or scope study) appropriate to the symptoms
 - Not all of the above tests need to be performed, but both labs and initial imaging need to be performed

Page **1** of **22** Abdomen Pelvis CT Combo

- E.g., for GI bleeding, CBC and a scope study would be appropriate initial testing (however, a UA and ultrasound would not be)
- For acute abdominal pain in a patient over the age of 65^{1, 2}
- Initial evaluation of abnormal findings seen on other imaging, such as ultrasound (US) or x-ray, both the abdomen and pelvis are likely affected, and CT is the most reasonable next step for that diagnosis

Evaluation of suspicious or known mass/tumors (unconfirmed diagnosis of cancer) for further evaluation of indeterminate or questionable findings

- Initial evaluation of suspicious masses/tumors found by physical exam or imaging study, such as ultrasound (US), and both the abdomen and pelvis are likely affected^{3, 4}
- One follow-up exam to ensure no suspicious change has occurred in a tumor. No further surveillance imaging unless tumor(s) is/are specified as highly suspicious, or change was found on exam or last follow-up imaging.
- For abnormal incidental abdominopelvic lymph nodes when follow-up is recommended based on prior imaging (initial 3-month FU)⁵
- For follow-up of mesenteric panniculitis⁶⁻⁸ or lymphadenitis⁹ when another diagnosis is suspected after initial imaging or there is a failure of symptom resolution

Evaluation of known cancer^{10, 11} (see exception for prostate cancer*)

- Initial staging of known cancer
- Follow-up of known cancer
 - Follow-up of known cancer of patient undergoing active treatment within the past year or as per surveillance imaging guidance for that cancer
 - New evidence of an unknown primary¹²
 - Known cancer with suspected abdominal/pelvic metastasis based on a sign, symptom, (e.g., anorexia, early satiety, intestinal obstruction, night sweats, pelvic pain, weight loss, vaginal bleeding) or an abnormal lab value (alpha-fetoprotein, CEA, CA 19-9, p53 mutation)

*Initial staging of prostate cancer for the following risk groups: (MRI Pelvis preferred for pelvic imaging; only consider CT Abdomen and Pelvis approval if PSMA PET not requested)

- Unfavorable intermediate risk, high risk and very high-risk disease:
 - o Gleason 8, 9, 10 disease
 - Gleason 4+3=7 disease (primary pattern 4)
 - o Gleason 3+4=7 disease AND PSA > 10 or clinical stage ≥T2b
 - o Gleason 3+3=6 disease AND PSA > 20 or clinical stage ≥T3
 - \circ ~>50% cores positive for cancer in a random (non-targeted) biopsy1, 13 $\,$



Note: In patients who have been on a 5-alpha reductase inhibitor (such as Proscar) in the past 12 months, an "adjusted PSA" should be used. To adjust, multiply PSA by a factor of 2 (e.g., PSA 6 on finasteride adjusts to a PSA of 12)

***Known prostate cancer for workup of recurrence and response to treatment (**MRI Pelvis preferred for pelvic imaging; only consider CT Abdomen and Pelvis approval if PSMA PET not requested

- Initial treatment with radical prostatectomy
 - Failure of PSA to fall to undetectable levels or PSA detectable and rising on at least 2 subsequent determinations
- Initial treatment with radiation therapy
 - Post-RT rising PSA on at least 2 subsequent determinations or positive digital exam and is candidate for local therapy
 - Known metastatic disease with progression on therapy does not require CI to MRI or PET if CT is requested

Suspected or known recent peritonitis and at LEAST ONE of the following:

- Rebound, guarding (not voluntary) or rigid abdomen, **OR**
- Severe tenderness to palpation present over entire abdomen

For evaluation of suspected infection or inflammatory disease^{14, 15}

- Suspected diverticulitis or acute appendicitis** for initial imaging with at least ONE of the following¹⁶:
 - WBC Elevated
 - o Fever
 - o Anorexia
 - Nausea and vomiting
 - **Use ultrasound or MRI in pregnant women with suspected appendicitis¹⁷
- Suspected diverticulitis¹⁸ when
 - Pain is present in the LLQ (<3 months duration), medical records note suspicion for diverticulitis, the patient has no prior history of diverticulitis, AND LLQ tenderness is present on exam; OR
 - Patient is immunocompromised; **OR**
 - Patient has a history of diverticulitis, symptoms are similar to prior episodes, AND patient has failed treatment currently (treatment could be liquid diet/antiinflammatories or antibiotic)
- Suspected appendicitis in a child (< age 18)¹⁹⁻²³ when ultrasound is inconclusive or cannot be completed due to body habitus or inability to cooperate OR when peritoneal signs are present (guarding, rebound) or other red flags
- For acute non-localized abdominal pain and fever²⁴
- For suspected retroperitoneal fibrosis after labs and ultrasound have been completed and other etiologies for symptoms have been excluded (is a diagnosis of exclusion)^{25,26}



For follow-up evaluation of known infection or inflammatory disease involving the abdomen and pelvis^{14, 27}

- Complications of diverticulitis (diagnosed either clinically or by imaging) with severe abdominal/pelvic pain or severe tenderness or mass not responding to antibiotic treatment^{14, 15}
- Pancreatitis by history (including pancreatic pseudocyst) with continued abdominal pain, early satiety, nausea, vomiting, or signs of infection greater than 4 weeks from initial presentation²⁷ when there is reason to suspect extensive disease extending into the pelvis (otherwise CT abdomen)
- Any known infection that is clinically suspected to have created an abscess in the abdomen and pelvis
- Any history of fistula that requires re-evaluation or is suspected to have recurred in the abdomen and pelvis
- Abnormal fluid collection seen on prior imaging that needs follow-up evaluation
- For known retroperitoneal fibrosis to determine extent of disease

Suspected or known acute pancreatitis²⁷ when have reason to suspect extension beyond abdomen, into pelvis

- Initial imaging for suspected acute pancreatitis due to epigastric pain with elevated amylase and/or lipase:
 - For mild presentation when symptom improvement is not seen after 72 hours of treatment and either:
 - ultrasound has been performed and did not show an abnormality such as gallstones, dilated bile duct
 - ultrasound suggests complications (such as fluid collection)
 - For severe presentation (such as fever, elevated WBC)
 - For a decline in clinical status and/or suspected complication
- Pancreatitis by history, (including pancreatic pseudocyst) with abdominal pain suspicious for worsening, or re-exacerbation
- Known necrotizing pancreatitis requiring follow-up

For evaluation of Inflammatory Bowel Disease (IBD) such as Crohn's or Ulcerative Colitis, (includes CT enterography (CTE), however, MRE should be considered for age < 35 to reduce radiation exposure)²⁸⁻³³

- For suspected inflammatory bowel disease after complete work up including physical exam, labs, and recent colonoscopy
- Known inflammatory bowel disease with recurrence or worsening signs/symptoms requiring reevaluation or for monitoring therapy

For evaluation of hematuria when stone is NOT suspected (includes CT urography (CTU))³⁴⁻³⁶

Page 4 of 22

Abdomen Pelvis CT Combo

- Documented by 3 or more red blood cells (RBC) per high-power field on urinalysis and not based on a dipstick test³⁴ **AND ONE** or more of the following:
 - Age > 60; **OR**
 - 30+ pack year smoking history
- > 25 RBC/hpf and infection has been excluded
- If not high risk (based on age, smoking history or > 25 RBC/hpf as above) need equivocal or abnormal renal ultrasound prior to CT
- Gross hematuria
 - UA must be negative for infection
 - o UA can be negative for blood if hematuria is witnessed by patient or provider

NOTE: If a previous "routine" CT abdomen/pelvis has been done (with or with/without contrast), and a CTU is later requested, the previous CT must show a clear reason that additional delayed post-contrast images of the collecting system are needed.

For evaluation of known or suspected kidney or ureteral stone in a patient with acute flank pain

- CT is indicated if one or more of the following is present:
 - Atypical presentation (i.e., fever or WBC >15,000)
 - o Inadequate analgesia
 - Abnormal or indeterminate ultrasound (with findings needing further evaluation with CT)
 - KUB has been provided and is highly suggestive of kidney or ureteral stone (US is the preferred initial imaging test but if provided, information on KUB can be used to make decision)
- Ultrasound should be performed PRIOR to CT in the following situations (CT is needed only if US is inconclusive or has findings that need further imaging):
 - o Pediatric and pregnant patients (MRU preferred if further imaging indicated)
 - Typical presentation without signs/symptoms of infection in a patient < 65
- CT is allowed for acute abdominal pain, in general, for patients >65

Preoperative urinary stone planning

• CT is indicated when no imaging has been done in the last 30 days, or if passage or movement of stones will change management³⁷

Postoperative urinary stone follow-up CT

- Symptomatic patients following:
 - Ureteroscopic extraction of an intact stone³⁸
 - Ureteroscopy with lithotripsy/fragmentation of a radiolucent stone³⁸
- Further evaluation of hydronephrosis seen on post-operative ultrasound (following ureteroscopy or ESWL)³⁸



For evaluation of pyelonephritis in the following situations³⁹

- When other imaging such as ultrasound is abnormal
- For a patient who remains febrile after 72 hours of treatment⁴⁰ or has deterioration in clinical status⁴⁰
- With the following co-morbid conditions: personal history of stone disease or renal obstruction, recurrent pyelonephritis, vesicoureteral reflux, immune compromise, prior renal transplant with native kidneys in place, advanced age³⁹ or lack of response to initial therapy (based on culture)

For evaluation of Complicated Urinary tract Infection: (see above section for pyelonephritis)

- **Women:** UTI is considered complicated (and therefore imaging (ultrasound and/or CT) is warranted) in any of the following situations (may be done after resolution of infection),
 - Immunocompromised host
 - o Persistence of bacteria or symptoms after culture specific treatment,
 - o Rapid recurrence with same bacteria after treatment,
 - o Multidrug resistant bacteria
 - When there is suspicion of renal calculi or obstruction^{40, 41}
- **Men:** Any UTI is considered complicated due to high likelihood of anatomic abnormalities,⁴² therefore imaging (ultrasound and/or CT) is warranted

Suspected small bowel obstruction when there is a strong clinical suspicion

• Crampy pain, vomiting, distention, high pitched or absent bowel sounds, prior history of abdominal surgery, or based on initial x-ray^{43, 44}

Suspected colonic or mesenteric ischemia⁴⁵ CTA also appropriate⁴⁶

For suspected small bowel bleeding when endoscopy and capsule endoscopy are inconclusive or negative⁴⁷

For known or suspected abdominal aneurysm

- For known or suspected, **asymptomatic** abdominal aortic aneurysms, ultrasound should be done prior to advanced imaging. Only when the ultrasound is inconclusive, is advanced imaging with CT or MRI needed
 - Aneurysm size 2.5–3 cm, every 10 years
 - Aneurysm size 3.0–3.9 cm, every 3 years
 - Aneurysm size 4.0-4.9 cm, annually
 - Aneurysm size 5.0-5.4 cm, every 6 months
- For **symptomatic** known or suspected AAA (such as recent-onset abdominal pain or back pain, particularly in the presence of a pulsatile or epigastric mass, suspected dissection, or significant risk factors for AAA) CTA/MRA is appropriate and generally preferred over CT/MRI. (If contrast



is contraindicated or other clinical indications for abdomen and/or pelvic imaging are present, then CT/MR may be approved rather than CTA/MRA)

- If there is known complex anatomy, CTA/MRA may be needed.
- Suspected complications of known aneurysm as evidenced by signs/symptoms such as new onset of abdominal or pelvic pain (MRA/CTA preferred)
- Follow-up for post-endovascular repair (EVAR) or open repair of abdominal aortic aneurysm (AAA)⁴⁸ or abdominal extent of iliac artery aneurysms (CT preferred unless MRA/CTA is needed for procedural planning or to evaluate complex anatomy)
 - Routine, baseline study (post-op/intervention) is warranted within the first month after EVAR:
 - Repeat in 6 months if type II endoleak is seen (continue every 6 months x 24 months, then annually)
 - Repeat in 12 months if no endoleak or sac enlargement is seen
 - If neither endoleak nor AAA enlargement is seen on imaging one year after EVAR, CT is needed only if US is not feasible for annual surveillance (until year 5 as below)
 - Non-contrast CT of entire aorta (Abdomen and Pelvis) is needed every 5 years after open repair of AAA or EVAR
 - If symptomatic or imaging shows increasing, or new findings related to stent graft more frequent imaging may be needed
 - For suspected complication such as: new-onset lower extremity claudication, ischemia, or reduction in ABI after aneurysm repair
- Evaluation of endovascular/interventional abdominal vascular procedures for luminal patency versus restenosis due to conditions such as atherosclerosis, thromboembolism, and intimal hyperplasia
- Evaluation of post-operative complications, e.g., pseudoaneurysms, related to surgical bypass grafts, vascular stents, and stent-grafts in the peritoneal cavity
 - Symptomatic/complications related to stent graft more frequent imaging may be needed
- Follow-up study may be needed to help evaluate a patient's progress after treatment, procedure, intervention, or surgery. Documentation requires a medical reason that clearly indicates why additional imaging is needed for the type and area(s) requested.

For evaluation of trauma⁴⁹

- Suspected retroperitoneal hematoma or hemorrhage based on lab or physical findings
- Blunt injury with suspicion of multisystem trauma and hematuria
- Penetrating abdominal injury with suspicion of multisystem trauma with or without hematuria⁴⁹



For evaluation of a suspected or known hernia

- Abdominal/pelvic pain suspected to be due to an occult, umbilical, Spigelian, or incisional hernia when physical exam and prior imaging is non-diagnostic or equivocal or if requested as a preoperative study
 - o If inguinal hernia, approve CT Pelvis only (needs reason to include abdomen)
 - If umbilical hernia, approve CT Abdomen (needs reason to include pelvis)
- Hernia with suspected complications (e.g., bowel obstruction or strangulation, or nonreducible) based on symptoms (e.g., diarrhea, hematochezia, vomiting, severe pain, or guarding), physical exam (guarding, rebound) or prior imaging⁵⁰
- For confirming the diagnosis of a recurrent hernia when ultrasound is negative or nondiagnostic
- Complex ventral hernia that is \geq 10 cm for pre-operative planning⁵⁰
- Deep intraabdominal/pelvic hernia is suspected (post-Roux-en-Y, obturator, sciatic or perineal) (does not require US first but this type of hernia needs to be specified in notes)⁵¹

Transplants

- Prior to solid organ transplantation
- For initial workup prior to Bone Marrow Transplantation (BMT) (along with CT Chest⁵², CT Sinus and Brain MRI)⁵³). Alternatively, PET might be sufficient to evaluate the abdomen and pelvis if indicated based on that malignancy (see PET Guideline)

Other Indications

Further evaluation of indeterminate findings on prior imaging (unless follow up is otherwise specified within the guideline):

- For initial evaluation of an inconclusive finding on a prior imaging report that requires further clarification
- One follow-up exam of a prior indeterminate MR/CT finding to ensure no suspicious interval change has occurred. (No further surveillance unless specified as highly suspicious or change was found on last follow-up exam)

Other Indications for Abdomen/Pelvic CT Combo

- To locate a pheochromocytoma once there is clear biochemical evidence
- For one or more of the following B symptoms: fevers more than 101° F, drenching night sweats, and/or unexplained weight loss of more than 10% of body weight over 6 months with documented concern for lymphoma/malignancy ⁵⁴
- Clinically significant unintentional weight loss i.e., ≥5% of body weight in less than 12 months, with signs or symptoms suggestive of an abdominal cause (see <u>Background</u>)
- Ongoing unexplained clinically significant weight loss i.e., ≥5% of body weight in less than 12 months,⁵⁵⁻⁵⁷ after initial workup (see <u>Background</u>) has been completed, no cause identified, and second visit documenting further decline in weight ⁵⁸



- For suspected paraneoplastic syndrome (including dermatomyositis) with high suspicion of abdominal malignancy and appropriate workup has been done (see <u>Background</u> for details)
- For acute unilateral (or asymmetric) lower extremity edema with negative or inconclusive doppler US
- For chronic unilateral (or asymmetric) lower extremity edema and suspicion of malignant cause^{59, 60}
- For evaluation of suspected May-Thurner syndrome (CTV/MRV preferred)^{61, 62}
- For elevation of carcinoembryonic antigen (CEA) in a patient with no cancer history after completing clinical workup (including organ-specific investigations, such as colonoscopy, gastroscopy, mammography, cystoscopy, ultrasound) that fails to demonstrate a reason and CEA is >10 ng/ml, or fails to drop below 5 ng/ml after 3-6 months intervals (see <u>Background</u> section)
- For fever of unknown origin (temperature of ≥101 degrees for a minimum of 3 weeks) after standard diagnostic tests are negative (see <u>Background</u> section)⁶³
- For evaluation of thrombocytosis or thrombocytopenia when one or more of the following are present:
 - Any additional cytopenia (i.e., leukopenia, anemia)
 - o LDH elevation
 - o Splenomegaly on exam or imaging
 - Palpable lymphadenopathy
 - Bone marrow biopsy has been completed and concern for myeloproliferative disorder persists
 - Genetic mutation increasing risk of myeloproliferative disorder (such as JAK-2 mutation) on peripheral smear or bone marrow⁶⁴⁻⁶⁷ biopsy
- For further evaluation of a new onset or non-reducible varicocele^{68, 69}
- For suspected gestational trophoblastic disease when chest x-ray suggests distant disease (may include Chest CT)⁷⁰
- For confirmed gestational trophoblastic disease when hcg fails to decline appropriately following surgery (may include Chest CT)⁷⁰
- For patients with MEN-1, surveillance of abdomen and pelvis every 1-3 years (MRI preferred)
- Multiple Endocrine Neoplasia type 1 (MEN1) every 1-3 years (chest CT or MRI also approvable for this syndrome at same interval) ^{8, 71}
- Hereditary Paraganglioma syndromes every 2-3 years IF whole body MRI (unlisted MRI CPT 76498) is not available and CI to MRI exists. (WB MRI is the preferred study; if unable to do whole body MRI may approve abdomen MRI, skull base and neck MRI and chest CT). SDHB mutation may start at age 6, all other SDHx start at age 10
- For patients with FAP (Familial Adenomatous Polyposis, annual screening of abdomen and pelvis with MRI or CT for one or more of the following: personal history of desmoid tumor, family history of desmoid tumor or abdominal symptoms suggestive of desmoid tumor ⁷²

Pre-operative evaluation

Page **9** of **22** Abdomen Pelvis CT Combo



• For abdominal/pelvic surgery or procedure

Post-operative/procedural evaluation

- Follow-up of known or suspected post-operative complication
- A follow-up study to help evaluate a patient's progress after treatment, procedure, intervention, or surgery. Documentation requires a medical reason that clearly indicates why additional imaging is needed.

Indication for combination studies for the initial pre-therapy staging of cancer, evaluation before starting treatment OR active monitoring for recurrence as clinically indicated OR evaluation of suspected metastases

 ≤ 5 concurrent studies to include CT or MRI of any of the following areas as appropriate depending on the cancer: Neck, Abdomen, Pelvis, Chest, Brain, Cervical Spine, Thoracic Spine, or Lumbar Spine, and MUGA

BACKGROUND

CT provides direct visualization of anatomic structures in the abdomen and pelvis and is a fast-imaging tool used to detect and characterize disease. Abdomen/pelvis imaging begins at the diaphragmatic dome through pubic symphysis. CT uses x-rays and multiple detectors to create cross-sectional images of the normal anatomy as well as demonstrate abnormal soft tissue densities, calcifications or fluid/gas patterns in the viscera or peritoneal space.

In general, ionizing radiation from CT should be avoided during pregnancy. Ultrasound is clearly a safer imaging option and is the first imaging test of choice; although, CT or MRI after equivocal ultrasound has been validated for diagnosis. Clinicians should exercise increased caution with CT imaging in children, pregnant women, and young adults due to the risks of exposure to ionizing radiation. Screening for pregnancy as part of a work-up is suggested to minimize the number of unexpected radiation exposures for women of childbearing age.

OVERVIEW

CT Imaging for renal colic and hematuria

More than 2 million emergency visits in the US are for suspected renal colic, and CT is performed in over 90% of patients diagnosed with kidney stones.⁷³ Evidence now supports ultrasound or no further imaging in specific clinical scenarios as renal colic is often self-limited. CT can guide therapy in a subset of patients who require intervention or who have other conditions that mimic renal colic (i.e., appendicitis). CT protocols include: "stone protocol" for detecting urinary tract calculi, "renal mass protocol" for characterizing known renal masses, and CT urography for evaluating hematuria. Non-contrast CT can be used for detecting most ureteral and renal stones but sometimes an intravenous contrast agent is needed to determine the relationship of the calculus to the opacified ureter.

Page **10** of **22** Abdomen Pelvis CT Combo



CT imaging for recurrent urinary tract infections

Imaging in patients without risk factors and less than two infections a year on average and who respond promptly to therapy, is of low yield. Risk factors include but are not limited to: Infection with urea-splitting organism, previous pyelonephritis, history of calculi or obstruction, obstructive symptoms, elevated creatinine, severe diabetes, childhood UTI, neurogenic bladder dysfunction, history of GU surgery, suspected bladder diverticula or urethral, urinary incontinence, pelvic floor dysfunction, post void residual.⁷⁴

CT Imaging for abdominal aortic aneurysms

NOTE: For known or suspected abdominal aneurysm, CT/MRI should not be approvable without a contraindication to CTAngiography /MRAngiography, such as severe renal dysfunction, contrast allergy, or another specific reason CT/MRI (rather than CTA/MRA) is preferred.

If a pulsatile abdominal mass is found in an asymptomatic patient, **abdominal ultrasonography** is an inexpensive and noninvasive technique for **initial evaluation**. For further examination, CT may be performed to better define the shape and extent of the aneurysm and the local anatomic relationships of the visceral and renal vessels. CT has high level of accuracy in sizing aneurysms; however, CTA and MRA are the gold standards for imaging. The majority of evidence regarding AAA surveillance using CT is based on CTA data and is primarily related to contrast bolus timing. Contrast-enhanced CT is well established in the literature and is capable of identifying aortic aneurysms, with many papers discussing incidental AAA identification.^{75, 76} Risk of rupture in 6 years for an AAA < 4 cm is 1%. For a 4-5 cm AAA, the risk of rupture increases to 1-3% per year and becomes 6-11% per year for AAA 5-7 cm in cross sectional diameter. For any AAA >7 cm, the risk of rupture goes to 7% per year.

Initial evaluation of abdominal aortic aneurysm (AAA)

Initial evaluation of AAA is accurately made by ultrasound.

**Abdominal aneurysms and general guidelines for follow-up

The normal diameter of the suprarenal abdominal aorta is 3.0 cm and that of the infrarenal is 2.0 cm. Aneurysmal dilatation of the infrarenal aorta is defined as diameter \ge 3.0 cm or dilatation of the aorta \ge 1.5x the normal diameter. Ultrasound can detect and size AAA, with the advantage of being relatively inexpensive, noninvasive, and not require iodinate contrast. The limitations are that overlying bowel gas can obscure findings and the technique is operator dependent. Ultrasound is used to screen for and to monitor aneurysms^{*}. CT is used when US is inconclusive or insufficient. When there are suspected complications, complex anatomy and/or surgery is planned, CTA/MRA is preferred. Risk factors for AAA include smoking history, age, male gender, family history of AAA (first degree relative) and personal history of vascular disease. Risk factors for rupture include female gender, large initial aneurysm diameter, low FEV, current smoking history, elevated mean blood pressure and patients on immunosuppression after major organ transplantation. The Society of Vascular Surgery recommends elective repair of AAA \ge 5.5 cm in patients at low or acceptable surgical risk. ¹



Ultrasound screening intervals*:

- Aneurysm size 2.5–3 cm, every 10 years
- o Aneurysm size 3.0–3.9 cm, every 3 years
- Aneurysm size 4.0-4.9 cm, annually⁷⁷
- Aneurysm size 5.0-5.4 cm, every 6 months

CT for Mesenteric Ischemia

CT of the abdomen and pelvis with intravenous (IV) contrast performed during the venous phase has been less well-studied compared with CTA in diagnosing mesenteric ischemia. CT with IV contrast can assess nonvascular findings, major arterial lesions, and mesenteric veins; however, the lack of arterial phase may lead to suboptimal evaluation of the mesenteric arteries compared to CTA.⁴⁶

CT for elevation of CEA with no history of a previous CEA-producing tumor

CEA is not normally elevated after birth, but elevated CEA levels increases the chance of finding colon cancer from 1.3% to 4.6%. It is also a predictor of other diseases, including other cancers (e.g., mucinous adenocarcinomas of the endocervix and ovary, as well as keratinising squamous cell carcinoma of the cervix), diabetes, chronic lung, and liver disease.

Evaluation should begin with a thorough history, including smoking history, and clinical exam. Investigation would include repeat CEA, full blood count, iron, liver function and renal function tests, CA 125 levels, and calcitonin. If CEA <10ng/ml and clinical review is negative, repeat the clinical evaluation in 3 months and CEA for changes. If level falls, repeat at 6-month intervals until normal or 2 consecutive decreases. If CEA level remains above 5 ng/ml after 3-6-month intervals or exceeds 10ng/ml at any stage, consider CT imaging.⁷⁸

CT and Fever of Unknown Origin

Initial work up prior to CT would include a comprehensive history, repeated physical exam, complete blood count with differential, three sets of blood cultures, chest x-ray, complete metabolic panel, urinalysis, ESR, ANA, RA, CMV IgM antibodies, virus detection in blood, heterophile antibody test, tuberculin test, and HIV antibody test.⁶³ Lastly, with a negative CXR, only when initial workup and abdomen/pelvis CT/MR fail to identify the cause for fever can Chest CT be approved. If CXR suggests a malignancy and/or source of fever, then Chest CT would be approved.

Suspected paraneoplastic syndromes with no established cancer diagnosis: laboratory evaluation and imaging

The laboratory evaluation for paraneoplastic syndrome is complex. If the appropriate lab test results are suspicious for malignancy, imaging is indicated.

For SIADH (hyponatremia + increased urine osmolality), there is a high association with small cell lung cancer, therefore imaging typically starts with chest CT. If other symptoms suggest a different diagnosis other than small cell lung cancer, different imaging studies may be reasonable.



For hypercalcemia (high serum calcium, low-normal PTH, high PTHrP) it is reasonable to start with bone imaging followed by a more directed evaluation such as mammogram, chest, abdomen, and pelvis imaging as appropriate.

For Cushing syndrome (hypokalemia, normal-high midnight serum ACTH **NOT** suppressed with dexamethasone) abdominal and chest imaging is reasonable. If dexamethasone suppression test **DOES** suppress ACTH, pituitary MRI is reasonable.

For hypoglycemia, labs drawn during a period of hypoglycemia (glucose < 55, typically a 72 hour fast) (insulin level, C-peptide, and IGF-2:IGF-1 ratio) should be done to evaluate for an insulinoma. An elevated insulin level, elevated C-peptide and/or normal IGF-2:IGF-1 ratio warrant CT or MRI abdomen to look for insulinoma. A low insulin, low C-peptide and/or elevated IGF-2:IGF-1 ratio warrant chest and abdominal imaging.

When a paraneoplastic neurologic syndrome is suspected, nuclear and cytoplasmic antibody panels are often ordered to further identify specific tumor types. Results are needed prior to imaging. Because these tests are highly specific, if an antibody highly associated with a specific cancer is positive, then further imaging for that cancer is reasonable. For example, anti-Hu has a high association with SCLC and chest CT would be reasonable. Anti-MA2 has a high association with testicular cancer and testicular ultrasound would be a reasonable next step.

Weight loss definitions and initial evaluation

Unintentional weight loss is considered clinically significant^{55, 79} if the amount of weight lost over 12 months is \geq 5%. Older age and higher percentage of weight loss correlates with higher likelihood of malignancy. A targeted evaluation is recommended when there are signs or symptoms suggestive of a specific source. For example, when there is clinically significant weight loss with abdominal pain that prompts an evaluation for an abdominal source of the weight loss; CXR and labs such as TSH would not be needed prior to abdominal imaging. Conversely a smoker with a cough and weight loss would not start with abdominal imaging, a chest x-ray (CXR) would be the first test to start with. When there is no suspected diagnosis, initial evaluation includes CXR, age-appropriate cancer screening (such as colonoscopy and mammography) and labs (including CBC, CMP, HbA1C, TSH, stool hemoccult, ESR/CRP, HIV, Hepatitis C). If this initial evaluation fails to identify a cause of weight loss, then the patient is monitored and if progressive weight loss is seen on subsequent visits/weights, then CT Abdomen/Pelvis is reasonable (MRI if there is a contraindication to CT such as contrast allergy or impaired renal function)⁸⁰. Lastly, with a negative CXR, only when initial workup and abdomen/pelvis CT/MR fail to identify the cause for weight loss can Chest CT be approved. If CXR suggests a malignancy and/or source of weight loss, then Ct would be approved.

Combination request of Abdomen CT/Chest CT

A Chest CT will produce images to the level of L3. Documentation for combo is required.

Evaluation for appendicitis following clinical and laboratory evaluation

Page **13** of **22** Abdomen Pelvis CT Combo



Sonography of the right upper quadrant and pelvis followed by graded compression and color Doppler sonography of the right lower quadrant was used by Gaitini and colleagues as the initial imaging study in 420 consecutive patients referred for emergency evaluation of acute appendicitis. This method correctly diagnosed acute appendicitis in 66 of 75 patients (88%) and excluded it correctly in 312 of 326 patients (96%). It was inconclusive in 19 patients (<5%). Sensitivity, specificity, positive predictive value, negative predictive value and accuracy were 74.2%, 97%, 88%, 93%, and 92%, respectively and comparable to CT.⁸¹

Appropriate and timely diagnosis of acute appendicitis is needed. Negative laparotomy rates can range from 16% to 47% when based on clinical and laboratory data alone, while perforation rate can reach 35% when surgery is delayed. Appropriate initial imaging can lower the negative laparotomy rate to 6-10%. Ultrasound has a higher non-diagnostic rate (4%) vs. 0.8% for MDCT. In a prospective study operator experience and patient BMI did not affect diagnostic accuracy.^{81, 82}

Consider alternatives to CT imaging in patients with Crohn disease

In facilities where the technical and clinical expertise exists, MR enterography is emerging as the study of choice (replacing CT) for patients requiring frequent follow-up examinations to determine disease extent or progression. The technique also allows evaluation of extramucosal and extraluminal disease.

Consider the role of capsule endoscopy

Small bowel capsule endoscopy allows for direct visualization of the mucosa of the small intestine and has been found to be superior to barium studies, CTE and ileocolonscopy. However, the specificity has been questioned. There is a high negative predictive value of 96%. Also, it may identify a site for selected biopsy to establish a diagnosis.

Lab tests used in diagnosing IBD

Anti-glycan antibodies are more prevalent in CD than UC, but this test has a low sensitivity. Fecal calprotectin is a helpful test that can help differentiate IBD from irritable bowel syndrome as well as in assessment of disease activity, including response to therapy. Data supports the use of fecal calprotectin to predict relapse in CD. Those who relapsed in one year had significantly higher levels at baseline. Fecal lactoferrin and fecal PMN-elastase are also used for monitoring disease activity in Crohn's.⁸³

Imaging of hernias

Most hernias are diagnosed clinically with imaging recommended for the diagnosis of occult hernias or in the evaluation of hernia complications, such as bowel obstruction or strangulation. To detect occult hernias, ultrasound is a first-line study with a sensitivity of 86% and specificity of 77%, compared to 80% sensitivity and 65% specificity for CT.⁸⁴ According to Miller, et al "Magnetic resonance imaging is generally not considered a first- or even second-line evaluation modality for hernias...."⁸⁵ Based on this analysis, MRI is recommended only when ultrasound and CT have been performed and fail to make a diagnosis.

Page **14** of **22** Abdomen Pelvis CT Combo



REFERENCES

1. Lehtimäki TT, Valtonen H, Miettinen P, Juvonen P, Paajanen H, Vanninen R. A randomised clinical trial of routine versus selective CT imaging in acute abdomen: Impact of patient age on treatment costs and hospital resource use. *Eur J Radiol*. Feb 2017;87:1-7. doi:10.1016/j.ejrad.2016.11.031

2. American College of Radiology. ACR Appropriateness Criteria® Postmenopausal Acute Pelvic Pain. American College of Radiology (ACR). Updated 2020. Accessed November 20, 2022.

https://acsearch.acr.org/docs/3102398/Narrative/

3. American College of Radiology. ACR Appropriateness Criteria[®] Palpable Abdominal Mass-Suspected Neoplasm. Updated 2019. Accessed November 20, 2022.

https://acsearch.acr.org/docs/69473/Narrative/

4. American College of Radiology. ACR Appropriateness Criteria[®] Soft-Tissue Masses. American College of Radiology. Updated 2022. Accessed January 6, 2023.

https://acsearch.acr.org/docs/69434/Narrative/

5. Smereka P, Doshi AM, Ream JM, Rosenkrantz AB. The American College of Radiology Incidental Findings Committee Recommendations for Management of Incidental Lymph Nodes: A Single-Center Evaluation. *Acad Radiol*. May 2017;24(5):603-608. doi:10.1016/j.acra.2016.12.009

6. Kaya C, Bozkurt E, Yazıcı P, İdiz UO, Tanal M, Mihmanlı M. Approach to the diagnosis and treatment of mesenteric panniculitis from the surgical point of view. *Turk J Surg*. 2018;34(2):121-124. doi:10.5152/turkjsurg.2018.3881

7. McLaughlin PD, Filippone A, Maher MM. The "misty mesentery": mesenteric panniculitis and its mimics. *AJR Am J Roentgenol*. Feb 2013;200(2):W116-23. doi:10.2214/ajr.12.8493

8. van Putte-Katier N, van Bommel EF, Elgersma OE, Hendriksz TR. Mesenteric panniculitis: prevalence, clinicoradiological presentation and 5-year follow-up. *Br J Radiol*. Dec 2014;87(1044):20140451. doi:10.1259/bjr.20140451

9. Helbling R, Conficconi E, Wyttenbach M, et al. Acute Nonspecific Mesenteric Lymphadenitis: More Than "No Need for Surgery". *Biomed Res Int*. 2017;2017:9784565. doi:10.1155/2017/9784565

10. Bourgioti C, Chatoupis K, Moulopoulos LA. Current imaging strategies for the evaluation of uterine cervical cancer. *World J Radiol*. Apr 28 2016;8(4):342-54. doi:10.4329/wjr.v8.i4.342

11. NCCN Imaging Appropriate Use Criteria[™]. National Comprehensive Cancer Network (NCCN). Updated 2022. Accessed December 15, 2022.

https://www.nccn.org/professionals/imaging/default.aspx

12. Greco FA, Oien K, Erlander M, et al. Cancer of unknown primary: progress in the search for improved and rapid diagnosis leading toward superior patient outcomes. *Ann Oncol*. Feb 2012;23(2):298-304. doi:10.1093/annonc/mdr306

13. NCCN Clinical Practice Guidelines in Oncology (NCCN Guidelines(r)) Prostate Cancer NCCN Evidence Blocks (tm) Version 1.2023. National Comprehensive Cancer Network. Updated November 4, 2022. Accessed December 17, 2022.

https://www.nccn.org/professionals/physician_gls/pdf/prostate_blocks.pdf

14. Cartwright SL, Knudson MP. Diagnostic imaging of acute abdominal pain in adults. *Am Fam Physician*. Apr 1 2015;91(7):452-9.



15. American College of Radiology. ACR Appropriateness Criteria[®] Left Lower Quadrant Pain-Suspected Diverticulitis. American College of Radiology. Updated 2018. Accessed November 20, 2022. https://acsearch.acr.org/docs/69356/Narrative/

16. Linzay CD, Pandit S. Acute Diverticulitis. StatPearls Publishing

Updated August 8, 2022. Accessed November 20, 2022.

https://www.ncbi.nlm.nih.gov/books/NBK459316/

17. American College of Radiology. ACR Appropriateness Criteria® Right Lower Quadrant Pain. American College of Radiology. Updated 2022. Accessed November 20, 2022.

https://acsearch.acr.org/docs/69357/narrative/

18. Peery AF, Shaukat A, Strate LL. AGA Clinical Practice Update on Medical Management of Colonic Diverticulitis: Expert Review. *Gastroenterology*. Feb 2021;160(3):906-911.e1. doi:10.1053/j.gastro.2020.09.059

19. American College of Surgeons. Five things physicians and patients should question: Don't do computed tomography (CT) for the evaluation of suspected appendicitis in children until after ultrasound has been considered as an option. Choosing Wisely Initiative ABIM Foundation. Updated 2013. Accessed November 20, 2022. https://www.choosingwisely.org/clinician-lists/american-college-surgeons-computed-tomography-to-evaluate-appendicitis-in-children/

20. American Academy of Pediatrics. Five things physicians and patients should question: Avoid using computed tomography (CT scan) as the first-line imaging modality in the evaluation of suspected appendicitis in children. Choosing Wisely Initiative ABIM Foundation. Updated November 4, 2019. Accessed November 20, 2022. https://www.choosingwisely.org/clinician-lists/aap-sosu-avoid-ct-scan-as-first-line-imaging-in-suspected-appendicitis/

21. Baker RD. Acute abdominal pain. *Pediatrics in Review*. 2018;39(3):130-9.

22. Sanchez TR, Corwin MT, Davoodian A, Stein-Wexler R. Sonography of Abdominal Pain in Children: Appendicitis and Its Common Mimics. *J Ultrasound Med*. Mar 2016;35(3):627-35. doi:10.7863/ultra.15.04047

23. American College of Radiology. ACR Appropriateness Criteria[®] Suspected Appendicitis–Child. American College of Radiology. Updated 2018. Accessed November 20, 2022. https://acsearch.acr.org/docs/3105874/Narrative/

24. American College of Radiology. ACR Appropriateness Criteria® Acute Nonlocalized Abdominal Pain. American College of Radiology. Updated 2018. Accessed November 20, 2022.

https://acsearch.acr.org/docs/69467/Narrative/

25. Runowska M, Majewski D, Puszczewicz M. Retroperitoneal fibrosis - the state-of-the-art. *Reumatologia*. 2016;54(5):256-263. doi:10.5114/reum.2016.63667

26. Farias J, Davis R. Lesson 40: Evaluation and Management of Retroperitoneal Fibrosis. Series Lesson. Accessed February 9, 2023. https://auau.auanet.org/content/update-series-2016-lesson-40-evaluation-and-management-retroperitoneal-fibrosis

27. American College of Radiology. ACR Appropriateness Criteria[®] Acute Pancreatitis. American College of Radiology. Updated 2019. Accessed November 20, 2022.

https://acsearch.acr.org/docs/69468/Narrative/



28. Lichtenstein GR, Loftus EV, Isaacs KL, Regueiro MD, Gerson LB, Sands BE. ACG Clinical Guideline: Management of Crohn's Disease in Adults. *Am J Gastroenterol*. Apr 2018;113(4):481-517. doi:10.1038/ajg.2018.27

29. Siddiki HA, Fidler JL, Fletcher JG, et al. Prospective comparison of state-of-the-art MR enterography and CT enterography in small-bowel Crohn's disease. *AJR Am J Roentgenol*. Jul 2009;193(1):113-21. doi:10.2214/ajr.08.2027

 Rubin DT, Ananthakrishnan AN, Siegel CA, Sauer BG, Long MD. ACG Clinical Guideline: Ulcerative Colitis in Adults. *Am J Gastroenterol*. Mar 2019;114(3):384-413. doi:10.14309/ajg.0000000000000152
 Arif-Tiwari H, Taylor P, Kalb BT, Martin DR. Magnetic resonance enterography in inflammatory bowel disease. *Applied Radiology*. 2019;48(1):9-16.

American College of Radiology. ACR Appropriateness Criteria[®] Crohn Disease. American College of Radiology. Updated 2019. Accessed March 21, 2023. https://acsearch.acr.org/docs/69470/Narrative/
 He L, Sun Y, Hu X, Yao Q. Diagnostic performance of magnetic resonance enterography and

ultrasound in children with inflammatory bowel diseases: a diagnostic test accuracy meta-analysis. *Eur Radiol*. Feb 2022;32(2):1330-1341. doi:10.1007/s00330-021-08172-6

34. Davis R, Jones JS, Barocas DA, et al. Diagnosis, evaluation and follow-up of asymptomatic microhematuria (AMH) in adults: AUA guideline. *J Urol*. Dec 2012;188(6 Suppl):2473-81. doi:10.1016/j.juro.2012.09.078

35. Sharp VJ, Barnes KT, Erickson BA. Assessment of asymptomatic microscopic hematuria in adults. *Am Fam Physician*. Dec 1 2013;88(11):747-54.

36. American College of Radiology. ACR Appropriateness Criteria® Hematuria. American College of Radiology. Updated 2019. Accessed November 20, 2022.

https://acsearch.acr.org/docs/69490/Narrative/

37. Assimos D, Krambeck A, Miller NL, et al. Surgical Management of Stones: American Urological Association/Endourological Society Guideline, PART I. *J Urol*. Oct 2016;196(4):1153-60. doi:10.1016/j.juro.2016.05.090

38. Fulgham PF, Assimos DG, Pearle MS, Preminger GM. Clinical effectiveness protocols for imaging in the management of ureteral calculous disease: AUA technology assessment. *J Urol*. Apr 2013;189(4):1203-13. doi:10.1016/j.juro.2012.10.031

39. American College of Radiology. ACR Appropriateness Criteria[®] Acute Pyelonephritis American College of Radiology. Updated 2022. Accessed November 20, 2022.

https://acsearch.acr.org/docs/69489/Narrative/

40. Bonkat G, Bartoletti R, Bruyère F, et al. EAU Guidelines on Urological Infections. EAU Guidelines Office. Updated March 2022. Accessed February 9, 2023.

https://d56bochluxqnz.cloudfront.net/documents/full-guideline/EAU-Guidelines-on-Urological-Infections-2022.pdf

41. Anger J, Lee U, Ackerman AL, et al. Recurrent Uncomplicated Urinary Tract Infections in Women: AUA/CUA/SUFU Guideline (2019). American Urological Association (AUA). Updated 2019. Accessed November 20, 2022. https://www.auajournals.org/doi/10.1097/JU.000000000000296

42. Schaeffer AJ, Nicolle LE. CLINICAL PRACTICE. Urinary Tract Infections in Older Men. *N Engl J Med*. Feb 11 2016;374(6):562-71. doi:10.1056/NEJMcp1503950



43. Paulson EK, Thompson WM. Review of small-bowel obstruction: the diagnosis and when to worry. *Radiology*. May 2015;275(2):332-42. doi:10.1148/radiol.15131519

44. American College of Radiology. ACR Appropriateness Criteria[®] Suspected Small-Bowel Obstruction. American College of Radiology. Updated 2019. Accessed November 20, 2022.

https://acsearch.acr.org/docs/69476/Narrative/

45. Dhatt HS, Behr SC, Miracle A, Wang ZJ, Yeh BM. Radiological Evaluation of Bowel Ischemia. *Radiol Clin North Am*. Nov 2015;53(6):1241-54. doi:10.1016/j.rcl.2015.06.009

46. American College of Radiology. ACR Appropriateness Criteria[®] Imaging of Mesenteric Ischemia. American College of Radiology. Updated 2018. Accessed November 19, 2022.

https://acsearch.acr.org/docs/70909/Narrative/

47. Pasha SF, Leighton JA. Evidence-Based Guide on Capsule Endoscopy for Small Bowel Bleeding. *Gastroenterol Hepatol (N Y)*. Feb 2017;13(2):88-93.

48. Chaikof EL, Dalman RL, Eskandari MK, et al. The Society for Vascular Surgery practice guidelines on the care of patients with an abdominal aortic aneurysm. *J Vasc Surg*. Jan 2018;67(1):2-77.e2. doi:10.1016/j.jvs.2017.10.044

49. American College of Radiology. ACR Appropriateness Criteria[®] Major Blunt Trauma. American College of Radiology. Updated 2019. Accessed December 30, 2022.

https://acsearch.acr.org/docs/3102405/Narrative/

50. Halligan S, Parker SG, Plumb AA, Windsor ACJ. Imaging complex ventral hernias, their surgical repair, and their complications. *Eur Radiol*. Aug 2018;28(8):3560-3569. doi:10.1007/s00330-018-5328-z 51. American College of Radiology. ACR Appropriateness Criteria[®]Hernia. American College of Padiology.

Radiology. Updated New 2022. Accessed January 26, 2023.

https://acsearch.acr.org/docs/3158169/Narrative/

52. Gerull S, Medinger M, Heim D, Passweg J, Stern M. Evaluation of the Pretransplantation Workup before Allogeneic Transplantation. *Biology of Blood and Marrow Transplantation*. 2014/11/01/2014;20(11):1852-1856. doi:https://doi.org/10.1016/j.bbmt.2014.06.029

53. Kaste SC, Kaufman RA, Sunkara A, et al. Routine pre- and post-hematopoietic stem cell transplant computed tomography of the abdomen for detecting invasive fungal infection has limited value. *Biol Blood Marrow Transplant*. Jun 2015;21(6):1132-5. doi:10.1016/j.bbmt.2015.02.023

54. Cheson BD, Fisher RI, Barrington SF, et al. Recommendations for initial evaluation, staging, and response assessment of Hodgkin and non-Hodgkin lymphoma: the Lugano classification. *J Clin Oncol*. Sep 20 2014;32(27):3059-68. doi:10.1200/jco.2013.54.8800

55. Nicholson BD, Thompson MJ, Hobbs FDR, et al. Measured weight loss as a precursor to cancer diagnosis: retrospective cohort analysis of 43 302 primary care patients. *J Cachexia Sarcopenia Muscle*. Oct 2022;13(5):2492-2503. doi:10.1002/jcsm.13051

56. Wong CJ. Involuntary weight loss. *Med Clin North Am*. May 2014;98(3):625-43. doi:10.1016/j.mcna.2014.01.012

57. Gaddey HL, Holder K. Unintentional weight loss in older adults. *Am Fam Physician*. May 1 2014;89(9):718-22.

58. Gupta R, Evans AT. Approach to the patient with unintentional weight loss. *UpToDate https://www-uptodate-com*. 2018;



59. Ely JW, Osheroff JA, Chambliss ML, Ebell MH. Approach to leg edema of unclear etiology. *J Am Board Fam Med*. Mar-Apr 2006;19(2):148-60. doi:10.3122/jabfm.19.2.148

60. Gasparis AP, Kim PS, Dean SM, Khilnani NM, Labropoulos N. Diagnostic approach to lower limb edema. *Phlebology*. Oct 2020;35(9):650-655. doi:10.1177/0268355520938283

61. Ibrahim W, Al Safran Z, Hasan H, Zeid WA. Endovascular management of may-thurner syndrome. *Ann Vasc Dis*. 2012;5(2):217-21. doi:10.3400/avd.cr.12.00007

62. Wu WL, Tzeng WS, Wu RH, et al. Comprehensive MDCT evaluation of patients with suspected May-Thurner syndrome. *AJR Am J Roentgenol*. Nov 2012;199(5):W638-45. doi:10.2214/ajr.11.8040

63. Brown I, Finnigan NA. Fever of Unknown Origin. StatPearls Publishing. Updated August 22, 2022. Accessed November 19, 2022. https://www.ncbi.nlm.nih.gov/books/NBK532265/

64. Palandri F, Derenzini E, Ottaviani E, et al. Association of essential thrombocythemia and non-Hodgkin lymphoma: a single-centre experience. *Leuk Lymphoma*. Mar 2009;50(3):481-4. doi:10.1080/10428190802713521

65. Vannucchi AM, Masala G, Antonioli E, et al. Increased risk of lymphoid neoplasms in patients with Philadelphia chromosome-negative myeloproliferative neoplasms. *Cancer Epidemiol Biomarkers Prev.* Jul 2009;18(7):2068-73. doi:10.1158/1055-9965.Epi-09-0353

66. Rumi E, Passamonti F, Elena C, et al. Increased risk of lymphoid neoplasm in patients with myeloproliferative neoplasm: a study of 1,915 patients. *Haematologica*. Mar 2011;96(3):454-8. doi:10.3324/haematol.2010.033779

67. NCCN Clinical Practice Guidelines in Oncology (NCCN Guidelines[®]) Myeloproliferative Neoplasms. National Comprehensive Cancer Network. Updated August 11, 2022. Accessed January 27, 2023. https://www.nccn.org/professionals/physician_gls/pdf/mpn.pdf

Schlegel PN, Sigman M, Collura B, et al. Diagnosis and Treatment of Infertility in Men: AUA/ASRM Guideline Part I. *Journal of Urology*. 2021;205(1):36-43. doi:doi:10.1097/JU.0000000000001521
 Elmer DeWitt M, Greene DJ, Gill B, Nyame Y, Haywood S, Sabanegh E, Jr. Isolated Right Varicocele and Incidence of Associated Cancer. *Urology*. Jul 2018;117:82-85. doi:10.1016/j.urology.2018.03.047

70. NCCN Clinical Practice Guidelines in Oncology (NCCN Guidelines[®]) Gestational Trophoblastic Neoplasia. National Comprehensive Cancer Network. Updated December 20, 2022. Accessed February 13, 2023. https://www.nccn.org/professionals/physician_gls/pdf/gtn.pdf

71. Shah MH, Goldner WS, Benson AB, et al. Neuroendocrine and Adrenal Tumors, Version 2.2021, NCCN Clinical Practice Guidelines in Oncology. *Journal of the National Comprehensive Cancer Network*. 01 Jul. 2021 2021;19(7):839-868. doi:10.6004/jnccn.2021.0032

72. NCCN Clinical Practice Guidelines in Oncology (NCCN Guidelines[®]) Genetic/Familial High-Risk Assessment: Colorectal. National Comprehensive Cancer Network. Updated December 7, 2022. Accessed February 16, 2023.

https://www.nccn.org/professionals/physician_gls/pdf/genetics_colon.pdf

73. Moore CL, Carpenter CR, Heilbrun ME, et al. Imaging in Suspected Renal Colic: Systematic Review of the Literature and Multispecialty Consensus. *J Am Coll Radiol*. Sep 2019;16(9 Pt A):1132-1143. doi:10.1016/j.jacr.2019.04.004

74. American College of Radiology. ACR Appropriateness Criteria[®] Recurrent Lower Urinary Tract Infections in Females. American College of Radiology (ACR). Updated 2020. Accessed November 20, 2022. https://acsearch.acr.org/docs/69491/Narrative/



75. American College of Radiology. ACR Appropriateness Criteria® Abdominal Aortic Aneurysm: Interventional Planning and Follow-up. American College of Radiology. Updated 2017. Accessed December 28, 2022. https://acsearch.acr.org/docs/70548/Narrative/

76. American College of Radiology. ACR Appropriateness Criteria[®] Abdominal Aortic Aneurysm Followup (Without Repair). American College of Radiology. Updated 2018. Accessed November 20, 2022. https://acsearch.acr.org/docs/3102391/Narrative/

77. Isselbacher EM, Preventza O, III JHB, et al. 2022 ACC/AHA Guideline for the Diagnosis and Management of Aortic Disease. *Journal of the American College of Cardiology*. 2022;80(24):e223-e393. doi:doi:10.1016/j.jacc.2022.08.004

78. Hall C, Clarke L, Pal A, et al. A Review of the Role of Carcinoembryonic Antigen in Clinical Practice. *Ann Coloproctol*. Dec 2019;35(6):294-305. doi:10.3393/ac.2019.11.13

79. Zawada ET, Jr. Malnutrition in the elderly. Is it simply a matter of not eating enough? *Postgrad Med*. Jul 1996;100(1):207-8, 211-4, 220-2 passim. doi:10.3810/pgm.1996.07.17

80. Ritchie C, Yukawa M. Geriatric nutrition: Nutritional issues in older adults. In: Schmader KE, Seres, D., Givens, J., ed. *UpToDate*. 2023.

81. Gaitini D, Beck-Razi N, Mor-Yosef D, et al. Diagnosing acute appendicitis in adults: accuracy of color Doppler sonography and MDCT compared with surgery and clinical follow-up. *AJR Am J Roentgenol*. May 2008;190(5):1300-6. doi:10.2214/ajr.07.2955

82. Keyzer C, Zalcman M, De Maertelaer V, et al. Comparison of US and unenhanced multi-detector row CT in patients suspected of having acute appendicitis. *Radiology*. Aug 2005;236(2):527-34. doi:10.1148/radiol.2362040984

83. Cappello M, Morreale GC. The Role of Laboratory Tests in Crohn's Disease. *Clin Med Insights Gastroenterol*. 2016;9:51-62. doi:10.4137/CGast.S38203

84. Robinson A, Light D, Kasim A, Nice C. A systematic review and meta-analysis of the role of radiology in the diagnosis of occult inguinal hernia. *Surg Endosc*. Jan 2013;27(1):11-8. doi:10.1007/s00464-012-2412-3

85. Miller J, Cho J, Michael MJ, Saouaf R, Towfigh S. Role of imaging in the diagnosis of occult hernias. *JAMA Surg*. Oct 2014;149(10):1077-80. doi:10.1001/jamasurg.2014.484



POLICY HISTORY

Date	Summary
March 2023	 Prostate cancer: updated guidance based on new NCCN criteria IBD: clarified indications Pancreas: specified guidance on pancreatitis Pyelonephritis: clarified risk factors and indications Aneurysm: specified guidance on initial imaging and screening intervals with emphasis on requiring ultrasound on initial imaging and indications for advanced imaging, specified guidance on post-repair imaging Hernia: clarified hernia types and indicated studies Transplant: added section Other: specified guidance for weight loss, paraneoplastic syndrome, edema; added indications for thrombocytopenia, gestational trophoblastic disease, cancer predisposition syndromes General Information moved to beginning of guideline with added statement on clinical indications not addressed in this guideline Added statement regarding further evaluation of indeterminate findings on prior imaging Aligned sections across body imaging guidelines
March 2022	 Moved "New evidence of an unknown primary" from Evaluation of suspicious or known mass section to Initial staging of known cancer. Clarified suspected diverticulitis Added immunocompromised patients to suspected diverticulitis Added "OR when peritoneal signs are present (guarding, rebound) or other red flags" to suspected appendicitis in a child Clarified note regarding MRE for patients under 35 years of age Removed "For CT Enterography (CTE) if a CT scan is inconclusive" from section on Suspected IBD Clarified evaluation of hematuria Clarified concern for lymphoma/malignancy with B symptoms and removed if CXR, labs, and Abd/Pelvis US have been completed



Reviewed / Approved by NIA Clinical Guideline Committee

Disclaimer: National Imaging Associates, Inc. (NIA) authorization policies do not constitute medical advice and are not intended to govern or otherwise influence the practice of medicine. These policies are not meant to supplant your normal procedures, evaluation, diagnosis, treatment and/or care plans for your patients. Your professional judgement must be exercised and followed in all respects with regard to the treatment and care of your patients. These policies apply to all Evolent Health LLC subsidiaries including, but not limited to, National Imaging Associates ("NIA"). The policies constitute only the reimbursement and coverage guidelines of NIA. Coverage for services varies for individual members in accordance with the terms and conditions of applicable Certificates of Coverage, Summary Plan Descriptions, or contracts with governing regulatory agencies. NIA reserves the right to review and update the guidelines at its sole discretion. Notice of such changes, if necessary, shall be provided in accordance with the terms and conditions of provider agreements and any applicable laws or regulations.





*National Imaging Associates, Inc.			
Clinical guidelines	Original Date: September 1997		
ABDOMEN MRI			
MRCP (Magnetic Resonance			
Cholangiopancreatography)			
MRE (Magnetic Resonance Enterography)			
MRU (Magnetic Resonance Urography)			
CPT Codes: 74181, 74182, 74183, S8037, +0698T	Last Revised Date: May 2023		
Guideline Number: NIA_CG_031	Implementation Date: January 2024		

GENERAL INFORMATION

- It is an expectation that all patients receive care/services from a licensed clinician. All appropriate supporting documentation, including recent pertinent office visit notes, laboratory data, and results of any special testing must be provided. If applicable: All prior relevant imaging results and the reason that alternative imaging cannot be performed must be included in the documentation submitted.
- Where a specific clinical indication is not directly addressed in this guideline, medical necessity determination will be made based on widely accepted standard of care criteria. These criteria are supported by evidence-based or peer-reviewed sources such as medical literature, societal guidelines and state/national recommendations.

IMPORTANT NOTE: A single authorization for CPT codes 74181, 74182, 74183, S8037 covers imaging of the biliary tree and its attached organs, i.e., the liver, gallbladder (GB), and pancreas. These same codes also cover MRI abdomen, Magnetic Resonance Enterography (MRE), and Magnetic Resonance Urography (MRU). Multiple authorizations are not typically required. When both Magnetic Resonance Cholangiopancreatography (MRCP) and MRI abdomen are requested, documentation requires a medical reason clearly indicating why both are needed, i.e., that meets guidelines for imaging of bowel, kidneys, or areas other than liver, pancreas, GB, and biliary tree as well.

Note: There are no MRI Abdomen/Pelvis combo (comparable to a CT Abdomen/Pelvis) such that if imaging of both the abdomen and pelvis are indicated, two separate exams (and authorization) are required (i.e., MRI Abdomen and MRI Pelvis)

INDICATIONS FOR ABDOMEN MRI

Evaluation of masses seen on ultrasound or CT for further evaluation of indeterminate or questionable findings:

*National Imaging Associates, Inc. (NIA) is a subsidiary of Evolent Health LLC. © 1997-2024 National Imaging Associates, Inc., All Rights Reserved.

- Initial imaging (see organ specific guidance below)
- One follow-up exam to ensure no suspicious change has occurred in a tumor in the pelvis. No further surveillance MR unless tumor(s) is/are specified as highly suspicious, or change was found on exam or last follow-up imaging.¹
- For abnormal incidental pelvic lymph nodes when follow-up is recommended based on prior imaging (initial 3-month follow-up)²

Initial staging of known cancer

Follow-up of known cancer^{3, 4}:

- In a patient undergoing active treatment within the past year or as per surveillance imaging guidance for that cancer
- With suspected abdominal metastasis based on a sign, symptom, (e.g., anorexia, early satiety, intestinal obstruction, night sweats, pelvic pain, weight loss, vaginal bleeding) or an abnormal lab value (alpha-fetoprotein, CEA, CA 19-9, p53 mutation)

For evaluation of an organ or abnormality seen on previous imaging

ADRENAL

- Indeterminate adrenal lesion seen on prior imaging
- For further evaluation of suspected adrenal tumors and/or endocrine disorders when there is clinical and laboratory evidence to suggest an adrenal source; see <u>Background</u> for specific laboratory testing that is needed based on suspected diagnosis
- Adrenal mass < 4 cm incidentally discovered with benign characteristics, one follow-up at 6 months then annually x 2 years (no further imaging if stable, see <u>Background</u> for details)
- If adrenal mass ≥ 4 cm and no diagnosis of cancer, can approve for either pre-operative planning **OR** if surgery is not done, can repeat imaging in 6-12 months
- Multiple Endocrine Neoplasia type 1 (MEN1) every 1-3 years (chest CT or MRI also approvable for this syndrome at same interval) ^{5, 6}
- Von Hippel Lindau (VHL) at least every other year starting at age 16, can also approve pelvis MRI (abdomen and pelvis ultrasound starting at age 8)⁷
- Hereditary Paraganglioma syndromes every 2-3 years **IF** whole body MRI (unlisted MRI CPT 76498) not available (WB MRI is the preferred study; if unable to do whole body MRI may approve abdomen MRI, pelvis MRI, skull base and neck MRI and chest CT. SDHB mutation may start at age 6, all other SDHx start at age 10.

LIVER

• Indeterminate liver lesion seen on prior imaging^{8, 9}



- For evaluation of rising AFP (requires a ≥7 ng/mL increased in AFP per month) in patients at high risk for HCC (known cirrhosis and/or chronic hepatitis B¹⁰, see <u>Background</u> for additional risk categories)
- For screening in patients at high risk for HCC (see above) every 6 months when prior ultrasound is insufficient to evaluate the liver due to steatosis/fatty liver or nodular liver
 - The finding of steatosis/fatty liver and/or nodular liver alone on an ultrasound report is insufficient for approval; the report must specify that those findings prevent adequate visualization of the liver by ultrasound
- For jaundice or abnormal liver function tests after equivocal or abnormal ultrasound¹¹
- For surveillance of HCC (MRI or CT) in patients who have received liver-directed therapy, surgical resection, medical treatment, or transplant at one-month post treatment and then every 3 months for up to two years, then every 6 months^{11, 12}
- For follow-up of suspected adenoma every 6-12 months
- For surveillance of patients with primary sclerosing cholangitis (also CA 19-9), every 6-12 months after the age of 20 (MRI and MRCP preferred over CT)¹³
- For follow-up of focal nodular hyperplasia (FNH), repeat imaging in 6-12 months to ensure stability. Additional imaging beyond that is needed only if atypical features or diagnosis is still in question¹⁴.
- For annual elastography in chronic liver disease to stage hepatic fibrosis when transient elastography with ultrasound is insufficient
- In patients with Beckwith-Wiedemann syndrome and abnormal ultrasound or rising AFP¹⁵
- For evaluation of known liver metastases (Dedicated liver MRI with Eovist is not considered overlapping to a PET if there are known metastases in the liver (see <u>Background</u>))
- For evaluation and monitoring of Gaucher Disease at initial diagnosis and every 12 to 24 months¹⁶

Evaluation of iron overload in the following settings

- Initial evaluation of liver iron in Hemochromatosis diagnosed in lieu of liver biopsy¹⁷
- Annual evaluation for high-risk patients: transfusion-dependent thalassemia major, sickle cell disease, Gaucher Disease, and other congenital anemias¹⁸ when ultrasound is insufficient

PANCREAS

- Pancreatic cyst on initial imaging, approve for initial characterization of lesion
- Follow-up imaging for pancreatic cyst as below¹⁹
 - For incidental and asymptomatic cysts <1.5 mm, **AND**:
 - Age < 65, image annually x 5 years, then every 2 years if stable
 - Age 65-79, imaging every 2 years x 5, then stop if stable
 - For cysts 1.5-1.9 cm with main pancreatic duct communication (MPD), image annually x
 5 years, then every 2 years x 2, stop if stable at year 9.



- For cysts 2.0-2.5 cm with MPD communication, image every 6 months x 4, then annually x 2, then every 2 years x 3, stop if stable at year 10.
- For cysts 1.5-2.5 cm with **NO MPD** communication (or cannot be determined), image every 6 mos. x 4, then annually x 2 then every 2 years x 3, stop if stable at year 10.
- For cysts > 2.5 cm on surveillance (i.e., intervention has not been chosen), image every 6 mos. x 4, then annually x 2 years, then every 2 years x 3. Stop if stable at year 10.
- Patients > 80 years of age at presentation are imaged less frequently: image every 2 years x 2, stop if stable at year 4 (intervals are the same regardless of size if surveillance chosen)
- GROWTH or suspicious change on follow-up imaging scan may warrant more frequent surveillance
- For localization of a functional pancreatic tumor, see <u>Background</u> (endocrine) once diagnosis is confirmed (or highly suspected)
- Annual surveillance for individuals determined to have an increased lifetime risk of developing pancreatic cancer based on the following:
 - SKT11 variant (including Peutz-Jeghers): starting at age 30 (or 10 years younger than the earliest pancreatic cancer diagnosis in the family, whichever is earlier)
 - CDKN2A variant: starting at age 40 (or 10 years younger than the earliest pancreatic cancer diagnosis in the family, whichever is earlier)
 - Other variants and based on family history as detailed below: Starting at age 50 (or 10 years younger than the earliest pancreatic cancer diagnosis in the family, whichever is earlier) for the following:
 - ≥ 1 first- or second-degree relative with history of pancreatic cancer from the same side of the family as the identified variant AND known mutation in other pancreatic susceptibility genes (ATM, BRCA1, BRCA2, MLH1 (Lynch), MSH2, MSH6, EPCAM, PALB2, TP53)
 - ≥ 2 first-degree relatives with a history of pancreatic cancer from the same side of the family
 - ≥ 3 first- and/or second-degree relatives with a history of pancreatic cancer from the same side of the family
 - Hereditary Pancreatitis (such as PRSS1 variant) starting 20 years after onset of pancreatitis, or at age 40 years, whichever is earlier^{6, 20-22}
 - Multiple Endocrine Neoplasia type 1 (MEN1) (to screen for PanNET (neuroendocrine tumor) every 1-3 years (chest CT or MRI also approvable for this syndrome at same interval)

RENAL

- For an indeterminate renal mass on other imaging²³
- Active surveillance for indeterminate cystic renal mass, not a simple renal cyst²⁴ (See <u>Bosniak</u> <u>criteria</u> in Background section).

Page **4** of **22**

Abdomen MRI_MRCP (Magnetic Resonance Cholangiopancreatography) MRE (Magnetic Resonance Enterography) MRU (Magnetic Resonance Urography)



*National Imaging Associates, Inc. (NIA) is a subsidiary of Evolent Health LLC. © 1997-2024 National Imaging Associates, Inc., All Rights Reserved.

- Follow-up for solid renal masses under 3 cm at 6 and 12 months, then annually^{25, 26}
- Surveillance for known angiomyolipoma (AML): annually if known tuberous sclerosis (TSC) or AML size is > 4 cm; every 2 years if AML size is 3-4 cm²⁷⁻²⁹ (if AML < 3 cm, CT or MRI not needed unless pt has TSC)
- For surveillance of patients with the following known genetic mutations at the following intervals (MRI preferred due to lifetime radiation risk, CT can be approved if needed for surgical planning or CI to MRI):
 - BAP1-TPDS (BAP-1 tumor predisposition syndrome) every 2 years starting at age 30
 - BHDS (Birt-Hogg-Dube) every 3 years starting at age 20
 - o HLRCC (hereditary leiomyomatosis and renal cell cancer) annually starting at age 8
 - HPRC (hereditary papillary renal carcinoma) every 1-2 years starting at age 30
 - PGL/PCC (hereditary paraganglioma/pheochromocytoma) every 4-6 years starting at age 12
 - TSC (tuberous sclerosis complex) without known AML every 3-5 years starting at age 12
 - TSC + known AML annually
- VHL (Von Hippel Lindau) every 2 years starting at age 15³⁰
- MRU (may also approve MR pelvis for MR urography) when ultrasound is inconclusive, and CT (CTU) cannot be done or is inconclusive and MRI is recommended
- Polycystic Kidney Disease
 - Total kidney volume (TKV) is an important measure for assessing disease progression as it can determine prognosis through its ability to predict decline in renal function
 - Abdomen MRI is approvable prior to treatment (an ultrasound is not required prior to MR)
 - If MR is contraindicated or cannot be performed, Abdomen CT is approvable

SPLEEN

- Incidental findings of the spleen on ultrasound or CT that are indeterminate³¹
- For evaluation and monitoring of Gaucher Disease at initial diagnosis and every 12 to 24 months¹⁶

Suspected Hernia

- Occult, spigelian, incisional or epigastric hernia when physical exam and prior imaging (ultrasound **AND** CT) is non-diagnostic or equivocal³²⁻³⁵ and limited to the abdomen
- Suspected incarceration or strangulation based on physical exam (guarding, rebound) or prior imaging (CT preferred)³⁶

For evaluation of suspected infection or inflammatory disease when a contraindication to CT has been provided (includes MR urography (MRU) which includes Pelvis MRI when indicated)^{8, 37-39}

- Persistent abdominal pain not explained by previous imaging/procedure
- Any known infection that is clinically suspected to have created an abscess in the abdomen

Page **5** of **22**

Abdomen MRI_MRCP (Magnetic Resonance Cholangiopancreatography) MRE (Magnetic Resonance Enterography) MRU (Magnetic Resonance Urography)



- Abnormal fluid collection limited to the abdomen seen on prior imaging that needs follow-up evaluation
- Suspected peritonitis (would typically need to include MRI Pelvis) when abdominal pain and tenderness to palpation are present, and **at LEAST one** of the following:
 - Rebound, guarding or rigid abdomen, OR
 - Severe tenderness to palpation over the entire abdomen
- Complications of diverticulitis (diagnosed either clinically or by imaging) with severe abdominal pain or severe tenderness or mass, not responding to antibiotic treatment)⁴⁰

For evaluation of Inflammatory Bowel Disease (IBD) such as Crohn's or Ulcerative Colitis (includes MR enterography and can also approve Pelvis MRI/MRE)^{12, 41-45}

- For suspected inflammatory bowel disease after complete work up including physical exam, labs, and recent colonoscopy
- Known inflammatory bowel disease with recurrence or worsening signs/symptoms requiring reevaluation or for monitoring therapy

Other indications for abdominal MRI (and pelvis where appropriate)

- For history of fistula in the abdomen that requires re-evaluation or is suspected to have recurred
- Prior to liver transplantation (MRCP also approvable), may repeat studies immediately prior to transplantation with known HCC, PSC, or cholangiocarcinoma
- Prior to solid organ transplantation

Other indications for abdominal MRI (and pelvis where appropriate) when CT is inconclusive or cannot be completed

- Persistent abdominal/pelvic pain not explained by previous imaging
- To locate a pheochromocytoma once there is clear biochemical evidence (See <u>Background</u>)
- For any B symptoms of fevers more than 101° F, drenching night sweats, or unexplained weight loss of more than 10% of body weight over 6 months with documented concern for lymphoma/malignancy when CT is inconclusive or cannot be completed (can also approve pelvis MRI, when appropriate)
- Clinically significant unintentional weight loss i.e., ≥5% of body weight in less than 12 months (or ≥2% in one month), with signs or symptoms suggestive of an abdominal cause (see <u>Background</u>)
- Ongoing unexplained clinically significant weight loss i.e., ≥5% of body weight in less than 12 months (or ≥ 2% in one month)⁴⁶⁻⁴⁸ after initial workup (see <u>Background</u>) has been completed, no cause identified, and second visit documenting further decline in weight⁴⁹
- For fever of unknown origin (temperature of ≥ 101 degrees for a minimum of 3 weeks) after standard diagnostic tests are negative (see <u>Background</u>)⁵⁰



- For suspected or known retroperitoneal fibrosis after complete workup and ultrasound to determine extent of disease⁵¹
- For suspected paraneoplastic syndrome (including dermatomyositis) with high suspicion of abdominal malignancy and appropriate workup has been done (see <u>Background</u> for details)
- Prior to Bone Marrow Transplant (BMT) (along with CT Chest⁵², CT Sinus and Brain MRI)⁵³). Alternatively, PET might be sufficient to evaluate the abdomen and pelvis if indicated based on that malignancy (see PET Guideline)For diffuse, unexplained lower extremity edema with negative or inconclusive ultrasound⁵⁴
- For suspected May-Thurner syndrome (CTV/MRV preferred)^{55, 56}
- For further evaluation of a new onset or non-reducible varicocele⁵⁷

Other Indications

Further evaluation of indeterminate findings on prior imaging (unless follow up is otherwise specified within the guideline):

- For initial evaluation of an inconclusive finding on a prior imaging report that requires further clarification
- One follow-up exam of a prior indeterminate MR/CT finding to ensure no suspicious interval change has occurred. (No further surveillance unless specified as highly suspicious or change was found on last follow-up exam)

Indication for combination studies for the initial pre-therapy staging of cancer, OR active monitoring for recurrence as clinically indicated OR evaluation of suspected metastases

• ≤ 5 concurrent studies to include CT or MRI of any of the following areas as appropriate depending on the cancer: Neck, Abdomen, Pelvis, Chest, Brain, Cervical Spine, Thoracic Spine, or Lumbar Spine

INDICATIONS FOR MRCP58-60

- To confirm choledocholithiasis in patients in the acute setting after ultrasound has been completed⁶⁰⁻⁶²
- Suspected acute pancreatitis with atypical signs and symptoms, including equivocal amylase and lipase and diagnosis other than pancreatitis may be possible. (MRCP and CT/MRI may be ordered simultaneously in this setting and may be approved)^{60, 63}
- Pancreatitis by history (greater than 4 weeks), (including pancreatic pseudocyst) with continued abdominal pain suspicious for worsening, or re-exacerbation. (MRCP and CT/MRI may be ordered simultaneously in this setting and may be approved)^{60, 63}
- Evaluation of suspected congenital anomaly of the pancreaticobiliary tract, e.g., aberrant ducts, pancreas divisum or related complications⁶⁴
- For confirmation of choledochal cyst after ultrasound has been done⁶⁵
- For long-term postoperative surveillance for patients with history of choledochal cyst



- For post-surgical biliary anatomy and complications when ERCP is not possible or contraindicated
- For the assessment of benign or malignant biliary strictures
- Evaluation of persistent symptoms when abnormalities are identified on other imaging (e.g., ultrasound, CT, or MRI)
- Evaluation of abnormality related to the pancreatic or biliary tree based on symptoms or laboratory findings and initial imaging has been performed or is contraindicated (e.g., renal failure prevents contrast CT or body habitus limits US)
- Evaluation of pancreatobiliary disease in pregnant patients after ultrasound has been done
- Prior to liver transplantation (Abdomen MRI or Abdomen CT also approvable), may repeat studies immediately prior to transplantation with known HCC, PSC, or cholangiocarcinoma

INDICATIONS RELEVANT TO ABDOMEN MRI OR MRCP

Pre-operative evaluation

• For abdominal surgery or procedure

Post-operative/procedural evaluation

- Follow-up of known or suspected post-operative complication involving only the abdomen
- A follow-up study to help evaluate a patient's progress after treatment, procedure, intervention, or surgery. Documentation requires a medical reason that clearly indicates why additional imaging is needed

If both Abdomen and Pelvis MRI are indicated and the Pelvis MRI has already been approved, then the Abdomen MRI may be approved.

BACKGROUND

Abdominal Magnetic Resonance Imaging (MRI) is a proven and useful tool for the diagnosis, evaluation, assessment of severity, and follow-up of diseases of the abdomen and avoids exposing the patient to ionizing radiation. MRI may be the best imaging procedure for patients with allergy to radiographic contrast material or renal failure. It may also be the procedure of choice for suspected lesions that require a technique to detect subtle soft tissue contrast and provide a three-dimensional depiction of a lesion. Abdominal MRI studies are usually targeted for further evaluation of indeterminate or questionable findings, identified on more standard imaging exams such as ultrasound (US) and CT.

Magnetic Resonance Enterography is an excellent study for assessing submucosal pathology in inflammatory bowel disease. It generates highly reproducible images of the large and small bowel with



*National Imaging Associates, Inc. (NIA) is a subsidiary of Evolent Health LLC. © 1997-2024 National Imaging Associates, Inc., All Rights Reserved. excellent sensitivity and specificity. It can determine the presence and extent of transmural inflammation, fibrotic disease, and other intra-abdominal complications. It is also useful in assessment of bowel obstruction, abscess formation, tethering and fistula and is less dependent on bowel distention than CT enterography.¹² MRE is similar overall to CTE and useful (reduce radiation burden) when multiple studies are likely.⁴²

Magnetic Resonance Cholangiopancreatography (MRCP) is a non-invasive radiologic technique for imaging the biliary and pancreatic ducts in the clinical setting of cholestatic liver function tests, right upper quadrant pain, recurrent pancreatitis, and assessing postoperative complications. MRCP is reliable for the diagnosis of pancreatic ductal abnormalities, e.g., pancreas divisum. It is also used to diagnose bile duct stones and assess the level of biliary obstruction. MRCP is especially useful as an alternative to ERCP (Endoscopic retrograde cholangiopancreatography), when a noninvasive exam is desired or when there is a very small likelihood that the patient will need therapeutic intervention afforded by ERCP. MRCP is unwarranted in patients with known pathology requiring ERCP-mediated intervention. Due to the variable accuracy of ultrasound in detecting choledocholithiasis, preoperative MRCP prior to cholecystectomy has been advocated particularly in the setting of acute cholecystitis, near normal common bile duct diameter (where ultrasound is less accurate) and elevated liver functions, especially alanine amino transaminase (ALT).⁶⁶ Secretin-enhanced MR Cholangiopancreatography has been recently developed to improve the diagnostic quality of MRCP images.⁶⁷

In diagnosing acute pancreatitis, MRI and MRCP are not as practical as CT. The latter can be performed more quickly and provide better images due to less motion artifact (if patient cannot cooperate with instructions for MRI) in acutely ill patients.⁶⁰ In selected patients, however, such as those who cannot receive iodinated contrast for CT, MRI/MRCP may be considered or used in a complementary fashion to CT. Complications of chronic pancreatitis using MRCP are well-imaged in cooperative patients.

Cross-sectional imaging (liver ultrasound with Doppler, CT, or MRI) should be completed no more than a month prior to the transjugular intrahepatic portosystemic shunt (TIPS) to assess for vascular patency and look for hepatic masses or other problems that could complicate the procedure.

Post procedure, an ultrasound of the liver is performed a day after to assess shunt patency. Hepatic encephalopathy (HE) is the most common complication and usually occurs 2-3 weeks after insertion of TIPS. Unique complications may include intravascular hemolysis and infection of the shunt. Other complications, which may require cross-sectional imaging, can include capsule puncture, intraperitoneal bleed, hepatic infarction, fistula, hematobilia, thrombosis of stent, occlusion, or stent migration.

Follow-up and maintenance imaging, if complications are suspected, include Doppler ultrasound to assess shunt velocity. If asymptomatic, a sonogram is performed at 4 weeks post placement, then



*National Imaging Associates, Inc. (NIA) is a subsidiary of Evolent Health LLC. © 1997-2024 National Imaging Associates, Inc., All Rights Reserved. every 6 months to a year. The gold standard for shunt patency is portal venography, usually reserved if concern for shunt occlusion.

OVERVIEW

MRI of the liver – The liver is a common site of metastatic spread. Patients with a history of known or suspected malignancy, especially tumors from the colon, lung, pancreas, and stomach, are at risk for developing hepatocellular carcinoma. Patients with chronic liver disease are also at risk for developing liver cancer and undergo periodic liver screening for focal liver lesion detection, usually with ultrasonography (US). Liver-specific contrast agents (gadobenate dimeglumine (Gd-BOPTA, MultiHance) and gadoxetate disodium (Eovist) are taken up by functionally intact hepatocytes, allowing increased visualization of both tumors and liver metastases. As metastatic liver lesions do not take up these contrast agents, a dedicated liver MRI can help identify tumors as it allows more contrast differentiation between the tumor and normal liver tissue. In patients undergoing PET scans for active malignancies and there are either known liver metastases in need of restaging **OR** indeterminate liver lesions on other imaging (such as PET or CT), a dedicated liver MRI is considered complimentary **NOT** overlapping and can be approved in addition to PET if the patient otherwise meets criteria for PET approval (see PET Guideline for further guidance).

Screening for Hepatocellular carcinoma (HCC) – AASLD (American Association for the Study of Liver Diseases) recommends screening for HCC with ultrasound every 6 months for patients with hepatitis C and B.³⁷ Advanced imaging is recommended when the AFP is rising, regardless of ultrasound results. The main risk factors for HCC are cirrhosis and Hepatitis B. Additional populations for which there is a benefit to surveillance for HCC include: Asian males Hepatitis B carriers \geq 40 y, Asian female Hepatitis B carriers \geq 50 y, Hepatitis B carriers with + family history of HCC and African and/or North American blacks with hepatitis B.^{10, 68}

MRI or MRCP for surveillance of cholangiocarcinoma in patients with PSC, other risk factors –

Cholangiocarcinoma, a cancer with an increase in incidence globally, is very aggressive with 95% of patients dying within 5 years. Because of the superior sensitivity of MRI compared with ultrasound to detect cholangiocarcinoma, it is preferred for imaging surveillance. In a large study of PSC patients, regular surveillance was associated with a higher 5-year survival.¹³

The strongest risk factors for both intrahepatic (iCCA) and extrahepatic (eCCA) cholangiocarcinoma are choledochal cysts; cirrhosis is a stronger risk factor for iCCA (i.e., iCCA>eCCA); and choledocholithiasis is a stronger risk factor for eCCA (i.e., eCCA>iCCA).⁶⁹

Adrenal incidentaloma – Adrenal masses detected on imaging for another reason (i.e., incidental finding) are becoming increasingly common. If there is no prior personal history of malignancy and no features concerning for malignancy on imaging, these patients should undergo hormonal (functional) evaluation and periodic imaging. If the mass is < 4 cm on imaging and has benign characteristic (homogenous, regular borders, HU < 10) a hormonal evaluation should be done. If that evaluation is negative, adrenal protocol/follow-up imaging can be performed at 6 months then annually for 1-2

Page **10** of **22**

Abdomen MRI_MRCP (Magnetic Resonance Cholangiopancreatography) MRE (Magnetic Resonance Enterography) MRU (Magnetic Resonance Urography)



years.⁷⁰ Repeat functional studies are recommended annually (or sooner if symptoms) for 5 years. If the mass exhibits growth or becomes hormonally active, then surgery is recommended.^{71, 72} Additional imaging beyond 2 years is reasonable if there has been growth and the mass is not resected; if stable, no further imaging is warranted unless the annual hormonal evaluation is positive. Masses \geq 4cm generally are resected after hormonal evaluation is completed, additional imaging can be approved when needed for further characterization for surgical planning. If the decision is made not to resect the mass, then FU imaging in 6-12 months is reasonable.

Biochemically active tumors (adrenal and neuroendocrine): Laboratory evaluation prior to imaging -When neuroendocrine and hormonally active tumors are suspected, the required laboratory evaluation prior to advanced imaging is dependent on the tumor type that is suspected. The following list describes suspected syndrome/tumor and typical laboratory evaluation in parenthesis:

GI Carcinoid (24-hour urine or plasma 5-HIAA), Lung/Thymus Carcinoid (24-hour urine or plasma 5-HIAA **AND** one of the following: overnight dexamethasone suppression test, 2-3 midnight salivary cortisols, 24-hour urinary free cortisol), PPoma (serum pancreatic polypeptide), Insulinoma (serum insulin, pro-insulin and C-peptide all drawn during a period of hypoglycemia (i.e. 72 hour fast)), VIPoma (serum VIP), glucagonoma (serum glucagon), gastrinoma (serum gastrin), somatostatinoma (serum somatostatin), pheochromocytoma/paraganglioma (plasma free or 24-hour urine fractionated metanephrines and normetanephrines +/- serum or urine catecholamines), pituitary tumor (serum IGF-1, prolactin, LH/FSH, alpha subunits, TSH and **ONE** of the following: overnight dexamethasone suppression test, 2-3 midnight salivary cortisols, 24-hour urinary free cortisol), primary hyperaldosteronism (suppressed renin/renin activity in association with elevated plasma aldosterone (>10 ng/dL) and confirmatory testing if positive), adrenocortical carcinoma (testosterone, DHEA-S **AND** complete evaluation for hypercortisolemia or primary aldosteronism)⁷²

If Cushing's (hypercortisolemia) is suspected, typical labs include a plasma ACTH **AND** one or more of the following: overnight dexamethasone suppression test, 2-3 midnight salivary cortisols, **OR** 24-hour urinary free cortisol. The results of the suppression test then indicate whether brain imaging is needed (pituitary source) **OR** chest and abdominal imaging is needed (CXR + Adrenal CT/MRI). ACTH > 20 after suppression > 20 is suggestive of Cushing's Disease and Pituitary MRI +/- CXR is indicated. ACTH after suppression < 5 is suggestive of Cushing's Syndrome and CXR + Adrenal CT/MRI is indicated⁷³. If indeterminate, a CRH or desmopressin test is then done. If there is no ACTH suppression with CRH/desmopressin, then adrenal imaging is indicated.⁷⁴

Genetic syndromes and adrenal tumors – Adrenal cortical carcinoma (ACC) diagnosed during childhood is known to be commonly associated with hereditary syndromes, including Beckwith-Wiedemann (BWS) and Li-Fraumeni syndrome (LFS). In adults, ACC may be associated with Multiple Endocrine Neoplasia 1 (MEN1), familial adenomatous polyposis coli and neurofibromatosis type 1 (NF1); however, there are currently no surveillance imaging recommendations.⁷⁵



*National Imaging Associates, Inc. (NIA) is a subsidiary of Evolent Health LLC. © 1997-2024 National Imaging Associates, Inc., All Rights Reserved. **High risk characteristics** for mucinous pancreatic cysts include all of the following: Symptoms, Jaundice secondary to the cyst, acute pancreatitis secondary to the cyst, elevated serum CA 19-9 and no benign cause present, an enhancing mural nodule or solid component within the cyst or pancreas, main pancreatic duct of > 5mm, change in duct caliber with upstream atrophy, size over 3 cm, high grade dysplasia or cancer on cytology. These patients should undergo EUS + -FNA or be referred to a multidisciplinary group for further recommendations.⁷⁶

MRI and elevated Liver Function Tests – For elevated bilirubin or serum transaminases with or without bilirubin elevation, US is the initial recommended test to assess for duct dilatation which might lead to ERCP or MRCP, vs other causes which might necessitate further lab testing or liver biopsy.⁷⁷

MRI of the kidney – MRI in renal imaging has been used to differentiate benign lesions versus malignant lesions in patients unable to undergo CT scanning with contrast media or in cases where the CT findings were questionable. <u>Initial evaluation of renal lesions is often undertaken with ultrasound.</u> MRI can have additional diagnostic value in the evaluation of lesions with minimal amounts of fat or with intracellular fat. MRI may have a higher accuracy than CT in the evaluation of early lymph node spread. Although MRI of the kidney has not yet found broad clinical application, it may have an increasing role in the management of patients with renal disease.

Recommendations for follow up of a complex cystic renal mass are made using Bosniak criteria⁷⁸:

- o Bosniak I (water density 0-20 HU); no further follow-up
- Bosniak II (one or a few thin septations, small or fine calcifications, hyperdense cysts up to 3 cm); no further follow-up
- Bosniak IIF felt to be benign but too complex to be diagnosed with certainty; image at 6 and 12 months, then annually for 5 years if no progression
- Bosniak III thick-walled cystic lesions with wall or septal enhancement; resection favored vs conservative management and RFA in select cases²⁴
- Bosniak IV malignant cystic renal mass with enhancing soft tissue components; resection favored; malignant until proven otherwise

MRI of the spleen – Among some radiologists, the spleen is considered a 'forgotten organ' although it is included and demonstrated on every abdominal CT and MRI. Malignant tumors of the spleen are rare; malignant lymphomas are the most common and are usually a manifestation of generalized lymphoma. Splenic metastases are predominantly hypointense on T1-weighted images and hyperintense on T2-weighted images, and MRI is used for the detection of necrotic or hemorrhagic metastases.

MRI for the evaluation of vascular abnormalities such as renal artery stenosis and celiac/superior mesenteric artery stenosis (in chronic mesenteric ischemia) – Doppler Ultrasound, MRA, or CTA should be considered as the preferred imaging modalities.



Imaging of hernias – Most hernias are diagnosed clinically with imaging recommended for the diagnosis of occult hernias or in the evaluation of hernia complications, such as bowel obstruction or strangulation. To detect occult hernias, ultrasound is a first-line study with a sensitivity of 86% and specificity of 77%, compared to 80% sensitivity and 65% specificity for CT.³⁵ According to Miller, et al "Magnetic resonance imaging is generally not considered a first- or even second-line evaluation modality for hernias..."³⁴ Based on this analysis, MRI is recommended only when ultrasound and CT have been performed and fail to make a diagnosis.

Fever of Unknown Origin

Initial work up prior to CT would include a comprehensive history, repeated physical exam, complete blood count with differential, three sets of blood cultures, chest x-ray, complete metabolic panel, urinalysis, ESR, ANA, RA, CMV IgM antibodies, virus detection in blood, heterophile antibody test, tuberculin test, and HIV antibody test.⁶⁵ Lastly, with a negative CXR, only when initial workup and abdomen/pelvis CT/MR fail to identify the cause for fever can Chest CT be approved. If CXR suggests a malignancy and/or source of fever, then Chest CT would be approved.

Suspected paraneoplastic syndromes with no established cancer diagnosis: laboratory evaluation and imaging

The laboratory evaluation for paraneoplastic syndrome is complex. If the appropriate lab test results are suspicious for malignancy, imaging is indicated.

For SIADH (hyponatremia + increased urine osmolality), there is a high association with small cell lung cancer, therefore imaging typically starts with chest CT. If other symptoms suggest a different diagnosis other than small cell lung cancer, different imaging studies may be reasonable.

For hypercalcemia (high serum calcium, low-normal PTH, high PTHrP) it is reasonable to start with bone imaging followed by a more directed evaluation such as mammogram, chest, abdomen, and pelvis imaging as appropriate.

For Cushing syndrome (hypokalemia, normal-high midnight serum ACTH **NOT** suppressed with dexamethasone) abdominal and chest imaging is reasonable. If dexamethasone suppression test **DOES** suppress ACTH, pituitary MRI is reasonable.

For hypoglycemia, labs drawn during a period of hypoglycemia (glucose < 55, typically a 72 hour fast) (insulin level, C-peptide, and IGF-2:IGF-1 ratio) should be done to evaluate for an insulinoma. An elevated insulin level, elevated C-peptide and/or normal IGF-2:IGF-1 ratio warrant CT or MRI abdomen to look for insulinoma. A low insulin, low C-peptide and/or elevated IGF-2:IGF-1 ratio warrant chest and abdominal imaging.

When a paraneoplastic neurologic syndrome is suspected, nuclear and cytoplasmic antibody panels are often ordered to further identify specific tumor types. Results are needed prior to imaging. Because these tests are highly specific, if an antibody highly associated with a specific cancer is positive, then further imaging for that cancer is reasonable. For example, anti-Hu has a high association with SCLC



*National Imaging Associates, Inc. (NIA) is a subsidiary of Evolent Health LLC. © 1997-2024 National Imaging Associates, Inc., All Rights Reserved. and chest CT would be reasonable. Anti-MA2 has a high association with testicular cancer and testicular ultrasound would be a reasonable next step.

Weight loss definitions and initial evaluation – Unintentional weight loss is considered clinically significant if the amount of weight lost over 12 months is ≥ 5%. Older age and higher percentage of weight loss correlates with higher likelihood of malignancy. A targeted evaluation is recommended when there are signs or symptoms suggestive of a specific source. For example, when there is clinically significant weight loss with abdominal pain that prompts an evaluation for an abdominal source of the weight loss; CXR and labs such as TSH would not be needed prior to abdominal imaging. Conversely a smoker with a cough and weight loss would not start with abdominal imaging, a chest x-ray (CXR) would be the first test to start with. When there is no suspected diagnosis, initial evaluation includes CXR, age-appropriate cancer screening (such as colonoscopy and mammography) and labs (including CBC, CMP, HbA1C, TSH, stool hemoccult, ESR/CRP, HIV, Hepatitis C). If this initial evaluation fails to identify a cause of weight loss, then the patient is monitored and if progressive weight loss is seen on subsequent visits/weights, then CT Abdomen/Pelvis is reasonable (MRI if there is a contraindication to CT such as contrast allergy or impaired renal function). Lastly, with a negative CXR, only when initial workup and abdomen/pelvis CT/MR fail to identify the cause for weight loss can Chest CT be approved. If CXR suggests a malignancy and/or source of weight loss, then Chest CT would be approved.

Ultrasound – Ultrasound is the initial imaging technique used for screening suspected biliary or pancreatic disease, but it has limited ability to characterize abnormalities in the biliary and pancreatic ducts.

Endoscopic retrograde cholangiopancreatography (ERCP) – ERCP can combine diagnosis with therapeutic intervention, e.g., removal of stones, but it is an invasive procedure that carries significant risk of complications, e.g., pancreatitis. ERCP is also technically challenging in patients with post-surgical biliary and/or surgical anastomoses.



REFERENCES

1. American College of Radiology. ACR Appropriateness Criteria[®] Soft-Tissue Masses. American College of Radiology. Updated 2022. Accessed December 17, 2022.

https://acsearch.acr.org/docs/69434/Narrative/

2. Bourgioti C, Chatoupis K, Moulopoulos LA. Current imaging strategies for the evaluation of uterine cervical cancer. *World J Radiol*. Apr 28 2016;8(4):342-54. doi:10.4329/wjr.v8.i4.342

3. ACR Appropriateness Criteria[®] Chronic Liver Disease. American College of Radiology. Accessed November 19, 2022. https://acsearch.acr.org/docs/3098416/Narrative

4. NCCN Imaging Appropriate Use Criteria[™]. National Comprehensive Cancer Network (NCCN). Updated 2022. Accessed December 15, 2022.

https://www.nccn.org/professionals/imaging/default.aspx

5. Kamilaris CDC, Stratakis CA. Multiple Endocrine Neoplasia Type 1 (MEN1): An Update and the Significance of Early Genetic and Clinical Diagnosis. *Front Endocrinol (Lausanne)*. 2019;10:339. doi:10.3389/fendo.2019.00339

6. NCCN Clinical Practice Guidelines in Oncology (NCCN Guidelines[®]) Genetic/Familial High-Risk Assessment: Breast, Ovarian, and Pancreatic. National Comprehensive Cancer Network. Updated February 13, 2023. Accessed February 1, 2023.

https://www.nccn.org/professionals/physician_gls/pdf/genetics_bop.pdf

7. Varshney N, Kebede AA, Owusu-Dapaah H, Lather J, Kaushik M, Bhullar JS. A Review of Von Hippel-Lindau Syndrome. *J Kidney Cancer VHL*. 2017;4(3):20-29. doi:10.15586/jkcvhl.2017.88

8. American College of Radiology. American College of Radiology ACR Appropriateness Criteria[®]Liver Lesion-Initial Characterization. American College of Radiology. Updated 2020. Accessed February 1, 2023. https://acsearch.acr.org/docs/69472/Narrative/

9. Schwartz JM, Kruskal JB. Approach to the adult patient with an incidental solid liver lesion. In: Chopra S, Robson KM, eds. *UpToDate*. UpToDate; 2023.

10. NCCN Clinical Practice Guidelines in Oncology (NCCN Guidelines[®]) Hepatocellular Carcinoma. Nataional Comprehensive Cancer Network. Updated March 10, 2023. Accessed March, 2023. https://www.nccn.org/professionals/physician_gls/pdf/hcc.pdf

11. Vagvala SH, O'Connor SD. Imaging of abnormal liver function tests. *Clin Liver Dis (Hoboken)*. May 2018;11(5):128-134. doi:10.1002/cld.704

12. Arif-Tiwari H, Taylor P, Kalb BT, Martin DR. Magnetic resonance enterography in inflammatory bowel disease. *Applied Radiology*. 2019;48(1):9-16.

13. Bowlus CL, Lim JK, Lindor KD. AGA Clinical Practice Update on Surveillance for Hepatobiliary Cancers in Patients With Primary Sclerosing Cholangitis: Expert Review. *Clin Gastroenterol Hepatol*. Nov 2019;17(12):2416-2422. doi:10.1016/j.cgh.2019.07.011

14. Nault JC, Blanc JF, Moga L, et al. Non-invasive diagnosis and follow-up of benign liver tumours. *Clin Res Hepatol Gastroenterol*. Jan 2022;46(1):101765. doi:10.1016/j.clinre.2021.101765

15. Kalish JM, Doros L, Helman LJ, et al. Surveillance Recommendations for Children with Overgrowth Syndromes and Predisposition to Wilms Tumors and Hepatoblastoma. *Clin Cancer Res.* Jul 1 2017;23(13):e115-e122. doi:10.1158/1078-0432.Ccr-17-0710



16. Simpson WL, Hermann G, Balwani M. Imaging of Gaucher disease. *World J Radiol*. Sep 28 2014;6(9):657-68. doi:10.4329/wjr.v6.i9.657

17. Labranche R, Gilbert G, Cerny M, et al. Liver Iron Quantification with MR Imaging: A Primer for Radiologists. *Radiographics*. Mar-Apr 2018;38(2):392-412. doi:10.1148/rg.2018170079

18. Wood JC. Guidelines for quantifying iron overload. *Hematology Am Soc Hematol Educ Program*. Dec 5 2014;2014(1):210-5. doi:10.1182/asheducation-2014.1.210

19. Megibow AJ, Baker ME, Morgan DE, et al. Management of Incidental Pancreatic Cysts: A White Paper of the ACR Incidental Findings Committee. *Journal of the American College of Radiology*. 2017;14(7):911-923. doi:10.1016/j.jacr.2017.03.010

20. Hu C, Hart SN, Polley EC, et al. Association Between Inherited Germline Mutations in Cancer Predisposition Genes and Risk of Pancreatic Cancer. *Jama*. Jun 19 2018;319(23):2401-2409. doi:10.1001/jama.2018.6228

21. Syngal S, Brand RE, Church JM, Giardiello FM, Hampel HL, Burt RW. ACG clinical guideline: Genetic testing and management of hereditary gastrointestinal cancer syndromes. *Am J Gastroenterol*. Feb 2015;110(2):223-62; quiz 263. doi:10.1038/ajg.2014.435

22. NCCN Imaging Appropriate Use Criteria[™]. National Comprehensive Cancer Network (NCCN). Updated 2022. Accessed November 15, 2022.

https://www.nccn.org/professionals/imaging/default.aspx

23. American College of Radiology. ACR Appropriateness Criteria[®] Indeterminate Renal Mass. American College of Radiology (ACR). Updated 2020. Accessed November 16, 2022. https://acsearch.acr.org/docs/69367/Narrative/

24. Richard PO, Violette PD, Jewett MA, et al. CUA guideline on the management of cystic renal lesions. *Can Urol Assoc J.* Mar-Apr 2017;11(3-4):E66-e73. doi:10.5489/cuaj.4484

25. Campbell SC, Clark PE, Chang SS, Karam JA, Souter L, Uzzo RG. Renal Mass and Localized Renal Cancer: Evaluation, Management, and Follow-Up: AUA Guideline: Part I. *J Urol*. Aug 2021;206(2):199-208. doi:10.1097/ju.000000000001911

26. Herts BR, Silverman SG, Hindman NM, et al. Management of the Incidental Renal Mass on CT: A White Paper of the ACR Incidental Findings Committee. *J Am Coll Radiol*. Feb 2018;15(2):264-273. doi:10.1016/j.jacr.2017.04.028

27. Chan KE, Chedgy E, Bent CL, Turner KJ. Surveillance imaging for sporadic renal angiomyolipoma less than 40 mm: lessons learnt and recommendations from the experience of a large district general hospital. *Ann R Coll Surg Engl.* Jul 2018;100(6):480-484. doi:10.1308/rcsann.2018.0040

 Ryan JW, Farrelly C, Geoghegan T. What Are the Indications for Prophylactic Embolization of Renal Angiomyolipomas? A Review of the Current Evidence in the Literature. *Canadian Association of Radiologists Journal*. 2018/08/01/ 2018;69(3):236-239. doi:https://doi.org/10.1016/j.carj.2018.01.002
 Vos N, Oyen R. Renal Angiomyolipoma: The Good, the Bad, and the Ugly. *J Belg Soc Radiol*. Apr 20 2018;102(1):41. doi:10.5334/jbsr.1536

30. NCCN Clinical Practice Guidelines in Oncology (NCCN Guidelines[®]) Kidney Cancer. National Comprehensive Cancer Network. Updated January 18, 2023. Accessed February 1, 2023, 2023. https://www.nccn.org/professionals/physician_gls/pdf/kidney.pdf



31. Thut D, Smolinski S, Morrow M, et al. A diagnostic approach to splenic lesions. *Applied Radiology*. 2017;46(2):7-22.

32. Bedewi MA, El-sharkawy M. Imaging of Hernias. Hernia. 2017;30:31.

33. Lassandro F, Iasiello F, Pizza NL, et al. Abdominal hernias: Radiological features. *World J Gastrointest Endosc*. Jun 16 2011;3(6):110-7. doi:10.4253/wjge.v3.i6.110

34. Miller J, Cho J, Michael MJ, Saouaf R, Towfigh S. Role of imaging in the diagnosis of occult hernias. *JAMA Surg*. Oct 2014;149(10):1077-80. doi:10.1001/jamasurg.2014.484

35. Robinson A, Light D, Kasim A, Nice C. A systematic review and meta-analysis of the role of radiology in the diagnosis of occult inguinal hernia. *Surg Endosc*. Jan 2013;27(1):11-8. doi:10.1007/s00464-012-2412-3

36. Halligan S, Parker SG, Plumb AA, Windsor ACJ. Imaging complex ventral hernias, their surgical repair, and their complications. *Eur Radiol*. Aug 2018;28(8):3560-3569. doi:10.1007/s00330-018-5328-z

37. Bruix J, Sherman M. Management of hepatocellular carcinoma: an update. *Hepatology*. Mar 2011;53(3):1020-2. doi:10.1002/hep.24199

38. Lee SS, Park SH. Radiologic evaluation of nonalcoholic fatty liver disease. *World J Gastroenterol*. Jun 21 2014;20(23):7392-402. doi:10.3748/wjg.v20.i23.7392

39. Marquardt JU, Nguyen-Tat M, Galle PR, Wörns MA. Surveillance of Hepatocellular Carcinoma and Diagnostic Algorithms in Patients with Liver Cirrhosis. *Visc Med*. Apr 2016;32(2):110-5. doi:10.1159/000445407

40. Cartwright SL, Knudson MP. Diagnostic imaging of acute abdominal pain in adults. *Am Fam Physician*. Apr 1 2015;91(7):452-9.

41. Lichtenstein GR, Loftus EV, Isaacs KL, Regueiro MD, Gerson LB, Sands BE. ACG Clinical Guideline: Management of Crohn's Disease in Adults. *Am J Gastroenterol*. Apr 2018;113(4):481-517. doi:10.1038/ajg.2018.27

42. Siddiki HA, Fidler JL, Fletcher JG, et al. Prospective comparison of state-of-the-art MR enterography and CT enterography in small-bowel Crohn's disease. *AJR Am J Roentgenol*. Jul 2009;193(1):113-21. doi:10.2214/ajr.08.2027

43. Rubin DT, Ananthakrishnan AN, Siegel CA, Sauer BG, Long MD. ACG Clinical Guideline: Ulcerative Colitis in Adults. *Am J Gastroenterol*. Mar 2019;114(3):384-413. doi:10.14309/ajg.0000000000000152
44. American College of Radiology. ACR Appropriateness Criteria[®] Crohn Disease. American College of Radiology. Updated 2019. Accessed November 15, 2022.

https://acsearch.acr.org/docs/69470/Narrative/

45. He L, Sun Y, Hu X, Yao Q. Diagnostic performance of magnetic resonance enterography and ultrasound in children with inflammatory bowel diseases: a diagnostic test accuracy meta-analysis. *Eur Radiol*. Feb 2022;32(2):1330-1341. doi:10.1007/s00330-021-08172-6

46. Nicholson BD, Thompson MJ, Hobbs FDR, et al. Measured weight loss as a precursor to cancer diagnosis: retrospective cohort analysis of 43 302 primary care patients. *J Cachexia Sarcopenia Muscle*. Oct 2022;13(5):2492-2503. doi:10.1002/jcsm.13051

47. Wong CJ. Involuntary weight loss. *Med Clin North Am*. May 2014;98(3):625-43. doi:10.1016/j.mcna.2014.01.012



48. Gaddey HL, Holder K. Unintentional weight loss in older adults. *Am Fam Physician*. May 1 2014;89(9):718-22.

49. Gupta R, Evans AT. Approach to the patient with unintentional weight loss. In: Elmore JG, Givens J, eds. *UpToDate*. UpToDate; 2023.

50. Brown I, Finnigan NA. Fever of Unknown Origin. StatPearls Publishing. Updated August 22, 2022. Accessed November 19, 2022. https://www.ncbi.nlm.nih.gov/books/NBK532265/

51. Runowska M, Majewski D, Puszczewicz M. Retroperitoneal fibrosis - the state-of-the-art. *Reumatologia*. 2016;54(5):256-263. doi:10.5114/reum.2016.63667

52. Gerull S, Medinger M, Heim D, Passweg J, Stern M. Evaluation of the Pretransplantation Workup before Allogeneic Transplantation. *Biology of Blood and Marrow Transplantation*. 2014/11/01/2014;20(11):1852-1856. doi:https://doi.org/10.1016/j.bbmt.2014.06.029

53. Kaste SC, Kaufman RA, Sunkara A, et al. Routine pre- and post-hematopoietic stem cell transplant computed tomography of the abdomen for detecting invasive fungal infection has limited value. *Biol Blood Marrow Transplant*. Jun 2015;21(6):1132-5. doi:10.1016/j.bbmt.2015.02.023

54. Hoshino Y, Machida M, Shimano Si, et al. Unilateral Leg Swelling: Differential Diagnostic Issue Other than Deep Vein Thrombosis. *Journal of General and Family Medicine*. 2016;17(4):311-314. 55. Ibrahim W, Al Safran Z, Hasan H, Zeid WA. Endovascular management of may-thurner syndrome.

Ann Vasc Dis. 2012;5(2):217-21. doi:10.3400/avd.cr.12.00007

56. Wu WL, Tzeng WS, Wu RH, et al. Comprehensive MDCT evaluation of patients with suspected May-Thurner syndrome. *AJR Am J Roentgenol*. Nov 2012;199(5):W638-45. doi:10.2214/ajr.11.8040

57. Schlegel PN, Sigman M, Collura B, et al. Diagnosis and Treatment of Infertility in Men: AUA/ASRM

Guideline Part I. Journal of Urology. 2021;205(1):36-43. doi:doi:10.1097/JU.00000000001521

58. Akisik MF, Jennings SG, Aisen AM, et al. MRCP in patient care: a prospective survey of gastroenterologists. *AJR Am J Roentgenol*. Sep 2013;201(3):573-7. doi:10.2214/ajr.12.9900

59. Lindor KD, Kowdley KV, Harrison ME. ACG Clinical Guideline: Primary Sclerosing Cholangitis. Am J Gastroenterol. May 2015;110(5):646-59; quiz 660. doi:10.1038/ajg.2015.112

60. American College of Radiology. ACR Appropriateness Criteria[®] Acute Pancreatitis. American College of Radiology. Updated 2019. Accessed November 16, 2022.

https://acsearch.acr.org/docs/69468/Narrative/

61. Buxbaum JL, Abbas Fehmi SM, Sultan S, et al. ASGE guideline on the role of endoscopy in the evaluation and management of choledocholithiasis. *Gastrointest Endosc*. Jun 2019;89(6):1075-1105.e15. doi:10.1016/j.gie.2018.10.001

62. Williams E, Beckingham I, El Sayed G, et al. Updated guideline on the management of common bile duct stones (CBDS). *Gut*. May 2017;66(5):765-782. doi:10.1136/gutjnl-2016-312317

63. Mathur AK, Whitaker A, Kolli H, Nguyen T. Acute Pancreatitis with Normal Serum Lipase and Amylase: A Rare Presentation. *JOP J Pancreas (Online)*. 2016;17(1):98-101.

64. Griffin N, Charles-Edwards G, Grant LA. Magnetic resonance cholangiopancreatography: the ABC of MRCP. *Insights Imaging*. Feb 2012;3(1):11-21. doi:10.1007/s13244-011-0129-9

65. Katabathina VS, Dasyam AK, Dasyam N, Hosseinzadeh K. Adult bile duct strictures: role of MR imaging and MR cholangiopancreatography in characterization. *Radiographics*. May-Jun 2014;34(3):565-86. doi:10.1148/rg.343125211



66. Qiu Y, Yang Z, Li Z, Zhang W, Xue D. Is preoperative MRCP necessary for patients with gallstones? An analysis of the factors related to missed diagnosis of choledocholithiasis by preoperative ultrasound. *BMC Gastroenterol*. Nov 14 2015;15:158. doi:10.1186/s12876-015-0392-1

67. Tirkes T, Sandrasegaran K, Sanyal R, et al. Secretin-enhanced MR cholangiopancreatography: spectrum of findings. *Radiographics*. Nov-Dec 2013;33(7):1889-906. doi:10.1148/rg.337125014 68. Marrero JA, Kulik LM, Sirlin CB, et al. Diagnosis, Staging, and Management of Hepatocellular Carcinoma: 2018 Practice Guidance by the American Association for the Study of Liver Diseases. *Hepatology*. Aug 2018;68(2):723-750. doi:10.1002/hep.29913

69. Clements O, Eliahoo J, Kim JU, Taylor-Robinson SD, Khan SA. Risk factors for intrahepatic and extrahepatic cholangiocarcinoma: A systematic review and meta-analysis. *J Hepatol*. Jan 2020;72(1):95-103. doi:10.1016/j.jhep.2019.09.007

70. Fassnacht M, Arlt W, Bancos I, et al. Management of adrenal incidentalomas: European Society of Endocrinology Clinical Practice Guideline in collaboration with the European Network for the Study of Adrenal Tumors. *European Journal of Endocrinology*. 2016;175(2):G1-G34. doi:10.1530/eje-16-0467 71. Zeiger MA, Thompson GB, Duh Q-Y, et al. American Association Of Clinical Endocrinologists And American Association Of Endocrine Surgeons Medical Guidelines For The Management Of Adrenal Incidentalomas. *Endocrine Practice*. 2009;15:1-20. doi:10.4158/EP.15.S1.1

72. NCCN Clinical Practice Guidelines in Oncology (NCCN Guidelines[®]) Neuroendocrine and Adrenal Tumors. National Comprehensive Cancer Network. Updated December 21, 2022. Accessed February 17, 2023. https://www.nccn.org/professionals/physician_gls/pdf/neuroendocrine.pdf

73. Consult A. Adrenal Hyperfunction (Cushing Syndrome) Testing Algorithm. ARUP Labroatories. Accessed February 9, 2023. https://arupconsult.com/algorithm/adrenal-hyperfunction-cushing-syndrome-testing-algorithm

74. Nieman LK, Biller BM, Findling JW, et al. The diagnosis of Cushing's syndrome: an Endocrine Society Clinical Practice Guideline. *J Clin Endocrinol Metab*. May 2008;93(5):1526-40. doi:10.1210/jc.2008-0125 75. Else T. Association of adrenocortical carcinoma with familial cancer susceptibility syndromes. *Mol Cell Endocrinol*. Mar 31 2012;351(1):66-70. doi:10.1016/j.mce.2011.12.008

76. Elta GH, Enestvedt BK, Sauer BG, Lennon AM. ACG Clinical Guideline: Diagnosis and Management of Pancreatic Cysts. *Am J Gastroenterol*. Apr 2018;113(4):464-479. doi:10.1038/ajg.2018.14

77. Kwo PY, Cohen SM, Lim JK. ACG Clinical Guideline: Evaluation of Abnormal Liver Chemistries. *Am J Gastroenterol*. Jan 2017;112(1):18-35. doi:10.1038/ajg.2016.517

78. Muglia VF, Westphalen AC. Bosniak classification for complex renal cysts: history and critical analysis. *Radiol Bras*. Nov-Dec 2014;47(6):368-73. doi:10.1590/0100-3984.2013.1797



POLICY HISTORY

Summary
• Adrenal: additional guidance provided for imaging intervals and background given for functional tumors
 Liver: clarified guidance for HCC surveillance imaging, follow up of specific conditions such as hepatic steatosis and focal nodular hyperplasia IBD: clarified indications
 Pancreas: updated pancreatic cystic lesion guidance, specified guidance for increased lifetime risk for pancreatic cancer and pancreatitis Renal: specified guidance for increased lifetime risk of renal cancer
• Aneurysm: specified guidance on initial imaging and screening intervals with emphasis on requiring ultrasound on initial imaging and indications for advanced imaging, specified guidance on post-repair imaging
 Transplant: added section Other: specified guidance for weight loss, paraneoplastic syndrome, edema; added indications for cancer predisposition syndromes Aligned sections across body imaging guidelines
 General Information moved to beginning of guideline with added statement on clinical indications not addressed in this guideline Added statement regarding further evaluation of indeterminate findings on prior imaging
 Clarified coding note regarding MRE, MRU, MRCP, and MRI Added Initial staging of known cancer Under evaluation of suspicious known mass/tumor, added one follow-up surveillance MR to ensure to suspicious change occurring in tumor in pelvis with no further surveillance MR unless tumor(s) is/are highly suspicious or change was found on last exam or last follow-up imaging Follow-up of known cancer Clarified surveillance imaging per NCCN recommendations Added For abnormal incidental abdominal lymph nodes with follow-up is recommended based on prior imaging (initial 3-month follow-up) Clarified elastography in chronic liver disease to stage hepatic fibrosis Added Polycystic Kidney Disease to Renal section Clarified suspected incarceration or strangulation based on physical exam in Suspected Hernia section In Other indications for abdominal MRI, changed wording (replaced 'and' with 'or' and deleted "if CXR labs and an ultrasound of the abdomen and



101 F, drenching night sweats, or unexplained weight loss of more than 10%
of body weight over 6 months"



Reviewed / Approved by NIA Clinical Guideline Committee

Disclaimer: National Imaging Associates, Inc. (NIA) authorization policies do not constitute medical advice and are not intended to govern or otherwise influence the practice of medicine. These policies are not meant to supplant your normal procedures, evaluation, diagnosis, treatment and/or care plans for your patients. Your professional judgement must be exercised and followed in all respects with regard to the treatment and care of your patients. These policies apply to all Evolent Health LLC subsidiaries including, but not limited to, National Imaging Associates ("NIA"). The policies constitute only the reimbursement and coverage guidelines of NIA. Coverage for services varies for individual members in accordance with the terms and conditions of applicable Certificates of Coverage, Summary Plan Descriptions, or contracts with governing regulatory agencies. NIA reserves the right to review and update the guidelines at its sole discretion. Notice of such changes, if necessary, shall be provided in accordance with the terms and conditions of provider agreements and any applicable laws or regulations.





*National Imaging Associates, Inc.	
Clinical guidelines	Original Date: September 1997
ABDOMEN MRA/MRV (Angiography)	
CPT Codes: 74185	Last Revised Date: March 2023
Guideline Number: NIA_CG_034-2	Implementation Date: January 2024

GENERAL INFORMATION

- It is an expectation that all patients receive care/services from a licensed clinician. All appropriate supporting documentation, including recent pertinent office visit notes, laboratory data, and results of any special testing must be provided. If applicable: All prior relevant imaging results and the reason that alternative imaging cannot be performed must be included in the documentation submitted.
- Where a specific clinical indication is not directly addressed in this guideline, medical necessity determination will be made based on widely accepted standard of care criteria. These criteria are supported by evidence-based or peer-reviewed sources such as medical literature, societal guidelines and state/national recommendations.

IMPORTANT NOTE:

Abdomen/Pelvis Magnetic Resonance Angiography (MRA) with Lower Extremity MRA Runoff Requests: Two authorization requests are required, one Abdomen MRA, CPT code 74185 and one for Lower Extremity MRA, CPT code 73725 (a separate Pelvic MRA request is not required). This will provide imaging of the abdomen, pelvis, and both legs.

INDICATIONS FOR ABDOMEN MR ANGIOGRAPHY/MR VENOGRAPHY (MRA/MRV)

Arterial Disease

For evaluation of known or suspected abdominal vascular disease Abdominal Aortic Aneurysm (AAA) (also approve MRA Pelvis):

- For **asymptomatic** known or suspected abdominal aortic aneurysms, **ultrasound** should be done prior to advanced imaging. Only when the ultrasound is inconclusive, is advanced imaging with CT or MRI needed
- For **symptomatic** known or suspected AAA (such as recent-onset abdominal pain or back pain, particularly in the presence of a pulsatile or epigastric mass, suspected dissection or significant risk factors for AAA) CTA/MRA is appropriate and generally preferred over CT/MRI. (If contrast

is contraindicated or other clinical indications for abdomen and/or pelvic imaging are present, then CT/MR may be approved rather than CTA/MRA)

• If there is known complex anatomy, CTA/MRA may be needed.

Other vascular abnormalities seen on prior imaging studies:

- Initial evaluation of inconclusive vascular findings on prior imaging
- Follow-up of known visceral vascular conditions (such as aneurysm, dissection, compression syndromes, arteriovenous malformations (AVMs), fistulas, intramural hematoma, and vasculitis) (pelvis may also be approved if needed based on location of abnormality)
 - Hepatic vascular abnormalities after ultrasound has been performed to clarify or further evaluate findings
- For assessment in patients with spontaneous coronary artery dissection (SCAD), can be done at time of coronary angiography (also approve CTA pelvis)¹
- Vascular invasion or displacement by tumor (conventional CT or MRI also appropriate)²
- For known large vessel diseases (inferior vena cava, superior/inferior mesenteric, celiac, splenic or renal arteries/veins), e.g., aneurysm/dissection (non-aortic disease), arteriovenous malformations (AVMs), and fistulas, intramural hematoma, and vasculitis³⁻⁵
 - Surveillance may be done with ultrasound at intervals similar to AAA, however, CTA/MRA rather than CT/MRI may be needed for non-aortic disease when ultrasound is inconclusive⁶

Vascular ischemia or hemorrhage:

- To determine the vascular source of retroperitoneal hematoma or hemorrhage when CT is insufficient to determine the source and CTA is contraindicated (CT rather than MRA/CTA is the modality of choice for diagnosing hemorrhage)⁵
- For evaluation of known or suspected mesenteric ischemia/ischemic colitis when CTA is contraindicated (can approve MRA abdomen and pelvis)⁷

For patients at increased risk for vascular abnormalities (CTA or MRA):

- For patients with fibromuscular dysplasia (FMD), a one-time vascular study of the abdomen and pelvis⁸
- For patients with vascular Ehlers-Danlos syndrome or Marfan syndrome, a one-time study of the abdomen and pelvis
- For Loeys-Dietz, imaging at diagnosis and then every two years, more frequently if abnormalities are found (Imaging may include head, neck, chest, abdomen and pelvis)^{9, 10}

For evaluation of known or suspected renal artery stenosis or resistant hypertension in the setting of normal renal function (with impaired renal function, eGFR <30, use US with Doppler) unrelated to recent medication¹¹ demonstrated by any of the following^{12, 13}:



- Unsuccessful control after treatment with 3 or more (>2) anti-hypertensive medication at optimal dosing
- Acute elevation of creatinine after initiation of an angiotensin converting enzyme inhibitor (ACE inhibitor) or angiotensin receptor blocker (ARB)
- Asymmetric kidney size noted on ultrasound
- Onset of hypertension in a person younger than age 30 without any other risk factors or family history of hypertension
- Significant hypertension (diastolic blood pressure > 110 mm Hg) in a young adult (i.e., younger than 35 years) suggestive of fibromuscular dysplasia
- Diagnosis of a syndrome with a higher risk of vascular disease, such as neurofibromatosis, tuberous sclerosis, and Williams' syndrome
- New onset of hypertension after age 50
- Acute rise in blood pressure in a person with previously stable blood pressures
- Flash pulmonary edema without identifiable causes
- Malignant hypertension
- Bruit heard over renal artery and hypertension
- Abnormal/inconclusive renal doppler ultrasound

Venous Disease

- Suspected renal vein thrombosis in patient with known renal mass or from other causes¹⁴
- Venous thrombosis if previous studies have not resulted in a clear diagnosis (add pelvis MRA/MRV when appropriate)
- For known/suspected May-Thurner syndrome (iliac vein compression syndrome include pelvic MRV)^{4, 15}
- Vascular invasion or displacement by tumor (conventional CT or MRI also appropriate)²
- For evaluation of portal venous system (hepatic portal system) after doppler ultrasound has been performed
- For evaluation of suspected pelvic vascular disease or pelvic congestive syndrome (ordered in addition to Pelvis MRA) when findings on ultrasound are indeterminate (MR or CT venography may be used as the initial study for evaluating pelvic thrombosis or thrombophlebitis)
- For unexplained lower extremity edema (typically unilateral or asymmetric) with negative or inconclusive ultrasound¹⁶
- In pregnant women with suspected deep venous thrombosis (DVT) (vs serial compression ultrasound) (include pelvis MRV for iliac veins)¹⁷

Pre-operative evaluation

- For evaluation of transjugular intrahepatic portosystemic shunt (TIPS) when Doppler ultrasound indicates suspected complications
- Evaluation prior to interventional vascular procedures for luminal patency versus restenosis due to conditions such as atherosclerosis, thromboembolism, and intimal hyperplasia



- Evaluation prior to endovascular aneurysm repair (EVAR)
- Imaging of the deep inferior epigastric arteries for surgical planning (breast reconstruction surgery), include pelvic MRA ¹⁸
- Prior to solid organ transplantation when vascular anatomy is needed
- For surgical planning for UPJ (ureteropelvic junction) obstruction to look for a lower pole crossing vessel
- Planning prior Y90 radiation treatment for liver cancer in order to evaluate anatomic variation/shunts/determine best catheter placement/see if coil(s) needed¹⁹

Post-operative or post-procedural evaluation

- Follow-up study may be needed to help evaluate a patient's progress after treatment, procedure, intervention, or surgery. Documentation requires a medical reason that clearly indicates why additional imaging is needed for the type and area(s) requested
- Evaluation of endovascular/interventional abdominal vascular procedures for luminal patency versus restenosis due to conditions such as atherosclerosis, thromboembolism, and intimal hyperplasia
- Evaluation of post-operative complications, e.g., pseudoaneurysms, related to surgical bypass grafts, vascular stents, and stent-grafts in the peritoneal cavity
- Follow-up for post-endovascular repair (EVAR) or open repair of abdominal aortic aneurysm (AAA)²⁰ or abdominal extent of iliac artery aneurysms (CT preferred unless MRA/CTA is needed for procedural planning or to evaluate complex anatomy)
 - Routine, baseline study (post-op/intervention) is warranted within the first month after EVAR:
 - Repeat in 6 months if type II endoleak is seen (continue every 6 months x 24 months, then annually)
 - Repeat in 12 months if no endoleak or sac enlargement is seen
 - If neither endoleak nor AAA enlargement is seen on imaging one year after EVAR, CT is needed only if US is not feasible for annual surveillance (until year 5 as below)
 - Non-contrast CT of entire aorta (Abdomen and Pelvis) is needed every 5 years after open repair of AAA or EVAR
 - If symptomatic or imaging shows increasing, or new findings related to stent graft more frequent imaging may be needed
 - For suspected complication such as: new-onset lower extremity claudication, ischemia, or reduction in ABI after aneurysm repair.

Other Vascular indications

• For evaluation of hepatic blood vessel abnormalities (aneurysm, hepatic vein thrombosis, stenosis post-transplant) after doppler ultrasound has been performed; to clarify or further evaluate ultrasound findings



• Kidney failure or renal insufficiency if initial evaluation performed with ultrasound is inconclusive to evaluate for renal artery stenosis

Other Indications

Further evaluation of indeterminate findings on prior imaging (unless follow up is otherwise specified within the guideline):

- For initial evaluation of an inconclusive finding on a prior imaging report that requires further clarification
- One follow-up exam of a prior indeterminate MR/CT finding to ensure no suspicious interval change has occurred. (No further surveillance unless specified as highly suspicious or change was found on last follow-up exam)

Chest MRA/Abdomen MRA/Pelvic MRA combo

- For evaluation of extensive vascular disease involving the chest and abdominal cavities
- For pre-op or preprocedural evaluation for Transcatheter Aortic Valve Replacement (TAVR)^{21, 22}
- Acute aortic dissection (CTA or CT preferred)²³
- Takayasu's arteritis²⁴
- Marfan syndrome
- Loeys-Dietz
- Spontaneous coronary artery dissection (SCAD)
- Vascular Ehlers-Danlos syndrome
- Post-operative complications
- Significant post-traumatic or post-procedural vascular complications reasonably expected to involve the chest and/or abdomen and/or pelvis

BACKGROUND

Magnetic resonance angiography (MRA) generates images of the arteries that can be evaluated for evidence of stenosis, occlusion, or aneurysms. It is used to evaluate the arteries of the abdominal aorta and the renal arteries. Contrast-enhanced MRA requires the injection of a contrast agent, resulting in very high-quality images. MRA does not use ionizing radiation, allowing MRA to be used for follow-up evaluations. Abdominal MRA is not used as a screening tool, e.g., evaluation of asymptomatic patients without a previous diagnosis.

OVERVIEW

MRI Follow-up for post-endovascular repair (EVAR) – Although studies have shown that MRA is as sensitive as CT in detecting endoleaks, CTA is generally the study of choice in this evaluation due to convenience, improved spatial resolution, and less artifact from components of the stent graft. MRA is most helpful in the postoperative evaluation of patients with impaired renal function, but not severe enough to have contraindication to gadolinium administration or when CTA is inconclusive.

Page **5** of **11** Abdomen MRA_MRV (Angiography)



MRA and Abdominal Aortic Aneurysm – Endovascular repair is an alternative to open surgical repair of an abdominal aortic aneurysm. It has lower morbidity and mortality rates and is minimally invasive. In order to be successful, it depends on precise measurement of the aneurysm and involved vessels. MRA with gadolinium allows visualization of the aorta and major branches and is effective and reliable for use in planning the placement of the endovascular aortic stent graft. MRA is also used for the detection of postoperative complications of endovascular repair.

Abdominal Aneurysms and general guidelines for follow-up – The normal diameter of the suprarenal abdominal aorta is 3.0 cm and that of the infrarenal is 2.0 cm. Aneurysmal dilatation of the infrarenal aorta is defined as diameter \geq 3.0 cm or dilatation of the aorta \geq 1.5x the normal diameter.²⁵ Evaluation of AAA can be accurately made by ultrasound. Ultrasound can detect and size AAA, with the advantage of being relatively inexpensive, noninvasive, and not requiring iodinated contrast. The limitations are that overlying bowel gas can obscure findings and the technique is operator dependent. Ultrasound is used to screen for and to monitor aneurysms*. CT is used when US is inconclusive or insufficient. When there are suspected complications, complex anatomy and/or surgery is planned, CTA/MRA is preferred. Risk factors for AAA include smoking history, age, male gender, family history of AAA (first degree relative) and personal history of vascular disease. Risk factors for rupture include female gender, large initial aneurysm diameter, low FEV, current smoking history, elevated mean blood pressure and patients on immunosuppression after major organ transplantation. The Society of Vascular Surgery recommends elective repair of AAA \geq 5.5 cm in patients at low or acceptable surgical risk.²⁰

Ultrasound screening intervals*:

- Aneurysm size 2.5–3 cm, every 10 years
- Aneurysm size 3.0–3.9 cm, every 3 years
- Aneurysm size 4.0-4.9 cm, annually²⁶
- Aneurysm size 5.0-5.4 cm, every 6 months

MRA and Chronic Mesenteric Ischemia -"MRA has become increasingly accurate in depicting and grading stenosis of the mesenteric vessels, particularly for the celiac artery and SMA, with reported sensitivity and specificity in suspected chronic mesenteric ischemia up to 95% to 100%" and may be used for measuring flow in the SMA and superior mesenteric veins.⁷

MRA and Renal Artery Stenosis – Renal artery stenosis is the major cause of secondary hypertension. It may also cause renal insufficiency and end-stage renal disease. Atherosclerosis is one of the common causes of this condition, especially in older patients with multiple cardiovascular risk factors and worsening hypertension or deterioration of renal function. Navigator-gated MR angiography is used to evaluate the renal arteries and detect renal artery stenosis.

MRA and Renal Vein Thrombosis – Renal vein thrombosis is a common complication of nephrotic syndrome and often occurs with membranous glomerulonephritis. Gadolinium-enhanced MRA can



demonstrate both the venous and arterial anatomy and find filling defects within renal veins. The test can be used for follow-up purposes as it does not use ionizing radiation.

MRI/CT and acute hemorrhage – MRI is not indicated and MRA/MRV (MR Angiography/Venography) is rarely indicated for evaluation of intraperitoneal or retroperitoneal hemorrhage, particularly in the acute setting. **CT is usually the study of choice** due to its availability, speed of the study, and less susceptibility to artifact from patient motion. Advances in technology have allowed conventional CT to not just detect hematomas but also the source of acute vascular extravasation. In special cases, finer vascular detail to assess the specific source vessel responsible for hemorrhage may require the use of CTA. CTA in diagnosis of lower gastrointestinal bleeding is such an example.²⁷

MRA/MRV is often utilized in non-acute situations to assess vascular structure involved in atherosclerotic disease and its complications, vasculitis, venous thrombosis, vascular congestion, or tumor invasion. Although some of these conditions may be associated with hemorrhage, it is usually not the primary reason why MRI/MRA/MRV is selected for the evaluation. A special condition where MRI may be superior to CT for evaluating hemorrhage is to detect an underlying neoplasm as the cause of bleeding.⁵



REFERENCES

1. Crousillat DR, Wood MJ. Spontaneous Coronary Artery Dissection: An Update for the Interventionalist. HMP Global Learning Network. Updated March 2020. Accessed November 19, 2022. https://www.hmpgloballearningnetwork.com/site/cathlab/content/spontaneous-coronary-artery-dissection-update-interventionalist

2. Čertík B, Třeška V, Moláček J, Šulc R. How to proceed in the case of a tumour thrombus in the inferior vena cava with renal cell carcinoma. *Cor et Vasa*. 2015/04/01/ 2015;57(2):e95-e100. doi:https://doi.org/10.1016/j.crvasa.2015.02.015

3. Juntermanns B, Bernheim J, Karaindros K, Walensi M, Hoffmann JN. Visceral artery aneurysms. *Gefasschirurgie*. 2018;23(Suppl 1):19-22. doi:10.1007/s00772-018-0384-x

4. Ibrahim W, Al Safran Z, Hasan H, Zeid WA. Endovascular management of may-thurner syndrome. *Ann Vasc Dis*. 2012;5(2):217-21. doi:10.3400/avd.cr.12.00007

5. Abe T, Kai M, Miyoshi O, Nagaie T. Idiopathic Retroperitoneal Hematoma. *Case Rep Gastroenterol*. Sep 11 2010;4(3):318-322. doi:10.1159/000320590

6. Wanhainen A, Verzini F, Van Herzeele I, et al. Editor's Choice - European Society for Vascular Surgery (ESVS) 2019 Clinical Practice Guidelines on the Management of Abdominal Aorto-iliac Artery

Aneurysms. *Eur J Vasc Endovasc Surg.* Jan 2019;57(1):8-93. doi:10.1016/j.ejvs.2018.09.020
7. American College of Radiology. ACR Appropriateness Criteria[®] Imaging of Mesenteric Ischemia. American College of Radiology. Updated 2018. Accessed November 19, 2022.

https://acsearch.acr.org/docs/70909/Narrative/

8. Kadian-Dodov D, Gornik HL, Gu X, et al. Dissection and Aneurysm in Patients With Fibromuscular Dysplasia: Findings From the U.S. Registry for FMD. *J Am Coll Cardiol*. Jul 12 2016;68(2):176-85. doi:10.1016/j.jacc.2016.04.044

9. Chu LC, Johnson PT, Dietz HC, Fishman EK. CT angiographic evaluation of genetic vascular disease: role in detection, staging, and management of complex vascular pathologic conditions. *AJR Am J Roentgenol*. May 2014;202(5):1120-9. doi:10.2214/ajr.13.11485

10. MacCarrick G, Black JH, 3rd, Bowdin S, et al. Loeys-Dietz syndrome: a primer for diagnosis and management. *Genet Med*. Aug 2014;16(8):576-87. doi:10.1038/gim.2014.11

11. Harvin HJ, Verma N, Nikolaidis P, et al. ACR Appropriateness Criteria([®]) Renovascular Hypertension. *J Am Coll Radiol*. Nov 2017;14(11s):S540-s549. doi:10.1016/j.jacr.2017.08.040

12. Hartman RP, Kawashima A. Radiologic evaluation of suspected renovascular hypertension. *Am Fam Physician*. Aug 1 2009;80(3):273-9.

13. Tullus K, Roebuck DJ, McLaren CA, Marks SD. Imaging in the evaluation of renovascular disease. *Pediatr Nephrol*. Jun 2010;25(6):1049-56. doi:10.1007/s00467-009-1320-9

14. Mazhar HR, Aeddula NR. Renal Vein Thrombosis. *StatPearls*. StatPearls Publishing Copyright © 2021, StatPearls Publishing LLC.; 2021.

15. Wu WL, Tzeng WS, Wu RH, et al. Comprehensive MDCT evaluation of patients with suspected May-Thurner syndrome. *AJR Am J Roentgenol*. Nov 2012;199(5):W638-45. doi:10.2214/ajr.11.8040

16. Hoshino Y, Machida M, Shimano Si, et al. Unilateral Leg Swelling: Differential Diagnostic Issue Other than Deep Vein Thrombosis. *Journal of General and Family Medicine*. 2016;17(4):311-314.



17. Bates SM, Rajasekhar A, Middeldorp S, et al. American Society of Hematology 2018 guidelines for management of venous thromboembolism: venous thromboembolism in the context of pregnancy. *Blood Adv.* Nov 27 2018;2(22):3317-3359. doi:10.1182/bloodadvances.2018024802

18. American College of Radiology. ACR Appropriateness Criteria[®] Imaging of Deep Inferior Epigastric Arteries for Surgical Planning (Breast Reconstruction Surgery). American College of Radiology. Updated 2022. Accessed February 17, 2023. https://acsearch.acr.org/docs/3101591/Narrative/

19. Kim SP, Cohalan C, Kopek N, Enger SA. A guide to (90)Y radioembolization and its dosimetry. *Phys Med*. Dec 2019;68:132-145. doi:10.1016/j.ejmp.2019.09.236

20. Chaikof EL, Dalman RL, Eskandari MK, et al. The Society for Vascular Surgery practice guidelines on the care of patients with an abdominal aortic aneurysm. *J Vasc Surg*. Jan 2018;67(1):2-77.e2. doi:10.1016/j.jvs.2017.10.044

21. Achenbach S, Delgado V, Hausleiter J, Schoenhagen P, Min JK, Leipsic JA. SCCT expert consensus document on computed tomography imaging before transcatheter aortic valve implantation (TAVI)/transcatheter aortic valve replacement (TAVR). *J Cardiovasc Comput Tomogr*. Nov-Dec 2012;6(6):366-80. doi:10.1016/j.jcct.2012.11.002

22. American College of Radiology. ACR Appropriateness Criteria[®] Imaging for Transcatheter Aortic Valve Replacement. American College of Radiology. Updated 2017. Accessed November 16, 2022. https://acsearch.acr.org/docs/3082594/Narrative/

23. Barman M. Acute aortic dissection. *ESC e-J Cardio Pract*. 2014;12(25):02Jul2014. doi:https://www.escardio.org/Journals/E-Journal-of-Cardiology-Practice/Volume-12/Acute-aortic-dissection

24. Keser G, Direskeneli H, Aksu K. Management of Takayasu arteritis: a systematic review. *Rheumatology (Oxford)*. May 2014;53(5):793-801. doi:10.1093/rheumatology/ket320

25. Khosa F, Krinsky G, Macari M, Yucel EK, Berland LL. Managing incidental findings on abdominal and pelvic CT and MRI, Part 2: white paper of the ACR Incidental Findings Committee II on vascular findings. *J Am Coll Radiol*. Oct 2013;10(10):789-94. doi:10.1016/j.jacr.2013.05.021

26. Isselbacher EM, Preventza O, III JHB, et al. 2022 ACC/AHA Guideline for the Diagnosis and Management of Aortic Disease. *Journal of the American College of Cardiology*. 2022;80(24):e223-e393. doi:doi:10.1016/j.jacc.2022.08.004

27. Clerc D, Grass F, Schäfer M, Denys A, Demartines N, Hübner M. Lower gastrointestinal bleeding-Computed Tomographic Angiography, Colonoscopy or both? *World J Emerg Surg*. 2017;12:1. doi:10.1186/s13017-016-0112-3



POLICY HISTORY

Date	Summary
March 2023	 Aneurysm: specified guidance on initial imaging and screening intervals with emphasis on requiring ultrasound on initial imaging and indications for advanced imaging, specified guidance on post-repair imaging Other vascular abnormalities: clarified indication for non-aortic vascular conditions Transplant: added section General Information moved to beginning of guideline with added statement on clinical indications not addressed in this guideline Added statement regarding further evaluation of indeterminate findings on prior imaging Aligned sections across body imaging guidelines
April 2022	 Added indication for UPJ surgery Added "(abdomen and pelvis MRA when CTA is inconclusive or cannot be performed)" to follow-up for EVAR and AAA Added Y90 indication



Reviewed / Approved by NIA Clinical Guideline Committee

Disclaimer: National Imaging Associates, Inc. (NIA) authorization policies do not constitute medical advice and are not intended to govern or otherwise influence the practice of medicine. These policies are not meant to supplant your normal procedures, evaluation, diagnosis, treatment and/or care plans for your patients. Your professional judgement must be exercised and followed in all respects with regard to the treatment and care of your patients. These policies apply to all Evolent Health LLC subsidiaries including, but not limited to, National Imaging Associates ("NIA"). The policies constitute only the reimbursement and coverage guidelines of NIA. Coverage for services varies for individual members in accordance with the terms and conditions of applicable Certificates of Coverage, Summary Plan Descriptions, or contracts with governing regulatory agencies. NIA reserves the right to review and update the guidelines at its sole discretion. Notice of such changes, if necessary, shall be provided in accordance with the terms and conditions of provider agreements and any applicable laws or regulations.





*National Imaging Associates, Inc.	
Clinical guidelines	Original Date: July 2007
CT (VIRTUAL) COLONOSCOPY DIAGNOSTIC	
CPT Codes: 74261, 74262	Last Revised Date: April 2023
Guideline Number: NIA_CG_033-1	Implementation Date: January 2024

GENERAL INFORMATION

- It is an expectation that all patients receive care/services from a licensed clinician. All appropriate supporting documentation, including recent pertinent office visit notes, laboratory data, and results of any special testing must be provided. If applicable: All prior relevant imaging results and the reason that alternative imaging cannot be performed must be included in the documentation submitted.
- Where a specific clinical indication is not directly addressed in this guideline, medical necessity determination will be made based on widely accepted standard of care criteria. These criteria are supported by evidence-based or peer-reviewed sources such as medical literature, societal guidelines and state/national recommendations.

INDICATIONS FOR DIAGNOSTIC CT COLONOGRAPHY (VIRTUAL COLONOSCOPY)

For diagnostic (symptomatic patient) evaluation when conventional colonoscopy is contraindicated or could not be completed¹⁻³

- Patient had failed or incomplete colonoscopy
- Patient has an obstructive colorectal cancer
- When colonoscopy is medically contraindicated or not possible (e.g., patient is unable to undergo sedation or has medical conditions such as a recent myocardial infarction, recent colonic surgery, a bleeding disorder, or severe lung and/or heart disease)
- For a 3-year follow-up when at least one polyp of 6 mm in diameter detected at CTC if patient does not undergo polypectomy (or is unwilling or unable to undergo colonoscopy)

Other Indications

Further evaluation of indeterminate findings on prior imaging (unless follow up is otherwise specified within the guideline):

• For initial evaluation of an inconclusive finding on a prior imaging report that requires further clarification

Page **1** of **5** CT (Virtual) Colonoscopy Diagnostic • One follow-up exam of a prior indeterminate MR/CT finding to ensure no suspicious interval change has occurred. (No further surveillance unless specified as highly suspicious or change was found on last follow-up exam.)

BACKGROUND

Computed tomographic (CT) colonography, also referred to as virtual colonoscopy, is used to examine the colon and rectum to detect abnormalities such as polyps and cancer. Polyps may be adenomatous (which have the potential to become malignant) or completely benign.

Colorectal cancer (CRC) is the third most common cancer and the second most common cause of cancer death in the United States. Symptoms include blood in the stool, change in bowel habit, abdominal pain, and unexplained weight loss.

Relative contraindications to CTC include symptomatic acute colitis, acute diarrhea, recent acute diverticulitis, recent colorectal surgery, symptomatic colon-containing abdominal wall hernia, and small bowel obstruction. It is not indicated in routine follow-up of inflammatory bowel disease, hereditary polyposis or non-polyposis cancer syndromes, evaluation of anal disease, or the pregnant or potentially pregnant patient. For all high-risk individuals, colonoscopy is preferred.

In addition to its use as a diagnostic test in symptomatic patients, CT colonography may be used in asymptomatic patients with a high risk of developing colorectal cancer. Conventional colonoscopy is the main method currently used for examining the colon.

OVERVIEW

Request for a follow-up study - A follow-up study may be needed to help evaluate a patient's progress after treatment, procedure, intervention, or surgery. Documentation requires a medical reason that clearly indicates why additional imaging is needed for the type and area(s) requested.



REFERENCES

1. American College of Radiology. ACR Appropriateness Criteria® Colorectal Cancer Screening. American College of Radiology. Updated 2018. Accessed December 29, 2022. https://acsearch.acr.org/docs/69469/Narrative/

2. NCCN Clinical Practice Guidelines in Oncology (NCCN Guidelines): Colorectal Cancer Screening Version 3.2022. National Comprehensive Cancer Network (NCCN). Updated September 30, 2022. Accessed December 29, 2022.

https://www.nccn.org/professionals/physician_gls/pdf/colorectal_screening.pdf 3. Rex DK, Boland CR, Dominitz JA, et al. Colorectal Cancer Screening: Recommendations for Physicians and Patients from the U.S. Multi-Society Task Force on Colorectal Cancer. *Am J Gastroenterol*. Jul 2017;112(7):1016-1030. doi:10.1038/ajg.2017.174



POLICY HISTORY

Date	Summary
April 2023	 General Information moved to beginning of guideline with added statement on clinical indications not addressed in this guideline Added statement regarding further evaluation of indeterminate findings on prior imaging
April 2022	Updated references



Reviewed / Approved by NIA Clinical Guideline Committee

Disclaimer: National Imaging Associates, Inc. (NIA) authorization policies do not constitute medical advice and are not intended to govern or otherwise influence the practice of medicine. These policies are not meant to supplant your normal procedures, evaluation, diagnosis, treatment and/or care plans for your patients. Your professional judgement must be exercised and followed in all respects with regard to the treatment and care of your patients. These policies apply to all Evolent Health LLC subsidiaries including, but not limited to, National Imaging Associates ("NIA"). The policies constitute only the reimbursement and coverage guidelines of NIA. Coverage for services varies for individual members in accordance with the terms and conditions of applicable Certificates of Coverage, Summary Plan Descriptions, or contracts with governing regulatory agencies. NIA reserves the right to review and update the guidelines at its sole discretion. Notice of such changes, if necessary, shall be provided in accordance with the terms and conditions of provider agreements and any applicable laws or regulations.





*National Imaging Associates, Inc.	
Clinical guidelines	Original Date: July 2007
CT (VIRTUAL) COLONOSCOPY SCREENING	
CPT Codes: 74263 - Screening	Last Revised Date: April 2023
Guideline Number: NIA_CG_033-2	Implementation Date: January 2024

GENERAL INFORMATION

- It is an expectation that all patients receive care/services from a licensed clinician. All appropriate supporting documentation, including recent pertinent office visit notes, laboratory data, and results of any special testing must be provided. If applicable: All prior relevant imaging results and the reason that alternative imaging cannot be performed must be included in the documentation submitted.
- Where a specific clinical indication is not directly addressed in this guideline, medical necessity determination will be made based on widely accepted standard of care criteria. These criteria are supported by evidence-based or peer-reviewed sources such as medical literature, societal guidelines and state/national recommendations.

INDICATIONS FOR CT COLONOGRAPHY (VIRTUAL COLONOSCOPY) SCREENING

- CT (computer tomographic) colonography (CTC) is considered medically appropriate as an alternative to colonoscopy for screening asymptomatic individuals in the following settings:
 - For **average or moderate risk** individuals[‡] as defined below:
 - Age 45-75 years, for initial screening and every 5 years after initial negative screen¹⁻³
 - Screening to age 75 or ≥ 10 years of life expectancy
 - One time screening age 76-85 if no prior study has been completed (depending on comorbidities and life expectancy)
 - When colonoscopy is medically contraindicated or not possible (e.g., due to a known colonic lesion, structural abnormality, or technical difficulty, patient is unable to undergo sedation or has medical conditions such as recent myocardial infarction, recent colonic surgery, a bleeding disorder, or severe lung and/or heart disease)
 - For a patient with a first-degree family member with history of colorectal cancer or adenoma

- After a positive fecal occult blood test (FOBT) or positive fecal immunochemical test (FIT)
- For a patient at above average risk with a documented reason for not having a traditional colonoscopy

[‡]For Average or Moderate Risk Individuals:

- 50-75 years of age, Asymptomatic **AND WITHOUT** any of the following:
 - A family history of known genetic disorders that predispose them to a high lifetime risk of colorectal cancer^{1, 4-6}** (See <u>Background</u> section)
 - A personal history of inflammatory bowel disease^{1, 4-6**}

**Patients with these indications should undergo colonoscopy.

NOTE: If a polyp 6mm or larger is detected at screening CTC, and no polypectomy is done, the follow-up CTC (done at 3 years) is then considered diagnostic (rather than screening).

Other Indications

Further evaluation of indeterminate findings on prior imaging (unless follow up is otherwise specified within the guideline):

- For initial evaluation of an inconclusive finding on a prior imaging report that requires further clarification
- One follow-up exam of a prior indeterminate MR/CT finding to ensure no suspicious interval change has occurred. (No further surveillance unless specified as highly suspicious or change was found on last follow-up exam.)

BACKGROUND

The goal of CTC, sometimes referred to as CT colonography or virtual colonoscopy screening, is to reduce colorectal cancer mortality through cancer prevention and early detection. Virtual colonoscopy is an American Cancer Society-recommended screening exam that has been shown in studies in the United States and abroad to increase screening rates where offered. Virtual colonoscopy has been proven comparably accurate to colonoscopy in most people of screening age. Mandatory insurance coverage of CT colonography and the other USPSTF-recognized exams is a major step forward in the battle against colorectal cancer.⁷ CT colonography has replaced double-contrast barium enema for nearly all indications as it is more effective and better tolerated.

OVERVIEW

CTC is a minimally invasive structural examination of the colon and rectum to evaluate for colorectal polyps or neoplasms in the asymptomatic patient. These guidelines have been updated based on revised ACR Appropriateness Criteria[®] for Colorectal Cancer Screening for



average or moderate risk individuals, which references the American College of Radiology Imaging Network (ACRIN) National CTC Trial. ACRIN is the largest multicenter trial to date with 2,531 asymptomatic patients included. The per patient sensitivity for detecting adenomas >6 mm was 78%, \geq 10 mm was 84%. Of the 105 references used for this revised 2018 ACR guideline, 98 are categorized as diagnostic references. The 2022 NCCN guidelines recommend CT colonography every 5 years with a sensitivity of 86%-100% for colorectal cancer (colonoscopy 94.7%), and specificity of 88% (polyps \geq 6 mm) to 94% (polyps \geq 10 mm) vs 89% (polyps \geq 10 mm) to 94% (polyps \geq for colonoscopy.⁵

Relative contraindications to CTC include symptomatic acute colitis, acute diarrhea, recent acute diverticulitis, recent colorectal surgery, symptomatic colon-containing abdominal wall hernia, small bowel obstruction, Lynch syndrome, Polyposis syndromes including classical familial adenomatous polyposis, attenuated familial adenomatous polyposis, MUTYH-associated polyposis, Peutz-Jeghers syndrome, Juvenile polyposis syndrome, Cowden syndrome/PTEN hamartoma tumor syndrome, and Li-Fraumeni syndrome.⁵

It is not indicated for routine follow up of inflammatory bowel disease, hereditary polyposis or non-polyposis cancer syndromes, evaluation of anal disease, or the pregnant or potentially pregnant patient. For all high-risk individuals, colonoscopy is preferred.

Other Recommendations

It is suggested that screening begin in African Americans at age 45 years. It should also be noted that the American Cancer Society now recommends that screening be initiated starting at age 45; and recommends 6 test options for CRC screening; annual FIT or HSgFOBT (high-sensitivity, guaiac-based fecal occult blood test), mt-sDNA every three years, colonoscopy every 10 years, CTC every 5 years, and flexible sigmoidoscopy (FS) every 5 years.⁸



REFERENCES

1. American Cancer Society Guideline for Colorectal Cancer Screening. American Cancer Society. Updated November 17, 2020. Accessed December 29, 2022.

https://www.cancer.org/cancer/colon-rectal-cancer/detection-diagnosis-staging/acs-recommendations.html

 Force UPST. Screening for Colorectal Cancer: US Preventive Services Task Force Recommendation Statement. *JAMA*. 2021;325(19):1965-1977. doi:10.1001/jama.2021.6238
 Davidson KW, Barry MJ, Mangione CM, et al. Screening for Colorectal Cancer: US Preventive Services Task Force Recommendation Statement. *Jama*. May 18 2021;325(19):1965-1977. doi:10.1001/jama.2021.6238

4. American College of Radiology (ACR), Society of Abdominal Radiology (SAR), Society of Computed Body Tomography & Magnetic Resonance (SCBT-MR). ACR-SAR-SCBT-MR practice parameter for the performance of computed tomography (CT) colonography in adults. American College of Radiology. Updated 2019. Accessed December 29, 2022. https://www.acr.org/-/media/ACR/Files/Practice-Parameters/ct-colonog.pdf

5. NCCN Clinical Practice Guidelines in Oncology (NCCN Guidelines): Colorectal Cancer Screening Version 3.2022. National Comprehensive Cancer Network (NCCN). Updated September 30, 2022. Accessed December 29, 2022.

https://www.nccn.org/professionals/physician_gls/pdf/colorectal_screening.pdf 6. Rex DK, Boland CR, Dominitz JA, et al. Colorectal Cancer Screening: Recommendations for Physicians and Patients from the U.S. Multi-Society Task Force on Colorectal Cancer. *Am J Gastroenterol*. Jul 2017;112(7):1016-1030. doi:10.1038/ajg.2017.174

7. Bibbins-Domingo K, Grossman DC, Curry SJ, et al. Screening for Colorectal Cancer: US Preventive Services Task Force Recommendation Statement. *Jama*. Jun 21 2016;315(23):2564-2575. doi:10.1001/jama.2016.5989

8. Wolf AMD, Fontham ETH, Church TR, et al. Colorectal cancer screening for average-risk adults: 2018 guideline update from the American Cancer Society. *CA Cancer J Clin*. Jul 2018;68(4):250-281. doi:10.3322/caac.21457



POLICY HISTORY

Date	Summary
April 2023	Updated references
	 General Information moved to beginning of guideline with added statement on clinical indications not addressed in this guideline Added statement regarding further evaluation of indeterminate findings on prior imaging
April 2022	Updated references



*National Imaging Associates, Inc. (NIA) is a subsidiary of Evolent Health LLC. © 2007-2024 National Imaging Associates, Inc., All Rights Reserved.

Reviewed / Approved by NIA Clinical Guideline Committee

Disclaimer: National Imaging Associates, Inc. (NIA) authorization policies do not constitute medical advice and are not intended to govern or otherwise influence the practice of medicine. These policies are not meant to supplant your normal procedures, evaluation, diagnosis, treatment and/or care plans for your patients. Your professional judgement must be exercised and followed in all respects with regard to the treatment and care of your patients. These policies apply to all Evolent Health LLC subsidiaries including, but not limited to, National Imaging Associates ("NIA"). The policies constitute only the reimbursement and coverage guidelines of NIA. Coverage for services varies for individual members in accordance with the terms and conditions of applicable Certificates of Coverage, Summary Plan Descriptions, or contracts with governing regulatory agencies. NIA reserves the right to review and update the guidelines at its sole discretion. Notice of such changes, if necessary, shall be provided in accordance with the terms and conditions of provider agreements and any applicable laws or regulations.





*National Imaging Associates, Inc.	
Clinical guidelines	Original Date: January 2016
FETAL MRI	
CPT Codes: 74712, +74713	Last Revised Date: March 2023
Guideline Number: NIA_CG_110	Implementation Date: January 2024

GENERAL INFORMATION

- It is an expectation that all patients receive care/services from a licensed clinician. All
 appropriate supporting documentation, including recent pertinent office visit notes, laboratory
 data, and results of any special testing must be provided. If applicable: All prior relevant imaging
 results and the reason that alternative imaging cannot be performed must be included in the
 documentation submitted.
- Where a specific clinical indication is not directly addressed in this guideline, medical necessity
 determination will be made based on widely accepted standard of care criteria. These criteria
 are supported by evidence-based or peer-reviewed sources such as medical literature, societal
 guidelines and state/national recommendations.

(For evaluating the placenta or imaging the maternal pelvis without need for fetal assessment, use the Pelvic MRI guideline NIA_CG_037)

INDICATIONS

 To better define or confirm a known or suspected abnormality of the fetus after ultrasound has been performed ¹ or when fetal surgery is planned, and/or to make a decision about therapy, delivery or to advise the family about prognosis^{2,3}

Safety guidelines and possible contraindications

There are no documented fetal indications for the use of MRI contrast, but there may be rare instances where contrast is considered potentially helpful in assessing the pregnant patient's anatomy or pathology. However, its use is controversial with uncertainty surrounding the risk of possible fetal effects because gadolinium is water-soluble and can cross the placenta.

The decision to administer contrast must be made on a case-by-case basis by the attending radiologist who will discuss with the patient and assess the risk-benefit ratio for that patient. The decision to administer a gadolinium-based MR contrast agent to pregnant patients should be accompanied by a well-documented and thoughtful risk-benefit analysis.⁴

BACKGROUND

MRI not only contributes to diagnosis, but also serves as an important guide to treatment, delivery planning, and counseling. However, sonography is the screening modality of choice in the fetus. The advantage of MRI over ultrasound is its ability to image deep soft tissue structures without relying on the skill of the operator or limitations of patient body habitus.

Fetal MRI should be performed only for a valid medical reason and only after careful consideration of sonographic findings or family history of an abnormality for which screening with MRI might be beneficial. Before 18 weeks gestational age, a fetal MRI may not provide additional diagnostic information due to the small size of the fetus and fetal movement when compared with sonography. The need for early diagnosis should be balanced against the advantages of improved resolution later in pregnancy, with the choice dependent on the anomalies to be assessed.

According to the American College of Obstetricians and Gynecologists' Committee on Obstetric Practice, the preponderance of animal studies demonstrates no risk of teratogenesis to the fetus, and tissue heating from MRI scanners is negligible near the uterus. Furthermore, in human studies of patients undergoing MRI, there have been no acoustic injuries to the fetus during prenatal MRI. Currently there is no documentation of deleterious effects of MRI at 1.5T and 3T on the developing fetus.²





REFERENCES

1. Prayer D, Malinger G, Brugger PC, et al. ISUOG Practice Guidelines: performance of fetal magnetic resonance imaging. *Ultrasound Obstet Gynecol*. May 2017;49(5):671-680. doi:10.1002/uog.17412

2. ACR-SPR Practice Parameter for the Safe and Optimal Performance of Fetal Magnetic Resonance Imaging (MRI). American College of Radiology (ACR), Society for Pediatric Radiology (SPR). Updated 2020. Accessed November 13, 2022. https://www.acr.org/-

/media/ACR/Files/Practice-Parameters/MR-Fetal.pdf

3. Stout JN, Bedoya MA, Grant PE, Estroff JA. Fetal Neuroimaging Updates. *Magn Reson Imaging Clin N Am*. Nov 2021;29(4):557-581. doi:10.1016/j.mric.2021.06.007

4. Committee Opinion Number 723: Guidelines for diagnostic imaging during pregnancy and lactation. American College of Obstetricians and Gynecologists (ACOG). Updated October 2017. Accessed November 13, 2022. https://www.acog.org/Clinical-Guidance-and-

Publications/Committee-Opinions/Committee-on-Obstetric-Practice/Guidelines-for-Diagnostic-Imaging-During-Pregnancy-and-Lactation



POLICY HISTORY

Date	Summary
March 2023	Modified background
	 General Information moved to beginning of guideline with added statement on clinical indications not addressed in this guideline Updated references Removed Additional Resources
April 2022	Updated background section



Reviewed / Approved by NIA Clinical Guideline Committee

Disclaimer: National Imaging Associates, Inc. (NIA) authorization policies do not constitute medical advice and are not intended to govern or otherwise influence the practice of medicine. These policies are not meant to supplant your normal procedures, evaluation, diagnosis, treatment and/or care plans for your patients. Your professional judgement must be exercised and followed in all respects with regard to the treatment and care of your patients. These policies apply to all Evolent Health LLC subsidiaries including, but not limited to, National Imaging Associates ("NIA"). The policies constitute only the reimbursement and coverage guidelines of NIA. Coverage for services varies for individual members in accordance with the terms and conditions of applicable Certificates of Coverage, Summary Plan Descriptions, or contracts with governing regulatory agencies. NIA reserves the right to review and update the guidelines at its sole discretion. Notice of such changes, if necessary, shall be provided in accordance with the terms and conditions of provider agreements and any applicable laws or regulations.





*National Imaging Associates, Inc.	
Clinical guidelines	Original Date: March 26, 2008
HEART MRI	
CPT Codes: 75557, 75559, 75561, 75563 +75565	Last Revised Date: April 2023
Guideline Number: NIA_CG_028	Implementation Date: January 2024

GENERAL INFORMATION

- It is an expectation that all patients receive care/services from a licensed clinician. All
 appropriate supporting documentation, including recent pertinent office visit notes, laboratory
 data, and results of any special testing must be provided. If applicable: All prior relevant imaging
 results and the reason that alternative imaging cannot be performed must be included in the
 documentation submitted.
- Where a specific clinical indication is not directly addressed in this guideline, medical necessity
 determination will be made based on widely accepted standard of care criteria. These criteria
 are supported by evidence-based or peer-reviewed sources such as medical literature, societal
 guidelines and state/national recommendations.

INDICATIONS FOR CARDIAC MAGNETIC RESONANCE (CMR)

See Legislative Requirements for specific mandates in Washington State

Cardiomyopathy & Heart Failure^{1, 2,3}

- To assess systolic and diastolic function in the evaluation of a newly diagnosed cardiomyopathy
- Suspected infiltrative disease such as amyloidosis, sarcoidosis⁴, hemochromatosis, or endomyocardial fibrosis if PET has not been performed
- Suspected inherited or acquired cardiomyopathy
- Diagnosis of acute myocarditis, with suspicion based upon new, unexplained findings such as:
 - Rise in troponin not clearly due to acute myocardial infarction
 - Change in ECG suggesting acute myocardial injury or pericarditis, without evident myocardial infarction
- Assessment of hypertrophic cardiomyopathy⁵

Page **1** of **14** Heart MRI

*National Imaging Associates, Inc. (NIA) is a subsidiary of Evolent Health LLC. © 2008-2024 National Imaging Associates, Inc., All Rights Reserved.

- When TTE is inadequate for diagnosis, management or operative planning, or when tissue characterization (degree of fibrosis) will impact indications for ICD
- For patients with LVH when there is a suspicion of alternative diagnoses, including infiltrative or storage disease as well as athlete's heart
- For patients who are not otherwise as high risk for SCD, in whom the decision to proceed with an ICD is uncertain after assessment (which includes personal/family history, echocardiography), and CMR imaging is beneficial to assess for maximum LV wall thickness, ejection fraction (EF), LV apical aneurysm, and extent of myocardial fibrosis with LGE
- For patients with obstructive HCM in whom the autonomic mechanism of obstruction is inconclusive on echocardiography, CMR is indicated for selection and planning of SRT (septal reduction therapy)
- For patients with HCM, repeat imaging on a periodic basis (every 3-5 years) for the purpose of SCD risk stratification to evaluate changes in LGE, EF, development of apical aneurysm or LV wall thickness
- Arrhythmogenic right ventricular cardiomyopathy to aid in identification and diagnosis (assessment of myocardial fat, fibrosis, and RV tissue characteristics), based upon reason for suspicion, such as:
 - Nonsustained ventricular tachycardia (VT)
 - Unexplained syncope
 - o ECG abnormalities
 - First-degree relatives with positive genotype for ARVD
- Noncompaction cardiomyopathy to aid in the diagnosis (measurement of compacted to noncompacted myocardium) when TTE is suggestive
- Clinical symptoms and signs consistent with a cardiac diagnosis known to cause presyncope/syncope (including, but not limited to, hypertrophic cardiomyopathy)
- Pulmonary hypertension in the absence of severe valvular disease

Valvular Heart Disease

Page **2** of **14** Heart MRI

- Evaluation of valvular stenosis, regurgitation, or valvular masses when transthoracic echocardiography (TTE) is inadequate⁶
- Pre-TAVR assessment if the patient has not undergone cardiac CT⁷
- Prior to transcatheter mitral valve intervention, when TTE and TEE result in uncertain assessment of the severity of mitral regurgitation^{8, 9}
- Suspected clinically significant bioprosthetic valvular dysfunction and inadequate images from TTE and TEE⁶

Evaluation of Intra- and Extra-Cardiac Structures

- Initial evaluation of cardiac mass, suspected tumor or thrombus, or potential cardiac source of emboli
- Re-evaluation of intracardiac mass when findings would change therapy



*National Imaging Associates, Inc. (NIA) is a subsidiary of Evolent Health LLC. © 2008-2024 National Imaging Associates, Inc., All Rights Reserved.

- Evaluation of pericardial disease to provide structural and functional assessment and differentiate constrictive vs restrictive physiology
- Assessment of left ventricular pseudoaneurysm, when TTE was inadequate
- Identification and characteristics of coronary aneurysms or anomalous coronary arteries

Pre-procedure Evaluation for Closure of ASD or PFO

- For assessment of atrial septal anatomy and atrial septal aneurysm
- For assessment of suitability for percutaneous device closure

Assessment Following LAA Occlusion

- For surveillance at 45 days or FDA guidance, if TEE or Heart CT was not done, to assess:
 - o Device stability
 - o Device leaks
 - To exclude device migration

Pre-Ablation Planning

• Evaluation of left atrium and pulmonary veins prior to radiofrequency ablation for atrial fibrillation, if cardiac CT has not been done

Aortic Pathology

Page **3** of **14** Heart MRI

- CT, MR, or echocardiogram can be used for screening and follow-up, with CT and MR preferred for imaging beyond the proximal ascending thoracic aorta
- Screening of first-degree relatives with a history of thoracic aortic aneurysm or dissection
- Six-month follow-up after initial diagnosis of thoracic aortic aneurysm to measure rate of change
- Annual follow-up for an enlarged thoracic aortic aneurysm (usually defined as > 4.4.cm)
- Biannual (2x/year) follow-up of enlarged aortic root or showing growth rate ≥ 0.5 cm/year
- Screening of first-degree relative with a bicuspid aortic valve
- Re-evaluation (<1 y) of the size and morphology of the aortic sinuses and ascending aorta in patients with a bicuspid AV and an ascending aortic diameter >4 cm with 1 of the following:
 - Aortic diameter >4.5 cm
 - Rapid rate of change in aortic diameter
 - o Family history (first-degree relative) of aortic dissection
- Patients with Turner's syndrome annually if an abnormality exists; if initial study normal, can have imaging every 5 10 years¹⁰

Evaluation in patients with known or suspected connective tissue disease or genetic condition that predispose to aortic aneurysm or dissection, such as Marfan syndrome, Ehlers-Danlos or Loeys-Dietz syndrome (at the time of diagnosis and 6 months thereafter), followed by annual imaging (can be done more frequently if > 4.5 cm or rate of growth > 0.5 cm/year- up to twice per year)

Congenital Heart Disease (CHD)¹¹

- For all indications below, either CT or CMR can be done
- All lesions: evaluation prior to planned repair and evaluation for change in clinical status and/or new concerning signs or symptoms
- Patent Ductus Arteriosus: routine surveillance (1-2 years) in a patient with postprocedural aortic obstruction
- Eisenmenger Syndrome and Pulmonary Hypertension associated with CHD:
 - Evaluation due to change in pulmonary arterial hypertension-targeted therapy
 - Initial evaluation with suspicion of pulmonary hypertension following CHD surgery
- Aortic Stenosis or Regurgitation:
 - Routine surveillance (6-12 months) in a child with aortic sinus and/or ascending aortic dilation with increasing size
 - Routine surveillance (2–3 years) in a child with aortic sinus and/or ascending aortic dilation with stable size (CMR only)
- Aortic Coarctation and Interrupted Aortic Arch:
 - Routine surveillance (3–5 years) in a child or adult with mild aortic coarctation
 - Post procedure (surgical or catheter-based) routine surveillance (3–5 years) in an asymptomatic patient to evaluate for aortic arch aneurysms, in-stent stenosis, stent fracture, or endoleak
- Coronary anomalies
- Tetralogy of Fallot:
 - Postoperative routine surveillance (2–3 years) in a patient with pulmonary regurgitation and preserved ventricular function (CMR only)
 - Routine surveillance (2–3 years) in an asymptomatic patient with no or mild sequelae (CMR only)
 - Routine surveillance (2–3 years) in a patient with valvular or ventricular dysfunction, right ventricular outflow tract obstruction, branch pulmonary artery stenosis, arrhythmias, or presence of an RV-to-PA conduit
- Double Outlet Right Ventricle: Routine surveillance (3–5 years) in an asymptomatic patient with no or mild sequelae (CMR only)
- D-Loop Transposition of the Great Arteries (postoperative):
 - Routine surveillance (3–5 years) in an asymptomatic patient
 - Routine surveillance (1–2 years) in a patient with dilated aortic root with increasing size, or aortic regurgitation

*National Imaging Associates, Inc. (NIA) is a subsidiary of Evolent Health LLC. © 2008-2024 National Imaging Associates, Inc., All Rights Reserved.

Page **4** of **14** Heart MRI

- Routine surveillance (3–12 months) in a patient with ≥moderate systemic AV valve regurgitation, systemic RV dysfunction, LVOT obstruction, or arrhythmias
- Congenitally Corrected Transposition of the Great Arteries:
 - Unrepaired: routine surveillance (3–5 years) in an asymptomatic patient
 - \circ $\,$ Postoperative: routine surveillance (3–5 years) in an asymptomatic patient $\,$
 - Postoperative anatomic repair: routine surveillance (6–12 months) in a patient with valvular or ventricular dysfunction, right or left ventricular outflow tract obstruction, or presence of an RV-to-PA conduit
 - Postoperative physiological repair with VSD closure and/or LV-to-PA conduit: routine surveillance (3–12 months) in a patient with ≥moderate systemic AV valve regurgitation, systemic RV dysfunction, and/or LV-to-PA conduit dysfunction
- Truncus Arteriosus: routine surveillance (1–2 years) in an asymptomatic child or adult with ≥ moderate truncal stenosis and/or regurgitation
- Single-Ventricle Heart Disease:
 - Postoperative routine surveillance (1–2 years) in an asymptomatic patient
 - Routine surveillance (1–2 years) in an asymptomatic adult postoperative Stage 2 palliation (CMR only)
- Ebstein's anomaly and Tricuspid Valve dysplasia (only CMR indicated):
 - Evaluation prior to planned repair and evaluation for change in clinical status and/or new concerning signs or symptoms
- Pulmonary Stenosis (only CMR indicated)
 - Unrepaired: routine surveillance (3–5 years) in an asymptomatic adult with PS and pulmonary artery dilation
 - Postprocedural (surgical or catheter-based): routine surveillance (1–3 years) in an asymptomatic adult with moderate or severe sequelae
- Pulmonary Atresia (postprocedural complete repair): routine surveillance (1−3 years) in an asymptomatic adult with ≥ moderate sequelae

Coronary Artery Disease Evaluation (CMR as an alternative to pharmacologic MPI)

CMR, which is done pharmacologically, is used for the assessment of coronary artery disease, and can be performed if the patient would otherwise be a candidate for a pharmacologic MPI.

- If the patient can walk and is having an MPI for another reason (LBBB, CABG, etc.), MPI is chosen over CMR
- Assessment of LV wall motion to identify patients with akinetic segments that would benefit from coronary revascularization
- To identify the extent and location of myocardial necrosis in patients with chronic or acute ischemic heart disease
- Follow-up of known CAD

Page **5** of **14** Heart MRI

• Coronary stenosis of unclear significance on previous coronary angiography ^{3, 12}



 To diagnose microvascular dysfunction in patients with persistent stable anginal chest pain with suspected ischemia and nonobstructive coronary artery disease (INOCA) as documented in provider notes (no MPI diversion required). ¹³

LEGISLATIVE REQUIREMENTS

Washington State

- Health Technology Clinical Committee (HTCC) findings Washington State, HCA Issue #34297
 - Cardiac Magnetic Resonance Angiography (CMRA) is a covered benefit for adults and children with known or suspected coronary vessel anomalies or congenital heart disease.
 - CMRA is a **covered benefit with conditions** for stable symptomatic adults with known or suspected Coronary Artery Disease (CAD).
 - Limitations of Coverage: CMRA should not be a first line diagnostic tool in patients with stable symptoms consistent with CAD. CMRA is covered with conditions for stable symptomatic adults with known or suspected CAD when the following conditions are met:
 - In consultation with a cardiologist, AND
 - The patient is unable to tolerate or safely participate in other noninvasive anatomic or functional testing.
- CMRA is **not a covered service** in Coronary Artery Bypass Graft (CABG) patients without CAD symptoms, or in those requiring cardiac lead placement unless cardiac vascular anomalies are suspected.
- Echocardiography continues to be the first tool to rule out medical issues and CMRA is only appropriate if clinical questions are not answered.

Source: Washington State Health Care Authority¹⁴, June 1, 2023

BACKGROUND¹⁵

Page 6 of 14 Heart MRI

- CMR is an imaging modality used to assess cardiac or vascular anatomy, function, perfusion, and tissue characteristics in a single examination. In lesions affecting the right heart, CMR provides excellent visualization and volume determination regardless of RV shape. This is particularly useful in patients with congenital heart disease
- CMR Safety¹⁶⁻¹⁹

Since many cardiac patients have cardiac implanted electrical devices, the risk of CMR to the patient and the device must be weighed against the benefit to the patient in terms of clinical value in optimal management.

Cardiac magnetic imaging (CMR) is often required when transthoracic echocardiography (TTE) and transesophageal echocardiography (TEE) provide inadequate imaging data.

Stress CMR for assessment of coronary artery disease (CAD) is performed pharmacologically either as:

- Vasodilator perfusion imaging with gadolinium contrast; OR
- Dobutamine inotropic wall motion (ventriculography)

With respect to CAD evaluation, since CMR is only pharmacologic (non-exercise stress), and stress echocardiography (SE) or myocardial perfusion imaging (MPI) provide similar information about CAD:

- Requests for stress CMR require **diversion** to exercise SE first, and to exercise MPI second.
- **Exemptions** for the diversion to SE or exercise MPI:
 - If body habitus or marked obesity (e.g., BMI ≥ 40) would interfere significantly with imaging with SE and MPI²⁰
 - Evaluation of young (< 55 years old) patients with documented complex CAD, who are likely to need frequent non-invasive coronary ischemia evaluation and/or frequent radiation exposure from other testing²¹

OVERVIEW

CMR in CORONARY ARTERY DISEASE (CAD)^{12, 22, 23}

Stable patients without known CAD fall into 2 categories^{12, 22, 23}:

- Asymptomatic, for whom global risk of CAD events can be determined from coronary risk factors, using calculators available online
- **Symptomatic,** for whom we estimate the pretest probability that their chest-related symptoms are due to clinically significant (≥ 50%) CAD (below):

The 3 Types of Chest Pain or Discomfort

- Typical Angina (Definite) is defined as including all 3 characteristics:
 - Substernal chest pain or discomfort with characteristic quality and duration
 - Provoked by exertion or emotional stress
 - Relieved by rest and/or nitroglycerine
- Atypical Angina (Probable) has only 2 of the above characteristics
- Nonanginal Chest Pain/Discomfort has only 0 1 of the above characteristics

The medical record should provide enough detail to establish the type of chest pain. From those details, The Pretest Probability of obstructive CAD is estimated from the <u>Diamond</u> <u>Forrester Table</u> below, recognizing that in some cases multiple additional coronary risk factors could increase pretest probability¹²:



Diamond Forrester Table

Age (Years)	Gender	Typical/Definite Angina Pectoris	Atypical/Probable Angina Pectoris	Nonanginal Chest Pain
< 20	Men	Intermediate	Intermediate	Low
≤ 39	Women	Intermediate	Very low	Very low
10 10	Men	High	Intermediate	Intermediate
40 – 49	Women	Intermediate	Low	Very low
	Men	High	Intermediate	Intermediate
50 – 59	Women	Intermediate	Intermediate	Low
> 0	Men	High	Intermediate	Intermediate
≥ 60	Women	High	Intermediate	Intermediate

- Very low: < 5% pretest probability of CAD, usually not requiring stress evaluation²²
- Low: 5 10% pretest probability of CAD
- Intermediate: 10% 90% pretest probability of CAD
- **High:** > 90% pretest probability of CA

For additional information on stress imaging, please refer to NIA guideline CG 024 Myocardial Perfusion Imaging (aka Nuclear Cardiac Imaging Study).

Abbreviations

ARVD/C	Arrhythmogenic right ventricular dysplasia/cardiomyopathy
ASD	Atrial septal defect
CABG	Coronary artery bypass grafting surgery
CAD	Coronary artery disease
CMR	Cardiac magnetic resonance (imaging)
СТ	Computed tomography
ECG	Electrocardiogram
EF	Ejection fraction
HCM	Hypertrophic cardiomyopathy
ICD	Implantable cardioverter-defibrillator
LAA	Left atrial appendage
LBBB	Left bundle-branch block
LGE	Late gadolinium enhancement
LV	Left ventricle
LVH	Left ventricular hypertrophy
LVOT	Left ventricular outflow
MPI	Myocardial perfusion imaging
MR	Mitral regurgitation
MR(I)	Magnetic resonance (imaging)
PA	Pulmonary artery
PET	Positron emission tomography
PFO	Patent foramen ovale
PS	Pulmonary stenosis
RV	Right ventricle
SCD	Sudden cardiac death
SE	Stress echocardiography
SRT	Septal reduction therapy
TAVR	Transcatheter Aortic Valve Replacement
TTE	Transthoracic Echo
TEE	Transesophageal Echo
VT	Ventricular tachycardia



REFERENCES

1. Doherty JU, Kort S, Mehran R, et al. ACC/AATS/AHA/ASE/ASNC/HRS/SCAI/SCCT/SCMR/STS 2019 Appropriate Use Criteria for Multimodality Imaging in the Assessment of Cardiac Structure and Function in Nonvalvular Heart Disease: A Report of the American College of Cardiology Appropriate Use Criteria Task Force, American Association for Thoracic Surgery, American Heart Association, American Society of Echocardiography, American Society of Nuclear Cardiology, Heart Rhythm Society, Society for Cardiovascular Angiography and Interventions, Society of Cardiovascular Computed Tomography, Society for Cardiovascular Magnetic Resonance, and the Society of Thoracic Surgeons. *J Am Coll Cardiol*. Feb 5 2019;73(4):488-516. doi:10.1016/j.jacc.2018.10.038

2. Patel MR, White RD, Abbara S, et al. 2013 ACCF/ACR/ASE/ASNC/SCCT/SCMR appropriate utilization of cardiovascular imaging in heart failure: a joint report of the American College of Radiology Appropriateness Criteria Committee and the American College of Cardiology Foundation Appropriate Use Criteria Task Force. *J Am Coll Cardiol*. May 28 2013;61(21):2207-31. doi:10.1016/j.jacc.2013.02.005

3. Heidenreich PA, Bozkurt B, Aguilar D, et al. 2022 AHA/ACC/HFSA Guideline for the Management of Heart Failure: Executive Summary: A Report of the American College of Cardiology/American Heart Association Joint Committee on Clinical Practice Guidelines. *Circulation*. May 3 2022;145(18):e876-e894. doi:10.1161/cir.000000000001062

4. Birnie DH, Sauer WH, Bogun F, et al. HRS expert consensus statement on the diagnosis and management of arrhythmias associated with cardiac sarcoidosis. *Heart Rhythm*. Jul 2014;11(7):1305-23. doi:10.1016/j.hrthm.2014.03.043

 Ommen SR, Mital S, Burke MA, et al. 2020 AHA/ACC Guideline for the Diagnosis and Treatment of Patients With Hypertrophic Cardiomyopathy: A Report of the American College of Cardiology/American Heart Association Joint Committee on Clinical Practice Guidelines. *J Am Coll Cardiol*. Dec 22 2020;76(25):e159-e240. doi:10.1016/j.jacc.2020.08.045
 Doherty JU, Kort S, Mehran R, Schoenhagen P, Soman P.

ACC/AATS/AHA/ASE/ASNC/HRS/SCAI/SCCT/SCMR/STS 2017 Appropriate Use Criteria for Multimodality Imaging in Valvular Heart Disease: A Report of the American College of Cardiology Appropriate Use Criteria Task Force, American Association for Thoracic Surgery, American Heart Association, American Society of Echocardiography, American Society of Nuclear Cardiology, Heart Rhythm Society, Society for Cardiovascular Angiography and Interventions, Society of Cardiovascular Computed Tomography, Society for Cardiovascular Magnetic Resonance, and Society of Thoracic Surgeons. *J Am Coll Cardiol*. Sep 26 2017;70(13):1647-1672. doi:10.1016/j.jacc.2017.07.732

7. Otto CM, Kumbhani DJ, Alexander KP, et al. 2017 ACC Expert Consensus Decision Pathway for Transcatheter Aortic Valve Replacement in the Management of Adults With Aortic Stenosis: A Report of the American College of Cardiology Task Force on Clinical Expert Consensus Documents. *J Am Coll Cardiol*. Mar 14 2017;69(10):1313-1346. doi:10.1016/j.jacc.2016.12.006 8. Bonow RO, O'Gara PT, Adams DH, et al. 2020 Focused Update of the 2017 ACC Expert Consensus Decision Pathway on the Management of Mitral Regurgitation: A Report of the



American College of Cardiology Solution Set Oversight Committee. *J Am Coll Cardiol*. May 5 2020;75(17):2236-2270. doi:10.1016/j.jacc.2020.02.005

9. Wunderlich NC, Beigel R, Ho SY, et al. Imaging for Mitral Interventions: Methods and Efficacy. *JACC Cardiovasc Imaging*. Jun 2018;11(6):872-901. doi:10.1016/j.jcmg.2018.02.024 10. Isselbacher EM, Preventza O, Black JH, et al. 2022 ACC/AHA Guideline for the Diagnosis and Management of Aortic Disease: A Report of the American Heart Association/American College of Cardiology Joint Committee on Clinical Practice Guidelines. *Circulation*. 2022;146(24):e334-e482. doi:doi:10.1161/CIR.00000000001106

11. Sachdeva R, Valente AM, Armstrong AK, et al.

ACC/AHA/ASE/HRS/ISACHD/SCAI/SCCT/SCMR/SOPE 2020 Appropriate Use Criteria for Multimodality Imaging During the Follow-Up Care of Patients With Congenital Heart Disease: A Report of the American College of Cardiology Solution Set Oversight Committee and Appropriate Use Criteria Task Force, American Heart Association, American Society of Echocardiography, Heart Rhythm Society, International Society for Adult Congenital Heart Disease, Society for Cardiovascular Angiography and Interventions, Society of Cardiovascular Computed Tomography, Society for Cardiovascular Magnetic Resonance, and Society of Pediatric Echocardiography. J Am Coll Cardiol. Feb 18 2020;75(6):657-703. doi:10.1016/j.jacc.2019.10.002

12. Wolk MJ, Bailey SR, Doherty JU, et al.

ACCF/AHA/ASE/ASNC/HFSA/HRS/SCAI/SCCT/SCMR/STS 2013 multimodality appropriate use criteria for the detection and risk assessment of stable ischemic heart disease: a report of the American College of Cardiology Foundation Appropriate Use Criteria Task Force, American Heart Association, American Society of Echocardiography, American Society of Nuclear Cardiology, Heart Failure Society of America, Heart Rhythm Society, Society for Cardiovascular Angiography and Interventions, Society of Cardiovascular Computed Tomography, Society for Cardiovascular Magnetic Resonance, and Society of Thoracic Surgeons. *J Am Coll Cardiol*. Feb 4 2014;63(4):380-406. doi:10.1016/j.jacc.2013.11.009

13. Gulati M, Levy PD, Mukherjee D, et al. 2021 AHA/ACC/ASE/CHEST/SAEM/SCCT/SCMR Guideline for the Evaluation and Diagnosis of Chest Pain: A Report of the American College of Cardiology/American Heart Association Joint Committee on Clinical Practice Guidelines. *J Am Coll Cardiol*. Nov 30 2021;78(22):e187-e285. doi:10.1016/j.jacc.2021.07.053

14. Authority WSHC. Health Technology Clinical Committee FINAL Findings and Decision: Cardiac Magnetic Resonance Angiography (CMRA). June 20, 2023 Updated March 18, 2022. Accessed June 1, 2023. https://www.hca.wa.gov/assets/program/cmra-final-findings-anddecision-2022-03-18.pdf

15. Pennell DJ. Cardiovascular magnetic resonance. *Circulation*. Feb 9 2010;121(5):692-705. doi:10.1161/circulationaha.108.811547

16. Brignole M, Auricchio A, Baron-Esquivias G, et al. 2013 ESC Guidelines on cardiac pacing and cardiac resynchronization therapy: the Task Force on cardiac pacing and resynchronization therapy of the European Society of Cardiology (ESC). Developed in collaboration with the European Heart Rhythm Association (EHRA). *Eur Heart J*. Aug 2013;34(29):2281-329. doi:10.1093/eurheartj/eht150



Indik JH, Gimbel JR, Abe H, et al. 2017 HRS expert consensus statement on magnetic resonance imaging and radiation exposure in patients with cardiovascular implantable electronic devices. *Heart Rhythm*. Jul 2017;14(7):e97-e153. doi:10.1016/j.hrthm.2017.04.025
 Nazarian S, Hansford R, Rahsepar AA, et al. Safety of Magnetic Resonance Imaging in Patients with Cardiac Devices. *N Engl J Med*. Dec 28 2017;377(26):2555-2564. doi:10.1056/NEJMoa1604267

19. Russo RJ, Costa HS, Silva PD, et al. Assessing the Risks Associated with MRI in Patients with a Pacemaker or Defibrillator. *N Engl J Med*. Feb 23 2017;376(8):755-764. doi:10.1056/NEJMoa1603265

20. Shah RV, Heydari B, Coelho-Filho O, et al. Vasodilator stress perfusion CMR imaging is feasible and prognostic in obese patients. *JACC Cardiovasc Imaging*. May 2014;7(5):462-72. doi:10.1016/j.jcmg.2013.11.011

21. Hirshfeld JW, Jr., Ferrari VA, Bengel FM, et al. 2018 ACC/HRS/NASCI/SCAI/SCCT Expert Consensus Document on Optimal Use of Ionizing Radiation in Cardiovascular Imaging-Best Practices for Safety and Effectiveness, Part 1: Radiation Physics and Radiation Biology: A Report of the American College of Cardiology Task Force on Expert Consensus Decision Pathways Developed in Collaboration With Mended Hearts. *Catheter Cardiovasc Interv*. Aug 1 2018;92(2):203-221. doi:10.1002/ccd.27660

22. Fihn SD, Gardin JM, Abrams J, et al. 2012 ACCF/AHA/ACP/AATS/PCNA/SCAI/STS guideline for the diagnosis and management of patients with stable ischemic heart disease: a report of the American College of Cardiology Foundation/American Heart Association task force on practice guidelines, and the American College of Physicians, American Association for Thoracic Surgery, Preventive Cardiovascular Nurses Association, Society for Cardiovascular Angiography and Interventions, and Society of Thoracic Surgeons. *Circulation*. Dec 18 2012;126(25):e354-471. doi:10.1161/CIR.0b013e318277d6a0

23. Montalescot G, Sechtem U, Achenbach S, et al. 2013 ESC guidelines on the management of stable coronary artery disease: the Task Force on the management of stable coronary artery disease of the European Society of Cardiology. *Eur Heart J*. Oct 2013;34(38):2949-3003. doi:10.1093/eurheartj/eht296



POLICY HISTORY

Date	Summary
April 2023	Added statement on clinical indications not addressed in this guideline
	 Added Washington State Legislative Language
February 2022	 Deleted the statement of deferral toward a stress echo, leaving the equivalency statement toward MPI Clarified the requirement for description of chest pain by adding sentence "The medical record should provide enough detail to establish the type of chest pain."
	 Changed postoperative routine surveillance for single-ventricle heart disease to 1 – 2 years in an asymptomatic patient



Reviewed / Approved by NIA Clinical Guideline Committee

Disclaimer: National Imaging Associates, Inc. (NIA) authorization policies do not constitute medical advice and are not intended to govern or otherwise influence the practice of medicine. These policies are not meant to supplant your normal procedures, evaluation, diagnosis, treatment and/or care plans for your patients. Your professional judgement must be exercised and followed in all respects with regard to the treatment and care of your patients. These policies apply to all Evolent Health LLC subsidiaries including, but not limited to, National Imaging Associates ("NIA"). The policies constitute only the reimbursement and coverage guidelines of NIA. Coverage for services varies for individual members in accordance with the terms and conditions of applicable Certificates of Coverage, Summary Plan Descriptions, or contracts with governing regulatory agencies. NIA reserves the right to review and update the guidelines at its sole discretion. Notice of such changes, if necessary, shall be provided in accordance with the terms and conditions of provider agreements and any applicable laws or regulations.

*National Imaging Associates, Inc. (NIA) is a subsidiary of Evolent Health LLC. © 2008-2024 National Imaging Associates, Inc., All Rights Reserved.



*National Imaging Associates, Inc.	
Clinical Guidelines for Coronary Artery Calcium	Original Date: January 2008
Scoring by:	
Electron-Beam Tomography (EBCT)	
OR	
Non-Contrast Coronary Computed Tomography	
(Non-contrast CCT)	
CPT Codes: 75571, S8092	Last Revised Date: April 2023
Guideline Number: NIA_CG_029	Implementation Date: January 2024

GENERAL INFORMATION

- It is an expectation that all patients receive care/services from a licensed clinician. All appropriate supporting documentation, including recent pertinent office visit notes, laboratory data, and results of any special testing must be provided. If applicable: All prior relevant imaging results and the reason that alternative imaging cannot be performed must be included in the documentation submitted.
- Where a specific clinical indication is not directly addressed in this guideline, medical necessity determination will be made based on widely accepted standard of care criteria. These criteria are supported by evidence-based or peer-reviewed sources such as medical literature, societal guidelines and state/national recommendations.

INDICATIONS FOR CORONARY ARTERY CALCIUM (CAC) TESTING¹⁻¹⁰

See <u>Legislative Requirements</u> for specific mandates in: State of New Mexico and State of Texas

CAC testing is for cardiovascular risk assessment in individuals aged 40-75 years who have an intermediate (5-19.9%) 10-year ASCVD risk based upon the ACC/AHA pooled cohort risk calculator. Documentation is required that the results of the study will affect decision making for preventative actions (i.e., statin therapy).

- Patients regardless of age can be considered for CAC testing when there is welldocumented evidence of one of the following:
 - Patients with estimated 10-year risk of less than 5%, but are suspected to be at elevated atherosclerotic cardiovascular disease (ASCVD) risk because of a major

risk factor not accounted for in the global risk equations below and consider CAC score as an adjudicator to upgrade risk: ^{4, 5, 11, 12}

- Family history of premature ASCVD
- Persistently elevated LDL-C > 160mg/dl or non-HDL-C > 190mg/dl
- Chronic kidney disease
- Metabolic syndrome
- Conditions specific to women (e.g., pre-eclampsia, premature menopause)
- Inflammatory diseases (HIV, psoriasis, RA)
- Ethnicity (e.g., South Asian ancestry)
- Persistently elevated triglycerides (> 175mg/dl)
- hsCRP > 2mg/L
- Lp(a) levels > 50mg/dl
- apoB > 130mg/dl
- ABI < 0.9
- Patients in whom statin therapy is indicated, but have intolerable adverse effects from, or are reluctant to take statin medication, in order to guide the need for alternative lipid-lowering strategies^{2, 8, 13}
- CAC scoring should be performed in asymptomatic patients. It should not be used as a diagnostic test in patients with symptoms suggestive of ischemia.
- Patients with known CAD should not be considered for calcium scoring as the results are unlikely to affect treatment.^{5, 13-15}
- CAC testing may be repeated for risk re-assessment after a minimum of 5 years, if documentation indicates it will alter management.^{4, 5, 13} It should not be repeated if the patient already has two CAC scores of zero 5 years apart or has a score ≥ 400⁴.

LEGISLATIVE REQUIREMENTS

- State of New Mexico
 - § 59A-23-7.16. Heart artery calcium scan coverage
 - Coronary calcium scan can be **approved** every 5 years with the following:
 - Individual between ages 45 and 65 years of age AND
 - Individual has an intermediate risk of developing CHD as determined by a HCP based upon a score calculated from an evidence-based algorithm widely used in the medical community to assess a person's ten-year CVD risk
 - **EBCT is approvable** once every 5 years even if individual has previously received a heart artery calcium score of ZERO
 - EBCT is not required for future scores/testing if individual receives a heart artery calcium score greater than ZERO



- At its discretion or as required by law, an insurer may offer or refuse coverage for further cardiac testing or procedures for eligible insureds based upon the results of a heart artery calcium scan
- Heart artery calcium scan means a computed tomography scan measuring coronary artery calcium for atherosclerosis and abnormal artery structure and function

Source: N.M.S.A. 1978, § 59A-23-7.16 New Mexico Legislature House Bill 126¹⁶

• State of Texas

• HB 1290 Texas Heart Attack Prevention Screening Law Sec. 1376.003

- Indications for EBCT for the detection of coronary artery calcification:
 - Male between the ages of 45 76, AND
 - o Patient is a diabetic OR
 - Has **intermediate** or **higher** risk factors (based on the Framingham risk criteria)
 - Female between the ages of 55 76, AND
 - o Patient is a diabetic OR
 - Has **intermediate** or **higher** risk factors (based on the Framingham risk criteria)

Source: Texas House Bill 1290 Sec. 1376.003¹⁷

BACKGROUND^{2, 4, 5}

Coronary artery calcium (CAC) testing is a cardiovascular risk assessment tool, applicable only to the patient without known cardiovascular disease, for the purpose of primary prevention. It is not for the patient with suspected or known cardiovascular disease, coronary or otherwise, who already requires aggressive risk factor modification.

CAC testing, by either EBCT or non-contrast CCT, provides a quantitative assessment of coronary artery calcium content in Agatston units, as an adjunct to the estimation of global risk for coronary or cardiovascular events over the next 10 years.⁷ A CAC Score > 0 is a highly specific feature of coronary atherosclerosis.

CAC score > 100 can also provide support for aspirin therapy^{5, 18} and statin therapy.¹⁹

Patients who have already manifested cardiovascular disease are already at high global risk and the Global Cardiovascular Risk Calculators are not applicable.

Risk Calculator	Website for Online Calculator
Framingham	https://reference.medscape.com/calculator/framingham-
Cardiovascular Risk	cardiovascular-disease-risk

Links to Global Cardiovascular Risk Calculators^{1, 3, 7, 20, 21}

Page **3** of **9** Electron-Beam Tomography (EBCT)

*National Imaging Associates, Inc. (NIA) is a subsidiary of Evolent Health LLC. © 2008-2024 National Imaging Associates, Inc., All Rights Reserved.



Reynolds Risk Score Can use if no diabetes	http://www.reynoldsriskscore.org/
Unique for use of family history	
Pooled Cohort Equation	http://clincalc.com/Cardiology/ASCVD/PooledCohort.aspx?example
ACC/AHA Risk Calculator	http://tools.acc.org/ASCVD-Risk-Estimator/

Page **4** of **9** Electron-Beam Tomography (EBCT)

*National Imaging Associates, Inc. (NIA) is a subsidiary of Evolent Health LLC. © 2008-2024 National Imaging Associates, Inc., All Rights Reserved.



Abbreviations

- ASCVD Atherosclerotic cardiovascular disease
- CAC Coronary artery calcium
- CAD Coronary artery disease
- CCT Cardiac computed tomography
- EBCT Electron beam computed tomography



REFERENCES

1. Arnett DK, Blumenthal RS, Albert MA, et al. 2019 ACC/AHA Guideline on the Primary Prevention of Cardiovascular Disease: A Report of the American College of Cardiology/American Heart Association Task Force on Clinical Practice Guidelines. *J Am Coll Cardiol*. Sep 10 2019;74(10):e177-e232. doi:10.1016/j.jacc.2019.03.010

2. Blankstein R, Gupta A, Rana JS, Nasir K. The Implication of Coronary Artery Calcium Testing for Cardiovascular Disease Prevention and Diabetes. *Endocrinol Metab (Seoul)*. Mar 2017;32(1):47-57. doi:10.3803/EnM.2017.32.1.47

3. Goff DC, Jr., Lloyd-Jones DM, Bennett G, et al. 2013 ACC/AHA guideline on the assessment of cardiovascular risk: a report of the American College of Cardiology/American Heart Association Task Force on Practice Guidelines. *J Am Coll Cardiol*. Jul 1 2014;63(25 Pt B):2935-2959. doi:10.1016/j.jacc.2013.11.005

4. Greenland P, Blaha MJ, Budoff MJ, Erbel R, Watson KE. Coronary Calcium Score and Cardiovascular Risk. *J Am Coll Cardiol*. Jul 24 2018;72(4):434-447. doi:10.1016/j.jacc.2018.05.027

5. Hecht H, Blaha MJ, Berman DS, et al. Clinical indications for coronary artery calcium scoring in asymptomatic patients: Expert consensus statement from the Society of Cardiovascular Computed Tomography. *J Cardiovasc Comput Tomogr*. Mar-Apr 2017;11(2):157-168. doi:10.1016/j.jcct.2017.02.010

6. Mahabadi AA, Möhlenkamp S, Lehmann N, et al. CAC Score Improves Coronary and CV Risk Assessment Above Statin Indication by ESC and AHA/ACC

Primary Prevention Guidelines. *JACC Cardiovasc Imaging*. Feb 2017;10(2):143-153. doi:10.1016/j.jcmg.2016.03.022

7. McClelland RL, Jorgensen NW, Budoff M, et al. 10-Year Coronary Heart Disease Risk Prediction Using Coronary Artery Calcium and Traditional Risk Factors: Derivation in the MESA (Multi-Ethnic Study of Atherosclerosis) With Validation in the HNR (Heinz Nixdorf Recall) Study and the DHS (Dallas Heart Study). *J Am Coll Cardiol*. Oct 13 2015;66(15):1643-53. doi:10.1016/j.jacc.2015.08.035

8. Nasir K, Bittencourt MS, Blaha MJ, et al. Implications of Coronary Artery Calcium Testing Among Statin Candidates According to American College of Cardiology/American Heart Association Cholesterol Management Guidelines: MESA (Multi-Ethnic Study of Atherosclerosis). *J Am Coll Cardiol*. Oct 13 2015;66(15):1657-68. doi:10.1016/j.jacc.2015.07.066

9. Pender A, Lloyd-Jones DM, Stone NJ, Greenland P. Refining Statin Prescribing in Lower-Risk Individuals: Informing Risk/Benefit Decisions. *J Am Coll Cardiol*. Oct 11 2016;68(15):1690-1697. doi:10.1016/j.jacc.2016.07.753

10. Piepoli MF, Hoes AW, Agewall S, et al. 2016 European Guidelines on cardiovascular disease prevention in clinical practice: The Sixth Joint Task Force of the European Society of Cardiology and Other Societies on Cardiovascular Disease Prevention in Clinical Practice (constituted by representatives of 10 societies and by invited experts)Developed with the special contribution of the European Association for Cardiovascular Prevention & Rehabilitation (EACPR). *Eur Heart J.* Aug 1 2016;37(29):2315-2381. doi:10.1093/eurheartj/ehw106



11. Grundy SM, Stone NJ, Bailey AL, et al. 2018

AHA/ACC/AACVPR/AAPA/ABC/ACPM/ADA/AGS/APhA/ASPC/NLA/PCNA Guideline on the Management of Blood Cholesterol: Executive Summary: A Report of the American College of Cardiology/American Heart Association Task Force on Clinical Practice Guidelines. *Circulation*. 06 18 2019;139(25):e1046-e1081. doi:10.1161/CIR.0000000000000624

12. Golub IS, Termeie OG, Kristo S, et al. Major Global Coronary Artery Calcium Guidelines. *JACC Cardiovasc Imaging*. Jan 2023;16(1):98-117. doi:10.1016/j.jcmg.2022.06.018

13. Michos ED, Blaha MJ, Blumenthal RS. Use of the Coronary Artery Calcium Score in Discussion of Initiation of Statin Therapy in Primary Prevention. *Mayo Clin Proc.* Dec 2017;92(12):1831-1841. doi:10.1016/j.mayocp.2017.10.001

14. Stone NJ, Robinson JG, Lichtenstein AH, et al. 2013 ACC/AHA guideline on the treatment of blood cholesterol to reduce atherosclerotic cardiovascular risk in adults: a report of the American College of Cardiology/American Heart Association Task Force on Practice Guidelines. *J Am Coll Cardiol*. Jul 1 2014;63(25 Pt B):2889-934. doi:10.1016/j.jacc.2013.11.002

15. Wilkins JT, Lloyd-Jones DM. USPSTF Recommendations for Assessment of Cardiovascular Risk With Nontraditional Risk Factors: Finding the Right Tests for the Right Patients. *Jama*. Jul 17 2018;320(3):242-244. doi:10.1001/jama.2018.9346

16. § 59A-23-7.16. Heart artery calcium scan coverage. Legislature of the State of New Mexico. Updated March 9, 2020. Accessed February 1, 2023.

https://www.nmlegis.gov/Sessions/20%20Regular/final/HB0126.pdf

17. Insurance code: Title 8. Health insurance and other health coverages. Chapter 1376. Certain tests for early detection of cardiovascular disease. Texas State Legislature. Accessed February 1, 2023. https://statutes.capitol.texas.gov/Docs/IN/htm/IN.1376.htm

18. Miedema MD, Duprez DA, Misialek JR, et al. Use of coronary artery calcium testing to guide aspirin utilization for primary prevention: estimates from the multi-ethnic study of atherosclerosis. *Circ Cardiovasc Qual Outcomes*. May 2014;7(3):453-60.

doi:10.1161/circoutcomes.113.000690

19. Mortensen MB, Falk E, Li D, et al. Statin Trials, Cardiovascular Events, and Coronary Artery Calcification: Implications for a Trial-Based Approach to Statin Therapy in MESA. *JACC Cardiovasc Imaging*. Feb 2018;11(2 Pt 1):221-230. doi:10.1016/j.jcmg.2017.01.029

20. Ridker PM, Buring JE, Rifai N, Cook NR. Development and validation of improved algorithms for the assessment of global cardiovascular risk in women: the Reynolds Risk Score. *Jama*. Feb 14 2007;297(6):611-9. doi:10.1001/jama.297.6.611

21. D'Agostino RB, Sr., Vasan RS, Pencina MJ, et al. General cardiovascular risk profile for use in primary care: the Framingham Heart Study. *Circulation*. Feb 12 2008;117(6):743-53. doi:10.1161/circulationaha.107.699579



POLICY HISTORY

Date	Summary
April 2023	Removed age limitations for CAC testing
	Added new references
	 Added statement on clinical indications not addressed in this
	guideline
June 2022	Updated state legislative requirements
February 2022	Modified indication statements to include additional examples of
	CAD risk factors
	• EBCT not to be used as test for symptoms of ischemia
	EBCT not to be used in patients with known CAD

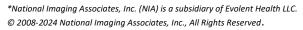



Reviewed / Approved by NIA Clinical Guideline Committee

Disclaimer: National Imaging Associates, Inc. (NIA) authorization policies do not constitute medical advice and are not intended to govern or otherwise influence the practice of medicine. These policies are not meant to supplant your normal procedures, evaluation, diagnosis, treatment and/or care plans for your patients. Your professional judgement must be exercised and followed in all respects with regard to the treatment and care of your patients. These policies apply to all Evolent Health LLC subsidiaries including, but not limited to, National Imaging Associates ("NIA"). The policies constitute only the reimbursement and coverage guidelines of NIA. Coverage for services varies for individual members in accordance with the terms and conditions of applicable Certificates of Coverage, Summary Plan Descriptions, or contracts with governing regulatory agencies. NIA reserves the right to review and update the guidelines at its sole discretion. Notice of such changes, if necessary, shall be provided in accordance with the terms and conditions of provider agreements and any applicable laws or regulations.

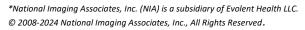





*National Imaging Associates, Inc.	
Clinical guideline	Original Date: September 1997
CT HEART	
CT HEART Congenital	
(Not including coronary arteries)	
CPT Codes: 75572, 75573	Last Revised Date: April 2023
Guideline Number: NIA_CG_025	Implementation Date: January 2024

GENERAL INFORMATION

- It is an expectation that all patients receive care/services from a licensed clinician. All appropriate supporting documentation, including recent pertinent office visit notes, laboratory data, and results of any special testing must be provided. If applicable: All prior relevant imaging results and the reason that alternative imaging cannot be performed must be included in the documentation submitted.
- Where a specific clinical indication is not directly addressed in this guideline, medical necessity determination will be made based on widely accepted standard of care criteria. These criteria are supported by evidence-based or peer-reviewed sources such as medical literature, societal guidelines and state/national recommendations.

INDICATIONS FOR HEART COMPUTED TOMOGRAPHY (CT)^{1, 2}

Congenital Heart Disease³

For all indications below, either CT or CMR can be performed:

- All congenital lesions: prior to planned repair and for change in clinical status and/or new concerning signs or symptoms
- Patent Ductus Arteriosus: routine surveillance (1-2 years) in a patient with postprocedural aortic obstruction
- Aortic Stenosis or Regurgitation: routine surveillance (6-12 months) in a child with aortic sinus and/or ascending aortic dilation with increasing size
- Aortic Coarctation and Interrupted Aortic Arch:
 - Routine surveillance (3–5 years) in a child or adult with mild aortic coarctation
 - Post procedure (surgical or catheter-based) routine surveillance (3–5 years) in an asymptomatic patient to evaluate for aortic arch aneurysms, in-stent stenosis, stent fracture, or endoleak
- Tetralogy of Fallot:

Page **1** of **11** CT Heart

*National Imaging Associates, Inc. (NIA) is a subsidiary of Evolent Health LLC. © 1997-2024 National Imaging Associates, Inc., All Rights Reserved.

- Routine surveillance (2–3 years) in a patient with valvular or ventricular dysfunction, right ventricular outflow tract obstruction, branch pulmonary artery stenosis, arrhythmias, or presence of an RV-to-PA conduit
- D-Loop Transposition of the Great Arteries (postoperative):
 - Routine surveillance (3–5 years) in an asymptomatic patient
 - Routine surveillance (1–2 years) in a patient with dilated aortic root with increasing size, or aortic regurgitation
 - Routine surveillance (3–12 months) in a patient with ≥moderate systemic AV valve regurgitation, systemic RV dysfunction, LVOT obstruction, or arrhythmias
- Congenitally Corrected Transposition of the Great Arteries:
 - Unrepaired: routine surveillance (3–5 years) in an asymptomatic patient
 - Postoperative: routine surveillance (3–5 years) in an asymptomatic patient
 - Postoperative anatomic repair: routine surveillance (6–12 months) in a patient with valvular or ventricular dysfunction, right or left ventricular outflow tract obstruction, or presence of an RV-to-PA conduit
 - Postoperative physiological repair with VSD closure and/or LV-to-PA conduit: routine surveillance (3–12 months) in a patient with ≥moderate systemic AV valve regurgitation, systemic RV dysfunction, and/or LV-to-PA conduit dysfunction
- Truncus Arteriosus: routine surveillance (1–2 years) in an asymptomatic child or adult with ≥ moderate truncal stenosis and/or regurgitation
- Single-Ventricle Heart Disease (includes hypoplastic left heart syndrome, double-inlet LV, double-inlet RV, mitral atresia, tricuspid atresia, unbalanced A-V septal defect): postoperative routine surveillance (3-5 years) in an asymptomatic patient

Cardiomyopathy

- Quantification of myocardial (muscle) mass (CMR or CT)
- Assessment of right ventricular morphology in suspected arrhythmogenic right ventricular cardiomyopathy, based upon other findings such as:
 - o Nonsustained VT
 - o Unexplained syncope
 - o ECG abnormalities
 - First-degree relative with positive genotype of ARVC (either, but CMR is superior to CT)^{4, 5}

Valvular Heart Disease

Page **2** of **11** CT Heart

- Characterization of native or prosthetic valves with clinical signs or symptoms suggesting valve dysfunction, when TTE, TEE, and/or fluoroscopy have been inadequate⁶
- Evaluation of RV function in severe TR, including systolic and diastolic volumes, when TTE images are inadequate and CMR is not readily available
- Pulmonary hypertension in the absence of severe valvular disease



- Evaluation of suspected infective endocarditis with moderate to high pretest probability (i.e., staph bacteremia, fungemia, prosthetic heart valve, or intracardiac device), when TTE and TEE have been inadequate
- Evaluation of suspected paravalvular infections when the anatomy cannot be clearly delineated by TTE and TEE⁷

Evaluation of Intra- and Extra-cardiac Structures

- Evaluation of cardiac mass, suspected tumor or thrombus, or cardiac source of emboli, when imaging with TTE and TEE have been inadequate
- Re-evaluation of prior findings for interval change (i.e., reduction or resolution of atrial thrombus after anticoagulation), when a change in therapy is anticipated⁶⁻⁸
- Evaluation of pericardial anatomy, when TTE and/or TEE are inadequate or for better tissue characterization of a mass and detection of metastasis [CMR superior for physiologic assessment (constrictive versus restrictive) and tissue characterization, CT superior for calcium assessment]^{9, 10}

Electrophysiologic Procedure Planning²

- Evaluation of pulmonary venous anatomy prior to radiofrequency ablation of atrial fibrillation and for follow-up when needed for evaluation of pulmonary vein stenosis
- Non-invasive coronary vein mapping prior to placement of biventricular pacing leads

Transcatheter Structural Intervention Planning

- Evaluation for transcatheter aortic valve replacement (TAVR)^{6, 11, 12}
- When TTE and TEE cannot provide adequate imaging, CT imaging can be used for planning: robotic mitral valve repair, atrial septal defect closure, left atrial appendage closure, ventricular septal defect closure, endovascular grafts, and percutaneous pulmonic valve implantation^{12, 13}
- Evaluation for suitability of transcatheter mitral valve procedures, alone or in addition to TEE¹⁴

Aortic Pathology^{6-8, 15-20, 21}

- CT, MR, or echo can be used for screening and follow-up, with CT and MR preferred for imaging beyond the proximal ascending thoracic aorta in the following scenarios:
 - Evaluation of dilated aortic sinuses or ascending aorta identified by TTE
 - Suspected acute aortic pathology, such as dissection
 - Re-evaluation of known aortic dilation or aortic dissection with a change in clinical status or cardiac examination or when findings would alter management
 - Screening first-degree relatives of individuals with a history of thoracic aortic aneurysm or dissection, or an associated high-risk mutation for thoracic aneurysm in common

© 1997-2024 National Imaging Associates, Inc., All Rights Reserved.



- Screening second-degree relative of a patient with thoracic aortic aneurysm, when the first-degree relative has aortic dilation, aneurysm, or dissection
- Six-month follow-up after initial finding of a dilated thoracic aorta, for assessment of rate of change
- Annual follow-up of enlarged thoracic aorta with size up to 4.4 cm
- Biannual (twice/yr) follow-up of enlarged aortic root ≥ 4.5 cm or showing growth rate ≥ 0.5 cm/year
- Patients with Marfan syndrome may undergo annual imaging with CT, MRI or TTE, with increase to biannual (twice-yearly) when diameter ≥ 4.5 cm or when expansions is > 0.5 cm/yr
- Patient with Turner syndrome should undergo initial imaging with CT, MRI, or TTE for evidence of dilatation of the ascending thoracic aorta. If imaging is normal and there are no risk factors for aortic dissection, repeat imaging should be performed every 5 - 10 years, or if otherwise indicated. If the aorta is enlarged, appropriate follow-up imaging should be done according to size, as above
- Evaluation of the aorta in the setting of a known or suspected connective tissue disease or genetic condition that predisposes to aortic aneurysm or dissection (i.e., Loeys-Dietz, Ehlers-Danlos), with re-evaluation at 6 months for rate of expansion. Complete evaluation with CMR from the cerebrovascular circulation to the pelvis is recommended with Loeys-Dietz syndrome.

BACKGROUND

- Cardiac computed tomography (Heart CT) images the cardiac chambers, great vessels, valves, myocardium, and pericardium to assess cardiac structure and function, particularly when echocardiography (transthoracic echocardiography and transesophageal echocardiography) cannot provide adequate information
- CT imaging can be used for assessment of:
 - Structures of the heart (e.g., chambers, valves, great vessels, masses), as in this guideline
 - Quantitative level of calcium in the walls of the coronary arteries, in the separate coronary artery calcium (CAC) scoring guideline

OVERVIEW²

Imaging in Congenital Heart Disease

Echocardiography is often utilized for initial assessment of congenital heart disease. However, if findings are unclear or need confirmation, CMR or CT can be useful.³

CT and Cardiac Masses

Page **4** of **11** CT Heart



CT and CMR are used to evaluate cardiac masses, describing their size, density, tissue characteristics, and spatial relationship to adjacent structures.

CT and Pericardial Disease

While echocardiography is most often used in the initial examination of pericardial disease, CT and CMR can evaluate pericardial thickening and masses which are often detected initially with echocardiography. CT and CMR can accurately define the site and extent of masses, e.g., cysts, hematomas, and neoplasms.⁹

Page **5** of **11** CT Heart



Abbreviations

ARVD/C CABG CAD	Arrhythmogenic right ventricular dysplasia/cardiomyopathy Coronary artery bypass grafting surgery Coronary artery disease
CCS	
CCT	Coronary calcium score
	Cardiac (heart) CT
CHD	Coronary heart disease
CMR	Cardiac magnetic resonance (imaging)
СТ	Computed tomography
СТА	Computed tomography angiography
ECG	Electrocardiogram
EF	Ejection fraction
HF	Heart failure
LVOT	Left ventricular outflow tract
MI	Myocardial infarction
MPI	Myocardial perfusion Imaging or cardiac nuclear imaging
MR(I)	Magnetic resonance (imaging)
PA	Pulmonary artery
PCI	Percutaneous coronary intervention
PVML	Paravalvular mitral leak
RV	Right ventricle
SE	Stress echocardiogram
TAVR	Transcatheter aortic valve replacement
TMVR	Transcatheter mitral valve replacement
TR	Tricuspid regurgitation
TEE	Transesophageal echocardiography
TTE	Transthoracic echocardiography
VT	Ventricular tachycardia
	,

REFERENCES

1. Douglas PS, Garcia MJ, Haines DE, et al.

ACCF/ASE/AHA/ASNC/HFSA/HRS/SCAI/SCCM/SCCT/SCMR 2011 Appropriate Use Criteria for Echocardiography. A Report of the American College of Cardiology Foundation Appropriate Use Criteria Task Force, American Society of Echocardiography, American Heart Association, American Society of Nuclear Cardiology, Heart Failure Society of America, Heart Rhythm Society, Society for Cardiovascular Angiography and Interventions, Society of Critical Care Medicine, Society of Cardiovascular Computed Tomography, and Society for Cardiovascular Magnetic Resonance Endorsed by the American College of Chest Physicians. *J Am Coll Cardiol*. Mar 1 2011;57(9):1126-66. doi:10.1016/j.jacc.2010.11.002

2. Taylor AJ, Cerqueira M, Hodgson JM, et al.

ACCF/SCCT/ACR/AHA/ASE/ASNC/NASCI/SCAI/SCMR 2010 appropriate use criteria for cardiac computed tomography. A report of the American College of Cardiology Foundation Appropriate Use Criteria Task Force, the Society of Cardiovascular Computed Tomography, the American College of Radiology, the American Heart Association, the American Society of Echocardiography, the American Society of Nuclear Cardiology, the North American Society for Cardiovascular Imaging, the Society for Cardiovascular Angiography and Interventions, and the Society for Cardiovascular Magnetic Resonance. *J Am Coll Cardiol*. Nov 23 2010;56(22):1864-94. doi:10.1016/j.jacc.2010.07.005

3. Sachdeva R, Valente AM, Armstrong AK, et al.

ACC/AHA/ASE/HRS/ISACHD/SCAI/SCCT/SCMR/SOPE 2020 Appropriate Use Criteria for Multimodality Imaging During the Follow-Up Care of Patients With Congenital Heart Disease: A Report of the American College of Cardiology Solution Set Oversight Committee and Appropriate Use Criteria Task Force, American Heart Association, American Society of Echocardiography, Heart Rhythm Society, International Society for Adult Congenital Heart Disease, Society for Cardiovascular Angiography and Interventions, Society of Cardiovascular Computed Tomography, Society for Cardiovascular Magnetic Resonance, and Society of Pediatric Echocardiography. J Am Coll Cardiol. Feb 18 2020;75(6):657-703. doi:10.1016/j.jacc.2019.10.002

4. Marcus FI, McKenna WJ, Sherrill D, et al. Diagnosis of arrhythmogenic right ventricular cardiomyopathy/dysplasia: proposed modification of the task force criteria. *Circulation*. Apr 6 2010;121(13):1533-41. doi:10.1161/circulationaha.108.840827

 Te Riele A, Tandri H, Sanborn DM, Bluemke DA. Noninvasive Multimodality Imaging in ARVD/C. *JACC Cardiovasc Imaging*. May 2015;8(5):597-611. doi:10.1016/j.jcmg.2015.02.007
 Doherty JU, Kort S, Mehran R, Schoenhagen P, Soman P.

ACC/AATS/AHA/ASE/ASNC/HRS/SCAI/SCCT/SCMR/STS 2017 Appropriate Use Criteria for Multimodality Imaging in Valvular Heart Disease: A Report of the American College of Cardiology Appropriate Use Criteria Task Force, American Association for Thoracic Surgery, American Heart Association, American Society of Echocardiography, American Society of Nuclear Cardiology, Heart Rhythm Society, Society for Cardiovascular Angiography and Interventions, Society of Cardiovascular Computed Tomography, Society for Cardiovascular



Magnetic Resonance, and Society of Thoracic Surgeons. *J Am Coll Cardiol*. Sep 26 2017;70(13):1647-1672. doi:10.1016/j.jacc.2017.07.732

7. Nishimura RA, Otto CM, Bonow RO, et al. 2014 AHA/ACC guideline for the management of patients with valvular heart disease: a report of the American College of Cardiology/American Heart Association Task Force on Practice Guidelines. *J Am Coll Cardiol*. Jun 10 2014;63(22):e57-185. doi:10.1016/j.jacc.2014.02.536

8. Baumgartner H, Falk V, Bax JJ, et al. 2017 ESC/EACTS Guidelines for the management of valvular heart disease. *Eur Heart J*. Sep 21 2017;38(36):2739-2791. doi:10.1093/eurheartj/ehx391

9. Klein AL, Abbara S, Agler DA, et al. American Society of Echocardiography clinical recommendations for multimodality cardiovascular imaging of patients with pericardial disease: endorsed by the Society for Cardiovascular Magnetic Resonance and Society of Cardiovascular Computed Tomography. *J Am Soc Echocardiogr*. Sep 2013;26(9):965-1012.e15. doi:10.1016/j.echo.2013.06.023

10. Pennell DJ. Cardiovascular magnetic resonance. *Circulation*. Feb 9 2010;121(5):692-705. doi:10.1161/circulationaha.108.811547

 Otto CM, Kumbhani DJ, Alexander KP, et al. 2017 ACC Expert Consensus Decision Pathway for Transcatheter Aortic Valve Replacement in the Management of Adults With Aortic Stenosis: A Report of the American College of Cardiology Task Force on Clinical Expert Consensus Documents. *J Am Coll Cardiol*. Mar 14 2017;69(10):1313-1346. doi:10.1016/j.jacc.2016.12.006
 Schoenhagen P, Numburi U, Halliburton SS, et al. Three-dimensional imaging in the context of minimally invasive and transcatheter cardiovascular interventions using multi-detector computed tomography: from pre-operative planning to intra-operative guidance. *Eur Heart J*. Nov 2010;31(22):2727-40. doi:10.1093/eurheartj/ehq302

13. Pison L, Potpara TS, Chen J, Larsen TB, Bongiorni MG, Blomström-Lundqvist C. Left atrial appendage closure-indications, techniques, and outcomes: results of the European Heart Rhythm Association Survey. *Europace*. Apr 2015;17(4):642-6. doi:10.1093/europace/euv069 14. Wunderlich NC, Beigel R, Ho SY, et al. Imaging for Mitral Interventions: Methods and Efficacy. *JACC Cardiovasc Imaging*. Jun 2018;11(6):872-901. doi:10.1016/j.jcmg.2018.02.024 15. Doherty JU, Kort S, Mehran R, et al. ACC/AATS/AHA/ASE/ASNC/HRS/SCAI/SCCT/SCMR/STS 2019 Appropriate Use Criteria for Multimodality Imaging in the Assessment of Cardiac Structure and Function in Nonvalvular Heart Disease: A Report of the American College of Cardiology Appropriate Use Criteria Task Force, American Association for Thoracic Surgery, American Heart Association, American Society of Echocardiography, American Society of Nuclear Cardiology, Heart Rhythm Society, Society for Cardiovascular Angiography and Interventions, Society of Cardiovascular Computed Tomography, Society for Cardiovascular Magnetic Resonance, and the Society of Thoracic Surgeons. *J Am Coll Cardiol*. Feb 5 2019;73(4):488-516. doi:10.1016/j.jacc.2018.10.038

16. Bhave NM, Nienaber CA, Clough RE, Eagle KA. Multimodality Imaging of Thoracic Aortic Diseases in Adults. *JACC Cardiovasc Imaging*. Jun 2018;11(6):902-919. doi:10.1016/j.jcmg.2018.03.009



17. Erbel R, Aboyans V, Boileau C, et al. 2014 ESC Guidelines on the diagnosis and treatment of aortic diseases: Document covering acute and chronic aortic diseases of the thoracic and abdominal aorta of the adult. The Task Force for the Diagnosis and Treatment of Aortic Diseases of the European Society of Cardiology (ESC). *Eur Heart J*. Nov 1 2014;35(41):2873-926. doi:10.1093/eurheartj/ehu281

18. Hendel RC, Patel MR, Kramer CM, et al. ACCF/ACR/SCCT/SCMR/ASNC/NASCI/SCAI/SIR 2006 appropriateness criteria for cardiac computed tomography and cardiac magnetic resonance imaging: a report of the American College of Cardiology Foundation Quality Strategic Directions Committee Appropriateness Criteria Working Group, American College of Radiology, Society of Cardiovascular Computed Tomography, Society for Cardiovascular Magnetic Resonance, American Society of Nuclear Cardiology, North American Society for Cardiac Imaging, Society for Cardiovascular Angiography and Interventions, and Society of Interventional Radiology. *J Am Coll Cardiol*. Oct 3 2006;48(7):1475-97. doi:10.1016/j.jacc.2006.07.003

19. Hiratzka LF, Bakris GL, Beckman JA, et al. 2010

ACCF/AHA/AATS/ACR/ASA/SCA/SCAI/SIR/STS/SVM guidelines for the diagnosis and management of patients with Thoracic Aortic Disease: a report of the American College of Cardiology Foundation/American Heart Association Task Force on Practice Guidelines, American Association for Thoracic Surgery, American College of Radiology, American Stroke Association, Society of Cardiovascular Anesthesiologists, Society for Cardiovascular Angiography and Interventions, Society of Interventional Radiology, Society of Thoracic Surgeons, and Society for Vascular Medicine. *Circulation*. Apr 6 2010;121(13):e266-369.

doi:10.1161/CIR.0b013e3181d4739e

20. Svensson LG, Adams DH, Bonow RO, et al. Aortic valve and ascending aorta guidelines for management and quality measures. *Ann Thorac Surg*. Jun 2013;95(6 Suppl):S1-66. doi:10.1016/j.athoracsur.2013.01.083

21. Isselbacher EM, Preventza O, Hamilton Black J, 3rd, et al. 2022 ACC/AHA Guideline for the Diagnosis and Management of Aortic Disease: A Report of the American Heart Association/American College of Cardiology Joint Committee on Clinical Practice Guidelines. *Circulation*. Dec 13 2022;146(24):e334-e482. doi:10.1161/cir.00000000001106



POLICY HISTORY

Date	Summary
April 2023	 Added statement on clinical indications not addressed in this guideline
February 2022	Listed clinical spectrum comprising single-ventricle heart disease to include: hypoplastic left heart syndrome, double-inlet LV, double-inlet RV, mitral atresia, tricuspid atresia, unbalanced A-V septal defect

Page **10** of **11** CT Heart



Reviewed / Approved by NIA Clinical Guideline Committee

Disclaimer: National Imaging Associates, Inc. (NIA) authorization policies do not constitute medical advice and are not intended to govern or otherwise influence the practice of medicine. These policies are not meant to supplant your normal procedures, evaluation, diagnosis, treatment and/or care plans for your patients. Your professional judgement must be exercised and followed in all respects with regard to the treatment and care of your patients. These policies apply to all Evolent Health LLC subsidiaries including, but not limited to, National Imaging Associates ("NIA"). The policies constitute only the reimbursement and coverage guidelines of NIA. Coverage for services varies for individual members in accordance with the terms and conditions of applicable Certificates of Coverage, Summary Plan Descriptions, or contracts with governing regulatory agencies. NIA reserves the right to review and update the guidelines at its sole discretion. Notice of such changes, if necessary, shall be provided in accordance with the terms and conditions of provider agreements and any applicable laws or regulations.





*National Imaging Associates, Inc.		
Clinical guideline:	Original Date: October 2009	
CT CORONARY ANGIOGRAPHY (CCTA)		
CPT Codes: 75574	Last Revised Date: April 2023	
Guideline Number: NIA_CG_062	Implementation Date: January 2024	

GENERAL INFORMATION

- It is an expectation that all patients receive care/services from a licensed clinician. All appropriate supporting documentation, including recent pertinent office visit notes, laboratory data, and results of any special testing must be provided. If applicable: All prior relevant imaging results and the reason that alternative imaging cannot be performed must be included in the documentation submitted.
- Where a specific clinical indication is not directly addressed in this guideline, medical necessity
 determination will be made based on widely accepted standard of care criteria. These criteria
 are supported by evidence-based or peer-reviewed sources such as medical literature, societal
 guidelines and state/national recommendations.

INDICATIONS FOR CORONARY COMPUTED TOMOGRAPHIC ANGIOGRAPHY (CCTA)¹⁻⁴

Evaluation in Suspected Coronary Artery Disease (CAD)⁵⁻⁸

- Intermediate and high pretest probability patients⁹
- Low pretest probability patients should be considered for exercise treadmill test (ETT) unless other criteria for CCTA are met
- Symptomatic patients with prior PCI (stents > 3mm) or CABG history
- Exercise ECG stress test with intermediate <u>Duke Treadmill</u> (- 10 to + 4)
- Equivocal, borderline, or discordant stress imaging evaluation with continued symptoms concerning for CAD
- Repeat testing in patient with new or worsening symptoms since prior normal stress imaging^{3, 4}
- Asymptomatic patients without known CAD
 - Previously unevaluated ECG evidence of possible myocardial ischemia including ischemic ST segment or T wave abnormalities (see overview section)
 - Previously unevaluated pathologic Q waves (see overview section)
 - Previously unevaluated left bundle branch block

Page **1** of **15** CT Coronary Angiography (CCTA)

*National Imaging Associates, Inc. (NIA) is a subsidiary of Evolent Health LLC. © 2009-2024 National Imaging Associates, Inc., All Rights Reserved.

- Newly diagnosed clinical systolic heart failure or diastolic heart failure, with reasonable suspicion of cardiac ischemia (prior events, risk factors), unless invasive coronary angiography is planned (SE diversion not required) ^{3, 4, 10-12}
- Before valve surgery or transcatheter intervention as an alternative to coronary angiography¹³⁻¹⁵
- To establish the etiology of mitral regurgitation¹⁵
- Evaluation of coronary anomaly or aneurysm ¹⁶⁻¹⁹
 - o Evaluation prior to planned repair
 - Evaluation due to change in clinical status and/or new concerning signs or symptoms
 - Kawasaki disease and MIS-C follow up for medium sized or greater aneurysms²⁰ periodic surveillance can be considered every 2-5 years. Once aneurysmal size has reduced to small aneurysms, surveillance can be performed every 3-5 years. No further surveillance once normalized.
- Evaluation of coronary artery bypass grafts, to assess^{3, 21}:
 - Patency and location when invasive coronary arteriography was either nondiagnostic or not performed
 - Location prior to cardiac or another chest surgery

Electrophysiologic Procedure Planning

• Evaluation of anatomy prior to radiofrequency ablation

BACKGROUND

Coronary computed tomographic angiography (CCTA) is a noninvasive imaging study that uses intravenously administered contrast material and high-resolution, rapid imaging computed tomography (CT).^{22, 23}

Stable patients without known CAD fall into 2 categories^{1, 2, 4}:

- Asymptomatic, for whom global risk of CAD events can be determined from coronary risk factors, using calculators available online (see <u>Risk Calculators</u> in the Overview section).
- **Symptomatic,** for whom we estimate the pretest probability that their chest-related symptoms are due to clinically significant CAD.

Three Types of Chest Pain or Discomfort:

- Typical Angina (Definite) is defined as including ALL 3 characteristics:
 - o Substernal chest pain or discomfort with characteristic quality and duration
 - Provoked by exertion or emotional stress



- Relieved by rest and/or nitroglycerin
- Atypical Angina (Probable) has only 2 of the above characteristics
- Nonanginal Chest Pain/Discomfort has only 0 1 of the above characteristics
- Once the type of chest pain has been established from the medical record, the Pretest Probability of significant CAD is estimated from the **Diamond Forrester Table** below, recognizing that additional coronary risk factors could increase pretest probability⁴:

Age (Years)	Gender	Typical/Definite Angina Pectoris	Atypical/Probable Angina Pectoris	Nonanginal Chest Pain
≤ 39	Men	Intermediate	Intermediate	Low
> 39	Women	Intermediate	Very low	Very low
40 – 49	Men	High	Intermediate	Intermediate
40 – 49	Women	Intermediate	Low	Very low
50 – 59	Men	High	Intermediate	Intermediate
50 - 59	Women	Intermediate	Intermediate	Low
≥ 60	Men	High	Intermediate	Intermediate
2 00	Women	High	Intermediate	Intermediate

Diamond Forrester Table

- **Very Low:** < 5% pretest probability of CAD
- o Low: 5 10% pretest probability of CAD
- Intermediate: 10% 90% pretest probability of CAD
- **High:** > 90% pretest probability of CAD

OVERVIEW

The 2021 AHA/ACC/ASE/CHEST/SAEM/SCCT/SCMR Guideline for the Evaluation and Diagnosis of Chest Pain **has given** a Class 1 recommendation with level of evidence of A for patients with stable and acute chest pain, who have no known coronary artery disease (CAD).⁹

Patient selection and contraindications to CCTA must be considered and may be inappropriate for the following:

- Known history of severe and/or anaphylactic contrast reaction
- Inability to cooperate with scan acquisition and/or breath-hold instructions
- Pregnancy
- Clinical instability (e.g., acute myocardial infarction, decompensated heart failure, severe hypotension)
- Renal impairment as defined by local protocols



Image quality depends on keeping HR optimally < 60 bpm, a regular rhythm, limited coronary calcification, stents > 3.0 mm in diameter, ≥ 5 second breath hold, and vessels requiring imaging ≥ 1.5 mm diameter.²⁴

Scenarios that can additionally support a CCTA over a regular exercise treadmill test in the low probability scenario²⁵

Inability to Exercise

- Physical limitations precluding ability to exercise for at least 3 full minutes of Bruce protocol
- The patient has limited functional capacity (< 4 METS) such as **ONE** of the following:
 - Unable to take care of their activities of daily living (ADLs) or ambulate
 - Unable to walk 2 blocks on level ground
 - Unable to climb 1 flight of stairs
 - Unable to vacuum, dust, do dishes, sweep, or carry a small grocery bag

Other Comorbidities

- Prior cardiac surgery (coronary artery bypass graft or valvular)
- Left ventricular ejection fraction $\leq 50\%$
- Severe chronic obstructive pulmonary disease (COPD) with pulmonary function test (PFT) documentation, severe shortness of breath on minimal exertion, or requirement of home oxygen during the day
- Poorly controlled hypertension, with systolic blood pressure (BP) > 180 or Diastolic BP > 120

ECG and Echo-Related Baseline Findings

- Pacemaker or implantable cardioverter defibrillator (ICD)
- Resting wall motion abnormalities on echocardiography
- Complete LBBB

Risk-Related

- Intermediate or high global risk in patients requiring type IC antiarrhythmic drugs
- Arrhythmia risk with exercise

ECG Stress Test Alone versus Stress Testing with Imaging

Prominent scenarios suitable for an ECG stress test **WITHOUT** imaging (i.e., exercise treadmill ECG test) require that the patient can exercise for at least 3 minutes of Bruce protocol with achievement of near maximal heart rate **AND** has an interpretable ECG for ischemia during exercise⁴:



- The (symptomatic) low pretest probability patient who can exercise and has an interpretable ECG⁴
- The patient who is under evaluation for exercise-induced arrhythmia
- The patient who requires an entrance stress test ECG for a cardiac rehab program or for an exercise prescription
- For the evaluation of syncope or presyncope during exertion²⁶

Duke Exercise ECG Treadmill Score²⁷

Calculates risk from ECG treadmill alone:

- The equation for calculating the Duke treadmill score (DTS) is: DTS = exercise time in minutes (5 x ST deviation in mm or 0.1 mV increments) (4 x exercise angina score), with angina score being 0 = none, 1 = non-limiting, and 2 = exercise-limiting
- The score typically ranges from 25 to + 15. These values correspond to low-risk (with a score of ≥ + 5), intermediate risk (with scores ranging from 10 to + 4), and high-risk (with a score of ≤
 - 11) categories

An uninterpretable baseline ECG includes¹:

- ST segment depression of 1 mm or more (not for non-specific ST T wave changes)
- Ischemic looking T wave inversions of at least 2.5 mm
- LVH with repolarization abnormalities, WPW, a ventricular paced rhythm, or left bundle branch block
- Digitalis use with associated ST T abnormalities
- Resting HR under 50 bpm on a beta blocker and an anticipated suboptimal workload
- Note: RBBB with less than 1 mm ST depression at rest may be suitable for ECG treadmill testing
- Previously unevaluated pathologic Q waves (in two contiguous leads) defined as the following:
 - \circ > 40 ms (1 mm) wide
 - > 2 mm deep
 - > 25% of depth of QRS complex

Global Risk of Cardiovascular Disease

Global risk of CAD is defined as the probability of manifesting cardiovascular disease over the next 10 years and refers to **asymptomatic** patients without known cardiovascular disease. It should be determined using one of the risk calculators below. A high risk is considered greater than a 20% risk of a cardiovascular event over the ensuing 10 years.

High global risk by itself generally lacks scientific support as an indication for stress imaging.⁵



There are rare exemptions, such as patients requiring IC antiarrhythmic drugs, who might require coronary risk stratification prior to initiation of the drug, when global risk is moderate or high.

CAD Risk—Low

10 - year absolute coronary or cardiovascular risk less than 10%

- CAD Risk—Moderate 10 - year absolute coronary or cardiovascular risk between 10% and 20%
- CAD Risk—High 10 - year absolute coronary or cardiovascular risk of greater than 20%

Risk Calculator	Websites for Online Calculator
Framingham	https://reference.medscape.com/calculator/framingham-
Cardiovascular Risk Reynolds Risk Score	<u>cardiovascular-disease-risk</u> http://www.reynoldsriskscore.org/
Can use if no diabetes Unique for use of family history	
Pooled Cohort Equation	http://clincalc.com/Cardiology/ASCVD/PooledCohort.aspx?example
ACC/AHA Risk Calculator	http://tools.acc.org/ASCVD-Risk-Estimator/
MESA Risk Calculator With addition of Coronary Artery Calcium Score, for CAD-only risk	https://www.mesa- nhlbi.org/MESACHDRisk/MesaRiskScore/RiskScore.aspx

Websites for Global Cardiovascular Risk Calculators*

*Patients who have already manifested cardiovascular disease are already at high global risk and are not applicable to the calculators.²⁸⁻³²

Definitions of Coronary Artery Disease^{1, 2, 33-35}

- Percentage stenosis refers to the reduction in diameter stenosis when angiography is the method and can be estimated or measured using angiography or more accurately measured with intravascular ultrasound (IVUS).
- Coronary artery calcification is a marker of risk, as measured by Agatston score on coronary artery calcium imaging. It is not a diagnostic tool so much as it is a risk stratification tool. Its incorporation into global risk can be achieved by using the MESA risk calculator.



- Stenoses ≥ 70% are considered obstructive coronary artery disease (also referred to as clinically significant), while stenoses ≤ 70% are considered non-obstructive coronary artery disease.³³
- Ischemia-producing disease (also called hemodynamically or functionally significant disease, for which revascularization might be appropriate) generally implies at least one of the following:
 - Suggested by percentage diameter stenosis ≥ 70% by angiography; intermediate lesions are 50 – 69%³⁶
 - For a left main artery, suggested by a percentage stenosis ≥ 50% or minimum luminal cross-sectional area on IVUS ≤ 6 square mm^{1, 35, 37}
 - FFR (fractional flow reserve) \leq 0.80 for a major vessel^{35, 37}
 - iFR (instantaneous wave-free ratio) \leq 0.89 for a major vessel^{35, 38-40}
 - Demonstrable ischemic findings on stress testing (ECG or stress imaging), that are at least mild in degree
 - A major vessel would be a coronary vessel that would be amenable to revascularization, if indicated. This assessment is made based on the diameter of the vessel and/or the extent of myocardial territory served by the vessel.
 - FFR is the distal to proximal pressure ratio across a coronary lesion during maximal hyperemia induced by either intravenous or intracoronary adenosine. Less than or equal to 0.80 is considered a significant reduction in coronary flow.
 - Newer technology that estimates FFR from CCTA images is covered under the separate NIA Guideline for FFR-CT.

Anginal Equivalent^{1, 26, 41}

Development of an anginal equivalent (e.g., shortness of breath, fatigue, or weakness) either with or without prior coronary revascularization should be based upon the documentation of reasons that symptoms other than chest discomfort are not due to other organ systems (e.g., dyspnea due to lung disease, fatigue due to anemia), by presentation of clinical data such as respiratory rate, oximetry, lung exam, etc. (as well as D-dimer, chest CT(A), and/or PFTs, when appropriate), and then incorporated into the evaluation of coronary artery disease as would chest discomfort. Syncope, per se, is not an anginal equivalent.



Abbreviations

ACS ADLs CABG CAD CCS CCTA CT(A) COPD DTS ECG EF FFR ICD iFR IVUS LBBB LVH MESA METS MI MPI PCI PFT RBBB SE	Acute coronary syndrome Activities of daily living Coronary artery bypass grafting surgery Coronary artery disease Coronary calcium score Coronary computed tomography angiography Computed tomography (angiography) Chronic obstructive pulmonary disease Duke Treadmill Score Electrocardiogram Ejection fraction Fractional flow reserve Implantable cardioverter-defibrillator Instantaneous wave-free ratio or instant flow reserve Intravascular ultrasound Left bundle branch block Left ventricular hypertrophy Multi-Ethnic Study of Atherosclerosis Metabolic equivalents Myocardial infarction Myocardial perfusion imaging Percutaneous coronary intervention Pulmonary function test Right bundle branch block Stress echocardiography
RBBB	Right bundle branch block
SE	0 1 7
TTE	Transthoracic echocardiography
WPW	Wolff-Parkinson-White syndrome

REFERENCES:

1. Fihn SD, Gardin JM, Abrams J, et al. 2012 ACCF/AHA/ACP/AATS/PCNA/SCAI/STS guideline for the diagnosis and management of patients with stable ischemic heart disease: a report of the American College of Cardiology Foundation/American Heart Association task force on practice guidelines, and the American College of Physicians, American Association for Thoracic Surgery, Preventive Cardiovascular Nurses Association, Society for Cardiovascular Angiography and Interventions, and Society of Thoracic Surgeons. *Circulation*. Dec 18 2012;126(25):e354-471. doi:10.1161/CIR.0b013e318277d6a0

2. Montalescot G, Sechtem U, Achenbach S, et al. 2013 ESC guidelines on the management of stable coronary artery disease: the Task Force on the management of stable coronary artery disease of the European Society of Cardiology. *Eur Heart J*. Oct 2013;34(38):2949-3003. doi:10.1093/eurheartj/eht296

3. Taylor AJ, Cerqueira M, Hodgson JM, et al.

ACCF/SCCT/ACR/AHA/ASE/ASNC/NASCI/SCAI/SCMR 2010 appropriate use criteria for cardiac computed tomography. A report of the American College of Cardiology Foundation Appropriate Use Criteria Task Force, the Society of Cardiovascular Computed Tomography, the American College of Radiology, the American Heart Association, the American Society of Echocardiography, the American Society of Nuclear Cardiology, the North American Society for

Cardiovascular Imaging, the Society for Cardiovascular Angiography and Interventions, and the Society for Cardiovascular Magnetic Resonance. *J Am Coll Cardiol*. Nov 23 2010;56(22):1864-94. doi:10.1016/j.jacc.2010.07.005

4. Wolk MJ, Bailey SR, Doherty JU, et al.

ACCF/AHA/ASE/ASNC/HFSA/HRS/SCAI/SCCT/SCMR/STS 2013 multimodality appropriate use criteria for the detection and risk assessment of stable ischemic heart disease: a report of the American College of Cardiology Foundation Appropriate Use Criteria Task Force, American Heart Association, American Society of Echocardiography, American Society of Nuclear Cardiology, Heart Failure Society of America, Heart Rhythm Society, Society for Cardiovascular Angiography and Interventions, Society of Cardiovascular Computed Tomography, Society for Cardiovascular Magnetic Resonance, and Society of Thoracic Surgeons. *J Am Coll Cardiol*. Feb 4 2014;63(4):380-406. doi:10.1016/j.jacc.2013.11.009

5. Cheng VY, Berman DS, Rozanski A, et al. Performance of the traditional age, sex, and angina typicality-based approach for estimating pretest probability of angiographically significant coronary artery disease in patients undergoing coronary computed tomographic angiography: results from the multinational coronary CT angiography evaluation for clinical outcomes: an international multicenter registry (CONFIRM). *Circulation*. Nov 29 2011;124(22):2423-32, 1-8. doi:10.1161/circulationaha.111.039255

6. Douglas PS, Hoffmann U, Patel MR, et al. Outcomes of anatomical versus functional testing for coronary artery disease. *N Engl J Med*. Apr 2 2015;372(14):1291-300. doi:10.1056/NEJMoa1415516



7. Fordyce CB, Newby DE, Douglas PS. Diagnostic Strategies for the Evaluation of Chest Pain: Clinical Implications From SCOT-HEART and PROMISE. *J Am Coll Cardiol*. Feb 23 2016;67(7):843-52. doi:10.1016/j.jacc.2015.11.055

8. Newby D, Williams M, Hunter A, et al. CT coronary angiography in patients with suspected angina due to coronary heart disease (SCOT-HEART): an open-label, parallel-group, multicentre trial. *Lancet*. Jun 13 2015;385(9985):2383-91. doi:10.1016/s0140-6736(15)60291-4

9. Gulati M, Levy PD, Mukherjee D, et al. 2021 AHA/ACC/ASE/CHEST/SAEM/SCCT/SCMR Guideline for the Evaluation and Diagnosis of Chest Pain: A Report of the American College of Cardiology/American Heart Association Joint Committee on Clinical Practice Guidelines. *J Am Coll Cardiol*. Nov 30 2021;78(22):e187-e285. doi:10.1016/j.jacc.2021.07.053 10. Patel MR, Bailey SR, Bonow RO, et al.

ACCF/SCAI/AATS/AHA/ASE/ASNC/HFSA/HRS/SCCM/SCCT/SCMR/STS 2012 appropriate use criteria for diagnostic catheterization: a report of the American College of Cardiology Foundation Appropriate Use Criteria Task Force, Society for Cardiovascular Angiography and Interventions, American Association for Thoracic Surgery, American Heart Association, American Society of Echocardiography, American Society of Nuclear Cardiology, Heart Failure Society of America, Heart Rhythm Society, Society for Cardiovascular Magnetic Resonance, and Society of Thoracic Surgeons. *J Am Coll Cardiol.* May 29 2012;59(22):1995-2027. doi:10.1016/j.jacc.2012.03.003

11. Patel MR, White RD, Abbara S, et al. 2013 ACCF/ACR/ASE/ASNC/SCCT/SCMR appropriate utilization of cardiovascular imaging in heart failure: a joint report of the American College of Radiology Appropriateness Criteria Committee and the American College of Cardiology Foundation Appropriate Use Criteria Task Force. *J Am Coll Cardiol*. May 28 2013;61(21):2207-31. doi:10.1016/j.jacc.2013.02.005

12. Doherty JU, Kort S, Mehran R, et al. ACC/AATS/AHA/ASE/ASNC/HRS/SCAI/SCCT/SCMR/STS 2019 Appropriate Use Criteria for Multimodality Imaging in the Assessment of Cardiac Structure and Function in Nonvalvular Heart Disease : A Report of the American College of Cardiology Appropriate Use Criteria Task Force, American Association for Thoracic Surgery, American Heart Association, American Society of Echocardiography, American Society of Nuclear Cardiology, Heart Rhythm Society, Society for Cardiovascular Angiography and Interventions, Society of Cardiovascular Computed Tomography, Society for Cardiovascular Magnetic Resonance, and the Society of Thoracic Surgeons. *J Nucl Cardiol*. Aug 2019;26(4):1392-1413. doi:10.1007/s12350-019-01751-7

13. Baumgartner H, Falk V, Bax JJ, et al. 2017 ESC/EACTS Guidelines for the management of valvular heart disease. *Eur Heart J*. Sep 21 2017;38(36):2739-2791. doi:10.1093/eurheartj/ehx391

14. Chaikriangkrai K, Jhun HY, Shantha GPS, et al. Diagnostic Accuracy of Coronary Computed Tomography Before Aortic Valve Replacement: Systematic Review and Meta-Analysis. *J Thorac Imaging*. Jul 2018;33(4):207-216. doi:10.1097/rti.00000000000322

15. Nishimura RA, Otto CM, Bonow RO, et al. 2014 AHA/ACC guideline for the management of patients with valvular heart disease: a report of the American College of Cardiology/American



Heart Association Task Force on Practice Guidelines. *J Am Coll Cardiol*. Jun 10 2014;63(22):e57-185. doi:10.1016/j.jacc.2014.02.536

16. Bluemke DA, Achenbach S, Budoff M, et al. Noninvasive coronary artery imaging: magnetic resonance angiography and multidetector computed tomography angiography: a scientific statement from the american heart association committee on cardiovascular imaging and intervention of the council on cardiovascular radiology and intervention, and the councils on clinical cardiology and cardiovascular disease in the young. *Circulation*. Jul 29 2008;118(5):586-606. doi:10.1161/circulationaha.108.189695

17. Gräni C, Buechel RR, Kaufmann PA, Kwong RY. Multimodality Imaging in Individuals With Anomalous Coronary Arteries. *JACC Cardiovasc Imaging*. Apr 2017;10(4):471-481. doi:10.1016/j.jcmg.2017.02.004

18. Newburger JW, Takahashi M, Burns JC. Kawasaki Disease. *J Am Coll Cardiol*. Apr 12 2016;67(14):1738-49. doi:10.1016/j.jacc.2015.12.073

19. Sachdeva R, Valente AM, Armstrong AK, et al.

ACC/AHA/ASE/HRS/ISACHD/SCAI/SCCT/SCMR/SOPE 2020 Appropriate Use Criteria for Multimodality Imaging During the Follow-Up Care of Patients With Congenital Heart Disease: A Report of the American College of Cardiology Solution Set Oversight Committee and Appropriate Use Criteria Task Force, American Heart Association, American Society of Echocardiography, Heart Rhythm Society, International Society for Adult Congenital Heart Disease, Society for Cardiovascular Angiography and Interventions, Society of Cardiovascular Computed Tomography, Society for Cardiovascular Magnetic Resonance, and Society of Pediatric Echocardiography. *J Am Coll Cardiol*. Feb 18 2020;75(6):657-703. doi:10.1016/j.jacc.2019.10.002

20. McCrindle BW, Rowley AH, Newburger JW, et al. Diagnosis, Treatment, and Long-Term Management of Kawasaki Disease: A Scientific Statement for Health Professionals From the American Heart Association. *Circulation*. Apr 25 2017;135(17):e927-e999. doi:10.1161/cir.00000000000484

21. Eisenberg C, Hulten E, Bittencourt MS, Blankstein R. Use of CT angiography among patients with prior coronary artery bypass grafting surgery. *Cardiovasc Diagn Ther*. Feb 2017;7(1):102-105. doi:10.21037/cdt.2016.11.08

22. Nakamura S, Kitagawa K, Goto Y, et al. Incremental Prognostic Value of Myocardial Blood Flow Quantified With Stress Dynamic Computed Tomography Perfusion Imaging. *JACC Cardiovasc Imaging*. Jul 2019;12(7 Pt 2):1379-1387. doi:10.1016/j.jcmg.2018.05.021

23. Pontone G, Baggiano A, Andreini D, et al. Stress Computed Tomography Perfusion Versus Fractional Flow Reserve CT Derived in Suspected Coronary Artery Disease: The PERFECTION Study. *JACC Cardiovasc Imaging*. Aug 2019;12(8 Pt 1):1487-1497.

doi:10.1016/j.jcmg.2018.08.023

24. Abbara S, Blanke P, Maroules CD, et al. SCCT guidelines for the performance and acquisition of coronary computed tomographic angiography: A report of the society of Cardiovascular Computed Tomography Guidelines Committee: Endorsed by the North American Society for Cardiovascular Imaging (NASCI). *J Cardiovasc Comput Tomogr*. Nov-Dec 2016;10(6):435-449. doi:10.1016/j.jcct.2016.10.002



25. Henzlova MJ, Duvall WL, Einstein AJ, Travin MI, Verberne HJ. ASNC imaging guidelines for SPECT nuclear cardiology procedures: Stress, protocols, and tracers. *J Nucl Cardiol*. Jun 2016;23(3):606-39. doi:10.1007/s12350-015-0387-x

26. Shen WK, Sheldon RS, Benditt DG, et al. 2017 ACC/AHA/HRS Guideline for the Evaluation and Management of Patients With Syncope: Executive Summary: A Report of the American College of Cardiology/American Heart Association Task Force on Clinical Practice Guidelines and the Heart Rhythm Society. *J Am Coll Cardiol*. Aug 1 2017;70(5):620-663.

doi:10.1016/j.jacc.2017.03.002

27. Mark DB, Hlatky MA, Harrell FE, Jr., Lee KL, Califf RM, Pryor DB. Exercise treadmill score for predicting prognosis in coronary artery disease. *Ann Intern Med*. Jun 1987;106(6):793-800. doi:10.7326/0003-4819-106-6-793

28. D'Agostino RB, Sr., Vasan RS, Pencina MJ, et al. General cardiovascular risk profile for use in primary care: the Framingham Heart Study. *Circulation*. Feb 12 2008;117(6):743-53. doi:10.1161/circulationaha.107.699579

29. Arnett DK, Blumenthal RS, Albert MA, et al. 2019 ACC/AHA Guideline on the Primary Prevention of Cardiovascular Disease: A Report of the American College of Cardiology/American Heart Association Task Force on Clinical Practice Guidelines. *J Am Coll Cardiol*. Sep 10 2019;74(10):e177-e232. doi:10.1016/j.jacc.2019.03.010

30. Goff DC, Jr., Lloyd-Jones DM, Bennett G, et al. 2013 ACC/AHA guideline on the assessment of cardiovascular risk: a report of the American College of Cardiology/American Heart Association Task Force on Practice Guidelines. *J Am Coll Cardiol*. Jul 1 2014;63(25 Pt B):2935-2959. doi:10.1016/j.jacc.2013.11.005

31. McClelland RL, Jorgensen NW, Budoff M, et al. 10-Year Coronary Heart Disease Risk Prediction Using Coronary Artery Calcium and Traditional Risk Factors: Derivation in the MESA (Multi-Ethnic Study of Atherosclerosis) With Validation in the HNR (Heinz Nixdorf Recall) Study and the DHS (Dallas Heart Study). *J Am Coll Cardiol*. Oct 13 2015;66(15):1643-53. doi:10.1016/j.jacc.2015.08.035

32. Ridker PM, Buring JE, Rifai N, Cook NR. Development and validation of improved algorithms for the assessment of global cardiovascular risk in women: the Reynolds Risk Score. *Jama*. Feb 14 2007;297(6):611-9. doi:10.1001/jama.297.6.611

33. Patel MR, Calhoon JH, Dehmer GJ, et al. ACC/AATS/AHA/ASE/ASNC/SCAI/SCCT/STS 2017 Appropriate Use Criteria for Coronary Revascularization in Patients With Stable Ischemic Heart Disease: A Report of the American College of Cardiology Appropriate Use Criteria Task Force, American Association for Thoracic Surgery, American Heart Association, American Society of Echocardiography, American Society of Nuclear Cardiology, Society for Cardiovascular Angiography and Interventions, Society of Cardiovascular Computed Tomography, and Society of Thoracic Surgeons. *J Am Coll Cardiol*. May 2 2017;69(17):2212-2241. doi:10.1016/j.jacc.2017.02.001

34. Mintz G. IVUS in PCI Guidance. American College of Cardiology. Updated June 13, 2016. Accessed January 27, 2023. https://www.acc.org/latest-incardiology/articles/2016/06/13/10/01/ivus-in-pci-guidance



35. Lotfi A, Davies JE, Fearon WF, Grines CL, Kern MJ, Klein LW. Focused update of expert consensus statement: Use of invasive assessments of coronary physiology and structure: A position statement of the society of cardiac angiography and interventions. *Catheter Cardiovasc Interv*. Aug 1 2018;92(2):336-347. doi:10.1002/ccd.27672

36. Patel MR, Bailey SR, Bonow RO, et al.

ACCF/SCAI/AATS/AHA/ASE/ASNC/HFSA/HRS/SCCM/SCCT/SCMR/STS 2012 appropriate use criteria for diagnostic catheterization: a report of the American College of Cardiology Foundation Appropriate Use Criteria Task Force, Society for Cardiovascular Angiography and Interventions, American Association for Thoracic Surgery, American Heart Association, American Society of Echocardiography, American Society of Nuclear Cardiology, Heart Failure Society of America, Heart Rhythm Society, Society of Critical Care Medicine, Society of Cardiovascular Computed Tomography, Society for Cardiovascular Magnetic Resonance, Society of Thoracic Surgeons. *J Thorac Cardiovasc Surg*. Jul 2012;144(1):39-71.

doi:10.1016/j.jtcvs.2012.04.013

37. Mintz G. IVUS in PCI Guidance. American College of Cardiology. Updated June 13, 2016. Accessed October 22, 2021. https://www.acc.org/latest-in-

cardiology/articles/2016/06/13/10/01/ivus-in-pci-guidance

38. Davies JE, Sen S, Dehbi HM, et al. Use of the Instantaneous Wave-free Ratio or Fractional Flow Reserve in PCI. *N Engl J Med*. May 11 2017;376(19):1824-1834. doi:10.1056/NEJMoa1700445

39. Götberg M, Christiansen EH, Gudmundsdottir IJ, et al. Instantaneous Wave-free Ratio versus Fractional Flow Reserve to Guide PCI. *N Engl J Med*. May 11 2017;376(19):1813-1823. doi:10.1056/NEJMoa1616540

40. Götberg M, Cook CM, Sen S, Nijjer S, Escaned J, Davies JE. The Evolving Future of Instantaneous Wave-Free Ratio and Fractional Flow Reserve. *J Am Coll Cardiol*. Sep 12 2017;70(11):1379-1402. doi:10.1016/j.jacc.2017.07.770

41. Moya A, Sutton R, Ammirati F, et al. Guidelines for the diagnosis and management of syncope (version 2009). *Eur Heart J*. Nov 2009;30(21):2631-71. doi:10.1093/eurheartj/ehp298



POLICY HISTORY

Date	Summary
April 2023	Added Electrophysiology testing prior to ablation
	Added Kawasaki/MIS-C section on follow up
	 Added statement about low pretest probability
	 Added statement on clinical indications not addressed in this guideline
February 2022	 Clarified "intermediate lesions are 50-69%" for ischemia-producing disease
January 2022	[Off-cycle review]
	• Deleted the requirement for stress echocardiography.
	 Changed to Intermediate and High probability chest pain patients now allowable as first line testing
	Intermediate DTS patients now allowable for CCTA
	 Removed EF < 40%, keeping the existing EF < 50% systolic
	dysfunction, and adding symptomatic diastolic heart failure with no prior workup
	 Added a paragraph explaining the changes, new guidelines of November 2021 with contraindications within the overview section
	 Added section on when CCTA is preferred over ETT in low-risk patients
	• Deleted the phrasing 'scenarios that support MPI over SE' as it would no longer apply here. Replaced with 'Scenarios that can additionally support a CCTA over a regular exercise treadmill test in the low probability scenario'.
	• Deleted statement that MPI may be supported over CCTA in Poorly controlled atrial fibrillation/ectopy
	 Took out the word 'intermediate' in the phrase "The
	(symptomatic) low pretest probability patient who is able to exercise and has an interpretable ECG"
	Removed section on Coronary Artery calcium scoring



Reviewed / Approved by NIA Clinical Guideline Committee

Disclaimer: National Imaging Associates, Inc. (NIA) authorization policies do not constitute medical advice and are not intended to govern or otherwise influence the practice of medicine. These policies are not meant to supplant your normal procedures, evaluation, diagnosis, treatment and/or care plans for your patients. Your professional judgement must be exercised and followed in all respects with regard to the treatment and care of your patients. These policies apply to all Evolent Health LLC subsidiaries including, but not limited to, National Imaging Associates ("NIA"). The policies constitute only the reimbursement and coverage guidelines of NIA. Coverage for services varies for individual members in accordance with the terms and conditions of applicable Certificates of Coverage, Summary Plan Descriptions, or contracts with governing regulatory agencies. NIA reserves the right to review and update the guidelines at its sole discretion. Notice of such changes, if necessary, shall be provided in accordance with the terms and conditions of provider agreements and any applicable laws or regulations.





*National Imaging Associates, Inc.	
Clinical guidelines:	Original Date: July 2008
CTA Aortogram with Runoff	
CPT Codes: 75635	Last Revised Date: May 2023
Guideline Number: NIA_CG_035	Implementation Date: January 2024

GENERAL INFORMATION

- It is an expectation that all patients receive care/services from a licensed clinician. All
 appropriate supporting documentation, including recent pertinent office visit notes, laboratory
 data, and results of any special testing must be provided. If applicable: All prior relevant imaging
 results and the reason that alternative imaging cannot be performed must be included in the
 documentation submitted.
- Where a specific clinical indication is not directly addressed in this guideline, medical necessity determination will be made based on widely accepted standard of care criteria. These criteria are supported by evidence-based or peer-reviewed sources such as medical literature, societal guidelines and state/national recommendations.

IMPORTANT NOTE

When vascular imaging of the aorta and both legs, i.e., CTA aortogram and runoff is desired (sometimes incorrectly requested as Abd/Pelvis CTA & Lower Extremity CTA Runoff), only one authorization request is required, using CPT Code 75635 Abdominal Arteries CTA. This study provides for imaging of the abdomen, pelvis, and both legs. The CPT code description is CTA aorto-iliofemoral runoff; abdominal aorta and bilateral ilio-femoral lower extremity runoff.

When separate requests for CTA abdomen and CTA Pelvis are encountered for processes involving both the abdomen and pelvis (but do NOT need to include legs/runoff), they need to be resubmitted as a single Abdomen/Pelvis CTA (to avoid unbundling). Otherwise, the exam should be limited to the appropriate area (i.e., Abdomen OR Pelvis) that includes the area of concern.

INDICATIONS FOR ABDOMINAL ARTERIES CTA (For evaluation of a vascular abnormality in the abdominal aorta and lower extremities)

For evaluation of known or suspected abdominal, pelvic, or peripheral vascular disease¹⁻⁴

- For known or suspected peripheral arterial disease (such as claudication, or clinical concern for vascular causes of ulcers) when non-invasive studies (pulse volume recording, ankle-brachial index, toe brachial index, segmental pressures, or doppler ultrasound) are abnormal or equivocal
- For critical limb ischemia with **ANY** of the below clinical signs of peripheral artery disease. Ultrasound imaging is **not** needed. If done and negative, it should still be approved due to a high false negative rate^{5, 6}
 - o Ischemic rest pain
 - o Tissue loss
 - o Gangrene

Pre-operative evaluation

• Evaluation of interventional vascular procedures for luminal patency versus restenosis due to conditions such as atherosclerosis, thromboembolism, and intimal hyperplasia

Post-operative or post-procedural evaluation

- Evaluation of post-operative complications, e.g., pseudoaneurysms related to surgical bypass grafts, vascular stents, and stent-grafts
- Follow-up study may be needed to help evaluate a patient's progress after treatment, procedure, intervention, or surgery. Documentation requires a medical reason that clearly indicates why additional imaging is needed for the type and area(s) requested.
- After stenting or surgery with signs of recurrent symptoms **OR** abnormal ankle/brachial index; abnormal or indeterminate arterial doppler; **OR** pulse volume recording⁷

Other Indications

Further evaluation of indeterminate findings on prior imaging (unless follow up is otherwise specified within the guideline):

- For initial evaluation of an inconclusive finding on a prior imaging report that requires further clarification
- One follow-up exam of a prior indeterminate MR/CT finding to ensure no suspicious interval change has occurred. (No further surveillance unless specified as highly suspicious or change was found on last follow-up exam)

Chest CTA and Abdominal Arteries CTA Combos

To evaluate for an embolic source of lower extremity vascular disease. Echocardiography is also often needed, since the heart is the most commonly reported source of lower extremity emboli, accounting for 55 to 87 percent of events.

BACKGROUND



High resolution computed tomography angiography (CTA) provides a cost-effective and accurate imaging assessment in the diagnosis and follow-up of patients with aortic dissections or peripheral arterial disease (PAD).

OVERVIEW

Suspected Peripheral Arterial Disease – CTA (or MRA) is an excellent tool to diagnose lower extremity peripheral arterial disease (PAD). Benefits include the fast-scanning time and accurate detection of occlusions and stenosis. According to the Society for Vascular Surgery guidelines, "Measurement of the ankle-brachial index (ABI) is the primary method for establishing the diagnosis of PAD. An ABI of ≤0.90 has been demonstrated to have high sensitivity and specificity for the identification of PAD compared with the gold standard of invasive arteriography."² The presence of a normal ABI at rest and following exercise almost excludes atherosclerotic disease as a cause for leg claudication.^{1, 8}

When an ABI is >1.40 (suggesting noncompressible calcified vessels) and clinical suspicion is high, other tests such as toe-brachial index <8, a resting toe pressure <40 mm Hg, a systolic peak posterior tibial artery flow velocity < 10cm/s may be used. "In symptomatic patients in whom revascularization treatment is being considered, we recommend anatomic imaging studies, such as arterial duplex ultrasound, CTA, MRA, and contrast arteriography."² This later statement is accompanied by a "B" (moderate) rating for the accompanying evidence ("A" = high, "C" = low) "In patients with limited renal function or planned surgical intervention, noninvasive imaging tests (particularly MRA and CTA) may obviate the need for diagnostic catheter angiography to visualize the location and severity of peripheral vascular disease."¹

Follow-up imaging post vascular surgery procedures have not been well researched without clear surveillance protocols in place. Clinical exam, ABI and EUS within the first month of endovascular therapy are generally recommended to assess for residual stenosis, and again at 6 and 12 months, then annually. More sophisticated imaging with CTA, MRA, or invasive catheter angiography is reserved for complex cases.⁹



REFERENCES

1. Ahmed O, Hanley M, Bennett SJ, et al. ACR Appropriateness Criteria([®]) Vascular Claudication-Assessment for Revascularization. *J Am Coll Radiol*. May 2017;14(5s):S372-s379. doi:10.1016/j.jacr.2017.02.037

2. Conte MS, Pomposelli FB, Clair DG, et al. Society for Vascular Surgery practice guidelines for atherosclerotic occlusive disease of the lower extremities: management of asymptomatic disease and claudication. *J Vasc Surg*. Mar 2015;61(3 Suppl):2s-41s.

doi:10.1016/j.jvs.2014.12.009

3. Werncke T, Ringe KI, von Falck C, Kruschewski M, Wacker F, Meyer BC. Diagnostic confidence of run-off CT-angiography as the primary diagnostic imaging modality in patients presenting with acute or chronic peripheral arterial disease. *PLoS One*. 2015;10(3):e0119900. doi:10.1371/journal.pone.0119900

4. American College of Radiology. ACR Appropriateness Criteria[®] Nonvariceal Upper Gastrointestinal Bleeding. American College of Radiology (ACR). Updated 2016. Accessed January 6, 2023. https://acsearch.acr.org/docs/69413/Narrative/

5. Shishehbor MH, White CJ, Gray BH, et al. Critical Limb Ischemia: An Expert Statement. *J Am Coll Cardiol*. Nov 1 2016;68(18):2002-2015. doi:10.1016/j.jacc.2016.04.071

6. Weiss CR, Azene EM, Majdalany BS, et al. ACR Appropriateness Criteria([®]) Sudden Onset of Cold, Painful Leg. *J Am Coll Radiol*. May 2017;14(5s):S307-s313. doi:10.1016/j.jacr.2017.02.015

7. Pollak AW, Norton PT, Kramer CM. Multimodality imaging of lower extremity peripheral arterial disease: current role and future directions. *Circ Cardiovasc Imaging*. Nov 2012;5(6):797-807. doi:10.1161/circimaging.111.970814

8. Stoner MC, Calligaro KD, Chaer RA, et al. Reporting standards of the Society for Vascular Surgery for endovascular treatment of chronic lower extremity peripheral artery disease. *J Vasc Surg*. Jul 2016;64(1):e1-e21. doi:10.1016/j.jvs.2016.03.420

9. Zierler RE, Jordan WD, Lal BK, et al. The Society for Vascular Surgery practice guidelines on follow-up after vascular surgery arterial procedures. *J Vasc Surg*. Jul 2018;68(1):256-284. doi:10.1016/j.jvs.2018.04.018



POLICY HISTORY

Date	Summary
May 2023	 General Information moved to beginning of guideline with added statement on clinical indications not addressed in this guideline Added statement regarding further evaluation of indeterminate findings on prior imaging
April 2022	No substantive changes



Reviewed / Approved by NIA Clinical Guideline Committee

Disclaimer: National Imaging Associates, Inc. (NIA) authorization policies do not constitute medical advice and are not intended to govern or otherwise influence the practice of medicine. These policies are not meant to supplant your normal procedures, evaluation, diagnosis, treatment and/or care plans for your patients. Your professional judgement must be exercised and followed in all respects with regard to the treatment and care of your patients. These policies apply to all Evolent Health LLC subsidiaries including, but not limited to, National Imaging Associates ("NIA"). The policies constitute only the reimbursement and coverage guidelines of NIA. Coverage for services varies for individual members in accordance with the terms and conditions of applicable Certificates of Coverage, Summary Plan Descriptions, or contracts with governing regulatory agencies. NIA reserves the right to review and update the guidelines at its sole discretion. Notice of such changes, if necessary, shall be provided in accordance with the terms and conditions of provider agreements and any applicable laws or regulations.





*National Imaging Associates, Inc.	
Clinical guidelines	Original Date: March 2009
3D RENDERING	
(CT MULTIPLANAR RECONSTRUCTION)	
CPT Codes: 76376, 76377	Last Revised Date: March 2023
Guideline Number: NIA_CG_104	Implementation Date: January 2024

GENERAL INFORMATION

- It is an expectation that all patients receive care/services from a licensed clinician. All appropriate supporting documentation, including recent pertinent office visit notes, laboratory data, and results of any special testing must be provided. If applicable: All prior relevant imaging results and the reason that alternative imaging cannot be performed must be included in the documentation submitted.
- Where a specific clinical indication is not directly addressed in this guideline, medical necessity determination will be made based on widely accepted standard of care criteria. These criteria are supported by evidence-based or peer-reviewed sources such as medical literature, societal guidelines and state/national recommendations.

IMPORTANT NOTE

These procedures should <u>always</u> be approved.

This organization does not review these services for medical necessity.

POLICY HISTORY

Date	Summary
March 2023	No changes
April 2022	No changes



Reviewed / Approved by NIA Clinical Guideline Committee

Disclaimer: National Imaging Associates, Inc. (NIA) authorization policies do not constitute medical advice and are not intended to govern or otherwise influence the practice of medicine. These policies are not meant to supplant your normal procedures, evaluation, diagnosis, treatment and/or care plans for your patients. Your professional judgement must be exercised and followed in all respects with regard to the treatment and care of your patients. These policies apply to all Evolent Health LLC subsidiaries including, but not limited to, National Imaging Associates ("NIA"). The policies constitute only the reimbursement and coverage guidelines of NIA. Coverage for services varies for individual members in accordance with the terms and conditions of applicable Certificates of Coverage, Summary Plan Descriptions, or contracts with governing regulatory agencies. NIA reserves the right to review and update the guidelines at its sole discretion. Notice of such changes, if necessary, shall be provided in accordance with the terms and conditions of provider agreements and any applicable laws or regulations.

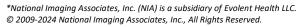





*National Imaging Associates, Inc.		
Clinical guidelines	Original Date: April 2007	
BRAIN (HEAD) MRS		
CPT Codes: 76390, +0698T	Last Revised Date: May 2023	
Guideline Number: NIA_CG_003	Implementation Date: January 2024	

GENERAL INFORMATION

- It is an expectation that all patients receive care/services from a licensed clinician. All appropriate supporting documentation, including recent pertinent office visit notes, laboratory data, and results of any special testing must be provided. If applicable: All prior relevant imaging results and the reason that alternative imaging cannot be performed must be included in the documentation submitted.
- Where a specific clinical indication is not directly addressed in this guideline, medical necessity determination will be made based on widely accepted standard of care criteria. These criteria are supported by evidence-based or peer-reviewed sources such as medical literature, societal guidelines and state/national recommendations.

INDICATIONS FOR BRAIN MRS¹

- For the evaluation of a recurrent or residual brain tumor from post-treatment changes, e.g., radiation necrosis²
- For further evaluation of a brain lesion to distinguish a brain tumor from other non-tumor diagnoses (e.g., abscess or other infectious or inflammatory process)^{3, 4}

BACKGROUND^{3, 5}

Magnetic resonance spectroscopy (MRS) is a noninvasive imaging technique that determines the concentration of brain metabolites, such as N-acetylaspartate, choline, creatine, and lactate, within the body tissue examined. Radiofrequency waves are translated into biochemical composition of the scanned tissue; the resulting metabolic profile is useful in identifying brain tumors, e.g., differentiating neoplastic and non-neoplastic brain lesions. In selected cases, MRS may be a valuable supplement to MRI. It is sensitive, but nonspecific. This modality should be considered as an adjunct to conventional imaging rather than replacement for histopathological evaluation.

In terms of brain tumor evaluation and classification, carefully designed multi-center trials complying with criteria of evidence-based medicine have not yet been completed.⁶

Page **1** of **6** Brain (Head) MRS **Tumor Recurrence vs. Radiation Necrosis** – Differentiation between recurrent brain tumors and treatment related injury, e.g., radiation necrosis, is difficult using conventional MRI. The typical appearance of radiation necrosis is similar to that of recurrent brain tumors. MRS is a quantitative approach, measuring various brain metabolic markers, to help in the differentiation of recurrent tumors and radiation necrosis. This differentiation is important as additional radiation can benefit recurrent disease but can be detrimental to radiation necrosis. MRS may help in determining treatment options and in preventing unnecessary surgery. In addition, a tumor recurrence diagnosed by MRS allows the surgeon to begin treatment early instead of having to wait for symptoms of recurrence or biopsy confirmation.^{2, 7, 8} However, no consensus exists regarding the value of this in clinical decision making, and no approach has yet been validated to be sufficiently accurate.^{2, 9, 10}

Glioma – MRS has been proposed for pre-operative grading of gliomas and differentiating high-grade gliomas (HGGs) from low-grade gliomas. It has been found to have moderate diagnostic value and should be combined with other advanced imaging techniques to improve accuracy. Currently, the data is limited; more research is needed for a definite conclusion for the utility of MRS for this indication. Therefore, it remains experimental/investigational.^{11, 12}

MRS in other diseases – A role for MRS has been suggested in the management of neurodegenerative disease, epilepsy, and stroke. MRS can also be applied in conjunction with MRI in the evaluation of pediatric neurodegenerative disease, traumatic brain injury and neonatal hypoxia-ischemia.¹³⁻¹⁵ However, to better define these roles, it will be necessary to standardize the MRS methodology, as well as the collection, analysis, and interpretation of data so it can be consistently translated to the applicable clinical settings. Currently, these potential applications remain experimental/investigational.¹⁴



REFERENCES

1. American College of Radiology, American Society of Neuroradiology, Society for Pediatric Radiology. ACR–ASNR–SPR practice parameter for the performance and interpretation of magnetic resonance spectroscopy of the central nervous system. American College of Radiology. Updated 2019. Accessed January 29, 2023. https://www.asnr.org/wp-content/uploads/2019/06/MR-Spectroscopy-1.pdf

2. Chuang MT, Liu YS, Tsai YS, Chen YC, Wang CK. Differentiating Radiation-Induced Necrosis from Recurrent Brain Tumor Using MR Perfusion and Spectroscopy: A Meta-Analysis. *PLoS One*. 2016;11(1):e0141438. doi:10.1371/journal.pone.0141438

3. Alam MS, Sajjad Z, Hafeez S, Akhter W. Magnetic resonance spectroscopy in focal brain lesions. *J Pak Med Assoc*. Jun 2011;61(6):540-3.

4. Majós C, Aguilera C, Alonso J, et al. Proton MR spectroscopy improves discrimination between tumor and pseudotumoral lesion in solid brain masses. *AJNR Am J Neuroradiol*. Mar 2009;30(3):544-51. doi:10.3174/ajnr.A1392

5. Hellström J, Romanos Zapata R, Libard S, et al. The value of magnetic resonance spectroscopy as a supplement to MRI of the brain in a clinical setting. *PLoS One*. 2018;13(11):e0207336. doi:10.1371/journal.pone.0207336

6. Horská A, Barker PB. Imaging of brain tumors: MR spectroscopy and metabolic imaging. *Neuroimaging Clin N Am*. Aug 2010;20(3):293-310. doi:10.1016/j.nic.2010.04.003

7. Barajas RF, Chang JS, Sneed PK, Segal MR, McDermott MW, Cha S. Distinguishing recurrent intraaxial metastatic tumor from radiation necrosis following gamma knife radiosurgery using dynamic susceptibility-weighted contrast-enhanced perfusion MR imaging. *AJNR Am J Neuroradiol*. Feb 2009;30(2):367-72. doi:10.3174/ajnr.A1362

 Smith EA, Carlos RC, Junck LR, Tsien CI, Elias A, Sundgren PC. Developing a clinical decision model: MR spectroscopy to differentiate between recurrent tumor and radiation change in patients with new contrast-enhancing lesions. *AJR Am J Roentgenol*. Feb 2009;192(2):W45-52. doi:10.2214/ajr.07.3934
 Walker AJ, Ruzevick J, Malayeri AA, et al. Postradiation imaging changes in the CNS: how can we differentiate between treatment effect and disease progression? *Future Oncol*. May 2014;10(7):1277-97. doi:10.2217/fon.13.271

10. Sundgren PC. MR spectroscopy in radiation injury. *AJNR Am J Neuroradiol*. Sep 2009;30(8):1469-76. doi:10.3174/ajnr.A1580

11. Wang Q, Zhang H, Zhang J, et al. The diagnostic performance of magnetic resonance spectroscopy in differentiating high-from low-grade gliomas: A systematic review and meta-analysis. *Eur Radiol*. Aug 2016;26(8):2670-84. doi:10.1007/s00330-015-4046-z

12. Abrigo JM, Fountain DM, Provenzale JM, et al. Magnetic resonance perfusion for differentiating low-grade from high-grade gliomas at first presentation. *Cochrane Database Syst Rev.* Jan 22 2018;1(1):Cd011551. doi:10.1002/14651858.CD011551.pub2

13. Rossi A, Biancheri R. Magnetic resonance spectroscopy in metabolic disorders. *Neuroimaging Clin N Am*. Aug 2013;23(3):425-48. doi:10.1016/j.nic.2012.12.013

14. Oz G, Alger JR, Barker PB, et al. Clinical proton MR spectroscopy in central nervous system disorders. *Radiology*. Mar 2014;270(3):658-79. doi:10.1148/radiol.13130531

NA

15. Schneider JF. MR spectroscopy in children: protocols and pitfalls in non-tumorous brain pathology. *Pediatr Radiol*. Jun 2016;46(7):963-82. doi:10.1007/s00247-014-3270-z

Page **4** of **6** Brain (Head) MRS



POLICY HISTORY

Date	Summary
May 2023	Updated references
	 General Information moved to beginning of guideline with added
	statement on clinical indications not addressed in this guideline
May 2022	Updated references and background section

Page **5** of **6** Brain (Head) MRS



Reviewed / Approved by NIA Clinical Guideline Committee

Disclaimer: National Imaging Associates, Inc. (NIA) authorization policies do not constitute medical advice and are not intended to govern or otherwise influence the practice of medicine. These policies are not meant to supplant your normal procedures, evaluation, diagnosis, treatment and/or care plans for your patients. Your professional judgement must be exercised and followed in all respects with regard to the treatment and care of your patients. These policies apply to all Evolent Health LLC subsidiaries including, but not limited to, National Imaging Associates ("NIA"). The policies constitute only the reimbursement and coverage guidelines of NIA. Coverage for services varies for individual members in accordance with the terms and conditions of applicable Certificates of Coverage, Summary Plan Descriptions, or contracts with governing regulatory agencies. NIA reserves the right to review and update the guidelines at its sole discretion. Notice of such changes, if necessary, shall be provided in accordance with the terms and conditions of provider agreements and any applicable laws or regulations.





*National Imaging Associates, Inc.	
Clinical guidelines:	Original Date: September 2013
UNLISTED STUDY	
76497 - Unlisted CT	Last Revised Date: March 2023
76498 – Unlisted MRI	
Guideline Number: NIA_CG_063	Implementation Date: January 2024

GENERAL INFORMATION

- It is an expectation that all patients receive care/services from a licensed clinician. All appropriate supporting documentation, including recent pertinent office visit notes, laboratory data, and results of any special testing must be provided. If applicable: All prior relevant imaging results and the reason that alternative imaging cannot be performed must be included in the documentation submitted.
- Where a specific clinical indication is not directly addressed in this guideline, medical necessity determination will be made based on widely accepted standard of care criteria. These criteria are supported by evidence-based or peer-reviewed sources such as medical literature, societal guidelines and state/national recommendations.

IMPORTANT NOTE

The CPT code that has been selected is considered to be an "unlisted code".

UNLISTED MRI

CPT Code 76498, Unlisted MRI, can be used in the context of:

- Radiation treatment planning
- Whole Body MRI requests related to Rare Genetic Disease Screening as determined by professional society recommendations (not an all-inclusive list see <u>background</u>):
 - Li-Fraumeni Syndrome (LFS)
 - o Constitutional Mismatch Repair Deficiency (CMMRD) syndrome
 - o Hereditary retinoblastoma
 - Neurofibromatosis Type 1
 - o Hereditary Paraganglioma-Pheochromocytoma (PGL/PCC) Syndrome
 - Rhabdoid Tumor Predisposition Syndrome (RTPS)

Page **1** of **6** Unlisted Studies o Increased genetic risk related to other cancer-predisposing syndromes

For all other MRI studies, another CPT code should be selected that describes the specific service being requested; otherwise, this procedure cannot be approved.

***NOTE: If there is concern for bone marrow pathologies** (for example, diffuse or multifocal marrow disorders; chronic recurrent multifocal osteomyelitis; marrow involvement in storage diseases or progression of smoldering multiple myeloma (SMM) to multiple myeloma (MM) or high risk SMM patients) a Bone Marrow MRI study may be more appropriate, please see NIA GL 059*.

UNLISTED CT

CPT Code 76497, Unlisted CT, can be used in the context of:

- Low Dose Whole Body CT
 - Initial workup of plasma cell dyscrasia (to differentiate MGUS, smoldering, and active myeloma/plasmacytoma)
 - Initial staging of known or suspected of active or smoldering multiple myeloma/plasmacytoma
 - Restaging of known active or smoldering myeloma/plasmacytoma- annually if no change in patient status, or at shorter interval clinically indicated by signs/symptoms, laboratory, or radiographic concern for disease relapse or progression

For all other CT studies, another CPT code should be selected that describes the specific service being requested, otherwise this procedure cannot be approved.

BACKGROUND

Multiple myeloma is a clonal plasma cell proliferative disorder hallmark by primary infiltration of bone marrow and the production of abnormal immunoglobulins. Myeloma is the second most common hematologic malignancy after lymphoma. Osseous disease is the most prominent finding in patients with suspected multiple myeloma (including smoldering myeloma).

Given the increased sensitivity of cross-sectional imaging and low dose that the studies can be performed as this method is now preferred over skeletal radiographs. Whole body MRI without contrast, whole body low dose CT (WBLD CT) or PET/CT the initial study of choice to evaluate patients with known or suspected multiple myeloma and smoldering myeloma.^{1, 2} Whole body imaging with MRI (or PET/CT if MRI is not available) is the initial study of choice for initial evaluation of solitary osseous plasmacytoma,^{1, 2} which is ordered as Bone Marrow MRI. Whole body imaging with PET/CT is the first choice for initial imaging of solitary extraosseous plasmacytoma.^{1, 2}



Summary of Key American Association of Cancer Research Recommendations for WB-MRI Screening in Cancer Predisposition Syndrome^{3, 4}

servering in earlier i realisposition syne	
Li-Fraumeni syndrome	Every 12 mos. from diagnosis
Constitutional mismatch repair	Every 12 mos. beginning at 6-8 y old
deficiency syndrome	
Hereditary paraganglioma-	Every 24 mos. beginning at 6-8 y old
pheochromocytoma syndrome	
Hereditary retinoblastoma	Every 12 mos. beginning at 8 y old
Neurofibromatosis:	
Туре 1	Baseline tumor burden assessment at 16–20 y
	old
Type 2	Considered based on symptoms and lesion
	location



REFERENCES

1. NCCN Clinical Practice Guidelines in Oncology (NCCN Guidelines): Genetic/Familial High-Risk Assessment: Breast, Ovarian, and Pancreatic Version 2.2023. National Comprehensive Cancer Network (NCCN). Updated January 10, 2023. Accessed January 19, 2023.

https://www.nccn.org/professionals/physician_gls/pdf/genetics_bop.pdf

2. NCCN Clinical Practice Guidelines in Oncology (NCCN Guidelines): Multiple Myeloma Version 3.2023. National Comprehensive Cancer Network (NCCN). Updated December 8, 2022. Accessed February 21, 2023.

https://www.nccn.org/professionals/physician_gls/pdf/myeloma.pdf

3. Grasparil AD, Gottumukkala RV, Greer M-LC, Gee MS. Whole-body MRI surveillance of cancer predisposition syndromes: current best practice guidelines for use, performance, and interpretation. *American Journal of Roentgenology*. 2020;215(4):1002-1011.

4. Gottumukkala RV, Gee MS, Hampilos PJ, Greer MC. Current and Emerging Roles of Whole-Body MRI in Evaluation of Pediatric Cancer Patients. *Radiographics*. Mar-Apr 2019;39(2):516-534. doi:10.1148/rg.2019180130

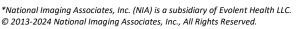



POLICY HISTORY

Date	Summary
March 2023	 Updated and background and references
	General Information moved to beginning of guideline with added
	statement on clinical indications not addressed in this guideline
April 2022	No changes



Reviewed / Approved by NIA Clinical Guideline Committee

Disclaimer: National Imaging Associates, Inc. (NIA) authorization policies do not constitute medical advice and are not intended to govern or otherwise influence the practice of medicine. These policies are not meant to supplant your normal procedures, evaluation, diagnosis, treatment and/or care plans for your patients. Your professional judgement must be exercised and followed in all respects with regard to the treatment and care of your patients. These policies apply to all Evolent Health LLC subsidiaries including, but not limited to, National Imaging Associates ("NIA"). The policies constitute only the reimbursement and coverage guidelines of NIA. Coverage for services varies for individual members in accordance with the terms and conditions of applicable Certificates of Coverage, Summary Plan Descriptions, or contracts with governing regulatory agencies. NIA reserves the right to review and update the guidelines at its sole discretion. Notice of such changes, if necessary, shall be provided in accordance with the terms and conditions of provider agreements and any applicable laws or regulations.





*National Imaging Associates, Inc.	
Clinical guidelines	Original Date: March 2009
CT/MRI GUIDANCE FOR NEEDLE PLACEMENT	
CT GUIDANCE FOR RADIATION FIELDS	
CPT Code:	Last Revised Date: April 2023
CT: 77011, 77012, 77013, 77014	
MRI: 77021, 77022	
Guideline Number: NIA_CG_105	Implementation Date: January 2024

GENERAL INFORMATION

- It is an expectation that all patients receive care/services from a licensed clinician. All appropriate supporting documentation, including recent pertinent office visit notes, laboratory data, and results of any special testing must be provided. If applicable: All prior relevant imaging results and the reason that alternative imaging cannot be performed must be included in the documentation submitted.
- Where a specific clinical indication is not directly addressed in this guideline, medical necessity determination will be made based on widely accepted standard of care criteria. These criteria are supported by evidence-based or peer-reviewed sources such as medical literature, societal guidelines and state/national recommendations.

IMPORTANT NOTE

The CPT codes describe the CT or MRI "guidance" component of a diagnostic procedure. Requests for these services should always be approved. This organization does not review these for medical necessity.

POLICY HISTORY

Date	Summary
April 2023	No changes
April 2022	No changes



Reviewed / Approved by NIA Clinical Guideline Committee

Disclaimer: National Imaging Associates, Inc. (NIA) authorization policies do not constitute medical advice and are not intended to govern or otherwise influence the practice of medicine. These policies are not meant to supplant your normal procedures, evaluation, diagnosis, treatment and/or care plans for your patients. Your professional judgement must be exercised and followed in all respects with regard to the treatment and care of your patients. These policies apply to all Evolent Health LLC subsidiaries including, but not limited to, National Imaging Associates ("NIA"). The policies constitute only the reimbursement and coverage guidelines of NIA. Coverage for services varies for individual members in accordance with the terms and conditions of applicable Certificates of Coverage, Summary Plan Descriptions, or contracts with governing regulatory agencies. NIA reserves the right to review and update the guidelines at its sole discretion. Notice of such changes, if necessary, shall be provided in accordance with the terms and conditions of provider agreements and any applicable laws or regulations.





*National Imaging Associates, Inc.	
Clinical guidelines	Original Date: September 1997
BREAST MRI	
CPT Codes:	Last Revised Date: May 2023
Unilateral without contrast 77046	
Bilateral without contrast 77047	
Unilateral without and with contrast 77048	
Bilateral without and with contrast 77049	
+0698T	
Guideline Number: NIA_CG_023	Implementation Date: January 2024

GENERAL INFORMATION

- It is an expectation that all patients receive care/services from a licensed clinician. All appropriate supporting documentation, including recent pertinent office visit notes, laboratory data, and results of any special testing must be provided. If applicable: All prior relevant imaging results and the reason that alternative imaging cannot be performed must be included in the documentation submitted.
- Where a specific clinical indication is not directly addressed in this guideline, medical necessity determination will be made based on widely accepted standard of care criteria. These criteria are supported by evidence-based or peer-reviewed sources such as medical literature, societal guidelines and state/national recommendations.

INDICATIONS FOR BREAST MRI

See <u>Legislative Requirements</u> for specific mandates in: Commonwealth of Pennsylvania<u>;</u> State of Connecticut; State of Illinois; State of North Carolina, State of Ohio

NO HISTORY OF KNOWN BREAST CANCER*

Dense breast tissue on mammography

• Inconclusive screening mammogram when category 0 has been specifically assigned due to breast characteristics limiting the sensitivity of mammography (e.g., extremely or heterogeneously dense breast, implants obscure breast tissue)

High risk screening breast MRI

 A Breast Cancer Risk Assessment (including the Breast Cancer Consortium Risk Model (BCSC) which incorporates breast density, the International Breast Cancer Intervention Study (IBIS)/

Page 1 of 13 Breast MRI *National Imaging Associates, Inc. (NIA) is a subsidiary of Evolent Health LLC. © 1997-2024 National Imaging Associates, Inc., All Rights Reserved. Tyrer-Cuzick model, the Breast and Ovarian Analysis of Disease Incidence and Carrier Estimation Algorithm model (BOADICEA), the modified Gail (also known as the Breast Cancer Risk assessment tool (BCRAT)) or other validated risk assessment models) that identifies the patient as having a lifetime risk of 20% or greater of developing breast cancer¹

- Approve annually beginning 10 years prior to youngest family member's age at diagnosis or at age 40, whichever comes first, but not before age 25²⁻⁶
- Patients with lifetime risk of 20% or greater of developing breast cancer based on history of lobular neoplasia (LCIS/ALH (Lobular Carcinoma in Situ /Atypical Lobular Hyperplasia)) or ADH (atypical ductal hyperplasia)
 - $\circ~$ Approve annually beginning at age of diagnosis of LCIS/ALH or ADH but not prior to age 25^2
- Patients with intermediate lifetime risk (15%-20%) of developing breast cancer based on a history lobular neoplasia (LCIS/ALH (Lobular Carcinoma in Situ /Atypical Lobular Hyperplasia)) or ADH (atypical ductal hyperplasia)) AND have dense breast tissue on mammography
 - Approve annually beginning at age of diagnosis of LCIS/ALH or ADH but not prior to age 25^{2, 7, 8}
- Patients with history of extensive chest irradiation (usually as treatment for Hodgkin's or other lymphoma between ages ten and thirty)
 - \circ Begin eight years after radiation, but not prior to age 25^2
- Patients with known BRCA 1/2 mutation
 - Approve annually starting at age 25^{2, 3}
- Patients not yet tested for BRCA gene, but with known BRCA mutation in first-degree relative
 Approve annually starting at age 25^{2, 3}
- Personal history of germline mutations known to predispose to a high risk of breast cancer:¹
 - o Li-Fraumeni syndrome (TP53 mutation)
 - Begin age 20-29 or age at earliest diagnosed breast cancer in family, if younger than age 20
 - Cowden syndrome (*PTEN*) or Bannayan-Riley-Ruvalcaba syndrome (BRRS)
 - Begin age 35 or 10 years before earliest breast cancer diagnosis in family, whichever comes first (NCCN 2022)
 - o ATM
 - Begin age 30-35 years
 - o BARD1
 - Begin age 40
 - o CDH1
 - Begin age 30
 - o CHEK2
 - Begin age 30-35 years
 - o **NF1**
 - Begin age 30, end age 50²
 - o PALB2
 - Begin age 30

Page **2** of **13** Breast MRI

*National Imaging Associates, Inc. (NIA) is a subsidiary of Evolent Health LLC. © 1997-2024 National Imaging Associates, Inc., All Rights Reserved.



- Peutz-Jeghers Syndrome (STK11)
 - Begin age 30
- o RAD51C
 - Begin age 40
- o RAD51D
 - Begin age 40

⁺For screening examination to detect breast cancer in any of the following situations. It is appropriate to perform screening breast MRI at routine intervals in patients at increased risk who are lactating.

Contrast-enhanced MRI is not recommended during pregnancy due to the trans-placental passage of gadolinium and potential concern for the exposure of the fetus to gadolinium.

For evaluation of identified lesion, mass, or abnormality in breast in any of the following situations

- Evaluation of suspected breast cancer when other imaging examinations, such as ultrasound and mammography, and physical examination are inconclusive for the presence of breast cancer, and biopsy could not be performed (e.g., seen only in single view mammogram without ultrasound correlation)
 - Includes skin changes of suspected inflammatory breast cancer if conventional imaging and skin biopsies are first performed and negative^{3, 9, 10}
- For evaluation of suspicious mass, lesion, distortion, or abnormality of the breast in patient with history of breast cancer when other imaging is inconclusive
- For cases of new nipple inversion when mammographic and sonographic findings are inconclusive, and a biopsy cannot be performed¹¹⁻¹³
- Patients diagnosed with biopsy-proven lobular neoplasia, i.e., LCIS/ALH (Lobular Carcinoma in Situ /Atypical Lobular Hyperplasia) or ADH (atypical ductal hyperplasia)^{2, 3, 14, 15}
- Spontaneous unilateral serous or bloody nipple discharge when conventional imaging is interpreted as BI-RADS 1-3 and there is no palpable mass thought to be related to the discharge^{2, 3, 16}
- Paget's disease of the nipple: to detect underlying ductal carcinoma when conventional imaging is interpreted as BI-RADS 1-3 and there is no palpable mass³
- For a phyllodes tumor diagnosed by biopsy, breast MRI may help determine extent of disease and resectability in selected cases. However routine use for surgical planning is controversial¹⁷⁻¹⁹
- Follow-up of a probably benign (BI-RADS 3) lesion seen only on prior MRI (when prior mammogram and ultrasound did not show the abnormality)²⁰⁻²²

HISTORY OF KNOWN BREAST CANCER

- Yearly surveillance for history of breast cancer and dense breast tissue on mammography⁴
- Yearly surveillance for individuals with personal history of breast cancer diagnosed before age 50⁴



Page **3** of **13** Breast MRI

- Yearly surveillance in patients with genetic or other risk factors placing them at high risk for a new cancer or recurrence^{3, 23}
- Yearly surveillance for individuals with a mammographically occult primary breast cancer²⁴.

Staging, treatment, and surveillance of patients with a known history of Breast Cancer

- Approve for initial staging when conventional imaging is indeterminate in defining the extent of cancer, or presence of multifocal, multicentric, or contralateral cancer, or if there is a discrepancy in estimated tumor size between physical exam and imaging^{2, 3, 14}
- For invasive lobular carcinoma that is poorly or inadequately defined by mammography, ultrasound, or physical exam^{2, 14}
- To identify primary cancer in a patient with axillary nodal adenocarcinoma and unidentified primary tumor²
- Prior to treatment: To serve as a baseline for comparison prior to a patient starting planned neoadjuvant chemotherapy²⁵

During or after treatment: To identify candidates for breast conserving therapy or evaluate response to treatment, including preoperative neoadjuvant therapy [within three (3) months]³

Silicone Implants

MRI is not indicated for evaluation of saline implant complications or for asymptomatic silicone implants.^{4, 26}

- Confirmation of suspected silicone gel-filled breast implant ruptures in asymptomatic patients, after an abnormal or indeterminate finding on mammography or breast ultrasound
- MRI is considered the gold standard for evaluation of symptomatic silicone implant rupture.^{3, 4} Prior imaging is not required in patients with silicone implants and symptoms of possible rupture.
- For postoperative evaluation of silicone breast implant complications when other imaging is inconclusive

Pre-operative

• For preoperative evaluation for known breast cancer when surgery planned within thirty (30) days to be determined on a case-by-case basis^{3, 14, 27, 28}

Post-operative/procedural evaluation

A follow-up study may be needed to help evaluate a patient's progress after treatment, procedure, intervention, or surgery. Documentation requires a medical reason that clearly indicates why additional imaging is needed for the type and area(s) requested⁴

Other Indications



Further evaluation of indeterminate findings on prior imaging (unless follow up is otherwise specified within the guideline):

- For initial evaluation of an inconclusive finding on a prior imaging report that requires further clarification
- One follow-up exam of a prior indeterminate MR/CT finding to ensure no suspicious interval change has occurred. (No further surveillance unless specified as highly suspicious or change was found on last follow-up exam.)

LEGISLATIVE REQUIREMENTS

- Commonwealth of Pennsylvania
 - The General Assembly of the Commonwealth of Pennsylvania hereby enacts as follows: Section 632 - Coverage for Mammographic Examinations and [Diagnostic] Breast Imaging and of the act of May 17, 1921 (P.L.682, No.284), known as The Insurance Company Law of 1921.
 - A group or individual health or sickness or accident insurance policy providing hospital or medical/surgical coverage and a group or individual subscriber contract or certificate issued by any entity subject to 40 Pa.C.S. Ch. 61 or 63, this act, the "Health Maintenance Organization Act," the "Fraternal Benefit Society Code" or an employe welfare benefit plan as defined in section 3 of the Employee Retirement Income Security Act of 1974 providing hospital or medical/surgical coverage shall also provide coverage for breast imaging.
 - The minimum coverage required shall include
 - supplemental magnetic resonance imaging or, if such imaging is not possible, ultrasound if recommended by the treating physician
 - all costs associated with one supplemental breast screening every year because the woman is believed to be at an increased risk of breast cancer due to:
 - o personal history of atypical breast histologies
 - o personal history or family history of breast cancer
 - $\circ \quad \mbox{genetic predisposition for breast cancer}$
 - $\circ \quad \mbox{prior therapeutic thoracic radiation therapy}$
 - heterogeneously dense breast tissue based on breast composition categories of the Breast Imaging and Reporting Data System established by the American College of Radiology with any one of the following risk factors
 - lifetime risk of breast cancer of greater than 20%, according to risk assessment tools based on family history;
 - personal history of BRCA1 or BRCA2 gene mutations;



- first-degree relative with a BRCA1 or BRCA2 gene mutation but not having had genetic testing herself;
- prior therapeutic thoracic radiation therapy between 10 and 30 years of age; or
- personal history of Li-Fraumeni syndrome, Cowden syndrome or Bannayan-Riley-Ruvalcaba syndrome or a first-degree relative with one of these syndromes; or
- extremely dense breast tissue based on breast composition (categories of the Breast Imaging and Reporting Data System established by the American College of Radiology)
- Nothing in this subsection shall be construed to require an insurer to cover the surgical procedure known as mastectomy or to prevent the application of deductible, copayment or coinsurance provisions contained in the policy or plan.
- Nothing in this subsection shall be construed as to preclude utilization review as provided under Article XXI of this act or to prevent the application of deductible, copayment or coinsurance provisions contained in the policy or plan for breast imaging in excess of the minimum coverage required.
- As used in this section: "Supplemental breast screening" means a medically necessary and clinically appropriate examination of the breast using either standard or abbreviated magnetic resonance imaging or, if such imaging is not possible, ultrasound if recommended by the treating physician to screen for breast cancer when there is no abnormality seen or suspected in the breast.

Source: Pennsylvania General Assembly, Senate Bill 8, Amended May 01, 2023²⁹

• State of Connecticut

- CT ST § 38a-530. Effective: October 1, 2020
 - Coverage for breast MRI is mandated within the State of Connecticut without coinsurance, copay of more than \$20 deductible, or other out of pocket expenses for women with dense breast tissue if the woman is believed to be at increased risk of breast cancer because of family or personal history of breast cancer, positive genetic testing. Coverage is also mandated for other indications determined by a woman's physician, or when screening is recommended by a physician and the woman is over age 40, has a family or prior history of breast cancer or has breast disease diagnosed through biopsy as benign. This applies to high deductible plans unless plans are used to establish an HRA or HSA to the extent permitted by federal law. Though not designated in the original intent of the bill, language includes the above provisions and criteria for breast MRI.
- Source: Connecticut General Assembly³⁰



• State of North Carolina

- Medicaid and NCHC cover magnetic resonance imaging (MRI) for the detection of:
 - Breast cancer in beneficiaries who are at a high genetic risk for breast cancer:
 - o known BRCA 1 or 2 mutation in beneficiary;
 - o known BRCA 1 or 2 mutation in relatives; or
 - pattern of breast cancer history in multiple first-degree relatives, often at a young age and bilaterally.
 - Breast cancer in beneficiaries who have breast characteristics limiting the sensitivity of mammography (such as dense breasts, implants, scarring after treatment for breast cancer).
 - A suspected occult breast primary tumor in beneficiaries with axillary nodal adenocarcinoma with negative mammography and clinical breast exam.
 - Breast cancer in beneficiaries with a new diagnosis of breast cancer. It can be used to determine the extent of the known cancer and/or to detect disease in the contralateral breast.
 - To evaluate implant integrity in beneficiaries with breast implants.
- Source: NC Medicaid³¹; amended September 15, 2020

• State of Illinois

- Commercial, Exchange, and Medicaid
 - MRI of the entire breast or breasts is approvable for individuals 35 years or older
 - o if a mammogram demonstrates heterogenous or dense breast tissue **OR**
 - when determined medically necessary by a physician licensed to practice medicine in all of its branches
 - Screening breast MRI approvable when determined medically necessary by a physician licensed to practice medicine in all of its branches

Source: Illinois General Assembly <u>Illinois General Assembly - Full Text of SB0162 (ilga.gov)</u>³²

• State of Ohio

Medicaid

Page **7** of **13** Breast MRI

- Section 1 (A)(3): "Supplemental breast cancer screening" means any additional screening method deemed medically necessary by a treating health care provider for proper breast cancer screening in accordance with applicable American college of radiology guidelines, including magnetic resonance imaging, ultrasound, or molecular breast imaging.
- Section 1 (C)(2) The benefits provided under division (B)(2) of this section shall cover expenses for supplemental breast cancer screening for an adult woman who meets either of the following conditions:

- (a) The woman's screening mammography demonstrates, based on the breast imaging reporting and data system established by the American college of radiology, that the woman has dense breast tissue;
- (b) The woman is at an increased risk of breast cancer due to family history, prior personal history of breast cancer, ancestry, genetic predisposition, or other reasons as determined by the woman's health care provider.

Source: Ohio General Assembly – HB 371³³ AM 134 3269-1 (state.oh.us)

BACKGROUND

Magnetic resonance imaging (MRI) of the breast is a useful tool for the detection and characterization of breast disease, assessment of local extent of disease, evaluation of treatment response, and guidance for biopsy and localization.³⁴ Breast MRI should always be bilateral to allow for assessment of symmetry between the breasts. MRI findings should be correlated with clinical history, physical examination, and the results of mammography and any other prior breast imaging.

OVERVIEW

MRI and risk evaluation – The age of a family member's diagnosis is **only** relevant for patients <u>under</u> <u>the age of 40</u>. Anyone 40 or over should be getting annual mammograms and breast MRIs if their lifetime risk is 20% or greater.

Nipple discharge – Nipple discharge is a common complaint with at least 80% of women having at least 1 episode. Discharge that is considered pathologic is unilateral, spontaneous, from one duct orifice and serous or bloody. Physiologic discharge will be bilateral, from multiple ducts, and white, green, or yellow in color. "In general, MRI may be considered in cases in which mammography and US have failed to identify an underlying cause of pathologic nipple discharge. The sensitivities of breast MRI for detecting the cause of the pathologic nipple discharge are 86% to 100% for invasive cancer and 40% to 100% for noninvasive disease".³⁵ Ductography (galactography) has the ability to demonstrate small lesions in the specific duct that is secreting the pathologic nipple discharge. However, it is invasive and may cause discomfort and pain. It can be time-consuming and technically challenging and the rate of inadequate or incomplete ductography is as high as 15%. The discharge must be present on the day of the study so that a cannula can be placed in the appropriate duct. Failure to cannulate the discharging duct may occur and cannulation of the wrong duct may cause a false-negative ductogram.³⁵

REFERENCES

1. NCCN Clinical Practice Guidelines in Oncology (NCCN Guidelines): Genetic/Familial High-Risk Assessment: Breast, Ovarian, and Pancreatic Version 2.2023. National Comprehensive Cancer Network (NCCN). Updated January 10, 2023. Accessed January 19, 2023.

https://www.nccn.org/professionals/physician_gls/pdf/genetics_bop.pdf

2. NCCN Clinical Practice Guidelines in Oncology (NCCN Guidelines): Breast Cancer Screening and Diagnosis Version 1.2022. National Comprehensive Cancer Network (NCCN). Updated June 2, 2022. Accessed November 20, 2022. https://www.nccn.org/professionals/physician_gls/pdf/breastscreening.pdf

3. Consensus Guideline on Diagnostic and Screening Magnetic Resonance Imaging of the Breast. American Society of Breast Surgeons (ASBrS). Updated June 22, 2017. Accessed December 17, 2021. June 22, 2017

4. ACR practice parameter for the performance of contrast-enhanced magnetic resonance imaging (MRI) of the breast. American College of Radiology. Updated 2018. Accessed November 20, 2022. https://www.acr.org/-/media/ACR/Files/Practice-Parameters/mr-contrast-breast.pdf

5. Levitan D. Which Breast Cancer Risk Models Are Most Accurate? Cancer Network. Updated February 27, 2019. Accessed November 20, 2022. https://www.cancernetwork.com/view/which-breast-cancer-risk-models-are-most-accurate

6. Marino MA, Riedl CC, Bernathova M, et al. Imaging Phenotypes in Women at High Risk for Breast Cancer on Mammography, Ultrasound, and Magnetic Resonance Imaging Using the Fifth Edition of the Breast Imaging Reporting and Data System. *Eur J Radiol*. Sep 2018;106:150-159. doi:10.1016/j.ejrad.2018.07.026

7. Feldman L, Babagbemi K. Patient-Friendly Summary of the ACR Appropriateness Criteria: Supplemental Breast Cancer Screening Based on Breast Density. *J Am Coll Radiol*. May 2022;19(5):e29. doi:10.1016/j.jacr.2022.02.008

8. Expert Panel on Breast I, Weinstein SP, Slanetz PJ, et al. ACR Appropriateness Criteria([®]) Supplemental Breast Cancer Screening Based on Breast Density. *J Am Coll Radiol*. Nov 2021;18(11S):S456-S473. doi:10.1016/j.jacr.2021.09.002

9. Giess CS, Chikarmane SA, Sippo DA, Birdwell RL. Clinical Utility of Breast MRI in the Diagnosis of Malignancy After Inconclusive or Equivocal Mammographic Diagnostic Evaluation. *AJR Am J Roentgenol*. Jun 2017;208(6):1378-1385. doi:10.2214/ajr.16.16751

 Yadav P, Chauhan S. Effectivity of combined diffusion-weighted imaging and contrast-enhanced MRI in malignant and benign breast lesions. *Pol J Radiol*. 2018;83:e82-e93. doi:10.5114/pjr.2018.74363
 Killelea B, Snowden M. Nipple inversion. Wolters Kluwer. Updated February 16, 2022. Accessed November 20, 2022. https://www.uptodate.com/contents/nipple-inversion

12. Del Riego J, Pitarch M, Codina C, et al. Multimodality approach to the nipple-areolar complex: a pictorial review and diagnostic algorithm. *Insights Imaging*. Aug 5 2020;11(1):89. doi:10.1186/s13244-020-00896-1

13. Geffroy D, Doutriaux-Dumoulins I. Clinical abnormalities of the nipple-areola complex: The role of imaging. *Diagn Interv Imaging*. Oct 2015;96(10):1033-44. doi:10.1016/j.diii.2015.07.001



14. NCCN Clinical Practice Guidelines in Oncology (NCCN Guidelines): Breast Cancer Version 4.2022. National Comprehensive Cancer Network (NCCN). Updated June 21, 2022. Accessed November 20, 2022. https://www.nccn.org/professionals/physician_gls/pdf/breast.pdf

15. Monticciolo DL, Newell MS, Moy L, Niell B, Monsees B, Sickles EA. Breast Cancer Screening in Women at Higher-Than-Average Risk: Recommendations From the ACR. *J Am Coll Radiol*. Mar 2018;15(3 Pt A):408-414. doi:10.1016/j.jacr.2017.11.034

16. Bahl M, Baker JA, Greenup RA, Ghate SV. Evaluation of Pathologic Nipple Discharge: What is the Added Diagnostic Value of MRI? *Ann Surg Oncol*. Dec 2015;22 Suppl 3:S435-41. doi:10.1245/s10434-015-4792-9

17. Grau AM, Chakravarthy AB, Chugh R. Phyllodes tumors of the breast. Wolters Kluwer. Updated July 14, 2021. Accessed December 20, 2022. https://www.uptodate.com/contents/phyllodes-tumors-of-the-breast

18. Li X, Guo H, Cong C, et al. The Potential Value of Texture Analysis Based on Dynamic Contrast-Enhanced MR Images in the Grading of Breast Phyllode Tumors. *Front Oncol*. 2021;11:745242. doi:10.3389/fonc.2021.745242

19. Ma W, Guo X, Liu L, et al. Magnetic resonance imaging semantic and quantitative features analyses: an additional diagnostic tool for breast phyllodes tumors. *Am J Transl Res*. 2020;12(5):2083-2092.

20. Lee KA, Talati N, Oudsema R, Steinberger S, Margolies LR. BI-RADS 3: Current and Future Use of Probably Benign. *Curr Radiol Rep*. 2018;6(2):5-5. doi:10.1007/s40134-018-0266-8

21. Panigrahi B, Harvey SC, Mullen LA, et al. Characteristics and Outcomes of BI-RADS 3 Lesions on Breast MRI. *Clin Breast Cancer*. Feb 2019;19(1):e152-e159. doi:10.1016/j.clbc.2018.08.011

22. Spick C, Bickel H, Polanec SH, Baltzer PA. Breast lesions classified as probably benign (BI-RADS 3) on magnetic resonance imaging: a systematic review and meta-analysis. *Eur Radiol*. May 2018;28(5):1919-1928. doi:10.1007/s00330-017-5127-y

23. Park VY, Kim EK, Kim MJ, Moon HJ, Yoon JH. Breast magnetic resonance imaging for surveillance of women with a personal history of breast cancer: outcomes stratified by interval between definitive surgery and surveillance MR imaging. *BMC Cancer*. Jan 22 2018;18(1):91. doi:10.1186/s12885-018-3998-1

24. Radiology ACo. ACR Appropriateness Criteria[®] Imaging after Breast Surgery. American College of Radiology. May 9, 2023. Updated New 2022. Accessed March 7, 2023.

https://acsearch.acr.org/docs/3178300/Narrative/

25. Slanetz PJ, Moy L, Baron P, et al. ACR Appropriateness Criteria([®]) Monitoring Response to Neoadjuvant Systemic Therapy for Breast Cancer. *J Am Coll Radiol*. Nov 2017;14(11s):S462-s475. doi:10.1016/j.jacr.2017.08.037

26. Lourenco AP, Moy L, Baron P, et al. ACR Appropriateness Criteria([®]) Breast Implant Evaluation. *J Am Coll Radiol*. May 2018;15(5s):S13-s25. doi:10.1016/j.jacr.2018.03.009

27. Susnik B, Schneider L, Swenson KK, et al. Predictive value of breast magnetic resonance imaging in detecting mammographically occult contralateral breast cancer: Can we target women more likely to have contralateral breast cancer? *J Surg Oncol*. Jul 2018;118(1):221-227. doi:10.1002/jso.25130

Page **10** of **13** Breast MRI 28. Wong SM, Prakash I, Trabulsi N, et al. Evaluating the Impact of Breast Density on Preoperative MRI in Invasive Lobular Carcinoma. *J Am Coll Surg*. May 2018;226(5):925-932.

doi:10.1016/j.jamcollsurg.2018.01.045

29. Pennsylvania GAo. The General Assembly of Pennsylvania Senate Bill No. 8 Session of 2023. June 1, 2023. Updated May 1, 2023. Accessed June 1, 2023.

https://www.legis.state.pa.us/cfdocs/billinfo/billinfo.cfm?syear=2023&body=S&type=B&bn=0008 30. Connecticut General Assembly: § 38a-530. Mandatory coverage for mammography, breast ultrasound and magnetic resonance imaging. Accessed November 20, 2022.

https://www.cga.ct.gov/current/pub/chap_700c.htm

31. NC Medicaid Division of Health Benefits. Breast Imaging Procedures. Clinical Coverage Policy No: 1K-1; 3.2.1(c). Breast Magnetic Resonance Imaging. Accessed November 20, 2022.

https://medicaid.ncdhhs.gov/media/7865/open

32. Illinois General Assembly. Senate Bill 0162: 215 ILCS 5/356g (a)(4); 215 ILCS 125/4-6.1 (a)(4); and 305 ILCS 5/5-5 (D) & (E). Effective date January 1, 2020. Accessed November 20, 2022.

https://www.ilga.gov/legislation/fulltext.asp?DocName=&SessionId=108&GA=101&DocTypeId=SB&Do cNum=162&GAID=15&LegID=&SpecSess=&Session=

33. Ohio General Assembly. House Bill Number 371 (amendment). Section 1: (A)3; (C)(2)(a); (C)(2)(b). Effective September 23, 2022. Accessed February 25, 2023. https://search-

prod.lis.state.oh.us/solarapi/v1/general_assembly_134/bills/hb371/EN/06/hb371_06_EN?format=pdf 34. Panourgias E, Bourgioti C, Koureas A, Koutoulidis V, Metaxas G, Moulopoulos LA. MR imaging features and tumor biomarkers of screen-detected and non-screen detected breast cancers: preliminary results of a comparative study. *Clin Imaging*. Nov-Dec 2018;52:350-355. doi:10.1016/j.clinimag.2018.08.011

35. American College of Radiology. ACR Appropriateness Criteria® Evaluation of Nipple Discharge. Updated 2022. Accessed November 30, 2022, 2022. https://acsearch.acr.org/docs/3099312/Narrative/



POLICY HISTORY

Date	Summary	
May 2023	Updated background	
	Updated references	
	Added dense breast to indications for breast MRI	
	Change screening ages based on society recommendations for high-risk conditions	
	 Added language regarding lactating and pregnant patients 	
	 General Information moved to beginning of guideline with added statement on clinical indications not addressed in this guideline 	
	Added statement regarding further evaluation of indeterminate	
	findings on prior imaging	
September 2022	Added mandate language for State of Illinois	
June 2022	Added criteria for an intermediate lifetime risk of breast cancer	
	Reformatted mandates	
April 2022	Revised high-risk screening section for germline mutations	
	Updated background section on genetic syndromes	
	Updated citations	



Reviewed / Approved by NIA Clinical Guideline Committee

Disclaimer: National Imaging Associates, Inc. (NIA) authorization policies do not constitute medical advice and are not intended to govern or otherwise influence the practice of medicine. These policies are not meant to supplant your normal procedures, evaluation, diagnosis, treatment and/or care plans for your patients. Your professional judgement must be exercised and followed in all respects with regard to the treatment and care of your patients. These policies apply to all Evolent Health LLC subsidiaries including, but not limited to, National Imaging Associates ("NIA"). The policies constitute only the reimbursement and coverage guidelines of NIA. Coverage for services varies for individual members in accordance with the terms and conditions of applicable Certificates of Coverage, Summary Plan Descriptions, or contracts with governing regulatory agencies. NIA reserves the right to review and update the guidelines at its sole discretion. Notice of such changes, if necessary, shall be provided in accordance with the terms and conditions of provider agreements and any applicable laws or regulations.



*National Imaging Associates, Inc.	
Clinical guidelines	Original Date: April 1999
CT BONE DENSITY STUDY	
CPT Codes: 77078	Last Revised Date: March 2023
Guideline Number: NIA_CG_060-2	Implementation Date: January 2024

GENERAL INFORMATION

- It is an expectation that all patients receive care/services from a licensed clinician. All
 appropriate supporting documentation, including recent pertinent office visit notes, laboratory
 data, and results of any special testing must be provided. If applicable: All prior relevant imaging
 results and the reason that alternative imaging cannot be performed must be included in the
 documentation submitted.
- Where a specific clinical indication is not directly addressed in this guideline, medical necessity determination will be made based on widely accepted standard of care criteria. These criteria are supported by evidence-based or peer-reviewed sources such as medical literature, societal guidelines and state/national recommendations.

INDICATIONS FOR CT BONE DENSITY STUDY

For first time baseline study¹⁻⁵

Patient with <u>suspected</u> <u>osteoporosis</u> <u>or</u> <u>osteopenia</u> meeting any of the following criteria when DXA scanning is not available or for patients with advanced degenerative changes of the spine or who are severely obese (BMI > 35 kg/m) that may limit the efficacy of DXA scans

- Asymptomatic women 65 years of age or older
- For post-menopausal women age < 65 or during the menopause transition, and men < 70 having at least one of the following applicable risk factors for low bone mass or fractures:
 - Low body weight (< 127 lb. or 57.6 kg or BMI < 20 kg per m)
 - A history of fracture
 - History of maternal hip fracture that occurred after the age of 50 years
 - High risk medications (e.g., steroids or glucocorticosteroids, medroxyprogesterone acetate, anticonvulsants, heparin, lithium, estrogen receptor modulators, calcitonin, or bisphosphonates)
 - o History of estrogen deficiency
 - History of amenorrhea for greater than 1 year before the age of 42

Page **1** of **7** CT Bone Density Study

- Conditions that cause or contribute to osteoporosis and fractures (e.g., malabsorption syndromes, inflammatory bowel disease and other gastrointestinal conditions, metabolic bone disease, hyperparathyroidism, hypogonadism, thyroid hormone therapy or hyperthyroidism, chemotherapy, long-term heparin therapy, rheumatologic and autoimmune diseases, renal failure, hematologic disorders, multiple myeloma, chronic alcoholism, cerebral palsy, etc.)
- o Current use of cigarettes
- Loss of body height (> 4 cm (> 1.5 inches))¹
- Men aged 70 or older
- Individuals with fragility fractures, including vertebral abnormalities that are indicative of osteoporosis, osteopenia, low bone mineral content, or vertebral fractures seen on other imaging studies/x-ray
- Individuals aged 50 years and older who develop a wrist, hip, spine, or proximal humerus fracture with minimal or no trauma, excluding pathologic fractures
- Eating disorders, including anorexia nervosa and bulimia
- Individuals who have had gastric bypass for obesity (accuracy of DXA may be affected by obesity)
- Males and females greater than or equal to 50 years of age with advanced degenerative changes of the spine (with or without scoliosis), or other conditions that may falsely elevate bone marrow density

Follow-up of individuals with <u>known</u> osteoporosis or osteopenia^{6, 7}

- In women with low to moderate risk reassess fracture risk in 2-4 years
- In post-menopausal women with a low bone mineral density at high risk for fractures on treatment, monitor the spine and hip every 1-3 years
- For patients on bisphosphonates, reassess fracture risk every 3-5 years
- No previous bone density within past 23 months **AND** meets any one of the above risk factor criteria. (More frequent BMD testing may be warranted in certain clinical situations and should be determined on a case-by-case basis.)

Indications for QCT/pQCT in pediatric and adolescent include⁸:

- Individuals receiving (or expected to receive) glucocorticoid therapy for more than 3 months
- Individuals receiving radiation or chemotherapy for malignancies
- Individuals with an endocrine disorder known to adversely affect BMD (e.g., hyperparathyroidism, hyperthyroidism, growth hormone deficiency or Cushing's syndrome)
- Individuals with bone dysplasias known to have excessive fracture risk (osteogenesis imperfecta, osteopetrosis) or high BMD, such as prolonged exposure to fluoride



 Individuals with medical conditions that could alter bone marrow density, such as: (chronic renal failure, inflammatory arthritides, eating disorders, organ transplantation, prolonged immobilization, sprue, inflammatory bowel disease, malnutrition, cystic fibrosis, osteomalacia, acromegaly, cirrhosis, HIV infection, prolonged exposure to fluorides, and hematologic disorders (thalassemia, sickle cell disease))

BACKGROUND

Bone mineral density (BMD) measurement identifies patients with low bone density and increased fracture risk. Methods for measuring BMD are non-invasive, painless, and available on an outpatient basis. Dual energy x-ray absorptiometry (DXA), previously referred to as DEXA, is the most commonly used method of evaluating BMD and is the only BMD technology for which World Health Organization (WHO) criteria for the diagnosis of osteoporosis can be used. Patients who have a BMD that is 2.5 standard deviations below that of a "young normal" adult (T-score at or below -2.5) are deemed to have osteoporosis. Quantitative computed tomography (QCT) has not been validated for WHO criteria but can identify patients with low BMD compared to the QCT reference database, and it can be used to identify patients who are at risk of fracture.

OVERVIEW:

DXA – Dual energy x-ray absorptiometry (DXA) is most often used to measure bone mineral density due to its low radiation exposure, low precision error, and capacity to measure multiple skeletal sites (spine, hip, or total body).

Axial DXA – This provides the "gold standard". Axial DXA predicts fracture risk at the site being measured.

Peripheral DXA – This device measures BMD at peripheral sites, generally at the heel or wrist. It is relatively cheap and portable and is an option when there is limited access to axial DXA.

Quantitative computed tomography (QCT) – QCT measures volumetric integral, trabecular, and cortical bone density at the spine and hip and can be used to determine bone strength. Radiation dose is increased when compared with DXA. Indications are the same for QCT as DXA; however, DXA is recommended as the first-line test in most cases.^{1, 2}

Fracture Risk Assessment - The fracture risk assessment (FRAX) tool estimates the 10-year risk of having a fracture based on factors such as age, sex, body mass index (BMI), previous fractures, parental fracture history, glucocorticoid use, rheumatoid arthritis, and conditions predisposing to secondary osteoporosis (insulin-dependent diabetes, osteogenesis imperfecta in adults, untreated long-standing hyperthyroidism, hypogonadism or premature menopause (<45 years), chronic malnutrition, or malabsorption and chronic liver disease) and tobacco and



alcohol use. Based on FRAX, a 65-year-old woman, without any additional conditions increasing fracture risk, has a 9.3% 10-year risk of developing a fracture. This value is therefore used as the risk level cut-off recommending screening in patients younger than 65.⁹

Ethnicity and Screening - Due to the potential negative consequences of fractures and the lack of an optimal age at which to screen populations of different ethnicity, the US Preventive Services Task Force (USPSTF) now recommends screening all women aged 65 and older regardless of race and ethnicity.

Follow-up Imaging – Follow-up imaging is performed on patients at risk of developing osteoporosis or to evaluate the outcome of osteoporosis treatment. Follow-up imaging is generally performed at 1-2 years after initiation of therapy for osteoporosis and subsequently every 2 years unless clinical circumstances prompt earlier imaging. In patients at increased risk for developing osteoporosis, imaging may be performed more frequently, particularly with patients with certain medical conditions and taking medications predisposing to fracture. The later population includes those undergoing long-term therapy with common medications such as heparin or glucocorticoids.

Pediatric and Adolescent patients - As QCT can assess both volume and density of bone in the axial and appendicular skeleton, it may be more useful than DXA scans in children. Bone mineral density measurement in children and adolescents is indicated whenever clinical management is likely to be impacted by the test results.



REFERENCES:

1. American College of Radiology. ACR Appropriateness Criteria[®] Osteoporosis and Bone Mineral Density. American College of Radiology (ACR). Updated 2022. Accessed December 14, 2022. https://acsearch.acr.org/docs/69358/Narrative/

2. Cosman F, de Beur SJ, LeBoff MS, et al. Clinician's Guide to Prevention and Treatment of Osteoporosis. *Osteoporos Int*. 2014;25(10):2359-2381. doi:10.1007/s00198-014-2794-2

3. Curry SJ, Krist AH, Owens DK, et al. Screening for Osteoporosis to Prevent Fractures: US Preventive Services Task Force Recommendation Statement. *Jama*. Jun 26 2018;319(24):2521-2531. doi:10.1001/jama.2018.7498

4. International Society for Clinical Densitometry. Adult Positions. International Society for Clinical Densitometry (ISCD). Updated May 28, 2019. Accessed December 14, 2022. https://iscd.org/learn/official-positions/adult-positions/

5. Jeremiah MP, Unwin BK, Greenawald MH, Casiano VE. Diagnosis and Management of Osteoporosis. *Am Fam Physician*. Aug 15 2015;92(4):261-8.

6. Eastell R, Rosen CJ, Black DM, Cheung AM, Murad MH, Shoback D. Pharmacological Management of Osteoporosis in Postmenopausal Women: An Endocrine Society* Clinical Practice Guideline. *J Clin Endocrinol Metab*. May 1 2019;104(5):1595-1622. doi:10.1210/jc.2019-00221

7. Shoback D, Rosen CJ, Black DM, Cheung AM, Murad MH, Eastell R. Pharmacological Management of Osteoporosis in Postmenopausal Women: An Endocrine Society Guideline Update. *J Clin Endocrinol Metab*. 2020;105(3):587-594. doi:10.1210/clinem/dgaa048

8. American College of Radiology (ACR), Society for Pediatric Radiology (SPR), Society of Skeletal Radiology (SSR). ACR–SPR–SSR practice parameter for the performance of musculoskeletal quantitative computed tomography (QCT). American College of Radiology. Updated 2018. Accessed December 14, 2022. https://www.acr.org/-/media/ACR/Files/Practice-Parameters/qct.pdf

9. Centre for Metabolic Bone Diseases, Kanis JA. FRAX[®] Fracture Risk Assessment Tool. University of Sheffield. Accessed December 14, 2022.

https://www.sheffield.ac.uk/FRAX/tool.jsp



POLICY HISTORY

Date	Summary
March 2023	Updated references
	 Added section on DJD of spine and qCT
	General Information moved to beginning of guideline with added
	statement on clinical indications not addressed in this guideline
	Removed additional resources
April 2022	Added new section regarding pediatric and adolescent patients



Reviewed / Approved by NIA Clinical Guideline Committee

Disclaimer: National Imaging Associates, Inc. (NIA) authorization policies do not constitute medical advice and are not intended to govern or otherwise influence the practice of medicine. These policies are not meant to supplant your normal procedures, evaluation, diagnosis, treatment and/or care plans for your patients. Your professional judgement must be exercised and followed in all respects with regard to the treatment and care of your patients. These policies apply to all Evolent Health LLC subsidiaries including, but not limited to, National Imaging Associates ("NIA"). The policies constitute only the reimbursement and coverage guidelines of NIA. Coverage for services varies for individual members in accordance with the terms and conditions of applicable Certificates of Coverage, Summary Plan Descriptions, or contracts with governing regulatory agencies. NIA reserves the right to review and update the guidelines at its sole discretion. Notice of such changes, if necessary, shall be provided in accordance with the terms and conditions of provider agreements and any applicable laws or regulations.





*National Imaging Associates, Inc.	
Clinical guidelines Original Date: July 2008	
BONE MARROW MRI	
CPT Codes: 77084	Last Revised Date: March 2023
Guideline Number: NIA_CG_059	Implementation Date: January 2024

GENERAL INFORMATION

- It is an expectation that all patients receive care/services from a licensed clinician. All appropriate supporting documentation, including recent pertinent office visit notes, laboratory data, and results of any special testing must be provided. If applicable: All prior relevant imaging results and the reason that alternative imaging cannot be performed must be included in the documentation submitted.
- Where a specific clinical indication is not directly addressed in this guideline, medical necessity determination will be made based on widely accepted standard of care criteria. These criteria are supported by evidence-based or peer-reviewed sources such as medical literature, societal guidelines and state/national recommendations.

INDICATIONS FOR BONE MARROW MRI (images entire body)

- For the diagnosis, staging and follow-up of patients with multiple myeloma (MM), as well as leukemia and other related hematological malignancies¹⁻³
- Suspected progression of smoldering multiple myeloma (SMM) to multiple myeloma (MM) or high risk SMM patients³⁻⁵
- Diagnosis and assessment of treatment response in diffuse or multifocal marrow disorders (e.g., chronic recurrent multifocal osteomyelitis; marrow involvement in storage diseases, such as Gaucher's, or hematologic malignancies/ processes (e.g., Waldenström macroglobulinemia) when the diagnosis is in doubt)⁶⁻⁸

NOTE: If the request is for whole body MRI screening for a rare genetic predisposition syndrome (such as Li-Fraumeni syndrome (LFS) constitutional mismatch repair deficiency (CMMRD) syndrome, neurofibromatosis type 1 etc.) an unlisted MRI study may be more appropriate, please see NIA GL 063*.

Page **1** of **6** Bone Marrow MRI

BACKGROUND

Magnetic Resonance Imaging (MRI) is currently used for the detection of metastatic disease to the bone marrow. Bone marrow MRI, using moving tables and special coils to survey the whole body, is used for screening to search for primary tumors and metastases. The unique soft tissue contrast of MRI enables precise assessment of bone marrow infiltration and adjacent soft tissues allowing detection of alterations within the bone marrow earlier than with other imaging modalities. MRI results in a high detection rate for both focal and diffuse disease, mainly due to its high sensitivity in directly assessing the bone marrow components: fat- and water-bound protons.

When bone marrow MRI is indicated, it is a single CPT code study with large field of view images covering the osseous structures, usually in two planes. The study covers from the vertex to the heels. Individual CPT codes corresponding to multiple separate studies of portions of the axial and appendicular skeleton are not necessary for bone marrow MRI.

Some conditions with diffuse marrow infiltration are not confined to the musculoskeletal system. Additional dedicated organ MRI exams may also be required for these patients.

OVERVIEW

MRI allows bone marrow components to be visualized and is the most sensitive technique for the detection of bone marrow pathologies. The soft tissue contrast of MRI enables detection of alterations within the bone marrow before osseous destruction becomes apparent on CT. Whole body bone marrow MRI has been applied for bone marrow screening of metastasis, as well as for systemic primary bone malignancies, such as multiple myeloma (MM). Sensitive detection is mandatory to estimate prognosis and to determine adequate therapy.

Multiple myeloma and related conditions include: "1. Multiple myeloma- monoclonal proliferation of plasma cells with myeloma-defining CRAB (Calcium level elevation, Renal failure, Anemia, or Bone lesions) findings; 2. MGUS (monoclonal gammopathy of undetermined significance) - monoclonal proliferation of plasma cells without myeloma-defining CRAB; 3. Solitary plasmacytoma – monoclonal plasma cells manifesting as a single tumor; and 4. Smoldering myeloma - monoclonal proliferation of plasma cells in bone marrow and/or serum/urine with abnormal levels of monoclonal protein."⁹

MRI findings are included as one of the International Myeloma Working Group (IMWG) diagnostic criteria of active myeloma.² Although MRI is not the only imaging tool for diagnosis, when "more than one focal lesion on MRI that is at least 5 mm or greater in size" in addition to >10% clonal bone marrow plasma cells, the diagnosis of active myeloma can be made. For smoldering multiple myeloma (SMM), defined as asymptomatic patients with increased levels of M protein and increased bone marrow plasma cells, "The IMWG now recommends that one of following: PET-CT, Low dose whole body CT (LDWBCT), or MRI of the whole body or spine (Bone marrow MRI) be done in all patients with suspected smoldering myeloma, with the exact

Page **2** of **6** Bone Marrow MRI



imaging modality determined by availability and resources".^{4, 10} The importance of imaging in the diagnosis of active myeloma is highlighted as "The IMWG consensus statement now recommends that SMM patients with more than one unequivocal focal lesion (diameter > 5 mm) should be considered to have symptomatic myeloma that requires treatment".² Recent advances have allowed the identification of a subset of SMM patients with a greater than 80% risk of progression to MM in 2 years based on biomarkers.⁵



REFERENCES

1. Angtuaco EJ, Fassas AB, Walker R, Sethi R, Barlogie B. Multiple myeloma: clinical review and diagnostic imaging. *Radiology*. Apr 2004;231(1):11-23. doi:10.1148/radiol.2311020452

2. Dutoit JC, Verstraete KL. MRI in multiple myeloma: a pictorial review of diagnostic and post-treatment findings. *Insights Imaging*. 2016;7(4):553-569. doi:10.1007/s13244-016-0492-7

3. NCCN Clinical Practice Guidelines in Oncology (NCCN Guidelines): Multiple Myeloma Version 3.2023. National Comprehensive Cancer Network (NCCN). Updated December 8, 2022. Accessed December 29, 2022.

https://www.nccn.org/professionals/physician_gls/pdf/myeloma.pdf

4. Criteria for the Diagnosis of Multiple Myeloma. International Myeloma Working Group (IMWG). Updated September 11, 2018. Accessed December 29, 2022.

https://www.myeloma.org/international-myeloma-working-group-imwg-criteria-diagnosis-multiple-myeloma

5. Caers J, Fernández de Larrea C, Leleu X, et al. The Changing Landscape of Smoldering Multiple Myeloma: A European Perspective. *Oncologist*. 2016;21(3):333-342. doi:10.1634/theoncologist.2015-0303

6. Laudemann K, Moos L, Mengel E, et al. Evaluation of treatment response to enzyme replacement therapy with Velaglucerase alfa in patients with Gaucher disease using wholebody magnetic resonance imaging. *Blood Cells Mol Dis*. Mar 2016;57:35-41. doi:10.1016/j.bcmd.2015.11.003

7. Simpson WL, Hermann G, Balwani M. Imaging of Gaucher disease. *World J Radiol*. 2014;6(9):657-668. doi:10.4329/wjr.v6.i9.657

8. Voit AM, Arnoldi AP, Douis H, et al. Whole-body Magnetic Resonance Imaging in Chronic Recurrent Multifocal Osteomyelitis: Clinical Longterm Assessment May Underestimate Activity. *J Rheumatol*. Aug 2015;42(8):1455-62. doi:10.3899/jrheum.141026

9. Navarro SM, Matcuk GR, Patel DB, et al. Musculoskeletal Imaging Findings of Hematologic Malignancies. *Radiographics*. May-Jun 2017;37(3):881-900. doi:10.1148/rg.2017160133 10. Kumar SK, Callander NS, Hillengass J, et al. NCCN Guidelines Insights: Multiple Myeloma, Version 1.2020. *J Natl Compr Canc Netw*. Oct 1 2019;17(10):1154-1165. doi:10.6004/jnccn.2019.0049

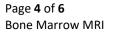



POLICY HISTORY

Date	Summary
March 2023	Removed duplicate statement for treatment follow up
	 Updated references Removed additional resources
	 Added statement on clinical indications not addressed in this guideline
April 2022	 Added statement for whole body MRI related to genetic predisposition syndromes



Reviewed / Approved by NIA Clinical Guideline Committee

Disclaimer: National Imaging Associates, Inc. (NIA) authorization policies do not constitute medical advice and are not intended to govern or otherwise influence the practice of medicine. These policies are not meant to supplant your normal procedures, evaluation, diagnosis, treatment and/or care plans for your patients. Your professional judgement must be exercised and followed in all respects with regard to the treatment and care of your patients. These policies apply to all Evolent Health LLC subsidiaries including, but not limited to, National Imaging Associates ("NIA"). The policies constitute only the reimbursement and coverage guidelines of NIA. Coverage for services varies for individual members in accordance with the terms and conditions of applicable Certificates of Coverage, Summary Plan Descriptions, or contracts with governing regulatory agencies. NIA reserves the right to review and update the guidelines at its sole discretion. Notice of such changes, if necessary, shall be provided in accordance with the terms and conditions of provider agreements and any applicable laws or regulations.





*National Imaging Associates, Inc.	
Clinical guidelines	Original Date: July 1999
HEART (Cardiac) PET with CT for Attenuation	
CPT Codes: 78459, 78491, 78492, +78434,	Last Revised Date: May 2023
78429, 78430, 78431, 78432, 78433	
Guideline Number: NIA_CG_079	Implementation Date: January 2024

GENERAL INFORMATION

- It is an expectation that all patients receive care/services from a licensed clinician. All appropriate supporting documentation, including recent pertinent office visit notes, laboratory data, and results of any special testing must be provided. If applicable: All prior relevant imaging results and the reason that alternative imaging cannot be performed must be included in the documentation submitted.
- Where a specific clinical indication is not directly addressed in this guideline, medical necessity determination will be made based on widely accepted standard of care criteria. These criteria are supported by evidence-based or peer-reviewed sources such as medical literature, societal guidelines and state/national recommendations.

This guideline is for stress imaging, specifically Heart (Cardiac) PET imaging, with appropriate preference for suitable alternatives, such as stress echocardiography (SE) or myocardial perfusion imaging (MPI), when more suitable, unless otherwise stated (refer to <u>Background</u> <u>section</u>).

INDICATIONS FOR HEART PET WITH CT FOR ATTENUATION¹⁻⁴

- SUSPECTED CAD (When neither SE nor MPI have provided or are expected to provide optimal imaging)
 - Symptomatic patients without known CAD (use **Diamond Forrester Table**)
 - Low or intermediate pretest probability and unable to exercise <u>(SE diversion not</u> required)
 - High pretest probability *(SE diversion not required)*
 - Repeat testing in a patient with new or worsening symptoms and negative result at least one year ago **AND** meets one of the criteria above
- Asymptomatic patients without known CAD (SE diversion not required)

- Previously unevaluated ECG evidence of possible myocardial ischemia including substantial ischemic ST segment or T wave abnormalities (<u>see section in</u> <u>Overview</u>)
- Previously unevaluated pathologic Q waves (see section in Overview)
- Unevaluated complete left bundle branch block

ABNORMAL CALCIUM SCORES (CAC)⁴⁻⁸ (When neither SE nor MPI have provided, or are expected to provide, optimal imaging)

- ASYMPTOMATIC patient with a calcium score >400, not previously evaluated
- SYMPTOMATIC patient with prior CAC ≥ 100

INCONCLUSIVE CAD EVALUATION AND OBSTRUCTIVE CAD REMAINS A CONCERN (When neither SE nor MPI have provided, or are expected to provide, optimal imaging)

- Exercise stress ECG with low-risk Duke treadmill score (≥5), (see section in Overview) but
 patient's current symptoms indicate an intermediate or high pretest probability (SE
 diversion not required for high pretest probability)
- Exercise stress ECG with an intermediate Duke treadmill score (*SE diversion not required for symptoms consistent with high pretest probability*)
- Inconclusive/borderline coronary computed tomography angiography (CCTA) (e.g., 40 -70% lesions)
- Non-diagnostic exercise stress test with physical inability to achieve target heart rate (THR) <u>(SE diversion not required)</u>
- An intermediate evaluation by prior stress imaging () (SE diversion not required)
- Coronary stenosis of unclear significance on previous coronary angiography⁴

FOLLOW-UP OF PATIENT'S POST CORONARY REVASCULARIZATION (PCI or CABG) (When neither SE nor MPI have provided, or are expected to provide, optimal imaging)⁴

• Asymptomatic, follow-up stress imaging at a minimum of 2 years post coronary artery bypass grafting (CABG), or percutaneous coronary intervention (PCI), (whichever is later), is appropriate only for patients with a history of silent ischemia or a history of a prior left main stent

OR

• For patients with high occupational risk (e.g., associated with public safety, airline and boat pilots, bus and train drivers, bridge and tunnel workers/toll collectors, police officers, and firefighters)

New, recurrent, or worsening symptoms post coronary revascularization, is an indication for stress imaging, if it will alter management (SE diversion not required for typical anginal symptoms or symptoms documented to be similar to those prior to revascularization)



FOLLOW-UP OF KNOWN CAD (When neither SE nor MPI have provided or are expected to provide optimal imaging)

Follow-up of asymptomatic or stable symptoms when last invasive or non-invasive assessment of coronary disease showed hemodynamically significant CAD (ischemia on stress test or FFR ≤ 0.80 or significant stenosis in a major vessel (≥ 50% left main coronary artery or ≥ 70% LAD, LCX, RCA)) over two years ago, without intervening coronary revascularization is an appropriate indication for stress imaging in patients if it will alter management

SPECIAL DIAGNOSTIC CONDITIONS REQUIRING CORONARY EVALUATION (When neither SE nor MPI have provided, or are expected to provide, optimal imaging)

- Prior acute coronary syndrome (as documented in MD notes), without subsequent invasive or non-invasive coronary evaluation
- Newly diagnosed systolic heart failure or diastolic heart failure, with reasonable suspicion of cardiac ischemia (prior events, risk factors), unless invasive coronary angiography is immediately planned^{2, 9, 10}
- Reduced LVEF ≤ 50% requiring myocardial viability assessment to assist with decisions regarding coronary revascularization. (Diversion from PET not required when LVEF less than or equal to 40%)⁹⁻¹¹
- Ventricular arrhythmias
 - Sustained ventricular tachycardia (VT) > 100 bpm, ventricular fibrillation (VF), or exercise-induced VT, when invasive coronary arteriography is not the immediately planned test¹²
 - Nonsustained VT, multiple episodes, each ≥ 3 beats at ≥ 100 bpm, frequent PVC's (defined as greater than or equal to 30/hour on remote monitoring) without known cause or associated cardiac pathology, when an exercise ECG cannot be performed
- Prior to Class IC antiarrhythmic drug initiation (Propafenone or Flecainide), as well as annually in intermediate and high global risk patients (SE diversion not required)¹³
- Assessment of hemodynamic significance of one of the following documented conditions¹⁴:
 - Anomalous coronary arteries¹⁵
 - Muscle bridging of coronary artery ^{4, 16}
- Coronary aneurysms in Kawasaki's disease¹⁷ or due to atherosclerosis
- Following radiation therapy to the anterior or left chest, at 5 years post initiation and every 5 years thereafter¹⁸
- To diagnose microvascular dysfunction in patients with persistent stable anginal chest pain with suspected ischemia and nonobstructive coronary artery disease (INOCA), as documented in provider notes (*no MPI diversion required*).¹⁹



- **Cardiac Sarcoidosis²⁰⁻²²** (may be approved as a combination study with MPI for the evaluation and treatment of sarcoidosis)²³
 - Evaluation and therapy monitoring in patients with sarcoidosis, after documentation of suspected cardiac involvement by echo or ECG, when CMR has not been performed
 - Evaluation of suspected cardiac sarcoid, after CMR has shown equivocal or negative findings in the setting of a high clinical suspicion²²
 - Evaluation of CMR findings showing highly probable cardiac sarcoidosis, when PET could serve to identify inflammation and the consequent potential role for immunosuppressive therapy²²
 - Initial and follow-up PET in monitoring therapy for cardiac sarcoid with immunosuppressive therapy, typically about 4 times over 2 years
- Infective Endocarditis
 - In suspected infective endocarditis with moderate to high probability (i.e., staph bacteremia, fungemia, prosthetic heart valve, or intracardiac device), when TTE and TEE have been inconclusive with respect to diagnosis of infective endocarditis or characterization of paravalvular invasive complications²⁴⁻²⁶
- Aortitis
 - For diagnosis and surveillance of Aortitis, PET/CT or PET/MRI^{*} hybrid imaging²⁷
 *NOTE: If PET/MR study is requested, there is no specific CPT Code for this imaging study and a Health Plan review will be required.

PRIOR TO ELECTIVE NON-CARDIAC SURGERY (When neither SE nor MPI have provided or are expected to provide optimal imaging)

- An intermediate or high risk surgery with of one or more risk factors (see below), AND documentation of an inability to walk (or <4 METs) AND there has not been an imaging stress test within 1 year^{28-30*}
 - Risk factors: history of ischemic heart disease, history of congestive heart failure, history of cerebrovascular disease, preoperative treatment with insulin, and preoperative serum creatinine >2.0 mg/dL.
 - Surgical Risk:
 - High risk surgery: Aortic and other major vascular surgery, peripheral vascular surgery, anticipated prolonged surgical procedures associated with large fluid shifts and/or blood loss
 - Intermediate risk surgery: Carotid endarterectomy, head and neck surgery, intraperitoneal and intrathoracic surgery, orthopedic surgery, prostate surgery
 - Low risk surgery: Endoscopic procedures, superficial procedure, cataract surgery, breast surgery



• Planning for any organ or stem cell transplantation is an indication for preoperative stress imaging, if there has not been a conclusive stress evaluation, CTA, or heart catheterization within the past year, at the discretion of the transplant service³¹

POST CARDIAC TRANSPLANT (SE diversion not required)³²

- Annually, for the first five years post cardiac transplantation, in a patient not undergoing invasive coronary arteriography
- After the first five years post cardiac transplantation, patients with documented transplant coronary vasculopathy can be screened annually if invasive coronary arteriography is not planned

BACKGROUND^{33, 34}

Cardiac PET scanning, when used in conjunction with CT attenuation, includes evaluation of perfusion, function, viability, inflammation, anatomy, and risk stratification for cardiac-related events such as myocardial infarction and death. Maximum diagnostic accuracy of cardiac PET/CT is achieved when images are interpreted in conjunction with other relevant imaging, clinical information, and laboratory data.

PET Scan

- Indicated when all the criteria for MPI are met AND there is likely to be equivocal imaging results because of BMI, large breasts or implants, <u>mastectomy, chest wall</u> <u>deformity, pleural or pericardial effusion</u> or prior thoracic surgery or results of a prior MPI
- Can identify regions of myocardial viability with hibernating myocardium (viable, with poor flow and contractility) by imaging with fluorine18 (F-18) fluorodeoxyglucose (FDG or 18-FDG) for this purpose
- Useful in the evaluation of inflammation: e.g., evaluation and therapy monitoring in patients with sarcoidosis, after documentation of cardiac involvement by echo or electrocardiography (ECG), in place of, or subsequent to CMR if needed to help with an uncertain diagnosis

Coronary application of PET includes evaluation of **stable patients without known CAD**, who fall into two categories²⁻⁴

- Asymptomatic, for whom global risk of CAD events can be determined from coronary risk factors, using calculators available online (see websites for <u>Global Cardiovascular</u> <u>Risk Calculators</u> section).
- **Symptomatic,** for whom we estimate the pretest probability that their chest-related symptoms are due to clinically significant (≥ 50%) CAD (below):

The 3 Types of Chest Pain or Discomfort

Page **5** of **18** Heart (Cardiac) PET with CT for Attenuation



- Typical Angina (Definite) is defined as including all 3 characteristics:
 - o Substernal chest pain or discomfort with characteristic quality and duration
 - Provoked by exertion or emotional stress
 - Relieved by rest and/or nitroglycerine
- Atypical Angina (Probable) has only 2 of the above characteristics
- Nonanginal Chest Pain/Discomfort has only 0 1 of the above characteristics

The medical record should provide enough detail to establish the type of chest pain. From those details, The Pretest Probability of obstructive CAD is estimated from the **Diamond Forrester Table** below, recognizing that in some cases multiple additional coronary risk factors could increase pretest probability^{2, 4}:

Age (Years)	Gender	Typical/Definite Angina Pectoris	Atypical/Probable Angina Pectoris	Nonanginal Chest Pain
< 20	Men	Intermediate	Intermediate	Low
≤ 39	Women	Intermediate	Very low	Very low
40 – 49	Men	High	Intermediate	Intermediate
	Women	Intermediate	Low	Very low
	Men	High	Intermediate	Intermediate
50 – 59	Women	Intermediate	Intermediate	Low
	Men	High	Intermediate	Intermediate
≥ 60	Women	High	Intermediate	Intermediate

Diamond Forrester Table

- Very Low: < 5% pretest probability, usually not requiring stress evaluation
- Low: 5 10% pretest probability of CAD
- Intermediate: 10% 90% pretest probability of CAD
- High: > 90% pretest probability of CAD

OVERVIEW

ECG Stress Test Alone versus Stress Testing with Imaging

Prominent scenarios suitable for an ECG stress test WITHOUT imaging (i.e., exercise treadmill ECG test) require that the patient can exercise for at least 3 minutes of Bruce protocol with achievement of near maximal heart rate AND has an interpretable ECG for ischemia during exercise⁴:

- The (symptomatic) low or intermediate pretest probability patient who can exercise and has an interpretable ECG⁴
- The patient who is under evaluation for exercise-induced arrhythmia



- The patient who requires an entrance stress test ECG for a cardiac rehab program or for an exercise prescription
- For the evaluation of syncope or presyncope during exertion³⁵

Duke Exercise ECG Treadmill Score

Calculates risk from ECG treadmill alone³⁶:

- The equation for calculating the Duke treadmill score (DTS) is: DTS = exercise time in minutes (5 x ST deviation in mm or 0.1 mV increments) (4 x exercise angina score), with angina score being 0 = none, 1 = non-limiting, and 2 = exercise-limiting.
- The score typically ranges from 25 to + 15. These values correspond to low-risk (with a score of ≥ + 5), intermediate risk (with scores ranging from 10 to + 4), and high-risk (with a score of ≤ 11) categories.

An uninterpretable baseline ECG includes²:

- ST segment depression 1 mm or more (not for non-specific ST- T wave changes)
- Ischemic looking T waves; at least 2.5 mm inversions (excluding V1 and V2)
- LVH with repolarization abnormalities, pre-excitation pattern such as WPW, ventricular paced rhythm, or left bundle branch block
- Digitalis use with associated ST segment abnormalities

Previously unevaluated pathologic Q waves (in two contiguous leads) defined as the following:

- > 40 ms (1 mm) wide
- > 2 mm deep
- > 25% of depth of QRS complex

Global Risk of Cardiovascular Disease

Global risk of CAD is defined as the probability of manifesting cardiovascular disease over the next 10 years and refers to **asymptomatic** patients without known cardiovascular disease. It should be determined using one of the risk calculators below. A high risk is considered greater than a 20% risk of a cardiovascular event over the ensuing 10 years. **High global risk by itself generally lacks scientific support as an indication for stress imaging.** There are rare exemptions, such as patients requiring I-C antiarrhythmic drugs who might require coronary risk stratification prior to initiation of the drug.

- CAD Risk—Low 10-year absolute coronary or cardiovascular risk less than 10%
- CAD Risk—Moderate
 10-year absolute coronary or cardiovascular risk between 10% and 20%
- CAD Risk—High 10-year absolute coronary or cardiovascular risk of greater than 20%



Risk Calculator	Websites for Online Calculator
Framingham	https://reference.medscape.com/calculator/framingham-
Cardiovascular Risk	cardiovascular-disease-risk
Reynolds Risk Score	http://www.reynoldsriskscore.org/
Can use if no diabetes	
Unique for use of	
family history	
Pooled Cohort	http://clincalc.com/Cardiology/ASCVD/PooledCohort.aspx?example
Equation	
ACC/AHA Risk	http://tools.acc.org/ASCVD-Risk-Estimator/
Calculator	
MESA Risk Calculator	https://www.mesa-
With addition of	nhlbi.org/MESACHDRisk/MesaRiskScore/RiskScore.aspx
Coronary Artery	
Calcium Score, for	
CAD-only risk	

Websites for Global Cardiovascular Risk Calculators*

*Patients who have already manifested cardiovascular disease are already at high global risk and are not applicable to the calculators.³⁷⁻⁴⁰

Definitions of Coronary Artery Disease^{2, 3, 6}

Percentage stenosis refers to the reduction in diameter stenosis when angiography is the method and can be estimated or measured using angiography or more accurately measured with intravascular ultrasound (IVUS).

- Coronary artery calcification is a marker of risk, as measured by Agatston score on coronary artery calcium imaging. Its incorporation into global risk can be achieved by using the MESA risk calculator.
- Ischemia-producing disease (also called hemodynamically or functionally significant disease, for which revascularization might be appropriate) generally implies at least one of the following:
 - Suggested by percentage diameter stenosis ≥ 70% by angiography; intermediate lesions are 50 – 69%⁴¹
 - For a left main artery, suggested by a percentage stenosis \geq 50% or minimum lumen cross-sectional area on IVUS \leq 6 square mm^{2, 42}
 - FFR (fractional flow reserve) ≤ 0.80 for a major vessel⁴²
 - Demonstrable ischemic findings on stress testing (ECG or stress imaging), that are at least mild in degree
- A major vessel would be a coronary vessel that would be amenable to revascularization if indicated. This assessment is made based on the diameter of the vessel and/or the extent of myocardial territory served by the vessel.



- FFR (fractional flow reserve) is the distal to proximal pressure ratio across a coronary lesion during maximal hyperemia induced by either intravenous or intracoronary adenosine. Less than or equal to 0.80 is considered a significant reduction in coronary flow.
- Newer technology that estimates FFR from CCTA image is covered under the separate NIA Guideline for FFR-CT.

Anginal Equivalent^{2, 35}

Development of an anginal equivalent (e.g., shortness of breath, fatigue, or weakness) either with or without prior coronary revascularization should be based upon the documentation of reasons to suspect that symptoms other than chest discomfort are not due to other organ systems (e.g., dyspnea due to lung disease, fatigue due to anemia), by presentation of clinical data, such as respiratory rate, oximetry, lung exam, etc. (as well as d-dimer, chest CT(A), and/or PFTs, when appropriate), and then incorporated into the evaluation of coronary artery disease as would chest discomfort. Most syncope per se is not an anginal equivalent.

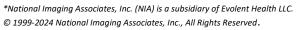



Abbreviations

ADLs	Activities of daily living
BMI	Body mass index
CABG	Coronary artery bypass grafting
CAC	Coronary artery calcium
CAD	Coronary artery disease
ССТА	Coronary computed tomography angiography
CMR	Cardiac magnetic resonance imaging
CT(A)	Computed tomography (angiography)
DTS	Duke Treadmill Score
ECG	Electrocardiogram
FFR	Fractional flow reserve
IVUS	Intravascular ultrasound
LBBB	Left bundle-branch block
LVEF	Left ventricular ejection fraction
LVEF	-
	Left ventricular hypertrophy
MESA	Multi-Ethnic Study of Atherosclerosis
MET	Estimated metabolic equivalent of exercise
MI	Myocardial infarction
MPI	Myocardial perfusion imaging
MR(I)	Magnetic resonance (imaging)
PCI	Percutaneous coronary intervention
PET	Positron emission tomography
PFT	Pulmonary function test
PVCs	Premature ventricular contractions
SE	Stress echocardiography
TEE	Transesophageal echocardiography
THR	Target heart rate
TTE	Transthoracic echocardiography
VF	Ventricular fibrillation
VT	Ventricular tachycardia
WPW	Wolff-Parkinson-White



REFERENCES

1. Hendel RC, Berman DS, Di Carli MF, et al. ACCF/ASNC/ACR/AHA/ASE/SCCT/SCMR/SNM 2009 Appropriate Use Criteria for Cardiac Radionuclide Imaging: A Report of the American College of Cardiology Foundation Appropriate Use Criteria Task Force, the American Society of Nuclear Cardiology, the American College of Radiology, the American Heart Association, the American Society of Echocardiography, the Society of Cardiovascular Computed Tomography, the Society for Cardiovascular Magnetic Resonance, and the Society of Nuclear Medicine. *J Am Coll Cardiol.* Jun 9 2009;53(23):2201-29. doi:10.1016/j.jacc.2009.02.013

2. Fihn SD, Gardin JM, Abrams J, et al. 2012 ACCF/AHA/ACP/AATS/PCNA/SCAI/STS guideline for the diagnosis and management of patients with stable ischemic heart disease: a report of the American College of Cardiology Foundation/American Heart Association task force on practice guidelines, and the American College of Physicians, American Association for Thoracic Surgery, Preventive Cardiovascular Nurses Association, Society for Cardiovascular Angiography and Interventions, and Society of Thoracic Surgeons. *Circulation*. Dec 18 2012;126(25):e354-471. doi:10.1161/CIR.0b013e318277d6a0

3. Montalescot G, Sechtem U, Achenbach S, et al. 2013 ESC guidelines on the management of stable coronary artery disease: the Task Force on the management of stable coronary artery disease of the European Society of Cardiology. *Eur Heart J*. Oct 2013;34(38):2949-3003. doi:10.1093/eurheartj/eht296

4. Wolk MJ, Bailey SR, Doherty JU, et al.

ACCF/AHA/ASE/ASNC/HFSA/HRS/SCAI/SCCT/SCMR/STS 2013 multimodality appropriate use criteria for the detection and risk assessment of stable ischemic heart disease: a report of the American College of Cardiology Foundation Appropriate Use Criteria Task Force, American Heart Association, American Society of Echocardiography, American Society of Nuclear Cardiology, Heart Failure Society of America, Heart Rhythm Society, Society for Cardiovascular Angiography and Interventions, Society of Cardiovascular Computed Tomography, Society for Cardiovascular Magnetic Resonance, and Society of Thoracic Surgeons. *J Am Coll Cardiol*. Feb 4 2014;63(4):380-406. doi:10.1016/j.jacc.2013.11.009

5. Gulati M, Levy PD, Mukherjee D, et al. 2021 AHA/ACC/ASE/CHEST/SAEM/SCCT/SCMR Guideline for the Evaluation and Diagnosis of Chest Pain: A Report of the American College of Cardiology/American Heart Association Joint Committee on Clinical Practice Guidelines. *J Cardiovasc Comput Tomogr*. Dec 01 2021;doi:10.1016/j.jcct.2021.11.009

6. Patel MR, Calhoon JH, Dehmer GJ, et al. ACC/AATS/AHA/ASE/ASNC/SCAI/SCCT/STS 2017 Appropriate Use Criteria for Coronary Revascularization in Patients With Stable Ischemic Heart Disease: A Report of the American College of Cardiology Appropriate Use Criteria Task Force, American Association for Thoracic Surgery, American Heart Association, American Society of Echocardiography, American Society of Nuclear Cardiology, Society for Cardiovascular Angiography and Interventions, Society of Cardiovascular Computed Tomography, and Society of Thoracic Surgeons. *J Am Coll Cardiol*. May 2 2017;69(17):2212-2241. doi:10.1016/j.jacc.2017.02.001



7. Budoff MJ, Raggi P, Beller GA, et al. Noninvasive Cardiovascular Risk Assessment of the Asymptomatic Diabetic Patient: The Imaging Council of the American College of Cardiology. *JACC Cardiovasc Imaging*. Feb 2016;9(2):176-92. doi:10.1016/j.jcmg.2015.11.011

8. Aguilar-Salinas CA, Rojas R, Gomez-Perez FJ, et al. Analysis of the agreement between the World Health Organization criteria and the National Cholesterol Education Program-III definition of the metabolic syndrome: results from a population-based survey. *Diabetes Care*. May 2003;26(5):1635.

9. Patel MR, White RD, Abbara S, et al. 2013 ACCF/ACR/ASE/ASNC/SCCT/SCMR appropriate utilization of cardiovascular imaging in heart failure: a joint report of the American College of Radiology Appropriateness Criteria Committee and the American College of Cardiology Foundation Appropriate Use Criteria Task Force. *J Am Coll Cardiol*. May 28 2013;61(21):2207-31. doi:10.1016/j.jacc.2013.02.005

10. Heidenreich PA, Bozkurt B, Aguilar D, et al. 2022 AHA/ACC/HFSA Guideline for the Management of Heart Failure: Executive Summary: A Report of the American College of Cardiology/American Heart Association Joint Committee on Clinical Practice Guidelines. *Circulation*. May 3 2022;145(18):e876-e894. doi:10.1161/cir.000000000001062

11. Tsai JP, Yun CH, Wu TH, et al. A meta-analysis comparing SPECT with PET for the assessment of myocardial viability in patients with coronary artery disease. *Nucl Med Commun*. Sep 2014;35(9):947-54. doi:10.1097/mnm.000000000000140

12. Al-Khatib SM, Stevenson WG, Ackerman MJ, et al. 2017 AHA/ACC/HRS Guideline for Management of Patients With Ventricular Arrhythmias and the Prevention of Sudden Cardiac Death: A Report of the American College of Cardiology/American Heart Association Task Force on Clinical Practice Guidelines and the Heart Rhythm Society. *J Am Coll Cardiol*. Oct 2 2018;72(14):e91-e220. doi:10.1016/j.jacc.2017.10.054

13. Reiffel JA, Camm AJ, Belardinelli L, et al. The HARMONY Trial: Combined Ranolazine and Dronedarone in the Management of Paroxysmal Atrial Fibrillation: Mechanistic and Therapeutic Synergism. *Circ Arrhythm Electrophysiol*. Oct 2015;8(5):1048-56. doi:10.1161/circep.115.002856 14. Anagnostopoulos C, Harbinson M, Kelion A, et al. Procedure guidelines for radionuclide myocardial perfusion imaging. *Heart*. 2004;90 Suppl 1(Suppl 1):i1-i10. doi:10.1136/heart.90.suppl 1.i1

15. Gräni C, Buechel RR, Kaufmann PA, Kwong RY. Multimodality Imaging in Individuals With Anomalous Coronary Arteries. *JACC Cardiovasc Imaging*. Apr 2017;10(4):471-481. doi:10.1016/j.jcmg.2017.02.004

16. Tang K, Wang L, Shi R, et al. The role of myocardial perfusion imaging in evaluating patients with myocardial bridging. *J Nucl Cardiol*. Feb 2011;18(1):117-22. doi:10.1007/s12350-010-9303-6

17. McCrindle BW, Rowley AH, Newburger JW, et al. Diagnosis, Treatment, and Long-Term Management of Kawasaki Disease: A Scientific Statement for Health Professionals From the American Heart Association. *Circulation*. Apr 25 2017;135(17):e927-e999. doi:10.1161/cir.00000000000484

18. Lancellotti P, Nkomo VT, Badano LP, et al. Expert consensus for multi-modality imaging evaluation of cardiovascular complications of radiotherapy in adults: a report from the



European Association of Cardiovascular Imaging and the American Society of Echocardiography. *Eur Heart J Cardiovasc Imaging*. Aug 2013;14(8):721-40. doi:10.1093/ehjci/jet123

19. Gulati M, Levy PD, Mukherjee D, et al. 2021 AHA/ACC/ASE/CHEST/SAEM/SCCT/SCMR Guideline for the Evaluation and Diagnosis of Chest Pain: A Report of the American College of Cardiology/American Heart Association Joint Committee on Clinical Practice Guidelines. *J Am Coll Cardiol*. Nov 30 2021;78(22):e187-e285. doi:10.1016/j.jacc.2021.07.053

20. Birnie DH, Nery PB, Ha AC, Beanlands RS. Cardiac Sarcoidosis. *J Am Coll Cardiol*. Jul 26 2016;68(4):411-21. doi:10.1016/j.jacc.2016.03.605

21. Blankstein R, Waller AH. Evaluation of Known or Suspected Cardiac Sarcoidosis. *Circ Cardiovasc Imaging*. Mar 2016;9(3):e000867. doi:10.1161/circimaging.113.000867

22. Vita T, Okada DR, Veillet-Chowdhury M, et al. Complementary Value of Cardiac Magnetic Resonance Imaging and Positron Emission Tomography/Computed Tomography in the Assessment of Cardiac Sarcoidosis. *Circ Cardiovasc Imaging*. Jan 2018;11(1):e007030. doi:10.1161/circimaging.117.007030

23. Skali H, Schulman AR, Dorbala S. 18F-FDG PET/CT for the assessment of myocardial sarcoidosis. *Curr Cardiol Rep*. Apr 2013;15(4):352.

24. Doherty JU, Kort S, Mehran R, Schoenhagen P, Soman P.

ACC/AATS/AHA/ASE/ASNC/HRS/SCAI/SCCT/SCMR/STS 2017 Appropriate Use Criteria for Multimodality Imaging in Valvular Heart Disease: A Report of the American College of Cardiology Appropriate Use Criteria Task Force, American Association for Thoracic Surgery, American Heart Association, American Society of Echocardiography, American Society of Nuclear Cardiology, Heart Rhythm Society, Society for Cardiovascular Angiography and Interventions, Society of Cardiovascular Computed Tomography, Society for Cardiovascular Magnetic Resonance, and Society of Thoracic Surgeons. *J Am Coll Cardiol*. Sep 26 2017;70(13):1647-1672. doi:10.1016/j.jacc.2017.07.732

25. Habib G, Lancellotti P, Antunes MJ, et al. 2015 ESC Guidelines for the management of infective endocarditis: The Task Force for the Management of Infective Endocarditis of the European Society of Cardiology (ESC). Endorsed by: European Association for Cardio-Thoracic Surgery (EACTS), the European Association of Nuclear Medicine (EANM). *Eur Heart J*. Nov 21 2015;36(44):3075-3128. doi:10.1093/eurheartj/ehv319

26. Wang A, Gaca JG, Chu VH. Management Considerations in Infective Endocarditis: A Review. *Jama*. Jul 3 2018;320(1):72-83. doi:10.1001/jama.2018.7596

27. Isselbacher EM, Preventza O, Hamilton Black J, 3rd, et al. 2022 ACC/AHA Guideline for the Diagnosis and Management of Aortic Disease: A Report of the American Heart Association/American College of Cardiology Joint Committee on Clinical Practice Guidelines.

Circulation. Dec 13 2022;146(24):e334-e482. doi:10.1161/cir.000000000001106

28. Kristensen SD, Knuuti J, Saraste A, et al. 2014 ESC/ESA Guidelines on non-cardiac surgery: cardiovascular assessment and management: The Joint Task Force on non-cardiac surgery: cardiovascular assessment and management of the European Society of Cardiology (ESC) and the European Society of Anaesthesiology (ESA). *Eur Heart J*. Sep 14 2014;35(35):2383-431. doi:10.1093/eurheartj/ehu282



29. Fleisher LA, Fleischmann KE, Auerbach AD, et al. 2014 ACC/AHA guideline on perioperative cardiovascular evaluation and management of patients undergoing noncardiac surgery: a report of the American College of Cardiology/American Heart Association Task Force on practice guidelines. *J Am Coll Cardiol*. Dec 09 2014;64(22):e77-137. doi:10.1016/j.jacc.2014.07.944 30. Velasco A, Reyes E, Hage FG. Guidelines in review: Comparison of the 2014 ACC/AHA

guidelines on perioperative cardiovascular evaluation and management of patients undergoing noncardiac surgery and the 2014 ESC/ESA guidelines on noncardiac

surgery: Cardiovascular assessment and management. *J Nucl Cardiol*. 02 2017;24(1):165-170. doi:10.1007/s12350-016-0643-8

31. Lentine KL, Costa SP, Weir MR, et al. Cardiac disease evaluation and management among kidney and liver transplantation candidates: a scientific statement from the American Heart Association and the American College of Cardiology Foundation. *J Am Coll Cardiol*. Jul 31 2012;60(5):434-80. doi:10.1016/j.jacc.2012.05.008

32. Mc Ardle BA, Dowsley TF, deKemp RA, Wells GA, Beanlands RS. Does rubidium-82 PET have superior accuracy to SPECT perfusion imaging for the diagnosis of obstructive coronary disease?: A systematic review and meta-analysis. *J Am Coll Cardiol*. Oct 30 2012;60(18):1828-37. doi:10.1016/j.jacc.2012.07.038

33. Bateman TM, Dilsizian V, Beanlands RS, DePuey EG, Heller GV, Wolinsky DA. American Society of Nuclear Cardiology and Society of Nuclear Medicine and Molecular Imaging Joint Position Statement on the Clinical Indications for Myocardial Perfusion PET. *J Nucl Med*. Oct 2016;57(10):1654-1656. doi:10.2967/jnumed.116.180448

34. Fazel R, Dilsizian V, Einstein AJ, Ficaro EP, Henzlova M, Shaw LJ. Strategies for defining an optimal risk-benefit ratio for stress myocardial perfusion SPECT. *J Nucl Cardiol*. May 2011;18(3):385-92. doi:10.1007/s12350-011-9353-4

35. Shen WK, Sheldon RS, Benditt DG, et al. 2017 ACC/AHA/HRS Guideline for the Evaluation and Management of Patients With Syncope: Executive Summary: A Report of the American College of Cardiology/American Heart Association Task Force on Clinical Practice Guidelines and the Heart Rhythm Society. *J Am Coll Cardiol.* Aug 1 2017;70(5):620-663. doi:10.1016/j.jacc.2017.03.002

36. Mark DB, Hlatky MA, Harrell FE, Jr., Lee KL, Califf RM, Pryor DB. Exercise treadmill score for predicting prognosis in coronary artery disease. *Ann Intern Med*. Jun 1987;106(6):793-800. doi:10.7326/0003-4819-106-6-793

37. D'Agostino RB, Sr., Vasan RS, Pencina MJ, et al. General cardiovascular risk profile for use in primary care: the Framingham Heart Study. *Circulation*. Feb 12 2008;117(6):743-53. doi:10.1161/circulationaha.107.699579

38. Goff DC, Jr., Lloyd-Jones DM, Bennett G, et al. 2013 ACC/AHA guideline on the assessment of cardiovascular risk: a report of the American College of Cardiology/American Heart Association Task Force on Practice Guidelines. *J Am Coll Cardiol*. Jul 1 2014;63(25 Pt B):2935-2959. doi:10.1016/j.jacc.2013.11.005

39. McClelland RL, Jorgensen NW, Budoff M, et al. 10-Year Coronary Heart Disease Risk Prediction Using Coronary Artery Calcium and Traditional Risk Factors: Derivation in the MESA (Multi-Ethnic Study of Atherosclerosis) With Validation in the HNR (Heinz Nixdorf Recall) Study



and the DHS (Dallas Heart Study). *J Am Coll Cardiol*. Oct 13 2015;66(15):1643-53. doi:10.1016/j.jacc.2015.08.035

40. Ridker PM, Buring JE, Rifai N, Cook NR. Development and validation of improved algorithms for the assessment of global cardiovascular risk in women: the Reynolds Risk Score. *Jama*. Feb 14 2007;297(6):611-9. doi:10.1001/jama.297.6.611

41. Patel MR, Bailey SR, Bonow RO, et al.

ACCF/SCAI/AATS/AHA/ASE/ASNC/HFSA/HRS/SCCM/SCCT/SCMR/STS 2012 appropriate use criteria for diagnostic catheterization: a report of the American College of Cardiology Foundation Appropriate Use Criteria Task Force, Society for Cardiovascular Angiography and Interventions, American Association for Thoracic Surgery, American Heart Association, American Society of Echocardiography, American Society of Nuclear Cardiology, Heart Failure Society of America, Heart Rhythm Society, Society of Critical Care Medicine, Society of Cardiovascular Computed Tomography, Society for Cardiovascular Magnetic Resonance, Society of Thoracic Surgeons. *J Thorac Cardiovasc Surg*. Jul 2012;144(1):39-71. doi:10.1016/j.jtcvs.2012.04.013

42. Lotfi A, Davies JE, Fearon WF, Grines CL, Kern MJ, Klein LW. Focused update of expert consensus statement: Use of invasive assessments of coronary physiology and structure: A position statement of the society of cardiac angiography and interventions. *Catheter Cardiovasc Interv*. Aug 1 2018;92(2):336-347. doi:10.1002/ccd.27672



Policy History

Date	Summary		
May 2023	 Removed time limitation "within past two years" for further evaluation inconclusive prior CAD evaluation Added coronary stenosis of unclear significance on previous coronary angiography Added indication for evaluation of ischemia and nonobstructive coronary artery disease (INOCA) Clarified indication for PET/MPI combination study for evaluation of cardiac sarcoidosis Added statement on clinical indications not addressed in this 		
February 2022	 guideline Moved the sentence regarding utilization of suitable alternatives to the General Information section Clarified evaluation of possible ischemia in newly diagnosed heart failure by stating <i>"with reasonable suspicion of cardiac ischemia (prior events, risk factors, or symptoms and signs)"</i> Clarified "intermediate lesions are 50-69%" for ischemia-producing disease Placed Link to Overview Section in General Information Added stress imaging approval for calcium score > 100 with low to intermediate probability symptoms Deleted the requirement for diabetes when calcium score > 400 for stress imaging Added Calcium score section: Added stress imaging approval for calcium score > 100 with symptoms consistent with low to intermediate pretest probability Added reminder <i>(SE diversion not required for CABG)</i> Changed preoperative guideline to include intermediate risk surgery with one or more risk factors AND documentation of an inability to walk (or <4 METs) AND there has not been an imaging stress test within 1 year Changed solid organ transplant guideline to include stem cell transplant and "any" organ transplant Added definition of surgical risk to preop guidelines In Background section clarified the requirement for description of chest pain by adding sentence "The medical record should provide enough detail to establish the type of chest pain." 		



٠	Deleted sentence regarding calcium scoring within the Global Risk Section
•	Deleted sentence regarding using calcium score solely for risk stratification
•	Deleted redundant statement on viability
•	Deleted IFR references

Page **17** of **18** Heart (Cardiac) PET with CT for Attenuation



Reviewed / Approved by NIA Clinical Guideline Committee

Disclaimer: National Imaging Associates, Inc. (NIA) authorization policies do not constitute medical advice and are not intended to govern or otherwise influence the practice of medicine. These policies are not meant to supplant your normal procedures, evaluation, diagnosis, treatment and/or care plans for your patients. Your professional judgement must be exercised and followed in all respects with regard to the treatment and care of your patients. These policies apply to all Evolent Health LLC subsidiaries including, but not limited to, National Imaging Associates ("NIA"). The policies constitute only the reimbursement and coverage guidelines of NIA. Coverage for services varies for individual members in accordance with the terms and conditions of applicable Certificates of Coverage, Summary Plan Descriptions, or contracts with governing regulatory agencies. NIA reserves the right to review and update the guidelines at its sole discretion. Notice of such changes, if necessary, shall be provided in accordance with the terms and conditions of provider agreements and any applicable laws or regulations.

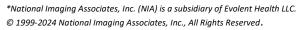





*National Imaging Associates, Inc.			
Clinical guidelines	Original Date: October 2009		
MYOCARDIAL PERFUSION IMAGING			
(aka NUCLEAR CARDIAC IMAGING STUDY)			
CPT Codes: 78451, 78452, 78453, 78454, 78466,	Last Revised Date: May 2023		
78468, 78469, 78481, 78483, 78499, +0742T			
Guideline Number: NIA_CG_024	Implementation Date: January 2024		

GENERAL INFORMATION

- It is an expectation that all patients receive care/services from a licensed clinician. All appropriate supporting documentation, including recent pertinent office visit notes, laboratory data, and results of any special testing must be provided. If applicable: All prior relevant imaging results and the reason that alternative imaging cannot be performed must be included in the documentation submitted.
- Where a specific clinical indication is not directly addressed in this guideline, medical necessity
 determination will be made based on widely accepted standard of care criteria. These criteria are
 supported by evidence-based or peer-reviewed sources such as medical literature, societal guidelines and
 state/national recommendations.

This guideline is for stress imaging, specifically myocardial perfusion imaging (MPI), with appropriate preference for suitable alternatives, such as stress echocardiography (SE), when more suitable, unless otherwise stated (refer to <u>Overview</u>).

INDICATIONS for MPI¹⁻⁴

SUSPECTED CORONARY ARTERY DISEASE (CAD)

- Symptomatic patients without known CAD (use **Diamond Forrester Table**)
 - Low or intermediate pretest probability and unable to exercise <u>(SE diversion not</u> <u>required)</u>
 - o High pretest probability (SE diversion not required)
 - Repeat testing in a patient with new or worsening symptoms and negative result at least one year prior AND meets one of the criteria above
- Asymptomatic patients without known CAD (SE diversion not required)
 - Previously unevaluated ECG evidence of possible myocardial ischemia including ischemic ST segment or T wave abnormalities (see <u>Overview section</u>)
 - Previously unevaluated pathologic Q waves (see <u>Overview section</u>)

Page **1** of **16**

Myocardial Perfusion Imaging (aka Nuclear Cardiac Imaging Study)

• Previously unevaluated complete left bundle branch block

ABNORMAL CALCIUM SCORES (CAC)⁴⁻⁸

- ASYMPTOMATIC patient with a calcium score > 400, not previously evaluated
- SYMPTOMATIC patient with prior $CAC \ge 100$

INCONCLUSIVE CAD EVALUATION AND OBSTRUCTIVE CAD REMAINS A CONCERN

- Exercise stress ECG with low-risk Duke treadmill score (≥5), (<u>see section in Overview</u>) but patient's current symptoms indicate an intermediate or high pretest probability <u>(SE diversion not required for high pretest probability</u>)
- Exercise stress ECG with an intermediate Duke treadmill score <u>(SE diversion not required for</u> symptoms consistent with high pretest probability)
- Intermediate coronary computed tomography angiography (CCTA) (e.g., 40 70% lesions)
- Non-diagnostic exercise stress test with inability to achieve target heart rate (THR) <u>(SE diversion</u> not required)
- An indeterminate (equivocal, borderline, or discordant) evaluation by prior stress imaging (SE or CMR) (SE diversion not required)
- Coronary stenosis of unclear significance on previous coronary angiography⁴

FOLLOW-UP OF PATIENT'S POST CORONARY REVASCULARIZATION (PCI or CABG)⁴

 Asymptomatic follow-up stress imaging at a minimum of 2 years post coronary artery bypass grafting (CABG) or percutaneous coronary intervention (PCI) (whichever is later) is appropriate for patients with a history of silent ischemia or a history of a prior left main stent.⁴ (SE diversion not required for CABG)

OR

For patients with high occupational risk, associated with public safety, airline and boat pilots, bus and train drivers, bridge and tunnel workers/toll collectors, police officers and firefighters (*SE diversion not required*)

• New, recurrent, or worsening symptoms post coronary revascularization is an indication for stress imaging, if it will alter management (SE diversion not required for typical anginal symptoms or symptoms documented to be similar to those prior to revascularization).

FOLLOW-UP OF KNOWN CAD

Follow-up of asymptomatic or stable symptoms when last invasive or non-invasive assessment
of coronary disease showed hemodynamically significant CAD (ischemia on stress test or FFR ≤
0.80 or significant stenosis in a major vessel (≥ 50% left main coronary artery or ≥ 70 % LAD,
LCX, RCA)), over two years ago, without intervening coronary revascularization is an
appropriate indication for stress imaging in patients if it will alter management



SPECIAL DIAGNOSTIC CONDITIONS REQUIRING CORONARY EVALUATION

- Prior acute coronary syndrome (with documentation in MD notes), without invasive or non-invasive coronary evaluation (*SE diversion not required*)
- Newly diagnosed systolic heart failure or diastolic heart failure, with reasonable suspicion of cardiac ischemia (prior events, risk factors), unless invasive coronary angiography is immediately planned (<u>SE diversion not required</u>)^{1, 9-11}
- LVEF requiring myocardial viability assessment to assist with decisions regarding coronary revascularization^{9, 12}
- Ventricular arrhythmias
 - Sustained ventricular tachycardia (VT) > 100 bpm, ventricular fibrillation (VF), or exercise-induced VT, when invasive coronary arteriography is not immediately planned¹³ (SE diversion not required)
 - Nonsustained VT, multiple episodes, each ≥ 3 beats at ≥ 100 bpm, or frequent PVCs (defined as greater than or equal to 30/hour on remote monitoring) without known cause or associated cardiac pathology, when an exercise ECG cannot be performed¹⁴
- Prior to initiation of Class IC antiarrhythmic drug initiation (Propafenone or Flecainide), as well as annually in intermediate and high global risk patients <u>(SE diversion not required)</u>¹⁵
- Assessment of hemodynamic significance of one of the following documented conditions:
 - Anomalous coronary arteries¹⁶
 - Myocardial bridging of coronary artery
- Coronary aneurysms in Kawasaki's disease¹⁷ or due to atherosclerosis
- Following radiation therapy to the anterior or left chest, at 5 years post initiation and every 5 years thereafter¹⁸
- Cardiac sarcoidosis: as a combination study with Heart PET for the evaluation and treatment of cardiac sarcoidosis.¹⁹
- Cardiac amyloidosis: for the diagnosis of cardiac transthyretin amyloidosis (ATTR). **Not** to be used for the diagnosis of cardiac light chain amyloidosis (AL)²⁰

PRIOR TO ELECTIVE NON-CARDIAC SURGERY IN ASYMPTOMATIC PATIENT

- An intermediate or high risk surgery with of one or more risk factors (see below), AND documentation of an inability to walk (or <4 METs) AND there has not been an imaging stress test within 1 year²¹⁻²³
 - Risk factors: history of ischemic heart disease, history of congestive heart failure, history of cerebrovascular disease, preoperative treatment with insulin, and preoperative serum creatinine >2.0 mg/dL.
 - Surgical Risk:
 - High risk surgery: Aortic and other major vascular surgery, peripheral vascular surgery, anticipated prolonged surgical procedures associated with large fluid shifts and/or blood loss
 - Intermediate risk surgery: Carotid endarterectomy, head and neck surgery, intraperitoneal and intrathoracic surgery, orthopedic surgery, prostate surgery



- Low risk surgery: Endoscopic procedures, superficial procedure, cataract surgery, breast surgery
- Planning for any organ or stem cell transplantation is an indication for preoperative MPI, if there has not been a conclusive stress evaluation, CTA, or heart catheterization within the past year, at the discretion of the transplant service. ^{3, 24}

POST CARDIAC TRANSPLANT (SE diversion not required)

- Annually, for the first five years post cardiac transplantation, in a patient not undergoing invasive coronary arteriography
- After the first five years post cardiac transplantation, patients with documented transplant coronary vasculopathy can be screened annually unless invasive coronary arteriography is planned

BACKGROUND

This guideline is for stress imaging, specifically myocardial perfusion imaging (MPI), with appropriate preference for alternatives, such as stress echocardiography (SE) or stress ECG alone when more suitable (see section below).

Radionuclide myocardial perfusion imaging (MPI) allows for evaluation of cardiac perfusion at rest and at exercise, as well as using pharmacologic agents for the diagnosis and management of coronary artery disease. With radionuclide MPI, pharmacologic stress may be performed with an inotropic agent or vasodilator. These agents are indicated for patients who cannot reach an adequate endpoint with physical exercise stress testing.²⁵

Stable patients without known CAD fall into 2 categories^{1, 3, 4}:

- Asymptomatic, for whom global risk of CAD events can be determined from coronary risk factors, using calculators available online (see <u>Websites for Global Cardiovascular Risk</u> <u>Calculators</u> section).
- **Symptomatic,** for whom we estimate the pretest probability that their chest-related symptoms are due to clinically significant CAD (below):

The 3 Types of Chest Pain or Discomfort

- Typical Angina (Definite) is defined as including all 3 characteristics:
 - Substernal chest pain or discomfort with characteristic quality and duration
 - o Provoked by exertion or emotional stress
 - o Relieved by rest and/or nitroglycerine
- Atypical Angina (Probable) has only 2 of the above characteristics
- Nonanginal Chest Pain/Discomfort has only 0 1 of the above characteristics



The medical record should provide enough detail to establish the type of chest pain. From those details, The Pretest Probability of obstructive CAD is estimated from the <u>Diamond Forrester Table</u> below, recognizing that in some cases multiple additional coronary risk factors could increase pretest probability^{1, 4}:

Age (Years)	Gender	Typical/Definite Angina Pectoris	Atypical/Probable Angina Pectoris	Nonanginal Chest Pain
< 20	Men	Intermediate	Intermediate	Low
≤ 39	Women	Intermediate	Very low	Very low
10.10	Men	High	Intermediate	Intermediate
40-49	Women	Intermediate	Low	Very low
	Men	High	Intermediate	Intermediate
50-59	Women	Intermediate	Intermediate	Low
	Men	High	Intermediate	Intermediate
≥ 60	Women	High	Intermediate	Intermediate

Diamond Forrester Table

- Very low: < 5% pretest probability of CAD, usually not requiring stress evaluation
- Low: 5 10% pretest probability of CAD
- Intermediate: 10% 90% pretest probability of CAD
- High: > 90% pretest probability of CAD

OVERVIEW

MPI may be performed without diversion to a SE in any of the following^{4, 26}:

- Inability to Exercise
 - Physical limitations precluding ability to exercise for at least 3 full minutes of Bruce protocol
 - Limited functional capacity (< 4 METS) **such as one** of the following:
 - Unable to take care of their ADLs or ambulate
 - Unable to walk 2 blocks on level ground
 - Unable to climb 1 flight of stairs
- Other Comorbidities
 - Severe chronic obstructive pulmonary disease (COPD) with pulmonary function test (PFT) documentation, severe shortness of breath on minimal exertion, or requirement of home oxygen during the day
 - Poorly controlled hypertension, with systolic BP > 180 or diastolic BP > 120 (and clinical urgency not to delay MPI)
- ECG and Echo-Related Baseline Findings



- Prior cardiac surgery (coronary artery bypass graft or valvular)
- Documented poor acoustic imaging window
- Left ventricular ejection fraction $\leq 40\%$
- o Pacemaker or ICD
- o Persistent atrial fibrillation
- o Resting wall motion abnormalities that would make SE interpretation difficult
- Complete left bundle branch block (LBBB)
- Risk-Related scenarios
 - o High pretest probability in suspected CAD
 - Intermediate or high global risk in patients requiring type IC antiarrhythmic drugs (prior to initiation of therapy and annually)
 - Arrhythmia risk with exercise
- Previously unevaluated pathologic Q waves (in two contiguous leads) defined as the following:
 - > 40 ms (1 mm) wide
 - o > 2 mm deep
 - > 25% of depth of QRS complex

ECG Stress Test Alone versus Stress Testing with Imaging

Prominent scenarios suitable for an ECG stress test WITHOUT imaging (i.e., exercise treadmill ECG test) require that the patient can exercise for at least 3 minutes of Bruce protocol with achievement of near maximal heart rate **AND** has an interpretable ECG for ischemia during exercise⁴:

- The (symptomatic) low or intermediate pretest probability patient who can exercise and has an interpretable ECG⁴
- The patient who is under evaluation for exercise-induced arrhythmia
- The patient who requires an entrance stress test ECG for a cardiac rehab program or for an exercise prescription
- For the evaluation of syncope or presyncope during exertion²⁷

Duke Exercise ECG Treadmill Score²⁸

Calculates risk from ECG treadmill alone:

- The equation for calculating the Duke treadmill score (DTS) is: DTS = exercise time in minutes (5 x ST deviation in mm or 0.1 mV increments) (4 x exercise angina score), with angina score being 0 = none, 1 = non-limiting, and 2 = exercise-limiting
- The score typically ranges from 25 to + 15. These values correspond to low-risk (with a score of ≥ + 5), intermediate risk (with scores ranging from 10 to + 4), and high-risk (with a score of ≤ 11) categories

An uninterpretable baseline ECG includes¹:

- ST segment depression 1 mm or more; (not for non-specific ST- T wave changes)
- Ischemic looking T waves; at least 2.5 mm inversions (excluding V1 and V2)



- LVH with repolarization abnormalities, pre-excitation pattern such as WPW, ventricular paced rhythm, or LBBB
- Digitalis use with associated ST segment abnormalities
- Resting HR under 50 bpm on a medication, such as beta-blockers or calcium channel blockers, that is required for patient's treatment and cannot be stopped, with an anticipated suboptimal workload

Global Risk of Cardiovascular Disease

Global risk of CAD is defined as the probability of manifesting cardiovascular disease over the next 10 years and refers to **asymptomatic** patients without known cardiovascular disease. It should be determined using one of the risk calculators below. A high risk is considered greater than a 20% risk of a cardiovascular event over the ensuing 10 years. **High global risk by itself generally lacks scientific support as an indication for stress imaging.** There are rare exceptions, such as patients requiring IC antiarrhythmic drugs who might require coronary risk stratification prior to initiation of the drug.

- CAD Risk—Low 10-year absolute coronary or cardiovascular risk less than 10%.
- CAD Risk—Moderate 10-year absolute coronary or cardiovascular risk between 10% and 20%.
- CAD Risk—High

10-year absolute coronary or cardiovascular risk of greater than 20%.

Risk Calculator	Websites for Online Calculator	
Framingham Cardiovascular	https://reference.medscape.com/calculator/framingham-	
Risk	<u>cardiovascular-disease-risk</u>	
Reynolds Risk Score Can use if no diabetes Unique for use of family history	http://www.reynoldsriskscore.org/	
Pooled Cohort Equation	http://clincalc.com/Cardiology/ASCVD/PooledCohort.aspx?example	
ACC/AHA Risk Calculator	http://tools.acc.org/ASCVD-Risk-Estimator/	
MESA Risk Calculator With addition of Coronary Artery Calcium Score, for CAD- only risk	https://www.mesa- nhlbi.org/MESACHDRisk/MesaRiskScore/RiskScore.aspx	

Websites for Global Cardiovascular Risk Calculators*²⁹⁻³³

*Patients who have already manifested cardiovascular disease are already at high global risk and are not applicable to the calculators.



Definitions of Coronary Artery Disease^{1, 3, 6, 34}

Percentage stenosis refers to the reduction in diameter stenosis when angiography is the method and can be estimated or measured using angiography or more accurately measured with intravascular ultrasound (IVUS).

- Coronary artery calcification is a marker of risk, as measured by Agatston score on coronary artery calcium imaging. Its incorporation into global risk can be achieved by using the MESA risk calculator.
- Ischemia-producing disease (also called hemodynamically or functionally significant disease, for which revascularization might be appropriate) generally implies at least one of the following:
 - Suggested by percentage diameter stenosis ≥ 70% by angiography; intermediate lesions are 50 – 69%³⁵
 - For a left main artery, suggested by a percentage stenosis ≥ 50% $^{1, 36, 37}$
 - FFR (fractional flow reserve) \leq 0.80 for a major vessel^{36, 37}
 - Demonstrable ischemic findings on stress testing (ECG or stress imaging), that are at least mild in degree
- FFR (fractional flow reserve) is the distal to proximal pressure ratio across a coronary lesion. Less than or equal to 0.80 is considered a significant reduction in coronary flow.

Anginal Equivalent^{1, 27}

Development of an anginal equivalent (e.g., shortness of breath, fatigue, or weakness) either with or without prior coronary revascularization should be based upon the documentation of reasons to suspect that symptoms other than chest discomfort are not due to other organ systems (e.g., dyspnea due to lung disease, fatigue due to anemia). This may include respiratory rate, oximetry, lung exam, etc. (as well as d-dimer, chest CT(A), and/or PFTs, when appropriate), and then incorporated into the evaluation of coronary artery disease as would chest discomfort. Syncope per se is not an anginal equivalent.



Abbreviations

ADLs	Activities of daily living
BSA	Body surface area in square meters
CABG	Coronary artery bypass grafting
CAD	Coronary artery disease
CMR	Cardiac magnetic resonance imaging
СТА	Computed tomography angiography
ECG	Electrocardiogram
FFR	Fractional flow reserve
IVUS	Intravascular ultrasound
LBBB	Left bundle-branch block
LVEF	Left ventricular ejection fraction
LVH	Left ventricular hypertrophy
MI	Myocardial infarction
MET	Estimated metabolic equivalent of exercise
MPI	Myocardial perfusion imaging
PCI	Percutaneous coronary intervention
PFT	Pulmonary function test
PVCs	Premature ventricular contractions
SE	Stress echocardiography
THR	Target heart rate
VT	Ventricular tachycardia
VF	Ventricular fibrillation
WPW	Wolf Parkinson White



REFERENCES

1. Fihn SD, Gardin JM, Abrams J, et al. 2012 ACCF/AHA/ACP/AATS/PCNA/SCAI/STS guideline for the diagnosis and management of patients with stable ischemic heart disease: a report of the American College of Cardiology Foundation/American Heart Association task force on practice guidelines, and the American College of Physicians, American Association for Thoracic Surgery, Preventive Cardiovascular Nurses Association, Society for Cardiovascular Angiography and Interventions, and Society of Thoracic Surgeons. *Circulation*. Dec 18 2012;126(25):e354-471. doi:10.1161/CIR.0b013e318277d6a0

2. Hendel RC, Berman DS, Di Carli MF, et al. ACCF/ASNC/ACR/AHA/ASE/SCCT/SCMR/SNM 2009 Appropriate Use Criteria for Cardiac Radionuclide Imaging: A Report of the American College of Cardiology Foundation Appropriate Use Criteria Task Force, the American Society of Nuclear Cardiology, the American College of Radiology, the American Heart Association, the American Society of Echocardiography, the Society of Cardiovascular Computed Tomography, the Society for Cardiovascular Magnetic Resonance, and the Society of Nuclear Medicine. *J Am Coll Cardiol*. Jun 9 2009;53(23):2201-29. doi:10.1016/j.jacc.2009.02.013

3. Montalescot G, Sechtem U, Achenbach S, et al. 2013 ESC guidelines on the management of stable coronary artery disease: the Task Force on the management of stable coronary artery disease of the European Society of Cardiology. *Eur Heart J*. Oct 2013;34(38):2949-3003. doi:10.1093/eurheartj/eht296

4. Wolk MJ, Bailey SR, Doherty JU, et al. ACCF/AHA/ASE/ASNC/HFSA/HRS/SCAI/SCCT/SCMR/STS 2013 multimodality appropriate use criteria for the detection and risk assessment of stable ischemic heart disease: a report of the American College of Cardiology Foundation Appropriate Use Criteria Task Force, American Heart Association, American Society of Echocardiography, American Society of Nuclear Cardiology, Heart Failure Society of America, Heart Rhythm Society, Society for Cardiovascular Angiography and Interventions, Society of Cardiovascular Computed Tomography, Society for Cardiovascular Magnetic Resonance, and Society of Thoracic Surgeons. *J Am Coll Cardiol*. Feb 4 2014;63(4):380-406. doi:10.1016/j.jacc.2013.11.009

5. Gulati M, Levy PD, Mukherjee D, et al. 2021 AHA/ACC/ASE/CHEST/SAEM/SCCT/SCMR Guideline for the Evaluation and Diagnosis of Chest Pain: A Report of the American College of Cardiology/American Heart Association Joint Committee on Clinical Practice Guidelines. *J Cardiovasc Comput Tomogr*. Dec 01 2021;doi:10.1016/j.jcct.2021.11.009

6. Patel MR, Calhoon JH, Dehmer GJ, et al. ACC/AATS/AHA/ASE/ASNC/SCAI/SCCT/STS 2017 Appropriate Use Criteria for Coronary Revascularization in Patients With Stable Ischemic Heart Disease: A Report of the American College of Cardiology Appropriate Use Criteria Task Force, American Association for Thoracic Surgery, American Heart Association, American Society of Echocardiography, American Society of Nuclear Cardiology, Society for Cardiovascular Angiography and Interventions, Society of Cardiovascular Computed Tomography, and Society of Thoracic Surgeons. *J Am Coll Cardiol*. May 2 2017;69(17):2212-2241. doi:10.1016/j.jacc.2017.02.001

7. Budoff MJ, Raggi P, Beller GA, et al. Noninvasive Cardiovascular Risk Assessment of the Asymptomatic Diabetic Patient: The Imaging Council of the American College of Cardiology. *JACC Cardiovasc Imaging*. Feb 2016;9(2):176-92. doi:10.1016/j.jcmg.2015.11.011



 Aguilar-Salinas CA, Rojas R, Gomez-Perez FJ, et al. Analysis of the agreement between the World Health Organization criteria and the National Cholesterol Education Program-III definition of the metabolic syndrome: results from a population-based survey. *Diabetes Care*. May 2003;26(5):1635.
 Patel MR, White RD, Abbara S, et al. 2013 ACCF/ACR/ASE/ASNC/SCCT/SCMR appropriate utilization of cardiovascular imaging in heart failure: a joint report of the American College of Radiology Appropriateness Criteria Committee and the American College of Cardiology Foundation Appropriate Use Criteria Task Force. *J Am Coll Cardiol*. May 28 2013;61(21):2207-31. doi:10.1016/j.jacc.2013.02.005 10. Yancy CW, Jessup M, Bozkurt B, et al. 2013 ACCF/AHA guideline for the management of heart failure: a report of the American College of Cardiology Foundation Task Force on Practice Guidelines. *J Am Coll Cardiol*. Oct 15 2013;62(16):e147-239. doi:10.1016/j.jacc.2013.05.019

11. Doherty John U, Kort S, Mehran R, et al. ACC/AATS/AHA/ASE/ASNC/HRS/SCAI/SCCT/SCMR/STS 2019 Appropriate Use Criteria for Multimodality Imaging in the Assessment of Cardiac Structure and Function in Nonvalvular Heart Disease. *Journal of the American College of Cardiology*. 2019/02/05 2019;73(4):488-516. doi:10.1016/j.jacc.2018.10.038

12. Heidenreich PA, Bozkurt B, Aguilar D, et al. 2022 AHA/ACC/HFSA Guideline for the Management of Heart Failure: Executive Summary: A Report of the American College of Cardiology/American Heart Association Joint Committee on Clinical Practice Guidelines. *Circulation*. May 3 2022;145(18):e876-e894. doi:10.1161/cir.000000000001062

13. Al-Khatib SM, Stevenson WG, Ackerman MJ, et al. 2017 AHA/ACC/HRS Guideline for Management of Patients With Ventricular Arrhythmias and the Prevention of Sudden Cardiac Death: A Report of the American College of Cardiology/American Heart Association Task Force on Clinical Practice Guidelines and the Heart Rhythm Society. *J Am Coll Cardiol*. Oct 2 2018;72(14):e91-e220. doi:10.1016/j.jacc.2017.10.054

14. Zimetbaum PJ, Wylie JV. Nonsustained ventricular tachycardia: Clinical manifestations, evaluation, and management. Wolters Kluwer. Updated August 26, 2022. Accessed February 2, 2023. https://www.uptodate.com/contents/nonsustained-ventricular-tachycardia-clinical-manifestations-evaluation-and-management

15. Reiffel JA, Camm AJ, Belardinelli L, et al. The HARMONY Trial: Combined Ranolazine and Dronedarone in the Management of Paroxysmal Atrial Fibrillation: Mechanistic and Therapeutic Synergism. *Circ Arrhythm Electrophysiol*. Oct 2015;8(5):1048-56. doi:10.1161/circep.115.002856 16. Gräni C, Buechel RR, Kaufmann PA, Kwong RY. Multimodality Imaging in Individuals With Anomalous Coronary Arteries. *JACC Cardiovasc Imaging*. Apr 2017;10(4):471-481. doi:10.1016/j.jcmg.2017.02.004

17. Newburger JW, Takahashi M, Burns JC. Kawasaki Disease. *J Am Coll Cardiol*. Apr 12 2016;67(14):1738-49. doi:10.1016/j.jacc.2015.12.073

18. Lancellotti P, Nkomo VT, Badano LP, et al. Expert consensus for multi-modality imaging evaluation of cardiovascular complications of radiotherapy in adults: a report from the European Association of Cardiovascular Imaging and the American Society of Echocardiography. *Eur Heart J Cardiovasc Imaging*. Aug 2013;14(8):721-40. doi:10.1093/ehjci/jet123

19. Skali H, Schulman AR, Dorbala S. 18F-FDG PET/CT for the assessment of myocardial sarcoidosis. *Curr Cardiol Rep*. Apr 2013;15(4):352.



20. Gillmore JD, Maurer MS, Falk RH, et al. Nonbiopsy Diagnosis of Cardiac Transthyretin Amyloidosis. *Circulation*. Jun 14 2016;133(24):2404-12. doi:10.1161/circulationaha.116.021612

21. Kristensen SD, Knuuti J, Saraste A, et al. 2014 ESC/ESA Guidelines on non-cardiac surgery: cardiovascular assessment and management: The Joint Task Force on non-cardiac surgery: cardiovascular assessment and management of the European Society of Cardiology (ESC) and the European Society of Anaesthesiology (ESA). *Eur Heart J*. Sep 14 2014;35(35):2383-431. doi:10.1093/eurheartj/ehu282

22. Fleisher LA, Fleischmann KE, Auerbach AD, et al. 2014 ACC/AHA guideline on perioperative cardiovascular evaluation and management of patients undergoing noncardiac surgery: a report of the American College of Cardiology/American Heart Association Task Force on practice guidelines. *J Am Coll Cardiol*. Dec 09 2014;64(22):e77-137. doi:10.1016/j.jacc.2014.07.944

23. Velasco A, Reyes E, Hage FG. Guidelines in review: Comparison of the 2014 ACC/AHA guidelines on perioperative cardiovascular evaluation and management of patients undergoing noncardiac surgery and the 2014 ESC/ESA guidelines on noncardiac surgery: Cardiovascular assessment and management. *J Nucl Cardiol*. 02 2017;24(1):165-170. doi:10.1007/s12350-016-0643-8

24. Lentine KL, Costa SP, Weir MR, et al. Cardiac disease evaluation and management among kidney and liver transplantation candidates: a scientific statement from the American Heart Association and the American College of Cardiology Foundation. *J Am Coll Cardiol*. Jul 31 2012;60(5):434-80. doi:10.1016/j.jacc.2012.05.008

25. Pagnanelli RA, Camposano HL. Pharmacologic Stress Testing with MyocardialPerfusion Imaging. *J Nucl Med Technol*. Dec 2017;45(4):249-252. doi:10.2967/jnmt.117.199208

26. Henzlova MJ, Duvall WL, Einstein AJ, Travin MI, Verberne HJ. ASNC imaging guidelines for SPECT nuclear cardiology procedures: Stress, protocols, and tracers. *J Nucl Cardiol*. Jun 2016;23(3):606-39. doi:10.1007/s12350-015-0387-x

27. Shen WK, Sheldon RS, Benditt DG, et al. 2017 ACC/AHA/HRS Guideline for the Evaluation and Management of Patients With Syncope: Executive Summary: A Report of the American College of Cardiology/American Heart Association Task Force on Clinical Practice Guidelines and the Heart Rhythm Society. *J Am Coll Cardiol*. Aug 1 2017;70(5):620-663. doi:10.1016/j.jacc.2017.03.002 28. Mark DB, Hlatky MA, Harrell FE, Jr., Lee KL, Califf RM, Pryor DB. Exercise treadmill score for predicting prognosis in coronary artery disease. *Ann Intern Med*. Jun 1987;106(6):793-800. doi:10.7326/0003-4819-106-6-793

29. McClelland RL, Jorgensen NW, Budoff M, et al. 10-Year Coronary Heart Disease Risk Prediction Using Coronary Artery Calcium and Traditional Risk Factors: Derivation in the MESA (Multi-Ethnic Study of Atherosclerosis) With Validation in the HNR (Heinz Nixdorf Recall) Study and the DHS (Dallas Heart Study). J Am Coll Cardiol. Oct 13 2015;66(15):1643-53. doi:10.1016/j.jacc.2015.08.035

30. Arnett DK, Blumenthal RS, Albert MA, et al. 2019 ACC/AHA Guideline on the Primary Prevention of Cardiovascular Disease: A Report of the American College of Cardiology/American Heart Association Task Force on Clinical Practice Guidelines. *J Am Coll Cardiol*. Sep 10 2019;74(10):e177-e232. doi:10.1016/j.jacc.2019.03.010

31. D'Agostino RB, Sr., Vasan RS, Pencina MJ, et al. General cardiovascular risk profile for use in primary care: the Framingham Heart Study. *Circulation*. Feb 12 2008;117(6):743-53. doi:10.1161/circulationaha.107.699579



32. Goff DC, Jr., Lloyd-Jones DM, Bennett G, et al. 2013 ACC/AHA guideline on the assessment of cardiovascular risk: a report of the American College of Cardiology/American Heart Association Task Force on Practice Guidelines. *Circulation*. Jun 24 2014;129(25 Suppl 2):S49-73.

doi:10.1161/01.cir.0000437741.48606.98

33. Ridker PM, Buring JE, Rifai N, Cook NR. Development and validation of improved algorithms for the assessment of global cardiovascular risk in women: the Reynolds Risk Score. *Jama*. Feb 14 2007;297(6):611-9. doi:10.1001/jama.297.6.611

34. Mintz G. IVUS in PCI Guidance. American College of Cardiology. Updated June 13, 2016. Accessed January 27, 2023. https://www.acc.org/latest-in-cardiology/articles/2016/06/13/10/01/ivus-in-pci-guidance

35. Patel MR, Bailey SR, Bonow RO, et al.

ACCF/SCAI/AATS/AHA/ASE/ASNC/HFSA/HRS/SCCM/SCCT/SCMR/STS 2012 appropriate use criteria for diagnostic catheterization: a report of the American College of Cardiology Foundation Appropriate Use Criteria Task Force, Society for Cardiovascular Angiography and Interventions, American Association for Thoracic Surgery, American Heart Association, American Society of Echocardiography, American Society of Nuclear Cardiology, Heart Failure Society of America, Heart Rhythm Society, Society of Critical Care Medicine, Society of Cardiovascular Computed Tomography, Society for Cardiovascular Magnetic Resonance, Society of Thoracic Surgeons. *J Thorac Cardiovasc Surg*. Jul 2012;144(1):39-71. doi:10.1016/j.jtcvs.2012.04.013

36. Mintz G. IVUS in PCI Guidance. American College of Cardiology. Updated June 13, 2016. Accessed October 22, 2021. https://www.acc.org/latest-in-cardiology/articles/2016/06/13/10/01/ivus-in-pci-guidance

37. Lotfi A, Davies JE, Fearon WF, Grines CL, Kern MJ, Klein LW. Focused update of expert consensus statement: Use of invasive assessments of coronary physiology and structure: A position statement of the society of cardiac angiography and interventions. *Catheter Cardiovasc Interv*. Aug 1 2018;92(2):336-347. doi:10.1002/ccd.27672



POLICY HISTORY

Date	Summary		
May 2023	Removed time limitation "within past two years" for further evaluation inconclusive prior CAD evaluation		
	Added coronary stenosis of unclear significance on coronary		
	angiography		
	 Clarified indication for combination PET/MPI in evaluation of cardiac sarcoidosis 		
	Added indication for diagnosis of ATTR amyloidosis		
	• Added statement on clinical indications not addressed in this guideline		
February 2022	 Moved the sentence regarding utilization of suitable alternatives such as Stress Echocardiography to the General Information section 		
	Placed Link to Overview Section in General Information		
	Clarified evaluation of possible ischemia in newly diagnosed heart		
	failure by stating "with reasonable suspicion of cardiac ischemia (prior events, risk factors, or symptoms and signs)"		
	 Clarified "intermediate lesions are 50-69%" for ischemia-producing disease 		
	 Added stress imaging approval for calcium score > 100 with low to intermediate probability symptoms 		
	 Deleted the requirement for diabetes when calcium score > 400 for stress imaging 		
	 Deleted "≤50%" from "LVEF ≤50% requiring myocardial viability 		
	assessment to assist with decisions regarding coronary revascularization"		
	Added Calcium score section:		
	 Added stress imaging approval for calcium score > 100 with symptoms consistent with low to intermediate pretest probability 		
	• Added reminder <u>(SE diversion not required for CABG)</u>		
	 Changed preoperative guideline to include intermediate risk surgery with one or more risk factors AND documentation of an inability to walk (or <4 METs) AND there has not been an imaging stress test within 1 year 		
	• Changed solid organ transplant guideline to include stem cell transplant and "any" organ transplant		
	 Added definition of surgical risk to preop guidelines 		
	 In Background section clarified the requirement for description of chest 		
	pain by adding sentence "The medical record should provide enough detail to establish the type of chest pain."		
	Added definition of Q waves		



•	Deleted sentence regarding calcium scoring within the Global Risk Section Deleted sentence regarding using calcium score solely for risk stratification
•	Deleted IFR references



Reviewed / Approved by NIA Clinical Guideline Committee

Disclaimer: National Imaging Associates, Inc. (NIA) authorization policies do not constitute medical advice and are not intended to govern or otherwise influence the practice of medicine. These policies are not meant to supplant your normal procedures, evaluation, diagnosis, treatment and/or care plans for your patients. Your professional judgement must be exercised and followed in all respects with regard to the treatment and care of your patients. These policies apply to all Evolent Health LLC subsidiaries including, but not limited to, National Imaging Associates ("NIA"). The policies constitute only the reimbursement and coverage guidelines of NIA. Coverage for services varies for individual members in accordance with the terms and conditions of applicable Certificates of Coverage, Summary Plan Descriptions, or contracts with governing regulatory agencies. NIA reserves the right to review and update the guidelines at its sole discretion. Notice of such changes, if necessary, shall be provided in accordance with the terms and conditions of provider agreements and any applicable laws or regulations.





*National Imaging Associates, Inc.			
Clinical guidelines	Original Date: July 1999		
HEART (Cardiac) PET			
CPT Codes: 78459, 78491, 78492, +78434	Last Revised Date: May 2023		
Guideline Number: NIA_CG_072	Implementation Date: January 2024		

GENERAL INFORMATION

- It is an expectation that all patients receive care/services from a licensed clinician. All
 appropriate supporting documentation, including recent pertinent office visit notes, laboratory
 data, and results of any special testing must be provided. If applicable: All prior relevant imaging
 results and the reason that alternative imaging cannot be performed must be included in the
 documentation submitted.
- Where a specific clinical indication is not directly addressed in this guideline, medical necessity
 determination will be made based on widely accepted standard of care criteria. These criteria
 are supported by evidence-based or peer-reviewed sources such as medical literature, societal
 guidelines and state/national recommendations.

This guideline is for stress imaging, specifically Heart (Cardiac) PET imaging, with appropriate preference for suitable alternatives, such as stress echocardiography (SE) or myocardial perfusion imaging (MPI), when more suitable, unless otherwise stated (refer to <u>Background</u> <u>section</u>).

INDICATIONS FOR HEART PET¹⁻⁴

SUSPECTED CAD (When neither SE nor MPI have provided or are expected to provide optimal imaging)

- Symptomatic patients without known CAD (use **<u>Diamond Forrester Table</u>**)
 - Low or intermediate pretest probability and unable to exercise <u>(SE diversion not</u> <u>required)</u>
 - o High pretest probability (SE diversion not required)
 - Repeat testing in a patient with new or worsening symptoms and negative result at least one year ago **AND** meets one of the criteria above
- Asymptomatic patients without known CAD (SE diversion not required)
 - Previously unevaluated ECG evidence of possible myocardial ischemia including substantial ischemic ST segment or T wave abnormalities (<u>see section in</u> <u>Background</u>)

Page **1** of **18** Heart (Cardiac) PET

- Previously unevaluated pathologic Q waves (see section in Background)
- Unevaluated complete left bundle branch block

ABNORMAL CALCIUM SCORES (CAC)^{3, 5-8} (When neither SE nor MPI have provided, or are expected to provide, optimal imaging)

- ASYMPTOMATIC patient with a calcium score >400, not previously evaluated
- SYMPTOMATIC patient with prior CAC ≥ 100

INCONCLUSIVE CAD EVALUATION AND OBSTRUCTIVE CAD REMAINS A CONCERN (When neither SE nor MPI have provided, or are expected to provide, optimal imaging)

- Exercise stress ECG with low-risk Duke treadmill score (≥5) (<u>see section in Background</u>) but patient's current symptoms indicate an intermediate or high pretest probability <u>(SE</u> <u>diversion not required for high pretest probability</u>)
- Exercise stress ECG with an intermediate Duke treadmill score (*SE diversion not required for symptoms consistent with high pretest probability*)
- Inconclusive/borderline coronary computed tomography angiography (CCTA) (e.g., 40 -70% lesions)
- Non-diagnostic exercise stress test with physical inability to achieve target heart rate (THR) <u>(SE diversion not required)</u>
- An intermediate evaluation by prior stress imaging () (SE diversion not required)
- Coronary stenosis of unclear significance on previous coronary angiography³

FOLLOW-UP OF PATIENT'S POST CORONARY REVASCULARIZATION (PCI or CABG) (When neither SE nor MPI have provided, or are expected to provide, optimal imaging)³

• Asymptomatic, follow-up stress imaging at a minimum of 2 years post coronary artery bypass grafting (CABG), or percutaneous coronary intervention (PCI), (whichever is later), is appropriate only for patients with a history of silent ischemia or a history of a prior left main stent

OR

• For patients with high occupational risk (e.g., associated with public safety, airline and boat pilots, bus and train drivers, bridge and tunnel workers/toll collectors, police officers, and firefighters)

New, recurrent, or worsening symptoms post coronary revascularization are an indication for stress imaging, if it will alter management (SE diversion not required for typical anginal symptoms or symptoms documented to be similar to those prior to revascularization)

FOLLOW-UP OF KNOWN³ CAD (When neither SE nor MPI have provided, or are expected to provide, optimal imaging)

Follow-up of asymptomatic or stable symptoms when last invasive or non-invasive assessment of coronary disease showed hemodynamically significant CAD (ischemia on stress test or FFR ≤ 0.80 or significant stenosis in a major vessel (≥ 50% left main coronary artery or ≥ 70% LAD, LCX or RCA)), over two years ago, without intervening coronary revascularization is an appropriate indication for stress imaging in patients if it will alter management

SPECIAL DIAGNOSTIC CONDITIONS REQUIRING CORONARY EVALUATION (When neither SE nor MPI have provided, or are expected to provide, optimal imaging)

- Prior acute coronary syndrome (as documented in MD notes), without subsequent invasive or non-invasive coronary evaluation
- Newly diagnosed systolic heart failure or diastolic heart failure, with reasonable suspicion of cardiac ischemia (prior events, risk factors), unless invasive coronary angiography is immediately planned^{2, 9, 10}
- Reduced LVEF ≤ 50% requiring myocardial viability assessment to assist with decisions regarding coronary revascularization. (Diversion from PET not required when LVEF less than or equal to 40%)⁹⁻¹¹
- Ventricular arrhythmias
 - Sustained ventricular tachycardia (VT) > 100 bpm, ventricular fibrillation (VF), or exercise-induced VT, when invasive coronary arteriography is not the immediately planned test¹²
 - Nonsustained VT, multiple episodes, each ≥ 3 beats at ≥ 100 bpm, frequent PVC's (defined as greater than or equal to 30/hour on remote monitoring) without known cause or associated cardiac pathology, when an exercise ECG cannot be performed
- Prior to Class IC antiarrhythmic drug initiation (Propafenone or Flecainide), as well as annually in intermediate and high global risk patients (SE diversion not required)¹³
- Assessment of hemodynamic significance of one of the following documented conditions¹⁴:
 - Anomalous coronary arteries¹⁵
 - Muscle bridging of coronary artery ^{3, 16}
- Coronary aneurysms in Kawasaki's disease¹⁷ or due to atherosclerosis
- Following radiation therapy to the anterior or left chest, at 5 years post initiation and every 5 years thereafter¹⁸
- To diagnose microvascular dysfunction in patients with persistent stable anginal chest pain with suspected ischemia and nonobstructive coronary artery disease (INOCA), as documented in provider notes (*no MPI diversion required*).
- **Cardiac Sarcoidosis¹⁹⁻²¹** (may be approved as a combination study with MPI for the evaluation and treatment of sarcoidosis)²²

- Evaluation and therapy monitoring in patients with sarcoidosis, after documentation of suspected cardiac involvement by echo or ECG, when CMR has not been performed
- Evaluation of suspected cardiac sarcoid, after CMR has shown equivocal or negative findings in the setting of a high clinical suspicion²¹
- Evaluation of CMR findings showing highly probable cardiac sarcoidosis, when PET could serve to identify inflammation and the consequent potential role for immunosuppressive therapy²¹
- Initial and follow-up PET in monitoring therapy for cardiac sarcoid with immunosuppressive therapy, typically about 4 times over 2 years
- Infective Endocarditis
 - In suspected infective endocarditis with moderate to high probability (i.e., staph bacteremia, fungemia, prosthetic heart valve, or intracardiac device), when TTE and TEE have been inconclusive with respect to diagnosis of infective endocarditis or characterization of paravalvular invasive complications^{23, 24}
- Aortitis
 - For diagnosis and surveillance of Aortitis, PET/CT or PET/MRI[‡] hybrid imaging²⁵
 [‡]NOTE: If PET/MR study is requested, there is no specific CPT Code for this imaging study and a Health Plan review will be required.

PRIOR TO ELECTIVE NON-CARDIAC SURGERY (When neither SE nor MPI have provided or are expected to provide optimal imaging)

- An intermediate or high risk surgery with of one or more risk factors (see below), AND documentation of an inability to walk (or <4 METs) AND there has not been an imaging stress test within 1 year²⁶⁻²⁸
 - Risk factors: history of ischemic heart disease, history of congestive heart failure, history of cerebrovascular disease, preoperative treatment with insulin, and preoperative serum creatinine >2.0 mg/dL.
 - Surgical Risk:
 - High risk surgery: Aortic and other major vascular surgery, peripheral vascular surgery, anticipated prolonged surgical procedures associated with large fluid shifts and/or blood loss
 - Intermediate risk surgery: Carotid endarterectomy, head and neck surgery, intraperitoneal and intrathoracic surgery, orthopedic surgery, prostate surgery
 - Low risk surgery: Endoscopic procedures, superficial procedure, cataract surgery, breast surgery
- Planning for any organ or stem cell transplantation is an indication for preoperative stress imaging, if there has not been a conclusive stress evaluation, CTA, or heart catheterization within the past year, at the discretion of the transplant service²⁹



POST CARDIAC TRANSPLANT (SE diversion not required)³⁰

- Annually, for the first five years post cardiac transplantation, in a patient not undergoing invasive coronary arteriography
- After the first five years post cardiac transplantation, patients with documented transplant coronary vasculopathy can be screened annually if invasive coronary arteriography is not planned

BACKGROUND^{31, 32}

PET Scan

- Indicated when all the criteria for MPI are met AND there is likely to be equivocal imaging results because of BMI, large breasts or implants, mastectomy, chest wall deformity, pleural or pericardial effusion, or prior thoracic surgery or results of a prior MPI
- Can identify regions of myocardial viability with hibernating myocardium (viable, with poor flow and contractility) by imaging with fluorine18 (F-18) fluorodeoxyglucose (FDG or 18-FDG) for this purpose.
- Useful in the evaluation of inflammation: e.g., evaluation and therapy monitoring in patients with sarcoidosis, after documentation of cardiac involvement by echo or electrocardiography (ECG), in place of, or subsequent to CMR if needed to help with an uncertain diagnosis

Coronary application of PET includes evaluation of **stable patients without known CAD**, who fall into two categories²⁻⁴

- Asymptomatic, for whom global risk of CAD events can be determined from coronary risk factors, using calculators available online (see Websites for <u>Global Cardiovascular</u> <u>Risk Calculators</u> section).
- **Symptomatic,** for whom we estimate the pretest probability that their chest-related symptoms are due to clinically significant (≥ 50%) CAD (below):

The 3 Types of Chest Pain or Discomfort

- Typical Angina (Definite) is defined as including all 3 characteristics:
 - Substernal chest pain or discomfort with characteristic quality and duration
 - Provoked by exertion or emotional stress
 - Relieved by rest and/or nitroglycerine
- Atypical Angina (Probable) has only 2 of the above characteristics
- Nonanginal Chest Pain/Discomfort has only 0 1 of the above characteristics

The medical record should provide enough detail to establish the type of chest pain. From those details, The Pretest Probability of obstructive CAD is estimated from the <u>Diamond</u>



<u>Forrester Table</u> below, recognizing that in some cases multiple additional coronary risk factors could increase pretest probability^{2, 3}:

Age (Years)	Gender	Typical/Definite Angina Pectoris	Atypical/Probable Angina Pectoris	Nonanginal Chest Pain
≤ 39	Men	Intermediate	Intermediate	Low
	Women	Intermediate	Very low	Very low
40 – 49	Men	High	Intermediate	Intermediate
	Women	Intermediate	Low	Very low
50 – 59	Men	High	Intermediate	Intermediate
	Women	Intermediate	Intermediate	Low
≥ 60	Men	High	Intermediate	Intermediate
	Women	High	Intermediate	Intermediate

Diamond Forrester Table

- Very Low: < 5% pretest probability, usually not requiring stress evaluation
- Low: 5 10% pretest probability of CAD
- Intermediate: 10% 90% pretest probability of CAD
- High: > 90% pretest probability of CAD

OVERVIEW

ECG Stress Test Alone versus Stress Testing with Imaging

Prominent scenarios suitable for an ECG stress test WITHOUT imaging (i.e., exercise treadmill ECG test) require that the patient can exercise for at least 3 minutes of Bruce protocol with achievement of near maximal heart rate AND has an interpretable ECG for ischemia during exercise³:

- The (symptomatic) low or intermediate pretest probability patient who is able to exercise and has an interpretable ECG³
- The patient who is under evaluation for exercise-induced arrhythmia
- The patient who requires an entrance stress test ECG for a cardiac rehab program or for an exercise prescription
- For the evaluation of syncope or presyncope during exertion³³

Duke Exercise ECG Treadmill Score³⁴

Calculates risk from ECG treadmill alone:

• The equation for calculating the Duke treadmill score (DTS) is: DTS = exercise time in minutes - (5 x ST deviation in mm or 0.1 mV increments) - (4 x exercise angina score), with angina score being 0 = none, 1 = non-limiting, and 2 = exercise-limiting.



The score typically ranges from - 25 to + 15. These values correspond to low-risk (with a score of ≥ + 5), intermediate risk (with scores ranging from - 10 to + 4), and high-risk (with a score of ≤ - 11) categories.

An uninterpretable baseline ECG includes²:

- ST segment depression 1 mm or more (not for non-specific ST- T wave changes)
- Ischemic looking T waves; at least 2.5 mm inversions (excluding V1 and V2)
- LVH with repolarization abnormalities, pre-excitation pattern such as WPW, ventricular paced rhythm, or left bundle branch block
- Digitalis use with associated ST segment abnormalities

Previously unevaluated pathologic Q waves (in two contiguous leads) defined as the following:

- > 40 ms (1 mm) wide
- > 2 mm deep
- > 25% of depth of QRS complex

Global Risk of Cardiovascular Disease

Global risk of CAD is defined as the probability of manifesting cardiovascular disease over the next 10 years and refers to **asymptomatic** patients without known cardiovascular disease. It should be determined using one of the risk calculators below. A high risk is considered greater than a 20% risk of a cardiovascular event over the ensuing 10 years. **High global risk by itself generally lacks scientific support as an indication for stress imaging.** There are rare exceptions, such as patients requiring IC antiarrhythmic drugs who might require coronary risk stratification prior to initiation of the drug.

- CAD Risk—Low 10-year absolute coronary or cardiovascular risk less than 10%
- CAD Risk—Moderate 10-year absolute coronary or cardiovascular risk between 10% and 20%
- CAD Risk—High 10-year absolute coronary or cardiovascular risk of greater than 20%

Websites for Global Cardiovascular Risk Calculators*35-39

Risk Calculator	Websites for Online Calculator
Framingham	https://reference.medscape.com/calculator/framingham-
Cardiovascular Risk	cardiovascular-disease-risk
Reynolds Risk Score	http://www.reynoldsriskscore.org/
Can use if no diabetes	
Unique for use of	
family history	

Page **7** of **18** Heart (Cardiac) PET



Pooled Cohort	http://clincalc.com/Cardiology/ASCVD/PooledCohort.aspx?example
Equation	
ACC/AHA Risk	http://tools.acc.org/ASCVD-Risk-Estimator/
Calculator	
MESA Risk Calculator	https://www.mesa-
With addition of	nhlbi.org/MESACHDRisk/MesaRiskScore/RiskScore.aspx
Coronary Artery	
Calcium Score, for	
CAD-only risk	

*Patients who have already manifested cardiovascular disease are already at high global risk and are not applicable to the calculators.

Definitions of Coronary Artery Disease^{2, 4, 6}

Percentage stenosis refers to the reduction in diameter stenosis when angiography is the method and can be estimated or measured using angiography or more accurately measured with intravascular ultrasound (IVUS).

- Coronary artery calcification is a marker of risk, as measured by Agatston score on coronary artery calcium imaging. Its incorporation into global risk can be achieved by using the MESA risk calculator.
- Ischemia-producing disease (also called hemodynamically or functionally significant disease, for which revascularization might be appropriate) generally implies at least one of the following:
 - Suggested by percentage diameter stenosis ≥ 70% by angiography; intermediate lesions are $50 69\%^{40}$
 - For a left main artery, suggested by a percentage stenosis ≥ 50% or minimum lumen cross-sectional area on IVUS ≤ 6 square $mm^{2, 41}$
 - FFR (fractional flow reserve) ≤ 0.80 for a major vessel⁴¹
 - Demonstrable ischemic findings on stress testing (ECG or stress imaging), that are at least mild in degree
- A major vessel would be a coronary vessel that would be amenable to revascularization if indicated. This assessment is made based on the diameter of the vessel and/or the extent of myocardial territory served by the vessel.
- FFR (fractional flow reserve) is the distal to proximal pressure ratio across a coronary lesion during maximal hyperemia induced by either intravenous or intracoronary adenosine. Less than or equal to 0.80 is considered a significant reduction in coronary flow.
- Newer technology that estimates FFR from CCTA image is covered under the separate NIA Guideline for FFR-CT.

Anginal Equivalent^{2, 33}

Page **8** of **18** Heart (Cardiac) PET



Development of an anginal equivalent (e.g., shortness of breath, fatigue, or weakness) either with or without prior coronary revascularization should be based upon the documentation of reasons to suspect that symptoms other than chest discomfort are not due to other organ systems (e.g., dyspnea due to lung disease, fatigue due to anemia), by presentation of clinical data, such as respiratory rate, oximetry, lung exam, etc. (as well as d-dimer, chest CT(A), and/or PFTs, when appropriate), and then incorporated into the evaluation of coronary artery disease as would chest discomfort. Most syncope per se is not an anginal equivalent.

Page **9** of **18** Heart (Cardiac) PET



Abbreviations

ADLs	Activities of daily living
BMI	Body mass index
CABG	Coronary artery bypass grafting
CAC	Coronary artery calcium
CAD	Coronary artery disease
ССТА	Coronary computed tomography angiography
CMR	Cardiac magnetic resonance imaging
CT(A)	Computed tomography (angiography)
DTS	Duke Treadmill Score
ECG	Electrocardiogram
FFR	Fractional flow reserve
IVUS	Intravascular ultrasound
LBBB	Left bundle-branch block
LVEF	Left ventricular ejection fraction
LVH	Left ventricular hypertrophy
MESA	Multi-Ethnic Study of Atherosclerosis
MESA	Estimated metabolic equivalent of exercise
MI	Myocardial infarction
MPI	Myocardial perfusion imaging
MR(I)	Magnetic resonance (imaging)
PCI	Percutaneous coronary intervention
PET	Positron emission tomography
PFT	Pulmonary function test
PVCs	Premature ventricular contractions
SE	Stress echocardiography
TEE	Transesophageal echocardiography
THR	Target heart rate
TTE	Transthoracic echocardiography
VF	Ventricular fibrillation
VT	Ventricular tachycardia
WPW	Wolff-Parkinson-White
VVI VV	

Page **10** of **18** Heart (Cardiac) PET

Policy History

Date	Summary
May 2023	 Removed time limitation "within past two years" for further evaluation inconclusive prior CAD evaluation Added coronary stenosis of unclear significance on previous coronary angiography. Added indication for evaluation of ischemia and nonobstructive coronary artery disease (INOCA) Clarified indication for PET/MPI combination study for evaluation of cardiac sarcoidosis Added statement on clinical indications not addressed in this guideline
February 2022	 Moved the sentence regarding utilization of suitable alternatives such as Stress Echocardiography to the General Information section Clarified "intermediate lesions are 50-69%" for ischemia-producing disease Clarified evaluation of possible ischemia in newly diagnosed heart failure by stating <i>"with reasonable suspicion of cardiac ischemia (prior events, risk factors, or symptoms and signs)"</i> Placed Link to Overview Section in General Information Added stress imaging approval for calcium score > 100 with low to intermediate probability symptoms Deleted the requirement for diabetes when calcium score > 400 for stress imaging Added Calcium score section: Added stress imaging approval for calcium score > 100 with symptoms consistent with low to intermediate pretest probability Added reminder <i>(SE diversion not required for CABG)</i> Changed preoperative guideline to include intermediate risk surgery with one or more risk factors AND documentation of an inability to walk (or <4 METs) AND there has not been an imaging stress test within 1 year Changed solid organ transplant guideline to include stem cell transplant and "any" organ transplant Added definition of surgical risk to preop guidelines In Background section clarified the requirement for description of chest pain by adding sentence "The medical record should provide enough detail to establish the type of chest pain. "

	Deleted sentence regarding calcium scoring within the Global Risk Section Deleted sentence regarding using calcium score solely for risk stratification
•	Deleted redundant statement on viability Deleted IFR references



REFERENCES

1. Hendel RC, Berman DS, Di Carli MF, et al. ACCF/ASNC/ACR/AHA/ASE/SCCT/SCMR/SNM 2009 Appropriate Use Criteria for Cardiac Radionuclide Imaging: A Report of the American College of Cardiology Foundation Appropriate Use Criteria Task Force, the American Society of Nuclear Cardiology, the American College of Radiology, the American Heart Association, the American Society of Echocardiography, the Society of Cardiovascular Computed Tomography, the Society for Cardiovascular Magnetic Resonance, and the Society of Nuclear Medicine. *J Am Coll Cardiol.* Jun 9 2009;53(23):2201-29. doi:10.1016/j.jacc.2009.02.013

2. Fihn SD, Gardin JM, Abrams J, et al. 2012 ACCF/AHA/ACP/AATS/PCNA/SCAI/STS guideline for the diagnosis and management of patients with stable ischemic heart disease: a report of the American College of Cardiology Foundation/American Heart Association task force on practice guidelines, and the American College of Physicians, American Association for Thoracic Surgery, Preventive Cardiovascular Nurses Association, Society for Cardiovascular Angiography and Interventions, and Society of Thoracic Surgeons. *Circulation*. Dec 18 2012;126(25):e354-471. doi:10.1161/CIR.0b013e318277d6a0

3. Wolk MJ, Bailey SR, Doherty JU, et al.

ACCF/AHA/ASE/ASNC/HFSA/HRS/SCAI/SCCT/SCMR/STS 2013 multimodality appropriate use criteria for the detection and risk assessment of stable ischemic heart disease: a report of the American College of Cardiology Foundation Appropriate Use Criteria Task Force, American Heart Association, American Society of Echocardiography, American Society of Nuclear Cardiology, Heart Failure Society of America, Heart Rhythm Society, Society for Cardiovascular Angiography and Interventions, Society of Cardiovascular Computed Tomography, Society for Cardiovascular Magnetic Resonance, and Society of Thoracic Surgeons. *J Am Coll Cardiol*. Feb 4 2014;63(4):380-406. doi:10.1016/j.jacc.2013.11.009

4. Montalescot G, Sechtem U, Achenbach S, et al. 2013 ESC guidelines on the management of stable coronary artery disease: the Task Force on the management of stable coronary artery disease of the European Society of Cardiology. *Eur Heart J*. Oct 2013;34(38):2949-3003. doi:10.1093/eurheartj/eht296

5. Gulati M, Levy PD, Mukherjee D, et al. 2021 AHA/ACC/ASE/CHEST/SAEM/SCCT/SCMR Guideline for the Evaluation and Diagnosis of Chest Pain: A Report of the American College of Cardiology/American Heart Association Joint Committee on Clinical Practice Guidelines. *J Cardiovasc Comput Tomogr*. Dec 01 2021;doi:10.1016/j.jcct.2021.11.009

6. Patel MR, Calhoon JH, Dehmer GJ, et al. ACC/AATS/AHA/ASE/ASNC/SCAI/SCCT/STS 2017 Appropriate Use Criteria for Coronary Revascularization in Patients With Stable Ischemic Heart Disease: A Report of the American College of Cardiology Appropriate Use Criteria Task Force, American Association for Thoracic Surgery, American Heart Association, American Society of Echocardiography, American Society of Nuclear Cardiology, Society for Cardiovascular Angiography and Interventions, Society of Cardiovascular Computed Tomography, and Society of Thoracic Surgeons. *J Am Coll Cardiol*. May 2 2017;69(17):2212-2241. doi:10.1016/j.jacc.2017.02.001



7. Budoff MJ, Raggi P, Beller GA, et al. Noninvasive Cardiovascular Risk Assessment of the Asymptomatic Diabetic Patient: The Imaging Council of the American College of Cardiology. *JACC Cardiovasc Imaging*. Feb 2016;9(2):176-92. doi:10.1016/j.jcmg.2015.11.011

8. Aguilar-Salinas CA, Rojas R, Gomez-Perez FJ, et al. Analysis of the agreement between the World Health Organization criteria and the National Cholesterol Education Program-III definition of the metabolic syndrome: results from a population-based survey. *Diabetes Care*. May 2003;26(5):1635.

9. Patel MR, White RD, Abbara S, et al. 2013 ACCF/ACR/ASE/ASNC/SCCT/SCMR appropriate utilization of cardiovascular imaging in heart failure: a joint report of the American College of Radiology Appropriateness Criteria Committee and the American College of Cardiology Foundation Appropriate Use Criteria Task Force. *J Am Coll Cardiol*. May 28 2013;61(21):2207-31. doi:10.1016/j.jacc.2013.02.005

10. Yancy CW, Jessup M, Bozkurt B, et al. 2013 ACCF/AHA guideline for the management of heart failure: a report of the American College of Cardiology Foundation/American Heart Association Task Force on Practice Guidelines. *J Am Coll Cardiol*. Oct 15 2013;62(16):e147-239. doi:10.1016/j.jacc.2013.05.019

11. Tsai JP, Yun CH, Wu TH, et al. A meta-analysis comparing SPECT with PET for the assessment of myocardial viability in patients with coronary artery disease. *Nucl Med Commun*. Sep 2014;35(9):947-54. doi:10.1097/mnm.000000000000140

12. Al-Khatib SM, Stevenson WG, Ackerman MJ, et al. 2017 AHA/ACC/HRS Guideline for Management of Patients With Ventricular Arrhythmias and the Prevention of Sudden Cardiac Death: A Report of the American College of Cardiology/American Heart Association Task Force on Clinical Practice Guidelines and the Heart Rhythm Society. *J Am Coll Cardiol*. Oct 2 2018;72(14):e91-e220. doi:10.1016/j.jacc.2017.10.054

13. Reiffel JA, Camm AJ, Belardinelli L, et al. The HARMONY Trial: Combined Ranolazine and Dronedarone in the Management of Paroxysmal Atrial Fibrillation: Mechanistic and Therapeutic Synergism. *Circ Arrhythm Electrophysiol*. Oct 2015;8(5):1048-56. doi:10.1161/circep.115.002856 14. Anagnostopoulos C, Harbinson M, Kelion A, et al. Procedure guidelines for radionuclide myocardial perfusion imaging. *Heart*. 2004;90 Suppl 1(Suppl 1):i1-i10. doi:10.1136/heart.90.suppl 1.i1

15. Gräni C, Buechel RR, Kaufmann PA, Kwong RY. Multimodality Imaging in Individuals With Anomalous Coronary Arteries. *JACC Cardiovasc Imaging*. Apr 2017;10(4):471-481. doi:10.1016/j.jcmg.2017.02.004

16. Tang K, Wang L, Shi R, et al. The role of myocardial perfusion imaging in evaluating patients with myocardial bridging. *J Nucl Cardiol*. Feb 2011;18(1):117-22. doi:10.1007/s12350-010-9303-6

17. McCrindle BW, Rowley AH, Newburger JW, et al. Diagnosis, Treatment, and Long-Term Management of Kawasaki Disease: A Scientific Statement for Health Professionals From the American Heart Association. *Circulation*. Apr 25 2017;135(17):e927-e999. doi:10.1161/cir.00000000000484

18. Lancellotti P, Nkomo VT, Badano LP, et al. Expert consensus for multi-modality imaging evaluation of cardiovascular complications of radiotherapy in adults: a report from the



European Association of Cardiovascular Imaging and the American Society of Echocardiography. *Eur Heart J Cardiovasc Imaging*. Aug 2013;14(8):721-40. doi:10.1093/ehjci/jet123

19. Birnie DH, Nery PB, Ha AC, Beanlands RS. Cardiac Sarcoidosis. *J Am Coll Cardiol*. Jul 26 2016;68(4):411-21. doi:10.1016/j.jacc.2016.03.605

20. Blankstein R, Waller AH. Evaluation of Known or Suspected Cardiac Sarcoidosis. *Circ Cardiovasc Imaging*. Mar 2016;9(3):e000867. doi:10.1161/circimaging.113.000867

21. Vita T, Okada DR, Veillet-Chowdhury M, et al. Complementary Value of Cardiac Magnetic Resonance Imaging and Positron Emission Tomography/Computed Tomography in the Assessment of Cardiac Sarcoidosis. *Circ Cardiovasc Imaging*. Jan 2018;11(1):e007030. doi:10.1161/circimaging.117.007030

22. Skali H, Schulman AR, Dorbala S. 18F-FDG PET/CT for the assessment of myocardial sarcoidosis. *Curr Cardiol Rep*. Apr 2013;15(4):352.

23. Habib G, Lancellotti P, Antunes MJ, et al. 2015 ESC Guidelines for the management of infective endocarditis: The Task Force for the Management of Infective Endocarditis of the European Society of Cardiology (ESC). Endorsed by: European Association for Cardio-Thoracic Surgery (EACTS), the European Association of Nuclear Medicine (EANM). *Eur Heart J*. Nov 21 2015;36(44):3075-3128. doi:10.1093/eurheartj/ehv319

24. Doherty JU, Kort S, Mehran R, Schoenhagen P, Soman P.

ACC/AATS/AHA/ASE/ASNC/HRS/SCAI/SCCT/SCMR/STS 2017 Appropriate Use Criteria for Multimodality Imaging in Valvular Heart Disease: A Report of the American College of Cardiology Appropriate Use Criteria Task Force, American Association for Thoracic Surgery, American Heart Association, American Society of Echocardiography, American Society of Nuclear Cardiology, Heart Rhythm Society, Society for Cardiovascular Angiography and Interventions, Society of Cardiovascular Computed Tomography, Society for Cardiovascular Magnetic Resonance, and Society of Thoracic Surgeons. *J Am Coll Cardiol*. Sep 26 2017;70(13):1647-1672. doi:10.1016/j.jacc.2017.07.732

25. Isselbacher EM, Preventza O, Hamilton Black J, 3rd, et al. 2022 ACC/AHA Guideline for the Diagnosis and Management of Aortic Disease: A Report of the American Heart Association/American College of Cardiology Joint Committee on Clinical Practice Guidelines. *Circulation*. Dec 13 2022;146(24):e334-e482. doi:10.1161/cir.00000000001106

26. Kristensen SD, Knuuti J, Saraste A, et al. 2014 ESC/ESA Guidelines on non-cardiac surgery: cardiovascular assessment and management: The Joint Task Force on non-cardiac surgery: cardiovascular assessment and management of the European Society of Cardiology (ESC) and the European Society of Anaesthesiology (ESA). *Eur Heart J*. Sep 14 2014;35(35):2383-431. doi:10.1093/eurheartj/ehu282

27. Fleisher LA, Fleischmann KE, Auerbach AD, et al. 2014 ACC/AHA guideline on perioperative cardiovascular evaluation and management of patients undergoing noncardiac surgery: a report of the American College of Cardiology/American Heart Association Task Force on practice guidelines. *J Am Coll Cardiol*. Dec 09 2014;64(22):e77-137. doi:10.1016/j.jacc.2014.07.944 28. Velasco A, Reyes E, Hage FG. Guidelines in review: Comparison of the 2014 ACC/AHA guidelines on perioperative cardiovascular evaluation and management of patients undergoing noncardiac surgery and the 2014 ESC/ESA guidelines on noncardiac

Page **15** of **18** Heart (Cardiac) PET



surgery: Cardiovascular assessment and management. *J Nucl Cardiol*. 02 2017;24(1):165-170. doi:10.1007/s12350-016-0643-8

29. Lentine KL, Costa SP, Weir MR, et al. Cardiac disease evaluation and management among kidney and liver transplantation candidates: a scientific statement from the American Heart Association and the American College of Cardiology Foundation. *J Am Coll Cardiol*. Jul 31 2012;60(5):434-80. doi:10.1016/j.jacc.2012.05.008

30. Mc Ardle BA, Dowsley TF, deKemp RA, Wells GA, Beanlands RS. Does rubidium-82 PET have superior accuracy to SPECT perfusion imaging for the diagnosis of obstructive coronary disease?: A systematic review and meta-analysis. *J Am Coll Cardiol*. Oct 30 2012;60(18):1828-37. doi:10.1016/j.jacc.2012.07.038

31. Bateman TM, Dilsizian V, Beanlands RS, DePuey EG, Heller GV, Wolinsky DA. American Society of Nuclear Cardiology and Society of Nuclear Medicine and Molecular Imaging Joint Position Statement on the Clinical Indications for Myocardial Perfusion PET. *J Nucl Med*. Oct 2016;57(10):1654-1656. doi:10.2967/jnumed.116.180448

32. Fazel R, Dilsizian V, Einstein AJ, Ficaro EP, Henzlova M, Shaw LJ. Strategies for defining an optimal risk-benefit ratio for stress myocardial perfusion SPECT. *J Nucl Cardiol*. May 2011;18(3):385-92. doi:10.1007/s12350-011-9353-4

33. Shen WK, Sheldon RS, Benditt DG, et al. 2017 ACC/AHA/HRS Guideline for the Evaluation and Management of Patients With Syncope: Executive Summary: A Report of the American College of Cardiology/American Heart Association Task Force on Clinical Practice Guidelines and the Heart Rhythm Society. *J Am Coll Cardiol*. Aug 1 2017;70(5):620-663.

doi:10.1016/j.jacc.2017.03.002

34. Mark DB, Hlatky MA, Harrell FE, Jr., Lee KL, Califf RM, Pryor DB. Exercise treadmill score for predicting prognosis in coronary artery disease. *Ann Intern Med*. Jun 1987;106(6):793-800. doi:10.7326/0003-4819-106-6-793

35. Arnett DK, Blumenthal RS, Albert MA, et al. 2019 ACC/AHA Guideline on the Primary Prevention of Cardiovascular Disease: A Report of the American College of Cardiology/American Heart Association Task Force on Clinical Practice Guidelines. *J Am Coll Cardiol*. Sep 10 2019;74(10):e177-e232. doi:10.1016/j.jacc.2019.03.010

36. D'Agostino RB, Sr., Vasan RS, Pencina MJ, et al. General cardiovascular risk profile for use in primary care: the Framingham Heart Study. *Circulation*. Feb 12 2008;117(6):743-53. doi:10.1161/circulationaha.107.699579

37. Goff DC, Jr., Lloyd-Jones DM, Bennett G, et al. 2013 ACC/AHA guideline on the assessment of cardiovascular risk: a report of the American College of Cardiology/American Heart Association Task Force on Practice Guidelines. *J Am Coll Cardiol*. Jul 1 2014;63(25 Pt B):2935-2959. doi:10.1016/j.jacc.2013.11.005

38. McClelland RL, Jorgensen NW, Budoff M, et al. 10-Year Coronary Heart Disease Risk Prediction Using Coronary Artery Calcium and Traditional Risk Factors: Derivation in the MESA (Multi-Ethnic Study of Atherosclerosis) With Validation in the HNR (Heinz Nixdorf Recall) Study and the DHS (Dallas Heart Study). *J Am Coll Cardiol*. Oct 13 2015;66(15):1643-53. doi:10.1016/j.jacc.2015.08.035



39. Ridker PM, Buring JE, Rifai N, Cook NR. Development and validation of improved algorithms for the assessment of global cardiovascular risk in women: the Reynolds Risk Score. *Jama*. Feb 14 2007;297(6):611-9. doi:10.1001/jama.297.6.611

40. Patel MR, Bailey SR, Bonow RO, et al.

ACCF/SCAI/AATS/AHA/ASE/ASNC/HFSA/HRS/SCCM/SCCT/SCMR/STS 2012 appropriate use criteria for diagnostic catheterization: a report of the American College of Cardiology Foundation Appropriate Use Criteria Task Force, Society for Cardiovascular Angiography and Interventions, American Association for Thoracic Surgery, American Heart Association, American Society of Echocardiography, American Society of Nuclear Cardiology, Heart Failure Society of America, Heart Rhythm Society, Society of Critical Care Medicine, Society of Cardiovascular Computed Tomography, Society for Cardiovascular Magnetic Resonance, Society of Thoracic Surgeons. *J Thorac Cardiovasc Surg*. Jul 2012;144(1):39-71. doi:10.1016/j.jtcvs.2012.04.013

41. Lotfi A, Davies JE, Fearon WF, Grines CL, Kern MJ, Klein LW. Focused update of expert consensus statement: Use of invasive assessments of coronary physiology and structure: A position statement of the society of cardiac angiography and interventions. *Catheter Cardiovasc Interv*. Aug 1 2018;92(2):336-347. doi:10.1002/ccd.27672

Page **17** of **18** Heart (Cardiac) PET



Reviewed / Approved by NIA Clinical Guideline Committee

Disclaimer: National Imaging Associates, Inc. (NIA) authorization policies do not constitute medical advice and are not intended to govern or otherwise influence the practice of medicine. These policies are not meant to supplant your normal procedures, evaluation, diagnosis, treatment and/or care plans for your patients. Your professional judgement must be exercised and followed in all respects with regard to the treatment and care of your patients. These policies apply to all Evolent Health LLC subsidiaries including, but not limited to, National Imaging Associates ("NIA"). The policies constitute only the reimbursement and coverage guidelines of NIA. Coverage for services varies for individual members in accordance with the terms and conditions of applicable Certificates of Coverage, Summary Plan Descriptions, or contracts with governing regulatory agencies. NIA reserves the right to review and update the guidelines at its sole discretion. Notice of such changes, if necessary, shall be provided in accordance with the terms and conditions of provider agreements and any applicable laws or regulations.

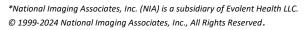





*National Imaging Associates, Inc.		
Clinical guidelines	Original Date: September 1997	
MUGA (Multiple Gated Acquisition) Scan		
CPT Codes: 78472, 78473, 78494, +78496	Last Revised Date: April 2023	
Guideline Number: NIA_CG_027	Implementation Date: January 2024	

GENERAL INFORMATION

- It is an expectation that all patients receive care/services from a licensed clinician. All appropriate supporting documentation, including recent pertinent office visit notes, laboratory data, and results of any special testing must be provided. If applicable: All prior relevant imaging results and the reason that alternative imaging cannot be performed must be included in the documentation submitted.
- Where a specific clinical indication is not directly addressed in this guideline, medical necessity determination will be made based on widely accepted standard of care criteria. These criteria are supported by evidence-based or peer-reviewed sources such as medical literature, societal guidelines and state/national recommendations.

Indications for Multiple Gated Acquisition (MUGA) Scan¹

- To evaluate left ventricular function in a patient with coronary artery disease, valvular heart disease, myocardial disease, or congenital heart disease, in any of the following scenarios:
 - When ventricular function is required for management, and transthoracic echocardiography (TTE) or other imaging has proven inadequate^{2, 3}
 - When there are conflicting results between other testing (i.e., Myocardial Perfusion Imaging and TTE) in the measurement of ejection fraction (EF), and the results of the MUGA will help in the management of the patient
 - Prior TTE has demonstrated systolic dysfunction (EF < 50%) and management will change based on the results of the MUGA scan
- In the course of treatment with cardiotoxic medication when TTE images are inadequate to evaluate left ventricular systolic function²⁻⁶:
 - Baseline assessment prior to initiation of therapy
 - Monitoring during therapy. The frequency of testing should be left to the discretion of the ordering provider but in the absence of new abnormal findings, generally no more often than every 6 weeks while on active therapy

• Long term surveillance after completion of therapy may be required, especially for those who have been exposed to anthracycline medication. The frequency of testing is generally every 6-12 months, or at the discretion of the provider

BACKGROUND^{2, 7-9}

Multiple-gated acquisition (MUGA) scanning uses radiolabeled red blood cells to scan right and left ventricular images in a cine loop format that is synchronized with the electrocardiogram.

A prior MUGA scan is not an indication for repeat MUGA (if another modality would be suitable, i.e., TTE).



Abbreviations

EF	Ejection Fraction
MUGA	Multiple Gated Acquisition (nuclear scan of ventricular function)
TTE	Transthoracic echocardiography

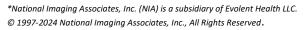



REFERENCES

1. Doherty JU, Kort S, Mehran R, et al. ACC/AATS/AHA/ASE/ASNC/HRS/SCAI/SCCT/SCMR/STS 2019 Appropriate Use Criteria for Multimodality Imaging in the Assessment of Cardiac Structure and Function in Nonvalvular Heart Disease: A Report of the American College of Cardiology Appropriate Use Criteria Task Force, American Association for Thoracic Surgery, American Heart Association, American Society of Echocardiography, American Society of Nuclear Cardiology, Heart Rhythm Society, Society for Cardiovascular Angiography and Interventions, Society of Cardiovascular Computed Tomography, Society for Cardiovascular Magnetic Resonance, and the Society of Thoracic Surgeons. *J Am Coll Cardiol*. Feb 5 2019;73(4):488-516. doi:10.1016/j.jacc.2018.10.038

2. Patel MR, White RD, Abbara S, et al. 2013 ACCF/ACR/ASE/ASNC/SCCT/SCMR appropriate utilization of cardiovascular imaging in heart failure: a joint report of the American College of Radiology Appropriateness Criteria Committee and the American College of Cardiology Foundation Appropriate Use Criteria Task Force. *J Am Coll Cardiol*. May 28 2013;61(21):2207-31. doi:10.1016/j.jacc.2013.02.005

3. Heidenreich PA, Bozkurt B, Aguilar D, et al. 2022 AHA/ACC/HFSA Guideline for the Management of Heart Failure: Executive Summary: A Report of the American College of Cardiology/American Heart Association Joint Committee on Clinical Practice Guidelines. *Circulation*. May 3 2022;145(18):e876-e894. doi:10.1161/cir.000000000001062

4. Plana JC, Galderisi M, Barac A, et al. Expert consensus for multimodality imaging evaluation of adult patients during and after cancer therapy: a report from the American Society of Echocardiography and the European Association of Cardiovascular Imaging. *J Am Soc Echocardiogr*. Sep 2014;27(9):911-39. doi:10.1016/j.echo.2014.07.012

5. Zamorano JL, Lancellotti P, Rodriguez Muñoz D, et al. 2016 ESC Position Paper on cancer treatments and cardiovascular toxicity developed under the auspices of the ESC Committee for Practice Guidelines: The Task Force for cancer treatments and cardiovascular toxicity of the European Society of Cardiology (ESC). *Eur Heart J*. Sep 21 2016;37(36):2768-2801. doi:10.1093/eurheartj/ehw211

6. Baldassarre LA, Ganatra S, Lopez-Mattei J, et al. Advances in Multimodality Imaging in Cardio-Oncology: JACC State-of-the-Art Review. *J Am Coll Cardiol*. Oct 18 2022;80(16):1560-1578. doi:10.1016/j.jacc.2022.08.743

7. Friedman JD, Berman DS, Borges-Neto S, et al. First-pass radionuclide angiography. *J Nucl Cardiol*. Nov 2006;13(6):e42-55. doi:10.1016/j.nuclcard.2006.08.006

8. Mitra D, Basu S. Equilibrium radionuclide angiocardiography: Its usefulness in current practice and potential future applications. *World J Radiol*. Oct 28 2012;4(10):421-30. doi:10.4329/wjr.v4.i10.421

9. Ritchie JL, Bateman TM, Bonow RO, et al. Guidelines for clinical use of cardiac radionuclide imaging. Report of the American College of Cardiology/American Heart Association Task Force on Assessment of Diagnostic and Therapeutic Cardiovascular Procedures (Committee on Radionuclide Imaging), developed in collaboration with the American Society of Nuclear Cardiology. *J Am Coll Cardiol*. Feb 1995;25(2):521-47. doi:10.1016/0735-1097(95)90027-6



POLICY HISTORY

Date	Summary
April 2023	 Added statement on clinical indications not addressed in this guideline
February 2022	No significant changes

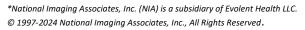



Reviewed / Approved by NIA Clinical Guideline Committee

Disclaimer: National Imaging Associates, Inc. (NIA) authorization policies do not constitute medical advice and are not intended to govern or otherwise influence the practice of medicine. These policies are not meant to supplant your normal procedures, evaluation, diagnosis, treatment and/or care plans for your patients. Your professional judgement must be exercised and followed in all respects with regard to the treatment and care of your patients. These policies apply to all Evolent Health LLC subsidiaries including, but not limited to, National Imaging Associates ("NIA"). The policies constitute only the reimbursement and coverage guidelines of NIA. Coverage for services varies for individual members in accordance with the terms and conditions of applicable Certificates of Coverage, Summary Plan Descriptions, or contracts with governing regulatory agencies. NIA reserves the right to review and update the guidelines at its sole discretion. Notice of such changes, if necessary, shall be provided in accordance with the terms and conditions of provider agreements and any applicable laws or regulations.

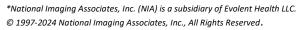





*National Imaging Associates, Inc.	
Clinical guidelines	Original Date: July 1999
BRAIN PET SCAN	
CPT Codes: 78608, 78609	Last Revised Date: May 2023
Guideline Number: NIA_CG_071	Implementation Date: January 2024

GENERAL INFORMATION

- It is an expectation that all patients receive care/services from a licensed clinician. All appropriate supporting documentation, including recent pertinent office visit notes, laboratory data, and results of any special testing must be provided. If applicable: All prior relevant imaging results and the reason that alternative imaging cannot be performed must be included in the documentation submitted.
- Where a specific clinical indication is not directly addressed in this guideline, medical necessity determination will be made based on widely accepted standard of care criteria. These criteria are supported by evidence-based or peer-reviewed sources such as medical literature, societal guidelines and state/national recommendations.

INDICATIONS FOR BRAIN PET SCAN

Known brain tumor or cancer^{1, 2} when brain MRI is indeterminant or insufficient to:

- Differentiate radiation necrosis or post-treatment change from residual/recurrent tumor
- Differentiate low from high grade glioma
- Evaluation of primary brain lymphoma
- Evaluation of meningiomas (FDG or SSTR analogs (such as GA-68 Dotatate))
- To guide intervention/biopsy

To determine operability of refractory seizures³⁻⁵

Post-treatment/procedural evaluation

• A follow-up study may be needed to help evaluate a patient's progress after treatment, procedure, intervention, or surgery. Documentation requires a medical reason that clearly indicates why additional imaging is needed.

Mild Cognitive Impairment or Dementia⁶

- For the detection of early Alzheimer's disease⁺;
- For the differentiation between Alzheimer's disease, dementia with Lewy body disease (DLB)

Page **1** of **6** Brain PET Scan and frontotemporal lobar degeneration (FTD)+; or

• To assess for the presence of beta amyloid plaque in Alzheimer's disease when being considered for treatments that target beta-amyloid plaque (such as Aduhelm)[†]

[†]Note: **AFTER** an initial insufficient evaluation with a Brain <u>MRI</u>[‡] and the following 2 criteria have been met^{7, 8}:

- Objective cognitive impairment^{9, 10} has been demonstrated by:
 - Either by Mini Mental Status Evaluation (MMSE) or Montreal Cognitive Assessment (MoCA) less than 26¹¹
 - OR by Neuropsychological testing showing at least mild cognitive impairment^{12,}
 ¹³
- Potential treatable causes have been assessed and addressed,⁹ such as:
 - Metabolic causes, such as thyroid or vitamin deficiency, anemia, or toxic metabolic encephalopathy
 - Medication side effects¹⁴
 - Medical causes, such as vascular or traumatic or inflammatory

^{*}**Note:** Brain CT is acceptable if brain MRI is contraindicated. However, Brain CT cannot be substituted for MRI when Brain PET is requested for evaluation of amyloid plaque because MRI is a prerequisite to beta-amyloid targeted treatment.

Other Indications

Further evaluation of indeterminate findings on prior imaging (unless follow up is otherwise specified within the guideline):

- For initial evaluation of an inconclusive finding on a prior imaging report that requires further clarification
- One follow-up exam of a prior indeterminate MR/CT finding to ensure no suspicious interval change has occurred. (No further surveillance unless specified as highly suspicious or change was found on last follow-up exam.)

BACKGROUND

Positron Emission Tomography (PET) scanning can be used to assesses brain metabolism and perfusion. Uses include identifying epileptic foci prior to surgery, differentiation of residual tumor versus scar, helping differentiate inconclusive findings on Brain MRI and identifying causes of cognitive decline.¹⁵



REFERENCES

1. Galldiks N, Albert NL, Sommerauer M, et al. PET imaging in patients with meningioma-report of the RANO/PET Group. *Neuro Oncol*. Nov 29 2017;19(12):1576-1587. doi:10.1093/neuonc/nox112

2. NCCN. NCCN Clinical Practice Guidelines in Oncology (NCCN Guidelines[®]) Central Nervous System Cancers. National Comprehensive Cancer Network[®]. May 5, 2023. Updated March 24, 2023. Accessed 5.1.2023, 2023. https://www.nccn.org/professionals/physician_gls/pdf/cns.pdf

3. Govil-Dalela T, Kumar A, Behen ME, Chugani HT, Juhász C. Evolution of lobar abnormalities of cerebral glucose metabolism in 41 children with drug-resistant epilepsy. *Epilepsia*. Jul 2018;59(7):1307-1315. doi:10.1111/epi.14404

4. Jones AL, Cascino GD. Evidence on Use of Neuroimaging for Surgical Treatment of Temporal Lobe Epilepsy: A Systematic Review. *JAMA Neurol*. Apr 2016;73(4):464-70.

doi:10.1001/jamaneurol.2015.4996

5. Tang Y, Liow JS, Zhang Z, et al. The Evaluation of Dynamic FDG-PET for Detecting Epileptic Foci and Analyzing Reduced Glucose Phosphorylation in Refractory Epilepsy. *Front Neurosci*. 2018;12:993. doi:10.3389/fnins.2018.00993

6. Motara H, Olusoga T, Russell G, et al. Clinical impact and diagnostic accuracy of 2-[(18)F]-fluoro-2deoxy-d-glucose positron-emission tomography/computed tomography (PET/CT) brain imaging in patients with cognitive impairment: a tertiary centre experience in the UK. *Clin Radiol*. Jan 2017;72(1):63-73. doi:10.1016/j.crad.2016.08.003

7. Frey KA, Lodge MA, Meltzer CC, et al. ACR-ASNR Practice Parameter for Brain PET/CT Imaging Dementia. *Clin Nucl Med*. Feb 2016;41(2):118-25. doi:10.1097/rlu.000000000001037

8. Bohnen NI, Djang DS, Herholz K, Anzai Y, Minoshima S. Effectiveness and safety of 18F-FDG PET in the evaluation of dementia: a review of the recent literature. *J Nucl Med*. Jan 2012;53(1):59-71. doi:10.2967/jnumed.111.096578

9. Albert MS, DeKosky ST, Dickson D, et al. The diagnosis of mild cognitive impairment due to Alzheimer's disease: recommendations from the National Institute on Aging-Alzheimer's Association workgroups on diagnostic guidelines for Alzheimer's disease. *Alzheimers Dement*. May 2011;7(3):270-9. doi:10.1016/j.jalz.2011.03.008

10. Iaccarino L, Sala A, Caminiti SP, Perani D. The emerging role of PET imaging in dementia. *F1000Res*. 2017;6:1830. doi:10.12688/f1000research.11603.1

11. Davis DH, Creavin ST, Yip JL, Noel-Storr AH, Brayne C, Cullum S. Montreal Cognitive Assessment for the diagnosis of Alzheimer's disease and other dementias. *Cochrane Database Syst Rev.* Oct 29 2015;2015(10):Cd010775. doi:10.1002/14651858.CD010775.pub2

12. Caminiti SP, Ballarini T, Sala A, et al. FDG-PET and CSF biomarker accuracy in prediction of conversion to different dementias in a large multicentre MCI cohort. *Neuroimage Clin*. 2018;18:167-177. doi:10.1016/j.nicl.2018.01.019

13. Inui Y, Ito K, Kato T. Longer-Term Investigation of the Value of 18F-FDG-PET and Magnetic Resonance Imaging for Predicting the Conversion of Mild Cognitive Impairment to Alzheimer's Disease: A Multicenter Study. *J Alzheimers Dis*. 2017;60(3):877-887. doi:10.3233/jad-170395



14. Campbell NL, Boustani MA, Lane KA, et al. Use of anticholinergics and the risk of cognitive impairment in an African American population. *Neurology*. Jul 13 2010;75(2):152-9. doi:10.1212/WNL.0b013e3181e7f2ab

15. Wippold FJ, 2nd, Brown DC, Broderick DF, et al. ACR Appropriateness Criteria Dementia and Movement Disorders. *J Am Coll Radiol*. Jan 2015;12(1):19-28. doi:10.1016/j.jacr.2014.09.025

Page **4** of **6** Brain PET Scan

NA

POLICY HISTORY

Date	Summary
May 2023	 Added that Dotatate is now FDA approved for meningioma imaging General Information moved to beginning of guideline with added statement on clinical indications not addressed in this guideline Added statement regarding further evaluation of indeterminate findings on prior imaging Additional resources removed
May 2022	 Updated references and background Removed FDG from Indications title Added meningioma when MR is inconclusive



Reviewed / Approved by NIA Clinical Guideline Committee

Disclaimer: National Imaging Associates, Inc. (NIA) authorization policies do not constitute medical advice and are not intended to govern or otherwise influence the practice of medicine. These policies are not meant to supplant your normal procedures, evaluation, diagnosis, treatment and/or care plans for your patients. Your professional judgement must be exercised and followed in all respects with regard to the treatment and care of your patients. These policies apply to all Evolent Health LLC subsidiaries including, but not limited to, National Imaging Associates ("NIA"). The policies constitute only the reimbursement and coverage guidelines of NIA. Coverage for services varies for individual members in accordance with the terms and conditions of applicable Certificates of Coverage, Summary Plan Descriptions, or contracts with governing regulatory agencies. NIA reserves the right to review and update the guidelines at its sole discretion. Notice of such changes, if necessary, shall be provided in accordance with the terms and conditions of regulations.





*National Imaging Associates, Inc.		
Clinical guidelines:	Original Date: July 2008	
Single Photon Emission Computed Tomography		
(SPECT), including		
Bone/Joint		
Non-Bone Infection/Inflammation		
• Tumor		
Cardiac		
Neck		
• Lung		
• Brain		
Radionuclide Cisternography (CSF)		
Renal		
Abdomen/Pelvis		
CPT Codes:	Last Revised Date: May 2023	
78803 (SPECT), Single Area, single day		
78830 – SPECT/CT, single area, single day		
78831 – SPECT, multiple areas		
78832 – SPECT/CT, multiple areas		
78835 – Radiopharmaceutical quantification		
measurement		
Guideline Numbers: NIA_CG_078	Implementation Date: January	
	2024	

GENERAL INFORMATION

- It is an expectation that all patients receive care/services from a licensed clinician. All appropriate supporting documentation, including recent pertinent office visit notes, laboratory data, and results of any special testing must be provided. If applicable: All prior relevant imaging results and the reason that alternative imaging cannot be performed must be included in the documentation submitted.
- Where a specific clinical indication is not directly addressed in this guideline, medical necessity determination will be made based on widely accepted standard of care criteria. These criteria are supported by evidence-based or peer-reviewed sources such as medical literature, societal guidelines and state/national recommendations.

SPECT: Single-Photon Emission Computed Tomography (SPECT) is a nuclear medicine imaging technique used to localize data from gamma ray emitting injected radiopharmaceuticals to specific anatomical locations within the patient. The resulting 3D images can be reconstructed in multiple planes much like a CT scan uses XR, SPECT utilizes nuclear scintigraphy. The ability to manipulate the imaging data into distinct multiplanar slices improves the diagnostic capability and spatial resolution while using the same pharmaceutical as with traditional planar bone scan. Radiopharmaceuticals used vary based on the clinical indication. The technique is applied in brain, cardiac, pulmonary, abdominal, endocrine, and musculoskeletal imaging.

SPECT can be used localize a tumor, inflammatory process, or radioactive tracer distribution. Vascular flow and blood pool imaging are included if performed. The 78803 code represents single–day imaging of a single area, such as the head, neck, chest, or pelvis, or a single acquisition on one day.

SPECT/CT: (Single-photon emission computed tomography combined with Computed Tomography) is now available in many places. The CT portion helps correct the attenuation (decrease) of photons from the target as they get absorbed/reflected by the soft tissues before reaching the detector. CT helps with anatomic localization much like the CT of PET/CT.

When SPECT/CT is requested, additional CT approvals are NOT needed/provided (unless approvable for other separate indications per guidelines for that body part). The CT portion of a SPECT/CT is included in the specific CPT (i.e., 78830 – SPECT/CT, single area, single day and 78832 – SPECT/CT, multiple areas).

This guideline includes both to SPECT and SPECT/CT when routine dynamic and planar imaging is, or is projected to be, insufficient for the following indications (select 'ctrl' then 'left click' to jump to section)¹⁻⁶:

- <u>Bone/Joint</u>
- <u>Non-Bone Infection/Inflammation</u>
- <u>Tumor</u>
- <u>Cardiac</u>
- <u>Neck</u>
- <u>Lung</u>
- Brain
- Radionuclide Cisternography (CSF)
- <u>Renal</u>
- <u>Abdomen/Pelvis</u>

Other Indications

Further evaluation of indeterminate findings on prior imaging (unless follow up is otherwise specified within the guideline):



- For initial evaluation of an inconclusive finding on a prior imaging report that requires further clarification
- One follow-up exam of a prior indeterminate MR/CT finding to ensure no suspicious interval change has occurred. (No further surveillance unless specified as highly suspicious or change was found on last follow-up exam.)

BONE/JOINT

MALIGNANCY

Note: For known bone metastases, whole body planar bone scan for staging and restaging is typically sufficient

- Screening evaluation of patients with malignancy presenting with elevated alkaline phosphatase, bone pain, or new pathological fracture
- Staging or Restaging evaluation when recent overlapping whole-body imaging (CT or PET/CT of the neck, chest, abdomen and pelvis) has not been performed, cannot be performed, or is inconclusive in evaluation of bone metastases
- Staging and restaging for radionuclide bone therapy for predominant bone metastases

INFECTION

- Osteomyelitis: a plain x-ray **AND** an MRI of the area have been performed, unless MRI is contraindicated, technically limited or inconclusive^{5, 6}
- Discitis: MRI is contraindicated, technically limited or inconclusive

BONE VIABILITY

• Detection of early avascular necrosis, bone infarct, or bone graft viability when patient has had a plain x-ray; and MRI is contraindicated or inconclusive⁷

TRAUMA

- Extremities: Detection of stress fractures and other occult skeletal trauma when there is persistent pain in the suspected area after negative or inconclusive x-ray and MRI⁸
- Spine:
 - For indications such as spondylolysis or determination of age of fracture after CT/MRI is inconclusive⁹
 - Spondylolysis evaluation in a child, with persistent pain after MRI and conservative treatment, in determining further treatment plan^{10, 11}

INCONCLUSIVE

Inconclusive MRI/CT

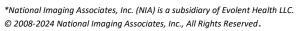



 Identification of a primary etiology (via most reactive/ inflammatory changes) when multiple etiologies are identified by MRI/CT, AND intervention planning is needed (includes primary facet joint target localization)^{9, 12-16}

POSTOPERATIVE

• Evaluation of persistent symptoms in postoperative spine/joints/bones, after X-ray and CT are negative/inconclusive^{9, 17-22}

EXTREMITIES

• For evaluation of unexplained extremity pain when clinical criteria and other imaging (xray, **AND** MRI/ Ultrasound/ CT) evaluation is inconclusive (e.g., differentiating complex regional pain syndrome from other causes of pain)²³⁻²⁶

FOLLOW-UP

• A follow-up study may be needed to help evaluate a patient's progress after treatment, procedure, intervention, or surgery. Documentation requires a medical reason that clearly indicates why additional imaging is needed for the type and area(s) requested.

NOTE: Inconclusive includes the scenario when imaging findings do not explain patient clinical symptoms or lack of treatment efficacy.

BONE SPECT: Due to advances in cross-sectional imaging, the technique currently has limited indications for detecting bone pathology. It is most used in patients who have been found to have an unexpected single area abnormality on a planar (screening) bone scan. It is also used in those who cannot undergo MRI or CT imaging or to clarify the findings on MRI or CT. Although vast majority of bone scan indications have been replaced by MRI or CT over the decades, the recent advent of SPECT has shown comparable or complementary performance versus MRI for some indications as those listed above.^{23, 24, 27, 28} For patients with impaired renal function who cannot receive iodinated or gadolinium-based contrast agents or undergo MRI for other reasons, SPECT imaging can improve the performance of conventional planar nuclear bone imaging.

TRACERS: Nuclear medicine bone imaging is commonly performed with Technetium-99m-MDP (methylene diphosphonate). For indications such as infection or inflammation, Indium-111/ Technetium-99m-HMPAO (hexamethylpropyleneamine oxime) labelled white blood cells, or Gallium-67 (for spine/sternum) can be used. Gallium is typically used for discitis evaluation, and imaging can be carried out to 2-3 days post tracer injection for better target-to-background ratio. Technetium-99m sulfur colloid scan is typically used concordantly for marrow mapping, to distinguish bone marrow from infection site.



Although 18F-labelled sodium fluoride (NaF) PET scanning is highly sensitive for detecting bone lesions, its routine use has not replaced conventional bone scanning due to the latter's "effectiveness, widespread availability, low cost and favorable dosimetry".⁴ If a bone SPECT is not sufficient, specific PET tracers that detect both soft tissue and bone metastases (e.g., F18-FDG, F18- Fluciclovine, Ga68-Dotatate) have replaced largely the need for a separate NaF PET.

CRPS: In the evaluation of complex regional pain syndrome (CRPS), formerly reflex sympathetic dystrophy, three phase bone scintigraphy (flow, blood pool, and delayed images) and MRI imaging sensitivities reported in the medical literature, ranges widely.²⁶ In general, scintigraphy is more specific than MRI. SPECT imaging, however, is not routinely used for this indication.

NON-BONE INFECTION / INFLAMMATION

When primary standard modality of CT / CTA / MRI / Ultrasound are inconclusive, limited, or cannot be done,²⁹ including:

- Fever of Unknown Origin when CT/MR are negative/inconclusive/limited
- Non-bone infection/inflammation when primary standard imaging is negative/ inconclusive, including infections related to
 - Transplant and vascular grafts when ultrasound / CTA are negative/inconclusive/limited^{30, 31}
 - Prosthetic valves when echocardiography AND Coronary CTA are inconclusive³²
 - o Cardiac implantable devices when echocardiography is inconclusive³²

BACKGROUND

Infection-seeking tracers labelled with single-photon-emitting radionuclides include autologous leukocytes [white blood cells (WBC)] labelled with 99mTc-hexamethylpropyleneamine oxime (HMPAO) or 111In-diethylenetriaminepentaaceticacid (DTPA). Imaging is typically completed the same day (for Technetium-Tc labelled agents) or the 2nd day (for Indium-labelled agents). SPECT localizes the infection agent accumulation to the anatomic site more precisely than does planar imaging. The tracer activity is not affected by artifact from implants and devices. They are typically used when other modalities such as CT or MRI have not yielded conclusive results or have not explained clinical status.

For infections related to vascular grafts, nuclear medicine modalities are particularly useful to mapping the extent of the infection (focal uptake) for surgical planning. Primary imaging is first done with ultrasound for extracavitary graft and CTA for intracavitary graft.³⁰

TUMOR

• Iodine imaging for subsequent post thyroidectomy staging of differentiated thyroid cancers, in the setting of³³:



- Post thyroidectomy neck CT/MR showing residual unresectable thyroid tissue/ disease in the neck
- Distant metastases as seen on CT/MR
- Post thyroidectomy unstimulated thyroglobulin > 5-10ng/ml
- Radioactive iodine therapy is being considered for high risk or recurrent tumor
- Post radioiodine treatment (post therapy scan)
- During surveillance, with rising thyroglobulin or stable / rising antithyroglobulin antibodies or abnormal ultrasound neck

Note: Refer to neck for thyroid nodules

- For initial or restaging of Neuroendocrine tumors (typically In111-octreotide and Iodine-123 MIBG), for any part of the body,³⁴
 - When CT/MRI OR PET imaging is not available, cannot be done, has contraindications, or is inconclusive
 - o I-131 MIBG: when I131 MIBG therapy is being considered
 - In111- octreotide: Somatostatin analog therapy is being considered and Ga68 Dotatate PET is not available
- Imaging during / post therapy with therapeutic agents such as 131 lodine, 177Lu-Dotatate, 111In Zevalin, when it can change management
- Lymphoscintigraphy with sentinel node localizations, for preoperative planning in melanoma, breast, head and neck, and gynecological cancers

BACKGROUND

Thyroid cancers are imaged by Iodine-123 or Iodine-131 tracers. Prior to treatment, sometimes a whole body I-123 imaging may be done if it is an aggressive cancer or if there is a suspicion of metastases. Whole body imaging with I-131 is acquired up to 10 days post therapeutic dosage with I-131 for thyroid cancers. Subsequent surveillance is done by monitoring thyroglobulin, thyroglobulin antibodies, and ultrasound neck. If there is concern for recurrence, typically whole body I-123 or I-131 imaging is done. SPECT is then done of the neck and of any other areas that need clarification on planar imaging.

Indium octreotide and Iodine MIBG (meta-iodobenzylguanidine) imaging are used to assess neuroendocrine tumors for somatostatin (SSTR) receptors to enable treatment with somatostatin analogs, such as octreotide acetate (Sandostatin).

177Lu-Dotatate is a treatment for neuroendocrine cancers that have SSTR expression as seen on Gallium-68 PET or Indium-111 pentetreotide/Octreotide imaging. 90Y-ibritumomab tiuxetan (or Zevalin[®]) is used as treatment for refractory non-Hodgkin's lymphoma and may need initial biodistribution assessment with Indium-111 ibritumomab tiuxetan. Therapeutic agents have gamma or bremsstrahlung radiation that can be harnessed to image and evaluate the biodistribution of the therapeutic tracer.



Lymphoscintigraphy with sentinel node mapping is often used in early-stage breast, melanoma, and gynecological cancers immediately prior to surgical resection of primary lesion. This evaluates initial lymph nodes draining the target region. These lymph nodes are resected during surgery to evaluate for possible involvement, in which case the cancer is upstaged.

CARDIAC

See MPI and MUGA guidelines.

NECK (NON-CANCER)

- Parathyroid adenoma: Clinically or laboratory proven hyperparathyroidism AND ultrasound of the neck has been completed. If CT is already done, it should be inconclusive.³⁵
- Thyroid: Abnormal thyroid function tests and planar imaging is inconclusive for the location of a focal thyroid lesion.

BACKGROUND

Parathyroid adenomas are evaluated typically initially by cervical ultrasound. Parathyroid SPECT with Tc99m sestamibi or lodine and sestamibi tracer combo has similar diagnostic performance to 4D-CT with less radiation dose.

Thyroid disorders that are diffuse typically do not need SPECT imaging. However, it may be needed in cases of differentiation of a single cold nodule in the background of multinodular goiter to direct biopsy. Iodine-123 tracer is typically used for these.

LUNG

- Quantification of lung function prior to lung resection/radiation
- Evaluation of congenital cardiac, thoracic, or pulmonary disease, or lung transplants or bronchopleural fistulae³⁶
- Chronic thromboembolic pulmonary hypertension
- Suspected acute pulmonary embolism with comorbidities (such as COPD, left heart failure, pneumonia, tumor) AND chest x-ray has been performed, AND chest CTA cannot be performed or limited
- Calculation of lung shunt fraction prior to hepatic radioembolization

BACKGROUND

Ventilation perfusion scans are typically done for pulmonary embolism (PE) assessment when chest CTA cannot be performed, for young patients, or in pregnancy when they have a normal



chest x-ray (due to lower radiation exposure). SPECT of the ventilation images is markedly limited in the US as the two ventilation tracers used in the US (Tc99m DTPA, Xenon) are not highly amenable to SPECT imaging. This and the overdiagnosis of small insignificant PE on SPECT, like CTA, have enabled planar images to be the preferred method of evaluation of acute PE. However, for the purposes of lung surgery evaluation, congenital heart disease, and chronic pulmonary hypertension, the lung perfusion images have more significance, and these are amenable to SPECT with further increases in sensitivity and specificity.

BRAIN 37

- For preoperative localization of epileptic foci after EEG, Brain MRI and PET are done and insufficient^{38, 39}
- DAT scan⁴⁰⁻⁴²
 - To differentiate essential tremor and drug-induced parkinsonism from parkinsonian syndromes
 - o For early/inconclusive parkinsonian features
 - For dementia: differentiating Dementia with Lewy Bodies (DLB) from other dementia types. If FDG PET was completed for this indication, and was inconclusive.
- To evaluate cerebrovascular reserve in planning appropriate endovascular/vascular intervention or neurovascular surgical approach^{43, 44} can include:
 - o Evaluation for vascular diseases such as Moyamoya
 - Carotid balloon occlusion
 - o Hyperperfusion syndromes
 - Shunting for idiopathic normal pressure hydrocephalus⁴⁵
- Brain perfusion study for evaluation of brain death when CT or MRI already done and planar images are inconclusive⁴⁶
- A follow-up study may be needed to help evaluate a patient's progress after treatment, procedure, intervention, or surgery. Documentation requires a medical reason that clearly indicates why additional imaging is needed for the type and area(s) requested.

BACKGROUND

Injected brain tracers used include 99mTc-bicisate (ECD; ethyl cysteinate dimer), 99mTcexametazime (HMPAO; hexamethylpropylene amine oxime), and 99mTc-pentetate (DTPA; diethylenetriaminepentaacetic acid). I123 Ioflupane is used for DAT scan (Dopamine Transporter Scan). Brain imaging is routinely performed and included with brain SPECT imaging unless it is a done for brain death.. These tracers cross the blood brain barrier where they emit gamma rays that are detected by the imaging system. A 3D image of the brain is created using computerized techniques with the degree of radionuclide activity corresponding to neuronal activity or cerebral blood flow.



Epilepsy: 15–30% of patients with refractory focal epilepsy do not have distinct lesions on MRI. The next investigation for a possible surgically resectable epileptogenic focus includes PET. If this is negative or inconclusive, ictal (during seizure) brain SPECT can be obtained, which can reveal increased uptake at the epileptogenic area.

Stroke/ Trauma/ Presurgical planning: These situations are usually evaluated with brain MRI (or brain CT if there is a contraindication to brain MRI). However, if these results are inconclusive or limited, could not be performed, do not explain the clinical picture, or if additional information is needed for surgeries, Brain SPECT images are obtained, often to evaluate vascular reserve. Brain images are obtained at rest and after vasodilatory acetazolamide injection challenge. These may clarify inconclusive clinical or imaging abnormalities or assess vascular reserve for surgeries. This can also be done with other challenges as well, such as carotid balloon occlusion. In the assessment of transient ischemic disease, reduced perfusion can be seen earlier than changes on conventional imaging and may help plan appropriate therapeutic intervention. In traumatic brain injury (including whiplash, post-concussion syndromes), SPECT studies have shown areas of hypoperfusion without corresponding MRI or CT findings.⁴⁷

Brain Death: This is typically used in the ICU setting, when clinical assessment and electroencephalography are less reliable in diagnosing brain death because of conditions such as severe hypothermia, coma caused by barbiturates, electrolyte or acid–base imbalance, endocrine disturbances, drug intoxication, poisoning, and neuromuscular blockade. Brain death scintigraphy may also be helpful in patients who are being considered as possible organ donors or when family members require documentation of lack of blood flow.

Dementia: Brain SPECT imaging has been largely replaced by brain PET due to better resolution.

DAT scan (Dopamine transporter Imaging): I123 Ioflupane tracer demonstrates the location and concentration of dopamine transporters (DATs) in the synapses of striatal dopaminergic neurons. This is decreased in presynaptic parkinsonian syndromes (Parkinson's disease, multiple system atrophy, and progressive supranuclear palsy) but is not affected in mimicking conditions such as essential tremor, drug-induced parkinsonism or psychogenic parkinsonism. It is also useful in the differentiation of Alzheimer dementia from Dementia with Lewy Bodies. The latter is in the spectrum of parkinsonism but may or may not have clinical symptoms of parkinsonism, such as bradykinesia, rigidity, or tremor at rest.

RADIONUCLIDE CISTERNOGRAPHY (CSF)

- CSF imaging (for evaluation of hydrocephalus, leak, shunt, normal pressure hydrocephalus, spontaneous intracranial hypotension) when⁴⁵
 - Brain/spine or respective site imaging already performed with appropriate CT/ MRI / CT myelography, and deemed to be insufficient; AND
 - o Planar images projected to be insufficient for localization of abnormality

Page **9** of **23** Single Photon Emission Computed Tomography (SPECT)



• A follow-up study may be needed to help evaluate a patient's progress after treatment, procedure, intervention, or surgery. Documentation requires a medical reason that clearly indicates why additional imaging is needed for the type and area(s) requested.

BACKGROUND

Cerebrospinal fluid (CSF) flow studies for the evaluation of obstructive or non-obstructive hydrocephalus of various etiologies or CSF leaks (CSF cisternography) are performed after the intrathecal administration of radionuclide. The radionuclides used for CSF flow studies are Indium-111 DTPA for cisternography and leaks.⁴⁸ Persistence of activity in the lateral ventricles after 24 hours of imaging is diagnostic of normal pressure hydrocephalus. Cine phase contrast MRI is the preferred technique for evaluating CSF flow dynamics and helps determines which patients with NPH will benefit from treatment.^{49, 50}

To evaluate ventriculoperitoneal shunt patency, Tc-99m DTPA radionuclide is injected into the shunt reservoir. Normal shunt patency is confirmed by showing activity along the entire course of the shunt, ultimately spilling into the abdominal cavity.

CSF leaks are more commonly acquired either iatrogenic or post-traumatic⁵¹ than congenital or spontaneous and can occur anywhere along the cranial spinal axis. Scintigraphy for detecting CSF leaks has been superseded by CT and MRI myelographic techniques or thin section skull base CT due to their better spatial resolution.^{51, 52} Diagnosis using scintigraphy requires intrathecal administration of radionuclide followed by imaging typically at 3,6, 24, and 48 hours. Pledgets can be placed in the nasal cavity or auditory canal in the setting of CSF rhinorrhea and otorrhea, respectively. CSF leak path is traced. Initial diagnostic imaging is typically done with high resolution CT, CT/MR cisternography.⁵³⁻⁵⁵

Spontaneous idiopathic hypotension (SIH), also known as craniospinal hypotension, poses a diagnostic challenge due to its protean clinical symptoms, inconsistently demonstrated imaging findings on conventional MRI scanning, and lack of awareness of the diagnosis among clinicians. SIH often presents a variable mix of symptoms, including orthostatic headaches, visual defects or blurred vision, limb paresthesia, transient 3rd cranial nerve palsy, numbness in the face or limbs, cognitive deficits, behavioral changes, neck pain and stiffness, taste alteration, or parkinsonism. In this condition a CSF leak anywhere along the neuraxis is not detected in nearly one-third of patients thought to be due to the slow or intermittent nature of these leaks.⁵⁶ Radionuclide cisternography was found to be more sensitive than CT myelography in a few limited case series.⁵⁷⁻⁵⁹ Imaging at multiple time points up to 48 hours, as well as direct and indirect signs, aid in the detection of intermittent or slow leaks, with lower radiation exposure than CT myelography.⁶⁰ SPECT-CT allows improved anatomical localization and characterization.^{61, 62}

RENAL 63, 64



Complex clinical scenarios involving the following indications wherein cross-sectional imaging and routine dynamic planar imaging alone is, or projected to be, insufficient:

- Evaluation of renal collecting system for trauma, surgery, obstruction in ADULTS, or with signs, symptoms, and laboratory findings supporting the need for such an evaluation in adults; **AND**
 - o CT has been performed and is inconclusive or contraindicated
- For evaluation of renal collecting system for obstruction or vesicoureteral reflux in children and young females:
 - After ultrasound and VCUG (voiding cystourethrography) / VUS (voiding urosonography) are inconclusive or discordant with clinical picture^{63, 65}
- For diagnosis of reno-vascular hypertension with signs, symptoms, laboratory findings, or other imaging supporting the need for such a diagnosis when
 - Duplex ultrasound is inconclusive; AND
 - MRA or CTA cannot be performed or is contraindicated; AND
 - The patient has adequate renal function (GFR >30) mL/min/1.73 m²) to undergo the study⁶³
- Further evaluation of renal perfusion and split function after completion of ultrasound, including in the setting of surgery, trauma, infection, congenital and mass abnormalities⁶³
- Diagnosis of renal transplant complications after ultrasound has been performed^{31, 63}
- Evaluation of renal infections and discrimination of pyelonephritis from cortical scarring⁶³
- A follow-up study may be needed to help evaluate a patient's progress after treatment, procedure, intervention, or surgery. Documentation requires a medical reason that clearly indicates why additional imaging is needed for the type and area(s) requested.

BACKGROUND

Renal scintigraphy remains an important technique for evaluation of the renal circulation, parenchyma, and collecting system. Through the acquisition of serial images over time and graphic depiction of radionuclide activity, information about renal blood flow and function not typically afforded by cross-sectional imaging can be achieved through qualitative and quantitative means. Tailored studies utilizing the administration of diuretic or angiotensin-converting enzyme inhibitors, in conjunction with the radionuclide imaging agent, allow for evaluation of suspected hydronephrosis or renovascular hypertension, respectively. The ability to create 3D multiplanar images with the SPECT technique improves the diagnostic capability over traditional planar imaging.

Tubular secretion agents, such as ^{99m}Tc-MAG3, are used for diuretic renography because tubular tracers are much more efficiently extracted by the kidney than ^{99m}Tc-DTPA (diethylene triamine pentaacetic acid), and washout is therefore easier to evaluate. 99mTc-DTPA is filtered purely by the glomerulus and thus can be used both to image the kidney and to measure



glomerular filtration rate. T- 99m DMSA (Dimercaptosuccinic acid) is especially useful for pyelonephritis and scar evaluations.

OVERVIEW

Diuresis renography can evaluate severity of urinary tract obstruction and can differentiate an obstructed collecting system from a dilated, but non-obstructing, system. It can also provide the differential function in each kidney. Multiple follow-up exams may be needed to detect gradual improvement or worsening.

Captopril Renography is done by imaging before and after administration of acetylcholine esterase inhibitor in patients with high index of suspicion of renovascular hypertension. It is used to identify subgroup in whom hypertension caused by renal artery stenosis could potentially respond to revascularization.⁶³

Renal scintigraphy can be used to screen for postoperative complications in renal allograft dysfunction. These can include infarcts, acute tubular necrosis (ATN), collecting system obstruction, urine leaks, drug-induced nephrotoxicity, and rejection. ATN is differentiated from acute rejection as it usually occurs within the first few days after transplantation whereas acute rejection occurs from one week to months after transplantation. Baseline study may be for future comparison.

Renal scintigraphy can also be used to assess differential function in each kidney and in each segment of the kidney for further treatment implications in cases of surgery, trauma, infection, and congenital and mass abnormalities.

ABDOMEN/PELVIS

- Hepatic radioembolization⁶⁶
 - For evaluation of pulmonary and gastrointestinal shunts or dosimetry calculations prior to procedure (typically utilizing Tc MAA) (78835 – Radiopharmaceutical quantification measurement)
 - Post-procedure imaging in lieu of PET to determine dose effect/dose toxicity (using the Y90 radiation itself)⁶⁷(78835 – Radiopharmaceutical quantification measurement)
- For evaluation of the following:
 - Intermittent/occult gastrointestinal bleeding after initial workup is indeterminate/contraindicated (scopes, CTA)⁶⁸
 - Indeterminate or vascular hepatic lesions or bleed, when CT/MRI are contraindicated/inconclusive^{69, 70}
 - Indeterminate accessory splenic tissue/asplenia when CT/MRI are contraindicated/inconclusive⁷¹



- Liver transplant (and other hepatic surgery/radiation) preoperative and postoperative function and complications when ultrasound/CT/MR are indeterminate or contraindicated⁶⁹
- Localization of:
 - o Suspected ectopic/residual gastric tissue (e.g., Meckel's diverticulum)68
 - Abnormalities in hepatobiliary scintigraphy (e.g., biliary abnormalities/leaks) when ultrasound (in infants) or CT is inconclusive/contraindicated⁶⁹
- Peritoneal imaging for evaluation of complications of shunts, dialysis, or peritoneal integrity, when CT is inconclusive/contraindicated⁶⁸
- A follow-up study may be needed to help evaluate a patient's progress after treatment, procedure, intervention, or surgery. Documentation requires a medical reason that clearly indicates why additional imaging is needed for the type and area(s) requested.

BACKGROUND

Most indications utilize a series of standard planar images over time to determine the progression of the radionuclide through the respective system. However, SPECT improves anatomic localization, increases diagnostic certainty and accuracy, and decreases the need for delayed imaging.

99mTc-labeled autologous red blood cells (99mTc-RBCs) are injected in intermittent gastrointestinal bleeds and imaged intermittently up to 24 hours to localize bleeds. It can detect bleeding rates as low as 0.1 cc/min to 0.5 cc/min (vs CTA-0.3-1ml/min and angiography 0.5-1ml/min). SPECT increases the sensitivity and specificity of bleeding-site localization. It has lower radiation exposure than CTA, particularly relevant in children (e.g., Meckel diverticulum studies).⁷²

Tc99m sulfur colloid (and sometimes Tc99m RBC) ARE used to identify indeterminate vascular hepatic lesions, such as hemangiomas and hemangioendotheliomas. Denatured Tc99m RBC is useful for identifying indeterminate accessory splenic tissue.

Hepatic radioembolization is used for liver-dominant malignancy or metastases that are unresectable. It involves intraarterial injection of yttrium-90 (Y90)-labeled glass or resin microspheres. **A Tc99m MAA nuclear scan (typically requiring SPECT)** is performed before the actual treatment with Y90. MAA, which is similar in size to the Y90 microspheres, mimics the distribution of the Y90 particles and should embolize within the tumor's hepatic arterioles, thus outlining the expected localization of the radiation. The scan is compared to a CTA/MRA to evaluate for any possible shunting of the treatment agent to the lungs or the GI tract. Coils can be placed as needed to minimize any shunting of Y90 to areas other than the desired target.

Post-procedure imaging (within 24 hours) with either SPECT or PET (at the discretion of the treating physicians) is then performed to confirm the final distribution of the Y90 and to calculate the actual radiation dose delivered to the tumor. Utilizing the Bremsstrahlung radiation of the Y90 embolization agent, SPECT can be completed with routine nuclear medicine collimators. However, due to their higher energy level (as compared to routine



*National Imaging Associates, Inc. (NIA) is a subsidiary of Evolent Health LLC. © 2008-2024 National Imaging Associates, Inc., All Rights Reserved. nuclear medicine agents), the Y90 photons scatter and/or pass through the collimator septa and degrade the image quality. Alternatively, PET scanning can be done, again using the Y90 treatment agent itself; but for PET via a minor decay pattern that emits a positron (32 in every one million decays) that is detectable with PET scanners. FDG PET may be needed later (ideally performed >12 weeks after treatment) to access tumor response to this radiation, in accordance with the tumor-specific guidelines for FDG PET restaging so may still require inconclusive conventional imaging, if necessary for the type of cancer being treated.

Peritoneal imaging includes evaluation of patency of peritoneovenous shunts, diaphragmatic perforations, or peritoneal loculations, especially prior to intraperitoneal chemotherapy. This is accomplished by injection of Tc99m MAA into the peritoneal cavity.

SPECT in **hepatobiliary imaging** can help localize abnormalities by distinguishing superimposed bowel activity and clarifying biliary abnormalities and bile leaks. It may obviate the need for delayed imaging and increase diagnostic certainty. Imaging is achieved utilizing the IV administration of Tc99m-labeled iminodiacetic acid, which is excreted by hepatocytes like bile.

Liver transplant complications are best evaluated by ultrasound, CT, and MR; however, limited applications in pediatric patients may exist when radiation doses or sedation considerations exist.



REFERENCES

1. Donohoe KJ, Cohen EJ, Giammarile F, et al. Appropriate Use Criteria for Bone Scintigraphy in Prostate and Breast Cancer: Summary and Excerpts. *J Nucl Med*. Apr 2017;58(4):14n-17n.

2. NCCN Clinical Practice Guidelines in Oncology (NCCN Guidelines(r)) Breast Cancer NCCN Evidence Blocks (tm) Version 4.2022. National Comprehensive Cancer Network. Updated September 19, 2022. Accessed January 29, 2023.

https://www.nccn.org/professionals/physician_gls/pdf/breast_blocks.pdf

3. NCCN Clinical Practice Guidelines in Oncology (NCCN Guidelines(r)) Prostate Cancer NCCN Evidence Blocks (tm) Version 1.2023. National Comprehensive Cancer Network. Updated November 4, 2022. Accessed January 29, 2023.

https://www.nccn.org/professionals/physician_gls/pdf/prostate_blocks.pdf

4. O'Sullivan GJ, Carty FL, Cronin CG. Imaging of bone metastasis: An update. *World J Radiol*. Aug 28 2015;7(8):202-11. doi:10.4329/wjr.v7.i8.202

5. Beaman FD, von Herrmann PF, Kransdorf MJ, et al. ACR Appropriateness Criteria([®]) Suspected Osteomyelitis, Septic Arthritis, or Soft Tissue Infection (Excluding Spine and Diabetic Foot). *J Am Coll Radiol*. May 2017;14(5s):S326-s337. doi:10.1016/j.jacr.2017.02.008

6. Walker EA, Beaman FD, Wessell DE, et al. ACR Appropriateness Criteria[®] Suspected Osteomyelitis of the Foot in Patients With Diabetes Mellitus. *J Am Coll Radiol*. Nov 2019;16(11s):S440-s450. doi:10.1016/j.jacr.2019.05.027

7. Murphey MD, Roberts CC, Bencardino JT, et al. ACR Appropriateness Criteria Osteonecrosis of the Hip. *J Am Coll Radiol*. Feb 2016;13(2):147-55. doi:10.1016/j.jacr.2015.10.033

8. Bencardino JT, Stone TJ, Roberts CC, et al. ACR Appropriateness Criteria([®]) Stress (Fatigue/Insufficiency) Fracture, Including Sacrum, Excluding Other Vertebrae. *J Am Coll Radiol*. May 2017;14(5s):S293-s306. doi:10.1016/j.jacr.2017.02.035

9. American College of Radiology. ACR Appropriateness Criteria[®] Low Back Pain. American College of Radiology (ACR). Updated 2021. Accessed January 29, 2023.

https://acsearch.acr.org/docs/69483/Narrative/

10. Cheung KK, Dhawan RT, Wilson LF, Peirce NS, Rajeswaran G. Pars interarticularis injury in elite athletes - The role of imaging in diagnosis and management. *Eur J Radiol*. Nov 2018;108:28-42. doi:10.1016/j.ejrad.2018.08.029

11. Goetzinger S, Courtney S, Yee K, Welz M, Kalani M, Neal M. Spondylolysis in Young Athletes: An Overview Emphasizing Nonoperative Management. *J Sports Med (Hindawi Publ Corp)*. 2020;2020:9235958. doi:10.1155/2020/9235958

12. Brusko GD, Perez-Roman RJ, Tapamo H, Burks SS, Serafini AN, Wang MY. Preoperative SPECT imaging as a tool for surgical planning in patients with axial neck and back pain. *Neurosurg Focus*. Dec 1 2019;47(6):E19. doi:10.3171/2019.9.Focus19648

13. Cohen SP, Bhaskar A, Bhatia A, et al. Consensus practice guidelines on interventions for lumbar facet joint pain from a multispecialty, international working group. *Reg Anesth Pain Med*. Jun 2020;45(6):424-467. doi:10.1136/rapm-2019-101243



14. Matar HE, Navalkissoor S, Berovic M, et al. Is hybrid imaging (SPECT/CT) a useful adjunct in the management of suspected facet joints arthropathy? *Int Orthop*. May 2013;37(5):865-70. doi:10.1007/s00264-013-1811-y

 Russo VM, Dhawan RT, Baudracco I, Dharmarajah N, Lazzarino AI, Casey AT. Hybrid Bone SPECT/CT Imaging in Evaluation of Chronic Low Back Pain: Correlation with Facet Joint Arthropathy. *World Neurosurg*. Nov 2017;107:732-738. doi:10.1016/j.wneu.2017.08.092
 Tender GC, Davidson C, Shields J, et al. Primary pain generator identification by CT-SPECT in

patients with degenerative spinal disease. *Neurosurg Focus*. Dec 1 2019;47(6):E18. doi:10.3171/2019.9.Focus19608

17. Bäcker HC, Steurer-Dober I, Beck M, et al. Magnetic resonance imaging (MRI) versus single photon emission computed tomography (SPECT/CT) in painful total hip arthroplasty: a comparative multi-institutional analysis. *Br J Radiol*. Jan 2020;93(1105):20190738. doi:10.1259/bjr.20190738

18. Choudhri TF, Mummaneni PV, Dhall SS, et al. Guideline update for the performance of fusion procedures for degenerative disease of the lumbar spine. Part 4: radiographic assessment of fusion status. *J Neurosurg Spine*. Jul 2014;21(1):23-30. doi:10.3171/2014.4.Spine14267

19. Gnanasegaran G, Paycha F, Strobel K, et al. Bone SPECT/CT in Postoperative Spine. *Semin Nucl Med*. Sep 2018;48(5):410-424. doi:10.1053/j.semnuclmed.2018.06.003

20. Post-operative SPECT/CT in Orthopedics. In: Paycha F, Gnanasegaran G, van den Wyngaert T, eds. *Seminars in Nuclear Medicine*. 2018:393-482.

21. Peters MJM, Bastiaenen CHG, Brans BT, Weijers RE, Willems PC. The diagnostic accuracy of imaging modalities to detect pseudarthrosis after spinal fusion-a systematic review and metaanalysis of the literature. *Skeletal Radiol*. Oct 2019;48(10):1499-1510. doi:10.1007/s00256-019-03181-5

22. van der Bruggen W, Hirschmann MT, Strobel K, et al. SPECT/CT in the Postoperative Painful Knee. *Semin Nucl Med*. Sep 2018;48(5):439-453. doi:10.1053/j.semnuclmed.2018.05.003

23. Ha S, Hong SH, Paeng JC, et al. Comparison of SPECT/CT and MRI in diagnosing symptomatic lesions in ankle and foot pain patients: diagnostic performance and relation to lesion type. *PLoS One*. 2015;10(2):e0117583. doi:10.1371/journal.pone.0117583

24. Huellner MW, Bürkert A, Strobel K, et al. Imaging non-specific wrist pain: interobserver agreement and diagnostic accuracy of SPECT/CT, MRI, CT, bone scan and plain radiographs. *PLoS One*. 2013;8(12):e85359. doi:10.1371/journal.pone.0085359

25. Kwon HW, Paeng JC, Nahm FS, et al. Diagnostic performance of three-phase bone scan for complex regional pain syndrome type 1 with optimally modified image criteria. *Nucl Med Mol Imaging*. Dec 2011;45(4):261-7. doi:10.1007/s13139-011-0104-x

26. Shin SH, Kim SJ. Bone scintigraphy in patients with pain. *Korean J Pain*. Jul 2017;30(3):165-175. doi:10.3344/kjp.2017.30.3.165

27. Diederichs G, Hoppe P, Collettini F, et al. Evaluation of bone viability in patients after girdlestone arthroplasty: comparison of bone SPECT/CT and MRI. *Skeletal Radiol*. Sep 2017;46(9):1249-1258. doi:10.1007/s00256-017-2692-8



28. Israel O, Pellet O, Biassoni L, et al. Two decades of SPECT/CT - the coming of age of a technology: An updated review of literature evidence. *Eur J Nucl Med Mol Imaging*. Sep 2019;46(10):1990-2012. doi:10.1007/s00259-019-04404-6

29. Sethi I, Baum YS, Grady EE. Current Status of Molecular Imaging of Infection: A Primer. *AJR Am J Roentgenol*. Aug 2019;213(2):300-308. doi:10.2214/ajr.19.21094

30. Lauri C, Iezzi R, Rossi M, et al. Imaging Modalities for the Diagnosis of Vascular Graft Infections: A Consensus Paper amongst Different Specialists. *J Clin Med*. May 17 2020;9(5)doi:10.3390/jcm9051510

31. Volkan-Salanci B, Erbas B. Imaging in Renal Transplants: An Update. *Semin Nucl Med*. Jul 2021;51(4):364-379. doi:10.1053/j.semnuclmed.2020.12.011

32. Galea N, Bandera F, Lauri C, Autore C, Laghi A, Erba PA. Multimodality Imaging in the Diagnostic Work-Up of Endocarditis and Cardiac Implantable Electronic Device (CIED) Infection. *J Clin Med*. Jul 14 2020;9(7)doi:10.3390/jcm9072237

 NCCN Clinical Practice Guidelines in Oncology (NCCN Guidelines): Thyroid Carcinoma Version 3.2022. National Comprehensive Cancer Network (NCCN). Updated November 1, 2022. Accessed January 29, 2023. https://www.nccn.org/professionals/physician_gls/pdf/thyroid.pdf
 NCCN Clinical Practice Guidelines in Oncology (NCCN Guidelines): Neuroendocrine and Adrenal Tumors Version 1.2022. National Comprehensive Cancer Network (NCCN). Updated May 23, 2022. Accessed October 28, 2022.

https://www.nccn.org/professionals/physician_gls/pdf/neuroendocrine.pdf 35. Itani M, Middleton WD. Parathyroid Imaging. *Radiol Clin North Am*. Nov 2020;58(6):1071-1083. doi:10.1016/j.rcl.2020.07.006

36. American College of Radiology (ACR), Society for Pediatric Radiology (SPR), Society of Thoracic Radiology (STR). ACR-SPR-STR practice parameter for the performance of pulmonary scintigraphy. American College of Radiology. Updated 2018. Accessed January 29, 2022. https://www.acr.org/-/media/ACR/Files/Practice-Parameters/Pulmonary_Scintigraphy.pdf 37. American College of Radiology (ACR), American College of Nuclear Medicine (ACNM), Society of Nuclear Medicine and Molecular Imaging (SNMMI), Society for Pediatric Radiology (SPR). ACR-ACNM-SNMMI-SPR practice parameter for the performance of single-photon emission brain perfusion imaging (including SPECT and SPECT/CT). American College of Radiology. Updated 2021. Accessed January 29, 2023. https://www.acr.org/-/media/ACR/Files/Practice-Parameters/pulmo.

38. Duncan JS, Winston GP, Koepp MJ, Ourselin S. Brain imaging in the assessment for epilepsy surgery. *Lancet Neurol*. Apr 2016;15(4):420-33. doi:10.1016/s1474-4422(15)00383-x

39. von Oertzen TJ. PET and ictal SPECT can be helpful for localizing epileptic foci. *Curr Opin Neurol*. Apr 2018;31(2):184-191. doi:10.1097/wco.00000000000527

40. Buchert R, Buhmann C, Apostolova I, Meyer PT, Gallinat J. Nuclear Imaging in the Diagnosis of Clinically Uncertain Parkinsonian Syndromes. *Dtsch Arztebl Int*. Nov 1 2019;116(44):747-754. doi:10.3238/arztebl.2019.0747

41. Hustad E, Aasly JO. Clinical and Imaging Markers of Prodromal Parkinson's Disease. *Front Neurol.* 2020;11:395. doi:10.3389/fneur.2020.00395



42. Djang DS, Janssen MJ, Bohnen N, et al. SNM practice guideline for dopamine transporter imaging with 123I-ioflupane SPECT 1.0. *J Nucl Med*. Jan 2012;53(1):154-63. doi:10.2967/jnumed.111.100784

43. American College of Radiology. ACR Appropriateness Criteria®Cerebrovascular Disease. American College of Radiology (ACR). Updated 2016. Accessed January 29, 2023. https://acsearch.acr.org/docs/69478/Narrative/

44. American College of Radiology. ACR Appropriateness Criteria®Cerebrovascular Disease-Child. American College of Radiology (ACR). Updated 2019. Accessed January 29, 2023.

https://acsearch.acr.org/docs/3102253/Narrative/

45. Moonis G, Subramaniam RM, Trofimova A, et al. ACR Appropriateness Criteria[®] Dementia. *J Am Coll Radiol*. May 2020;17(5s):S100-s112. doi:10.1016/j.jacr.2020.01.040

46. Donohoe KJ, Agrawal G, Frey KA, et al. SNM practice guideline for brain death scintigraphy 2.0. *J Nucl Med Technol*. Sep 2012;40(3):198-203. doi:10.2967/jnmt.112.105130

47. American College of Radiology. ACR Appropriateness Criteria[®] Head Trauma. American College of Radiology (ACR). Updated 2020. Accessed January 20, 2023.

https://acsearch.acr.org/docs/69481/Narrative/

48. Ma HY, chun k, Milstein D, Freeman L. Clinical Utilities of Radionuclide Dynamic

Cerebrospinal Fluid Studies. J Nucl Med. 2015;56(supplement 3):1893.

49. Damasceno BP. Neuroimaging in normal pressure hydrocephalus. *Dement Neuropsychol*. Oct-Dec 2015;9(4):350-355. doi:10.1590/1980-57642015dn94000350

50. Halperin JJ, Kurlan R, Schwalb JM, Cusimano MD, Gronseth G, Gloss D. Practice guideline: Idiopathic normal pressure hydrocephalus: Response to shunting and predictors of response: Report of the Guideline Development, Dissemination, and Implementation Subcommittee of the American Academy of Neurology. *Neurology*. Dec 8 2015;85(23):2063-71. doi:10.1212/wnl.00000000002193

51. Lloyd KM, DelGaudio JM, Hudgins PA. Imaging of skull base cerebrospinal fluid leaks in adults. *Radiology*. Sep 2008;248(3):725-36. doi:10.1148/radiol.2483070362

52. Epstein NE. A review article on the diagnosis and treatment of cerebrospinal fluid fistulas and dural tears occurring during spinal surgery. *Surg Neurol Int*. 2013;4(Suppl 5):S301-17. doi:10.4103/2152-7806.111427

53. Eljazzar R, Loewenstern J, Dai JB, Shrivastava RK, Iloreta AM, Jr. Detection of Cerebrospinal Fluid Leaks: Is There a Radiologic Standard of Care? A Systematic Review. *World Neurosurg*. Jul 2019;127:307-315. doi:10.1016/j.wneu.2019.01.299

54. Hiremath SB, Gautam AA, Sasindran V, Therakathu J, Benjamin G. Cerebrospinal fluid rhinorrhea and otorrhea: A multimodality imaging approach. *Diagn Interv Imaging*. Jan 2019;100(1):3-15. doi:10.1016/j.diii.2018.05.003

55. Lipschitz N, Hazenfield JM, Breen JT, Samy RN. Laboratory testing and imaging in the evaluation of cranial cerebrospinal fluid leaks and encephaloceles. *Curr Opin Otolaryngol Head Neck Surg*. Oct 2019;27(5):339-343. doi:10.1097/moo.000000000000578

56. Lin JP, Zhang SD, He FF, Liu MJ, Ma XX. The status of diagnosis and treatment to intracranial hypotension, including SIH. *J Headache Pain*. Dec 2017;18(1):4. doi:10.1186/s10194-016-0708-8



57. Hashizume K, Watanabe K, Kawaguchi M, Fujiwara A, Furuya H. Comparison between computed tomography-myelography and radioisotope-cisternography findings in whiplash-associated disorders suspected to be caused by traumatic cerebrospinal fluid leak. *Spine (Phila Pa 1976)*. May 20 2012;37(12):E721-6. doi:10.1097/BRS.0b013e31824ae5d1

58. Wiesemann E, Berding G, Goetz F, Windhagen A. Spontaneous intracranial hypotension: correlation of imaging findings with clinical features. *Eur Neurol*. 2006;56(4):204-10. doi:10.1159/000096487

59. Yoo HM, Kim SJ, Choi CG, et al. Detection of CSF leak in spinal CSF leak syndrome using MR myelography: correlation with radioisotope cisternography. *AJNR Am J Neuroradiol*. Apr 2008;29(4):649-54. doi:10.3174/ajnr.A0920

60. Martineau P, Chakraborty S, Faiz K, Shankar J. Imaging of the Spontaneous Low Cerebrospinal Fluid Pressure Headache: A Review. *Can Assoc Radiol J*. May 2020;71(2):174-185. doi:10.1177/0846537119888395

61. Novotny C, Pötzi C, Asenbaum S, Peloschek P, Suess E, Hoffmann M. SPECT/CT fusion imaging in radionuclide cisternography for localization of liquor leakage sites. *J Neuroimaging*. Jul 2009;19(3):227-34. doi:10.1111/j.1552-6569.2008.00270.x

62. Arai H, Yamamoto Y, Maeda Y, Aga F, Dobashi H, Nishiyama Y. SPET/CT imaging in radionuclide cisternography to detect cerebrospinal fluid leakage in spontaneous intracranial hypotension associated with SLE. *Eur J Nucl Med Mol Imaging*. Jul 2012;39(7):1225-6. doi:10.1007/s00259-012-2099-7

63. American College of Radiology (ACR), Society for Pediatric Radiology (SPR). ACR-SPR practice parameter for the performance of renal scintigraphy. American College of Radiology. Updated 2022. Accessed January 29, 2023. https://www.acr.org/-/media/ACR/Files/Practice-Parameters/RenalScint.pdf?la=en

64. Blaufox MD, De Palma D, Taylor A, et al. The SNMMI and EANM practice guideline for renal scintigraphy in adults. *Eur J Nucl Med Mol Imaging*. Nov 2018;45(12):2218-2228. doi:10.1007/s00259-018-4129-6

65. American College of Radiology (ACR), American College of Nuclear Medicine (ACNM), Society of Nuclear Medicine and Molecular Imaging (SNMMI), Society for Pediatric Radiology (SPR). ACR-ACNM-SNMMI-SPR practice parameter for the performance of radionuclide cystography. American College of Radiology. Updated 2020. Accessed January 14, 2022. https://www.acr.org/-/media/ACR/Files/Practice-Parameters/RadionuclideCystog.pdf?la=en 66. Hong K, Akinwande O, Bodei L, et al. ACR-ABS-ACNM-ASTRO-SIR-SNMMI practice parameter for selective internal radiation therapy or radioembolization for treatment of liver malignancies. *Brachytherapy*. May-Jun 2021;20(3):497-511. doi:10.1016/j.brachy.2021.01.006 67. Kim SP, Cohalan C, Kopek N, Enger SA. A guide to (90)Y radioembolization and its dosimetry. *Phys Med*. Dec 2019;68:132-145. doi:10.1016/j.ejmp.2019.09.236 68. American College of Radiology (ACR), American College of Nuclear Medicine (ACNM), Society of Nuclear Medicine and Molecular Imaging (SNMMI), Society for Pediatric Radiology (SPR). ACR-ACNM-SNMMI-SPR practice parameter for the performance of gastrointestinal tract, hepatic, and splenic scintigraphy. American College of Radiology. Updated 2020. Accessed January 14, 2022. https://www.acr.org/-/media/ACR/Files/Practice-Parameters/GI-Scint.pdf



69. American College of Radiology (ACR), American College of Nuclear Medicine (ACNM), Society of Nuclear Medicine and Molecular Imaging (SNMMI), Society for Pediatric Radiology (SPR). ACR-ACNM-SNMMI-SPR practice parameter for the performance of hepatobiliary scintigraphy. American College of Radiology. Updated 2021. Accessed January 29, 2023. https://www.acr.org/-/media/ACR/Files/Practice-Parameters/Hepato-Scint.pdf

70. American College of Radiology. ACR Appropriateness Criteria[®] Liver Lesion-Initial Characterization. American College of Radiology (ACR). Updated 2020. Accessed January 29, 2023. https://acsearch.acr.org/docs/69472/Narrative/

71. American College of Radiology (ACR), Society for Pediatric Radiology (SPR). ACR-SPR practice parameter for the performance of liver and spleen scintigraphy. American College of Radiology. Updated 2015. Accessed January 29, 2023. https://www.acr.org/-/media/ACR/Files/Practice-Parameters/Liver-SpleenScint.pdf

72. Grady E. Gastrointestinal Bleeding Scintigraphy in the Early 21st Century. *J Nucl Med*. Feb 2016;57(2):252-9. doi:10.2967/jnumed.115.157289



*National Imaging Associates, Inc. (NIA) is a subsidiary of Evolent Health LLC. © 2008-2024 National Imaging Associates, Inc., All Rights Reserved.

POLICY HISTORY BONE/JOINT SPECT/SPECT CT SCAN

Date	Summary
May 2023	 Updated and explained CPT code and removed most mentions of SPECT/CT since CPT codes for SPECT/CT are not managed
April 2022	 Reorganized indications for clarity Within MALIGNANCY Simplified staging or restaging evaluation by removing "for the following" and the sub-bullets for breast cancer, prostate cancer, primary bone cancers, and monitoring of cancers with predominantly bone metastases Clarified staging or restaging evaluation to be performed if other imaging has not been performed, is contraindicated, or is inconclusive in evaluation of bone metastases

NON-BONE INFECTION/ INFLAMMATION SPECT/SPECT CT

Date	Summary	
May 2023	Wording adjustment	
April 2022	No significant changes	

TUMOR SPECT/SPECT CT

Date	Summary	
May 2023	Wording adjustment	
April 2022	 Renamed GL as Single Photon Emission Computed Tomography (SPECT) 	

CARDIAC SPECT/SPECT CT – As addressed in MPI and MUGA guidelines

NECK SPECT/SPECT CT (NON-CANCER)

Date	Summary
May 2023	Wording adjustment
April 2022	No significant changes

LUNG SPECT/SPECT CT

Date	Summary
May 2023	Wording Adjustment
April 2022	No significant changes



*National Imaging Associates, Inc. (NIA) is a subsidiary of Evolent Health LLC. © 2008-2024 National Imaging Associates, Inc., All Rights Reserved.

BRAIN SPECT/SPECT CT

Date	Summary
May 2023	Wording adjustment
April 2022	Removed For patient with history of stroke or trauma with recent
	Bract CT or MRI based on updated ACR Appropriateness Criteria

RADIONUCLIDE CISTERNOGRAPHY (CSF) SPECT/SPECT CT SCAN

Date	Summary	
May 2023	Wording adjustment	
April 2022	No significant changes	

RENAL SPECT/SPECT CT

Date	Summary	
May 2023	Wording adjustment	
April 2022	No significant changes	

ABDOMEN/PELVIS SPECT/ SPECTCT SCAN

Date	Summary
May 2023	Wording adjustment
April 2022	 For Hepatic radioembolization Clarified Tc MAA for evaluation of pulmonary and GI shunts or dosimetry calculations Clarified Y90 for post-procedure imaging in lieu of PET for dose effect/dose toxicity In Background, added further details on Y90 and imaging



Reviewed / Approved by NIA Clinical Guideline Committee

Disclaimer: National Imaging Associates, Inc. (NIA) authorization policies do not constitute medical advice and are not intended to govern or otherwise influence the practice of medicine. These policies are not meant to supplant your normal procedures, evaluation, diagnosis, treatment and/or care plans for your patients. Your professional judgement must be exercised and followed in all respects with regard to the treatment and care of your patients. These policies apply to all Evolent Health LLC subsidiaries including, but not limited to, National Imaging Associates ("NIA"). The policies constitute only the reimbursement and coverage guidelines of NIA. Coverage for services varies for individual members in accordance with the terms and conditions of applicable Certificates of Coverage, Summary Plan Descriptions, or contracts with governing regulatory agencies. NIA reserves the right to review and update the guidelines at its sole discretion. Notice of such changes, if necessary, shall be provided in accordance with the terms and conditions of provider agreements and any applicable laws or regulations.



*National Imaging Associates, Inc. (NIA) is a subsidiary of Evolent Health LLC. © 2008-2024 National Imaging Associates, Inc., All Rights Reserved.



*National Imaging Associates, Inc.		
Clinical guidelines	Original Date: September 1997	
PET SCANS		
includes		
• PET		
PET with CT Attenuation		
• PET/CT		
78811 - Limited area e.g. Chest, head/neck	Last Revised Date: May 2023	
78812 - Skull base to mid thigh		
78813 - Whole Body 78814 - With CT attenuation		
(Limited area e.g. Chest,		
head/neck)		
78815 - With CT attenuation (Skull base to mid thigh)		
78816 - With CT attenuation (Whole Body)		
Guideline Number: NIA_CG_070-1	Implementation Date: January 2024	

GENERAL INFORMATION

- It is an expectation that all patients receive care/services from a licensed clinician. All appropriate supporting documentation, including recent pertinent office visit notes, laboratory data, and results of any special testing must be provided. If applicable: All prior relevant imaging results and the reason that alternative imaging cannot be performed must be included in the documentation submitted.
- Where a specific clinical indication is not directly addressed in this guideline, medical necessity determination will be made based on widely accepted standard of care criteria. These criteria are supported by evidence-based or peer-reviewed sources such as medical literature, societal guidelines and state/national recommendations.

GENERAL NOTES:

ADULT AND PEDIATRIC MALIGNANCIES¹: ONCOLOGICAL PET IS INDICATED FOR BIOPSY-PROVEN CANCER **OR** STRONGLY SUSPECTED CANCER BASED ON OTHER DIAGNOSTIC TESTING. The appropriateness of an ordered PET/CT study is dependent on which radiopharmaceutical will be used for the PET/CT.

INDICATIONS FOR FDG PET:

See Legislative Requirements for specific mandates for the State of Washington

*National Imaging Associates, Inc. (NIA) is a subsidiary of Evolent Health LLC. © 1997-2024 National Imaging Associates, Inc., All Rights Reserved The following list applies to biopsy-proven cancers **AND** lung nodules with no known history of malignancy. This is **NOT a comprehensive list. Additional indications for PET are found in the tables following this list.** The definitions regarding initial staging and restaging (including time interval following treatment**) apply.

- Solid lung nodule > 8 mm and no prior PET Indicated
- Mixed lung nodule* with solid component > 6 mm and no prior PET Indicated
- Basal cell carcinoma of the skin Not indicated for initial staging or restaging
- Castleman's Disease Indicated for initial staging and restaging
- Cervical Cancer (stage IB1 or higher) Indicated for initial staging and restaging**
- Chondrosarcoma Not indicated for initial staging or restaging
- Ewing's Sarcoma* Indicated for staging (all ages) and restaging age < 30
- Head and Neck Cancer Indicated for initial staging and restaging**
- Non-Small Cell Lung Cancer Indicated for initial staging and restaging
- Lymphoma (Hodgkin's and non-Hodgkins) Indicated for initial staging and restaging
- Melanoma* cutaneous (stage III, IV) indicated for initial staging and restaging
- Merkel Cell Indicated for initial staging and restaging
- Osteosarcoma* Indicated for initial staging (all ages) and restaging age < 30
- Peritoneal Mesothelioma Indicated for initial staging and restaging
- Post Transplant Lymphoproliferative Disorder (PTLD) indicated for initial staging and restaging
- Renal **Not indicated** for initial staging or restaging
- Rhabdomyosarcoma (RMS) Indicated for initial staging and restaging
- Small bowel carcinoma* Not indicated for initial staging
- Soft Tissue Sarcoma* (other than RMS) Indicated for initial staging (age < 30) and restaging (age < 30)
- Testicular Cancer Seminoma* Not indicated for initial staging
- Testicular Cancer Non-Seminoma Not indicated for initial staging or restaging
- Thymoma/Thymic Cancer Indicated for initial staging and restaging

*See additional indications in table below

**If radiation or chemoradiation were given, 12 weeks must have elapsed since last radiation treatment. See table below for additional indications if < 12 weeks.

INDICATIONS FOR SPECIAL TRACER PET:

The following list applies to for biopsy-proven cancers for which a non-FDG tracer (special tracer) is indicated in the specific clinical scenarios described. **This is NOT a comprehensive list. Additional indications for non-FDG PET are found in the tables following this list.** The definitions regarding initial staging and restaging (including time interval following



treatment**) apply. Diagnosis needs to be confirmed by biopsy and tracer planned clearly indicated.

- Prostate Cancer* PSMA PET Indicated for initial staging ONLY of non-metastatic² Gleason 8, 9, 10 disease (or grade group 3, 4 or 5 disease)
- Carcinoid, Well-differentiated Neuroendocrine tumors, pheochromocytoma and paraganglioma* – SSTR PET (such as Ga68-Dotatate, Ga68-Dotattoc and Cu64-Dotatate) Indicated for initial staging ONLY

FDG-PET/CT (fluorodeoxyglucose-positron emission tomography)

LUNG NODULE³ seen on LDCT or CT+ contrast (without known malignancy)

- Solid Component of Dominant Nodule (either solitary or clearly dominant) ≥ 8mm OR
- Part solid/mixed nodules with the solid component 6 mm or larger OR
- Mixed nodule (i.e., ground glass and solid nodule) with solid component of the nodule ≥ 4mm on LDCT when there has been
 - Interval growth of the solid component of at least 1.5mm on subsequent LDCT scans

OR

 O Interval development of a new mixed nodule on subsequent LDCT with the solid nodule component ≥ 4mm

FDG PET

ONCOLOGICAL INDICATIONS FOR FDG PET (SEE SPECIAL TRACERS SECTIONS FOR INDICATIONS OTHER TRACERS)

CANCER TYPE	INITIAL STAGING	RESTAGING
ADRENAL⁴ (other than pheochromocytoma/ paraganglioma)	Indicated when conventional imaging (see Background) and biochemical evaluation are highly suggestive of adrenocortical carcinoma	with prior indeterminate imaging
AIDS-related KAPOSI SARCOMA ⁵	If concerns for coexisting KSHV associated inflammatory cytokine syndrome (KICS), MCD, or KSHV+ lymphoma	Not Indicated
ACUTE LYMPHOBLASTIC LEUKEMIA (ALL) ⁶	lymphomatous extramedullary disease	lymphomatous extramedullary disease
	CANCER TYPE ADRENAL ⁴ (other than pheochromocytoma/ paraganglioma) AIDS-related KAPOSI SARCOMA ⁵ ACUTE LYMPHOBLASTIC	CANCER TYPEINITIAL STAGINGADRENAL4 (other than pheochromocytoma/ paraganglioma)Indicated when conventional imaging (see Background) and biochemical evaluation are highly suggestive of adrenocortical carcinomaAIDS-related KAPOSI SARCOMA5If concerns for coexisting KSHV associated inflammatory cytokine syndrome (KICS), MCD, or KSHV+ lymphomaACUTE LYMPHOBLASTIClymphomatous extramedullary



(SEE SPECIAL TRACERS SECTIONS FOR INDICATIONS OTHER TRACERS)		
CANCER TYPE	INITIAL STAGING	RESTAGING
ACUTE MYELOGENOUS LEUKEMIA (AML) ^{7, 8}	If suspected extramedullary involvement	If suspected/known extramedullary involvement
ANAL ⁹	with prior indeterminate imaging (see Background). (can consider PET/MR ^{‡‡})	with prior indeterminate imaging
BASAL CELL ¹⁰ (BCC of the skin)	Not Indicated	Not Indicated
BILIARY TRACT CANCER ¹¹ (Cholangiocarcinoma, Gall Bladder Cancer)	With prior indeterminate imaging	With prior indeterminate imaging
BLADDER ¹²	With indeterminate imaging and muscle invasive disease only when the indeterminate finding is outside of the urinary tract	With indeterminate imaging and suspected metastatic disease or recurrence outside of the urinary tract
BONE CANCER ¹³		
Chondrosarcoma	Not indicated	Not indicated
Chordoma	With prior indeterminate imaging	With prior indeterminate imaging
• Ewing Sarcoma and Osteosarcoma	Indicated (all ages) ¹³ ; PET can be approved in conjunction with MR of primary site	Age < 30: Indicated Age > 30: Indicated for known or suspected metastatic disease based clinical or imaging findings or when PET was used for initial staging PET can be approved in conjunction with MR of primary

ONCOLOGICAL INDICATIONS FOR FDG PET SEE SPECIAL TRACERS SECTIONS FOR INDICATIONS OTHER TRACERS)

site (all ages)

(SEE SPECIAL TRACERS SECTIONS FOR INDICATIONS OTHER TRACERS)				
CANCER TYPE	INITIAL STAGING	RESTAGING		
BREAST ¹⁴				
*See special tracer section	with prior indeterminate	with prior indeterminate		
below for FES PET*	imaging	imaging		
CERVICAL ¹⁵	Indicated for stage IB1 and above (can consider PET/MR ^{‡‡})	Indicated		
COLORECTAL ^{16, 17}	with prior indeterminate imaging OR potentially surgically curable metastatic disease OR when considered for image- guided liver-directed therapies	with prior indeterminate imaging (including discordance between tumor markers (CEA) and imaging) OR potentially surgically curable metastatic disease OR when considered for image- guided liver-directed therapies		
ENDOMETRIAL ¹⁸	with prior indeterminate imaging	with prior indeterminate imaging		
ESOPHOGEAL and ESOPHAGOGASTRIC JUNCTION (EGJ) ¹⁹ (includes EGJ tumors with epicenter < 2 cm into stomach)	Indicated if no evidence of metastatic disease	Indicated following preoperative chemoradiation or definitive chemoradiation; OR with prior indeterminate imaging		
FALLOPIAN TUBE CANCER	with prior indeterminate imaging	with prior indeterminate imaging		
GASTRIC²⁰ (includes EGJ tumors with epicenter >2 cm into stomach)	with prior indeterminate imaging AND no evidence of metastatic disease	with prior indeterminate imaging		

ONCOLOGICAL INDICATIONS FOR FDG PET (SEE SPECIAL TRACERS SECTIONS FOR INDICATIONS OTHER TRACERS)



ONCOLOGICAL INDICATIONS FOR FDG PET (SEE SPECIAL TRACERS SECTIONS FOR INDICATIONS OTHER TRACERS)		
CANCER TYPE	INITIAL STAGING	RESTAGING
GESTATIONAL TROPHOBLASTIC CANCER ²¹	with prior indeterminate imaging	with prior indeterminate imaging or at completion of chemotherapy when hCG is not a reliable marker
GIST ²²	with prior indeterminate imaging	with prior indeterminate imaging
HEAD and NECK ²³ (including mucosal melanoma of	Indicated	Indicated
the head and neck)	Additionally, Face/Neck MRI (or CT) may be indicated concurrently with PET if needed for surgical planning	Additionally, Face/Neck MRI (or CT) may be indicated concurrently with PET 3-4 months after end of treatment in patients with locoregionally advanced disease or with altered anatomy If final PET/CT is equivocal or borderline for residual disease, a repeat PET/CT at ≥ 6 weeks may help identify those that can be safely observed without additional surgery
HEPATOCELLULAR ²⁴	with prior indeterminate imaging	with prior indeterminate imaging
LEUKEMIA (refer to specific types listed in table when possible)	If there is lymph node involvement (lymphomatous features), soft tissue and/or extramedullary involvement (myeloid sarcoma) and/or if	If there is lymph node involvement (lymphomatous features), soft tissue and/or extramedullary involvement (myeloid sarcoma) and/or if



ONCOLOGICAL INDICATIONS FOR FDG PEI (SEE SPECIAL TRACERS SECTIONS FOR INDICATIONS OTHER TRACERS)		
CANCER TYPE	INITIAL STAGING	RESTAGING
	forms "chloromas" (leukemia tumor balls)	forms "chloromas" (leukemia tumor balls)
LUNG Non-Small Cell²⁵ 	Indicated	Indicated
• Limited stage small cell ²⁵	Indicated	Indicated prior to radiation or with indeterminate imaging
• Extensive stage small cell	Not indicated unless conventional imaging is unable to conclusively classify the stage as extensive (see Background)	Not indicated unless consolidative thoracic radiation is planned (see Background)
LYMPHOCYTIC LEUKEMIA • Chronic (CLL) and Small (SLL) ²⁶	For suspected high-grade transformation or to guide biopsy with prior indeterminate imaging	with accelerated CLL or to guide biopsy with prior indeterminate imaging (includes negative CT with rising tumor markers or if conventional imaging documents mets, IF clearly considering resection)
LYMPHOMA (Non-Hodgkins and Hodgkins) ²⁷⁻³²	Indicated (can consider PET/MR ^{‡‡})	Indicated (can consider PET/MR ^{‡‡})
MELANOMA • Cutaneous ³³	stage III, IV indicated; indicated for dermal melanomas that lack epidermal involvement	Indicated for stage III, IV disease OR for workup of local satellite/in-transit and/or nodal recurrences (see Background)
• Uveal ³⁴	Not indicated	With prior indeterminate imaging



ONCOLOGICAL INDICATIONS FOR FDG PET (SEE SPECIAL TRACERS SECTIONS FOR INDICATIONS OTHER TRACERS)		-
CANCER TYPE	INITIAL STAGING	RESTAGING
MERKEL CELL ³⁵	Indicated	Indicated
MESOTHELIOMA (malignant) • Pleural ³⁶	Indicated for stage I-IIIA when the patient is a potential	Indicated only prior to surgery
	surgical candidate (see Background)	for stage I-IIIA
• Peritoneal ³⁷	Indicated	Indicated
MULTIPLE MYELOMA ³⁸		
 Smoldering myeloma (asymptomatic) 	Indicated	Indicated annually or possibly more frequently as clinically indicated (labs and/or symptoms to suggest progression)
Active myeloma	Indicated	Indicated
Plasmacytoma	Indicated	Indicated
NEUROBLASTOMA	Indicated when MIBG is negative, indeterminate, or there are discordant findings between MIBG and pathology	Indicated when FDG PET was used for initial staging or if MIBG has become indeterminate or discordant
 NEUROENDOCRINE TUMORS:³⁹ Poorly differentiated 	with prior indeterminate imaging (see Background)	with prior indeterminate imaging (see Background)
 Well-differentiated grade 3 with high Ki-67 (≥ 55%) 	Indicated after prior negative or indeterminate SSTR (dotatate) PET (see Background)	Indicated after prior negative o indeterminate SSTR (dotatate) PET (see Background)



(SEE SPECIAL TRACERS SECTIONS FOR INDICATIONS OTHER TRACERS)		
CANCER TYPE	INITIAL STAGING	RESTAGING
OVARIAN ⁴⁰	with prior indeterminate imaging	with prior indeterminate imaging (including discordance between tumor markers (CA- 125) and imaging)
OCCULT PRIMARY ⁴¹	with prior indeterminate imaging (see Background)	with prior indeterminate imaging (see Background)
PANCREATIC	 With prior indeterminate imaging OR with any of the following high-risk features: borderline resectable disease markedly elevated CA19-9 >180 U/ml large primary tumor/lymph nodes very symptomatic (jaundice, symptomatic gastric outlet obstruction, venous thromboembolism, extreme pain and excessive weight loss) 	When PET was used for initial staging and need to assess response to treatment in order to determine if now a surgical candidate
PENILE ⁴²	with prior indeterminate imaging	with prior indeterminate imaging
PERITONEAL CANCER ⁴⁰ (PRIMARY)	with prior indeterminate imaging	with prior indeterminate imaging
POST TRANSPLANT LYMPHOPROLIFERATIVE DISORDER (PTLD)	Indicated when the diagnosis is made OR if suspected based on abnormal PE, abnormal imaging	Indicated

ONCOLOGICAL INDICATIONS FOR FDG PET SEE SPECIAL TRACERS SECTIONS FOR INDICATIONS OTHER TRACERS



•		S OTHER TRACERS)
CANCER TYPE	INITIAL STAGING or abnormal labs (i.e., significantly elevated or rising viral titers)	RESTAGING
PROSTATE (FDG PET only) (see Prostate Special Tracer section)	Not Indicated	Not Indicated
RENAL ⁴³	Not indicated	Not indicated
SKIN SQUAMOUS CELL ⁴⁴	Indicated for biopsy proven ≥N1 or ≥M1 disease (lymph node or metastatic site has been biopsied and shows disease spread)	Indicated for biopsy proven ≥N or ≥M1 disease (lymph node o metastatic site has been biopsied and shows disease spread)
SMALL BOWEL CARCINOMA ⁴⁵	Not indicated	with prior indeterminate imaging
SOFT TISSUE SARCOMA ⁴⁶		
Rhabdomyosarcoma	Indicated	Indicated
All other soft tissue sarcomas	For patients <30 years old: Indicated	For patients < 30 yrs old: Indicated
	For patients >30 years old: with prior indeterminate imaging	For patients <30 yrs old: with prior indeterminate imaging
TESTICULAR ⁴⁷		
Seminoma	Not Indicated	with prior indeterminate imaging OR residual mass >3cr with normal AFP and beta-hcG and 6 weeks post chemothera



ONCOLOGICAL INDICATIONS FOR FDG PET (SEE SPECIAL TRACERS SECTIONS FOR INDICATIONS OTHER TRACERS)		
CANCER TYPE	INITIAL STAGING	RESTAGING
		(If this final PET/CT is equivocal or borderline for residual disease, an additional repeat PET/CT > 6 weeks later may help
		identify those that can be safely observed without additional surgery)
Non-Seminoma	Not Indicated	Not Indicated
THYMOMA/THYMIC CANCER ⁴⁸	Indicated	Indicated
THYROID ⁴⁹ • Papillary, Follicular, Oncocytic (formerly Hurthle Cell)	Not Indicated	with prior indeterminate imaging (including discordance between tumor markers (Tg, anti-Tg Ab) and imaging; see Background)
Anaplastic	Indicated	Indicated
• Medullary	Not Indicated (see SSTR indications below)	With prior indeterminate imaging (including discordance between tumor markers (calcitonin, CEA) and imaging; see Background)
UTERINE (Endometrial Carcinoma and Uterine Sarcoma) ⁵⁰	with prior indeterminate imaging	with prior indeterminate imaging
VULVAR ⁵¹	Indicated if ≥ T2 (extension beyond vulva/perineum) OR	Indicated

ONICOLOGICAL INDICATIONS FOR EDG DET

*National Imaging Associates, Inc. (NIA) is a subsidiary of Evolent Health LLC. @ 1997-2024 National Imaging Associates, Inc., All Rights Reserved



ONCOLOGICAL INDICATIONS FOR FDG PET (SEE SPECIAL TRACERS SECTIONS FOR INDICATIONS OTHER TRACERS)

CANCER TYPE

INITIAL STAGING

RESTAGING

with prior indeterminate imaging

MISCELLANEOUS INDICATIONS FOR FDG PET (excluding brain and cardiac PET which have separate Guidelines)

ТҮРЕ	INITIAL STAGING	RESTAGING
CASTLEMAN'S DISEASE	Indicated	Indicated
HISTIOCYTIC NEOPLASMS ⁵² : • Langerhan's	Indicated	Indicated if on active treatment for multiple bone disease, high risk bone disease or multisystem involvement
Erdheim Chester	Indicated	Indicated if on active treatment
Rosai-Dorfman	Indicated	Indicated if on active treatment

+ SARCOIDOSIS

- **ONLY** if conventional testing (CXR, CT and inflammatory serology) remain indeterminate for known sarcoid to determine:
 - if treatment might be helpful
 - o extent of disease, if it will potentially change management
 - response to treatment
- **OR** if strongly supected sarcoid to determine most suitable site to biopsy

+ VASCULITIS

• In limited circumstances, with known vasculitis, AFTER conventional imaging (MRA/CTA/MR/CT) has clearly been shown to be insufficient to determine treatment

+ NEUROFIBROMATOSIS TYPE 1⁵³⁻⁵⁶

- When there is a concern for transformation of a neurofibroma to a Malignant Peripheral Nerve Sheath Tumor (MPNST) based on a change in imaging (such as rapid growth or change in texture on exam or imaging) and/or symptoms (new or worsening pain in the location of a known neurofibroma), then a single FDG-PET is indicated (see Background).
- Restaging of a known MPNST with PET requires indeterminate imaging prior to PET approval.

Page **12** of **31** PET Scans (PET, PET with CT Attenuation, PET/CT)



Adjudications should occur on a case-by-case basis

YTTRIUM-90 (Y90)

Y90 PET SCAN: Indicated when performed immediately after treatment of liver malignancy (primary or metastatic). The Y90 treatment is also the tracer for this and PET is performed within 24 hours of treatment (while Y90 is still detectible) to confirm the final distribution of the Y90. PET.

NON FDG PET TRACERS

Somatostatin Receptor (SSTR) PET FOR NET (Neuroendocrine Tumors) (GA68-DOTATATE, GA68-DOTATOC and CU64-DOTATATE)

CANCER TYPE	INITIAL STAGING	RESTAGING
CARCINOID,NEUROENDOCRINE TUMORS (NET) ⁵⁷ OF THE GI TRACT, PANCREAS, LUNG, THYMUS AND UNKNOWN PRIMARY, PHEOCHROMOCYTOMA, PARAGANGLIOMA	Indicated (PET/MR ^{‡‡} can be considered)	Indicated when there is progression or recurrence is known or suspected (based on labs and/or conventional imaging) and SSTR directed therapy is being considered (see Background) (PET/MR ^{‡‡} can be considered)
MEDULLARY THYROID	with prior indeterminate imaging	with prior indeterminate imaging (including discordance between tumor markers (calcitonin, CEA) and imaging; see Background)

	FES (fluoroestradiol F 18 (Cerianna [®])) PET		
CANCER TYPE	INITIAL STAGING	RESTAGING	
BREAST CANCER	Not Indicated	Indicated for biopsy proven recurrent or metastatic Estrogen Receptor Positive (ER- positive) disease when receptor status of sites of disease will	



Somatostatin Receptor (SSTR) PET FOR NET (Neuroendocrine Tumors) (GA68-DOTATATE, GA68-DOTATOC and CU64-DOTATATE)

RESTAGING

(see Background)

result in a change treatment

INITIAL STAGING

PSMA TRACERS (such as F18 piflufolastat (Pylarify®), GA 68 PSMA-11, GA 68			
gozetotide (Locametz [®]), and GA 68 gozetotide (Illuccix [®]))			
	For PROSTATE CANCER ^{2, 58}		
CANCER	INITIAL STAGING	RESTAGING	
PROSTATE CANCER	PSMA PET is indicated for initial	PSMA PET is indicated in the	
	staging of non-metastatic ² very	following situations (see	
TRACERS:	high risk, high risk and	Background):	
Initial staging: PSMA is the	unfavorable intermediate risk	Post-radical prostatatectomy:	
ONLY tracer potentially	prostate cancer (see	 For PSA persistence: 	
approvable for initial staging	Background)	detectable PSA (0.1 ng/mL	
	(can consider PET/MR ^{‡‡})	or greater) at 3 months	
Restaging: PSMA is the		post-operatively (only one	
preferred tracer, see	Pelvic MRI may be indicated	level required)	
Background for other tracers	concurrently if needed for	 For rising PSA on two or 	
such as Axumin [®] and 11-	surgical planning	more occasions OR a rise	
Choline ⁵⁸ .		to > 0.1 ng/mL if was	
		previously undetectable	
		For known metastatic disease	
		with progression on treatment	
		and either:	
		Rising PSA (on two	
		consecutive levels)	
		 Disease progression on 	
		imaging (i.e. bone scan)	

LEGISLATIVE REQUIREMENTS

CANCER TYPE

Page **14** of **31** PET Scans (PET, PET with CT Attenuation, PET/CT)



A single restaging PSMA PET 12 weeks after treatment with

radioligand therapy (Lu-177/Pluvicto) is indicated

- Washington
 - Washington State Health Care Authority Health Technology Assessment 20181116B Positron Emission Tomography (PET) scans for lymphoma⁵⁹
 - PET scans (i.e., PET with computed tomography or PET/CT) for lymphoma is a covered benefit with conditions.
 - An initial staging scan is covered followed by up to three (3) scans per active occurrence of lymphoma:
 - When used to assess a response to chemotherapy, scans should not be done any sooner than three (3) weeks after completion of any chemotherapy cycle, except for advanced stage Hodgkin's lymphoma, after four (4) cycles of ABVD chemotherapy.
 - When used to assess response to radiation therapy, scans should not be done any sooner than eight (8) weeks after completion of radiation or combined chemotherapy and radiation therapy.
 - Relapse: Covered when relapse is suspected in the presence of clinical symptoms or other imaging findings suggestive of recurrence
 - Surveillance: Not covered

Washington State Health Care Authority oversees the Apple Health (Medicaid) program and the Public Employees Benefits Board (PEBB) Program⁶⁰

BACKGROUND

USEFUL DEFINITIONS: The cancer specific details for adjudication still apply.

- **INITIAL STAGING** refers to imaging that is performed AFTER the diagnosis of cancer is made, and generally before any treatment.
- **RESTAGING** includes scans that are either needed **during active treatment (subsequent treatment strategy)** to determine response to treatment/monitor treatment, a single **end of treatment** study done within 6 months of completion of treatment, or when there is clinical **concern for recurrence** (i.e., new imaging, new signs, rising labs/tumor markers or symptoms relative to type of cancer and entire clinical picture) (recurrence is not required to be biopsy proven)
- ACTIVE TREATMENT includes chemotherapy, immunotherapy, radiation, as well as patients on "maintenance therapy" who have known, or existing, metastatic disease being held in check by this treatment. Allogenic bone marrow transplant and CART T-cell therapy should be considered 'active' treatment for at least 6 months after infusion/transplant and as such can be approved at 30 days, 100 days, and 6 months after the most recent infusion.
- SUBSEQUENT TREATMENT STRATEGY:

- For restaging or monitoring response during active treatment (including immunotherapy), and/or a single evaluation after completion/cessation of therapy. The interval should **ideally**[‡] be 6-12 weeks after surgery, and 12 weeks after radiation (to avoid false positive findings that can be caused by treatment changes or healing).
 - *NOTE: a valid clinical reason explaining why the interval needs to be shorter than ideal must be present
- PET/CT can be performed 1 3 weeks after neoadjuvant chemotherapy or neoadjuvant chemoradiation if done for presurgical planning to evaluate for distant metastatic disease or to evaluate known metastatic disease located in areas separate from the site(s) being radiated.
- When an end of treatment PET scan performed at an appropriate posttreatment interval (see above) shows indeterminate findings, one additional repeat PET in 3 months is indicated.
- **INDETERMINATE IMAGING:** When indeterminate imaging is required prior to PET, this typically means conventional imaging (CT, MRI, OR Nuclear Medicine Scan (i.e. bone scan)) shows a finding that is indeterminate **AND** clarification of that finding with PET will potentially change management. When PET is not indicated for a cancer type in the guideline (i.e. literature does not support the use of PET), PET is **not indicated** even if indeterminate imaging is provided. The information provided should clearly explain why conventional imaging is insufficient to determine treatment or management and includes situations such as the following:
 - New or residual masses described as indeterminate on conventional imaging
 - **Biopsy guidance:** To determine the best location to biopsy either within a tumor that has necrosis on imaging **OR** to determine the best location to biopsy when there are findings on standard imaging that would require a significantly invasive procedure (such as laparoscopic or open surgical procedures) **AND** malignancy is highly suspected based on imaging.
- When previous conventional imaging has been shown to be negative, yet a concurrent PET scan was positive (i.e. conventional imaging was falsely negative/ missed lesions seen on PET), we do not require repeat conventional imaging prior to every subsequent PET (because conventional imaging was already shown to be insufficient). Appropriate interval criteria should still be met.
- **SURVEILLANCE PET** is generally **not approvable**. Surveillance means no active treatment, no current suspicion of recurrence and occurs 6 months or more after completion of treatment. Generally, this would be accepted only when ordered by the treating oncologist or clearly at their recommendation (not as routine follow-up ordered by PCP). **Possible exceptions for the following indications only:**



- Ewing's Sarcoma and Osteosarcoma in patients specified as high risk: every 3 months for 2 years, then every 4 months up to year 3 post completion of treatment.
- Small Cell Neuroendocrine Cervical every 3-6 months for the first 2 years post completion of treatment
- Diffuse Large B Cell Lymphoma when disease was only seen previously on PET: every 6 months for 2 years, then one at 12 months up to year 3 post completion of treatment.
- Gestational trophoblastic disease when hCG is not a reliable marker every 6-12 months for up to 3 years post completion of treatment
- Histiocytic neoplasms every 3-6 months for the first 2 years post completion of treatment
- Melanoma (stage 2b-4) specified as high risk every 3-12 months for 2 years, then every 6-12 months, up to 5 years after initial diagnosis^{33, 61}
- Solitary plasmacytoma (up to 3 yrs after the diagnosis of plasmacytoma)^{62, 63}

PET with CONTRAINDICATIONS to contrasted CT AND MRI:

When PET is requested for restaging due to the inability to image with contrasted conventional imaging, indeterminate non-contrasted studies must be provided prior to consideration of PET. The inability to image with contrasted conventional imaging includes contraindications to both CT (such as chronic renal failure with GFR < 30 **OR** significant iodinated contrast allergy) **AND** to MRI (such as gadolinium allergy, implanted device that is not MRI compatible, or GFR <40). When requested for surveillance due to the above reasons, PET can be considered during the time that the highest risk of recurrence for that cancer (typically the first two years after completion of treatment).

^{#*}**PET/MR**: When PET/MR can be considered per the guideline, if the criteria are met for PET for that cancer and the plan is to do a PET/MR rather than a PET/CT, the PET scan can be approved. In the same way a separate approval for total body CT is not needed when a PET/CT is requested, a separate approval for the total body MR is not typically needed. However, until a PET/MR CPT code is implemented, unlisted MR in addition to PET can be considered on a case-to-case basis.

PET IN COMBINATION WITH DEDICATED SITE SPECIFIC MR (OR CT): Distinct from PET/MR, when PET is needed in addition to a dedicated site specific MRI (or CT), two authorizations may be issued: one for the PET scan and one for the site specific MRI (or CT). Clear indications for both must be provided.

STAGING: Staging for cancer is cancer-specific and is typically based on the TNM system of staging. T stage refers to the extent of the main (primary) tumor. N stage refers to the extent of



spread to lymph nodes. M stage refers to whether or not the cancer has metastasized to other parts of the body. Clinical stage (such as cT2b) is determined by physical exam, imaging and possibly biopsy. Pathologic stage (such as pT2b) is determined after the tumor has been resected. Certain cancers have additional information that is needed to stage the patient (such as PSA level in prostate cancer).

CANCER SPECIFIC BACKGROUND:

Adrenal Tumors: Features of an adrenal mass on conventional imaging that are suspicious for adrenocortical carcinoma (ACC) include: size > 4 cm, inhomogenous mass with irregular margins and/or has local invasion. If there is no history of another primary malignancy and these features are present on imaging, then PET is reasonable. If there is a history of another primary tumor and a metastasis is suspected, biopsy should be done first to determine tissue type. A biochemical evaluation is also done to evaluate for other tumor types (such as pheochromocytoma) for which a different tracer (such as dotatate) may be more appropriate.

Anal Cancer: Normal pelvic lymph nodes are often not seen on imaging. When pelvic lymph nodes are visualized on imaging, even if normal in size, that finding raises concern for disease spread and can be considered indeterminate.

Brain Tumors: When an oncologic PET is requested for a primary brain malignancy, it typically should be reordered as a Brain PET (CPT 78608 and 78609). This includes requests for recurrent meningioma when dotatate PET is requested.

Breast Cancer: Fluoroestradiol F 18 (Cerianna[®] or FES) is a new tracer that is specific for estrogen receptor positive (ER-positive) breast cancer. It is used in recurrent or metastatic breast cancer that was known to be ER-positive at initial diagnosis to determine how much of the current disease has functional estrogen receptors. This can help determine whether endocrine therapy is appropriate. This tracer is **NOT** indicated for ER-negative disease. An FES PET is NOT done to monitor response to treatment but instead is done ONLY when the receptor status of the recurrent or metastatic sites is in question. FES PET is **NOT** used for assessing the primary site of disease.

Langerhans Cell Histiocytosis is the most common type of histiocytosis, with variable presentations and sites involvement. Some studies suggest PET/CT may be more effective in detecting bone lesions compared with MRI and bone scans in assessing disease response as healing/treatment changes of bone lesions on conventional imaging may be delayed. However, PET/CT is not the modality of choice in assessing disease response of lung or brain lesions.

Lung Cancer – Small Cell: Initial Staging is classified as Limited Stage (LS) and Extensive Stage (ES). In limited stage disease, the disease burden is localized to the chest (Any T, Any N, MO) AND able to be encompassed in a tolerable radiation plan. Patients with disease OUTSIDE of the chest (M1) or T3-4 due to multiple lung nodules that are too extensive or have tumor/nodal volume that is too large to be encompassed in a tolerable radiation plan are classified as extensive stage. When a patient cannot clearly be classified as ES but there are findings on



imaging suggestive of disease (typically extra-thoracic findings such as a liver lesion), then PET may be used to help classify the extent of disease as ES or LS. If conventional imaging clearly shows ES disease, then PET is not indicated. **Restaging:** When radiation is planned (either for LS disease OR for ES disease that has responded to treatment), PET is indicated to determine radiation fields. Otherwise, disease reassessment/response to therapy is with conventional imaging⁶⁴.

Melanoma: Local satellite/in-transit recurrences are in the deep dermis or subcutaneous fat within or adjacent to the melanoma scar. They are recurrences that occur after an initial adequate wide excision, likely represent dermal lymphatic disease and do need imaging at diagnosis. Persistent disease, by contrast, is disease remaining in the melanoma scar after an initial resection (likely due to inadequate resection) and imaging would only be indicated if stage III or IV disease is present³³.

Mesothelioma^{36, 65}: The evaluation of recurrent pleural effusion and/or pleural thickening includes CT chest, thoracentesis and pleural biopsy. The diagnostic sensitivity of this investigation is 70-75%. If the first biopsy is non-diagnostic, there is a higher chance that subsequent biopsies will be non-diagnostic, thus a PET to guide subsequent biopsy is reasonable in this situation.

Multiple Myeloma: Making the diagnosis of myeloma is complex and may include bone marrow biopsy, cytometry, imaging etc. However, once the diagnosis of myeloma (multiple myeloma or plasmacytoma) is confirmed, PET may be considered.

Neuroendocrine Tumors (NET)⁵⁷: a Somatostatin Receptor (SSTR) analog PET (commonly dotatate) is indicated at initial diagnosis to evaluate for metastatic disease. If a moderately invasive procedure is needed to confirm the diagnosis (i.e. open surgery), PET prior to this open biopsy may be reasonable when the clinical picture, labs and imaging are consistent with a NET. Restaging can be done with conventional imaging (CT/MRI). However, if progression is seen and/or SSTR directed therapy is being considered, then SSTR-PET is indicated. Because liver lesions are often not well imaged on SSTR-PET, a dedicated liver MRI at the time of SSTR-PET may be indicated if there are known or suspected liver metastases.

FDG PET may be more useful when a NET is metabolically active, such as in poorly differentiated NET and well differentiated grade 3 NET with a high Ki67 (≥ 55%). For poorly differentiated NET, indeterminate conventional imaging is needed prior to FDG PET. For well-differentiated grade 3 NET with a high Ki-67 (≥55%), a negative dotatate PET is required before an FDG PET can be considered.

Neurofibromatosis type 1 (NF1): Surveillance of lesions is completed with MRI (often whole body MRI.) Approximately 5% of patients with neurofibromatosis are thought to develop soft tissue sarcomas, most commonly malignant peripheral nerve sheath tumors (MPNSTs), a type of sarcoma. Risk factors for MPNST transformation include: whole *NF1* gene deletion, family history of MPNST, prior radiation therapy, large plexiform neurofibroma burden or multiple distinct nodular lesions on magnetic resonance imagining (MRI), neurofibromatous neuropathy,



and atypical neurofibroma(s). Once a PET has been done and was negative, rapid growth on conventional imaging and plan for biopsy need to be provided prior to consideration of another PET.

Occult Primary: The typical evaluation for a suspected metastatic malignancy includes a thorough physical exam, laboratory evaluation, CT of the Chest, Abdomen and Pelvis AND a biopsy of the site of disease. The biopsy results then indicate either a clear primary for which the relevant guideline is applied or an epithelial cancer (not site specific). Epithelial cancers are further classified as adenocarcinoma, carcinoma not specified, squamous cell carcinoma (SCC) or neuroendocrine carcinoma (see NET in guideline). If the primary is still not identified, further guidance is often complex and based on the site of disease identified.

Pheochromocytoma and Paraganglioma: Hypertension, tachycardia, sweating and syncope are typical symptoms. Biochemical workup includes catecholamines (such as metanephrines, normetanephrine, and/or dopamine). Elevations in catecholamines that are greater than two times above the upper limit of normal are usually present. Biopsy of a pheochromocytoma and paraganglioma that is biochemically active is contraindicated. Thus, when the clinical picture **AND** labs is consistent with pheochromocytoma/paraganglioma, the SSTR-PET can be approved without biopsy confirmation. However, if the catecholamines are not elevated (as above), in the setting of clinical concern and a mass, biopsy is required.

Prostate Cancer Initial Staging: PSMA is the only approvable tracer for initial staging. Risk groups are determined by the Gleason Score (on pathology report), PSA, clinical stage (by exam (digital rectal exam (DRE) and/or imaging such as pelvis MRI). This information may also be expressed as a grade group. The three risk groups for which PSMA PET is indicated are: very high risk, high risk and unfavorable intermediate risk. Any of the following criteria place the patient into one of these risk groups and PSMA PET may be approved for initial staging:

- Gleason score 8, 9 or 10
- Primary pattern 4 (Gleason 4+3=7)
- PSA > 20 AND Gleason score 3+3=6 or higher
- PSA > 10 AND Gleason score 3+4=7
- PSA > 10 AND Gleason score 3+3=6 AND clinical stage ≥ T2b
- Clinical stage ≥ T3a AND Gleason score 3+3=6 or higher
- Clinical stage ≥ T2b AND Gleason score 3+4=7 or higher
- \geq 50% of cores positive for cancer in a random, non-targeted prostate biopsy
- Grade group 3, 4 or 5 disease

When **active surveillance** was selected as the initial plan of care, PSMA PET is indicated when the disease progresses to very high risk, high risk or unfavorable intermediate risk using the most recent Gleason score/biopsy result, clinical stage and PSA level.



A biopsy typically needs to be done confirming the diagnosis of prostate cancer prior to PSMA PET. If the PSA is > 50, when there is no clinical concern for infection nor has there been recent instrumentation **AND** there is an intent to treat the patient for prostate cancer without biopsy confirmation, PSMA PET can be considered. Situations where this may be reasonable are when the biopsy poses significant risk (i.e., anticoagulation or significant comorbidity) **OR** if treatment is urgently needed (such as spinal cord compromise from metastases)⁶⁶.

Patients who are **metastatic at diagnosis** (no prior treatment) are staged with conventional imaging². PSMA PET can be considered if there are indeterminate findings on conventional imaging and specific details regarding how clarification of these findings with PSMA PET would change treatment are provided.

Prostate Cancer Restaging: PSMA is the preferred tracer for restaging of prostate cancer due to the increased sensitivity and specificity for detection of disease. There may be situations where Axumin or Choline are approvable tracers such as for detection of inconclusive findings on bone scan, when prior PET scans have used that tracer and direct comparison is needed or if PSMA is not available. For both Axumin and Choline, inconclusive conventional imaging is required and the reason that tracer is being requested instead of PSMA needs to be provided. When a PSMA PET has failed to detect a site of recurrence (i.e. PSMA PET was negative previously yet PSA continues to rise), a repeat PSMA PET may be approved as early as 6 months if the PSA doubling time is < 12 months.

Thyroid Cancer: Thyroid cancer can be grouped into three main histologic subtypes: Differentiated (including papillary, follicular, and oncocytic), Anaplastic and Medullary.

Differentiated thyroid cancer: As iodine is taken up by differentiated thyroid cancers, an iodine scan (I-123 and/or I-131) is often the first line imaging modality (in addition to ultrasound). When there is a discordance between the tumor marker (thyroglobulin or thyroglobulin antibody) and imaging (I-123 or I-131 scan) **AND** the thyroid tissue has been removed (total or completion thyroidectomy) or ablated, this indicates that the tumor may have de-differentiated and FDG PET is indicated. After therapy with I-131 it can take several months for Tg to disappear from the circulation, so an <u>early</u> elevated level does not necessarily indicate a recurrence/persistence of the cancer. For **papillary, follicular and oncocytic** thyroid cancer, FDG PET can be approved for the following:

- A total (or completion) thyroidectomy **OR** radioiodine iodine has been completed; **AND**
- Serum thyroglobulin (Tg) is >2 ng/ml (unstimulated or stimulated) **OR** there is a high anti-thyroglobulin antibody (anti-Tg Ab) >1 year after treatment **AND**
- A Negative current I-123 (or I-131) scan **OR** a Negative prior stimulated whole body I-123 (or I-131) scan done at Tg level similar to the current Tg level (a current scan is needed if on radioiodine sensitizing medications)

Anaplastic thyroid cancers are aggressive and imaging with FDG PET is appropriate.



Medullary thyroid cancers arise from the neuroendocrine parafollicular C cells of the thyroid and are not iodine-avid. Staging with SSTR PET is indicated for initial staging when indeterminate imaging is provided. For restaging, when calcitonin level is ≥ 150 pg/ml or CEA levels >5 ng/ml post-surgery AND indeterminate imaging (including negative CT/MRI with elevated calcitonin and/or CEA) is provided, PET is indicated. Typically the tracer for restaging is SSTR (dotatate), however, there may be situations where an FDG PET is reasonable.

Page **22** of **31** PET Scans (PET, PET with CT Attenuation, PET/CT)



REFERENCES

1. NCCN Imaging Appropriate Use Criteria[™]. National Comprehensive Cancer Network (NCCN). Accessed January 31, 2023. https://www.nccn.org/professionals/imaging/default.aspx

2. W. L, R. D, D.F. J, al. e. Updates to advanced prostate cancer: AUA/SUO guideline (2023). *Journal of Urology*. 2023;209(6)doi:10.1097/JU.00000000003452

3. Network[®] NCC. NCCN Clinical Practice Guidelines in Oncology (NCCN Guidelines[®]) Non-Small Cell Lung Cancer Version 3.2023. National Comprehensive Cancer Network[®]. May 8, 2023. Updated April 13, 2023. Accessed April 23, 2023.

https://www.nccn.org/professionals/physician_gls/pdf/nscl.pdf

4. Network[®] NCC. NCCN Clinical Practice Guidelines in Oncology (NCCN Guidelines[®]) Neuroendocrine and Adrenal Tumors Version 2.2022. National Comprehensive Cancer Network[®]. May 8, 2023. Updated December 21, 2022. Accessed April 12, 2023.

https://www.nccn.org/professionals/physician_gls/pdf/neuroendocrine.pdf

5. Network[®] NCC. NCCN Clinical Practice Guidelines in Oncology (NCCN Guidelines[®]) Kaposi Sarcoma Version 1.2023. National Comprehensive Cancer Network[®]. Updated December 20, 2022. Accessed April 18, 2023.

https://www.nccn.org/professionals/physician_gls/pdf/kaposi.pdf

6. Network[®] NCC. NCCN Clinical Practice Guidelines in Oncology (NCCN Guidelines[®]) Pediatric Acute Lymphoblastic Leukemia Version 2.2023. National Comprehensive Cancer Network[®]. Updated March 10, 2023. Accessed April 13, 2023.

https://www.nccn.org/professionals/physician_gls/pdf/ped_all.pdf

7. Network[®] NCC. NCCN Clinical Practice Guidelines in Oncology (NCCN Guidelines[®]) Acute Lymphoblastic Leukemia Version 1.2022. National Comprehensive Cancer Network[®]. May 8, 2023. Accessed April 18, 2023. https://www.nccn.org/professionals/physician_gls/pdf/all.pdf 8. Network[®] NCC. NCCN Clinical Practice Guidelines in Oncology (NCCN Guidelines[®]) Acute Myeloid Leukemia Version 3.2023. National Comprehensive Cancer Network[®]. May 8, 2023. Accessed April 18, 2023. https://www.nccn.org/professionals/physician_gls/pdf/aml.pdf

9. Network[®] NCC. NCCN Clinical Practice Guidelines in Oncology (NCCN Guidelines[®]) Anal Carcinoma Version 2.2023. National Comprehensive Cancer Network[®]. May 8, 2023. Updated April 18, 2023. Accessed April 18, 2023.

https://www.nccn.org/professionals/physician_gls/pdf/anal.pdf

10. Network[®] NCC. NCCN Clinical Practice Guidelines in Oncology (NCCN Guidelines[®]) Basal Cell Skin Cancer Version 1.2023. National Comprehensive Cancer Network[®]. May 8, 2023. Updated March 10, 2023. Accessed April 18, 2023.

https://www.nccn.org/professionals/physician_gls/pdf/nmsc.pdf

11. Network[®] NCC. NCCN Clinical Practice Guidelines in Oncology (NCCN Guidelines[®]) Biliary Tract Cancers Version 1.2023. National Comprehensive Cancer Network[®]. May 8, 2023. Updated March 10, 2023. Accessed April 18, 2023.

https://www.nccn.org/professionals/physician_gls/pdf/btc.pdf



12. Network[®] NCC. NCCN Clinical Practice Guidelines in Oncology (NCCN Guidelines[®]) Bladder Cancer Version 2.2023. National Comprehensive Cancer Network[®]. May 8, 2023. Accessed April 18, 2023. https://www.nccn.org/professionals/physician_gls/pdf/bladder.pdf

13. Network[®] NCC. NCCN Clinical Practice Guidelines in Oncology (NCCN Guidelines[®]) Bone Cancer Version 3.2023. National Comprehensive Cancer Network[®]. May 8, 2023. Updated April 4, 2023. Accessed April 13, 2023.

https://www.nccn.org/professionals/physician_gls/pdf/bone.pdf

14. Network[®] NCC. NCCN Clinical Practice Guidelines in Oncology (NCCN Guidelines[®]) Breast Cancer Version 4.2023. National Comprehensive Cancer Network[®]. May 8, 2023. Updated March 23, 2023. Accessed April 14, 2023

https://www.nccn.org/professionals/physician_gls/pdf/breast.pdf

15. Network[®] NCC. NCCN Clinical Practice Guidelines in Oncology (NCCN Guidelines[®]) Cervical Cancer Version 1.2023. National Comprehensive Cancer Network[®]. May 8, 2023. Accessed April 18, 2023. https://www.nccn.org/professionals/physician_gls/pdf/cervical.pdf

16. Network[®] NCC. NCCN Clinical Practice Guidelines in Oncology (NCCN Guidelines[®]) Colon Cancer Version 2.2023. National Comprehensive Cancer Network[®]. May 8, 2023. Updated April 25, 2023. Accessed April 12, 2023.

https://www.nccn.org/professionals/physician_gls/pdf/colon.pdf

17. Network[®] NCC. NCCN Clinical Practice Guidelines in Oncology (NCCN Guidelines[®]) Rectal Cancer Version 2.2023. National Comprehensive Cancer Network[®]. May 8, 2023. Updated April 25, 2023. Accessed May 8, 2023.

https://www.nccn.org/professionals/physician_gls/pdf/rectal.pdf

18. Network[®] NCC. NCCN Clinical Practice Guidelines in Oncology (NCCN Guidelines[®]) Uterine Neoplasms Version 2.2023. National Comprehensive Cancer Network[®]. May 8, 2023. Updated April 28, 2023. Accessed April 2023, 2023.

https://www.nccn.org/professionals/physician_gls/pdf/uterine.pdf

19. Network[®] NCC. NCCN Clinical Practice Guidelines in Oncology (NCCN Guidelines[®]) Esophageal and Esophagogastric Junction Cancers Version 2.2023. National Comprehensive Cancer Network[®]. May 8, 2023. Updated March 10, 2023. Accessed April 12, 2023. https://www.nccn.org/professionals/physician_gls/pdf/esophageal.pdf

20. Network[®] NCC. NCCN Clinical Practice Guidelines in Oncology (NCCN Guidelines[®]) Gastric Cancer Version 1.2023. National Comprehensive Cancer Network[®]. May 8, 2023. Updated March 10, 2023. Accessed April 12, 2023.

https://www.nccn.org/professionals/physician_gls/pdf/gastric.pdf

21. Network[®] NCC. NCCN Clinical Practice Guidelines in Oncology (NCCN Guidelines[®])

Gestational Trophoblastic Neoplasia Version 1.2023. National Comprehensive Cancer

Network[®]. May 8, 2023. Updated December 20, 2022. Accessed April 18, 2023

https://www.nccn.org/professionals/physician_gls/pdf/gtn.pdf

22. Network[®] NCC. NCCN Clinical Practice Guidelines in Oncology (NCCN Guidelines[®])

Gastrointestinal Stromal Tumors Version 1.2023. National Comprehensive Cancer Network®.

May 8, 2023. Updated March 13, 2023. Accessed April 13, 2023.

https://www.nccn.org/professionals/physician_gls/pdf/gist.pdf



23. Network[®] NCC. NCCN Clinical Practice Guidelines in Oncology (NCCN Guidelines[®]) Head and Neck Cancers Version 1.2023. National Comprehensive Cancer Network[®]. May 8, 2023. Updated December 20, 2022. Accessed April 18, 2023.

https://www.nccn.org/professionals/physician_gls/pdf/head-and-neck.pdf

24. Network[®] NCC. NCCN Clinical Practice Guidelines in Oncology (NCCN Guidelines[®]) Hepatocellular Carcinoma Version 1.2023. National Comprehensive Cancer Network[®]. May 8, 2023. Updated March 10, 2023. Accessed April 18, 2023.

https://www.nccn.org/professionals/physician_gls/pdf/hcc.pdf

25. Network[®] NCC. NCCN Clinical Practice Guidelines in Oncology (NCCN Guidelines[®]) Non-Small Cell Lung Cancer Version 3.2023. National Comprehensive Cancer Network[®]. May 8, 2023. Updated April 13, 2023. Accessed April 11, 2023.

https://www.nccn.org/professionals/physician_gls/pdf/nscl.pdf

26. Network[®] NCC. NCCN Clinical Practice Guidelines in Oncology (NCCN Guidelines[®]) Chronic Lymphocytic Leukemia/Small Lymphocytic Lymphoma Version 2.2023. National Comprehensive Cancer Network[®]. May 8, 2023. Updated January 25, 2023. Accessed April 18, 2023.

https://www.nccn.org/professionals/physician_gls/pdf/cll.pdf

27. Network[®] NCC. NCCN Clinical Practice Guidelines in Oncology (NCCN Guidelines[®]) T-Cell Lymphomas Version 1.2023. May 8, 2023. Updated January 5, 2023. Accessed April 13, 2023. https://www.nccn.org/professionals/physician_gls/pdf/t-cell.pdf

28. Network[®] NCC. NCCN Clinical Practice Guidelines in Oncology (NCCN Guidelines[®]) Primary Cutaneous Lymphomas Version 1.2023. National Comprehensive Cancer Network[®]. May 8, 2023. Updated January 5, 2023. Accessed April 13, 2023.

https://www.nccn.org/professionals/physician_gls/pdf/primary_cutaneous.pdf

29. Network[®] NCC. NCCN Clinical Practice Guidelines in Oncology (NCCN Guidelines[®]) Pediatric Hodgkin Lymphoma Version 2.2023. National Comprehensive Cancer Network[®]. May 8, 2023. Updated March 9, 2023. Accessed April 13, 2023.

https://www.nccn.org/professionals/physician_gls/pdf/ped_hodgkin.pdf

30. Network[®] NCC. NCCN Clinical Practice Guidelines in Oncology (NCCN Guidelines[®]) Pediatric Aggressive Mature B-Cell Lymphomas Version 1.2023. National Comprehensive Cancer

Network[®]. May 8, 2023. Updated April 4, 2023. Accessed April 13, 2023. https://www.nccn.org/professionals/physician_gls/pdf/ped_b-cell.pdf

31. Network[®] NCC. NCCN Clinical Practice Guidelines in Oncology (NCCN Guidelines[®]) Hodgkin Lymphoma Version 2.2023. National Comprehensive Cancer Network[®]. May 8, 2023. Updated November 8, 2022. Accessed April 18, 2023.

https://www.nccn.org/professionals/physician_gls/pdf/hodgkins.pdf

32. Network[®] NCC. NCCN Clinical Practice Guidelines in Oncology (NCCN Guidelines[®]) B-Cell Lymphomas Version 2.2023. National Comprehensive Cancer Network[®]. May 8, 2023. Updated February 8, 2023. Accessed April 18, 2023.

https://www.nccn.org/professionals/physician_gls/pdf/b-cell.pdfNational

33. Network[®] NCC. NCCN Clinical Practice Guidelines in Oncology (NCCN Guidelines[®])

Melanoma: Cutaneous Version 2.2023. National Comprehensive Cancer Network®. May 8,



2023. Updated March 10, 2023. Accessed April 18, 2023.

https://www.nccn.org/professionals/physician_gls/pdf/cutaneous_melanoma.pdf 34. Network[®] NCC. NCCN Clinical Practice Guidelines in Oncology (NCCN Guidelines[®]) Melanoma: Uveal Version 1.2023. National Comprehensive Cancer Network[®]. May 10, 2023. Updated May 4, 2023. Accessed April 18, 2023.

https://www.nccn.org/professionals/physician_gls/pdf/uveal.pdf

35. Network[®] NCC. NCCN Clinical Practice Guidelines in Oncology (NCCN Guidelines[®]) Merkel Cell Carcinoma Version 1.2023. National Comprehensive Cancer Network[®]. May 8, 2023. Updated April 10, 2023. Accessed April 18, 2023.

https://www.nccn.org/professionals/physician_gls/pdf/mcc.pdf

36. Network[®] NCC. NCCN Clinical Practice Guidelines in Oncology (NCCN Guidelines[®])

Mesothelioma: Pleural Version 1.2023. National Comprehensive Cancer Network[®]. May 8, 2023. Updated December 15, 2022. Accessed April 18, 2023.

https://www.nccn.org/professionals/physician_gls/pdf/meso_pleural.pdf

37. Network[®] NCC. NCCN Clinical Practice Guidelines in Oncology (NCCN Guidelines[®])
Mesothelioma: Peritoneal Version 1.2023. National Comprehensive Cancer Network[®]. May 8, 2023. Updated December 15, 2023. Accessed April 18, 2023.

https://www.nccn.org/professionals/physician_gls/pdf/meso_peritoneal.pdf 38. Network[®] NCC. NCCN Clinical Practice Guidelines in Oncology (NCCN Guidelines[®]) Multiple Myeloma Version 3.2023. National Comprehensive Cancer Network[®]. May 8, 2023. Updated December 8, 2022. Accessed April 18, 2023.

https://www.nccn.org/professionals/physician_gls/pdf/myeloma.pdf

39. Network[®] NCC. NCCN Clinical Practice Guidelines in Oncology (NCCN Guidelines[®]) Neuroendocrine and Adrenal Tumors Version 2.2022. National Comprehensive Cancer Network[®]. May 8, 2023. Updated December 21, 2022. Accessed April 18, 2023 https://www.nccn.org/professionals/physician_gls/pdf/neuroendocrine.pdf

40. Network[®] NCC. NCCN Clinical Practice Guidelines in Oncology (NCCN Guidelines[®]) Ovarian Cancer Including Fallopian Tube Cancer and Primary Peritoneal Cancer Version 1.2023. National Comprehensive Cancer Network[®]. May 9, 2023. Updated December 22, 2022. Accessed April 13, 2023. https://www.nccn.org/professionals/physician_gls/pdf/ovarian.pdf

41. Network[®] NCC. NCCN Clinical Practice Guidelines in Oncology (NCCN Guidelines[®]) Occult Primary (Cancer of Unknown Primary [CUP]) Version 3.2023. National Comprehensive Cancer Network[®]. May 9, 2023. Accessed April 13, 2023.

https://www.nccn.org/professionals/physician_gls/pdf/occult.pdf

42. Network[®] NCC. NCCN Clinical Practice Guidelines in Oncology (NCCN Guidelines[®]) Penile Cancer Version 1.2023. National Comprehensive Cancer Network[®]. May 9, 2023. Updated December 1, 2022. Accessed April 13, 2023.

https://www.nccn.org/professionals/physician_gls/pdf/penile.pdf

43. Network[®] NCC. NCCN Clinical Practice Guidelines in Oncology (NCCN Guidelines[®]) Kidney Cancer Version 4.2023. National Comprehensive Cancer Network[®]. May 9, 2023. Updated January 18, 2023. Accessed April 11, 2023.

https://www.nccn.org/professionals/physician_gls/pdf/kidney.pdf



44. Network[®] NCC. NCCN Clinical Practice Guidelines in Oncology (NCCN Guidelines[®]) Squamous Cell Skin Cancer Version 1.2023

National Comprehensive Cancer Network[®]. May 9, 2023. Updated March 10, 2023. Accessed April 13, 2023. https://www.nccn.org/professionals/physician_gls/pdf/squamous.pdf

45. Network[®] NCC. NCCN Clinical Practice Guidelines in Oncology (NCCN Guidelines[®]) Small Bowel Adenocarcinoma Version 1.2023. National Comprehensive Cancer Network[®]. May 9, 2023. Updated January 9, 2023. Accessed Arpil 13, 2023.

https://www.nccn.org/professionals/physician_gls/pdf/small_bowel.pdf

46. Network[®] NCC. NCCN Clinical Practice Guidelines in Oncology (NCCN Guidelines[®]) Soft Tissue Sarcoma Version 2.2023. National Comprehensive Cancer Network[®]. May 9, 2023. Updated April 25, 2023. Accessed April 13, 2023.

https://www.nccn.org/professionals/physician_gls/pdf/sarcoma.pdf

47. Network[®] NCC. NCCN Clinical Practice Guidelines in Oncology (NCCN Guidelines[®]) Testicular Cancer Version 1.2023. National Comprehensive Cancer Network[®]. May 9, 2023.

Updated January 26, 2023. Accessed April 13, 2023.

https://www.nccn.org/professionals/physician_gls/pdf/testicular.pdf

48. Network[®] NCC. NCCN Clinical Practice Guidelines in Oncology (NCCN Guidelines[®]) Thymomas and Thymic Carcinomas Version 1.2023. National Comprehensive Cancer Network[®]. May 9, 2023. Updated December 15, 2022. Accessed April 13, 2023.

https://www.nccn.org/professionals/physician_gls/pdf/thymic.pdf

49. Network[®] NCC. NCCN Clinical Practice Guidelines in Oncology (NCCN Guidelines[®]) Thyroid Carcinoma Version 1.2023. National Comprehensive Cancer Network[®]. May 9, 2023. Updated March 24, 2023. Accessed April 13, 2023.

https://www.nccn.org/professionals/physician_gls/pdf/thyroid.pdf

50. Network[®] NCC. NCCN Clinical Practice Guidelines in Oncology (NCCN Guidelines[®]) Uterine Neoplasms Version 2.2023. National Comprehensive Cancer Network[®]. May 9, 2023. Updated April 28. Accessed April 13, 2023.

https://www.nccn.org/professionals/physician_gls/pdf/uterine.pdf

51. Network[®] NCC. NCCN Clinical Practice Guidelines in Oncology (NCCN Guidelines[®]) Vulvar Cancer Version 1.2023. National Comprehensive Cancer Network[®]. May 9, 2023. Updated December 22, 2022. Accessed April 13, 2023.

https://www.nccn.org/professionals/physician_gls/pdf/vulvar.pdf

52. Network[®] NCC. NCCN Clinical Practice Guidelines in Oncology (NCCN Guidelines[®]) Histiocytic Neoplasms Version 1.2022. National Comprehensive Cancer Network[®]. May 9, 2023. Updated May 20, 2022. Accessed April 13, 2023.

https://www.nccn.org/professionals/physician_gls/pdf/histiocytic_neoplasms.pdf 53. Reilly KM, Kim A, Blakely J, et al. Neurofibromatosis Type 1-Associated MPNST State of the Science: Outlining a Research Agenda for the Future. *J Natl Cancer Inst*. Aug 1 2017;109(8)doi:10.1093/jnci/djx124

54. Network[®] NCC. NCCN Clinical Practice Guidelines in Oncology (NCCN Guidelines[®]) Central Nervous System Cancers Version 1.2023. National Comprehensive Cancer Network[®]. May 9,



2023. Updated March 24, 2023. Accessed April 14, 2023.

https://www.nccn.org/professionals/physician_gls/pdf/cns.pdf

55. Network[®] NCC. NCCN Clinical Practice Guidelines in Oncology (NCCN Guidelines[®]) Soft Tissue Sarcoma Version 2.2023. National Comprehensive Cancer Network[®]. May 9, 2023. Updated April 25, 2023. Accessed April 14, 2023.

https://www.nccn.org/professionals/physician_gls/pdf/sarcoma.pdf

56. Chinnery PF. Neuroferritinopathy. In: M.P. A, M. MG, R.A. P, al. e, eds. *GeneReviews®*. University of Washington, Seattle; 2005.

57. Network[®] NCC. NCCN Clinical Practice Guidelines in Oncology (NCCN Guidelines[®]) Neuroendocrine and Adrenal Tumors Version 2.2022. National Comprehensive Cancer Network[®]. May 9, 2023. Updated December 21, 2022. Accessed April 18, 2023.

https://www.nccn.org/professionals/physician_gls/pdf/neuroendocrine.pdf

58. Network[®] NCC. NCCN Clinical Practice Guidelines in Oncology (NCCN Guidelines[®]) Prostate Cancer Version 1.2023. National Comprehensive Cancer Network[®]. May 9, 2023. Updated September 16, 2022. Accessed April 11, 2023.

https://www.nccn.org/professionals/physician_gls/pdf/prostate.pdf

59. Positron Emission Tomography (PET) scans for lymphoma. Washington State Health Care Authority. Updated January 18, 2019. Accessed January 31, 2023,

https://www.hca.wa.gov/assets/program/PET-scans-lymphoma-final-findings-decision-20190118.pdf

60. About the Health Care Authority (HCA). Washington State Health Care Authority. Accessed January 31, 2023. http://hca.wa.gov/about-hca

61. Lewin J, Sayers L, Kee D, et al. Surveillance imaging with FDG-PET/CT in the post-operative follow-up of stage 3 melanoma. *Annals of Oncology*. 2018/07/01/ 2018;29(7):1569-1574. doi:https://doi.org/10.1093/annonc/mdy124

62. Kumar S, Paiva B, Anderson KC, et al. International Myeloma Working Group consensus criteria for response and minimal residual disease assessment in multiple myeloma. *The Lancet Oncology*. 2016;17(8):e328-e346. doi:10.1016/S1470-2045(16)30206-6

63. Foundation IM. What is Relapse in Myeloma? International Myeloma Foundation. May 9, 2023. Accessed April 21, 2023. https://www.myeloma.org/treatment/relapse-definition

64. Network[®] NCC. NCCN Clinical Practice Guidelines in Oncology (NCCN Guidelines[®]) Small Cell Lung Cancer Version 3.2023. National Comprehensive Cancer Network[®]. May 9, 2023. Updated December 21, 2022. Accessed April 11, 2023.

https://www.nccn.org/professionals/physician_gls/pdf/sclc.pdf

65. de Fonseka D, Underwood W, Stadon L, et al. Randomised controlled trial to compare the diagnostic yield of positron emission tomography CT (PET-CT) TARGETed pleural biopsy versus CT-guided pleural biopsy in suspected pleural malignancy (TARGET trial). *BMJ Open Respir Res.* 2018;5(1):e000270. doi:10.1136/bmjresp-2017-000270

66. Wei JT, Barocas D, Carlsson S, et al. Early Detection of Prostate Cancer: AUA/SUO Guideline Part II: Considerations for a Prostate Biopsy. *J Urol*. Apr 25 2023:101097ju000000000003492. doi:10.1097/ju.000000000003492



Date
Date May 2023



	 Prostate cancer: Moved detail for initial staging and non- PSMA tracers into background; updated restaging indications
	 Regrouped the following Cancers in the table to coincide with grouping in NCCN: Biliary Tract Bone Cancers Uterine Cancers Added TNM explanation and cancer-specific background sections when needed for additional General information moved to the beginning of the guideline with added statement on clinical indications not addressed in this
	guideline
May 2022	 Updated changes based on NCCN including updates most notably for prostate cancer, Hurthle, NETs Clarified when PET may be approved prior to biopsy for lung nodules and when PET is unnecessary (e.g., disease clearly present in both sides of chest and/or outside the chest) Added indications for rare specific histiocytic syndromes and for sarcoid and vasculitis for non-oncological indications Added restaging for RCC and pancreatic cancer in specific situations Added indications for Y90 PET scan (liver malignancy) Updated definitions of clinical guidelines (PET, PET/CT, and PET with CT Attenuation) Minor wording clarifications, table adjustments







*National Imaging Associates, Inc.	
Clinical guidelines	Original Date: August 2008
CEREBRAL PERFUSION CT	
CPT Codes: 0042T	Last Revised Date: May 2023
Guideline Number: NIA_CG_015	Implementation Date: January 2024

GENERAL INFORMATION

- It is an expectation that all patients receive care/services from a licensed clinician. All appropriate supporting documentation, including recent pertinent office visit notes, laboratory data, and results of any special testing must be provided. If applicable: All prior relevant imaging results and the reason that alternative imaging cannot be performed must be included in the documentation submitted.
- Where a specific clinical indication is not directly addressed in this guideline, medical necessity determination will be made based on widely accepted standard of care criteria. These criteria are supported by evidence-based or peer-reviewed sources such as medical literature, societal guidelines and state/national recommendations.

INDICATIONS FOR CEREBRAL PERFUSION CT¹

In the following settings after initial CT and/or MRI has been performed or when MRI is contraindicated:

- Pre-operative evaluation of cerebral blood flow in patients at high risk for developing cerebral hyperperfusion after carotid revascularization²
- For assessment of cerebrovascular reserve by using acetazolamide challenge in individuals with intracranial vascular stenosis who are potential candidates for bypass surgery or neuroendovascular treatment^{3, 4}
- For the assessment of microvascular permeability in individuals with intracranial neoplasms⁵
- A follow-up study may be needed to help evaluate an individual's progress after treatment, procedure, intervention, or surgery. Documentation requires a medical reason that clearly indicates why additional imaging is needed for the type and area(s) requested
- In the acute setting:¹
 - For early detection of acute cerebral ischemia and infarct to determine the appropriateness of an intervention or procedure⁶⁻¹⁰
 - Prediction of hemorrhagic transformation in acute ischemic stroke

Page **1** of **7** Cerebral Perfusion CT

- Differentiating post-ictal paralysis or other stroke mimics from acute stroke after MRI has been completed or is contraindicated and will guide treatment⁶
- For noninvasive evaluation of suspected vasospasm related cerebral ischemia/infarction and/or delayed cerebral ischemia after subarachnoid hemorrhage when transcranial Doppler cannot be done or is indeterminate¹¹
- For the assessment of cerebral blood flow after carotid revascularization in individuals with severe carotid artery stenosis or signs/symptoms of cerebral hyperperfusion^{2, 11}

BACKGROUND

Cerebral perfusion computed tomography (CT) or CT perfusion (CTP) is an imaging technique that provides quantitative evaluation of cerebral perfusion by generating maps of cerebral blood flow, cerebral blood volume, and mean transit time after passage of an IV contrast bolus through the region of interest. The technique is not widely used for any indication, especially in outpatients. It is useful in specific scenarios after initial CT and/or MR imaging has been obtained for assessment of, not only patients with acute stroke, but also a wide range of patients with other cerebrovascular diseases. It can provide critical information needed to determine the most effective procedure or treatment. In evaluating acute stroke, CTP is usually performed in specialized research centers and is not recommended for screening of these patients in the community setting.¹² It may assist in differentiating the unsalvageable core infarct and salvageable ischemic regions of the brain that may benefit from thrombectomy or thrombolysis.⁷

OVERVIEW

Acute Cerebral Ischemia (Stroke) – Cerebral perfusion CT can quantitatively distinguish the extent of irreversibly infarcted brain tissue (infarct core) from the severely ischemic but salvageable tissue (penumbra), providing a basis for the selection of acute stroke patients that are most likely to benefit from thrombolytic treatment.¹³

Cerebral Ischemia and Infarction and Evaluation of Vasospasm after Subarachnoid Hemorrhage (SAH)^{14, 15} – Cerebral perfusion CT measures cerebral blood flow, cerebral blood volume, and mean transit time which can be useful in identifying patients at risk for cerebral ischemia or infarction and for evaluation of vasospasm after subarachnoid hemorrhage. This information may be useful in identifying urgent medical or endovascular treatment. Catheter angiography is the gold standard for detecting vasospasm. Screening for vasospasm can be performed with TCD US (transcranial doppler ultrasound) and has high sensitivity and negative predictive value. CTA, CT perfusion or MRA may be useful in the setting of indeterminate TCD. CT or MR perfusion can help differentiate patients with vascular narrowing but normal perfusion due to the presence of collateral circulation from those without adequate collaterals.¹⁵

Page **2** of **7** Cerebral Perfusion CT



Carotid Artery Stent Placement/Revascularization – Cerebral perfusion CT provides a quantitative evaluation of cerebral perfusion and helps in the assessment of the hemodynamic modifications in patients with severe carotid stenosis. Pre-operatively, CTP may help identify patients at high risk of developing hyperperfusion syndrome after carotid revascularization. The syndrome may result in fatal outcomes. Presenting symptoms include "...throbbing frontotemporal or periorbital headache, confusion, macular oedema [*sic*], visual disturbances, seizures, or focal neurological deficits".² "The presence of internal carotid artery (ICA) stenosis \geq 90% is a main risk factor for the development of HPS. Other important risk factors include severe contralateral ICA disease, poor collateral flow, hypertension, and recent stroke or ischaemia [*sic*]".² Post-operatively CTP provides valuable information for a more thorough assessment in the follow-up of patients after they have undergone carotid revascularization, especially when there is concern for hyperperfusion syndrome.¹³

Temporary Balloon Occlusion (TBO) – Balloon occlusion testing is utilized prior to a planned endovascular or surgical procedure that will disrupt blood supply to a part of the brain. Quantitative analysis of cerebral blood flow may be useful in identifying patient who may not tolerate permanent or prolonged occlusion. Due to the significant failure to predict strokes after sacrifice of the carotid artery, there is a vast number of monitoring techniques and protocols during preoperative test occlusion. As CTP monitoring of BTO entails carotid occlusion times ranging from 15-30 minutes and the need to transfer the patient with a catheter in place to the angiography suite, other methods with 60-90 second occlusion times are generally preferred.^{3, 4}

Cerebrovascular Reserve – Cerebral perfusion CT, in conjunction with acetazolamide challenge in patients with intracranial vascular stenosis, can evaluate cerebrovascular reserve capacity and help in estimating the potential risk of stroke. It may help to identify candidates for bypass surgery and endovascular treatment to increase cerebral blood flow.

Intracranial tumors – Cerebral perfusion CT generates permeability measurements in images of brain tumors depicting areas of different blood flow within tumors and the surrounding tissues. This may allow for diagnosis and grading of tumors and may help to monitor treatment.



REFERENCES

1. American College of Radiology, American Society of Neuroradiology, Society for Pediatric Radiology. ACR-ASNR-SPR practice parameter for the performance of computed tomography (CT) perfusion in neuroradiologic imaging. American College of Radiology. Updated 2022. Accessed February 8, 2023. https://www.acr.org/-/media/ACR/Files/Practice-Parameters/CT-Perfusion.pdf

2. Mo D, Luo G, Wang B, et al. Staged carotid artery angioplasty and stenting for patients with high-grade carotid stenosis with high risk of developing hyperperfusion injury: a retrospective analysis of 44 cases. *Stroke Vasc Neurol*. Dec 2016;1(4):147-153. doi:10.1136/svn-2016-000024

3. Galego O, Nunes C, Morais R, Sargento-Freitas J, Sales F, Machado E. Monitoring balloon test occlusion of the internal carotid artery with transcranial Doppler. A case report and literature review. *Neuroradiol J*. Feb 2014;27(1):115-9. doi:10.15274/nrj-2014-10014

Sorteberg A. Balloon occlusion tests and therapeutic vessel occlusions revisited: when, when not, and how. *AJNR Am J Neuroradiol*. May 2014;35(5):862-5. doi:10.3174/ajnr.A3852
 Jain R. Perfusion CT imaging of brain tumors: an overview. *AJNR Am J Neuroradiol*. Oct 2011;32(9):1570-7. doi:10.3174/ajnr.A2263

6. Guerrero WR, Dababneh H, Eisenschenk S. The role of perfusion CT in identifying stroke mimics in the emergency room: a case of status epilepticus presenting with perfusion CT alterations. *Int J Emerg Med*. 2012;5(1):4-4. doi:10.1186/1865-1380-5-4

7. Lui YW, Tang ER, Allmendinger AM, Spektor V. Evaluation of CT perfusion in the setting of cerebral ischemia: patterns and pitfalls. *AJNR Am J Neuroradiol*. Oct 2010;31(9):1552-63. doi:10.3174/ajnr.A2026

8. Menon BK, Campbell BC, Levi C, Goyal M. Role of imaging in current acute ischemic stroke workflow for endovascular therapy. *Stroke*. Jun 2015;46(6):1453-61.

doi:10.1161/strokeaha.115.009160

9. Simonsen CZ, Leslie-Mazwi TM, Thomalla G. Which Imaging Approach Should Be Used for Stroke of Unknown Time of Onset? *Stroke*. Jan 2021;52(1):373-380.

doi:10.1161/strokeaha.120.032020

10. Wintermark M, Sanelli PC, Albers GW, et al. Imaging recommendations for acute stroke and transient ischemic attack patients: A joint statement by the American Society of Neuroradiology, the American College of Radiology, and the Society of NeuroInterventional Surgery. *AJNR Am J Neuroradiol*. Nov-Dec 2013;34(11):E117-27. doi:10.3174/ajnr.A3690

11. Vasquez RA, Waters MF, Skowlund CJ, Mocco J, Hoh BL. Computed tomographic perfusion imaging of non-hemorrhagic cerebral hyperperfusion syndrome and reversal following medical treatment after carotid artery angioplasty and stenting. *J Neurointerv Surg*. May 2012;4(3):e2. doi:10.1136/jnis.2010.003558

12. Huisa BN, Neil WP, Schrader R, et al. Clinical use of computed tomographic perfusion for the diagnosis and prediction of lesion growth in acute ischemic stroke. *J Stroke Cerebrovasc Dis*. Jan 2014;23(1):114-22. doi:10.1016/j.jstrokecerebrovasdis.2012.10.020



13. American College of Radiology. ACR Appropriateness Criteria[®]Cerebrovascular Disease. American College of Radiology (ACR). Updated 2016. Accessed February 8, 2023. https://acsearch.acr.org/docs/69478/Narrative/

14. Salmela MB, Mortazavi S, Jagadeesan BD, et al. ACR appropriateness criteria® cerebrovascular disease. Journal of the American College of Radiology. 2017;14(5):S34-S61. 15. American College of Radiology. ACR Appropriateness Criteria® Cerebrovascular Diseases-Aneurysm, Vascular Malformation, and Subarachnoid Hemorrhage. American College of Radiology (ACR). Updated 2021. Accessed February 8, 2023.

https://acsearch.acr.org/docs/3149013/Narrative/



Date	Summary
May 2023	 Updated references Added - Prediction of hemorrhagic transformation in acute ischemic stroke General Information moved to beginning of guideline with added
	statement on clinical indications not addressed in this guideline
May 2022	 Updated background and references Reorganized indications Clarified: "For noninvasive evaluation of suspected vasospasm related cerebral ischemia/infarction and/or delayed cerebral ischemia after subarachnoid hemorrhage when transcranial Doppler cannot be done or is indeterminate"





*National Imaging Associates, Inc.	
Clinical guidelines	Original Date: June 2007
TUMOR IMAGING PET	
MELANOMA – NONCOVERED INDICATIONS	
CPT Codes: G0219	Last Revised Date: May 2023
Guideline Number: NIA_CG_070-4	Implementation Date: January 2024

GENERAL INFORMATION

- It is an expectation that all patients receive care/services from a licensed clinician. All appropriate supporting documentation, including recent pertinent office visit notes, laboratory data, and results of any special testing must be provided. If applicable: All prior relevant imaging results and the reason that alternative imaging cannot be performed must be included in the documentation submitted.
- Where a specific clinical indication is not directly addressed in this guideline, medical necessity determination will be made based on widely accepted standard of care criteria. These criteria are supported by evidence-based or peer-reviewed sources such as medical literature, societal guidelines and state/national recommendations.

IMPORTANT NOTE

PET scan for whole body; melanoma for non-covered indications is considered to be **not medically necessary** and is therefore a non-covered study.^{1, 2}

REFERENCES

1. Frary EC, Gad D, Bastholt L, Hess S. The role of FDG-PET/CT in preoperative staging of sentinel lymph node biopsy-positive melanoma patients. *EJNMMI Res.* Dec 2016;6(1):73. doi:10.1186/s13550-016-0228-1

2. Scheier BY, Lao CD, Kidwell KM, Redman BG. Use of Preoperative PET/CT Staging in Sentinel Lymph Node-Positive Melanoma. *JAMA Oncol*. Jan 2016;2(1):136-7. doi:10.1001/jamaoncol.2015.3664

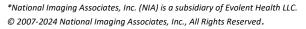



Date	Summary	
May 2023	General Information moved to beginning of guideline with added	
	statement on clinical indications not addressed in this guideline	
April 2022	No changes made	

Page **3** of **4** Tumor Imaging PET Melanoma Noncovered Indications

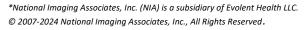







*National Imaging Associates, Inc.	
Clinical guidelines	Original Date: June 2007
TUMOR IMAGING PET - ANY SITE	
(UNLISTED PET)	
CPT Codes: G0235	Last Revised Date: May 2023
Guideline Number: NIA_CG_070-2	Implementation Date: January 2024

GENERAL INFORMATION

- It is an expectation that all patients receive care/services from a licensed clinician. All appropriate supporting documentation, including recent pertinent office visit notes, laboratory data, and results of any special testing must be provided. If applicable: All prior relevant imaging results and the reason that alternative imaging cannot be performed must be included in the documentation submitted.
- Where a specific clinical indication is not directly addressed in this guideline, medical necessity determination will be made based on widely accepted standard of care criteria. These criteria are supported by evidence-based or peer-reviewed sources such as medical literature, societal guidelines and state/national recommendations

IMPORTANT NOTE:

PET imaging, any site, not otherwise specified, is a non-covered CPT code.

Date	Summary
May 2023	General Information moved to beginning of guideline with added
	statement on clinical indications not addressed in this guideline
April 2022	No changes







*National Imaging Associates, Inc.	
Clinical guidelines	Original Date: June 2007
TUMOR IMAGING PET -	
BREAST CANCER – INITIAL DX	
CPT Codes: G0252	Last Revised Date: May 2023
Guideline Number: NIA_CG_070-3	Implementation Date: January 2024

GENERAL INFORMATION

- It is an expectation that all patients receive care/services from a licensed clinician. All appropriate supporting documentation, including recent pertinent office visit notes, laboratory data, and results of any special testing must be provided. If applicable: All prior relevant imaging results and the reason that alternative imaging cannot be performed must be included in the documentation submitted.
- Where a specific clinical indication is not directly addressed in this guideline, medical necessity determination will be made based on widely accepted standard of care criteria. These criteria are supported by evidence-based or peer-reviewed sources such as medical literature, societal guidelines and state/national recommendations.

IMPORTANT NOTE

PET scan imaging, full and partial-ring pet scanners only, for initial diagnosis of breast cancer and/or surgical planning for breast cancer (e.g., initial staging of axillary lymph nodes) is considered to be **not medically necessary and is therefore a non-covered study**.¹

REFERENCES:

1. Sasada S, Masumoto N, Goda N, et al. Which type of breast cancers is undetectable on ringtype dedicated breast PET? *Clin Imaging*. Sep-Oct 2018;51:186-191. doi:10.1016/j.clinimag.2018.05.010

Page **2** of **4** Tumor Imaging PET Breast Cancer Initial Diagnosis

*National Imaging Associates, Inc. (NIA) is a subsidiary of Evolent Health LLC. © 2007-2024 National Imaging Associates, Inc., All Rights Reserved.



Date	Summary
May 2023	General Information moved to beginning of guideline with added
	statement on clinical indications not addressed in this guideline
April 2022	No changes









*National Imaging Associates, Inc.	
Clinical guidelines	Original Date: July 2009
LOW FIELD MRI	
CPT Codes: S8042	Last Revised Date: March 2023
Guideline Number: NIA_CG_064	Implementation Date: January 2024

GENERAL INFORMATION

- It is an expectation that all patients receive care/services from a licensed clinician. All
 appropriate supporting documentation, including recent pertinent office visit notes, laboratory
 data, and results of any special testing must be provided. If applicable: All prior relevant imaging
 results and the reason that alternative imaging cannot be performed must be included in the
 documentation submitted.
- Where a specific clinical indication is not directly addressed in this guideline, medical necessity determination will be made based on widely accepted standard of care criteria. These criteria are supported by evidence-based or peer-reviewed sources such as medical literature, societal guidelines and state/national recommendations.

IMPORTANT NOTE

Low Field MRI services are not considered to be medically necessary, are not approvable for payment, and cannot be approved.

BACKGROUND

MRI scanners with a field strength of greater than 1.0 Tesla (T) are considered high field. The typical high field MRI units in clinical practice range between 1.0 - 3.0 Tesla. In October 2017 the FDA cleared the first 7 T MRI units.¹ The definition of mid and low field MRI is more variable with mid field units having a lower field strength range of 0.3 to 0.5 and an upper limit under 1.0 T. Low field units have field strengths below 0.3 to 0.2 T. The major disadvantage of low field strength MRI relative to higher field scanners is lower signal to noise ratios, less homogeneity in the magnetic field, lower detection of calcification, hemorrhage, or gadolinium enhancement. Lee et al showed that low field (<0.5 T) units were effective in evaluating medial meniscal, anterior cruciate ligament, and rotator cuff tears but not effective for evaluating lateral meniscal tears, osteochondral defects, or shoulder superior labrum-anterior posterior (SLAP) ligament complex pathology.^{2, 3}

REFERENCES

1. FDA News Release: FDA clears first 7T magnetic resonance imaging device. U.S. Food & Drug Administration. Updated October 12, 2017. Accessed December 14, 2022.

https://www.fda.gov/news-events/press-announcements/fda-clears-first-7t-magnetic-resonance-imaging-device

2. Lee CS, Davis SM, McGroder C, Stetson WB, Powell SE. Analysis of Low-Field Magnetic Resonance Imaging Scanners for Evaluation of Knee Pathology Based on Arthroscopy. *Orthop J Sports Med*. 2013;1(7):2325967113513423-2325967113513423.

doi:10.1177/2325967113513423

3. Lee CS, Davis SM, McGroder C, et al. Analysis of Low-Field MRI Scanners for Evaluation of Shoulder Pathology Based on Arthroscopy. *Orthop J Sports Med*. 2014;2(7):2325967114540407-2325967114540407



Date	Summary
March 2023	 General Information moved to beginning of guideline with added statement on clinical indications not addressed in this guideline Removed Additional Resources
April 2022	No changes

Page **3** of **4** Low Field MRI



